



22102106350

B. J. Aslowitz.
Sant's Hospital Medical School 32/6
Cambridge.

Med
K35192

THE ANATOMY *of the* NERVOUS SYSTEM

FROM THE STANDPOINT OF DEVELOPMENT AND FUNCTION

By
STEPHEN WALTER RANSON, M. D., Ph. D.

Professor of Neurology and Director of Neurological Institute,
Northwestern University Medical School, Chicago

WITH 382 ILLUSTRATIONS
SOME OF THEM IN COLORS

SIXTH EDITION, REVISED

PHILADELPHIA AND LONDON

W. B. SAUNDERS COMPANY

1941

[1030]

11-2-01

Copyright, 1920, 1923, 1927, 1931 and 1935, by W. B. Saunders Company

Copyright, 1939, by W. B. Saunders Company

All Rights Reserved

This book is protected by copyright. No part of it
may be duplicated or reproduced in any manner
without written permission from the publisher

Reprinted March, 1940

WELLCOME INSTITUTE LIBRARY	
Coll.	welldmec
Call No.	
	WL

MADE IN U. S. A.

PRESS OF
W. B. SAUNDERS COMPANY
PHILADELPHIA

PREFACE TO THE SIXTH EDITION


THERE are very definite limits to the amount of detail which the novice in neurology can be expected to master. It has, therefore, been our endeavor to avoid increasing the mass and complexity of the material presented. The rapid increase in our knowledge of the nervous system during recent years has added a wealth of detail which is quite outside the scope of this book. The text has not been lengthened by including such detail, but at many points recent work has made imperative a revision of important neurologic concepts. For this reason the text has been extensively revised but not materially enlarged.

During recent years, attention has been directed by many investigators to the thalamic nuclei. This work has culminated in the study of the primate thalamus by Papez, Crouch, and Walker. Largely due to the work of Walker, it has been possible to give a much more detailed and accurate account of the connections with the cortex of the various thalamic nuclei and to outline more definitely the parts of the thalamus within which the brachium conjunctivum, medial lemniscus, spinothalamic tract, and secondary trigeminal tracts end.

Valuable assistance in the preparation of this edition has been given by Miss Mary Ranson. I am indebted to Dr. Albert Hetherington, Dr. John Brobeck, and Miss Gertrude Peukert for reading the proof, and to Professor Jelgersma and his publishers, Scheltema and Holkema, for permission to use twelve plates from his "Atlas Anatomicum Cerebri Humani." The figures from Jacobsohn's monograph, "Über die Kerne des menschlichen Hirnstamms," form an important addition for which grateful acknowledgment is made.

S. W. RANSON.

CHICAGO, ILLINOIS.



Digitized by the Internet Archive
in 2017 with funding from
Wellcome Library

<https://archive.org/details/b29813694>

P R E F A C E

IN the pages which follow, the anatomy of the nervous system has been presented from the dynamic rather than the static point of view; that is to say, emphasis has been laid on the developmental and functional significance of structure. The student is led at the very beginning of his neurologic studies to think of the nervous system in its relation to the rest of the living organism. Structural details, which when considered by themselves are dull and tiresome, become interesting when their functional significance is made obvious. This method of presentation makes more easy the correlation of the various neurologic courses in the medical curriculum. For physiologic and clinical neurology a knowledge of conduction pathways and functional localization is essential, and this information can best be acquired in connection with the course in anatomic neurology. In selecting the material to be included in this book the needs of the medical student have been kept constantly in mind, and emphasis has been placed on those phases of the subject which the student is most likely to find of value to him in his subsequent work.

In many laboratories the head of the shark and the brain of the sheep have been used to supplement human material. The book has been so arranged as to facilitate such comparative studies without making it any the less well adapted to courses where only human material is used.

During the past twenty years very considerable additions have been made to the science of neurology, and the most important of these have been included in the text. While a detailed presentation of the evidence concerning new or disputed points would be out of place in a book of this kind, whenever the statements made here differ from those found in other texts the authority has always been cited, the author's name and the date of his contribution being given in parentheses. A full list of these references to the literature has been included in a Bibliography at the end of the volume.

The terminology adopted is that of the B. N. A., which has been used, for the most part, in its English form. But in the case of the fiber tracts the Basle terms are often misleading, and wherever this is the case, other names have been substituted.

An outline for a laboratory course in neuro-anatomy has been included, and this has been so arranged as to be easily adapted by the instructor to his particular needs.

Free use has been made of material gathered and arranged by others in the various handbooks, texts, and atlases that deal with the nervous system. The

classification of the afferent paths and centers adopted here is based on the work of Sherrington. The terms which he introduced and which are now coming into general use have been employed. In the analysis of the cranial nerves the American conception of nerve components, so ably presented by Herrick, has been utilized.

Illustrations have been borrowed from many sources, in each case duly accredited, and our indebtedness for permission to use them is gladly acknowledged. The majority of the figures have been made from drawings prepared for this purpose by Miss M. E. Bakehouse. The large number of illustrations and the excellent manner in which they have been reproduced are to be credited to the generous policy of the publishers, W. B. Saunders Co. My thanks are due to Dr. Olaf Larsell for reading the manuscript and for many valuable suggestions, and to Mr. Michael Mason for assistance in reading the proof.

S. W. RANSON.

CONTENTS

CHAPTER I	
	PAGE
ORIGIN AND FUNCTION OF THE NERVOUS SYSTEM.....	17
The Diffuse Nervous System of Cœlenterates.....	18
The Central Nervous System.....	19
CHAPTER II	
THE NEURAL TUBE AND ITS DERIVATIVES.....	24
The Brain of the Dogfish.....	27
Development of the Neural Tube in the Human Embryo.....	30
CHAPTER III	
HISTOGENESIS OF THE NERVOUS SYSTEM.....	36
Development of the Neuron.....	38
Development of the Spinal Nerves.....	40
Differentiation of the Spinal Cord.....	42
CHAPTER IV	
NEURONS AND NEUROGLIA.....	43
Form and Structure of Neurons.....	43
Interrelations of Neurons.....	47
Nerve-fibers.....	50
The Neuron As a Trophic Unit.....	51
The Neuron Concept.....	52
Neuroglia.....	56
CHAPTER V	
THE SPINAL NERVES.....	60
Metamerism.....	62
Functional Classification of Nerve-fibers.....	64
The Spinal Ganglia.....	66
Somatic Sensory Fibers and Nerve Endings.....	69
CHAPTER VI	
THE SPINAL CORD.....	76
External Form and Topography.....	76
The Spinal Cord in Section.....	81
Blood Supply of the Spinal Cord.....	87
Microscopic Anatomy.....	88
The Spinal Reflex Mechanism.....	91
CHAPTER VII	
FIBER TRACTS OF THE SPINAL CORD.....	96
Intermedullary Course of the Dorsal Root Fibers.....	96
Afferent Paths in the Spinal Cord.....	99
Ascending and Descending Degeneration in the Spinal Cord.....	106
Long Descending Tracts of the Spinal Cord.....	109

CHAPTER VIII

	PAGE
GENERAL TOPOGRAPHY OF THE BRAIN.....	113
Anatomy of the Medulla Oblongata.....	117
Anatomy of the Pons.....	122
The Fourth Ventricle.....	124
The Mesencephalon.....	127

CHAPTER IX

THE STRUCTURE OF THE MEDULLA OBLONGATA.....	130
The Rearrangement within the Medulla Oblongata of the Structures Continued Upward from the Spinal Cord.....	131
Decussation of the Pyramids.....	134
Nucleus Gracilis, Nucleus Cuneatus, and Medial Lemniscus.....	134
Olivary Nuclei.....	138
Restiform Body.....	139
Formatio Reticularis.....	141

CHAPTER X

INTERNAL STRUCTURE OF THE PONS.....	144
Basilar Part of the Pons.....	144
Dorsal Part of the Pons.....	146

CHAPTER XI

INTERNAL STRUCTURE OF THE MESENCEPHALON.....	154
Tegmentum.....	154
Basis Pedunculi.....	160
Corpora Quadrigemina.....	160

CHAPTER XII

THE CRANIAL NERVES AND THEIR NUCLEI.....	163
Somatic Efferent Column of Nuclei.....	165
Special Visceral Efferent Column of Nuclei.....	169
General Visceral Efferent Column of Nuclei.....	172
Visceral Afferent Column.....	175
General Somatic Afferent Nuclei.....	177
Special Somatic Afferent Nuclei.....	180
Summary of the Origin and Composition of the Cranial Nerves.....	185

CHAPTER XIII

THE CEREBELLUM.....	189
Development.....	189
Anatomy.....	190
Structure.....	195
Nuclei of the Cerebellum.....	196
Cerebellar Peduncles.....	196
Afferent and Efferent Cerebellar Tracts.....	198
Histology of the Cerebellar Cortex.....	200
Function of the Cerebellum.....	203

CHAPTER XIV

	PAGE
THE DIENCEPHALON AND OPTIC NERVE.....	206
Third Ventricle.....	207
Thalamus.....	208
Metathalamus and Ventral Thalamus (Subthalamus).....	215
Epithalamus.....	216
Hypothalamus.....	217
Visual Apparatus.....	218

CHAPTER XV

EXTERNAL CONFIGURATION OF THE CEREBRAL HEMISPHERES.....	223
Development of the Cerebral Hemispheres.....	223
The Dorsolateral Surface.....	226
The Median and Basal Surfaces.....	231

CHAPTER XVI

INTERNAL CONFIGURATION OF THE CEREBRAL HEMISPHERES.....	236
Corpus Callosum.....	236
Lateral Ventricle.....	238
Basal Ganglia of the Telencephalon.....	245
Internal Capsule.....	250
Connections of the Corpus Striatum and Thalamus.....	254

CHAPTER XVII

THE RHINENCEPHALON.....	257
Parts Seen on the Basal Surface of the Brain.....	257
Hippocampus:.....	260
Fornix.....	262
Anterior Commissure.....	264
Structure and Connections of the Several Parts of the Rhinencephalon.....	265
Olfactory Pathways.....	270

CHAPTER XVIII

THE CORTEX AND MEDULLARY CENTER OF THE CEREBRAL HEMISPHERE.....	273
Structure of the Cerebral Cortex.....	273
Cortical Areas.....	277
Localization of Cortical Functions.....	280
The Medullary Center of the Cerebral Hemisphere.....	288

CHAPTER XIX

THE GREAT AFFERENT SYSTEMS.....	293
Exteroceptive Pathways to the Cerebral Cortex.....	293
Spinal Path for Touch and Pressure.....	294
Spinal Path for Pain and Temperature Sensations.....	296
Secondary Trigeminal Paths.....	298
Neural Mechanism for Hearing.....	299
Neural Mechanism for Sight.....	300
Proprioceptive Pathways.....	301
Spinal Proprioceptive Paths.....	301
Cerebellar Connections of Vestibular Nerve.....	304

CHAPTER XX

	PAGE
EFFERENT PATHS AND REFLEX ARCS.....	306
The Great Motor Path.....	307
The Cortico-ponto-cerebellar Path.....	314
The Cerebello-rubro-spinal Path.....	315
Important Reflex Arcs.....	316

CHAPTER XXI

THE SYMPATHETIC NERVOUS SYSTEM.....	322
Fundamental Facts concerning Visceral Innervation.....	323
Structure of the Sympathetic Ganglia.....	327
Composition of Sympathetic Nerves and Plexuses.....	331
Architecture of the Sympathetic Nervous System.....	332
The Sympathetic Plexuses.....	334
Important Conduction Paths Belonging to the Autonomic Nervous System.....	337
SECTIONS OF THE BRAIN.....	342
Transverse Sections of the Brain Stem.....	342
Oblique Sections through the Region of Transition between Midbrain and Thalamus...	384
Horizontal Sections through the Internal Capsule.....	394
Nuclei of the Brain Stem.....	400
Frontal Sections through the Cerebrum.....	419
A LABORATORY OUTLINE OF NEURO-ANATOMY.....	437
Clinical Illustrations.....	462
BIBLIOGRAPHY.....	477
INDEX.....	489

THE ANATOMY OF THE NERVOUS SYSTEM FROM THE STANDPOINT OF DEVELOP- MENT AND FUNCTION

CHAPTER I

THE ORIGIN AND FUNCTION OF THE NERVOUS SYSTEM

IRRITABILITY and conductivity, which are two of the fundamental properties of protoplasm, reach their maximum development in the highly differentiated tissue of the nervous system. Indeed, it is in response to the need for increased sensitivity to stimuli and for better transmission of the impulses aroused by them that the nervous system has developed and been perfected in the long process of evolution which has culminated in man.

When an ameba is touched with a pointed glass rod it moves away from the source of stimulation. Changes are initiated in the superficial protoplasm which are transmitted through the unicellular organism, resulting in a flowing out of pseudopodia on the opposite side. Through a continuation of this streaming motion the entire organism moves forward. Thus the relatively undifferentiated living substance of which it is composed receives the stimulus, transmits the resulting disturbance, and carries out the appropriate response.

When in the place of unicellular organisms we study simple metazoa, the sea-anemones for example, we find that considerable differentiation has occurred among the component cells. A cuticle has formed, designed to protect the subjacent parts from the action of the surrounding objects, while other cells have differentiated in the direction of contractile elements or muscle cells. Because the general body surface has been adapted to cope with the environment it becomes necessary to have certain cells at the surface which are sensitive to environmental changes. These sensory elements are able to transmit the waves of activation developed in them directly to the subjacent muscle cells. But in higher animals, because of the large size of the body and the complicated reactions required, long lines of communication have been established between peripheral sense organs and muscle-fibers in widely separated parts of the body.

The sensory elements and the lines of communication constitute the nervous system and, together with the musculature, the neuromuscular mechanism. It is well to keep in mind the fact that the nervous system was developed for the

purpose of enabling the musculature to react to changes in the environment of the organism. But in all higher animals the nervous system responds not only to stimuli from without but also to stimuli from within the body, and helps to bring about an internal adjustment of part with part. Here again it acts as a sensitive mechanism for receiving stimuli and conducting them to the appropriate organs of response. These organs through which the nervous system produces its effects are known as effectors. While muscles and glands are by far the most important effectors, we must also include certain pigmented cells (or chromatophores) and electric and phosphorescent organs under this heading. Except for the reactions produced through such effectors the nervous system would be meaningless.

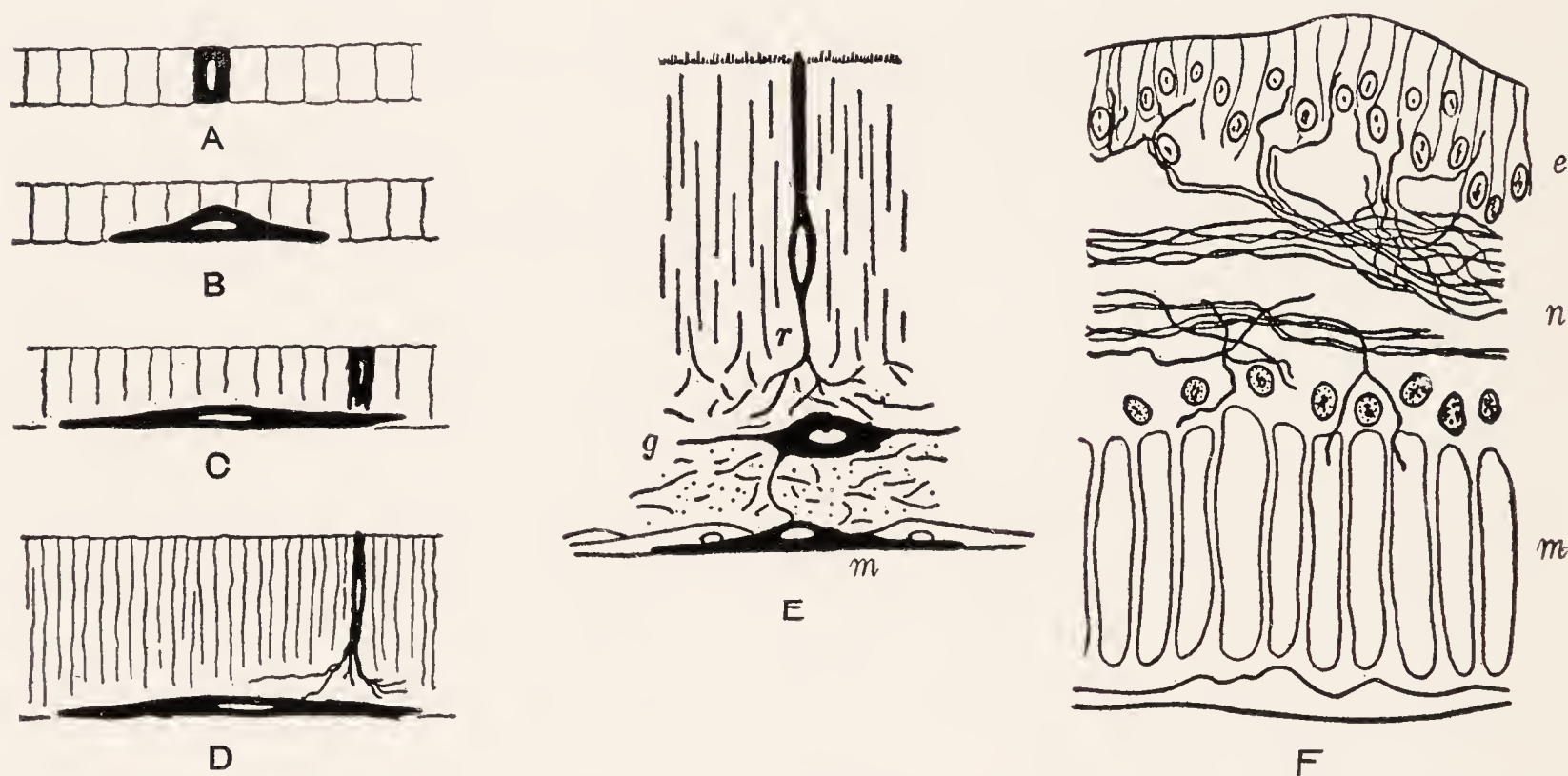

Fig. 1.—Stages in the differentiation of the neuromuscular mechanism: *A* to *C*, Hypothetic early stages: *A*, epithelial stage; *B*, muscle-cell at the stage of the sponge; *C*, partially differentiated nerve-cell in proximity to fully differentiated muscle-cell; *D*, nerve- and muscle-cell of coelenterate stage; *E*, a type of receptor-effector system found in many parts of sea-anemones, including not only receptors, *r*, with their nerve-nets, and muscle-cells, *m*, but also ganglion cells, *g*, in the nerve-net; *F*, section at right angles to the sphincter of the bell of a jellyfish (*Rhizostoma*): *e*, epithelium of the subumbrellar surface; *n*, nervous layer; *m*, muscle layer. (Parker.)

We can best understand the significance of the nervous system if we trace its early history. This, as it has been interpreted by Parker (1919), makes an interesting story. According to this author contractile tissue develops before any trace of the nervous system appears. In sponges, which are devoid of nervous elements, the oscula open and close in response to appropriate stimuli. These movements are brought about by a contractile tissue not unlike smooth muscle. The active element or *effector* is thus the first to make its appearance, and at this stage is brought into action by direct stimulation. Next in the order of development is the sensory cell, derived from the epithelium in the neighborhood of an effector, and specially differentiated to receive stimuli and transmit them to the underlying muscle (Fig. 1, *D*). This stage of development

is reached by such cœlenterates as the sea-anemones. The advantage which these forms derive from the specialized sensory cells or *receptors* is seen in the character of their responses, which are more rapid than those of sponges. Such a sensory cell may be compared to a percussion cap through which a charge of powder is ignited.

But cœlenterates usually present a more complex arrangement of receptor and effector elements than that indicated in Fig. 1, *D*. Fine branches from the sensory cells anastomose with each other and form a nervous net within which are scattered nerve-cells. Such a nerve net is seen in many parts of sea-anemones (Fig. 1, *E*) and is well developed in the jellyfish (Fig. 1, *F*). It seems capable of conveying nerve impulses, coming from the sensory cells, in all directions through the bell-shaped body of the jellyfish and to muscle-fibers far distant from the receptors involved. The conduction of nerve impulses from receptors to effectors seems to occur diffusely through the net—not in stated directions

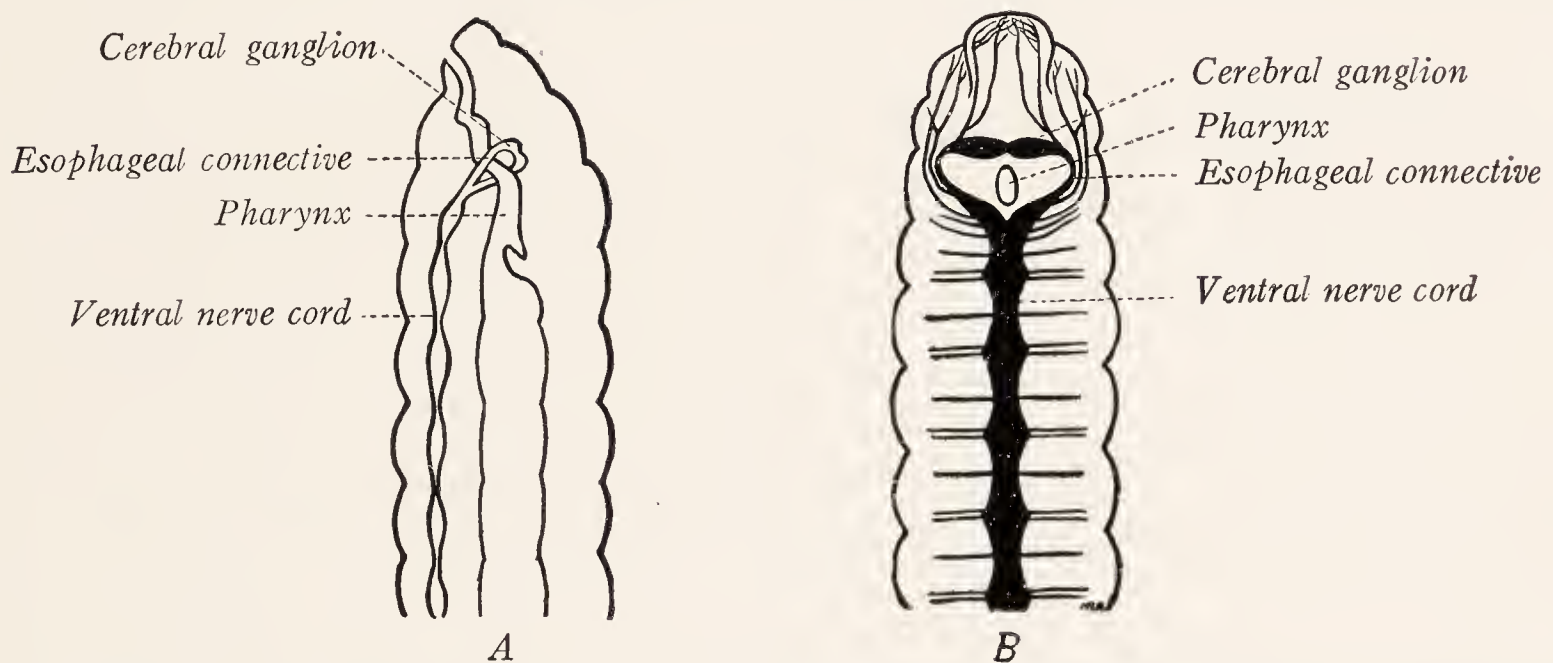

Fig. 2.—Anterior portion of the nervous system of the earthworm: *A*, Lateral view; *B*, dorsal view.

nor along fixed paths. In this respect the *diffuse nervous system* of the cœlenterates is in contrast with the more *centralized system* in the worms.

The sensory cells are not so directly connected with muscle-fibers in the worms as in the sea-anemones, for between receptor and effector there is here interposed a *central nervous system*. This system, as it appears in the earthworm, is illustrated in Fig. 2. It consists of a pair of cerebral ganglia dorsal to the buccal cavity and a row of ventrally placed ganglia bound together by a ventral nerve cord. The most anterior of the ventral series of ganglia is connected to the dorsal ones by nerve strands on either side of the esophagus. The ganglia of the ventral cord are placed so that one occurs in each body segment, and from each, three pairs of nerves run to the skin and muscles of that segment. The arrangement of the constituent elements can best be studied in transverse sections (Fig. 3). The sensory cells are located in the skin, and from each of them a fiber runs along one of the nerves into the ganglion, within which it branches, helping to form a network known as the neuropil. Within each

ganglion are found large nerve-cells from which fibers run through the nerves to the segmental musculature. Here we have the necessary parts for the simplest reflex arc. Stimulation of the sensory cell causes nerve impulses to travel through its fiber to the neuropil, thence to a motor cell, and finally along a process of the latter to the muscle. In other words, we have a receptor, conductor, center, another conductor, and finally an effector; and all this is for the purpose of bringing the muscle-fiber under the influence of such environmental changes as are able to stimulate the sensitive receptor.

In addition to the primary sensory and motor elements just enumerated the ganglia contain nerve-cells the fibers of which run from one ganglion to another and serve to associate these in co-ordinated activity. These internuncial elements serve to establish functional connections among the different parts of the ganglionated nerve cord that constitutes the central nervous apparatus; and they lie entirely within this central organ. The slow waves of contraction

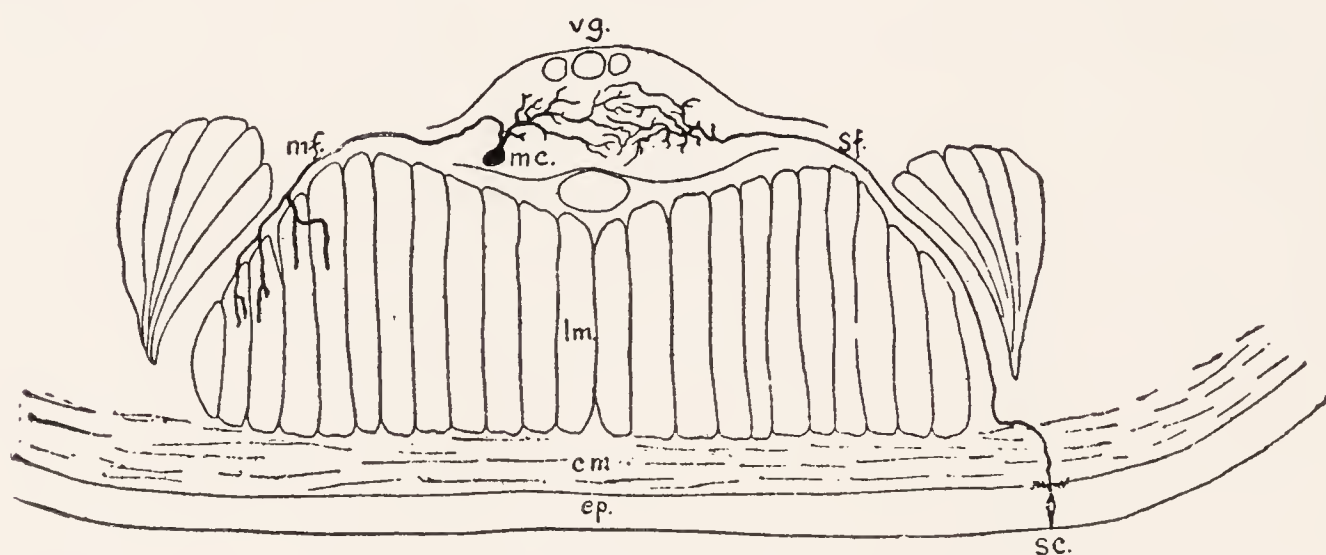

Fig. 3.—Transverse section of the ventral chain and surrounding structures of an earthworm: *cm*, Circular muscles; *ep*, epidermis; *lm*, longitudinal muscles; *mc*, motor cell-body; *mf*, motor nerve-fiber; *sc*, sensory cell-body; *sf*, sensory nerve-fiber; *vg*, ventral ganglion. (Parker.)

that pass from head to tail as the worm creeps forward may be advanced from segment to segment by such internuncial or association elements.

The nervous system of the earthworm differs from that of the coelenterate in many ways, but the fundamental difference is one of centralization. In the former the greater part of it has separated from the skin and become concentrated in a series of interconnected ganglia which serve as a *central nervous system*. These ganglia receive nerve-fibers, coming from the sense organs, and give off others, going to the muscles; and the fibers are brought together and grouped into nerves for convenience of passage. The neuropil within a ganglion offers a variety of pathways to each incoming impulse which may accordingly find its way out along one or more of several motor fibers. The spreading of nerve impulses through the chain of ganglia is facilitated by the presence of the association fibers already mentioned. Nevertheless, conduction is not diffuse as in the nerve net of the medusa, but occurs along definite and more or less restricted lines. In the ganglionated cord of the earthworm, as here described,

we find many of the features characteristic of the central nervous system of higher forms.

The vertebrate nervous system has much in common with that of the earthworm. The central nervous system of the annelid is split off from the ectoderm by a process of delamination, as will be seen by comparing the ventral nervous cord of the marine worm, *Sigalion*, with that of the earthworm (Figs. 3, 4). Through a comparable process of infolding of the ectoderm to form a neural tube there is developed the central nervous system of the vertebrate (Fig. 6). The dorsal position of the neural tube in vertebrates as compared with the ventral position of the solid nerve cord of the annelid offers some difficulty and has led to ingenious theories in explanation of their phylogenetic relationship, theories which we need not consider here (Gaskell, 1908). In primitive chor-

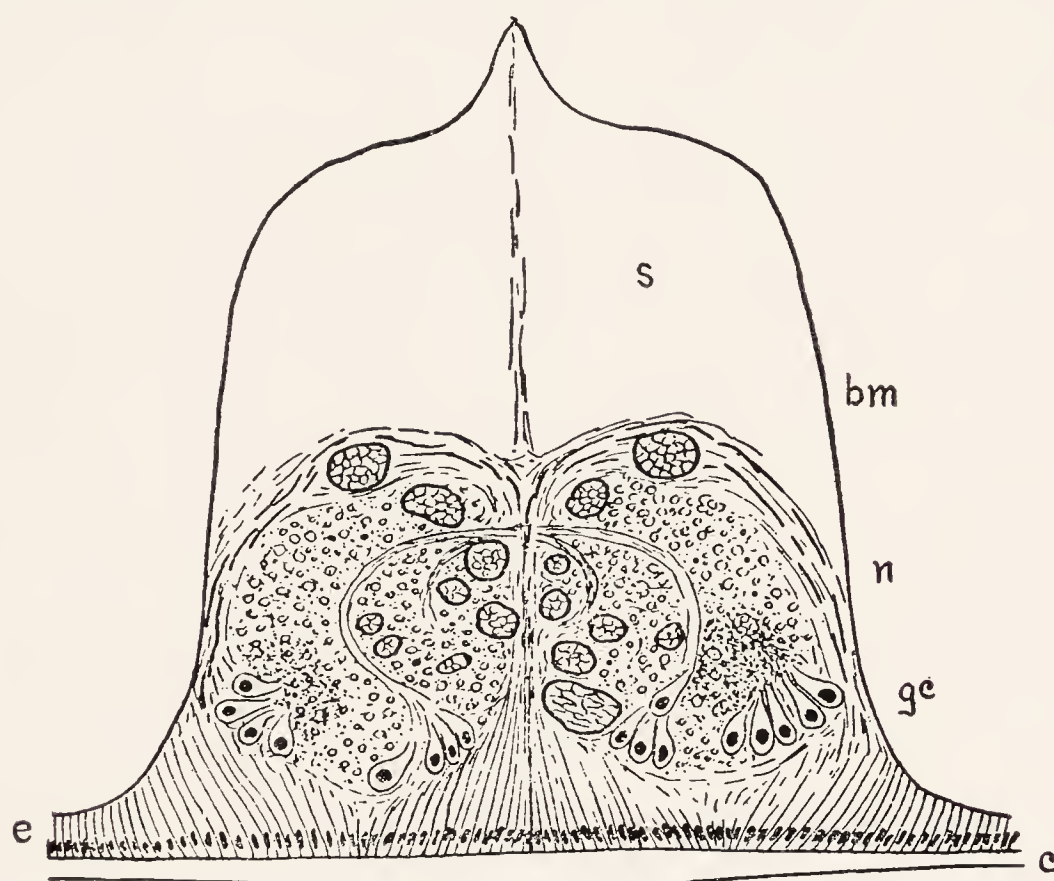

Fig. 4.—Transverse section of the ventral nervous cord of *Sigalion*: *bm*, Basement membrane; *c*, cuticula; *e*, epidermis; *gc*, ganglion cells; *n*, nerve-fibers and neuropil; *s*, space occupied by vacuolated supporting tissue. (Parker, Hatschek.)

dates, such as the amphioxus, we already have a simple, dorsally placed, neural tube associated with segmental nerves. In true vertebrates the anterior end of the neural tube becomes irregularly enlarged to form the brain, while the posterior end remains less highly but more uniformly developed and forms the spinal cord.

The primary motor nerve-cells of vertebrates resemble very closely those of invertebrates in being located within the central nervous system and in sending motor nerve-fibers to the muscles (Fig. 32). The primary sensory cells lie outside the central system, as in invertebrates. Those for smell are located in the olfactory epithelium. But all others have migrated centrally along the sensory fibers, and now send one process toward the periphery and another into the central system. The relative positions of these cells in the annelid, mollusc,

and vertebrate are illustrated in Fig. 5. In the latter the sensory cells are aggregated into masses known as the cerebrospinal ganglia, which are associated with peripheral nerves and are usually placed near the point of origin of these nerves from the brain or spinal cord. A comparison of Figs. 3 and 32 will show a striking similarity between the simple reflex arc in the earthworm and in man. If space permitted we might trace the development of the central nervous system in some detail, but perhaps enough has been given to suggest that the nervous system of man represents the culmination of a long process of evolution which began with a simple sensory mechanism like that of the sea-anemones.

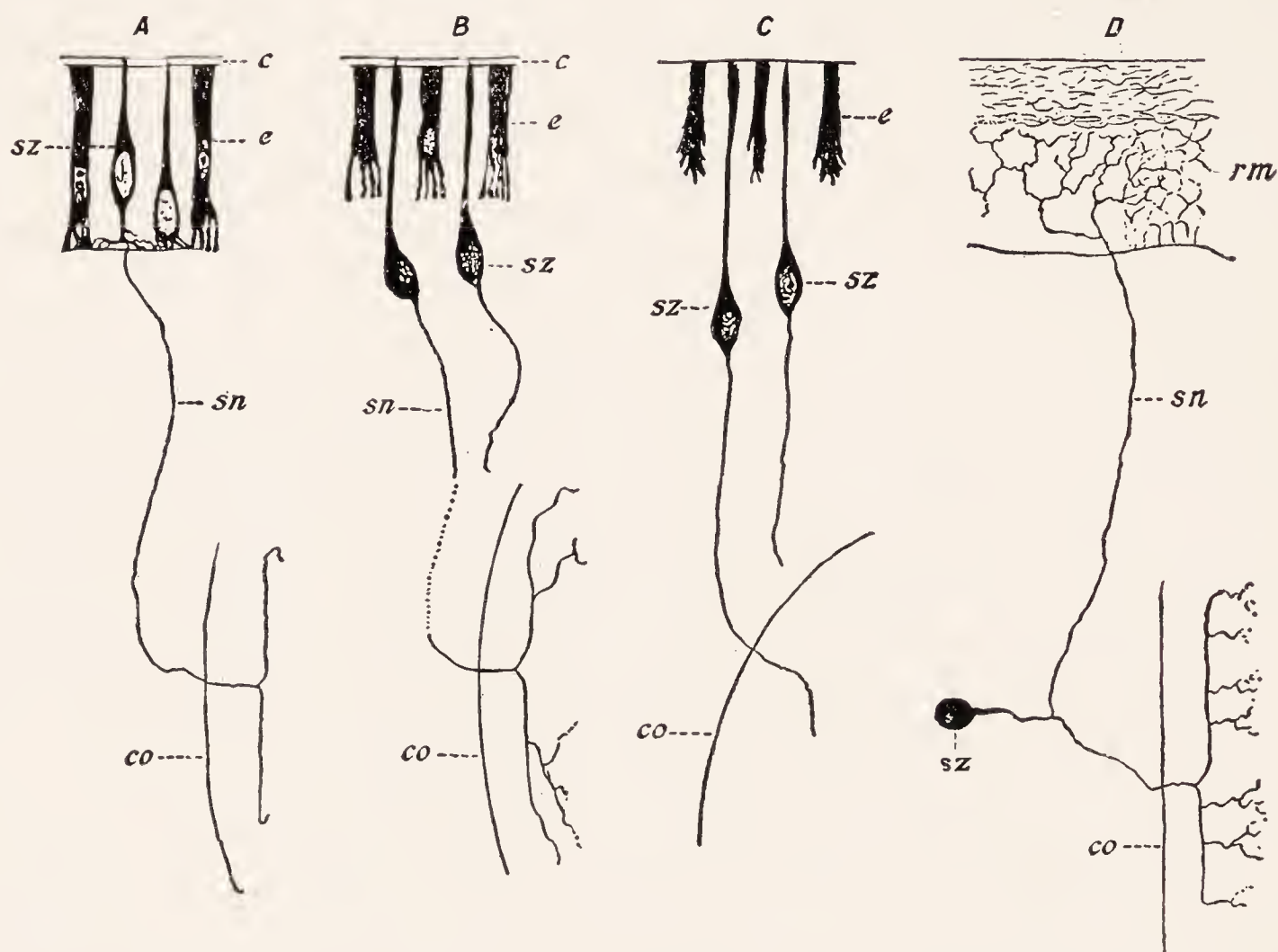

Fig. 5.—Peripheral sensory neurons of various animals: *A*, Oligochaetic worms (*Lumbricus*); *B*, polychaetic worms (*Nereis*); *C*, molluscs (*Limax*); *D*, vertebrates. The figure illustrates the gradual change in the position of the sensory cells in the phylogenetic series: *e*, Epithelial cells of sensory surface; *c*, cuticula; *sz*, cell-body of peripheral sensory neuron; *rm*, rete Malpighii of epidermis; *sn*, axon; *co*, central nervous system. (Barker, Retzius.)

We shall be concerned with a study of the vertebrate nervous system, almost exclusively with that of the mammal, and more particularly with that of man. In man we are so accustomed to think of the nervous system as the organ and agent of the mind that its true physiologic position is often forgotten. In this introductory chapter we have attempted to show that the primary function of the nervous system is to receive stimuli, arising from changes in the environment or within the organism, and to transmit these to effectors which bring about the adjustments necessary for life. Biologically speaking, the nervous system is not to be regarded as an intelligence bureau, which gathers information for a sovereign mind, enthroned within the brain, nor yet as a chief executive

officer to carry out that sovereign's decrees. Sensory impulses from many sources reach the brain, where they pass back and forth through a multitude of association paths, augmenting or inhibiting each other before they finally break through into motor paths. Previous experience of the individual, having left its trace in the organization of the central nervous system, alters the character of present reactions. It is in connection with the neural activity involved in these complex associational processes that consciousness makes its appearance.

CHAPTER II

THE NEURAL TUBE AND ITS DERIVATIVES

Infolding of the Neural Tube.—The vertebrate nervous system develops from a thickened plate of ectoderm along the middorsal line of the embryo. By the infolding of this *neural plate* there is formed the neural groove, which becomes transformed into the *neural tube* (Fig. 6). The neural tube detaches itself from the superficial ectoderm and gives rise through a thickening of its walls to the brain and spinal cord. The latter is formed by a process of uniform thickening in the walls of the caudal portion of the tube, while the former results

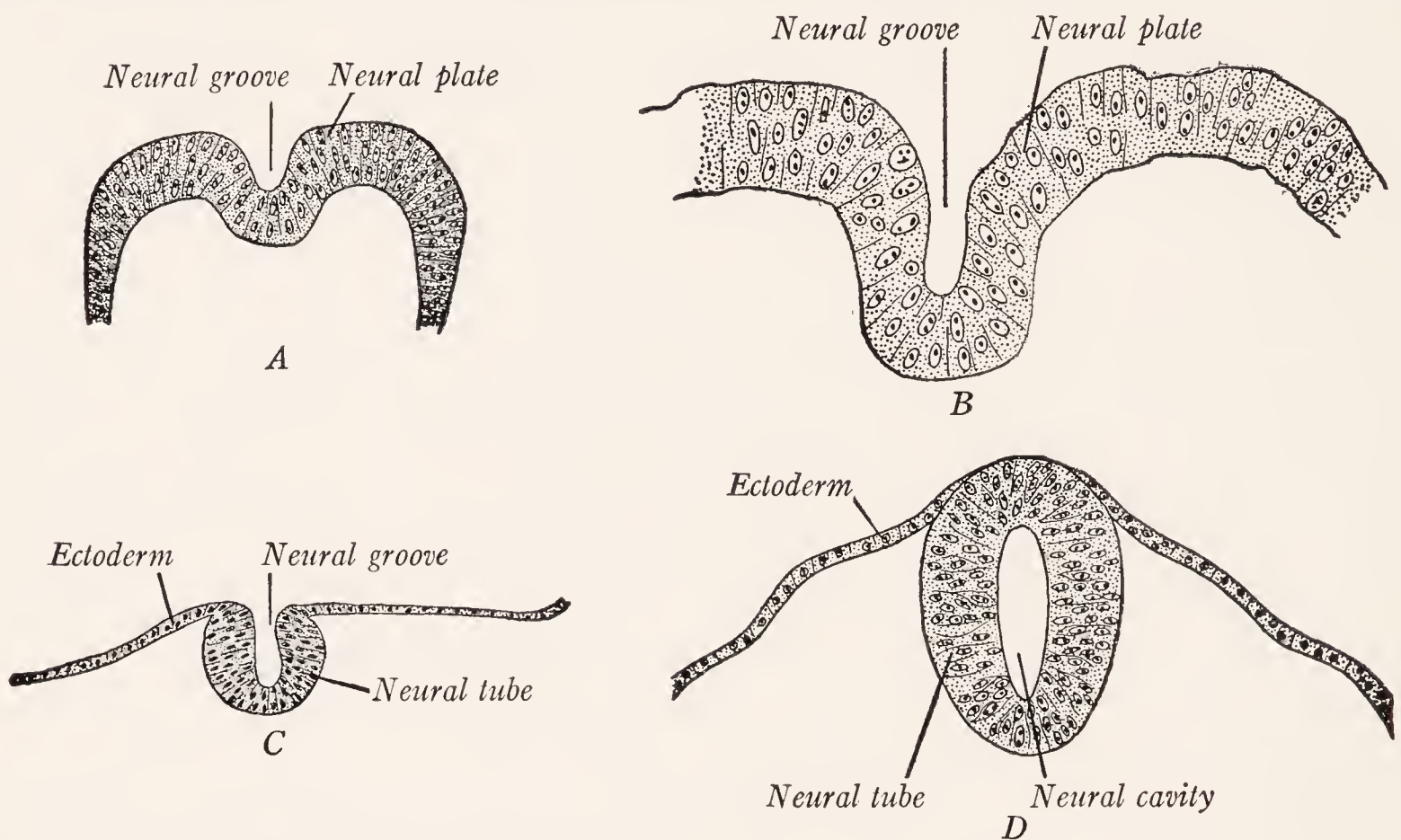

Fig. 6.—Development of the neural tube in human embryos (Prentiss-Arey): *A*, An early embryo (Keibel); *B*, at 2 mm. (Graf Spee); *C*, at 2 mm. (Mall); *D*, at 2.7 mm. (Kollmann.)

from the more rapid but uneven growth of the rostral portion (Fig. 7). The transformation of groove into tube begins near the middle of the embryonic body and from this point closure proceeds in both directions. The last points to close are situated at either end and are known as the neuropores. As a result of its rapid and uneven growth the rostral end of the neural groove shows three enlargements, which as closure progresses become transformed into sacs, the three primary brain vesicles.

Brain Vesicles.—At an early stage in the development of any vertebrate embryo the enlarged rostral portion of the neural tube consists of three bulb-like swellings or vesicles, which together represent the brain, and are named from before backward, the *prosencephalon* or forebrain, *mesencephalon* or midbrain

and *rhombencephalon* or hindbrain (Fig. 8). The more rostral vesicle becomes subdivided by a constriction into the *telencephalon* and *diencephalon* (Fig. 8, B, C). The rhombencephalon is less sharply subdivided into a rostral part, which includes the cerebellum, and is known as the *metencephalon*, and a more caudal portion, the *myelencephalon*. The optic nerves and retinae develop as paired evaginations from the prosencephalon at the boundary between the telencephalon and diencephalon (Fig. 14).

The Cerebral Hemispheres.—The *telencephalon* includes a thickened portion of the ventrolateral wall loosely designated as the corpus striatum or, since there

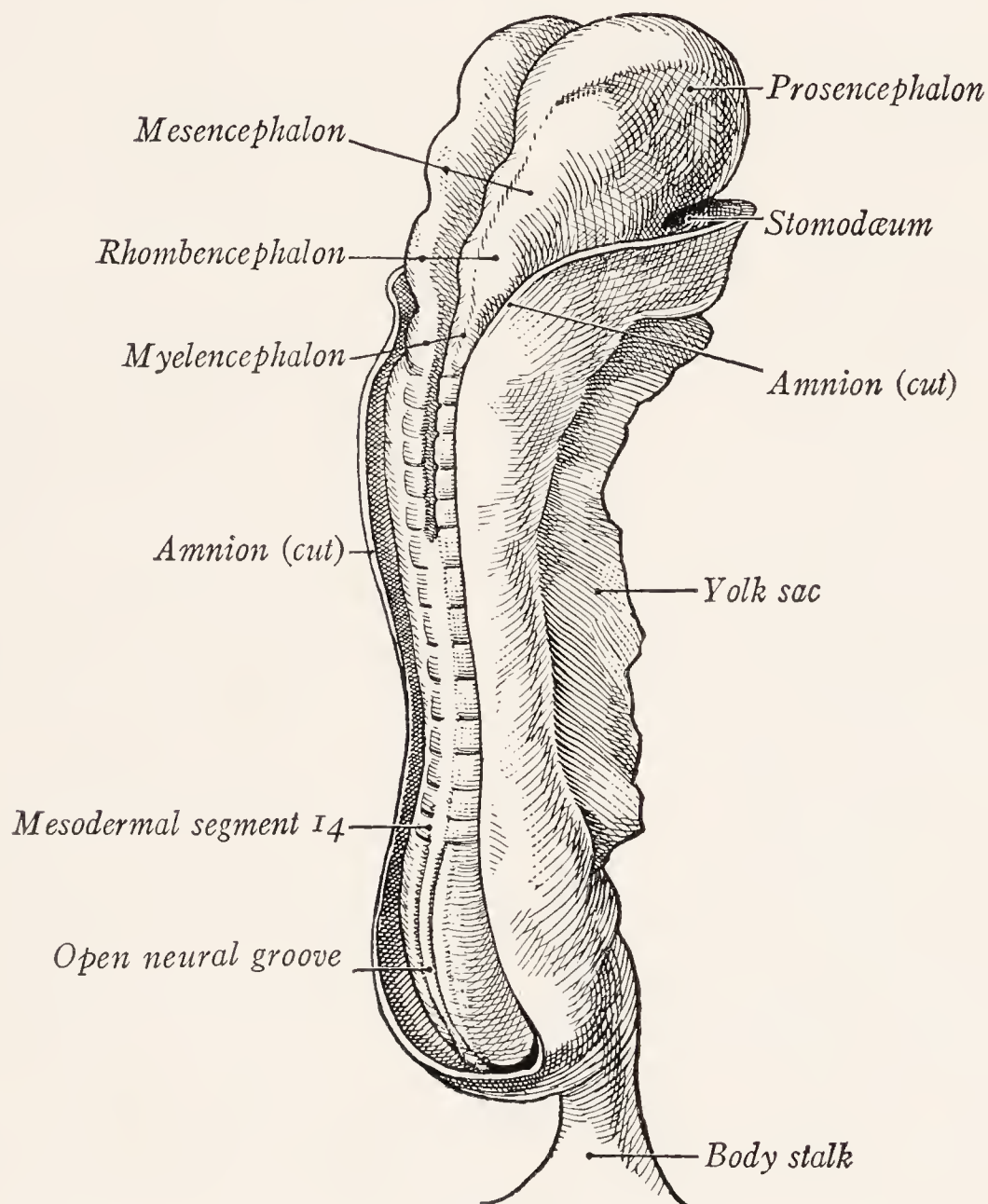

Fig. 7.—Human embryo of 2.4 mm. showing the neural tube partially closed. (Kollmann.)

is one of these on either side, the corpora striata (Fig. 8, D). Another part of the wall is relatively thin and is known as the pallium, while the part directly associated with the olfactory nerve belongs to the rhinencephalon. The most important factor in the evolution of the vertebrate brain is the progressive evagination of the lateral walls of the telencephalon to form paired masses, the *cerebral hemispheres*. In primitive forms like the sturgeon, one of the ganoids, only a part of the rhinencephalon has been evaginated, and in them the hemisphere consists only of an olfactory bulb. This stage of development is roughly indicated in Fig. 8, C, D. In the selachians, as illustrated in Figs. 9, 10, 11, and

12, the evagination has progressed further than in the sturgeon. Still further progress in this direction has been made by the amphibians, the cerebral hemispheres of which have reached about the stage of development indicated in Fig. 8, *E, F, G*. Here the entire lateral wall, including the pallium and corpus striatum, has been evaginated in the formation of the cerebral hemisphere.

The Brain Ventricles.—The portions of the originally simple cavity of the forebrain which are contained within the evaginated cerebral hemispheres are known as the *lateral ventricles* (Fig. 8, *G*). These paired ventricles communicate with the median prosencephalic cavity by openings known as the *interventricular*

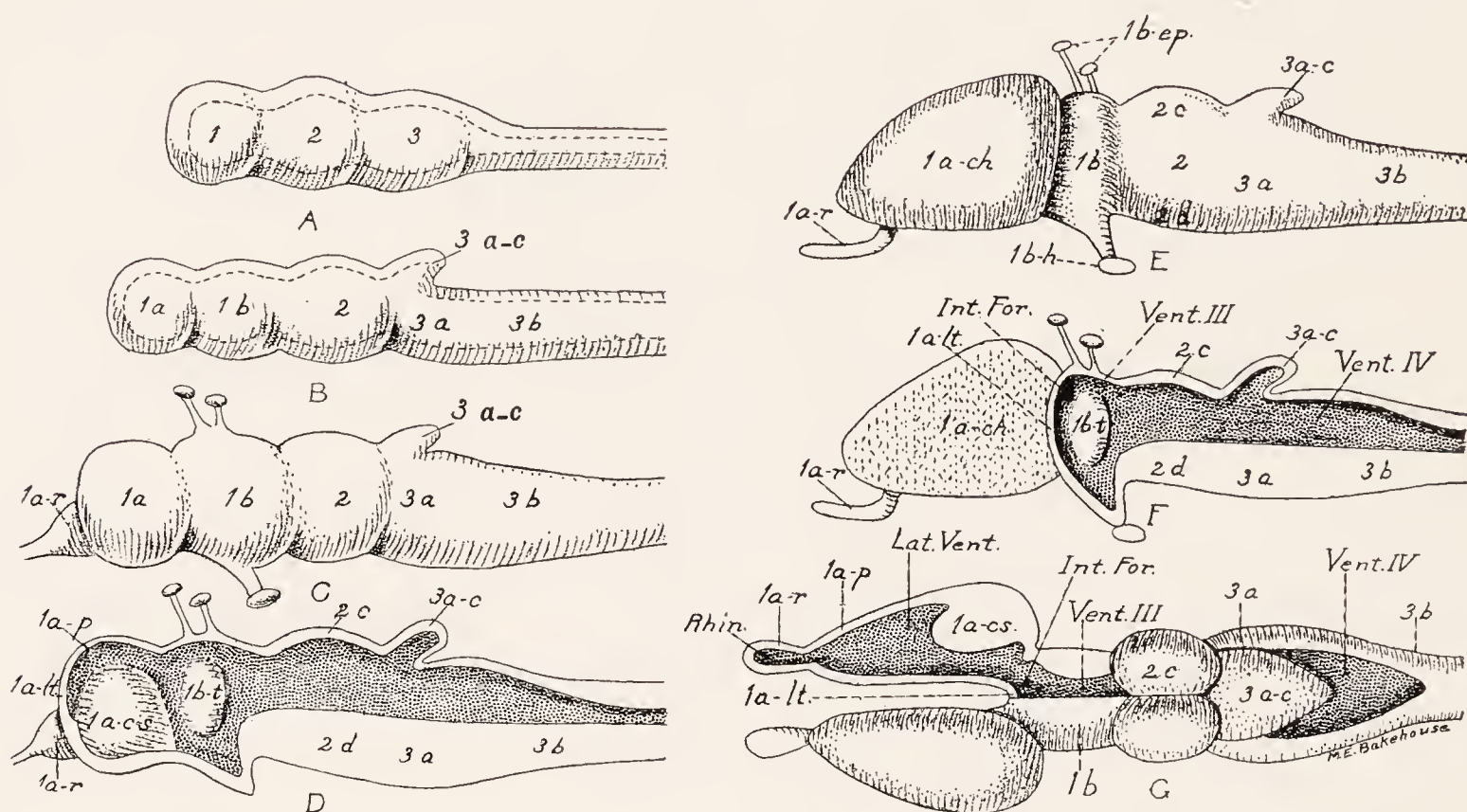

Fig. 8.—Diagrams illustrating the development of the vertebrate brain: *A*, First stage, side view, the cavity indicated by dotted line; *B*, second stage; *C*, third stage, side view of a brain without cerebral hemispheres; *D*, the same in sagittal section; *E*, fourth stage, side view of a brain with cerebral hemispheres; *F*, the same in sagittal section; *G*, dorsal view of the same with the cavities exposed on the right side. *Rhin.*, rhinocœle; *Lat. Vent.*, lateral ventricle; *Int. For.*, interventricular foramen; *Vent. III*, third ventricle; *Vent. IV*, fourth ventricle. *1*, Prosencephalon; *1a*, Telencephalon; *1a-r*, Rhinencephalon; *1a-p*, Pallium; *1a-lt*, Lamina terminalis; *1a-ch*, Cerebral hemisphere; *1a-cs*, Corpus striatum; *1b*, Diencephalon; *1b-ep*, Epithalamus; *1b-h*, Hypophysis; *1b-t*, Thalamus. *2*, Mesencephalon; *2c*, Optic lobes; *2d*, Crura cerebri. *3*, Rhombencephalon; *3a*, Metencephalon; *3a-c*, Cerebellum; *3b*, Myelencephalon.

foramina. This median cavity, called the *third ventricle*, represents for the most part the cavity of the diencephalon, but its rostral part, bounded by the lamina terminalis, belongs to the telencephalon. This lamina also belongs to the telencephalon and represents in a certain sense the rostral end of the brain. Its position should be carefully noted in each of the diagrams. The cavity of the hindbrain is known as the *fourth ventricle* and that of the midbrain as the *cerebral aqueduct*. The latter connects the third and fourth ventricles. It will help us to understand the morphology of the vertebrate brain if we now consider the shape and arrangement of the various parts of a simple brain like that of the dogfish.

THE BRAIN OF THE DOGFISH—*SQUALUS ACANTHIAS*

The telencephalon of the selachian brain is evaginated to form a pair of laterally placed masses, the cerebral hemispheres, and in this respect is at a stage of development not far removed from that represented in diagrams *E*, *F*, and *G* of Fig. 8. The long axis of the brain is almost straight; and this freedom from ventrodorsal curvatures makes it especially easy to recognize the various fundamental divisions already enumerated and to understand their relationship.

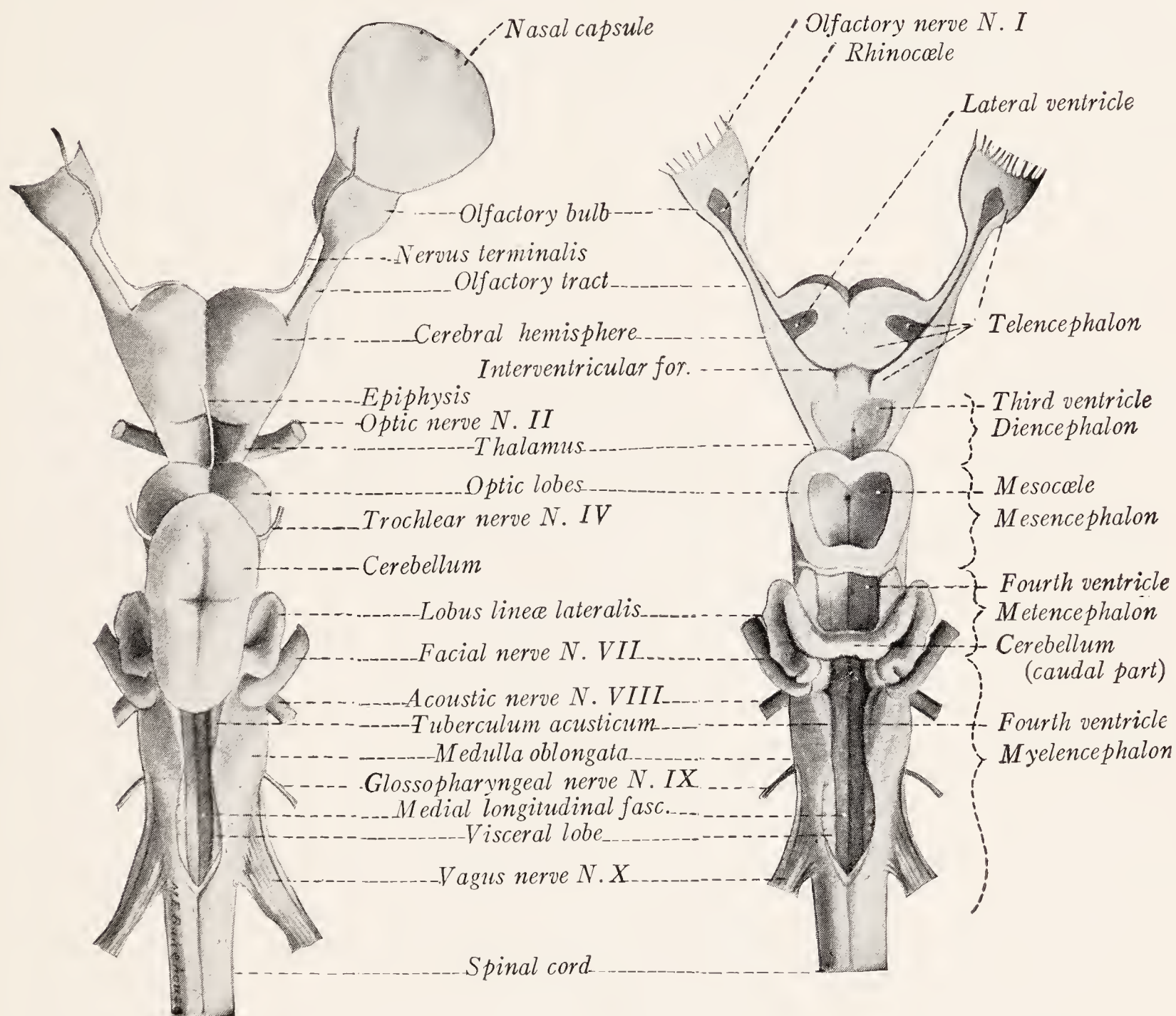

Fig. 9.—The brain of the dogfish, *Squalus acanthias*, dorsal view.

Fig. 10.—The brain of the dogfish, *Squalus acanthias*, with the ventricles opened, dorsal view.

The **medulla oblongata**, which together with the cerebellum forms the rhombencephalon, is continuous at the caudal extremity with the cylindric spinal cord, and within it the central canal of the spinal cord opens out into the fourth ventricle (Fig. 9). The medulla, which has somewhat the shape of a truncated cone, is considerably larger than the cord, but decreases in size as it is traced backward toward their point of junction. In the mammal a conspicuous transverse bundle of fibers, associated with the cerebellum, is found on the

ventral and lateral aspects of the metencephalic portion of the medulla which for this reason is separately designated as the pons. But in the fish it is customary to consider the medulla oblongata as extending from the spinal cord to the mesencephalon. It forms the ventral and lateral walls of the fourth ventricle; and when the roof of this cavity has been removed these walls are seen to surround a long and rather broad depression—the fossa rhomboidea or floor of the fourth ventricle—which tapers caudally like the point of a pen (Fig. 10).

The **cerebellum** forms an elongated mass the rostral end of which overhangs the optic lobes, while the caudal extremity projects over the medulla oblongata (Fig. 9). Its dorsal surface is grooved by a pair of sulci arranged in the form of a cross. It contains a cavity, a part of the original rhombencephalic vesicle, which communicates with the fourth ventricle proper through a rather wide opening (Fig. 12). Behind the cerebellum the fourth ventricle possesses a thin

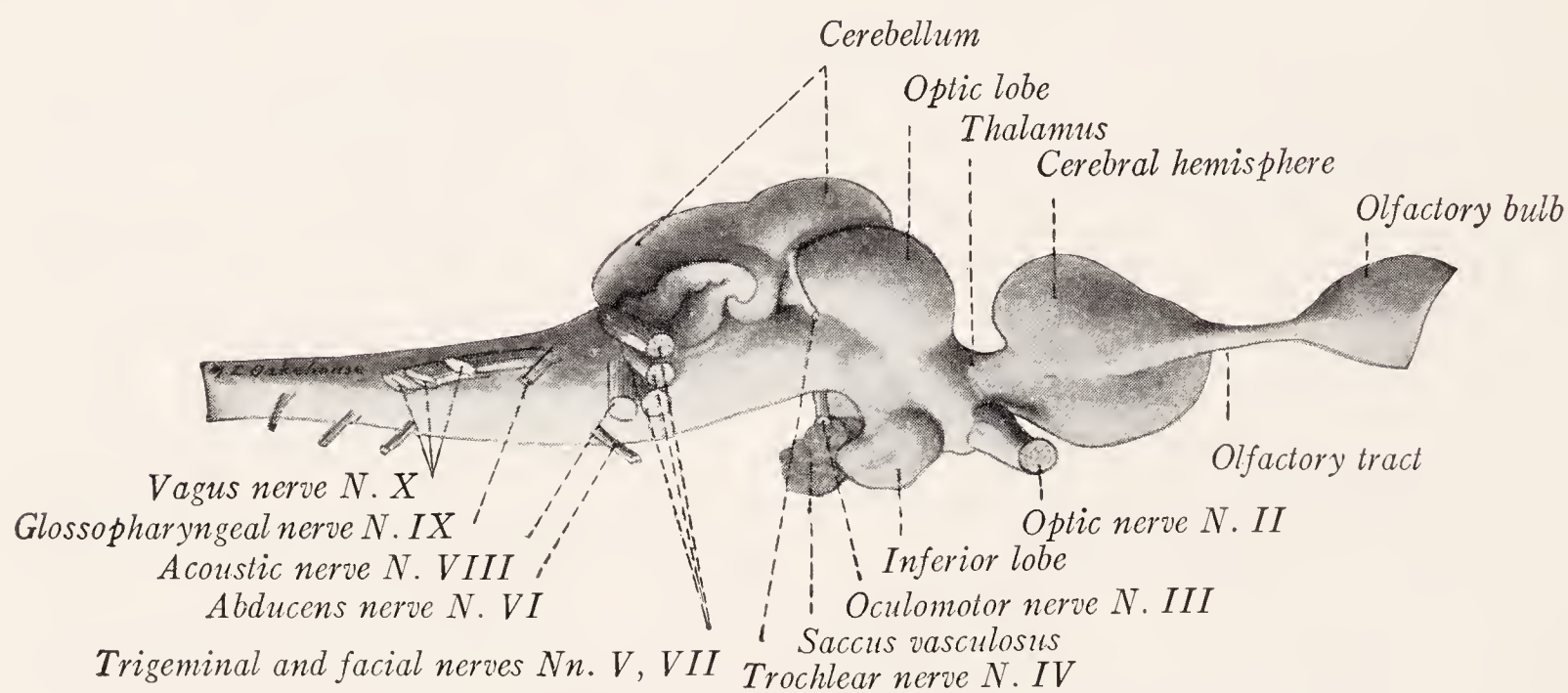

Fig. 11.—The brain of the dogfish, *Squalus acanthias*, lateral view.

membranous roof which was torn away in the preparation from which Fig. 9 was drawn.

Mesencephalon.—The *optic lobes* on the dorsal aspect of the mesencephalon are a pair of rounded masses separated by a median sagittal sulcus. They represent the bulging roof of the mesencephalic cavity and are accordingly spoken of as the tectum mesencephali. Within this roof end the fibers which come from the retinae through the optic nerves. The floor of the cavity is formed by the ventral part of the mesencephalon. This appears like a direct continuation of the medulla oblongata, and in the mammal bears the designation crura cerebri. Emerging from the roof of the mesencephalon between the cerebellum and optic lobe is the fourth or *trochlear nerve*, and from the ventral aspect of this division of the brain arises the third or *oculomotor nerve*.

The Diencephalon.—The thin roof of the diencephalon, which can easily be torn away so as to expose the third ventricle (Figs. 9, 10), is attached by its caudal margin to a ridge containing a pair of knob-like thickenings, the *haben-*

ular nuclei and a commissure connecting the two. From a point just caudal to the middle of this commissure there projects forward over the membranous

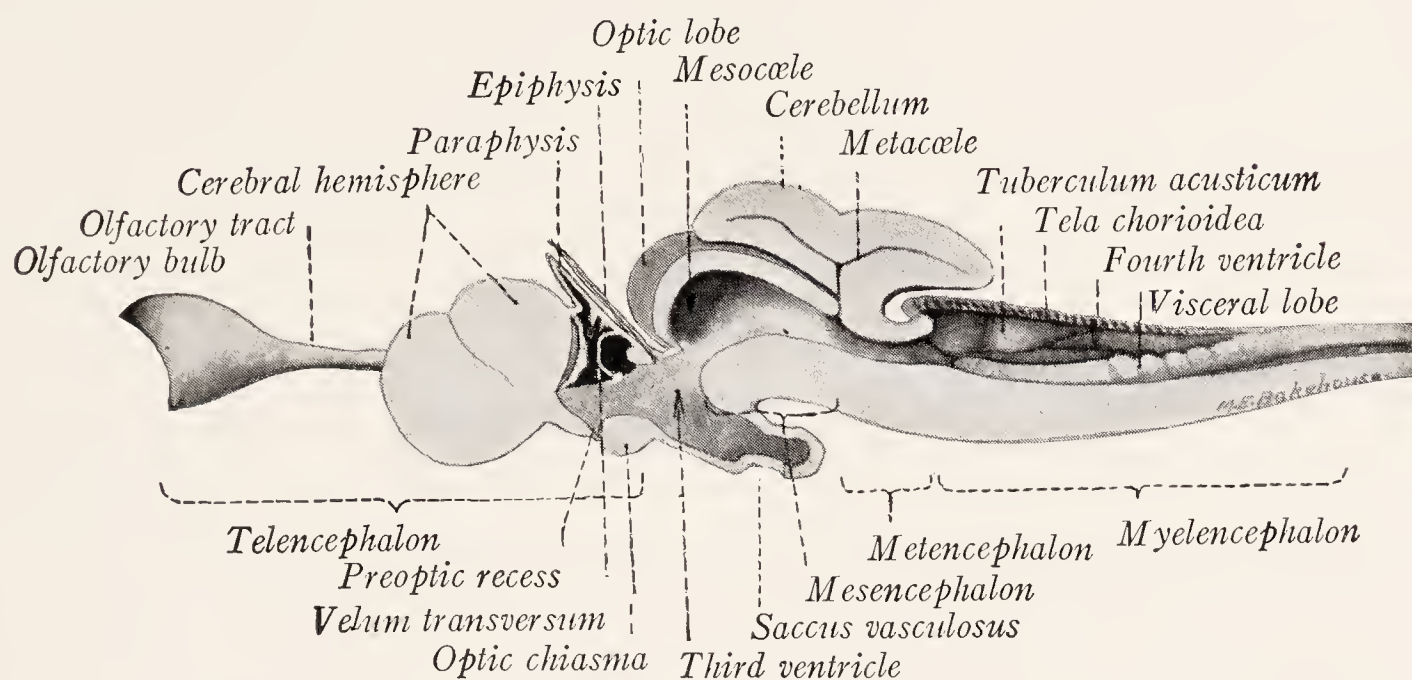

Fig. 12.—The brain of the dogfish, *Squalus acanthias*, medial sagittal section.

roof of the ventricle a slender tube, the *epiphysis cerebri* or pineal body (Fig. 12) which comes in contact with the roof of the skull and ends in a slightly dilated

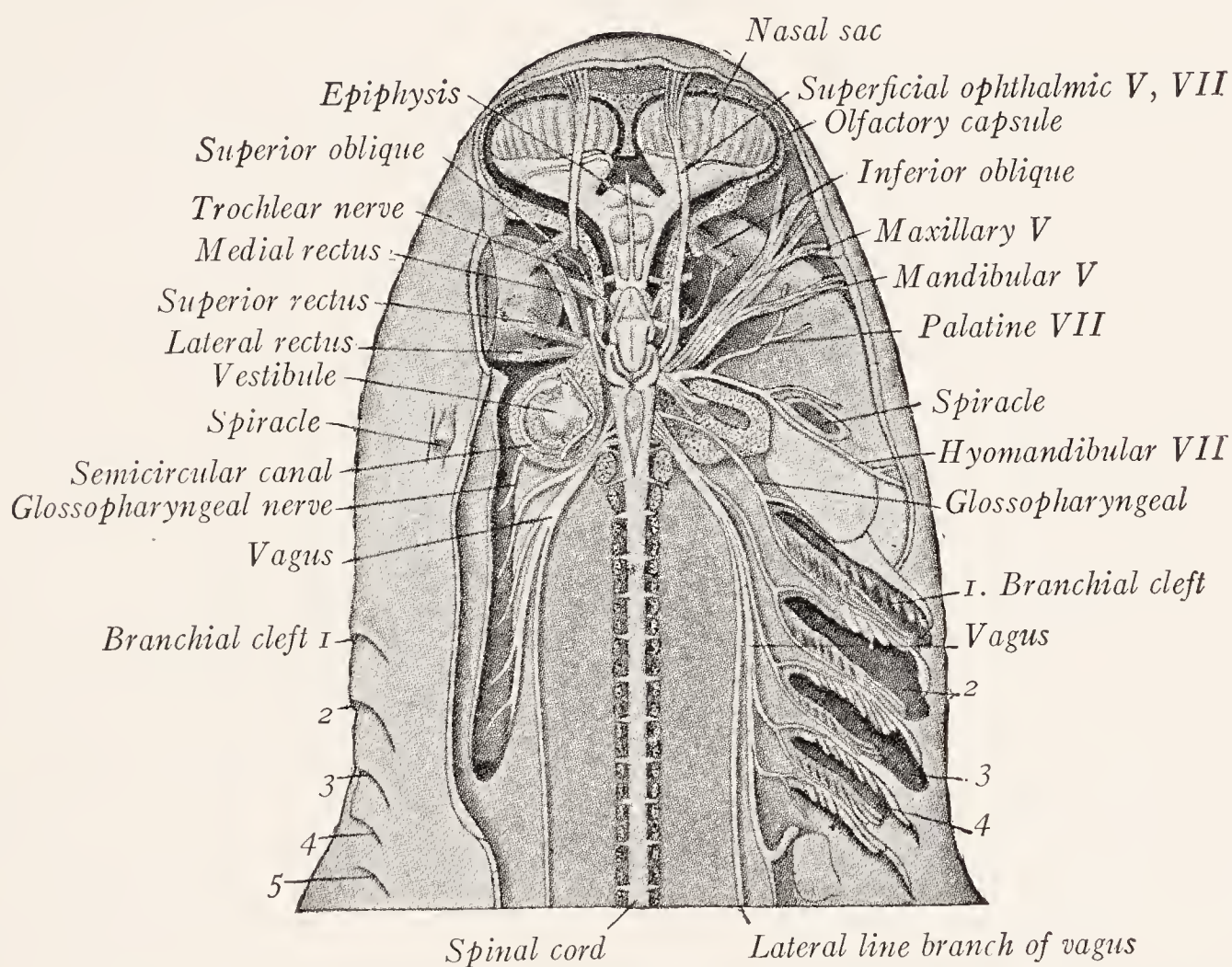

Fig. 13.—Dissection of the brain and cranial nerves of the dogfish, *Scyllium catulus*. The eye is shown on the left side, but has been removed on the right. (Marshall and Hurst, Parker and Haswell.)

extremity. The epiphysis and habenular nuclei belong to the *epithalamus*. The *thalamus* forms the thick lateral wall of the third ventricle and is traversed by the optic tracts on their way to the optic lobes. The *hypothalamus* is rela-

tively large in the shark and presents, in addition to a pair of laterally placed oval masses, or inferior lobes, a thin walled vascular outgrowth, the *saccus vasculosus* (Figs. 11, 12). Closely related to the ventral aspect of the hypothalamus is a glandular mass, derived by a process of evagination from the oral epithelium, and known as the *hypophysis*. On the ventral surface of the hypothalamus the optic nerves meet and cross in the *optic chiasma*.

The **telencephalon** includes all of the brain in front of the *velum transversum*, a transverse fold projecting into the third ventricle from the membranous roof (Fig. 12), and consists of a median unpaired portion, and of the two *cerebral hemispheres* with their *olfactory bulbs*. The hemispheres are the evaginated portions of the telencephalon which, though partially separated from each other by a median sagittal fissure, are closely united by a massive plate that forms the medial walls of both lateral ventricles and enters into the boundary of each interventricular foramen (Fig. 10). From the lateral side of the rostral end of the hemisphere there projects forward the long and slender olfactory tract with a terminal enlargement, the *olfactory bulb*. This lies in contact with the nasal sac to which it gives off a number of fine nerve bundles, which together constitute the *olfactory* or *first cranial nerve*. At the rostral end of the brain an additional nerve makes its exit from the hemisphere. It is known as the *nervus terminalis* and can be followed forward over the olfactory tract and bulb to the nasal sac (Fig. 9). A good idea of the shape and connections of the various brain ventricles and of the relation of the various parts of the brain to each other can be obtained from a study of Figs. 10 and 12.

The roof of the selachian forebrain presents a number of structures of great morphologic interest, two of which have already been mentioned, namely, the epiphysis and velum transversum. The former is an outpocketing of the roof of the diencephalon; the latter is an infolding and marks the line of separation between the two divisions of the prosencephalon. Rostral to the velum the roof of the telencephalon is evaginated to form a thin-walled sac, the *paraphysis*. The velum and paraphysis are readily identified in the mammalian embryo, but become obscured in the course of later development.

DEVELOPMENT OF THE NEURAL TUBE IN THE HUMAN EMBRYO

In its embryonic development the nervous system of man presents something like a synopsis of the early chapters of its phyletic history. Except that it is flexed on itself, the brain of the *human embryo of five weeks* (Fig. 14) shows a marked resemblance to the diagram of a vertebrate brain without cerebral hemispheres (Fig. 8, C, D). The prosencephalic vesicle is divided by a constriction into the telencephalon and diencephalon with freely intercommunicating cavities. The mesencephalon is well defined and presents a sharp bend, the cephalic flexure. The rhombencephalon shows signs of separation into the metencephalon and myelencephalon and is slightly bent dorsally at the pontile flexure. Another curvature which develops at the junction of the brain and spinal cord is known as the cervical flexure (Fig. 15). The pontile flexure later

straightens and is not found in the adult brain. The two others become less pronounced as development progresses; the cervical flexure is nearly lost and the cephalic flexure greatly reduced (Fig. 81).

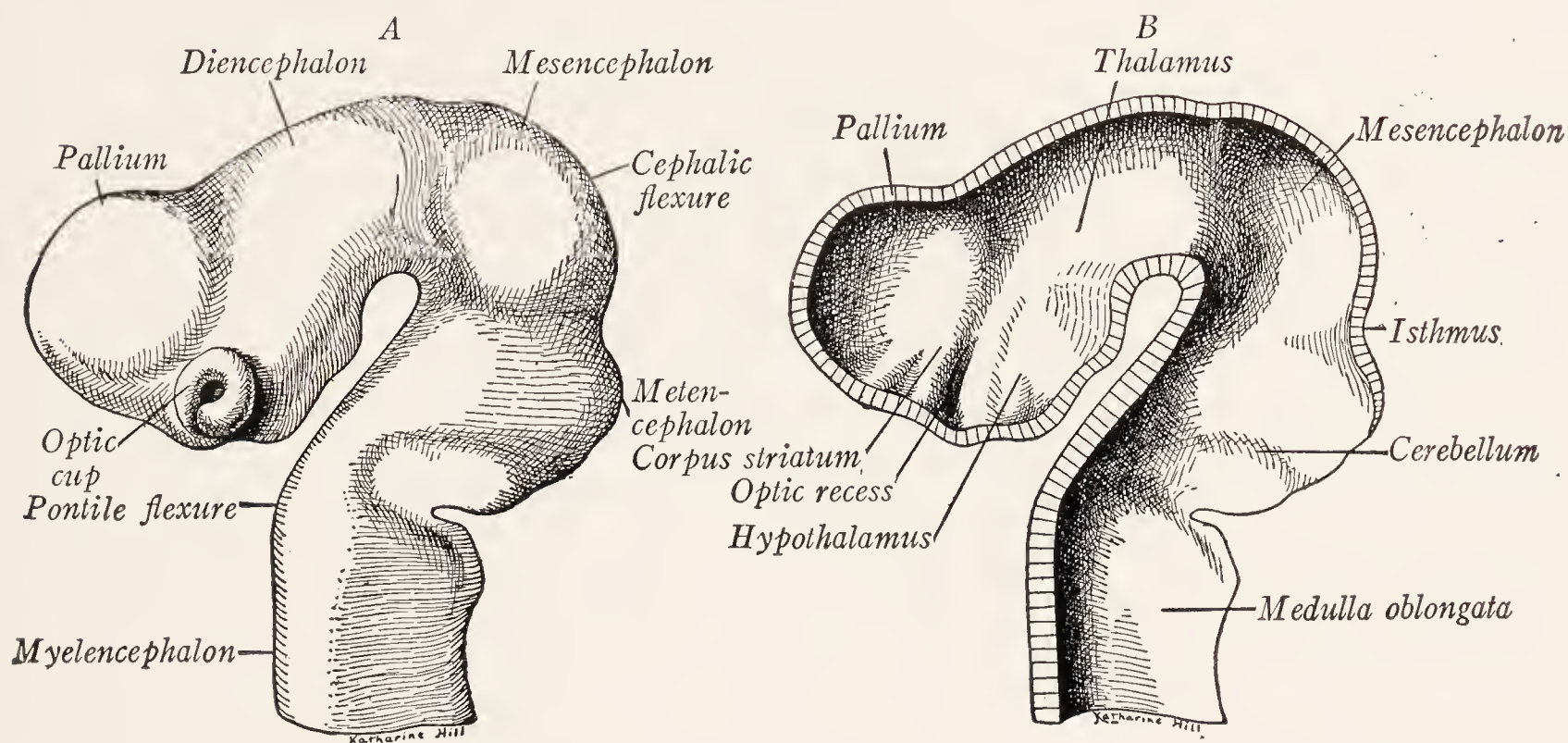

Fig. 14.—Reconstructions of the brain of a 7 mm. embryo: *A*, Lateral view; *B*, in median sagittal section. (His, Prentiss-Arey.)

From the walls of the prosencephalon there develop outpocketings on either side, which form the optic cups and which are connected to the brain by the

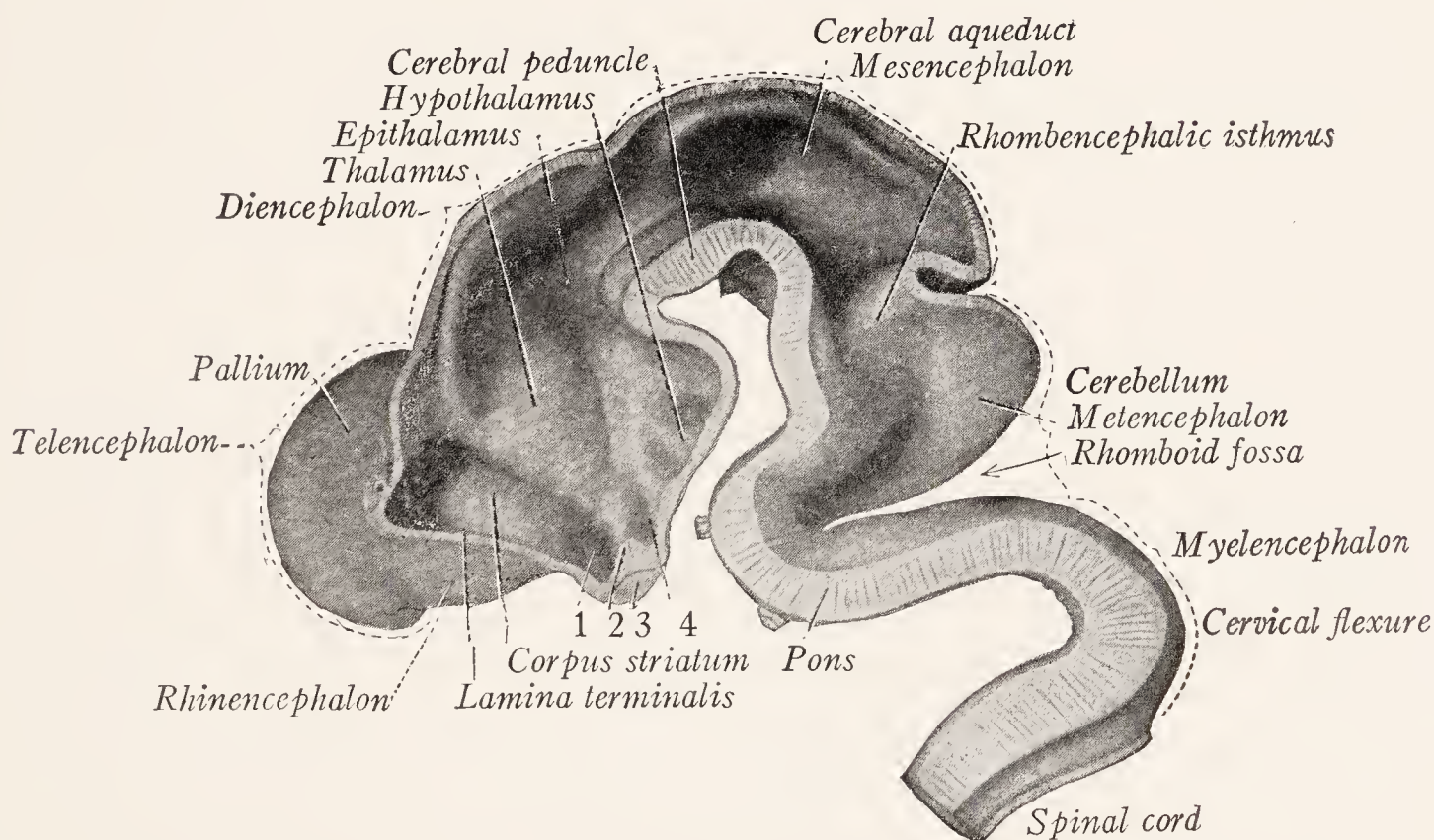

Fig. 15.—A median section of the brain of a 13.6 mm. human embryo: 1, Optic recess; 2, ridge formed by optic chiasma; 3, optic chiasma; 4, infundibular recess. (His, Sobotta.)

optic stalks. From the cup develops the retina and through the stalk grow the fibers of the optic nerve. These structures are, therefore, genetically parts of the brain.

The Telencephalon of the Human Embryo.—By the time the embryo has reached a length of 13 mm. the brain has passed into the stage represented by diagrams *E, F, G* of Fig. 8. The lateral wall of the telencephalon, with the *cor-*

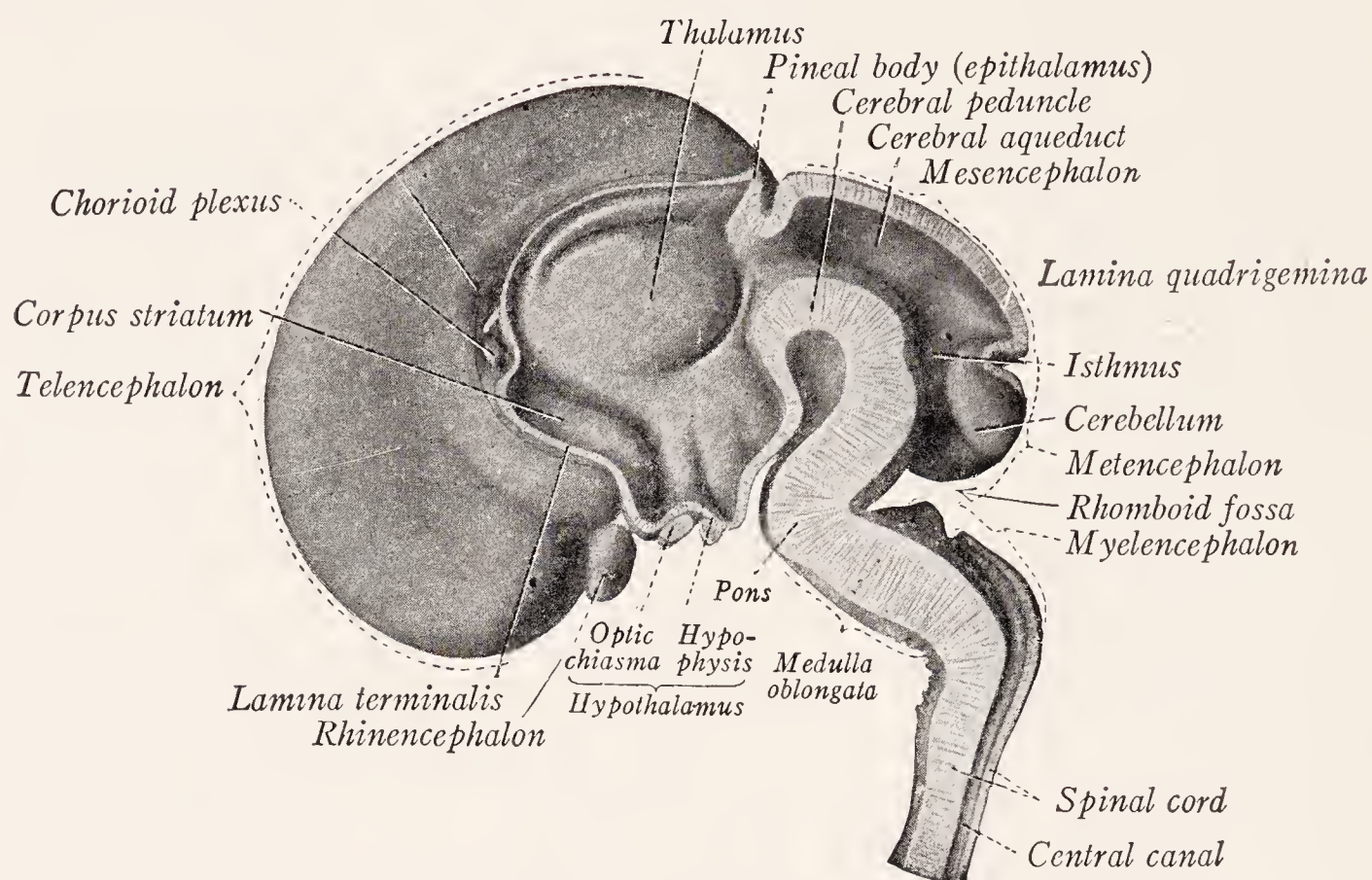

Fig. 16.—The brain of a fetus of the third month in median sagittal section. (His, Sobotta.)

pus striatum and olfactory brain or *rhinencephalon*, has been evaginated on either side to form paired structures, the cerebral hemispheres (Fig. 15). Except for the corpus striatum and rhinencephalon the evaginated wall is relatively thin, is known as the *pallium*, and develops into the cerebral cortex. The *lateral*

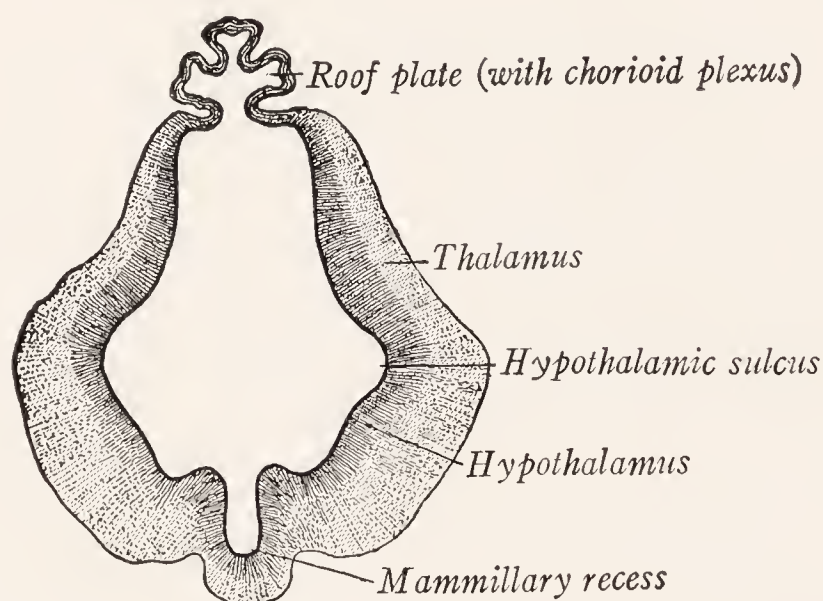

Fig. 17.—Transverse section through the diencephalon of a 13.8 mm. embryo. (His, Prentiss-Arey.)

ventricles within the hemispheres represent portions of the original telencephalic cavity and communicate with the third ventricle through the interventricular foramina, which at this stage are relatively large. The lamina terminalis connecting the two hemispheres in front of the third ventricle, represents the orig-

inal anterior boundary of the telencephalon. Immediately behind this lamina is a portion of the telencephalic cavity which forms the anterior part of the third ventricle. The further development of these structures is readily traced in Fig. 16, which represents the brain of a human fetus of the third month. Comparing this figure with Fig. 81, in which the primary embryological divisions of the brain are clearly labeled, it will be seen that the most striking feature of the development of the telencephalon is the great increase in size of the cerebral hemisphere.

TABLE SHOWING SUBDIVISIONS OF THE NEURAL TUBE AND THEIR DERIVATIVES (Modified from a Table in Keibel and Mall, *Human Embryology*).

	Primary vesicles.	Subdivisions.	Derivatives.	Lumen.
Brain	{ Prosencephalon	Telencephalon . . . {	Cerebral cortex, Corpora striata, Rhinnencephalon.	Lateral ventricles, Rostral portion of the third ventricle.
		Diencephalon {	Epithalamus, Thalamus, Metathalamus, Hypothalamus, Optic chiasma, Tuber cinereum, Posterior lobe of hypophysis, Mammillary bodies.	The greater part of the third ventricle.
	Mesencephalon	Mesencephalon {	Corpora quadri- gemina, Crura cerebri.	Cerebral aqueduct.
	{ Rhombencephalon	{ Metencephalon Myelencephalon	{ Cerebellum, Pons, Medulla oblongata.	Fourth ventricle.
Spinal cord			Spinal cord.	Central canal.

The Diencephalon.—The three principal divisions of the diencephalon—the *thalamus*, *epithalamus*, and *hypothalamus*—faintly indicated in an embryo of 13.6 mm., are well defined by the third month (Fig. 16). In transverse sections this division of the embryonic brain is seen to be composed of a pair of plates on either side, which with a roof and floor form the walls of the ventricle (Fig. 17). The more dorsal members of each pair of lateral plates become greatly thickened and form the thalamus, while the more ventral ones form the hypothalamus. On either side these plates meet at an angle, forming the hypothalamic sulcus.

The *hypothalamus* includes the *optic chiasma*, *tuber cinereum*, *posterior lobe of*

the *hypophysis*, and the *mammillary bodies*. From the dorsal edge of the thalamic lamina, where this is attached to the thin roof plate, there is developed a thickened ridge, the *epithalamus*, which is transformed into the habenula and the pineal body. The roof plate of the diencephalon remains thin and forms the epithelial lining of the tela chorioidea or roof of the *third ventricle*. Due to the great growth of the thalamus this cavity becomes reduced to a vertical cleft, the walls of which ultimately fuse at one point to form the massa intermedia, a bridge of gray matter crossing the cavity (Fig. 85).

The Alar and Basal Lamina.—Each lateral half of the neural tube caudal to the prosencephalon consists of two plate-like longitudinally arranged columns separated by a groove known as the *sulcus limitans* (Fig. 18). Dorsal to this groove is the alar plate within which there are developed all the sensory centers of the brain stem and spinal cord. The basal plate lies ventral to the sulcus

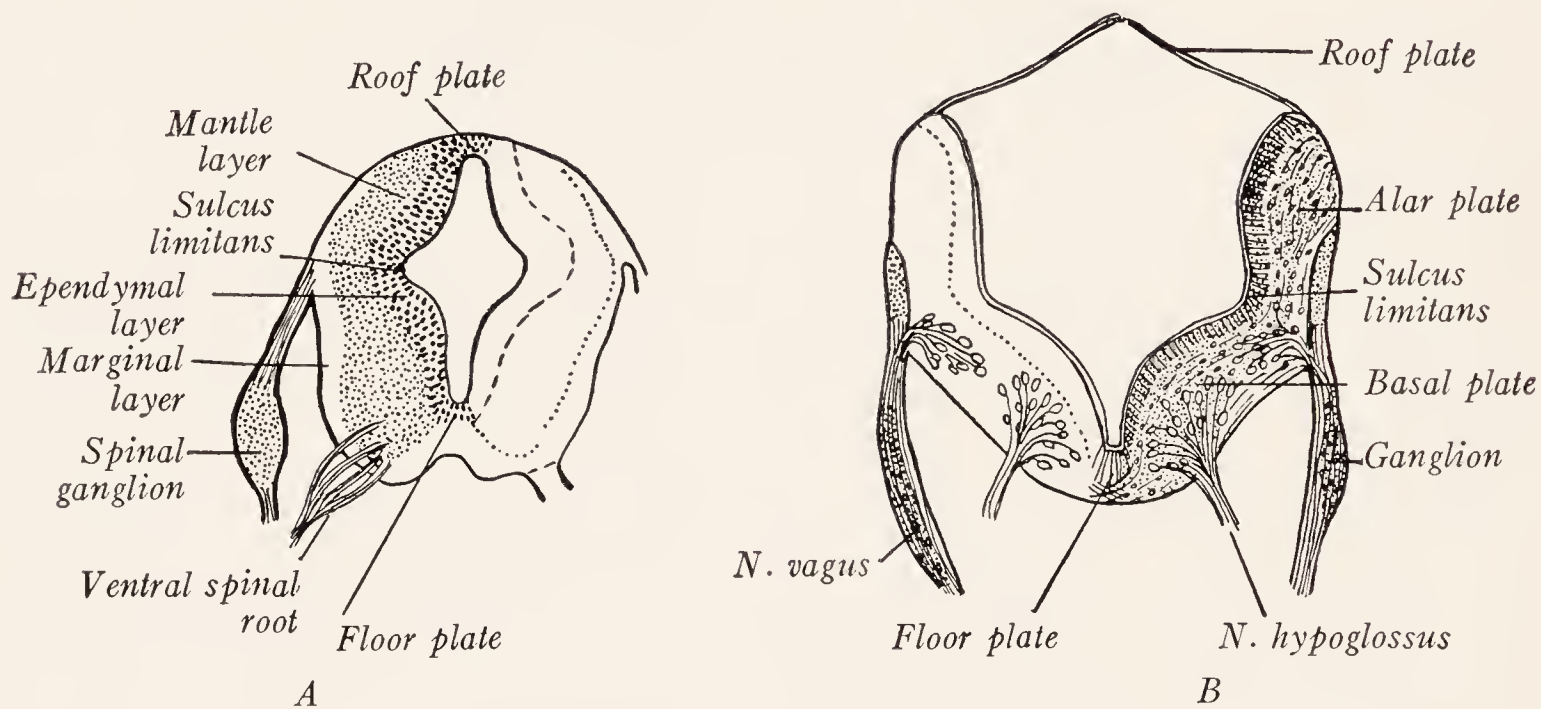

Fig. 18.—Transverse sections of the neural tube showing the arrangement of the alar and basal lamina: *A*, Through the upper cervical region of the spinal cord in a 10 mm. human embryo (after Prentiss); *B*, through the myelencephalon of a 10.6 mm. human embryo (after His).

limitans and from it there are developed all the motor nuclei. The dorsal borders of the alar lamina are joined together by a roof plate and the ventral borders of the basal lamina are joined by a floor plate. It seems probable that the prosencephalon is formed exclusively from the alar plates (Kingsbury, 1922, and Johnston, 1923).

The Mesencephalon.—The basal plate of the mesencephalon thickens to form the cerebral peduncles (Fig. 16), the alar plate forms the lamina quadrigemina in which are differentiated the quadrigeminal bodies; the cavity becomes the cerebral aqueduct.

The Rhombencephalon.—The ventral part of the rhombencephalon, including both alar and basal plates, thickens to form the *pons* and *medulla oblongata* (Fig. 16). Most of the roof of this division remains thin and forms the epithelial lining of the tela chorioidea of the fourth ventricle (Fig. 18, *B*). But in the

caudal portion of the myelencephalon the lumen of the neural tube becomes completely surrounded by thickened walls, forming the central canal of the closed portion of the medulla. The dorsal edge of the alar plate in the metencephalon becomes greatly thickened and, fusing across the median line with the similar structure of the opposite side, forms the anlage of the *cerebellum* (Figs. 16, 137).

CHAPTER III

HISTOGENESIS OF THE NERVOUS SYSTEM

Early Stages in the Differentiation of the Neural Tube.—The nervous system, including cerebrospinal and sympathetic nerves and their associated

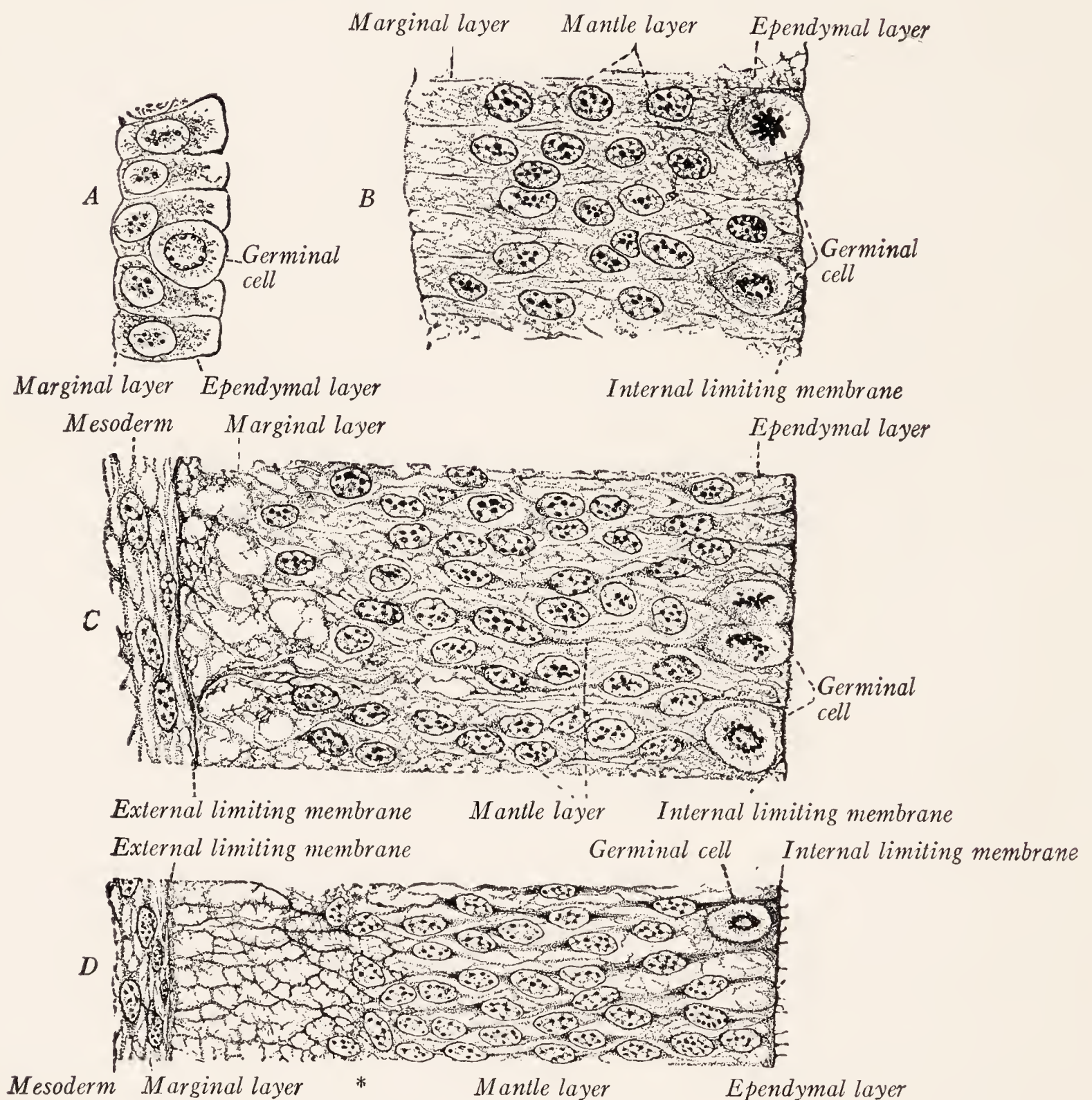

Fig. 19.—Early stages in the differentiation of the neural tube: *A*, From a rabbit embryo before closure of neural tube; *B*, from a 5 mm. pig embryo after closure of tube; *C*, from a 7 mm. pig embryo; *D*, from a 10 mm. pig embryo. * Boundary between nuclear and marginal layers. (Hardesty, Prentiss-Arey.)

ganglia as well as the brain and spinal cord, is of ectodermal origin. At first the neural plate consists of a single layer of ectodermal cells (Fig. 19, *A*). These proliferate and their cell boundaries become indistinct. When the neural tube

has closed, its wall is formed of several layers of cells, which appear to be fused to form a syncytium and is bounded by an external and an internal limiting membrane (Fig. 19, *B, C*). The nuclei are so arranged that three layers may be differentiated: (1) an *ependymal* layer, (2) a *mantle* layer, with many nuclei, and (3) a *marginal* or non-nuclear layer. The ependymal layer is represented by a row of elongated nuclei, among which are found the large mitotic nuclei of the germinal cells (Hardesty, 1904).

Golgi preparations reveal a differentiation not apparent in Fig. 19. Some of the cells retain attachments to both the internal and the external limiting

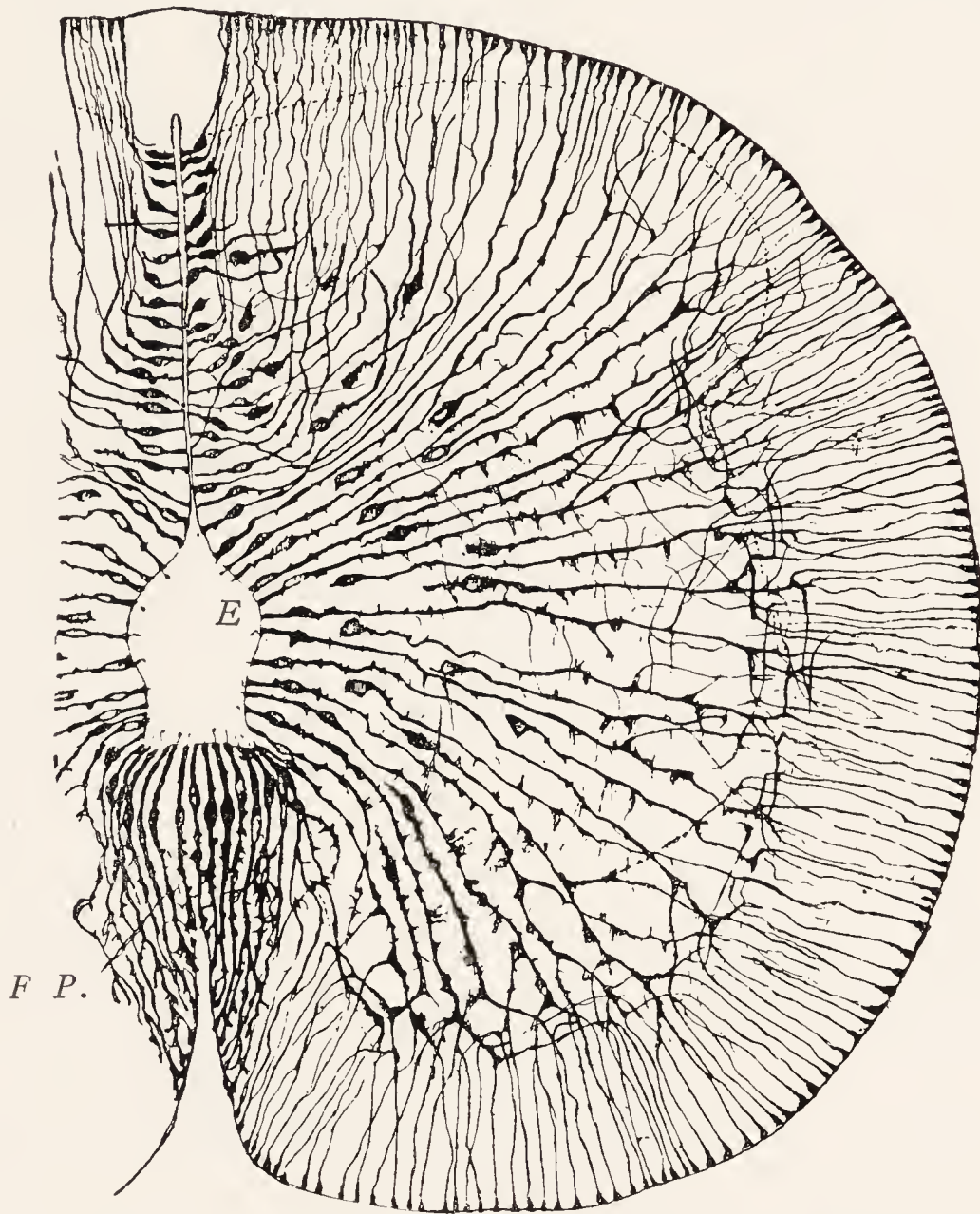

Fig. 20.—Neuroglia in the spinal cord of a ten weeks' human fetus: *E*, Central canal into which processes from ependymal cells project; *F.P.*, floor plate. (Cajal, Arey.)

membrane (Fig. 20). These are *primitive spongioblasts* and those of them whose cell bodies remain in the ependymal layer develop into the ependymal cells which line the brain ventricles and the central canal of the spinal cord. Others after losing their attachment to the internal limiting membrane and, later, in most instances also their attachment to the external limiting membrane are transformed into neuroglia cells, the supporting elements of the nervous system. Even in the adult some ependymal cells in the region of the anterior median fissure of the spinal cord (Fig. 34) retain their superficial attachments as do also the subpial neuroglia cells. The *germinal cells* undergo rapid mitotic

division and produce *neuroblasts* and *spongioblasts*. As an intermediate stage between these and the germinal cells there are generally recognized the medulloblasts or indifferent cells but the existence of these elements has been questioned. Within the mantle layer spongioblasts, neuroblasts, and indifferent cells fill the spaces between the primitive spongioblasts. Later the neuroblasts develop into neurons and the spongioblasts into neuroglia. The chart below shows the lineage of the cells derived from the medullary epithelium including neurons, ependymal cells and the different types of neuroglia (protoplasmic astrocytes, fibrillary astrocytes, and oligodendroglia). Mesodermal cells migrate into the central nervous system at about the time of birth and give rise to an additional element of the supporting tissue, microglia.

The Development of the Neuron.—A neuron may be defined as a nerve-cell with all its processes; and each is derived from a single neuroblast. From the pear-shaped neuroblast a primary process, or *axon*, grows out, and this

CELL-LINEAGE IN THE CENTRAL NERVOUS SYSTEM



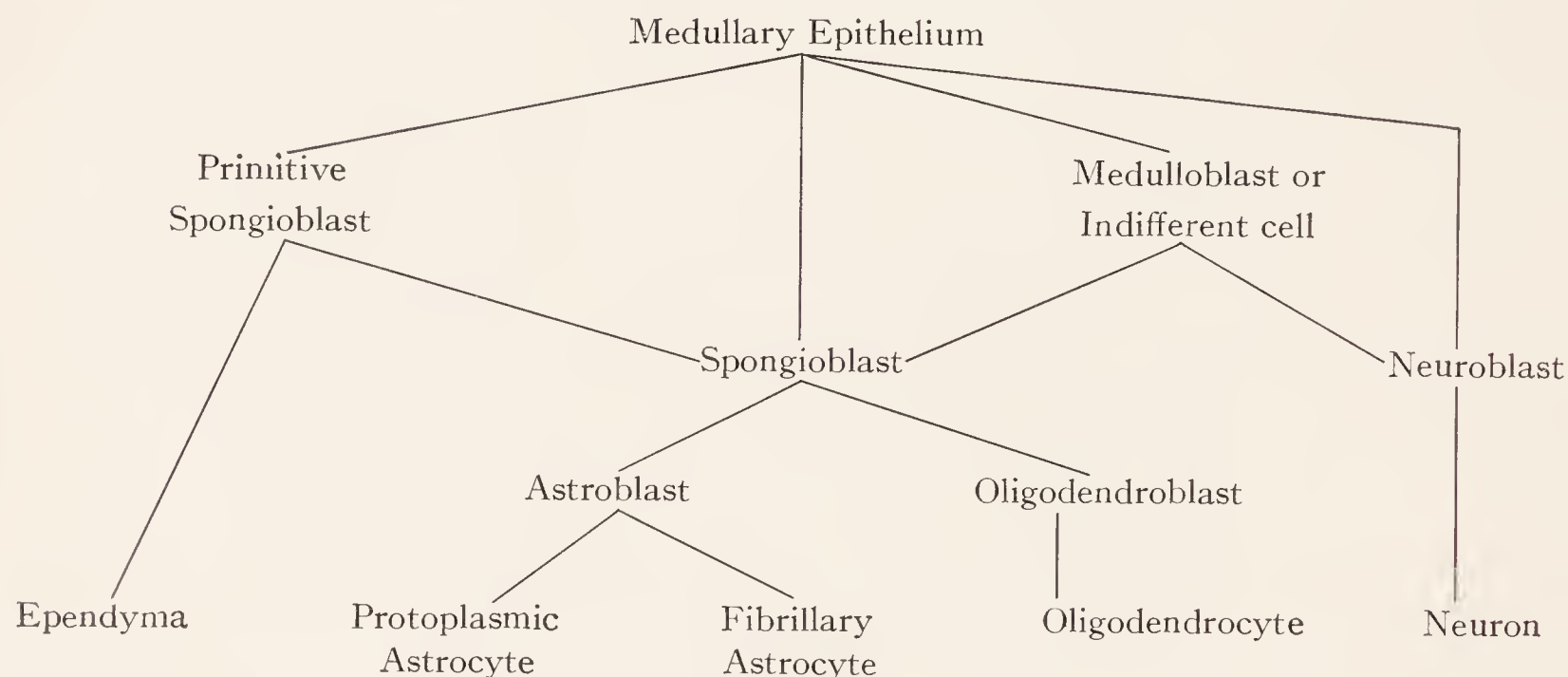

becomes the axis-cylinder of a nerve-fiber (Fig. 21). Other processes which develop later become the *dendrites*. The primary process, or axon, grows into the marginal layer, within which it may turn and run parallel to the long axis of the neural tube as an association fiber; or it may run out of the neural tube in a ventrolateral direction as a motor axon. In this way the motor fibers of the cerebrospinal nerves are laid down. The axis-cylinder of each represents a process which has grown out from a neuroblast in the basal plate of the neural tube.

Development of Afferent Neurons.—The sensory or afferent fibers of the spinal nerves take origin from neuroblasts which are from the beginning outside the neural tube. These neuroblasts are derived from the *neural crest*, a longitudinal ridge of ectodermal cells at the margin of the neural groove, where this becomes continuous with the superficial ectoderm. At first in contact with the dorsal surface of the neural tube, the neural crest soon separates from it

and comes to form a band of cells lying in the angle between it and the myotomes. Enlargements develop at intervals along this band due to the uneven proliferation of its cells and become the *sensory ganglia*. From neuroblasts located in these ganglia arise the sensory fibers of the cerebrospinal nerves.

Some exceptions to this general rule need to be mentioned. The fibers of the olfactory nerve arise from cells in the olfactory mucous membrane. The fibers of the mesencephalic root of the trigeminal nerve, which in all probability are sensory, arise from cells located within the mesencephalon. The optic nerve is also an exception, but this is morphologically a fiber tract of the brain and not a true nerve. An ingenious theory, advanced by Schulte

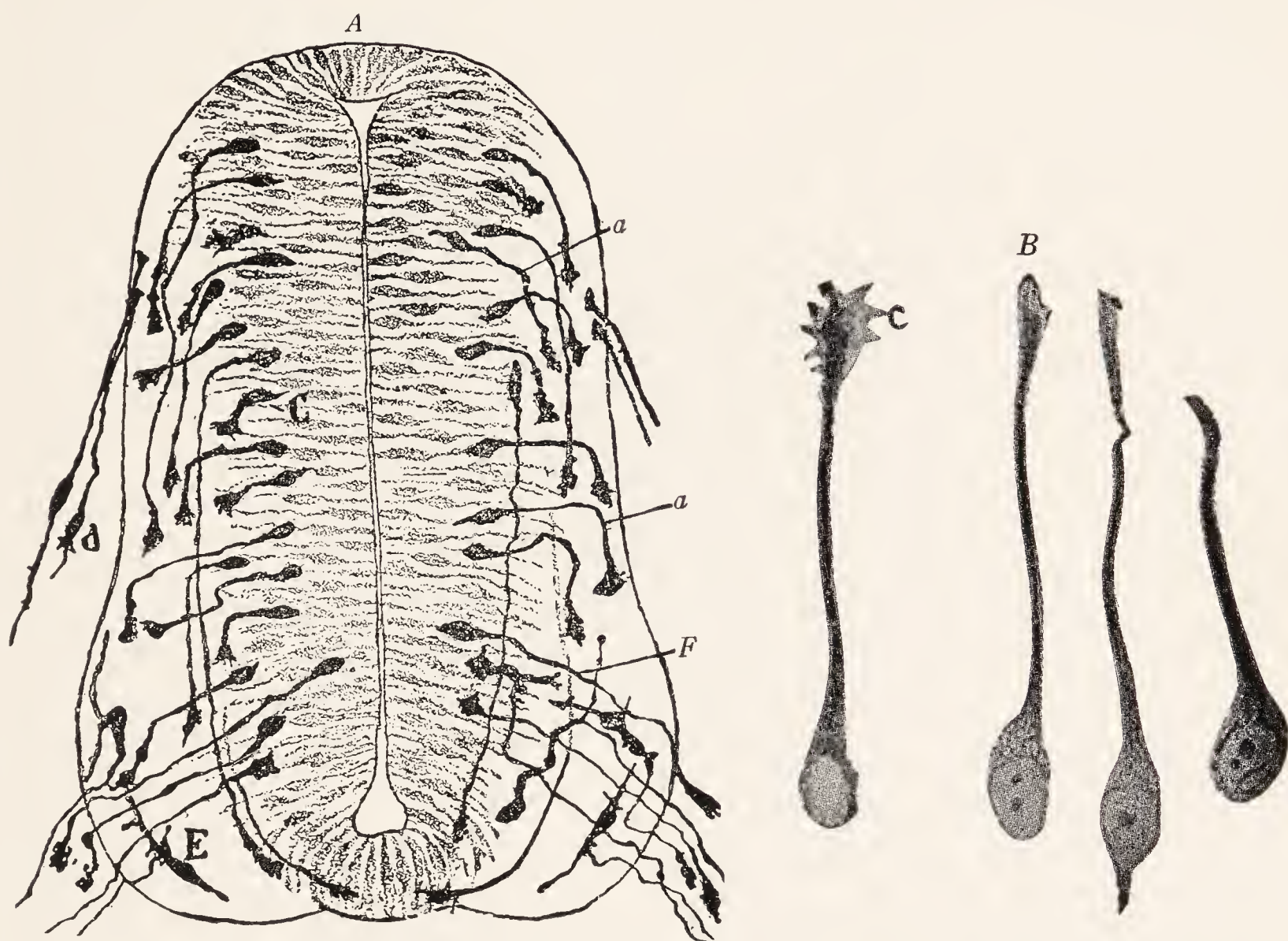

Fig. 21.—A, Transverse section through the spinal cord of a chick embryo of the third day showing axons (*F*) developing from neuroblasts of the neural tube and from the bipolar ganglion cells, *d*. B, Neuroblasts from the spinal cord of a seventy-two-hour chick. The three to the right show neurofibrils; C, incremental cone. (Cajal, Prentiss-Arey.)

and Tilney (1915), attempts to bring this mesencephalic root and the optic nerve into more obvious relation with the other sensory nerves. They assume that the part of the neural crest, which lies rostral to the anlage of the semilunar ganglion, fails to separate from the neural tube. From this part of the neural crest, retained within the brain, they would derive the mesencephalic nucleus of the trigeminal nerve and the optic vesicles.

On the other hand, there are observations which tend to show that some of the cranial sensory ganglia are derived at least in part from other sources than the neural crest. According to Landacre (1910) many of the sensory ganglion cells of the seventh, ninth, and tenth nerves are derived from thickened patches of the superficial ectoderm, known as placodes, with which the ganglia of these nerves come in contact at an early stage in their embryonic

development. The acoustic ganglion of the eighth nerve seems also to have a similar origin, *i. e.*, from the cells of the otic vesicle which is formed by a process of invagination from the superficial ectoderm.

The neuroblasts of the cerebrospinal ganglia become *bipolar* through the development of a primary process at either end (Fig. 22). Originally bipolar, a majority of these sensory neurons in the mammal become *unipolar* through the fusion of the two primary processes for some distance into a single main stem. Beyond the point of fusion this divides like a T into two primary branches, one of which is directed centrally, the other peripherally. The centrally directed branch grows into the neural tube as a sensory root fiber (Fig. 21, *A, d*); the

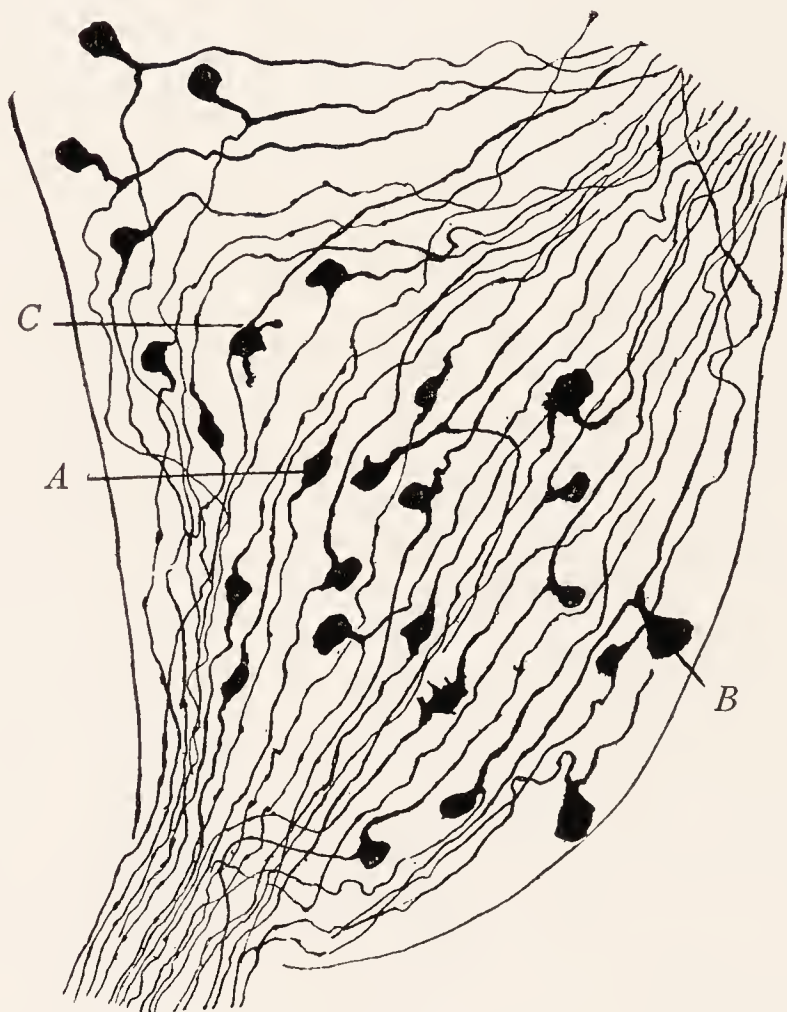

Fig. 22.—A section of a spinal ganglion from a 44 mm. fetus, showing stages in the transformation of bipolar neurons, *A*, into unipolar neurons, *B*. Golgi method. (Cajal.)

other grows peripherally as an afferent fiber of a cerebrospinal nerve. This general statement requires some qualification. It may be that some bipolar neuroblasts become unipolar by the absorption of one of the primary processes, while the remaining one divides dichotomously into central and peripheral branches (Streeter, 1912). It should also be noted that the cells of the sensory ganglia of the acoustic nerve remain bipolar throughout life.

Development of the Spinal Nerves.—We have traced the development of the chief elements entering into the formation of the cerebrospinal nerves, and shall now see how these are combined in a typical spinal nerve. The spinal ganglion, derived from the neural crest, contains bipolar neuroblasts, which are transformed into unipolar neurons. The axon of such a nerve-cell divides into

a central branch, running through the dorsal root into the spinal cord, and a peripheral branch, running distally through the nerve to reach the skin or other sensitive portion of the body. Mingled with these afferent fibers in the spinal nerves are efferent axons which have grown out from neuroblasts in the basal plate of the spinal cord, through the ventral root, and are distributed by way of the spinal nerve to muscles.

So far we have dealt only with the origin of the axis-cylinders of the nerve-fibers. But these soon become surrounded by protective *sheaths* which are also ectodermal in origin. In the path of the outgrowing axons there are seen numerous spindle-shaped ectodermal cells. These cells form such a prominent feature in a developing nerve that some workers have thought the axons differentiate *in situ* from them. This theory, which gives to each axon a multi-

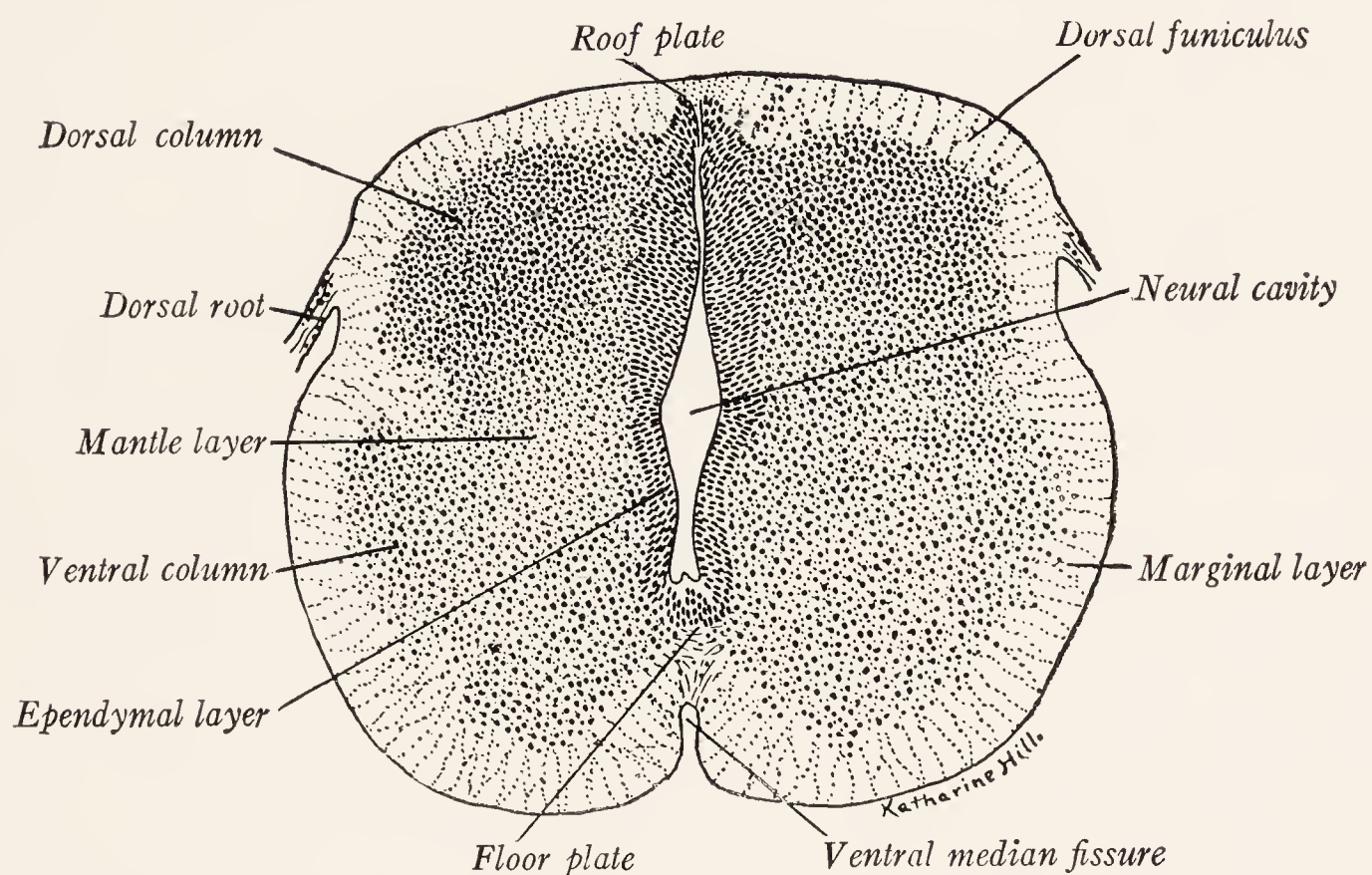

Fig. 23.—Transverse section of the spinal cord of a 20 mm. human embryo. (Prentiss-Arey.)

cellular origin, has been known as the *cell-chain hypothesis*. There are good reasons, however, for believing that each axon arises as an outgrowth from a single cell or neuroblast. This idea, which is in keeping with what is known of the structure and function of the neuron and which forms an integral part of the now generally accepted *neuron theory*, was first developed in the embryologic publications of His. Convincing experimental evidence has been furnished by Harrison (1906, 1935). Using amphibian larvæ, this author showed that if the neural crest and tube are removed no peripheral nerves develop. He further showed that neuroblasts cultivated in lymph will give rise to long axons in the course of a few hours. The ectodermal cells, mentioned above, which are found along the course of the developing nerve, take an important part in the differentiation of the fibers. From them is derived the nucleated sheath or neurilemma of the peripheral nerve-fiber. The myelin sheath is composed of a

fatty substance of uncertain origin. It may be a product of the axon, of the neurilemma, or of both.

The **sympathetic ganglia** consist of cells of ectodermal origin, probably derived along with the spinal ganglia from the neural crest.

The exact origin of the cells, which are found along the course of the developing nerves and give rise to the neurilemma sheaths, and of those which form the sympathetic ganglia is in dispute. But it is known that they either come from the neural crest or migrate out from the cord along the nerve roots (Kuntz, 1910; Müller and Ingvar, 1923; van Campenhout, 1930, 1932; Raven, 1937; Detwiler, 1937).

The **spinal cord** of a 20 mm. human embryo presents well-defined ependymal, marginal, and mantle layers. Figure 23 should be compared with the appearance presented by a cross-section of the spinal cord in the adult (Fig. 56). The *mantle layer* with its many nuclei differentiates into the *gray matter* of the spinal cord, which contains the nerve-cells and their dendritic processes. The *marginal layer* develops into the white substance as a result of the growth into it of the axons from neuroblasts located within the mantle layer. These form association fibers which ascend or descend through the marginal layer and serve to connect one level of the neural tube with another. It is not until these longitudinally coursing axons develop myelin sheaths that the *white substance* acquires its characteristic coloration.

The cavity of the neural tube is relatively large, and at the point marked "neural cavity" in Fig. 23 a groove is visible. This is the sulcus limitans. It separates the dorsal or *alar plate* from the ventral or *basal plate*. The mantle layer of the alar plate develops into the *dorsal gray column* which, like the other parts developed from this plate, is afferent in function. The afferent fibers, growing into the spinal cord from the spinal ganglia, terminate in this dorsal column or ascend in the posterior part of the marginal zone to nuclei derived from the alar plate in the myelencephalon. Most of the association fibers which run in the marginal layer have grown out from neuroblasts located in the dorsal column. The mantle layer of the basal plate gives rise to the *ventral gray column*. From neuroblasts in this region grow out the motor fibers of the ventral roots and spinal nerves.

CHAPTER IV

NEURONS AND NEUROGLIA

THE nervous system is composed of highly irritable cellular units, or neurons, linked together to form conduction pathways. In the preceding chapter we have seen that each neuron is the product of a single embryonic cell or neuroblast, and that, therefore, the nerve-cell with all its processes constitutes a genetic unit. In the present chapter, as we examine the form and internal structure of the neurons and their relation to each other, we shall learn that they are also the structural and functional units of the nervous system.

Form.—There is the widest possible variation in the shape of nerve-cells, but all present some features in common. About the nucleus there is an accumulation of cytoplasm which together with the nucleus forms what is often called the cell body. A convenient term by which to designate the circumnuclear cytoplasmic mass is *perikaryon*. From the perikaryon cytoplasmic processes are given off. These may be classified in two groups: axons and dendrites.

Axons, of which each neuron has one and very rarely more than one, are usually longer than the dendrites and some are very long, measuring as much as 3 feet. Either naked or along with their enclosing sheaths they are also called nerve-fibers. Usually they show a conical expansion at their point of attachment to the cell body, the cone of origin or *axon hillock* (Figs. 26, 29). One or more side branches or *collaterals* may be given off at right angles to the fiber (Fig. 24). Collaterals arise more commonly near the origin than at great distances from the cell body. An axon terminates usually at considerable distances from its cell of origin in a multitude of fine branches, *telodendria*. Cells with long axons are classed in *Golgi's Type I*. Some cells have short axons that branch repeatedly and end in the neighborhood of the cell of origin and these belong to *Golgi's Type II* (Fig. 25). Axons are characterized by their uniform thickness, smooth contour, small diameter, relative freedom from side branches and usually also by their great length.

Several *dendrites* may and usually do arise from a single nerve cell. The origin is by a wide base; and near the cell dendrites may be much thicker than any axon, but they taper rapidly and form terminal arborizations at no great distance from their cell bodies. They are characterized by their repeated branching, short course, varying caliber and irregular contour. They are often studded with short side branches which give them a spiny appearance. The feltwork formed by the interlacing arborizations of the dendrites of adjacent cells and the telodendria of axons from far and near form what is called the neuropil (Fig. 65).

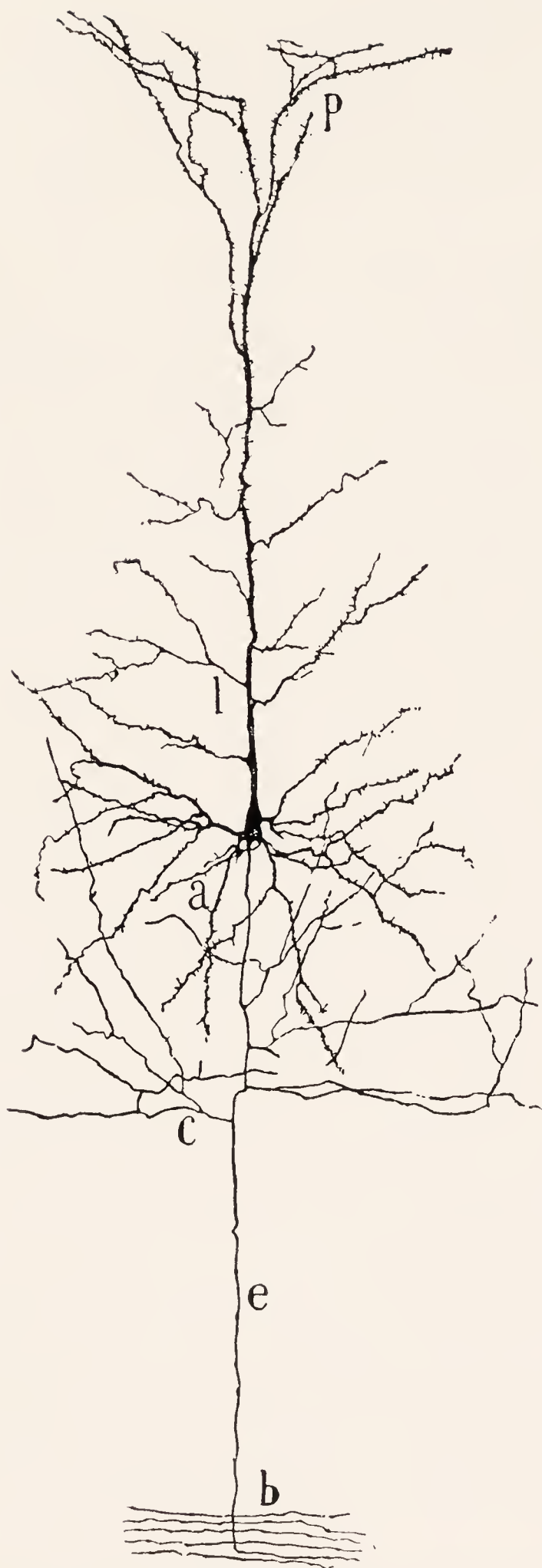

Fig. 24.—A pyramidal cell from the cerebral cortex of a mouse: *a*, Dendrites from the base of the cell; *b*, white substance of the hemisphere into which the axon, *e*, can be traced; *c*, collateral from the first part of the axon; *l*, apical dendrite; *p*, its terminal branches near the surface of the cortex. Golgi method. (Cajal.)

The external form of the neuron depends on the shape of the perikaryon and on the number, shape and ramification of the processes. Since the variety of forms is almost without limit, we will content ourselves with studying a few typical examples.

The *pyramidal cells* of the cerebral cortex have the shape which the name implies (Fig. 24). One angle of the pyramid, that directed toward the surface of the cortex, is prolonged in the form of a long thick branching process, the apical dendrite. From the other angles and the sides of the perikaryon arise shorter branching dendrites, while from the base or from one of the basal dendrites arises a long slender axon which, after giving off collaterals, continues on its way to distant parts.

Another good example is furnished by the *primary motor neurons*. Figure 29 illustrates such a cell from the anterior gray column of the spinal cord. This is a large nerve-cell with many rather long branching dendrites and an axon, which forms the axis-cylinder of a motor nerve-fiber and terminates by forming a motor ending in a muscle. As illustrated in this figure, long axons tend to acquire myelin sheaths, and those which run in the cerebrospinal nerves are also covered by a nucleated membranous sheath—the neurilemma.

Nerve-cells with many processes, such as have just been described, are called *multipolar*. Examples of *unipolar* and *bipolar cells* are found in the cerebrospinal ganglia (Figs. 43, 135). These cells, which will be described in more detail in another chapter, are devoid of dendrites. The axon of such a unipolar cell divides dichotomously into a central and a peripheral branch, each possessing the characteristics of an axon.

It is not uncommon to regard the peripheral branch of a sensory neuron as a dendrite, because like the dendrites it conducts nerve impulses toward the cell body. But, since it possesses all the morphologic characteristics of an axon, and since any axon is able to conduct nerve impulses throughout its length in either direction, and since these peripheral branches of the sensory neurons actually convey impulses distally in the phenomenon of antidromic conduction, it seems best to consider both central and peripheral branches as divisions of a common axonic stem.

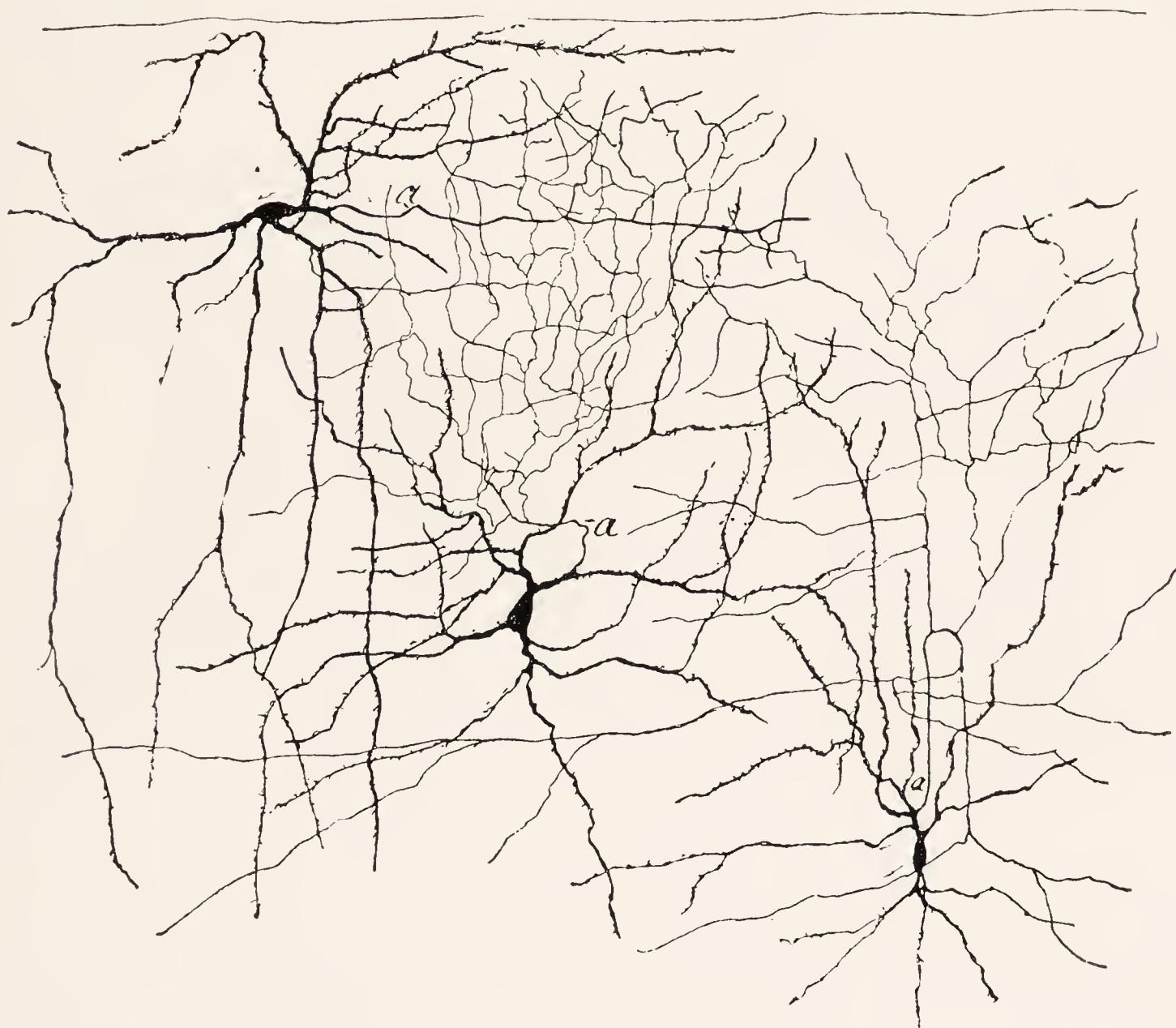

Fig. 25.—Neurons with short axons (Type II of Golgi) from the cerebral cortex of a child: *a*, Axon. Golgi method. (Cajal.)

From what has been said it will be apparent that a neuron usually possesses several dendrites and a single axon, but some have only one process, which is then an axon. It may be added that some neurons have more than one axon.

Structure of Neurons.—Like other cells, a neuron consists of a nucleus surrounded by cytoplasm, and these possess the fundamental characteristics which belong to nucleus and cytoplasm everywhere, but each presents certain features more or less characteristic of the nerve-cell. The *nucleus* is large and spheric; and, because it contains little chromatin, it stains lightly with the basic dyes (Fig. 26, *A*). It contains a large spheric nucleolus. The *cytoplasm* is enclosed in

a delicate cell membrane which may be nothing more than a surface film of protoplasm but it has a fair degree of tensile strength and is functionally a very important part of the neuron. In appropriately stained sections the cytoplasm contains fine basophile granules which are usually grouped in dense clumps known as *Nissl bodies* or tigroid masses. The size, shape, and arrangement of the Nissl bodies differ with the type of nerve-cell studied. They are much larger in motor than in sensory neurons (Malone, 1913). While they are found in the larger dendrites, the axon and its cone of origin are free from them. The material of which these granules is composed appears to be a product of the nucleus and is perhaps a nucleoproteid. It cannot be seen in the living cell where it is in a state of solution or uniform suspension and it is precipitated in the form of granules by the fixatives used in preparing the tissue for microscopical study.

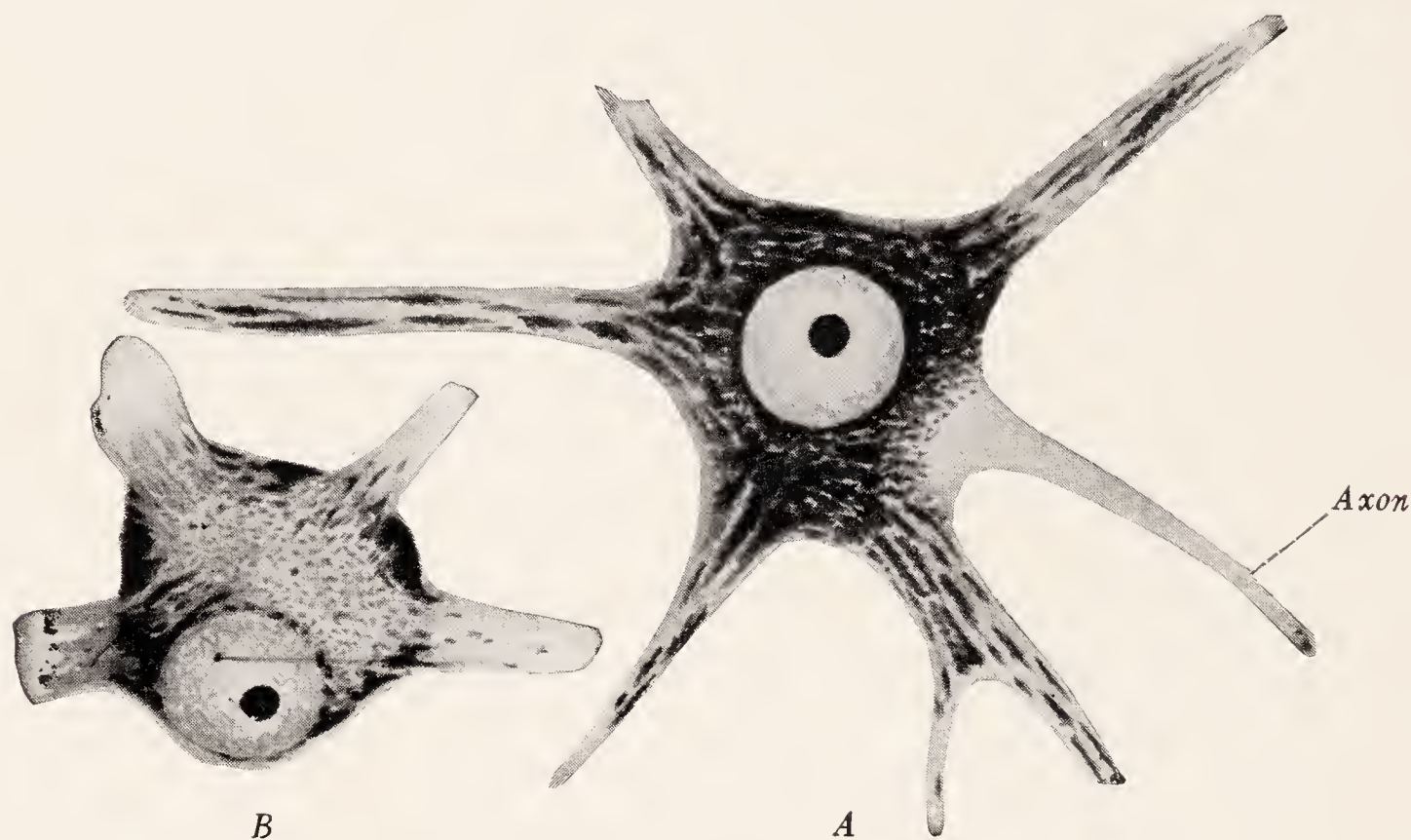

Fig. 26.—Nerve-cells stained with toluidin blue: *A*, From anterior horn of spinal cord of the monkey, shows Nissl bodies in cytoplasm; *B*, from the facial nucleus of a dog, shows a partial disappearance of the Nissl bodies (chromatolysis) resulting from section of the facial nerve. (Schäfer.)

The functional significance of this material is not known but it is thought to be intimately concerned with the metabolic activity of the cell. It is altered as a result of injury to the axons even at a great distance from the cell. As a result of this alteration the tigroid material is not precipitated in the normal manner by fixatives and thus the granules are absent from the sections and appear as if they had undergone solution. This reaction of the cell to a lesion of its axon is, therefore, called chromatolysis (Fig. 26, *B*).

The *neurofibrils* are delicate threads which run through the cytoplasm in every direction and extend into the axon and dendrites (Fig. 27). The appearance of the fibrillæ differs according to the technic employed in preparing the tissue for microscopic examination. While in the preparations by Bethe's method the fibrils do not appear to branch or anastomose with each other, those

seen in Cajal preparations divide, and by anastomosing form a true network. This network is present in the cell body; but, as the fibrils extend out into the processes, they become straight and run parallel to each other and to the long axes of the axons and dendrites in which they lie. The neurofibrils can be traced to the terminations of the dendrites and axons. Their function is not known; but since they can be seen in living nerve fibers, they cannot be regarded as artifacts produced by the reagents used in fixing the tissue (de Rényi, 1929).

Pigment granules are seen in the cytoplasm of some nerve-cells and are of two kinds. Dark brown or almost black particles of melanin are found in the cells of certain regions (substantia nigra and locus cæruleus). Of a different

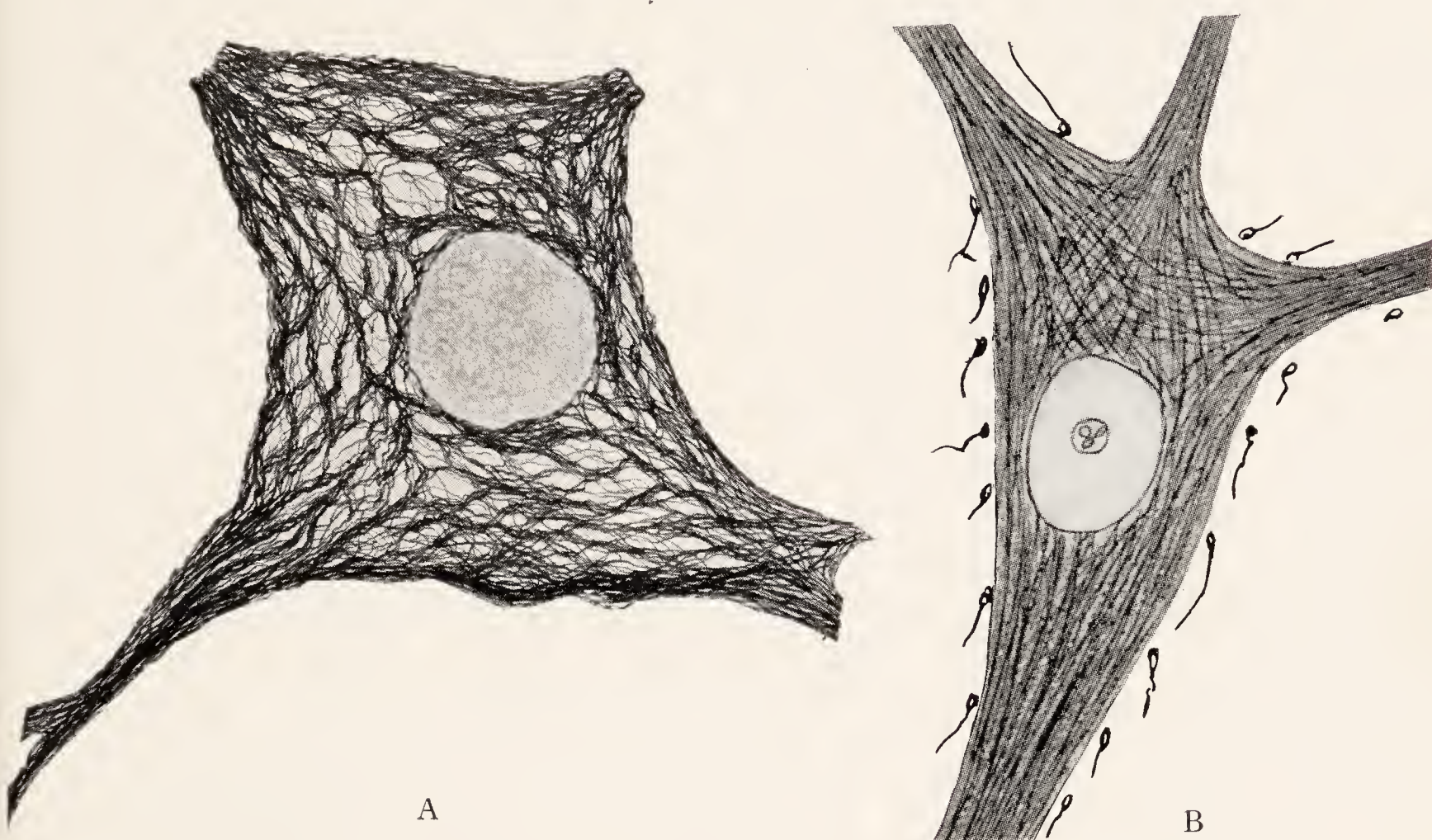

Fig. 27.—A, Neurofibrils in a motor cell of the spinal cord (Maximow-Bloom). B, Neurofibrils in a nerve cell and synapses formed with it by looped endings of terminal branches of axons or boutons terminaux (Cajal).

nature are the yellow or orange colored granules which accumulate in nerve-cells with advancing age. There is no reason to suppose that this pigment serves any useful purpose nor does it appear to interfere in any way with the normal function of the cell.

Other structures such as the internal reticular apparatus of Golgi and mitochondria are present in the cytoplasm (Cowdry, 1932).

Interrelation of Neurons.—In the coelenterates, as we have learned, a single nerve-cell may receive the stimulus and transmit it to the underlying muscle. But in vertebrates the transmission of a nerve impulse to an effector requires a chain of at least two neurons, the impulse passing from one neuron to the next along the chain. One of the most important problems in neurology, there-

fore, is this: How are the neurons related to each other so that the impulse may be propagated from one to the other? The place where two such units come into such functional relation is known as a *synapse*. In a synapse the axon of one neuron terminates on the cell body or dendrites of another. Functional connections are never established between the dendrites of one neuron and the cell body or dendrites of another. In Fig. 28 the axon of a basket cell of the cerebellum is seen giving off collaterals which terminate about and form synapses with the Purkinje cells. Delicate branches of an axon may end on the surface of the cell body or dendrites of another neuron in the form of loops or *boutons terminaux* (Figs. 27, B, and 70). These terminal loops are the most common synaptic endings in the central nervous system.

The processes of one nerve-cell are not directly fused with those of others. On the contrary, *each neuron appears to be a distinct anatomic unit*. At least the



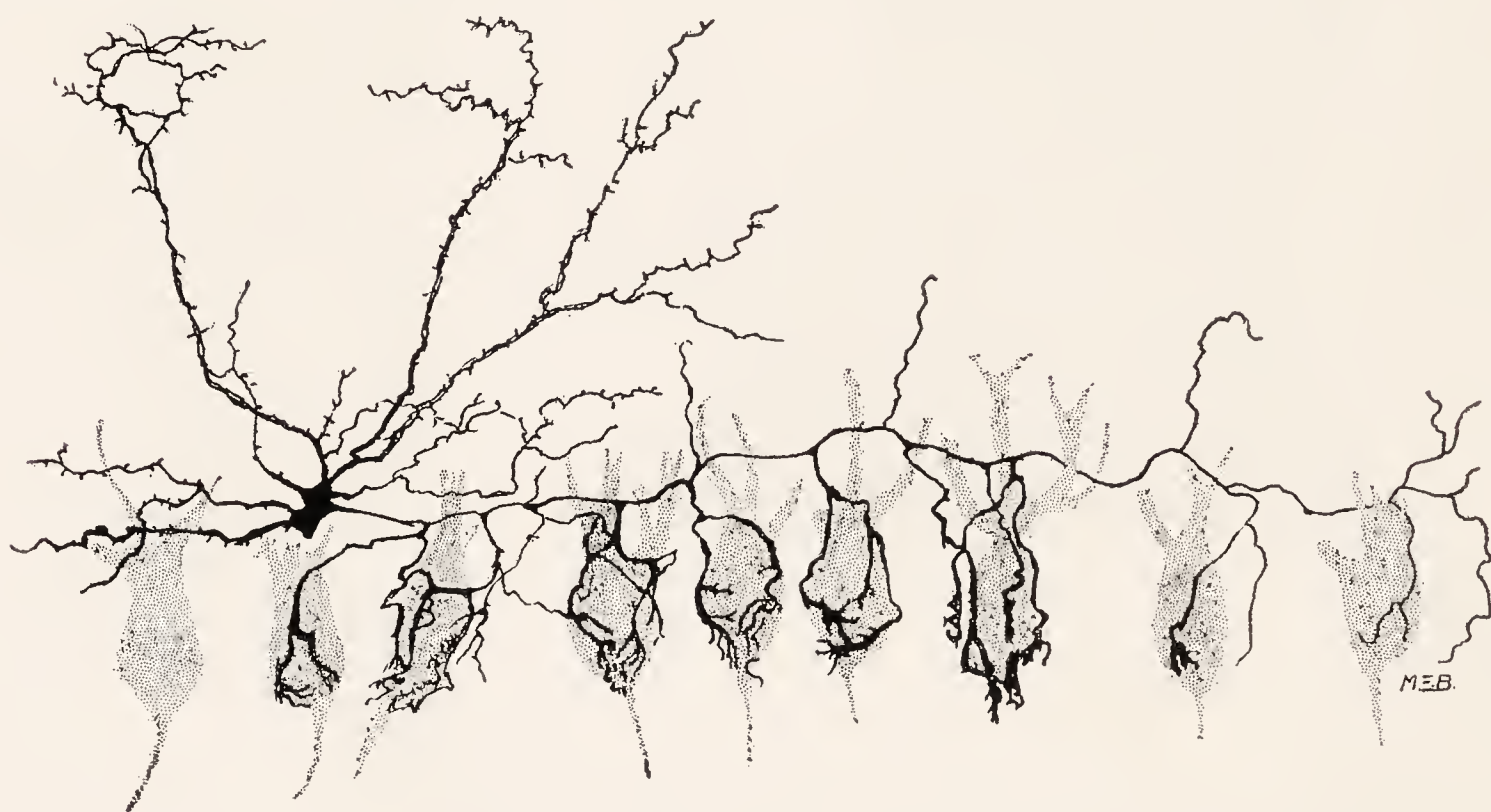

Fig. 28.—Basket cell from the cerebellar cortex of the white rat. The Purkinje cells are indicated in stipple. Branches of the axon of one basket cell form synapses with several Purkinje cells. Golgi method (Cajal).

most detailed study of Golgi and Cajal preparations, in which the finest ramifications of dendrites and axons are stained, has failed to demonstrate a structural continuity between neurons. In especially favorable material it has been shown that an axon and dendrite, entering into the formation of a synapse, are each surrounded by a distinct plasma membrane and that there is no direct protoplasmic continuity (Bartelmez and Hoerr, 1933; Bodian, 1937). Neurofibrils do not pass from one neuron to another. The relation between two neurons at a synapse is one of contact but not of continuity of substance. This conclusion, based primarily on histological evidence, has been strongly reinforced by recent physiological investigations (Eccles, 1936).

Nerve impulses are propagated across the synapse in one direction only, *i. e.*, from the axon to the adjacent cell body or dendrite. As a corollary of this

it is obvious that impulses must travel within the neuron from dendrites to perikaryon and then out along the axon, as indicated by the arrow in Fig. 31.

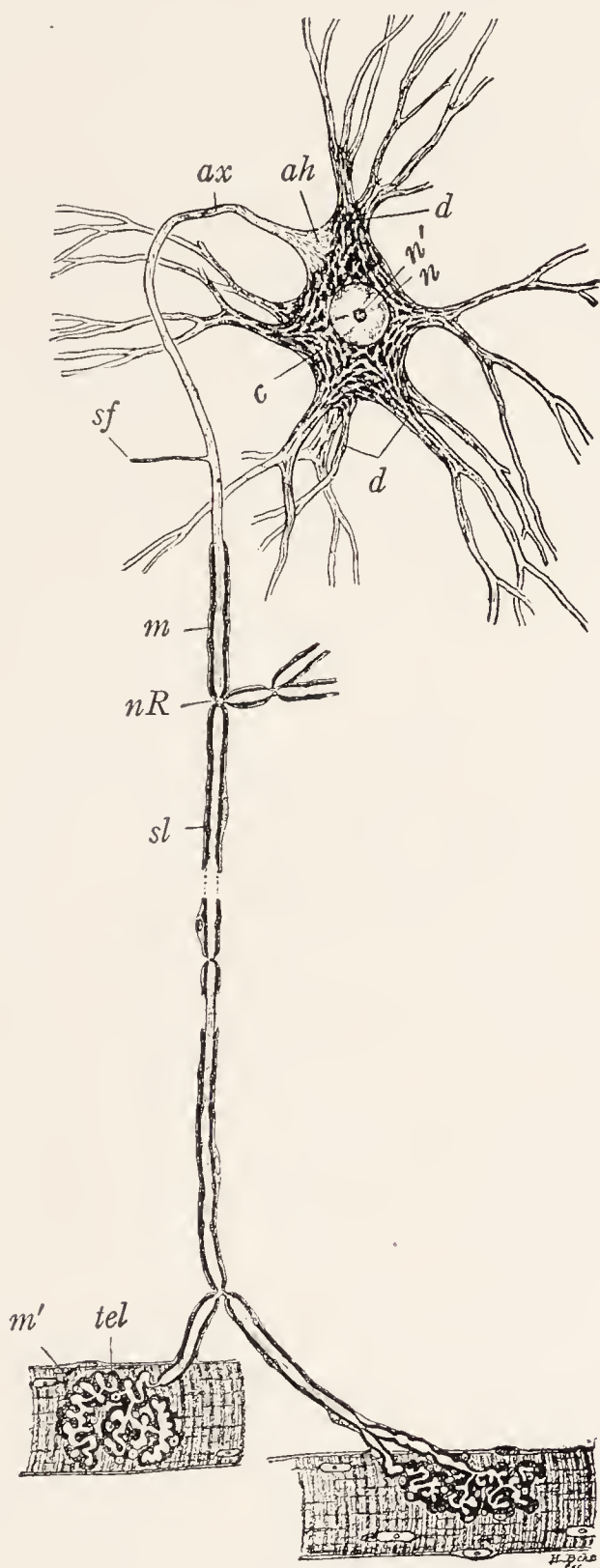

Fig. 29.—Primary motor neuron (diagrammatic): *ah*, Axon hillock; *ax*, axon; *c*, cytoplasm; *d*, dendrites; *m*, myelin sheath; *m'*, striated muscle; *n*, nucleus; *n'*, nucleolus; *nR*, node of Ranvier; *sf*, collateral; *sl*, neurilemma; *tel*, motor end-plate. (Barker.)

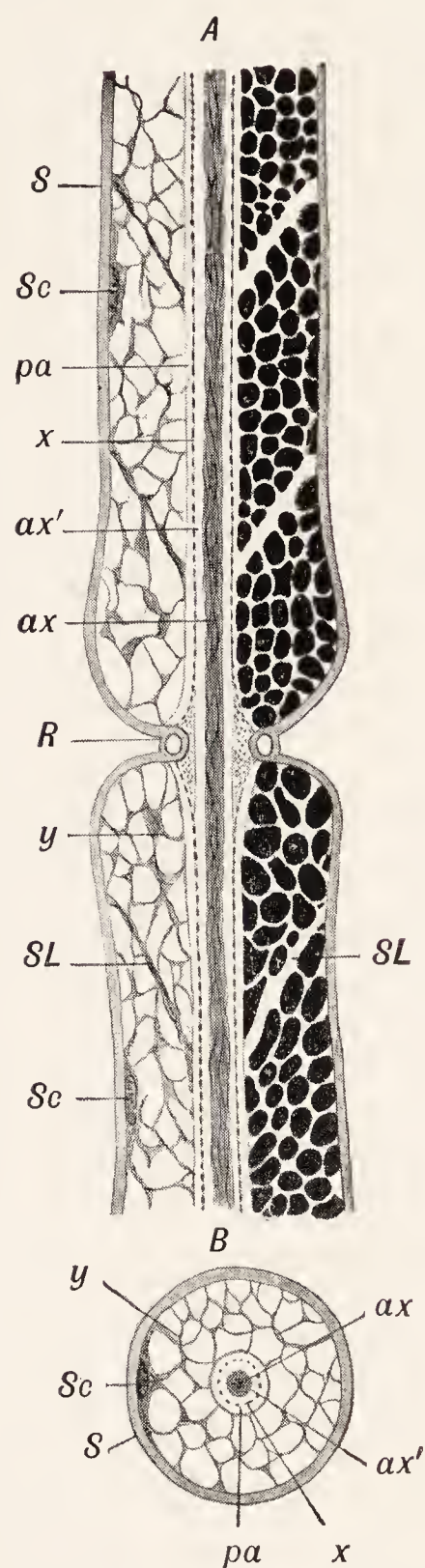

Fig. 30.—Myelinated nerve-fiber in *A*, longitudinal and *B*, transverse section (diagrammatic). On one side of the longitudinal section the myelin is black as after osmic acid fixation. Elsewhere the protoplasmic net, *y*, associated with the cytoplasm of the neurilemma cells, *Sc*, is shown as it appears after the myelin has been dissolved: *ax*, *ax'*, *x*, *pa*, somewhat shrunken axis-cylinder; *SL*, Schmidt-Lantermann cleft; *S*, neurilemma sheath; *R*, node of Ranvier. (Nemiloff, Maximow-Bloom.)

This is known as the *law of dynamic polarity*. The polarity is, however, not dependent upon anything within the neuron itself, but upon something in the nature of the synaptic interval which permits the impulses to travel across it

in one direction only. There are many lines of evidence which show that when once activated a nerve-fiber conducts equally well in either direction. When a motor fiber bifurcates, sending a branch to each of two separate muscles, stimulation of one branch will cause an impulse to ascend to the point of bifurcation, and then descend along the other branch to its motor ending (Fig. 31). This can often be demonstrated in regenerated nerves (Feiss, 1912). The phenomenon of antidromic conduction, *i. e.*, conduction in the direction reverse to the usual one, is also illustrated by dorsal root vasodilation and by the axon reflex (Bayliss, 1918).

Nerve-fibers are axons naked or ensheathed. The structure of a *myelinated peripheral nerve-fiber* is shown in Figs. 29 and 30. The axon or *axis-cylinder* is composed of delicate neurofibrils embedded in a semifluid neuroplasm. It is surrounded by a relatively thick *myelin sheath* and a nucleated membranous

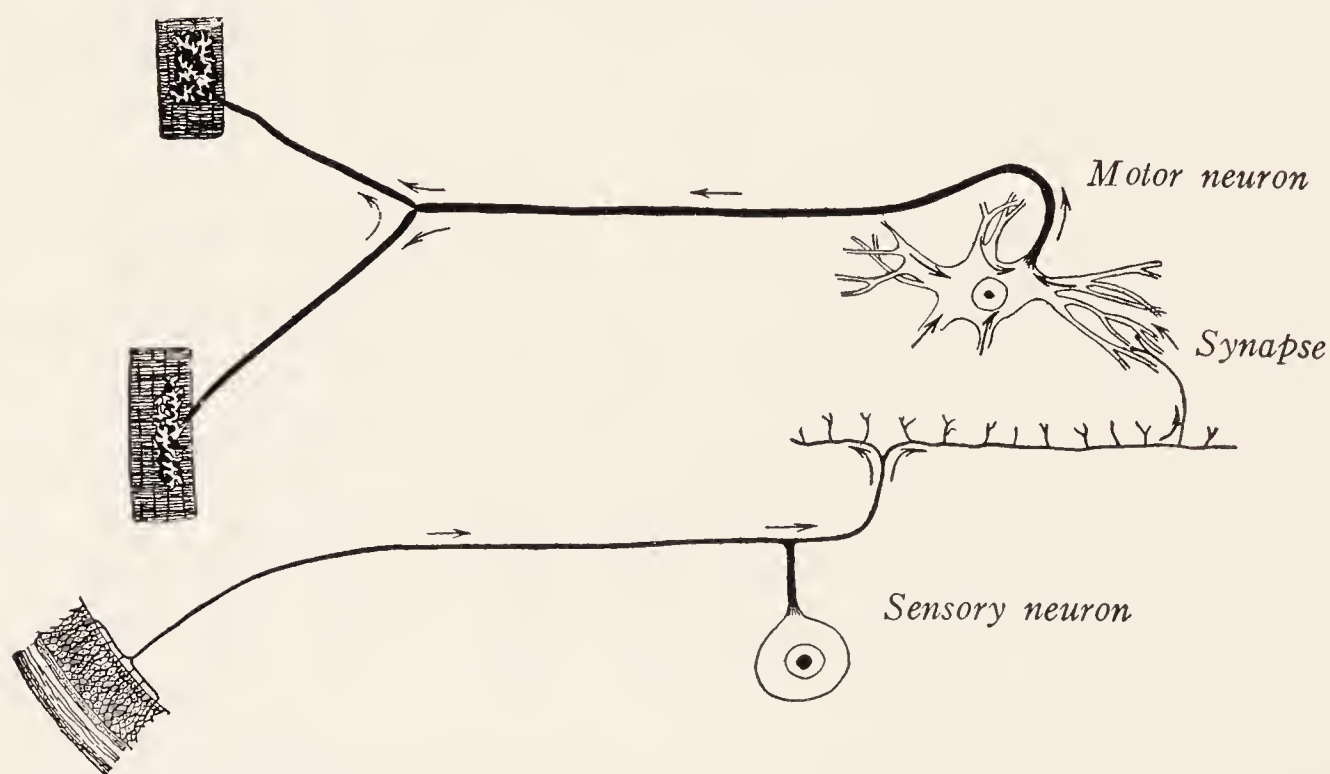

Fig. 31.—Diagram of a reflex arc to illustrate the law of dynamic polarity. The arrows indicate the direction of conduction.

neurilemma sheath. The myelin sheath consists of a fatty substance, myelin, supported by a reticulum. This net may perhaps be derived from the cytoplasm of the neurilemma cells or it may be a coagulation product developed during fixation. Thickened parts of the reticulum appear to correspond to the narrow clefts (Schmidt-Lantermann) that pass at irregular intervals obliquely through the myelin sheath. The highly refractive myelin gives to the myelinated fibers a whitish color. This sheath is interrupted at regular intervals by constrictions in the nerve-fiber known as the nodes of Ranvier. The constrictions are produced by a dipping in of the neurilemma sheath toward the axon, which runs without interruption through the node. The part of a fiber between two nodes is an internodal segment, and each such segment possesses a nucleus which is surrounded by a small amount of cytoplasm and lies just beneath the neurilemma. The latter is a thin membranous outer covering for the fiber. Each segment of the neurilemma sheath, together with the cell which lies beneath, is the product

of a single sheath cell of ectodermal origin. Fibers such as have just been described are found in the cerebrospinal nerves, and give these their white glistening appearance.

The *myelinated fibers of the brain and spinal cord* differ from those of the peripheral nerves in the absence of neurilemma sheaths, sheath cells, and nodes of Ranvier. Instead there is an investment of neuroglia fibers and nuclei. It has been suggested that oligodendroglia cells may be concerned in the development of the myelin sheaths.

Unmyelinated fibers are of two kinds, namely, Remak's fibers and naked axons. The former possess nuclei which may be regarded as belonging to a thin neurilemma. They are found in great numbers in the sympathetic nervous system, and many of the fine afferent fibers of the cerebrospinal nerves also belong to this class (Ranson and Davenport, 1931). Naked axons are especially numerous in the gray matter of the brain and spinal cord, and it may be added that every axon at its beginning from the nerve-cell, as well as at its terminal arborization, is devoid of covering.

By way of summary we may enumerate *four kinds of nerve-fibers*: (1) myelinated fibers with a neurilemma, found in the peripheral nervous system, especially in the cerebrospinal nerves; (2) myelinated fibers without a neurilemma, found in the central nervous system; (3) unmyelinated fibers with nuclei (Remak's fibers), especially numerous in the sympathetic system, and (4) naked axons, abundant in the gray matter of the brain and spinal cord.

The Neuron as a Trophic Unit.—All parts of a cell are interdependent, and a continuous interaction between the nucleus and cytoplasm is a necessary condition for life. Any part which is detached from the portion containing the nucleus will disintegrate. In this respect the nerve-cell is no exception. When an axon is divided, that part which is separated from its cell of origin and therefore from its nucleus dies, while the part still connected with the cell usually survives. The degeneration of the distal fragment of the axon extends to its finest ramifications, but does not pass the synapse nor involve the next neuron. In rare cases a slow atrophy of the secondary neurons may occur.

It must not be supposed, however, that the part of the neuron containing the nucleus remains intact, for as a result of the division of an axon important changes occur in the cell body. The Nissl bodies undergo solution, the cell becomes swollen, and the nucleus eccentric. This phenomenon is known as *chromatolysis*, or the axon reaction, and is illustrated in Fig. 26, *B*. If the changes have been very profound the entire neuron may completely disintegrate; but, as a rule, it is restored to normal again by reparative processes. The nucleus becomes more central, the Nissl bodies reform and usually become more abundant than before, while from the cut end of the axon new sprouts grow out to replace the part of the axon which has degenerated. From what has been said it will be apparent that the nucleus presides over the nutrition of the entire neuron, that the latter responds as a whole to an injury of even a

distant part of its axon, that the changes produced by such a lesion are limited to the neuron directly involved, and that nerve-fibers are unable to maintain a separate existence or to regenerate when their continuity with the cell body has been lost. This is what is meant by the statement that the neuron is the trophic unit of the nervous system.

Degeneration and Regeneration of Nerve-fibers.—As has already been stated, that portion of a divided fiber which has been separated from its cell of origin degenerates. The axon breaks up into granular fragments, the myelin undergoes chemical change and forms irregular fatty globules. Later the degenerated axon and myelin are entirely absorbed. The neurilemma cells of a degenerated peripheral nerve-fiber increase in number, their cytoplasm increases in quantity, and they become united end to end to form nucleated protoplasmic bands or band-fibers. These changes in the nerve-fiber are known as *Wallerian degeneration*.

In *regeneration* new axons grow out from the old ones in the central undegenerated portion of the nerve. These grow into the distal degenerated stump and find their way along the nucleated protoplasmic bands, mentioned above, to the terminals of the degenerated nerve. These band-fibers serve as conduits for the growing axons and from them the new neurilemma sheaths are differentiated. Thus, while the neurilemma cells and the band-fibers derived from them appear to be incapable of developing new nerve-fibers by themselves in the peripheral stump, they play an important part in nerve regeneration in co-operation with the new axons from the central stump (Ranson, 1912; Cajal, 1928). It is important to note that the nerve-fibers of the brain and spinal cord, which, as has been stated before, are devoid of neurilemma sheaths, are incapable of regeneration.

The **neuron concept**, which is based on such facts as have been presented in the preceding paragraphs, was first clearly formulated by Waldeyer in 1891, who was also the first to use the name neuron for the elements under consideration. The neuron doctrine may be summarized as follows:

1. The neuron is the genetic unit of the nervous system—each being derived from a single embryonic cell, the neuroblast.
2. The neuron is the structural unit of the nervous system, a nerve-cell with all its processes. These cellular units remain anatomically separate, *i. e.*, while they come into contact with each other at the synapses there is no continuity of their substance.
3. The neurons are the functional units of the nervous system and the conduction pathways are formed of chains of such units.
4. The neuron is also a trophic unit, as is seen (*a*) in the degeneration of a portion of an axon severed from its cell of origin, (*b*) in the phenomenon of chromatolysis or axon reaction, and (*c*) in the regeneration of the degenerated portion of the axon by an outgrowth from that part of the axon still in contact with its cell of origin.

5. Neurons are the only elements concerned in the conduction of nerve impulses. The nervous system is composed of untold numbers of such units linked together in conduction systems.

We shall next examine some of the simpler chains of neurons to see how they enter into the formation of the conduction pathways.

Neuron-chains.—The simplest functional combination of neurons is seen in the *reflex arc*, and this again in its simplest form is illustrated in Fig. 32. Such an arc may consist of but two neurons, one of which is afferent and conducts toward the spinal cord; the other is efferent and conducts the impulses to the organ of response. The arc consists of the following parts: (1) the receptor, the ramification of the sensory fiber in the skin or other sensory end-organ; (2) the first conductor, which includes both branches of the axon of the spinal ganglion cell; (3) a center including the synapse; (4) the second conductor, which

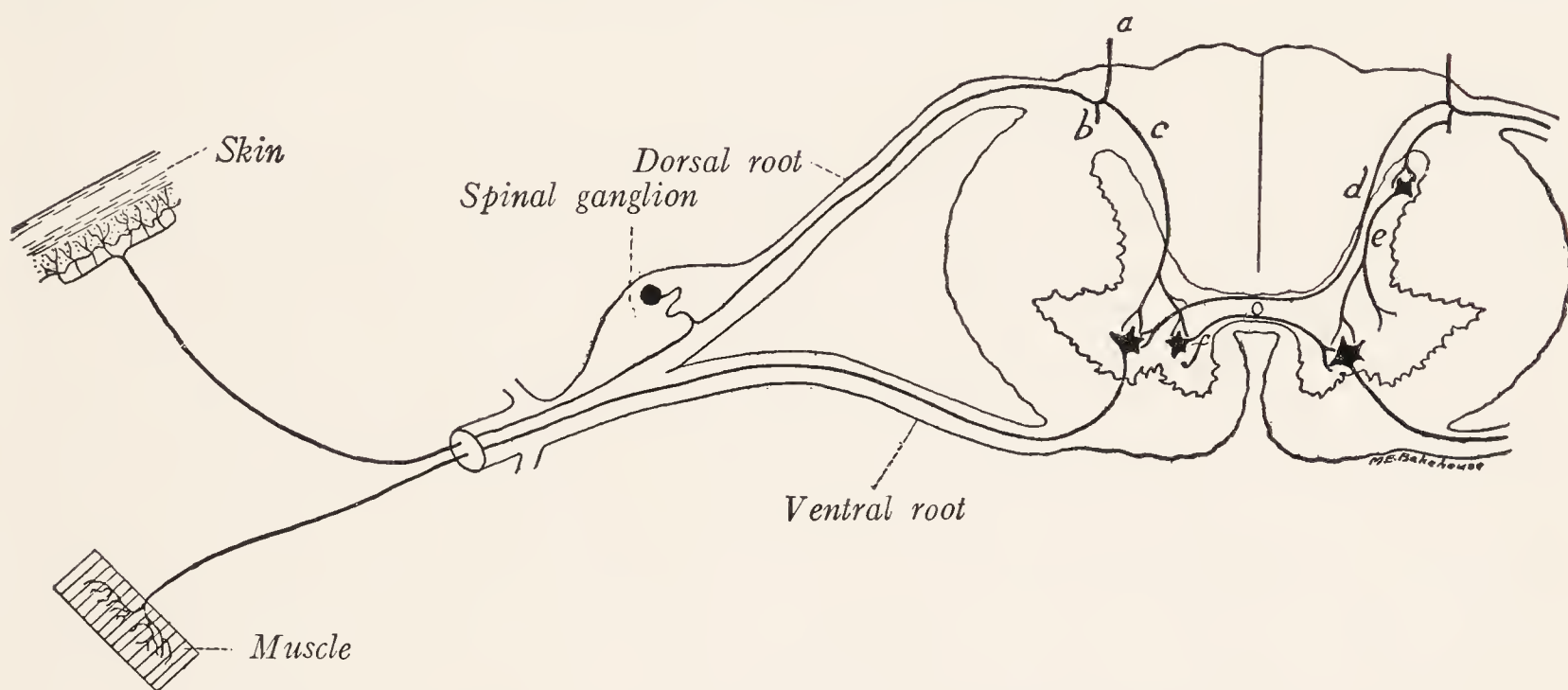

Fig. 32.—Diagrammatic section through the spinal cord and a spinal nerve to illustrate a simple reflex arc; *a*, *b*, *c*, and *d*, branches of sensory fibers of the dorsal roots; *e*, association neuron; *f*, commissural neuron.

includes the entire motor neuron, with its cell body in the anterior gray column and its motor ending on the muscle, and (5) the effector or organ of response, which in this case is a muscle-fiber. A wave of activation, known as the nerve impulse, is developed in the sensitive receptor, travels over the sensory fiber to the synapse where it activates the motor neuron. The resulting impulse travels along the motor fiber to the neuromuscular ending and causes the muscle to contract. There is always a slight delay at the synapse, representing the time required for the new impulse to be generated. Although an impulse never crosses a synapse it is convenient to follow the succession of impulses through a chain of neurons without mentioning the synaptic interruptions. A more common form of reflex arc involves a third, and purely central neuron, as illustrated on the right side of Fig. 32. Such central neurons may have short or long axons. In the latter case they may serve to connect distant parts of the central nervous system with each other. It is to the multiplication of these cen-

tral neurons that we owe the complicated pathways within the mammalian brain and spinal cord.

Pathways through Higher Centers.—A good idea of how the neurons of some of the centers in the brain are related to the primary motor and sensory spinal neurons is given by Fig. 33. It will be seen that many paths are open to an impulse entering the spinal cord by way of a dorsal root fiber. Ignoring the breaks at synapses we say that it can pass (1) by way of a collateral to a primary motor neuron in a two-neuron reflex arc. It may travel over an association neuron, belonging (2) to the same level of the spinal cord, or (3) to other levels, in reflex arcs of three or more neurons each; or (4) it may ascend to the brain along an ascending branch of a dorsal root fiber. Here it may travel over one or more of a number of paths, each consisting of several neurons, and be finally returned to the spinal cord and make its exit by way of a primary motor neuron. The figure illustrates but a few of the possible paths, many of which we shall have occasion to consider in the subsequent chapters.

Even when the most complicated paths through the brain are taken into consideration, the time required for an impulse to travel these paths from receptor to effector is very brief. But it is known that a stimulus to a sensory nerve may initiate a contraction that persists for a minute or more after the cessation of the stimulus. Throughout this period the motor neurons concerned are repeatedly discharging impulses along the motor fibers. Several theories have been offered to account for this prolonged activity. The most satisfactory explanation is offered by a conception of closed self exciting neuron circuits. When once activated by an impulse reaching it along fiber 3 of Fig. 33 the closed circuit, which has been diagrammatically represented at the level of the spinal cord in that figure, would continue to be active, the impulse traveling around the circuit until interrupted by inhibition or fatigue. Each time neuron A was activated it would in turn activate the next neuron in the circuit and at the same time send an impulse to the primary motor neuron B, thus providing for continued activity in the muscle. The conception of closed circuits as an explanation for long continued activity in the central nervous system is quite new (Ranson and Hinsey, 1930). It has been put on a firm foundation by Lorente de Nó (1933) and has won wide recognition (Eccles, 1936).

The central nervous system can no longer be regarded as organized on the basis of a telephone exchange for the shunting of incoming impulses into the proper outgoing paths. This function it does perform but that is not all. It is capable of an independent activity of its own. The goldfish brain, dissected free from the body, continues a rhythmical activity corresponding in tempo with the normal gill movements. This activity is probably located in the respiratory center. The waves of electrical potential, which travel over the cerebral cortex in man and animals, are independent of incoming sensory impulses. To explain such phenomena it has been assumed that neurons are endowed with the capacity for spontaneous rhythmical activity (Adrian and Buytendijk, 1931; Adrian and

Matthews, 1934; Gerard, Marshall and Saul, 1936). Whatever one may think of this explanation, the existence of activity in the central nervous system which continues without reinforcement from incoming impulses cannot be doubted. It is quite possible that such sustained rhythmic activity may be explained on the basis of conduction in closed self-exciting neuron chains (Eccles, 1936).

For an incoming impulse a variety of paths are open, one or more of which may be taken according to the momentary resistance of each. There is reason to believe that the resistance interposed by a synapse may vary from moment

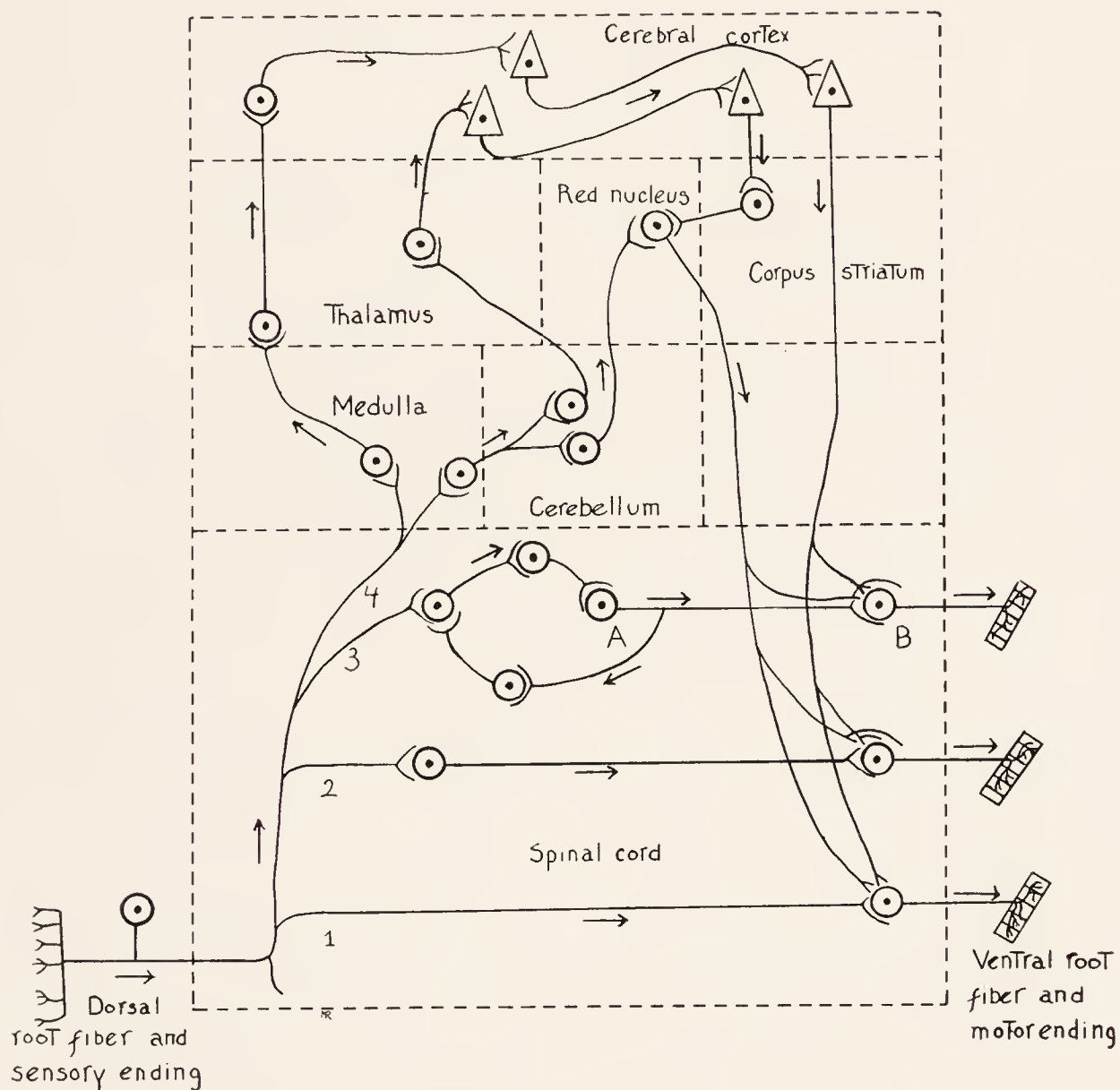

Fig. 33.—Diagram representing some of the conduction paths through the mammalian central nervous system. An elaborate system of central or association neurons furnishes a number of alternative paths between the primary sensory and motor neurons. At the level of the spinal cord a closed neuron circuit is illustrated. (Redrawn and modified from Bayliss.)

to moment, according to the physiologic state of the neurons involved. It is therefore not necessary that every impulse entering by a given fiber shall travel the same path within the central nervous system nor produce the same result. The pathways themselves are, however, more or less fixed, and depend upon the structural relations established among the neurons. Many of these synaptic connections are formed before birth, follow an hereditary pattern, and are approximately the same for each individual of the species. In the child these are illustrated by the nervous mechanisms involved in breathing and swallowing, which are perfect at birth. The newly hatched chick is able to run

about and pick up food, acts which are dependent on nervous connections already established according to hereditary pattern. In man and to a less extent in other mammals the nervous system continues to develop long after birth. This postnatal development is influenced by the experience of the individual and is more or less individual in pattern. It is probable "that in certain parts of the nervous mechanism new connections can always be established through education" (Edinger, 1911).

The neurons which make up the nervous system of an adult man are therefore arranged in a system the larger outlines of which follow an hereditary pattern, but many of the details of which have been shaped by the experiences of the individual.

NEUROGLIA

Delicate strands of connective tissue penetrate the central nervous system along the blood vessels but the chief supporting tissue of the brain and spinal cord is of an entirely different nature, a special tissue called *neuroglia*. Under

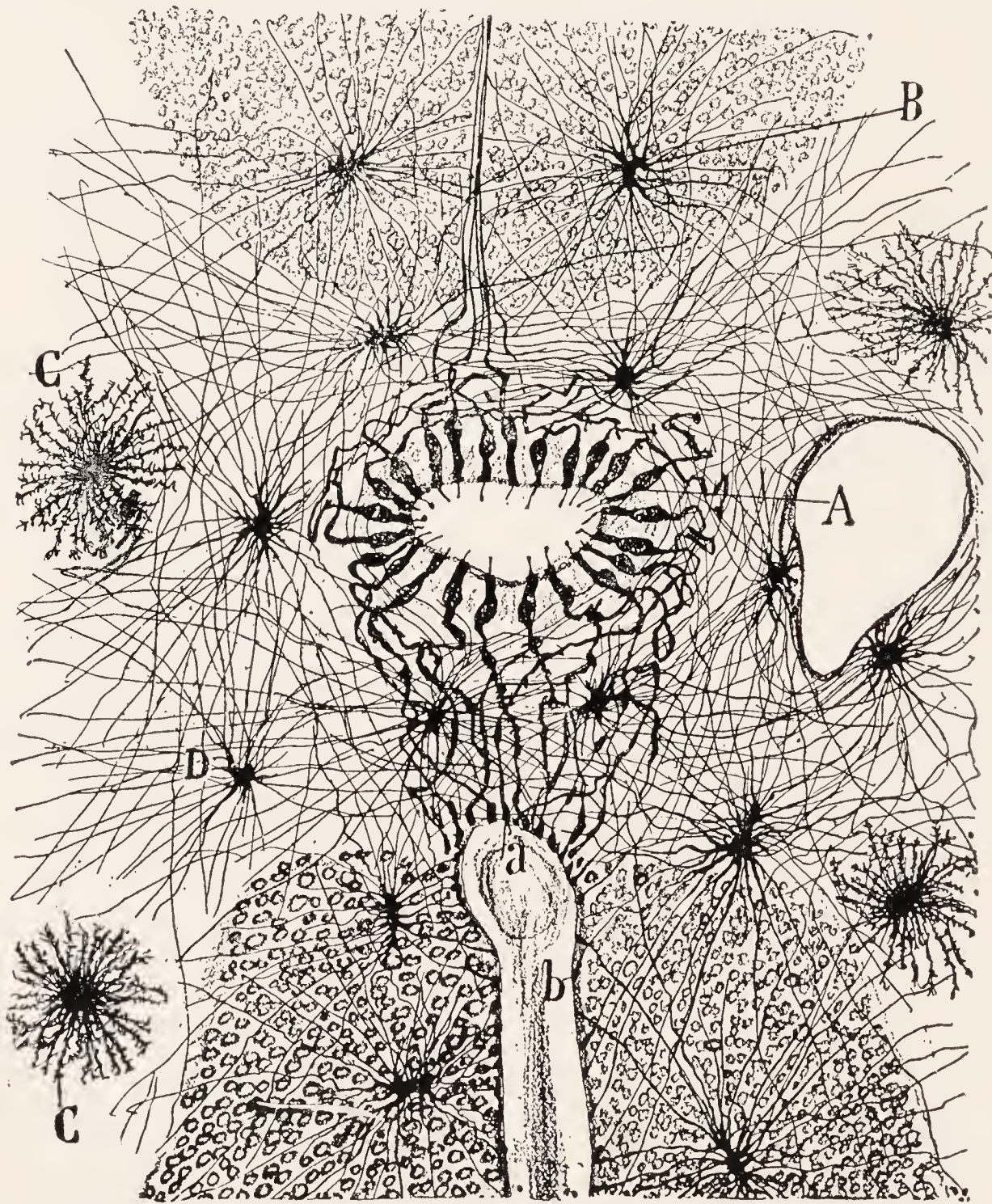

Fig. 34.—Ependyma and neuroglia in the region of the central canal of a child's spinal cord: A, Ependymal cells; B and D, fibrous astrocytes; C, protoplasmic astrocytes. Golgi method. (Cajal.)

this heading may be included: ependyma, neuroglia proper, including astrocytes and oligodendroglia, and microglia. Some authors also include under this heading the sheath and satellite cells of the peripheral nerves and ganglia.

The *ependyma* forms a single layer of columnar epithelial cells lining the ventricles of the brain and central canal of the spinal cord (Fig. 34). The cilia which project from the free surface in the embryo are almost entirely lost in the adult. From the base of the cell projects a long slender process which at one stage of embryonic development reached and was attached to the external limiting membrane. Some of these processes retain this attachment at the bottom of the anterior median fissure of the spinal cord in the adult. The cuticulæ of the ependymal cells form the internal limiting membrane.

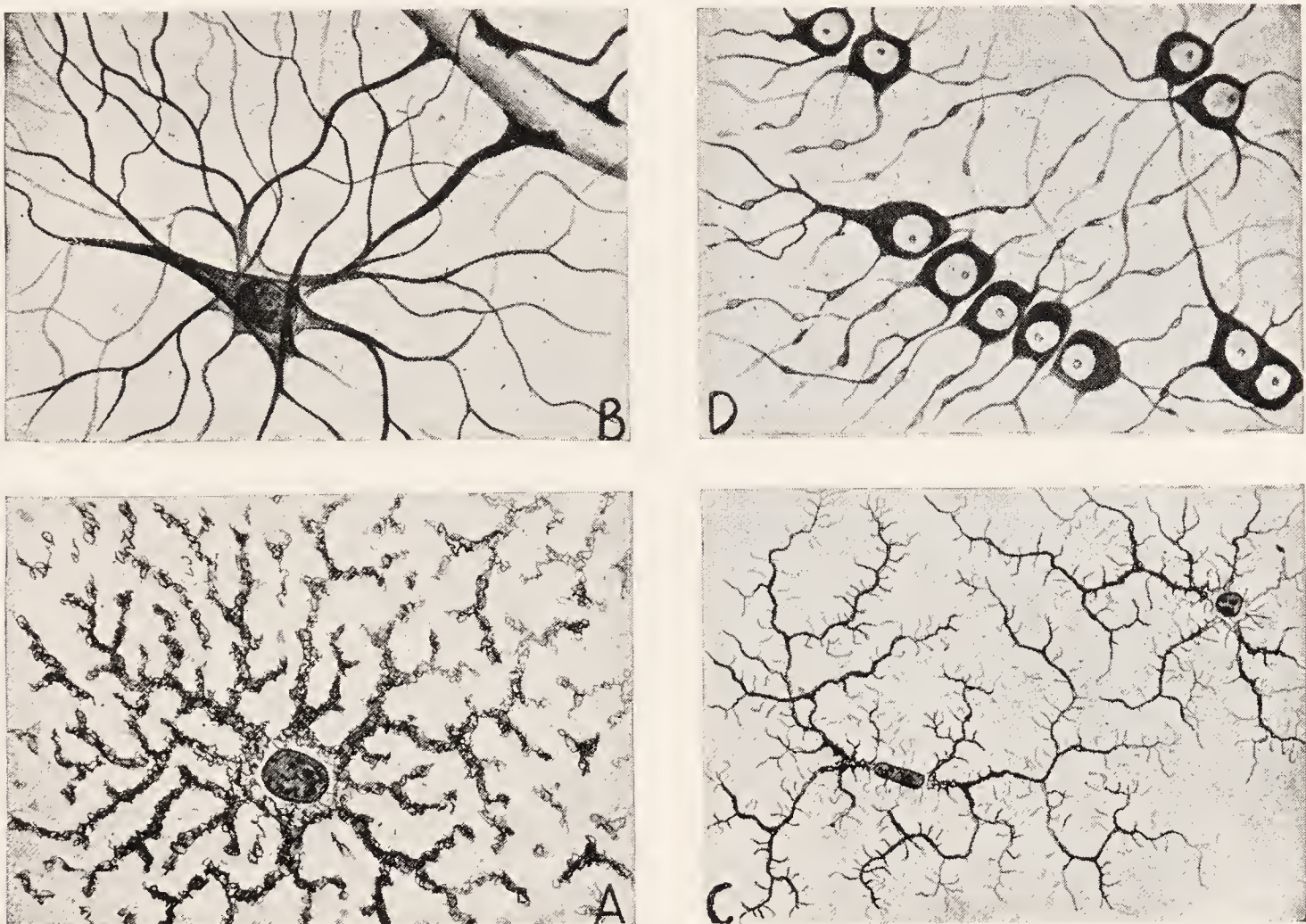

Fig. 35.—Interstitial cells of the central nervous system: *A*, Protoplasmic neuroglia; *B*, fibrous neuroglia; *C*, microglia; *D*, oligodendroglia. (After Rio Hortega.)

Neuroglia in the restricted sense includes protoplasmic astrocytes, fibrous astrocytes and oligodendroglia. *Protoplasmic astrocytes* are found in the gray matter of the brain and spinal cord. They are characterized by their numerous freely branching protoplasmic processes, which give them the characteristic appearance because of which they are often called mossy cells (Figs. 34, *C*; 35, *A*). *Fibrous astrocytes*, found chiefly in the white matter, differ from the preceding because of their long unbranched fibers. These run through the cytoplasm, project from the cell bodies in every direction and give them an appearance which has earned the name spider cells (Figs. 34, *D*; 35, *B*). Both types of astrocytes are attached to blood vessels by one or more processes that terminate in perivascular feet (Fig. 35, *B*). *Oligodendroglia* cells are smaller than the

astrocytes. Their processes, which are few in number, are slender and relatively free from branches (Fig. 35, *D*). They are found in the white substance in rows between the nerve-fibers, which are partly invested by their processes and in the gray matter, closely applied as satellites to the nerve-cells. Others both in the gray and white matter lie with their cell bodies resting on small blood vessels. It is not likely that oligodendrocytes offer much mechanical support for the nervous elements and it has been suggested that their function is chiefly a metabolic one, that they regulate the formation of myelin and act as intermediary agents in the exchange of metabolic products between ganglion cells and brain fluids.

The *pia-glial membrane* which encloses the brain and spinal cord is composed of a condensation of neuroglia attached to the deep surface of the pia. Many astrocytes send processes considerable distances to terminate in expansions

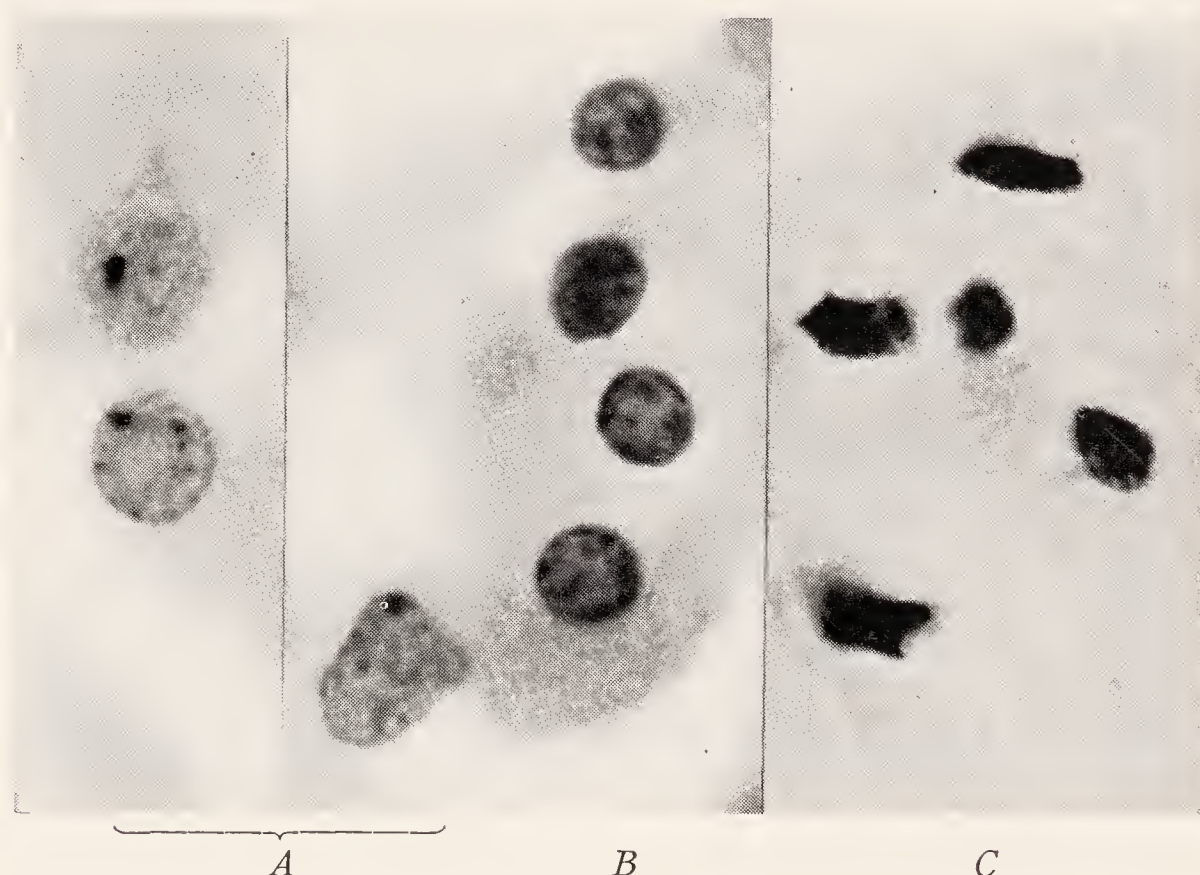

Fig. 36.—Nuclei of astrocytes (*A*), oligodendroglia (*B*), and microglia (*C*). Stained with cresyl violet. Photographs by Weil.

beneath the pia and there are numerous small astrocytes closely applied to its under surface. The pia-glial membrane accompanies the blood vessels into the brain and spinal cord forming tubular channels within which the vessels run.

Microglia cells of mesodermal origin are found in both the gray and white matter. They are very small and, while the majority are multipolar, some are distinctly bipolar (Fig. 35, *C*). From the scanty cytoplasm surrounding the nucleus arise two, three or more spiny frequently branching processes. It is doubtful if microglia cells have any important function under normal conditions, but when nervous tissue is damaged they assume the rôle of scavenger cells (compound granular corpuscles or gitter cells).

In preparations stained with the basic dyes the nuclei of the different types of cells can be easily distinguished. The nerve-cells have large, lightly staining vesicular nuclei with large round nucleoli (Fig. 26). The nuclei of astrocytes are

about the size of those found in small nerve-cells. They are irregularly oval, stain lightly and contain granules of chromatin but no nucleolus (Fig. 36, *A*). Oligodendroglia nuclei are smaller than those of astrocytes and stain much darker (Fig. 36, *B*). The nuclei of microglia cells are the smallest and most darkly stained. They may be round, oblong, triangular or curved like a "C" (Fig. 36, *C*).

CHAPTER V

THE SPINAL NERVES

WE have had a glance at the earliest beginnings of a nervous system in the animal series and learned something of its biologic significance. We have traced briefly its development in the mammalian embryo, and become familiar with its chief subdivisions. We have studied the microscopic units of which it is composed, learning something of their development, structure, and function. With this information we are prepared to take up a more detailed study of the various subdivisions of the system.

Subdivisions of the Nervous System.—The most convenient and logical classification of the parts of the nervous system is that which emphasizes the distinction between the central organs and those peripheral portions which are concerned chiefly in conducting impulses to and from the central organs, as follows:

The central nervous system:

Brain,
Spinal cord.

The peripheral nervous system:

Cerebrospinal nerves:
Cranial nerves,
Spinal nerves.

The sympathetic nervous system.

The anatomic relationships of these subdivisions in man are illustrated in Figs. 37 and 38. The brain lies within and nearly fills the cranial cavity. It is continuous through the foramen magnum with the spinal cord, which occupies but does not fill the vertebral canal. From the brain arises a series of nerves usually enumerated as twelve pairs and known as cranial or cerebral nerves; while thirty-one pairs of segmentally arranged spinal nerves take origin from the spinal cord.

Branches of the cerebrospinal nerves reach most parts of the body. They are composed of afferent fibers, which receive and carry to the central nervous system sensory impulses produced by external or internal stimuli, and of efferent fibers, which convey outgoing impulses to the organs of response. It is through the central nervous system that the incoming impulses find their way into the proper outgoing paths. To bring about this shunting of incoming impulses into the appropriate efferent paths requires the presence of untold numbers of central or association neurons, and it is of these that the central organs—brain and spinal cord—are chiefly composed.

Many authors employ a classification which emphasizes the distinction between the *cerebrospinal nervous system*, composed of the brain and spinal cord with their associated nerves, and the *sympathetic nervous system*. But this usage

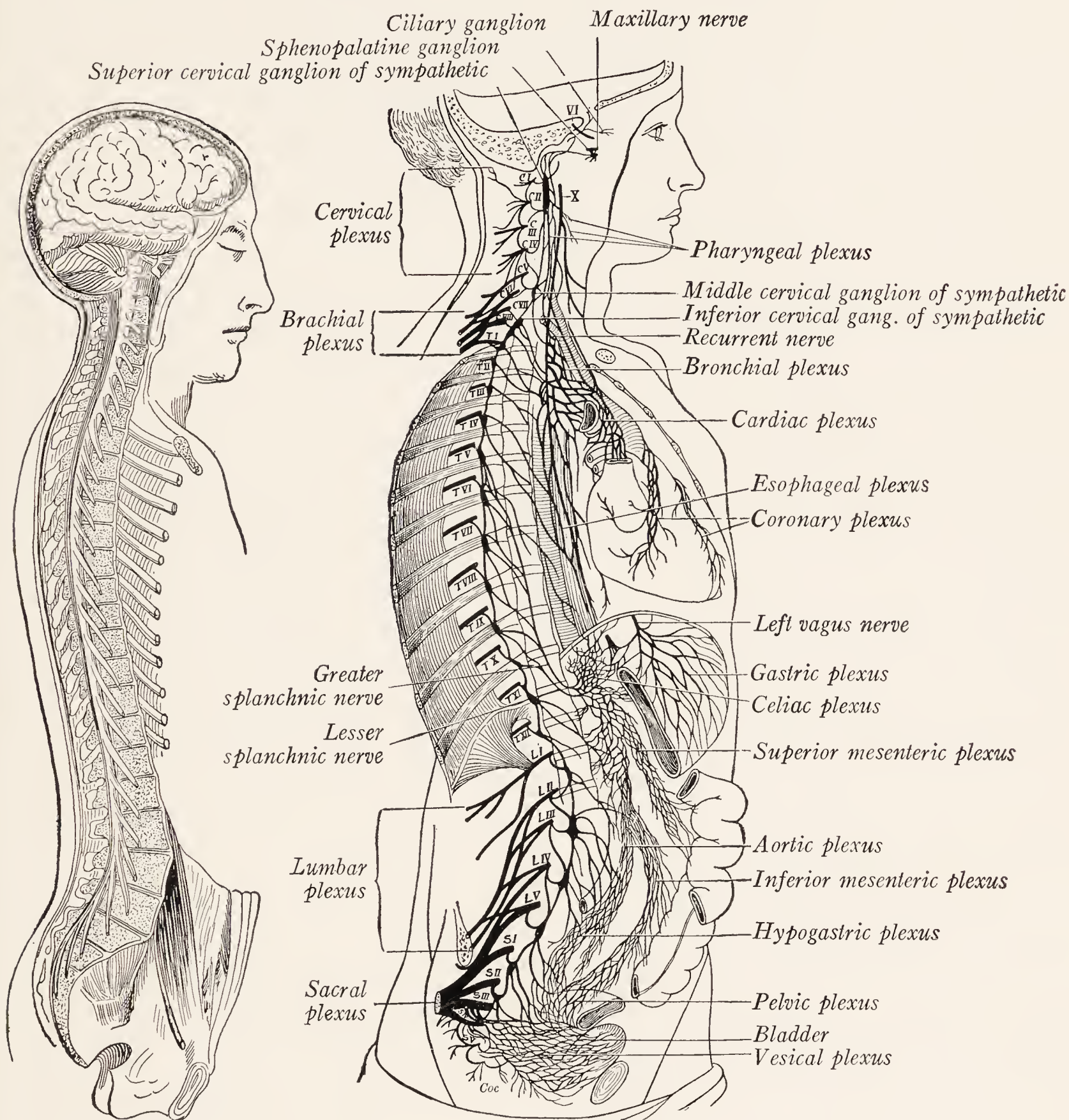

Fig. 37.

Fig. 38.

Fig. 37.—General view of the central nervous system, showing the brain and spinal cord *in situ*. (Bourgery, Schwalbe, van Gehuchten.)

Fig. 38.—Diagram of the sympathetic nervous system and its connections with the cerebrospinal nerves. (Schwalbe, Herrick.)

has the disadvantage that it is likely to engender an entirely false notion of the independence of the sympathetic system.

The spinal nerves take origin from the spinal cord within the vertebral canal and make their exit from this canal through the corresponding intervertebral

foramina. As component parts of such a nerve there may be recognized a ventral and a dorsal ramus, a ventral and a dorsal root, and associated with the latter a spinal ganglion. The fibers of the ventral root have their cells of origin within the spinal cord and are distributed through both ventral and dorsal rami. Since they conduct impulses from the spinal cord they are known as efferent or motor fibers. The sensory or afferent fibers of the dorsal roots and spinal nerves arise from cells located in the spinal ganglia. These fibers also are distributed through both ventral and dorsal rami (Fig. 41).

Metamerism.—That the spinal nerves are segmentally arranged, a pair for each metamere, is readily appreciated in the case of the typical body segments of the thoracic region. Here it is obvious that a nerve supplies the corresponding dermatome and myotome, or in the adult the skin and musculature of its own segment. While the *thoracic nerves* retain this primitive arrangement in the adult, the distribution of fibers from the other spinal nerves is complicated by the development of the limb buds and by the shifting of myotomes and dermatomes during the development of the embryo.

Opposite the attachment of the limb buds the ventral rami of the corresponding nerves unite to form flattened plates, and from these plates the *brachial* and *lumbosacral plexuses* are developed. Within these plexuses the fibers derived from a number of ventral rami are intermingled in what appears at first to be hopeless confusion. Each nerve which extends from these plexuses into the limbs carries with it fibers from more than one spinal nerve. To determine the exact distribution of the fibers from each segmental nerve has been a very difficult problem, in the elucidation of which the work of clinical neurologists has been of the first importance. A study of the paralyses and areas of anesthesia, resulting from lesions involving one or more nerve roots within the vertebral canal, has contributed much toward its solution.

Sherrington (1894) attacked the problem of the distribution of the *sensory fibers* by experimental methods on cats and monkeys. He found that section of a single dorsal root did not cause complete anesthesia anywhere, and attributed this result to an overlapping of the areas of distribution of adjacent spinal nerves. Next, selecting a particular dorsal root for study, he cut two or three roots both above and below it. The zone in which sensation still existed and which was surrounded by an area of anesthesia represented the cutaneous field of that particular root. He found that each "*sensory root field*" overlapped those of adjacent roots (Fig. 39). In the thoracic region each such field has the shape of a horizontal band wrapping half-way around the body from the middorsal to the midventral lines (Fig. 40).

Sherrington also found that, although in the plexuses associated with the innervation of the extremities each segmental nerve contributes sensory fibers to two or more peripheral nerves, the cutaneous distribution of these fibers is not composed of disjointed patches, but forms a continuous field running approximately parallel to the long axis of the limb. The general arrangement of these

sensory root fields in man is indicated on the right side of Fig. 40. On the opposite side is indicated the distribution of the cutaneous nerves. It will be

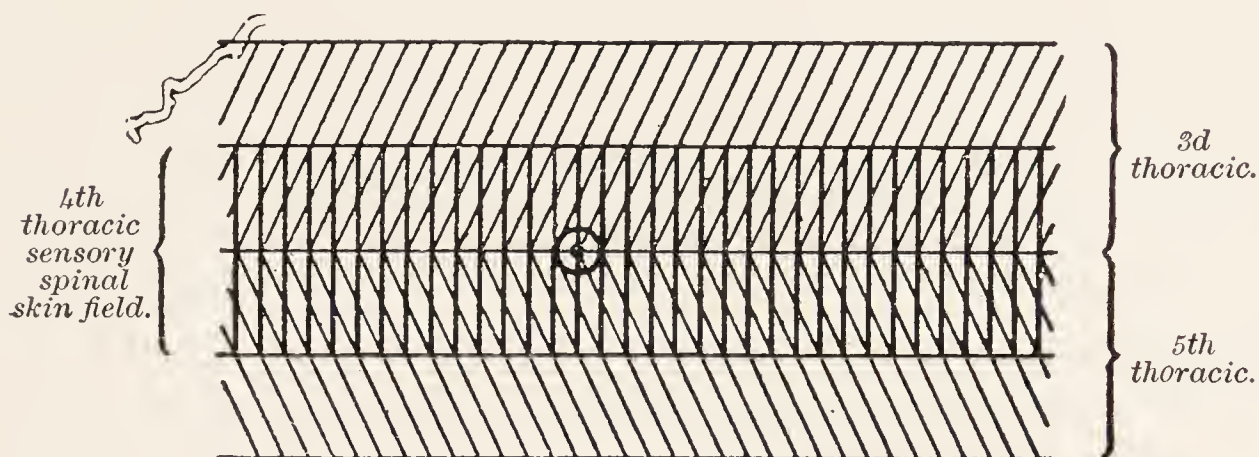

Fig. 39.—Diagram of the position of the nipple in the sensory skin fields of the fourth, third, and fifth thoracic spinal roots. The overlapping of the cutaneous areas is represented. (Sherrington.)

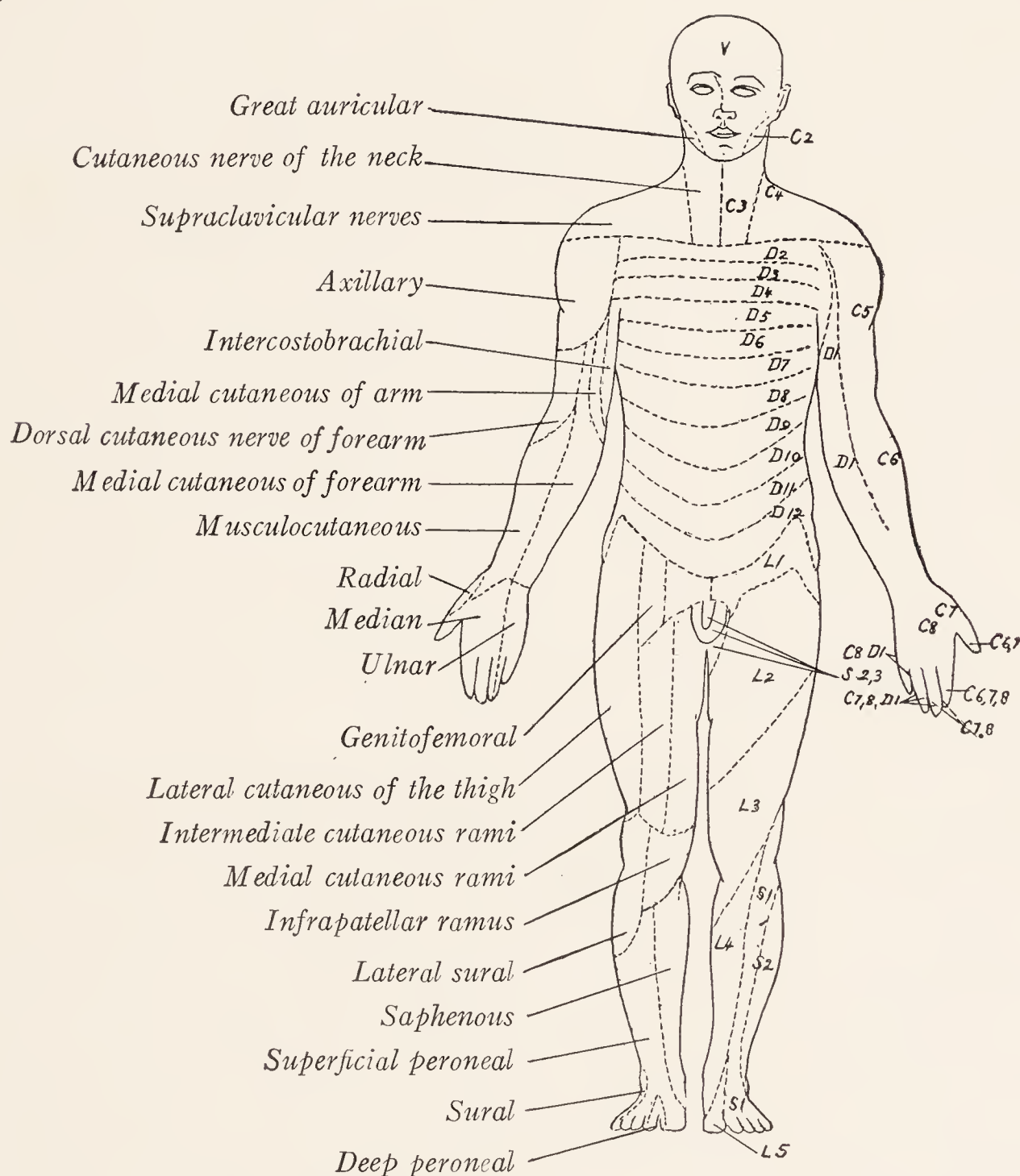

Fig. 40.—Sensory root fields on the right, contrasted with the areas of distribution of cutaneous nerves on the left.

seen that in the extremities there is no correspondence between the areas supplied by these peripheral nerves and those supplied by the individual dorsal

roots. It will also be evident that the fibers of a given dorsal root reach the corresponding sensory root field by way of more than one cutaneous nerve. A knowledge of the cutaneous distribution of the various nerve roots is of great importance in enabling the clinician to determine the level of a lesion of the spinal cord or nerve roots within the vertebral canal.

In the same way the shifting of muscles during embryonic development has been accompanied by corresponding changes in the spatial distribution of the *motor fibers*. A familiar example is furnished by the diaphragm, the musculature of which is derived from cervical myotomes and which in its descent carries with it the phrenic nerve. This explains the origin of the phrenic from the third, fourth, and fifth cervical nerves.

If, as seems probable, the musculature of the extremities has not developed along metameric lines, there can be no true metamerism of the motor nerves to the limbs (Streeter, 1912). Yet the fibers from each ventral root are distributed in a very orderly manner. As is indicated in the table on page 80, almost every long muscle receives fibers from two or more ventral roots. It will be apparent that the muscles of the trunk are innervated from the roots belonging to the several metameres from the myotomes of which these muscles developed. The table shows in a general way the distribution of the fibers of the several ventral roots.

Functional Classification of Nerve-fibers.—Many years ago Sir Charles Bell (1811, 1844) showed that the dorsal roots are sensory in function and the ventral roots motor; and this has been known since then as Bell's law. He recognized that sensory and motor fibers are distributed to the viscera as well as to the rest of the body. But Gaskell (1886) was the first to make a detailed study of the nerve-fibers supplying the visceral and vascular systems. We now recognize in the spinal nerves elements belonging to four functionally distinct varieties, namely, *visceral afferent*, *visceral efferent*, *somatic afferent*, and *somatic efferent* fibers (Fig. 41).

Visceral Components.—The fibers which innervate the visceral and vascular systems, including all involuntary muscle and glandular tissue, possess, as Gaskell (1886) pointed out many years ago, certain distinguishing characteristics. They are all fine myelinated fibers and end in sympathetic ganglia from which the impulses are relayed to involuntary muscles and glands by a second set of neurons (Fig. 41). They are usually designated as *visceral efferent fibers*, and they run by way of the white rami to the sympathetic ganglia. Visceral efferent fibers are present in those spinal nerves which possess white rami, *i. e.*, in all of the thoracic and the first four lumbar nerves (Langley, 1892; Müller, 1909; and Johnson and Mason, 1921). They are also present in the second, third, and fourth sacral nerves through the visceral branches of which they reach the pelvic sympathetic plexuses.

There are also *visceral afferent fibers* distributed to the thoracic and abdominal viscera by way of the white rami from the thoracic and upper lumbar

nerves. These have their cells of origin in the spinal ganglia and are continued through the dorsal roots into the spinal cord (Fig. 41). In addition to the visceral afferent and efferent fibers, which can be followed through the nerve roots into the spinal cord, there are unmyelinated postganglionic visceral efferent fibers which enter the spinal nerves from the sympathetic ganglia by way of the gray rami communicantes. We shall have much more to say about the visceral components of the spinal nerves in the chapter on the Sympathetic Nervous System. In the remaining pages of this chapter we shall confine our attention to the *somatic components*, *i. e.*, to those fibers which innervate the various parts of the body exclusive of the visceral and vascular systems.

Somatic Efferent Components.—The skeletal muscles are innervated by myelinated fibers, which are, for the most part, of large caliber. The axis-

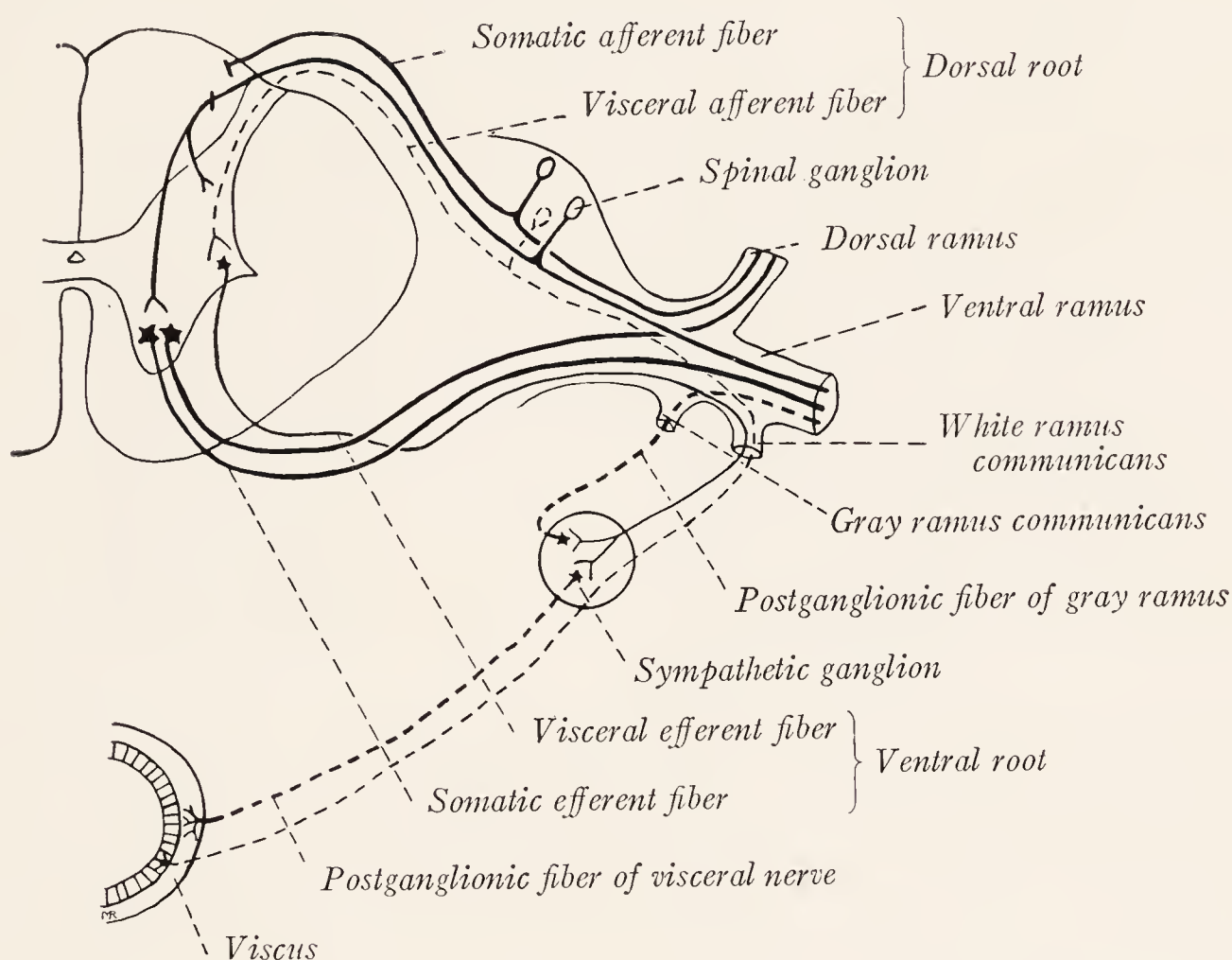

Fig. 41.—Diagrammatic section through a spinal nerve and the spinal cord in the thoracic region to illustrate the chief functional types of peripheral nerve-fibers.

cylinders of these fibers are the axons of cells located in the ventral part of the gray matter of the spinal cord, and they end on the muscle-fibers in special *motor end-plates*. Such a primary motor neuron is illustrated in Fig. 29. A motor fiber undergoes repeated division as it approaches its termination, but each branch retains its myelin sheath until in contact with the muscle-fiber. At this point this sheath terminates abruptly, and the neurilemma becomes continuous with the sarcolemma (Fig. 42). The terminal branches of the axon are short, thick, and irregular. They lie immediately under the sarcolemma in a bed of specialized sarcoplasm containing a number of large clear nuclei. The wave of activation, which travels down an axon as a nerve impulse, is

transmitted through these motor nerve endings to the muscle and initiates a contraction.

The Spinal Ganglia.—Since the afferent fibers in the spinal nerves take their origin from the ganglia on the dorsal roots we shall do well to interrupt for a moment our functional analysis of the spinal nerves and consider the structure of these ganglia.

The spinal ganglia are rather simple structures so far as their fundamental plan is concerned. It has long been known that the typical cells of the mammalian spinal ganglion are *unipolar*. The cell body is irregularly spheric. The axon, which is attached to the perikaryon by an implantation cone, is coiled on itself in the neighborhood of the cell, forming what is known as a glomerulus (Fig. 43, *f*). It then runs into one of the central fiber bundles of the ganglion and divides in the form of a T or Y into two branches, of which one is directed toward

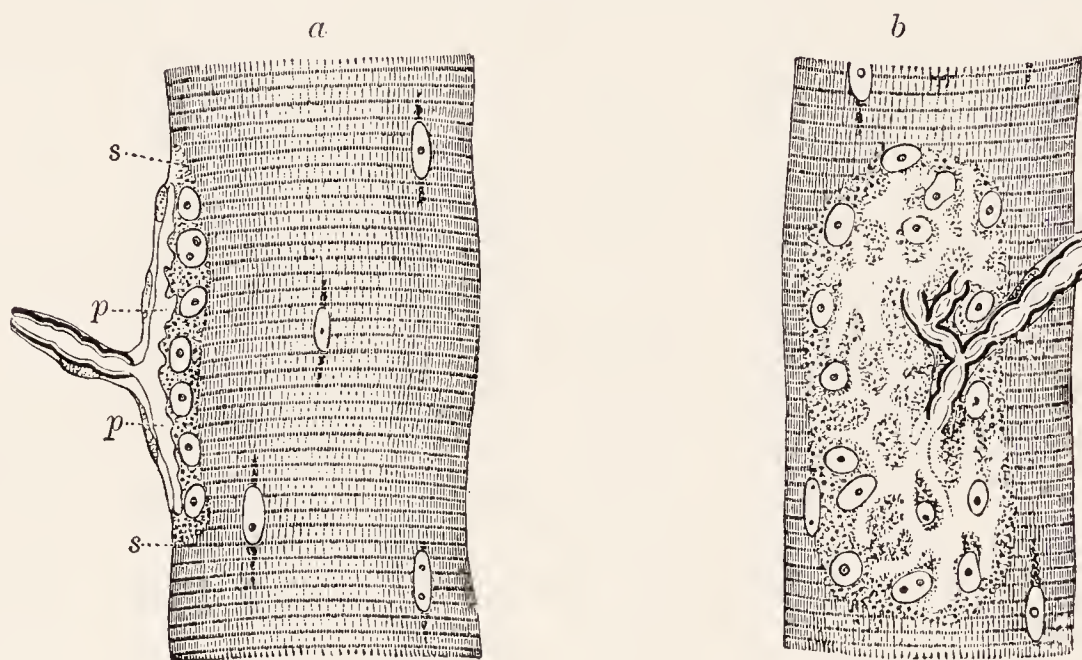

Fig. 42.—Nerve-ending in muscular fiber of a lizard (*Lacerta viridis*). Highly magnified: *a*, End-organ seen in profile; *b*, from the surface; *s*, *s*, sarcolemma; *p*, *p*, expansion of axis-cylinder. Beneath this is granular protoplasm containing a number of large clear nuclei and constituting the “bed” or “sole” of the end-organ. In *b* the expansion of the axis-cylinder appears as a clear network, branching from the divisions of the medullated fiber. (Kühne in Quain’s Anatomy.)

the spinal cord in the dorsal root. The other and somewhat larger branch is directed distally in the spinal nerve. The cells vary greatly in size and the diameter of the axon varies with that of the cell from which it springs. An axon arising from a *large cell* usually forms a very pronounced glomerulus and soon becomes ensheathed with myelin, and this myelin sheath is continued along both branches into which it divides. The branching occurs at a node of Ranvier.

As was originally pointed out by Cajal (1907) and Dogiel (1908) and strongly emphasized by Ranson (1912) the *small cells* of these ganglia give rise to fine unmyelinated fibers. These coil but little near the cell, or the glomerulus may be entirely lacking (Fig. 43, *a*). They divide dichotomously, just as do the myelinated fibers, into finer central and coarser peripheral branches. At the point of bifurcation there is a triangular expansion in place of the constriction so characteristic of a dividing myelinated fiber. It has been shown by

Hatai (1902) and Warrington and Griffith (1904) that the small cells are considerably more numerous than the large cells, though because of their small size they constitute a less conspicuous element.

A few cells retain the *bipolar* form characteristic of all the spinal ganglion cells at an early stage of development (Fig. 22).

The spinal ganglion cells are each surrounded by a *capsule* or membranous sheath with nuclei on its inner surface (Fig. 43, *d, f*) which is continuous with



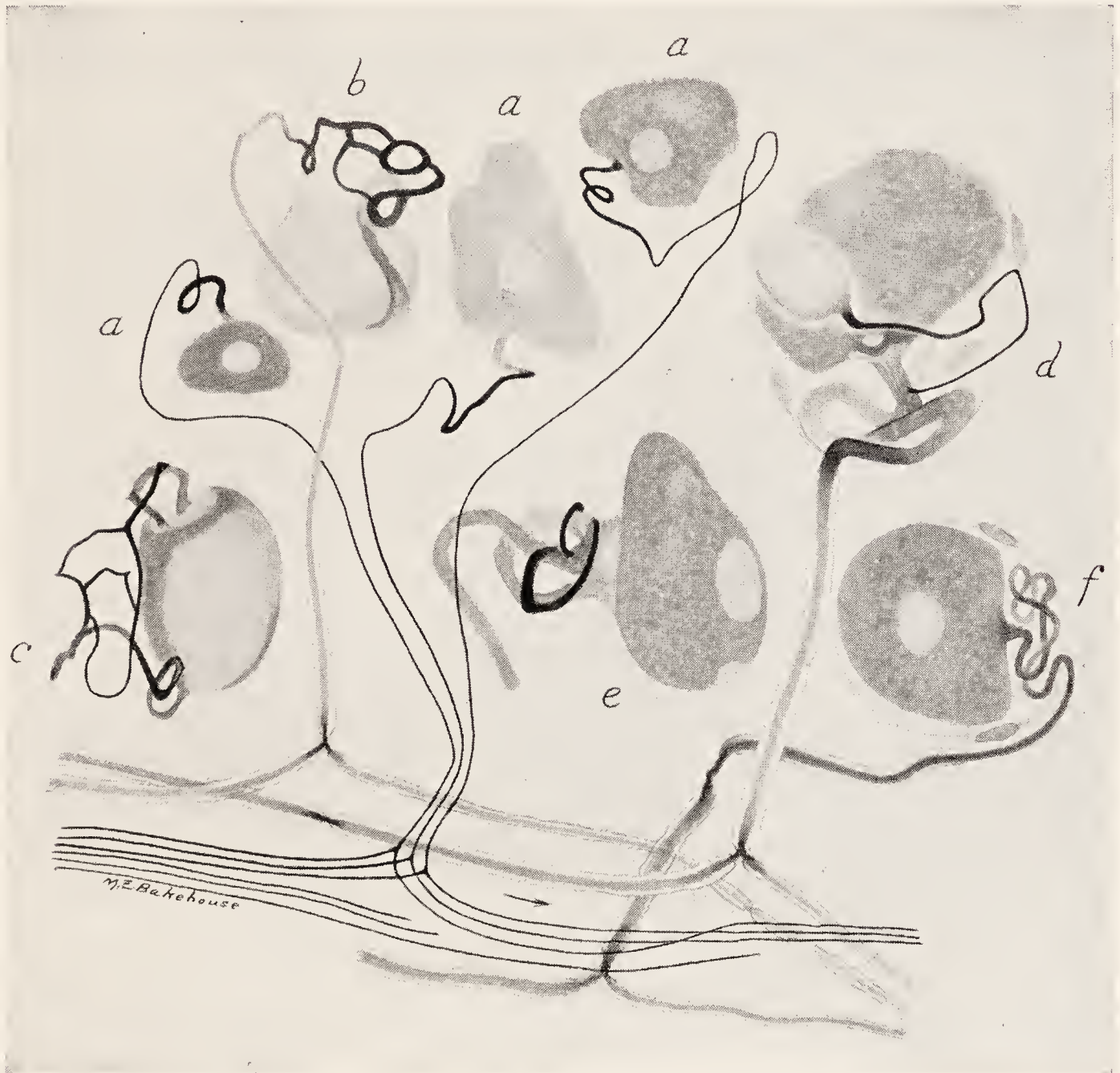

Fig. 43.—Neurons from the spinal ganglion of a dog: *a*, Small cells with unmyelinated axons; *b, c, d, e, and f*, large cells with myelinated axons; *f*, typical large spinal ganglion cell showing glomerulus and capsule. The arrow points toward the spinal cord. Pyridine-silver method.

the neurilemma sheath of the associated nerve-fiber. The cells forming the capsule are of ectodermal origin, being derived like the spinal ganglion cells themselves from the neural crest.

In good methylene-blue preparations and in sections stained by the newer silver methods it is possible to make out many additional details of structure. The axon may split into many branches, which subdivide and anastomose, forming a true network in the neighborhood of the cell (Fig. 43, *b*). From this network the axon is again assembled and passes on to a typical bifurcation. Or the axon may be assembled out of a similar plexus which, however, is connected with the cell by several roots (Fig. 43, *c*). Some of the fibers give off collaterals

terminating in spheric or pear-shaped end-bulbs. Such an end-bulb may rest upon the surface of its own perikaryon (Fig. 43, *d*) or elsewhere in the ganglion. From the body of some cells short club-shaped dendrites arise, which, however, terminate beneath the capsules which surround the cells.

Based on such details as these Dogiel (1908) has arranged the spinal ganglion cells in groups and recognizes eleven different types. Two of his eleven types are of special interest. The cells of Type VIII resemble the typical spinal ganglion cell in all respects except that the peripheral branch of the axon breaks up within the ganglion into numerous myelinated fibers, which after losing their sheaths terminate in what are apparently sensory endings. The central branch runs apparently without division to the spinal cord. The cells of Type XI possess, in addition to an axon that apparently runs without division through the dorsal root to the spinal cord, several processes that resemble dendrites, in that they divide repeatedly within the ganglion, but resemble axons in their appearance and in possessing myelin sheaths. These processes after repeated divisions become unmyelinated and end within the ganglion and dorsal root in what appear to be sensory endings. It should be pointed out that Dogiel no longer believes in the existence of the cells which he formerly described under the head of spinal ganglion cells of Type II and which find a conspicuous place in most textbooks. He believes that what he formerly described as the branching fibers of these cells are, in reality, the dendrite-like branches of the cells of Type XI.

Under pathological conditions the number of unusual cell types is greatly increased. This can best be seen in tabetic ganglia and after the transplantation of the spinal ganglion in animals. Under such conditions pericellular plexuses are formed around many of the cells as a result of the growth in circles around the cells of new-formed fibers, which have sprouted from the cell body or the adjacent portion of the axon or from an adjacent cell. It now seems probable that the atypical cells seen in normal ganglia represent proliferative activity on the part of a few isolated neurons in response to some disturbing influence. Pericellular plexuses are rare in strictly normal ganglia and it is doubtful if any of them represent the termination of fibers entering the ganglion from the sympathetic system (Cajal, 1928; de Castro, 1932; Barris, 1934.)

The *fiber bundles of the ganglia* are composed of both myelinated and unmyelinated fibers representing the branches of the axons of the spinal ganglion cells. Both types of fibers can be followed through the dorsal roots into the spinal cord, as well as distally into the nerves. In the latter they mingle with the large myelinated fibers coming from the ventral roots. When traced distally in the peripheral nerve the unmyelinated fibers are found to go in large part to the skin, though a few run in the muscular branches (Ranson and Davenport, 1931).

Classification of the Somatic Afferent Fibers According to Function.—Sherrington (1906) in an instructive book on “The Integrative Action of the Nervous System” has furnished us with a useful classification of the elements belonging to the afferent side of the nervous system. He designates those carrying impulses from the viscera as *interoceptive*, and subdivides the somatic afferent elements into exteroceptive and proprioceptive groups. The *exteroceptive fibers* carry impulses from the surface of the body and from such sense organs, as the eye and ear, that are designed to receive stimuli from without. These fibers, therefore, are activated almost exclusively by external stimuli.

The *proprioceptive fibers*, on the other hand, respond to stimuli arising within the body itself and convey impulses from the muscles, joints, tendons, and the semicircular canals of the ear. Each group has receptors or sensory endings designed to respond to its appropriate set of stimuli, and for each there are special connections within the brain and spinal cord.

Exteroceptive fibers and sensory endings are activated by changes in the environment, that is to say, they are stimulated by objects outside the body. The impulses, produced in this way and carried by these fibers to the spinal cord, call forth for the most part reactions of the body to its environment; and, when relayed to the cerebral cortex, they may be accompanied by sensations of touch, heat, cold, or pain. The receptors are, for the most part, located in the skin; yet it is convenient to include in the exteroceptive group the pressure receptors which are closely allied to those for touch, but which lie below the surface of the body. At this point it should be noted that sensibility to those forms of contact which include some slight pressure, such as the placing of a finger on the skin, is not abolished by the section of all of the cutaneous nerves going to the area in question, since the deeper nerves carry fibers capable of responding to such contacts (Head, 1905). This deep contact sensibility, which for lack of a better name we may call "pressure-touch," must not be overlooked in the analysis of cutaneous sensations.

The balance of evidence is in favor of the assumption that each of the varieties of cutaneous sensation is mediated by a separate set of nerve-fibers. We know that both myelinated and unmyelinated fibers of dorsal root origin are present in the cutaneous nerves (Ranson and Davenport, 1931). It is well established that the larger myelinated fibers mediate touch and that even when these fibers are made to function at their maximum capacity the impulses which they carry do not give rise to pain. Information concerning the fibers mediating temperature sensation is less definite; but they are probably of the small myelinated variety. According to the best available evidence pain is conveyed by the fine myelinated and unmyelinated fibers. (Gasser and Erlanger, 1929; Adrian, 1931; Ranson, 1931; Gasser, 1935; Ranson, 1935.)

All sensory nerve endings in the skin subserve exteroceptive functions. On structural grounds they may be divided into three principal groups: (1) endings in hair-follicles, (2) encapsulated nerve endings, and (3) free terminations in the epidermis.

Free Nerve Endings.—Some of the myelinated fibers as they approach their terminations divide repeatedly. At first the branches retain their sheaths, but after many divisions the myelin sheaths and finally the neurilemma are lost and only the naked axis-cylinders remain. These enter the epidermis, where, after further divisions, they end among the epithelial cells (Fig. 44). This type of nerve ending is found in the skin, mucous membranes, and cornea. Similar endings are also found in the serous membranes and intermuscular connective tissue.

We do not know what form the endings of the afferent unmyelinated fibers may take, but it is not unlikely that they also ramify in the epidermis like the terminal branches of the myelinated fibers just described. It seems certain

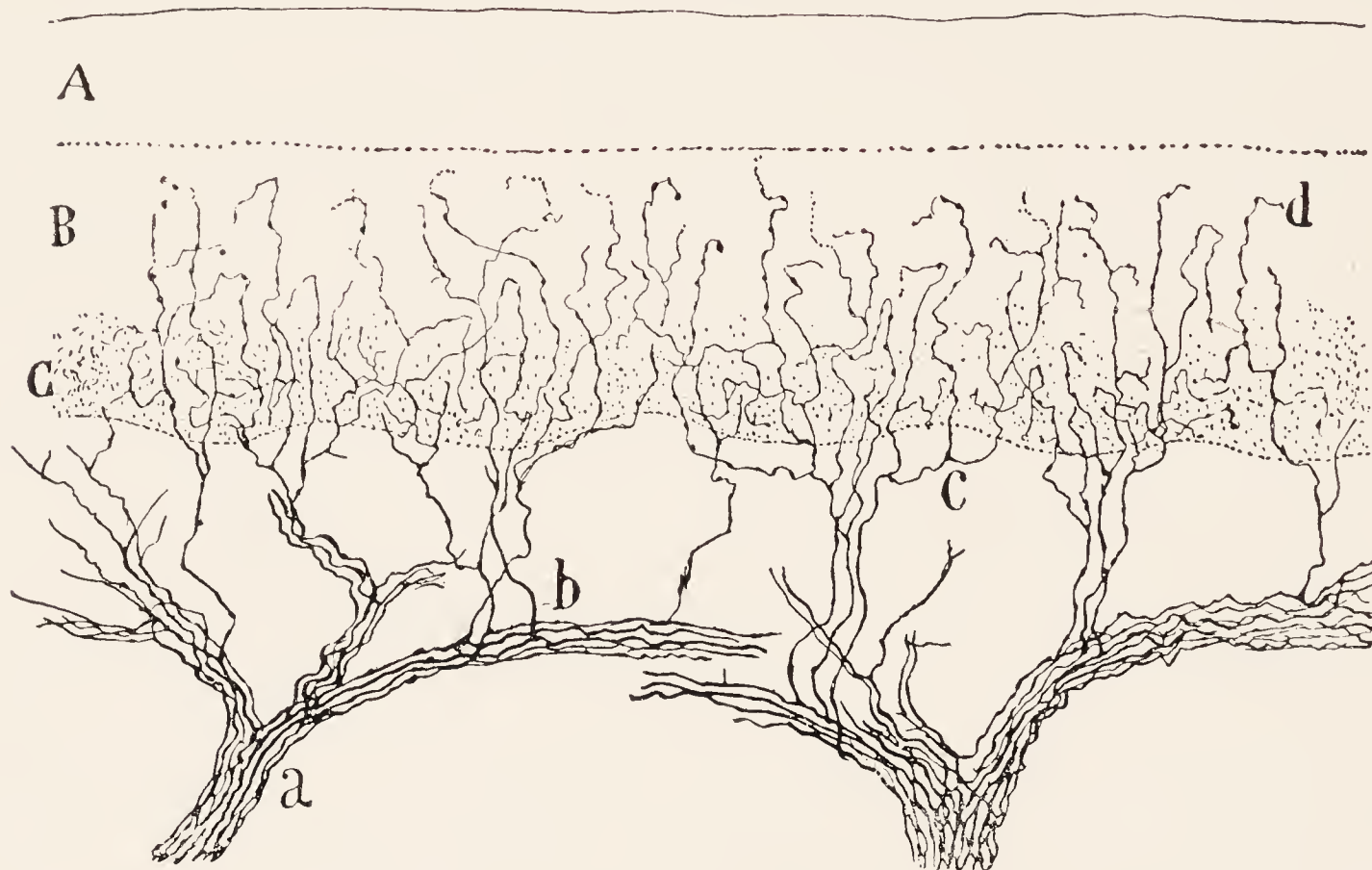

Fig. 44.—Free nerve endings in the epidermis of a cat's paw: *A*, Stratum corneum; *B*, stratum germinativum Malpighii, and *C*, its deepest portion; *a*, large nerve trunk; *b*, collateral fibers; *c*, terminal branches; *d*, terminations among the epithelial cells. Golgi method. (Cajal.)

that at least a part of the free nerve endings in the epidermis are pain receptors. In the central part of the cornea, the tympanic membrane, and the dentine and pulp of the teeth, such free nerve endings alone are present, and pain is the only sensation that can be appreciated.

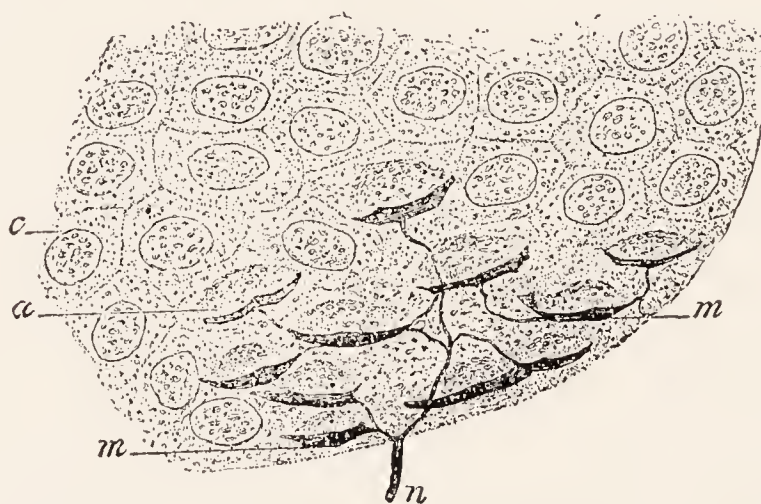

Fig. 45.—Merkel's corpuscles consisting of tactile disks associated with specialized epithelial cells from the skin of the pig's snout. The nerve-fiber, *n*, branches and each division ends in an expanded disk, *m*, which is attached to a modified cell of the epidermis, *a*; *c*, an unmodified epithelial cell. (Ranvier, Herrick.)

Some of the nerve-fibers which enter the epidermis of the pig's snout end in disk-like expansions in contact with specialized epithelial cells (Fig. 45). These expansions have been known as Merkel's tactile disks. Somewhat similar end-

ings are found in the skin of the prepuce and there is evidence that these also are touch receptors.

Encapsulated Nerve Endings.—Among the encapsulated nerve endings are the *corpuscles of Meissner* (Fig. 46, *A*). These have quite generally been regarded



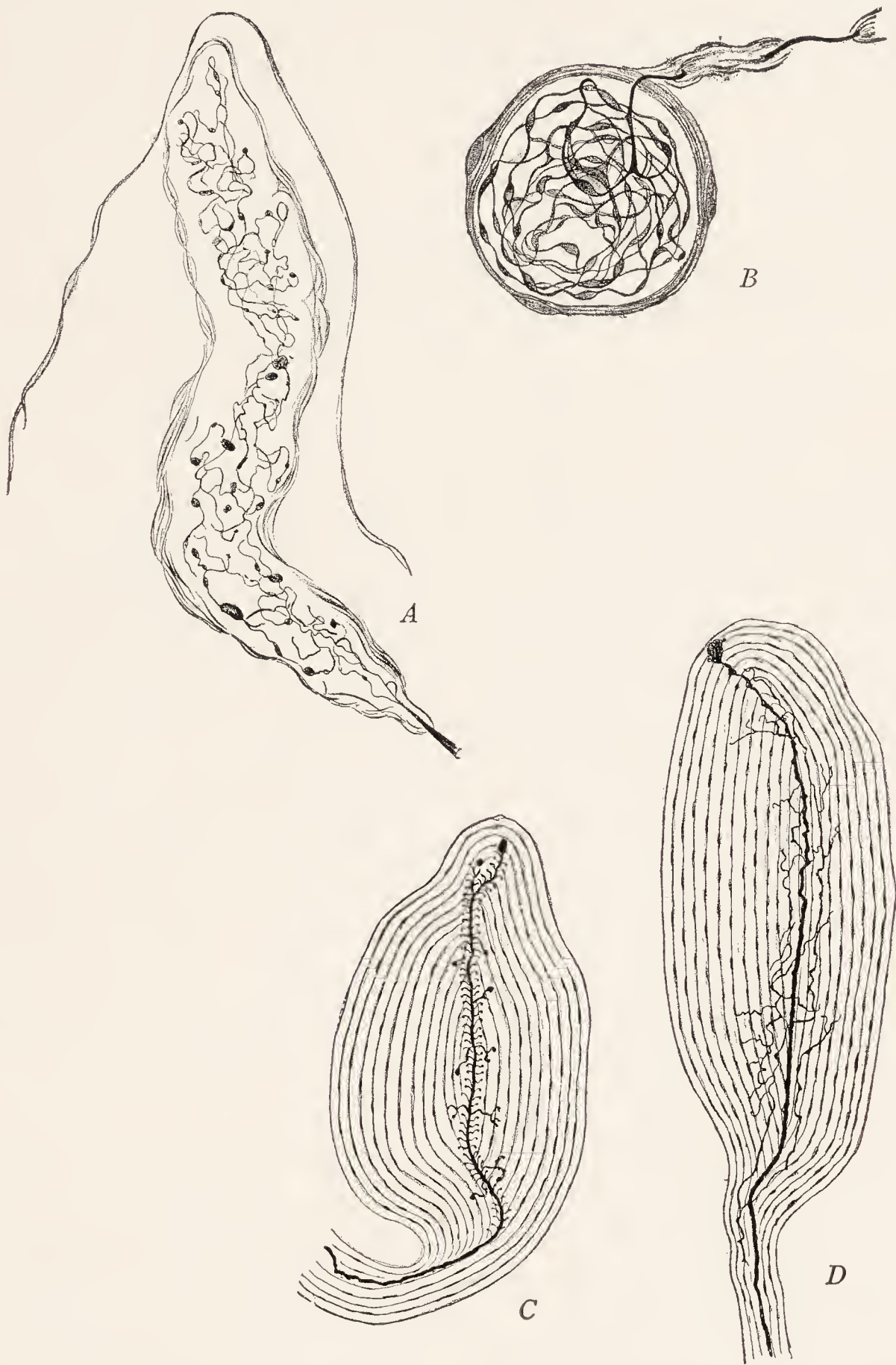

Fig. 46.—Encapsulated sensory endings: *A*, Meissner's tactile corpuscle; *B*, end-bulb of Krause from conjunctiva of man; *C* and *D*, Pacinian corpuscles. Methylene-blue stain. (Dogiel, Sala, Böhm-Davidoff, Huber.)

as tactile end organs and are located in the corium or subepidermal connective tissue of the hands and feet, forearm, lips, and certain other regions. They are of large size, oval, and possess a thin connective-tissue capsule. Each receives one or more large myelinated fibers which lose their myelin sheaths as they enter

the capsule. They make a variable number of spiral turns and break up into varicose branches which form a complex network. The spiral turns give the corpuscle a striated appearance under low magnification. There is also an accessory innervation of the corpuscle by one or more unmyelinated branches of thin myelinated fibers. To another type of encapsulated end-organ belong those known as the *end-bulbs of Krause*. One of these is illustrated in Fig. 46, *B*. They are found in the conjunctiva, edge of the cornea, lips, and some other localities.

The *Pacinian corpuscles*, two of which are illustrated in Fig. 46, have a very wide distribution in the deeper parts of the dermis of the hands and feet, and in association with tendons, intermuscular septa, periosteum, peritoneum, pleura, and pericardium. They are also numerous in the neighborhood of the joints. Because of their deep location and frequent association with the joints and tendons they probably serve for the perception of movement (proprioceptive function) and of pressure as distinct from light touch (exteroceptive function). They are large oval corpuscles, made up in great part of concentric lamellæ of connective tissue. The axis of the corpuscle is occupied by a core containing the termination of a nerve-fiber. Each corpuscle receives in addition to one or more unmyelinated fibers a single thick fiber that loses its myelin sheath as it enters the core, through which it passes from end to end, and terminates in a slight expansion. Side branches are also given off within the core.

Nerve Endings in the Hair-follicles.—It has long been known that the *hairs* are delicate *tactile organs*. The hair-clad parts lose much of their responsiveness to touch when the hair is removed. As would be expected on these grounds, the hair-follicles are richly supplied with nerve endings. Just below the opening of the sebaceous gland into the follicle myelinated nerve-fibers enter it, losing their myelin sheaths as they enter. They give off horizontal branches, which encircle the root of the hair, and from these arise ascending branches (Fig. 47). Some of these are connected with leaf-like expansions, associated with cells resembling Merkel's touch-cells.

Some generalizations may now be made concerning the functions of the different types of sensory nerve endings found in or immediately beneath the skin. Pain is almost certainly mediated by free nerve endings in the epithelium. The most important tactile receptors are the hair follicles and Meissner's corpuscles. For most of the skin covering the body and extremities the hair follicles are said to be the only end organs serving this purpose, and each spot sensitive to touch is situated at the base of a hair. The hairless skin of the palmar surface of the hand and fingers is supplied with specialized tactile end organs in the form of Meissner's corpuscles. In other places, such as the skin of the pig's snout and the human prepuce, unencapsulated plates and disks in contact with epithelial cells serve the same purpose. Firm contacts producing some deformation of the skin may stimulate Pacinian corpuscles giving rise to sensations of pressure. In certain regions at least, cold seems to be mediated by

Krause's end-bulbs and there is some evidence that the corpuscles of Ruffini may be sensitive to warmth (Kadanoff, 1929; von Frey, 1925; Strughold and Karbe, 1925; Bazett, McGlone, Williams and Lufkin, 1932).

Proprioceptive Fibers and Sensory Nerve Endings.—To this group belong the afferent elements which receive and convey the impulses arising in the muscles, joints, and tendons. Changes in tension of muscles and tendons and

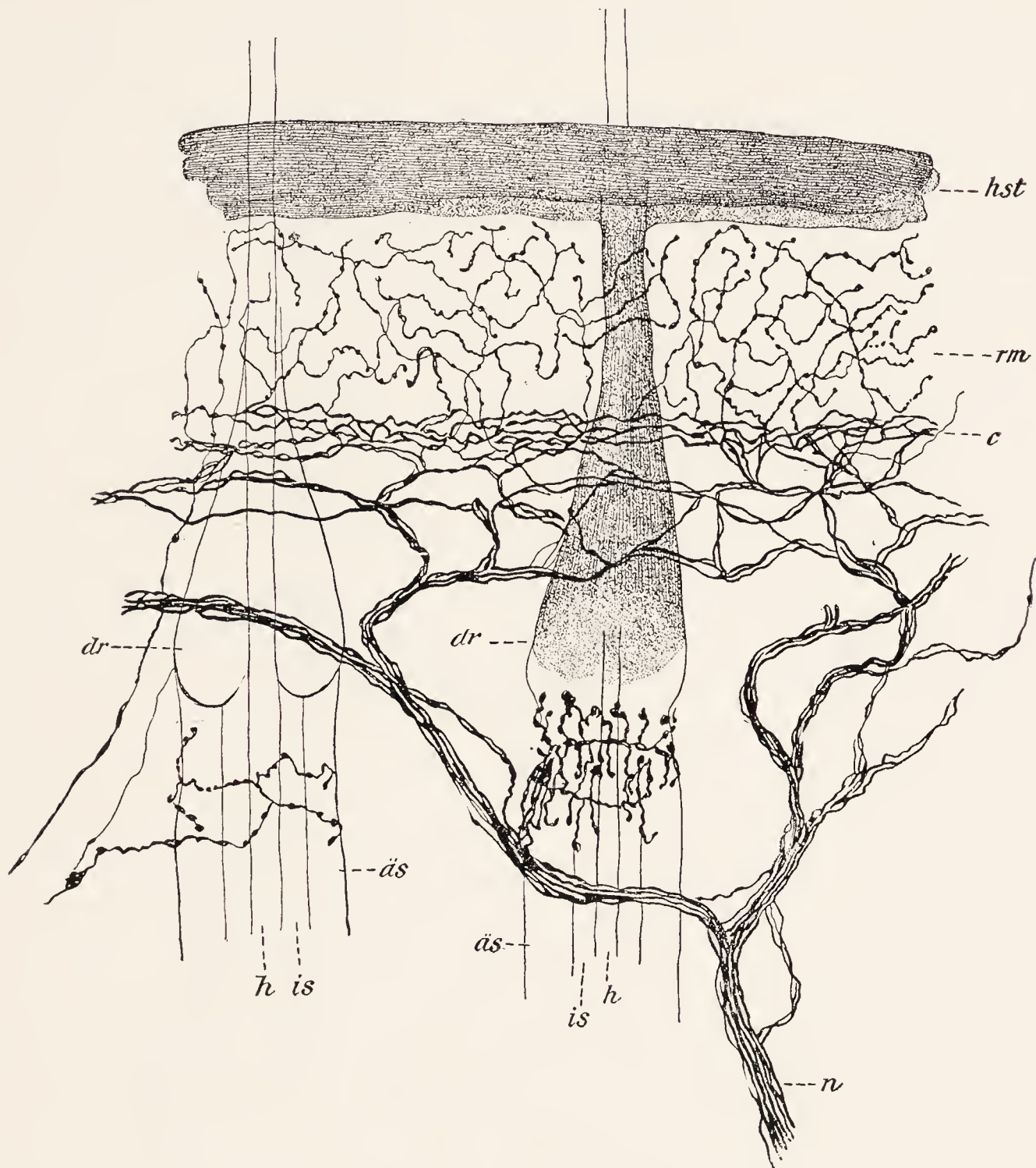

Fig. 47.—Nerves and nerve endings in the skin and hair-follicles: *hst*, Stratum corneum; *rm*, stratum germinativum Malpighii; *c*, most superficial nerve-fiber plexus in the cutis; *n*, cutaneous nerve; *is*, inner root sheath of hair; *as*, outer root sheath; *h*, the hair itself; *dr*, glandulæ sebaceæ. (Retzius, Barker.)

movements of the joints are adequate stimuli for the receptors of this class and excite nerve impulses which, on reaching the central nervous system, give information concerning tension of the muscles and the relative position of the various parts of the body. For the most part, however, these impulses do not rise into consciousness, but serve for the subconscious control of muscular activity. The unsteady gait of a tabetic patient illustrates the lack of mus-

cular control that results when these impulses are prevented from reaching the central nervous system.



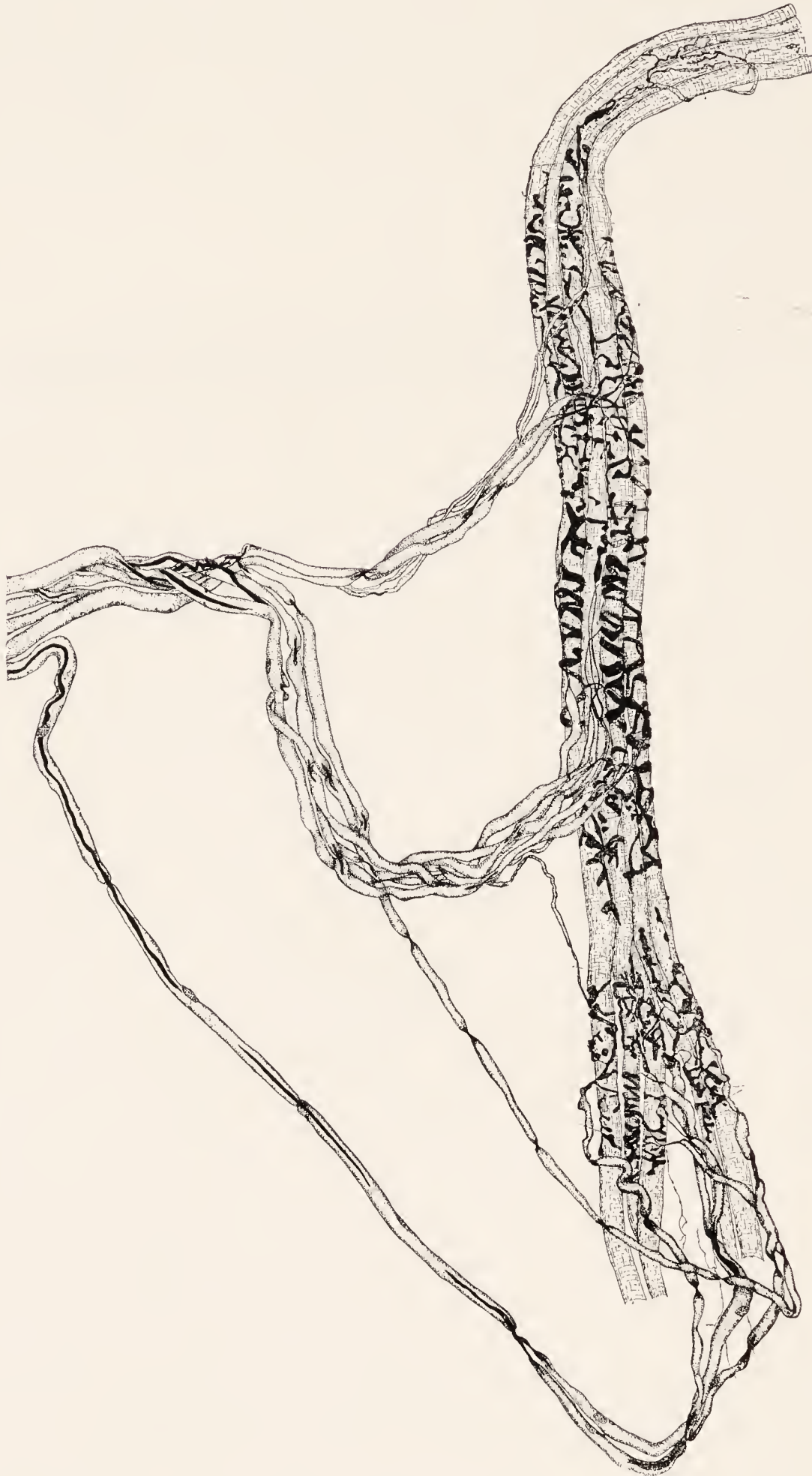

Fig. 48.—Neuromuscular nerve end-organ from a dog. The figure shows the intrafusal muscle-fibers, the nerve-fibers and their terminations, but not the capsule nor the sheath of Henle. Methylene-blue stain. (Huber and De Witt.)

The proprioceptive fibers are myelinated and are associated with motor fibers in the nerves to the muscles. Some follow along the muscles to reach the tendons. Three types of end-organs belong to this group, Pacinian corpuscles, muscle spindles, and neurotendinous end-organs. Many *Pacinian*

corpuscles are found in the neighborhood of the joints. They have been described in a preceding paragraph.

Neuromuscular End-organs.—The afferent fibers to the muscles end on small, spindle-shaped bundles of specialized muscle-fibers (Fig. 48). These *muscle spindles* are invested by connective-tissue capsules; and within each of them one or more large myelinated nerve-fibers terminate. Within the spindle the myelin sheath is lost and the branches of the axis-cylinders wind spirally about the specialized muscle-fibers, or they may end in irregular disks. These muscle fibers receive also a somatic motor innervation (Hinsey, 1927). Where muscle spindles are few in number or entirely absent, as for example in the ocular muscles, the sensory fibers terminate in non-encapsulated endings upon the surface of ordinary muscle-fibers. Structures somewhat analogous to the muscle spindles are the *neurotendinous end-organs* or tendon spindles where myelinated nerve-fibers end in relation to specialized tendon fasciculi.

CHAPTER VI

THE SPINAL CORD

THE spinal cord, or medulla spinalis, is a cylindric mass of nervous tissue occupying the vertebral canal. It is 40 to 45 cm. in length, reaching from the foramen magnum, where it is continuous with the medulla oblongata, to the level of the first or second lumbar vertebra. Even above this level the vertebral canal is by no means fully occupied by the cord (Fig. 49), which is surrounded by protective membranes, while between these and the wall of the canal is a rather thick cushion of adipose tissue containing a plexus of veins. Immediately

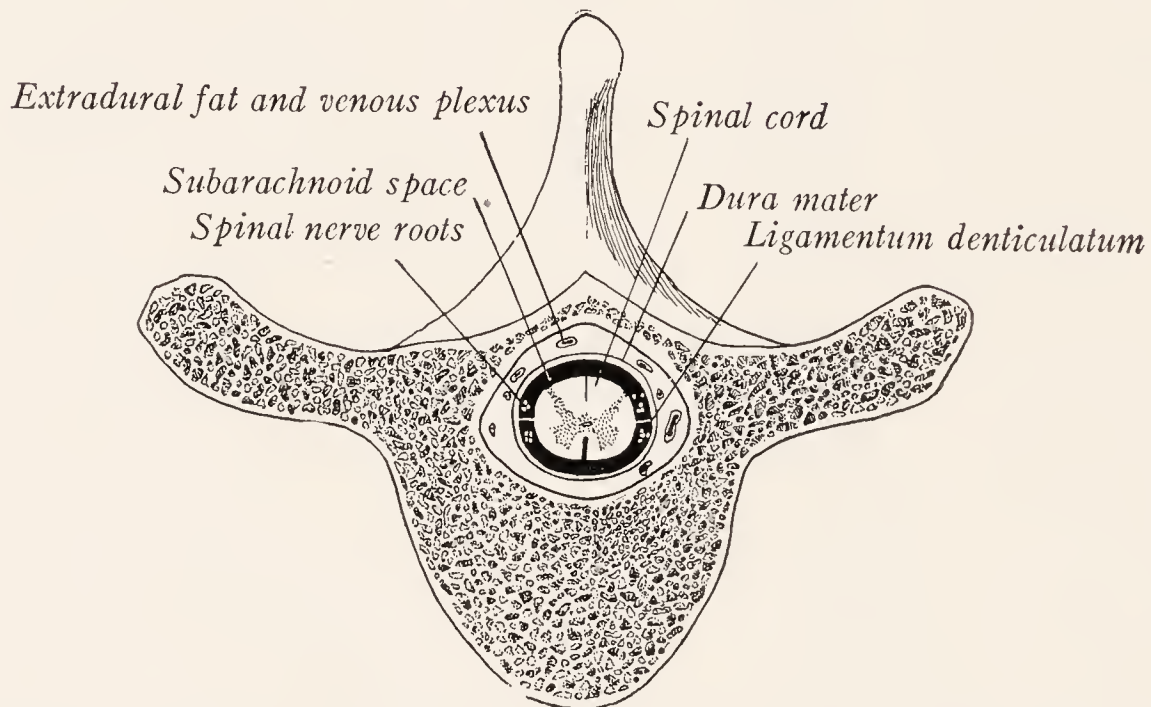

Fig. 49.—Diagram showing the relation of the spinal cord to the vertebral column.

surrounding the cord and adherent to it is the delicate, highly vascular *pia mater* (Fig. 50). This is separated from the thick, fibrous *dura mater* by a membrane having the tenuity of a spider web, the *arachnoid*, which surrounds the subarachnoid space. This space is broken up by subarachnoid trabeculae and filled with cerebrospinal fluid.

External Form.—The spinal cord is not a perfect cylinder, but is somewhat flattened ventrodorsally, especially in the cervical region. Its diameter is not uniform throughout, being less in the thoracic than in the cervical and lumbar portions. That is to say, the cord presents two swellings (Fig. 52). The *cervical enlargement* (intumescentia cervicalis) comprises that portion of the cord from which the nerves of the brachial plexus arise, that is, the fourth cervical to the first thoracic segments inclusive. The *lumbar enlargement* (intumescentia lumbalis) is not quite so extensive and corresponds less accurately to the origin of the nerves innervating the lower extremity. At an early stage in the

embryonic development of the spinal cord these enlargements are not present. In the time of their first appearance and in their subsequent growth they are directly related to the development of the limbs.

Below the lumbar enlargement the spinal cord rapidly decreases in size and has a cone-shaped termination, the *conus medullaris*, from the end of which a slender filament, the *filum terminale*, is prolonged to the posterior surface of the coccyx (Figs. 51, 52). This terminal filament descends in the middle line, surrounded by the roots of the lumbar and sacral nerves, to the caudal end of the dural sac at the level of the second sacral vertebra. Here it perforates the dura mater, from which it receives an investment and then continues to the posterior surface of the coccyx. The last portion of the filament with its dural investment is often called the *filum of the spinal dura mater* (*filum duræ matris spinalis*). The *filum terminale* is composed chiefly of pia mater; but in its rostral part it contains a prolongation of the central canal of the cord.

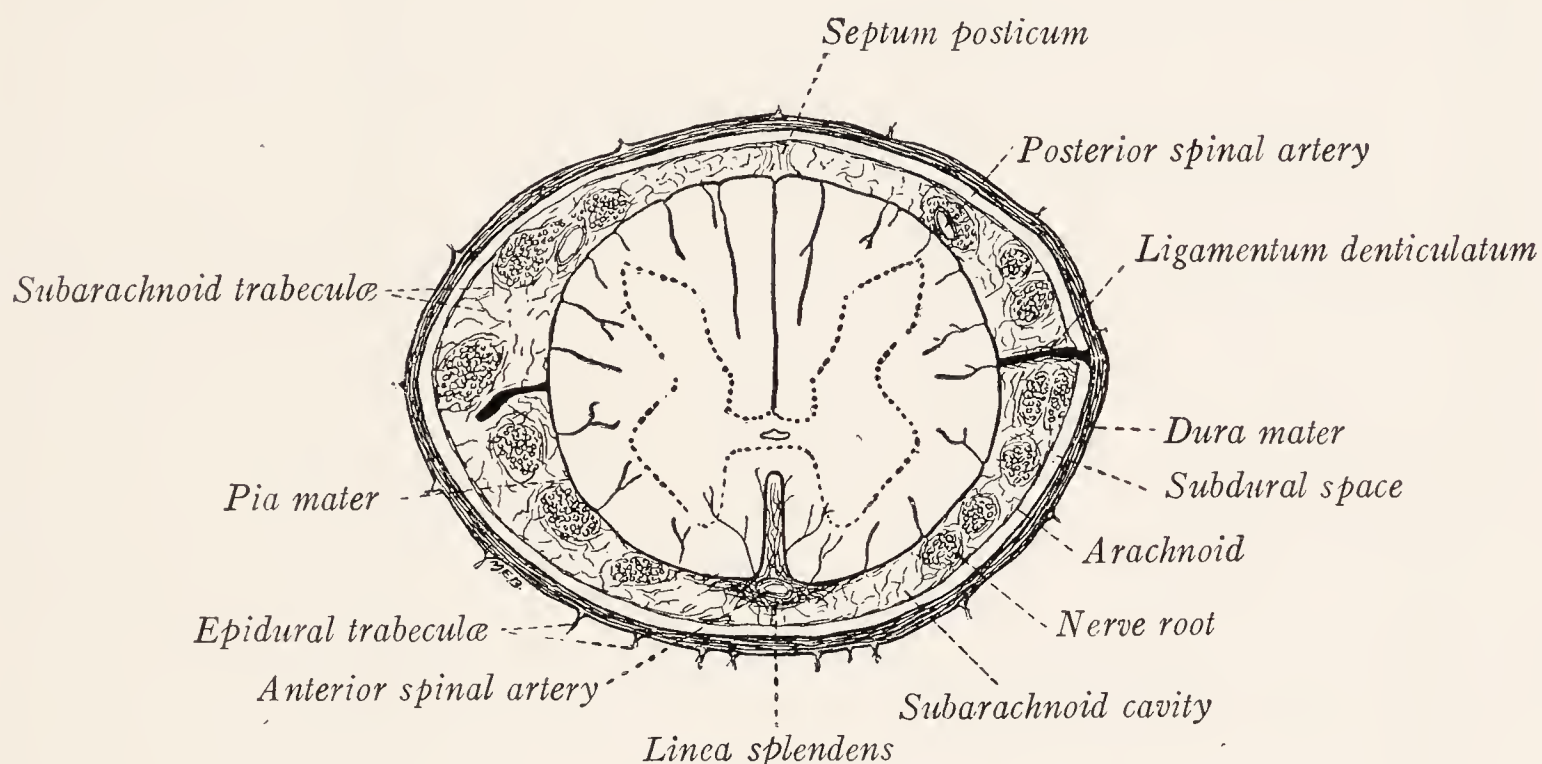

Fig. 50.—Diagram of the spinal cord and meninges.

The spinal cord shows an obscure *segmentation*, in that it gives origin to thirty-one pairs of metameric nerves. These segments may be somewhat arbitrarily marked off from each other by passing imaginary planes through the highest root filaments of each successive spinal nerve (Donaldson and Davis, 1903). The highest of these planes, being just above the origin of the first cervical nerve, marks the separation of the spinal cord from the medulla oblongata. This is again an arbitrary line of separation, since both as to external form and internal structure the cord passes over into the medulla oblongata by insensible gradations. According to this method of subdivision there are in the cervical portion of the cord eight segments, in the thoracic twelve, in the lumbar five, and in the sacral five, while there is but one coccygeal segment.

Several *longitudinal furrows* are seen upon the surface of the cord (Figs. 52, 53). Along the middle line of the ventral surface is the deep *anterior median*

fissure (fissura mediana anterior). This extends into the cord to a depth amounting to nearly one-third of its anteroposterior diameter and contains a

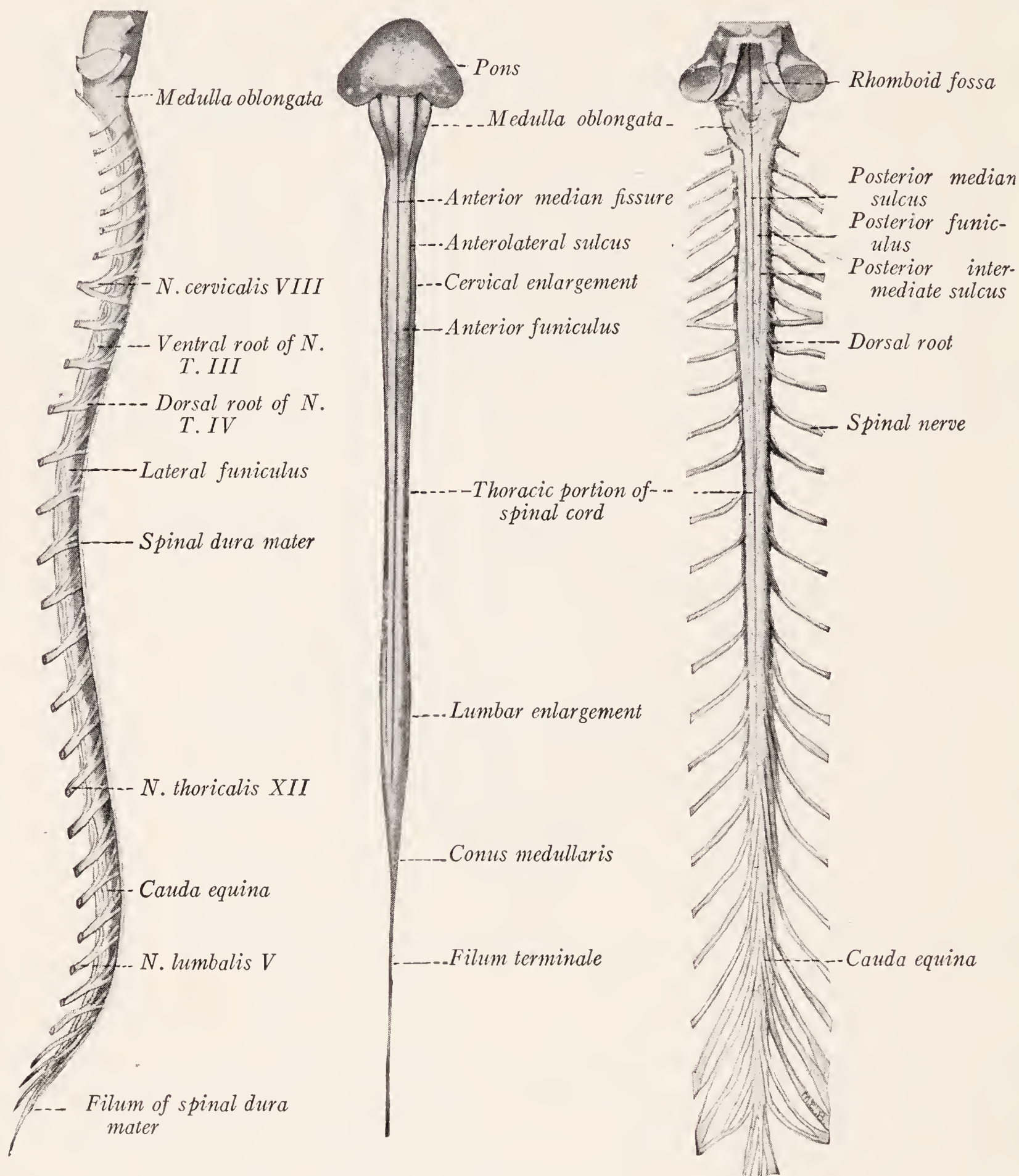

Fig. 51.

Fig. 52.

Fig. 53.

Figs. 51–53.—Three views of the spinal cord and rhombencephalon: Fig. 51, Lateral view with spinal nerves attached; Fig. 52, ventral view with spinal nerves removed; Fig. 53, dorsal view with spinal nerves attached. (Modified from Spalteholz.)

fold of pia mater. Along the middle line of the dorsal surface there is a shallow groove, the *posterior median sulcus* (sulcus medianus posterior). As may be seen in cross-sections the spinal cord is divided into approximately symmetric

lateral halves by the two furrows just described and by the posterior median septum (Figs. 56, 57, 58). On either side, corresponding to the line of origin of the ventral roots, is a broad, shallow, almost invisible groove, the *anterolateral sulcus* (sulcus lateralis anterior). And again on either side, corresponding to the line of origin of the dorsal roots, is the narrower but deeper *posterolateral sulcus* (sulcus lateralis posterior). These six furrows extend the entire length of the spinal cord. In the cervical region an additional longitudinal groove may be seen on the dorsal surface between the posterior median and posterolateral sulci, but somewhat nearer the former. It is known as the *posterior intermediate sulcus* and extends into the thoracic cord, where it gradually disappears.

Funiculi.—By means of these furrows and the subjacent gray matter each lateral half of the cord is subdivided into columns of longitudinally coursing nerve-fibers known as the anterior, lateral, and posterior funiculi (funiculus anterior, funiculus lateralis and funiculus posterior). In the cervical and upper thoracic regions the posterior intermediate sulcus divides the posterior funiculus into a medial portion, the fasciculus gracilis, and a lateral portion, the fasciculus cuneatus.

Nerve Roots.—From the lateral funiculus in the upper four to six cervical segments there emerge, a little in front of the dorsal roots of the spinal nerves, a series of root filaments which unite to form the spinal root of the *accessory nerve* (Fig. 125). This small nerve trunk ascends along the side of the cord, enters the cranial cavity through the foramen magnum, and carries to the accessory nerve the fibers for the innervation of the sternocleidomastoid and trapezius muscles.

From the posterolateral sulcus throughout the entire length of the spinal cord emerge an almost uninterrupted series of root filaments (fila radicularia). Those from a given segment of the cord unite to form the *dorsal root* of the corresponding spinal nerve. The filaments of the *ventral roots* emerge from the broad, indistinct anterolateral sulcus in groups, several appearing side by side, rather than in the accurate linear order characteristic of the dorsal roots. Those from a given segment unite with each other to form a ventral root; and that in turn joins with the corresponding dorsal root just beyond the spinal ganglion to form the mixed nerve (Fig. 51).

Relation of the Spinal Cord and Nerve Roots to the Vertebral Column.—At an early fetal stage the spinal cord occupies the entire length of the vertebral canal and the spinal nerves pass horizontally lateralward to their exit through the intervertebral foramina. As development progresses the vertebral column increases in length more rapidly than the spinal cord, which, being firmly anchored above by its attachment to the brain, is drawn upward along the canal, until in the adult it ends at about the *lower border of the first lumbar vertebra*. At the same time the roots of the lumbar and sacral nerves become greatly elongated. They run in a caudal direction from their origin to the same inter-

vertebral foramina through which they made their exit before the shift in the relative position of the cord occurred. Since the thoracic portion of the cord has changed its relative position but little, and the cervical part even less, the cervical roots run almost directly lateralward, while those of the thoracic nerves incline but little in a caudal direction.

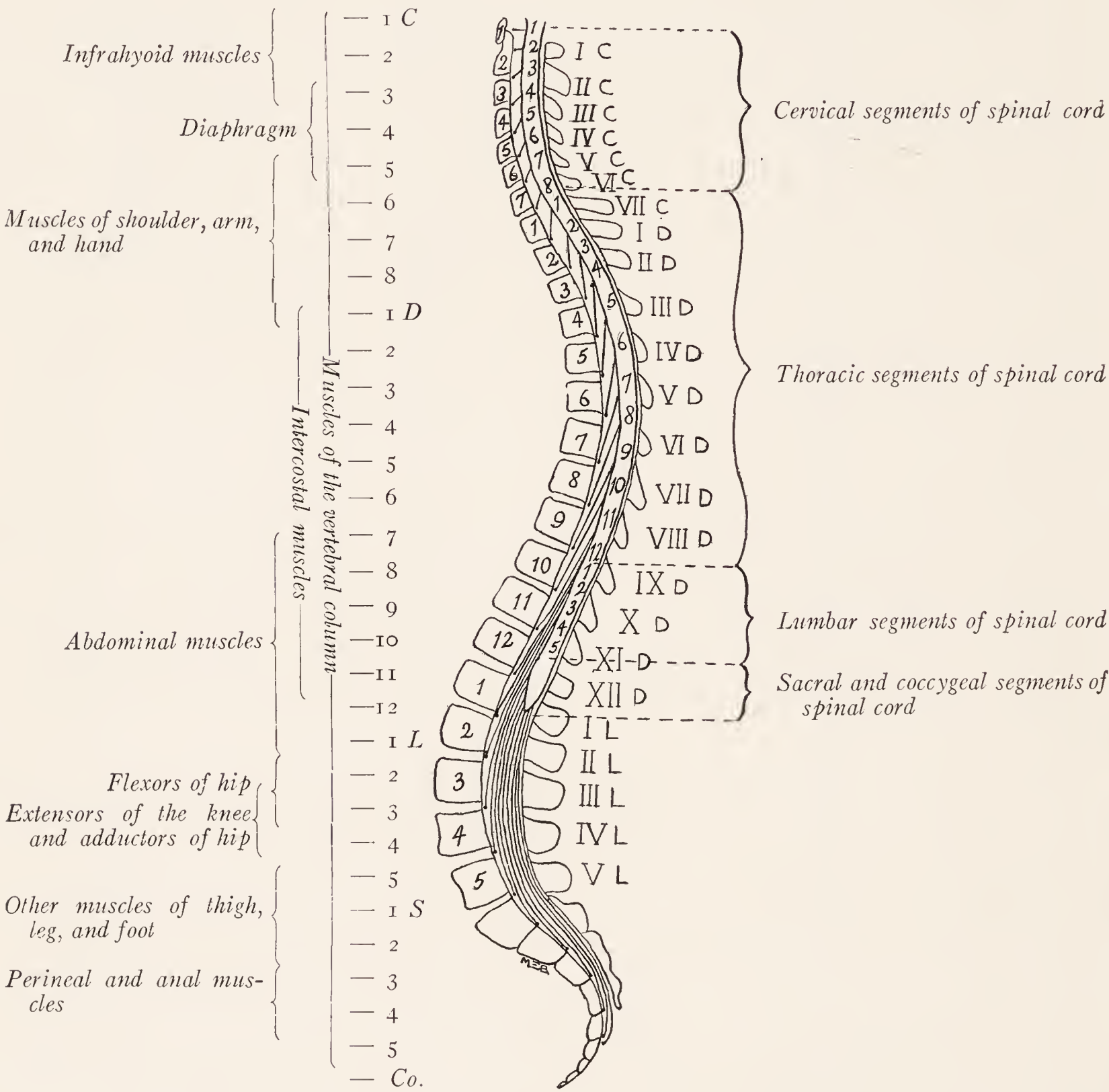

Fig. 54.—Diagram showing the level of the various segments of the spinal cord with reference to the vertebrae, with a table showing the distribution of the fibers of the several ventral roots; C, cervical; D, thoracic; L, lumbar; S, sacral; Co, coccygeal.

Since the spinal cord ends opposite the first or second lumbar vertebra, the roots of the lumbar, sacral, and coccygeal nerves, in order to reach their proper intervertebral foramina, descend vertically in the canal around the conus medullaris and filum terminale. In this way there is formed a large bundle, which is composed of the roots of all the spinal nerves below the first lumbar and has been given the very descriptive name *cauda equina*.

The amount of relative shortening of the various segments of the cord differs in different individuals. In Fig. 54, where the quadrilateral areas represent the bodies of the vertebræ, we have indicated the average position of each segment of the spinal cord. This figure is based on data published by Reid (1889). It is obvious that the segments are longer in the thoracic than in the cervical and lumbar portions of the cord, while the sacral segments are the shortest (see also Fig. 60).

We have been at some pains to explain the development of the cauda equina and the vertebral level of the various segments of the spinal cord because these are matters of much practical importance. In spinal puncture the needle is made to enter the subarachnoid space caudal to the termination of the cord. In locating lesions of the spinal cord it is necessary to know the position of its various segments with reference to the vertebræ. It is particularly important to be able to distinguish between an injury to the lower part of the spinal cord and one which involves only the nerve roots in the cauda equina, since, although the symptoms in the two cases may be nearly identical, damage to the spinal cord is irreparable, while the motor nerve roots will regenerate.

The Spinal Cord in Section.—When a section is made through any part of the brain or spinal cord one sees at once that it is composed of two kinds of tissue—the one whitish in color, the other gray, tinged with pink. The white substance consists chiefly of myelinated fibers, the gray is made up of nerve-cells, dendrites, unmyelinated and myelinated fibers, and many blood-vessels. Both have a supporting framework of neuroglia.

The **gray substance** (*substantia grisea*) of the spinal cord is centrally placed and forms a continuous fluted column, which is everywhere enclosed by the white matter (Fig. 55). In cross-section it has the form of a letter H (Fig. 56). There is a comma-shaped gray field in each lateral half of the cord, and these are united across the middle line by a transverse gray bar. The enlarged anterior end of the comma has been known as the ventral horn, the tapering posterior end as the dorsal horn, and the transverse bar as the *gray commissure*. But, when it is remembered that the gray substance forms a continuous mass throughout the length of the spinal cord, it will be seen that the term “column” is more appropriate than “horn.” The long gray mass in either lateral half of the cord is convex medially and concave laterally.

As seen in a cross-section of the cervical cord, the *posterior column* is relatively long and narrow and nearly reaches the dorsolateral sulcus (Fig. 56). It presents a constricted portion known as the *cervix*, a pointed dorsal extremity or *apex*, and between the two an expanded part sometimes called the caput. The apex consists largely of a special variety of gray substance, gelatinous in appearance in the fresh condition and very difficult to stain by neurologic

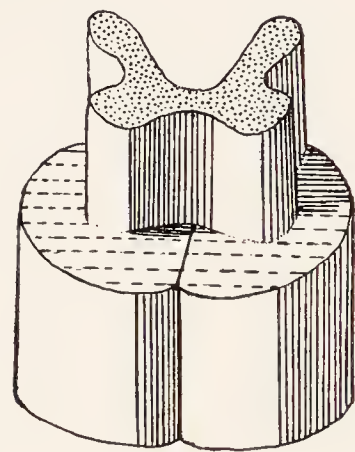

Fig. 55.—Diagram of gray columns of spinal cord.

jects a triangular mass, known as the *lateral column* (columna lateralis). This is prominent in the thoracic and upper cervical segments; but it blends with the expanded anterior column in the cervical and lumbar enlargements.

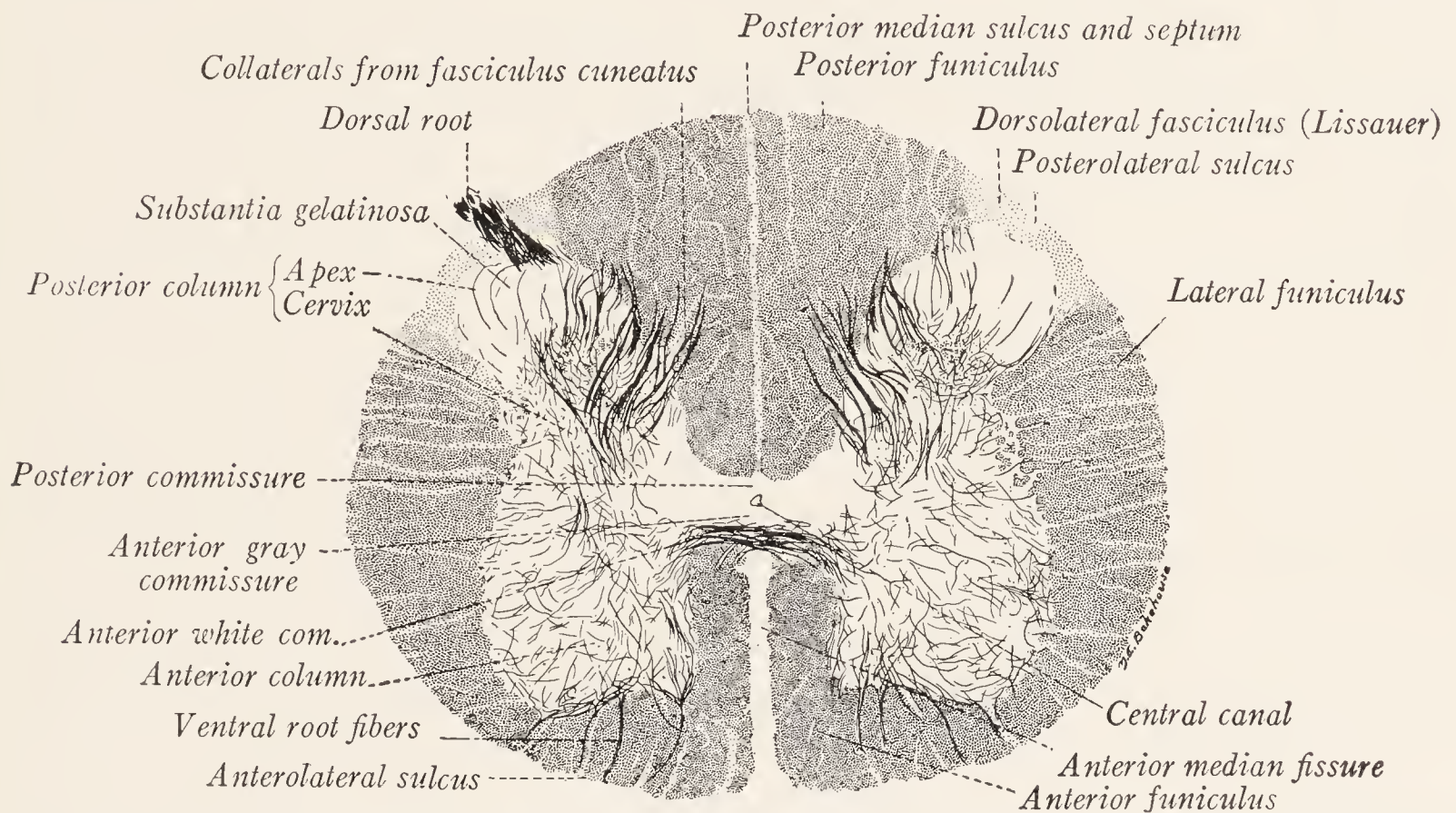

Fig. 58.—Section through the fifth lumbar segment of the spinal cord of a child. Pal-Weigert method.

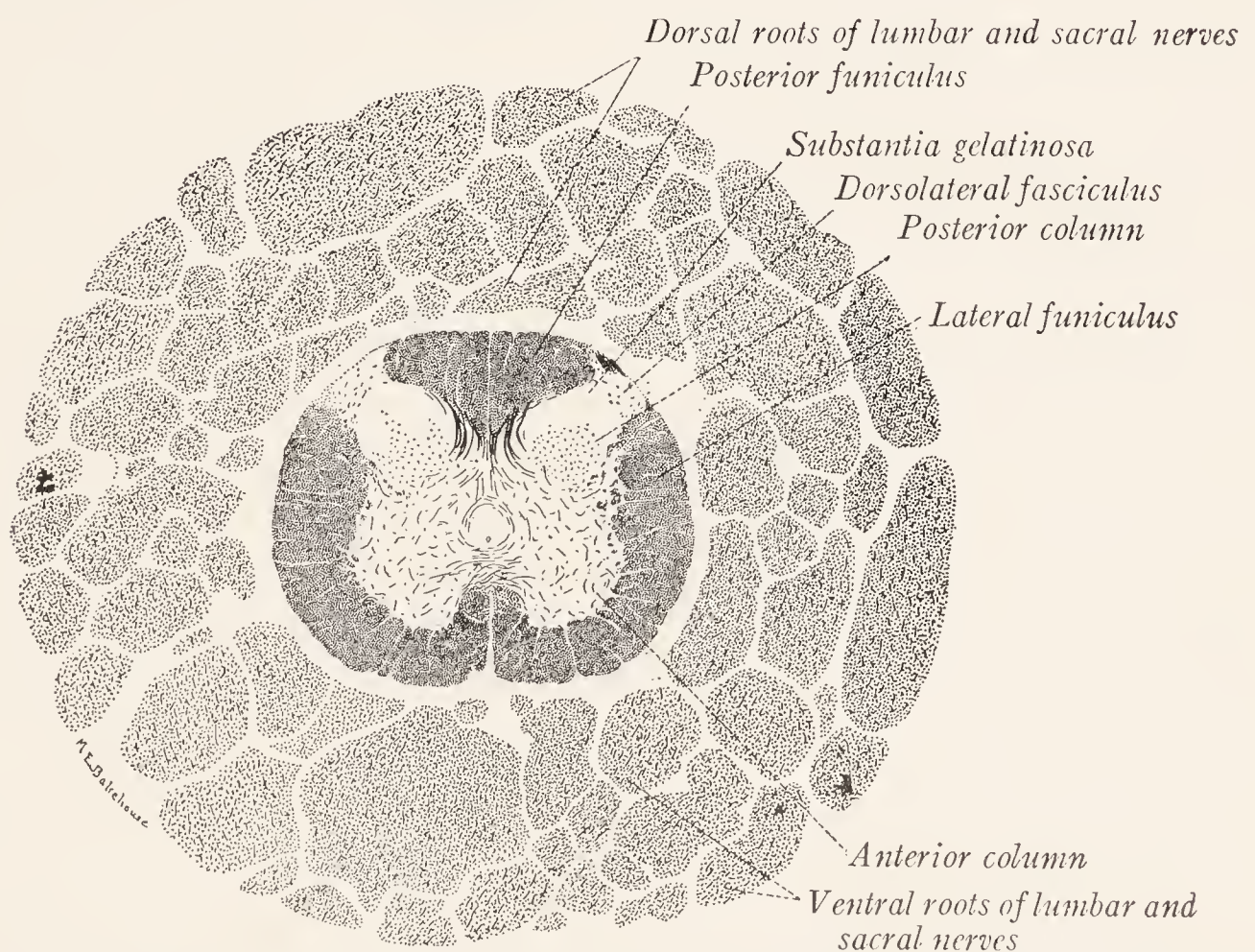

Fig. 59.—Section of the third sacral segment of the human spinal cord and the lumbosacral nerve roots of the cauda equina. Pal-Weigert method.

The *reticular formation* (formatio reticularis), situated just lateral to the cervix of the posterior column in the cervical region, is a mixture of gray and white matter (Fig. 56). Here a network of gray matter extends into the white

substance, breaking it up into fine bundles of longitudinal fibers. The reticular formation is most evident in the cervical region, but traces of it appear at other levels.

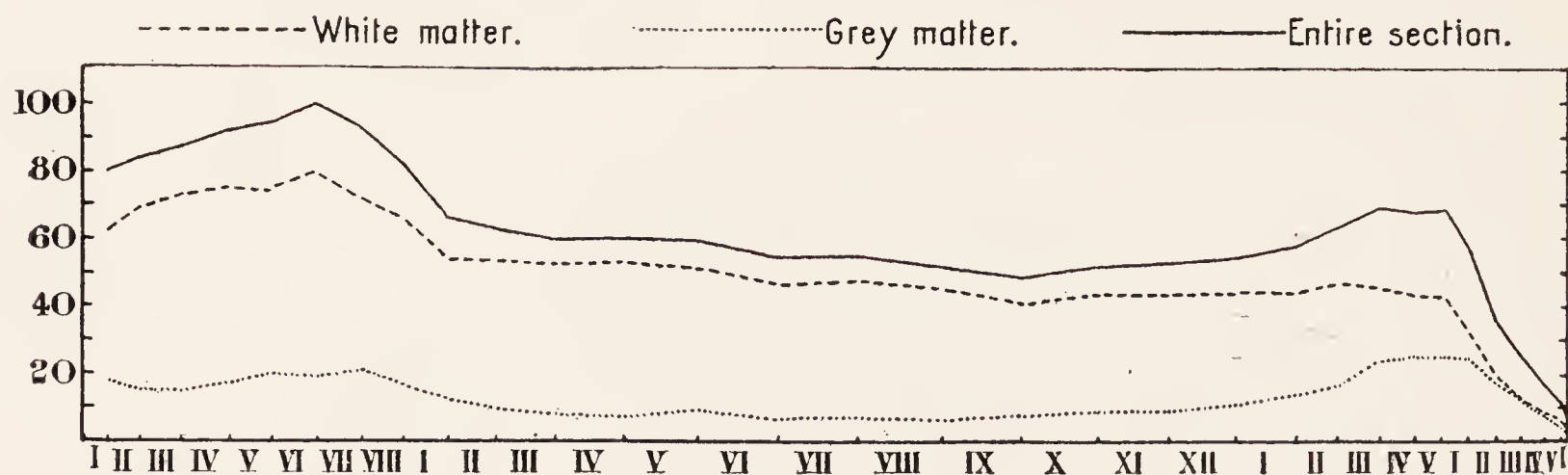

Fig. 60.—Curves showing the variations in sectional area of the gray matter, the white matter, and the entire cord in the various segments of the human spinal cord. (Donaldson and Davis.)

The gray commissure contains the central canal, and by it is divided into the *posterior commissure* (commissura posterior) and the *anterior gray commissure*

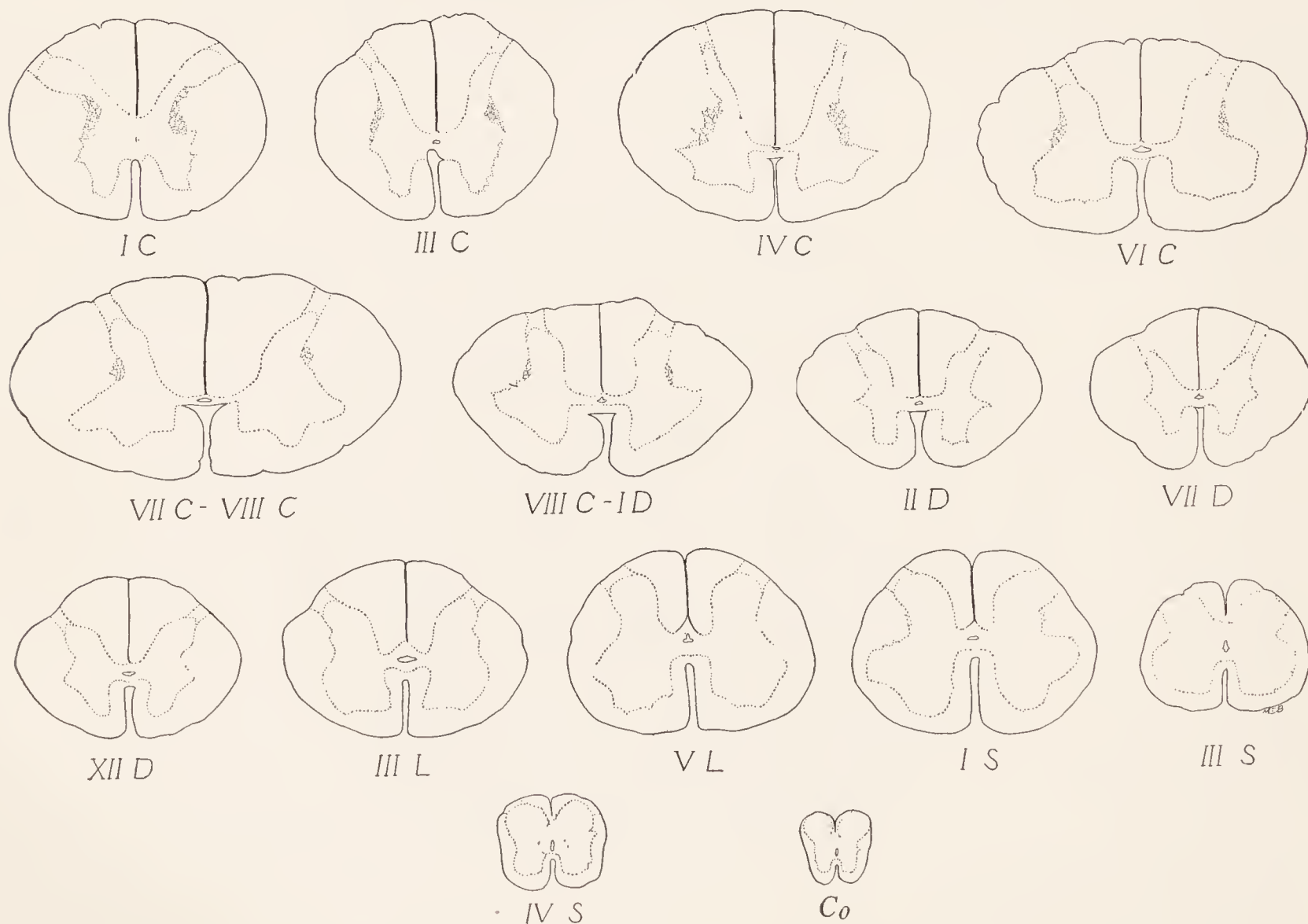

Fig. 61.—Outline drawings of sections through representative segments of the human spinal cord; C, cervical; D, dorsal or thoracic; L, lumbar; S, sacral; Co, coccygeal.

(commissura anterior grisea). Ventral to the latter many medullated fibers cross the midline, constituting the *anterior white commissure*.

The cavity of the neural tube persists as the *central canal*, which lies in the gray commissure throughout the entire length of the cord. The canal is so small as to be barely visible to the naked eye. It is lined with ependymal epithelium and the lumen is often blocked with epithelial debris. The canal, which is narrowest in the thoracic region, expands within the lower part of the conus medullaris to form a fusiform dilatation, the *ventriculus terminalis*.

CHARACTERISTIC FEATURES OF TRANSVERSE SECTIONS AT VARIOUS LEVELS OF THE SPINAL CORD

Level.	Cervical.	Thoracic.	Lumbar.	Sacral.
Outline	Oval, greatest diameter transverse	Oval to circular	Nearly circular	Circular to quadrilateral
Volume of gray matter	Large	Small	Large	Relatively large
Anterior gray column	Massive	Slender	Massive	Massive
Posterior gray column	Relatively slender, but extends far posteriorly	Slender	Massive	Massive
Lateral gray column	Absorbed in the anterior except in the upper three cervical segments	Well marked	Absorbed in the anterior column	Present
Processus reticularis	Well developed	Poorly developed	Absent	Absent
White matter	In large amount	Less than in the cervical region, but relatively a large amount in comparison to the gray matter	Slightly less than in the thoracic region; very little in comparison to the large volume of the gray	Very little
Sulcus intermedius posterior	Present throughout	Present in upper seven thoracic segments	Absent	Absent

The White Substance.—The long myelinated fibers of the cord, arranged in parallel longitudinal bundles, constitute the white substance which forms a thick mantle surrounding the gray columns. In each lateral half of the cord it is divided into the three great strands or funiculi, which have been described on the surface of the cord. The *anterior funiculus* (funiculus anterior) is bounded by the anterior median fissure, the anterior column, and the emergent fibers of the ventral roots. The *lateral funiculus* (funiculus lateralis) lies lateral to

the gray substance between the anterolateral and posterolateral sulci, *i. e.*, between the lines of exit of the ventral and dorsal roots. The *posterior funiculus* (funiculus posterior) is bounded by the posterolateral sulcus and posterior column on the one side, and the posterior median septum on the other. The septum, just mentioned, completely separates the two posterior funiculi from each other. Incomplete septa project into the white substance from the enveloping pia mater. One of these, more regular than the others, enters along the line of the posterior intermediate sulcus. It is restricted to the cervical and upper thoracic segments, is known as the *posterior intermediate septum*, and divides the posterior funiculus into two bundles, the more medial of which is known as the *fasciculus gracilis*, while the other is called the *fasciculus cuneatus*.

Characteristics of the Several Regions of the Spinal Cord.—It will be apparent from Figs. 56–59 that the size and shape of the spinal cord, as seen in transverse section, varies greatly at the different levels and that the relative proportion of gray and white matter is equally variable. Two factors are primarily responsible for these differences. One of these is the variation in the size of the nerve roots at the different levels; for where great numbers of nerve-fibers enter, they cause an increase in the size of the cord and particularly in the volume of the gray matter. It has already been pointed out that the cervical and lumbar enlargements are directly related to the large nerves supplying the extremities. The second factor is this: Since all levels of the cord are associated with the brain by bundles of long fibers, it is obvious that such long fibers must increase in number and the white matter increase in volume as we follow the cord from its caudal end toward the brain. All this is well illustrated in a diagram by Donaldson and Davis reproduced in Fig. 60.

The outline of a section of the spinal cord at the *fourth sacral segment* is somewhat quadrilateral. The total area is small and the greater part is occupied by the thick gray columns (Fig. 61). The size of the cord is much greater at the level of the *first sacral* and *fifth lumbar segments*, as might be expected from the large size of the associated nerves (Figs. 58, 61). There is both an absolute and a relative increase in the white substance, which here contains the long paths connecting the sacral portions of the spinal cord with the brain. Both the anterior and posterior columns are massive, and the anterior presents a prominent lateral angle. The large nerve-cells in the lateral part of the anterior column give rise to the fibers which run to the muscles of the leg. At the level of the *seventh thoracic segment* (Figs. 57, 61) the cross-sectional area is less than in the lumbar enlargement. Corresponding to the small size of the thoracic nerves the gray matter in this region is much reduced, both anterior and posterior columns being very slender. The apex of the latter is some distance from the surface and its cervix is thickened by a column of cells known as the nucleus dorsalis. The columna lateralis is prominent. The white matter is somewhat more abundant than in the lumbar region, and increases slightly in amount as we follow the cord rostrally through the thoracic region (Fig. 60).

A transverse section at the level of the *seventh cervical segment* is elliptic in outline and has an area greater than that of any other level of the cord (Figs. 56, 61). The white matter is voluminous and contains the long fiber tracts connecting the brain with the more caudal portions of the cord. The gray matter is also abundant, as we might expect from the large size of the seventh cervical nerve. The ventral column is especially thick and presents a prominent lateral angle. The large laterally placed nerve-cells of the anterior column are associated with the innervation of the musculature of the arm. The posterior column is relatively slender, but reaches nearly to the dorsolateral sulcus.

Blood Supply of the Spinal Cord.—Within the pia mater covering the cord there is a plexus of very small arteries (Fig. 62). In the anterior median fissure and in or near each posterolateral sulcus there can be seen larger longitudinally coursing channels, which in spite of the fact that they form integral parts of the

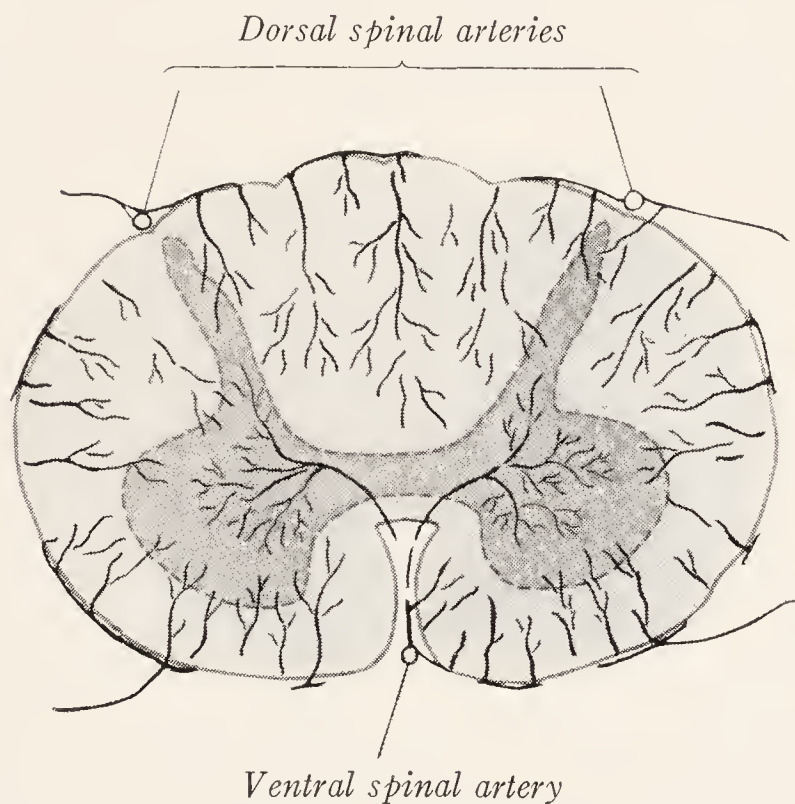

Fig. 62.—Diagram of the arteries supplying the spinal cord.

pial plexus, are usually designated as ventral and dorsal spinal arteries. The blood is brought to this plexus and to these longitudinal channels within it by the spinal branches of the vertebral, intercostal and lumbar arteries. These branches follow the spinal nerves and divide into ventral and dorsal radicular arteries which accompany the corresponding roots to the cord where they join the plexus. In the upper cervical region the ventral and dorsal spinal arteries are the direct downward continuations of branches of the vertebral arteries having the same names (*a. spinalis anterior* and *a. spinalis posterior*).

From the ventral spinal artery branches pass horizontally backward through the anterior median fissure to the gray matter where they branch and form a rich plexus which for the most part is confined to the anterior column. The remainder of the cord is supplied by numerous very small arteries which penetrate the white matter from the pial plexus.

MICROSCOPIC ANATOMY

Neuroglia.—Occupying the interstices among the true nervous elements of the spinal cord is a peculiar supporting tissue, neuroglia, the structure of which has been described in a preceding chapter. *Ependymal cells* line the central canal. Some of them send processes to terminate beneath the pia in the anterior median fissure and others send similar processes dorsally along the midline in the posterior median septum (Fig. 34). A special condensation of neuroglia surrounds the central canal and is known as the *substantia gelatinosa centralis*. Unlike the rest of the gray matter it contains many fibrous astrocytes, which elsewhere are found chiefly in the white matter while the protoplasmic astrocytes are confined to the gray substance. Beneath the pia mater and closely investing the spinal cord externally is a thin stratum of neuroglia, the *glial sheath* which is adherent to the under surface of the pia and with it forms the

pia-glial membrane. The blood-vessels, which penetrate the spinal cord, are surrounded by tubular prolongations of this membrane with the pial layer separated from the vessels only by perivascular spaces which communicate with the subarachnoid space. The *posterior median septum* is composed of neuroglia and greatly elongated ependymal elements and is in no part formed by the pia mater.

White Substance.—The white matter of the spinal cord consists of longitudinally coursing bundles of nerve-fibers, bound together by a felt-work of neuroglia fibers, a majority of which run in a direction transverse to

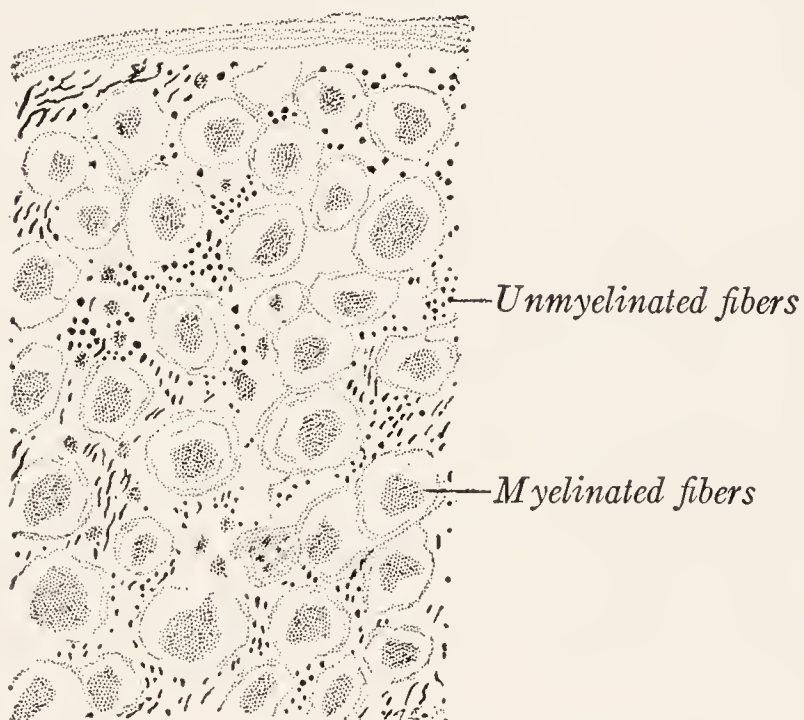

Fig. 63.—From a cross-section through the spinal cord of a rabbit showing the structure of the white matter as revealed by the Cajal method. (Cajal.)

the long axis of the nerve fibers. The neuroglia fibers are associated with the fibrous astrocytes which are scattered through the white columns. Oligodendrocytes are found in rows between the longitudinally coursing nerve-fibers. The longer expansions of these oligodendroglia cells run parallel to the myelinated nerve-fibers and with their side branches form closely woven tubular nets around them. Blood-vessels enter the cord from the pia mater and are accompanied by connective tissue from the pia and by the subpial neuroglia. It has been generally supposed that the white fascicles of the cord were composed almost exclusively of myelinated fibers; and it is true that these, partly because of their size, are the most conspicuous elements. In cross-sections stained by the Weigert method the myelin sheaths alone are stained; and since the fibers are cut at right angles to their long axes, they appear as rings. Cajal (1909) has shown that there are also great numbers of unmyelinated fibers in the longitudinal

fascicles of the cord (Fig. 63). The different fascicles differ not only in the size of their myelinated fibers but also in the proportion of unmyelinated fibers

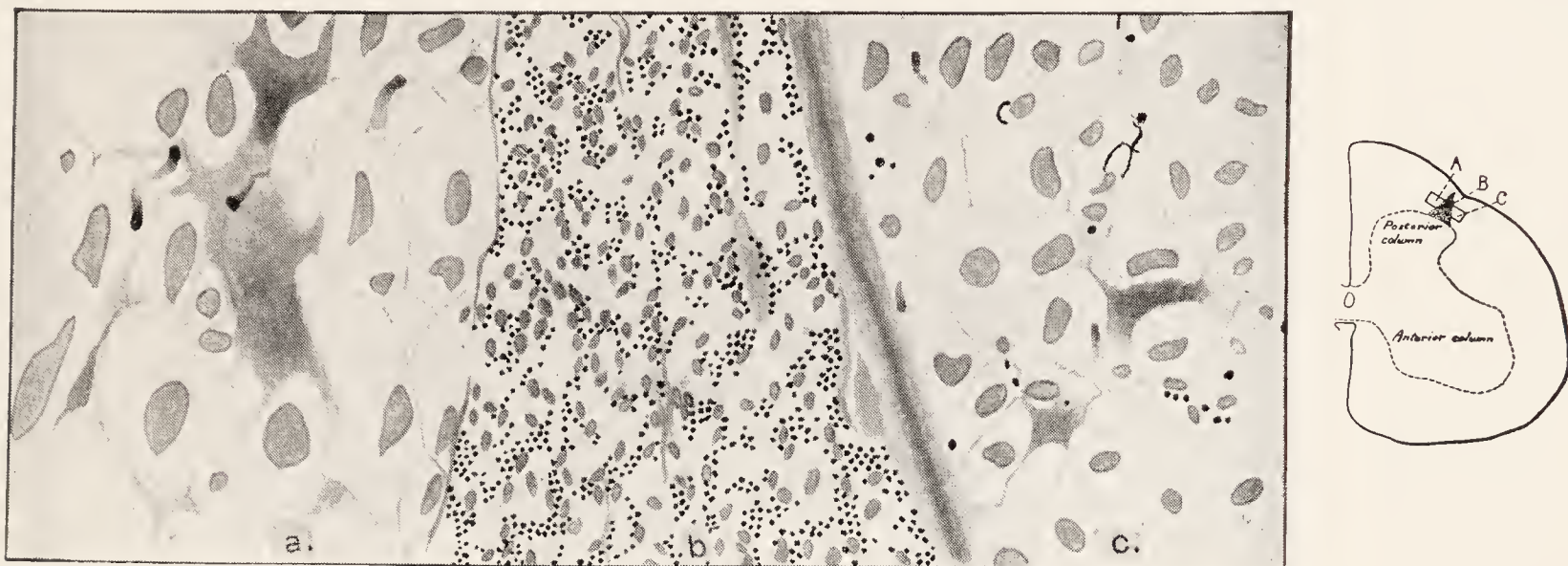

Fig. 64.—From a cross-section of the spinal cord of the cat; a narrow strip extending across the dorsolateral fasciculus in the position indicated by the sketch on the right: *a*, Fasciculus cuneatus; *b*, fasciculus dorsolateralis (Lissauer); *c*, dorsal spinocerebellar tract. The unmyelinated fibers appear as black dots. Pyridine-silver method.

which they contain. The fasciculus dorsolateralis or tract of Lissauer (Fig. 64) contains fine myelinated fibers and great numbers of unmyelinated axons. Close to it lies the dorsal spinocerebellar tract which is composed almost exclusively of large myelinated fibers.

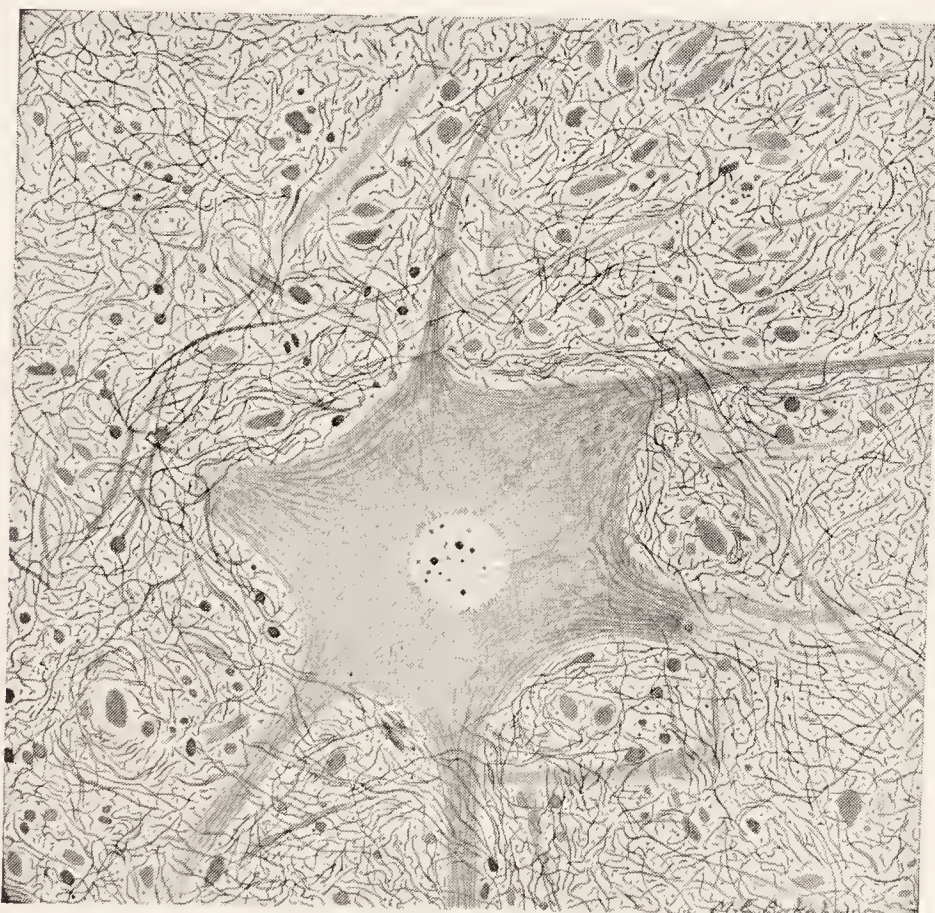

Fig. 65.—From a section through the spinal cord of a monkey; showing part of the anterior gray column including a multipolar nerve-cell and the surrounding neuropil. Pyridine-silver method.

Gray Substance.—The gray matter is composed of nerve-cells, including their dendrites, and of unmyelinated axons and smaller numbers of myelinated

fibers—all supported by a neuroglia framework and richly supplied with capillary blood-vessels. The axons of the cells of Golgi's Type I are very long and run out into the white substance or into the ventral roots. Those of the cells of his Type II are short and end within the gray matter. In addition, great numbers of collaterals from the dorsal root fibers and from the longitudinal fibers of the cord, as well as terminal branches of these fibers, enter the gray substance and ramify extensively within it, entering into synaptic relations with the neurons which it contains. The branches of the myelinated fibers soon lose their sheaths, and it is this relative scarcity of myelin which gives to this substance its gray appearance. The ramification of dendrites and unmyelinated fibers forms a very intricate feltwork throughout the gray substance (Fig. 65).

The **nerve-cells** of the spinal cord vary greatly in size. The largest are situated in the anterior column and may measure more than 100 micra. They are all multipolar, possess each a single *axon*, and may be classified in four groups: (1) Some of the cells, found in the posterior horn and particularly in the substantia gelatinosa Rolandi, belong to Golgi's Type II, with short axons confined to the gray substance. These, however, are present in relatively small numbers in the spinal cord. (2) The motor cells, situated in the anterior column and most numerous in the cervical and lumbar enlargements, are of large size and possess axons which leave the cord in the ventral roots. (3) Smaller cells are present in the lateral column in the thoracic region and give rise to the visceral efferent fibers of the ventral roots (Fig. 41). (4) Other cells of small or medium size, found chiefly in the posterior column, possess axons which pass into the white matter, where they bend sharply to become ascending or descending fibers, or divide dichotomously into ascending and descending branches (Fig. 68). Some of the ascending fibers reach the brain; the others merely connect the different levels of the spinal cord. The fibers of the latter group constitute the *fasciculi proprii* and vary greatly in length, some connecting adjacent, others, more remote, segments. Their collateral and terminal branches re-enter and ramify within the gray substance. Those which remain throughout in the same lateral half of the cord are called *association fibers*; while others, known as *commissural fibers*, cross the median plane chiefly in the white commissure (Fig. 68). Some of the commissural fibers are short and confined to a single level of the cord (Fig. 32).

Cell-columns.—The nerve-cells are not uniformly distributed throughout the gray matter, for many of them are arranged in longitudinal cell-columns. In transverse sections each of these columns appears as a distinct group of cells, somewhat separated from other similar groups within the gray matter (Fig. 66). The large motor cells of the anterior column, which give origin to the ventral root fibers may be separated into two chief groups. The cells of the *medial column* send their fibers to the musculature of the neck and trunk. The cells of the *lateral column*, found only in the cervical and lumbar enlargements, send their fibers to the muscles of the limbs.

The medial column may be subdivided into two. One of these, known as the *anteromedian cell-column*, occupies the medial part of the anterior column throughout almost its entire length, being absent only in the fifth lumbar and first sacral segments. Behind it is the *posteromedian cell-column*, which is, however, present only in the thoracic and first lumbar segments and for a short stretch in the cervical region. The lateral column of cells consists of four parts: (1) the *anterolateral cell-column*, present in the fourth to the eighth cervical and in the second lumbar to the second sacral segments; (2) the *posterolateral cell-column* in the last five cervical, last four lumbar, and first three sacral segments; (3) the *retroposterolateral cell-column* in the eighth cervical, first thoracic, and first three sacral segments, and (4) the *central cell-column* in the second lumbar to the second sacral segments.

The *intermediolateral cell-column* is found in the lateral column in the thoracic region of the cord and is prolonged downward into the upper lumbar segments. It is composed of relatively small cells, the axons of which run through the ventral roots, spinal nerves, and white rami communicantes into the sympathetic nervous system (Fig. 41). They have to do with the innervation of smooth and cardiac muscle and glandular tissue. The longitudinal extent of this column corresponds quite accurately to that of the spinal origin of the white rami. A group of cells, having a similar function, is also found in the third and fourth sacral segments.

The *cells of the posterior gray column* are smaller, as a rule, than those of the ventral column; and except for the nucleus dorsalis they are not arranged in definite groups. They are concerned with the reception and distribution of the impulses entering along the fibers of the dorsal roots.

The *nucleus dorsalis*, or column of Clarke, is a group of large cells in the medial part of the base of the posterior column. It extends from the last cervical or first thoracic to the first or second lumbar segments. It is a prominent feature in cross-sections of the thoracic cord, appearing as a well-defined oval area richly supplied with collaterals from the dorsal roots. The cells have an oval or pyriform shape; each has several dendritic processes and an axon which enters the lateral funiculus, within which it runs toward the cerebellum in the dorsal spinocerebellar tract.

The Spinal Reflex Mechanism.—In the next chapter we shall consider at length the long ascending and descending paths in the white substance of the cord by which afferent impulses from the spinal nerves reach the brain, and those through which the motor centers of the brain exert in return a controlling influence over the spinal motor apparatus. But fully as important as these are the purely intraspinal connections—the spinal reflex mechanism. The dorsal root fibers subserving tactile, thermal, painful and proprioceptive sensations enter into synaptic relations within the gray matter of the spinal cord not only with secondary sensory neurons that relay the impulses onward toward the cerebral cortex but also with association and commissural neurons which are concerned with spinal reflexes (Fig. 68).

A **reflex arc** in its simplest form may be made up of only two neurons, the primary sensory and motor neurons with a synapse in the gray matter of the

anterior column (Fig. 32). It consists of the following parts: (1) a receptor, the peripheral sensory ending; (2) a conductor, the afferent nerve-fiber; (3) a

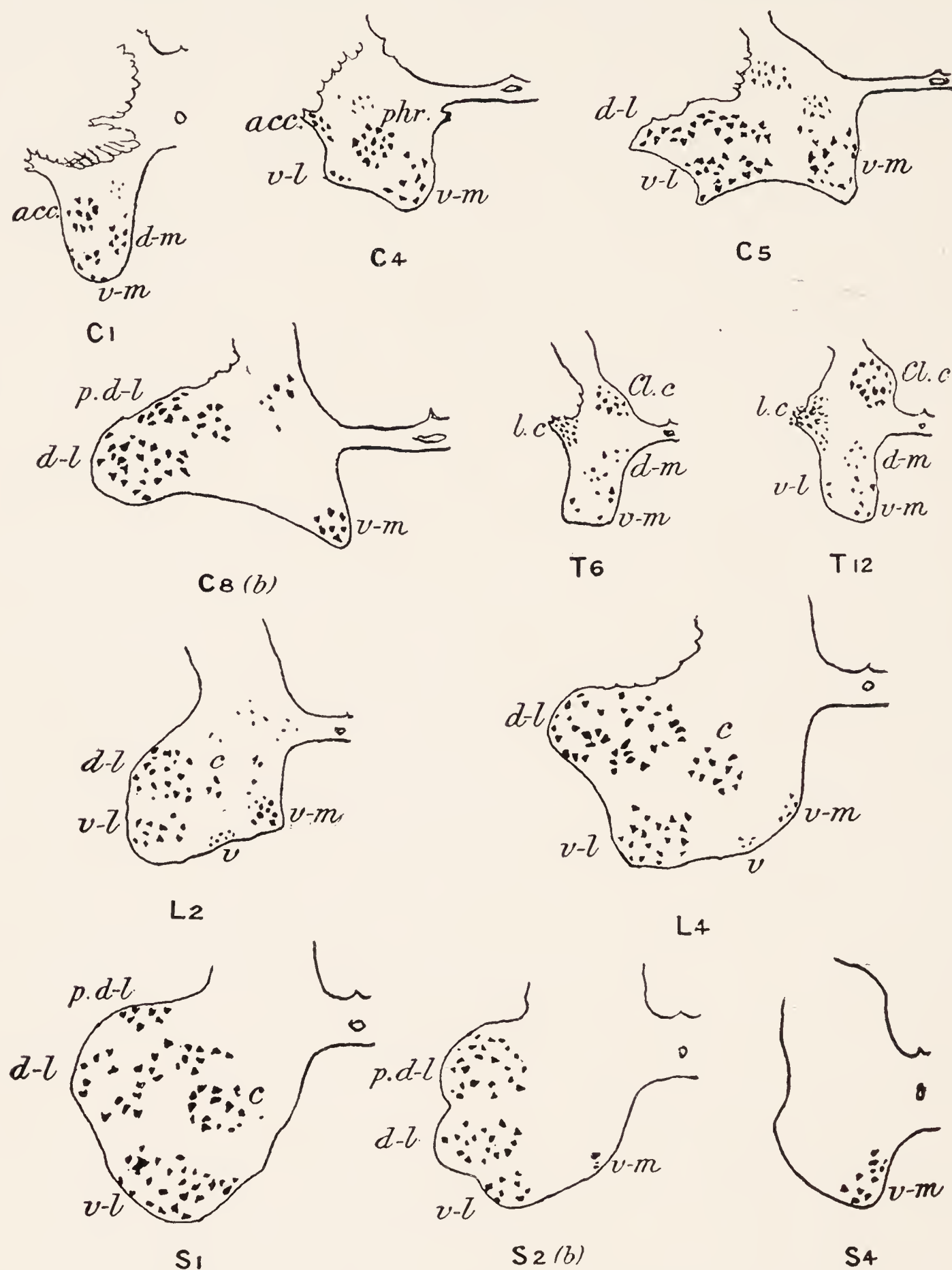

Fig. 66.—Outline sketches of ventral horn of left side of cord at different levels, showing the relative number and position of the chief cell-groups: *C*₁, *C*₄, *T*₆, etc., indicate the segments—*e. g.*, first cervical, fourth cervical, sixth thoracic; *C*₈ (*b*), lower part of eighth cervical. The following letters designate the cell-groups: *v-m*, Anteromedian; *d-m*, posteromedian; *v-l*, anterolateral; *d-l*, posterolateral; *p. d-l*, retroposterolateral; *v* in *L*₂, *L*₄, ventral; *c* in *L*₂, *L*₄, *S*₁, central; *l. c.* in *T*₆, *T*₁₂, intermediolateral; *acc.* in *C*₁, *C*₄, accessorius; *phr.* in *C*₄, phrenic; *Cl.c.* in *T*₆, *T*₁₂, nucleus dorsalis. (Bruce, Quain's Anatomy.)

center, including the synapse in the anterior column; (4) a second conductor, the efferent nerve-fiber; and (5) an effector, the muscle-fiber. Usually, however, there are interposed between the primary sensory and motor elements

one or more intermediate neurons. These, when restricted to one side of the cord, are known as *association neurons*; when their axons cross the median plane, as many of them do through the anterior white commissure, they are called *commissural neurons*. When the circuit is complete within a single neural segment it may be said to be intrasegmental (Fig. 32); if it extends through two or more such segments it is an intersegmental reflex arc.

Intersegmental Reflex Arcs.—Impulses entering the spinal cord through a given dorsal root may be transmitted to the primary motor neurons of another segment by way of the ascending and descending branches of the dorsal root fibers, and along the fibers of the fasciculi proprii (Figs. 67, 68). A full account of these two pathways will be presented in the next chapter, but a word of explanation is required here. The *fibers of the dorsal root* divide, soon after

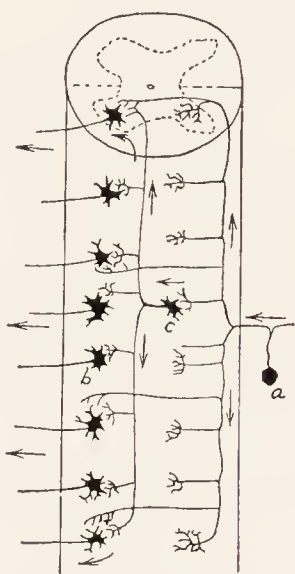

Fig. 67.—Diagram of the spinal cord, showing the elements concerned in a diffuse unilateral reflex: *a*, Spinal ganglion cell giving origin to a dorsal root fiber, one branch of which enters the cord and divides into an ascending and a descending branch; *b*, motor cell in anterior column; *c*, association neuron with axon in the lateral fasciculus proprius (Cajal).

their entrance into the cord, into long ascending and shorter descending branches, which together form the greater part of the posterior funiculus and give off many collaterals to the gray matter of the successive levels of the cord (Fig. 67). Many of the ascending branches reach the brain; but the others terminate, as do the descending branches and all the collaterals, in the gray matter of the cord. The *fasciculi proprii* immediately surround the gray columns and consist of ascending and descending fibers, which arise and terminate within the gray substance of the cord (Fig. 68). Most of these fibers remain on the same side as *association fibers* concerned in unilateral reflexes. Others cross in the anterior white commissure and are *commissural fibers* concerned in crossed reflexes. Afferent impulses may be transmitted along the cord in either direction by the branches of the dorsal root fibers; or by means of synapses in the gray matter they may be transferred to the long association and commissural fibers and conveyed to the primary motor neurons of the same or opposite side in more or less distant segments. The course of a nerve impulse in a unilateral intersegmental reflex is indicated on the left side of Fig. 68, while

on the right side of the same figure are shown the elements concerned in crossed reflexes.

The observations of Coghill (1913 and 1914) and of Herrick and Coghill (1915) tend to show that the simple form of reflex arc illustrated in Fig. 32 is not the primitive type. In larval *Amblystoma* the first arcs to become functionally mature are composed of chains of many neurons, so arranged that every effective cutaneous stimulus elicits the same complex response of the entire somatic musculature, *i. e.*, the swimming movement. It is of particular interest to note that in this primitive reflex mechanism the sensory root fibers arise from giant cells located within the spinal cord and that the motor root fibers are collaterals from

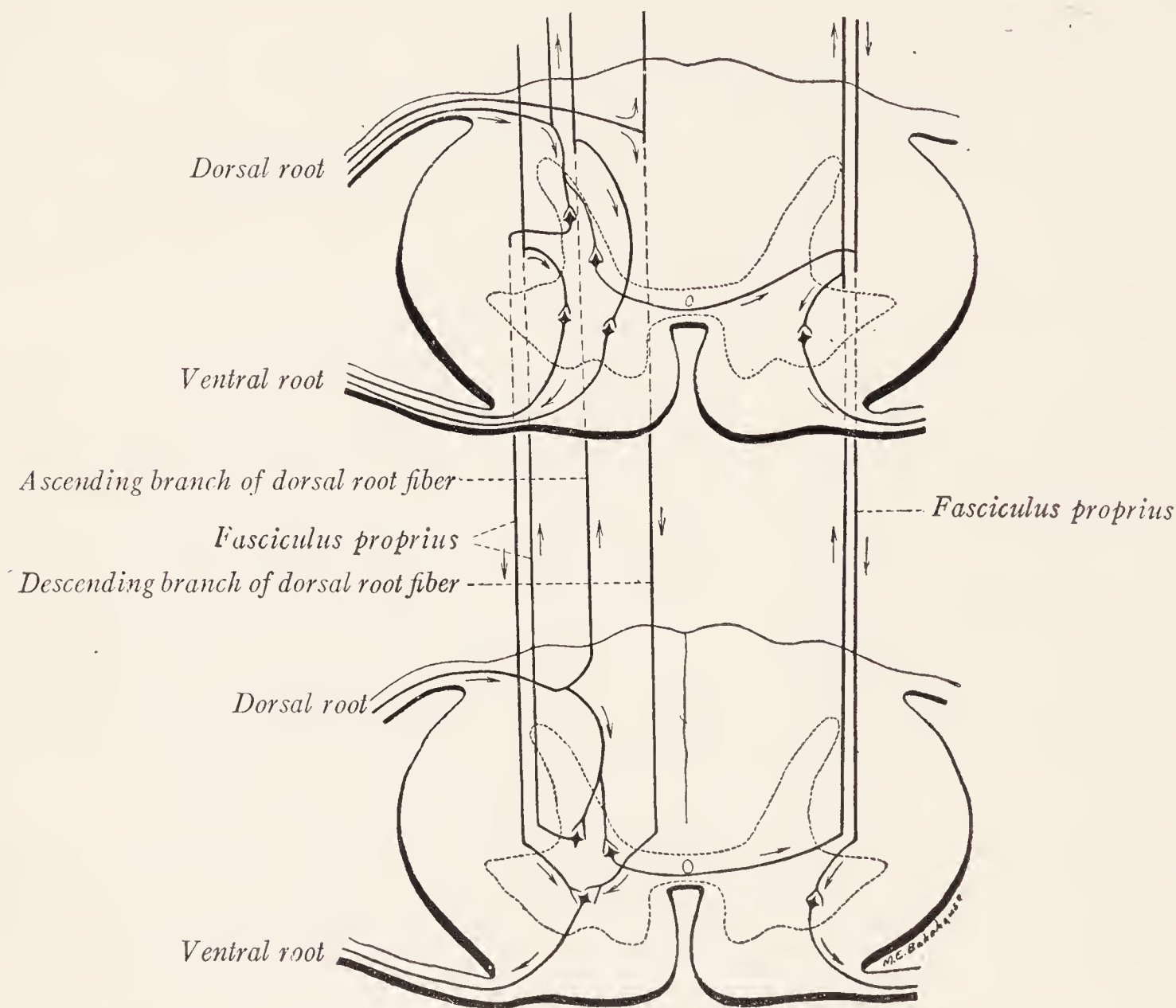

Fig. 68.—Diagram of the spinal cord, showing fibers of the fasciculi proprii and other elements concerned in intersegmental reflexes.

a central motor tract. In adult *Amblystoma* these sensory and motor elements are replaced by the usual type of primary sensory and motor neurons. The primitive reflex system characteristic of larval *Amblystoma* is not found in mammals. In the cat embryo it has been shown that individual reflexes can be elicited before mass responses, and the time of first appearance of these reflexes coincides with that of the completion of the reflex arcs through the development of collaterals from the dorsal root fibers. (Windle, O'Donnell and Glasshagel, 1933, 1934.)

We may mention as an example of a reflex arc involving many segments of the cord the "scratch-reflex" of the dog, which has been very carefully investigated by Sherrington (1906). If, some time after transection of the spinal cord

in the low cervical region, the skin covering the dorsal aspect of the thorax be stimulated by pulling lightly on a hair, the hind limb of the corresponding side begins a series of rhythmic scratching movements. By degeneration experiments it was shown that this reflex arc probably includes the following elements: (1) a primary sensory neuron from the skin to the spinal gray matter of the corresponding neural segment; (2) a long descending association neuron from the shoulder to the leg segments, and (3) a primary motor neuron to a flexor muscle of the leg (Fig. 69).

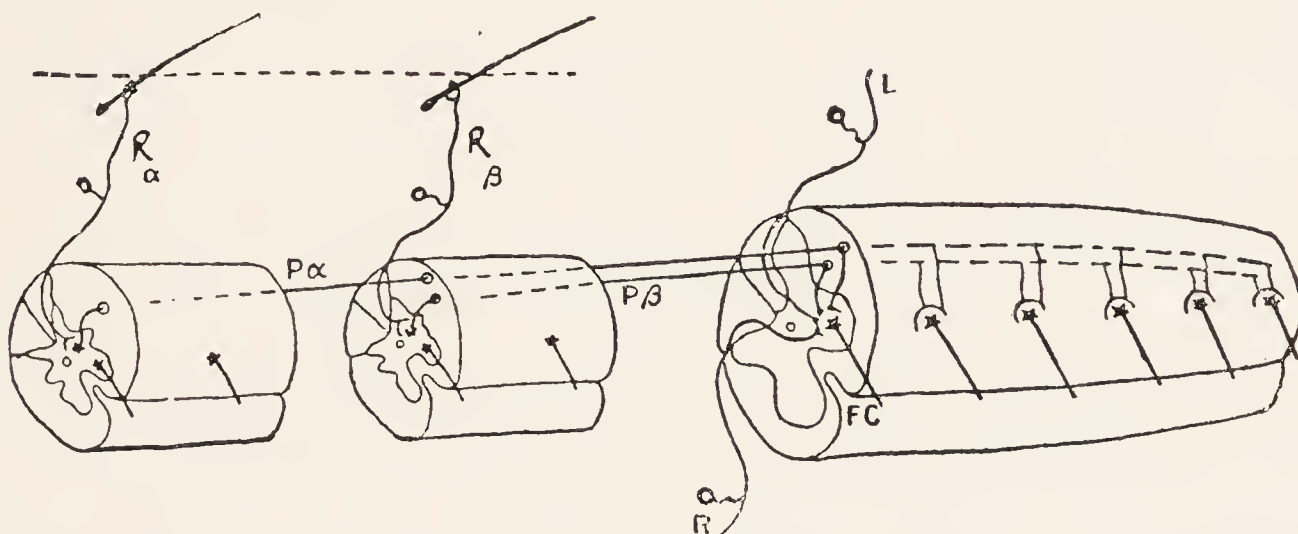

Fig. 69.—Diagram of the spinal arcs involved in the scratch-reflex: $R\alpha$ and $R\beta$, Receptive paths from hairs in the dorsal skin of left side; $P\alpha$ and $P\beta$, association neurons; FC , motor fibers of ventral root. (Sherrington.)

A **primary motor neuron** seldom, if ever, belongs exclusively to one arc, but serves as the final channel to which many streams converge. Its perikaryon gives off wide-spread dendritic processes, through which it comes into relation with the ramifications of axons from many different sources. In this way impulses reach it from the dorsal roots, and from the fasciculi proprii of the spinal cord, as well as from a number of tracts which descend into the spinal cord from centers in the brain (the corticospinal, rubrospinal, tectospinal, and vestibulospinal tracts). The primary motor neuron is, as Sherrington has said, "*the final common path.*"

CHAPTER VII

FIBER TRACTS OF THE SPINAL CORD

THE fibers composing the white substance of the spinal cord are not scattered and intermingled at random, but, on the contrary, those of a given function are grouped together in more or less definite bundles. A bundle of fibers all of which have the same origin, termination, and function is known as a *fiber tract*. The *funiculi* of the spinal cord are composed of many such tracts of longitudinal fibers, which, while occupying fairly definite areas, blend more or less with each other, in the sense that there is considerable intermingling of the fibers of adjacent tracts. It is convenient to have a name for certain obvious subdivisions of the funiculi which contain fibers belonging to more than one tract. Such a mixed bundle is properly called a *fasciculus*:

THE INTRAMEDULLARY COURSE OF THE DORSAL ROOT FIBERS

The central end of a dorsal root breaks up into many rootlets or filaments (*fila radicularia*), which enter the spinal cord in linear order along the line of the posterior lateral sulcus. As it enters the cord each filament can be seen to separate into a larger medial and a much smaller lateral division. The fibers of the *medial division* are of relatively large caliber and run over the tip of the posterior column into the posterior funiculus (Fig. 72). Those of the *lateral division* are fine and enter a small fascicle which lies along the apex of the posterior column, the *fasciculus dorsolateralis* or tract of Lissauer. Very soon after its entrance into the cord each dorsal root fiber divides in the manner of a Y into a longer ascending and a shorter descending branch (Fig. 70).

The **ascending branches of the fibers of the medial division** of the dorsal root run for considerable but varying distances in the posterior funiculus; some from each root reach the medulla oblongata, others terminate at different levels in the gray matter of the spinal cord. At the level of their entry into the cord these fibers occupy the lateral portion of the *posterior funiculus*; but in their course cephalad, as each successive root adds its quota, those from the more caudal roots are displaced medianward. In this way the longer fibers come to occupy the medial portion of the posterior funiculus (Fig. 71). In the cervical region the long ascending fibers from the sacral, lumbar, and lower thoracic roots constitute a well-defined medially placed bundle, the *fasciculus gracilis*, separated from the rest of the posterior funiculus by the posterior intermediate septum. Those of the long ascending fibers, which finally reach the brain, terminate in gray masses in the posterior funiculi of the medulla oblongata (nucleus of the funiculus gracilis and nucleus of the funiculus cuneatus). Since

the number of these long ascending branches must increase from below upward it is easy to understand the progressive increase in size of the posterior funiculus from the sacral to the cervical region (Fig. 61).

The *fasciculus gracilis* or column of Goll and *fasciculus cuneatus* or column of Burdach are composed for the most part of these ascending branches of the dorsal root fibers, the former containing those which have the longest intra-medullary course.

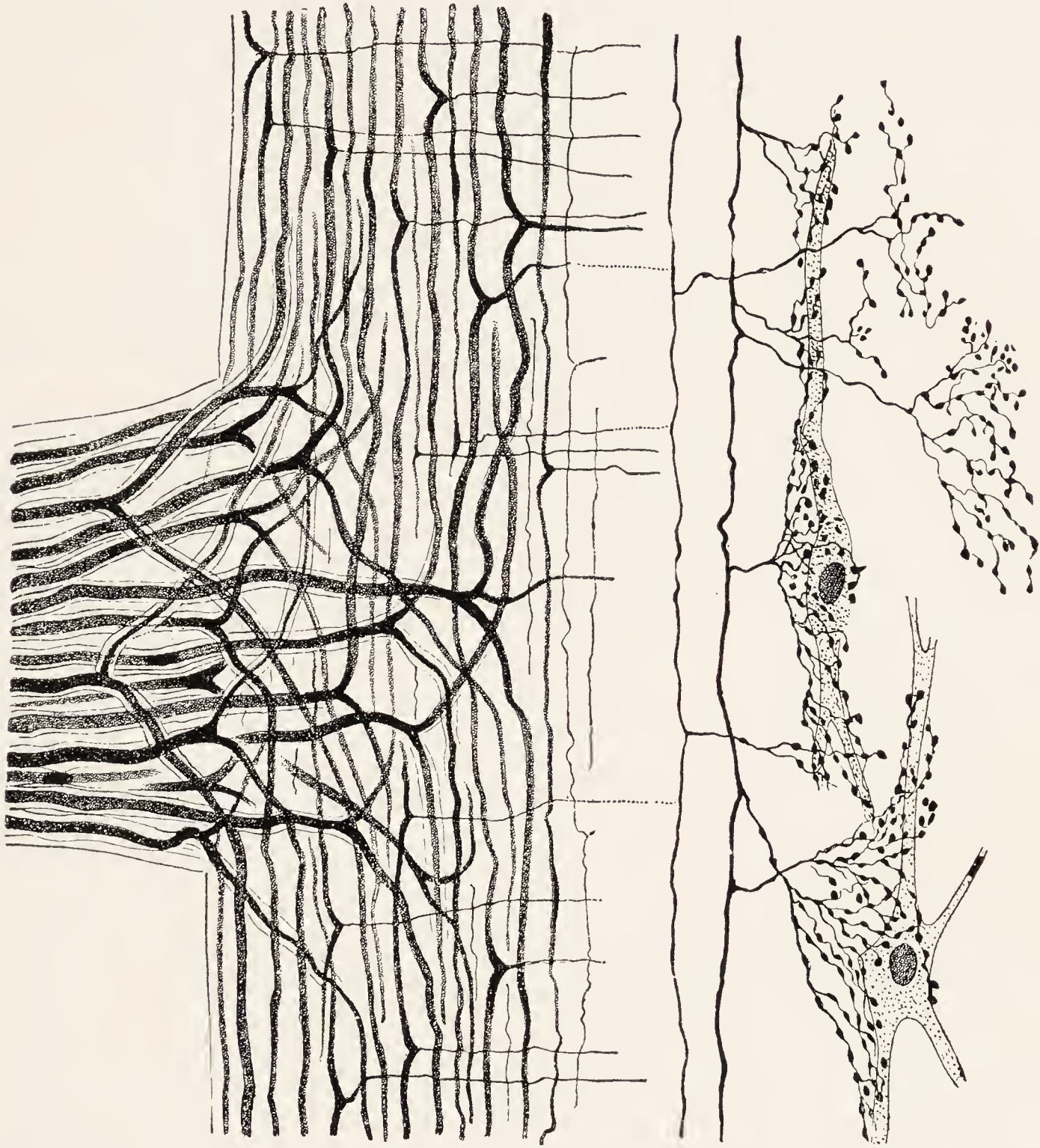

Fig. 70.—Bifurcation of the dorsal root fibers within the spinal cord into ascending and descending branches, which in turn give off collaterals; the termination of some of these collaterals in synaptic relation to cells of the posterior gray column. (Cajal, Edinger.)

The descending branches of the fibers of the medial division of the dorsal root are all relatively short. The shortest terminate at once in the gray matter of the posterior column. Others descend in the *fasciculus interfascicularis*, or comma tract of Schultze, which is situated between the *fasciculus gracilis* and the *fasciculus cuneatus*; and still others run near the posterior median septum in the *septomarginal fasciculus* (Figs. 76, 78). In both of these fascicles they are

intermingled with descending fibers, arising from cells within the gray matter of the spinal cord.

Collaterals.—At intervals along both ascending and descending branches collaterals are given off which run ventrally to end in the gray matter (Fig. 70). They are much finer than the fibers from which they arise, and the total number arising from a given fiber is rather large. Some of them end in the ventral gray column; others, in the posterior gray column, including the substantia gelatinosa and the nucleus dorsalis; still others run through the dorsal commissure to the opposite side of the cord, where they appear to end in the posterior columns

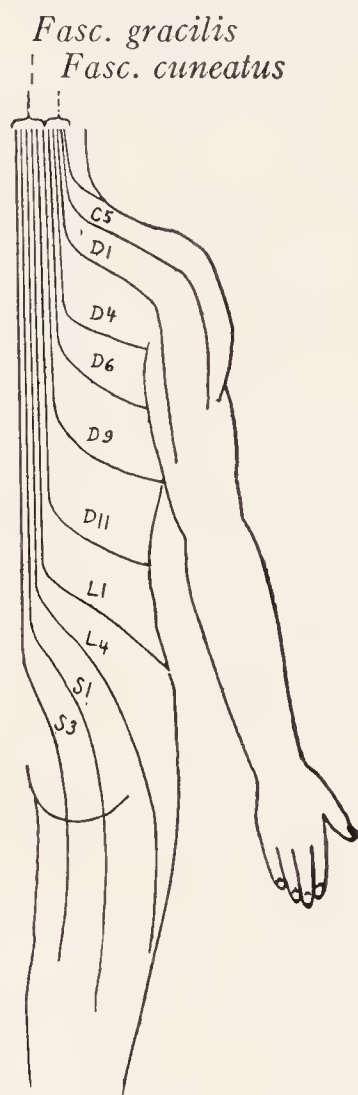

Fig. 71.—Diagram to illustrate the arrangement of the ascending branches of the dorsal root fibers within the posterior funiculus of the spinal cord.

(Fig. 72). In Fig. 70 there are illustrated the arborizations formed by some of these collaterals about cells of the posterior column.

The *terminals* of the descending branches and of those ascending branches, which do not reach the brain, end as do the collaterals within the gray matter of the spinal cord.

The **fibers of the lateral division** of the dorsal root are all very fine. The majority are unmyelinated and can be recognized only in preparations in which the axons are stained. A good account of their appearance in Golgi preparations has been given by Barker (1899). In Weigert preparations one must look carefully to find the fine myelinated fibers contained in this division. But in pyridine-silver preparations great numbers of delicate axons can be seen to turn lateralward as the root filament enters the cord. These constitute the lateral division

of the root and enter the *dorsolateral fasciculus* or tract of Lissauer (Fig. 72). The medial division, on the other hand, consists exclusively or almost exclusively of myelinated fibers and all of the large fibers from the root enter it. The fibers of the lateral division of the root divide into ascending and descending branches, both of which, however, are very short. The ascending branch, which is the longer of the two, does not extend more than the length of one or two segments in the long axis of the cord (Ranson, 1913, 1914).

The **dorsolateral fasciculus**, or tract of Lissauer, lies between the apex of the posterior column and the periphery of the cord, and varies greatly in shape and size at the different levels (Figs. 56–59). It is composed of unmyelinated

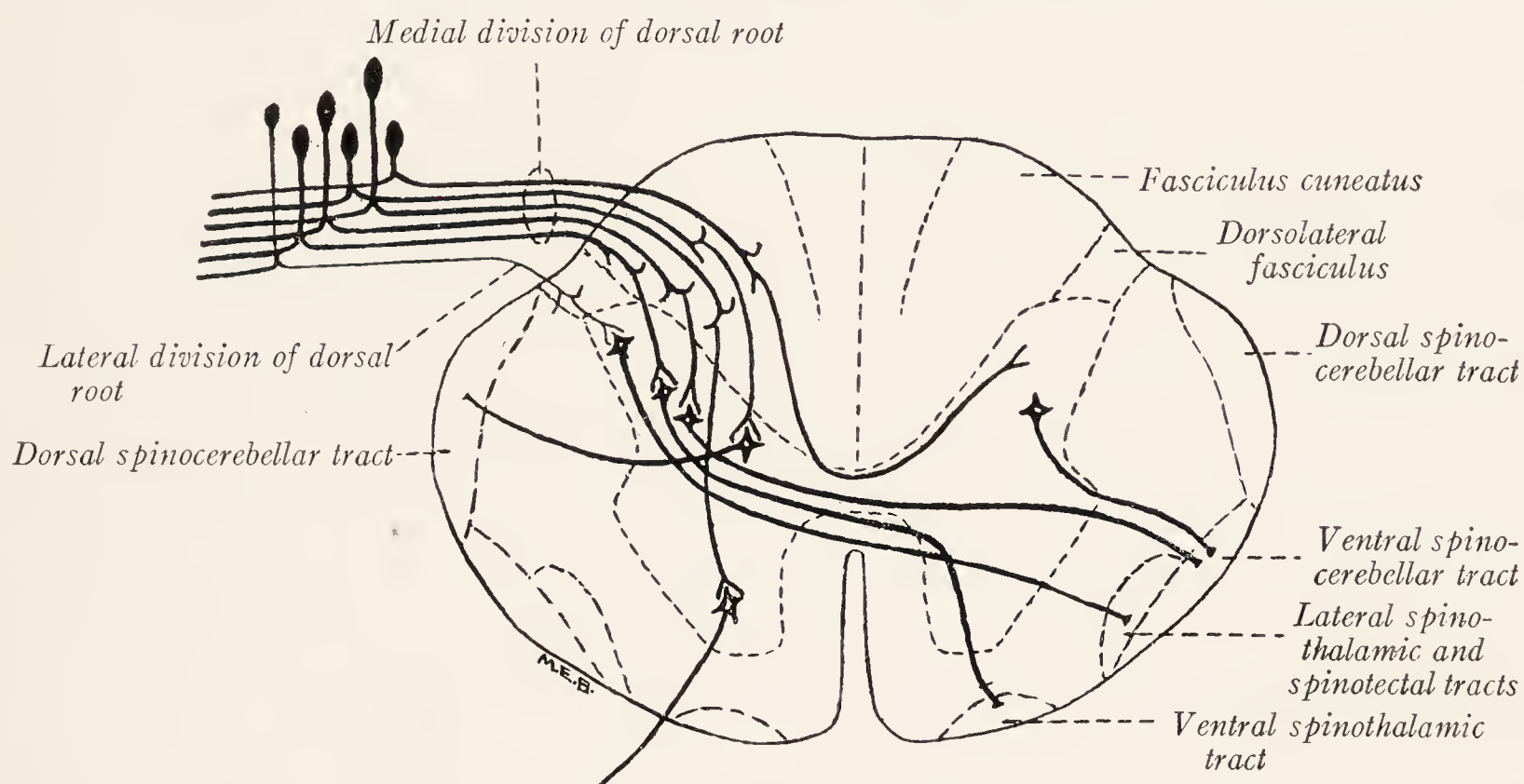

Fig. 72.—Diagram of the spinal cord and dorsal root, showing the divisions of the dorsal root, the collaterals of the dorsal root fibers, and some of the connections which are established by them.

and fine myelinated fibers, which are derived in part from the lateral division of the dorsal root and in part arise from cells in the neighboring gray matter (Fig. 64).

AFFERENT PATHS IN THE SPINAL CORD

We have been at some pains to make clear the course and distribution of the dorsal root fibers within the spinal cord because all afferent impulses which reach the cord are carried by them. Interoceptive fibers from the viscera, proprioceptive fibers from the muscles, tendons, and joints, as well as exteroceptive fibers from the skin are included in these roots; and among the latter group are several subvarieties, mediating the afferent impulses out of which the sensations of touch, heat, cold, and pain are elaborated. An important problem which in great measure awaits solution is this: How are the fibers of the different functional varieties distributed in the spinal cord?

The **proprioceptive fibers**, which terminate at the periphery in neuromuscular and neurotendinous spindles and in Pacinian corpuscles, are known to

be myelinated. They must, therefore, pass through the well myelinated medial division of the dorsal root into the posterior funiculus. As shown by Brown-Séquard in 1847 by a study of patients with unilateral lesions of the spinal cord, sensations from the muscles, joints, and tendons reach the brain without undergoing a crossing in the spinal cord. This and other evidence point unmistakably to the long ascending branches of the dorsal root fibers, which are continued uncrossed in the posterior funiculus to the medulla oblongata, as the conductors of this type of sensation. When these fibers are destroyed by a tumor or other lesion confined to the posterior funiculus, muscular sensibility and the recognition of posture are abolished, while touch, pain, and temperature sensations remain intact (Dejerine, 1914).

No better exposition of the *proprioceptive functions* could be furnished than by describing the sensory deficiencies found in cases of tabes dorsalis or locomotor ataxia, a disease in which there is degeneration of the posterior funiculi. Lying in bed, with eyes closed, a tabetic may not be able to say in what position his foot has been placed by an attendant because afferent impulses from the muscles, joints, and tendons fail to reach the cerebral cortex and arouse sensations of posture. Not only are the sensations of this variety lacking, but the unconscious reflex motor adjustments initiated by proprioceptive afferent impulses are also impaired. Standing with feet together and eyes closed, the patient loses his balance and sways from side to side. In walking his gait is uncertain and the movements of his limbs poorly coordinated. All of this motor incoordination is explained by a loss of the controlling afferent impulses from the muscles, joints, and tendons.

Some of the fibers which ascend in the posterior funiculus to reach the nucleus gracilis and cuneatus convey a peculiar form of sensation, a sense of vibration such as is produced by the handle of a tuning-fork resting upon subcutaneous bone. Sensitiveness to vibration is lost along with muscle sense in degeneration of the posterior funiculus.

The long ascending fibers of the posterior funiculus, which reach the brain and end in the nucleus gracilis and cuneatus, are for the most part proprioceptive in function (Fig. 235). The connections which they make there can best be considered in another chapter. Collaterals and many terminal branches end in the gray matter of the cord, entering into *synaptic relations with the neurons of the spinocerebellar paths* and with neurons belonging to spinal reflex arcs.

Proprioceptive Paths to the Cerebellum.—The spinocerebellar tracts are concerned with the transmission to the cerebellum of afferent impulses from the muscles, joints, and tendons, which remain, however, at a subconscious level (Marburg, 1904; Bing, 1906; Dejerine, 1914). We may, therefore, appropriately consider these paths at this time.

The **dorsal spinocerebellar tract** (fasciculus spinocerebellaris dorsalis, direct cerebellar tract of Flechsig, fasciculus cerebellospinalis) is a well-defined bundle at the surface of the lateral funiculus just ventral to the posterior lateral sul-

cus (Figs. 72, 78). In cross-section it has the form of a flattened band, situated between the periphery of the cord and the lateral corticospinal tract. It begins in the upper lumbar segments, is prominent in the thoracic and cervical portions of the cord and transmits impulses to the cerebellum from the muscles of the trunk and legs. It consists of uniformly large fibers, which take origin from the cells of the nucleus dorsalis of the same side and perhaps to a slight extent from those of the opposite side (Pass, 1933; Strong, 1936). This nucleus forms a prominent feature of the sections through the thoracic portion of the cord, but is not found above the eighth cervical nor below the second lumbar segments. A conspicuous bundle of myelinated collaterals from fibers of the fasciculus cuneatus run to this nucleus where their arborizations form baskets about the individual cells of the nucleus. *The fibers arising from the cells of the nucleus dorsalis run to the periphery of the lateral funiculus, where they turn rostrally and form the dorsal spinocerebellar tract.* We will follow this tract into the brain in a later chapter. Here we need only say that it reaches the cerebellum by way of the restiform body (Fig. 235).

The **ventral spinocerebellar tract** constitutes the more superficial portion of a large ascending bundle of fibers, known as the fasciculus anterolateralis superficialis or Gowers' tract, which also includes the spinotectal and lateral spinothalamic tracts (Fig. 72). It is situated at the periphery of the lateral funiculus ventral to the tract we have just considered. It is said to consist of *fibers which arise from the cells of the posterior gray column and intermediate gray matter of the same and the opposite side* (Page May, 1906; Dejerine, 1914). In a subsequent chapter we shall trace these fibers by the way of the medulla, pons, and anterior medullary velum to the cerebellum (Fig. 235).

From what has been presented above it will be apparent that collaterals and terminal branches of proprioceptive dorsal root fibers enter into synaptic relations with certain intraspinal neurons, the axons of which run to the cerebellum by way of the ventral and dorsal spinocerebellar tracts. The entire path from periphery to cerebellum, therefore, consists of two neurons with a synaptic interruption in the gray matter.

Interoceptive fibers are present in the thoracic and upper lumbar dorsal roots, but are either absent or very few in number in the others. We know practically nothing about their intraspinal course in mammals. They will be considered in the chapter on the Sympathetic Nervous System.

Exteroceptive fibers carry cutaneous afferent impulses from the skin to the spinal cord and there is good reason for believing that there is a separate group of fibers for each of the modalities: touch, warmth, cold, and pain. In the spinal cord it is certain that tactile impulses follow a separate path.

The **sensory dissociation**, characteristic of syringomyelia, gives information concerning the course of the sensory pathways within the spinal cord. In this disease, cavity formation begins in the region of the central canal and soon destroys the commissures. There results a loss of pain and temperature sensa-

tions in the corresponding segments of the body with unimpaired tactile sensibility. The root fibers mediating pain and temperature sensations end almost at once in the gray matter; and the sensory fibers of the second order promptly cross the midline in the anterior commissure (Fig. 73). They are destroyed in syringomyelia. The touch fibers ascend for some distance in the posterior funiculus of the same side (Head and Thompson, 1906; Dejerine, 1914). As these fibers ascend they give off collaterals to the gray matter of the successive levels of the spinal cord through which they pass. The tactile impulses from a given root, therefore, do not enter the gray matter all at once, but filter forward through the collaterals and terminals of these dorsal root fibers to reach the posterior gray column in a considerable number of segments above that at which the root enters the cord. Within the posterior gray column at these

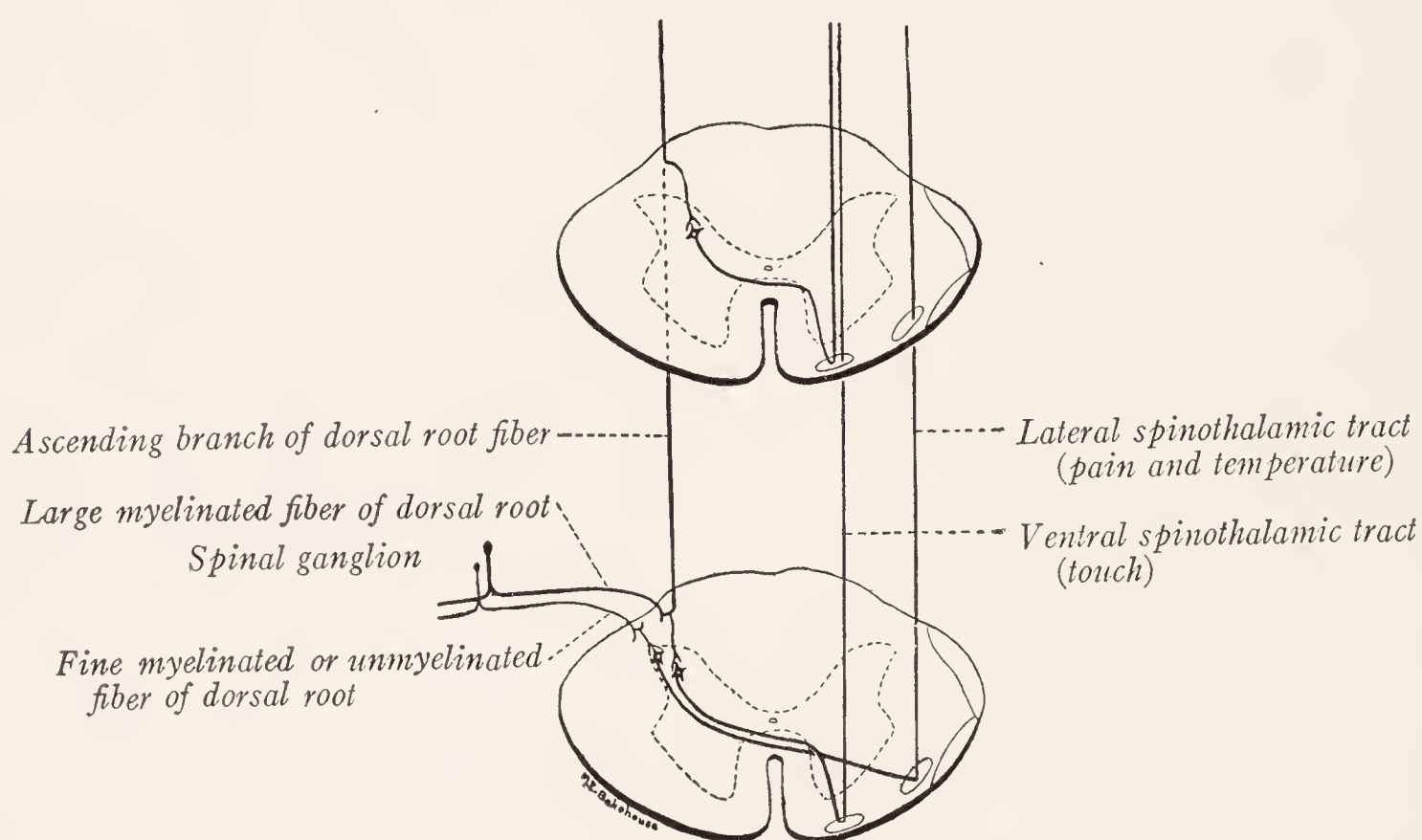

Fig. 73.—Exteroceptive pathways in the spinal cord.

successive levels the terminals and collaterals of the tactile fibers establish synaptic connections with neurons of the second order. The axons of these neurons form the ventral spinothalamic tract of the opposite side (Fig. 73). If the tactile fibers of the second order are destroyed in the anterior commissure at one level they are likely to be intact at another level so that tactile impulses can get past the lesion in syringomyelia. Muscle sensibility is not involved because the fibers concerned extend up the posterior funiculus without crossing.

The **ventral spinothalamic tract** is an ascending bundle of fibers found in the anterior funiculus. It *mediates tactile sensibility and consists of fibers which take origin from cells in the posterior column of the opposite side, cross the median plane in the anterior white commissure, and ascend in the ventral funiculus to end within the thalamus* (Fig. 73). It is possible that many of the fibers do not reach the thalamus directly, but terminate in the gray matter of the cord and medulla

oblongata in relation to other neurons, whose axons continue the course to the thalamus. If this be so the path consists in part of relays of shorter neurons (Dejerine, 1914).

The uncrossed path in the posterior funiculus for tactile impulses, entering the cord through any given dorsal root, overlaps by many segments the crossed path in the ventral funiculus (Fig. 230). Some of the uncrossed fibers even reach the nuclei of the funiculus gracilis and funiculus cuneatus in the medulla oblongata. This extensive overlapping of the crossed by the uncrossed path accounts for the fact that lateral hemisection of the human spinal cord rarely causes marked disturbance of tactile sensibility below the lesion (Petrén, 1902; Head and Thompson, 1906).

The Lateral Spinothalamic Tract.—It seems to be well established that the dorsal root fibers, which serve as pain conductors, terminate in the gray matter almost at once after entering the cord, and come into synaptic relations with neurons of the second order, whose axons run in the lateral spinothalamic tract. *From cells in the posterior column fibers arise, which in man cross to the opposite side of the cord in the anterior white commissure and ascend in the lateral spinothalamic tract to end in the thalamus* (Figs. 73, 231). This is a tract of ascending fibers situated in the lateral funiculus under cover of the ventral spinocerebellar tract. Together with the spinotectal and ventral spinocerebellar tracts it forms the fasciculus anterolateralis superficialis (of Gowers). *It mediates pain and temperature sensations.*

The Conduction of Sensations of Pain, of Heat, and of Cold.—The small myelinated fibers, which convey thermal sensibility, and the fine myelinated and unmyelinated fibers, which convey pain, enter the spinal cord through the lateral division of the dorsal root and end in the substantia gelatinosa Rolandi. It is well established on the basis of clinical observations that the paths for sensations of heat and cold follow closely those for pain. They pass through the gray matter immediately after entering the cord, cross to the opposite side, and ascend in the lateral spinothalamic tract. According to May (1906) “it is clear that there are distinct and separate paths for the impulses of pain, of heat, or of cold in the spinal cord, and that these different and specific qualities of sensation may be dissociated in an affection of the spinal cord.” That is, one of these forms of sensibility may be lost, although the other two are retained. “But as these paths are anatomically very closely associated from origin to termination these three forms of sensation are usually affected to a like degree.”

Section of the fasciculus anterolateralis superficialis or Gowers' tract for the relief of intractable pain is now a well recognized surgical procedure and is effective because this fasciculus contains the lateral spinothalamic tract. When the section is made on one side only, there is analgesia of the opposite side of the body up to the caudal level of the first segment below the lesion. This analgesia involves the skin, muscles, fascia, tendons and bones but not the viscera. Bilateral section is required to abolish visceral pain. A careful study

of patients on whom this operation has been performed has shown that in the spinothalamic tract the fibers mediating temperature sensation lie dorsal to those for pain. There is also a lamination of the fibers according to their segmental origin, the fibers from the sacral segments having a superficial position and those from the neck being deeply situated (Foerster and Gagel, 1932).

Not all of the fibers of the lateral spinothalamic tract reach the thalamus. According to May (1906), "Some of these fibers certainly pass directly to the thalamus, while others terminate in the intermediate gray matter, and thus, by means of a series of short chains, afford secondary paths to the same end station, which may supplement the direct path, or be made available after interruption of the direct path." It has been shown in many cases in man and animals that, after a complete hemisection of the spinal cord, the loss of sensibility to pain on the opposite side of the body below the lesion was only temporary. In time there may occur a more or less perfect restoration of pain conduction, showing that the homolateral side of the cord is able to supplement or replace the heterolateral path. These short chains, which are of secondary importance in man, are much better developed in the cat. In this animal pain conduction through the spinal cord is bilateral and is effected to a large extent through a series of short relays. (Karplus and Kreidl, 1914; Ranson and Billingsley, 1916.) An excellent account of sensation in patients with spinal cord lesions is given by Foerster (1936). This includes details and minor qualifications which would be out of place in this brief text.

Until recently we possessed no information as to which dorsal root fibers served as pain conductors. But in the last few years evidence has been presented which points toward the fine myelinated and unmyelinated fibers of the spinal nerves and dorsal roots as the pain fibers (Ranson, 1931). Space does not permit a detailed presentation of the evidence here. It should be noted, however, that the delicate fibers of the lateral division of the dorsal root terminate in the gray matter almost immediately after their entrance into the spinal cord, and in this respect correspond to the known course of the fibers carrying painful impulses. The problem can be approached from the experimental standpoint. The seventh lumbar dorsal root of the cat was found to be especially adapted for such a test. This root as it approaches the cord breaks up into a number of filaments which spread out in a longitudinal direction and enter the cord along the posterolateral sulcus. Within each root filament, as it approaches this sulcus, the unmyelinated separate out from among the myelinated fibers and take up a position around the circumference of the filament and along septa that divide it into smaller bundles. As the root enters the cord, these unmyelinated fibers turn laterally into the dorsolateral fasciculus, constituting together with some fine myelinated fibers the lateral division of the root (Fig. 74). A slight cut in the direction of the arrow, which as shown by subsequent microscopic examination divided the lateral without injury to the medial division of the root, at once eliminated the pain reflexes obtainable from this root in the anesthetized cat, such as struggling, acceleration of respiration, and rise of blood-pressure. On the other hand, a long deep cut in the plane indicated by *B*, Fig. 74, which severed the medial division of the root as it entered the cord, had little or no effect on the pain reflexes. This series of experiments, the details of which are given elsewhere (Ranson and Billingsley, 1916), furnishes strong evidence that painful afferent impulses are carried by the fibers of the lateral division of the dorsal root. These fibers probably terminate in the substantia gelatinosa Rolandi.

Summary of the Sensory Pathways.—From what has been said above it will be apparent that the paths, mediating pain and temperature sensibility, cross promptly to the opposite side of the cord and ascend in the lateral spinothalamic

tract. The path for touch crosses more gradually into the ventral spinothalamic tract of the opposite side, the uncrossed path in the posterior funiculus overlapping by many segments the crossed path in the ventral funiculus. The sensory impulses from the muscles, joints, and tendons, as well as some elements of tactile sensibility, are carried upward on the same side of the cord by the long ascending branches of the dorsal root fibers, which terminate in the nuclei of the funiculus gracilis and the funiculus cuneatus. The connections established within the brain by the fibers of these various paths cannot profitably be discussed at this point, but will be considered in Chapter XIX.

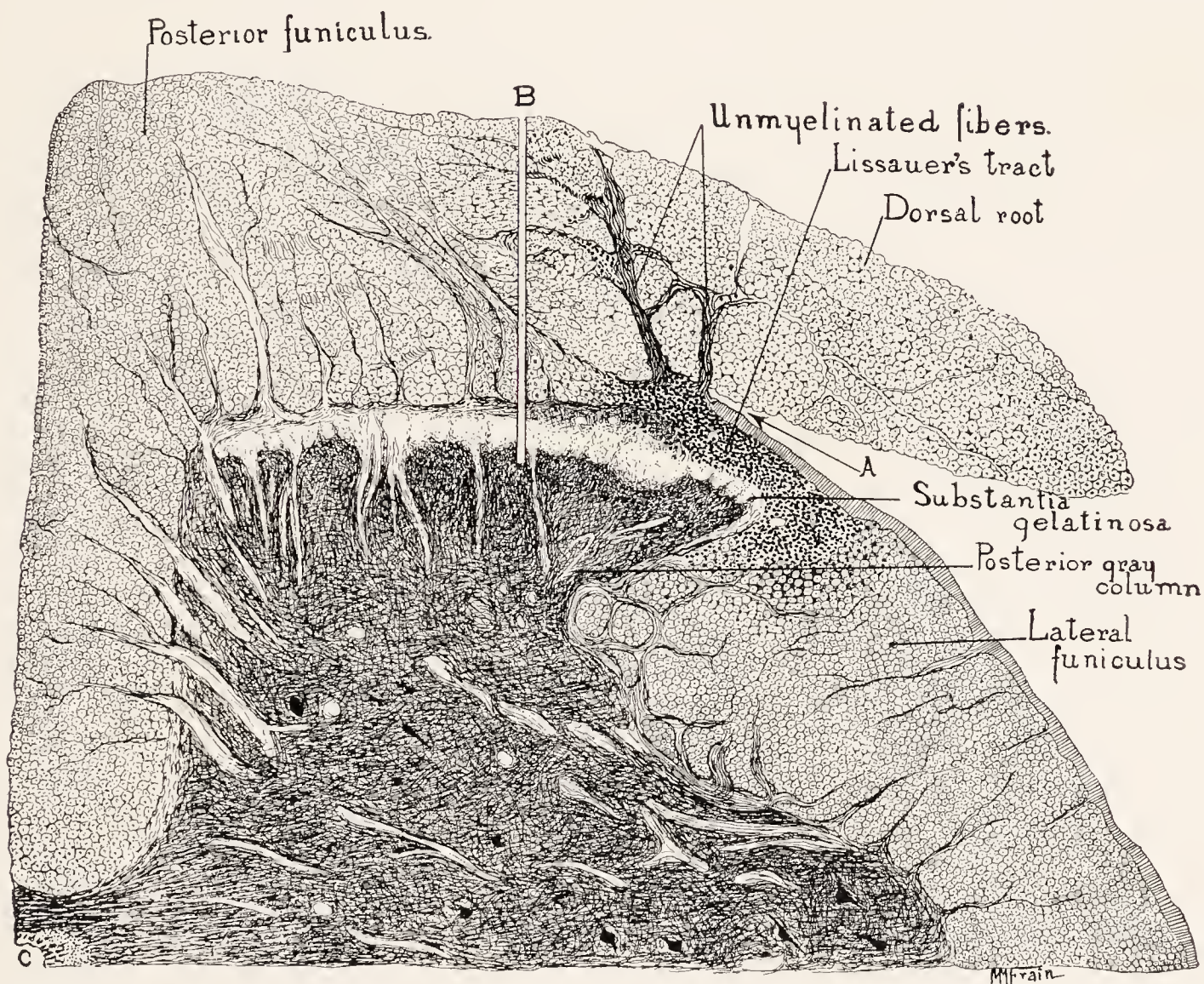

Fig. 74.—From a section of the seventh lumbar segment of the spinal cord of the cat, showing the unmyelinated fibers of the dorsal root entering the tract of Lissauer.

Referred Pain.—Pain caused by visceral disease is often felt on the surface of the body. The surface area to which the pain is referred lies within the dermatomes associated with the cord segments which receive sensory fibers from the diseased viscus. The outlines of such painful areas are determined by the arrangement of the dermatomes and not by the distribution of the peripheral nerves. The explanation appears to be that the receptive mechanisms within the spinal cord for visceral and somatic pain are closely associated so that impulses arising in the viscera may find their way into the ascending path for somatic pain. But the fact that referred visceral pain can be abolished by local anesthesia of the painful area of skin suggests another possible explanation, namely, that afferent impulses from the viscera reflexly produce metabolic or vascular

changes in the skin which serve as the immediate cause of the pain (Davis, Pollock and Stone, 1932).

Other afferent paths besides those already mentioned exist in the spinal cord. These include the *spino-olivary and spinotectal tracts* (Fig. 78). The former consists of fibers which arise from cells in the posterior gray column, cross to the opposite side of the cord, and ascend in the ventral funiculus, to end in the inferior olivary nucleus of the medulla oblongata. The spinotectal tract consists of fibers which arise from cells in the posterior gray column and which, after crossing, ascend in the lateral funiculus in company with those of the lateral spinothalamic path to end in the roof (tectum) of the mesencephalon, *i. e.*, in the corpora quadrigemina.

ASCENDING AND DESCENDING DEGENERATION OF THE SPINAL CORD

When as a result of an injury a nerve-fiber is divided, that part which is severed from its cell of origin degenerates, while the part still connected with that cell usually remains intact. This is known as Wallerian degeneration, and, as will be readily understood, gives valuable information concerning the course of the fiber tracts. In case of a complete transection of the spinal cord all the ascending fibers whose cells are located below the cut will degenerate in the segments above; while those descending fibers whose cells of origin are located above will degenerate below the lesion (Fig. 75). Injury to the dorsal roots proximal to the spinal ganglia causes a degeneration of the dorsal root fibers throughout their length in the spinal cord. Brain injuries may, according to their location, result in the degeneration of one or more of the tracts which descend into the spinal cord from above.

By the study of a great many cases of injury to the central nervous system in man and of experimentally produced lesions in animals a very considerable amount of information has been obtained concerning the fiber tracts of the spinal cord. This is summarized in the accompanying table and in Fig. 78.

TABLE SHOWING THE LOCATION OF THE CHIEF FIBER TRACTS OF THE SPINAL CORD AND THE DIRECTION IN WHICH THEY DEGENERATE

	Ascending degeneration.	Descending degeneration.
Anterior funiculus	Ventral spinothalamic tract	Ventral corticospinal tract, Vestibulospinal tract, Tectospinal tract
Lateral funiculus	Dorsal spinocerebellar tract, Ventral spinocerebellar tract, Lateral spinothalamic tract, Spinotectal tract	Lateral corticospinal tract, Rubrospinal tract, Bulbospinal tract
Posterior funiculus	Ascending branches of the dorsal root fibers	Fasciculus interfascicularis, Septomarginal tract

The *fasciculi proprii* or ground bundles are composed of short ascending and descending fibers, which arise and terminate within the gray matter of the spinal cord and link together its various segments. These fascicles, one of which is present in each of the three funiculi, immediately surround the gray columns. After a transection of the spinal cord the *fasciculi proprii* undergo

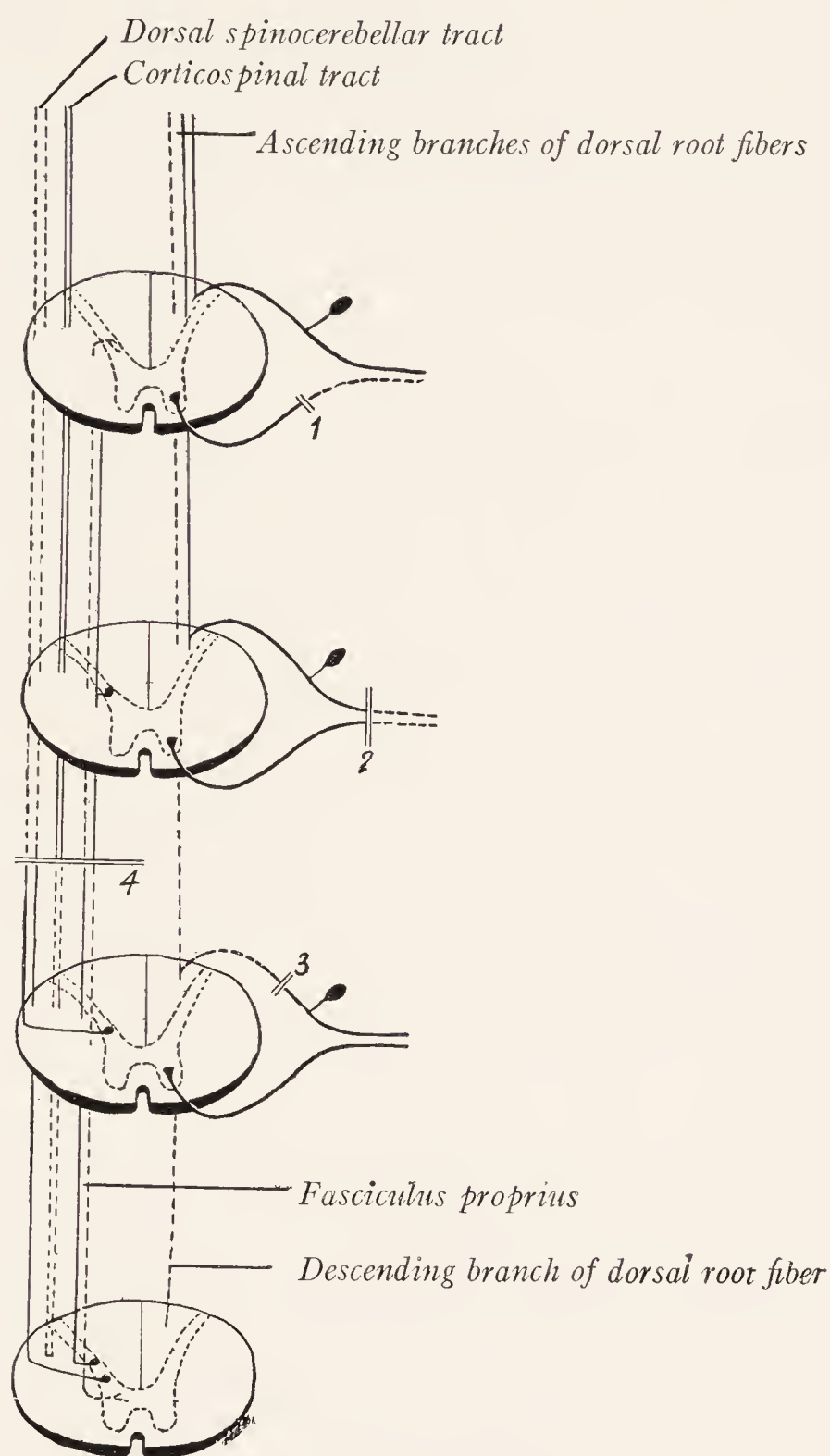

Fig. 75.—Diagram of the spinal cord to illustrate the principle of Wallerian degeneration. The broken lines represent the degeneration resulting from—1, section of the ventral root; 2, section of the spinal nerve distal to the spinal ganglion; 3, section of the dorsal root proximal to the spinal ganglion, and 4, a lesion in the lateral funiculus.

an incomplete degeneration for some distance both above and below the lesion (Figs. 75, 76). In cross-section the ground bundle of the *posterior funiculus* has the form of a narrow band upon the surface of the posterior column and posterior commissure, and was once called the cornucommissural bundle (Fig. 78). In addition to this fascicle there are in the posterior funiculus two other tracts which in part belong to the same system—the *septomarginal tract* and

the *fasciculus interfascicularis*, or comma tract of Schultze. These are both composed of descending fibers, in part of intraspinal origin and in part representing the descending branches of the dorsal root fibers. The septomarginal tract is situated along the dorsal periphery of the posterior funiculus in the thoracic region; it takes up a position along the septum in the lumbar segments (oval area of Flechsig); and in the sacral region it forms a triangular field at the dorsomedial angle of the posterior funiculus (triangle of Gombault and Philippe)

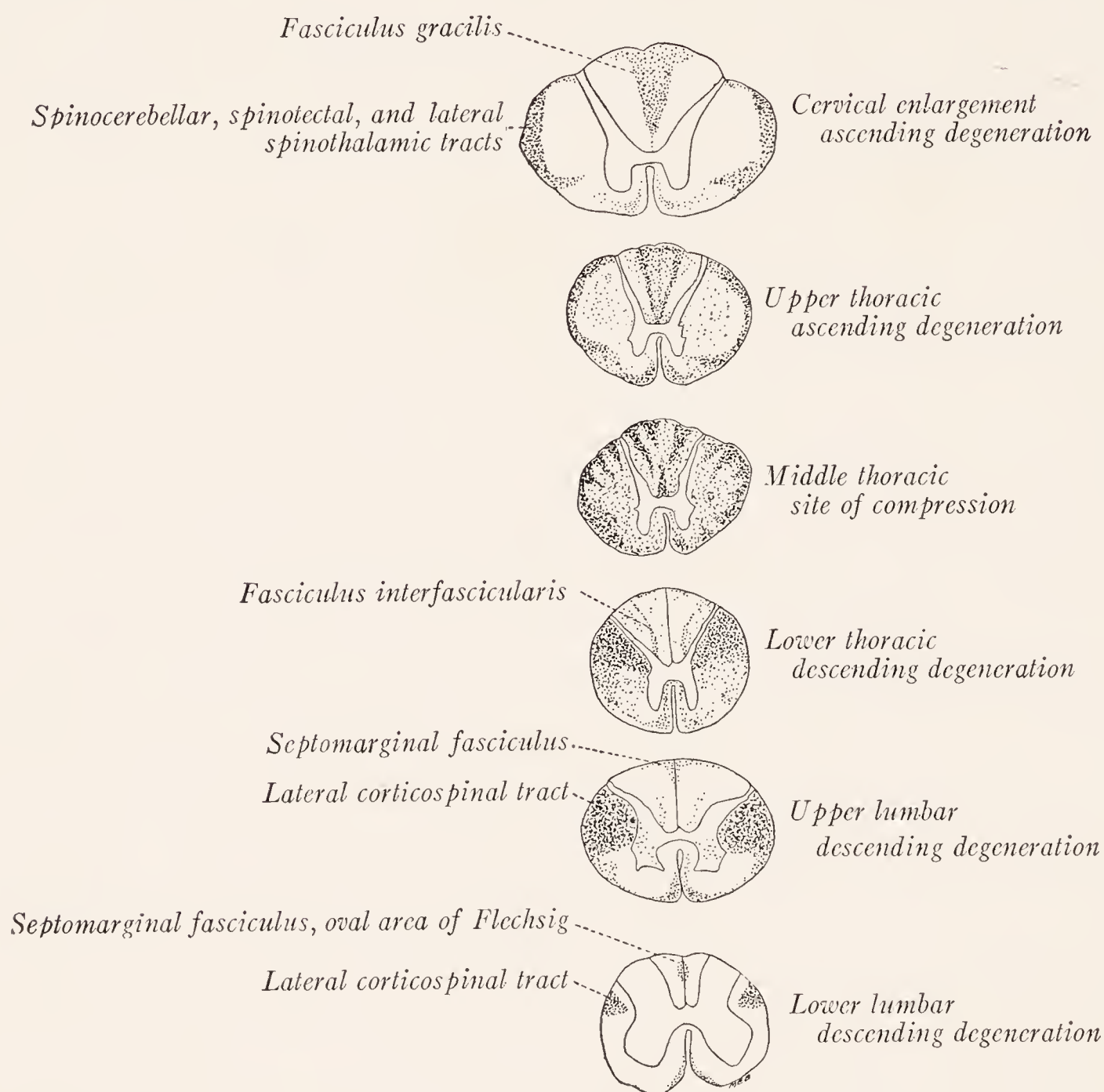

Fig. 76.—Ascending and descending degeneration resulting from a compression of the thoracic spinal cord in man. Marchi method. (Hoche.)

(Fig. 76). The *fasciculus interfascicularis* is best developed in the thoracic segments, where it occupies a position near the center of the posterior funiculus.

In the *anterior funiculus*, in addition to the *fasciculus proprius* which immediately surrounds the gray matter, there is a thin layer of similar fibers spread out along the border of the anterior fissure and known as the *sulcomarginal fasciculus*. This contains also fibers which descend into the cord from the medial longitudinal bundle of the medulla oblongata.

As a general rule the short fibers of the *fasciculus proprius* lie nearer the gray substance than the fibers of greater length; and the long tracts, which

connect the spinal cord with the brain, occupy the most peripheral position. But the fact must not be overlooked that many fibers of the fasciculus proprius are intermingled with those of the long tracts.

LONG DESCENDING TRACTS OF THE SPINAL CORD

Fibers which arise from cells in various parts of the brain descend into the spinal cord, where they form several well-defined tracts. The most important and most conspicuous of these are the cerebrospinal fasciculi, which are more properly called the *corticospinal tracts*. Their constituent fibers take origin from the large pyramidal cells of the precentral gyrus or motor region of the cerebral cortex and pass through the subjacent levels of the brain to reach the spinal cord (Fig. 77). Just before they enter the spinal cord they undergo an

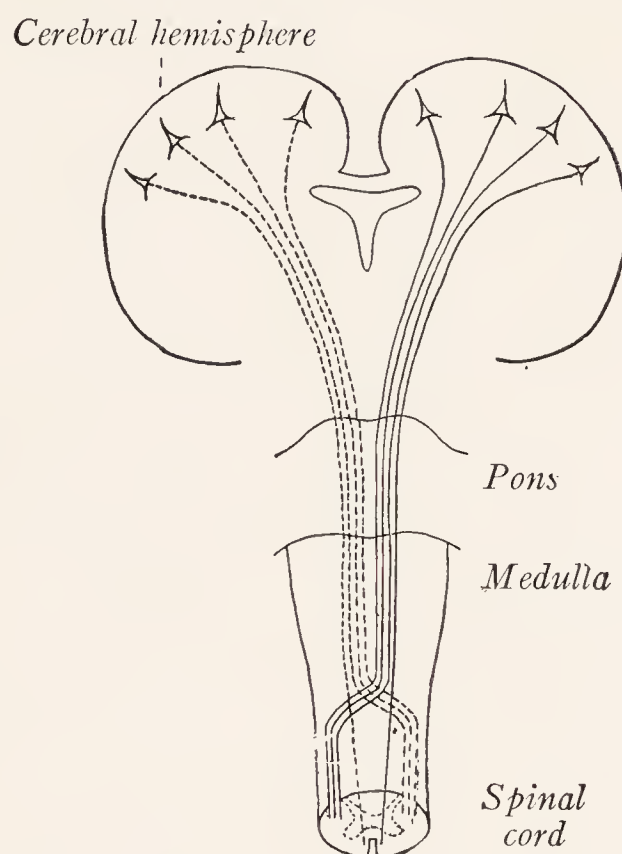

Fig. 77.—Diagram of the corticospinal tracts.

incomplete decussation in the medulla oblongata, giving rise to a ventral and a lateral corticospinal tract in each lateral half of the cord.

The Lateral Corticospinal Tract (Crossed Pyramidal Tract, Fasciculus Cerebrospinalis Lateralis).—The majority of the pyramidal fibers, after crossing the median plane in the decussation of the pyramids, enter the lateral funiculus of the spinal cord as the lateral corticospinal tract, which occupies a position between the dorsal spinocerebellar tract and the lateral fasciculus proprius (Fig. 78). In the lumbar and sacral regions, below the origin of the dorsal spinocerebellar tract, the lateral corticospinal tract is more superficial. It can be traced as a distinct strand as far as the fourth sacral segment; and as it descends in the spinal cord it gradually decreases in size. Throughout its course in the spinal cord it gives off collateral and terminal fibers which end in the gray matter in synapses with the primary motor neurons or with neurons intercalated between the pyramidal endings and the motor neurons.

The **ventral corticospinal tract** (fasciculus cerebrospinalis anterior or direct pyramidal tract) is formed by the smaller part of the corticospinal fibers, which do not cross in the medulla, but pass directly into the ventral funiculus of the same side of the cord. They form a tract of small size, which lies near the anterior median fissure and which can be traced as a distinct strand as far as the middle of the thoracic region of the spinal cord. Just before terminating these fibers cross in the anterior white commissure. They end like those of the lateral corticospinal tract, either directly or through an intercalated neuron, in relation to the motor cells in the anterior column. Although the crossing of these fibers is delayed it will be apparent that all of the corticospinal fibers arising in the right cerebral hemisphere terminate in the anterior column of the left

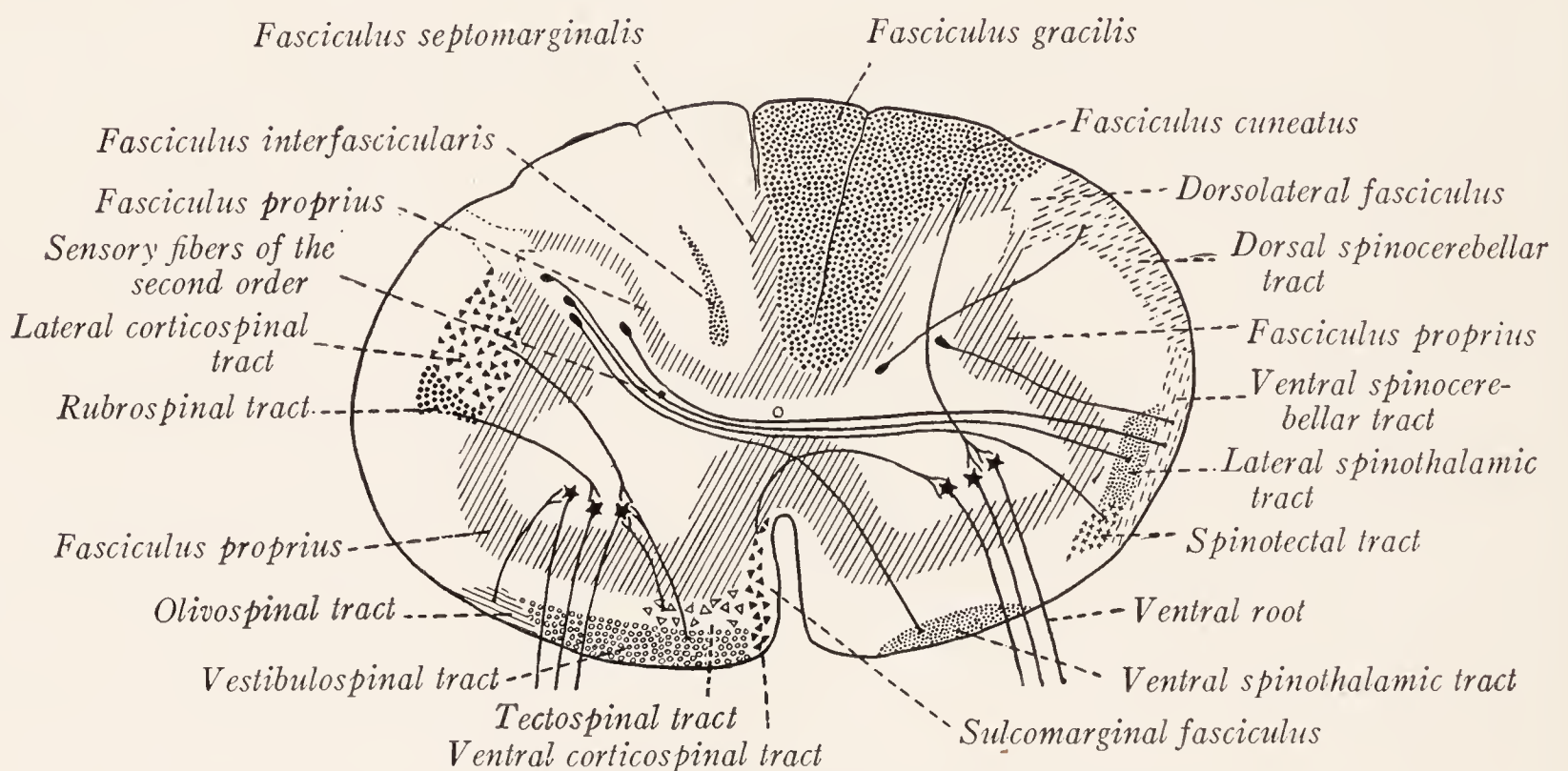

Fig. 78.—Diagram showing the location of the principal fiber tracts in the spinal cord of man. Ascending tracts on the right side, descending tracts on the left.

side of the cord, and conversely, those from the left hemisphere end on the right side. It is along these fibers that impulses from the motor portion of the cerebral cortex reach the cord and bring the spinal motor apparatus under voluntary control.

It is stated by some authors, although on the basis of rather unsatisfactory evidence, that the fibers of the lateral corticospinal tract ramify in the formatio reticularis (Monakow, 1895) and the nucleus dorsalis (Schäfer, 1899). Hoff (1932) believes that corticospinal fibers terminate in both the anterior and the posterior columns. The corticospinal path is from the standpoint of phylogenesis a relatively new system and varies a great deal in different mammals. It is found in the ventral funiculus in the mole, while in the rat it occupies the posterior funiculus. In the mole it is almost completely unmyelinated, in the rat largely so. It contains many unmyelinated fibers in the cat, fewer in the monkey (Linowiecki, 1914). In man it does not become fully myelinated before the second year. An uncrossed ventral corticospinal tract seems to be present only in man and the anthropoid apes, and this tract varies greatly in size in different individuals.

The **rubrospinal tract** (tract of Monakow) is situated near the center of the lateral funiculus just ventral to the lateral corticospinal tract (Fig. 78). Its fibers come from the red nucleus of the mesencephalon, cross the median plane, and descend into the spinal cord. While in most mammals it is one of the most conspicuous tracts in the cord, it is small in man; and its course in the human spinal cord has never been accurately traced (André-Thomas, 1936). Probably it ends, either directly or through an intercalated neuron, in relation to the primary motor cells of the anterior gray column.

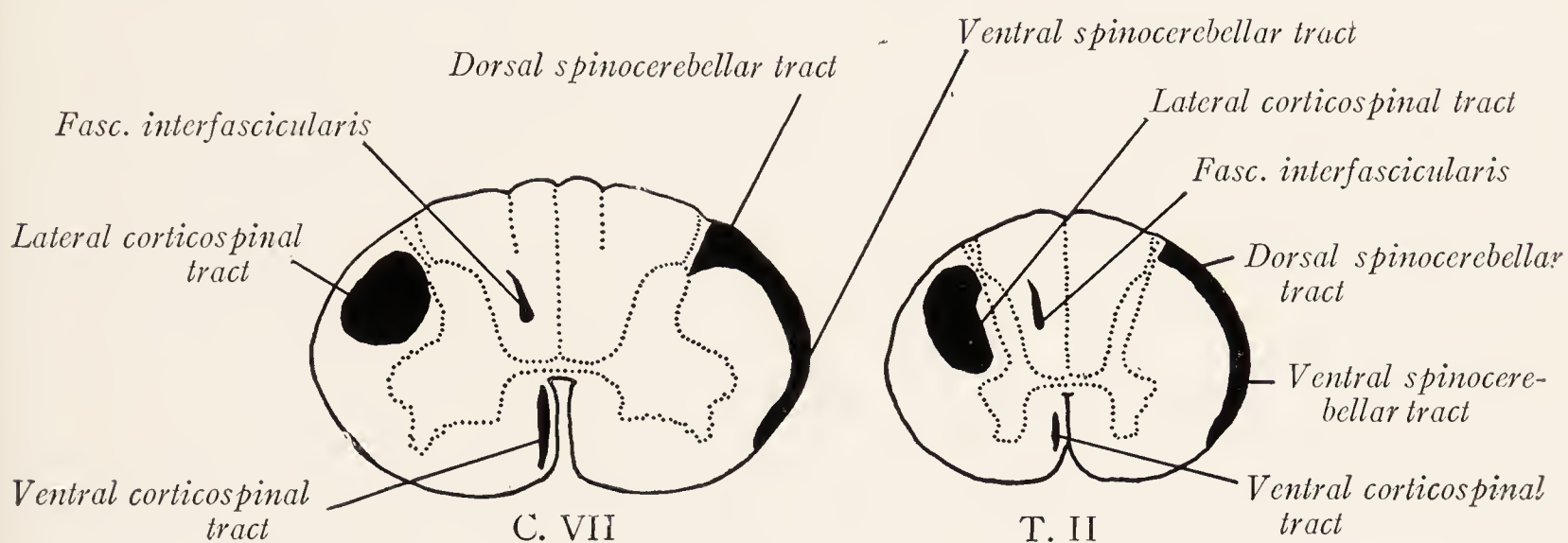

Fig. 79.

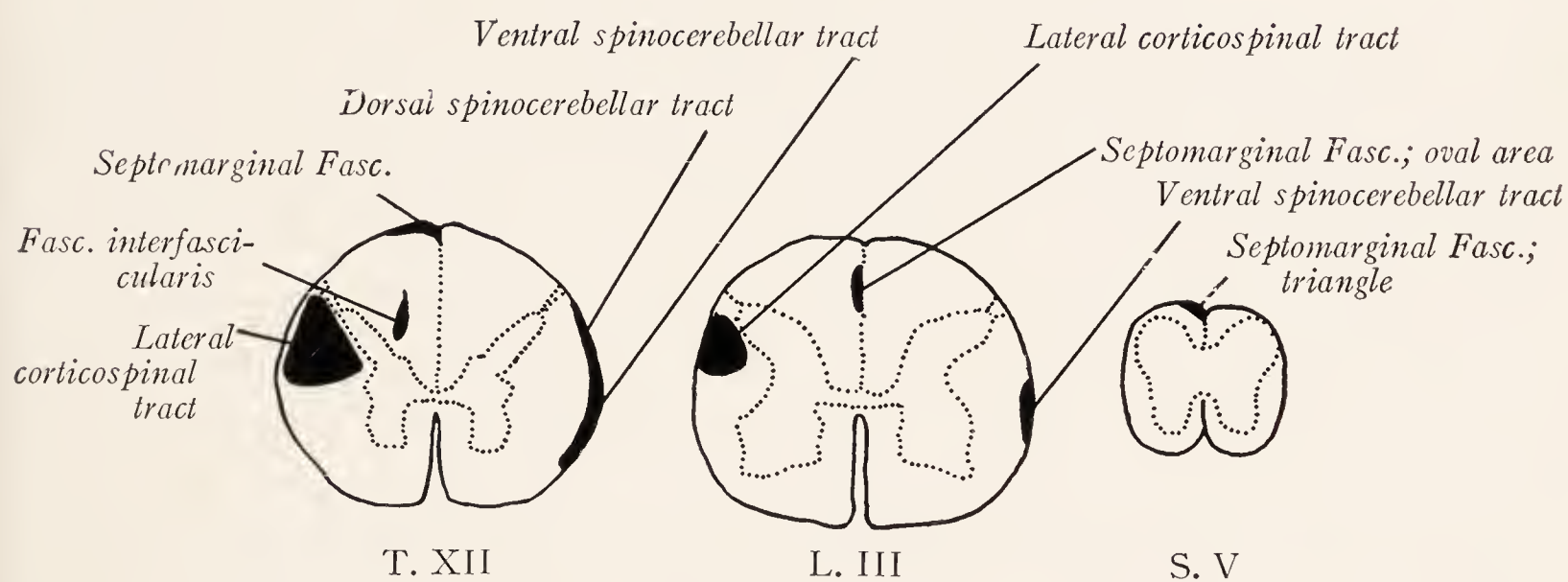

Fig. 80.

Figs. 79 and 80.—Diagrams showing the size, shape and location of certain fiber tracts at several levels of the human spinal cord. Ascending tracts on the right side, descending tracts on the left.

Other Descending Tracts.—The *olivospinal tract* is a small bundle of fibers found in the cervical region near the surface of the lateral funiculus opposite the anterior column. The fibers arise from cells in the medulla oblongata, possibly in the inferior olivary nucleus, and end somewhere in the gray matter of the spinal cord. The exact origin and termination of the tract is unknown. The *tectospinal tract* is composed of fibers which take origin in the roof (tectum) of the mesencephalon, cross the median plane and descend into the anterior funiculus of the spinal cord, and end in the gray matter of the anterior column.

The tract is concerned with optic and auditory reflexes. The *vestibulospinal tract*, also located in the anterior funiculus, arises from the lateral nucleus of the vestibular nerve in the medulla oblongata and conveys impulses concerned in the maintenance of tonus and equilibrium. Some of its fibers can be traced as far as the lower lumbar segments. They end in the gray matter of the anterior column. Fibers have been traced into the spinal cord from large cells of the reticular formation of the pons and medulla oblongata constituting the *reticulospinal tracts* (Papez, 1926).

A lateral tectospinal tract was formerly described but probably does not exist (Rasmussen, 1936). Some fibers from the vestibular nuclei descend through the medial longitudinal fasciculus into the ventral fasciculus proprius. These are sometimes called the ventral vestibulospinal fasciculus.

The outlines of the various tracts given in Fig. 78 should not be taken too seriously. The spinotectal and the ventral and lateral spinothalamic tracts do not form well defined bundles. On the contrary, their fibers are widely scattered and intermingled with those of the fasciculus proprius. Exact information is not available about the rubrospinal, vestibulospinal and tectospinal tracts in man. Information obtained from experiments on animals cannot always be safely applied. A large and compact rubrospinal tract has been traced through the spinal cord in cats and other mammals; but the tract has never been demonstrated in man, although there is good reason to believe that a few rubrospinal fibers are present (Stern, 1938). It is known that some of the fascicles and tracts undergo changes in size, shape and location at various levels of the human spinal cord as indicated in Figs. 79 and 80. The ventral corticospinal tract diminishes rapidly in size and usually ends in the mid-thoracic region. Since the dorsal spinocerebellar tract arises chiefly in the thoracic region, it is not present in the lumbar or sacral cord and here the lateral corticospinal tract occupies a superficial position.

Hemisection of the spinal cord in man produces a characteristic symptom complex known as Brown-Séquard's syndrome, which the student is now in position to understand. Below the level of the lesion and on the same side there is found a paralysis of the muscles with a loss of sensation from the muscles, joints, and tendons; while on the opposite side of the body, beginning as a rule about one segment below the level of the lesion, there is loss of sensations of pain and temperature. Tactile sensibility is normal or only slightly impaired.

CHAPTER VIII

THE GENERAL TOPOGRAPHY OF THE BRAIN. THE EXTERNAL FORM OF THE MEDULLA OBLONGATA, PONS, AND MESENCEPHALON

The General Topography of the Brain.—The brain rests upon the floor of the cranial cavity, which presents three well-marked fossæ. In the posterior cranial fossa are lodged the medulla oblongata, pons, and cerebellum, which together constitute the rhombencephalon (Fig. 81). This fossa is roofed over by a partition of dura mater, called the *tentorium cerebelli*, that separates the

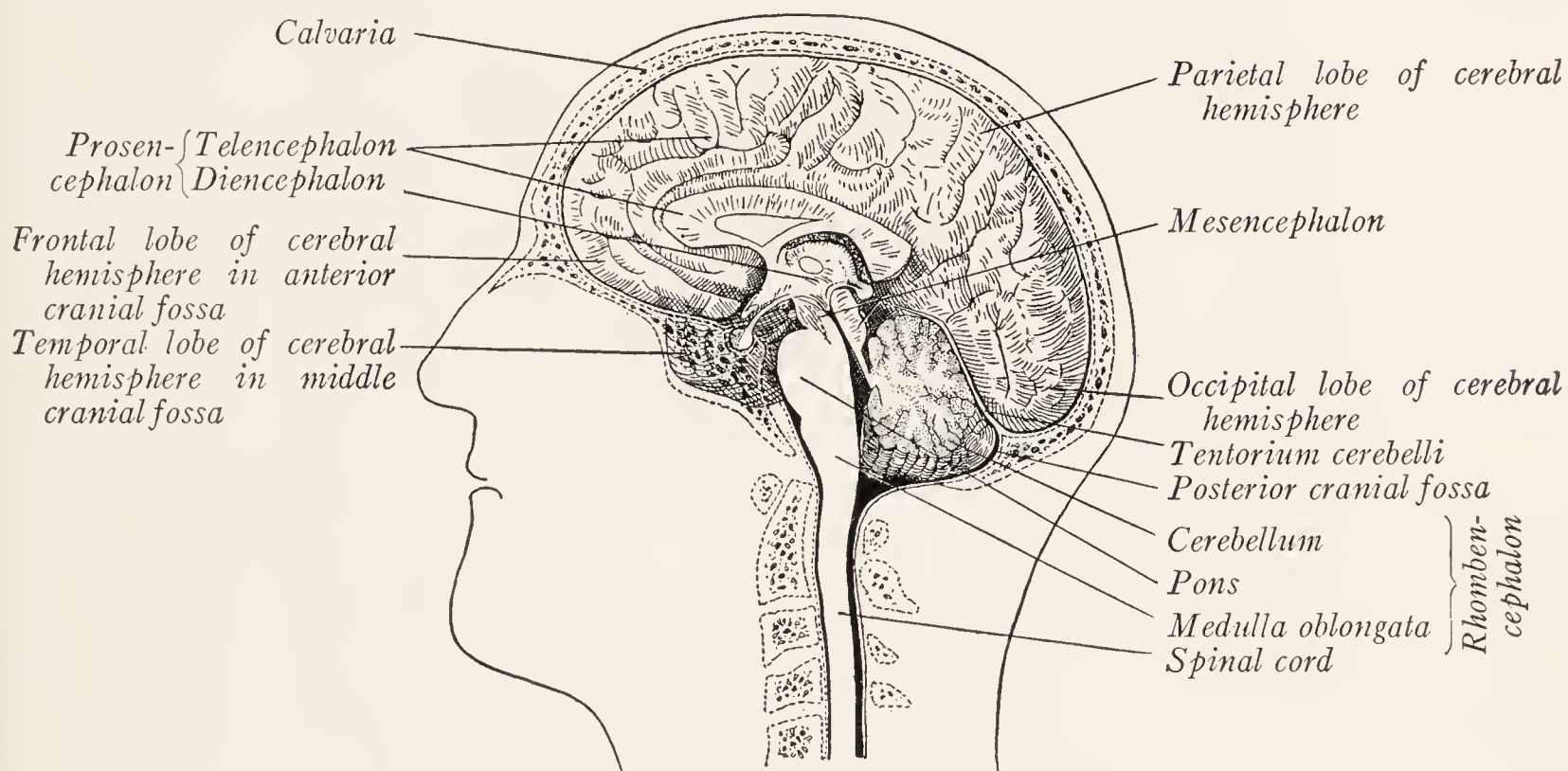

Fig. 81.—Median sagittal section of the head showing the relation of the brain to the cranium. The sphenoid bone is shown in transparency, and through it the temporal lobe may be seen.

cerebellum from the cerebral hemispheres. Through the notch in the ventral border of the tentorium projects the mesencephalon connecting the rhombencephalon below with the prosencephalon above that partition. The cerebral hemispheres form the largest part of the prosencephalon, occupy the anterior and middle cranial fossæ, and extend to the occiput on the upper surface of the tentorium.

The **dorsal or convex aspect** of the human brain presents an ovoid figure. The large *cerebral hemispheres* cover the other parts from view. The cerebral hemispheres, which are separated by a deep cleft called the *longitudinal fissure of the cerebrum*, together present a broad convex surface which lies in close relation to the internal aspect of the calvaria. From the latter it is separated only

by the investing membranes or meninges of the brain. The thin convoluted layer of gray matter upon the surface of the hemispheres is known as the *cerebral cortex*.

The **ventral aspect** or **base** of the brain presents an irregular surface adapted to the uneven floor of the cranial cavity (Figs. 82, 83, 86). The *medulla oblongata*, which is continuous through the foramen magnum with the spinal cord, lies on

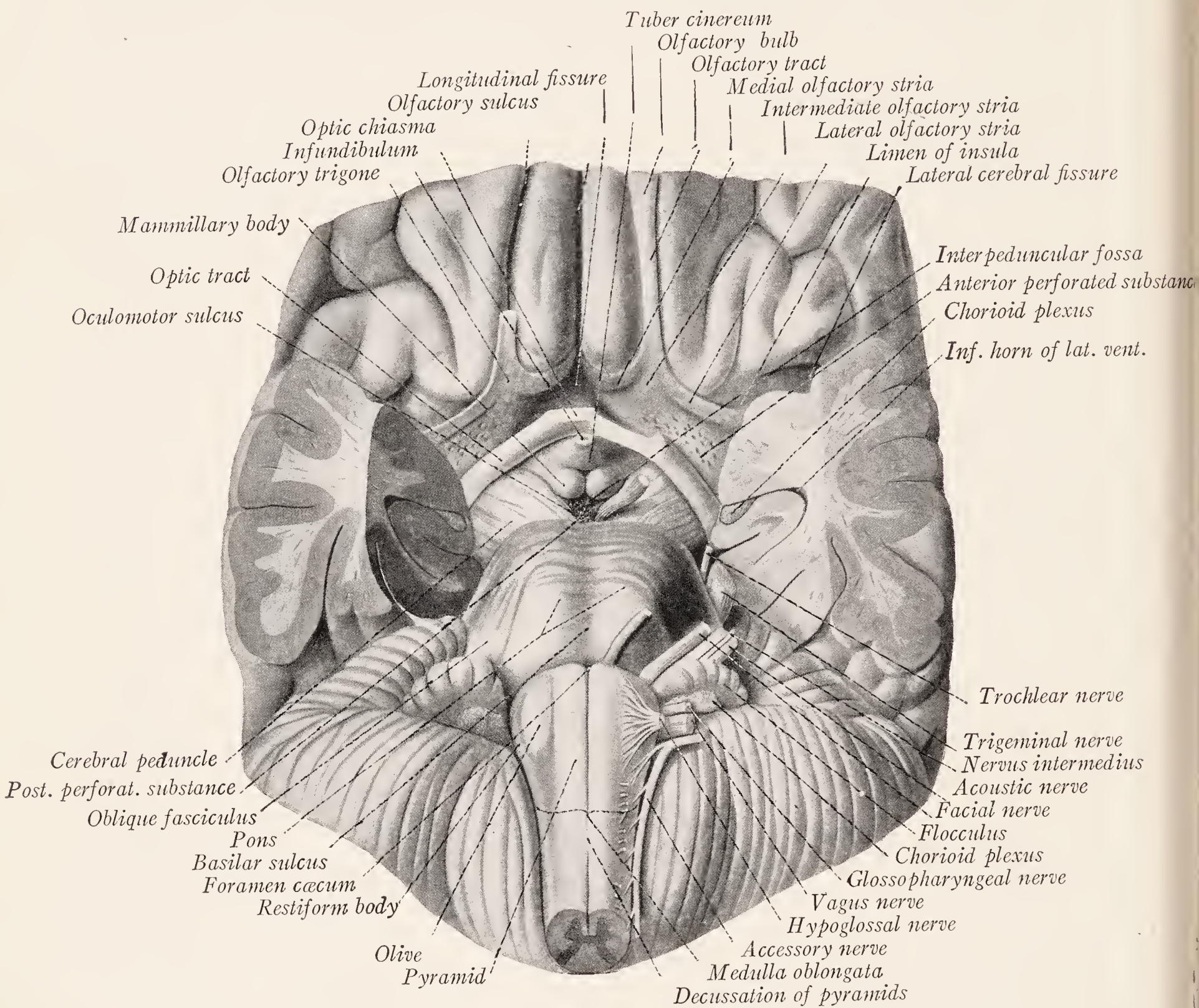

Fig. 82.—Ventral view of the human brain. The temporal lobes have been partly cut away. (Sobotta-McMurrich.)

the ventral aspect of the cerebellum in the vallecule between the two cerebellar hemispheres. Rostral to the medulla oblongata and separated from it only by a transverse groove is a broad elevated band of fibers, which plunges into the cerebellum on either side and is known as the *pons*. The *cerebellum* can be seen occupying a position dorsal to the pons and medulla oblongata, and can easily be recognized by its grayish color and many parallel fissures. A

pair of large rope-like strands are seen to emerge from the rostral border of the pons and to diverge from each other as they run toward the under surface of the cerebral hemispheres. These are the *cerebral peduncles* and they form the ventral part of the mesencephalon. At its rostral extremity each peduncle is partially encircled by a flattened band, known as the *optic tract*, which is continuous through the *optic chiasma* with the optic nerves. A lozenge-shaped depression, known as the *interpeduncular fossa*, is outlined by the diverging cerebral peduncles and by the optic chiasma and tracts. Within the area thus outlined and beginning at its caudal angle may be distinguished the following

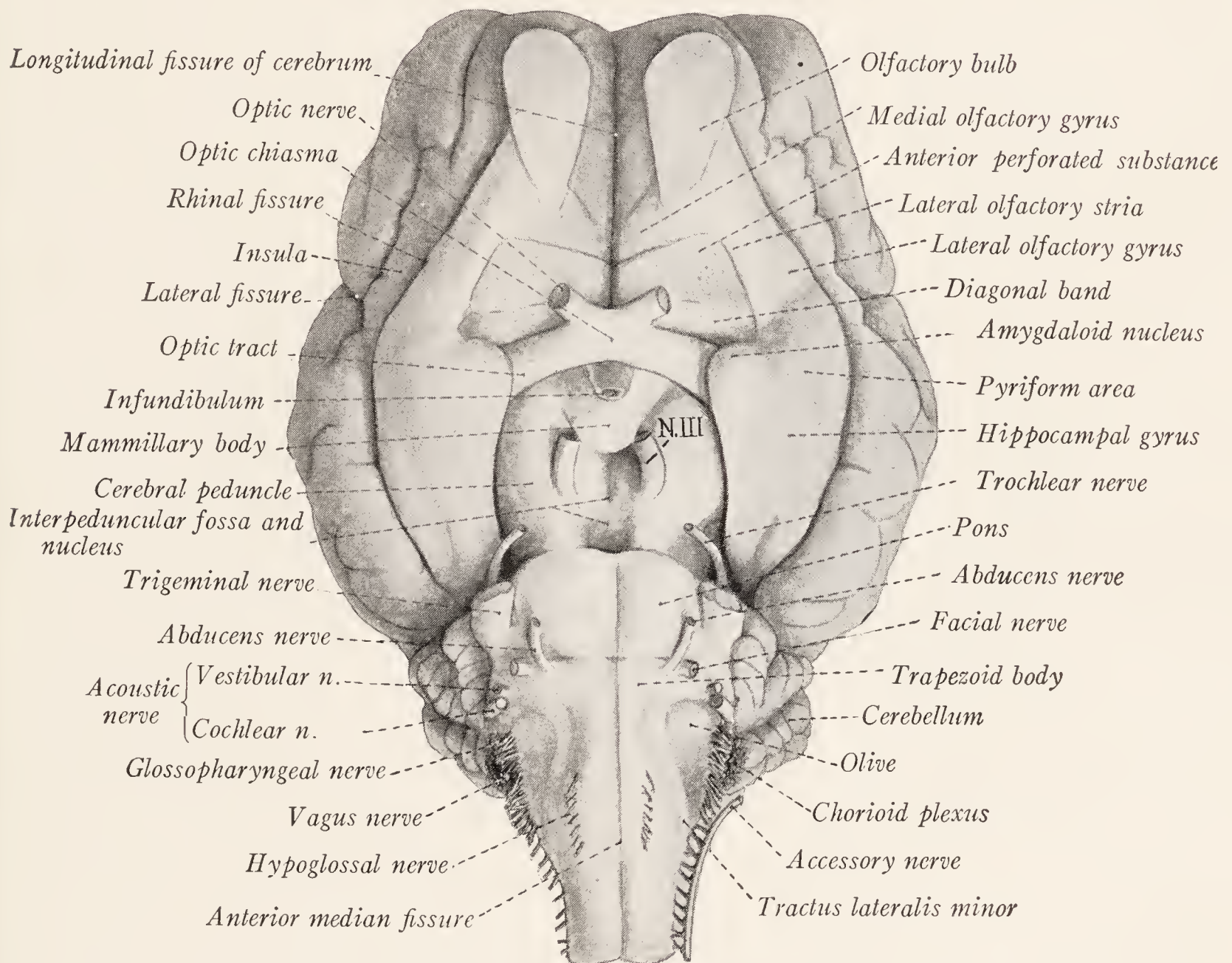

Fig. 83.—Ventral view of the sheep's brain.

parts: the *interpeduncular nucleus*, which is very large in the sheep and occupies an area designated in man as the *posterior perforated substance*, the *mammillary bodies*, the *tuber cinereum*, and the *infundibulum*. Rostral to the optic tract there is on either side a triangular field of gray matter, studded with minute pit-like depressions and known as the *anterior perforated substance*.

The Rhinencephalon.—The olfactory bulb is situated near the rostral end of the hemisphere, to the ventral or basal surface of which it is attached by the long olfactory tract (Fig. 86) and its triangular expansion the olfactory trigone (Fig. 82). From the trigone diverge the *medial* and *lateral olfactory striæ*. Be-

cause of the greater importance of the sense of smell in the sheep these parts of the brain are better developed in that animal than in man. The large olfactory bulb is attached by a broad olfactory trigone and the medial and lateral olfactory striae are accompanied by bands of gray matter, the medial and lateral olfactory gyri (Fig. 83). The lateral olfactory gyrus is obviously continuous with the hippocampal gyrus, forming the *pyriform area*. A prominent longitudinal fissure separates this area from the rest of the hemisphere. This is known as the *rhinal fissure*; and all that portion of the cerebral cortex which lies dorsal to it is the new or non-olfactory cortex, the *neopallium*. In contrast to the older olfactory cortex or *archipallium*, which includes the pyriform area, the neo-

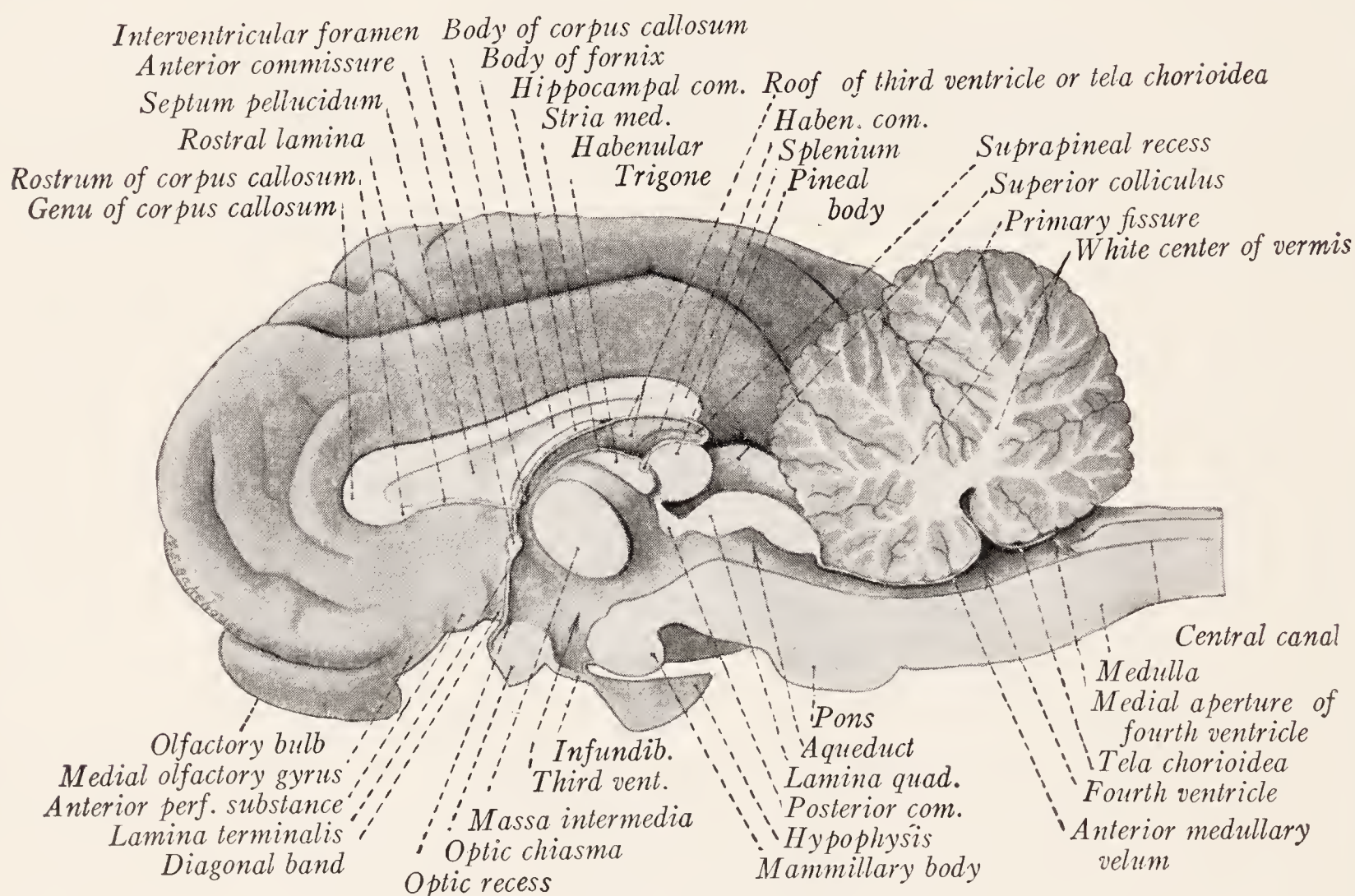

Fig. 84.—Medial sagittal section of the sheep's brain.

pallium is of recent phyletic development. It first forms a prominent part of the brain in mammals and is by far the most highly developed in man.

Interrelation of the Various Parts of the Brain.—An examination of a medial sagittal section of the brain will make clear the relation which the various parts bear to each other (Figs. 84, 85). The *medulla oblongata*, *pons*, and *cerebellum* are seen surrounding the fourth ventricle, and are intimately connected with one another. The medulla oblongata is directly continuous with the pons, and on either side a large bundle of fibers from the dorsal aspect of the former runs into the cerebellum. These two strands, which are known as the *restiform bodies* or inferior cerebellar peduncles, constitute the chief avenues of communication between the spinal cord and medulla oblongata on the one hand and the cerebellum on the other (Figs. 87, 88). The ventral prominence of the pons is pro-

duced in large part by transverse bundles of fibers, which when traced lateralward are seen to form a large strand, the *brachium pontis* or middle cerebellar peduncle, that enters the corresponding cerebellar hemisphere (Figs. 82, 83, 86). The *brachium conjunctivum* or superior cerebellar peduncle can be traced rostrally from the cerebellum to the mesencephalon. The three peduncles are paired structures, symmetrically placed on the two sides of the brain (Figs. 87, 88, 89).

The Cerebrum.—The *mesencephalon* surrounds the cerebral aqueduct and consists of the ventrally placed *cerebral peduncles*, and a dorsal plate with four rounded elevations, the *lamina* and *corpora quadrigemina* (superior and inferior colliculi). The cerebral hemispheres form the most prominent part of the cerebrum and are separated from each other by the longitudinal fissure, at the bottom of which is a broad commissural band, the *corpus callosum*, which joins the two hemispheres together (Figs. 84, 85). Under cover of the cerebral hemispheres and concealed by them, except on the ventral aspect of the brain, is the *diencephalon*. This includes most of the parts which help to form the walls of the third ventricle. These are from above downward, the *epithalamus*, including the habenular trigone and pineal body near the roof of the ventricle; the *thalamus*, which forms most of the lateral wall of the ventricle, and is united with its fellow across the cavity by a short bar of gray substance, the *massa intermedia*; and the *hypothalamus*, including the mammillary bodies, infundibulum, and part of the hypophysis (Figs. 84, 85).

The Brain Ventricles.—The *central canal* of the spinal cord is prolonged through the caudal portion of the medulla oblongata and finally opens out into the broad rhomboidal *fourth ventricle* of the rhombencephalon. At its pointed rostral extremity this ventricle is continuous with the *cerebral aqueduct*, the elongated slender cavity of the mesencephalon. This, in turn, opens into the *third ventricle*, which is a narrow vertical cleft between the two laterally symmetric halves of the diencephalon. It is bridged by the *massa intermedia* and communicates through a small opening in each lateral wall, the *interventricular foramen* of Monro, with the cavity of the cerebral hemisphere or *lateral ventricle*.

THE ANATOMY OF THE MEDULLA OBLONGATA

At its rostral end the spinal cord increases in size and goes over without sharp line of demarcation into the medulla oblongata, or myelencephalon, which, as we learned in Chapter II, is derived from the posterior part of the third brain vesicle. The medulla oblongata may be said to begin just rostral to the highest rootlet of the first cervical nerve at about the level of the foramen magnum; and at the opposite extremity it is separated from the pons by a horizontal groove (Figs. 81, 85). Its ventral surface rests upon the basilar portion of the occipital bone; while its dorsal surface is in large part covered by the cerebellum. The shape of the medulla oblongata is roughly that of a truncated cone, the smaller end of which is directed caudally and is continuous with the spinal cord. In man it measures about 3 cm., or a little more than 1 inch, in length (Fig. 86).

Like the spinal cord, the medulla oblongata presents a number of more or less parallel longitudinal grooves. These are the *anterior and posterior median fissures*, and a pair each of *anterior lateral* and *posterior lateral sulci* (Figs. 86, 89). By means of the fissures it is divided symmetrically into right and left halves; while these, in turn, are marked off by the sulci into *ventral, lateral, and dorsal areas*, which as seen from the surface appear to be the direct upward continuation of the anterior, lateral, and posterior funiculi of the spinal cord. But, as we shall see in the following chapter, this continuity is not as perfect as it

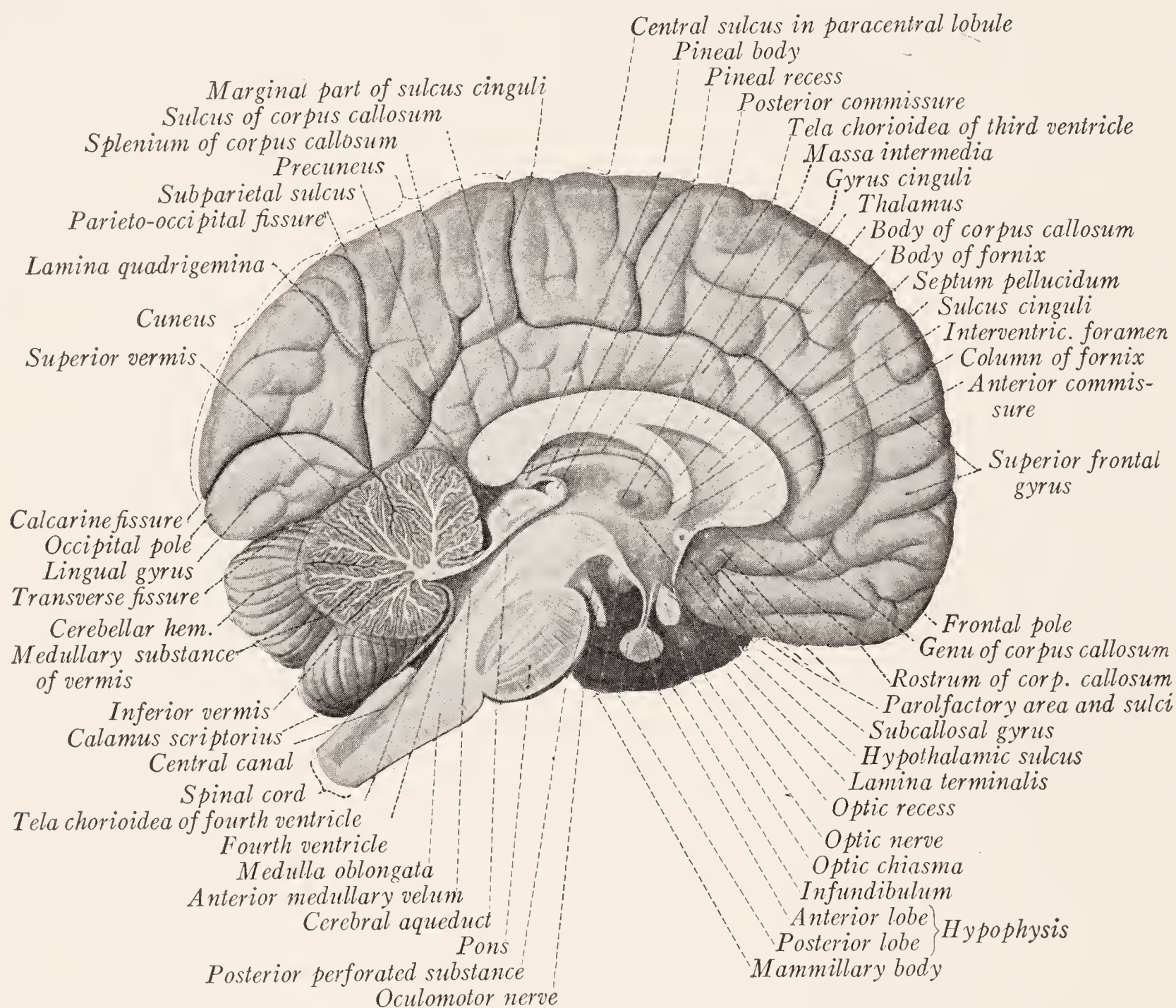

Fig. 85.—Medial sagittal section of the human brain. (Sobotta-McMurrich.)

appears from the surface; because the tracts of the cord undergo a rearrangement as they enter the medulla oblongata. The posterior median fissure does not extend beyond the middle of the medulla, at which point its lips separate to help form the lateral boundaries of the fourth ventricle. The caudal half or *closed portion of the medulla oblongata* contains a canal, the direct continuation of the central canal of the spinal cord (Fig. 85). This canal opens into the fourth ventricle, whose floor is formed in part by the rostral half or *open part of the medulla oblongata*.

Fissures and Sulci.—The *posterior median fissure* represents the continuation of the posterior median sulcus of the spinal cord and, as noted above, ends near the middle of the medulla oblongata. The *anterior median fissure* is continued from the spinal cord to the border of the pons, where it ends abruptly in a pit known as the *foramen cæcum*. Near the caudal extremity of the medulla oblongata this fissure is interrupted by interdigitating bundles of fibers which pass obliquely across the median plane. These are the fibers of the lateral corticospinal tract, which undergo a decussation on passing from the medulla oblongata into the spinal cord, known as the *decussation of the pyramids*. The *anterior lateral sulcus* also extends throughout the length of the medulla oblongata and represents the upward continuation of a much more indefinite groove bearing the same name in the spinal cord. From it emerge the root filaments of the hypoglossal nerve. From the *posterior lateral sulcus* emerge the rootlets of the glossopharyngeal, vagus, and accessory nerves (Figs. 86, 88).

The **ventral area of the medulla oblongata** is included between the anterior median fissure and the anterior lateral sulcus, and has the false appearance of being a direct continuation of the anterior funiculus of the spinal cord. On either side of the anterior median fissure there is an elongated eminence, tapering toward the spinal cord, and known as the *pyramid* (Fig. 86). It is formed by the fibers of the corticospinal or pyramidal tract. Just before the fibers of this tract enter the spinal cord they undergo a more or less complete decussation, crossing the median plane in large obliquely interdigitating bundles, which fill up and almost obliterate the anterior median fissure in the caudal part of the medulla oblongata. This is known as the *decussation of the pyramids* (*decussatio pyramidum*). In the sheep these fibers pass into the opposite posterior funiculus of the spinal cord. In man the crossing is incomplete, a majority of the fibers descending into the lateral funiculus of the opposite side, a minority into the anterior funiculus of the same side (Fig. 77). We are already acquainted with these bundles in the spinal cord as the *ventral* and *lateral corticospinal tracts* (direct and crossed pyramidal tracts). In addition to the pyramid the ventral area of the medulla also contains a bundle of fibers, the *medial longitudinal fasciculus*, which is continuous with the anterior fasciculus proprius of the spinal cord.

The **lateral area of the medulla oblongata**, included between the anterolateral and posterolateral sulci, appears as a direct continuation of the lateral funiculus of the spinal cord; but, as a matter of fact, many of the fibers of that funiculus find their way into the anterior area (as, for example, the lateral corticospinal tract) or into the posterior area (dorsal spinocerebellar tract). In the rostral part of the lateral area, between the root filaments of the glossopharyngeal and vagus nerves, on the one hand, and those of the hypoglossal, on the other, is an oval eminence, the *olive* (*oliva*, olivary body), which is produced by a large irregular mass of gray substance, the inferior olivary nucleus, located just beneath the surface (Figs. 87, 88). By a careful inspection of the

surface of the medulla oblongata it is possible to distinguish numerous fine bundles of fibers, which emerge from the anterior median fissure or from the groove between the pyramid and the olive and run dorsally upon the surface of the medulla to enter the restiform bodies. These are the *ventral external arcuate fibers* and are most conspicuous on the surface of the olive (Fig. 88).

In the sheep there are two superficial bands of fibers not seen in the human brain. Placed transversely near the caudal border of the pons is a belt-like elevation, known as

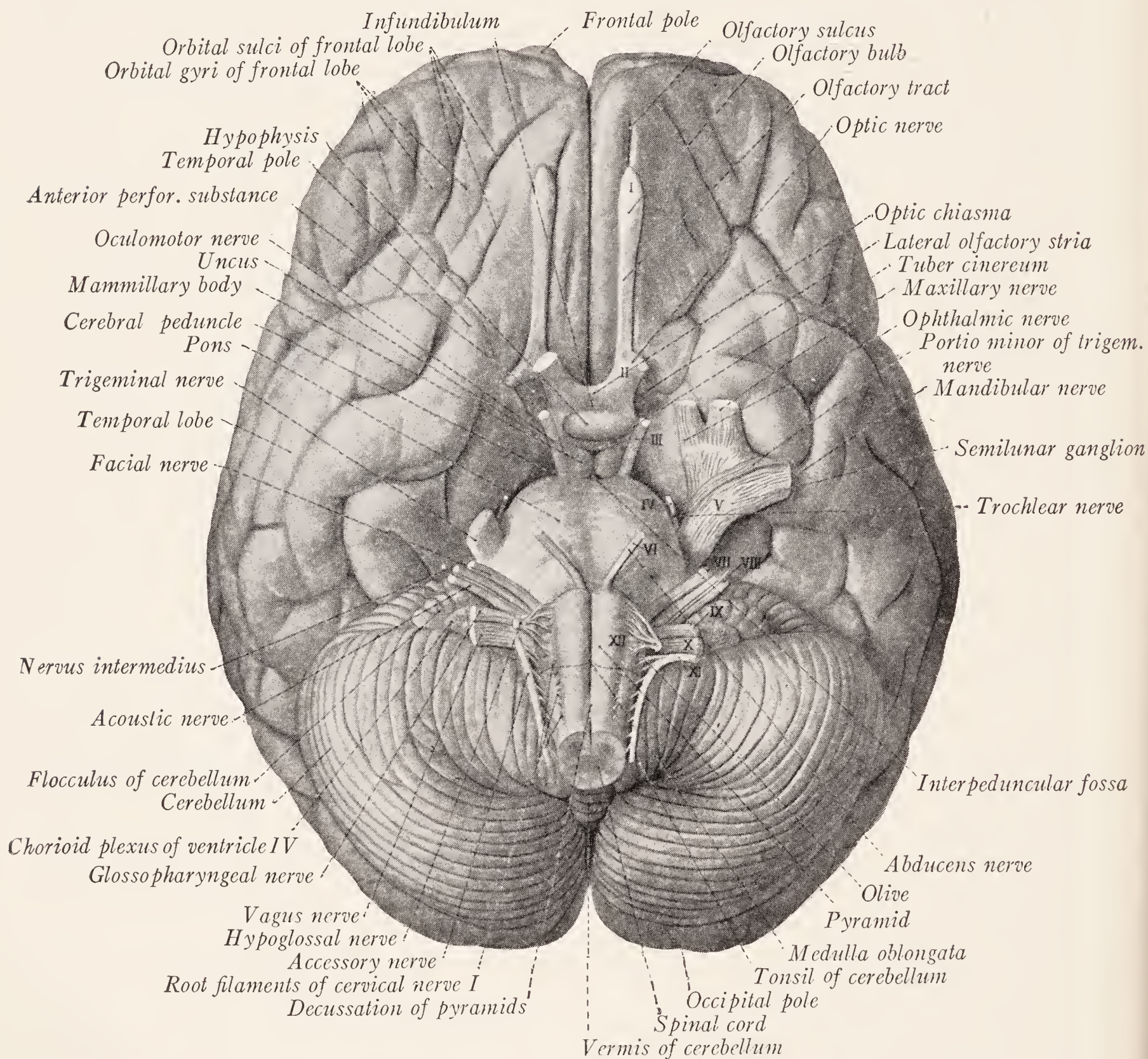

Fig. 86.—Base of the human brain. (Sobotta-McMurrich.)

the *trapezoid body*, through which emerge the roots of the abducens and facial nerves (Figs. 83, 87). In man the much larger pons covers this band from view and the sixth and seventh nerves emerge from under the caudal border of the pons. Another bundle, beginning on the ventral surface of the trapezoid body near the seventh nerve, describes a graceful curve around the ventral border of the olive and becomes lost in the lateral area of the medulla oblongata. This has been called the *tractus lateralis minor*.

The **dorsal area of the medulla oblongata** is bounded ventrally by the posterolateral sulcus and emergent root filaments of the glossopharyngeal, vagus, and accessory nerves. In the closed part of the medulla it extends to the posterior median fissure, while in the open part its dorsal boundary is formed by the lateral margin of the floor of the fourth ventricle. The caudal portion of this area is, in reality, as it appears, the direct continuation of the posterior funiculus of the spinal cord. On the dorsal aspect of the medulla oblongata the fasciculus cuneatus and fasciculus gracilis of the cord are continued as the *funiculus cuneatus* and *funiculus gracilis*, which soon enlarge into elongated eminences, known respectively as the *cuneate tubercle* and the *clava* (Figs. 89, 91). These enlargements are produced by gray masses, the *nucleus gracilis* and *nucleus*

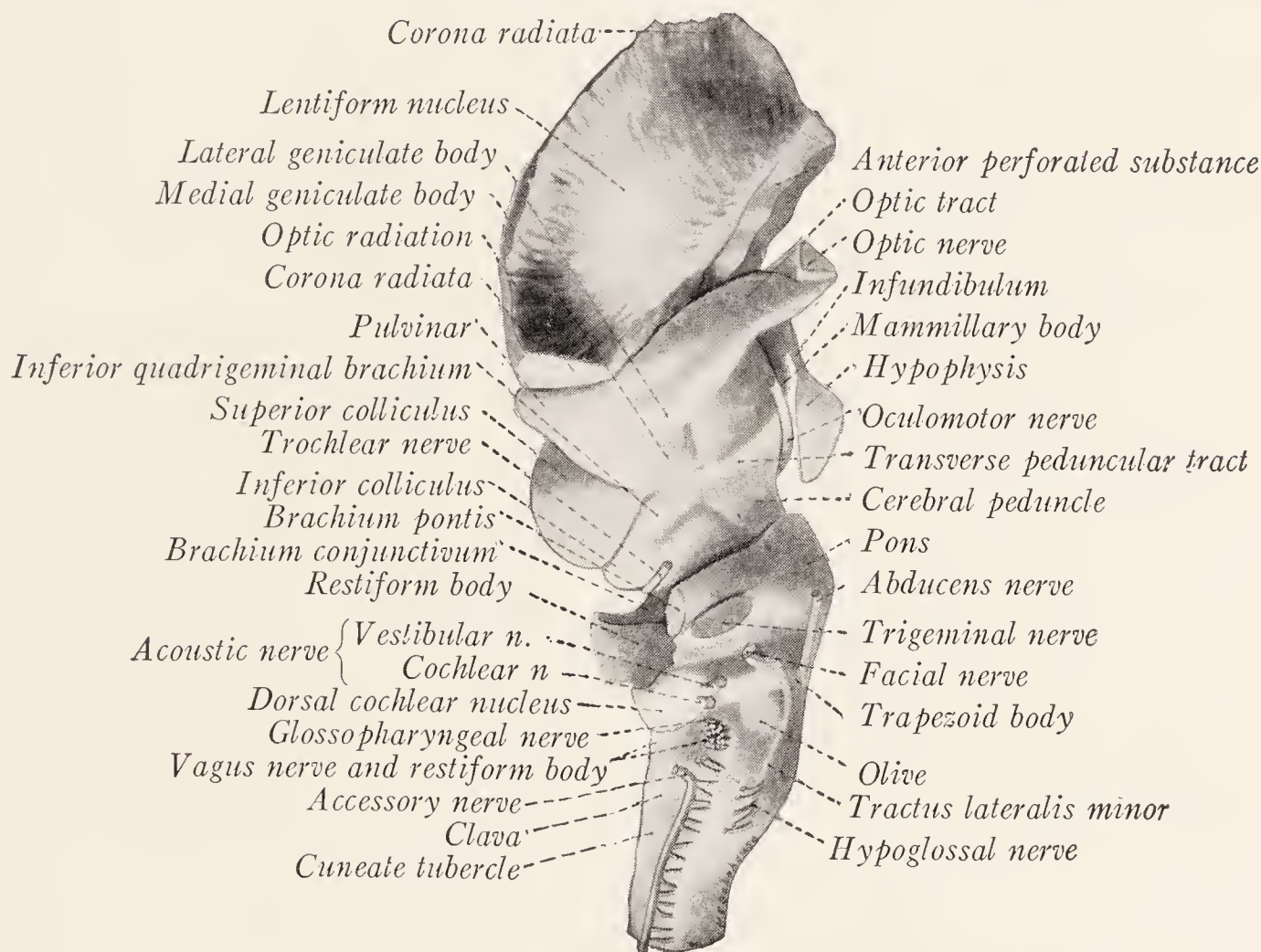

Fig. 87.—Lateral view of brain stem of the sheep.

cuneatus, within which end the fibers of the corresponding fasciculi of the spinal cord. The clava and cuneate tubercle are displaced laterally by the caudal angle of the fourth ventricle. Somewhat rostral to the middle of the medulla oblongata they gradually give place to the *restiform body*.

More laterally, between the cuneate funiculus and tubercle on the one hand and the roots of the glossopharyngeal, vagus, and accessory nerves on the other, is a third longitudinal club-shaped elevation called the *tuberculum cinereum*. It is produced by a tract of descending fibers, derived from the sensory root of the trigeminal nerve, and by an elongated mass of substantia gelatinosa which forms one of the nuclei of this nerve (Fig. 99). This bundle of fibers and the associated mass of gray matter are known as the *spinal tract* and *nucleus of the spinal tract of the trigeminal nerve*.

The **restiform body** (*corpus restiforme* or inferior cerebellar peduncle) lies between the lateral border of the fourth ventricle and the roots of the vagus and glossopharyngeal nerves in the rostral part of the medulla oblongata (Figs. 87–89). There is no sharp line of demarcation between it and the more caudally placed clava and cuneate tubercle. It is produced by a large strand of nerve-fibers, which runs along the lateral border of the fourth ventricle and then turns dorsally into the cerebellum. These fibers serve to connect the medulla oblongata and spinal cord on the one hand with the cerebellum on the other. By a careful inspection of the surface of the medulla it is possible to recognize the source of some of the fibers entering into the composition of the restiform body. The *ventral external arcuate fibers* can be seen entering it after crossing over the surface of the lateral area; and the *dorsal spinocerebellar* tract can also be traced into it from a position dorsal to the caudal extremity of the olive.

At the point where the restiform body begins to turn dorsally toward the cerebellum, it is partly encircled by an elongated transversely placed elevation formed by the *ventral and dorsal cochlear nuclei* (Figs. 87, 88). This ridge is continuous with the cochlear nerve. Just caudal to this ridge there is sometimes seen another, running more obliquely across the restiform body, which is an outlying portion of the pons and has been described by Essick (1907) under the name *corpus pontobulbare* (Fig. 88).

Nerve Roots.—From the surface of the medulla oblongata there emerge in linear order along the posterior lateral sulcus a series of root filaments, which continues the line of the dorsal roots of the spinal nerves. These are the rootlets of the *glossopharyngeal*, *vagus* and *accessory nerves*. But unlike the dorsal roots, which are made up of afferent fibers, the spinal accessory nerve contains efferent fibers, while the vagus and glossopharyngeal are mixed nerves. The line of the ventral or motor roots of the spinal nerves is continued in the medulla oblongata by the root filaments of the *hypoglossal nerve*, which is also composed of motor fibers. The *abducens*, *facial*, and *acoustic nerves* make their exit along the caudal border of the pons in the order named from within outward. The abducens emerges between the pons and the pyramid, the acoustic far lateralward in line with the restiform body, and the facial with its sensory root, the *nervus intermedius*, near the acoustic nerve (Figs. 86–88).

THE ANATOMY OF THE PONS

The pons, which is differentiated from the ventral part of the metencephalon, is interposed between the medulla oblongata and the cerebral peduncles and lies ventral to the cerebellum. As seen from the ventral surface, it is formed by a broad transverse band of nerve-fibers, which on either side become aggregated into a large rounded strand, the *brachium pontis* or middle cerebellar peduncle, and finally enter the corresponding hemisphere of the cerebellum (Figs. 86–88). This transverse band of fibers, which gives the bridge-like

form from which this part derives its name, belongs to the *basilar portion of the pons* and is superimposed upon a deeper *dorsal portion* that may be regarded as a direct upward continuation of the medulla oblongata. The transverse fibers form a part of the pathway connecting the cerebral hemispheres with the opposite cerebellar hemispheres; and the size of the pons, therefore, varies with the size of these other structures. It is instructive to compare the brains of the shark, sheep, and man with this point in mind (Figs. 12, 84, 85).

The **ventral surface of the pons** is convex from above downward and from side to side and rests upon the basilar portion of the occipital bone and upon

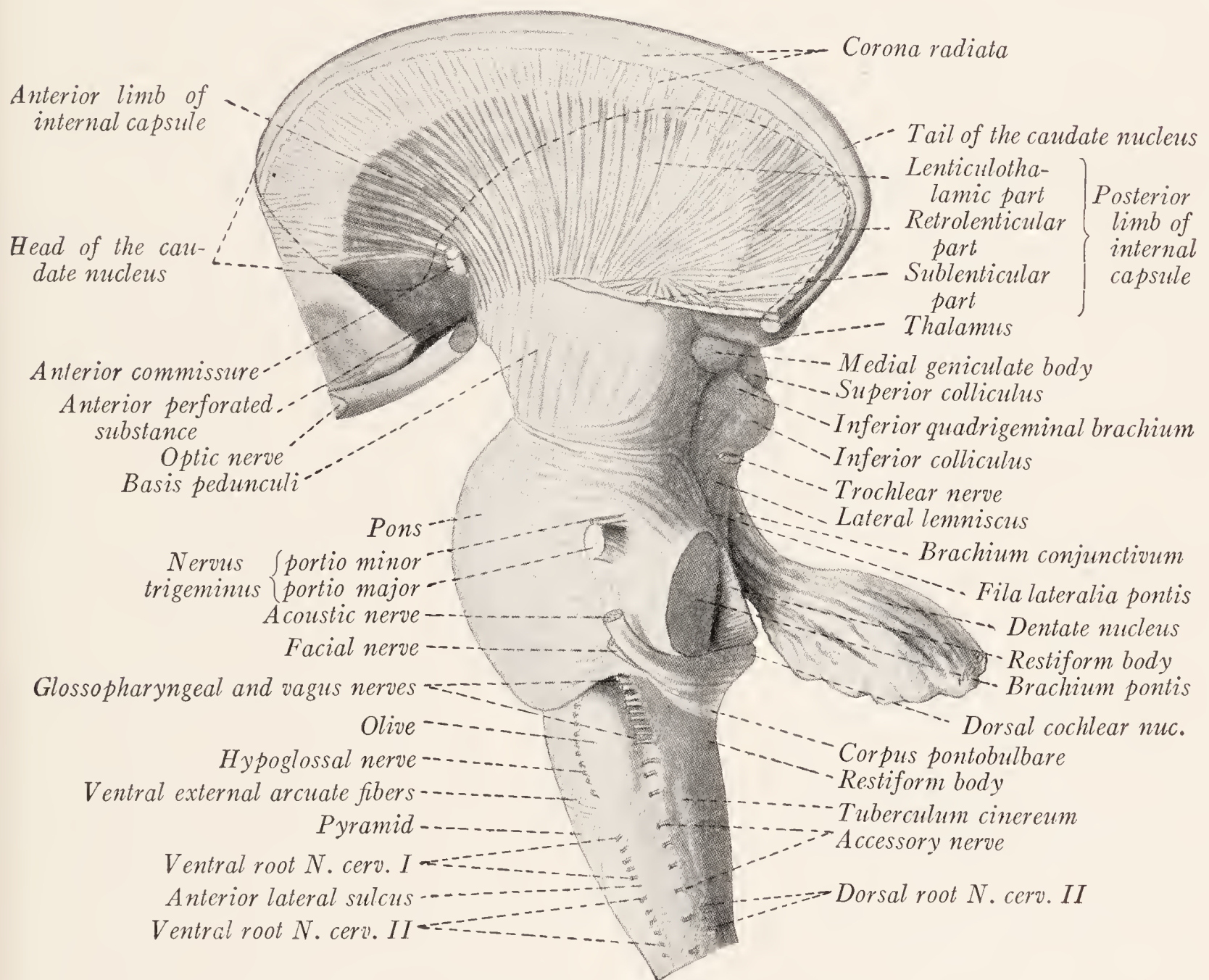

Fig. 88.—Lateral view of human brain stem.

the dorsum sellæ (Fig. 81). A groove along the median line, the *basilar sulcus* lodges the basilar artery (Fig. 86).

The *trigeminal nerve* emerges from the ventral surface of the pons far lateralward at the point where its constituent transverse fibers are converging to form the brachium pontis. In fact, it is customary to take the exit of this nerve as marking the point of junction of the pons with its brachium. The nerve has two roots which lie close together: the larger is the *sensory root*, or portio major; the smaller is the *motor root*, or portio minor (Fig. 88).

The **posterior surface of the pons** forms the rostral part of the floor of the fourth ventricle, along the lateral borders of which there are two prominent and rather large strands of nerve-fibers, the *brachia conjunctiva* (Figs. 88, 89).

The **brachia conjunctiva** or superior cerebellar peduncles lie under cover of the cerebellum. As they emerge from the white centers of the cerebellar hemispheres they curve rostrally and take up positions along the lateral borders of the fourth ventricle. They converge as they ascend and disappear from view by sinking into the substance of the mesencephalon under cover of the inferior quadrigeminal bodies. Each consists of fibers which connect the cerebellum with the *red nucleus*, a large gray mass situated within the midbrain ventral to the superior colliculus of the corpora quadrigemina. The interval between the two brachia conjunctiva, where these form the lateral boundaries of the fourth ventricle, is bridged by a thin lamina of white matter, the *anterior medullary velum* (Figs. 85, 89). This is stretched between the free dorsomedial borders of the two brachia and forms the roof of the rostral portion of the ventricle. Caudally it is continuous with the white center of the cerebellum. The fibers of the *trochlear nerves* decussate in the anterior medullary velum and emerge from its dorsal surface (Fig. 89). As they run through the velum they produce a raised white line which extends transversely from one brachium to the other.

THE FOURTH VENTRICLE

The lozenge-shaped cavity of the rhombencephalon is known as the fourth ventricle. It lies between the pons and medulla oblongata, ventrally, and the cerebellum dorsally, and is continuous with the central canal of the closed portion of the medulla, on the one hand, and with the cerebral aqueduct on the other (Fig. 85). On each side a narrow curved prolongation of the cavity extends laterally on the dorsal surface of the restiform body. This is known as the *lateral recess* (Fig. 89). It opens into the subarachnoid space near the flocculus of the cerebellum; and through this *lateral aperture* of the fourth ventricle (foramen of Luschka) protrudes a small portion of the chorioid plexus (Fig. 90). There is also a median aperture (foramen of Magendie) through the roof of the ventricle near the caudal extremity. By means of these three openings, one medial and two lateral, the cavity of the ventricle is in communication with the subarachnoid space, and cerebrospinal fluid may escape from the former into the latter.

The **floor of the fourth ventricle** is known as the *rhomboid fossa* and is formed by the dorsal surfaces of the pons and open part of the medulla oblongata, which are continuous with each other without any line of demarcation and are irregularly concave from side to side (Figs. 89, 91). The fossa is widest opposite the points where the restiform bodies turn dorsally into the cerebellum; and it gradually narrows toward its rostral and caudal angles. The *lateral boundaries* of the fossa, which are raised some distance above the level of the floor, are formed by the following structures: the *brachia conjunctiva*, *restiform bodies*,

cuneate tubercles, and *clavæ*. Of the four angles to the rhomboid fossa, two are laterally placed and correspond to the lateral recesses. At its caudal angle the ventricle is continuous with the central canal of the closed part of the medulla oblongata, and at its rostral angle with the cerebral aqueduct. Joining the two last named angles there is a median sulcus which divides the fossa into two symmetric lateral halves.

The rhomboid fossa is arbitrarily divided into three parts. The *superior part* is triangular, with its apex directed rostrally and its base along an imaginary line through the superior foveæ. The *inferior part* is also triangular, but with its apex directed caudally and its base at the level of the horizontal por-

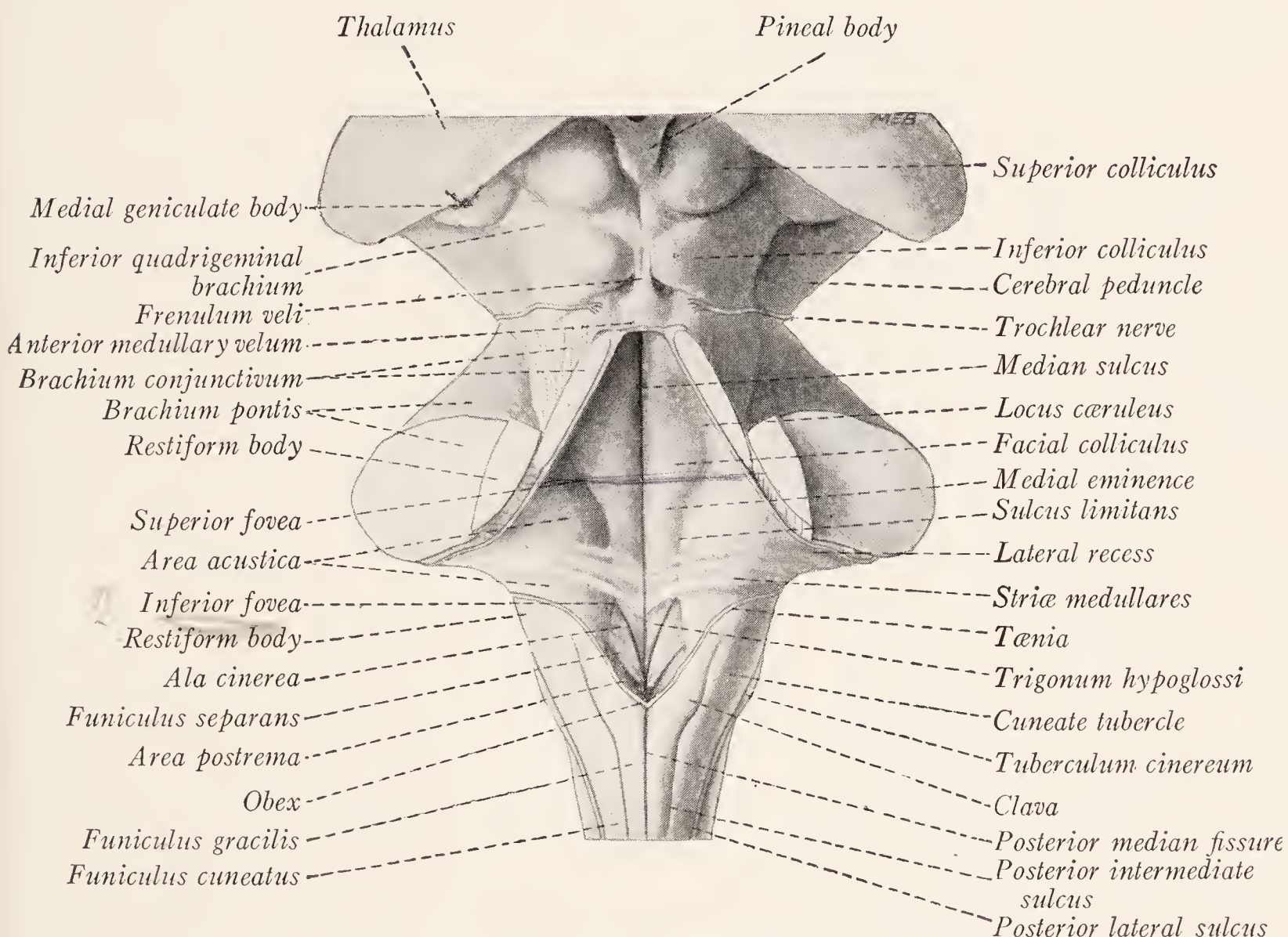

Fig. 89.—Dorsal view of human brain stem.

tions of the tæniæ of the ventricle. Between these two triangular portions is the *intermediate part* of the fossa, which is prolonged outward into the lateral recesses. The floor is covered with a thin lamina of gray matter continuous with that which lines the central canal and cerebral aqueduct. Crossing the fossa transversely in its intermediate portion are several strands of fibers known as the *striæ medullares*. These are subject to considerable variation in different specimens. It is said that they run to the cerebellum (Kappers, Huber and Crosby, 1936).

The *inferior portion* of the fossa bears some resemblance to the point of a pen and has been called the *calamus scriptorius*. It belongs to the medulla

oblongata. In this part of the fossa there is on either side a small depression, the *inferior fovea*. From this point run two diverging sulci: a medial groove toward the opening of the central canal and a lateral groove more nearly parallel to the median sulcus. By these sulci the inferior portion of the fossa is divided into three triangular areas. Of these the most medial is called the *trigone of the hypoglossal nerve* or *trigonum nervi hypoglossi*. Beneath the medial part of this slightly elevated area is located the nucleus of the hypoglossal nerve. The area between the two sulci, which diverge from the fovea inferior, is the *ala cinerea* or triangle of the vagus nerve. The third triangular field, placed more laterally, forms a part of the *area acustica*.

The *area acustica* is, however, not restricted to the inferior portion of the fossa, but extends into the *intermediate part* as well. Here it forms a prominent elevation over which the *striæ medullares* run. Subjacent to this area lie the nuclei of the vestibular nerve. A part of the acoustic area and all of the ventricular floor rostral to it belong to the pons.

Rostral to the *striæ medullares* there may be seen a shallow depression, the *fovea superior*, medial to which there is a rounded elevation, the *facial colliculus*. Under cover of this eminence the fibers of the facial nerve bend around the abducens nucleus. Extending from the fovea superior to the cerebral aqueduct is a shallow groove, usually faint blue in color, the *locus cæruleus*, beneath which lies a nucleus, composed of pigmented nerve-cells.

Beginning at the cerebral aqueduct and extending through both the superior and inferior foveæ is a very important groove, the *sulcus limitans*, which represents the line of separation between the parts derived from the alar plate and those which originate from the basal plate of the embryonic rhombencephalon. Lateral to this sulcus lie the sensory areas of the ventricular floor, including the *area acustica*, all of which are derived from the alar plate. Medial to this sulcus there is a prominent longitudinal elevation, known as the *medial eminence* which includes two structures already described, namely, the facial colliculus and the trigone of the hypoglossal nerve. Beneath the medial part of this trigone lies the *nucleus of the hypoglossal nerve* and beneath the lateral part is a group of cells designated as the *nucleus intercalatus*.

One or two features remain to be mentioned. At the caudal end of the *ala cinerea* is a narrow translucent obliquely placed ridge of thickened ependyma, known as the *funiculus separans*. Between this ridge and the clava is a small strip, called the *area postrema*, which on microscopic examination is found to be rich in blood-vessels and neuroglial tissue.

The **roof of the fourth ventricle** is formed by the *anterior medullary velum*, a small part of the *white substance of the cerebellum*, and by the *tela chorioidea* lined internally by *ependymal epithelium* (Fig. 85). Caudal to the cerebellum the true roof of the cavity is very thin and consists only of a layer of ependymal epithelium, which is continuous with that lining the other walls of the ventricle. This is supported on its outer surface by a layer of pia mater, the *tela chorioidea*,

rich in blood-vessels. From this layer vascular tufts, covered by epithelium, are invaginated into the cavity and form the *chorioid plexus* of the fourth ventricle (Fig. 90). The plexus is invaginated along two vertical lines close to the median plane and along two horizontal lines, which diverge at right angles from the vertical ones and run toward the lateral recesses. These right and left halves are joined together at the angles so that the entire plexus has the shape of the letter T, the vertical limb of which, however, is double.

After the tela chorioidea with its epithelial lining has been torn away to expose the floor of the ventricle, there remains attached to the lateral boundaries of the caudal part of the cavity the torn edges of this portion of the roof.

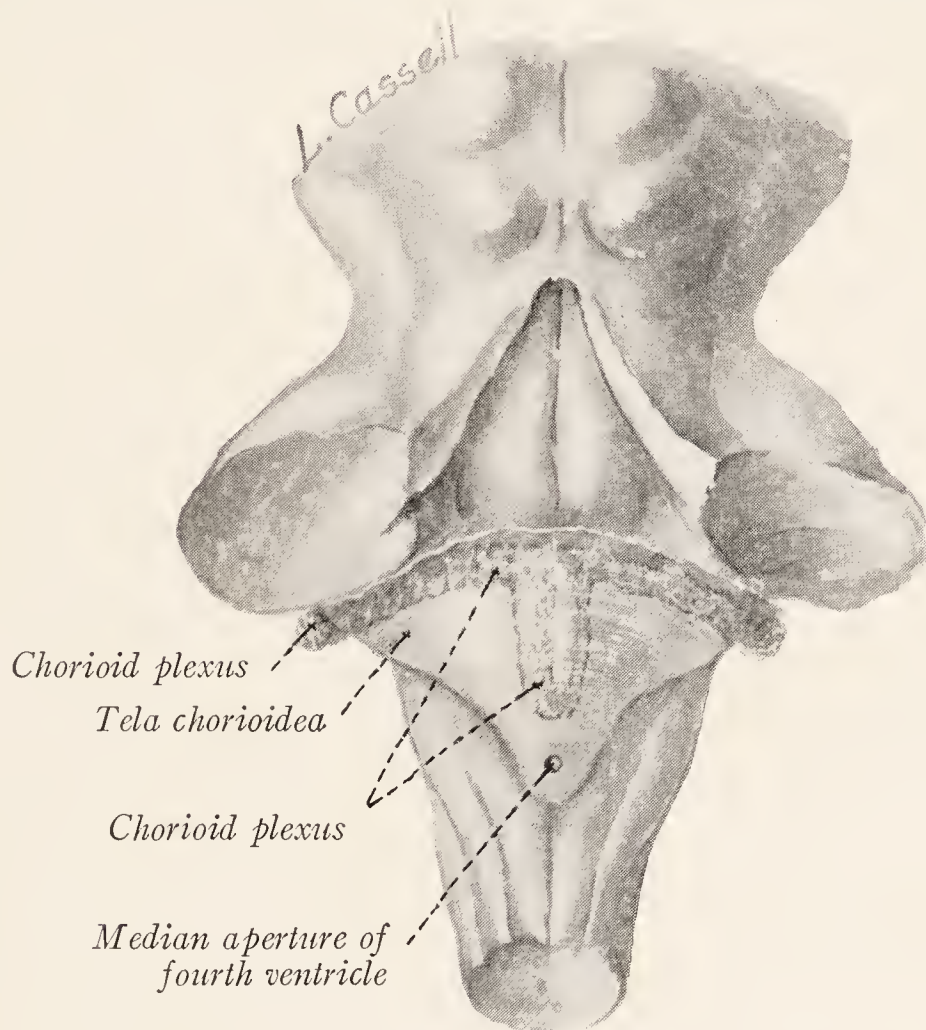

Fig. 90.—Dorsal view of human rhombencephalon showing tela chorioidea and chorioid plexus of the fourth ventricle.

These appear as lines, the *tæniæ of the fourth ventricle*, which meet over the caudal angle of the cavity in a thin triangular lamina, the *obex* (Fig. 89). Rostrally each *tænia* turns lateralward over the restiform body and forms the caudal boundary of the corresponding lateral recess.

The *anterior medullary velum* is stretched between the dorsomedial borders of the two brachia conjunctiva and extends from the white center of the cerebellum to the lamina quadrigemina (Figs. 85, 89). Adherent to its dorsal surface is a thin tongue-shaped lobule of the cerebellum, gray in color, known as the *lingula* (Fig. 146).

THE MESENCEPHALON

The *midbrain* or mesencephalon occupies the notch in the tentorium and connects the rhombencephalon, on the one side of that shelf-like process of dura, with the prosencephalon on the other (Fig. 81). It consists of a dorsal

part, the *lamina* and *corpora quadrigemina*, and a larger ventral portion, the *cerebral peduncles*. It is tunneled by a canal of relatively small caliber, called the cerebral aqueduct, which connects the third and fourth ventricles and is placed nearer the dorsal than the ventral aspect of the midbrain (Fig. 85).

The **cerebral peduncles** (*pedunculi cerebri*, *crura cerebri*), as seen on the ventral aspect of the brain, diverge like a pair of legs from the rostral border of the pons (Figs. 82, 83). Just before they disappear from view by entering the ventral surface of the prosencephalon they enclose between them parts of the hypothalamus, and are encircled by the optic tracts (Fig. 82). On section, each peduncle is seen to be composed of a dorsal part, the *tegmentum*, and a ventral part, the *basis pedunculi*. Between the basis pedunculi and the tegmentum there

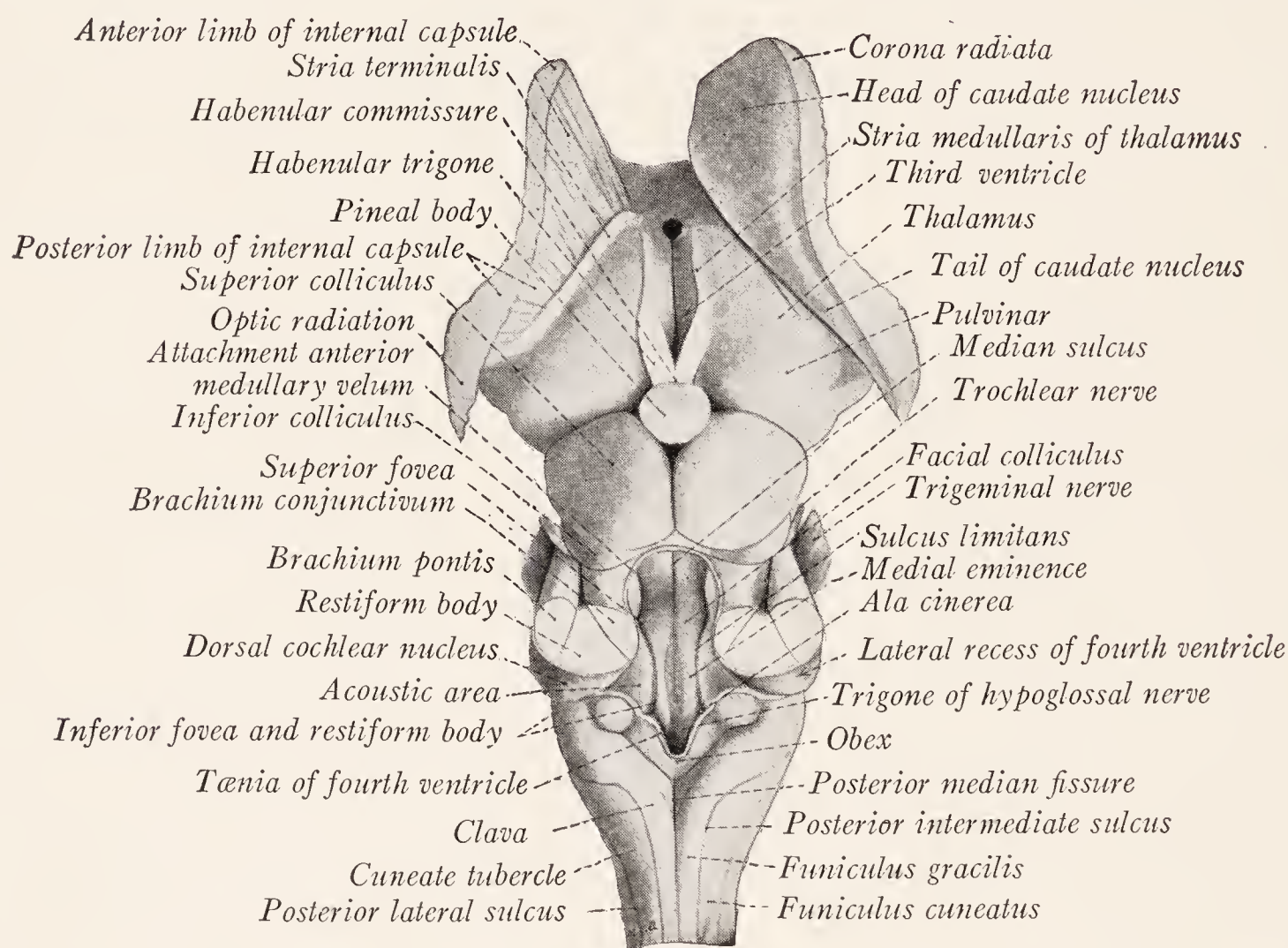

Fig. 91.—Dorsal view of brain stem of sheep.

intervenes a strip of darker color, the *substantia nigra* (Fig. 113). By dissection it is easy to show that the basis pedunculi is composed of longitudinally coursing fibers which can be traced rostrally to the internal capsule (Fig. 88). In the other direction some of these fibers can be followed into the corresponding pyramid of the medulla oblongata. On the surface two longitudinal sulci mark the plane of separation between the tegmentum and the basis pedunculi. The groove on the medial aspect of the peduncle, through which emerge the fibers of the third nerve, is known as the *sulcus of the oculomotor nerve*, while that on the lateral aspect is called the *lateral sulcus* of the mesencephalon. Dorsal to this latter groove the tegmentum comes to the surface and is faintly marked by fine bundles of fibers which curve dorsally toward the inferior colliculus of the

corpora quadrigemina (Fig. 88). These fibers belong to the lateral lemniscus, the central tract associated with the cochlear nerve.

The **corpora quadrigemina** form the dorsal portion of the mesencephalon, and consist of four rounded eminences, the quadrigeminal bodies or *colliculi*, which arise from the dorsal aspect of a plate of mingled gray and white matter known as the *quadrigeminal lamina* (Figs. 89, 91). The superior colliculi are larger than the inferior, the disproportion being greater in the sheep than in man. A median longitudinal groove separates the colliculi on either side. In the rostral end of this groove rests the *pineal body*, while attached to its caudal end is a band which runs to the anterior medullary velum, and is known as the *frenulum veli*. A transverse groove runs between the superior and inferior colliculi and extends onto the lateral aspect of the mesencephalon, where it intervenes between the superior colliculus and the inferior quadrigeminal brachium (Figs. 87, 89).

The Brachia of the Corpora Quadrigemina.—From each colliculus there runs laterally an arm or brachium (Fig. 155). The *inferior quadrigeminal brachium* is the more conspicuous and is the only one that can be readily identified in the sheep. It runs from the inferior colliculus to the *medial geniculate body*. This is an oval eminence, belonging to the diencephalon, which has been displaced caudally so as to lie on the lateral aspect of the mesencephalon. The *superior quadrigeminal brachium* runs from the superior colliculus toward the *lateral geniculate body*, passing between the pulvinar of the thalamus and the medial geniculate body. Some of the fibers can be traced beyond the lateral geniculate body into the optic tract (Fig. 155).

CHAPTER IX

THE STRUCTURE OF THE MEDULLA OBLONGATA

THE medulla oblongata contains the nerve-cells and fiber tracts associated with certain of the cranial nerves. These include the central mechanisms which control the reflex activities of the tongue, pharynx, and larynx, and in part those of the thoracic and abdominal viscera also. At the same time the ascending and descending fiber tracts, which unite the spinal cord with higher nerve centers, pass through the medulla oblongata.

The **central connections of the cranial nerves**, except those of the first two pairs, are located in the medulla oblongata and in the tegmental portions of the pons and mesencephalon. In many respects they resemble the connections of the spinal nerves within the spinal cord. The following general statements on this topic, most of which are illustrated in Fig. 92, will help to elucidate the structure of the brain stem.

1. The *cells of origin of the sensory fibers* of the cranial nerves (Fig. 92, 1) are found in ganglia which lie outside the cerebrospinal axis and are homologous with the spinal ganglia. These are the semilunar ganglion of the trigeminal, the geniculate ganglion of the facial, the superior and petrous ganglia of the glossopharyngeal, the jugular and nodose ganglia of the vagus, the spiral ganglion of the cochlear, and the vestibular ganglion of the vestibular nerve.

2. All of these sensory ganglia except the two last, the cells of which are bipolar, are formed by unipolar cells, the axons of which divide dichotomously into peripheral and central branches. The latter (or in the case of the acoustic nerve the central processes of the bipolar cells) form the sensory nerve roots and enter the brain stem, within which they form longitudinal fiber tracts. The fibers from the trigeminal and vestibular nerves divide into short ascending and long descending branches. It is the *descending branches* of the sensory fibers of the *trigeminal nerve* which form the *spinal tract* of that nerve illustrated in Figs. 92, 98, 99, 101. But the ascending branches may be entirely wanting, as in the case of the *sensory fibers of the seventh, ninth, and tenth nerves*, all of which bend caudally and form a descending tract in the medulla oblongata, known as the *tractus solitarius* (Figs. 92, 101, 103).

3. These ascending and descending sensory fibers and the collaterals derived from them end in gray masses known as *sensory nuclei* or *nuclei of termination*.

4. The *sensory nuclei* (Fig. 92, 4), within which the afferent fibers terminate, contain the cells of origin of the *sensory fibers of the second order* (Fig. 92, 2). Some of these are short; others are long, and these may be either direct or crossed. Many of them divide into ascending and descending branches. They

run in the reticular formation and some of the ascending fibers reach the thalamus.

5. These sensory fibers of the second order give off *collaterals to the motor nuclei*. Direct collaterals from the sensory fibers of the cranial nerves to the motor nuclei are few in number or entirely wanting.

6. The motor nuclei (Fig. 92, 5) are aggregations of multipolar cells which give origin to the motor fibers of the cranial nerves (Fig. 92, 3).

The Rearrangement Within the Medulla Oblongata of the Structures Continued Upward from the Spinal Cord.—At the level of the rostral border of the first cervical nerve the spinal cord goes over without a sharp line of demarcation into the medulla oblongata. The transition is gradual both as to external form and internal structure; but in the caudal part of the medulla there occurs a

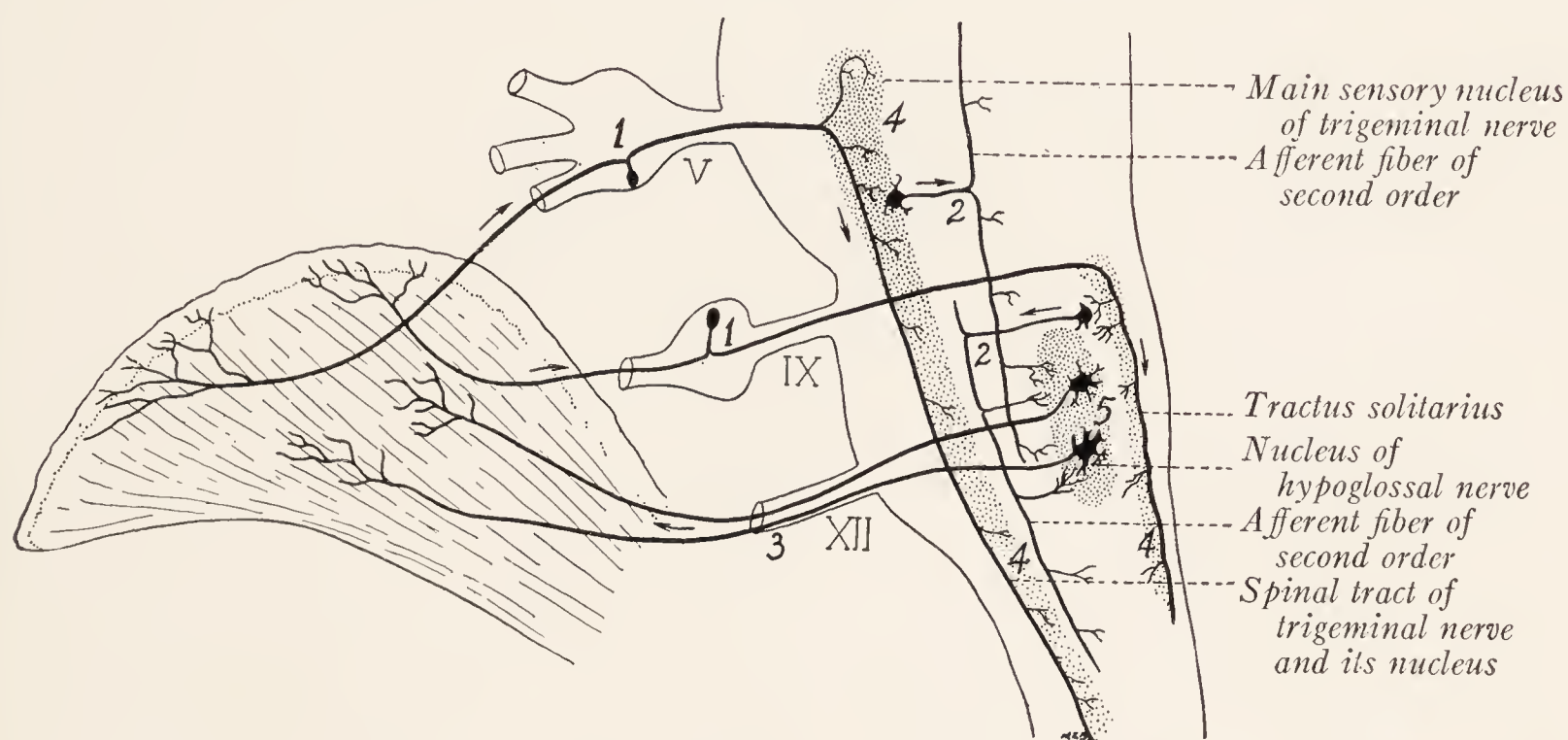

Fig. 92.—Diagram of the tongue and rhombencephalon to illustrate the central connections and functional relationships of certain of the cranial nerves: 1, Sensory neurons of the first order of the trigeminal and glossopharyngeal nerves; 2, sensory neurons of the second order; 3, motor fibers of the hypoglossal nerve; 4, sensory nuclei; 5, motor nucleus of hypoglossal nerve. (Cajal.)

gradual rearrangement of the fiber tracts and alterations in the shape of the gray matter, until at the level of the olive, a section of the medulla bears no resemblance to one through the spinal cord.

The realignment of the corticospinal tracts and the termination of the fibers of the posterior funiculi of the spinal cord are two of the most important factors responsible for this gradual transformation. Traced rostrally from the spinal cord, the *ventral corticospinal tracts* are seen to enter the pyramids within the ventral area of the medulla oblongata, that is to say, they enter the medulla without realignment. The fibers of the *lateral corticospinal tracts* on entering the medulla swing ventromedially in coarse bundles, which run through the anterior gray columns and cut them off from the gray matter surrounding the central canal (Figs. 93, 95). After crossing the median plane in the decussation of the pyramids these fibers join those of the opposite ventral corticospinal

tracts and form the pyramids (Fig. 96). Thus fibers from the lateral funiculus come to lie ventral to the central canal and displace this dorsally; and at the same time a start is made toward breaking up the H-shaped gray figure characteristic of the spinal cord.

Shortly after entering the medulla oblongata the *fibers of the posterior funiculi* end in nuclear masses which invade the funiculus gracilis and funiculus cuneatus as expansions from the posterior gray columns and central mass of gray substance (Figs. 95, 96). These are known as the *nucleus gracilis* and *nucleus cuneatus*. They cause a considerable increase in the size of the posterior funiculi and a corresponding ventrolateral displacement of the posterior columns of gray matter. The fibers of the posterior funiculi end in these nuclei about cells, the axons of which run ventromedially as the axis-cylinders of *internal arcuate fibers*. These sweep in broad curves through the gray substance, and decus-

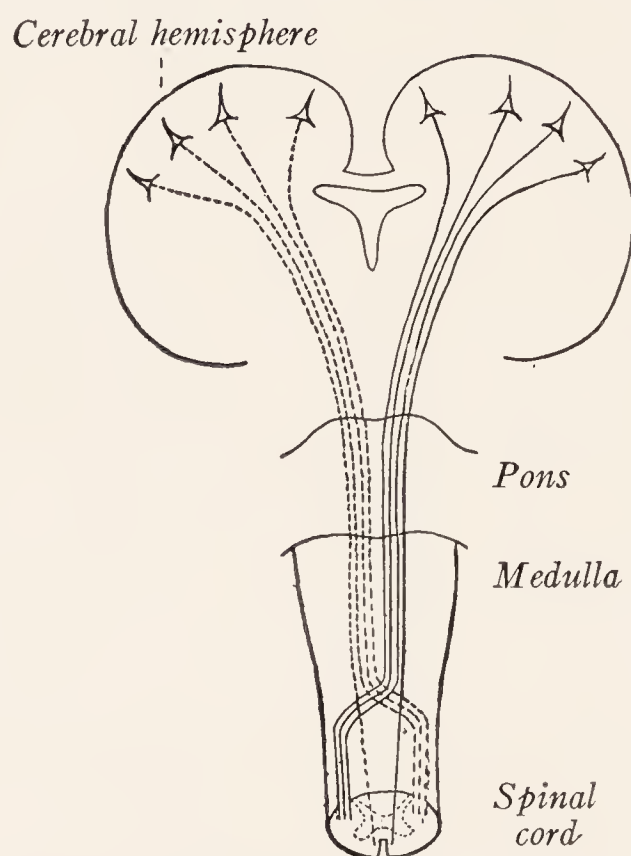

Fig. 93.—Diagram of the corticospinal tracts.

sate ventral to the central canal in what is known as the *decussation of the medial lemniscus*. After crossing the median plane they turn rostrally between the pyramids and the central gray matter to form on either side of the median plane a broad band of fibers known as the *medial lemniscus* (Figs. 96, 97). At the level of the middle of the olive most of the fibers of the funiculus cuneatus and funiculus gracilis have terminated in their respective nuclei; and the nuclei also disappear a short distance farther rostrally (Fig. 97). With the disappearance of these fibers and nuclei there ceases to be any nervous substance dorsal to the *central canal*, and this, which has been displaced dorsally by the pyramid and medial lemniscus, opens out as the *floor of the fourth ventricle* (Fig. 97).

The *outline of the gray matter* in the most caudal portions of the medulla oblongata closely resembles that of the spinal cord. The anterior columns are

first cut off by the decussation of the pyramids (Fig. 95). Then the posterior columns are displaced ventrolaterally due to the increased size of the posterior funiculi and the disappearance of the lateral corticospinal tracts from their



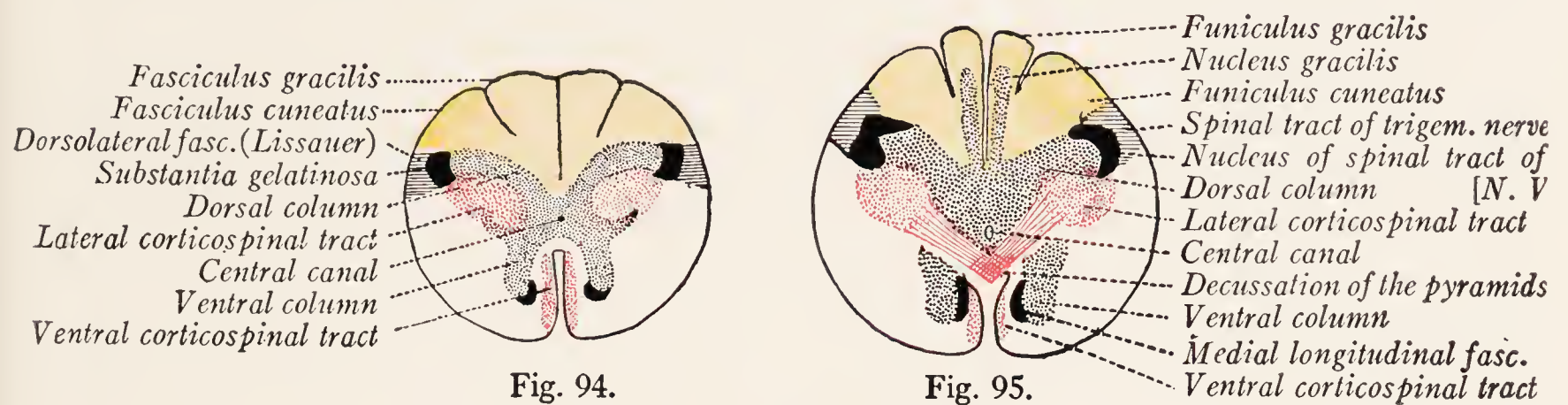

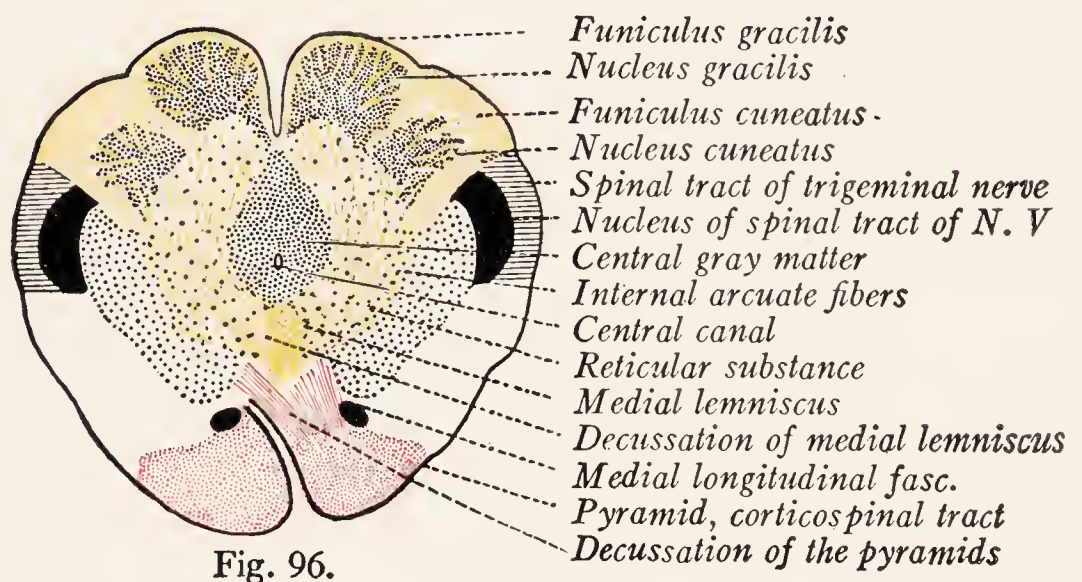

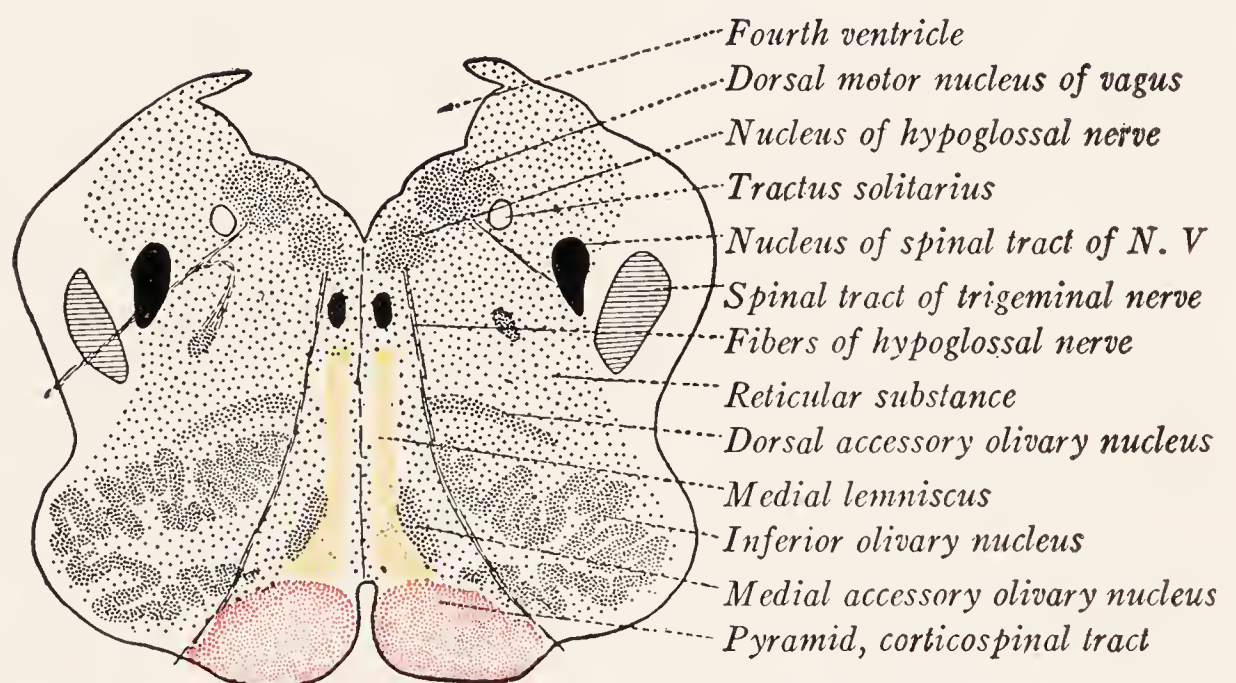

Figs. 94-97.—Diagrammatic cross-sections to show the relation of the structures in the medulla oblongata to those in the spinal cord: Fig. 94, First cervical segment of spinal cord; Fig. 95, medulla oblongata, level of decussation of pyramids; Fig. 96, medulla oblongata, level of decussation of medial lemniscus; Fig. 97, medulla oblongata, level of olive.

ventral aspects. This rotation of the posterior column causes the apex of that column with its *spinal tract* and *nucleus of the trigeminal nerve*, which are continuous with the fasciculus dorsolateralis and substantia gelatinosa of the

spinal cord (Fig. 94), to lie almost directly lateralward from the central canal (Fig. 96). The shape of the gray figure is still further altered by the development of special nuclear masses, many of which are very conspicuous. These include the *nucleus gracilis*, *nucleus cuneatus*, *inferior olivary nucleus*, and the *nuclei of the cranial nerves*. The greater part of the gray substance now becomes broken up by nerve-fibers crossing in every direction, but especially by the internal arcuate fibers. This mixture of gray and white matter is known as the *reticular substance*. The *central gray matter* is pushed dorsad first by the pyramids and later by the medial lemniscus until it finally spreads out to form a thin gray covering for the floor of the fourth ventricle.

The Pyramids and Their Decussation.—We have had occasion repeatedly to refer to the crossing of the lateral corticospinal tracts in this and preceding chapters, but there remain some details to be presented. The pyramids are large, somewhat rounded fascicles of longitudinal fibers, which lie on either side of the anterior median fissure of the medulla oblongata (Fig. 86). The constituent fibers take origin from the large pyramidal cells of the anterior central gyrus or motor cerebral cortex. The *decussation of the pyramids* or motor decussation occurs near the caudal extremity of the medulla oblongata (Fig. 93). Approximately the medial three-fourths of the corticospinal tract passes through the decussation into the lateral funiculus of the opposite side of the spinal cord, as the *lateral corticospinal tract* (fasciculus cerebrospinalis lateralis or lateral pyramidal tract); while the lateral one-fourth is continued without crossing into the ventral funiculus of the same side as the *ventral corticospinal tract* (fasciculus cerebrospinalis anterior or anterior pyramidal tract—Figs. 94, 95, 96, 98). The decussating fibers are grouped into relatively large bundles as they cross the median plane, the bundles from one side alternating with similar bundles from the other, and largely obliterating the anterior median fissure at this level (Figs. 86, 238). There is great individual variation as to the relative size of the ventral and lateral corticospinal tracts; and there may even be marked asymmetry due to a difference in the proportion of the decussating fibers on the two sides.

The **nucleus gracilis** and **nucleus cuneatus** (nucleus funiculi gracilis and nucleus funiculi cuneati) are large masses of gray matter located in the posterior funiculi of the caudal portion of the medulla oblongata (Figs. 324–329, grac and cun). They are surrounded by the fibers of these funiculi except on their ventral aspects, where they are continuous with the remainder of the gray substance (Fig. 99). The fibers of the gracile and cuneate fasciculi terminate in the corresponding nuclei; and their terminal arborizations are synaptically related to the neurons, whose cell bodies and dendrites are located there. Accordingly, in sections through successive levels we see the fibers decreasing in number as the nuclei grow larger (Figs. 98, 99). It is due to the presence of these nuclei that the funiculi become swollen to form the club-shaped prominences with which we are already familiar under the names *clava*

and *cuneate tubercle*. At the level of the pyramidal decussation the gracile nucleus has the form of a rather thin and ill-defined plate, while the cuneate nucleus is represented by a slight projection from the dorsal surface of the posterior gray column (Fig. 98). At the level of the decussation of the lemniscus both have enlarged and the gracile nucleus has become sharply outlined (Fig. 99). As the central canal opens out into the fourth ventricle the nuclei are displaced laterally and gradually come to an end as the restiform body becomes clearly defined (Fig. 101).

The lateral or accessory cuneate nucleus lies lateral to the rostral part of the main cuneate nucleus between this and the restiform body (Figs. 270, 272, 326–333, 1 cun). It is composed of large cells similar to those in the nucleus dorsalis of the spinal cord. This serves to differentiate it from the other nuclei of the posterior funiculi which contain much smaller cells. The fibers, which

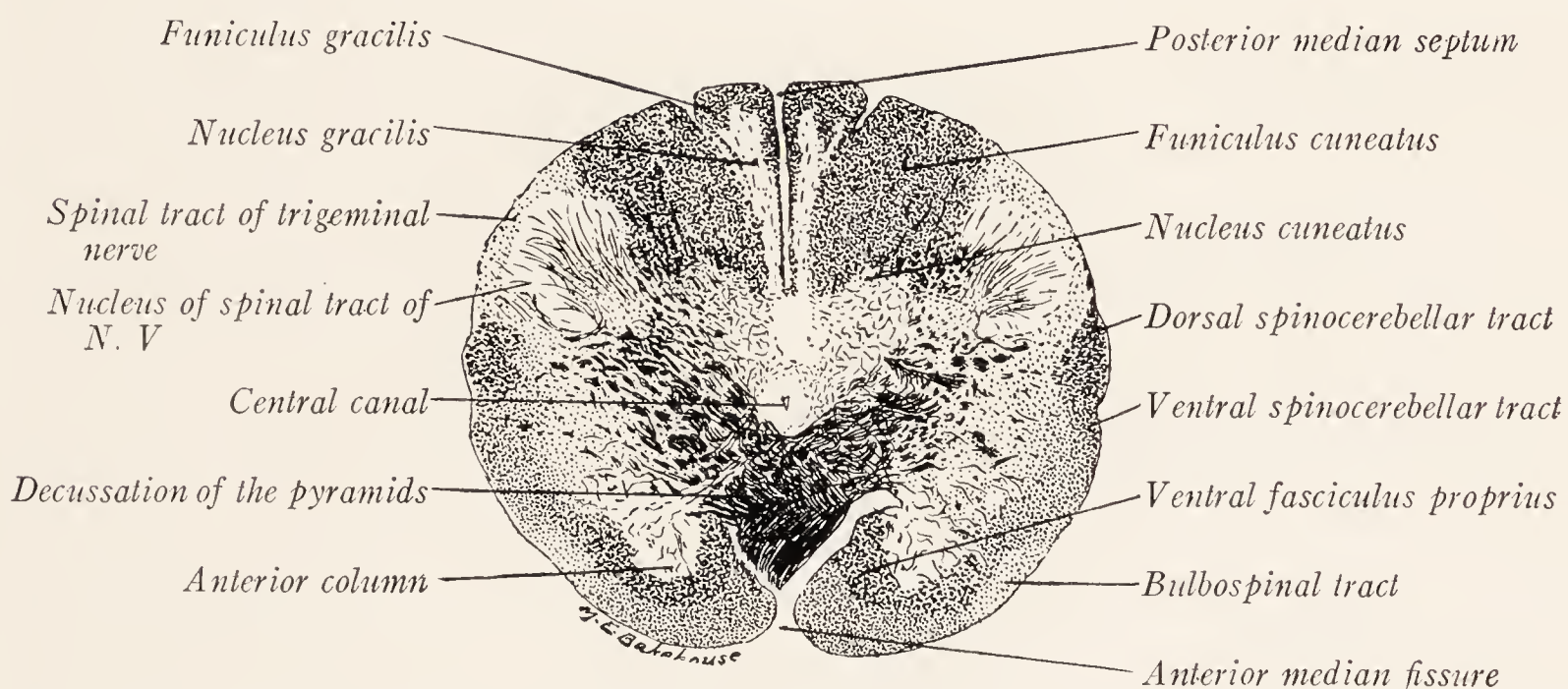

Fig. 98.—Section through the medulla oblongata of a child at the level of the decussation of the pyramids. Pal-Weigert method. ($\times 6$.)

arise in the lateral cuneate nucleus, run by way of the dorsal external arcuate fibers and the restiform body of the same side to the cerebellum (Brun, 1925; Ferraro and Barrera, 1935).

The Medial Lemniscus and its Decussation.—The great majority of fibers which arise from the cells in the nucleus gracilis and nucleus cuneatus sweep ventromedially in broad concentric curves around the central gray substance toward the median raphé (Fig. 99). As has been stated on a preceding page, these are known as *internal arcuate fibers*, and as they cross those from the opposite side in the raphé they form the *decussation of the lemniscus* (decussatio lemniscorum, sensory decussation). After crossing the median plane they turn rostrally in the medial lemniscus (fillet), and end in the thalamus (Fig. 235). These longitudinal fibers constitute a broad band which lies close to the median raphé, medial to the inferior olivary nucleus, and dorsal to the pyramids (Figs. 96, 97). By the accession of additional internal arcuate fibers this band increases in size and spreads out dorsally until at the level of the middle of the

olive it is separated from the gray matter of the ventricular floor only by the fibers of the fasciculus longitudinalis medialis and the tectospinal tract (Fig. 101). The decussation of the lemniscus begins at the upper border of the decussation of the pyramids, where the sensory fibers are grouped into coarse bundles arching around the central gray matter (Fig. 99), and extends as far rostrally as do the gracile and cuneate nuclei, that is, to about the middle of the olive. In sections through the lower half of the olive the internal arcuate fibers describe broad curves through the reticular formation and their decussation occupies a considerable ventrodorsal extent of the raphé (Fig. 270).

The **arcuate fibers** of the medulla oblongata may be separated into two groups: those which run through the reticular formation constitute the inter-

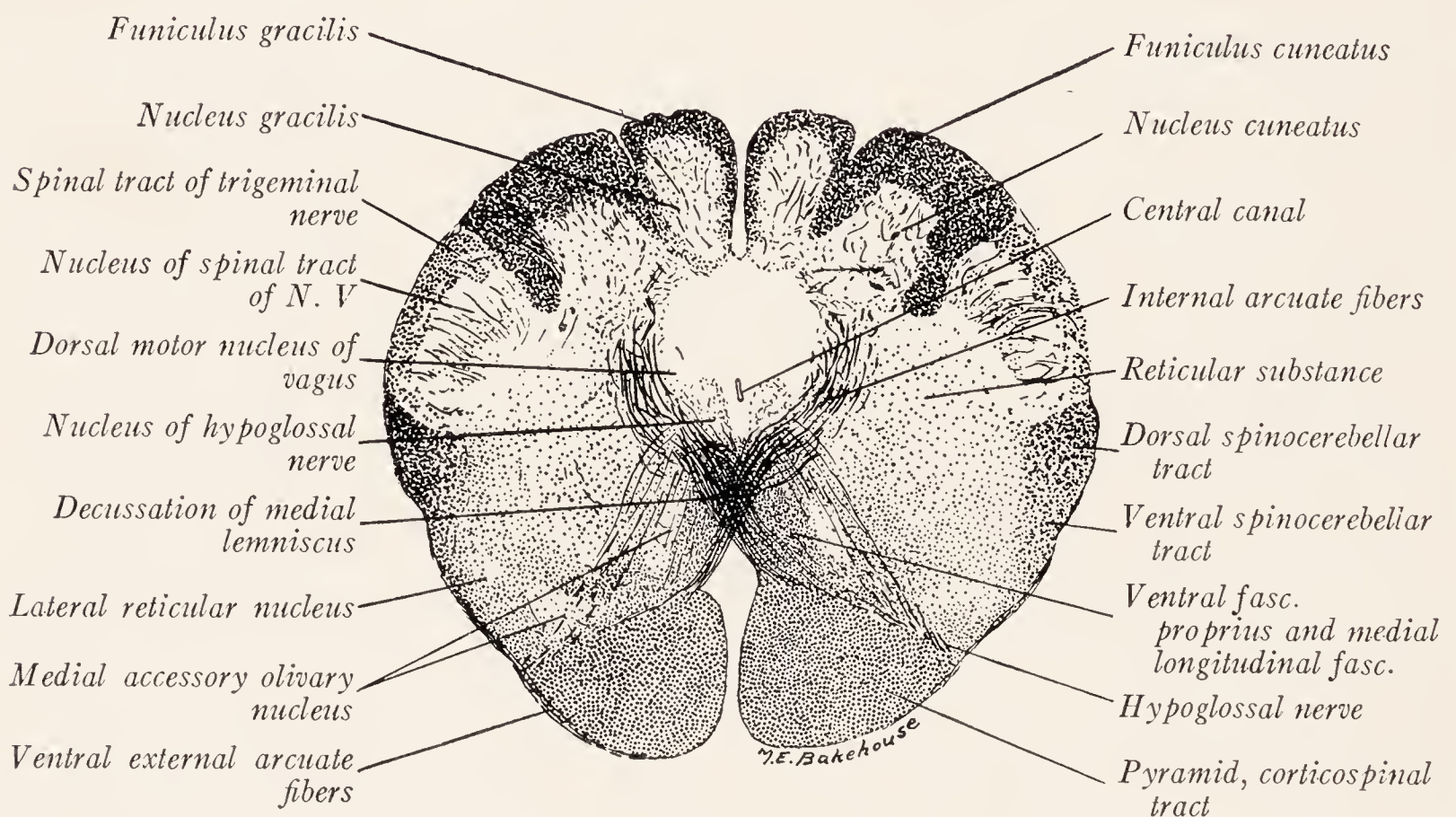

Fig. 99.—Section through the medulla oblongata of a child at the level of the decussation of the medial lemniscus. Pal-Weigert method. ($\times 6$.)

nal arcuate fibers; and those which run over the surface of the medulla, the external arcuate fibers. The *internal arcuate fibers* are of at least three kinds: (1) those described in the preceding paragraph, which arise in the gracile and cuneate nuclei and form the medial lemniscus; (2) sensory fibers of the second order, arising in the sensory nuclei of the cranial nerves; and (3) olivocerebellar fibers, which will be considered in another paragraph. *Dorsal external arcuate fibers* arise from the large cells of the lateral cuneate nucleus and run laterally to the restiform body and through it to the cerebellum. Some of the *ventral external arcuate fibers* take origin from cells in the reticular formation, cross the raphé, emerge from the anterior median fissure, traverse the arcuate nuclei (Figs. 101, 103), and circumvent the pyramid and inferior olivary nucleus to reach the restiform body (Fig. 104). These are joined by a considerable number from the lateral reticular and arcuate nuclei. The arcuate nuclei are small

irregular patches of gray matter situated on the ventromedial aspect of the pyramids.

It was formerly supposed that some of the internal arcuate fibers from the nuclei gracilis and cuneatus emerged from the anterior median fissure and became ventral external arcuate fibers of the opposite side but no such fibers are mentioned by Brun (1925) or by

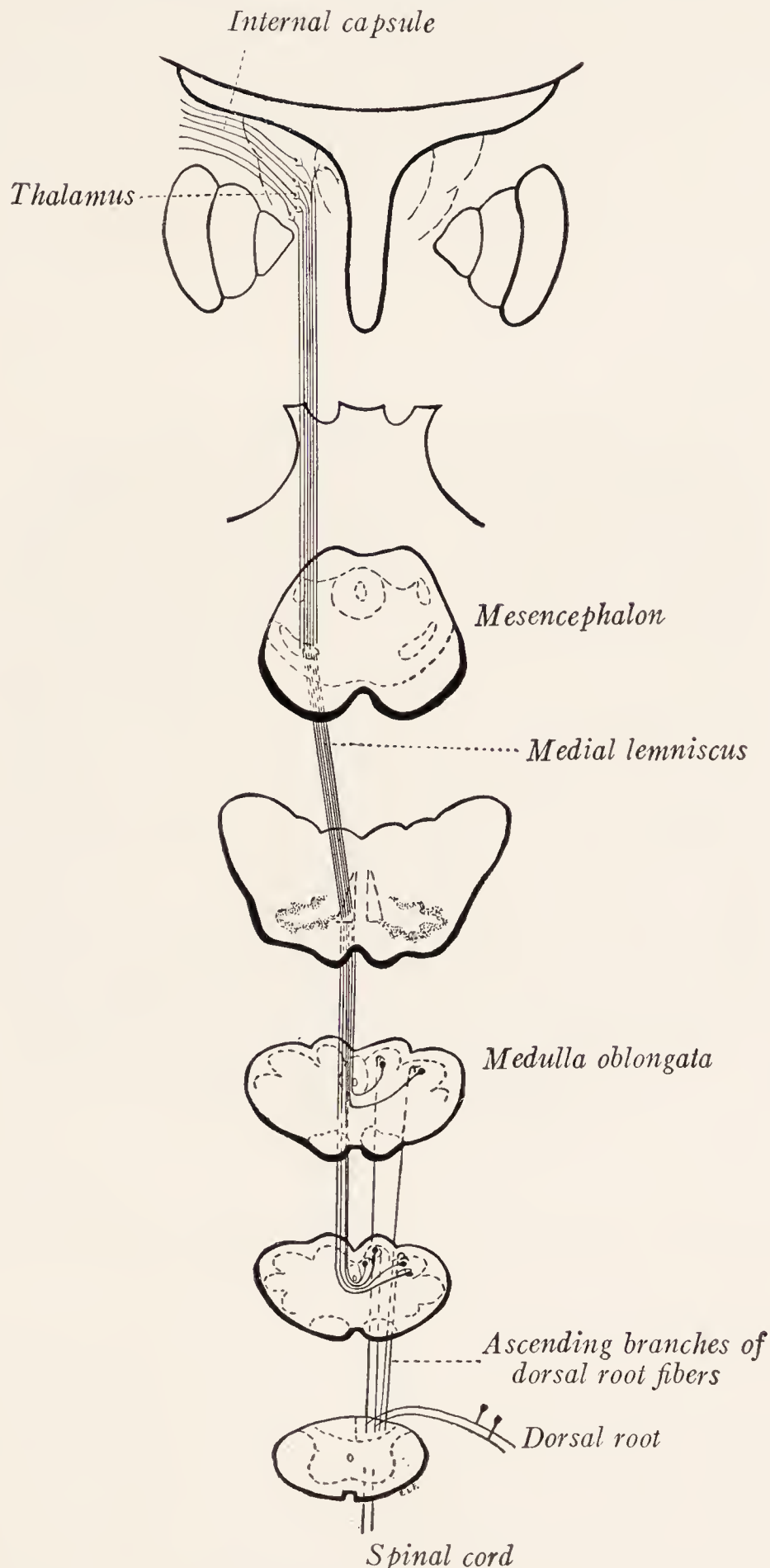

Fig. 100.—Diagram showing the origin, course, and termination of the medial lemniscus.

Ferraro and Barrera (1935, 1936). The latter authors state that, "The axons of the cells of the nucleus gracilis and nucleus cuneatus are sent into the medial lemniscus; whereas the axons of the cells of the external cuneate nucleus are sent to the cerebellum via the inferior cerebellar peduncle of the same side."

Olivary Nuclei.—The oval prominence in the lateral area of the medulla, known as the olive, is produced by the presence just beneath the surface of a large gray mass, the inferior olivary nucleus, with which there are associated two accessory olivary nuclei. The *inferior olivary nucleus* is very conspicuous in the sections of this part of the medulla (Fig. 101). It appears as a broad, irregularly folded band of gray matter, curved in such a way as to enclose a white core, which extends into the nucleus from the medial side through an opening, known as the hilus. Considered as a whole this nucleus resembles a crumpled leather purse, with an opening, the hilus, directed medially (Figs. 327–336, inf ol). Sections at either end of the nucleus do not include this

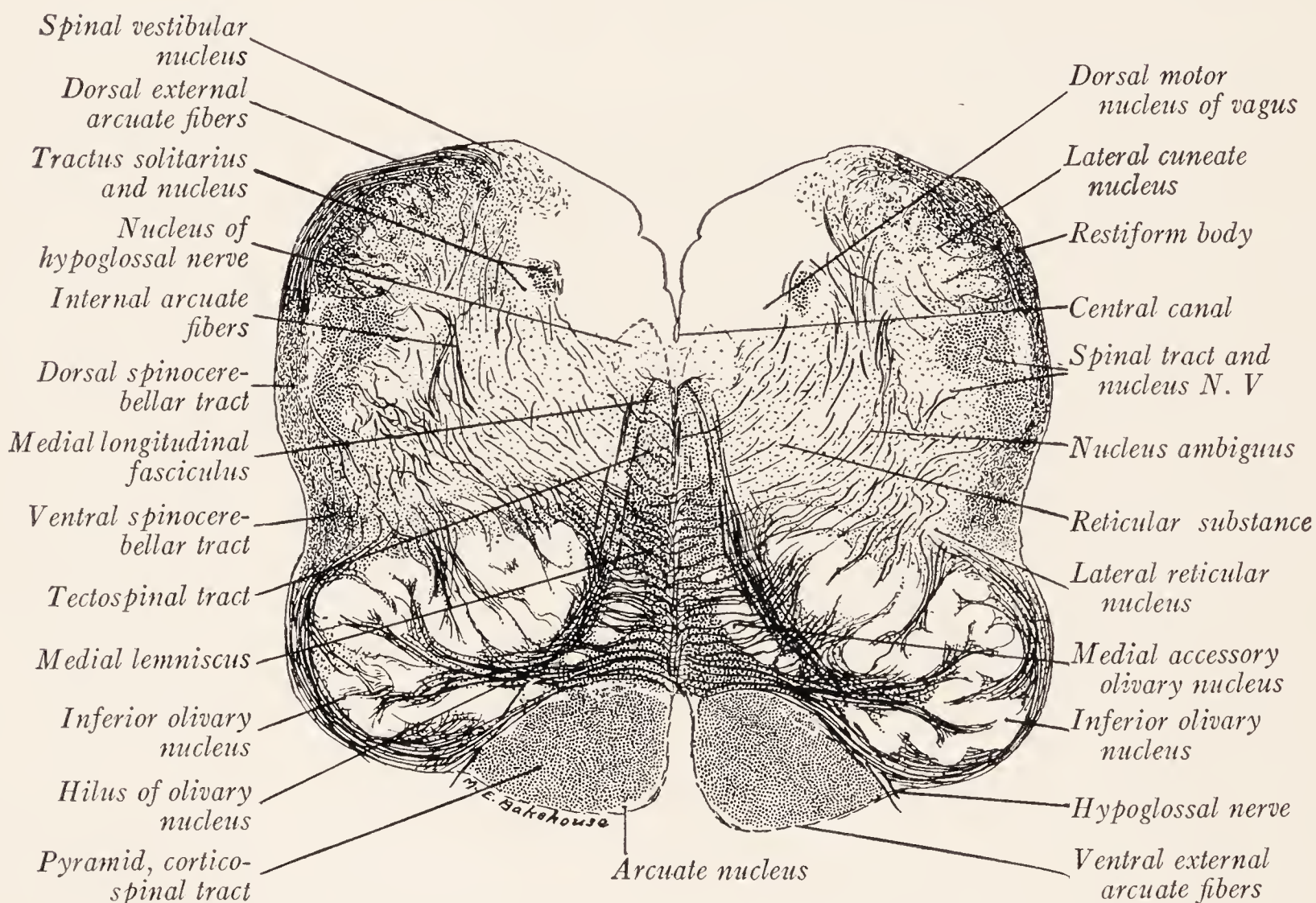

Fig. 101.—Section through the medulla oblongata of a child at the level of the olive. Pal-Weigert method. ($\times 6$.)

opening, and at these points the central core of white matter is completely surrounded by the gray lamina. The fibers which stream in and out of the hilus constitute the olivary peduncle. The two accessory olives are plates of gray substance, which in transverse section appear as rods. The *medial accessory olivary nucleus* is placed between the hilus of the inferior olive and the medial lemniscus, while the *dorsal accessory olivary nucleus* is located close to the dorsal aspect of the chief nuclear mass (Figs. 327–333, m ac ol and d ac ol).

Structure and Connections.—The gray lamina of the inferior olivary nucleus consists of neuroglia and many rounded nerve-cells beset with numerous short, frequently branching dendrites, the axons of which run through the white core

of the nucleus and out at the hilus as *olivocerebellar fibers* (Fig. 102). About these cells there ramify the end branches of several varieties of afferent fibers, the origin of which is not well understood. Some come from a tract, designated as the thalamo-olivary fasciculus; but it is not certain that they have their origin in the thalamus; quite possibly they come from some other gray mass in that neighborhood. Another group of fibers, consisting chiefly of collaterals, comes from the ventral funiculus of the spinal cord and may be regarded as ascending sensory fibers (Cajal, 1909). These belong to the so-called spino-olivary fasciculus.

Olivocerebellar Fibers.—The axons from the cells of the inferior olivary nucleus stream out of the hilus, cross the median plane, and either pass through

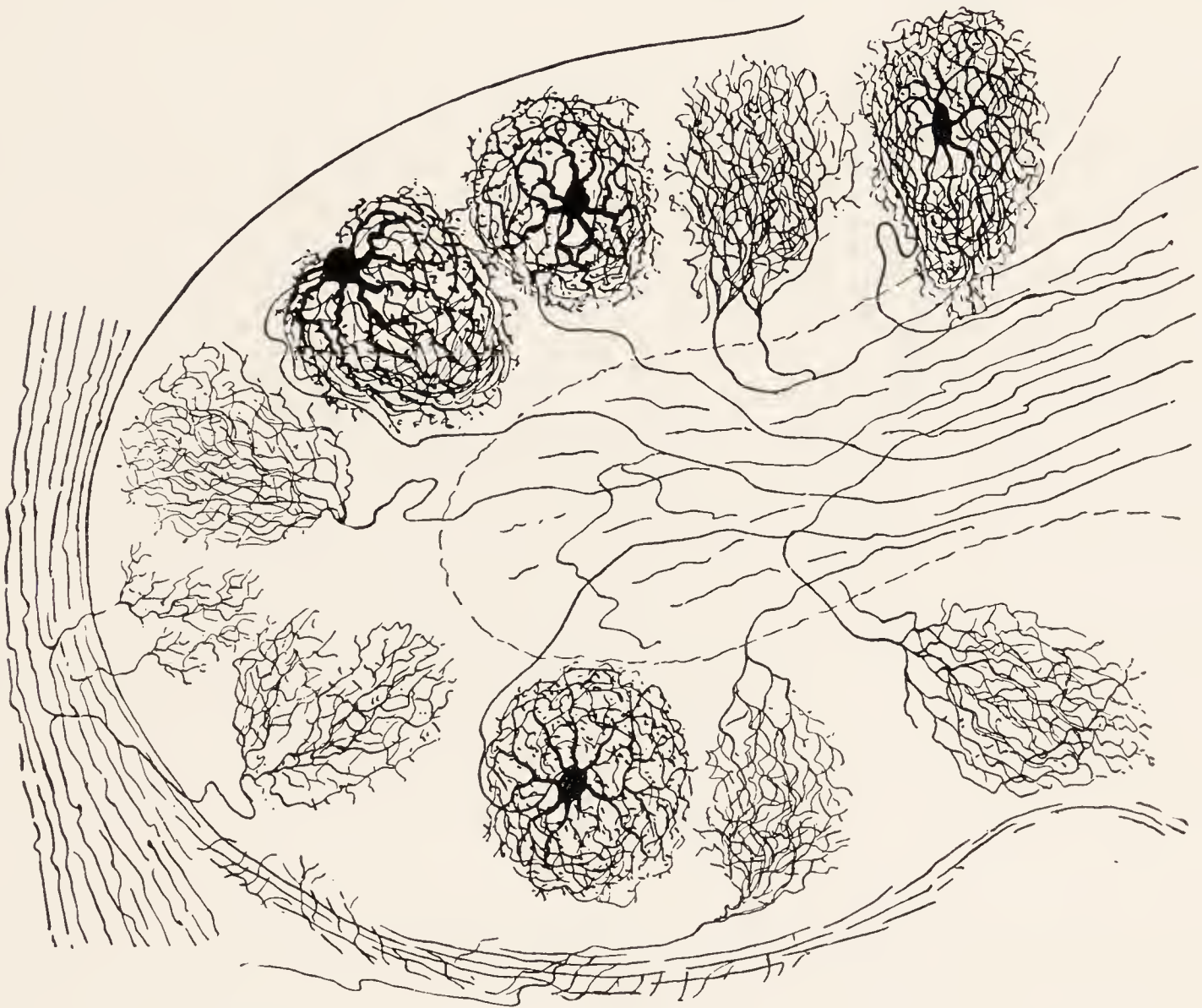

Fig. 102.—Diagram to illustrate the structure of the inferior olivary nucleus. (Cajal, Edinger.)

or around the opposite nucleus. Here they are joined by some uncrossed fibers from the olivary nucleus of the same side (Brun, 1925). Thence they curve dorsally toward the restiform body, passing through the spinal tract of the trigeminal nerve which becomes split up into several bundles (Fig. 103). They form an important group of internal arcuate fibers, which run through the restiform body to the cerebellum and constitute the olivocerebellar tract (Fig. 104).

The **restiform body** or inferior cerebellar peduncle is a large and prominent strand of fibers which gradually accumulate along the lateral border of the

caudal part of the fourth ventricle. It forms the floor of the lateral recess of that cavity and then turns dorsally into the cerebellum (Figs. 88, 89, 103, 276, 280, 282). It is composed for the most part of two large and important fascicles: (1) the *olivocerebellar fibers*, both direct and crossed, but chiefly from the inferior olivary nucleus of the opposite side; and (2) the *dorsal spinocerebellar tract*, from the nucleus dorsalis of the spinal cord (Fig. 104). In addition, there are fibers in smaller number from other sources: (3) the *dorsal external arcuate fibers* from the cuneate nuclei of the same side; and *fibers* (4) *from the arcuate nucleus*, (5) from the *lateral reticular nucleus*, and possibly also from other cells scattered through the reticular formation (Van Gehuchten, 1904).

The **dorsal spinocerebellar tract** can readily be traced in serial sections of the medulla because the large, heavily myelinated fibers of which it is composed

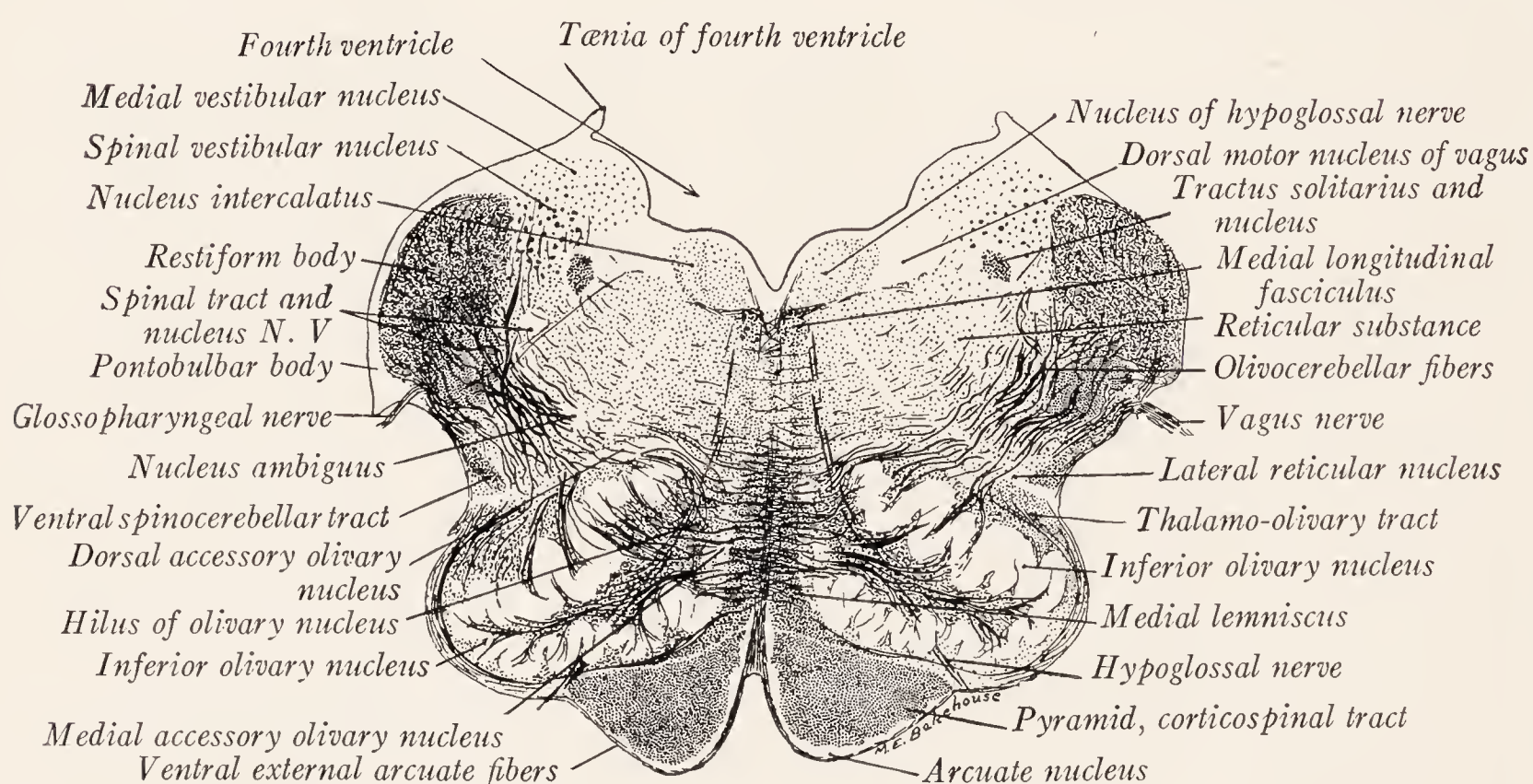

Fig. 103.—Section through the medulla oblongata of a child at the level of the restiform body. Pal-Weigert method. ($\times 4$.)

cause it to be deeply stained by the Weigert technic. It can be followed from the spinal cord along the periphery of the medulla oblongata near the posterior lateral sulcus. At first it lies ventral to the spinal tract of the trigeminal nerve (Figs. 98, 99). But at the level of the lower part of the olive it inclines dorsally, passing over the surface of the spinal tract of this nerve to reach the restiform body (Fig. 101). Between this tract and the olive we find the *ventral spinocerebellar tract* also in a superficial position.

The **spinal tract of the trigeminal nerve** is formed by the descending branches of the sensory fibers of that nerve. They give off collateral and terminal branches to a column of gray matter, resembling the substantia gelatinosa Rolandi, with which it is directly continuous, and designated as the *nucleus of the spinal tract of the trigeminal nerve* (Figs. 92, 98, 99, 101, 103, 324–333, sp V). The tract lies along the lateral side of the nucleus and is superficial except in so far

as it is covered by the external arcuate fibers, the dorsal spinocerebellar tract, and the restiform body. It forms an elongated elevation, the tuberculum cinereum on the surface of the medulla oblongata (Fig. 88).

The *formatio reticularis* fills the interspaces among the larger fiber tracts and nuclei. It is composed of small islands of gray matter, separated by fine bundles of nerve-fibers which run in every direction, but which are for the most part either longitudinal or transverse. It is subdivided into two parts. The *formatio reticularis alba* is located dorsal to the pyramid and medial to the root filaments of the hypoglossal nerve and is composed in large part of longi-

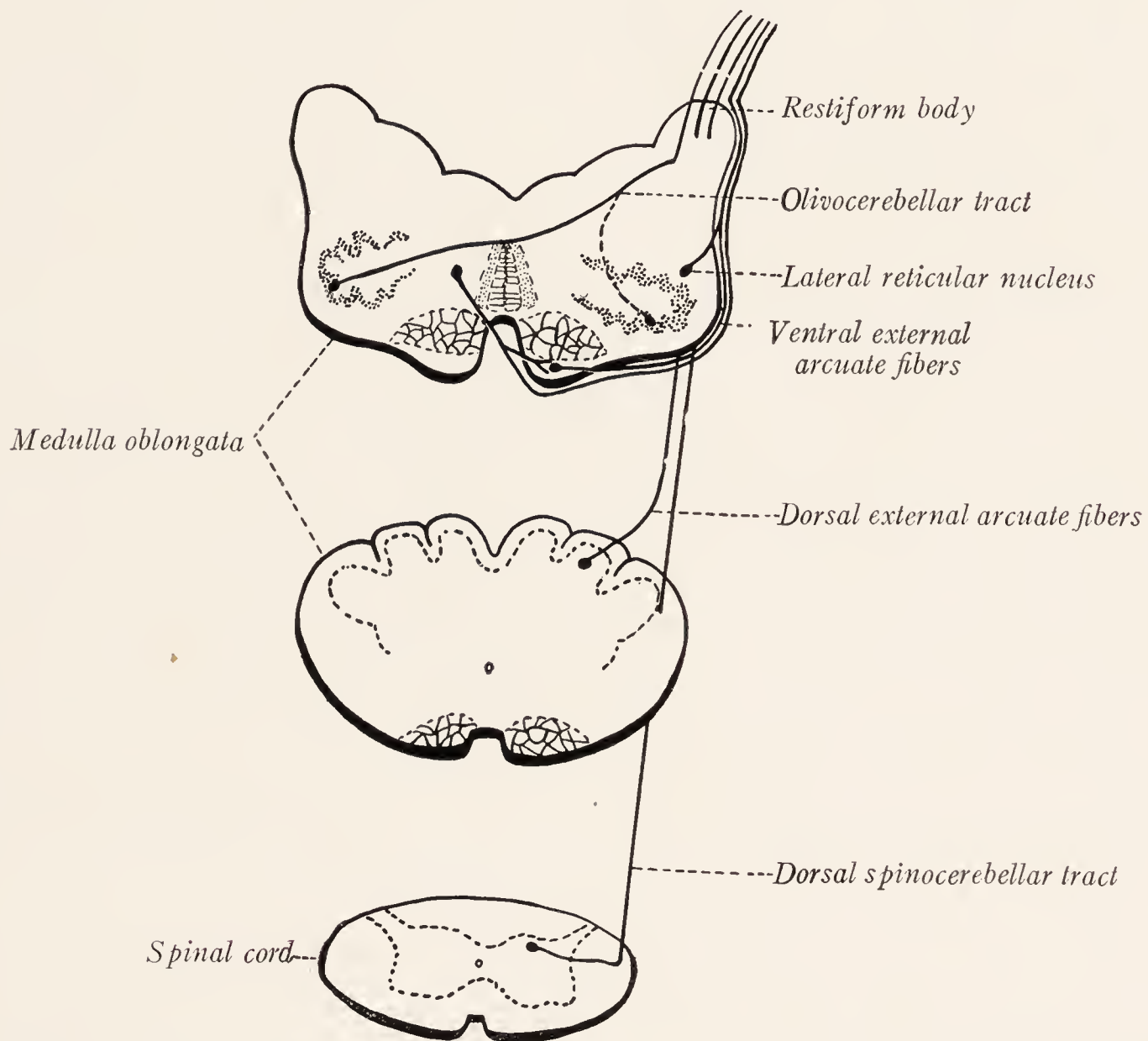

Fig. 104.—Diagram showing the fiber tracts which enter the restiform body from the medulla oblongata.

tudinal nerve-fibers belonging to the *medial lemniscus*, *tectospinal tract*, and the *medial longitudinal fasciculus* (Fig. 105). The latter is closely associated with the vestibular nerve and can best be described with the central connections of that nerve. The *formatio reticularis grisea* is found dorsal to the olive and lateral to the hypoglossal nerve. In it the nerve-cells predominate and the horizontally coursing internal arcuate fibers form a conspicuous feature. Its longitudinal fibers, though less prominent, are of great importance. The *descending fibers* include those of the *rubrospinal tract*, which can be followed into the lateral funiculus of the spinal cord, and the *thalamo-olivary fasciculus*, which ends in

the olive. Among the *ascending fibers* are those of the *ventral* and *dorsal spinocerebellar*, the *spinothalamic*, and *spinotectal tracts*.

The *nerve-cells of the reticular formation* are scattered through the mesh of interlacing fibers. In certain localities they are more closely grouped and form fairly well-defined nuclei. Among these we may select two for special attention. The *lateral reticular nucleus* (Figs. 326–330, l ret) or nucleus of the lateral funiculus is a long column of cells found along the deep surface of the ventral spinocerebellar tract, from which it is said by André-Thomas to receive afferent fibers. At any rate, it receives fibers from the lateral funiculus of the spinal cord (Cajal, 1909) and sends its axons to the cerebellum by way of the restiform body (Van Gehuchten, 1904; Yagita, 1906). It seems, therefore, to be a way station on a sensory path from the spinal cord to the cerebellum. Isolated large cells of the motor type are found in the reticular formation (Figs. 332–333, 336–342, mo fr). In the rostral part of the medulla there is an accumula-

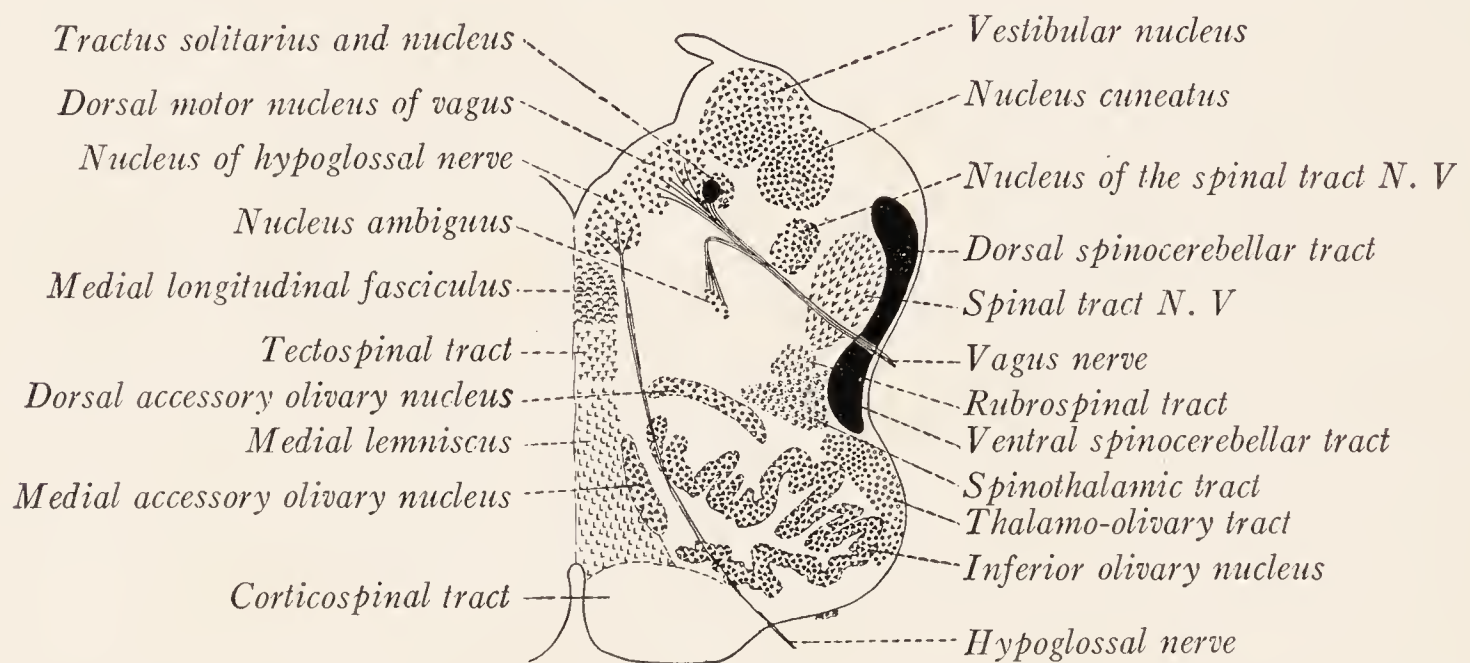

Fig. 105.—Diagram showing the location of the nuclei and fiber tracts of the medulla oblongata at the level of the olive.

tion of very large cells situated dorsal to the olive, the *magnocellular nucleus of the reticular formation* (Figs. 332–336, mag fr). Some of these large cells give rise to fibers that descend into the spinal cord (reticulospinal tract, Papez, 1926).

The **nuclei of the cranial nerves** can best be considered in a separate chapter. At this point it will only be necessary to enumerate and locate the nuclei of those nerves which take origin from the medulla oblongata.

The **nucleus of the hypoglossal nerve** contains the cells of origin of the motor fibers which compose that nerve. It forms a long column of nerve-cells on either side of the median plane in the ventral part of the gray matter surrounding the central canal and in the floor of the fourth ventricle (Figs. 99, 101, 103, 127, 327–333, h). In the latter region it lies immediately beneath that part of the floor which was described in the preceding chapter under the name of the trigonum hypoglossi (Fig. 89). In reality, it corresponds only to the medial part of this eminence, for on its lateral side there is found another group

of cells known as the nucleus *intercalatus* the connections and functions of which have not been satisfactorily determined (Fig. 103). From their cells of origin the fibers of the hypoglossal nerve stream forward through the reticular formation to emerge at the lateral border of the pyramid.

The **nucleus ambiguus** is a long column of nerve-cells which give origin to the motor fibers that run through the *glossopharyngeal*, *vagus*, and *accessory nerves* to supply the striated musculature of the pharynx and larynx. It is located in the reticular formation of both the open and the closed portions of the medulla, ventromedial to the nucleus of the spinal tract of the trigeminal nerve (Figs. 101, 103, 324–335, amb).

The **dorsal motor nucleus of the vagus** lies along the lateral side of the nucleus of the hypoglossal. It occupies the ala cinerea of the rhomboid fossa and extends into the closed part of the medulla oblongata along the lateral side of the central canal (Figs. 89, 99, 101, 103, 127, 325–335, d mo vg). From the cells of this nucleus arise the efferent fibers of the vagus nerve which innervate smooth muscle and glandular tissue.

The *afferent fibers of the vagus and glossopharyngeal nerves* bend caudally and run within the tractus solitarius. This tract can be traced throughout almost the entire length of the medulla. It decreases in size as the descending fibers terminate in the gray matter which surrounds it (Figs. 92, 101, 103, 127, 270, 274).

The **nucleus of the tractus solitarius** is the nucleus of reception of the afferent fibers of the facial, glossopharyngeal and vagus nerves, *i. e.*, it contains the cells about which these afferent fibers terminate. It surrounds the tractus solitarius; and that part of it, which lies dorsal to this tract, is sometimes called the dorsal sensory nucleus of the glossopharyngeal and vagus nerves. The caudal end of the nucleus joins that of the opposite side forming the commissural nucleus (Figs. 327, 328, com), which is associated with the most caudal fibers of the tractus solitarius that cross the midline at this level.

CHAPTER X

INTERNAL STRUCTURE OF THE PONS

THE pons consists of two portions which differ greatly in structure and significance. The *dorsal* or *tegmental part* resembles the medulla oblongata, of which it is the direct continuation. The *ventral* or *basilar portion* contains the longitudinal fibers which go to form the pyramids; but except for these it is composed of structures which are peculiar to this level. It is a recent phyletic development and forms a prominent feature of the brain only in those mammals which have relatively large cerebral and cerebellar hemispheres, as might be expected from the fact that it forms part of a conduction path uniting these structures.

THE BASILAR PART OF THE PONS

The basilar portion of the pons is the larger of the two divisions. It is made up of fascicles of longitudinal and transverse fibers and of irregular masses of gray substance, which occupy the spaces left among the bundles of nerve-fibers and which are known as the nuclei pontis.

The **longitudinal fasciculi** of the pons consist of two kinds of fibers: (1) those of the *corticospinal tract*, which are continued through the pons into the pyramids of the medulla oblongata; and (2) those which end in the nuclei of the pons and are known as *corticopontile* or *corticopontine fibers* (Fig. 106). As they pass through the pons the corticospinal fibers give off collaterals which also end in these nuclei. The longitudinal fibers enter the pons at its rostral border from the basis pedunculi. At first they form on either side a single compact bundle; but this soon becomes broken up into many smaller fascicles, which are separated from each other by the transverse fibers and nuclei of the pons (Fig. 108). At the caudal border these bundles again become assembled into a compact strand, which is continued as the pyramid of the medulla oblongata (Fig. 107). It is evident, however, that the volume of the bundles is much greater at the rostral than at the caudal border. This is to be explained by the fact that the corticopontile fibers have left these bundles during their passage through the pons and have come to an end by arborization within the nuclei pontis.

The **transverse fibers** are designated as *fibræ pontis* and are divisible into a superficial and a deep group (*fibræ pontis superficiales* and *fibræ pontis profundæ*). Those of the superficial group lie ventral to the longitudinal fasciculi; while the deep transverse bundles interlace with the longitudinal ones or lie dorsal to them. The majority of the *fibræ pontis* cross the median plane. These are joined by some uncrossed fibers and gathered together on either side of the

pons to form a compact and massive strand, known as the *brachium pontis* or middle cerebellar peduncle, which curves dorsally to enter the white center of the cerebellum (Figs. 88, 108).

Along the rostral border of the pons and brachium pontis one or two fiber bundles are sometimes found which run an isolated course to the cerebellum. These are known as the *fila lateralia pontis* or *tænia pontis* (Fig. 88). According to Horsley (1906) the constituent fibers arise from a ganglion situated caudal to the interpeduncular ganglion, decussate at once, and end in the cerebellum in the neighborhood of the dentate nucleus. Perhaps they represent slightly displaced *fibræ pontis*. Some of the transverse fibers on reaching the median plane bend at right angles and run as *fibræ rectæ* toward the *pars dorsalis pontis* (Fig. 284).

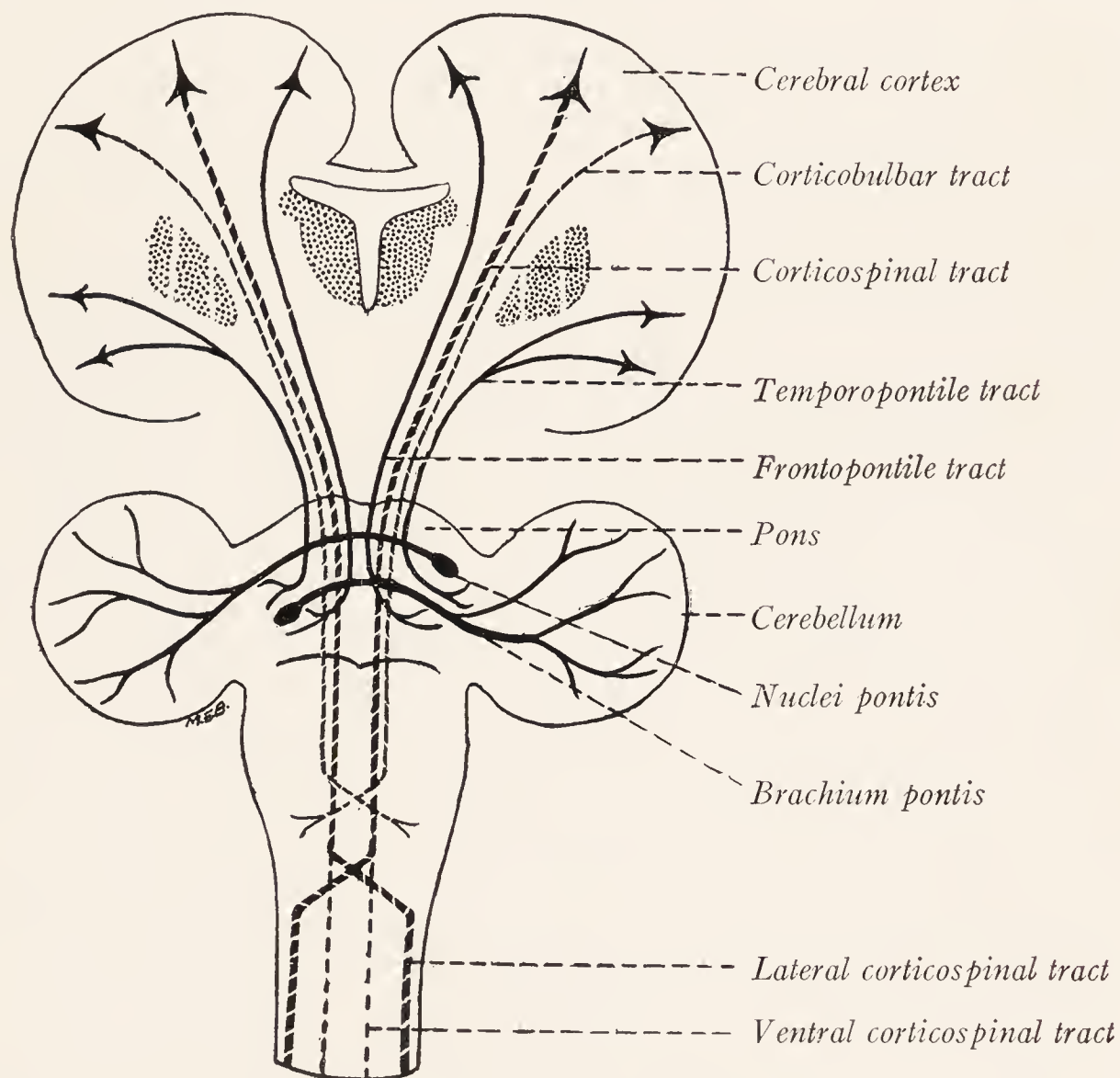

Fig. 106.—Diagram of the cortico-ponto-cerebellar pathway and the corticospinal and corticobulbar tracts.

According to Edinger (1911) these belong in part at least to the *tractus cerebellotegmentalis pontis*, which arises in the nuclei of the cerebellum and runs through the brachium pontis to end in the reticular formation of the opposite side. Cajal (1909) is doubtful about the existence of such efferent fibers from the cerebellum in the brachium pontis.

The **nuclei pontis**, which are continuous with the arcuate nuclei of the medulla oblongata, contain medium sized rounded or polygonal cells, the axons of which are continuous with the *fibræ pontis* (Figs. 337–346, p). There are also some small nerve-cells of Golgi's Type II, the short axons of which end in adjacent gray matter. Within these nuclei terminate the fibers of the corticopontile tracts and some collaterals from the corticospinal fibers. Collaterals from the

medial lemniscus are also found arborizing in those nuclei of the pons which lie immediately ventral to that bundle.

The pons serves to establish an important and for the most part crossed connection between the cerebral hemispheres and the cerebellum, a *cortico-ponto-cerebellar path*. The corticopontile fibers take origin from pyramidal cells in the frontal and temporal lobes and end in the nuclei pontis. Arising from the cells in these nuclei, most of the transverse fibers cross the median plane and reach the opposite cerebellar hemisphere through the brachium pontis (Fig. 106).

THE DORSAL OR TEGMENTAL PART OF THE PONS

The dorsal or tegmental part of the pons (*pars dorsalis pontis*) resembles in structure the medulla oblongata (Fig. 108). On its dorsal surface there is a thick layer of gray matter which lines the rhomboid fossa. Between this layer and the basilar portion of the pons is the *reticular formation* divided by the median raphé into two symmetric halves. This has essentially the same structure here as in the medulla oblongata, and contains the continuation of many longitudinal tracts with which we are already familiar. The *restiform body* at first occupies a position similar to that which it has in the medulla, along the lateral border of the rhomboid fossa; but it soon bends dorsally into the cerebellum.

The Cochlear Nuclei.—At the point of transition between the medulla and pons the restiform body is partly encircled on its lateral aspect by a mass of gray matter formed by the *terminal nuclei of the cochlear division of the acoustic nerve* (Figs. 107, 276, 278, 334–336, dc and vc). There may be distinguished a *dorsal* and a *ventral cochlear nucleus* at the dorsal and ventral borders of the restiform body. Within these nuclei the fibers of the cochlear nerve end; while those of the vestibular nerve plunge into the substance of the pons ventromedially to the restiform body to reach the floor of the fourth ventricle (Fig. 134). Fibers from the dorsal cochlear nucleus run medially beneath the floor of the fourth ventricle and, sinking into the tegmentum, join the fibers from the ventral cochlear nucleus in the trapezoid body.

The **trapezoid body** (*corpus trapezoideum*), which in most mammals appears on the surface of the medulla near the border of the pons (Fig. 83), is covered in man by the enlarged *pars basalis pontis*. In sections through the more caudal portions of the pons the trapezoid body forms a conspicuous bundle of transverse fibers in the ventral portion of the reticular formation (Fig. 108). The fibers are associated with the terminal nuclei of the cochlear nerve, especially the ventral one, and with the superior olivary nucleus, around the ventral border of which they swing in such a way as to form a bay for its reception. Farther medialward they pass through the medial lemniscus at right angles to its constituent fibers and decussate in the median raphé. The trapezoid body describes a curve with convexity directed rostrally as well as ventrally, and as a result its lateral portions are seen best in sections through the lower border of the pons, while the rest of it is in evidence in sections at a higher level. Arising

from the ventral nucleus of the cochlear nerve (Fig. 107) these fibers pass, with or without interruption in the superior olivary nucleus, across the median plane (Fig. 108); and, on reaching the lateral border of the opposite superior olivary nucleus, they turn rostrally to form a longitudinal band of fibers known as the lateral lemniscus (Fig. 110). This is a part of the central auditory pathway the connections of which are represented diagrammatically in Fig. 134.

The **superior olivary nucleus** is a small mass of gray matter located in the ventrolateral portion of the reticular formation of the pons in close relation to the trapezoid body and not far from the rostral pole of the inferior olivary nucleus (Figs. 108, 110, 339, sup ol). It consists of two or three separate but closely

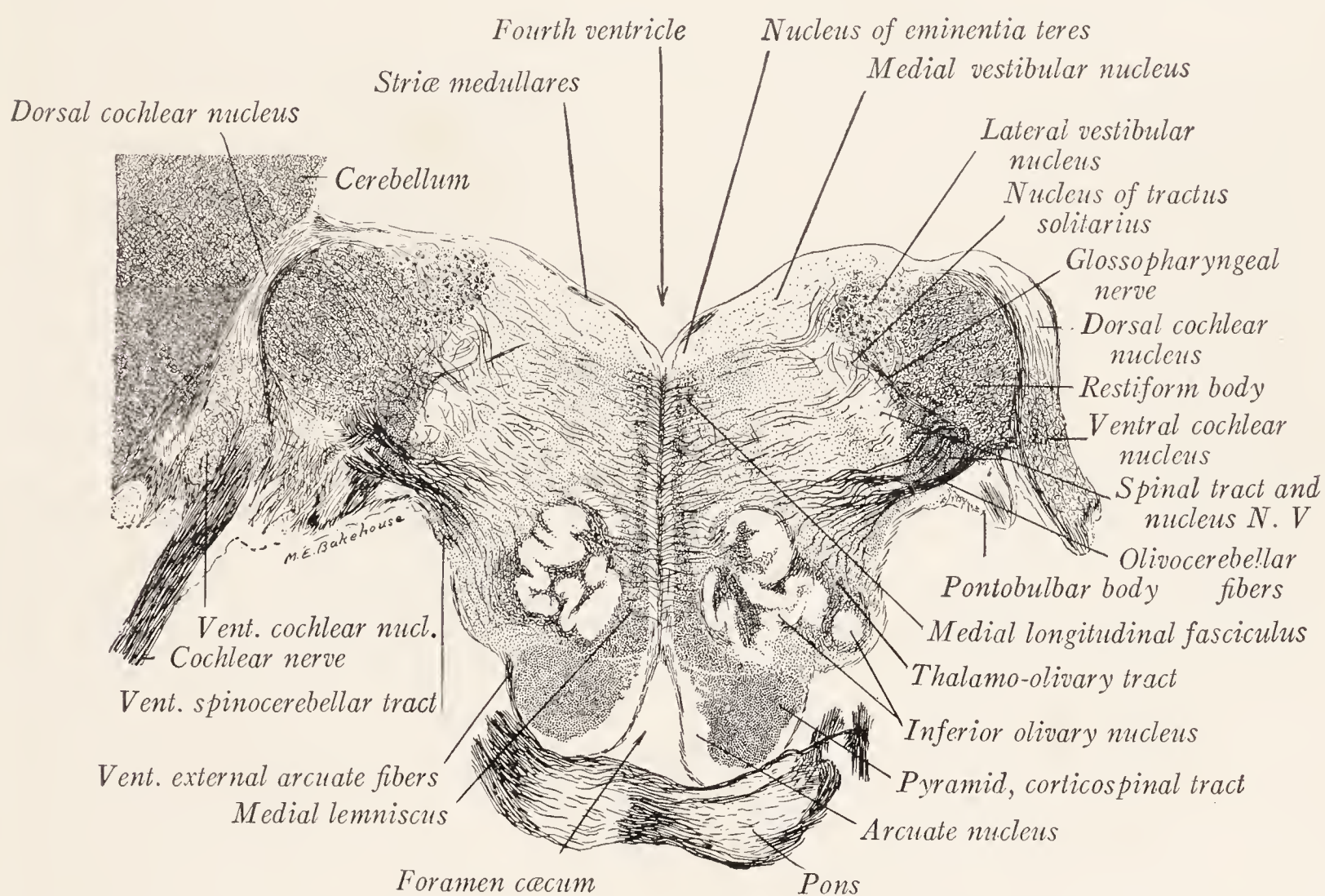

Fig. 107.—Section through caudal border of the pons and the cochlear nuclei of a child. Pal-Weigert method. ($\times 4$.)

associated nuclear masses, within which there ramify collaterals from the fibers of the trapezoid body. From the dorsal aspect of this nucleus a bundle of fibers, known as the peduncle of the superior olive, makes its way toward the nucleus of the abducens nerve, and it may be that some of these fibers enter the medial longitudinal bundle (Fig. 124).

The **nuclei of the vestibular nerve** lie in the floor of the fourth ventricle, where they occupy a field with which we are already familiar, namely, the *area acustica* (Fig. 89). The vestibular fibers on approaching the rhomboid fossa divide into ascending and descending branches, and terminate in four nuclear masses: (1) the *medial* (dorsal or principal) *vestibular nucleus* (Figs. 103, 107), (2) the *lateral vestibular nucleus* of Deiters (Fig. 107), (3) the *superior vestibular*

nucleus of Bechterew (Fig. 108), (4) the *spinal* or descending *vestibular nucleus* (Fig. 103). These are represented diagrammatically in Fig. 136.

The **medial longitudinal fasciculus** is an important bundle which extends from near the floor of the third ventricle to the spinal cord, and is especially concerned with the reflex control of the movements of the head and eyes. A large proportion of its fibers are derived from the vestibular nuclei. From this origin the fibers pass through the reticular formation to the medial longitudinal fasciculus of the same or the opposite side (Fig. 109). Some of the fibers bifurcate, but a majority of them turn either up or down to become ascending or de-

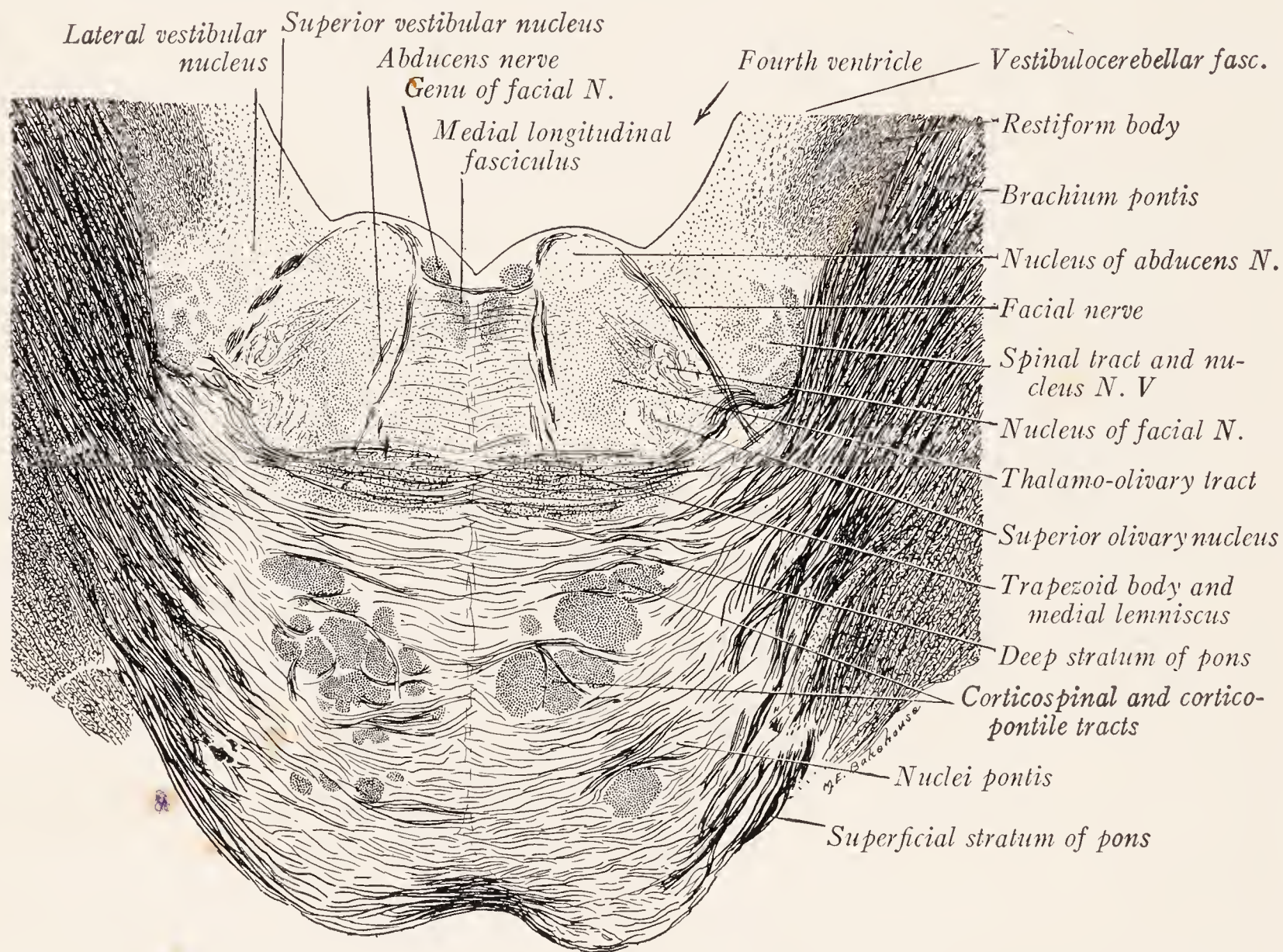

Fig. 108.—Section through the pons of a child at the level of the facial colliculus. Pal-Weigert method. ($\times 4$.)

scending fibers within the fasciculus (Fig. 136). The former terminate in the nuclei of the oculomotor, trochlear, and abducens nerve, the latter in the nucleus of the spinal accessory nerve and in the column anterior of the cervical portion of the spinal cord. In this way there is established a path for the reflex control of the movement of the head, neck, and eyes in response to stimulation of the nerve endings in the semicircular canals of the ears. Another important group of fibers within this fasciculus takes origin from a collection of cells situated in the zone of transition between the hypothalamus and mesencephalon medial to the rostral end of the red nucleus, which Cajal (1911) has called the *interstitial nucleus* (Fig. 350). The nucleus of Darkschewitsch, often called the

nucleus of the posterior commissure, is said to contribute fibers to the medial longitudinal fasciculus. Still other fibers serve to connect the nuclei of the third, fourth and sixth cranial nerves with each other, with the motor nuclei of the seventh and eleventh cranial nerves and with the motor cells of the cervical spinal cord. Details concerning the origin of the vestibular fibers in the medial longitudinal fasciculus are given on page 184 and in Fig. 136.

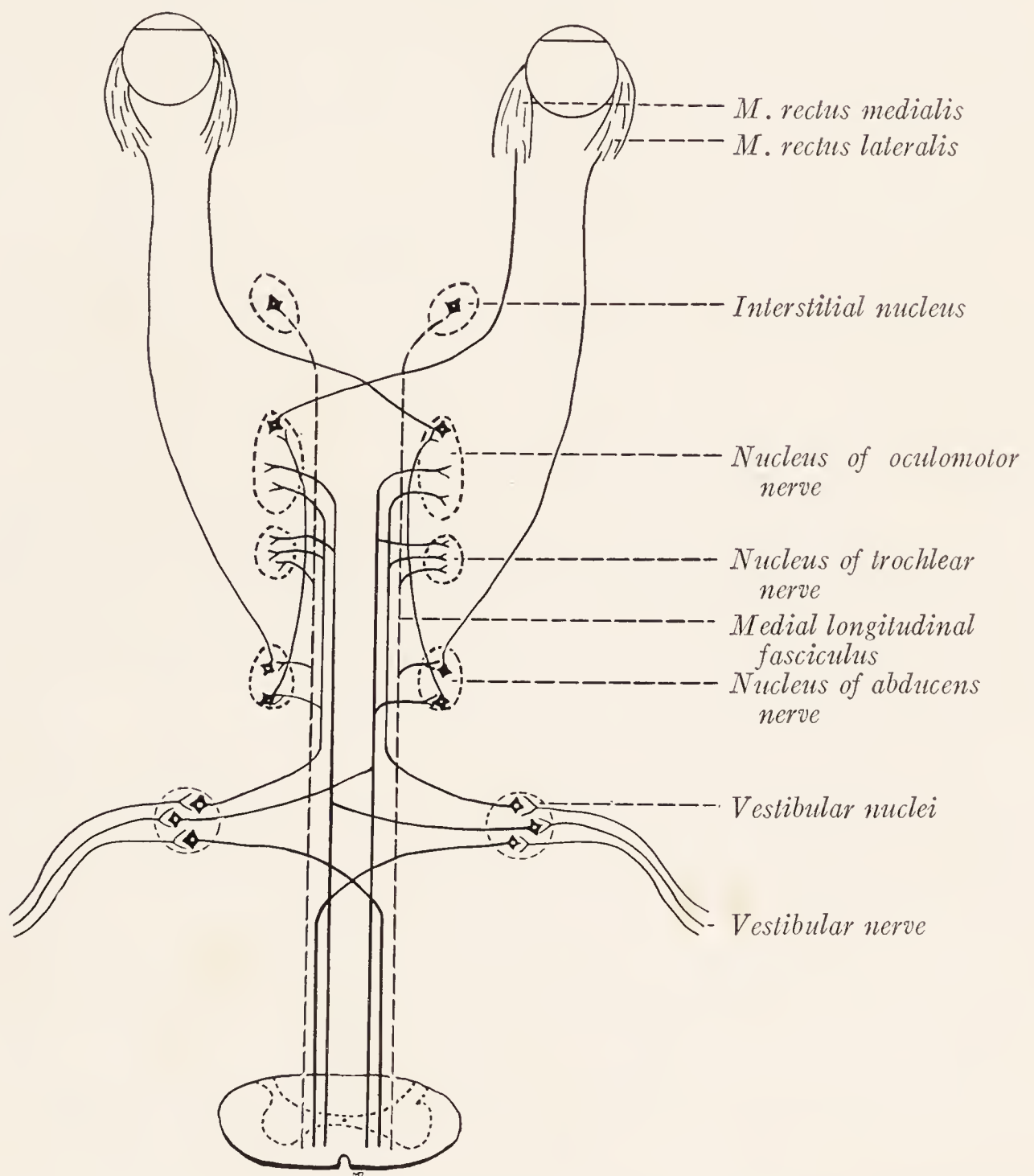

Fig. 109.—Diagram showing the connections of the medial longitudinal fasciculus. (Modified from Villiger.)

The *medial longitudinal fasciculus* contains fibers which are continued upward from the *ventral funiculus* of the spinal cord. These fibers are displaced dorso-laterally by the decussation of the pyramids (Fig. 98) and then still farther dorsally by the decussation of the lemniscus (Fig. 99) until they come to lie in the most dorsal part of the substantia reticularis alba (Fig. 101), which position they occupy throughout the remainder of their course. The fasciculus is found ventral to the nucleus of the hypoglossal nerve (Fig. 103) and in close apposition to the nuclei of the three motor nerves of the eye (Figs. 108, 114, 116).

The **medial lemniscus** can also be traced within the reticular formation from

the medulla into and through the pons. But this broad band of longitudinal fibers, which was spread out along the median raphé in the medulla, shifts ventrally in the pons, assuming first a somewhat triangular outline and a ventromedian position (Fig. 107); then by shifting farther lateralward it takes again the form of a flat band (Figs. 108, 110). But now it is compressed ventrodorsally and occupies the ventral part of the reticular formation, its fibers crossing those of the trapezoid body at right angles. It must not be forgotten that the medial lemniscus is composed of longitudinal fibers, and it is by the gradual shifting of these that the bundle as a whole changes shape and position. As it is displaced ventrally it separates from the medial longitudinal bundle, which retains its dorsal position.

The **motor nucleus of the facial nerve** occupies a position in the reticular formation dorsal to the superior olive (Figs. 108, 336–339, fac). It is an oval mass of gray matter, which extends from the lower border of the pons to the level of the facial colliculus, and contains the cells of origin of the fibers which innervate the platysma and muscles of the face. These fibers emerge from the dorsal surface of the nucleus and run dorsomedially toward the floor of the fourth ventricle. Somewhat widely separated at first, they become united on the medial side of the abducens nerve into a compact strand, which as the *genu of the facial nerve* partly encircles this nucleus, and which then runs ventrolaterally between the spinal tract of the trigeminal nerve and its own nucleus toward its exit from the brain (Figs. 108, 124).

The **nucleus of the abducens nerve** along with the genu of the facial produces a rounded elevation in the rhomboid fossa, known as the *facial colliculus* (Figs. 89, 108, 339, abd). It is a spheric mass of gray matter containing the cells of origin of the fibers which innervate the lateral rectus. These emerge from the dorsal and medial surfaces of the nucleus and run ventrally more or less parallel to the median raphé toward their exit at the lower border of the pons.

The Nuclei of the Trigeminal Nerve.—In transverse section through approximately the middle of the pons we encounter the fibers of the trigeminal nerve and two associated masses of gray matter, the *motor* and *main sensory nuclei* of that nerve (Fig. 110). These are located close together in the dorsolateral part of the reticular formation near the groove between the middle and superior cerebellar peduncles. Of the two, the *sensory nucleus* is the more superficial. It is, in reality, not a new structure, but rather the enlarged rostral extremity of the column of gray matter which we have followed upward from the substantia gelatinosa Rolandi of the spinal cord and have designated as the *nucleus of the spinal tract* of the trigeminal nerve (Figs. 98, 101). On its medial side is found the *motor nucleus*, a large oval mass of gray matter from the cells of which arise the motor fibers for the muscles of mastication. Some of the fibers of the trigeminal nerve, passing between these two nuclei, are continued as the *mesencephalic root of the trigeminal nerve* (Figs. 110, 111). Reaching the gray matter

in the lateral wall of the rostral part of the fourth ventricle, this bundle of fibers turns rostrally along the medial side of the brachium conjunctivum (Fig. 112). It extends into the mesencephalon in the lateral part of the gray matter which surrounds the cerebral aqueduct (Fig. 114). The fibers of this root take origin from large unipolar cells scattered along its course and constituting the *mesencephalic nucleus* of the trigeminal nerve.

It will be apparent from this description that there are four nuclear masses associated with the trigeminal nerve, namely, the nucleus of the spinal tract,

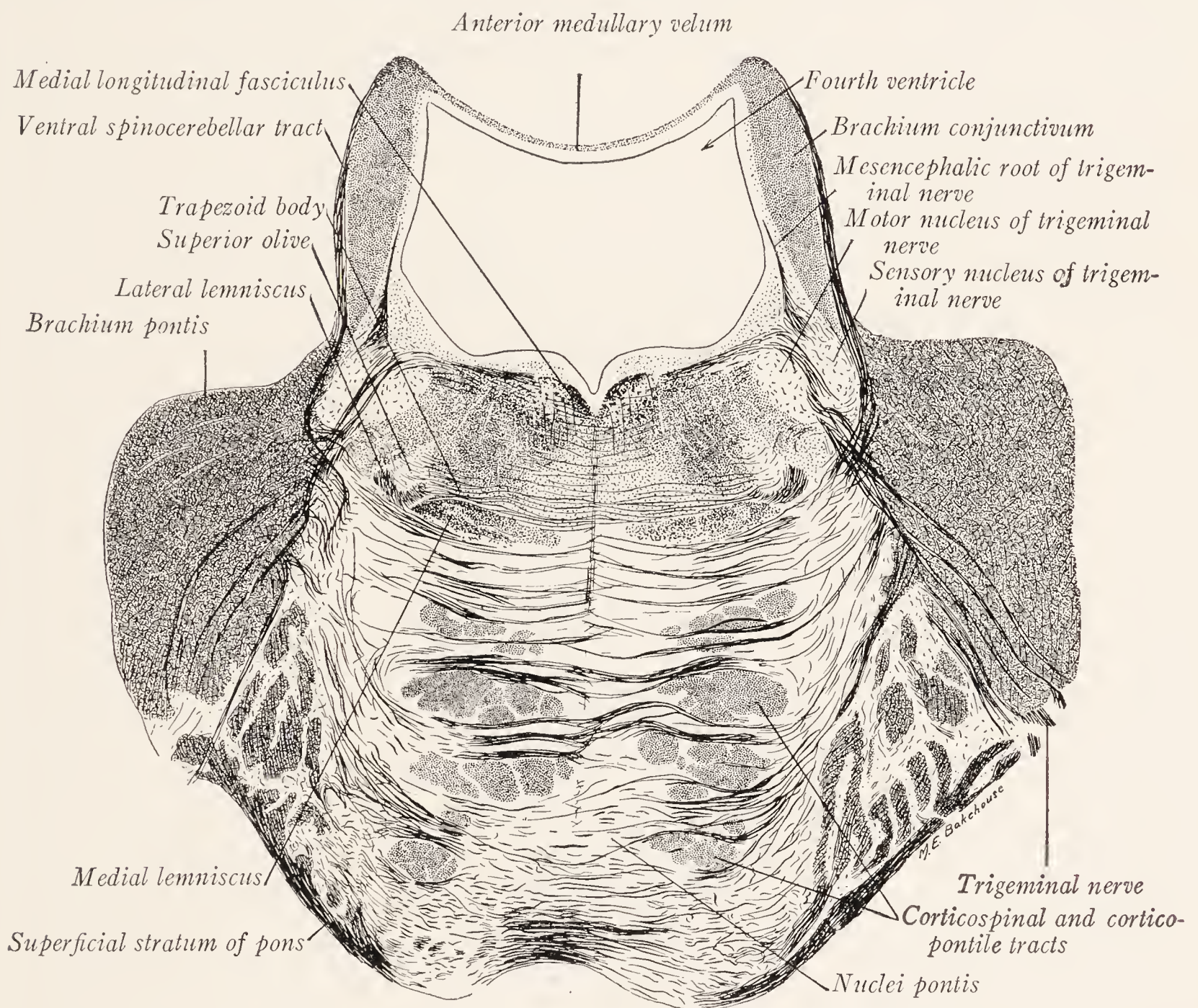

Fig. 110.—Section through the pons of a child at the level of the motor nucleus of the trigeminal nerve. Pal-Weigert method. ($\times 4$.)

the main sensory, the motor, and mesencephalic nuclei. The relations which each of these groups of cells bears to the fibers of the trigeminal nerve are illustrated in Fig. 111. Note that those fibers which arise from cells in the semilunar ganglion divide into short ascending and long descending branches. The former end in the main sensory nucleus; while the latter run in the spinal tract of the trigeminal nerve and end in the nucleus which accompanies it.

The **brachium conjunctivum** or superior cerebellar peduncle (Fig. 89) is seen in sections through the rostral half of the pons, where it enters into the lateral

boundary of the fourth ventricle. It is a large strand of fibers which runs from the dentate nucleus of the cerebellum to the red nucleus of the mesencephalon

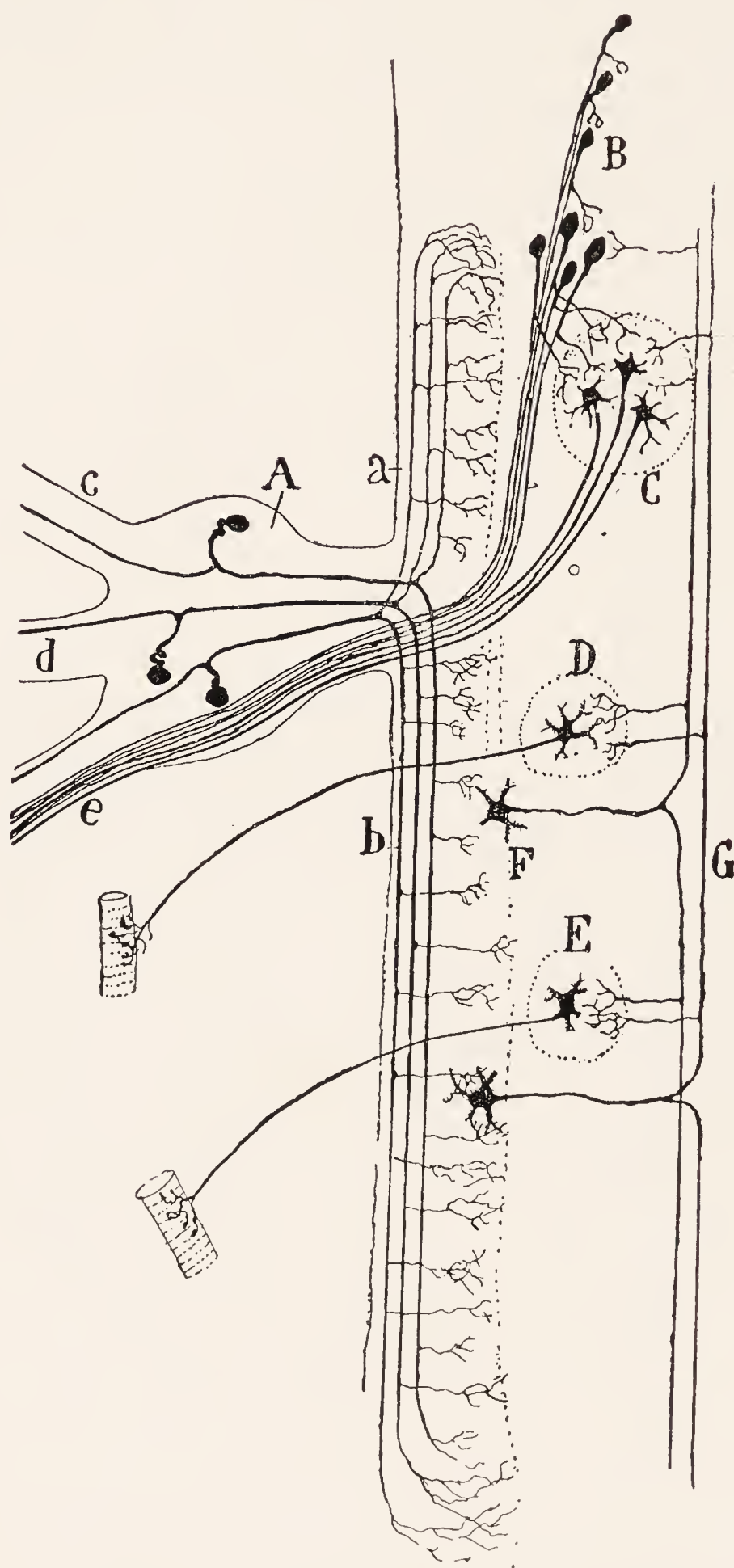

Fig. 111.—Diagram of the nuclei and central connections of the trigeminal nerve: *A*, Semilunar ganglion; *B*, mesencephalic nucleus, N. V.; *C*, motor nucleus, N. V.; *D*, motor nucleus, N. VII; *E*, motor nucleus, N. XII; *F*, nucleus of the spinal tract of N. V; *G*, sensory fibers of the second order of the trigeminal path; *a*, ascending and *b*, descending branches of the sensory fibers, N. V; *c*, ophthalmic nerve; *d*, maxillary nerve; *e*, mandibular nerve. (Cajal.)

(Fig. 115). As it emerges from the white center of the cerebellum this brachium is superficially placed, with its ventral border resting on the tegmental portion

of the pons (Fig. 110). To its dorsal border is attached a thin plate of white matter, the *anterior medullary velum*, which roofs in the rostral part of the fourth ventricle. As the brachium ascends toward the mesencephalon it sinks deeper and deeper into the dorsal part of the pons (Fig. 288) until it is entirely submerged (Fig. 112). Near the rostral border of the pons it assumes a crescentic outline and lies in the lateral part of the reticular formation. From its ventral border fibers stream across the median plane, decussating with similar fibers from the opposite side. This is the most caudal portion of the *decussation of the brachium conjunctivum*, which increases in volume as it is followed rostrally, reaching its maximum in the mesencephalon at the level of the inferior colliculi (Fig. 114). In this decussation the fibers of the brachium undergo a complete crossing.

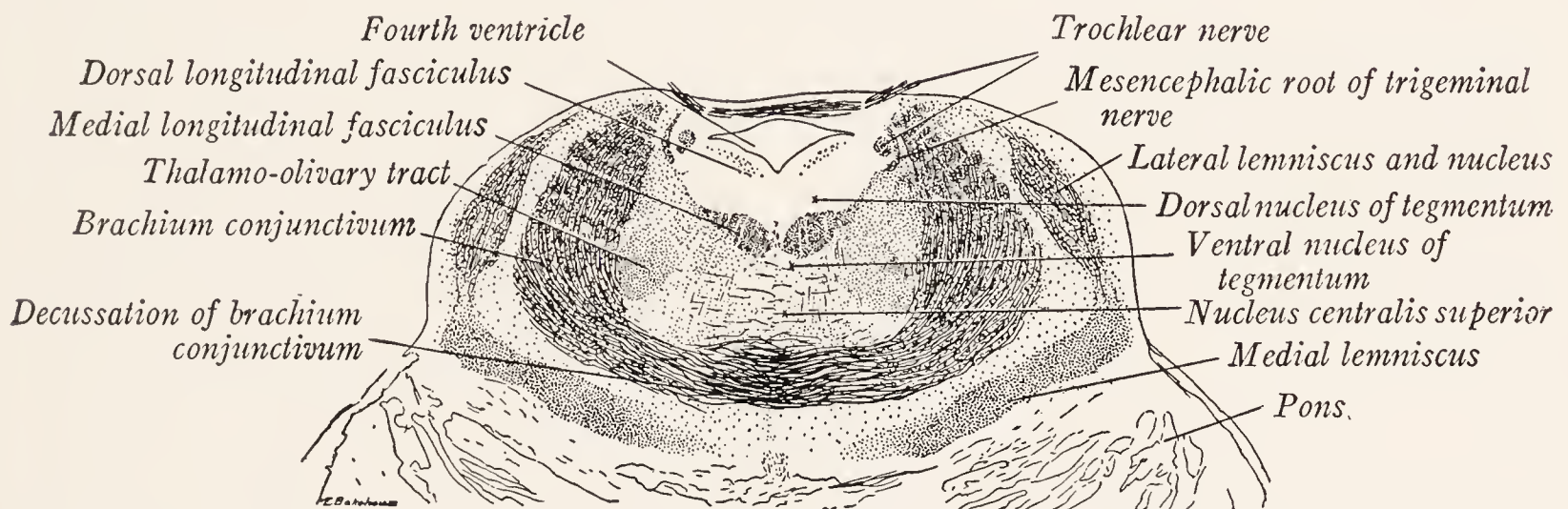

Fig. 112.—Dorsal half of a section through the rostral part of the human pons. Pal-Weigert method.

The **ventral spinocerebellar tract**, which has made its way through the reticular formation of the pons, turns dorsolaterally near the rostral end of the pons, winds around the brachium conjunctivum, and enters the anterior medullary velum, in which it descends to the vermis of the cerebellum (Figs. 110, 149).

The **lateral lemniscus** is an important tract of fibers which we have already traced from the cochlear nuclei. It first takes definite shape about the middle of the pons, where it is situated lateral to the medial lemniscus (Fig. 110). As it ascends it becomes displaced dorsolaterally until it occupies a position on the lateral aspect of the brachium conjunctivum (Fig. 112). In this position there is developed in connection with it a collection of nerve-cells, the *nucleus of the lateral lemniscus*, to which its fibers give off collaterals.

CHAPTER XI

THE INTERNAL STRUCTURE OF THE MESENCEPHALON

A DIAGRAM of a transverse section through the rostral part of the mesencephalon will make clear the relation of the various parts of the midbrain to each other (Fig. 113). The *cerebral aqueduct* is surrounded by a thick lamina of gray matter, the central gray stratum (*stratum griseum centrale*). Dorsal to this lies the *lamina quadrigemina*, a plate of mingled gray and white matter

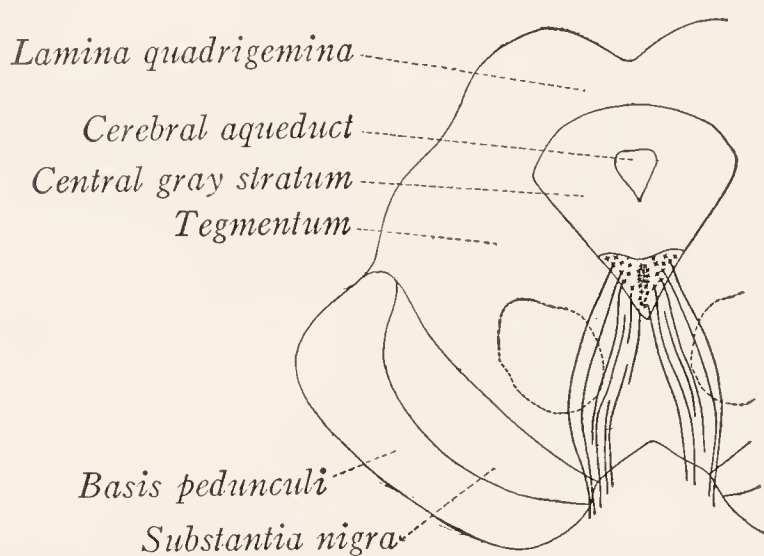

Fig. 113.—Diagrammatic cross-section through the human mesencephalon.

which bears four rounded elevations, the corpora quadrigemina. The ventral part of the midbrain is formed by the *cerebral peduncles*, each of which is separated into two parts by a lamina of pigmented gray substance, known as the *substantia nigra*. Dorsal to this the peduncle consists of reticular formation continuous with that of the pons and known as the *tegmentum*. Ventral to the substantia nigra is a thick plate of longitudinal

fibers, called the *basis pedunculi*, composed of fibers which are continuous with the longitudinal fasciculi of the pons.

The Tegmentum.—The dorsal portion of the pons is directly continuous with the tegmentum of the mesencephalon. Both are composed of reticular formation, consisting of interlacing longitudinal and transverse fibers grouped in fine bundles and separated by minute masses of gray substance, in which are embedded important nuclei and fiber tracts. In the caudal part of the midbrain and the rostral part of the pons are five cellular masses the locations of which are indicated in Figs. 112, 342–345. They are the *dorsal nucleus of the raphé* (Fig. 345, dr), the *superior central nucleus* (Fig. 343, sup cen), the *ventral tegmental nucleus*, the *dorsal tegmental nucleus* (Fig. 346, d tg) and the *reticulotegmental nucleus* (Fig. 343, ret tg). Both the ventral and dorsal tegmental nuclei receive fibers from the mammillary body (*tractus mamillotegmentalis*), and within the dorsal one there also terminate fibers from the interpeduncular ganglion (Fig. 211). The tegmentum contains many *longitudinal fiber tracts* which are continued into it from the dorsal part of the pons. The most conspicuous of these is the *brachium conjunctivum*.

The Decussation of the Brachia Conjunctiva.—In the sections of the pons we saw that, as the brachia conjunctiva ascend toward the mesencephalon, they

sink deeper and deeper into the pars dorsalis pontis (Fig. 112). When they reach the level of the inferior colliculi of the corpora quadrigemina they are deeply placed in the tegmentum; and here they cross the median plane in the *decussation of the brachia conjunctiva* (Fig. 114). After crossing, each brachium turns rostrally and forms a rounded bundle of ascending fibers, which almost at once comes into relation with the *red nucleus* (Fig. 116). Many of the fibers enter this nucleus directly, while others are prolonged over its surface to form a capsule that is best developed on its medial surface. While the majority of these fibers ultimately end in the red nucleus, some reach and end within the ventral part of the thalamus (Fig. 115). By way of summary we may repeat

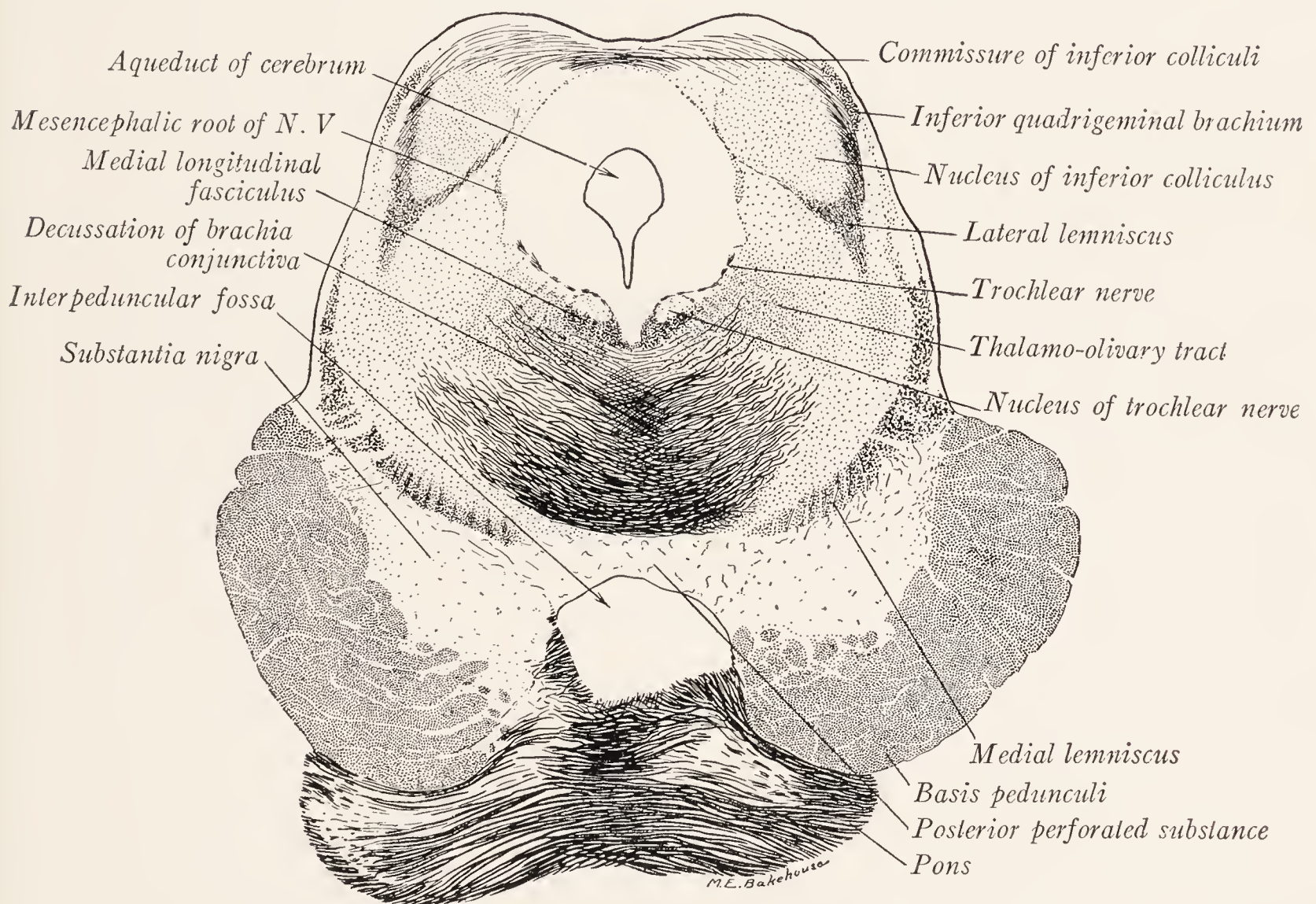

Fig. 114.—Section through the mesencephalon of a child at the level of the inferior colliculus. Pal-Weigert method. ($\times 4$.)

that the fibers of the brachium conjunctivum arise in the dentate nucleus of the cerebellum; they cross the median plane in the tegmentum at the level of the inferior colliculi and end either in the red nucleus or in the thalamus (Figs. 288–294).

According to Cajal (1911) the fibers of the brachium conjunctivum give off two sets of descending branches, which he has seen in Golgi preparations of the mouse, rabbit, and cat. The first group are collaterals given off as the brachium enters the dorsal part of the pons and before its decussation (Fig. 115, C). The second group of descending branches is formed by the bifurcation of the fibers of the brachium conjunctivum just beyond the decussation, and constitutes a crossed descending tract from the dentate nucleus to the reticular formation of the pons and medulla (Fig. 115, D). It degenerates as a result of destruction of the opposite dentate nucleus (Allen, 1924).

The **red nucleus** (nucleus ruber) is a very large oval mass of gray matter, which in the fresh brain has a pink color. It is located on the path of the brachium conjunctivum in the rostral part of the tegmentum (Fig. 116). In transverse sections it presents a circular outline and can be followed from the level of the inferior border of the superior colliculus into the hypothalamus. In its caudal portion it contains great numbers of fibers derived from the brachium conjunctivum, and stains deeply in Weigert preparations, but farther rostrally these fibers are less numerous and the nucleus takes on more and more the appearance of gray substance (Figs. 294–298).

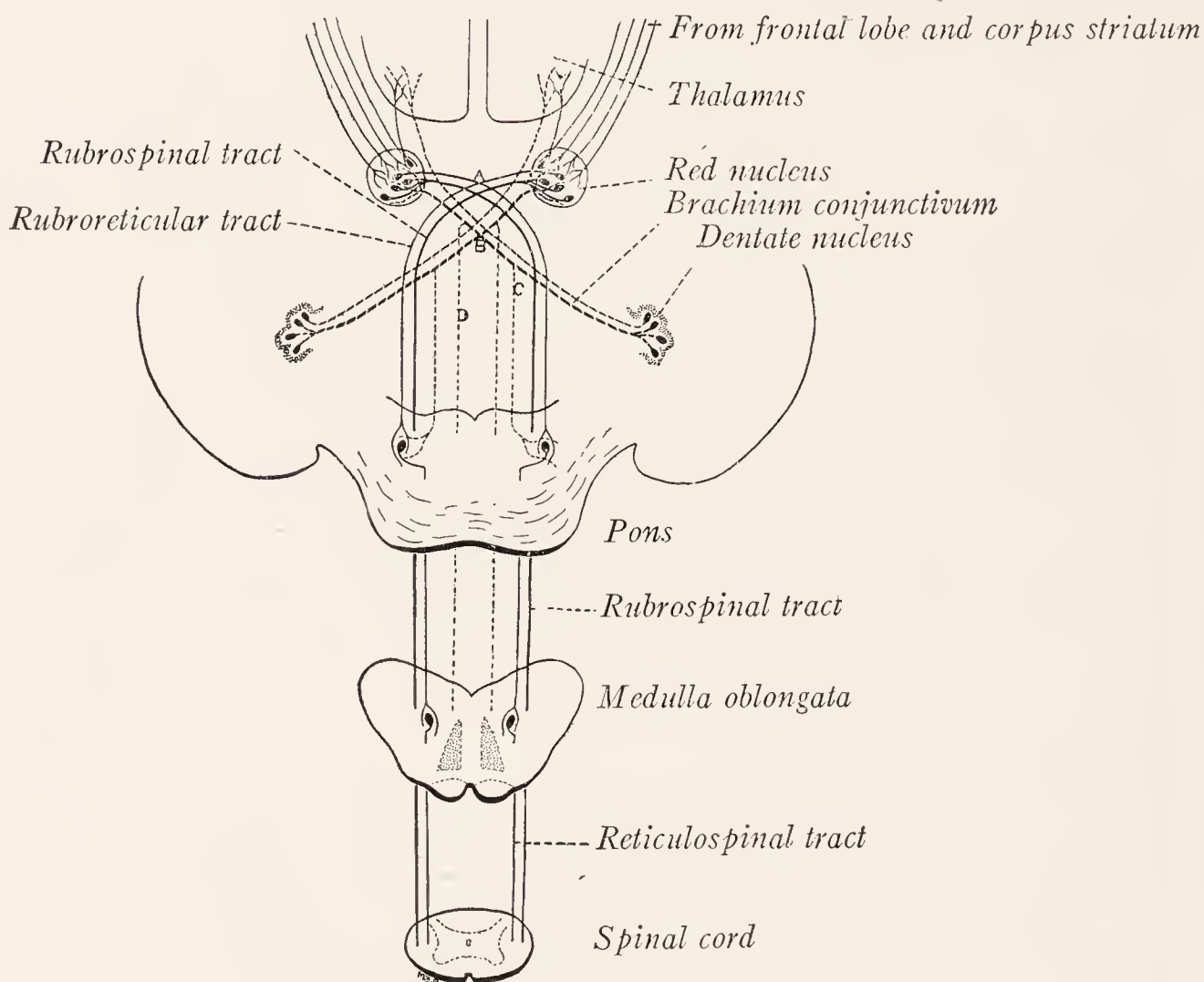

Fig. 115.—Diagram showing the connections of the red nucleus: *A*, Ventral tegmental decussation; *B*, decussation of the brachium conjunctivum; *C* and *D*, descending fibers from brachium conjunctivum, before and after its decussation respectively.

Afferent fibers reach the red nucleus chiefly through the brachium conjunctivum, but it also receives fibers from the cerebral cortex of the frontal lobe and others from the corpus striatum (Fig. 115). These descending fibers help to form the capsule of the nucleus and are most abundant along its medial surface.

Efferent Fibers.—From the cells of the red nucleus arise the fibers of the *rubrospinal tract*, which after crossing the median plane descend into the spinal cord. Other cells give origin to fibers, which decussate along with those of the rubrospinal tract and terminate in the nuclei of the reticular formation. These form the *tractus rubroreticularis* (Fig. 115). Other fibers from the red nucleus reach the thalamus.

The nerve-cells which are found in the red nucleus vary greatly in size. The smaller ones have the character of the cells of the reticular formation and send their axons into the tegmentum of the same and the opposite side. Another group of large cells furnishes the axons that constitute the rubrospinal tract. This collection of large cells is phylogenetically the older and forms the chief part of the red nucleus in the lower mammals. But in man the chief mass is composed of small cells, and there are few large cells.

The red nucleus may be regarded as an especially highly developed portion of the motor nuclei of the tegmentum. In the lower mammals it serves as a center through which the cerebellum can influence the motor functions of the spinal cord and medulla oblongata. In man it has the same function, but is also more closely linked with the reticular formation of the pons by way of the rubroreticular tract. It is a significant fact that in man where the rubrospinal tract is small the rubroreticular tract is especially well developed. This suggests the possibility that impulses from the red nucleus may be relayed through the reticular nuclei of the pons to the spinal cord (Fig. 115).

Papez (1926) has shown that the number of fibers descending into the spinal cord from the reticular formation of the pons and medulla is surprisingly large. He has found in the cat: (1) A medial reticulospinal tract which descends in the medial longitudinal fasciculus to the ventral funiculus of the cord and is chiefly uncrossed; (2) a lateral reticulospinal tract which crosses the midline and descends into the lateral funiculus of the cord.

The Tegmental Decussations.—At the level of the superior colliculus and between the two red nuclei the median raphé presents an unusual number of crossing fibers (Figs. 116, 294). Among these are included the dorsal tegmental decussation (fountain decussation of Meynert) and the *ventral tegmental decussation* (decussation of Forel). The latter is composed of fibers from the red nucleus, which, after crossing the median plane, descend through the brain stem into the lateral funiculus of the spinal cord as the *rubrospinal tract* (Fig. 115). The *dorsal tegmental decussation* is composed of fibers which arise in the superior colliculi of the corpora quadrigemina, sweep in broad curves around the central gray stratum, and after crossing the median plane in the dorsal part of the raphé, go to form the *tectobulbar* and *tectosspinal tracts*.

The **medial longitudinal fasciculus** is more conspicuous in the mesencephalon than in other parts of the brain stem, but it occupies the same relative position, that is, near the median plane close to the central gray matter. At the level of the superior colliculus it forms a rather broad obliquely placed lamina, extending dorsolaterally from the median raphé, and together with the corresponding lamina of the opposite side produces in transverse sections a V-shaped figure (Fig. 116). The apex of this V is directed ventrally; and included between its two limbs are the oculomotor nuclei. At the level of the inferior colliculi the medial longitudinal fasciculus lies immediately ventral to the nucleus of the trochlear nerve (Fig. 114). In the pons the nucleus of the abducens nerve is placed on its dorsolateral border. The close relation of this fascicle to the nuclei for the motor nerves of the eye is of considerable significance, since according to the law of neurobiotaxis (p. 173) it is an expression of the fact that the majority of the afferent fibers to these nuclei come from this fascicle. This bundle of fibers is a chief factor in the reflex control of the movements of the eyes, and

especially in the coördination of these movements with those of the head and neck.

The Lemnisci.—In sections through the rostral border of the pons the two lemnisci form a broad curved band in the ventral and lateral portions of the tegmentum. The fibers of the *lateral lemniscus* are cut obliquely, indicating that they have begun to turn dorsally toward the inferior colliculus (Fig. 112). On entering the midbrain this lateral portion of the fillet separates from the medial lemniscus and runs toward the corpora quadrigemina, where it forms a capsule for the *nucleus of the inferior colliculus* (Fig. 114). Some of these fibers are prolonged beyond the nucleus and decussate with similar fibers from the

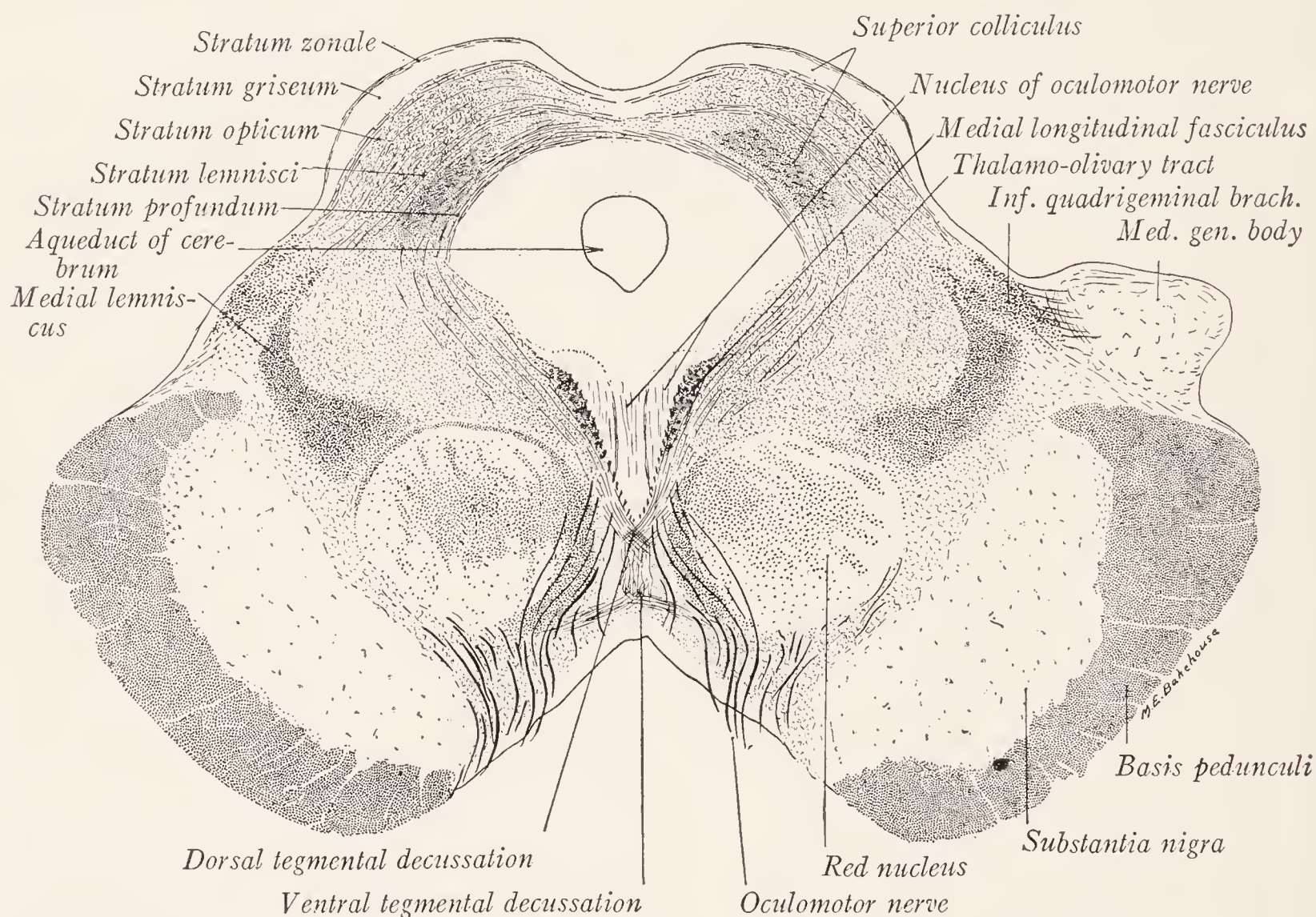

Fig. 116.—Section through the mesencephalon of a child at the level of the superior colliculus. Pal-Weigert method. ($\times 4$.)

opposite side. A large proportion of the fibers of the lateral lemniscus end in the inferior colliculus, but others form the *inferior quadrigeminal brachium* (Fig. 114), through which they reach the medial geniculate body (Figs. 116, 134). In the mesencephalon the lateral lemniscus, which, it will be remembered, is the central auditory tract from the cochlear nuclei, is joined by the fibers of the spinotectal tract; and these run with it to the corpora quadrigemina.

The *medial lemniscus*, or bulbothalamic tract from the gracile and cuneate nuclei of the opposite side, is continued through the tegmentum of the mesencephalon to end in the thalamus (Fig. 235). Incorporated with it in this upper part of its course are the fibers of the *spinothalamic tract* and a portion of the

central sensory tract of the trigeminal nerve (Figs. 132, 234). In the caudal part of the mesencephalon this broad band of longitudinal fibers occupies the ventrolateral portion of the tegmentum (Fig. 114); but at the level of the superior colliculus it has been displaced dorsolaterally by the red nucleus. Here it lies not far from the medial geniculate body and inferior quadrigeminal brachium (Fig. 116).

The Central Gray Stratum.—The *cerebral aqueduct* is lined by ependymal epithelium and surrounded by a thick layer of gray matter, the *central gray stratum*, which, because of its paucity of myelinated fibers, is nearly colorless in Weigert preparations. This layer is continuous with the gray matter surrounding the third ventricle, on the one hand, and with that covering the rhomboid fossa on the other. Numerous nerve-cells of various size and shape are scattered through this central gray substance; and, in addition, there are three compact groups of cells, which are the nuclei of the oculomotor and trochlear nerves and of the mesencephalic root of the trigeminus.

The **nucleus of the trochlear nerve** contains the cells of origin of the motor fibers for the superior oblique muscle of the eye. It is a small oval mass situated in the ventral part of the central gray stratum at the level of the inferior colliculus (Fig. 114). The fibers of the trochlear nerve emerge from the dorsolateral aspect of this nucleus, curve dorsally around the central gray matter, and decussate in the anterior medullary velum (Fig. 112).

The **nucleus of the oculomotor nerve** is composed of the cells of origin of the motor fibers for all of the ocular muscles except the superior oblique and lateral rectus. It lies in the ventral part of the central gray substance beneath the superior colliculus (Figs. 116, 122). This nucleus, a part of which occupies a median position and supplies fibers to the nerves of both sides, is 6 or 7 mm. long and extends from a little beyond the rostral limit of the mesencephalon to the nucleus of the trochlear nerve, from which it is not sharply separated. From the nucleus the fibers of the oculomotor nerve stream forward through the tegmentum and red nucleus. They emerge through the oculomotor sulcus along the ventromedial surface of the basis pedunculi.

The **interpeduncular ganglion** is a median collection of nerve-cells in the *posterior perforated substance* situated between the two cerebral peduncles near the border of the pons (Figs. 114, 345, 346, i pe). It receives fibers from the habenular nucleus of the epithalamus by way of the fasciculus retroflexus of Meynert; and from it spring fibers that run to the dorsal nucleus of the tegmentum (Fig. 211).

The **substantia nigra** is a broad thick plate of pigmented gray matter, which separates the basis pedunculi from the tegmentum and extends from the border of the pons throughout the length of the mesencephalon into the hypothalamus. In transverse section it presents a semilunar outline. Its medial border is superficial in the oculomotor sulcus and is thicker than the lateral border, which reaches the lateral sulcus of the mesencephalon. Its constituent nerve-cells,

large and deeply pigmented, send their axons into the tegmentum. But we are still ignorant as to the destination these may have; and the function of the substantia nigra is equally obscure. There terminates within it a bundle, consisting of both direct and crossed fibers from the corpus striatum, the *strionigral tract* (Fig. 117). Collaterals from the corticifugal fibers of the basis pedunculi are said to end here.

The **basis pedunculi** is a broad compact strand, crescentic in transverse section, which consists of longitudinal fibers of cortical origin, continued from the internal capsule into the longitudinal bundles of the pons. It consists of four tracts. The medial and lateral fifths are occupied by fibers which terminate in the nuclei pontis. Those of the medial one-fifth arise from the cortex of the frontal lobe of the cerebral hemisphere and constitute the *frontopontile tract*. Other fibers, arising from the temporal lobe, form the *temporopontile tract* and

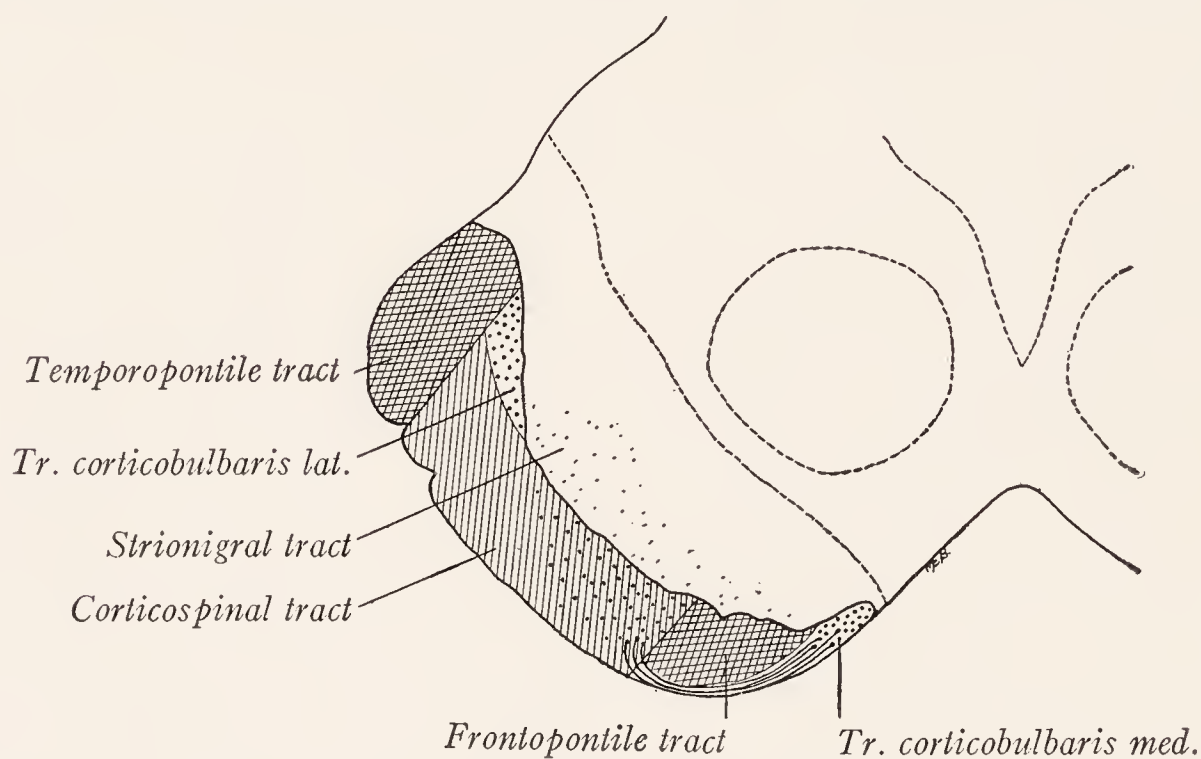

Fig. 117.—Diagram of the basis pedunculi.

occupy the lateral one-fifth of the basis pedunculi. The intermediate portion, approximately three-fifths, is formed by the *corticospinal tract*, the fibers of which after giving off collaterals to the nuclei pontis are continued into the pyramids of the medulla oblongata and thence into the spinal cord. Many of the fibers of the *corticobulbar tract*, indicated in Fig. 117 by coarse stipple, are intermingled with the more medially placed corticospinal fibers; but even at this level two large fascicles destined for the nuclei of the cranial nerves have separated from the main strand of motor fibers (Dejerine, 1914). These have been called the medial and lateral corticobulbar tracts.

The Corpora Quadrigemina.—The rostral portion of the midbrain roof or *tectum mesencephali* is in all vertebrates an end-station for the optic tracts. In the lower vertebrates there are but two elevations in the roof, the *optic lobes* or corpora bigemina, and these, which correspond in a general way to the *superior colliculi*, are visual centers (Fig. 9). In mammals the development of a spirally wound cochlea is associated with the appearance of two additional eleva-

tions, the *inferior colliculi*, within which many of the fibers of the central auditory path terminate. The entire tectum receives fibers from the spinal cord and medulla oblongata and sends other fibers back to them; it also receives fibers from the cerebral cortex. It contains important reflex centers, those in the superior colliculus being dominated by visual, those in the inferior colliculus by auditory impulses.

Each **inferior colliculus** contains, in addition to the laminated gray matter of the tectum, a large gray mass, oval in transverse section, and known as the *nucleus of the inferior colliculus* (Fig. 114). The *lateral lemniscus* has been traced to this nucleus, and while some of the fibers plunge directly into it, others sweep around it to form a capsule, within which it is enclosed. The majority of these fibers ultimately end in this nucleus, but some pass beyond it, reach the median plane, and decussate with similar fibers from the opposite side (Fig. 118). The ramifications of fibers from the lateral lemniscus form an intricate interlacement within the nucleus, and throughout this network are scattered many nerve-cells of various shapes and sizes. On the medial side of this circumscribed nuclear mass we find some of the laminated gray matter of the tectum, within which are embedded large multipolar cells with axons directed ventrally in the *stratum profundum* (Fig. 118). These partially encircle the central gray matter and after undergoing a partial decussation enter the tectobulbar and tectospinal tracts.

The *inferior quadrigeminal brachium* begins on the lateral side of the nucleus of the inferior colliculus and consists of fibers from the *lateral lemniscus* which run to and terminate within the *medial geniculate body* (Figs. 114, 116). The fibers of the lateral lemniscus carry auditory impulses from the terminal nuclei of the cochlear nerve. Some of these terminate in the inferior colliculus and are concerned with reflexes in response to sound. Other fibers, some of which are branches of those to the inferior colliculus, run to the medial geniculate body, from which the impulses that they carry are relayed to the cerebral cortex. The inferior quadrigeminal brachium also contains fibers of cortical origin, chiefly from the temporal lobe, which end within the inferior colliculus (Beevor and Horsley, 1902), and fibers from the inferior colliculi to the medial geniculate body (Papez, 1929).

The **superior colliculi**, or superior quadrigeminal bodies, are composed of laminated gray matter. Each consists of four superimposed, dorsally convex layers (Fig. 116). The most superficial of these is a thin lamina with many transversely coursing nerve-fibers, the *stratum zonale*. The second layer is much thicker, contains few myelinated fibers, and is known as the *stratum griseum*. The third and fourth layers, *stratum opticum* and *stratum lemnisci*, are rich in myelinated fibers. The majority of the afferent fibers of the superior colliculus come from the optic tract by way of the *superior quadrigeminal brachium* and enter the stratum opticum. Many of these end in the superimposed stratum griseum. The superior colliculus also receives fibers from the cerebral cortex and from the spinotectal tract. The fibers of the tectospinal tract form a thin

lamina next to the central gray substance called the stratum profundum, which might properly be considered as the fifth layer of the superior colliculus.

The **tectobulbar** and **tectospinal** tracts take origin from large cells in the tectum of the mesencephalon. None of the fibers come from the nucleus of the inferior colliculus. The fibers, forming these tracts, are assembled in the stratum profundum and sweep ventrally in broad curves around the central gray

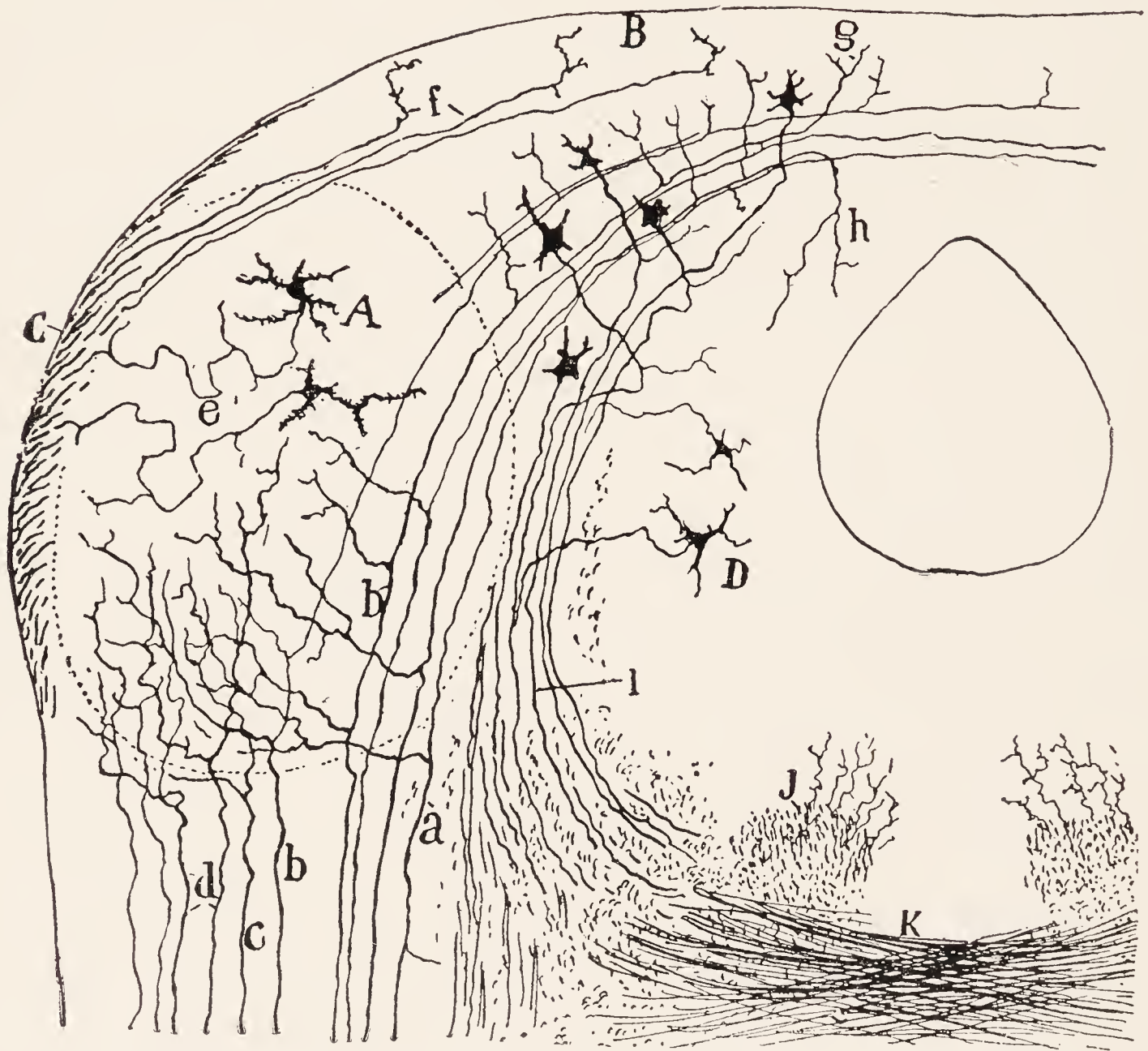

Fig. 118.—Semidiagrammatic section through the inferior colliculus of the mouse: *A*, Nucleus of inferior colliculus; *B*, gray matter of the lamina quadrigemina; *C*, inferior quadrigeminal brachium; *D*, central gray substance; *I*, stratum profundum; *J*, medial longitudinal fasciculus; *K*, decussation of the brachium conjunctivum; *a, b, c, d*, fibers of the lateral lemniscus. Golgi method. (Cajal.)

substance (Figs. 116, 118). After crossing the median plane in the dorsal tegmental decussation, they run in a caudal direction just ventral to the medial longitudinal bundle. Some fibers are given off to the nuclei of the brain stem and the rest enter the ventral funiculus of the spinal cord and form synapses with the motor cells chiefly in the cervical region. A lateral tectobulbar tract, whose fibers are uncrossed, descends through the lateral part of the pontile tegmentum and ends in the reticular formation (Rasmussen, 1936).

CHAPTER XII

THE CRANIAL NERVES AND THEIR NUCLEI

THE cranial nerves contain, in addition to the general somatic and visceral components, which were encountered in the study of the spinal nerves, also other functional groups of fibers of more restricted distribution and specialized function. These *special somatic and visceral components* supply the organs of special sense and the visceral musculature derived from the branchial arches, which differs from other visceral musculature in that it is striated. The fibers which supply this special musculature are designated as *special visceral efferent fibers*. The eye and ear, being special somatic sense organs, are supplied by *special somatic afferent fibers*. The olfactory mucous membrane and the taste buds are special visceral sense organs and are supplied by *special visceral afferent fibers*.

From what has been said it will be evident that there are seven distinct *functional components* in the cranial nerves, namely, somatic efferent, general somatic afferent, special somatic afferent, general visceral efferent, special visceral efferent, general visceral afferent, and special visceral afferent components (Figs. 119, 120). No single nerve contains all seven types of fibers and the individual cranial nerves vary greatly in their functional composition. On entering the brain a nerve breaks up into its several components, which separate from each other and pass to their respective nuclei, enumerated below. These nuclei may be widely separated in the brain stem. Fibers having the same function tend to be associated together within the brain irrespective of the nerves to which they belong. For example, all the visceral afferent fibers of the facial, glossopharyngeal, and vagus nerves are grouped in the tractus solitarius (Fig. 120, yellow). The analysis of the cranial nerves into their functional components has involved a great amount of labor which has been carried through for the most part by American investigators. Among those who have made important contributions to this subject may be mentioned the following: Gaskell (1886), Strong (1895), Herrick (1899), Johnston (1901), Coghill (1902), Norris (1908), and Willard (1915). The nerve-cells, with which the fibers of the several functional varieties are associated within the brain stem, are arranged in *longitudinal nuclear columns*.

Longitudinal Nuclear Columns.—In a previous chapter we learned that at an early stage in its development the lateral wall of the neural tube consists of a dorsal or *alar* and a ventral or *basal plate*, separated by a groove, the *sulcus limitans* (Fig. 119). The sensory nuclei of the cranial nerves develop within the alar plate and the motor nuclei within the basal plate. In the rhombencephalon

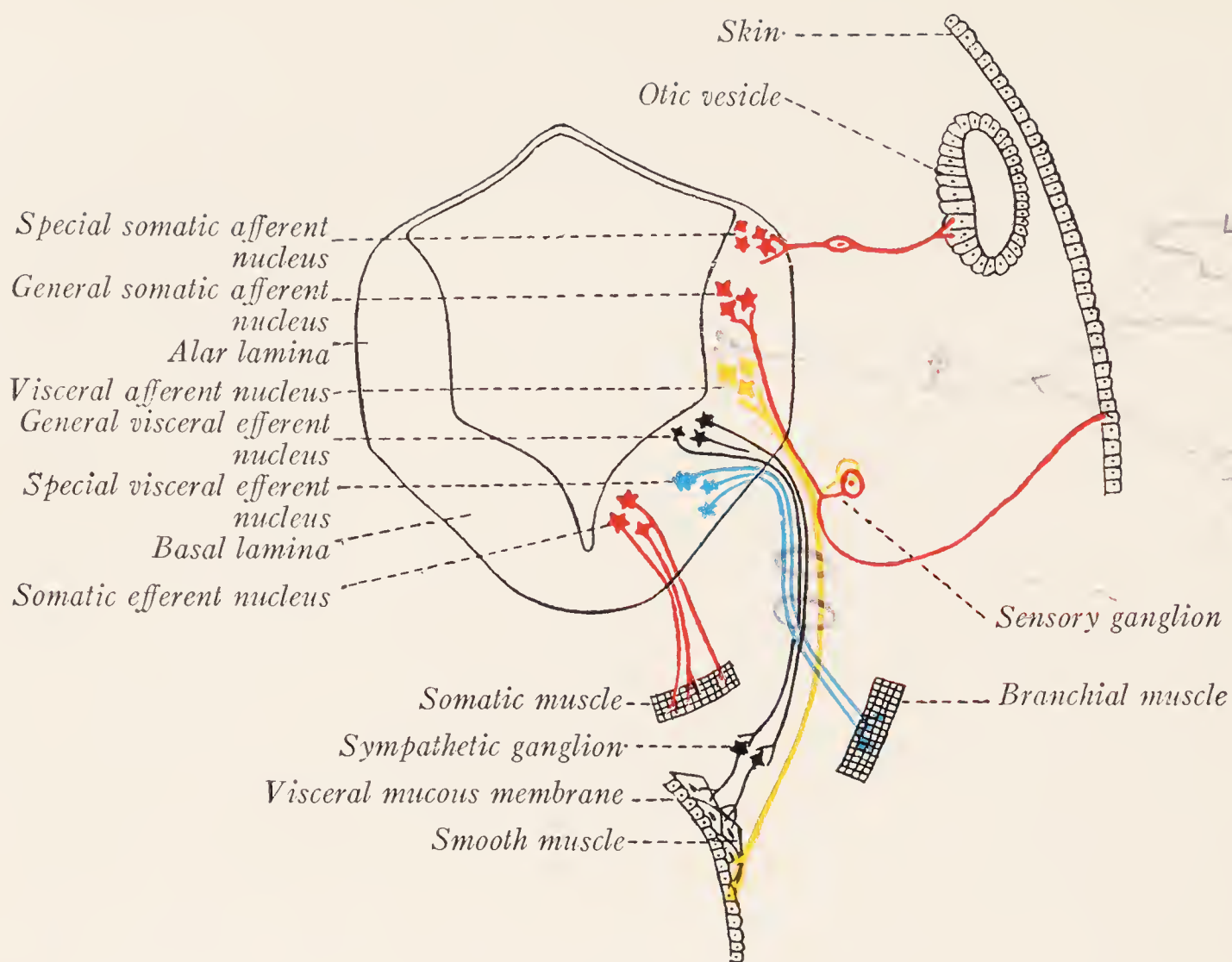

Fig. 119.

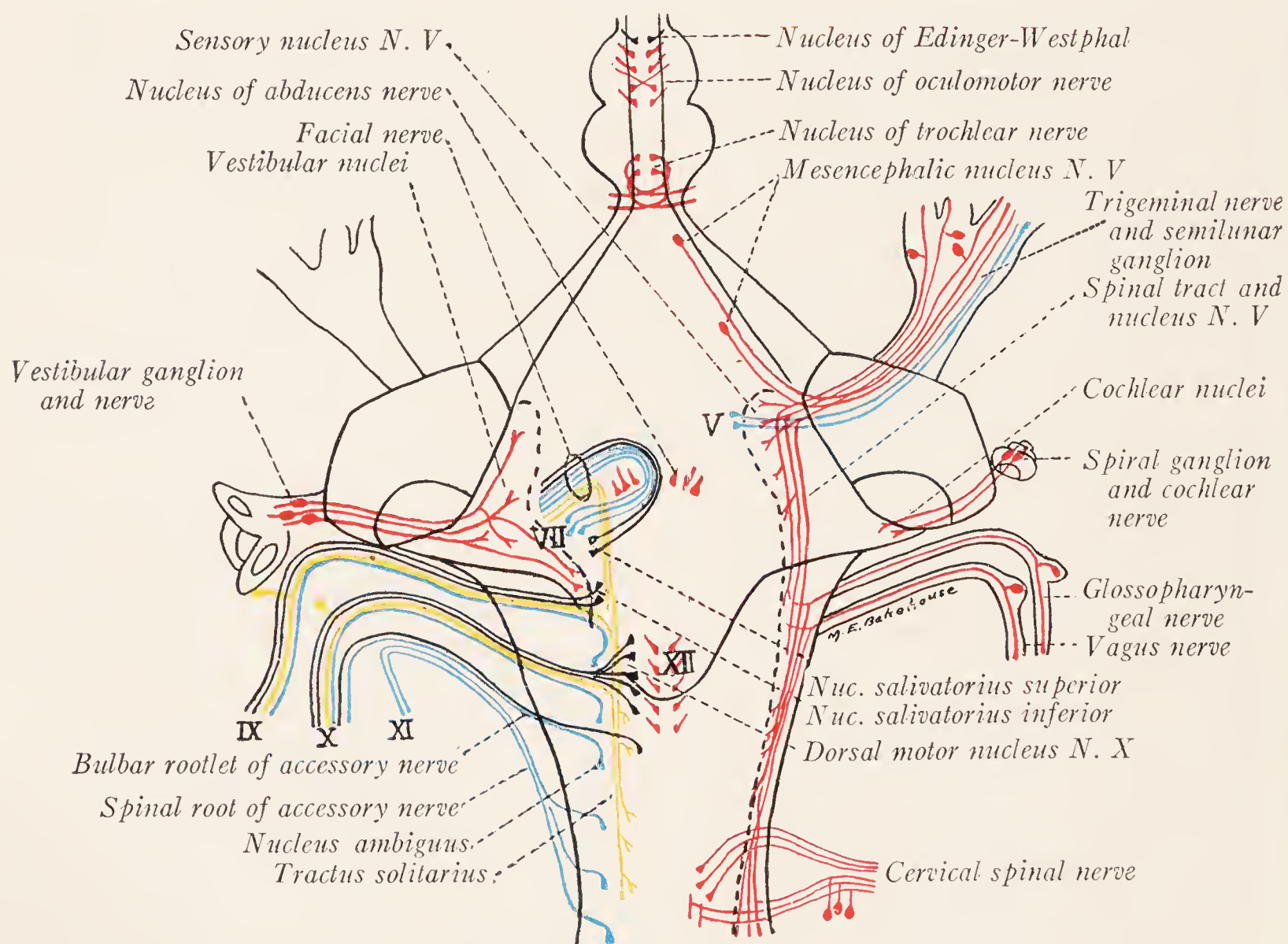

Fig. 120.

Figs. 119 and 120.—Diagrams showing the origin, course, and termination of the functional components of the cranial nerves. Somatic afferent and efferent, red; visceral afferent, yellow; general visceral efferent, black; special visceral efferent, blue. Fig. 119 shows the locations of the several functional cell columns in a section through the medulla oblongata of a human embryo and the peripheral terminations of the several varieties of fibers. Fig. 120, dorsal view of the human brain stem, showing the location of the nuclei and the intramedullary course of the fibers of the cranial nerves.

both plates come to lie in the floor of the fourth ventricle, the alar occupying the more lateral position. And, in spite of the changes of position which occur during development, the sensory nuclei retain, on the whole, a lateral, and the motor nuclei a more medial, location. From the basal plate there differentiate a somatic and a visceral column of efferent nuclei, and from the alar plate a visceral and a somatic column of afferent nuclei.

The *somatic efferent column* includes the nuclei of those motor nerves which supply the striated musculature derived from the myotomes, *i. e.*, the extrinsic muscles of the eye and the musculature of the tongue (Figs. 119–121).

The *visceral efferent column* undergoes subdivision into: (1) a ventrolateral column of nuclei, from which arise the special visceral efferent fibers to the striated visceral or branchial musculature, and which includes the nucleus ambiguus and the motor nuclei of the fifth and seventh nerves; and (2) a more dorsally placed group for the innervation of involuntary musculature and glandular tissue, of which the dorsal motor nucleus of the vagus is the chief example. The former may be called the *special visceral efferent* and the latter the *general visceral efferent column*.

The *visceral afferent column* is represented by the nucleus of the tractus solitarius, within which end the visceral afferent fibers, both general and special, of the facial, glossopharyngeal and vagus nerves. The somatic afferent nuclei may be separated into two groups: a *general somatic afferent column*, within which terminate the sensory fibers from the skin; and a *special somatic* group of nuclei for the reception of the fibers of the acoustic nerve and, in aquatic vertebrates, of the lateral line nerves also.

THE SOMATIC EFFERENT COLUMN

As can be seen by reference to Figs. 101, 108, 114, and 116 the nuclei of the hypoglossal, abducens, trochlear, and oculomotor nerves are arranged in linear order in the central gray matter near the median plane. They represent the continuation into the medulla oblongata of the large cells of the anterior column of the spinal cord. The cells of these nuclei are large and multipolar with well-developed Nissl bodies (Fig. 126). From them arise large myelinated fibers, which innervate the striated musculature derived from the myotomes. This group of nuclei is indicated in red in Fig. 120 and by small circles in Figs. 121 and 123.

The **nucleus of the oculomotor nerve** is an elongated mass of cells in the central gray matter ventral to the cerebral aqueduct at the level of the superior colliculus (Figs. 121, 123). Even a superficial examination shows that it is divided into a lateral paired and a medial unpaired portion (Fig. 116). The lateral group of cells spreads out upon the surface of the medial longitudinal bundle, and extends throughout the entire length of the nucleus (Fig. 122). The medial portions of the two nuclei are fused into an unpaired median nucleus, which at its caudal end is rather ill-defined, but in sections through the middle

third of the oculomotor complex forms a well-defined spindle-shaped mass, the medial nucleus of Perlia (Fig. 122, *M* and *MP*). The paired lateral nuclei form plates of cells lying upon and infiltrating the medial longitudinal fasciculi. Each of these plates is divided rather indistinctly into a larger ventral and a smaller dorsal portion. These lateral nuclei are composed of large multipolar cells of the type supplying skeletal muscle. The medial nucleus, including the medial nucleus of Perlia, is composed of cells, which although smaller than those of the lateral nucleus, have the discrete Nissl bodies characteristic of motor neurons.

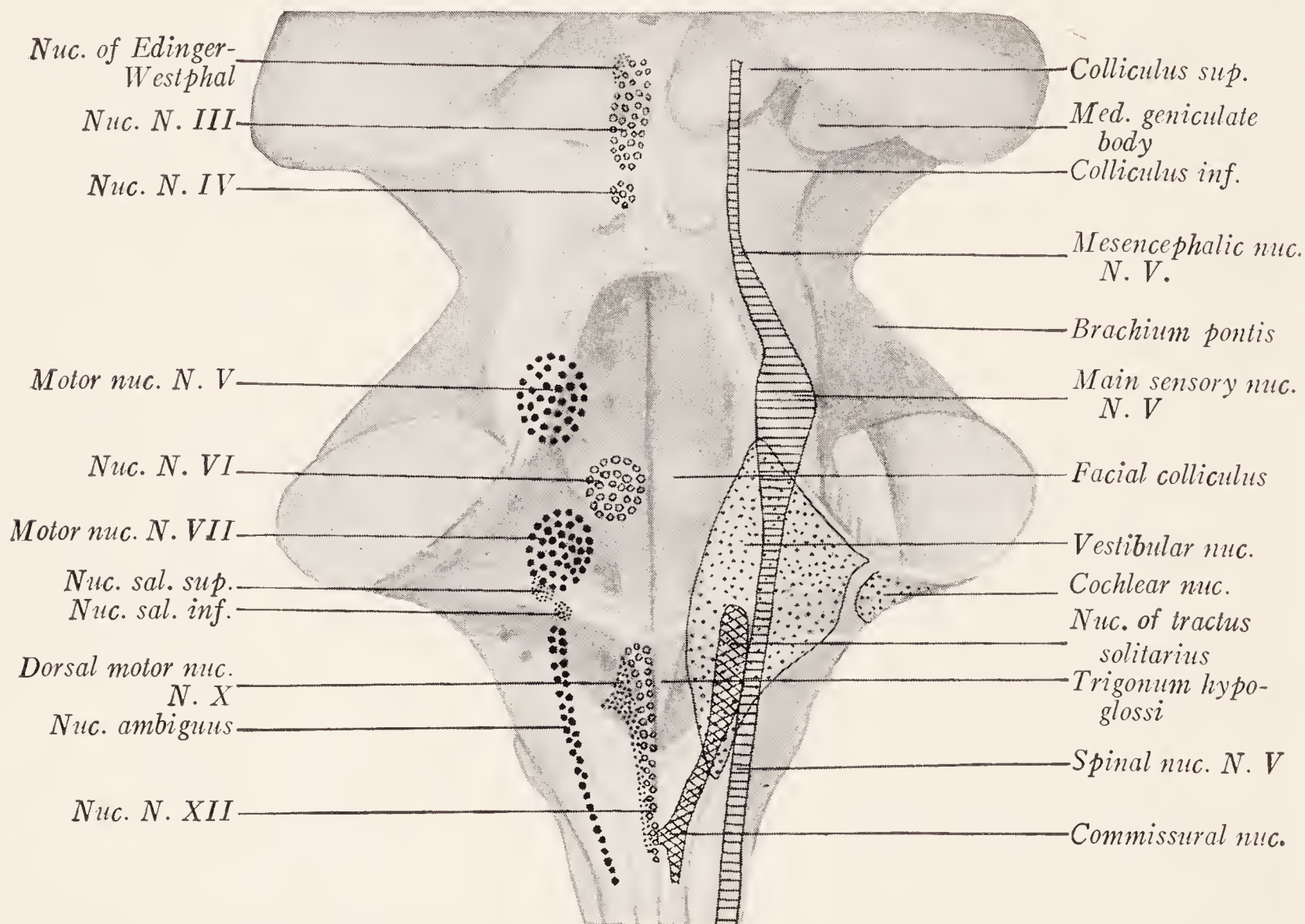

Fig. 121.—Dorsal view of the human brain stem with the positions of the cranial nerve nuclei projected upon the surface. Sensory nuclei on the right side, motor nuclei on the left. Circles indicate somatic efferent nuclei; small dots, general visceral efferent nuclei; large dots, special visceral efferent nuclei; horizontal lines, general somatic sensory nuclei; cross-hatching, visceral sensory nuclei; stipple, special somatic sensory nuclei. (Herrick.)

Some of the fibers from the medial nucleus enter the right and the others enter the left oculomotor nerve. Some from the lateral nucleus cross the median plane and enter the nerve of the opposite side; but the majority remain uncrossed. After sweeping in broad curves through the tegmentum and red nucleus the fibers emerge through the oculomotor sulcus (Fig. 116). They supply all of the extrinsic muscles of the eye except the lateral rectus and superior oblique.

As one might expect from the fact that the oculomotor nerve supplies several distinct muscles, its nucleus seems to be made up of a number of more or less distinct groups of cells; but the efforts to locate subordinate nuclei have given rise to contradictory results. The

most significant work in this field has been done by Bernheimer (1904), who extirpated individual eye muscles in monkeys and studied the resultant changes in the cells of the oculomotor nuclei. According to him, the various muscles are supplied by the lateral nucleus in the following order, beginning at the rostral end: levator palpebræ superioris, rectus superior, rectus medialis, obliquus inferior, and rectus inferior. The same arrangement is shown in Brouwer's (1918) diagram. Bernheimer says that the fibers for the rectus inferior are



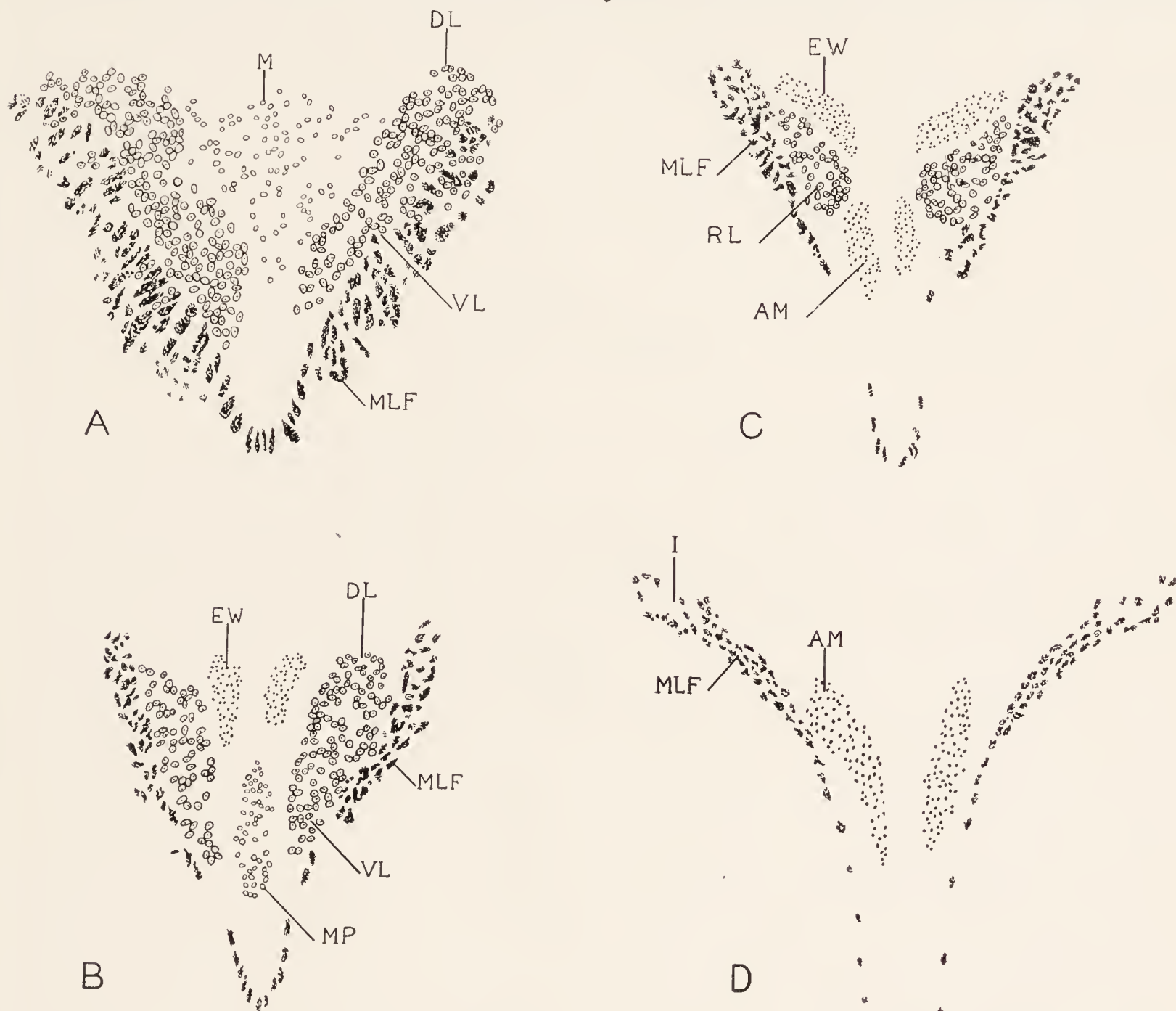

Fig. 122.—Diagrams showing the changes in topography of the several divisions of the oculomotor nucleus seen in following a series of sections from below upward through the mesencephalon: *A*, From near the caudal end of the oculomotor nucleus; *B*, middle portion; *C*, rostral end; *D*, just rostral to the lateral large-celled portion of the nucleus. *AM*, Anterior medial nucleus; *DL*, dorsal portion of lateral nucleus; *EW*, Edinger-Westphal nucleus; *I*, interstitial nucleus; *M*, diffuse portion of medial nucleus; *MLF*, medial longitudinal fasciculus; *MP*, medial nucleus of Perlia, *RL*, rostral end of lateral nucleus; *VL*, ventral portion of lateral nucleus.

entirely crossed, those for the obliquus inferior are in greater part crossed, those for the rectus medialis for the most part uncrossed, those for the rectus superior and levator palpebræ superioris entirely uncrossed

The nucleus of the trochlear nerve has already been located in the central gray matter ventral to the cerebral aqueduct at the level of the inferior colliculus, close to the caudal extremity of the oculomotor nucleus (Figs. 114, 121, 123). The fibers of the trochlear nerve emerge from the dorsal and lateral aspects of this nucleus, and, encircling the central gray matter along an angular

course which carries them also caudally, enter the anterior medullary velum, decussate within it, and make their exit from its dorsal surface (Fig. 112). They supply the superior oblique muscle.

The **nucleus of the abducens nerve** was encountered in the dorsal portion of the pons as a spheric gray mass, which with the genu of the facial nerve forms the facial colliculus of the rhomboid fossa (Figs. 108, 121, 123). The fibers of the abducens nerve leave the nucleus chiefly on its dorsal and medial surfaces and become assembled into several root bundles, which are directed ventrally

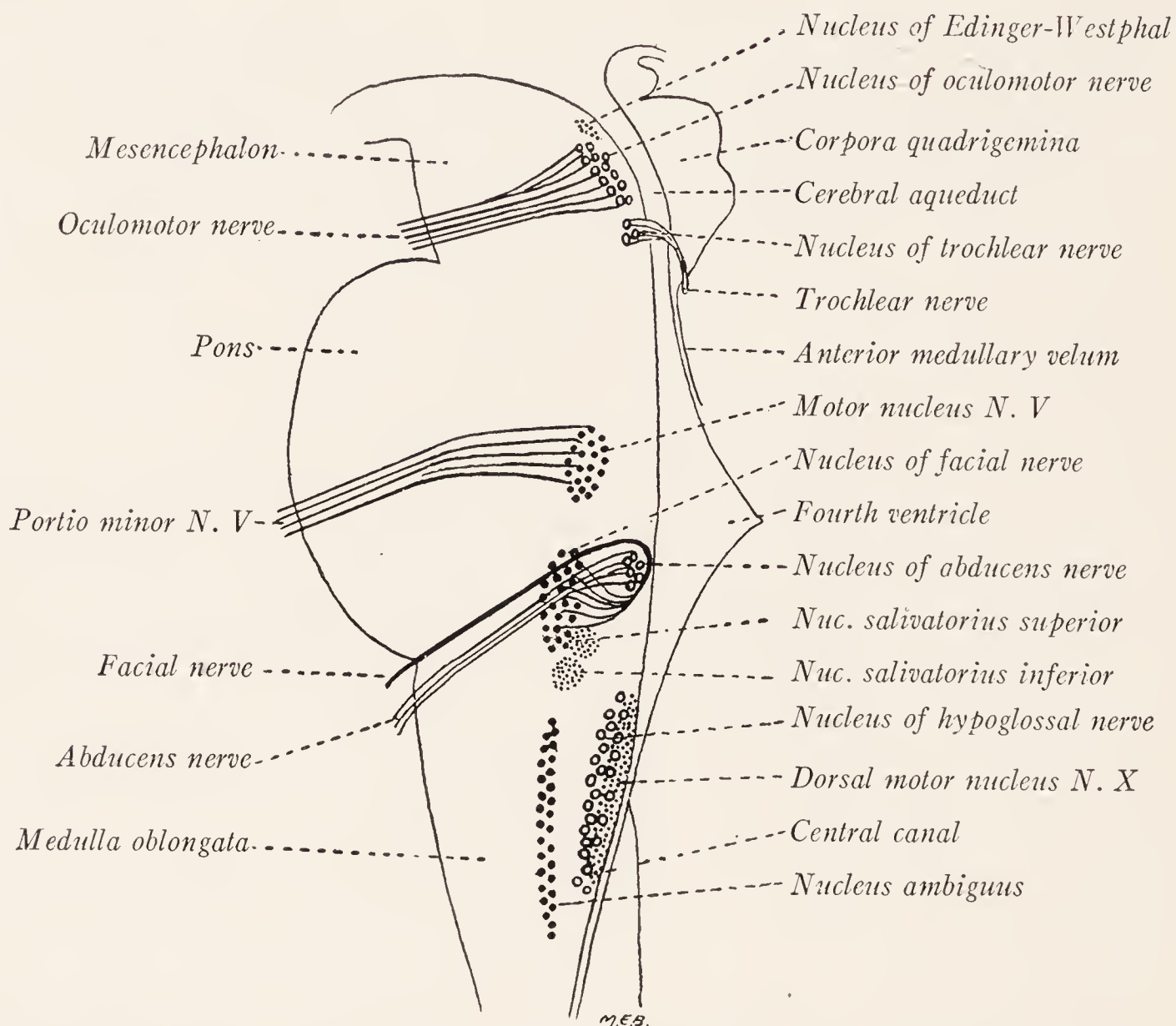

Fig. 123.—Motor nuclei of the cranial nerves projected on a median sagittal section of the human brain stem. Circles indicate somatic efferent nuclei; small dots, general visceral efferent nuclei; large dots, special visceral efferent nuclei.

toward their exit from the lower border of the pons near the pyramid of the medulla oblongata. It supplies the lateral rectus muscle.

The *axons*, which ramify within the three nuclei for the motor nerves of the eye, are derived from many sources. The most important of these sources are the corticobulbar tract, the medial longitudinal bundle, and the tectobulbar tract. The nucleus of the abducens receives fibers also from the central auditory apparatus through the peduncle of the superior olive. These various fibers provide for voluntary movements of the eyes, and for reflex ocular movements in response to vestibular, visual, and auditory impulses. The nuclei probably also receive branches from the central sensory path of the fifth nerve.

The **nucleus of the hypoglossal nerve** is a slender cylindric mass of gray matter nearly 2 cm. in length, extending between the levels of the lower borders of the olive and of the cochlear nuclei. We have already identified it in both the open and the closed portions of the medulla oblongata. In the floor of the fourth ventricle it lies beneath the trigonum hypoglossi, while more caudally it lies ventral to the central canal (Figs. 99, 103, 121, 123, 327–332, h). The root fibers are assembled into bundles which run ventrally toward their exit along the lateral border of the pyramid.

A conspicuous plexus of myelinated fibers gives the hypoglossal nucleus a characteristic appearance in Weigert preparations. Fibers from many sources reach the nucleus and ramify within it. These include some from the corticobulbar tract and others from the sensory nuclei of the fifth nerve and from the nucleus of the tractus solitarius. The part which such fibers may play in reflex movements of the tongue is illustrated in Fig. 92.

THE SPECIAL VISCERAL EFFERENT COLUMN

The special visceral efferent column of nuclei contains the cells of origin of the motor fibers for the striated musculature derived from the branchial arches, as distinguished from the general skeletal musculature that develops from the myotomes. The branchial musculature includes the following groups of muscles: the *muscles of mastication*, derived from the mesoderm of the first branchial arch and innervated by the trigeminal nerve; the *muscles of expression*, derived from the second or hyoid arch and innervated by the facial nerve; the *musculature of the pharynx and larynx*, derived from the third and fourth arches and innervated by the glossopharyngeal, vagus, and the bulbar portion of the accessory nerve; and probably also the *sternocleidomastoid* and *trapezius muscles*, innervated through the spinal root of the accessory nerve. Some authors prefer to call this column, which includes the *motor nuclei of the fifth and seventh nerves* and the *nucleus ambiguus*, the lateral somatic column, because the cells in these nuclei and the fibers which arise from them possess the characteristics of somatic motor cells and fibers (Malone, 1913). The nuclei are composed of large multipolar cells with well-developed Nissl bodies. These cells give origin to large myelinated fibers which run through the corresponding nerve and terminate in neuromuscular endings in one or another of the muscles indicated above.

The motor nuclei of the fifth and seventh nerves and the nucleus ambiguus of the ninth, tenth, and eleventh nerves form a broken column of gray matter, located in the ventrolateral part of the reticular formation of the pons and medulla oblongata some distance beneath the floor of the fourth ventricle (Figs. 121, 123). The cells of this column and the special visceral efferent fibers which arise from them have been colored blue in Figs. 119 and 120.

The **motor nucleus of the trigeminal nerve** lies on the medial side of the main sensory nucleus of that nerve, and is located at the level of the middle of the pons in the lateral part of the reticular formation some distance from the

ventricular floor (Figs. 110, 121, 123, 341–343, mo v). The fibers, which take their origin here, are collected in the motor root or portio minor of the fifth nerve and run with its mandibular division to the muscles of mastication. Within the nucleus there terminate fibers from the corticobulbar tract and many fibers, chiefly collaterals, from the central sensory tract of the trigeminal nerve. It also receives collaterals from the mesencephalic root of the trigeminal and from other sources (Fig. 131).

The **motor nucleus of the facial nerve** is located in the ventrolateral part of the reticular formation of the pons near its caudal border (Figs. 108, 121, 123, 336–339, fac). Its constituent cells are arranged so as to form a varying number of sub-groups which may possibly be concerned with the innervation of individual facial muscles.

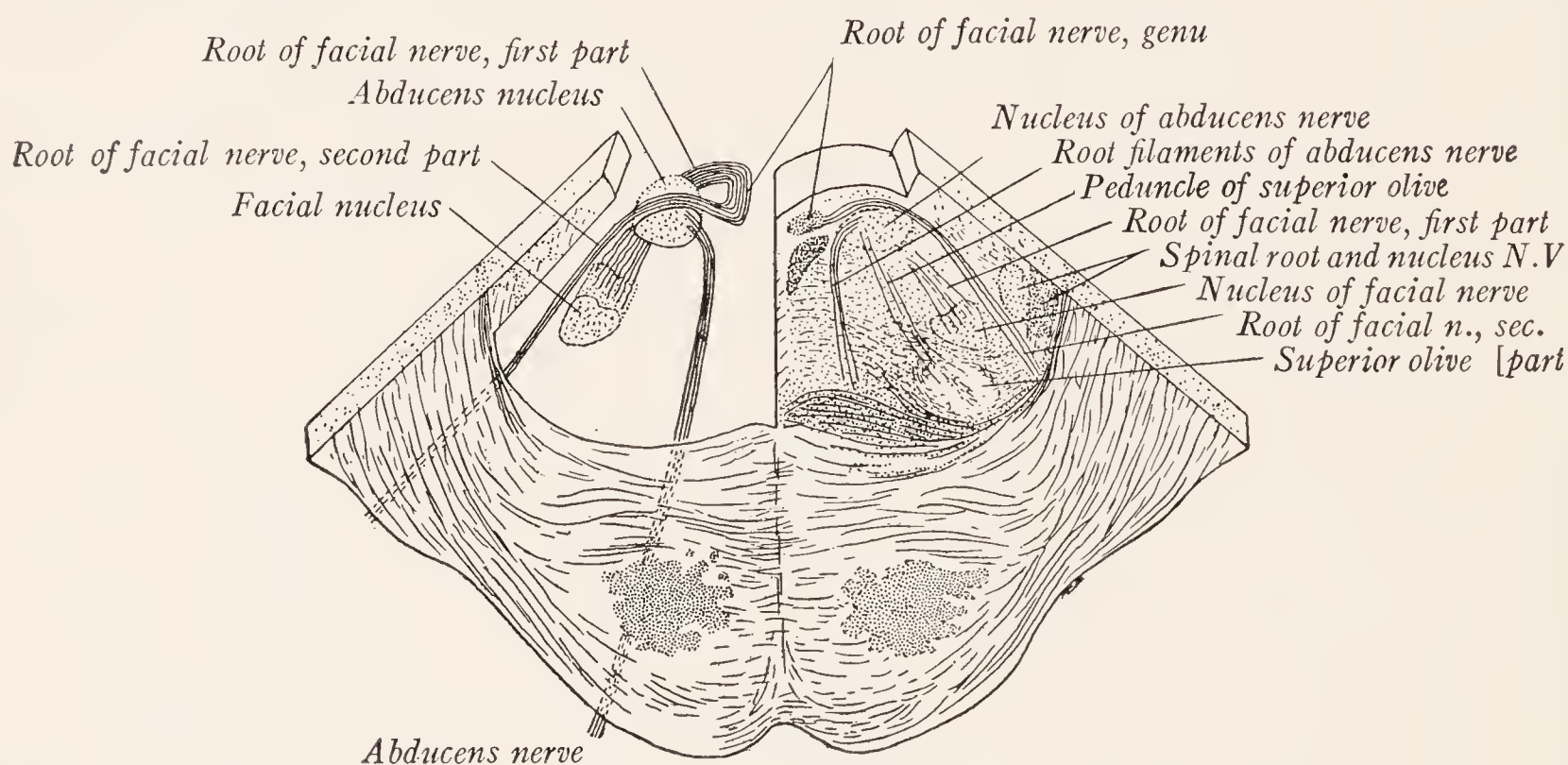

Fig. 124.—Diagram of the root of the facial nerve, shown from the rostral side as if exposed by dissection in a thick section of the pons.

From the dorsal aspect of this nucleus there emerges a large number of fine bundles of fibers, directed dorsomedially through the reticular formation. These rather widely separated bundles constitute the *first part of the root of the facial nerve* (Fig. 124). Beneath the floor of the fourth ventricle the fibers turn sharply rostrad and are assembled into a compact strand of longitudinal fibers, often called the ascending part of the facial nerve. This ascends along the medial side of the abducens nucleus dorsal to the medial longitudinal bundle for a considerable distance (5 mm.). The nerve then turns sharply lateralward over the dorsal surface of the nucleus of the abducens nerve, and helps to form the elevation in the rhomboid fossa, known as the *facial colliculus*. This bend around the abducens nucleus, including the ascending part of the facial nerve, is known as the *genu*. The *second part of the root of the facial nerve* is directed ventrolaterally and at the same time somewhat caudally, passing close to the lateral side of its own nucleus, to make its exit from the lateral part of the caudal border of the pons (Fig. 108).

Fibers from many sources terminate in the facial nucleus in synaptic relation with its constituent cells. Those from the corticobulbar tract place the facial muscles under voluntary control. Others are collaterals from the secondary sensory paths in the reticular formation and are concerned with bulbar reflexes. Some of these collaterals are given off by fibers arising in the trapezoid body and carry auditory impulses. Others are collaterals of fibers arising in the nucleus of the spinal tract of the fifth nerve; and still others are given off by ascending sensory fibers from the spinal cord (Cajal, 1909).

The **nucleus ambiguus** is a long slender column of nerve-cells, extending through the length of the medulla oblongata in the ventrolateral part of the reticular formation (Figs. 103, 121, 123, 324–335, amb). Its constituent cells give rise to the *special visceral efferent fibers* that run through the glossopharyngeal, vagus, and accessory nerves to supply the musculature of the pharynx and larynx.

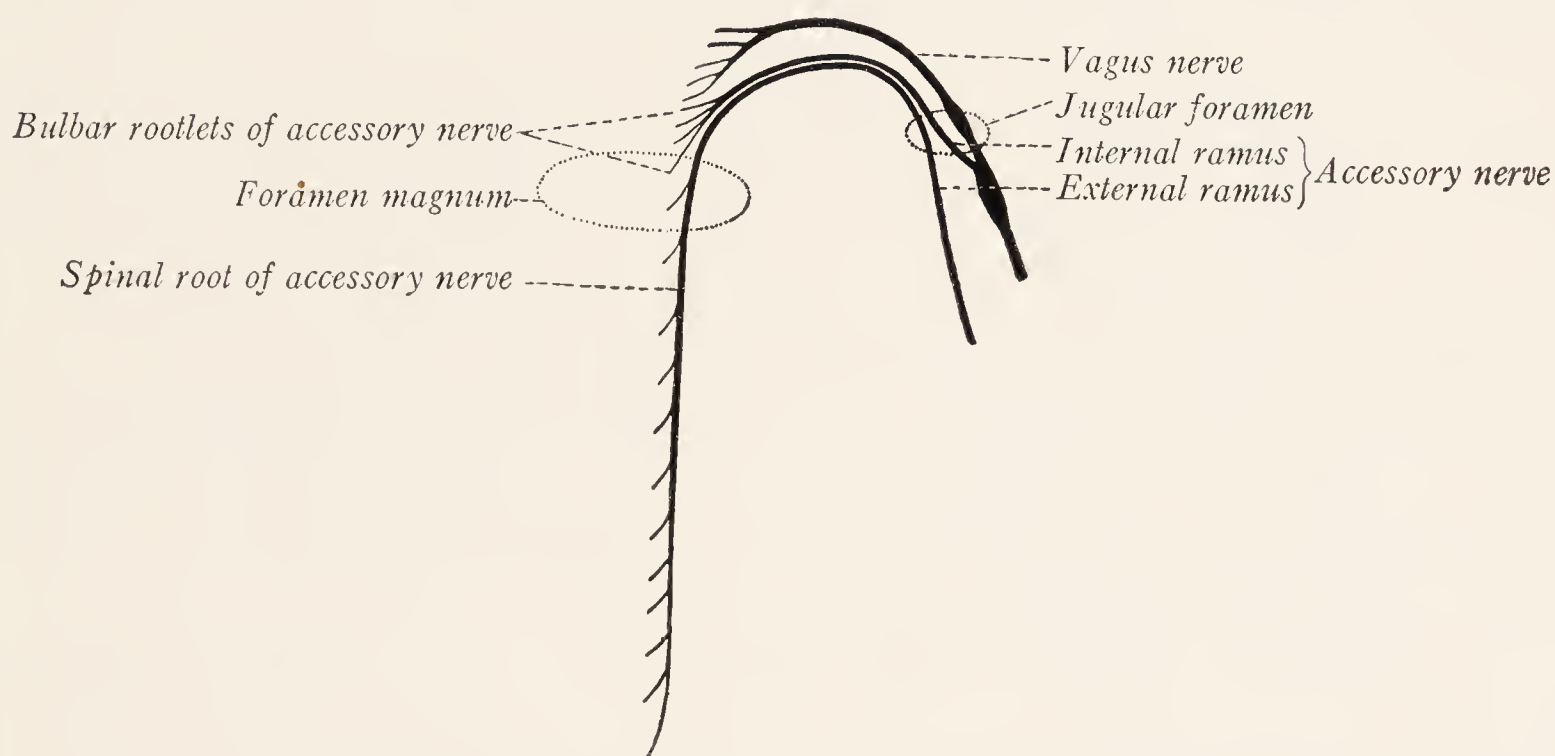

Fig. 125.—Diagram of the roots of the vagus and accessory nerves.

It reaches from the border of the pons to the end of the medulla, but is most evident in transverse sections through the caudal part of the rhomboid fossa. Here it can be found in the reticular formation ventral to the nucleus of the spinal root of the trigeminal nerve. The fibers arising from its cells are at first directed dorsally; then curving laterally and ventrally they join the root bundles of the ninth, tenth, and eleventh nerves with which they emerge from the brain (Fig. 105). A few of the fibers cross the median plane and join the corresponding root bundles of the opposite side.

The accessory nerve consists of a bulbar and a spinal portion. The fibers of the *spinal root* take origin from a linear group of cells in the lateral part of the anterior gray column in the upper cervical segments of the spinal cord. This root ascends along the side of the spinal cord, passes through the foramen magnum, and is joined by the bulbar rootlets of the accessory (Fig. 125). The nerve then divides into an internal and an external branch. In the latter run all the fibers of spinal origin and these are distributed to the trapezius and sternocleidomastoid muscles. If, as seems probable, these muscles are derived from the

branchial arches (Lewis, 1910), the fibers which supply them may be regarded as special visceral efferent fibers; and the spinal nucleus of the accessory nerve may be considered as homologous to the nucleus ambiguus. The *bulbar rootlets* of the accessory nerve, which contain both general and special visceral efferent fibers, form a well-defined fascicle, readily distinguished from the spinal portion of the nerve, which, as the internal ramus, *joins the vagus nerve and is distributed through its branches* (Fig. 120—Chase and Ranson, 1914).

The *sensory collaterals* which arborize among the cells of the nucleus ambiguus are derived from the central tracts of the trigeminal, glossopharyngeal, and vagus nerves, from ascending sensory fibers of spinal origin, and from other longitudinal fibers in the reticular formation. Other fibers reach this nucleus from the corticobulbar tract.

THE GENERAL VISCERAL EFFERENT COLUMN

The general visceral efferent column of nuclei is composed of the cells from which arise the efferent fibers innervating cardiac and smooth muscle and glandular tissue. The cells of these nuclei are relatively small and their Nissl bodies are not well developed (Fig. 126, B). They give rise to the *general visceral efferent fibers* of the cranial nerves. These are small myelinated fibers, which end in sympathetic ganglia, where they arborize about sympathetic cells, the axons of which terminate in smooth or cardiac muscle or in glandular tissue. The neurons of this series are, therefore, characterized by the fact that the impulses which they transmit must be relayed by neurons of a second order before reaching the innervated tissue (Fig. 119). This group of nuclei is indicated by black in Fig. 120 and by fine stipple in Figs. 121 and 123.

The **dorsal motor nucleus of the vagus** (nucleus vagi dorsalis medialis) has been noted in the transverse sections through the medulla oblongata (Figs. 99, 103). It lies along the dorsolateral side of the hypoglossal nucleus, subjacent to the ala cinerea of the rhomboid fossa, and lateral to the central canal in the closed part of the medulla oblongata (Figs. 127, 325–335, d mo vg). The *general visceral efferent fibers*, which arise from the cells in this nucleus, leave the medulla oblongata through the roots of the vagus and accessory nerves; but those entering the accessory nerve leave that nerve by its internal ramus and join the vagus (Fig. 120). Hence all of the fibers from this nucleus are distributed through the branches of the vagus to the vagal sympathetic plexuses of the thorax and abdomen for the innervation of the involuntary musculature of the heart, respiratory passages, esophagus, stomach, and small intestines (Van Gehuchten and Molhant, 1912), and for the innervation of the pancreas, liver, and other glands.

There are relatively few myelinated sensory collaterals reaching the dorsal motor nucleus, and these come in large part from sensory fibers of the second order, arising in the receptive nuclei of the trigeminal, glossopharyngeal, and vagus nerves.

The **nucleus salivatorius** is located in the reticular formation at the junc-

tion of the pons and medulla oblongata. The exact location of this nucleus is unknown and its representation in Figs. 121 and 123 is to be regarded as purely diagrammatic. The more caudal portion, or *nucleus salivatorius inferior*, sends general visceral efferent fibers by way of the *glossopharyngeal nerve* to the otic ganglion for the innervation of the *parotid gland*. The rostral part, or *nucleus salivatorius superior*, sends general visceral efferent fibers to the facial nerve. These run from the facial nerve through the *chorda tympani* to the submaxillary ganglion for the innervation of the *submaxillary* and *sublingual salivary glands*.

The **Edinger-Westphal nucleus** is a group of relatively small nerve-cells located in the rostral part of the nucleus of the oculomotor nerve. Here it is placed dorsolateral to the median unpaired portion of that nucleus (Figs. 121-123). This group of small cells gives origin to the general visceral efferent fibers of the *oculomotor nerve* which run to the ciliary ganglion for the innervation of the *intrinsic muscles of the eye*. The Edinger-Westphal nucleus begins at



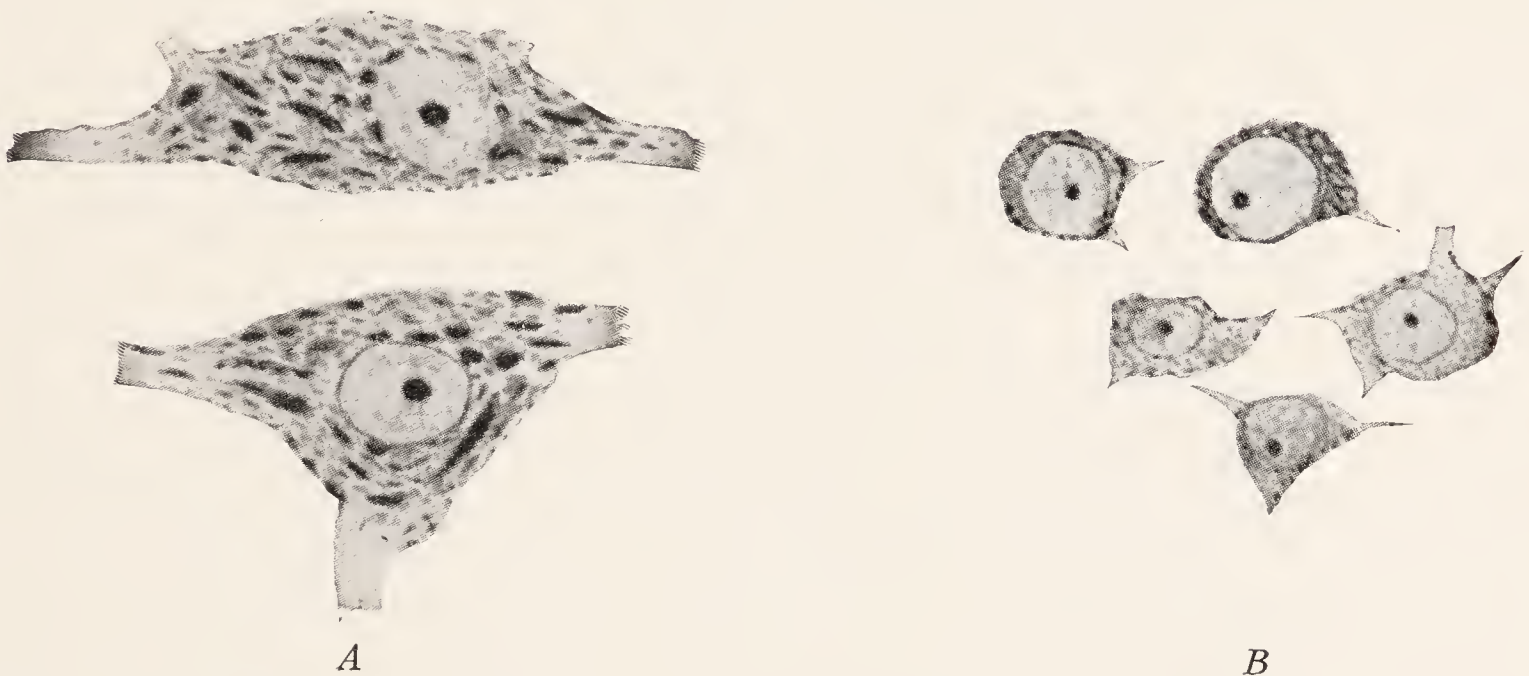

Fig. 126.—Two types of motor nerve-cells from medulla oblongata of lemur: *A*, Cells of the somatic motor type from the hypoglossal nucleus; *B*, cells of the visceral efferent type from the rostral part of the dorsal motor nucleus of the vagus. Toluidine blue stain. (Malone.)

about the middle of the oculomotor complex and is situated medial to the dorsal border of the lateral nucleus (Fig. 122, *EW*). It can be traced rostrally in this position and then ventrally around the rostral end of the lateral nucleus to form a ventrodorsally directed column of cells which has been called the anterior medial nucleus (*AM*). This has the same structure as the Edinger-Westphal nucleus proper and is considered to be a part of the latter (Brouwer, 1918). The two nuclei are continuous one with the other and both are composed of oval or fusiform cells of the general visceral efferent type.

Neurobiotaxis.—The position of the motor nuclei of the brain stem varies greatly in different orders of vertebrates, and is determined by the source of the principal afferent impulses which reach them. The cell bodies of the neurons migrate in the direction of the chief fiber tracts from which they receive impulses (Ariëns Kappers, 1914, 1917; Black, 1917). This orientation has been called neurobiotaxis and is illustrated in Fig. 128 where *B* represents a more advanced stage of development than *A*. In *B* the cell has moved toward the

source of stimuli, and its dendrites have shortened. In the spiny dogfish (*Acanthias vulgaris*) the abducens nucleus receives its dominant stimulation from the fibers of the medial longitudinal fasciculus and has a dorsomedial location close to this fasciculus. In the bony fish, where the medial longitudinal fasciculus is small and where a large tract from the optic tectum is situated near the ventral surface of the brain stem, the nucleus has taken up a ventrolateral position close to this tract which is its chief source of stimulation. Whether the force which causes this migration of masses of cells toward their chief source of stimulation is chemical (Cajal), or electrical (Kappers) in nature or something quite different and yet unknown cannot be determined at the present time.

The position of the *nucleus of the facial nerve* and the curved course of its fibers within the pons may be explained in the same way. In a 10 mm. human embryo the nucleus of the

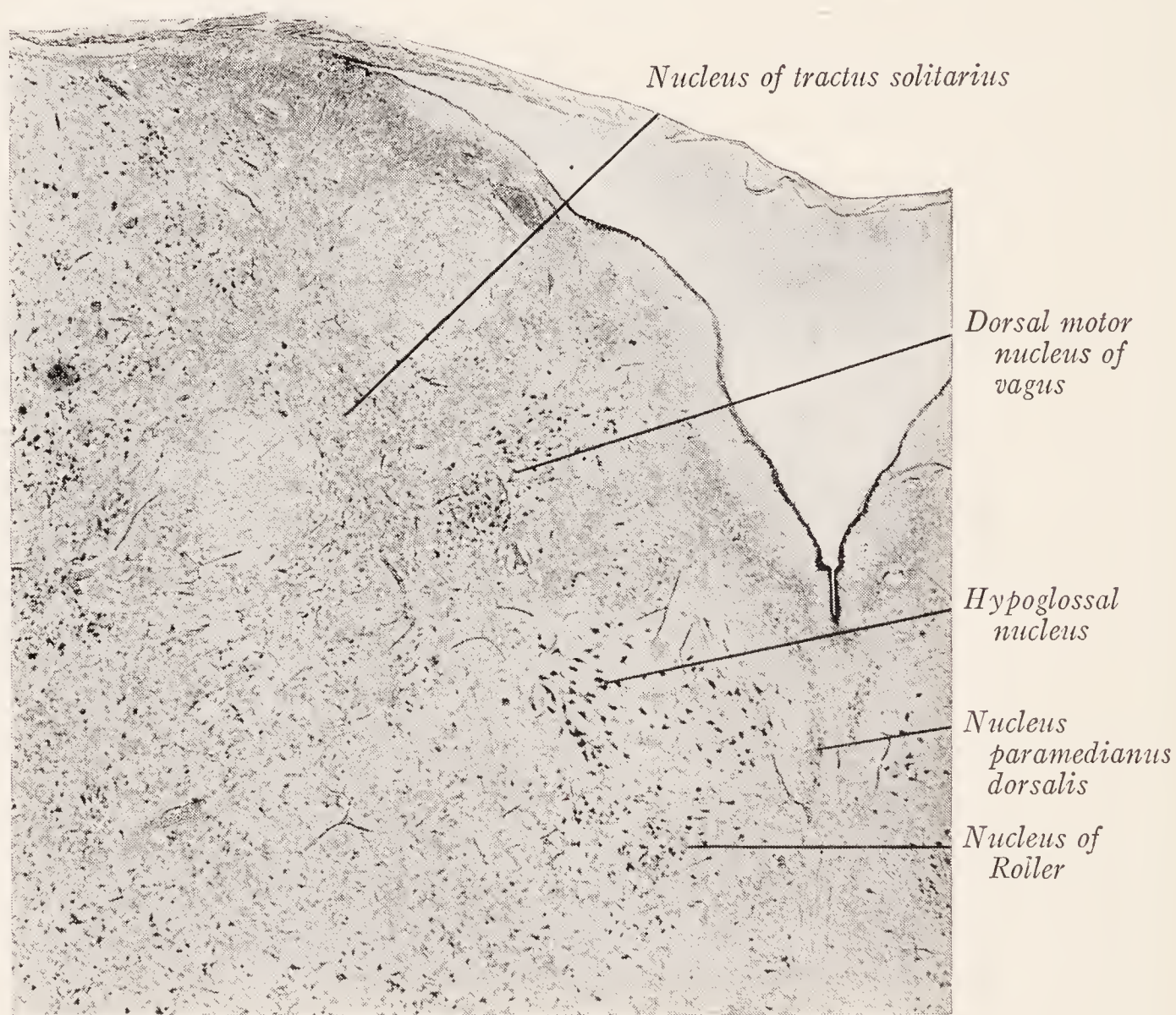

Fig. 127.—Nuclei in the floor of the fourth ventricle. Cresyl violet.

facial nerve lies rostral to that of the abducens and the motor fibers pass directly lateralward to their exit from the brain (Fig. 128, C, D, E). This nucleus, which supplies the muscles that surround the mouth, receives axons from the primary taste center in the medulla oblongata (the nucleus of the tractus solitarius) which is located at a more caudal level. Accordingly, the facial nucleus migrates caudally toward that center. It also receives fibers from the nucleus of the spinal tract of the trigeminal nerve and migrates ventrolaterally toward it. Thus is explained the adult position of the nucleus of the facial nerve, not far from the spinal tract of the trigeminal nerve and near the rostral end of the nucleus of the tractus solitarius.

Nuclei of Origin and Terminal Nuclei.—The efferent nuclei all have this in common, that the axons, which take origin from their constituent cells, leave

the brain through the efferent roots of the cranial nerves. Hence they may all be included under the term *nuclei of origin*. On the other hand, the afferent fibers of the cerebrospinal nerves have their cells of origin located outside the central nervous system and, with the exception of the first two cranial nerves, in the cerebrospinal ganglia. These fibers enter the central nervous system and

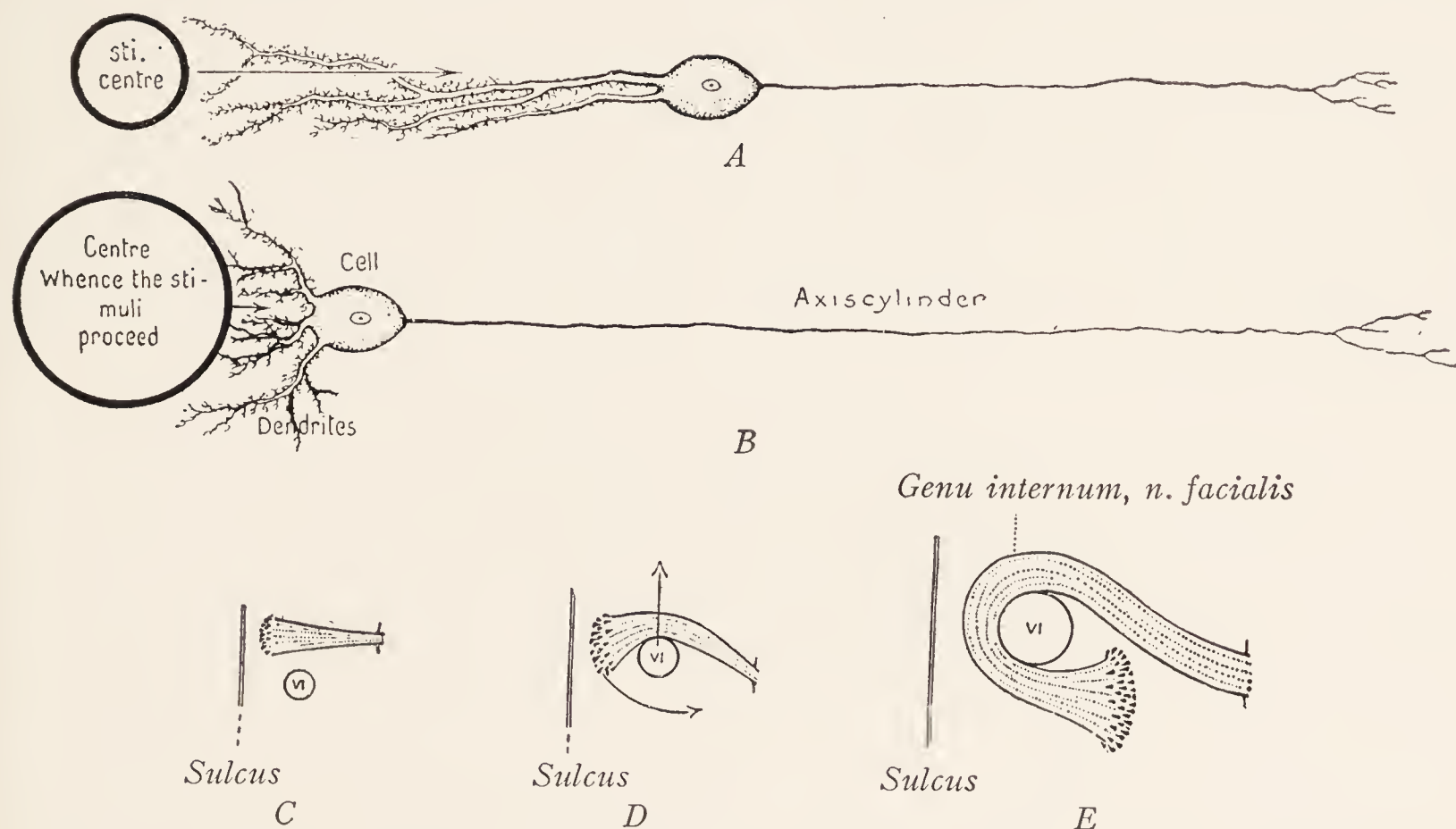

Fig. 128.—A, B, Diagrams to illustrate the principle of neurobiotaxis. The dendrites grow out toward the center of stimulation and the cell body shifts in the same direction. The axis-cylinder grows away from the center of stimulation (Kappers). C, D, E, Diagrams illustrating three stages in the development of the genu of the facial nerve, the youngest, C, corresponding to the 10 mm. embryo, and the oldest, E, the new-born child. The relative position of the nucleus of n. abducens is represented in outline; *Sulcus*, sulcus medianus fossæ rhomboideæ. (Streeter in Keibel and Mall's Embryology.)

end by entering into synaptic relations with sensory neurons of the second order located in *terminal nuclei*. These are classified according to the function of the fibers which end in them as *visceral afferent* and *somatic afferent nuclei*.

THE VISCERAL AFFERENT COLUMN

All of the visceral afferent fibers of the cranial nerves, except those of the first pair, are contained in the facial, glossopharyngeal, and vagus nerves. These include: (1) the fibers from the taste buds, which, since they mediate the special sense of taste, may be called *special visceral afferent fibers*; as well as (2) others from the posterior part of the tongue, and from the pharynx, larynx, trachea, esophagus, and thoracic and abdominal viscera, which are known as *general visceral afferent fibers*. The majority of the taste fibers run through the seventh (via the chorda tympani and lingual) and ninth nerves, but a few reach the epiglottis by way of the tenth (Cushing, 1903; Wilson, 1905—Fig. 129). All of these general and special visceral afferent fibers, whether contained in the

seventh, ninth, or tenth nerves, enter the *tractus solitarius*, within which they descend for varying distances (Fig. 120, yellow). They terminate in a column of nerve-cells, which in part surround the tract and in part are scattered among its fibers. This is known as the *nucleus of the tractus solitarius* (Figs. 121, 127, 130). It is a long slender nucleus, which is best developed at the level of the superficial origin of the vagus nerve, where it lies lateral to the dorsal motor nucleus of that nerve and some little distance below the floor of the fourth ventricle (Figs. 101, 103, 330–334, sol). The fibers from the seventh and ninth nerves terminate in the rostral portion of the nucleus, which is, therefore, the part especially concerned with the sense of taste, while those from the vagus end in the caudal part. Some of these vagus fibers after undergoing a partial decussation terminate in a cell mass, the commissural nucleus, which lies dorsal

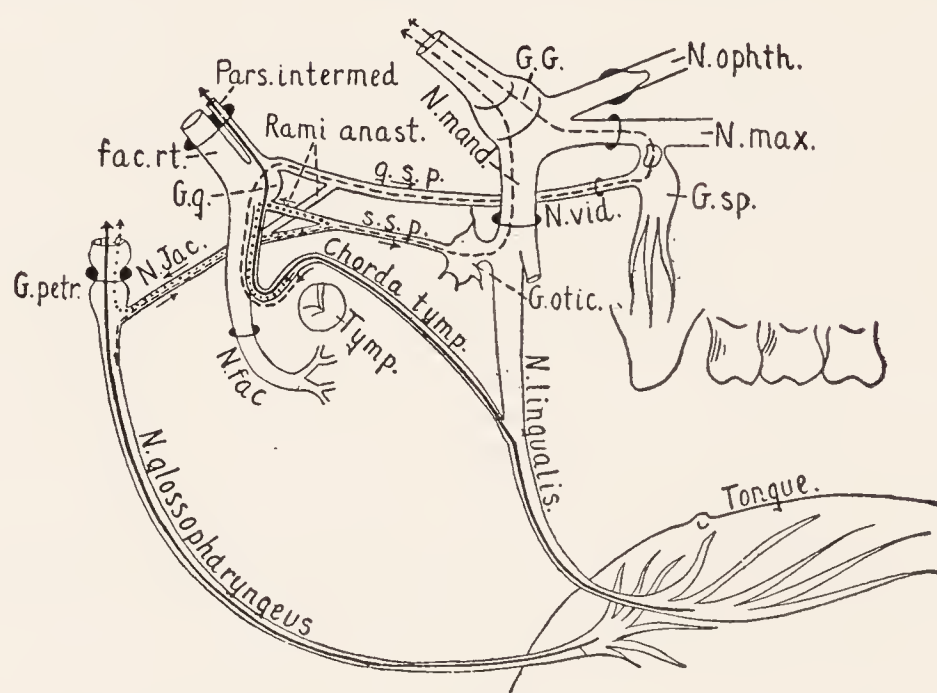

Fig. 129.—Diagram of the trigeminal, facial, and glossopharyngeal nerves showing the course of the taste fibers in solid black lines. The broken and dotted lines indicate the course which, according to certain investigators, some of the taste fibers are supposed to take: *G. G.*, Gasserian ganglion; *G. g.*, geniculate ganglion; *G. sp.*, sphenopalatine ganglion; *g.s.p.*, great superficial petrosal nerve; *N. Jac.*, the tympanic nerve of Jacobson; *N. vid.*, vidian nerve; *s.s.p.*, small superficial petrosal nerve. (Cushing.)

to the central canal in the closed part of the medulla and unites the nucleus of the tractus solitarius on one side with the corresponding nucleus on the other side (Figs. 121, 327, 328, com).

The **secondary afferent paths** from the nucleus of the tractus solitarius are not well defined. Since gustatory impulses arouse sensations of taste and the afferent impulses from the viscera may be vaguely represented in consciousness, there must be a secondary visceral afferent path, but we know very little about its location. Allen (1923) has presented evidence indicating that it may be included in the medial lemniscus.¹ The fibers arising from the nucleus of the tractus solitarius enter the reticular formation, and it is probable that a

¹Kohnstamm and Hindelang (1910) and von Monakow (1913) have described a secondary visceral afferent path which arises from the gray matter in and around the tractus solitarius and terminates in the thalamus.

majority of them are distributed to the visceral motor nuclei of the medulla oblongata, including the nucleus ambiguus and the dorsal motor nucleus of the vagus. In this way arcs are established for a large and important group of visceral reflexes. Some of these fibers (or associated fibers arising in the adjacent reticular formation) descend to the spinal cord and may play an important part in the reflex control of respiration and in initiating reflex coughing and vomiting (Figs. 245, 246).

THE GENERAL SOMATIC AFFERENT NUCLEI

The general somatic afferent nuclei receive fibers from the skin and ectodermal mucous membrane of the head by way of the *trigeminal nerve*. These have their cells of origin in the semilunar ganglion. Within the pons many of them

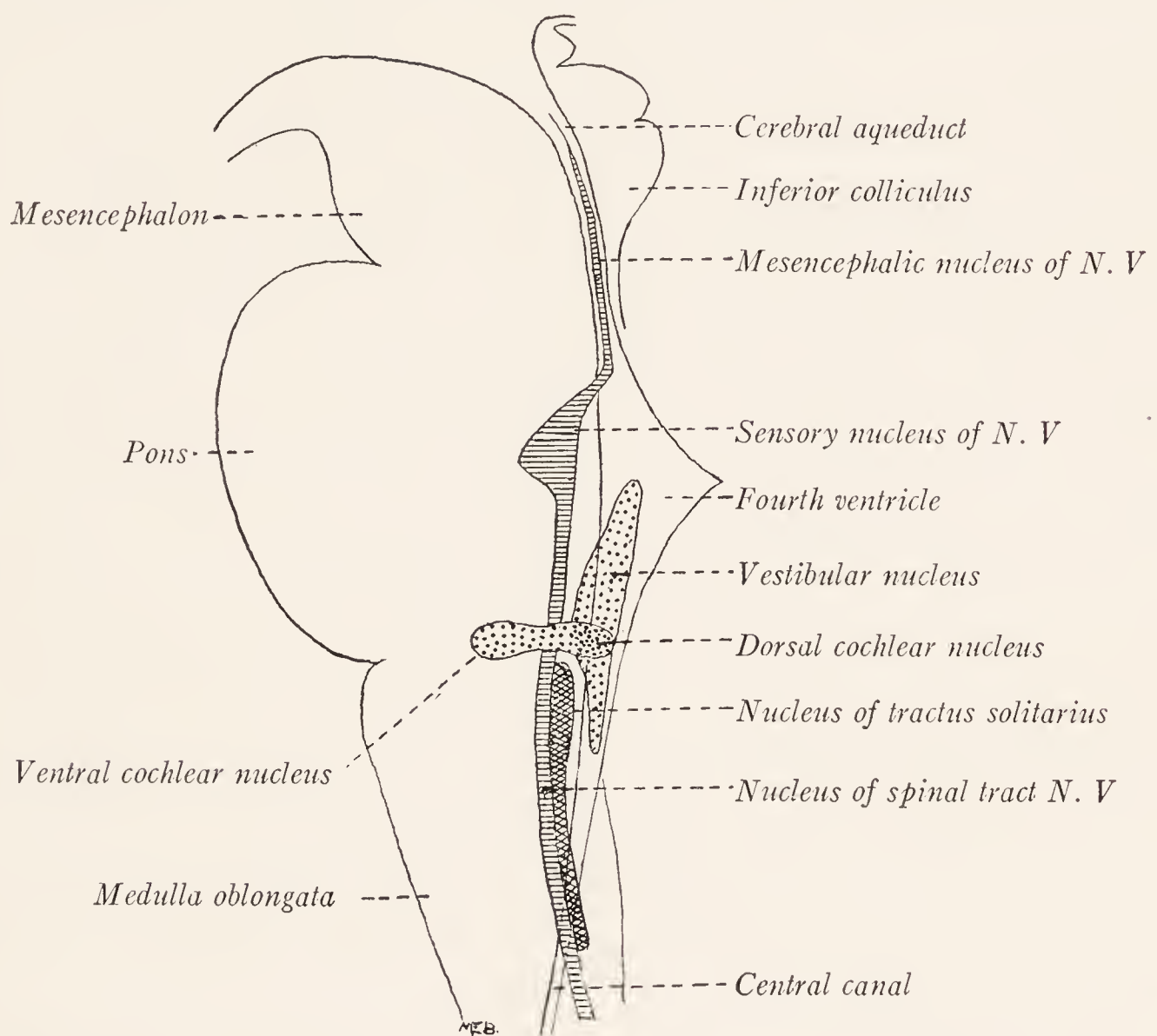

Fig. 130.—Sensory nuclei projected upon a median sagittal section of the human brain stem. Horizontal lines, general somatic sensory nuclei; cross-hatching, visceral sensory nucleus; stipple, special somatic sensory nuclei.

divide into short ascending and long descending branches (Fig. 131). The ascending branches terminate in the *main sensory nucleus*; the descending branches run through the spinal tract and terminate in the *nucleus of the spinal tract of the trigeminal nerve*. Windle (1926) has shown that some of the fibers do not bifurcate, but descend entire into the spinal tract. Since these nuclei receive sensory fibers from the skin and ectodermal mucous membrane of the head, they

are *exteroceptive* in function. The spinal tract and its nucleus also receive a few cutaneous afferent fibers through the glossopharyngeal and vagus nerves from the skin of the external ear (Fig. 120).

The *main sensory nucleus of the trigeminal nerve* is located at the level of the middle of the pons in the lateral part of the reticular formation some distance from the floor of the fourth ventricle (Figs. 110, 121, 130). The *spinal nucleus*, with which it is continuous, at first lies deeply under cover of the restiform body; but when it is traced caudally it approaches the surface and, covered by the spinal tract, forms the tuberculum cinereum (Figs. 99, 103). It finally becomes continuous with the substantia gelatinosa Rolandi of the spinal cord. Thus we have a *continuous column* of gray matter extending from the sacral portion of the spinal cord into the brain stem and ending abruptly in an enlargement, the main sensory nucleus of the trigeminal nerve (Figs. 324–342, sp v and sen v). This entire column receives afferent fibers from the skin and belongs to the *exteroceptive* portion of the *somatic afferent* division of the nervous system. Pain and temperature sensations from the trigeminal area are mediated exclusively by the spinal tract and its nucleus. Probably both the main sensory and the spinal nuclei are concerned in tactile sensibility. (Case VIII, p. 470.) (Gerard, 1923; Sjöqvist, 1938.)

Secondary Afferent Paths.—From the cells of the main sensory and spinal nuclei of the trigeminal nerve arise fibers which enter the reticular formation and are there grouped into longitudinal bundles from which collaterals are given off to the motor nuclei of the brain stem (Fig. 131). There are at least two such longitudinal bundles in each lateral half of the brain. The *ventral secondary afferent path of the trigeminal nerve* consists for the most part of crossed fibers and is located in the ventral part of the reticular formation, close to the spinothalamic tract in the medulla, and dorsal to the medial lemniscus in the pons and mesencephalon (Fig. 132). It is composed in large part of long fibers which reach the thalamus. The *dorsal secondary afferent path of the trigeminal nerve* consists chiefly of uncrossed fibers and lies not far from the floor of the fourth ventricle and the central gray matter of the cerebral aqueduct. It consists in considerable part of short fibers (Cajal, 1911; Wallenberg, 1905; Economo, 1911; Dejerine, 1914).

The **proprioceptive nuclei** of the cranial nerves are not well known. They have to do with afferent impulses arising in the muscles of mastication and in the extrinsic muscles of the eye. Johnston (1909) has shown that the large unipolar cells of the *mesencephalic nucleus of the fifth nerve* which give rise to the fibers of the mesencephalic root of that nerve, are probably sensory in function. Willems (1911) and Allen (1919) believe that these are sensory fibers to the muscles of mastication. If this interpretation is correct we are presented with an exception to the rule that the afferent fibers of the cerebrospinal nerves take origin from cells located outside the cerebrospinal axis. This nucleus lies in the lateral wall of the rostral portion of the fourth ventricle and in the

lateral part of the gray matter surrounding the cerebral aqueduct (Figs. 114, 121, 130, 342–347, mes v). The origin and termination of the afferent fibers

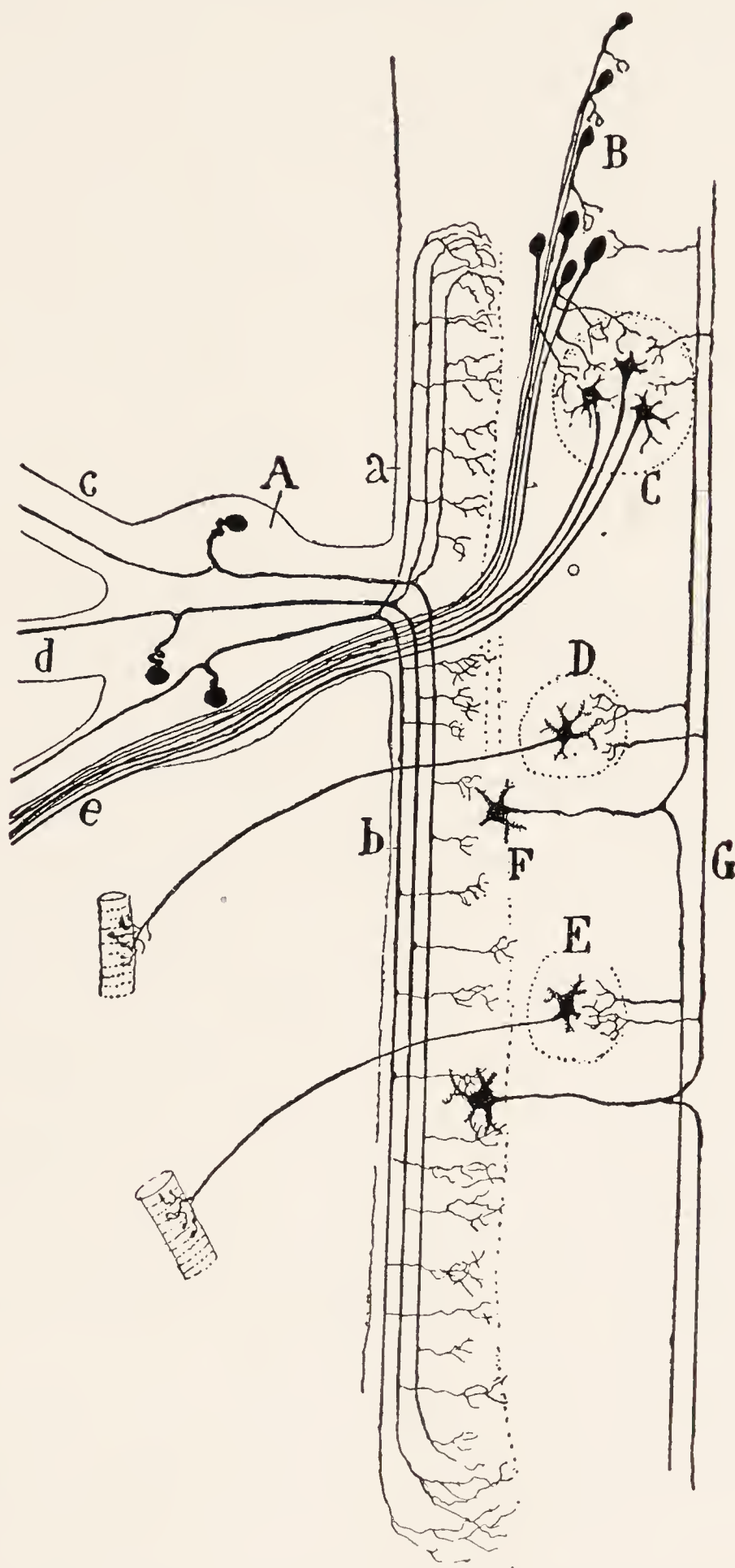

Fig. 131.—Diagram of the nuclei and central connections of the trigeminal nerve: *A*, Semilunar ganglion; *B*, mesencephalic nucleus, N. V.; *C*, motor nucleus, N. V.; *D*, motor nucleus, N. VII; *E*, motor nucleus, N. XII; *F*, nucleus of the spinal tract of N. V.; *G*, sensory fibers of the second order of the trigeminal path: *a*, ascending and *b*, descending branches of the sensory fibers, N. V.; *c*, ophthalmic nerve; *d*, maxillary nerve; *e*, mandibular nerve. (Cajal.)

for the extrinsic muscles of the eye are unknown, although we know that such afferent fibers are present in the oculomotor, trochlear, and abducens nerves.

Tozer and Sherrington found that the sensory fibers supplying the extrinsic ocular muscles degenerate along with their neuromuscular and neurotendinous endings after section of the oculomotor, trochlear, and abducens nerves. Clumps of ganglion cells have been found along the course of these nerves, but their number is inconstant and it is not certain that they give origin to proprioceptive fibers. Perhaps these come from the mesencephalic

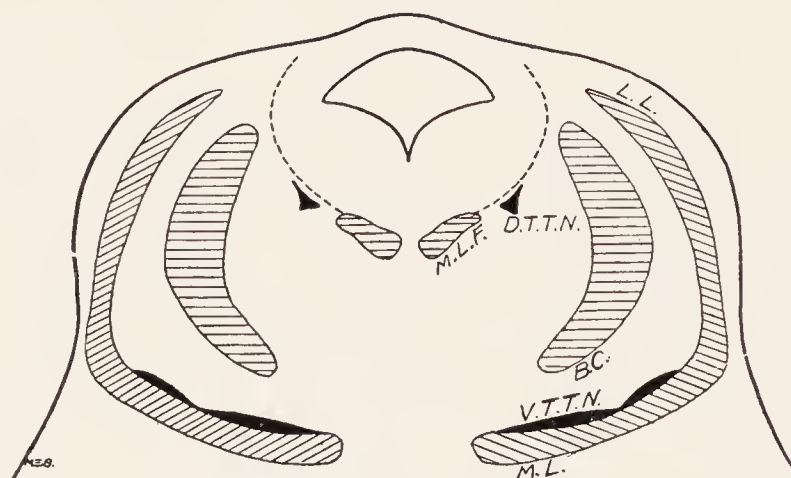

Fig. 132.—Diagram to show the location of the secondary sensory tracts of the trigeminal nerve (solid black) in the tegmental portion of the rostral part of the pons: *B.C.*, Brachium conjunctivum; *D.T.T.N.*, dorsal secondary sensory tract of the trigeminal nerve; *L.L.*, lateral lemniscus; *M.L.*, medial lemniscus; *M.L.F.*, medial longitudinal fasciculus; *V.T.T.N.*, ventral secondary sensory tract of trigeminal nerve.

nucleus of the fifth nerve or some other similar nucleus in the brain stem. The cells in the mesencephalic nucleus of the trigeminal have in Nissl preparations an appearance very similar to that of the proprioceptive cells of the spinal ganglia, but the cells found scattered along the third, fourth, and sixth nerves have quite a different arrangement of Nissl granules (Clark, 1926).

SPECIAL SOMATIC AFFERENT NUCLEI

The special somatic afferent nuclei are associated with the acoustic nerve, which is composed of two divisions. One part, the *cochlear nerve*, conveys impulses aroused by sound waves reaching the cochlea through the outer ear and tympanic cavity. Since it responds to stimuli from without, the cochlear apparatus subserves *exteroceptive* functions. The *vestibular nerve*, on the other hand, conveys impulses from the semicircular canals of the ear. These are important *proprioceptive* sense organs and give information concerning the movements and posture of the head.

The **cochlear nuclei** are the terminal nuclei of the cochlear nerve, the fibers of which take origin in the *spiral ganglion of the cochlea*. This is composed of bipolar cells, each having a short peripheral and a longer central process (Fig. 133). The peripheral process terminates in the *spiral organ* of Corti. The central process is directed toward the brain in the cochlear nerve. These central fibers terminate in two masses of gray matter, located on the restiform body near the point where the latter turns dorsally into the cerebellum (Figs. 107, 121, 130, 334–337, dc and vc). One of these masses, the *dorsal cochlear nucleus*, is placed on the dorsolateral aspect of the restiform body and produces a prominent elevation on the surface of the brain (Fig. 91). The other, known as the *ventral cochlear nucleus*, is in contact with the ventrolateral aspect of the restiform body.

Secondary Auditory Path.—From the cells of the ventral cochlear nucleus arise fibers which stream medialward in the ventral part of the pars dorsalis pontis and form the *trapezoid body* (Figs. 108, 134). The fibers cross the median plane and on reaching the lateral border of the opposite superior olivary nucleus turn rostrally as a compact bundle known as the *lateral lemniscus* (Figs. 110, 112, 114). Some of the fibers of the trapezoid body end in the *superior olivary nuclei* and in the *nuclei of the trapezoid body*, while others give off collaterals to these nuclear masses. Some of the fibers arising in these nuclei, especially in the nuclei of the trapezoid body, join in the formation of the lateral lemniscus; but according to Cajal (1909) a majority of the fibers from the superior olivary nucleus belong to short reflex pathways in the reticular formation connecting

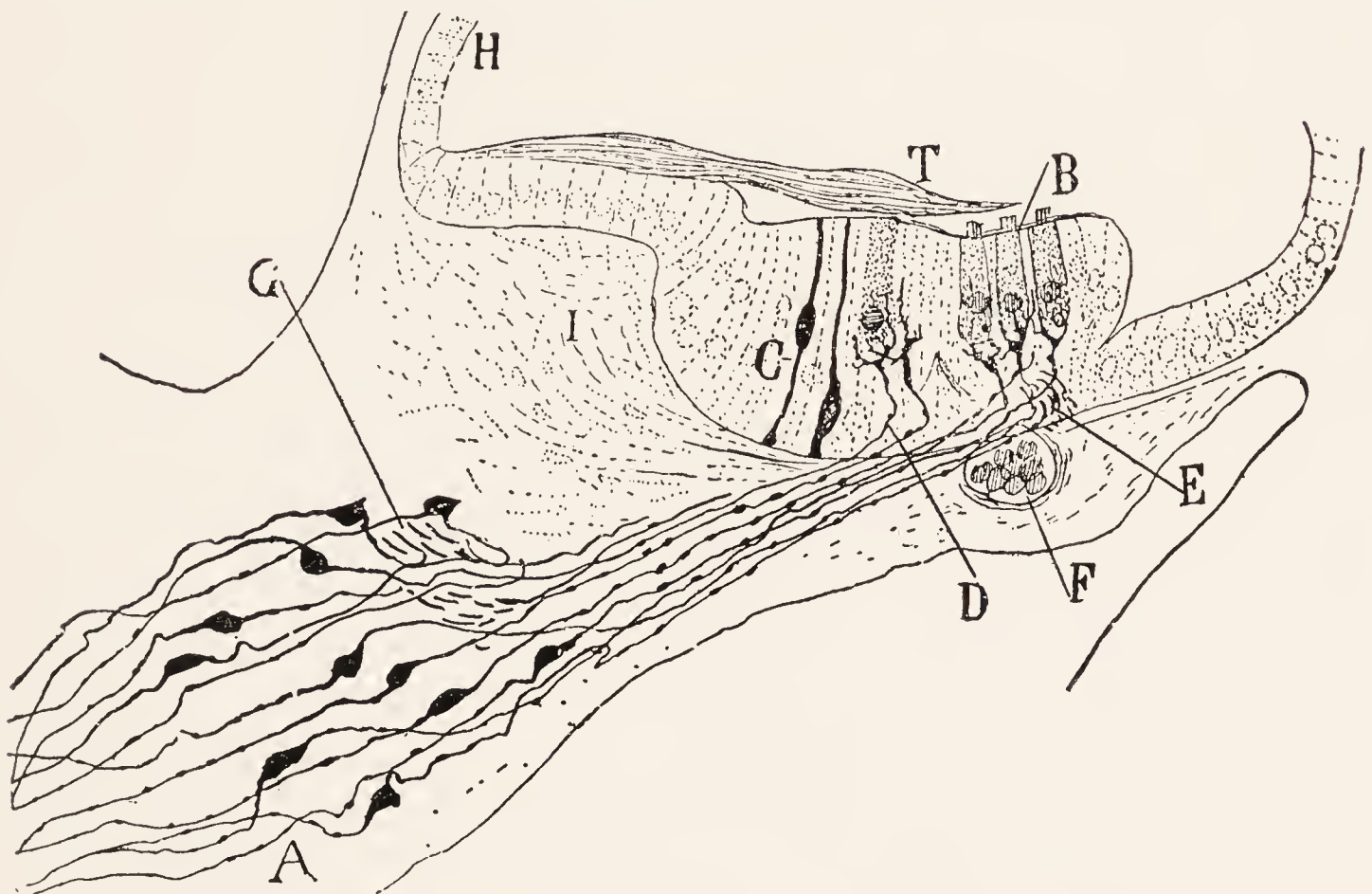

Fig. 133.—Section of the spiral ganglion and organ of Corti of the mouse: *A*, Bipolar cells of the spiral ganglion; *B*, outer hair cells; *C*, sustentacular cells; *D*, terminal arborization of the peripheral branch of a bipolar cell about an inner hair cell; *T*, tectorial membrane. Golgi method. (Cajal.)

the cochlear nerve with the nuclei of the motor nerves of the head and neck. An important group of these fibers runs through the peduncle of the superior olive to the abducens nucleus. Fibers arising in the dorsal cochlear nucleus, and possibly also some from the ventral cochlear nucleus, sweep over the dorsal surface of the restiform body and then run beneath the floor of the fourth ventricle to the midline. On reaching the median plane these fibers decussate, sink into the reticular formation, and join the trapezoid body or lateral lemniscus of the opposite side. Some fibers of the secondary auditory path probably fail to cross, since clinical experience and evidence based on animal experiments tend to show that a part of the fibers in the lateral lemniscus represent an uncrossed path from the cochlear nuclei of the same side (Kreidl, 1914).

As the *lateral lemniscus* ascends in the reticular formation of the pons, there are scattered among its fibers many nerve-cells which together constitute the *nucleus of the lateral lemniscus*. To these cells it gives off collaterals and possibly also terminal branches, and from them it is said to receive additional fibers. But according to Cajal the axons arising here do not ascend in the lateral lemniscus, but are directed medially into the reticular formation.

On reaching the mesencephalon the *lateral lemniscus* terminates in part in the *inferior colliculus*, but also sends branches and direct fibers by way of the inferior quadrigeminal brachium to the *medial geniculate body*. While the me-

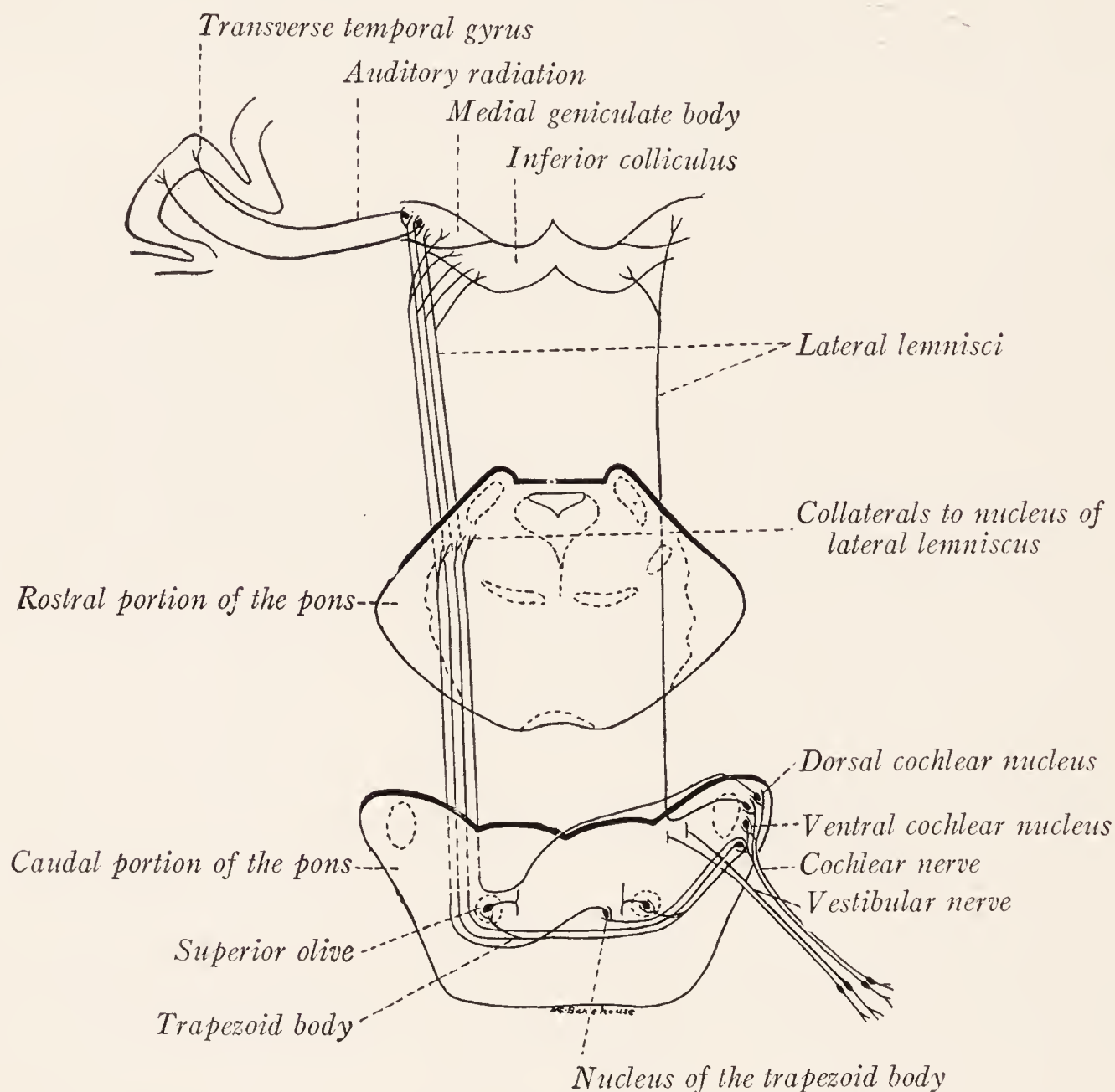

Fig. 134.—Diagram of the auditory pathway. (Based on the researches of Cajal and Kreidl.)

dial geniculate body is a way-station on the auditory path to the cerebral cortex, the inferior colliculus serves as a center for reflexes in response to sound.

The Vestibular Nuclei.—The fibers of the vestibular nerve take origin from the bipolar cells of the *vestibular ganglion* located in the internal auditory meatus (Fig. 135). The cochlear and vestibular divisions of the acoustic nerve separate at the ventral border of the restiform body. Here the vestibular nerve penetrates into the brain, passing between the restiform body and the spinal tract of the trigeminal nerve toward the area acustica of the rhomboid fossa. Under cover of the area acustica the fibers divide into short ascending and

longer descending branches (Figs. 134, 136). There may be enumerated five cellular masses within which these fibers terminate, namely: (1) the *medial* or *principal nucleus*, (2) the *descending* or *spinal nucleus*, (3) the *superior nucleus* of Bechterew, (4) the *lateral nucleus* of Deiters, and (5) the *cerebellum* (Figs. 130, 136).

The *medial, principal, or dorsal vestibular nucleus* is very large. It lies subjacent to the major portion of the area acustica and belongs, therefore, to both

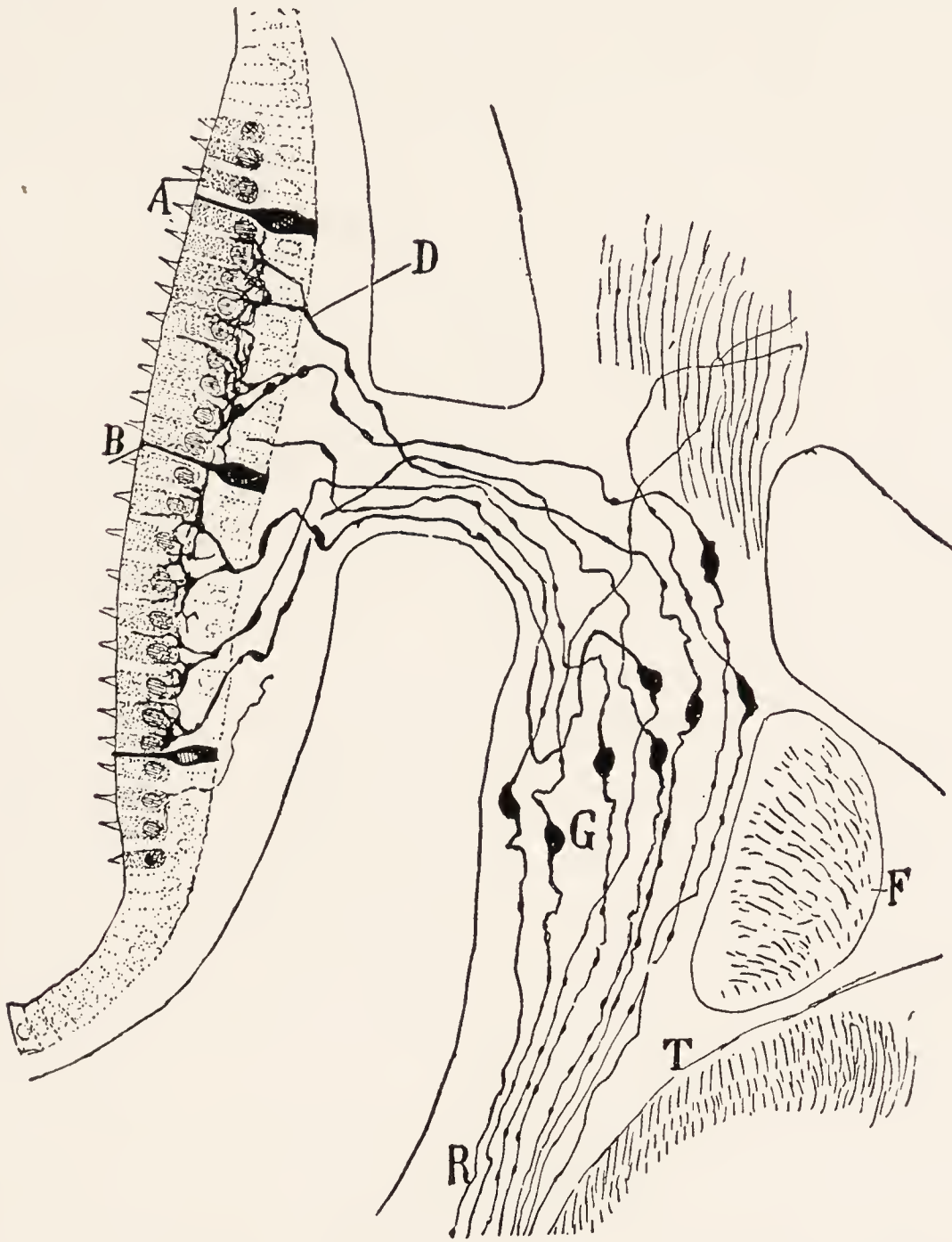

Fig. 135.—The vestibular ganglion and the termination of the peripheral branches of its bipolar cells in a macula acustica: *A*, Hair cells and *B*, sustentacular cells of the macula; *D*, terminal arborization of the peripheral branches of the bipolar cells of the vestibular ganglion (*G*) about the hair cells of the macula; *F*, facial nerve; *R*, central branches of the bipolar cells directed toward the medulla oblongata, *T*. Mouse. Golgi method. (Cajal.)

the pons and the medulla oblongata (Figs. 89, 103, 107, 331–336, m ve). It can be followed in serial sections as far as the rostral extremity of the nucleus gracilis. The gray matter, associated with the descending branches from the vestibular nerve, lies on the medial side of the restiform body, and constitutes the *spinal* or *descending vestibular nucleus* (Figs. 324, 325, sp ve). The *lateral vestibular nucleus* of Deiters is situated along the course of the vestibular nerve within the pons and also at the point where the vestibular nerve-fibers begin

to branch close to the restiform body (Figs. 107, 336–339, 1 ve). It is composed of large multipolar cells. Directly continuous with the medial and lateral nuclei is a mass of medium-sized cells, the *superior vestibular nucleus* of Bechterew, located in the floor and lateral wall of the fourth ventricle at the level of the abducens nucleus and extending rostrally as far as the caudal border of the main sensory nucleus of the trigeminal nerve (Figs. 108, 338–341, sup ve) (Weed, 1914).

Some of the ascending branches of the vestibular nerve run to the cerebellum. These are joined by cerebellopetal fibers arising in the superior vestibular nucleus and probably also by some from the lateral vestibular nucleus.

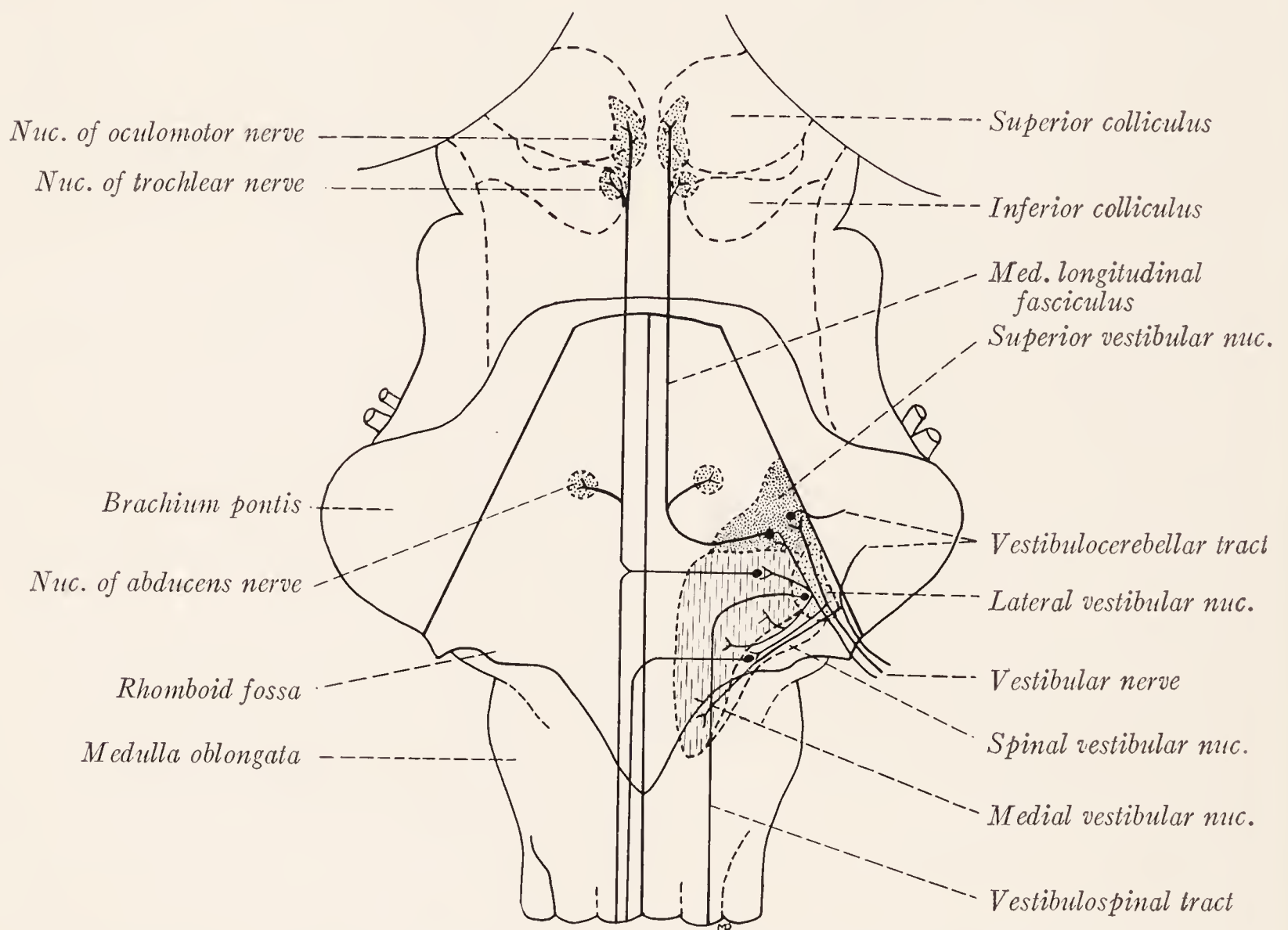

Fig. 136.—Diagram of the nuclei and central connections of the vestibular nerve.

Together these ascending fibers form the *vestibulocerebellar fasciculus* which lies on the medial side of the restiform body (Figs. 136, 108).

Secondary Vestibular Paths.—Besides the fibers to the cerebellum mentioned in the preceding paragraph two important tracts of fibers take origin in the vestibular nuclei. One of these was encountered in the study of the *medial longitudinal bundle*. Cells in the superior, spinal, and medial vestibular nuclei give rise to fibers which run to the medial longitudinal fascicle, and through it reach the motor nuclei of the ocular muscles (Fig. 136). In this way there is established an arc, which makes possible the reflex response of the eye muscles to afferent impulses arising in the vestibule and semicircular canals of the ear.

The other bundle was considered in connection with the spinal cord as the *vestibulospinal tract*, the fibers of which take origin from the cells of the lateral nucleus and descend into the anterior funiculus of the same side of the cord. These fibers serve to place the primary motor neurons of the spinal cord under the reflex control of the vestibular apparatus. No tract to the thalamus is known. This is in keeping with the fact that ordinarily the activities of the vestibular apparatus are not clearly represented in consciousness.

The course of the secondary vestibular fibers in the medial longitudinal fasciculus has been investigated in recent years by Gray (1926), Rasmussen (1932) and Buchanan (1937) with results which are on the whole concordant. Figure 136 presents the origin and course of those fibers concerning which at least two of these authors are in agreement. From the superior vestibular nucleus fibers ascend in the fasciculus of the same side. From the medial nucleus fibers cross the midline and divide into ascending and descending branches in the fasciculus of the opposite side. From the descending nucleus fibers cross and run downward in the opposite fasciculus.

SUMMARY OF THE ORIGIN, COMPOSITION, AND CONNECTIONS OF THE CRANIAL NERVES

The olfactory and optic nerves and the nervus terminalis, which have not yet been considered in detail, have been included in this summary for the sake of completeness.

The **nervus terminalis** is a recently discovered nerve which arises from the cerebral hemisphere in the region of the medial olfactory tract or stria. It is closely associated with the olfactory nerve and its fibers run to the nasal septum (Fig. 9). The origin, termination, and function of its component fibers are not yet understood (McKibben, 1911; Huber and Guild, 1913; McCotter, 1913; Johnston, 1914; Brookover, 1914, 1917; Larsell, 1918, 1919). Since it was unknown at the time the cranial nerves were first enumerated, it bears no numerical designation.

I. Olfactory Nerve.—Superficial origin from the olfactory bulb in the form of a number of fine fila which separately pass through the openings in the cribriform plate. It is composed of special visceral afferent fibers with cells of origin in the olfactory mucous membrane. The fibers terminate in the glomeruli of the olfactory bulb.

II. Optic Nerve.—Not a true nerve; but both from the standpoint of its structure and development, a fiber tract of the brain. Superficial origin, from the optic chiasma, or after partial decussation, from the lateral geniculate body, and superior colliculus. Component fibers: special somatic afferent—exteroceptive; origin, ganglion cells of the retina; terminations in the lateral geniculate body, and superior colliculus. The fibers from the nasal half of each retina cross in the optic chiasma.¹

¹ It has been demonstrated by Arey that there are also efferent fibers in the optic nerves of fishes which control the movement of the retinal elements in response to light, Jour. Comp. Neur., vol. 26, p. 213.

III. Oculomotor Nerve.—Superficial origin from the oculomotor sulcus on the medial aspect of the cerebral peduncle. Composition:

1. *Somatic Efferent Fibers.*—Cells of origin in the oculomotor nucleus of the same and to a less extent of the opposite side (Fig. 120). Termination in the extrinsic muscles of the eye except the superior oblique and the lateral rectus.

2. *General Visceral Efferent Fibers.*—Cells of origin in the Edinger-Westphal nucleus. Termination in the ciliary ganglion, from the cells of which post-ganglionic fibers run to the intrinsic muscles of the eye.

3. *General Somatic Afferent Fibers.*—Proprioceptive fibers for the eye muscles.

IV. Trochlear Nerve.—Superficial origin, from the anterior medullary velum. Composition (Fig. 120):

1. *Somatic Efferent Fibers.*—Cells of origin in the trochlear nucleus; decussation in the anterior medullary velum; termination in the superior oblique muscle of the eye.

2. *General Somatic Afferent Fibers.*—Proprioceptive fibers for the superior oblique muscle.

V. Trigeminal Nerve.—Superficial origin from the lateral aspect of the middle of the pons by two roots: the portio major or sensory root and the portio minor or motor root. Composition (Fig. 120):

1. *General Somatic Afferent Fibers.*—A, Exteroceptive—Cells of origin in the semilunar ganglion (Gasserii), chiefly unipolar with T-shaped axons, peripheral branches to skin and mucous membrane of the head, central branches by way of the portio major to the brain. Termination in the main sensory nucleus and nucleus of the spinal tract of the trigeminal nerve.

2. *General Somatic Afferent Fibers.*—B, Proprioceptive—Cells of origin probably located in the mesencephalic nucleus of the fifth nerve. Fibers by way of the portio minor, distributed as sensory fibers to the muscles of mastication.

3. *Special Visceral Efferent Fibers.*—Cells of origin in the motor nucleus of the fifth nerve. Fibers by way of the portio minor and the mandibular nerve to the muscles of mastication.

VI. Abducens Nerve.—Superficial origin from the lower border of the pons just rostral to the pyramid. Composition:

1. *Somatic Efferent Fibers.*—Cells of origin in the abducens nucleus; termination in the lateral rectus muscle of the eye.

2. *General Somatic Afferent Fibers.*—Proprioceptive fibers for the lateral rectus muscle.

VII. Facial Nerve and Nervus Intermedius.—Superficial origin from the lateral part of the lower border of the pons separated from the flocculus by the eighth nerve. Composition (Fig. 120):

1. *General Visceral Afferent Fibers.*—Cells of origin in the ganglion geniculi. The peripheral branches run through the branches of the facial nerve, supplying deep sensibility to the face. The central branches run by way of the nervus intermedius to the tractus solitarius and end in the nucleus of that tract.

2. *Special Visceral Afferent Fibers*.—Cells of origin in the ganglion geniculi. The peripheral branches run by way of the chorda tympani and lingual nerves to the taste buds of the anterior two-thirds of the tongue. The central branches run by way of the nervus intermedius to the tractus solitarius and end in the nucleus of that tract. It is probable that the taste fibers terminate in the rostral part of this nucleus.

3. *General Visceral Efferent Fibers*.—Cells of origin in the nucleus salivatorius superior. These fibers run by way of the nervus intermedius, facial nerve, chorda tympani, and lingual nerve to the submaxillary ganglion for the innervation of the submaxillary and sublingual salivary glands.

4. *Special Visceral Efferent Fibers*.—Cells of origin in the motor nucleus of the facial nerve. These fibers run by way of the facial nerve to end in the superficial musculature of the face and scalp, and in the platysma, posterior belly of the digastric, and stylohyoid muscles.

VIII. Acoustic Nerve.—Superficial origin from the lateral part of the lower border of the pons near the flocculus. Consists of two separate parts known as the vestibular and cochlear nerves.

The Vestibular Nerve.—The component fibers belong to the *special somatic afferent* group and are proprioceptive. Cells of origin, in the vestibular ganglion, are bipolar. Their peripheral branches run to the semicircular canals, utricle and saccule. Their central branches terminate in the medial, lateral, superior, and spinal vestibular nuclei. Some of them run without interruption to the cerebellum.

The Cochlear Nerve.—The component fibers belong to the *special somatic afferent* group and are exteroceptive. Cells of origin, in the spiral ganglion of the cochlea, are bipolar. Their peripheral branches end in the spiral organ of Corti. Their central branches terminate in the ventral and dorsal cochlear nuclei.

IX. The Glossopharyngeal Nerve.—Superficial origin, from the rostral end of the posterior lateral sulcus of the medulla oblongata in line with the tenth and eleventh nerves. Composition (Fig. 120):

1. *General Visceral Afferent Fibers*.—Cells of origin in the ganglion petrosum, peripheral branches form the general sensory fibers to the pharynx and posterior third of the tongue, central branches run to the tractus solitarius and its nucleus.

2. *Special Visceral Afferent Fibers*.—Cells of origin in the ganglion petrosum, peripheral branches to the taste buds of the posterior third of the tongue, central branches to the tractus solitarius and its nucleus.

3. *General Visceral Efferent Fibers*.—Cells of origin in the inferior salivatory nucleus; fibers run to the otic ganglion, from the cells of which postganglionic fibers carry the impulses to the parotid gland.

4. *Special Visceral Efferent Fibers*.—Cells of origin in the nucleus ambiguus. Termination in the stylopharyngeus muscle.

X. Vagus Nerve.—Superficial origin from the rostral part of the posterior lateral sulcus of the medulla oblongata in line with the ninth and eleventh and just caudal to the ninth. Composition (Fig. 120):

1. *General Somatic Afferent Fibers*.—Cells of origin in the ganglion jugulare; peripheral branches to the skin of the external ear by way of the ramus auricularis; central branches to the spinal tract of the trigeminal nerve and its nucleus. According to Herrick, some of these fibers from the external ear run by way of the glossopharyngeal nerve also.

2. *General Visceral Afferent Fibers*.—Cells of origin in the ganglion nodosum; peripheral branches run as sensory fibers to the pharynx, larynx, trachea, esophagus, and the thoracic and abdominal viscera; central branches run to the tractus solitarius and terminate in its nucleus.

3. *Special Visceral Afferent Fibers*.—Cells of origin in the ganglion nodosum; peripheral branches to the taste buds of the epiglottis probably by way of the internal laryngeal nerve; central branches run to the tractus solitarius and terminate in its nucleus.

4. *General Visceral Efferent Fibers*.—Cells of origin in the dorsal motor nucleus of the vagus. Fibers run to the sympathetic ganglia of the vagal plexuses for the innervation of the thoracic and abdominal viscera.

5. *Special Visceral Efferent Fibers*.—Cells of origin in the nucleus ambiguus. Termination in the striated musculature of the pharynx and larynx.

It will be noted that the facial, glossopharyngeal and vagus nerves each contains general and special visceral afferent and general and special visceral efferent fibers.

XI. Accessory Nerve.—Superficial origin from the posterior lateral sulcus of the medulla oblongata caudal to the ninth and tenth and from the lateral aspect of the first five or six cervical segments of the spinal cord. Composition (Fig. 120):

1. *General Visceral Efferent Fibers*.—Cells of origin in the dorsal motor nucleus of the vagus. Fibers run in the bulbar rootlets and then by way of the internal ramus of the accessory to join the vagus, and end in the sympathetic plexuses, associated with the vagus nerve, for the innervation of thoracic and abdominal viscera.

2. *Special Visceral Efferent Fibers*.—These fall into two groups: A, fibers, whose cells of origin are located in the nucleus ambiguus, and which run by way of the internal ramus of the accessory to join the vagus and are distributed through it to the striated muscles of the pharynx and larynx; B, fibers, whose cells of origin lie in the lateral part of the anterior gray column of the first five or six cervical segments of the spinal cord, and which ascend in the spinal root of the accessory nerve and then run in its external ramus to end in the trapezius and the sternocleidomastoid muscles.

XII. Hypoglossal Nerve.—Superficial origin from the anterior lateral sulcus of the medulla between the pyramid and the olive. It is composed of somatic efferent fibers, whose cells of origin are located in the hypoglossal nucleus and whose termination is in the musculature of the tongue. According to Langworthy (1924) this nerve also carries the proprioceptive fibers for the tongue.

CHAPTER XIII

THE CEREBELLUM

DEVELOPMENT OF THE CEREBELLUM

THE dorsal border of the *alar lamina* occupies a lateral position in the rhombencephalon and, as a result of the development of the pontile flexure, acquires a V-shaped bend at the apex of which is the *lateral recess* of the fourth ventricle (Fig. 137, *A*). This dorsal border becomes everted and forms a prominent ridge known as the *rhombic lip*. From the portion of this ridge caudal to the

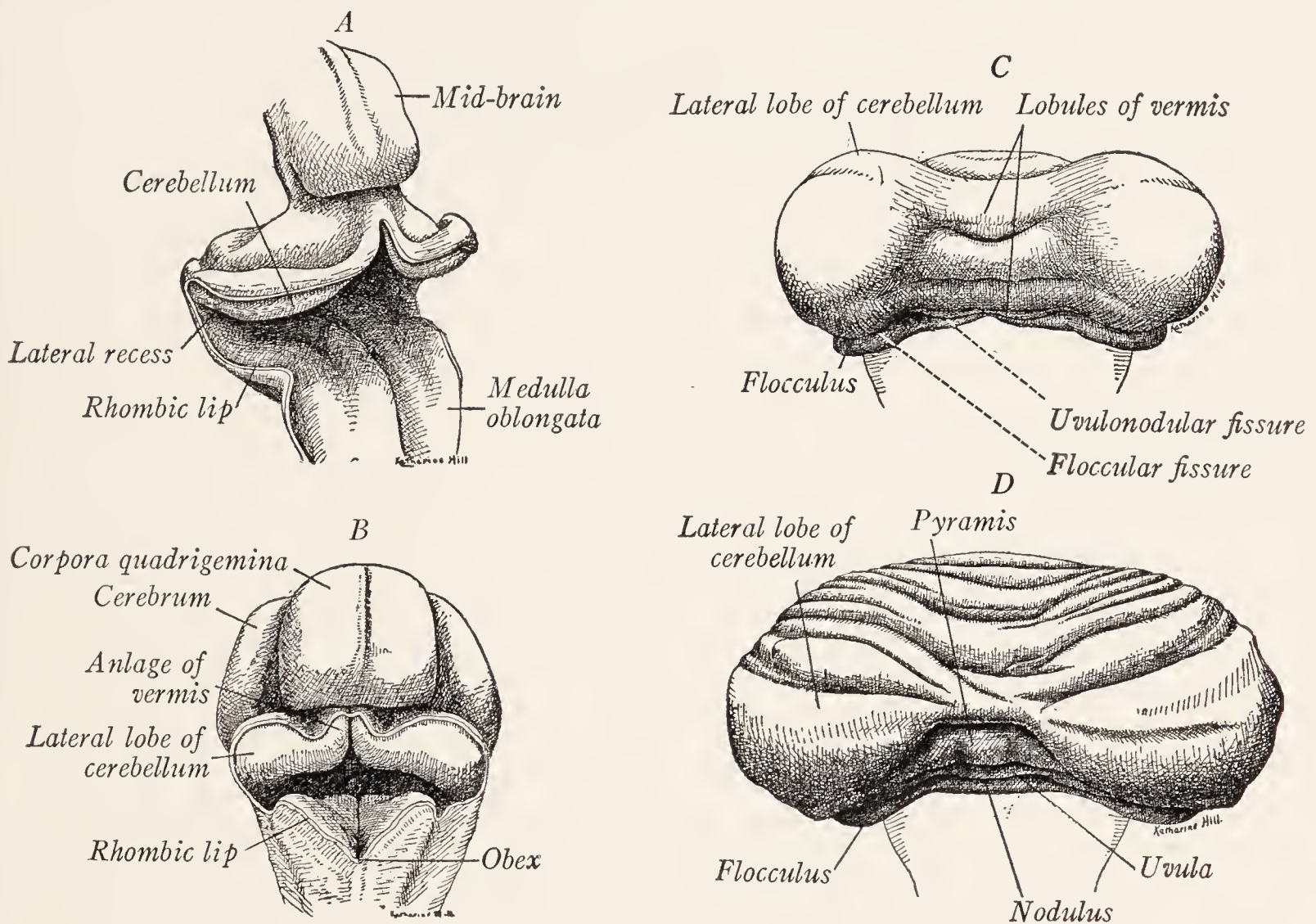

Fig. 137.—Dorsal view of four stages in the development of the cerebellum: *A*, of a 13.6 mm. embryo (His); *B*, of a 24 mm. embryo; *C*, of a 110 mm. fetus; *D*, of a 150 mm. fetus. (Pren-tiss and Arey.)

lateral recess develop the tænia of the fourth ventricle and the obex. At the level of the recess the fibers of the acoustic nerve reach the dorsal edge of the alar lamina, which, accordingly, undergoes development at this point into *vestibular* and *cochlear nuclei*. More rostrally it undergoes an excessive development, which is stimulated by the growth into it of afferent fibers from the vestibular nerve and of sensory fibers of the second order, bringing afferent

impulses from other sources, chiefly from the somatic musculature. This part of the alar lamina develops into the *cerebellum*. As the paired *cerebellar plates* increase in thickness during the second month of embryonic development, they bulge inward toward the ventricle and take up a transverse position (Fig. 137, B). As they increase in size they invade the roof plate and unite in the median plane forming a transverse bar above the fourth ventricle. The lateral extremities of this bar expand, and the entire structure assumes a dumb-bell shape, the lateral masses representing the future cerebellar hemispheres and the intermediate part the future vermis.

At the close of the third month transverse sulci begin to appear in the vermis. The first of these are the primary and the uvulonodular fissures. Other transverse fissures soon appear, due to the rapid expansion and resultant folding of the cortical layers.

The cerebellum differs from the other parts of the nervous system, which we have thus far studied in detail, in that the relative position of the gray and white matter is reversed. The gray substance forms a thin superficial layer, the *cerebellar cortex*, which covers a central white *medullary body* (corpus medullare). Originally the cerebellar plate is formed, like other parts of the neural tube, of an ependymal, a nuclear or mantle, and a cell-free marginal zone. The neuroblasts of the *mantle zone* take no part in the formation of the cortex, but become grouped in the internal nuclear masses of the cerebellum. The superficial or *marginal zone* is at first devoid of nuclei; the neuroblasts, from which the cerebellar cortex is differentiated, migrate into this zone from the rhombic lip. These developing neurons send their axons inward instead of outward as in the case of the spinal cord. These axons accumulate, along with others which enter the cerebellum from without, in the deep part of the marginal layer and form the central medullary body of the cerebellum, separating the developing cortex from the deep nuclear masses that are differentiating from the mantle layer (Dowd, 1929).

THE ANATOMY OF THE CEREBELLUM

It is customary to consider the cerebellum as composed of three parts: a small unpaired median portion, called the *vermis*, because superficially it resembles a worm bent on itself to form almost a complete circle; and two large lateral masses, the *cerebellar hemispheres*, which are connected with each other by the vermis (Figs. 138, 140). On the rostral aspect of the cerebellum the vermis forms a median ridge, not sharply marked off laterally from the hemispheres. This part has been called the *superior vermis*, and in contradistinction the remainder is known as the *inferior vermis*. The latter forms a prominent ridge, marked off from the hemisphere on either side by a well-defined sulcus. It lies in a deep groove between the hemispheres, known as the *vallecula*, within which the medulla oblongata is lodged. The hemispheres are also partially separated from each other by deep notches, the *incisuræ cerebelli*. The *anterior cerebellar*

notch is broad and deep; and as seen from above it is occupied by the brachia conjunctiva and the inferior colliculi of the corpora quadrigemina. The *posterior cerebellar notch* is smaller, and within it is lodged a fold of the dura mater, the *falx cerebelli*. The cerebellar cortex is folded to form long slender convolutions or *folia* separated by parallel sulci.

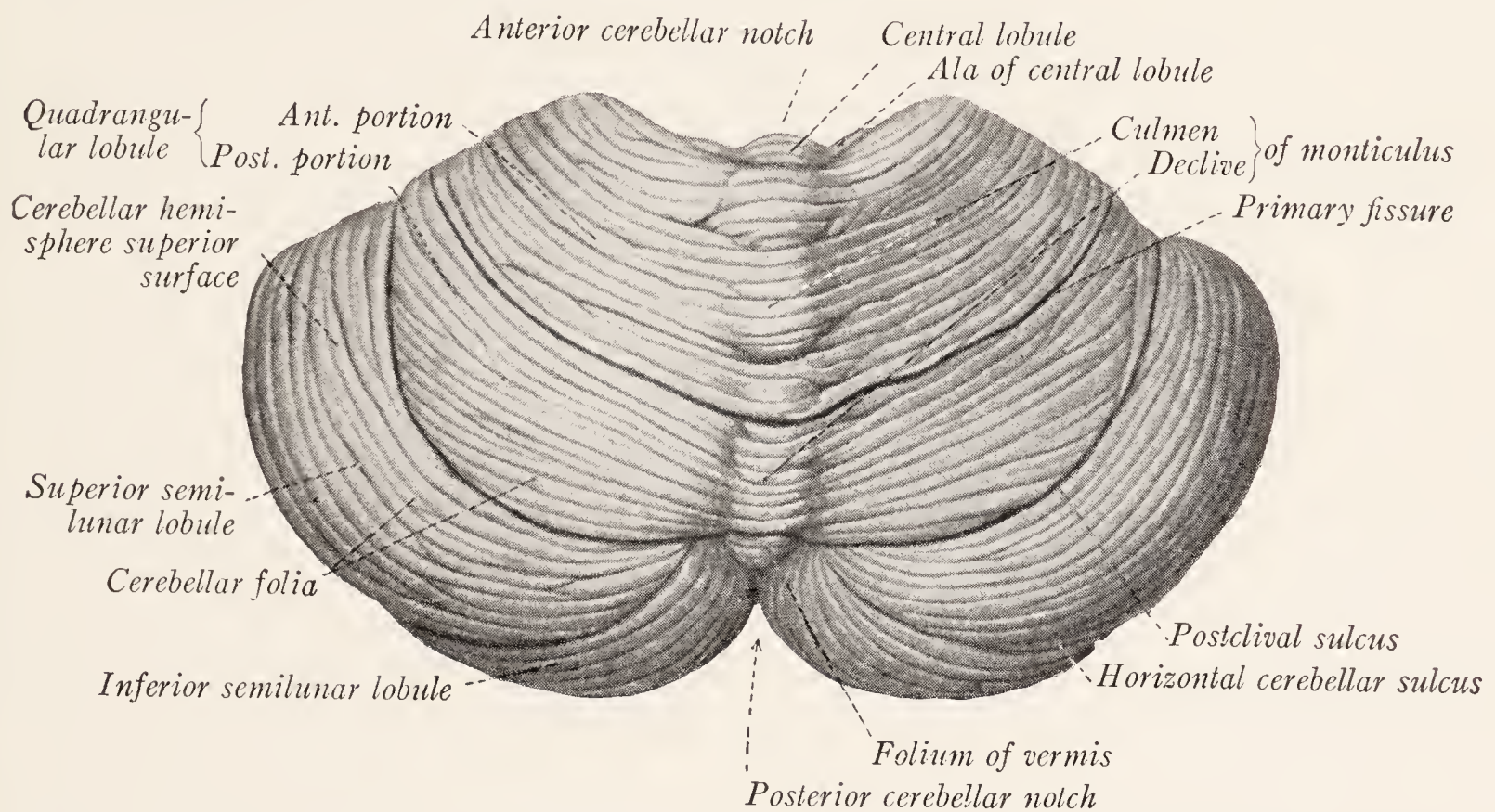

Fig. 138.—Dorsal view of the human cerebellum. (Modified from Sobotta-McMurrich.)

Although morphologically incorrect, the division of the cerebellum into vermis and hemispheres is simple and has the advantage of established usage. The names which have been applied in descriptive anatomy to the lobular subdivisions of the hemispheres are antiquated and meaningless, but for purposes of reference they have been retained in Figs. 138 and 140.

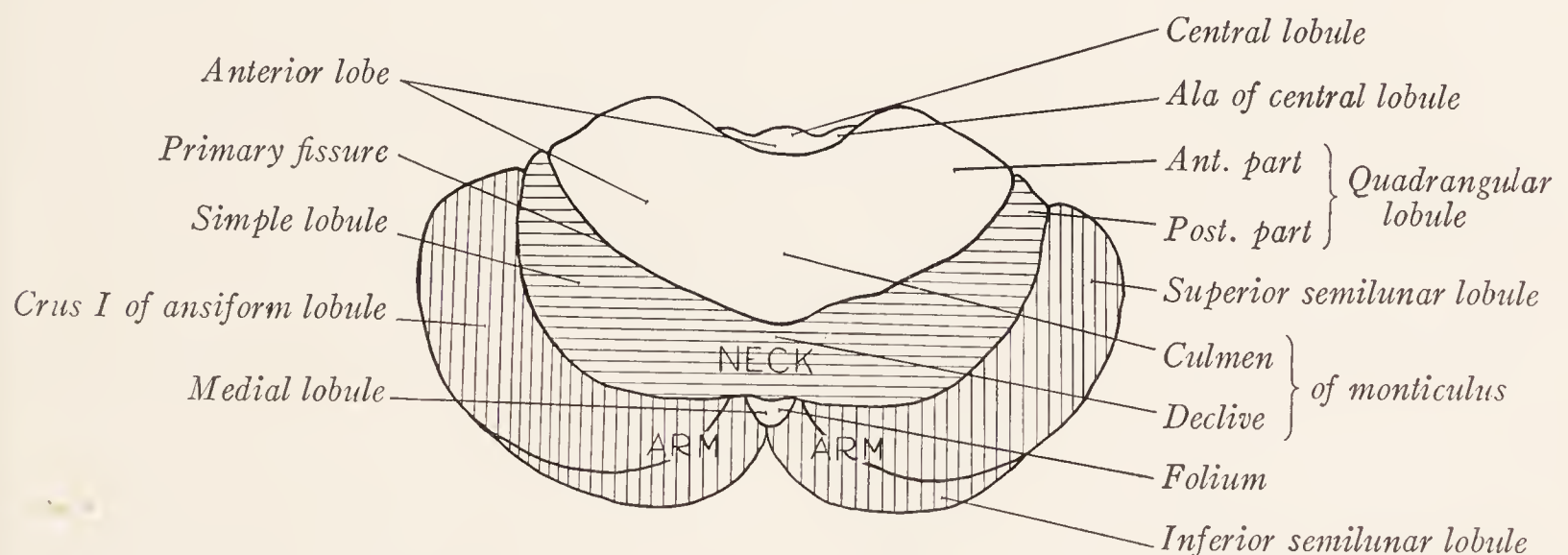

Fig. 139.—Diagram of the dorsal surface of the cerebellum showing the areas particularly concerned with the control of the neck and arms.

The fundamental plan of the mammalian cerebellum is represented in Fig. 142. The flocculonodular lobe, which includes in addition to the paired flocculi a median unpaired portion known as the nodule, is to be distinguished from the remainder of the cerebellum, which has been called the *corpus cerebelli* and which

is subdivided into three parts: the anterior, middle, and posterior lobes.¹ The middle lobe consists of four parts: the simple lobule (*lobulus simplex*), the medial lobule (*lobulus medius medianus*), and the paired ansoparamedian lobule (*lobulus ansoparamedianus*). The latter may be further subdivided into an ansiform and a paramedian lobule (*lobulus ansiformis* and *lobulus paramedianus*).

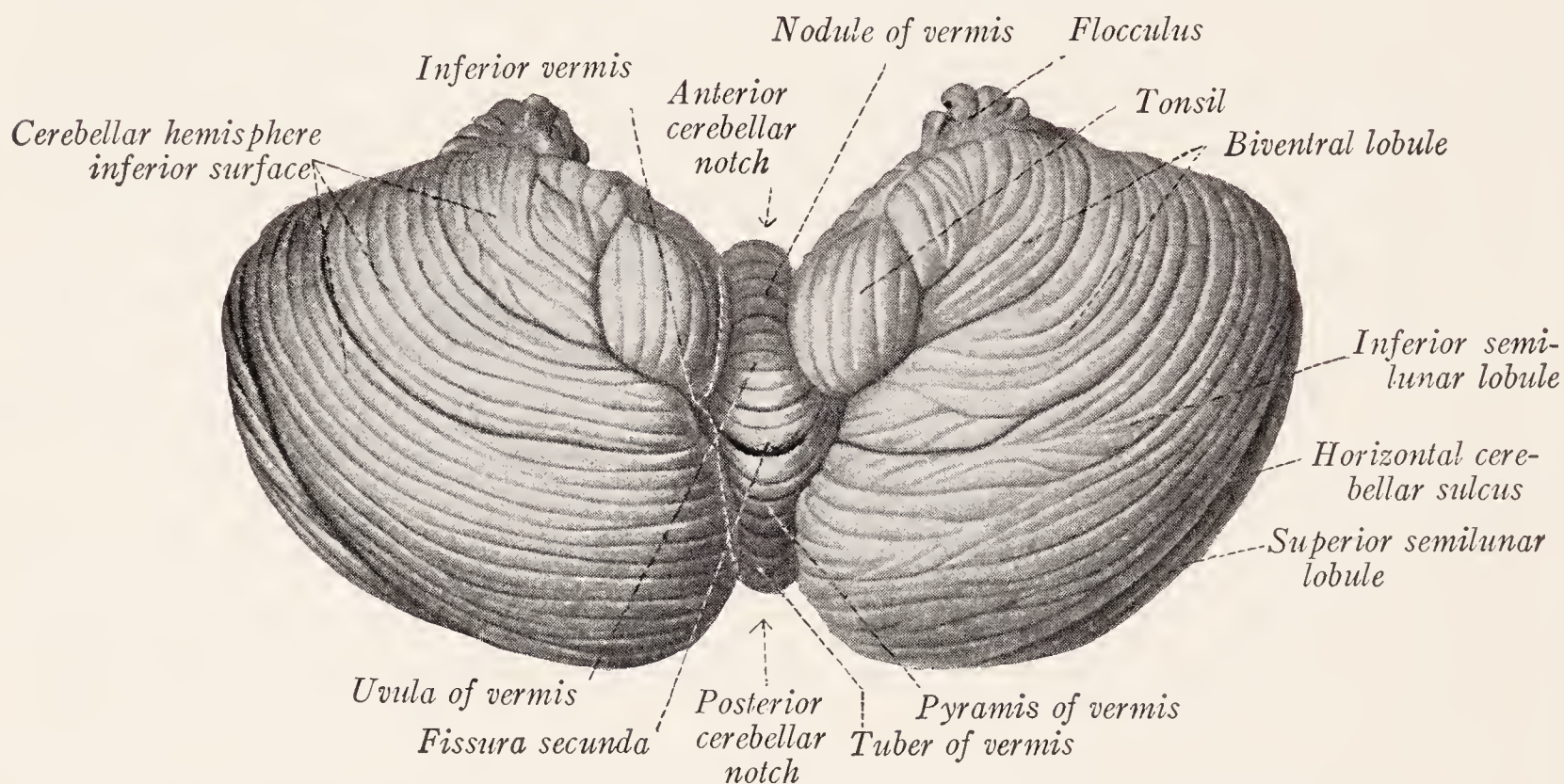

Fig. 140.—Ventral view of the human cerebellum. (Sobotta-McMurrich.)

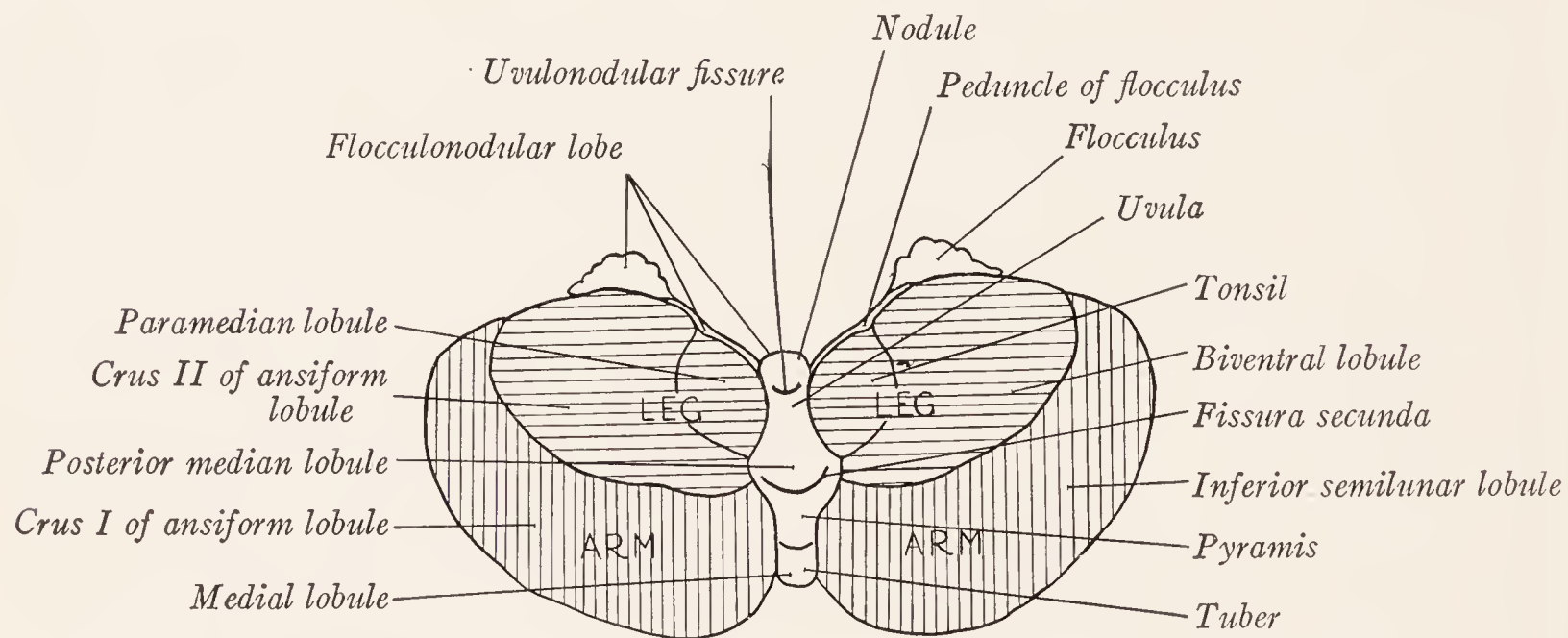

Fig. 141.—Diagram of the ventral surface of the cerebellum showing the areas particularly concerned with the control of the arms and legs.

The *anterior lobe* includes all that part of the cerebellum that lies on the rostral side of the primary fissure (Figs. 138, 139, 143, 144). In this lobe the folia have

¹ The posterior lobe as here delimited differs from the posterior lobe of Ingvar in that the flocculonodular lobe, which is included in it by that author, is here given a separate status. This change has been necessitated by the investigations of Larsell. The anterior and middle lobes are here described in agreement with Ingvar. Some recent workers include everything behind the primary fissure under the posterior lobe, thus giving the middle lobe a subordinate position. With this usage Larsell (1935) is in agreement except that from the posterior lobe as thus defined he excludes the flocculonodular lobe.

a transverse direction and extend without interruption across the vermis into both hemispheres. It includes the three most rostral lobules of the superior vermis, which are designated in order from before backward, the *lingula*, *lobulus centralis*, and *culmen monticuli* (Fig. 146). In man it also includes a large wing-

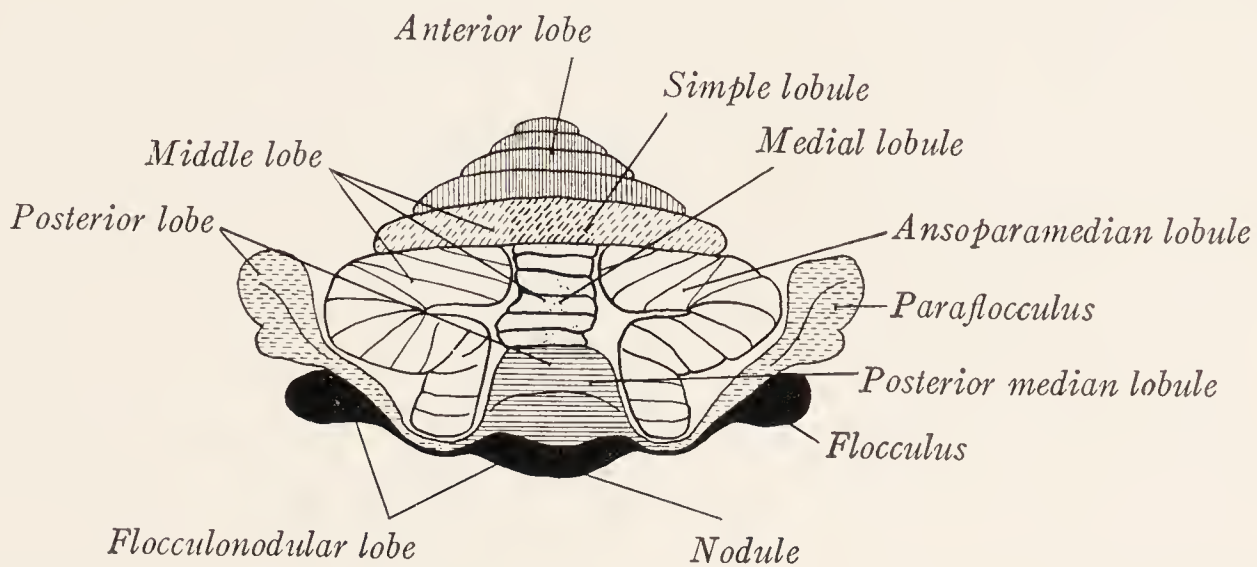

Fig. 142.—Schematic drawing of the mammalian cerebellum. The flocculonodular lobe is indicated in black; the remainder is the corpus cerebelli.

shaped portion of each hemisphere (the *pars anterior lobuli quadrangularis*); and the entire lobe has the shape of a butterfly (Fig. 138). Morphologically, it is a median unpaired structure.

The *middle lobe* is subdivided and the most rostral of its four parts is known as the simple lobule. This is separated from the anterior lobe by the primary fissure, and like that lobe it consists of transverse folia which extend across

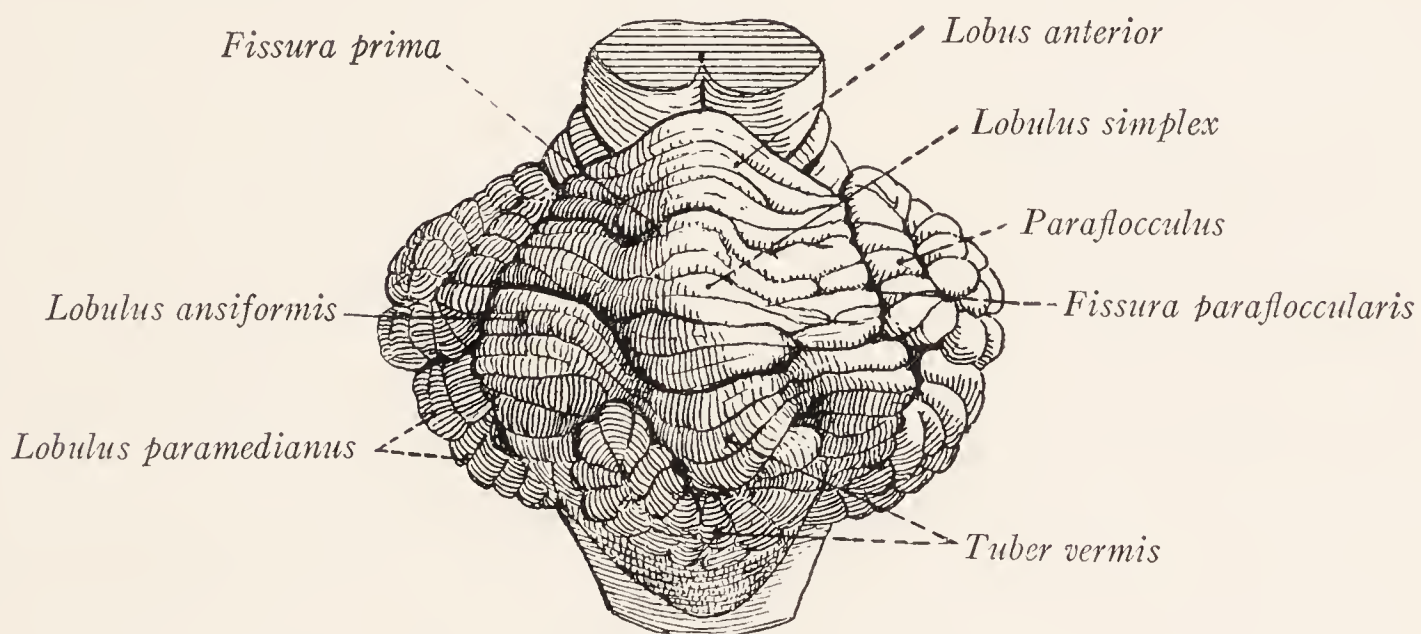

Fig. 143.—Cerebellum of the sheep, dorsorostral view.

the superior vermis into both hemispheres (Figs. 138, 143, 144). In man the simple lobule forms a broad crescentic band across the superior surface of the cerebellum, including a part of the vermis known as the declive monticuli and a part of each hemisphere (*pars posterior lobuli quadrangularis*). Like the anterior lobe, it is a median unpaired structure. The remainder of the middle lobe is subdivided into median and lateral portions. The median part or medial

lobule (*lobulus medius medianus*) includes the folium and tuber vermis. The latter forms a conspicuous S-shaped lobule in the vermis of the sheep (Fig. 143) and may be readily identified at the occipital extremity of the inferior vermis in man (Figs. 140, 146). Each of the paired lateral portions of the middle

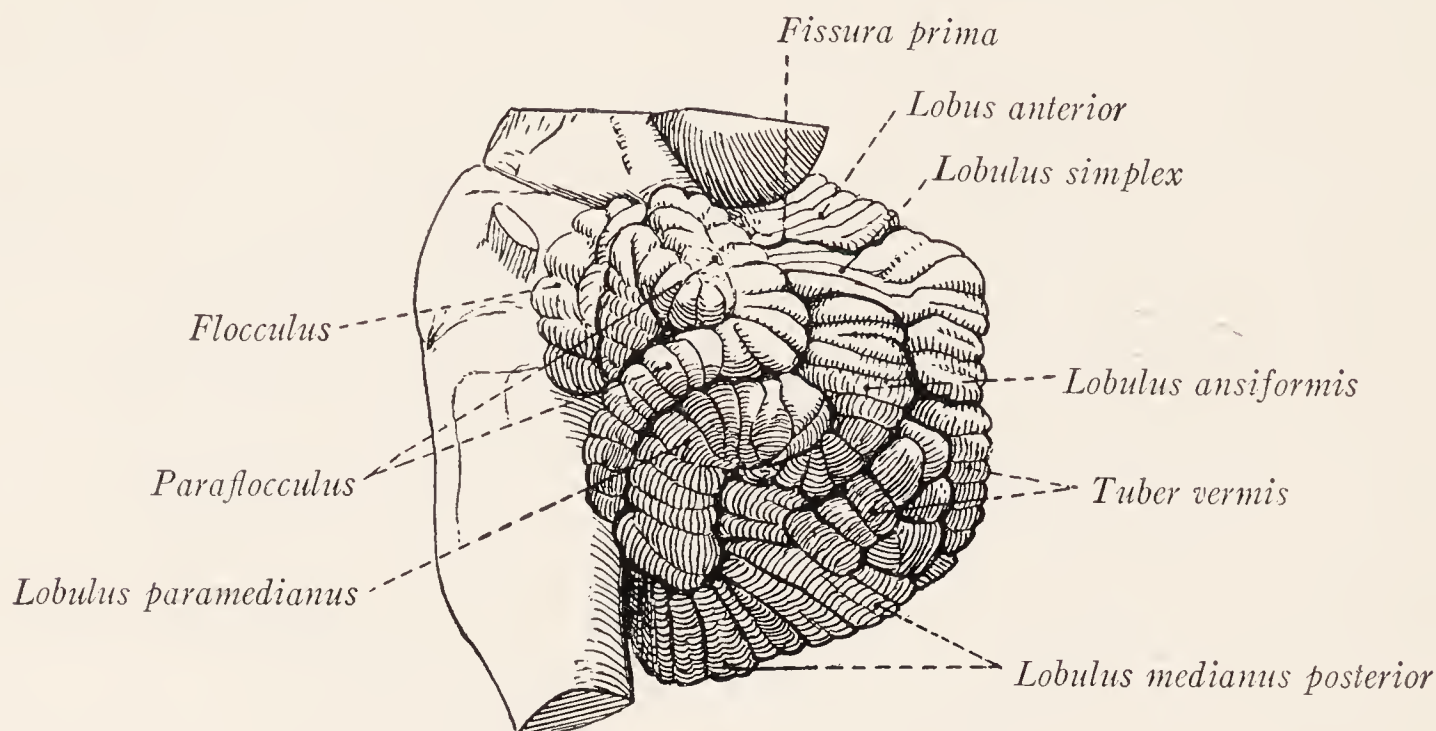

Fig. 144.—Cerebellum of the sheep, lateral view.

lobe consists of two parts, called the ansiform and paramedian lobules. The ansiform lobule, relatively small in most mammals (Fig. 144), is very large in man, forming more than half of the hemisphere. It is continuous around the posterior border from the superior surface of the hemisphere (where it is known as the superior semilunar lobule) to the inferior surface (inferior semilunar and

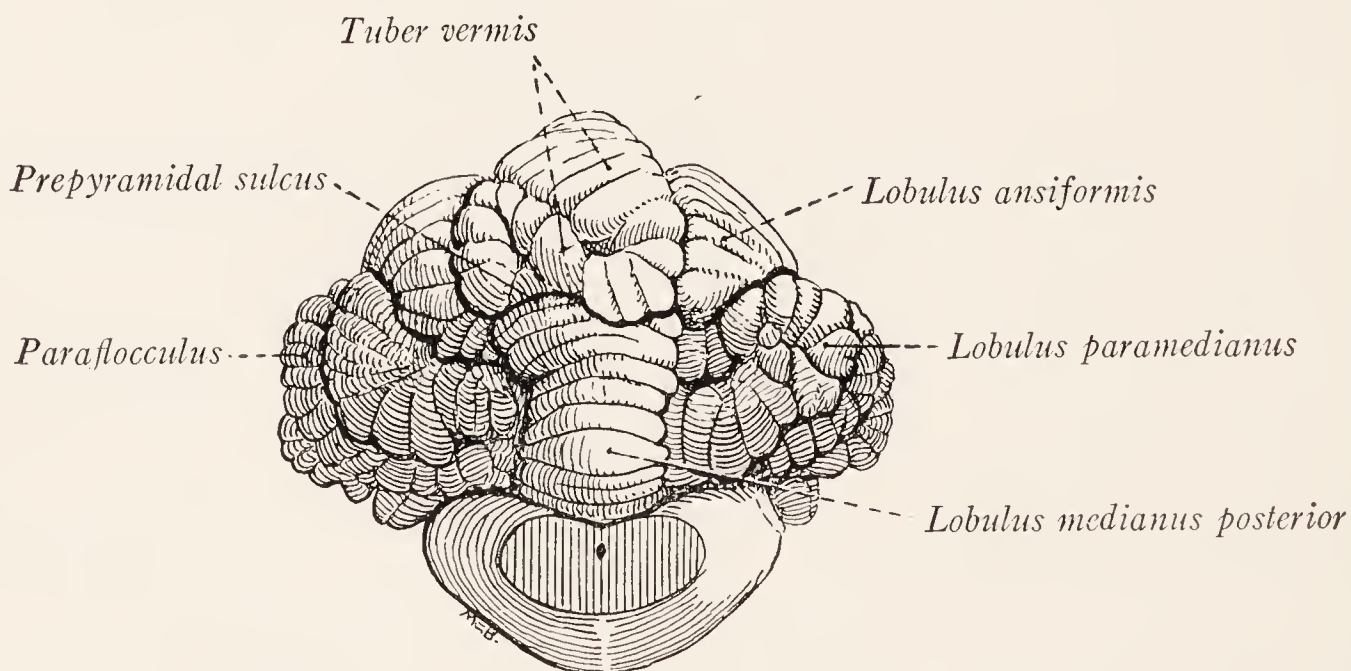

Fig. 145.—Cerebellum of the sheep, caudal view.

biventral lobules, Figs. 138–141). The paramedian lobule (tonsil) is located on the lateral surface of the sheep's cerebellum, but is displaced on to the caudal surface in man by the great expansion of the lobulus ansiformis.

The *posterior lobe* is composed of median and lateral portions. The median part, known as the posterior median lobule, includes the uvula and pyramis

(Figs. 140, 141, 146). The lateral part of the posterior lobe is formed on either side by the paraflocculus which is rudimentary in man (Fig. 144).

The flocculonodular lobe consists of a medial part, the nodule vermis, and paired lateral parts known as the flocculi. The latter are small irregular lobules situated on the inferior surface of the hemisphere close to the brachia pontis. They are connected with the nodule by the peduncle of the flocculus (Figs. 140, 146).

It has long been known that the *degree of development of the cerebellar hemispheres* in the different classes of vertebrates is closely correlated with that of the pons and cerebral cortex. This is particularly true of the ansiform and paramedian lobules, which, like the neopallium, are recent phyletic developments. These belong to what Edinger (1911) has called the neocerebellum.

Structure of the Cerebellum.—The cerebellum is composed of a thin superficial lamina of gray matter, spread over an irregular white center that contains

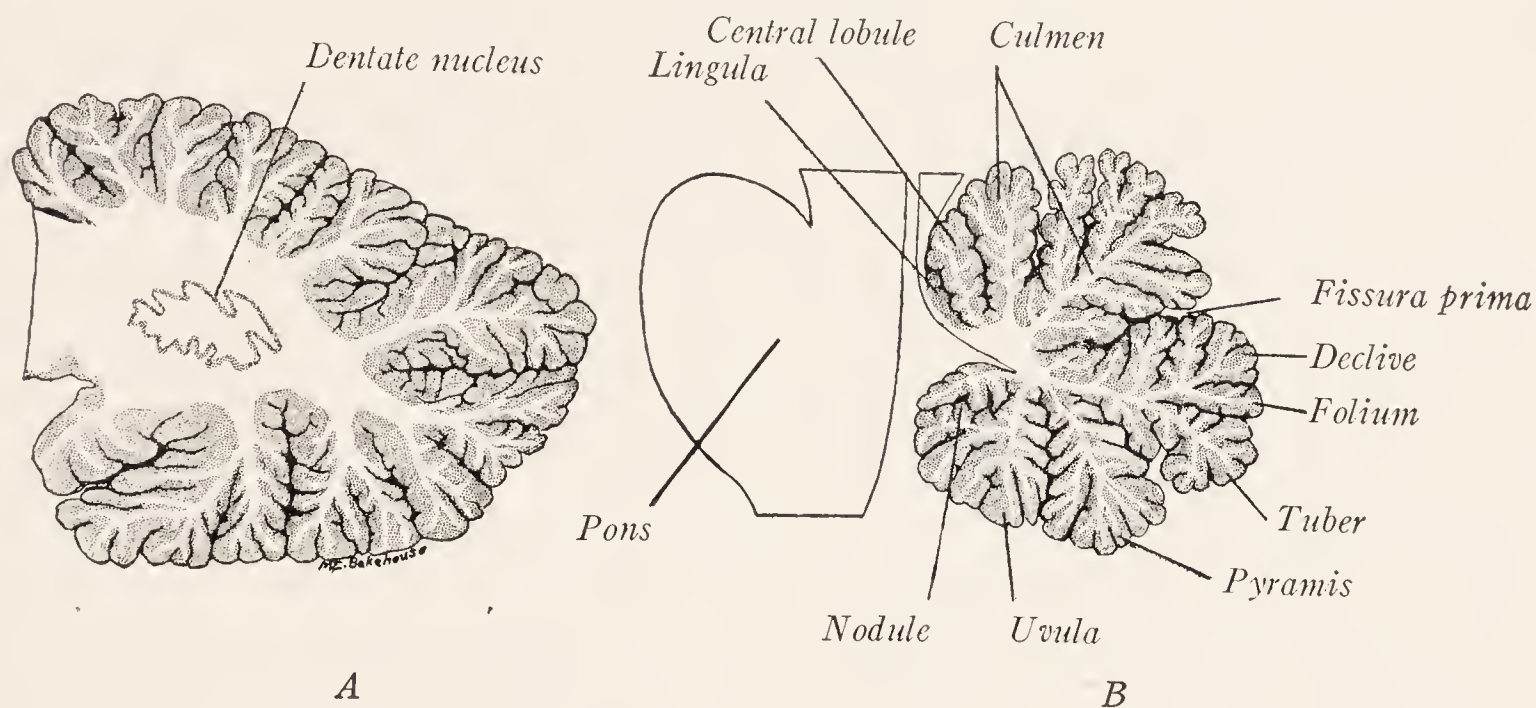

Fig. 146.—Sagittal sections of the human cerebellum: *A*, Passes through the hemisphere and dentate nucleus; *B*, through the vermis in the median plane.

several separate nuclear masses. This white medullary body forms a compact mass in the interior and is continuous from hemisphere to hemisphere through the vermis, within which, however, it is smaller than in the hemispheres (Fig. 146). As is most readily seen in sagittal sections through the cerebellum, the medullary body gives off numerous thick laminae, which project into the lobules of the cerebellum; and from these there are given off secondary and tertiary laminae at various angles. Thus, a very irregular white mass is formed, over the surface of which the much folded cortex is spread in a thin but even layer. Supported by the white laminae, the cortex forms long narrow folds, known as *folia*, which are separated by sulci and which are aggregated into lobules that, in turn, are separated by more or less deep fissures. Sections through the cerebellum at right angles to the long axis of the folia thus present an arborescent appearance to which the name *arbor vitae* has been applied. This is particularly evident in sections through the vermis.

The Nuclei of the Cerebellum.—The *dentate nucleus* is a crumpled, purse-like lamina of gray matter within the massive medullary body of each cerebellar hemisphere (Figs. 147, 148). Like the inferior olivary nucleus, which it closely resembles, it has a white center and a medially placed hilus. In close relation to this hilus lies a plate of gray matter, the *emboliform nucleus*, and medial to this is the small *globose nucleus*. Close to the median plane in the medullary body of the vermis, where this forms the covering of the fourth ventricle, is the nucleus of the roof or *nucleus fastigii*.

The dentate nucleus is well developed only in those animals which possess large cerebellar hemispheres. It receives fibers from the cortex of the cerebellar hemisphere, and gives rise to the brachium conjunctivum, while the nucleus fastigii receives fibers chiefly from the vermis and emits others through the fas-

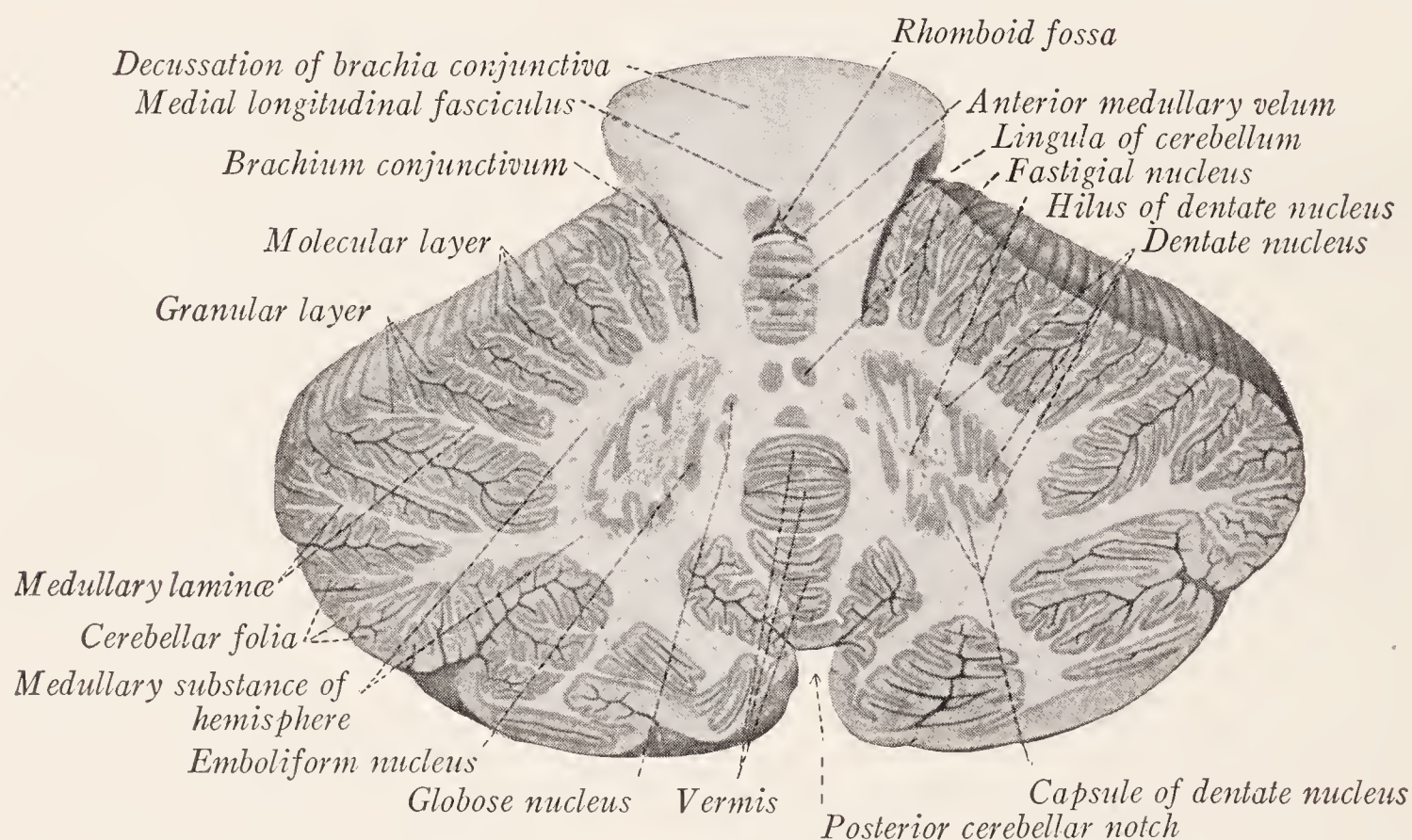

Fig. 147.—The cerebellar nuclei as seen in a section through the cerebellum and brain stem in a plane corresponding to the long axes of the brachia conjunctiva. (Sobotta-McMurrich.)

tigiobulbar tract. The emboliform nucleus has the same connections as the dentate, forming with it a lateral group. It is not yet clear whether the globose nucleus belongs with this lateral group or with the fastigial nucleus. In histologic structure the central nuclei closely resemble the inferior olive.

The Cerebellar Peduncles.—The white core of the cerebellum is formed in part by fibers which run from the cerebellar cortex to the nuclei and in part by fibers which enter and leave the cerebellum through its three peduncles.

The *brachium pontis*, or middle cerebellar peduncle, is formed by the transverse fibers of the pons and carries impulses which come from the cerebral cortex of the opposite side. It enters the cerebellum on the lateral side of the other two peduncles, and is distributed in two great bundles: one, from the rostral part of the pons radiates to the caudal part of the cerebellar hemisphere; the

other, from the caudal part of the pons, spreads out to the rostral portion of the hemisphere. In man, as might be expected from the large size of the pons and cerebellar hemisphere, the brachium pontis is the largest of the three peduncles (Fig. 89). But this is not true in most mammals, where, as in the sheep, the cerebellum receives the majority of its afferent fibers from the spinal cord and medulla oblongata by way of the relatively large restiform bodies (Fig. 91).

The *restiform body* ascends along the lateral border of the fourth ventricle; and at a point just rostral to the lateral recess it makes a sharp turn dorsally to enter the cerebellum between the other two peduncles (Figs. 87, 88). It con-

Emboliform nucleus *Globose nucleus*
Dentate nucleus *Fastigial nucleus*

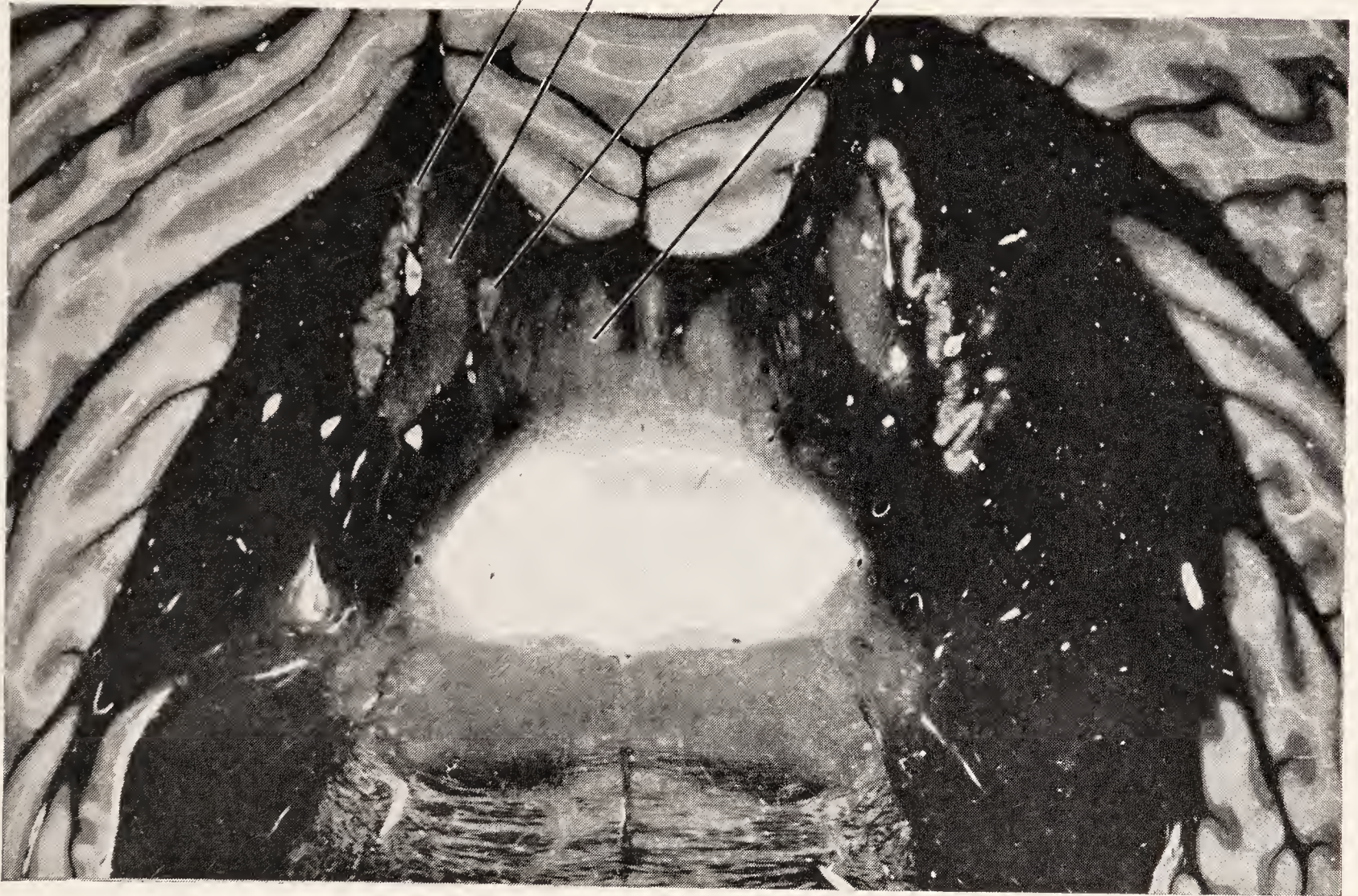

Fig. 148.—The cerebellar nuclei as seen in a transverse section passing through the pons at the level of the motor nucleus of the trigeminal nerve and through the cerebellum rostral to the main mass of the dentate nucleus.

sists of the following bundles of ascending fibers from the spinal cord and medulla oblongata: (1) the *dorsal spinocerebellar tract*, which arises from the cells of the nucleus dorsalis of the spinal cord and whose termination will be discussed in another paragraph; (2) the *olivocerebellar tract*, which consists of fibers from the opposite inferior olivary nucleus and to a less extent from that of the same side and which ends in the cortex of the vermis and of the hemisphere and in the central nuclei; (3) the *dorsal external arcuate fibers*, from the nuclei of the posterior funiculi of the same side; and (4) the *ventral external arcuate fibers* from the arcuate and lateral reticular nuclei (Fig. 104).

The so-called *medial part of the restiform body* consists of bundles of fibers belonging to the vestibulocerebellar fasciculus, which course along the medial side of that peduncle as it turns dorsally into the cerebellum. Some are secondary trigeminal fibers from the spinal nucleus of the fifth nerve, but most of them arise from the superior and lateral vestibular nuclei or represent the ascending branches of the fibers of the vestibular nerve (Fig. 108). They terminate in the cerebellar cortex and in the fastigial nuclei.

The *brachium conjunctivum* (Fig. 88) consists of efferent fibers from the dentate nucleus to the red nucleus and the thalamus of the opposite side. It is the smallest and most medial of the three peduncles. The *ventral spinocerebellar tract* enters the cerebellum in company with the brachium conjunctivum. It ascends through the medulla oblongata and pons, curves over the brachium conjunctivum (Fig. 110), and enters the anterior medullary velum, within which

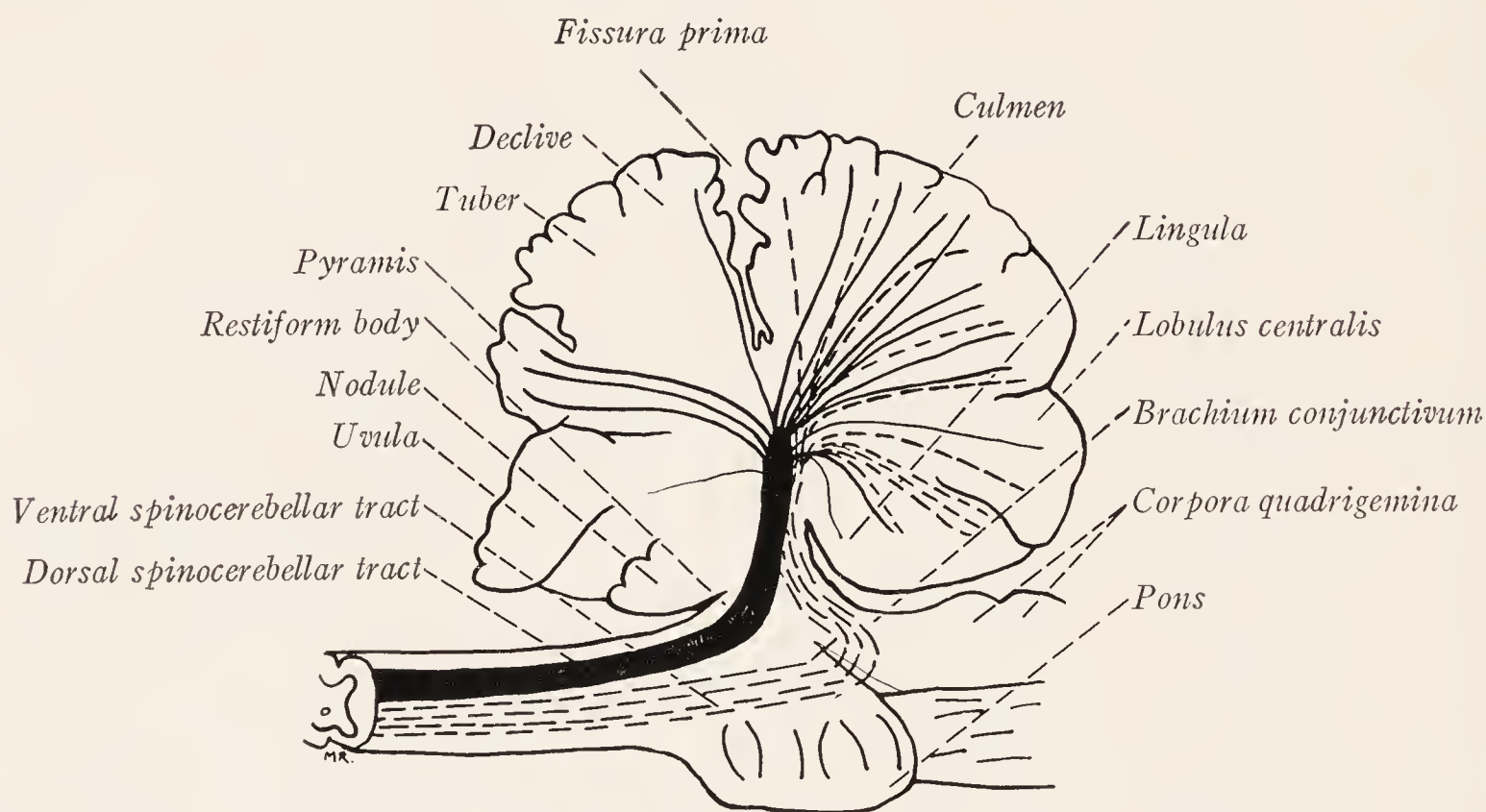

Fig. 149.—Diagram of the spinocerebellar tracts.

it runs to the cerebellum (Fig. 149). A bundle of fibers, the tectocerebellar tract, arises in the tectum and descends in the anterior medullary velum alongside of the brachium conjunctivum to the cerebellum (Ogawa, 1937).

Afferent Cerebellar Tracts.—Fibers from the vestibular nuclei and also direct fibers from the vestibular nerve reach the flocculonodular lobe, uvula, lingula and the fastigial nuclei (Larsell, 1937). It may be that the secondary vestibular fibers also reach other parts of the cerebellar cortex. All of the fibers from the ventral spinocerebellar tract go to the anterior lobe and more especially to the lobulus centralis and culmen (Fig. 149). Fibers from the dorsal spinocerebellar tract are distributed to these two parts of the anterior lobe and to the posterior lobe (pyramis and to a slight extent also to the uvula). Some fibers from this tract also go to the simple lobule (declive). With the exception of these few fibers the middle lobe receives no contribution from the spinocere-

bellar tracts but is under the dominance of the cerebral cortex exerted through the pontocerebellar fibers. Olivocerebellar fibers reach practically all parts of the cerebellar cortex.

The efferent cerebellar tracts arise in the central nuclei. No fibers of cortical origin leave the cerebellum except some from the vermis to the vestibular nuclei (Allen, 1924; Larsell, 1937).

The *brachium conjunctivum* arises, for the most part at least, in the *dentate nucleus* and terminates in the red nucleus and thalamus of the opposite side (Figs. 115, 150). It constitutes the chief tract leading from the cerebellum and has been more fully described on page 154. It undergoes a complete decussation beneath the inferior colliculus in the tegmentum of the mesencephalon. Just beyond the decussation it gives off a bundle of fibers (the *brachium conjunctivum*

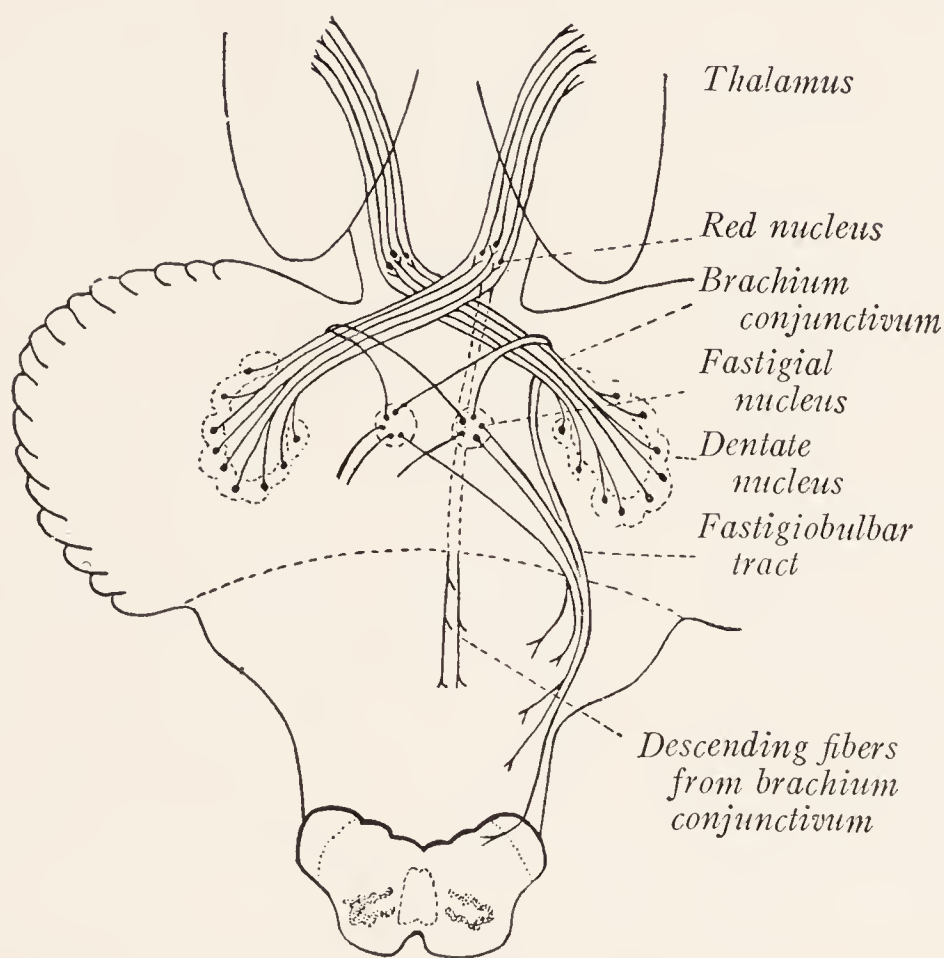

Fig. 150.—Efferent tracts which arise in the central nuclei of the cerebellum.

descendens) which descends in the reticular formation of the pons and medulla, and, in addition, some descending collaterals are given off by the fibers of the brachium before its decussation. Some of the fibers of the brachium conjunctivum reach the thalamus, but the majority end in the red nucleus, whence the impulses which they carry are relayed upward to the thalamus or downward along the rubroreticular and rubrospinal tracts to motor neurons in the brain stem and spinal cord (Fig. 115).

Other efferent tracts arise in the *nuclei fastigii* of the same and the opposite side and run to the reticular formation of the pons and medulla oblongata. One bundle of these fibers winds around the brachium conjunctivum before joining the others. All of these bundles may be grouped under one name and designated as the *fastigiobulbar tract*, which forms part of the vestibulocerebellar fasciculus

(Fig. 108). It lies far lateralward in the reticular formation close to the medial side of the restiform body and passes through the lateral and descending vestibular nuclei to which it gives off many fibers (Allen, 1924; Gray, 1926).

Since the dentate nucleus receives fibers from the cortex of the corresponding cerebellar hemisphere, and the nucleus fastigii receives similar fibers from the vermis, it may be inferred that the brachium conjunctivum is the chief efferent tract for the hemisphere and that the fastigiobulbar tracts serve the same purpose for the vermis.

HISTOLOGY OF THE CEREBELLAR CORTEX

The cerebellar cortex differs from that of the cerebral hemispheres in possessing essentially the same structure in all the lobules. This would indicate that it functions in essentially the same way throughout, though as a result of different fiber connections the various lobules may act on different muscle groups.

A section through the cerebellum, taken at right angles to the long axis of the folia, shows each folium to be composed of a central white lamina, covered by a layer of gray cortex. Within the white lamina the nerve-fibers are arranged in parallel bundles extending from the medullary center of the cerebellum into the lobules and folia. A few at a time these bundles turn off obliquely into the gray matter, and there is no sharp demarcation between the cortex and the subjacent white lamina. The cortex presents for examination three well-defined zones: a superficial molecular layer, a layer of Purkinje cells, and a subjacent granular layer.

The **cells of Purkinje** have large flask-shaped bodies and are arranged in an almost continuous sheet, consisting of a single layer of cells and separating the other two cortical zones (Fig. 151). They are more numerous at the summit than at the base of the folium. Each has a pyriform cell body. The part directed toward the surface of the cortex resembles the neck of a flask and from it spring one or two stout dendrites. These run into the molecular layer and extend throughout its entire thickness, branching repeatedly. This branching occurs in a plane at right angles to the long axis of the folium; and it is only in sections, taken in this plane, that the full extent of the branching can be observed. In a plane corresponding to the long axis of the folium the dendrites occupy a more restricted area (Fig. 152). In this respect the dendritic ramifications resemble the branches of a vine on a trellis. From the larger end of the cell, directed away from the surface of the cortex, there arises an axon which almost at once becomes myelinated and runs through the granular layer into the white substance of the cerebellum. These axons end in the central cerebellar nuclei. Near their origin they give off collaterals, which run backward through the molecular layer to end in connection with neighboring Purkinje cells—an arrangement designed to bring about the simultaneous discharge of a whole group of such neurons.

The **granular layer**, situated immediately subjacent to that which we have just described, is characterized by the presence of great numbers of small neurons,

the *granule cells*. Each of these contains a relatively large nucleus, surrounded by a small amount of cytoplasm; and from each there are given off from three to five short *dendritic branches* with claw-like endings. These are synaptically related with the terminal branches of the mossy fibers, soon to be described, and form with them small glomeruli comparable to those of the olfactory bulb (Fig. 208). Each granule cell gives origin to an unmyelinated *axon*, which extends toward the surface of the folium and enters the molecular layer. Here it divides in the manner of a T into two branches. These run parallel to the long axis of the folium through layer after layer of the dendritic expansions of the Purkinje

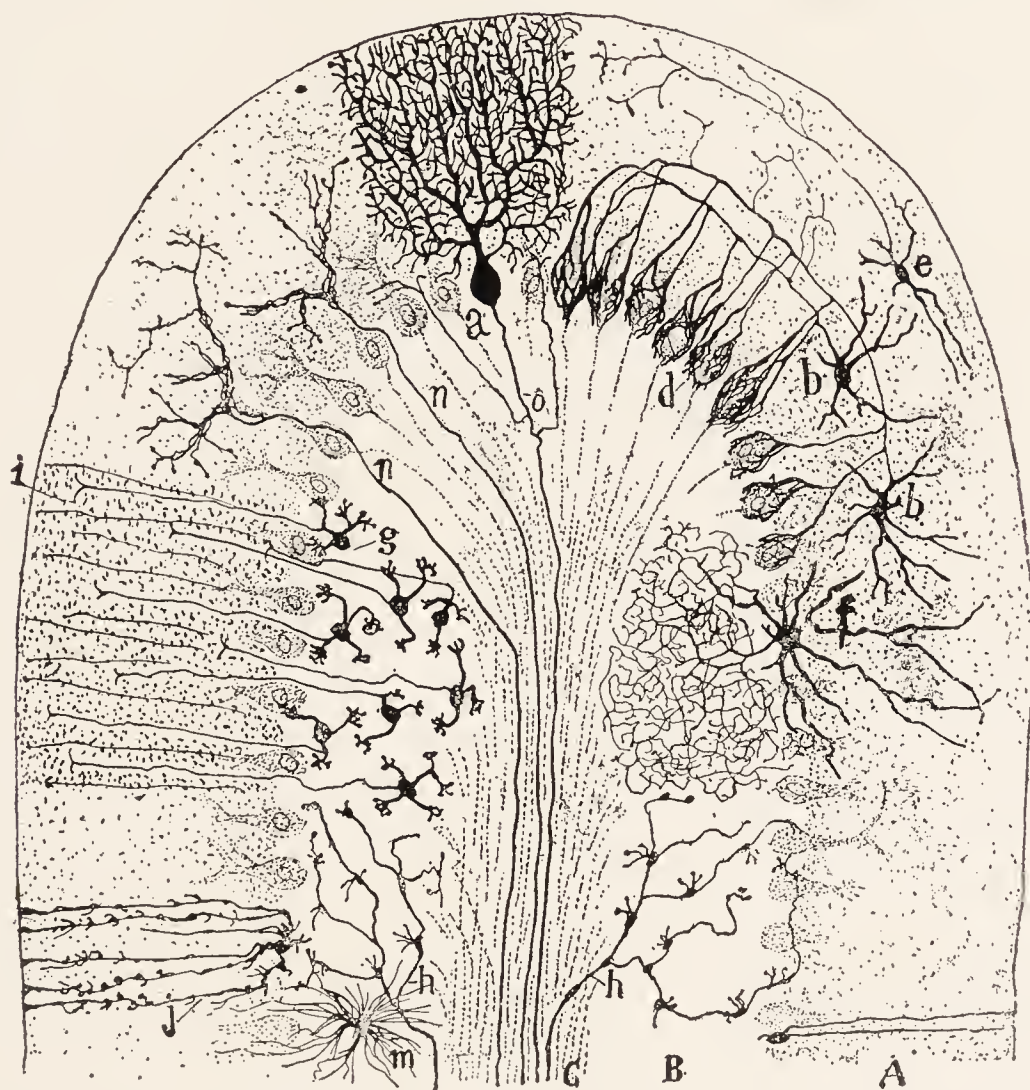

Fig. 151.—Semidiagrammatic transverse section through a folium of the cerebellum. (Golgi method): *A*, Molecular layer; *B*, granular layer; *C*, white matter; *a*, Purkinje cell; *b*, basket cells; *d*, pericellular baskets, surrounding the Purkinje cells and formed by the arborizations of the axons of the basket cells; *e*, superficial stellate cells; *f*, cell of Golgi Type II; *g*, granules, whose axons enter the molecular layer and bifurcate at *i*; *h*, mossy fibers; *j* and *m*, neuroglia; *n*, climbing fibers. (Cajal.)

cells, with which they doubtless establish synaptic relations (Fig. 152). Besides the granules just described, this layer contains some large cells of Golgi's Type II (Fig. 151, *f*). Most of these are placed near the line of Purkinje cells and send their dendrites into the molecular layer, while their short axons resolve themselves into plexuses of fine branches in the granular zone.

The **molecular layer** contains few nerve-cells and has in transverse sections a finely punctate appearance. It is composed in large part of the dendritic ramifications of the Purkinje cells and the branches of axons from the granule cells (Fig. 151). It contains a relatively small number of stellate neurons, the

more superficial of which possess short axons and belong to Golgi's Type II. Those more deeply situated have a highly specialized form and are known as *basket cells*. From each of these there arises, in addition to several stout branching dendrites, a single characteristic axon, which runs through the molecular layer in a plane at right angles to the long axis of the folium (Fig. 152). These axons are at first very fine, but soon become coarse and irregular, giving off numerous collaterals which are directed away from the surface of the cortex. These collaterals and the terminal branches of the axons run toward the Purkinje cells, about which their terminal arborizations form basket-like networks (Fig. 28).

Nerve-fibers.—The axons of the Purkinje cells form a considerable volume of fibers directed away from the cortex. There are also two kinds of afferent fibers which enter the cortex from the white center, and are known as *climbing* and *mossy fibers* respectively. The latter are very coarse and give off numerous branches ending within the granular layer. The terminal branches are provided

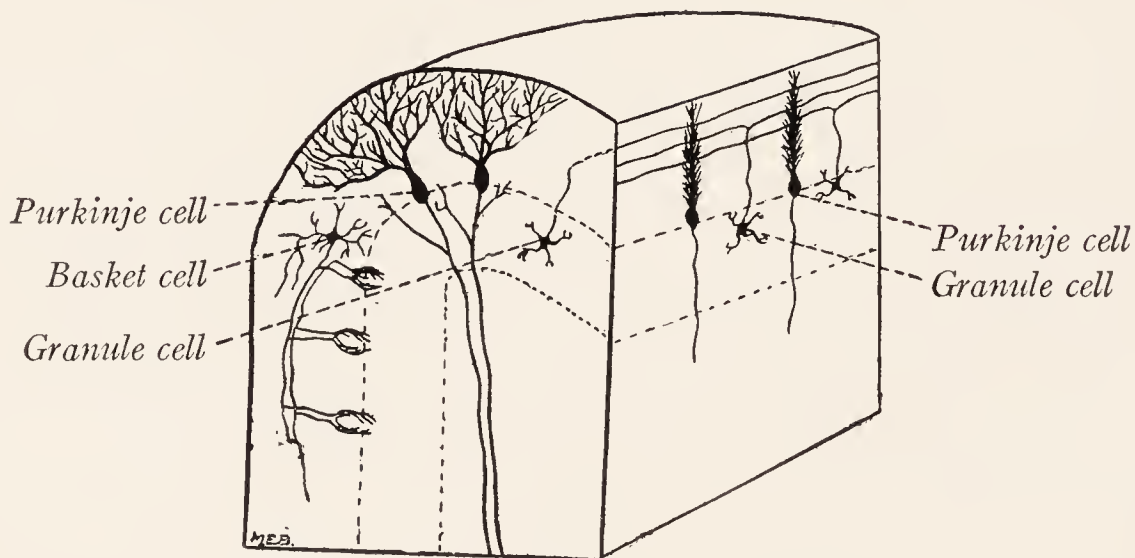

Fig. 152.—Diagrammatic representation of the structure of the cerebellar cortex as seen in a section along the axis of the folium (on the right), and in a section at right angles to the axis of the folium (on the left).

with characteristic moss-like appendages. These mossy tufts are intimately related to the claw-like dendritic ramifications of the granule cells (Fig. 153). The *climbing fibers*, somewhat finer than those of the preceding group, pass through the molecular layer and become associated with the dendrites of the Purkinje cells in the manner of a climbing vine. Branching repeatedly, they follow closely the dendritic ramifications of these neurons and terminate in free varicose endings.

It would seem reasonable to suppose that the two kinds of *afferent fibers*, just described, have a separate origin and functional significance. According to Cajal (1911) it is probable that those entering the cerebellum through the brachium pontis are distributed as climbing fibers, and those from the restiform body as mossy fibers. Vestibular fibers are thought to be of the climbing variety (Kappers, Huber and Crosby, 1936). The accompanying diagram represents the probable course of impulses through the cerebellum (Fig. 153). The *mossy fibers* transfer their impulses to the granule cells; and these, in turn, relay them,

either directly or through the basket neurons, to the Purkinje cells. The *climbing fibers* transfer their impulses directly to the dendrites of the Purkinje cells. The *efferent path* may be said to begin with the Purkinje cells, whose axons terminate in the central cerebellar nuclei. From these nuclei, especially the dentate, arise the fibers of the brachium conjunctivum, the great efferent tract from the cere-

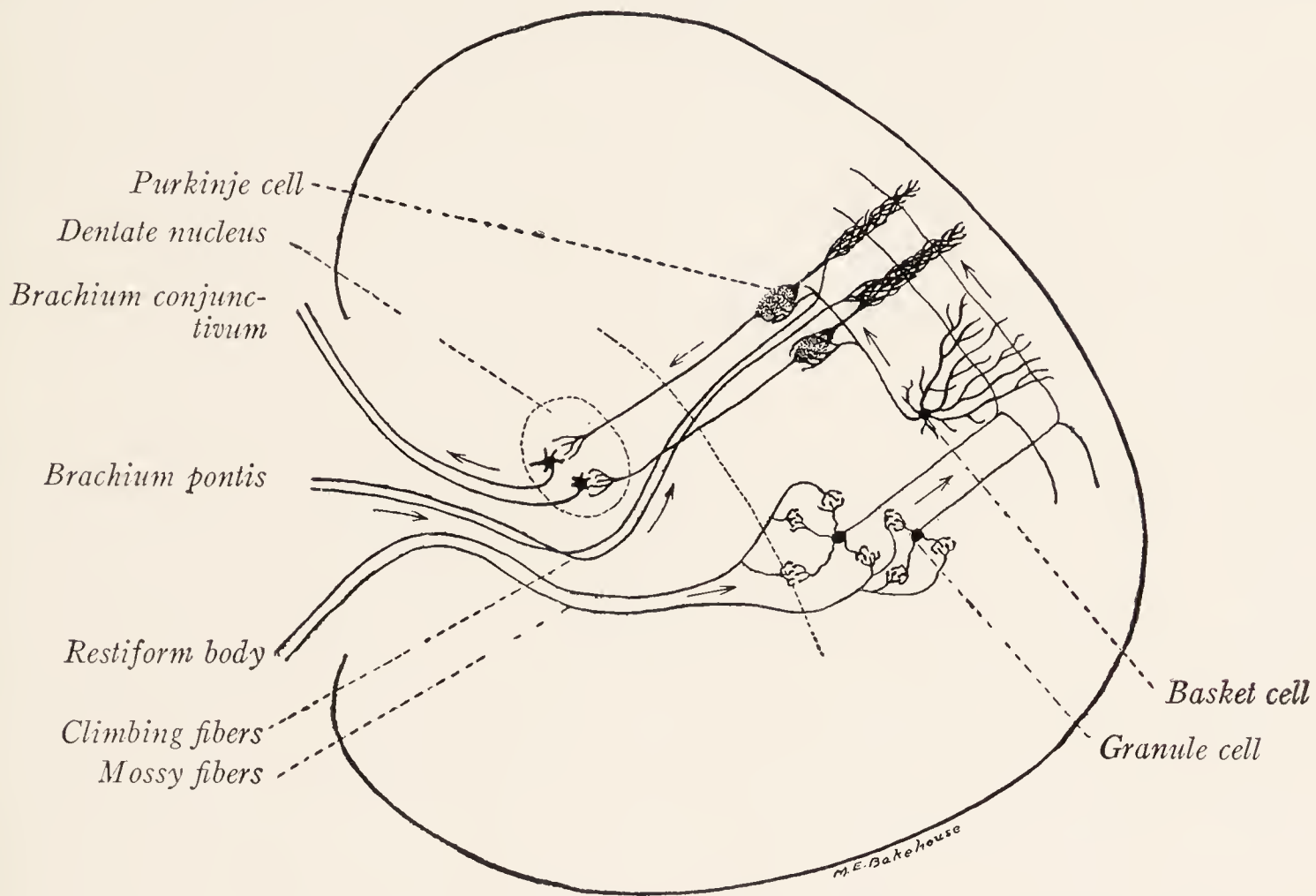

Fig. 153.—Diagram to illustrate the probable lines of conduction through the cerebellum. In this diagram the planes of orientation of the histological elements have been ignored.

bellum. By means of the axons of the granule cells, basket cells, and neurons of Golgi's Type II, as well as by the collaterals from the axons of the Purkinje cells, an incoming impulse may be diffused through the cortex.

FUNCTION OF THE CEREBELLUM

Although the cerebellum receives fibers from many somatic sensory centers, and especially from those of the proprioceptive group, it is not concerned with sensation; and extensive injuries to the cerebellum do not cause any sensory loss. It sends out no motor impulses comparable to those carried by the pyramidal tracts, but acts through various somatic motor centers playing an important part in *regulation of muscular tone and in production of motor synergy*.

Evidence of the importance of the cerebellum in the *regulation of muscle tonus* is seen in the atonia which is a common sign of cerebellar lesions in man (Holmes, 1922; van Rijnberk, 1931) and in the chimpanzee (Fulton and Dow, 1937); but it must not be assumed that the cerebellum is chiefly concerned with the maintenance of tonus, because dogs with the cerebellum removed show heightened tonus of the extensor muscles (Rademaker, 1931), and stimulation of the

anterior lobe in decerebrate preparations decreases the rigidity of the antigravity muscles. Through the fastigiobulbar tract the cerebellum sends fibers to the vestibular nuclei and it has been found to exert an inhibitory influence on vestibular tonus (Pollock and Davis, 1930).

The chief function of the cerebellum is to insure coördination of muscular activity. It is not concerned with the initiation of movement, but while movement is in progress its execution is regulated by the cerebellum and synergy maintained. *Synergy* means coöperation in action, as when several muscles function together in the production of a complex act, each muscle contracting at the right time and to the proper extent. Lack of synergy results in incoördination, and when the movements of the trunk and legs are not coördinated difficulty is experienced in keeping the body properly oriented in space. For this reason the cerebellum contributes to the maintenance of equilibrium.

Because of disturbances in tonus and synergy, a variety of symptoms result from cerebellar damage. Lack of coördination in the movements of the trunk and body produces a drunken gait. Movements are jerky and intermittent (ataxia) and overshoot the mark (dysmetria). If the patient tries to hold the elbow flexed while traction is being made at the wrist, the release of the wrist may result in sudden uncontrolled flexion at the elbow so that the hand may strike the face (rebound phenomenon). Movements may not take place in quite the right direction (spontaneous deviation or past-pointing). There may be difficulty in performing rapidly alternating movements such as repeated pronation and supination of both outstretched hands in unison (adiadochokinesis). An act which normally involves simultaneous movements at several joints may be dissected so that movement occurs first at one joint and then at another (decomposition of movement). Tremor of an ataxic, oscillatory character often occurs during voluntary movement.

Functional Localization in the Cerebellum.—On the basis of phylogenetic development and fiber connections the cerebellum may be divided into three levels: vestibular, spinal and cerebral. The most primitive part or lowest level is dominated by vestibular fibers. It consists chiefly of the flocculonodular lobe. Destruction of the nodule in monkeys causes marked disturbances in equilibrium (Fulton and Dow, 1937). The second level, composed of the anterior and posterior lobes, is dominated by spinocerebellar fibers (Fig. 149). Superimposed upon these two levels is the middle lobe, which is a dependency of the cerebral cortex and within which the corticopontocerebellar pathway terminates. The anterior and posterior lobes along with the flocculonodular lobe constitute the paleocerebellum and send fibers to the fastigial nuclei. The middle lobe constitutes the neocerebellum and from its cortex fibers run to the dentate and emboliform nuclei. There is some evidence for localization within the middle lobe: centers for the muscles of the neck in the simple lobule, for the ipsilateral arm in the crus primum of the ansiform lobe (superior and inferior semilunar lobules) and for the ipsilateral leg in the crus secundum (biventral lobule) and in the tonsil or paramedian lobule (Van Rijnberk, 1931). This localization, schematically represented in Figs. 139 and 141, is not universally accepted.

According to Botterell and Fulton (1938), experiments on monkeys and chimpanzees offer no evidence for the functional localization of individual muscles or limbs within discrete areas of the middle lobe. They found that unilateral ablation, restricted to the cortex, caused homolateral awkwardness, hypotonia and disturbances of gait, the effects being equally marked in the upper and lower extremities. When the dentate nuclei were involved these symptoms were associated with tremor during voluntary movement.

CHAPTER XIV

THE DIENCEPHALON AND THE OPTIC NERVE

Development.—In an earlier chapter we traced briefly the development of the prosencephalon and showed that the cerebral hemispheres were developed through the evagination of the lateral walls of the telencephalon (Fig. 15). It is, however, only the alar lamina which is involved in this evagination. It has been shown that the basal lamina and sulcus limitans do not extend into the prosencephalon, which is formed entirely from the alar plates (Kingsbury, 1922; Johnston, 1923). The floor of the neural tube in this region is formed by the union of these plates across the median plane. Through the excessive growth of the hemisphere the diencephalon becomes covered from view (Fig. 16), and appears to occupy a central position in the adult human brain. It is separated from the hemisphere by the *transverse cerebral fissure*, which is formed by the folding back of the hemisphere over the diencephalon. The roof of the prosencephalon remains thin and constitutes the epithelial roof of the third ventricle, which along the median plane becomes invaginated into the ventricle as the covering of a vascular network to form the chorioid plexus.

There is but one pair of nerves associated with the diencephalon, and these, the optic nerves, are not true nerves, but fiber tracts joining the retinae with the brain. It will be remembered that the retina develops as an evagination of the lateral wall of the prosencephalon in the form of a vesicle whose cavity is continuous with that of the forebrain. By a folding of its walls in the reverse direction, *i. e.*, by invagination, the *optic vesicle* becomes transformed into the *optic cup* (Fig. 14); and the cavity of the vesicle becomes reduced to a mere slit between the two layers forming the wall of the cup. The inner of these two layers develops into the nervous portion of the retina; and nerve-fibers arising in it grow back to the brain along the course of the *optic stalk*, which still connects the optic cup with the forebrain. This mode of development serves to explain why the structure of the retina resembles that of the brain more than it does that of other sense organs, and why the optic nerve-fibers, like those of the fiber tracts of the central nervous system, are devoid of neurilemma sheaths.

In most mammals the long axis of the cerebral hemisphere is in a general way parallel to that of the brain stem; but in man the forebrain has been rotated and the brain stem is directed downward and backward from near the middle of its ventral surface (Figs. 84 and 85). As a result the rostral extremity of the hemisphere is directed forward, the dorsal surface upward, and the ventral surface downward.

The *diencephalon* which encloses the third ventricle is composed of the following parts: (1) epithalamus, (2) thalamus, including the geniculate bodies, (3) ventral thalamus or subthalamus, and (4) hypothalamus.

THE THIRD VENTRICLE

Since the third ventricle is chiefly surrounded by structures belonging to the diencephalon, it will be convenient to consider it at this point and to give at the same time an account of the *parts of the telencephalon* which help to form its walls. These include the lamina terminalis and anterior commissure (Figs. 84, 154). The *lamina terminalis* is a thin plate joining the two hemispheres, which

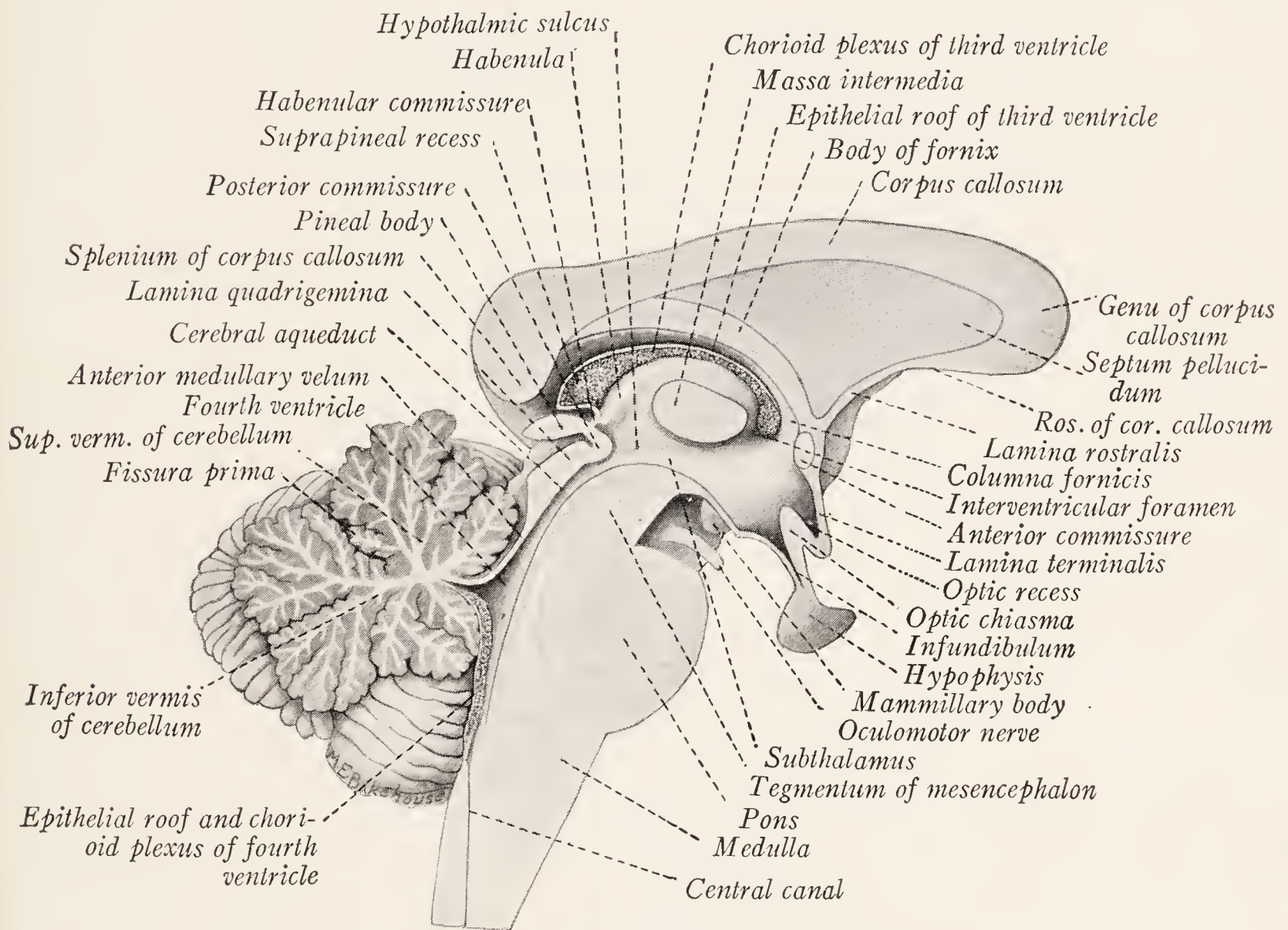

Fig. 154.—Median sagittal section through the human brain stem.

stretches from the optic chiasma in a dorsal direction to the anterior commissure. Here it becomes continuous with the thin edge of the rostrum of the corpus callosum, known as the *rostral lamina*. The *anterior commissure* is a bundle of fibers which crosses the median plane in the lamina terminalis and serves to connect certain parts of the two cerebral hemispheres, which are associated with the olfactory nerves. The anterior commissure and the lamina terminalis form the *rostral boundary* of the third ventricle, and between the latter and the optic chiasma is a diverticulum, known as the optic recess.

The *third ventricle* is a narrow vertical cleft, the *lateral walls* of which are formed for the greater part by the medial surfaces of the two thalami. Ventral

to the massa intermedia is seen a groove known as the *hypothalamic sulcus*, which if followed rostrally leads to the interventricular foramen, while in the other direction it can be traced to the cerebral aqueduct. Below this groove the lateral wall and floor of the ventricle are formed by the subthalamus and hypothalamus.

In the *floor* of the ventricle there may be enumerated the following structures, beginning at the rostral end: the optic chiasma, infundibulum, tuber cinereum, mammillary bodies, and the subthalamus.

The *roof* of the third ventricle is formed by the thin layer of *ependyma*, which is stretched between the striæ medullares thalami of the two sides (Figs. 84, 85, 156). Upon the outer surface of this ependymal roof is a fold of pia mater in the transverse fissure. This is known as the *tela chorioidea*; and from it delicate vascular folds are invaginated into the ventricle, carrying a layer of ependyma before them by which they are, in reality, excluded from the cavity. These folds are the *chorioid plexuses*. There are two of them extending side by side from the interventricular foramina to the caudal extremity of the roof. Here they extend into an evagination of the roof above the pineal body, known as the suprapineal recess.

There are three openings into the third ventricle. The aqueduct of the cerebrum opens into it at the caudal end; while at the opposite extremity it communicates with the lateral ventricles through the two interventricular foramina.

THE THALAMUS

The thalamus is a large ovoid mass, consisting chiefly of gray matter, placed obliquely across the rostral end of the cerebral peduncle (Figs. 155, 156). Between the two thalami a deep median cleft is formed by the third ventricle. The *rostral or anterior end* is small and lies close to the median plane. It projects slightly above the rest of the dorsal surface, forming the *anterior tubercle* of the thalamus, and helps to bound the interventricular foramen (Fig. 85). The *caudal or posterior extremity* is larger and is separated from its fellow by a wide interval, in which the corpora quadrigemina appear. It forms a marked projection, the *pulvinar*, which overhangs the medial geniculate body and the brachia of the corpora quadrigemina (Figs. 88, 155). For purposes of description it is convenient to recognize four thalamic surfaces, namely, dorsal, ventral, medial, and lateral.

The **dorsal surface** of the thalamus is free and directed upward (Figs. 91, 155). It forms the floor of the transverse fissure of the cerebrum and is separated by this fissure from the parts of the cerebral hemisphere which overlie it, that is, from the fornix and corpus callosum. *Laterally* it is bounded by a groove which separates it from the caudate nucleus and contains a strand of longitudinal fibers, the *stria terminalis* and a vein, the *vena terminalis* (Figs. 155, 156). The dorsal surface is separated from the medial by a sharp ridge, the *tænia thalami*, which represents the torn edge of the ependymal roof of the third ven-

tricle. The *tæniæ* of the two sides meet in the stalk of the pineal body. The prominence of this torn edge of the roof is increased by a longitudinal bundle of fibers, the *stria medullaris thalami*. This fascicle, together with the closely related habenular trigone and the pineal body, belong to the epithalamus and will be described later.

The *dorsal surface* of the thalamus is slightly convex and is divided by a faint groove into two parts: a lateral area, covered by the *lamina affixa* and forming a part of the floor of the lateral ventricle; and a larger medial area, which forms

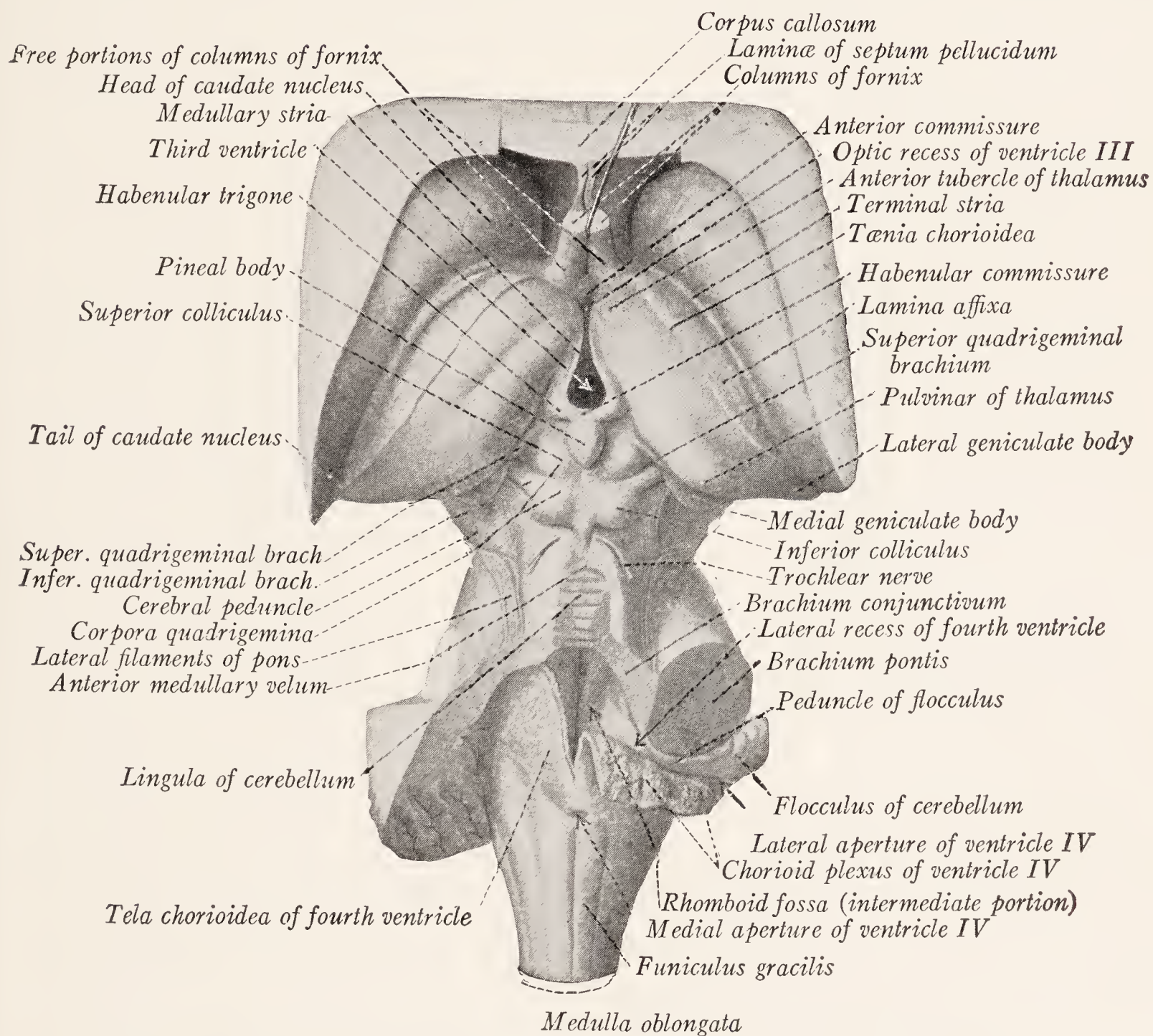

Fig. 155.—Dorsal view of the human brain stem. (Sobotta-McMurrich.)

the floor of the transverse fissure of the cerebrum. The oblique groove separating these two areas corresponds to the lateral border of the fornix (Figs. 155, 156). The lamina affixa is part of the ependymal lining of the lateral ventricle superimposed upon this part of the thalamus. It is not present in the sheep, where the fornix is larger and the entire dorsal surface of the thalamus belongs to the floor of the transverse fissure (Fig. 180). This fissure intervenes between the thalamus and the cerebral hemisphere (Fig. 156). It contains a fold of pia mater, known as the *tela chorioideae*, of the third ventricle (Fig. 85).

The **medial surface** of the thalamus forms the lateral wall of the third ventricle (Fig. 154). It is covered by the ependymal lining of that cavity. The medial surfaces of the two thalami are closely approximated, being separated from each other by the cleft-like space of the third ventricle, and are united across the median plane by a short bar of gray substance, the *massa intermedia*.

The **lateral surface** is hidden from view. It lies against the broad band of fibers, known as the internal capsule, which connects the cerebral hemispheres with the lower levels of the central nervous system. This surface is best examined in sections through the entire cerebrum (Figs. 156, 159). Many fibers stream out of the thalamus through its lateral surface and enter the internal capsule,

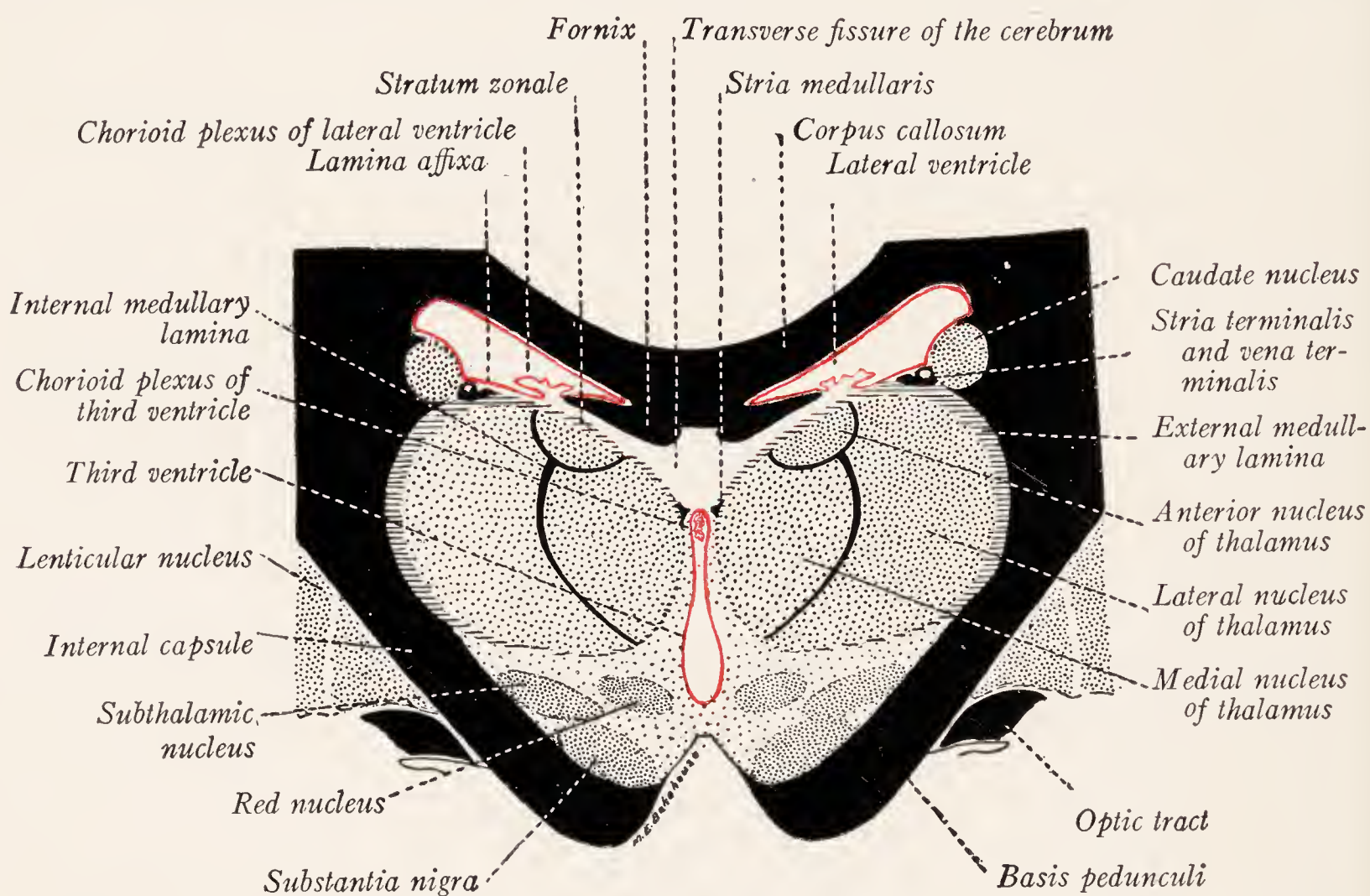

Fig. 156.—Diagrammatic frontal section through the human thalamus and the structures which immediately surround it.

through which they reach the cerebral cortex. To this important stream of fibers the name *thalamic radiation* is applied.

The **ventral surface** of the thalamus is directed downward and lies on the subthalamus and the tegmentum of the mesencephalon (Figs. 156, 159). Many fibers, representing such ascending tegmental paths as the medial lemniscus, spinothalamic tract, and brachium conjunctivum, enter the thalamus through this surface. A part of this ventral surface is formed by the medial and lateral geniculate bodies, which together constitute what has been called the *meta-thalamus*. They lie lateral to the rostral end of the mesencephalon.

Structure of the Thalamus.—The thalamus consists chiefly of gray matter, within which there may be recognized a number of nuclear masses. Its dorsal surface is covered by a thin layer of white matter which has been called the

stratum zonale. On the lateral surface next the internal capsule there are many myelinated fibers, which constitute the *external medullary lamina* (Figs. 156, 318). The medial surface is covered by a layer of *central gray matter*, continuous with that which lines the cerebral aqueduct, and forms part of the lateral wall of the third ventricle.

From the stratum zonale, which clothes its dorsal surface, there penetrates into the thalamus a vertical plate of white matter, the *internal medullary lamina*, which separates the medial from the lateral nucleus.¹ At the rostral extremity of its dorsal border the internal medullary lamina bifurcates and includes the anterior nucleus between its two limbs (Fig. 159, A).

The *anterior nucleus* of the thalamus lies just beneath the rostral portion of the dorsal thalamic surface. It protrudes somewhat above the general level of the dorsal surface, forming the anterior tubercle of the thalamus. It receives fibers from the mammillothalamic tract and is connected by ascending and descending fibers with the cortex of the gyrus cinguli.

The anterior nucleus consists of three parts, known as the anteromedial, anterodorsal and anteroventral nuclei. All three of these receive fibers from the mammillothalamic tract and have connections with the gyrus cinguli.

The *medial nucleus* of the thalamus, also known as the *dorsomedial nucleus*, is situated between the central gray matter of the third ventricle and the internal medullary lamina (Fig. 157, 2, MD).

This nucleus consists of two parts. A small magnocellular medial portion has fiber connections with the nuclei of the midline. It sends fibers to the hypothalamus but none to the cerebral cortex. The larger lateral portion has smaller cells. Its afferents are derived from the other thalamic nuclei and it has fiber connections with the granular cortex of the frontal lobe (Fig. 224).

The *nuclei of the midline* (Nuc. parataenialis, Nuc. paraventricularis anterior, Nuc. paraventricularis posterior, Nuc. centralis medialis, Nuc. rhomboidalis, Nuc. reuniens) are small groups of cells lying in the wall of the third ventricle and in the massa intermedia (Fig. 157, 1, M). Their chief connections are with the hypothalamus.

The *intralaminar nuclei*, situated within and surrounded by the fibers of the internal medullary lamina, include the nucleus paracentralis, the nucleus centralis lateralis and the centrum medianum. They are probably concerned with intrathalamic associations for they have no cortical connections and receive, as far as it is known, no ascending sensory fibers. The *centrum medianum* forms a large and conspicuous mass deeply placed in the thalamus (Figs. 157, 3, CM, 159, B).

The *lateral nucleus* lies between the internal and external medullary laminae anterior to the pulvinar. It is divided horizontally into two parts: a dorsally

¹ The terms "medial," "lateral" and "anterior" nuclei are so entrenched in the literature that it will be desirable to retain them at least until the new terminology for the thalamic nuclei is standardized and has come into general use. The thalamic nuclei have recently been studied in various mammals by Rioch (1929), LeGros Clark (1932), Ingram, Hannett and Ranson (1932), Crouch (1934), Papez and Aronson (1934). The studies by Walker (1938) on the primate thalamus have served as the source of much of the information contained in this chapter.

placed part, which is designated as lateral, and a ventral part. The *ventral part of the lateral nucleus* of the thalamus is composed of three parts: an anterior portion, the anterior ventral nucleus; an intermediate part, the lateral ventral nucleus; and a posterior part, which includes the posteromedial ventral nucleus and the posterolateral ventral nucleus (Fig. 157).

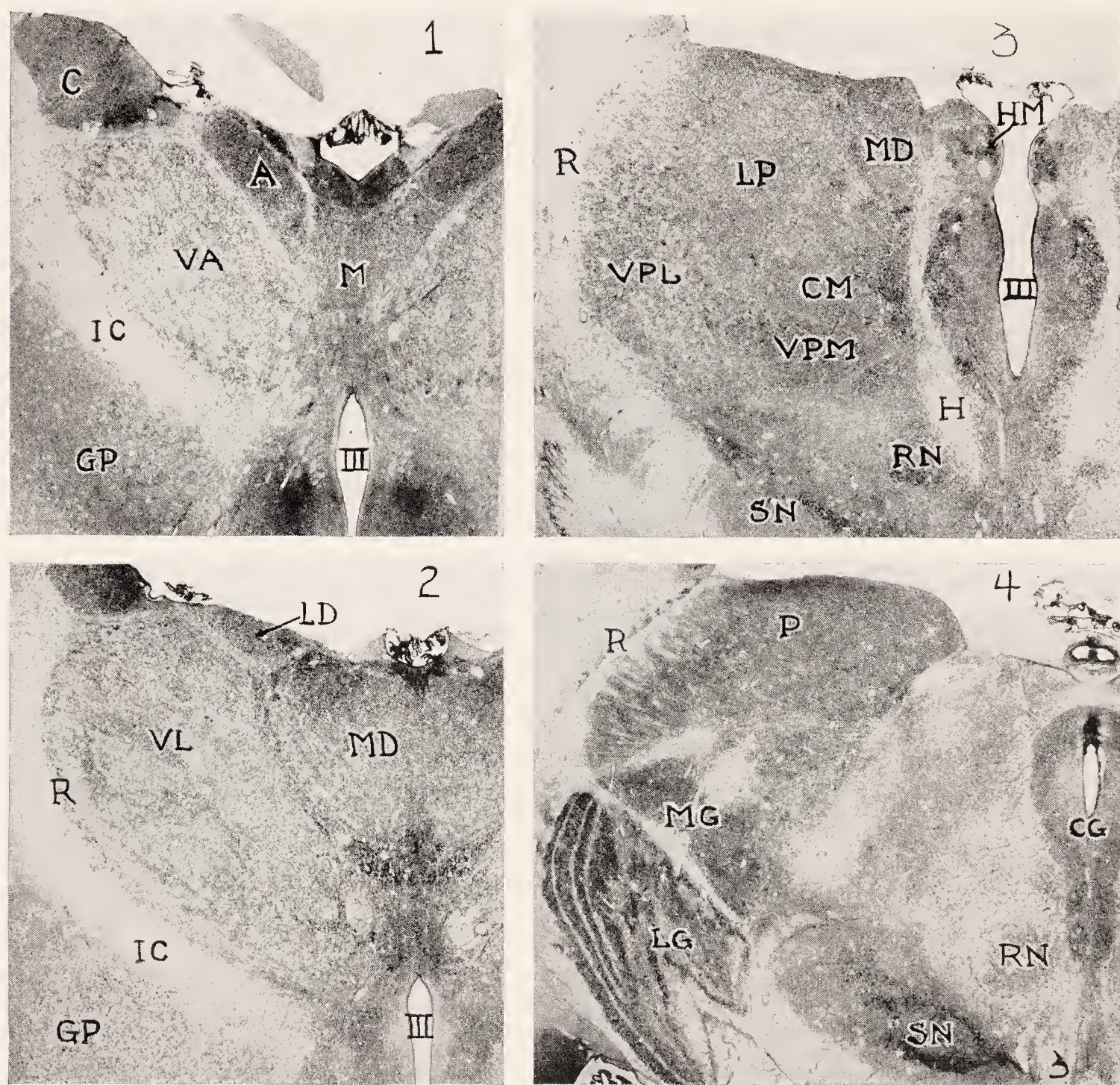

Fig. 157.—Photomicrographs from sections through the thalamus of the monkey (*Macaca mulatta*): *A*, Anterior nucleus; *C*, caudate nucleus; *CG*, central gray matter surrounding the cerebral aqueduct; *CM*, centrum medianum; *GP*, globus pallidus; *H*, habenulopeduncular tract; *HM*, medial habenular nucleus; *IC*, internal capsule; *LD*, dorsal lateral nucleus; *LG*, lateral geniculate body; *LP*, posterior lateral nucleus; *M*, nuclei of the midline; *MD*, dorsomedial nucleus; *MG*, medial geniculate body; *P*, pulvinar; *R*, reticular nucleus; *RN*, red nucleus; *SN*, substantia nigra; *VA*, anterior ventral nucleus; *VL*, lateral ventral nucleus; *VPL*, posterolateral ventral nucleus; *VPM*, posteromedial ventral nucleus; 3, third nerve; *III*, third ventricle.

The *posteromedial ventral nucleus* (Fig. 157, 3, *VPM*) is also known as the nucleus arcuatus and *nucleus semilunaris*. It lies against the ventrolateral surface of the centrum medianum and thus acquires its semilunar shape (Fig. 159, B). Within it terminate the fibers of the secondary trigeminal tracts. The *posterolateral ventral nucleus* lies lateral to the posteromedial and extends farther

dorsally and also farther toward the occiput (Fig. 157, 3, VPL). In it terminate the fibers of the spinothalamic tract and medial lemniscus. These two nuclei have fiber connections with the cortex of the posterior central gyrus (Fig. 224). By means of the thalamocortical fibers arising in them impulses are relayed from the medial lemniscus and from the spinothalamic and secondary trigeminal tracts to the somesthetic sensory cortex. Within the thalamus the receptive area for the face is located medially (posteromedial ventral nucleus) that for the leg laterally (lateral part of the posterolateral ventral nucleus) and that for the arm in an intermediate position (medial part of the posterolateral

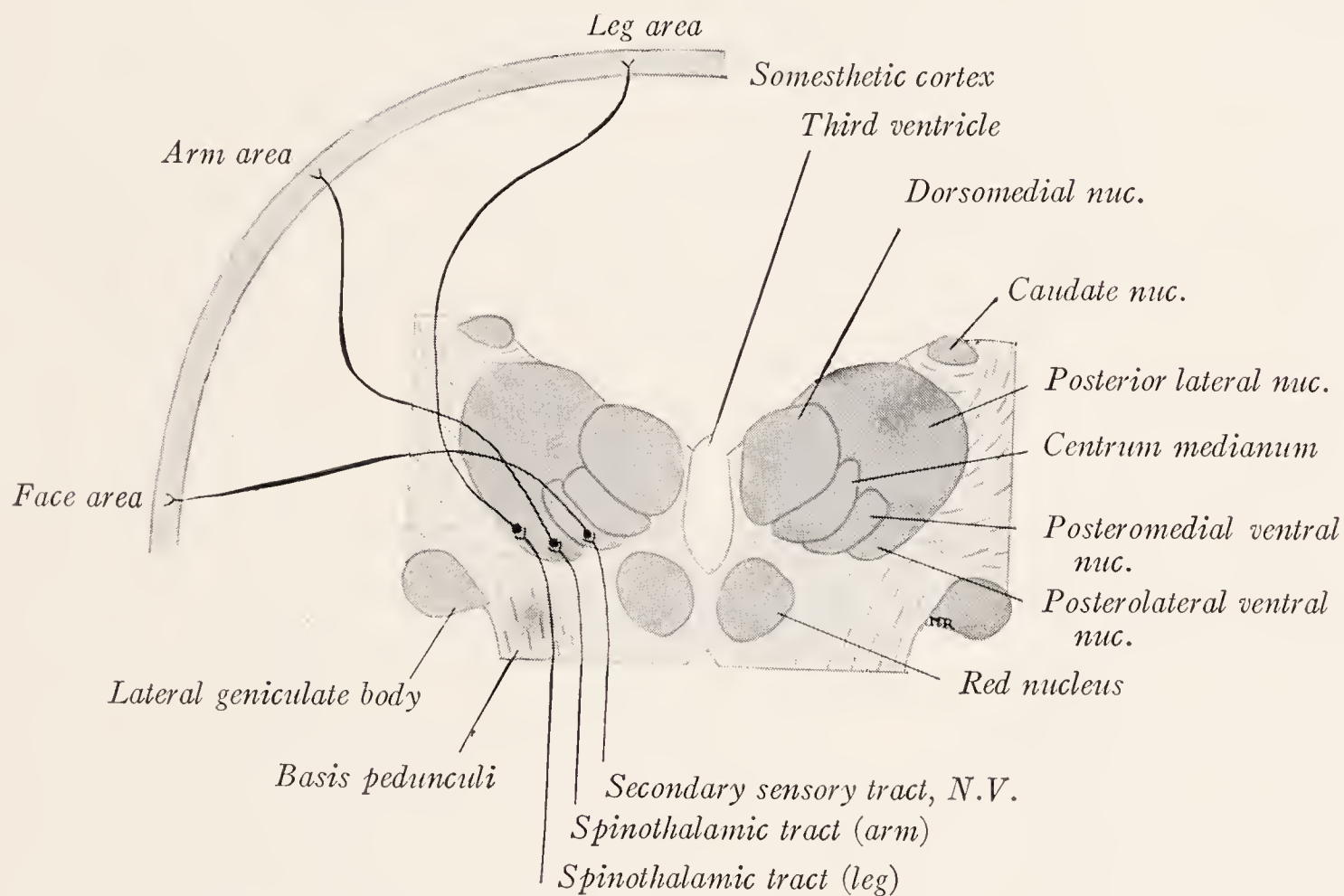

Fig. 158.—Diagram of afferent pathways through the thalamus.

ventral nucleus). These respective areas are connected with the corresponding areas of the sensory cortex by specific portions of the thalamic radiation (Fig. 158).

The *lateral ventral nucleus* lies in front of the posterolateral ventral nucleus (Fig. 157, 2, VL). It receives the fibers of the brachium conjunctivum and sends fibers to the motor cortex and in smaller numbers also to the premotor cortex of the frontal lobe (Fig. 224). It serves, therefore, as a relay station on the path from the cerebellum to the cerebral motor centers.

The most anterior part of the ventral division of the lateral nucleus is known as the *nucleus ventralis anterior* (Fig. 157, 1, VA). It sends no fibers to the cerebral cortex.

In the dorsal part of the lateral nucleus there are two nuclei designated respectively as the *dorsal lateral nucleus* and the *posterior lateral nucleus* (Fig. 157, 2, LD and 3, LP). Toward the occiput they become continuous with the pulvinar. They receive fibers from other thalamic nuclei and are connected by fibers with the cortex of the parietal lobe (Fig. 224).

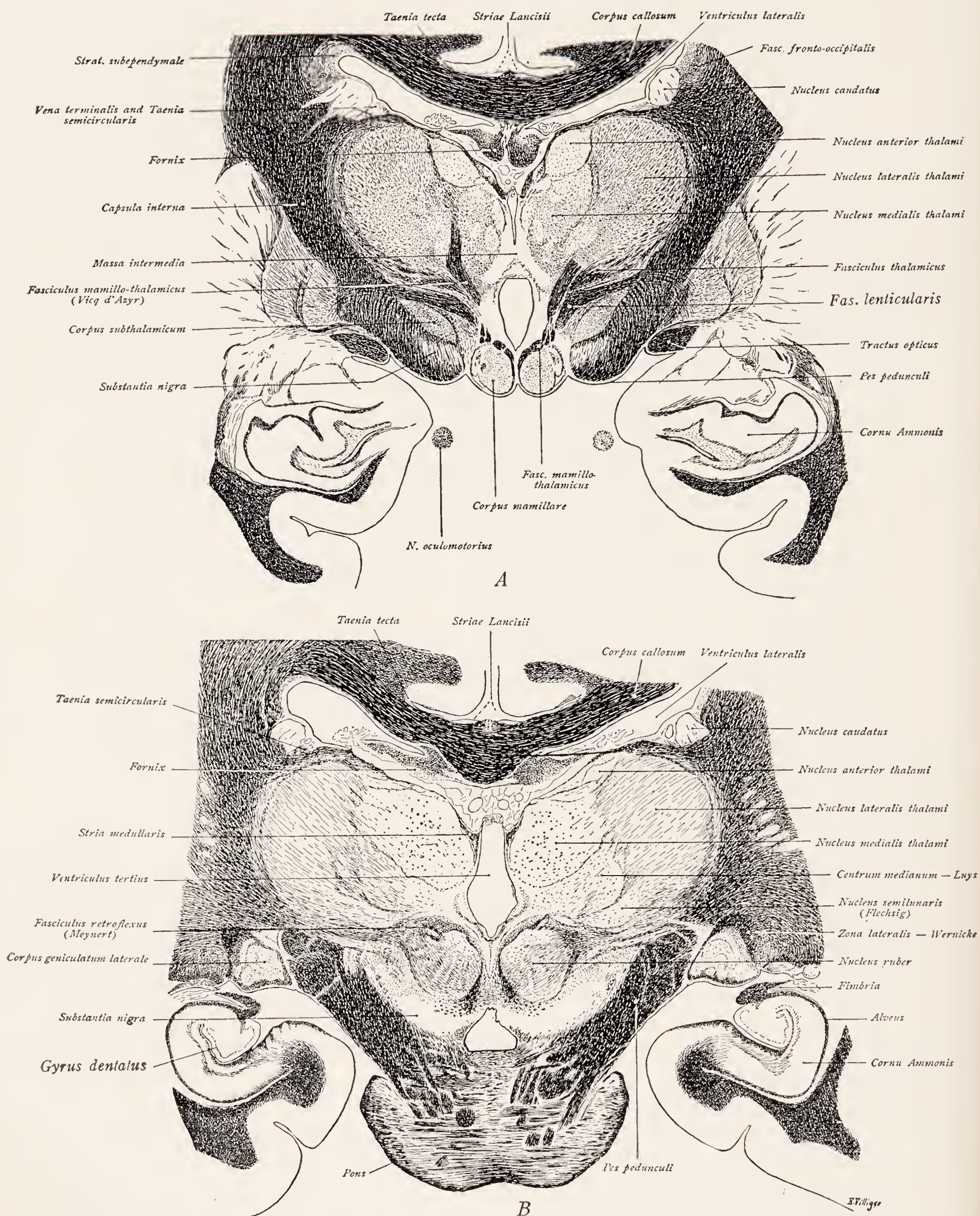

Fig. 159.—Frontal sections through the human diencephalon stained by the Weigert method. A, Through the mammillothalamic tract; B, through the centrum medianum (Villiger-Piersol).

The *pulvinar* is a large nuclear mass forming the posterior extremity of the thalamus. It was formerly incorrectly supposed to receive fibers from the optic tract. Fibers reach it from other thalamic nuclei and also from the

geniculate bodies. It has fiber connections with the cortex of the posterior parts of the parietal and temporal lobes. It is probably concerned in visual and auditory integrations.

The *nucleus reticularis* is a thin sheet of cells on the lateral surface of the thalamus lying between the external medullary lamina and the internal capsule.

The **metathalamus** which is composed of two small protuberances, the geniculate bodies, is from the developmental standpoint closely related to the lateral nucleus (Figs. 87-89, 360). The lateral geniculate body is an oval swelling in the course of the optic tract. Its connections will be more fully considered in the discussion of the course of the visual impulses. The *medial geniculate body* is overhung by the pulvinar, from which it is separated by a deep sulcus. It receives fibers by way of the inferior quadrigeminal brachium from the lateral lemniscus, which we have learned to know as the central auditory path from the cochlear nuclei. From it fibers run to the auditory area of the cerebral cortex (the thalamo-temporal or acoustic radiation).

Function.—The small thalamic nuclei which lie in the wall of the third ventricle and in the massa intermedia form a group commonly designated as the nuclei of the midline. This group is relatively constant throughout the vertebrate scale, and may perhaps be concerned with visceral sensibility and with the more primitive thalamic correlations such as occur in animals lacking a cerebral cortex. Thalamic nuclei of a second group develop later and serve as relay stations on the sensory pathways to the cerebral cortex. These include the posterolateral, posteromedial and lateral divisions of the ventral nucleus and the medial and lateral geniculate bodies. Nuclei of more recent phylogenetic development constitute a third group. No fibers from the main sensory tracts terminate in them but they receive impulses from the nuclei of the first group, correlate them and then pass them on to cortex lying outside the sensory areas. In this third group there are included the dorsal lateral and posterior lateral nuclei, the pulvinar and the small celled portion of the dorso-medial nucleus. The pulvinar appears to provide for integrations of auditory, visual and somatic sensory impulses.

Lesions in the lateral nucleus of the thalamus often cause, in addition to a loss or impairment of sensation on the opposite side of the body, intractable pain in the anesthetic regions. Any sensation evoked on the affected side may be extremely unpleasant or painful and bring about an excessive emotional response. These peculiar sensory disturbances involved in the *thalamic syndrome* have not yet been adequately explained.

The **ventral thalamus, or subthalamus**, is situated between the dorsal thalamus and the tegmentum of the mesencephalon and forms a zone of transition between these two structures (Fig. 159). The long sensory tracts of the tegmentum run through it on their way to the dorsal thalamus. The red nucleus and the substantia nigra project upward into it from the mesencephalon. An additional mass of gray matter is found in this region lateral to the red nucleus and ventral to the thalamus. It is known as the *subthalamic nucleus* (hypothalamic nucleus) and has the shape of a biconvex lens. Its function and fiber connections are not well understood.

The functions and connections of the subthalamic nucleus remain obscure. It is not, as has been assumed, a center for visceral innervation through the sympathetic system (Ranson, Kabat and Magoun, 1934). It is, on the contrary, a somatic motor coördination center receiving fibers from the corpus striatum and pyramidal tract. The zona incerta and fields of Forel, including the tegmental field (H), the thalamic fasciculus (H₁) and the lenticular fasciculus (H₂), are located in the subthalamus above and lateral to the rostral end of the red nucleus. These structures are described on p. 390 and illustrated in Figs. 309, 312 and 356. The entire ventral thalamus appears to have somatic motor functions and to play an important part in the regulation of certain stereotyped movements such as walking. It receives fibers from the cerebral cortex, the corpus striatum and the dorsal thalamus (Huber and Crosby, 1930; Hinsey, Ranson and McNattin, 1930).

THE EPITHALAMUS

The epithalamus includes the pineal body, stria medullaris, and *habenular trigone*. The latter is a small triangular area located on the dorsomedial aspect of the thalamus rostral to the pineal body (Figs. 154, 155). In the sheep, as in most other mammals, it is much larger than in man and bulges both dorsally and medially beyond the surface of the thalamus (Figs. 84, 91). It marks the position of the *habenular nucleus*, an olfactosomatic correlation center, which receives fibers from the *stria medullaris*, a fascicle which runs along the border between the dorsal and medial surfaces of the thalamus subjacent to the *tænia thalami* (Figs. 155, 156). The stria medullaris takes origin from the olfactory centers on the basal surface of the cerebral hemisphere and, partially encircling the thalamus, reaches the habenular ganglion, in which it ends. Not all of the fibers terminate on the same side; some cross to the ganglion of the opposite side, forming a transverse bundle of myelinated fibers which joins the caudal end of the two ganglia together and is known as the *habenular commissure*. From the cells in this ganglion arises a bundle of fibers, known as the *fasciculus retroflexus* of Meynert or the tractus habenulopeduncularis. This bundle of fibers is directed ventralward toward the base of the brain and ends in the interpeduncular ganglion (Fig. 346, i pe). The stria medullaris, habenular ganglion, and fasciculus retroflexus are all parts of an arc for olfactory reflexes, as indicated in Fig. 211. According to Edinger (1911) the cells, from which the stria medullaris arises, are intimately related to a bundle of ascending fibers from the sensory nuclei of the trigeminal nerve. If this be true, this olfactory mechanism may receive afferent impulses from the nose, mouth, and tongue and be concerned with feeding reflexes.

The **pineal body** is a small mass, shaped like a fir cone, which rests upon the mesencephalon in the interval between the two thalami. Its base is attached by a short stalk to the habenular and posterior commissures, and into the stalk there extends the small pineal recess of the third ventricle. The pineal body is a rudimentary structure and is not composed of nervous elements. In some vertebrates, certain lizards, for example, it is more highly developed, resembles in structure an invertebrate eye, and lies close to the dorsal surface of the head.

The **posterior commissure** is a large bundle of fibers which crosses the median plane dorsal to the point where the cerebral aqueduct opens into the third ventricle (Fig. 154). Some of its fibers serve to connect together the two superior colliculi, but the source and termination of most of its fibers remain obscure.

THE HYPOTHALAMUS

The hypothalamus includes the optic chiasma, corpora mammillaria, tuber cinereum, infundibulum, and hypophysis. The *mammillary bodies* are a pair of small spheric masses of gray matter, situated close together in the interpeduncular space rostral to the posterior perforated substance (Figs. 82, 83, 86, 154). Each is enclosed in a white capsule and projects as a rounded white eminence at the base of the brain (Fig. 159, A). Each mammillary body is composed of two nuclear masses: a large medial group and a smaller lateral collection of cells. Each of these nuclei receives fibers from the hippocampus, which sweep in a broad curve around the thalamus, forming a bundle known as the *fornix* (Figs. 204, 205). This descends in front of the interventricular foramen and reaches the mammillary body, within which a large part of these fibers end. From the dorsal aspect of the medial nucleus springs a stout fascicle, which runs dorsally, to end in the anterior nucleus of the thalamus, and is known as the *mammillothalamic tract* (Figs. 159, A, 204, 205). A short distance from the mammillary body there branches off from this tract another, the *mammillotegmental tract*, which runs caudally in the tegmentum of the mesencephalon and ends in the dorsal tegmental nucleus. The lateral nuclear mass is also connected with the tegmentum by way of the *peduncle of the mammillary body* (Fig. 211).

The **tuber cinereum**, as seen from the ventral surface of the brain (Figs. 82, 83, 86), is a slightly elevated gray area rostral to the mammillary bodies. To it there is attached the funnel-shaped stalk of the hypophysis, known as the *infundibulum*. The *hypophysis* is a small gland of internal secretion, which interests us here because its posterior portion is developed as an outpocketing of the ventral wall of the diencephalon, to which it remains attached by the infundibulum.

The hypothalamus contains important visceral motor centers. When it is stimulated it throws the entire sympathetic system into activity causing dilation of the pupils, erection of hair, constriction of the blood vessels and other signs of sympathetic activity. The emotional reactions of fear and rage which are manifested by visceral as well as somatic activity are largely mediated through the hypothalamus. Its destruction impairs or even temporarily abolishes emotional reactions. Decorticate cats, in which the hypothalamus has been freed from the inhibitory control of the cerebral cortex, exhibit the physical signs of rage on the slightest provocation; but if the hypothalamus is also cut away this emotional behavior can no longer be elicited. (Bard, 1928; Ranson and Magoun, 1939.)

Lesions in the caudal part of the hypothalamus by interrupting the paths that descend from it through the brain stem cause somnolence and a loss in the capacity to maintain a normal body temperature. Somnolence, hypothermia and polyuria are recognized as signs of hypothalamic damage in man.

Resting upon the optic tract lateral to the chiasma is a compact group of rather large cells, the supraoptic nucleus. Fibers which arise in this nucleus along with some other fibers of hypothalamic origin run through the infundibular stalk to the posterior lobe of the hypophysis. Through this hypothalamico-hypophyseal tract the hypothalamus is in position to influence hypophyseal functions. Interruption of this tract causes a deficit of the antidiuretic hormone formed by the posterior lobe of the hypophysis, resulting in the polyuria and polydipsia of diabetes insipidus (Fisher, Ingram and Ranson, 1938).

THE VISUAL APPARATUS

The **retina** presents for consideration three layers of superimposed nervous elements: (1) the visual cells, (2) the bipolar cells, and (3) the ganglion cells (Fig. 160). These, with some horizontally arranged association neurons and supporting elements, form the nervous portion of the retina and are derived from the inner layer of the optic cup. The pigmented stratum of the retina is derived from the outer layer of the cup.

The *visual cells* are bipolar elements, whose perikarya are located in the *outer nuclear layer* (Fig. 160). Each presents an external process in the form of

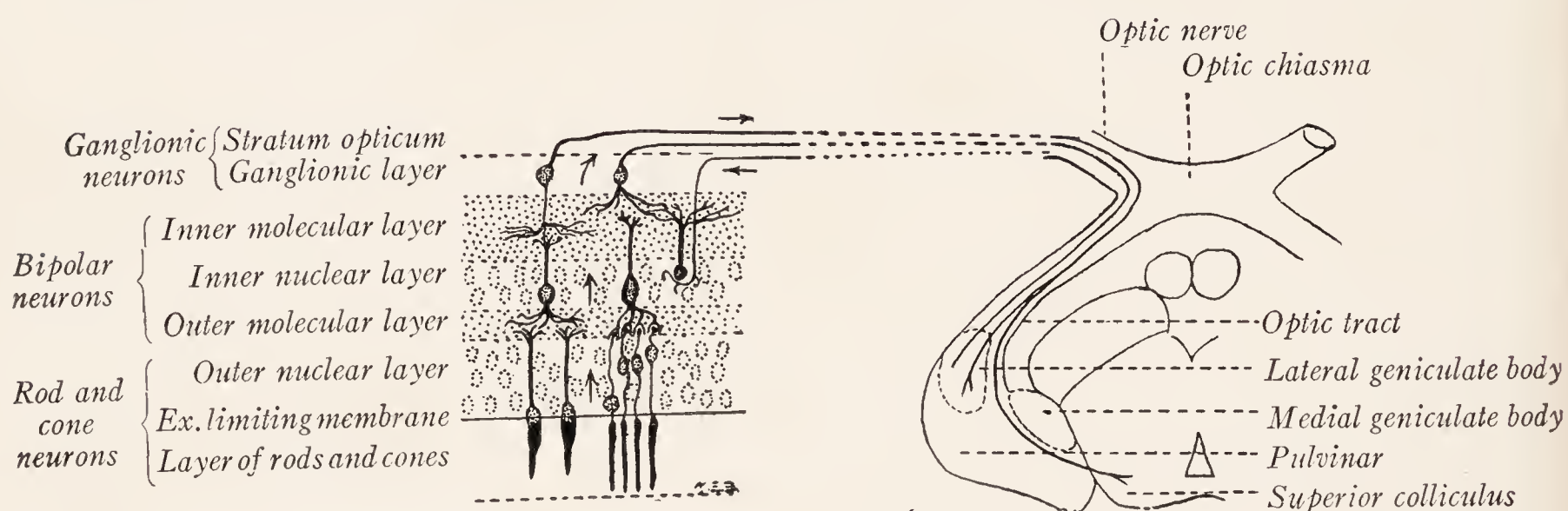

Fig. 160.—Schematic representation of the retina and the connections established by the optic nerve-fibers.

a *rod* or *cone*, so differentiated as to respond to photic stimulation and thus to serve as a visual receptor. The other process terminates in the *outer molecular layer* in relation to processes from the *bipolar cells*. These latter elements have their perikarya in the *inner nuclear layer* and branches in the inner and outer molecular layers. The *ganglion cells* send their dendrites into the *inner molecular layer*, where they are related to the inner branches of the bipolar cells; while the axons form the innermost stratum of the retina, the *stratum opticum*, through which they enter the optic nerve. The nerve also contains some efferent fibers which terminate in the retina (Arey, 1916). It will be apparent from Fig. 160 that the visual cells are the receptors and neurons of the first order in the optic path. The impulses are transmitted through the bipolar cells to the ganglion cells, whose axons, in turn, carry them by way of the optic nerves to the superior colliculus, pretectal region, and lateral geniculate body. The rods are more sensitive to low intensities of light and serve in twilight vision. When the light

is adequate the cones are the more efficient receptors. They are responsible for sharp vision and for color discrimination. The cones alone are present in the fovea where vision is the sharpest and sensibility to color at the maximum. The part of the retina responsible for central vision is the macula lutea. It is located a little to the temporal side of the posterior pole.

The Optic Chiasma and Optic Tracts.—The optic nerve emerges from the bulbus oculi at the nasal side of the posterior pole and, after entering the cranium through the optic foramen, unites with its fellow of the opposite side to form the optic chiasma, in which a partial decussation of the fibers takes place (Fig.

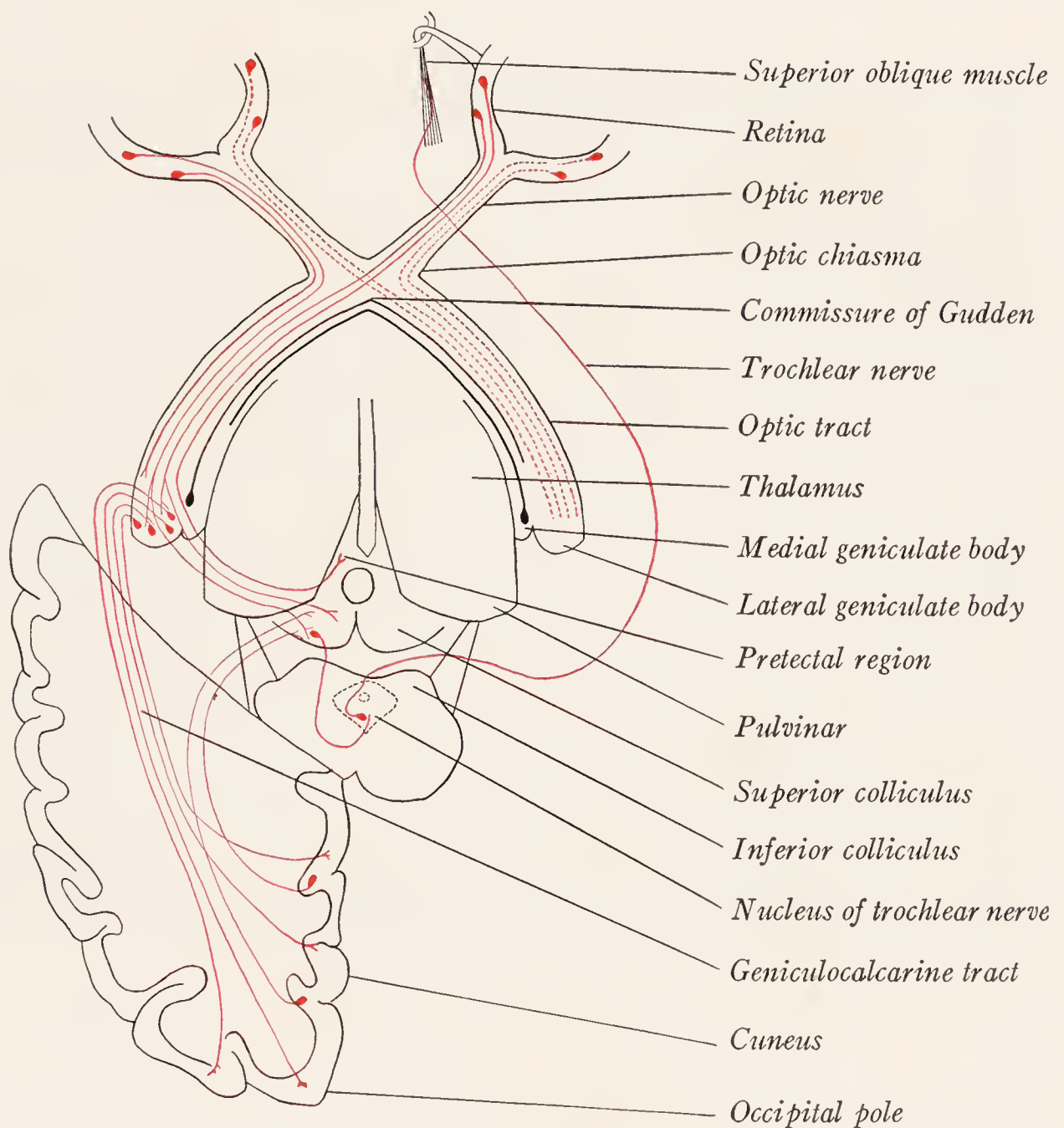

Fig. 161.—Schematic representation of the optic pathways.

161). Beyond the decussation fibers from both retinae are continued in each of the optic tracts. In the chiasma the fibers from the two optic nerves are so distributed that each tract receives the fibers from the lateral half of the retina of its own side and those from the medial half of the opposite retina. The optic tracts partially encircle the ends of the cerebral peduncles. Each tract divides into a medial and a lateral root, of which the former goes to the medial geniculate body and does not consist of optic nerve-fibers. The *lateral root* is much larger and runs to the *lateral geniculate body*, the *pretectal region* and to the *superior colliculus* of the corpora quadrigemina (Barris, Ingram and

Ranson, 1935). In addition to the optic fibers each tract contains a bundle of fibers, known as the *commissure of Gudden*, which crosses the median plane in the posterior part of the optic chiasma and connects the medial geniculate bodies of the two sides. These are the fibers which form the *medial root* of the optic tract.

The *pretectal region* is the zone of transition between the thalamus and tectum. It is situated lateral to the posterior commissure and rostral to the superior colliculus. The optic fibers which subserve the pupillary light reflex enter it and bilateral lesions of this part of the brain abolish the reflex (Ranson



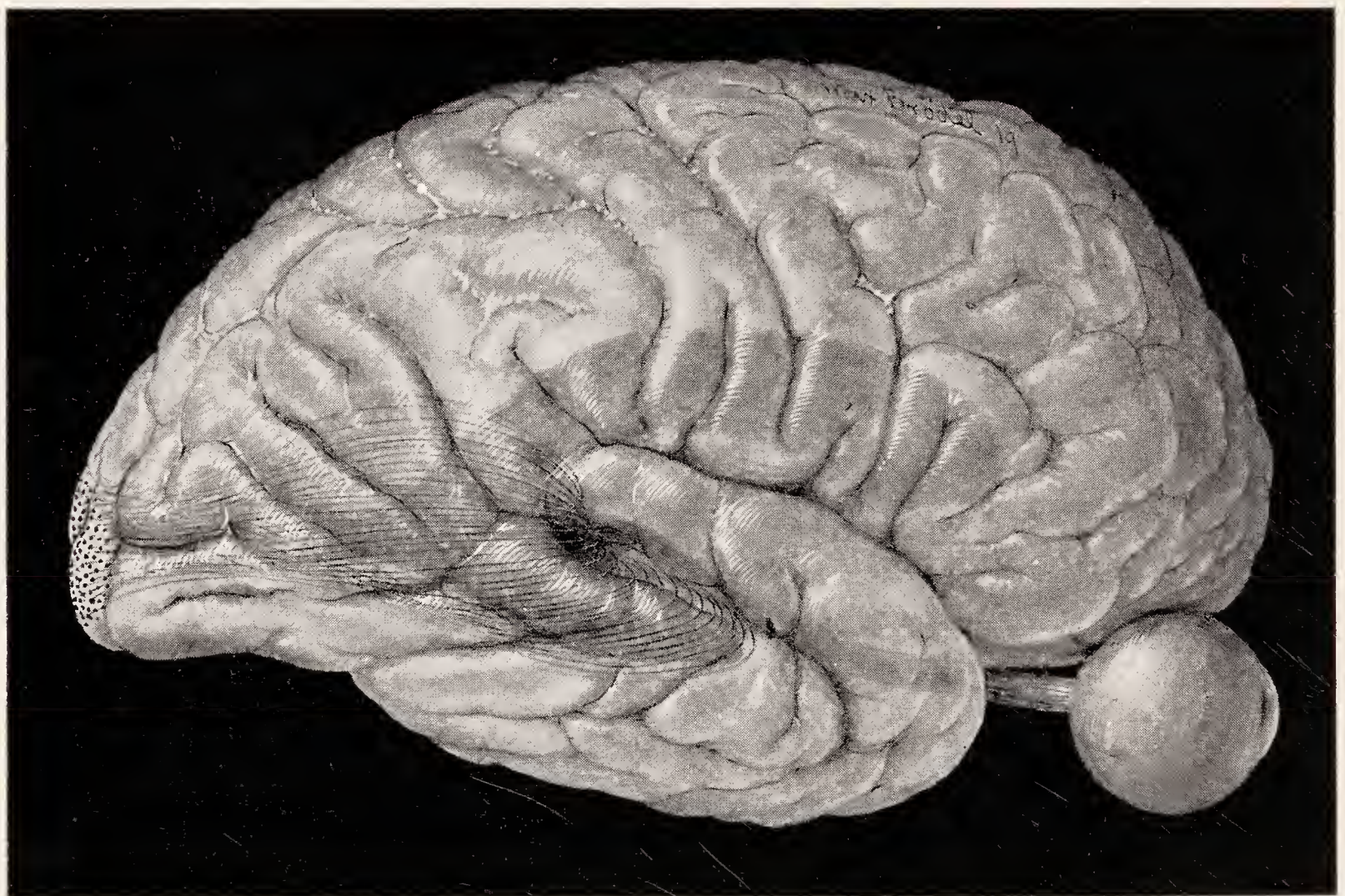

Fig. 162.—The geniculocalcarine tract. The bundles which arch upward and backward around the lateral ventricle above the level of its posterior horn do not belong to this tract. (Cushing.)

and Magoun, 1933; Magoun and Ranson, 1935). The *superior colliculus* is not concerned with pupillary reactions but is responsible for somatic optic reflexes, such as movements of the head and eyes in response to visual stimuli.

There never was any satisfactory evidence to show that the superior colliculus is in any way concerned with pupillary constriction. Since the pretectal region mediates the pupillary light reflex in the cat and monkey there is every reason to believe that it does so in man. Perhaps in man part of the pretectal region may underlie the rostral border of the superior colliculus (Kappers, Huber and Crosby, 1936), but this would not justify the statement that in man the superior colliculus mediates the pupillary light reflex. In the monkey it is known that this reflex is mediated through the pretectal region (Magoun, Atlas, Hare and Ranson, 1936).

The Geniculocalcarine Tract.—The lateral geniculate body receives impulses from the retina by way of the optic nerve and relays them to the cerebral cortex where they give rise to visual sensations. It is connected with the striate area or visual cortex (Fig. 221) by the geniculocalcarine tract. Many of the fibers of this bundle are at first directed forward and lateralward from the lateral geniculate body above the inferior horn of the lateral ventricle, and then, bending lateralward through the sublenticular part of the internal capsule and finally backward, they run through the external sagittal stratum of the temporal and occipital lobes to the striate area of the occipital cortex (Figs. 162 and 360–362). The internal sagittal stratum was formerly thought to contain visual fibers and was often designated as the optic radiation. But it is now known that the geniculocalcarine fasciculus contains all of the visual fibers and that this bundle occupies the external sagittal stratum (Brouwer, 1926; Putnam, 1926; Rioch, 1929; Poliak, 1932; Barris, Ingram, and Ranson, 1935).

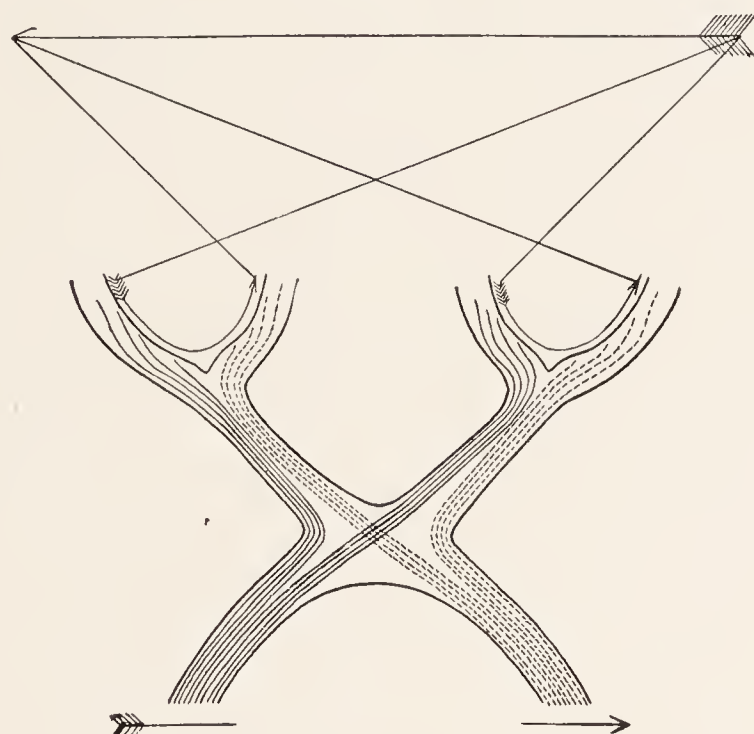

Fig. 163.—Diagram to show why destruction of one optic tract causes blindness in both eyes for the opposite lateral half of the field of vision.

Hemianopsia.—The significance of the partial decussation in the chiasma is made clear by Figs. 161 and 163. The properties of the refracting media of the eyes are such that images of objects to the left of the axis of vision are produced on the nasal side of the left retina and the temporal side of the right retina. And, due to the manner of decussation of the optic nerve-fibers, impulses from both these sources reach the visual area of the right cortex. In the same way the visual cortex of the left side receives impressions from objects to the right of the axis of vision. That is to say, the sensory representation of the outer world in the cerebral cortex is contralateral in the case of sight just as it is in the case of cutaneous sensations. Furthermore, it will be evident that, while destruction of one optic nerve causes total blindness in the corresponding eye, destruction of one optic tract, lateral geniculate body, or geniculocalcarine fasciculus, or the visual cortex of one hemisphere will produce blindness in both eyes for the

opposite lateral half of the field of vision. This condition is known as *hemianopsia*, and is produced by a lesion in the optic pathway anywhere behind the chiasma. For some reason, not well understood, in hemianopsia from cortical lesions macular vision is usually spared. Lesions of the temporal lobe often involve the geniculocalcarine fasciculus and cause blindness in the opposite field of vision. Frequently only the fibers from upper or lower quadrants are involved, producing a quadrantic hemianopsia.

CHAPTER XV

THE EXTERNAL CONFIGURATION OF THE CEREBRAL HEMISPHERES

Development.—The *cerebral hemispheres* are formed by the evagination of the lateral walls of the telencephalon, the rest of which remains as the boundary of the rostral part of the third ventricle, and is known as the *telencephalon medium*. The cavities of the evaginated portions are known as the *lateral ventricles* and communicate with the third ventricle by way of the interventricular foramina (Figs. 14–16). Each of the cerebral hemispheres consists of two ventrally placed portions, the *rhinencephalon* or olfactory lobe and the *corpus striatum*, and a third part, more extensive than the others, the *pallium* or primitive cerebral cortex. The pallium expands more rapidly than the other parts, both rostrally and caudally, and comes to overlies the diencephalon, from which it is separated by the transverse fissure (Fig. 16). The fold of pia mater which is inclosed within this fissure is known as the *tela chorioidea*; and from it a vascular plexus grows into the lateral ventricle through the thin portion of the medial wall of the hemisphere, where this is attached to the diencephalon. This forms the *chorioid plexus* of the lateral ventricle and carries before it an epithelial covering from the ependymal lining, by which it is, in reality, excluded from the ventricular cavity. This invagination of the medial wall of the hemisphere produces the *chorioid fissure*. Ventrally the thickened part of the hemisphere, known as the *corpus striatum*, remains in uninterrupted continuity with the thalamus.

At first the *cerebral hemisphere* has a relatively large cavity and thin walls. As the pallium and ventricle enlarge they become bent around the thalamus and corpus striatum (Fig. 16). The hemisphere becomes bean shaped and expands rostrally to form the *frontal lobe*, caudally to form the *occipital lobe*, and ventrolaterally to form the *temporal lobe* (Fig. 164). Into each of these there is carried a prolongation of the lateral ventricle forming respectively the *anterior*, *posterior*, and *inferior horns*. Between the temporal and frontal lobes a deep fossa appears which is the forerunner of the lateral fissure. At the bottom of this fossa is the *insula*, a portion of the cortex which overlies the corpus striatum and develops more slowly than the surrounding areas (labelled lateral fissure, Fig. 164). Folds from the surrounding cortex close in over the insula, burying it from sight in the adult brain. These folds are known as the *opercula*, and the deep cleft which separates them as the *lateral fissure*.

Development of the Cerebral Cortex.—At first the pallium, like other parts of the neural tube, consists of three primitive zones: the ependymal, mantle, and marginal layers. But during the third month neuroblasts migrate outward from the ependymal and mantle layers into the marginal zone and there give rise to a superficial layer of gray matter—the cerebral cortex. Nerve-fibers from these neuroblasts and others growing into the hemisphere from the thalamus accumulate on the deep surface of the developing cortex and form the white medullary substance of the hemisphere. As the brain increases in size the area of the cortex expands out of proportion to the increase in volume of the white medullary layer upon which it rests, and is thrown into folds or gyri separated by fissures or sulci. All the larger mammalian brains present well-

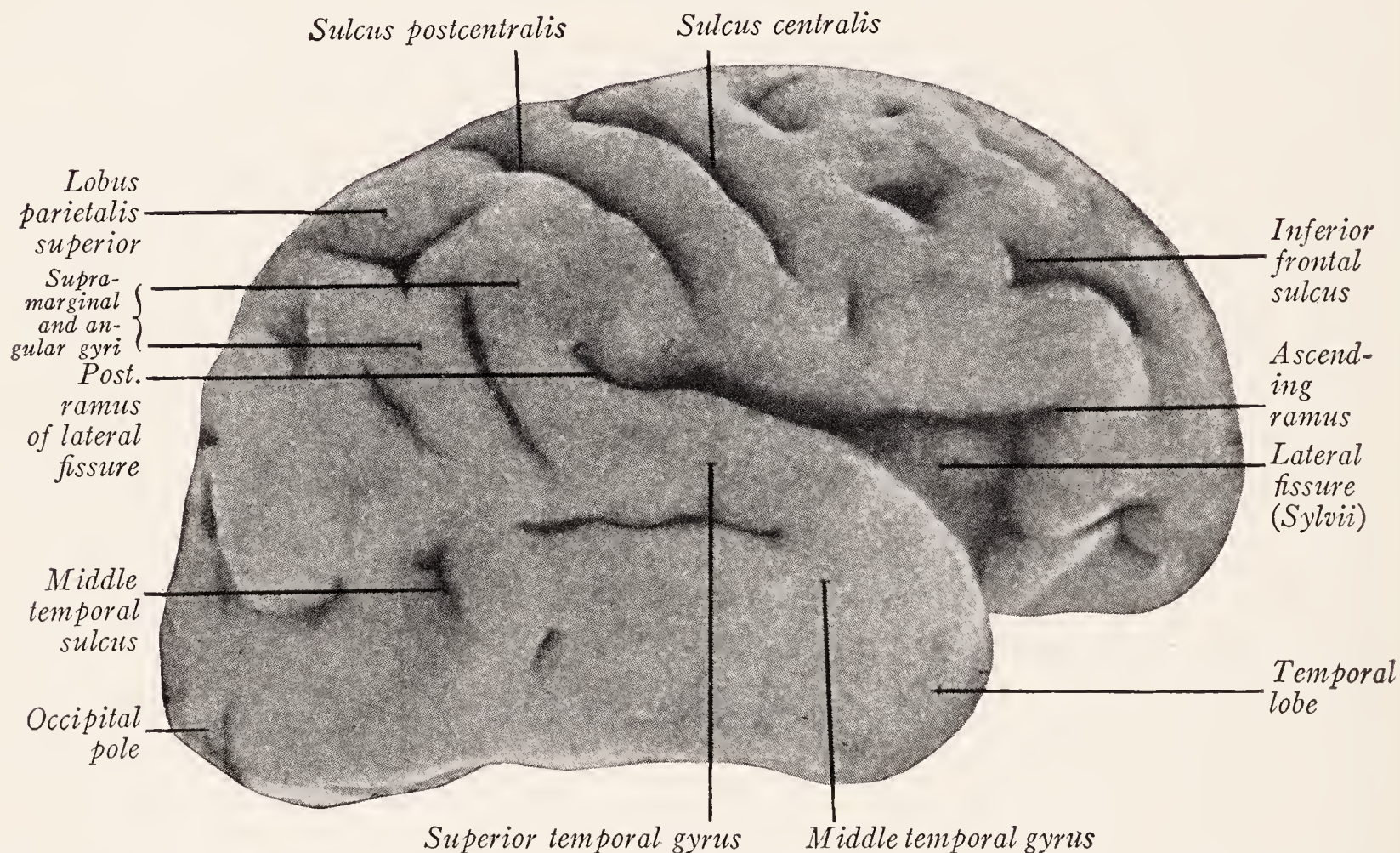

Fig. 164.—Lateral view of the right cerebral hemisphere from a seven months' fetus. (Kollmann.)

developed gyri, while the smaller brains are smooth; and it would thus appear that the size of the brain is an important factor in determining the amount of folding that occurs in the cortex.

As we shall learn, the cortex does not differentiate in exactly the same manner throughout, but may be subdivided into structurally and functionally distinct areas. The sulci develop in more or less definite relation to these areas, the great majority making their appearance along the boundary lines between them. These are known as *terminal sulci*, of which the rhinal fissure and central sulcus are examples. Sometimes the folding occurs entirely within such an area, *i. e.*, along its axis, producing what is known as an *axial sulcus*. But there are still others in which the relation to these functional areas is not so evident. The arrangement of the fissures and sulci in a seven months' fetus is shown in Fig. 164.

The Development of the Septum and Commissures.—The two hemispheres are connected by the *lamina terminalis*, which serves as a bridge for fibers which cross from one hemisphere to the other. These form three important bundles: the *anterior commissure*, the *hippocampal commissure*, and the *corpus callosum*. The two former connect the olfactory portions of the hemispheres, while the latter is the great commissure of the non-olfactory cortex or neopallium.

Everyone admits that the anterior commissure develops in the lamina terminalis (Fig. 165); and the corpus callosum and hippocampal commissures are said to form in its dorsal part (Streeter, 1912). According to this account the lamina terminalis becomes stretched by the great development of the corpus callosum and appropriates part of the paraterminal body. This is the portion of the rhinencephalon that lies immediately rostral to the lamina terminalis in the medial wall of each hemisphere. Eventually the lamina terminalis presents a large cut surface in the median sagittal section and includes the com-

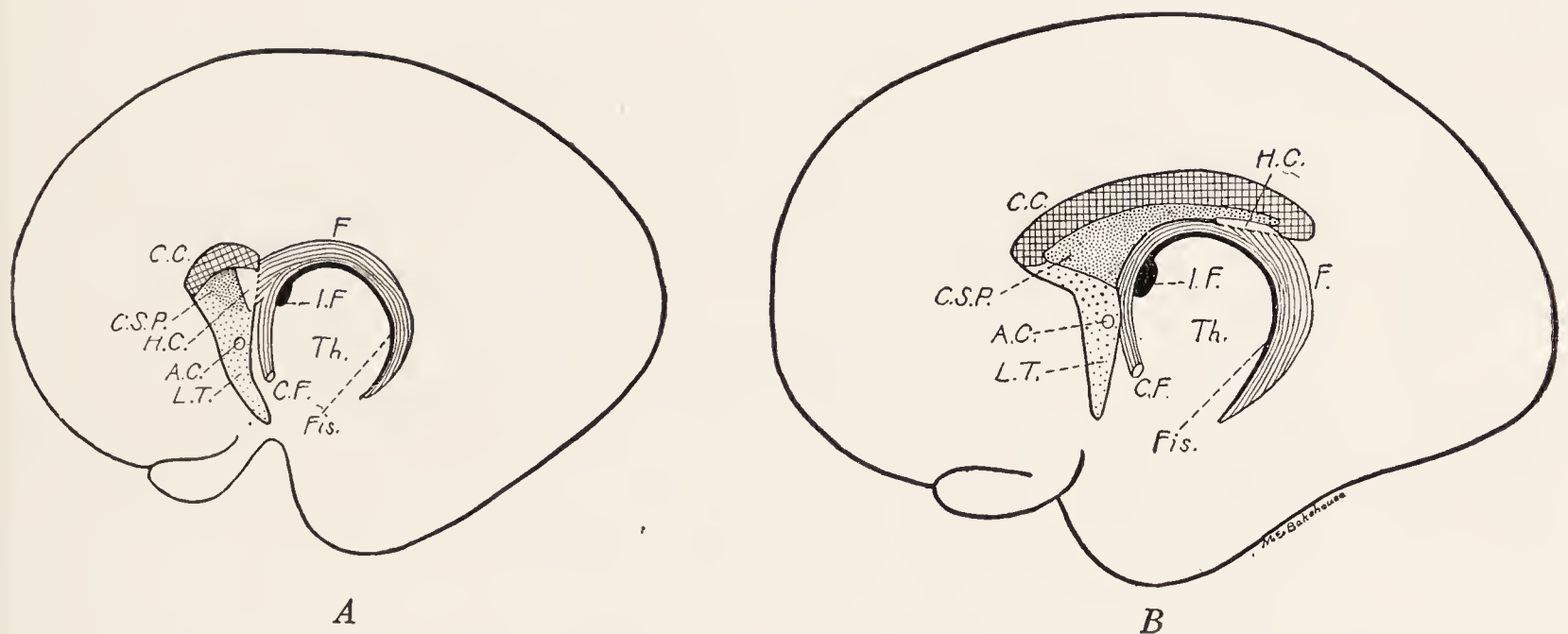

Fig 165.—Schematic representation of the development of the septum pellucidum and telencephalic commissures: A. C., Anterior commissure; C. C., corpus callosum; C. F., *columna fornicis*; C. S. P., *cavum septi pellucidi*; F., fornix; H. C., hippocampal commissure; I. F., *inter-ventricular foramen*; Fis., *chorioid fissure*; L. T., *lamina terminalis*. (Based on drawings of models of the telencephalon of a four months' fetus (A) and of a five months' fetus (B) by Streeter.)

missures as well as the septum pellucidum. The portion of the lamina terminalis which enters into the formation of the septum becomes hollow as a result of the stretching to which it is subjected, and the resulting cavity is known as the *cavum septi pellucidi*.

The **cerebral hemispheres** are incompletely separated from each other by the *longitudinal fissure* of the cerebrum, at the bottom of which lies a broad band of commissural fibers, the *corpus callosum*, which forms the chief bond of union between them. Each hemisphere has three surfaces: a convex *dorsolateral surface* (Fig. 166), a *median surface* flattened against the opposite hemisphere (Fig. 170), and a very irregular ventral or *basal surface*. A *dorsal border* separates the dorsolateral from the medial surface; and a *lateral border* marks the transition between the dorsolateral and basal surfaces. One may recognize also *frontal*, *occipital*, and *temporal poles* (Fig. 166). The long axis of the hemi-

sphere extends between the frontal and occipital poles, and in man is placed almost at right angles to the long axis of the body (Fig. 37); while in other mammals it corresponds more nearly to the body axis. On this account it will be convenient in the description of the human cerebral hemisphere to take the occiput as a point of reference and use the term "posterior" in place of "caudal." Otherwise our directive terms remain the same as in the diencephalon—rostral or anterior, dorsal or superior, and ventral or inferior—except that for the term "ventral" we shall often use the word "basal."

The **cerebral cortex** is a layer of gray matter spread over the surface of the hemisphere; and its area is greatly increased by the occurrence of folds or gyri separated by deep sulci. That part of the cortex which belongs to the rhinencephalon and is phylogenetically the oldest is designated as the archipallium. It is separated from the newer and in mammals much larger neopallium or non-olfactory cortex by the *rhinal fissure* (Figs. 83, 171).

The Neopallium.—The development of the neopallium is so much greater in man than in the sheep, and the arrangement of the gyri and sulci is so different in the two forms, that but little can be learned by a cursory comparison of these structures in the two brains. We shall, accordingly, confine our attention almost exclusively to the arrangement of the neopallium in man.

THE DORSOLATERAL SURFACE OF THE HEMISPHERE

By means of some of the more important sulci the cortex is marked off into well-defined areas, known as the *frontal*, *parietal*, *temporal*, and *occipital lobes* (Fig. 167). To these should be added a lobe buried at the bottom of the lateral fissure and known as the *insula* (Fig. 169). In the delimitation of these lobes the *lateral fissure* and the *central sulcus* play a prominent part. Some of the more important sulci are designated as fissures. This usage is regulated by custom, but it may be said that a number of the fissures are invaginations of the entire thickness of the wall of the hemisphere and produce corresponding elevations projecting into the lateral ventricle.

The **lateral cerebral fissure**, or fissure of Sylvius, begins on the basal surface of the brain as a deep cleft lateral to the anterior perforated substance (Fig. 172). From this point it extends lateralward between the temporal and frontal lobes to the lateral aspect of the brain, where it divides into three branches (Figs. 166, 167). The *anterior horizontal ramus* of the lateral fissure runs rostrally and the *anterior ascending ramus* dorsally into the frontal lobe. The *posterior ramus* of the lateral fissure is much longer, and runs obliquely toward the occiput and at the same time somewhat dorsally. The terminal part turns dorsally into the parietal lobe. This fissure is, in reality, a deep fossa, at the bottom of which lies the insula. It separates the frontal and parietal lobes, which lie dorsal to it, from the temporal lobe.

The **central sulcus** or fissure of Rolando runs obliquely across the dorsolateral surface of the hemisphere, separating the frontal from the parietal lobe (Figs.

166, 167). It begins on the medial surface of the hemisphere a little behind the middle of the dorsal border and extends in a sinuous course rostrally and toward the base, nearly reaching the posterior ramus of the lateral fissure. It makes an angle of about 70 degrees with the dorsal border. It is customary to recognize two knee-like bends in this sulcus; one located at the junction of the dorsal and middle thirds with concavity forward, and the other at the junction of the middle and basal thirds with concavity backward. If the margins of the sulcus are pressed apart a deep annectant gyrus may often be seen extending across it, by which the continuity of the sulcus is to some extent interrupted. This is explained by the fact that the sulcus usually develops in two pieces, which become united as the depth of the sulcus increases.

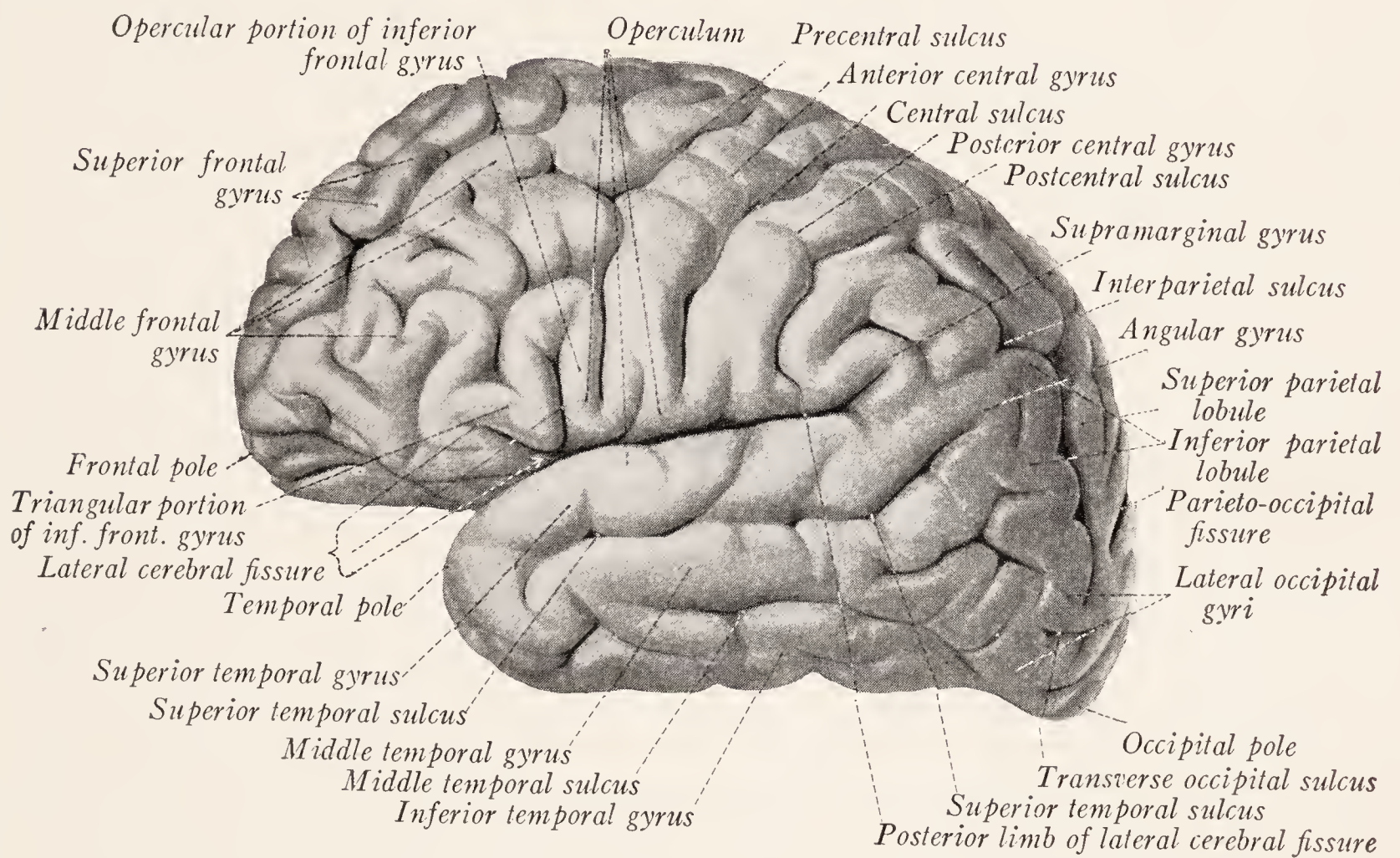

Fig. 166.—Lateral view of the human cerebral hemisphere. (Sobotta-McMurrich.)

Lobes.—The *frontal lobe* lies dorsal to the lateral cerebral fissure and rostral to the central sulcus (Fig. 167). The remainder of the dorsolateral surface is subdivided rather arbitrarily into the parietal, occipital, and temporal lobes. The rostral border of the *occipital lobe* is usually placed at a line joining the end of the parieto-occipital fissure with the preoccipital notch. The latter is a slight indentation on the lateral border of the hemisphere about 4 cm. rostral to the occipital pole; while the parieto-occipital fissure is a deep cleft on the median surface (Fig. 170), which cuts through the dorsal border about midway between the occipital pole and the central sulcus, but a little nearer the former. The *parietal lobe* is situated between the central sulcus and the imaginary line joining the parieto-occipital fissure with the preoccipital notch. It lies dorsal to the lateral fissure and an imaginary line connecting that fissure with the

middle of the preceding line. The remainder of the dorsolateral surface belongs to the *temporal lobe*.

The Frontal Lobe.—The rostral part of the hemisphere is formed by the frontal lobe. Within it one may identify three chief sulci, which are, however,

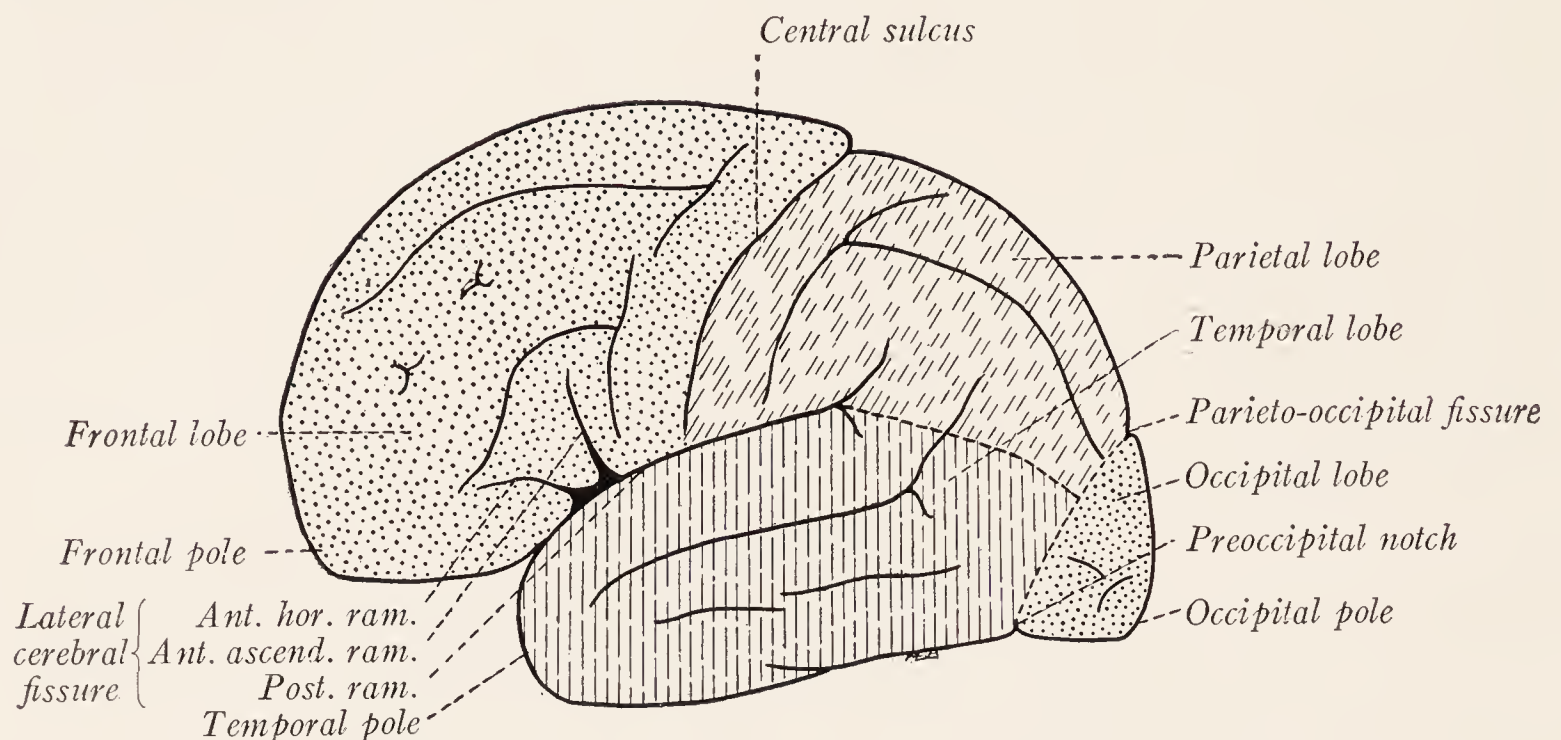

Fig. 167.—Diagram of the lobes on the lateral aspect of the human cerebral hemisphere.

subject to considerable variation. The *precentral sulcus* is more or less parallel with the central sulcus and is often subdivided into two parts, the superior and inferior precentral sulci (Fig. 168). The *superior frontal sulcus* usually begins in

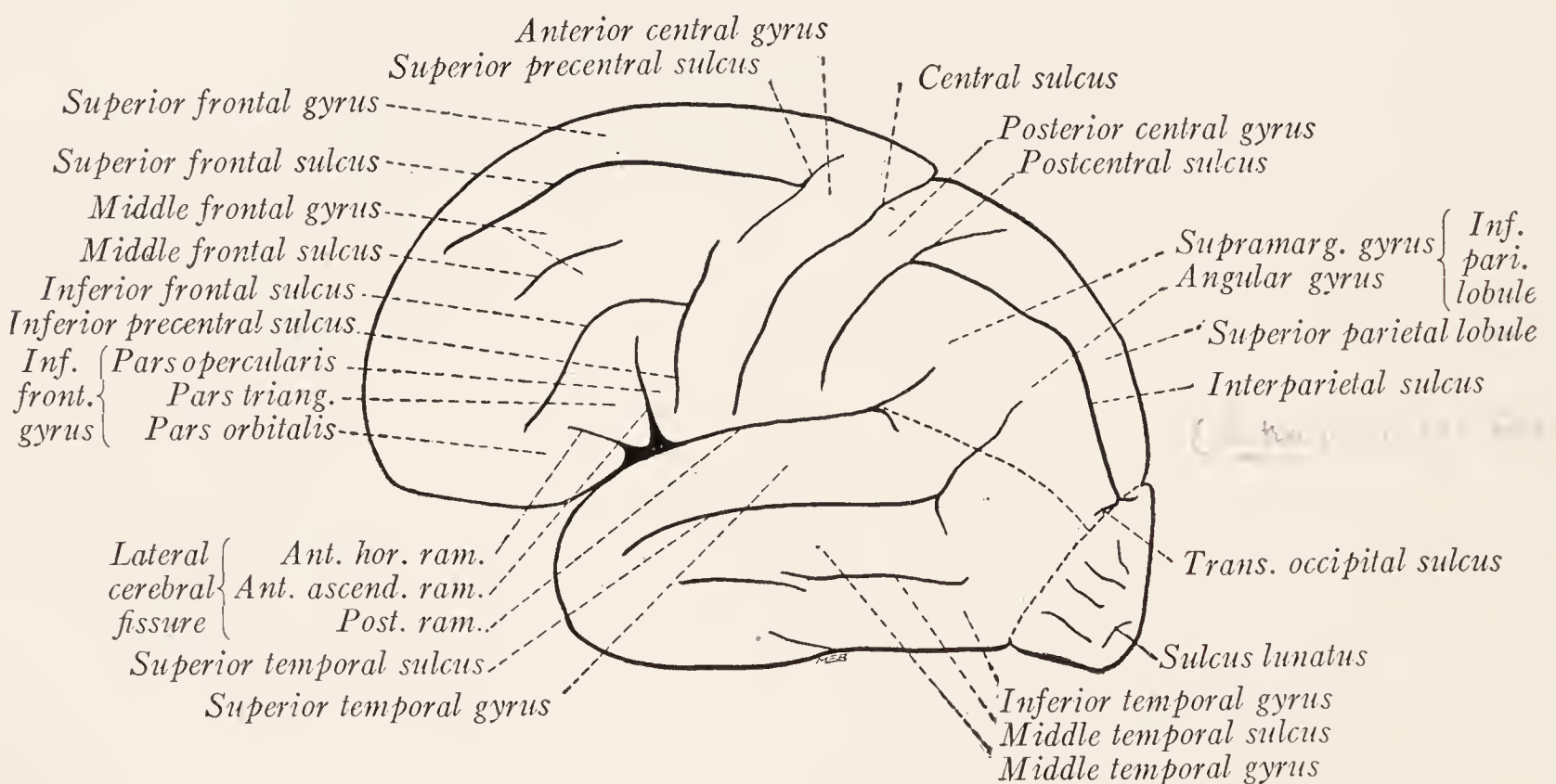

Fig. 168.—Sulci and gyri on the lateral aspect of the human cerebral hemisphere.

the superior precentral sulcus and runs rostrally, following in a general way the curvature of the dorsal border of the hemisphere which it gradually approaches. The *inferior frontal sulcus* usually begins in the inferior precentral sulcus and extends rostrally, arching at the same time toward the base of the hemisphere.

Between the precentral and central sulci lies the *anterior central gyrus* in which is found the motor area of the cerebral cortex. The remainder of this surface of the frontal lobe is composed of three convolutions, the *superior*, *middle*, and *inferior frontal gyri*, separated from each other by the *superior* and *inferior frontal sulci*. The inferior frontal gyrus, which in the left hemisphere is also known as Broca's convolution, is subdivided by the two anterior rami of the lateral sulcus into three parts, known as the orbital, triangular, and opercular portions. The *orbital part of the inferior frontal gyrus* lies rostral to the anterior horizontal ramus of the lateral sulcus; the *triangular* part is a wedge-shaped convolution between the two anterior rami of that fissure; while the *opercular portion* lies in the frontal operculum between the precentral sulcus and the anterior ascending ramus of the lateral fissure.

The Temporal Lobe.—Ventral to the lateral fissure is the long tongue-shaped temporal lobe which terminates rostrally in the temporal pole. The *superior temporal sulcus* is a very constant fissure, which begins near the temporal pole and runs nearly parallel with the lateral cerebral fissure. Its terminal part turns dorsally into the parietal lobe. The *middle temporal sulcus*, ventral to the preceding and in general parallel with it, is usually composed of two or more disconnected parts. The *inferior temporal sulcus* is located for the most part on the basal surface of the temporal lobe. Dorsal to each of these fissures is a gyrus which bears a similar name: the *superior temporal gyrus*, between the lateral fissure and the superior temporal sulcus; the *middle temporal gyrus*, between the superior and middle temporal sulci; and the *inferior temporal gyrus*, between the middle and inferior temporal sulci. The lateral fissure is very deep; and the surface of the superior temporal gyrus that bounds it is broad and marked near its posterior extremity by horizontal convolutions, known as the transverse temporal gyri. One of these, more marked than the others, has been called the *anterior transverse temporal gyrus* or Heschl's convolution and represents the cortical center for hearing (Fig. 174).

The Parietal Lobe.—The *postcentral sulcus* runs nearly parallel with the central sulcus and consists of two parts, the *superior* and *inferior postcentral sulci*, which may unite with each other or with the *interparietal sulcus*. Often all three are continuous, forming a complicated fissure, as shown in Fig. 168. The interparietal sulcus extends in an arched course toward the occiput and may end in the *transverse occipital sulcus*. These four sulci are often included under the term "interparietal sulcus." The interparietal sulcus proper is then designated as the horizontal ramus.

The *posterior central gyrus* lies between the central and postcentral sulci. The interparietal sulcus separates the *superior parietal lobule* from the *inferior parietal lobule*. Within the latter there are to be seen two convolutions: the *supramarginal gyrus*, which curves around the upturned end of the lateral fissure; and the *angular gyrus*, similarly related to the terminal ascending portion of the superior temporal fissure.

The Occipital Lobe.—Only a small part of the dorsolateral surface of the hemisphere is formed by the occipital lobe. This is a triangular area at the occipital extremity, bounded rostrally by a line joining the parieto-occipital fissure and the preoccipital notch (Fig. 167). The transverse occipital sulcus may help to bound this area or may lie within it. Other inconstant sulci help to divide it into irregular convolutions. Sometimes the visual area which lies on the mesial aspect of this lobe is prolonged over the occipital pole to the lateral aspect. In this case a small semilunar furrow develops around it on the lateral surface and is known as the sulcus lunatus (Fig. 168). This sulcus, called by Rüdinger the “Affenspalte,” forms a conspicuous feature of the lateral surface of the cerebral hemisphere in the lower Old World apes (Ingalls, 1914).

The Insula.—The part of the cortex which overlies the corpus striatum lags behind in its development and becomes overlapped by the surrounding pallium.

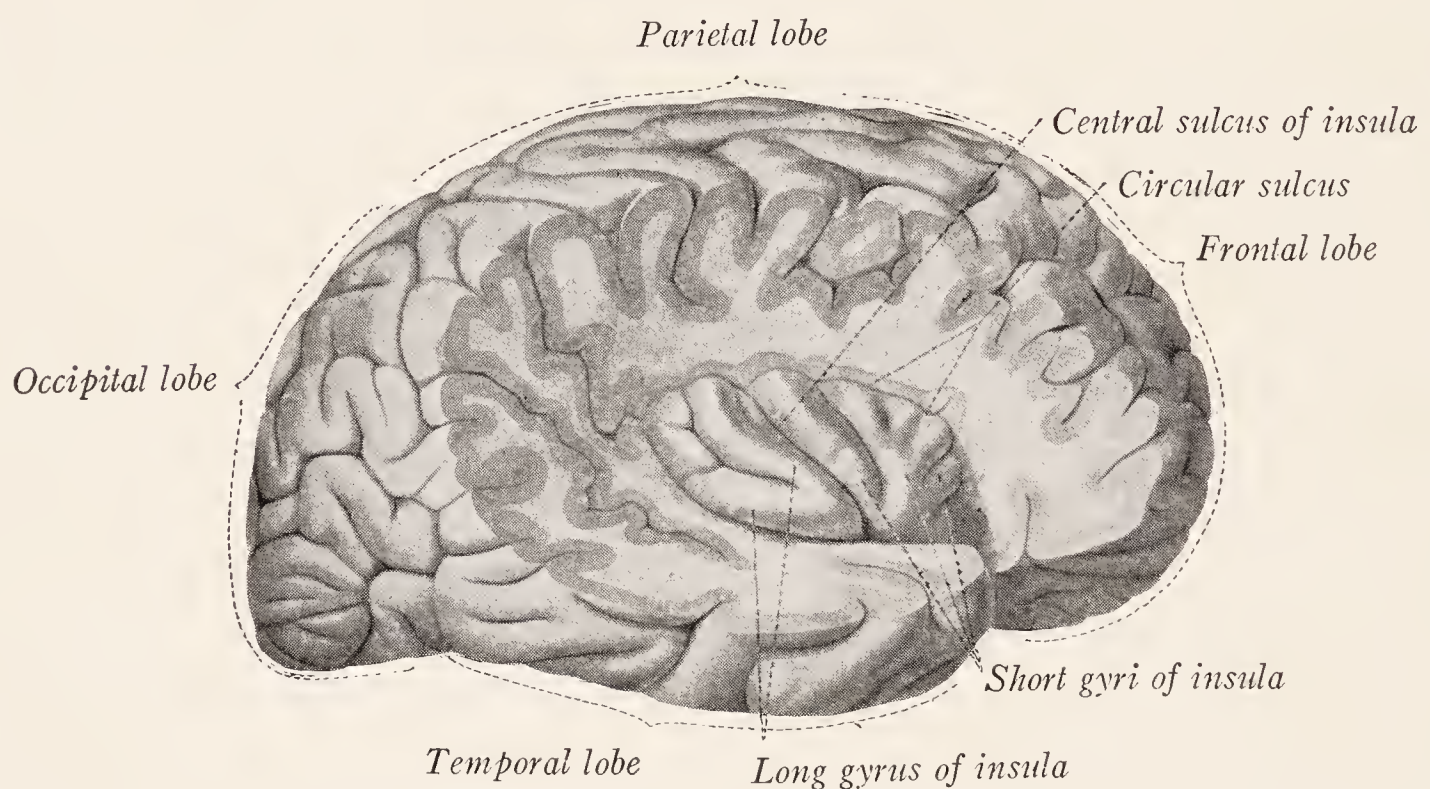

Fig. 169.—Lateral view of the human cerebral hemisphere with the insula exposed by removal of the opercula. (Sobotta-McMurrich.)

The cortex, which thus becomes hidden from view at the bottom of the lateral fissure, forms in the adult a somewhat conical mass called the insula or island of Reil (Fig. 169). Its base is surrounded by a limiting furrow, the *circular sulcus*, which is, however, more triangular than circular, and in which we may recognize three portions: superior, inferior, and anterior. The apex of this conical lobe is known as the *limen insulæ*; and the remainder is subdivided by an oblique groove (sulcus centralis insulæ) into the long gyrus of the insula and a more rostral portion, which is again subdivided into short gyri.

The Operculum.—As the adjacent portions of the pallium close over the insula (Fig. 164) they form by the approximation of their margins the three rami of the lateral fissure. These folds constitute the opercula of the insula. Each of the three surrounding lobes takes part in this process; and we may accordingly recognize a *frontal*, a *temporal*, and a *parietal operculum* (Fig. 166).

At this point it will be instructive to examine the lateral surface of the cerebral hemisphere of the sheep. It will be seen that the region which corresponds to the insula is on a level with the general surface of the hemisphere; no opercula have developed, and the lateral sulcus is only a shallow groove (Fig. 173).

THE MEDIAN AND BASAL SURFACES

The **occipital lobe** comes more nearly being a structural and functional entity than any of the other lobes. It corresponds in a general way to the "regio occipitalis" as outlined by Brodmann (Fig. 218), and it is probably all concerned directly or indirectly with visual processes. We have seen that it forms a small convex area on the lateral surface near the occipital pole; and we now note that it is continued on to the medial surface of the hemisphere, where it forms a somewhat larger triangular field between the parieto-occipital and anterior portion of the calcarine fissure dorsorostrally and the collateral fissure ventrally. On this aspect of the brain it includes two constant and well-defined convolutions: the *cuneus* and the *lingual gyrus* (Figs. 170, 171).

The *calcarine fissure* begins ventrally to the splenium of the corpus callosum and extends toward the occipital pole, arching at the same time somewhat dorsally. It consists of two portions. The rostral part, the calcarine fissure proper, is deeper, more constant in form and position, and phylogenetically much older than the rest, and produces the elevation on the wall of the lateral ventricle known as the *calcar avis* (Fig. 181). This part terminates at the point where the calcarine is joined by the parieto-occipital fissure. The other portion, sometimes called the "posterior calcarine sulcus," arches downward and backward from this junction toward the occipital pole, and occasionally cuts across the border of the hemisphere to its dorsolateral surface. The *parieto-occipital fissure*, which is really a deep fossa with much buried cortex at its depth, appears to be the direct continuation of the rostral part of the calcarine fissure. It cuts through the dorsal border of the hemisphere somewhat nearer to the occipital pole than to the central sulcus. These fissures form a Y-shaped figure whose stem is the calcarine fissure and whose two limbs are the parieto-occipital fissure and the "posterior calcarine sulcus." If the fissures are opened up the stem is seen to be marked off from the two limbs by buried annectant gyri.

The *cuneus* is a triangular convolution with apex directed rostrally, which lies between the diverging parieto-occipital and calcarine fissures. The rest of the medial surface of the occipital lobe belongs to the *lingual gyrus*, which lies between the calcarine and collateral fissures.

The **remaining sulci and gyri** on the median and basal surfaces may now be briefly described.

The **sulcus of the corpus callosum** (sulcus corporis callosi) begins ventrally to the rostrum of the corpus callosum, encircles that great commissure on its convex aspect, and finally bends around the splenium to become continuous with the *hippocampal fissure* (Fig. 171). The latter is a shallow groove, which runs

from the region of the splenium of the corpus callosum toward the temporal pole near the dorsomedial border of the temporal lobe. It terminates in the bend between the hippocampal gyrus and the uncus.

The **sulcus cinguli** (callosomarginal fissure) begins some distance ventral to the rostrum of the corpus callosum and follows the arched course of the sulcus of the corpus callosum, from which it is separated by the gyrus cinguli. It terminates by dividing into two branches. One of these, the *subparietal sulcus*, continues in the direction of the sulcus cinguli and ends a short distance behind the splenium. The other, known as the *marginal ramus*, turns off at a right angle and is directed toward the dorsal margin of the hemisphere. A side

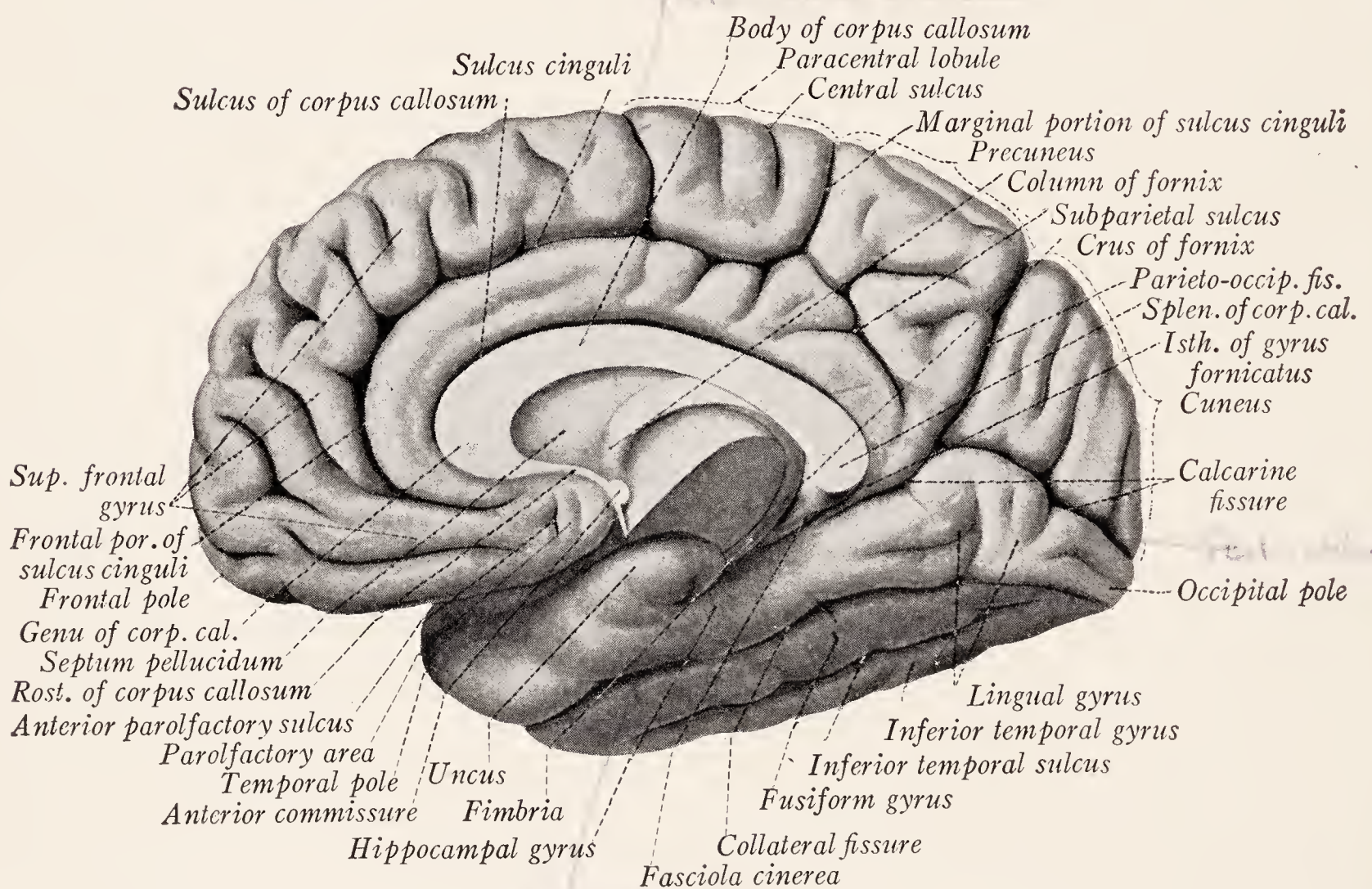

Fig. 170.—Human cerebral hemisphere seen from the medial side. The brain has been divided in the median plane and part of the thalamus has been removed along with the mesencephalon and rhombencephalon. (Sobotta-McMurrich.)

branch, directed dorsally, is usually given off from the main sulcus some distance rostral to its bifurcation, and is known as the *paracentral sulcus*.

The **collateral fissure** begins near the occipital pole and runs rostrally, separated from the calcarine and hippocampal fissures by the lingual and hippocampal gyri. It is sometimes continuous with the *rhinal fissure*. The latter separates the terminal part of the hippocampal gyrus, which belongs to the archipallium, from the rest of the temporal lobe, and is a very conspicuous fissure in most mammalian brains (Figs. 83, 171).

Convolution.—Dorsal to the corpus callosum is the *gyrus cinguli* between the sulcus of the corpus callosum and the sulcus cinguli. The *superior frontal*

gyrus is continued over the dorsal border of the hemisphere from the dorso-lateral surface and reaches the sulcus cinguli. Surrounding the end of the central sulcus is a quadrilateral convolution, known as the *paracentral lobule*. It is bounded by the sulcus cinguli, its marginal ramus and the paracentral sulcus. Another quadrilateral area, known as the *precuneus*, is bounded by the parieto-occipital fissure, the subparietal sulcus, and the marginal ramus of the sulcus cinguli. The *hippocampal gyrus* lies between the hippocampal fissure dorsally and the collateral and rhinal fissures ventrally. Its rostral extremity bends around the hippocampal fissure to form the uncus. It is connected with the gyrus cinguli by a narrow convolution, the *isthmus of the gyrus fornicatus*. Under the name *gyrus fornicatus* it has been customary to include the gyrus cinguli, isthmus, hippocampal gyrus, and uncus. Between the collateral fissure

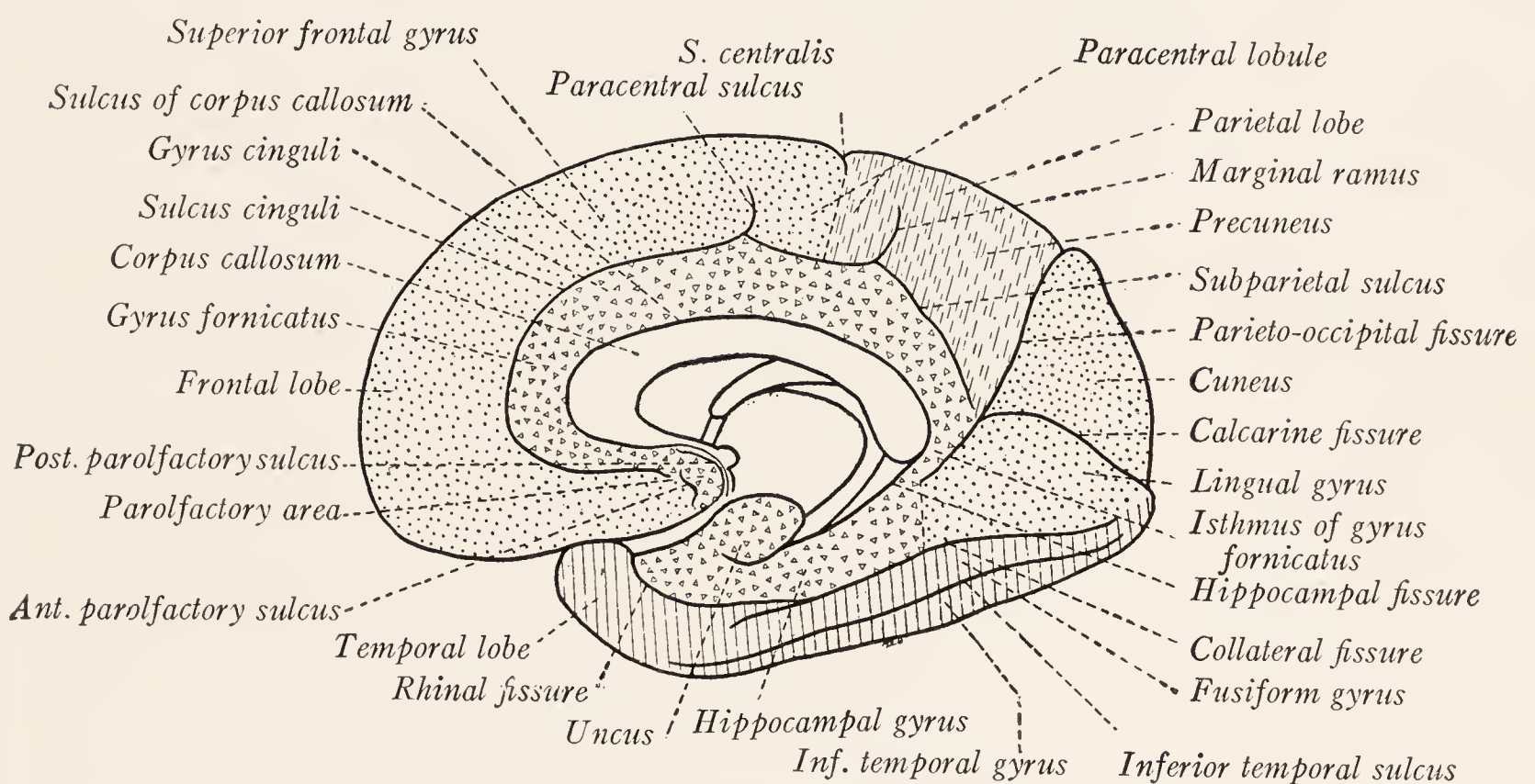

Fig. 171.—Diagram of the lobes, sulci, and gyri on the medial aspect of the human cerebral hemisphere.

and the inferior temporal sulcus is the *fusiform gyrus* which lies on the basal surface of the temporal lobe in contact with the tentorium of the cerebellum (Figs. 170, 172).

It has been customary to apportion parts of the medial and basal surfaces of the cerebral hemisphere to the frontal, parietal, occipital, and temporal lobes, as indicated in Fig. 171. According to this scheme the gyrus fornicatus stands by itself and is sometimes designated as the limbic lobe. This plan of subdivision, which was based on the erroneous belief that all portions of the gyrus fornicatus belonged to the rhinencephalon, should be abandoned. A simpler and more logical arrangement assigns the hippocampal gyrus and uncus to the temporal lobe and divides the gyrus cinguli between the frontal and parietal lobes.

The **basal surface** of the hemisphere (Fig. 172) consists of two parts: (1)

lobe resting upon the floor of the anterior cranial fossa. This orbital surface presents near its medial border the *olfactory sulcus*, a straight, deep furrow, directed rostrally and somewhat medially, that lodges the olfactory tract and bulb. To its medial side is found the *gyrus rectus*. The remainder of the orbital surface of the frontal lobe is subdivided by irregular *orbital sulci* into equally irregular *orbital gyri*.

From the foregoing account it will be apparent that almost the entire surface of the human cerebral hemisphere is formed by *neopallium*. Of the parts already described only the uncus and adjacent part of the hippocampal gyrus belong to the *archipallium*. Other superficial portions of the rhinencephalon, such as the olfactory bulb, tract and trigone, and the anterior perforated substance, will be described in connection with the hidden parts of the rhinencephalon in Chapter XVII.

CHAPTER XVI

THE INTERNAL CONFIGURATION OF THE CEREBRAL HEMISPHERES

WHEN a horizontal section is made through the cerebral hemisphere at the level of the dorsal border of the corpus callosum the central white substance will be displayed in its maximum extent and will appear as a solid, semioval mass, known as the *centrum semiovale* (Fig. 174). It will also be apparent that lamellæ extend from this central white substance to form the medullary centers of the various convolutions, and that over this entire mass the cortex is spread in an uneven layer, thicker over the summit of a convolution than at the bottom of a sulcus. This medullary substance is composed of three kinds of fibers: (1) fibers from the corpus callosum and other commissures joining the cortex of one hemisphere with that of the other; (2) fibers from the internal capsule, uniting the cortex with the thalamus and lower lying centers; and (3) fibers running from one part of the cortex to another within the same hemisphere (p. 288).

The Corpus Callosum.—At the bottom of the longitudinal fissure of the cerebrum is a broad white band of commissural fibers, known as the *corpus callosum*, which connects the neopallium of the two hemispheres. While the medial portion of this commissure is exposed in the floor of the longitudinal fissure, its greater part is concealed in the white center of the hemisphere where its fibers radiate to all parts of the neopallium, forming the *radiation of the corpus callosum*. When examined in a median sagittal section of the brain the corpus callosum is seen to be arched dorsally and to be related on its ventral surface to the fornix and *septum pellucidum* (Figs. 84, 154, 170). The latter consists of two thin membranous plates, stretched between the corpus callosum and the fornix and separated by a narrow cleft-like space, the *cavum septi pellucidi* (Fig. 178). If the septum has been torn away it will be possible to look into the lateral ventricle and see that the corpus callosum forms the roof of a large part of that cavity. At its rostral extremity it curves abruptly toward the base of the brain, forming the *genu*, and then tapers rapidly to form the *rostrum*. The latter is triangular in cross-section, with its edge directed toward the anterior commissure to which it is connected by the *rostral lamina*. The body of the corpus callosum (*truncus corporis callosi*), arching somewhat dorsally, extends toward the occiput and terminates in the *splenium*, a thickened rounded border situated dorsal to the pineal body and corpora quadrigemina. Related to the concave or ventral side of the corpus callosum are the fornix, septum pellucidum, lateral ventricles, tela chorioidea of the third ventricle, and the pineal body (Fig. 154).

Turning again to the dorsal aspect of the corpus callosum, a careful inspection will show that at the bottom of the great longitudinal fissure it is covered by a very thin coating of gray matter, continuous with the cerebral cortex in the depths of the sulcus of the corpus callosum (Fig. 174). This is a *rudimentary portion of the hippocampus* and is known as the supracallosal gyrus or indusium griseum. In this gray band there are embedded delicate longitudinal

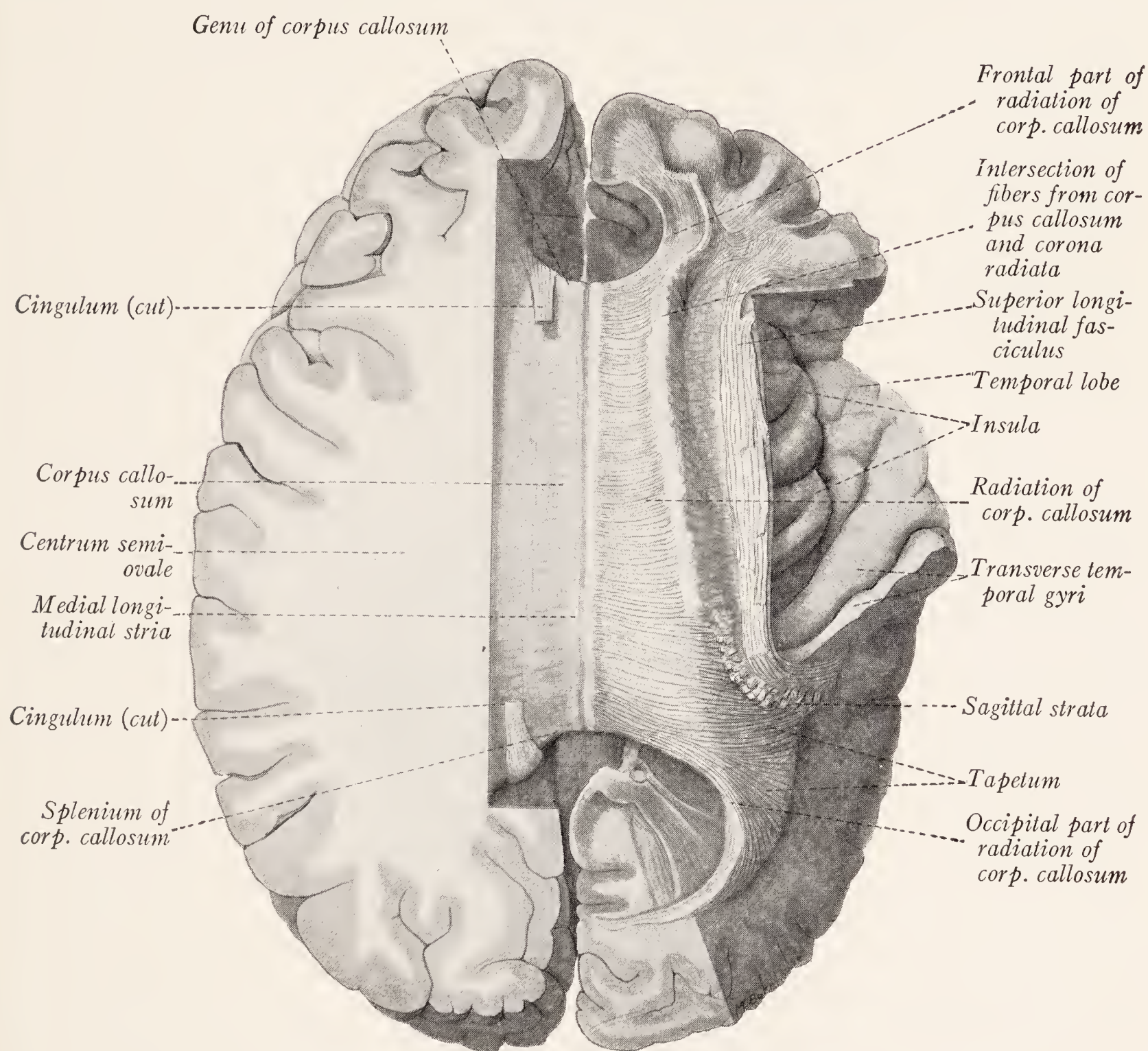

Fig. 174.—Dissection of the human telencephalon to show the radiation of the corpus callosum. Dorsal view.

strands of nerve-fibers. Two of these, placed close together on either side of the median plane, are known as the *medial longitudinal striæ*. Further lateralward on either side, hidden within the sulcus of the corpus callosum, is a less well-developed band, the *lateral longitudinal stria*.

The corpus callosum is transversely striated and is composed of fibers that pass from one hemisphere to the other. By dissection these may be followed into the centrum semiovale, where they constitute the *radiation of the corpus*

callosum and intersect those from the internal capsule in the corona radiata (Fig. 174). The fibers of the genu sweep forward into the frontal lobe, constituting the frontal part of the radiation. Fibers from the splenium bend backward toward the occipital pole, forming the *occipital part of the radiation* or *forceps major*. In the human brain fibers from the body and splenium of the corpus callosum sweep outward over the lateral ventricle, forming the roof and lateral wall of its posterior horn and the lateral wall of its inferior cornu. Here they constitute a very definite stratum called the *tapetum* (Figs. 359–362).

THE LATERAL VENTRICLE

When the corpus callosum and its radiation are cut away a cavity, known as the *lateral ventricle*, is uncovered. It is lined by ependyma, continuous with the ependymal lining of the third ventricle by way of the interventricular foramen. This cavity, which contains cerebrospinal fluid, varies in size in different parts, and in some places is reduced to a mere cleft between closely apposed walls. The shape of the ventricle is highly irregular (Figs. 175, 176, 177). As

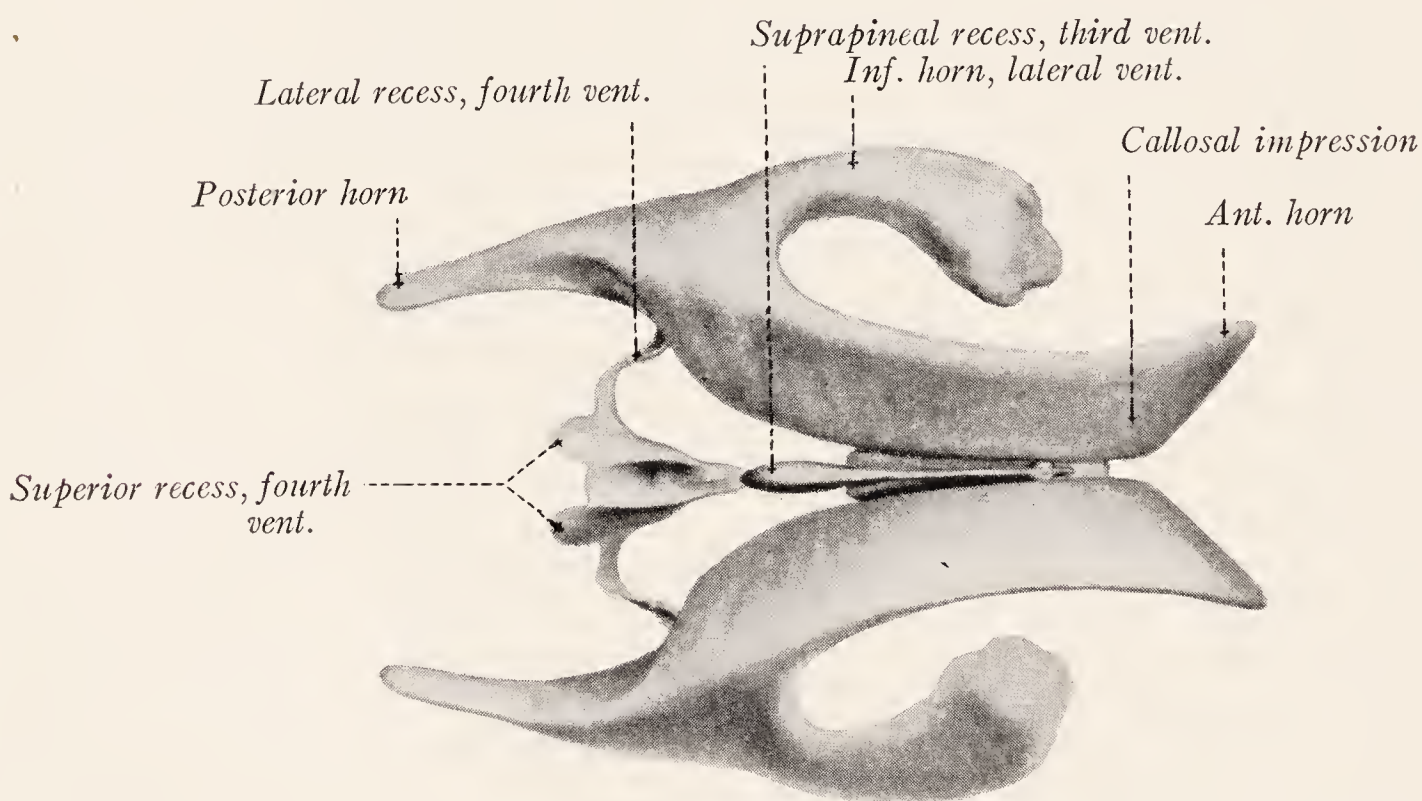

Fig. 175.—Dorsal view of a cast of the brain ventricles of man. (Retzius.)

constituent parts we recognize a *central portion*, *anterior* and *inferior horns*, and in man also a *posterior horn*. The latter part develops rather late in the human fetus as a diverticulum from the main cavity.

The **anterior horn**, or cornu anterius, is the part which lies rostral to the interventricular foramen. Its *roof* and *rostral boundary* are formed by the corpus callosum. Its *medial wall* is vertical and is formed by the septum pellucidum, which is stretched between the corpus callosum and the fornix (Figs. 178, 179). The sloping *floor* is at the same time the lateral wall, and is formed by the head of the caudate nucleus, which bulges into the ventricle from the ventrolateral side. In frontal section the cavity has a triangular outline; and

in such a section its walls and the relation which they bear to the rest of the brain can be studied to advantage (Fig. 186).

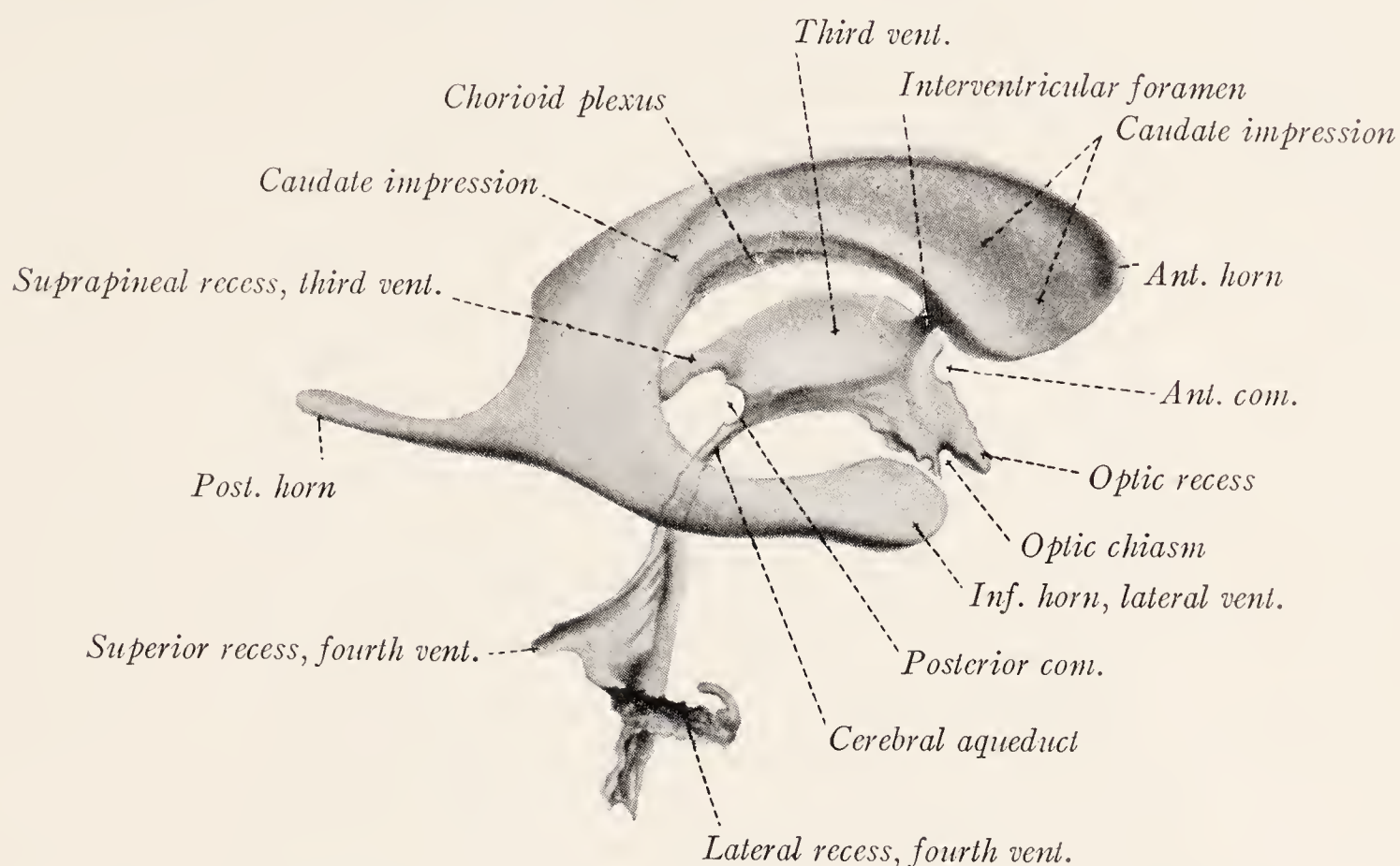

Fig. 176.—Lateral view of a cast of the brain ventricles of man. (Retzius.)

The **central part** or **body** of the **lateral ventricle** extends from the inter-ventricular foramen to the splenium of the corpus callosum, where in man the cavity bifurcates into posterior and inferior horns. The *roof* of the central part is formed by the corpus callosum, and the *medial* wall by the septum pellu-

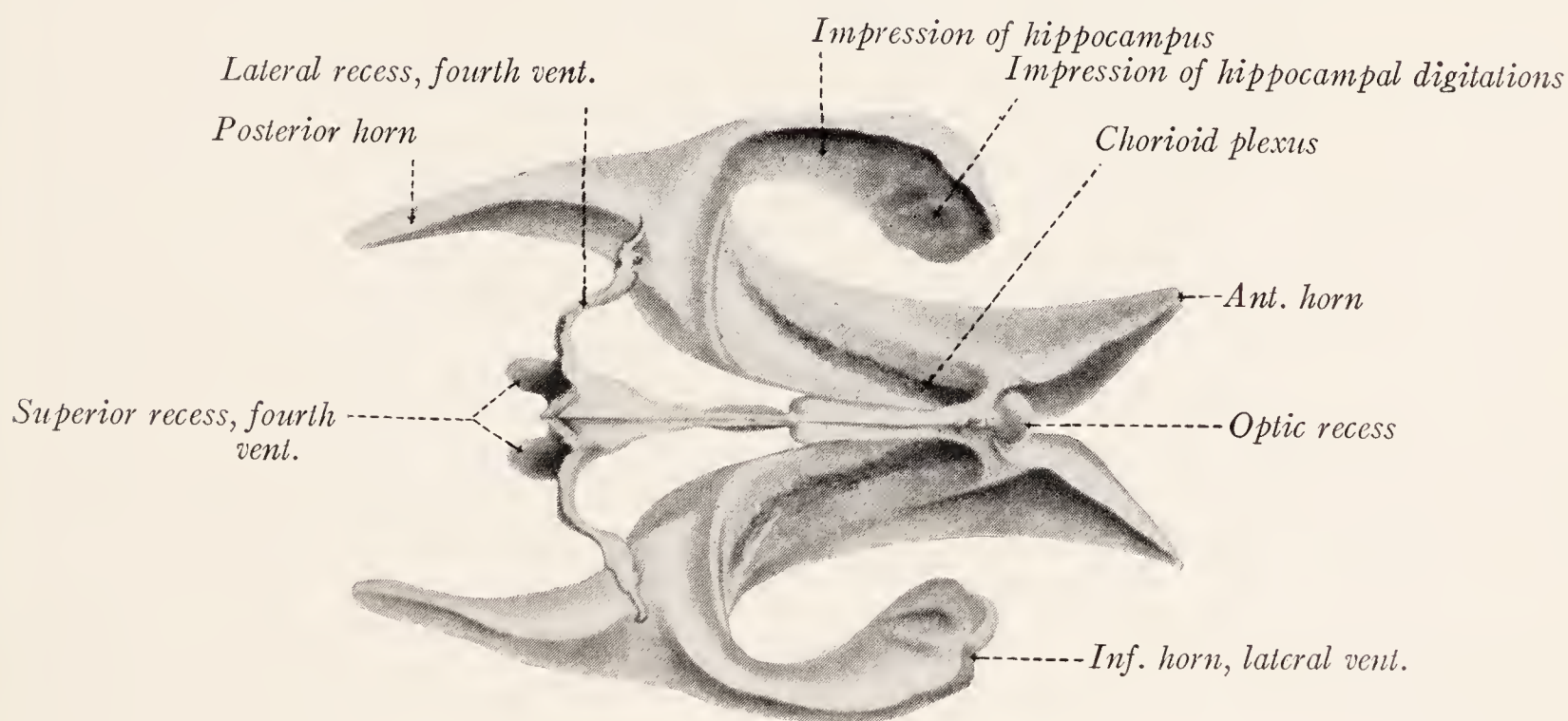

Fig. 177.—Ventral view of a cast of the brain ventricles of man. (Retzius.)

cidum. The *floor*, which slants to meet the roof at the lateral angle, is composed from within outward of the following structures: the fornix, chorioid plexus, lateral part of the dorsal surface of the thalamus (in man, but not in the sheep), the stria terminalis, vena terminalis, and the caudate nucleus (Figs.

178–180, 188). The caudate nucleus tapers rapidly as it is followed from the anterior horn into the body of the ventricle (Fig. 178). The cavity is lined throughout by an ependymal epithelium, indicated in red in Fig. 156. Between the caudate nucleus and the fornix this layer of ependyma constitutes the entire thickness of the wall of the hemisphere. In man, where the fornix and caudate nucleus are more widely separated than in the sheep, this epithelial membrane rests upon the thalamus and becomes adherent to it as the lamina affixa (Figs. 155, 156). At the margin of the fornix a vascular network from the *tela chorioidea*,

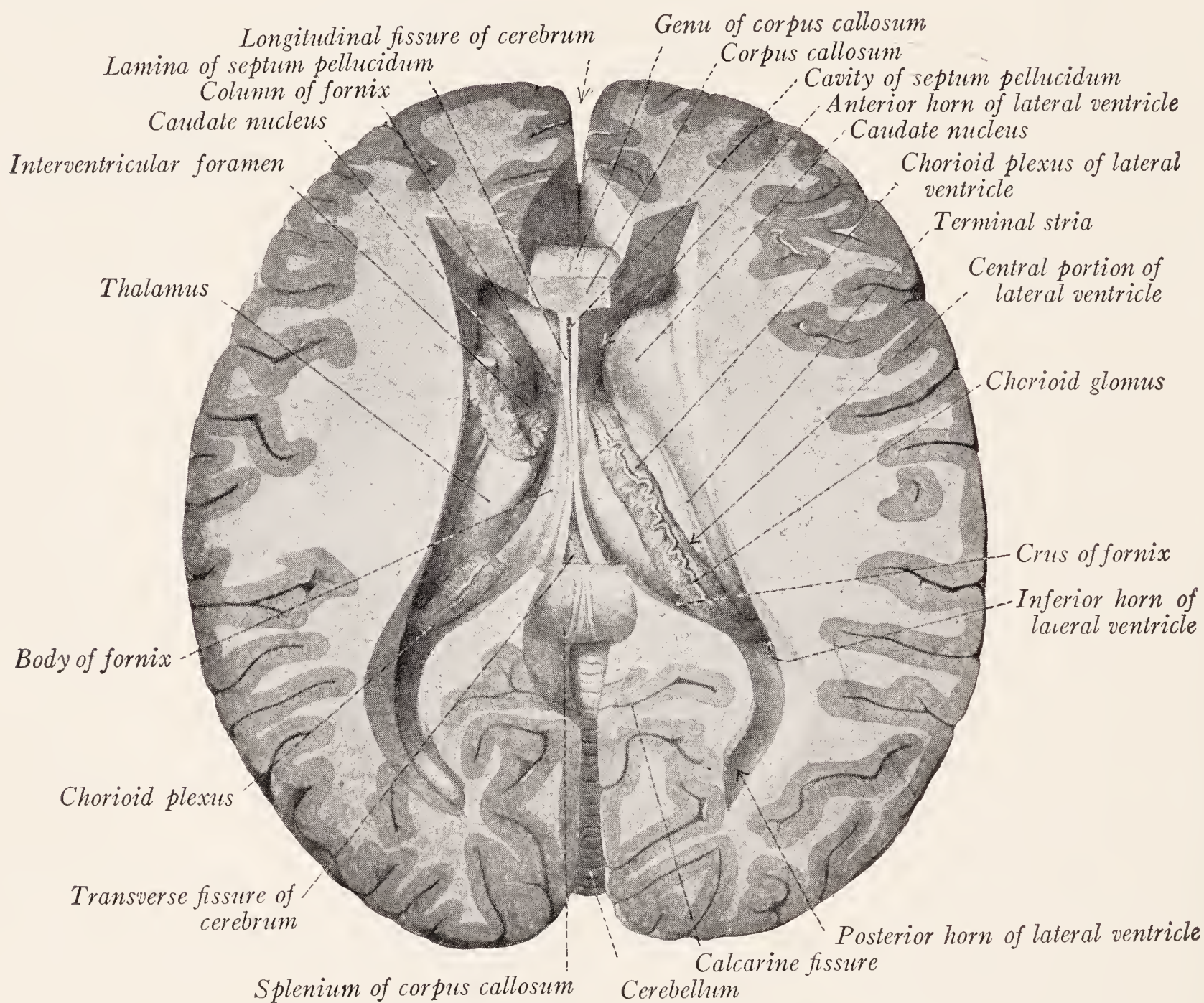

Fig. 178.—Dissection of the human telencephalon. The corpus callosum has been partly removed, and the lateral ventricles have been exposed. Dorsal view. (Sobotta-McMurrich.)

i. e., from the pia mater in the transverse cerebral fissure, is invaginated into the ventricle, pushing this epithelial layer before it and constituting the chorioid plexus.

The **posterior horn**, or cornu posterius, extends into the occipital lobe of the human brain, tapering to a point, and describing a gentle curve with concavity directed medially (Figs. 178, 181).

The tapetum of the corpus callosum forms a thin but distinct layer in the *roof* and *lateral wall* of the posterior horn, and is covered laterally by a thicker

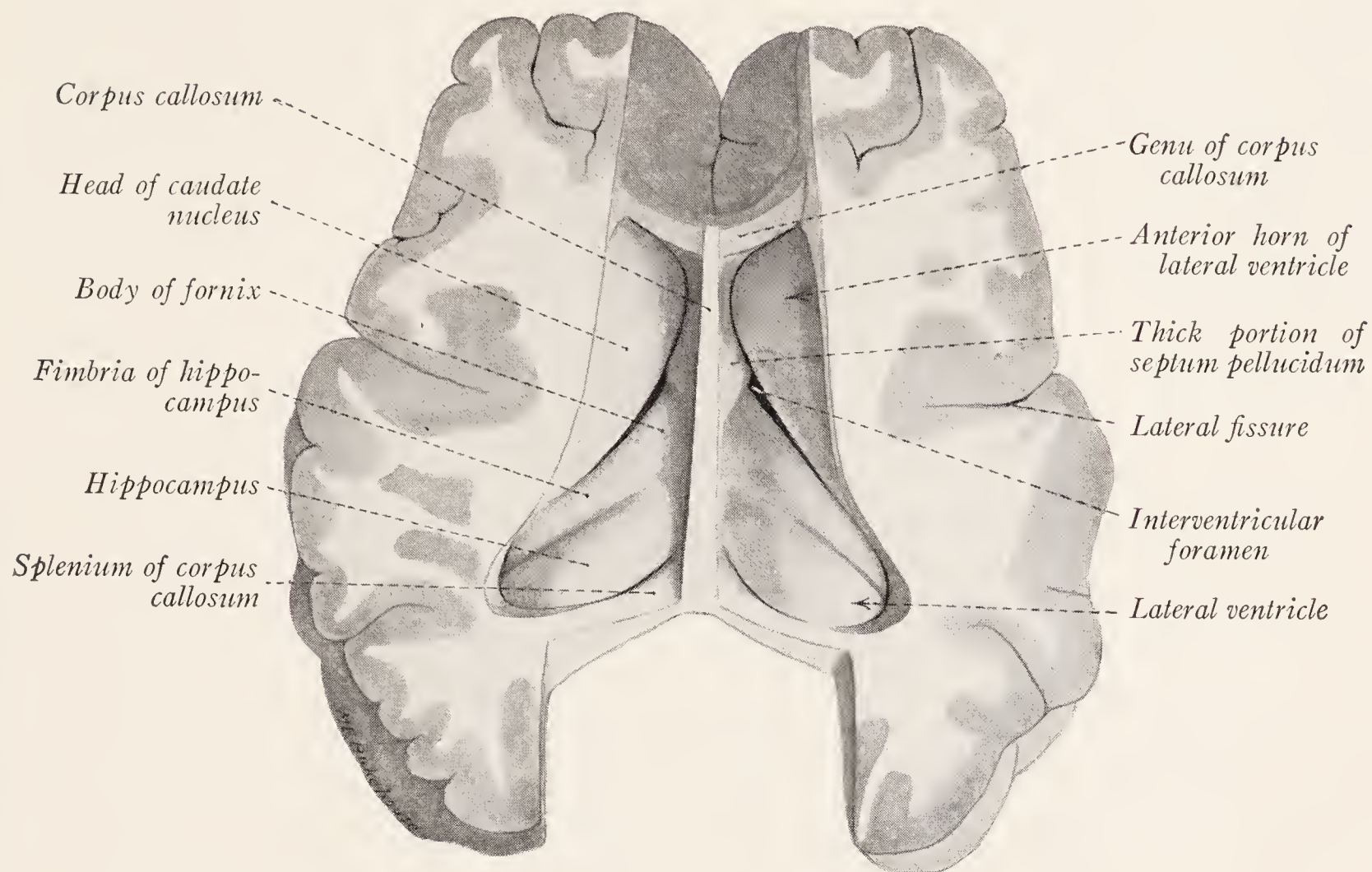

Fig. 179.—Dissection of the telencephalon of the sheep to show the lateral ventricle and the structures which form its floor. Dorsal view.

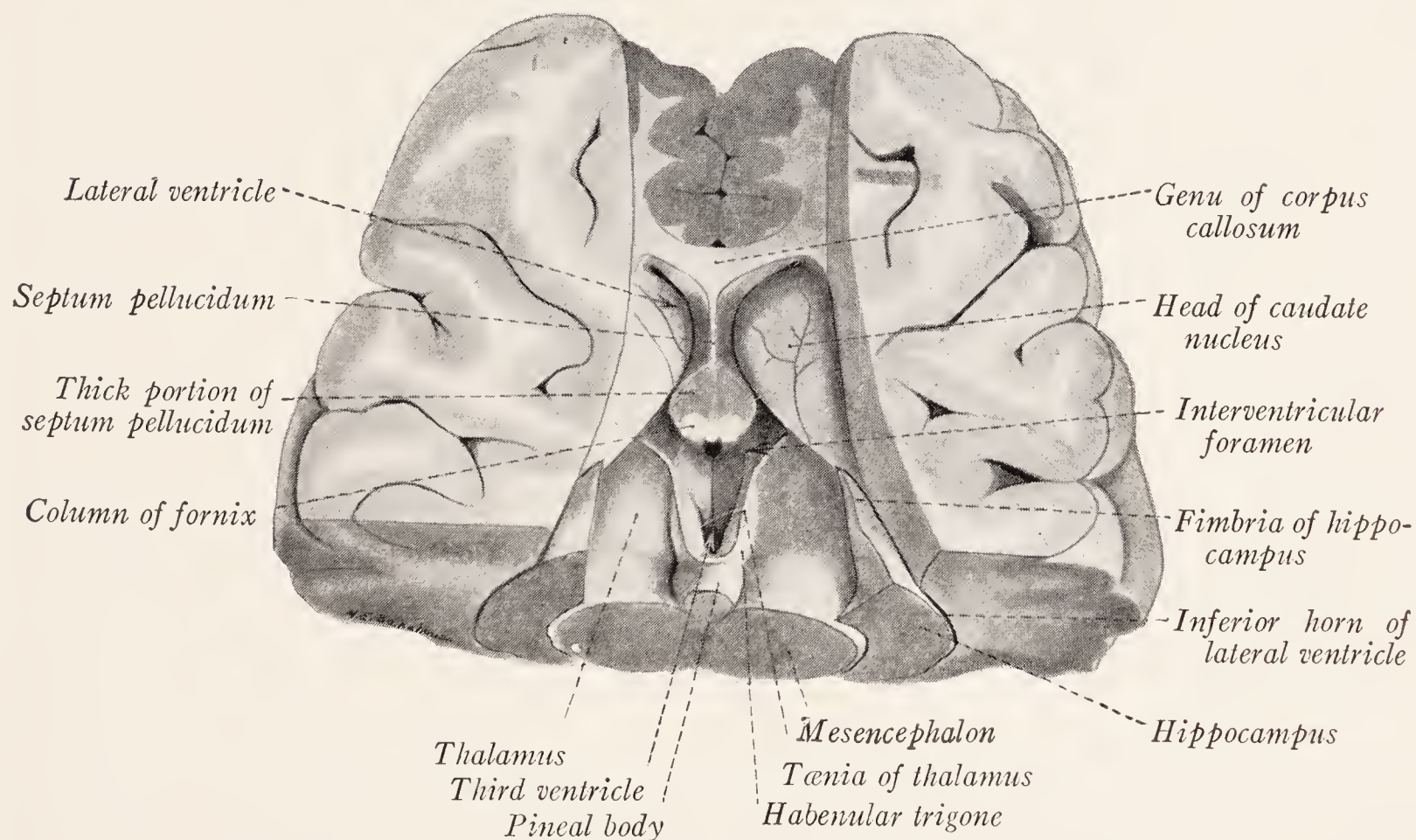

Fig. 180.—Dissection of the rostral part of the sheep's brain to show the relation of the lateral ventricles, fornix, fimbria, and hippocampus to the thalamus and third ventricle. Dorsal view.

layer of fibers belonging to the sagittal strata (Figs. 190, 362). In the *medial wall* two longitudinal elevations may be seen. Of these, the more dorsal one is known as the *bulb of the posterior horn* (bulbus cornu), and is formed by the occipital portion of the radiation of the corpus callosum or forceps major. The other elevation, known as the *calcar avis*, is larger and is produced by the rostral part of the calcarine fissure, which here causes a folding of the entire thickness of the pallium.

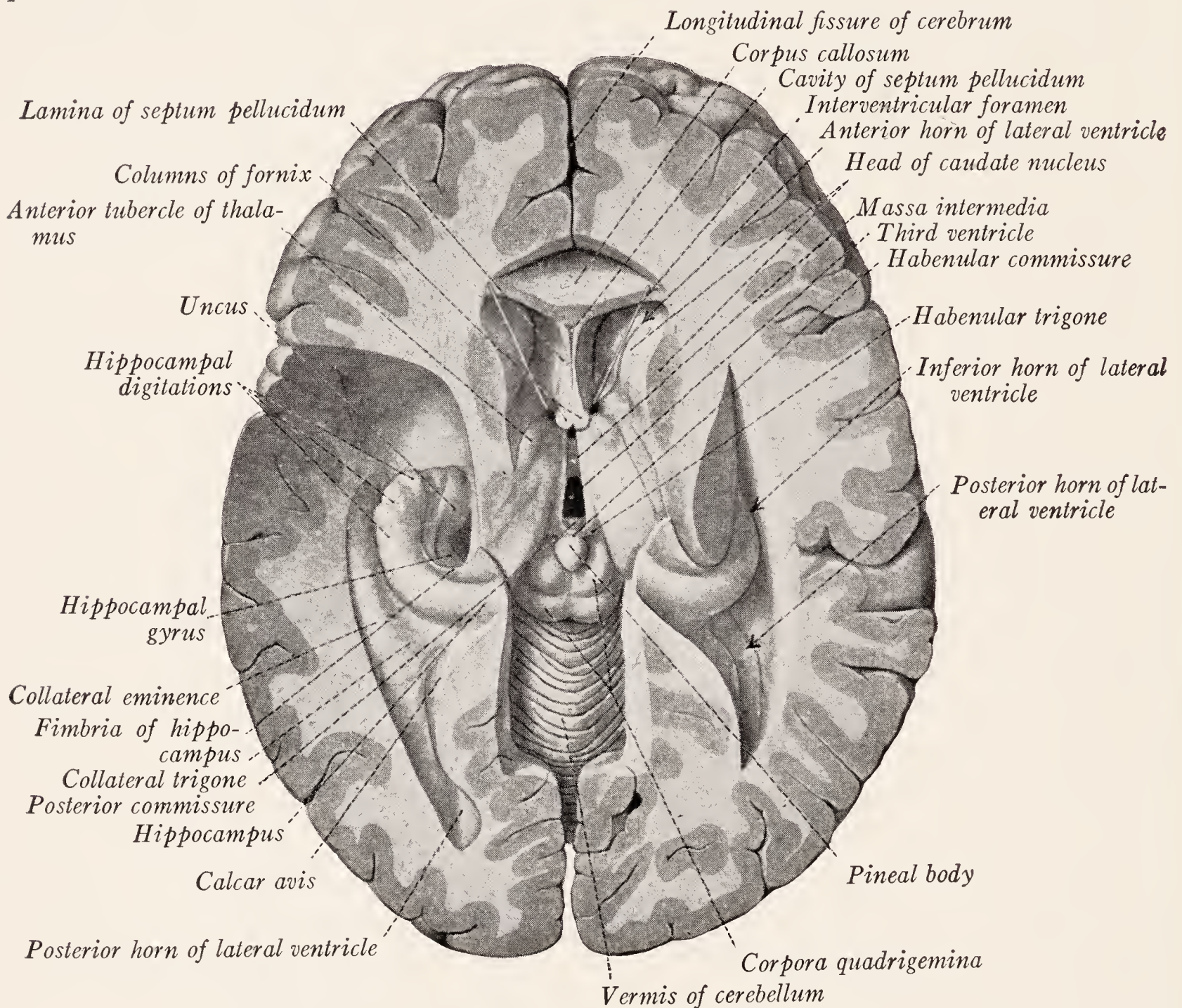

Fig. 181.—Dissection of the human brain to show the posterior and inferior horns of the lateral ventricle. The body and splenium of the corpus callosum have been removed, as have also the body of the fornix and the tela chorioidea of the third ventricle. A sound has been passed through the interventricular foramina. Dorsal view. (Sobotta-McMurrich.)

The **inferior horn**, or cornu inferius, curves ventrally and then rostrally into the temporal lobe (Fig. 181). The angle between the diverging inferior and posterior horns is known as the *collateral trigone*. This horn lies in the medial part of the temporal lobe and does not quite reach the temporal pole. The *roof* is formed by the white substance of the hemisphere, and along its medial border are the *stria terminalis* and *tail of the caudate nucleus*. At the end of the latter the *amygdaloid nucleus* bulges into the terminal part of the inferior horn (Figs.

185, 353–355). The *floor* and *medial wall* of the inferior horn are formed in large part by the following structures, named in their order from within outward: the fimbria, hippocampus, and (in man) the collateral eminence (Figs. 181, 182, 189). Upon the fimbria and hippocampus there is superimposed the chorioid

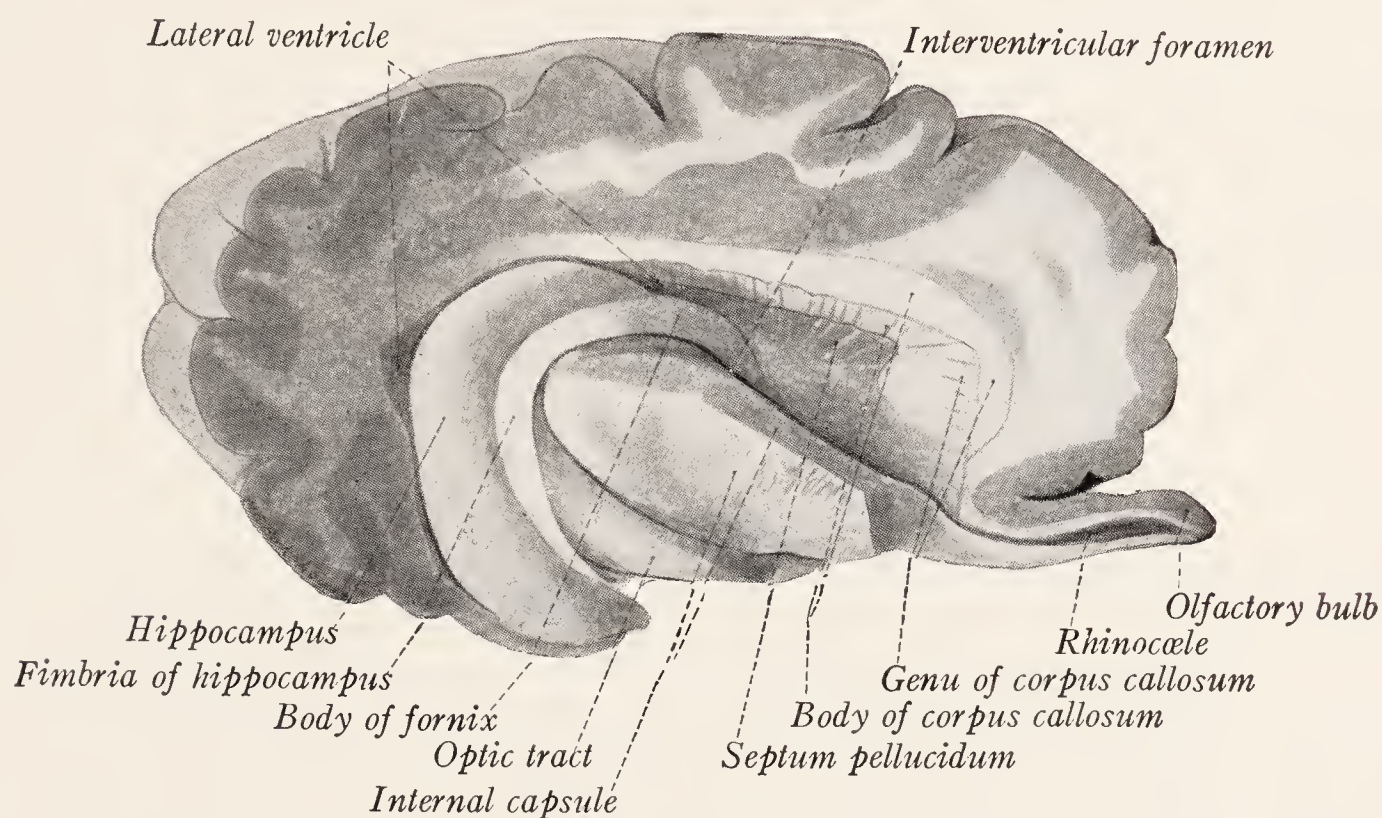

Fig. 182.—Dissection of the cerebral hemisphere of the sheep to show the lateral ventricle. Lateral view.

plexus (Fig. 183). The *hippocampus* is a long, prominent, curved elevation, with whose medial border there is associated a band of fibers, representing a continuation of the fornix and known as the *fimbria*. These parts will be described in connection with the rhinencephalon. The *collateral eminence* is an elevation in the lateral part of the floor produced by the collateral fissure.

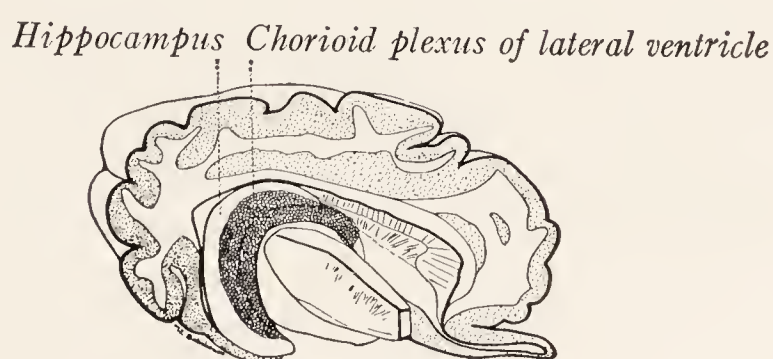

Fig. 183.—Outline drawing from Fig. 182, to show the location of the chorioid plexus of the lateral ventricle.

The thin epithelial membrane, described above as joining the edge of the fornix with the caudate nucleus (Fig. 156), continues to unite these structures as they both curve downward, the former in the floor, the latter in the roof, of the inferior horn. A vascular plexus from the pia mater is invaginated into the lateral ventricle along this curved line, carrying before it an epithelial covering from this thin membrane. In this way there is formed the *chorioid plexus of the*

lateral ventricle (Figs. 183, 184). The line along which this invagination occurs is the chorioid fissure; and when the plexus is torn away, the position of the fissure is indicated by an artificial cleft extending into the ventricle, which begins at the interventricular foramen and follows the fornix and fimbria in an

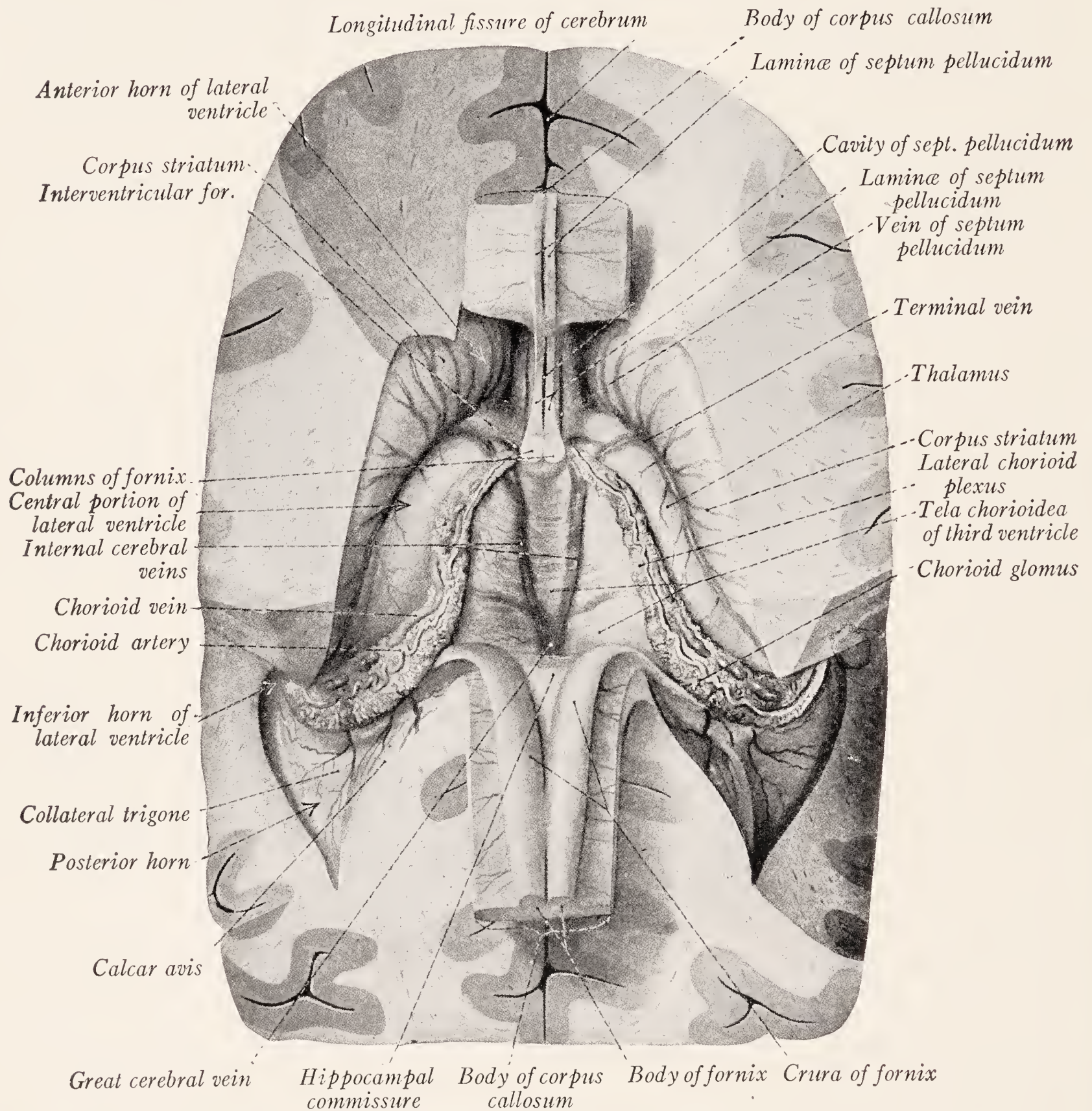

Fig. 184.—Dissection of the human brain to show the tela chorioidea of the third ventricle and the hippocampal commissure. The body of the corpus callosum and the fornix have been divided and reflected. Dorsal view, except that the ventral surfaces of the reflected corpus callosum and hippocampal commissure are seen. (Sobotta-McMurrich.)

arched course into the temporal lobe (Fig. 205). The topography of the lateral ventricle is well illustrated in Figs. 351–362.

The chorioid plexus of the lateral ventricle (Figs. 183, 184, 188) is continuous with that of the third ventricle at the interventricular foramen, from which point it can be followed backward through the central part into the inferior

horn. It is coextensive with the chorioid fissure and is not found in the anterior or posterior horns. It consists of a vascular network derived from the pia mater, and especially from that part of it enclosed in the transverse fissure and known as the tela chorioidea of the third ventricle. It is covered throughout by a layer of epithelium of ependymal origin, which is adapted to every unevenness of its surface (Fig. 156).

THE BASAL GANGLIA OF THE TELENCEPHALON

There are four deeply placed masses of gray matter within the hemisphere, known as the *caudate*, *lentiform* and *amygdaloid nuclei*, and the *claustrum*. The two former, together with the white fascicles of the internal capsule which separate them, constitute the *corpus striatum* (Fig. 185).

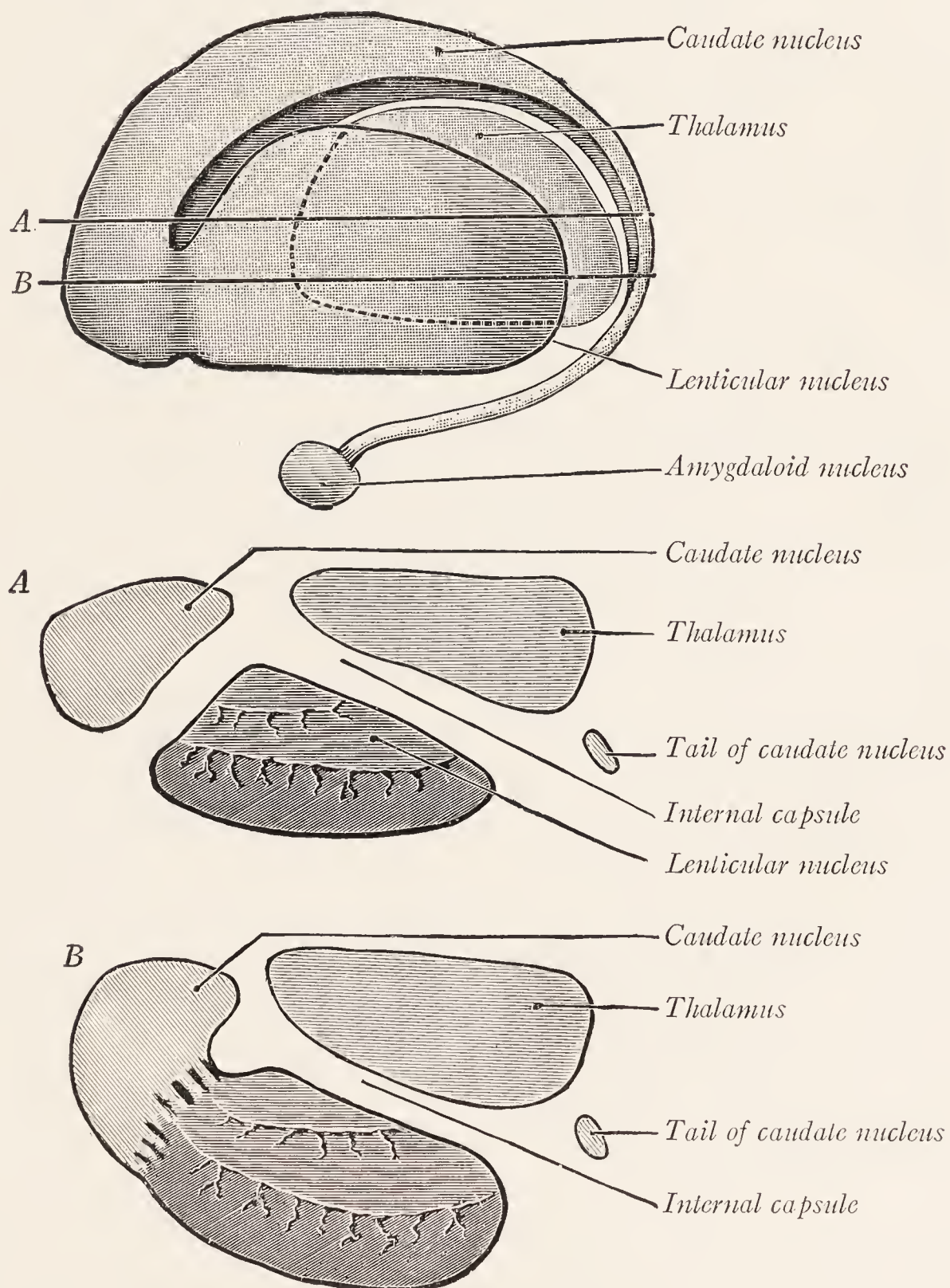

Fig. 185.—Diagrams of lateral view and sections of the nuclei of the corpus striatum with the internal capsule omitted. *A* and *B* below represent horizontal sections along the lines *A* and *B* in the figure above. The figure also shows the relative position of the thalamus and the amygdaloid nucleus. (Jackson-Morris.)

The **caudate nucleus** (*nucleus caudatus*) is an elongated mass of gray matter bent on itself like a horseshoe, and is throughout its entire extent closely related to the lateral ventricle (Figs. 91, 178, 179, 186, 187, 188, 191). Its swollen rostral extremity or *head* is pear shaped and bulges into the anterior horn of the lateral ventricle. The remainder of the nucleus is drawn out into a long, slender, highly arched *tail*. In the floor of the central part of the ventricle the head gradually tapers off into the tail, which finally curves around into the roof of the inferior horn and extends rostrally as far as the amygdaloid nucleus. Because of its arched form it will be cut twice in any horizontal section which passes through the main mass of the corpus striatum, and in any frontal section through that body behind the amygdaloid nucleus (Figs. 185, 189, 191). The

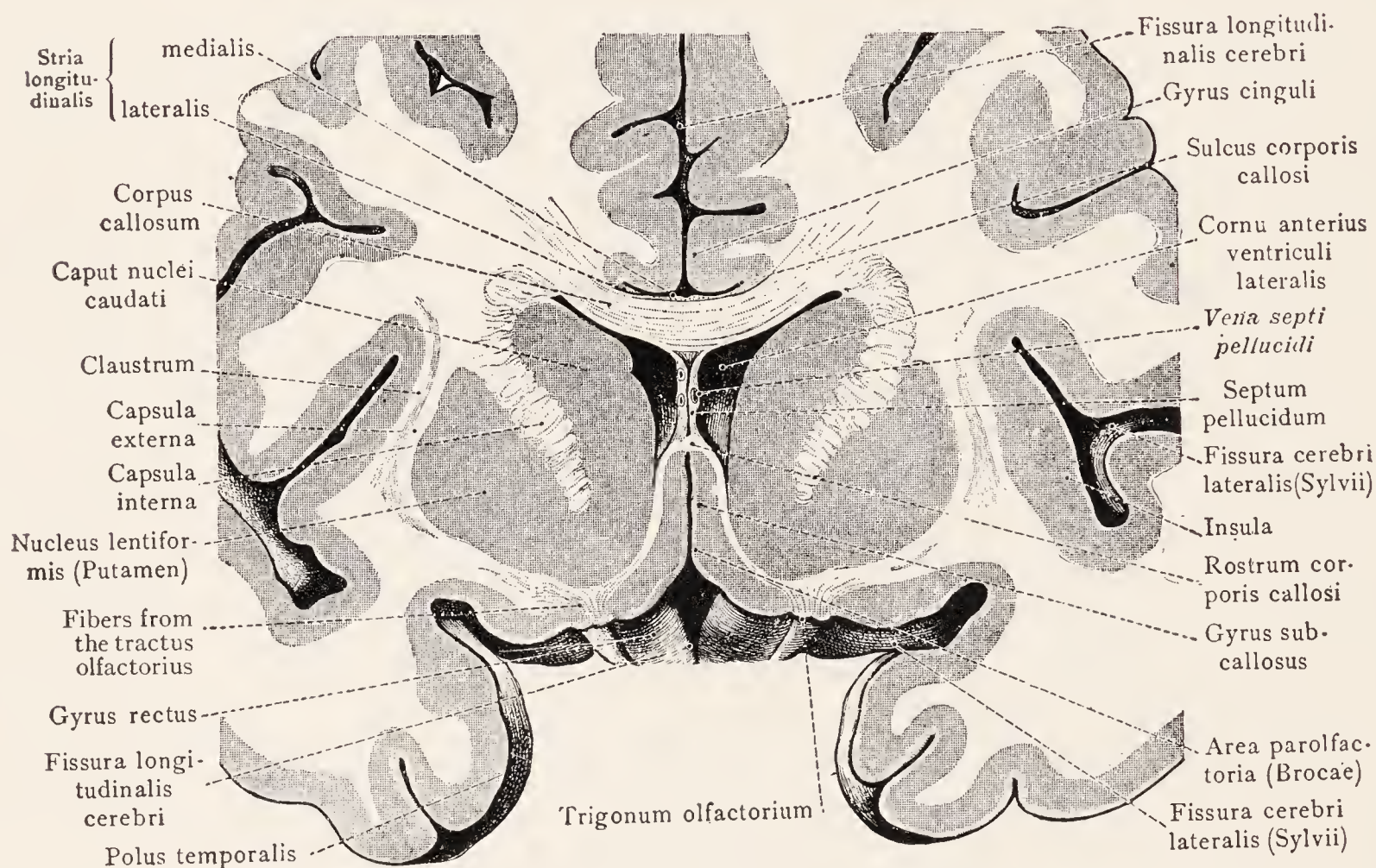

Fig. 186.—Frontal section of the human brain through the rostral end of the corpus striatum and the rostrum of the corpus callosum. (Toldt.)

head of the caudate nucleus is directly continuous with the anterior perforated substance; and ventral to the anterior limb of the internal capsule it is fused with the lentiform nucleus (Fig. 186).

The **lentiform** or **lenticular nucleus** (*nucleus lentiformis*) is deeply placed in the white center of the hemisphere and intervenes between the insula, on the one hand, and the caudate nucleus and thalamus on the other (Figs. 185, 191, 194). In shape it bears some resemblance to a biconvex lens. Its lateral, moderately convex surface is nearly coextensive with the insula from which it is separated by the claustrum. Its ventral surface rests upon the anterior perforated substance and the white matter forming the roof of the inferior horn of the lateral ventricle (Figs. 187–189). Its sloping medial surface is closely

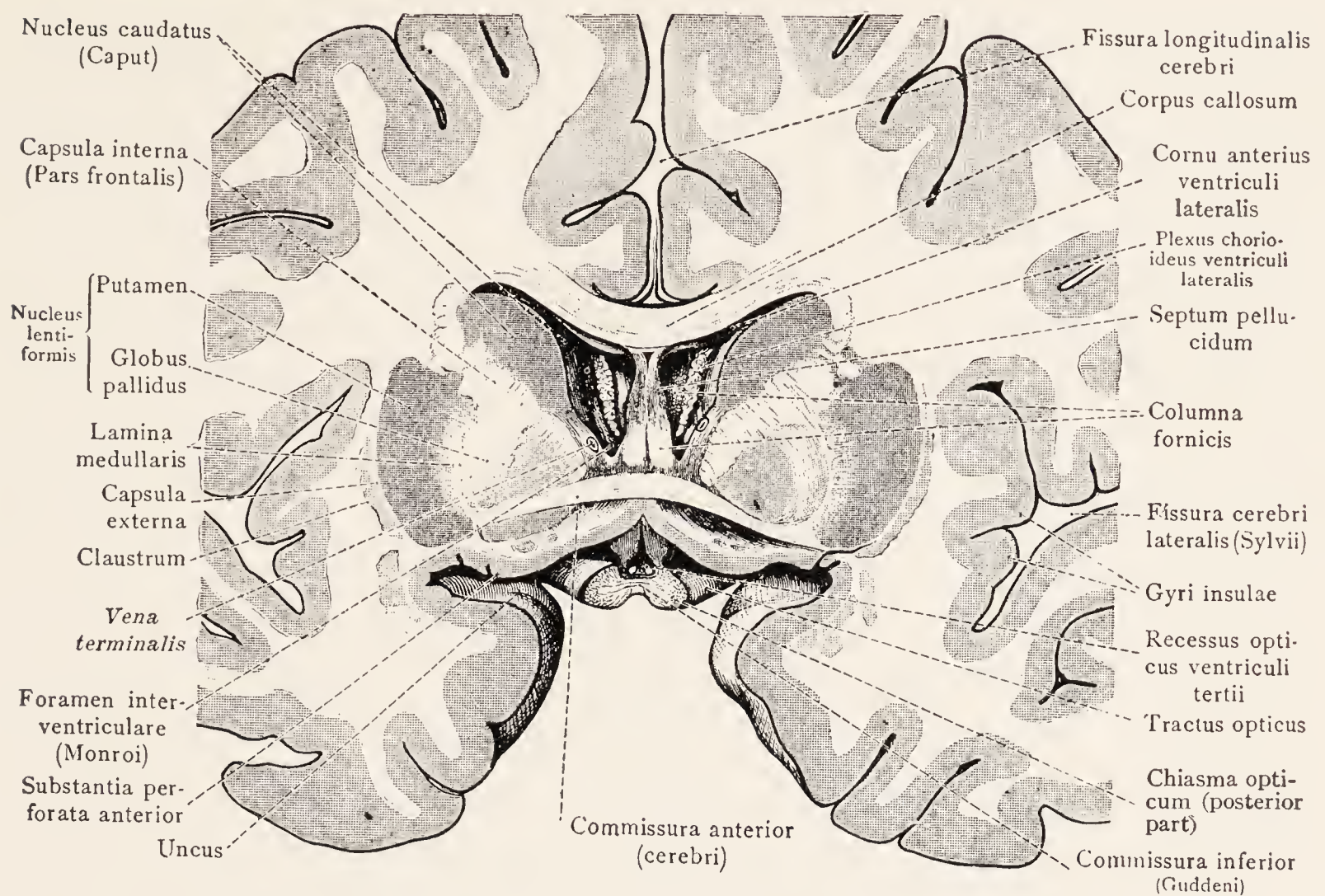

Fig. 187.—Frontal section of the human brain through the anterior commissure. (Toldt.)

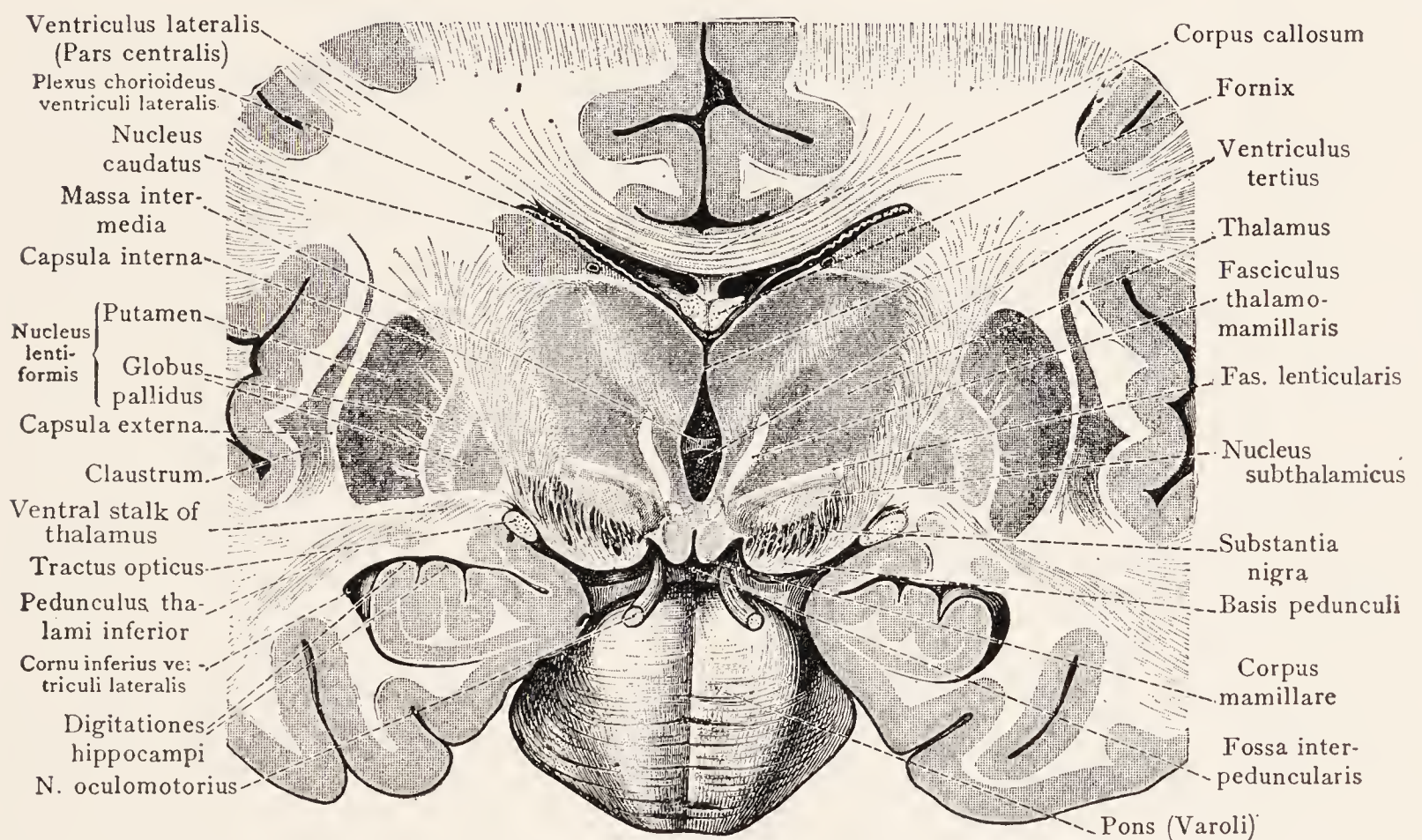

Fig. 188.—Frontal section of the human brain through the mammillary bodies. (Toldt.)

applied to the internal capsule. The lentiform nucleus is not a homogeneous mass, but is divided into three zones by *internal* and *external medullary laminae*. The most lateral zone is the largest and is known as the *putamen*. The two medial zones together form the *globus pallidus*.

The **putamen** is larger than the globus pallidus and is encountered alone in frontal sections through either the rostral or caudal extremities of the corpus striatum (Fig. 189), and also in horizontal sections above the level of the globus pallidus (Fig. 191). It is partly fused rostrally with the caudate nucleus, which it resembles in color and structure (Fig. 186).

The **globus pallidus** is lighter in color and is subdivided into two parts, of which the medial is the smaller. Both parts are traversed by many fine white fascicles from the medullary laminae.

Especially in the anterior part of the internal capsule bands of gray substance stretch across from the lentiform to the caudate nucleus, producing a striated appearance (Figs. 352, 353). This appearance, which is accentuated

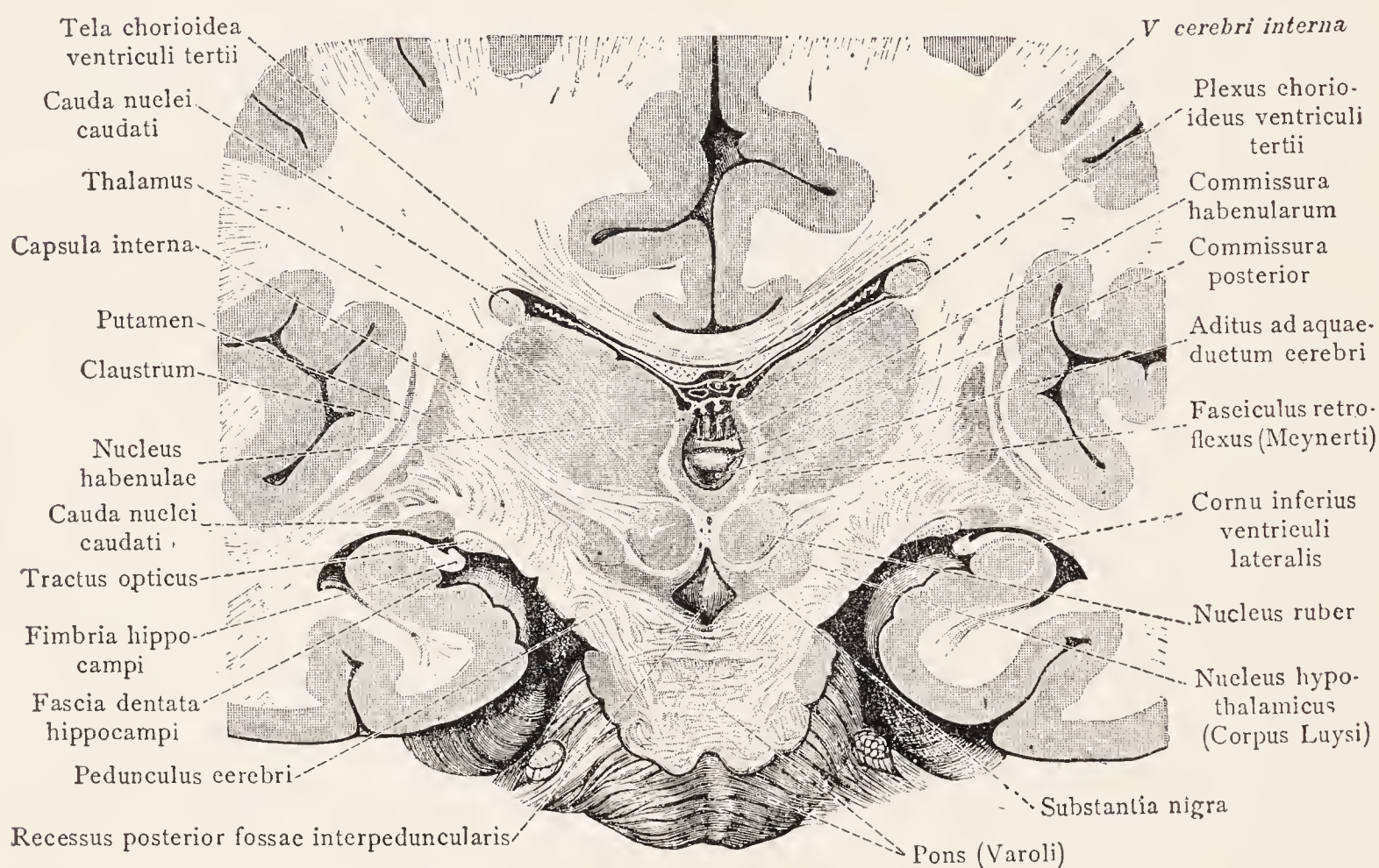

Fig. 189.—Frontal section of the human brain through the rostral part of the pons. (Toldt.)

by the medullary laminae and the finer fiber bundles in the lentiform nucleus, makes the term *corpus striatum* an appropriate name to apply to the two nuclei and the internal capsule, which separates them.

The caudate nucleus and putamen are composed of small and medium-sized cells. Some of the medium-sized cells of the putamen send their axons into the globus pallidus. Very large cells are present to the almost complete exclusion of other types in the globus pallidus. These giant cells give origin to the striofugal fibers of the ansa lenticularis.

The globus pallidus is phylogenetically old and represented by the paleostriatum in lower forms. The putamen and caudate nucleus constitute the neostriatum. Topographically the putamen is associated with the globus pallidus in the lentiform nucleus but for phylogenetic, structural and functional

reasons it should be grouped with the caudate nucleus. This finds expression in the classification now current in the literature of clinical neurology where the caudate nucleus and putamen are grouped together under the designation, *striatum* and the globus pallidus stands by itself as the *pallidum*.

The **claustrum** is a thin plate of gray substance, which, along with the white matter in which it is embedded, separates the putamen from the cortex of the insula. Its lateral surface is somewhat irregular, being adapted to the convolutions of the insula, with which it is coextensive (Figs. 188, 191). Its concave

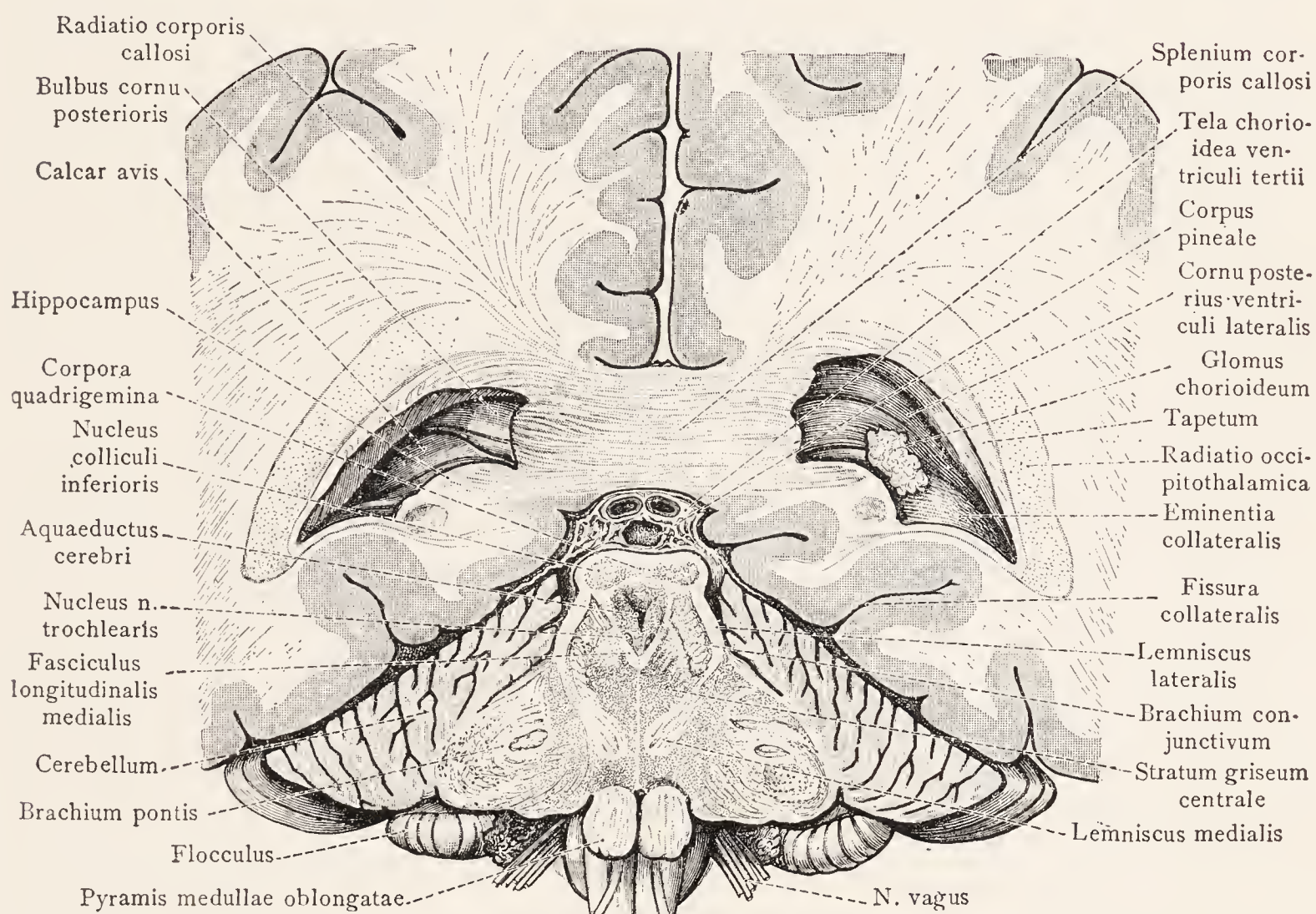

Fig. 190.—Frontal section of the human brain through the splenium of the corpus callosum. View into the posterior horn of the lateral ventricle. (Toldt.)

medial surface is separated from the putamen by a thin lamina of white matter, known as the external capsule.

The Amygdaloid Nucleus.—In the roof of the terminal part of the inferior ventricular horn, at the point where the tail of the caudate nucleus ends, there is located a small mass of gray matter, known as the amygdaloid nucleus (Figs. 185, 353, 355). It is continuous with the cerebral cortex of the temporal lobe lateral to the anterior perforated substance (Fig. 198; Landau, 1919).

The **external capsule** is a thin lamina of white matter separating the claustrum from the putamen. Along with the internal capsule it encloses the lentiform nucleus with a coating of white substance.

THE INTERNAL CAPSULE

The internal capsule is a broad band of white substance separating the lentiform nucleus on the lateral side from the caudate nucleus and thalamus on the medial side (Figs. 191, 192). In a horizontal section through the middle of the corpus striatum it has the shape of a wide open V with the apex of the V pointing medially. The angle, situated in the interval between the caudate nucleus and the thalamus, is known as the *genu*. From this bend the *frontal part* or *anterior limb of the internal capsule* extends laterally and rostrally between the lentiform and the caudate nuclei; while the *occipital part* or *posterior limb of the internal capsule* extends laterally and toward the occiput between the lentiform nucleus and the thalamus.

The **anterior limb of the internal capsule**, intervening between the caudate and lentiform nuclei, is broken up by bands of gray matter connecting these two nuclei. It consists of corticopetal and corticofugal fibers. The former belong to the *frontal stalk of the thalamus* or anterior thalamic radiation from the lateral nucleus of the thalamus to the cortex of the frontal lobe. The corticofugal fibers form the *frontopontile tract* from the cortex of the frontal lobe to the nuclei pontis (Fig. 193).

The **posterior limb of the internal capsule** intervenes between the thalamus and the lentiform nucleus, and is molded around the posterior end of the latter (Fig. 194). It accordingly consists of three parts, designated as lenticulothalamic, retrolenticular, and sublenticular. The *lenticulothalamic part* consists of fibers belonging to the *thalamic radiation* intermingled with others representing the great efferent tracts which descend from the cerebral cortex (Fig. 193). Of these, the *corticobulbar tract* to the motor nuclei of the cranial nerves occupies the genu, and the *corticospinal tract* the adjacent portion of the posterior limb. The fibers of the corticospinal tract are so arranged that those for the innervation of the arm are nearer the genu than those for the leg. Accompanying the corticospinal tract are descending fibers from the cortex of the frontal lobe to the red nucleus, the *corticorubral tract*. Those fibers of the thalamic radiation which run to the posterior central gyrus and convey general sensory impulses from the thalamus are situated behind the corticospinal tract. The *retrolenticular part* of the internal capsule rests upon the lateral surface of the thalamus behind the lentiform nucleus and contains the posterior thalamic radiation. The *sublenticular part* of the internal capsule lies ventral to the posterior extremity of the lenticular nucleus and contains the temporo-pontile tract from the cortex of the temporal lobe to the nuclei pontis, the geniculocalcarine tract from the lateral geniculate body to the calcarine cortex, and the auditory radiation from the medial geniculate body to the transverse temporal gyrus (Fig. 300).

The fibers of the anterior limb run nearly horizontally forward; those of the several parts of the posterior limb run in different directions. The fibers of the lenticulothalamic part run nearly vertically upward, those of the retrolenticular

part nearly horizontally backward and those of the sublenticular part nearly horizontally lateralward. Where one part of the internal capsule becomes continuous with another there is a gradual transition in the direction of the fibers (Figs. 88, 193, 195).

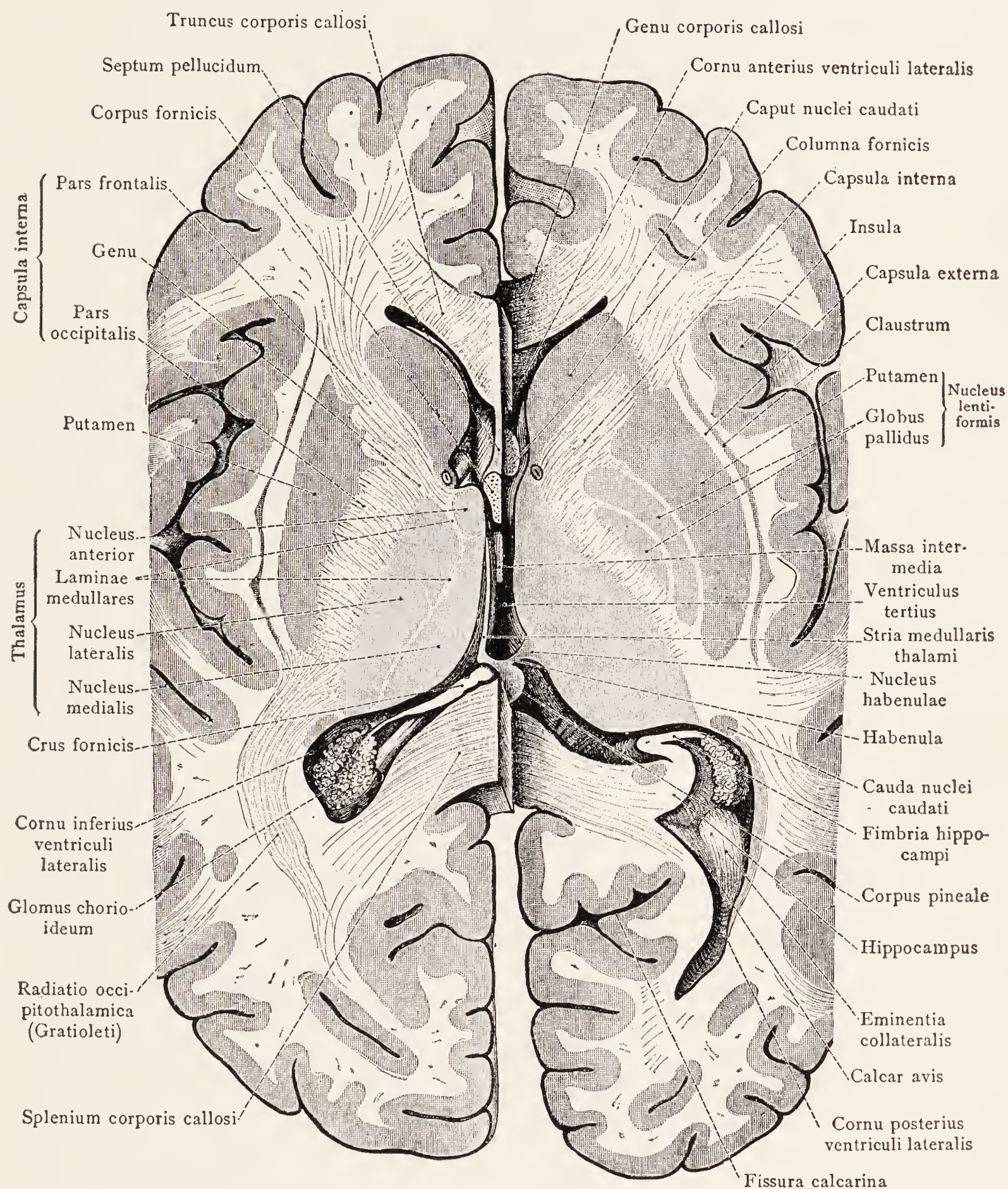

Fig. 191.—Horizontal sections of the human brain through the internal capsule and corpus striatum. The section on the right side was made 1.5 cm. farther ventralward than that on the left. (Toldt.)

Dissections of the Internal Capsule (Figs. 87, 88, 91, 194, 195).—A large part of the fibers of the internal capsule, including the corticopontile, corticobulbar, and corticospinal tracts, are continued as a broad thick strand on the

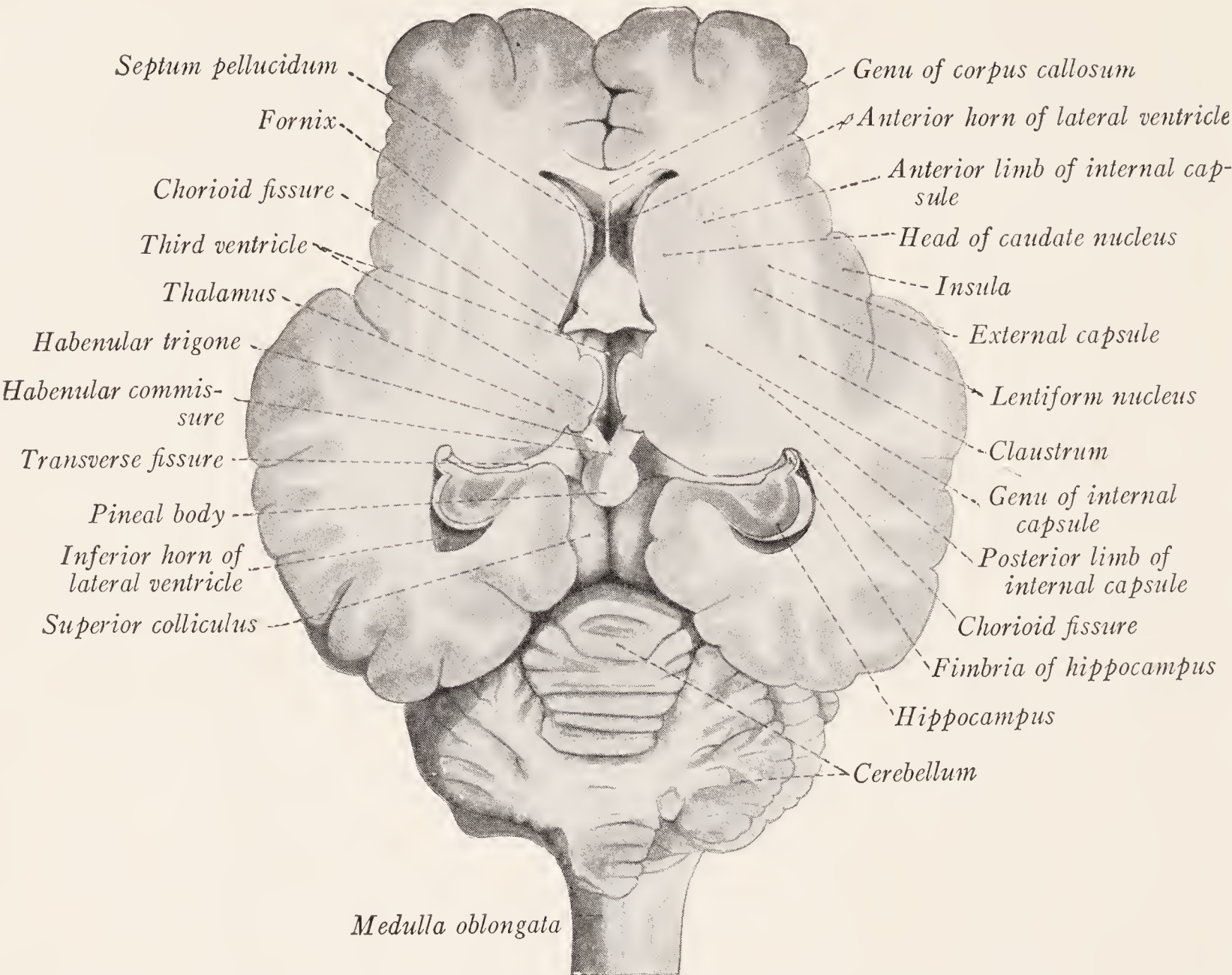

Fig. 192.—Horizontal section through the sheep's brain, passing through the internal capsule and corpus striatum.

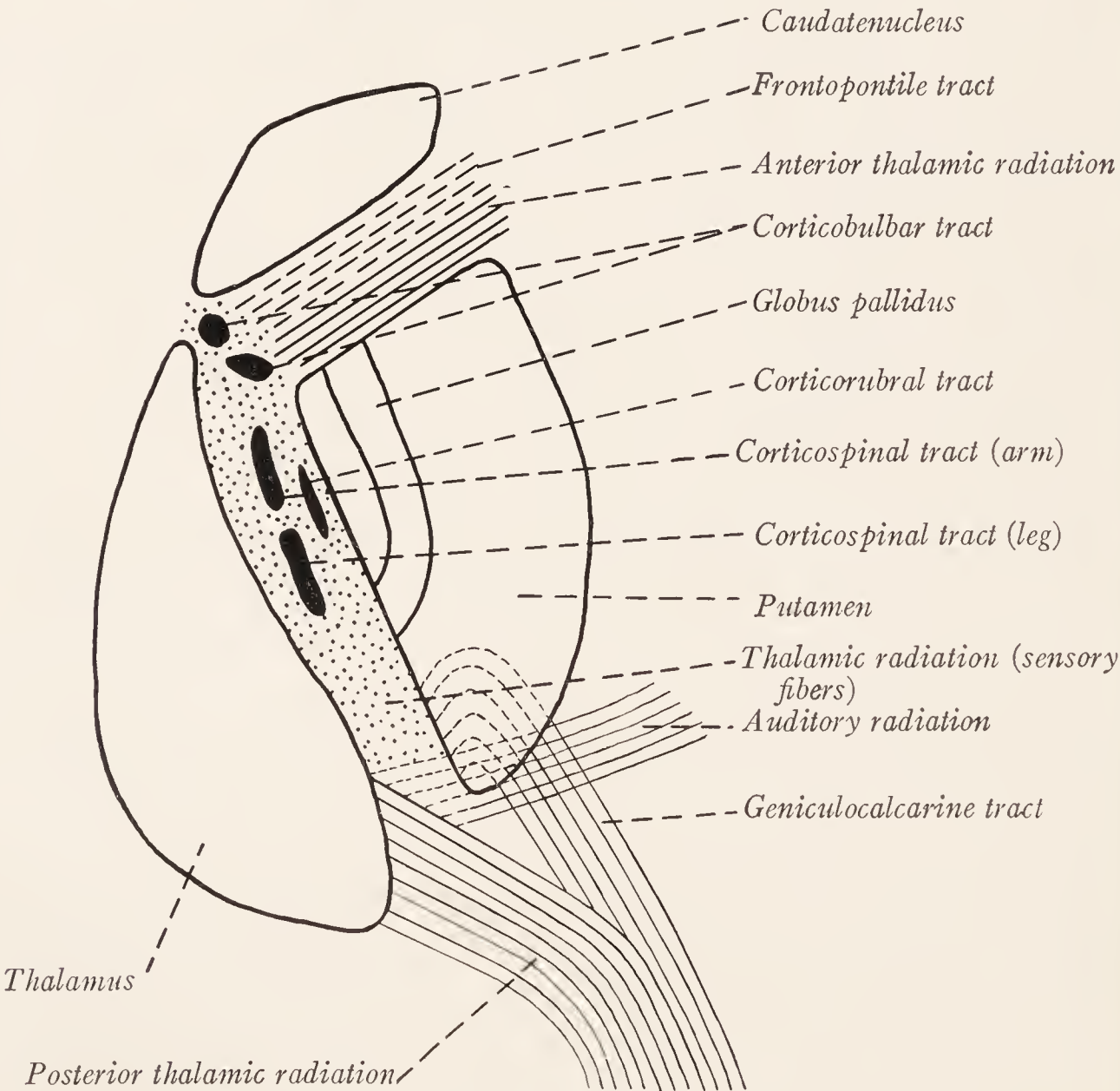

Fig. 193.—Diagram of the internal capsule.

ventral surface of the cerebral peduncle, with which we are already familiar under the name *basis pedunculi*. By removing the optic tract, temporal lobe, insula, and lentiform nucleus this strand can easily be traced into the internal

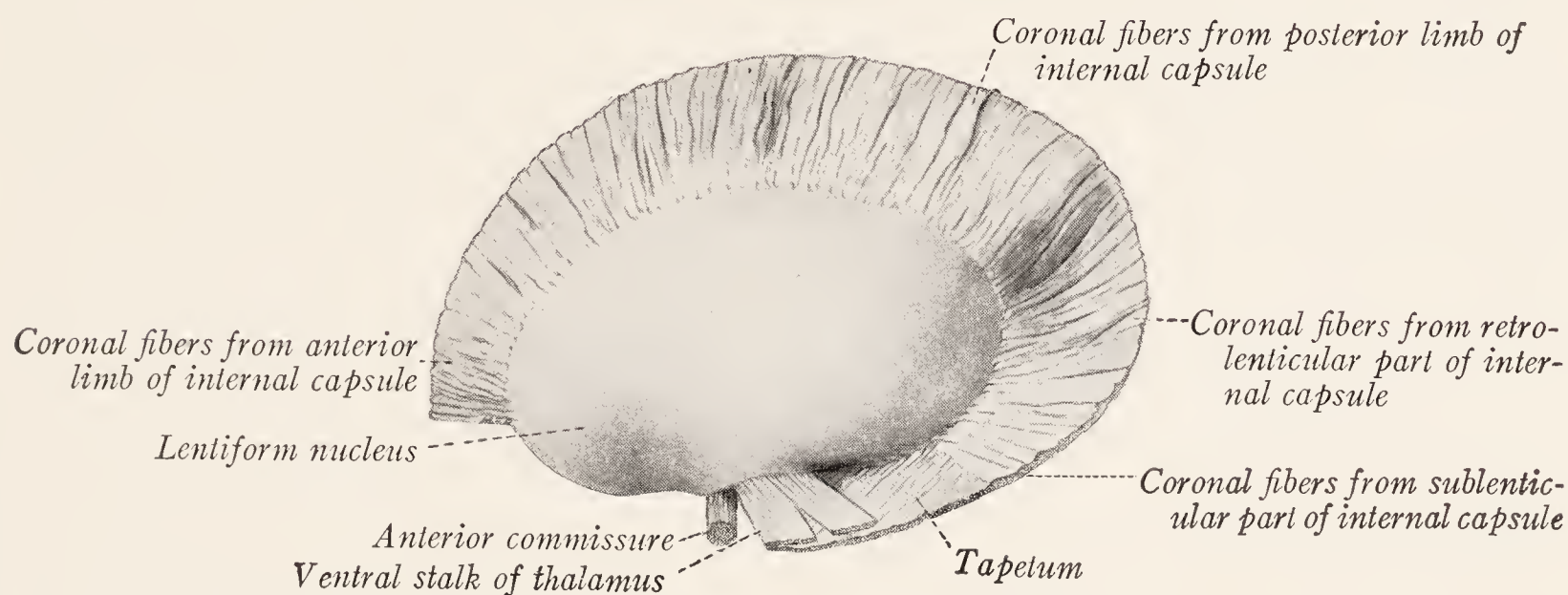

Fig. 194.—The lentiform nucleus and the corona radiata dissected free from the left human cerebral hemisphere. Lateral view.

capsule where it is joined by many fibers radiating from the thalamus and spreads out in a fan-shaped manner (Figs. 87, 88), forming a curved plate which partially encloses the lentiform nucleus. As seen from the lateral side, the line along which the fibers of the internal capsule emerge from behind the lentiform

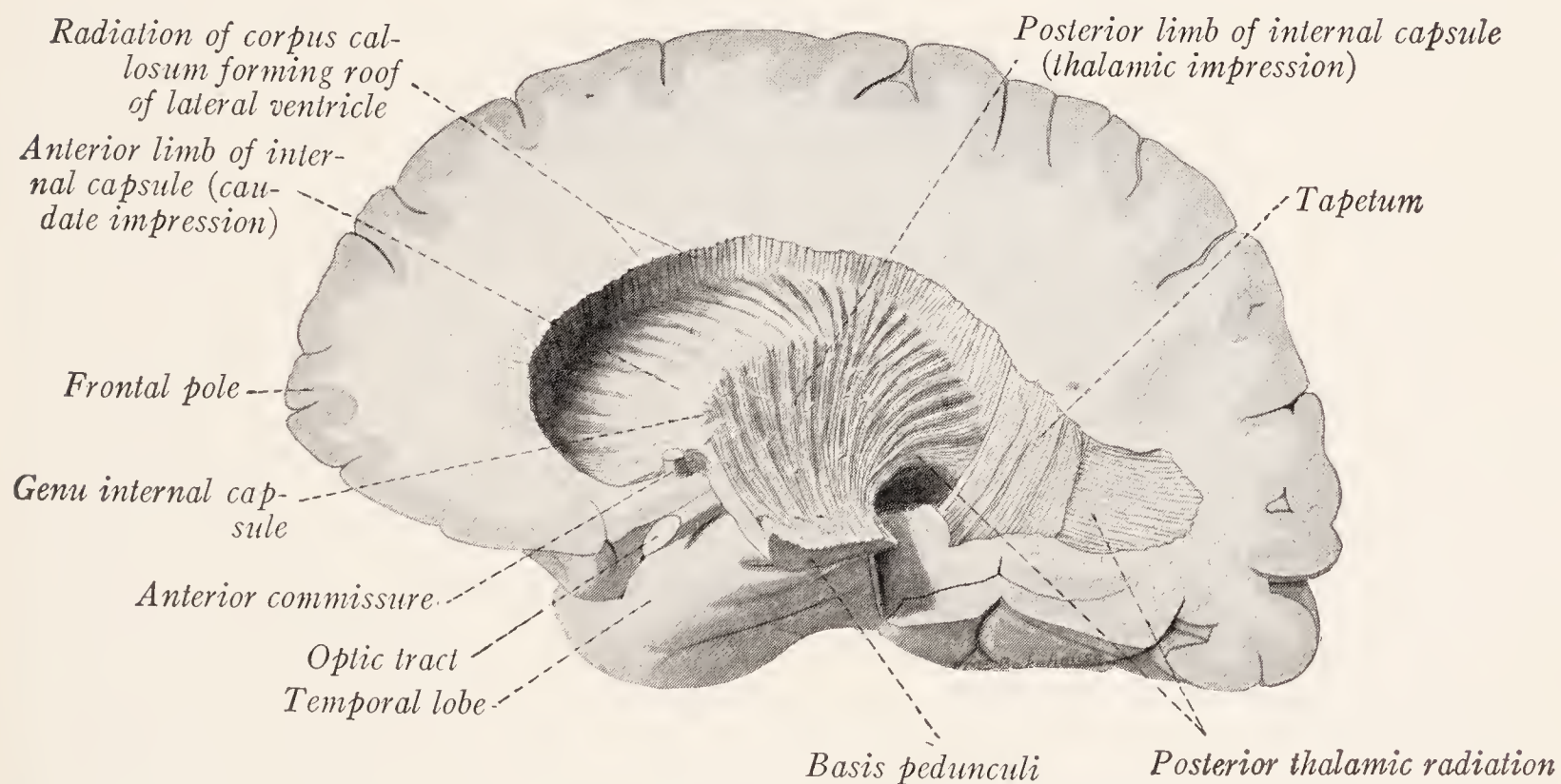

Fig. 195.—Dissection of the human cerebral hemisphere, showing the internal capsule exposed from the medial side. The caudate nucleus and thalamus have been removed.

nucleus forms two-thirds of an ellipse (Fig. 194). Beyond the lentiform nucleus the diverging strands from the internal capsule, known as the *corona radiata*, join the central white substance of the hemisphere and intersect with those from the corpus callosum (Figs. 174, 238).

An instructive view of the internal capsule may also be obtained by removing the thalamus and caudate nucleus from its medial surface. It is then seen to bear the imprint of both of these nuclei, and especially of the thalamus; and between the two impressions it presents a prominent curved ridge (Fig. 195). This ridge is responsible for the sharp bend known as the genu, which is evident in horizontal sections at appropriate levels through the capsule. Many broken bundles of fibers, representing the thalamic radiation, are seen entering the capsule upon its medial surface.

THE CONNECTIONS OF THE CORPUS STRIATUM AND THALAMUS

What is the function of the *corpus striatum*, and what connection does it have with other parts of the nervous system? These questions, to which no final answer can as yet be given, have become of great clinical importance. The corpus striatum forms an important part of the extrapyramidal system and exerts a steadying influence upon muscular activity. The lentiform nucleus is concerned with the regulation of automatic associated movements such as swinging of the arms in walking. Degeneration of this nucleus results in tremor, muscular rigidity and in the loss of automatic associated movements and of automatic movements of expression. The patient has a mask-like face and there is no play of emotion visible in his facial muscles.

The probable connections of the corpus striatum are indicated in Fig. 196. It receives striopetal fibers from the medial and possibly also from the anterior and lateral nuclei of the thalamus (Kappers, Huber and Crosby, 1936). According to Cajal, the corpus striatum also receives collaterals from the corticospinal tract. *Internuncial fibers* join together various parts of the corpus striatum. The majority of these seem to run from the caudate nucleus to the putamen, on the one hand, and from the putamen to the globus pallidus on the other. The *striofugal fibers* arise, for the most part at least, in the globus pallidus, and run in the fasciculus lenticularis and the ansa lenticularis (Figs. 309, 312, 355 and 356). The fibers of the ansa emerge from the globus pallidus and sweep around the border of the internal capsule to enter the subthalamus (Fig. 309). The lenticular fasciculus passes transversely through the internal capsule into the subthalamus (Figs. 159, A, 309, 312). The striofugal fibers contained in these two bundles are for the most part distributed to the red nucleus, subthalamic nucleus of Luys and substantia nigra. The importance of the connection with the red nucleus is obvious, since by way of the rubrospinal and rubroreticular tracts the corpus striatum is able to exert its influence upon the primary motor neurons of the brain stem and spinal cord. The fibers to the substantia nigra have already been mentioned under the name *strionigral tract* (p. 160). The impulses which travel along them are, in all probability, relayed through the substantia nigra to lower lying motor centers, although the functions and connections of this large nuclear mass are still obscure.

The Thalamic Radiation.—We are now in position to understand the course and distribution of the fascicles, which unite the thalamus with the cerebral cortex and which consist of both *thalamocortical* and *corticothalamic fibers*. This thalamic radiation may be divided into four parts: the frontal, parietal, occipital, and ventral stalks of the thalamus, which will now be traced as fasciculi, without reference to the direction of conduction in the individual fibers.

The **ventral stalk**, or inferior peduncle of the thalamus, streams out of the rostral portion of the ventral thalamic surface, is directed lateralward under cover of the lentiform nucleus, and is distributed to the cortex of the temporal lobe and insula (Fig. 196). It runs in close relation to the bundle of fibers from the lentiform nucleus known as the *ansa lenticularis* (Fig. 315). The two bundles together have been known as the *ansa peduncularis* (Dejerine, 1901).

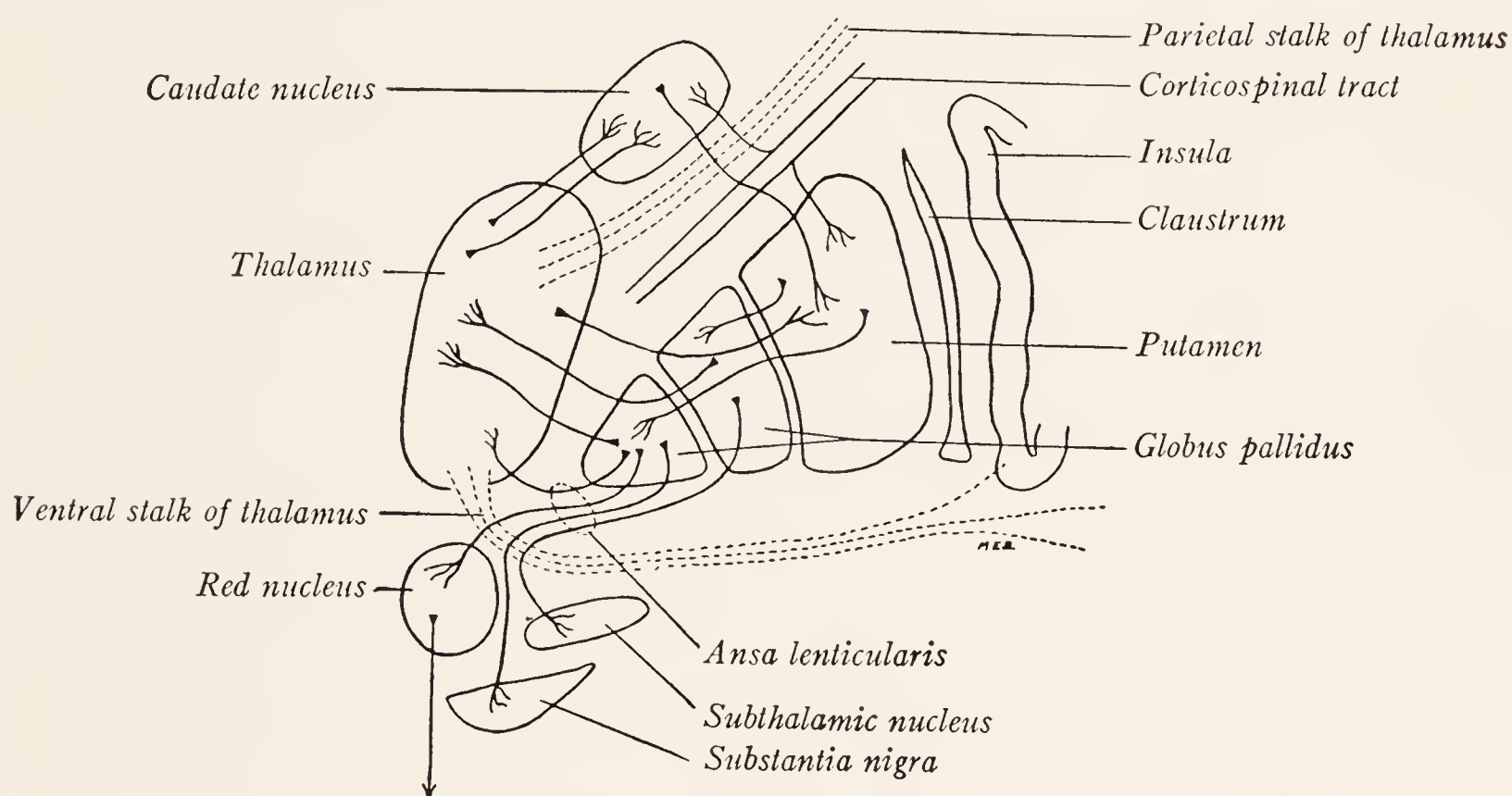

Fig. 196.—Diagram of the connections of the caudate and lenticular nuclei.

The **frontal stalk** of the thalamus, or anterior thalamic radiation, consists of fibers which run through the anterior limb of the internal capsule to the cortex of the frontal lobe (Fig. 193), and in small part to the caudate nucleus also.

The **parietal stalk** emerges from the lateral surface of the thalamus, and runs through the posterior limb of the internal capsule in close association with the great motor tracts (Figs. 193, 196). It connects the lateral nucleus of the thalamus with the cortex of the parietal and posterior part of the frontal lobe.

Many of these fibers, especially those terminating in the posterior central gyrus, are afferent fibers of the third order mediating cutaneous sensations as well as sensations from the muscles, joints, and tendons. These sensory fibers are located behind the corticospinal tract in the posterior limb of the internal capsule.

The **occipital stalk**, *radiatio occipitothalamica*, or posterior thalamic radiation, has erroneously been called the optic radiation; but since it contains no

visual fibers this name is inappropriate. It emerges from the pulvinar through the retrolenticular part of the internal capsule (Figs. 318, 321) and runs toward the occiput along the lateral side of the posterior horn of the lateral ventricle where it is incorporated in the internal sagittal stratum (Figs. 190, 191, 362).

Closely associated with the temporo-pontile tract in the sublenticular part of the internal capsule is the acoustic radiation (Fig. 300). This connects the medial geniculate body with the anterior transverse temporal gyrus and the adjacent part of the superior temporal gyrus, and mediates auditory sensations. It should be included as a part of the thalamic radiation. The geniculocalcarine tract, also found in the sublenticular part of the internal capsule, joins the lateral geniculate body with the calcarine cortex and is the true optic radiation.

CHAPTER XVII

THE RHINENCEPHALON

THE olfactory portions of the cerebral hemisphere may all be grouped together under the name *rhinencephalon*. Phylogenetically very old, this part of the brain varies greatly in relative importance in the different classes of vertebrates. The central connections of the olfactory nerves form all or almost all of the cerebral hemispheres in the selachian brain (Fig. 363); while in the mammal the non-olfactory cortex or neopallium has become the dominant part. Even among the mammals there is great variation in the importance and relative size of the olfactory apparatus. The rodents, for example, depend to a great extent on the sense of smell in their search for food, and possess a highly developed rhinencephalon. Such mammals are classed as *macrosmatic*. Man, on the other hand, belongs in this respect with the *microsmatic* mammals, because in his activities the sense of smell has ceased to play a very important part, and his olfactory centers have undergone retrogressive changes. The carnivora and ruminants are in an intermediate group. The sheep's brain furnishes a good illustration of this intermediate type, and displays much more clearly than the human brain the various parts of the rhinencephalon and their relation to each other.

Parts Seen on the Basal Surface of the Brain.—A comparison of the basal surface of the sheep's brain with that of the human fetus of the fifth month shows a remarkable similarity in the parts under consideration (Figs. 197, 198). The *olfactory bulb*, which is the olfactory center of the first order, is oval in shape and attached to the hemisphere rostral to the anterior perforated substance. It lies between the orbital surface of the cerebral hemisphere and the cribriform plate of the ethmoid bone. Through the openings in this plate numerous fine filaments, the *olfactory nerves*, reach the bulb from the olfactory mucous membrane. It contains a cavity, the rhinocoele, continuous with the lateral ventricle (Fig. 182). In the adult human brain the cavity is obliterated and the connection between bulb and hemisphere is drawn out into the long *olfactory tract*. This is lodged in the olfactory sulcus on the orbital surface of the frontal lobe and in transverse section presents a triangular outline (Fig. 172). It contains olfactory fibers of the second order connecting the bulb with the secondary olfactory centers in the hemisphere. At its point of insertion into the hemisphere the olfactory tract forms a triangular enlargement, the *olfactory trigone*.

From the point of insertion of the olfactory bulb or tract a band of gray matter, the *medial olfactory gyrus*, can be seen extending toward the medial

surface of the hemisphere (Figs. 84, 197, 198). A similar gray band, the *lateral olfactory gyrus*, runs caudalward on the basal surface of the sheep's brain. Along its lateral border it is separated from the neopallium by the rhinal fissure; while its medial border contains a band of fibers, the *stria olfactoria lateralis* (Fig. 197). The same gyrus is seen in the brain of the human fetus, but here it is directed outward toward the insula (Fig. 198). In the adult human brain these olfactory convolutions are very inconspicuous, and with the fibers from the olfactory tract which accompany them are usually designated as the *medial* and *lateral olfactory striæ* (Fig. 82).

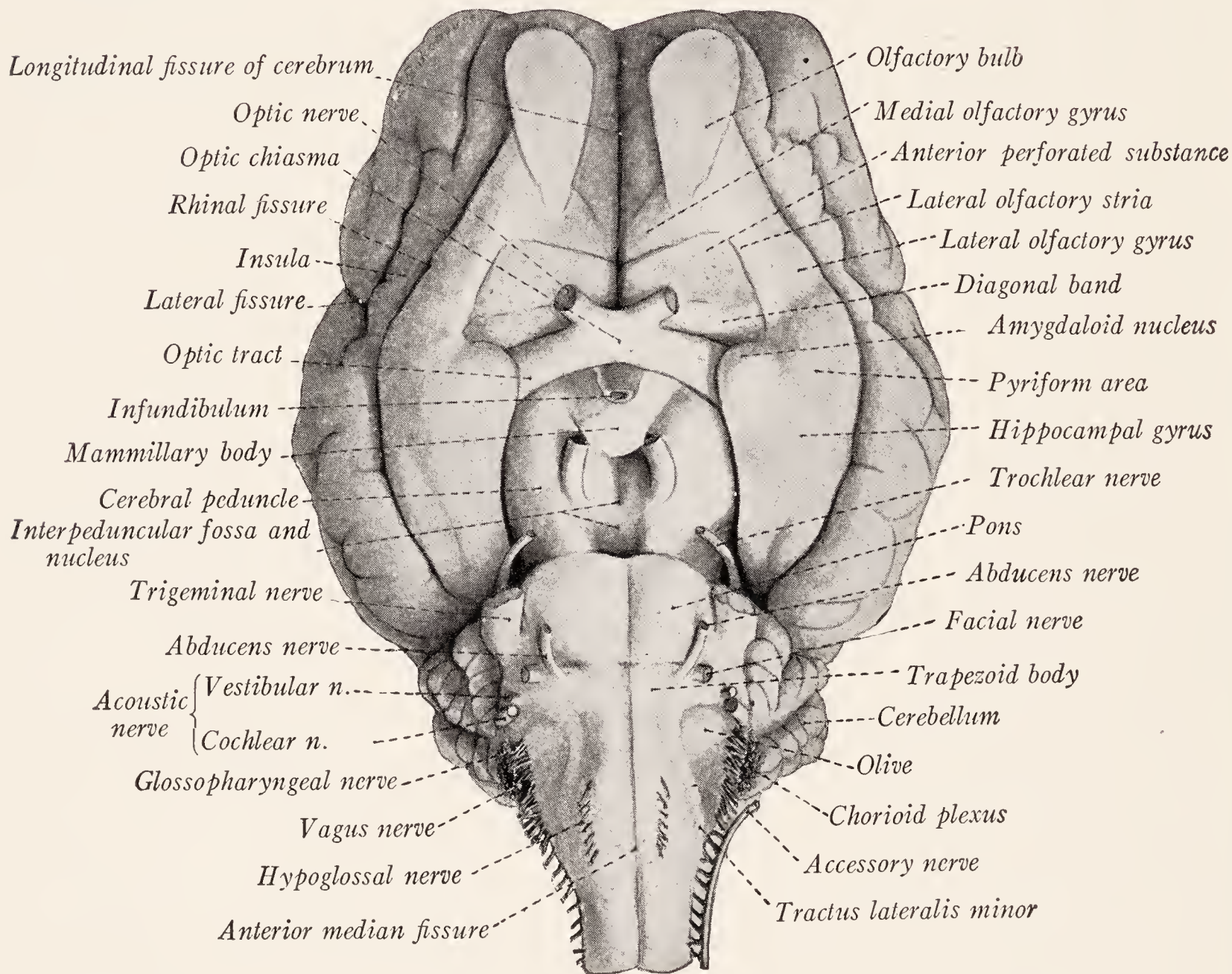

Fig. 197.—Ventral view of the sheep's brain.

Between the olfactory trigone and the medial olfactory gyrus, on the one hand, and the optic tract on the other, is a depressed area of gray matter known as the *anterior perforated substance*, through the openings in which numerous small arteries reach the basal ganglia (Figs. 172, 197). The part immediately rostral to the optic tract forms a band of lighter color, known as the diagonal gyrus of the rhinencephalon or the *diagonal band* of Broca (Fig. 197). This can be followed on to the medial surface of the hemisphere, where it is continued as the *paraterminal body* or subcallosal gyrus (Fig. 200). Rostral to this gyrus the *hippocampal rudiment*, which corresponds in part to the parolfactory area

of Broca, extends as a narrow band from the rostrum of the corpus callosum toward the medial olfactory gyrus. In those mammals which possess an especially rich innervation of the nose and mouth, the region of the anterior perforated space is marked by a swelling, sometimes of considerable size, called the *tuberculum olfactorium*. According to Retzius, a small oval mass is present

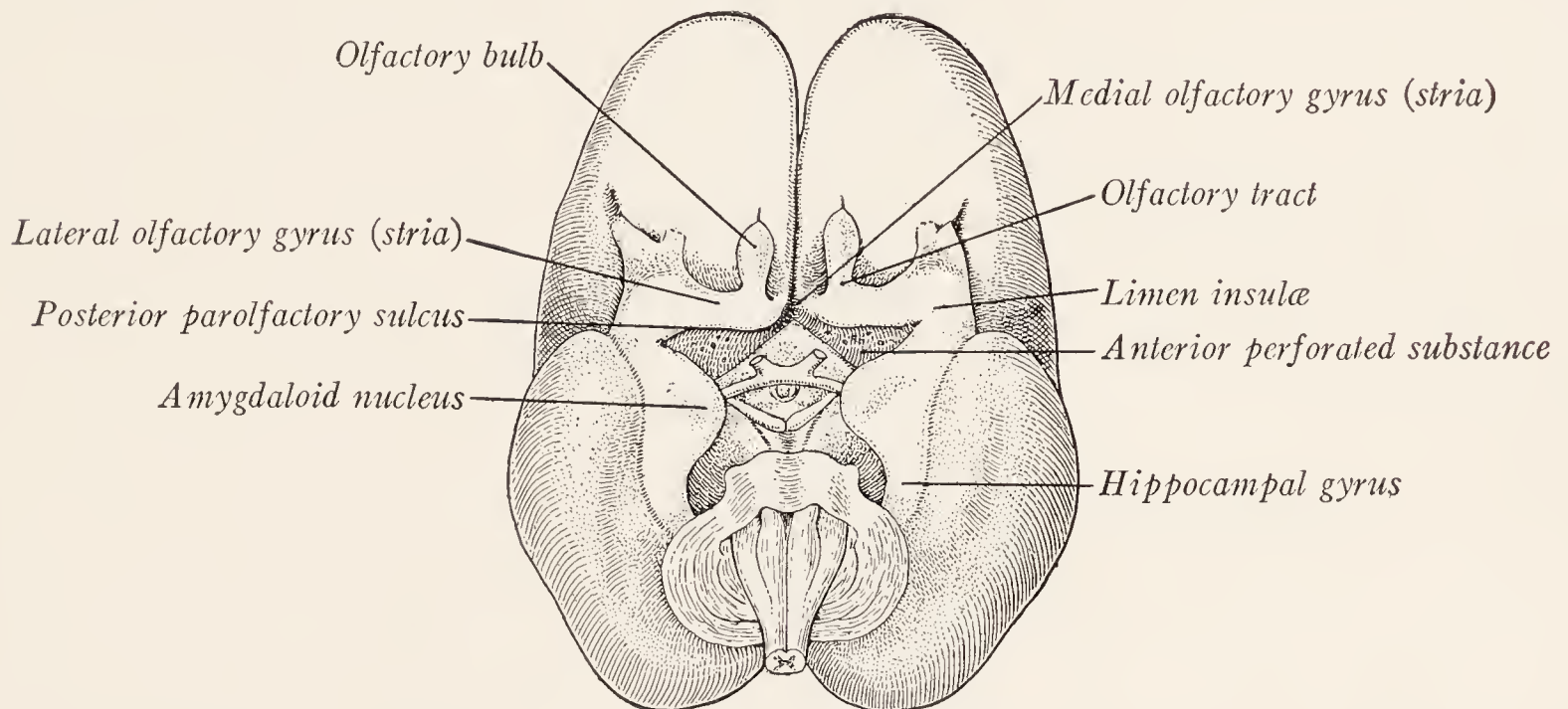

Fig. 198.—Brain of a human fetus of 22.5 cm. Ventral view. (Retzius, Jackson-Morris.)

in the anterior perforated substance of man immediately adjacent to the olfactory trigone, which represents this tubercle.

The Pyriform Area.—The lateral olfactory gyrus is continuous at its caudal extremity with the hippocampal gyrus (Figs. 197, 198), and the two together form the pyriform area or lobe (Fig. 199). In the adult human brain it is more

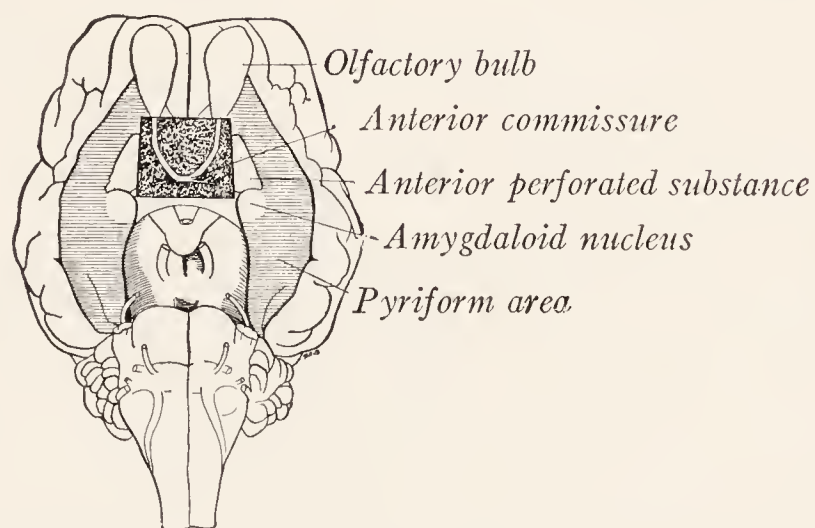

Fig. 199.—Ventral view of a sheep's brain, pyriform area shaded and anterior commissure exposed.

difficult to demonstrate the continuity of these parts. As the temporal lobe is thrust rostrally and the insula becomes depressed, the pyriform area is bent on itself like a V (Fig. 198). The knee-like bend forms the *limen insulæ*, and with the rest of the insula becomes buried at the bottom of the lateral fissure. The continuity of the pyriform area is not interrupted in the adult, though part

of it is hidden from view. It includes the *lateral olfactory stria* and the *cortex subjacent* to it (or lateral olfactory gyrus), the *limen insulæ*, the *uncus*, and at least a part of the *hippocampal gyrus* (Figs. 170, 172, 200). It is not easy to determine just how much of the human hippocampal gyrus should be included. Cajal (1911) apparently includes the entire gyrus, while Elliot Smith (1915) limits it to the part of the gyrus dorsal to the rhinal fissure. In Fig. 200 we have followed the outlines of the hippocampal region as given by Brodmann (1909).

The Hippocampus.—An olfactory center of still higher order is represented by the hippocampus, which was seen in connection with the study of the lateral ventricle. If we turn again to the floor of the inferior horn of the lateral ventricle we shall see a long curved elevation projecting into the cavity (Figs. 181, 201). This is the hippocampus and is formed by highly specialized cortex

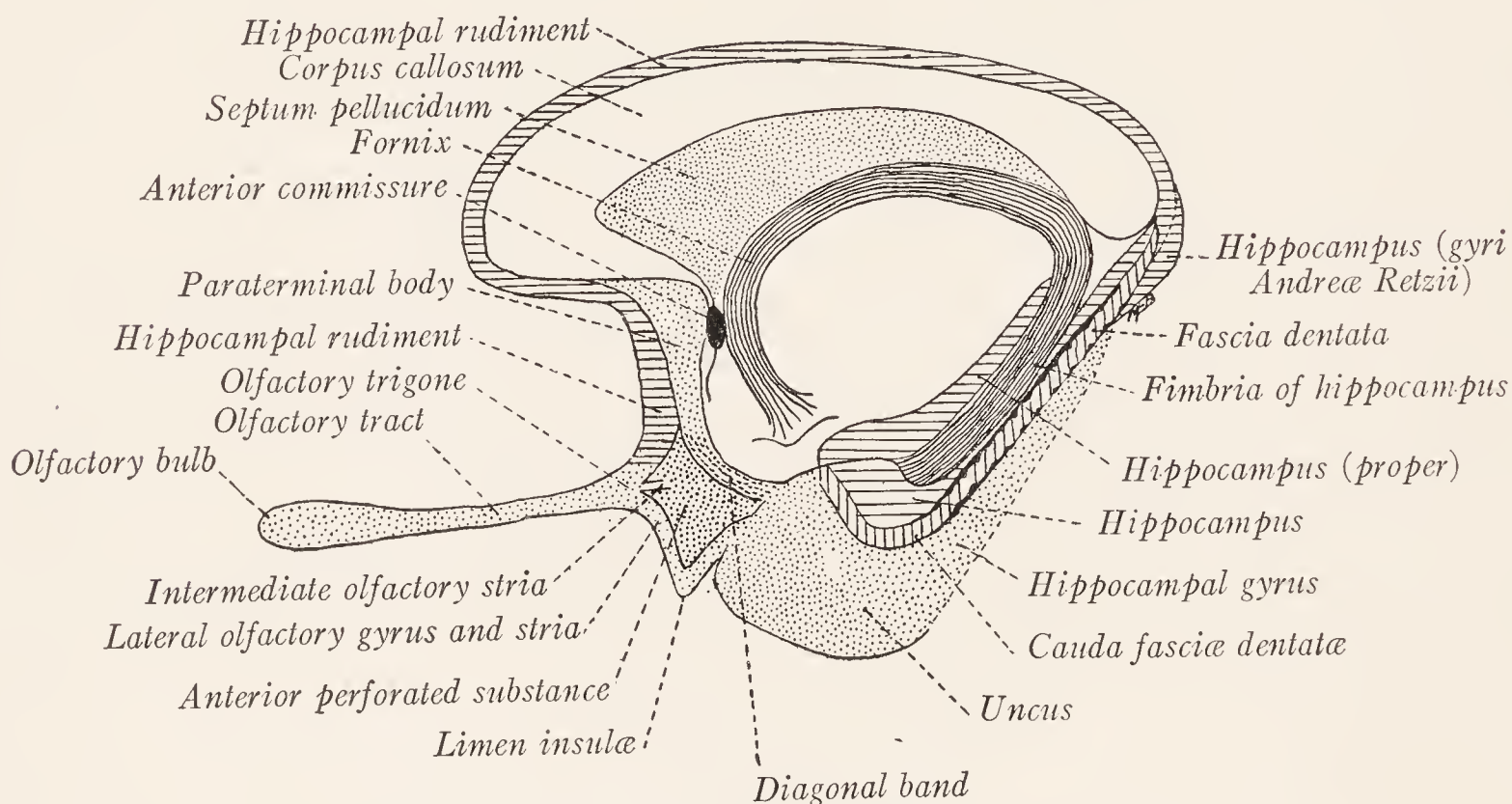

Fig. 200.—Diagram of the rhinencephalon.

which has been rolled into the ventricle along the line of the hippocampal fissure (Figs. 204, 209). It is covered on its ventricular surface by a thin coating of white matter, called the *alveus*, which is continuous along its medial edge with a band of fibers known as the *fimbria of the hippocampus*. This, in turn, is continuous with the fornix (Fig. 201). In Figs. 201 and 204 there may be seen, along the border of the fimbria, a narrow serrated band of gray matter, the *fascia dentata*, which lies upon the medial side of the hippocampus. It is separated from the hippocampal gyrus by a shallow groove, called the *hippocampal fissure*, that marks the line along which the hippocampus has been rolled into the ventricle.

The hippocampus and fascia dentata belong to the archipallium. In the marsupials and monotremes this extends dorsally on the medial surface of the hemisphere in a curve, which suggests that of the corpus callosum (Fig. 202).

In the higher mammals the presence of a massive corpus callosum seems to inhibit the development of the adjacent part of the hippocampal formation,

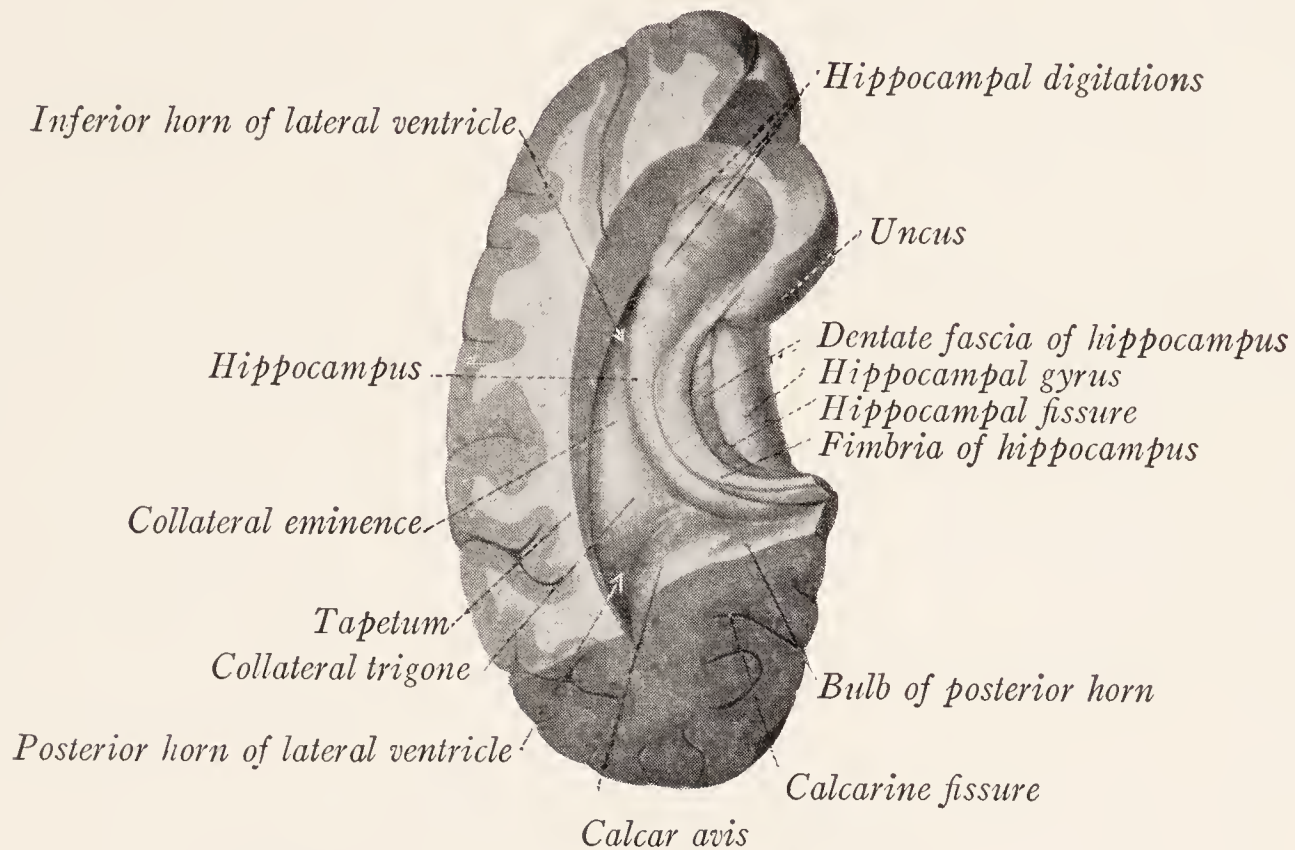

Fig. 201.—Part of temporal lobe of human brain showing inferior horn of lateral ventricle and the hippocampus. Dorsal view. (Sobotta-McMurrich.)

which remains as the vestigial indusium griseum, or supracallosal gyrus. This *hippocampal rudiment* is a thin layer of gray matter on the dorsal surface of the corpus callosum, within which are found delicate strands of longitudinal fibers.

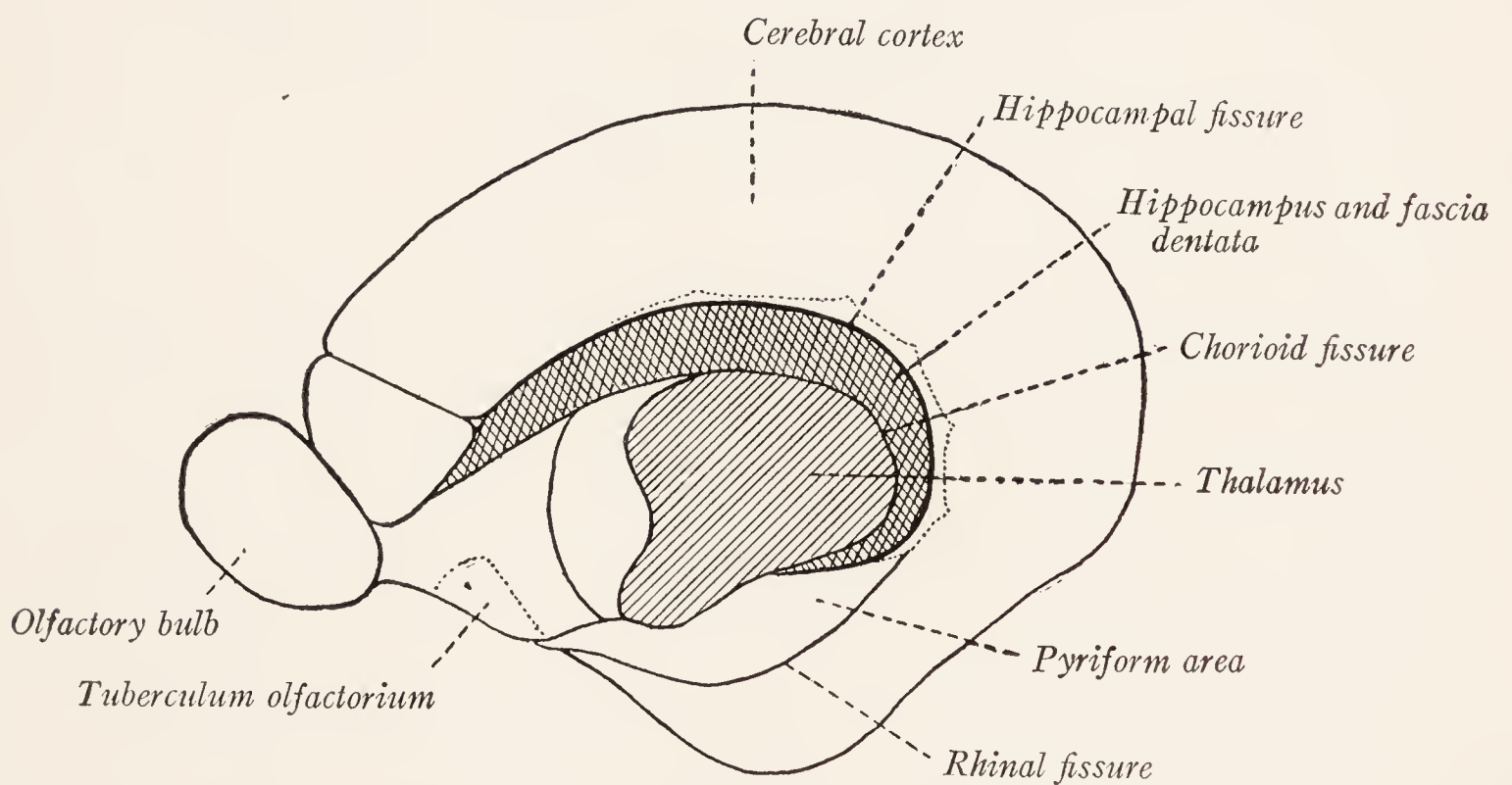

Fig. 202.—Median view of the cerebral hemisphere of a monotreme *Ornithorhynchus*. (Elliot Smith.)

Two of these strands, placed close together on either side of the median plane, are more conspicuous than the others, and are known as the *medial longitudinal striæ* (Fig. 174). On either side, where the supracallosal gyrus bounds the sulcus

of the corpus callosum, there is a less distinct strand, the lateral longitudinal stria. The hippocampal rudiment can be traced upon the medial surface of the hemisphere from the region of the medial olfactory gyrus (or stria) toward the rostrum of the corpus callosum, then around the dorsal surface of that great commissure to the splenium, behind which it becomes continuous with the hippocampus proper, where this comes to the surface in the angle between the fascia dentata and the hippocampal gyrus (Fig. 200—Elliot Smith, 1915).

The Fornix.—Within the hippocampus fibers arise which run through the white coat on its ventricular surface, known as the *alveus*, into the *fimbria*. This is a thin band of fibers, running along the medial surface of the hippocampus and joining with the alveus to form the floor of the inferior horn of the lateral ventricle (Figs. 201, 204, 209). The fimbria increases in volume as it is traced toward the splenium of the corpus callosum, to the under surface of which it becomes applied, where, together with its fellow of the opposite side, it forms the fornix.

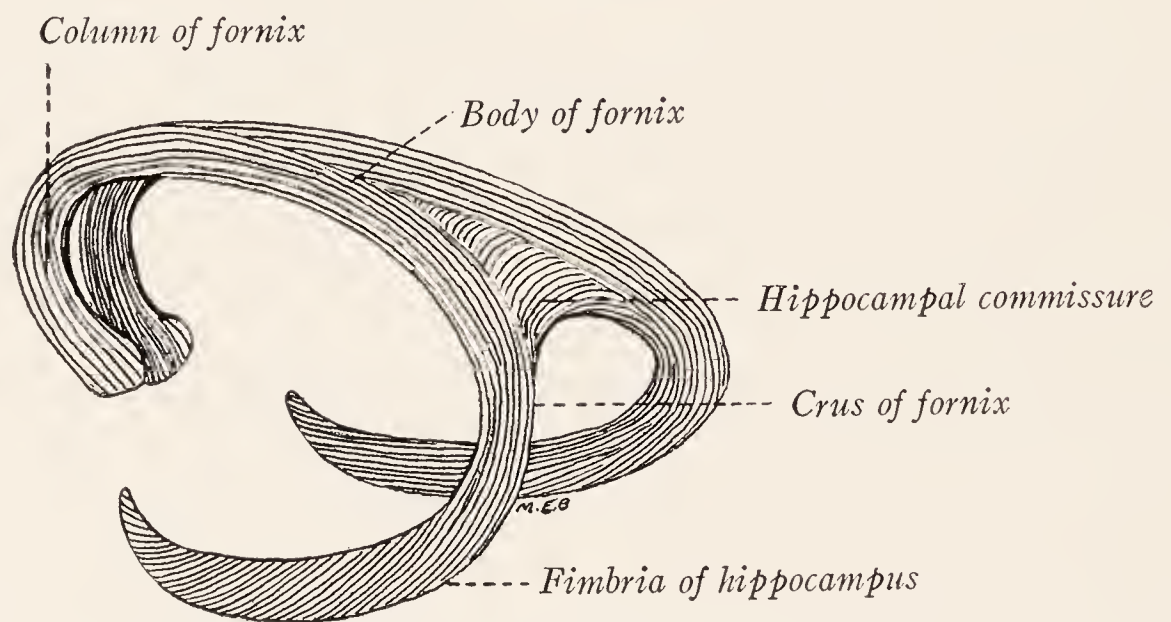

Fig. 203.—Diagram of the fornix.

The *fornix*, which is represented diagrammatically in Fig. 203, is an arched fiber tract, consisting of two symmetric lateral halves, which are separate at either extremity, but joined together beneath the corpus callosum. This medially placed portion is known as the *body of the fornix*. From its caudal extremity the *fimbriæ* diverge, and one of them runs along the medial aspect of each hippocampus. In man the hippocampus does not reach the under surface of the corpus callosum, and the part of the fimbria which joins the body of the fornix, being unaccompanied by hippocampus, is known as the *crus fornicis*. Rostrally the fornix is continued as two arched pillars, the *columnæ fornicis*, to the mammillary bodies.

The *body of the fornix* is triangular, with its apex directed rostrally. It consists in large part of two longitudinal bundles of fibers, representing the continuation of the fimbriæ, widely separated at the base of the triangle, but closely approximated at the apex, whence they are continued as the *columnæ fornicis*. At the point where these longitudinal bundles diverge toward the base of the

triangle they are united by transverse fibers which join together the two hippocampi by way of the fimbriæ. These fibers constitute the hippocampal commissure. This part of the fornix, because of its resemblance to a harp, was formerly known as the psalterium (Fig. 184). The hippocampal commissure is not very evident in the human brain, but can be easily dissected out in the sheep (Fig. 204).

The *columnæ fornicis* are round fascicles which can be traced ventrally in an arched course to the mammillary bodies (Figs. 203–205). They are placed on either side of the median plane. Each consists of an initial free portion, which forms the rostral boundary of the interventricular foramen, and a covered part, which runs through the gray matter in the lateral wall of the third ventricle to reach the mammillary body (Figs. 204, 205).

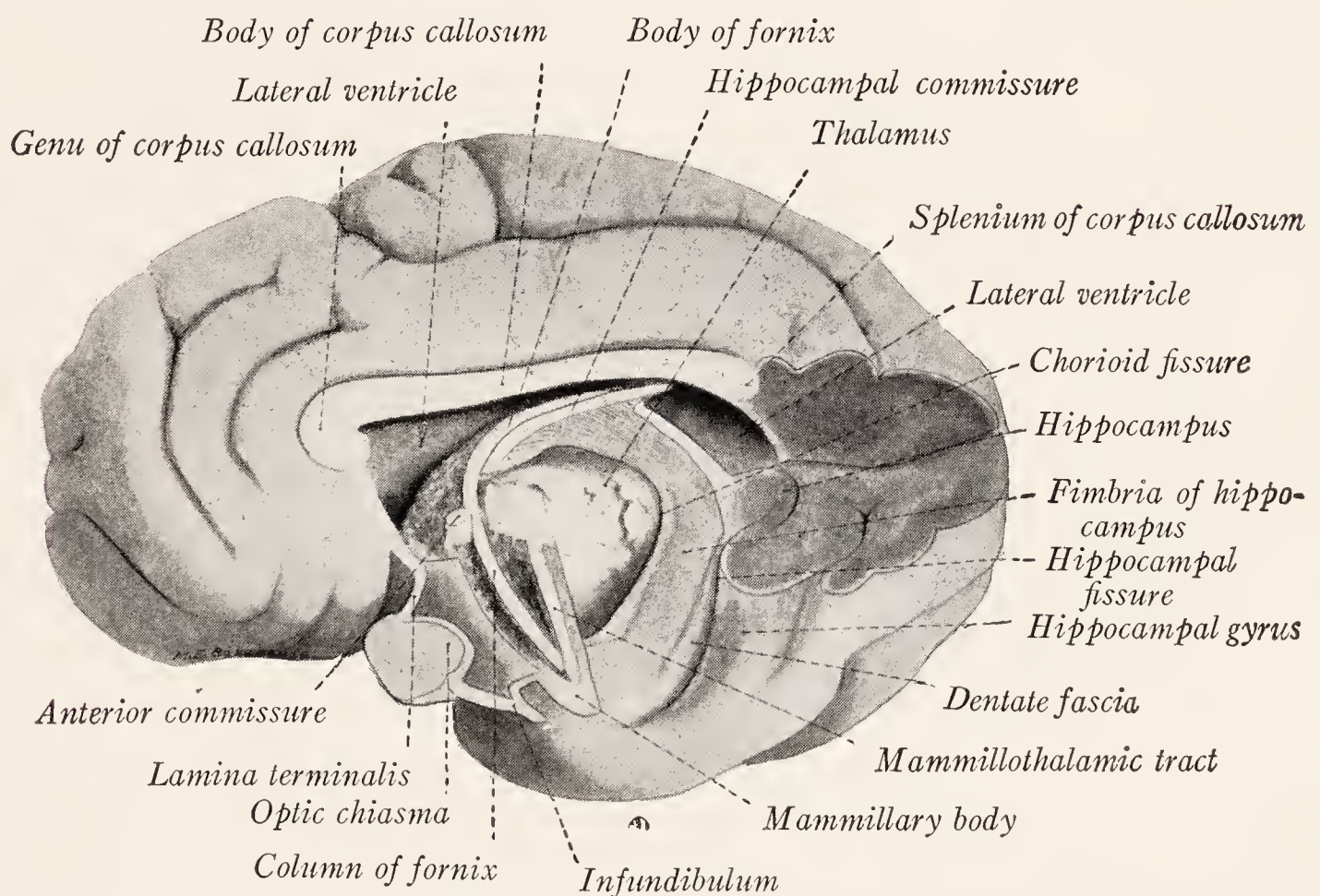

Fig. 204.—Dissection of the cerebral hemisphere of the sheep to show the fornix and hippocampus. Median view.

The *relations of the fornix* are well shown in Figs. 156, 200, and 205. The body of the fornix intervenes between the corpus callosum, septum pellucidum, and cavity of the lateral ventricle on the one hand, and the transverse fissure of the cerebrum and the thalamus on the other. The fimbria and body of the fornix form one boundary of the chorioid fissure. This fissure, which is shown but not labeled in Fig. 205, represents the line along which the chorioid plexus is invaginated into the lateral ventricle. When this plexus has been torn out, the fissure communicates with the interventricular foramen.

The **septum pellucidum** is the thin wall which separates the two lateral ventricles and fills in the triangular interval between the fornix and the corpus callosum (Fig. 205). It consists of two thin vertical laminae separated by a

cleft-like interval, the cavity of the septum pellucidum (Fig. 178). Each lamina forms part of the medial wall of the corresponding hemisphere (Fig. 182); and the cavity, although sometimes called the fifth ventricle, develops as a cleft within the lamina terminalis and, therefore, bears no relation to the true brain ventricles, which are expansions of the original lumen of the neural tube.

The **anterior commissure**, like the hippocampal commissure, belongs to the rhinencephalon. It is a rounded fascicle which crosses the median plane in the dorsal part of the lamina terminalis just rostral to the columnæ fornicis (Fig. 205). In a frontal section of the brain, like that represented in Fig. 187, it can be traced lateralward through the most ventral part of the lentiform nucleus.

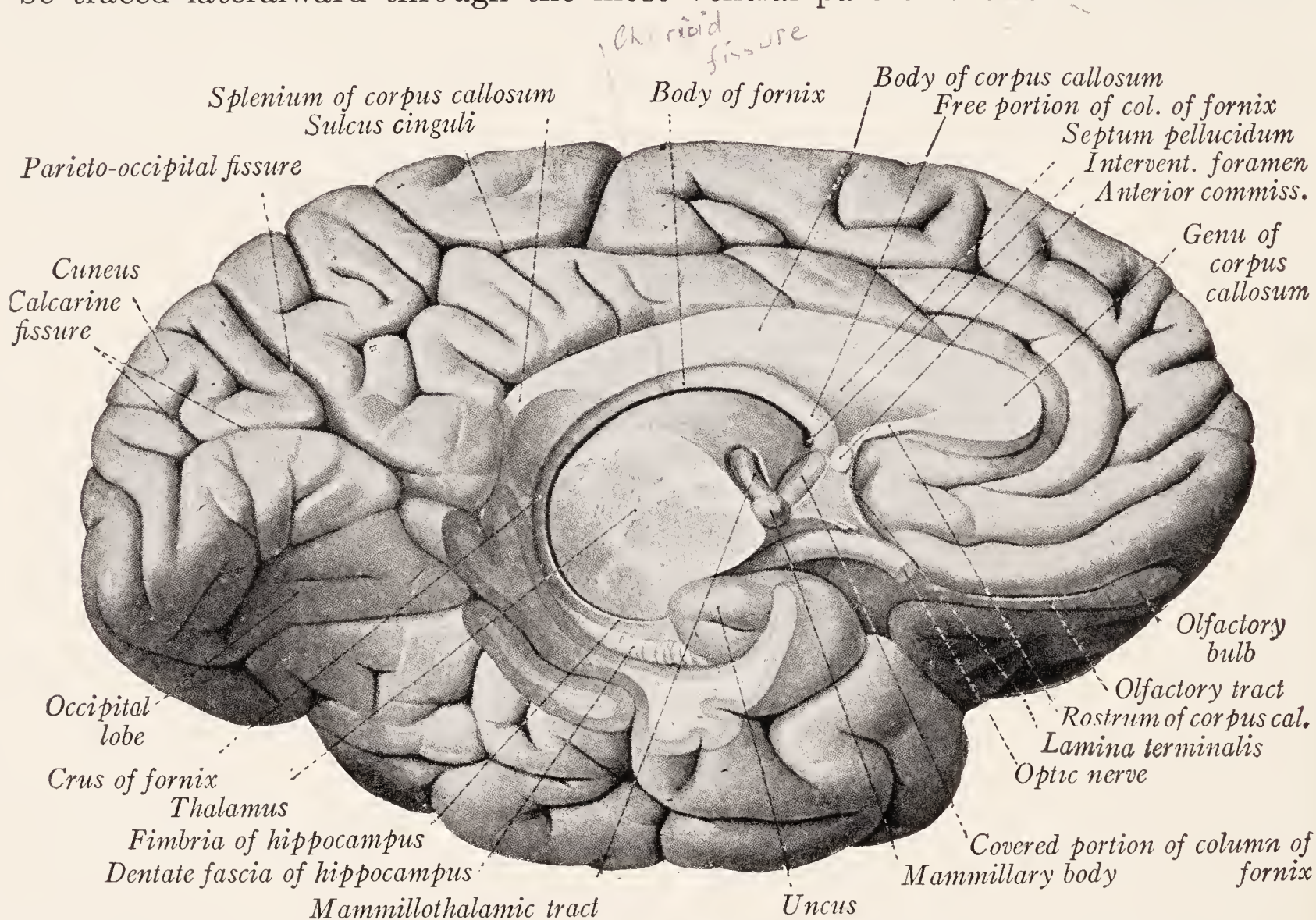

Fig. 205.—Dissection of the human cerebral hemisphere to show the fornix. Median view. (Sobotta-McMurrich.)

It consists of two parts (Fig. 206). Of these, the more rostral is shaped like a horseshoe and joins together the two olfactory bulbs. This part can be readily dissected out in the sheep's brain (Fig. 199), but is poorly developed in man. The remaining portion, and in man the chief component, joins the pyriform areas of the two hemispheres together (Cajal, 1911).

We are now sufficiently acquainted with the anatomy of the rhinencephalon to undertake a study of the structure and connections of its various parts. Because of the wealth of detail which this subject offers we must confine our attention to the more important facts. Cajal (1911) has carried out extensive investigations concerning the structure and connections of the olfactory parts

of the brain both in man and the smaller macrosmatic mammals, especially the mouse. His results, which differ in many respects from the ideas previously current, have been brought together in his "Histologie du Système Nerveux," Vol. II, pp. 646-823. The account which follows is largely based on his work.

Structure and Connections of the Olfactory Bulb.—In the olfactory portion of the nasal mucous membrane there are located *bipolar sensory cells*, each with a thick peripheral process, the ciliated extremity of which reaches the surface of



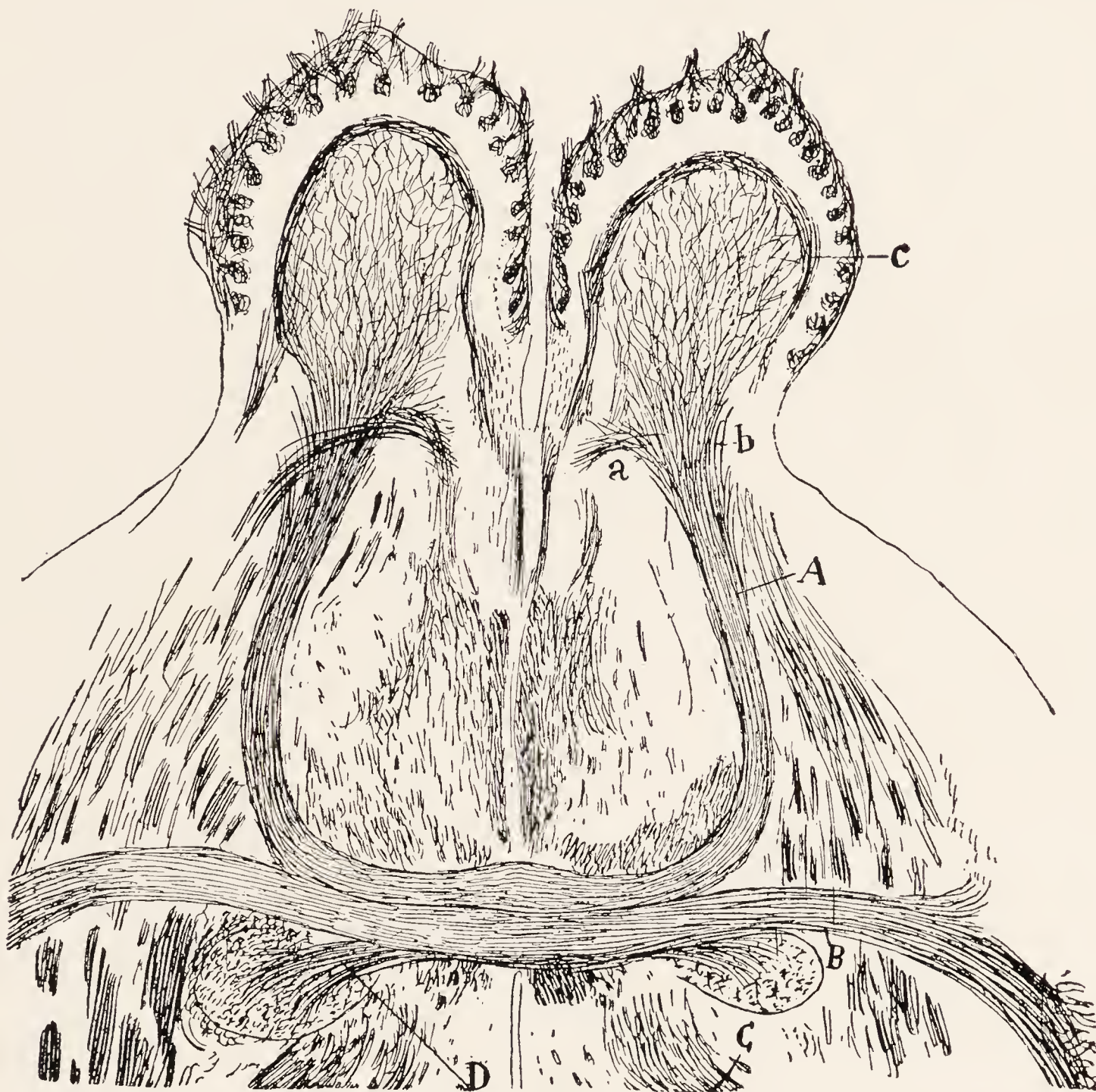

Fig. 206.—Horizontal section of the rostral portion of the cerebral hemispheres of a mouse to show the anterior commissure. Golgi method. *A*, anterior and *B*, posterior portions of anterior commissure; *D*, fibers from the stria terminalis; *G*, anterior column of the fornix. (Cajal.)

the epithelium. These are the olfactory neurons of the first order, and their slender central processes are the unmyelinated axons which constitute the olfactory nerves. These fibers are gathered into numerous small bundles, the filaments of the *olfactory nerve*, which pass through the cribriform plate of the ethmoid bone and immediately enter the olfactory bulb (Fig. 207). Here they form a feltwork of interlacing fibers over that surface of the bulb which is in contact with the cribriform plate.

The *olfactory bulb* of man is solid, and the original cavity is represented by a central gray mass of neuroglia. This is surrounded by a *deep layer of myelinated nerve-fibers* passing to and from the olfactory tract. Superficial to this are *several layers of gray matter* of very characteristic structure, and this, in turn, is covered with the *superficial layer of unmyelinated fibers* from the olfactory nerve filaments. Within the gray matter of the bulb are found three types of *neurons*,

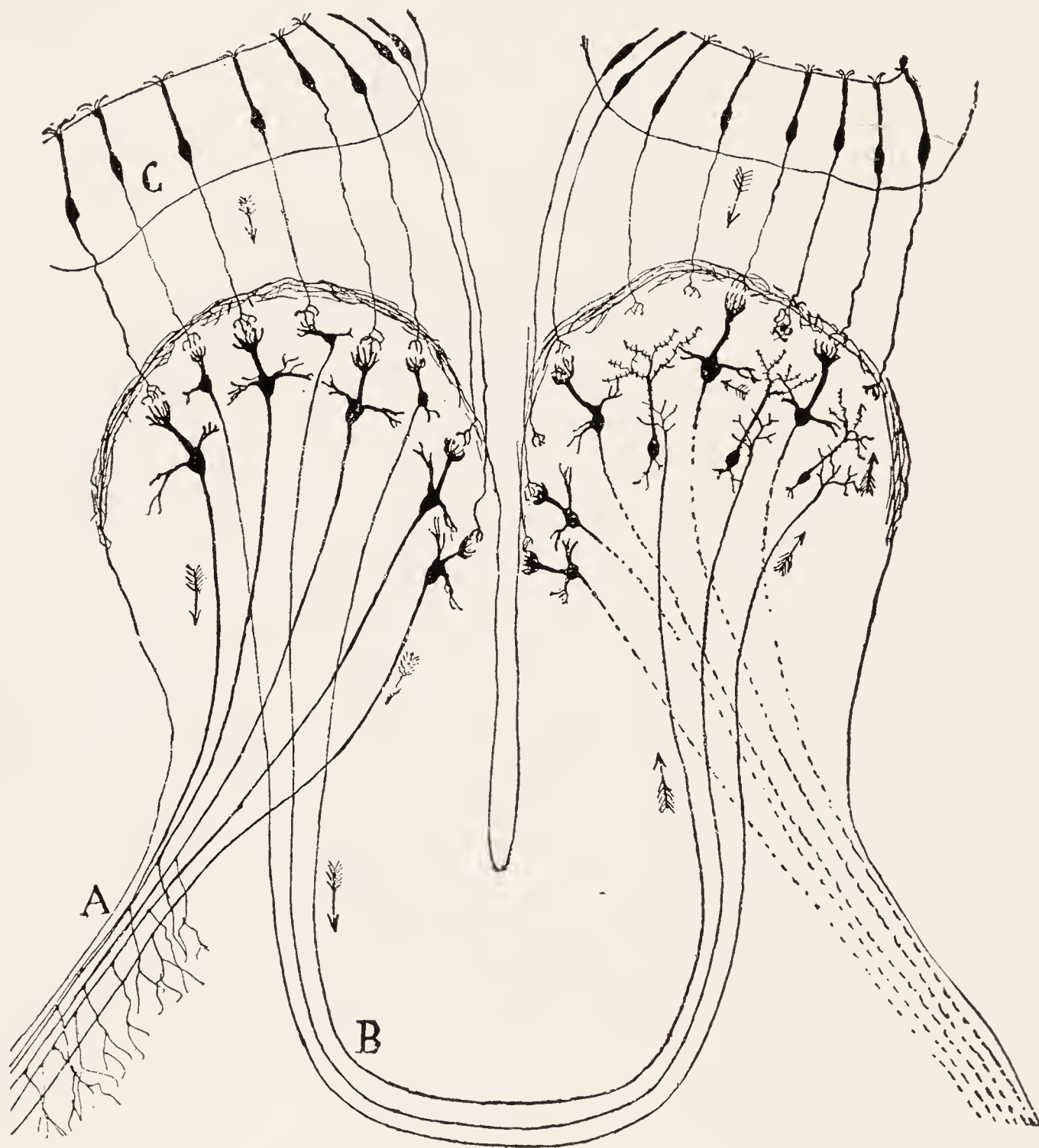

Fig. 207.—Diagram showing the direction of conduction in the olfactory nerve, bulb and tract: A, lateral olfactory stria; B, anterior portion of the anterior commissure; C, bipolar cells of the olfactory mucous membrane. (Cajal.)

the mitral, tufted, and granule cells. The large *mitral cells* are the most characteristic element; and their perikarya are closely grouped together, forming a well-defined layer (Fig. 208, C). The *tufted cells* are smaller and more superficially placed (Fig. 208, B). The larger dendrites from both these types of neurons are directed toward the superficial fiber layer. Each of these dendrites breaks up into many branches, which form a compact rounded bushy terminal. The terminal ramifications of olfactory nerve-fibers interlace with these dendritic

branches, and the two together form a circumscribed, more or less spheric *olfactory glomerulus* (Fig. 208, *A*). These relations were demonstrated by Cajal, in 1890, and possess considerable theoretic and historic interest. Since in these glomeruli the olfactory nerve-fibers come into contact with only the dendritic

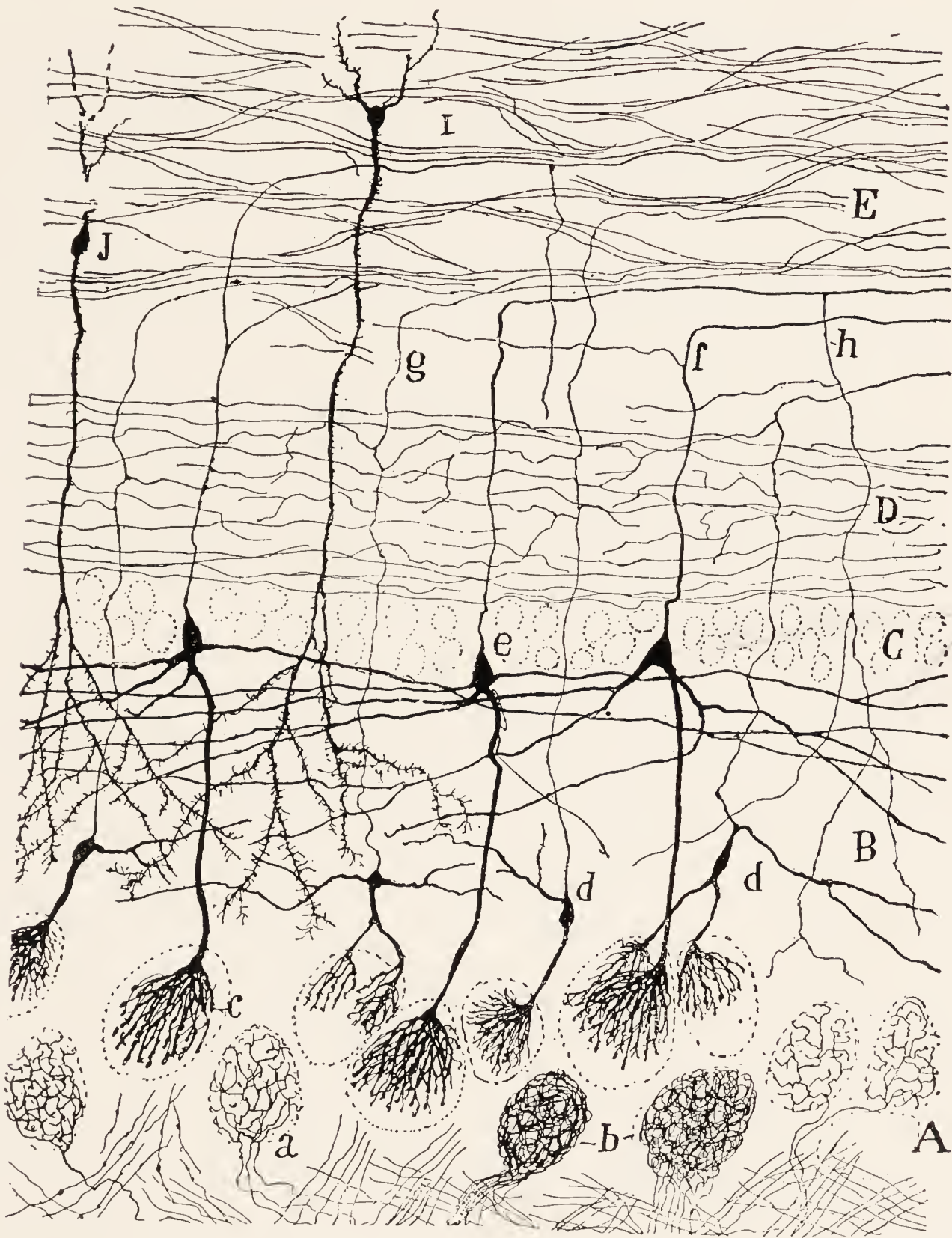

Fig. 208.—Section of the olfactory bulb of a kitten. Golgi method. *A*, Layer of glomeruli; *B*, external plexiform layer; *C*, layer of mitral cells; *D*, internal plexiform layer; *E*, layer of granules and white substance; *I*, *J*, granule cells; *a*, *b*, glomeruli, showing the terminations of the olfactory nerve-fibers; *c*, glomerulus, showing the terminal arborization of a dendrite of a mitral cell; *d*, tufted cells; *e*, mitral cell; *h*, recurrent collateral from an axon of a mitral cell. (Cajal.)

ramifications of the mitral and tufted cells, it is evident that these dendrites must take up and transmit the olfactory impulses. That is to say, these glomeruli furnished positive proof that the dendrites are not, as had been thought by many investigators, merely root-like branches which serve for the nutrition of the cell. The mitral cells are larger than the tufted cells and their axons are

thicker. These coarse *axons* are directed for the most part into the lateral olfactory stria; while the finer axons of the tufted cells pass through the anterior commissure to the opposite olfactory bulb (Fig. 207). The axons of the deeply placed granule cells are relatively short and are directed toward the surface of the bulb.

The **olfactory tract** consists of fibers passing to and from the olfactory bulb. Through it each bulb receives fibers from the other by way of the anterior commissure as well as from the hippocampal cortex. The fibers leaving the olfactory bulb are the axons of the mitral and tufted cells. By far the greater number of the axons of the mitral cells are continued into the lateral olfactory stria. A much smaller number terminates in the olfactory trigone and in the tuberculum olfactorium within the anterior perforated substance. Other fibers are said to pass by way of the medial olfactory stria to the parolfactory area of Broca, to the subcallosal gyrus, and to the septum pellucidum. The fibers of the *lateral olfactory stria* run upon the surface of the *lateral olfactory gyrus*, also known as the frontal olfactory cortex, to which they give off collaterals (Fig. 207). The terminal fibers reach the *uncus* and part of the hippocampal gyrus. The chief olfactory centers of the second order are, therefore, found in the *pyriform area*.

According to Cajal (1911), the *hippocampal gyrus* may be subdivided in man, as in the mammals, into five areas: (1) the external region near the rhinal fissure; (2) the principal olfactory region, the most salient part of the convolution; (3) the presubiculum, a transitional area between 2 and 4; (4) the subiculum, near the hippocampal fissure, and (5) the caudal olfactory region, including the caudal part of the hippocampal gyrus. Of these five regions, Cajal finds fibers from the lateral olfactory stria going to the second or principal olfactory region only. The presubiculum and subiculum and the caudal olfactory region represent olfactory association centers. The subiculum is characterized by the presence of a thick layer of myelinated fibers upon its surface.

The **hippocampus**, which constitutes an olfactory center of a still higher order, is directly continuous with the portion of the hippocampal gyrus known as the subiculum (Fig. 209), and is formed by a primitive portion of the cortex that has been rolled into the ventricle along the line of the hippocampal fissure. Upon its ventricular surface it is covered by a thin layer of white matter, known as the alveus, through which the fibers arising in the hippocampus reach the fimbria and the fornix. Beginning at the line of separation from the fascia dentata, we may enumerate the constituent layers of the hippocampus as follows: the molecular layer, the layer of pyramidal cells, and the layer of polymorphic cells (Figs. 209, 210).

The *molecular layer* contains a superficial stratum of *tangential fibers* derived from the corresponding layer of the subiculum and from bundles of fibers that perforate the cortex of the subiculum (Fig. 210). More deeply placed is another fiber layer, containing collaterals from the pyramidal cells as well as collateral and terminal fibers from the alveus, and known as the *stratum lacunosum*. The molecular stratum in the hippocampus resembles that in other parts of the cortex

in containing the terminal branches of the apical dendrites from the pyramidal cells, and a few nerve-cells which for the most part belong to Golgi's Type II.

The Layer of Pyramidal Cells.—The pyramidal cells are all of medium size and their fusiform bodies are rather closely packed together, forming a well-defined zone, the *stratum lucidum*. Their apical dendrites are directed toward the molecular layer and form the chief constituent of the *stratum radiatum*. The axons of these cells, after giving off collaterals, enter the alveus.

The *layer of polymorphic cells*, also known as the *stratum oriens*, contains cells of Martinotti, that send their axons into the molecular layer, and still other cells the axons of which enter the alveus.

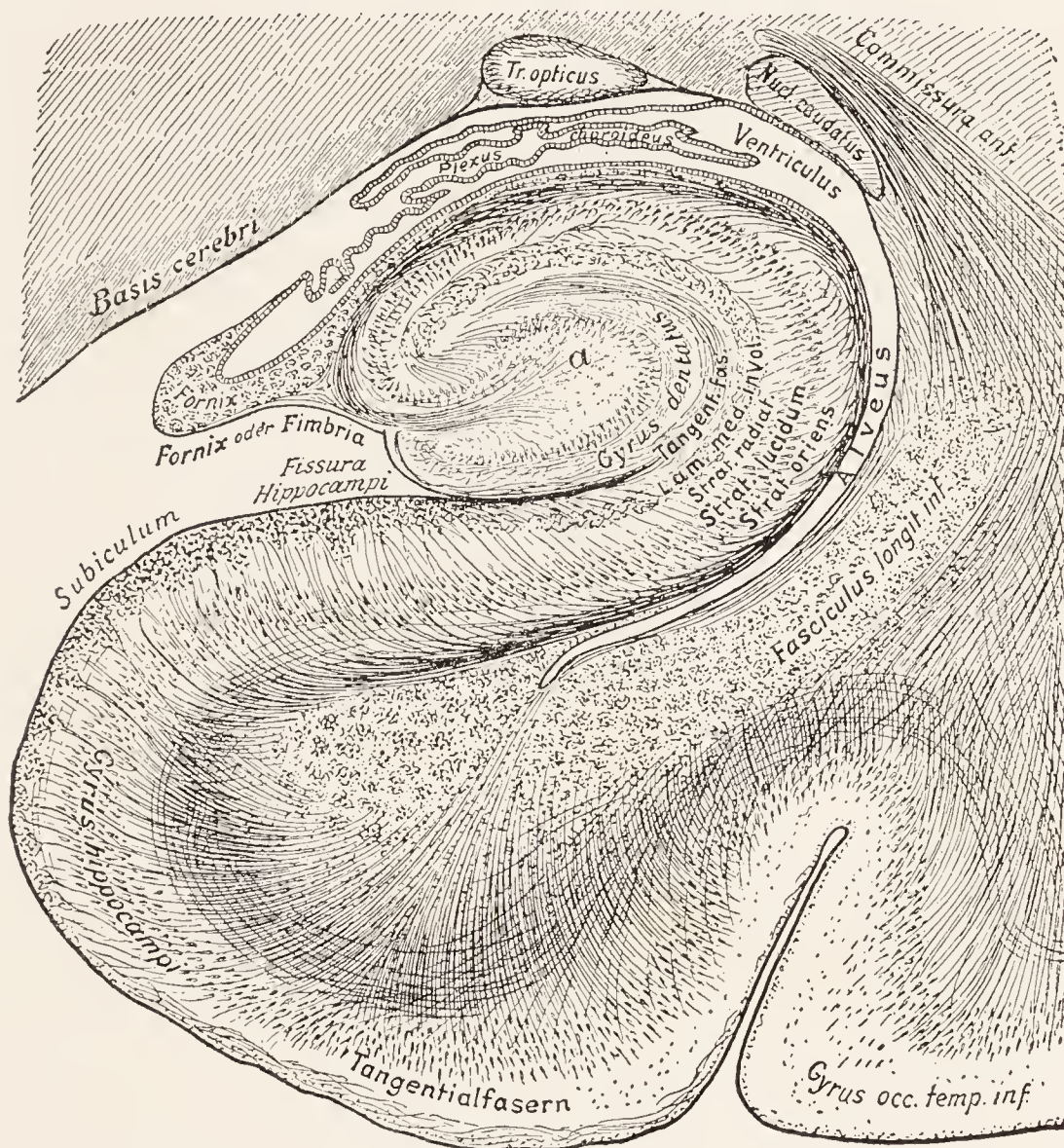

Fig. 209.—Cross-section of the hippocampus and hippocampal gyrus of man. (Edinger.)

The *alveus* is a thin white stratum which separates the preceding layer from the ventricle. It is continuous, on the one hand, with the white center of the hippocampal gyrus, and on the other with the fimbria. Through it the efferent fibers of the hippocampus enter the fimbria and fornix. The fibers of the hippocampal commissure are also carried in the fimbria and enter the hippocampus through the alveus.

The *fascia dentata* also belongs to the archipallium and is closely related to the hippocampus, which it resembles somewhat in the structure of its three strata: the *molecular layer*, *granule layer*, and *layer of polymorphic cells* (Fig. 210). The *granules* may be regarded as modified pyramidal cells of small size,

ovoid or fusiform in shape. Each possesses instead of a single apical dendrite two or three branching processes which extend into the molecular layer. The axons are directed into the layer of pyramidal cells of the hippocampus. Orig-

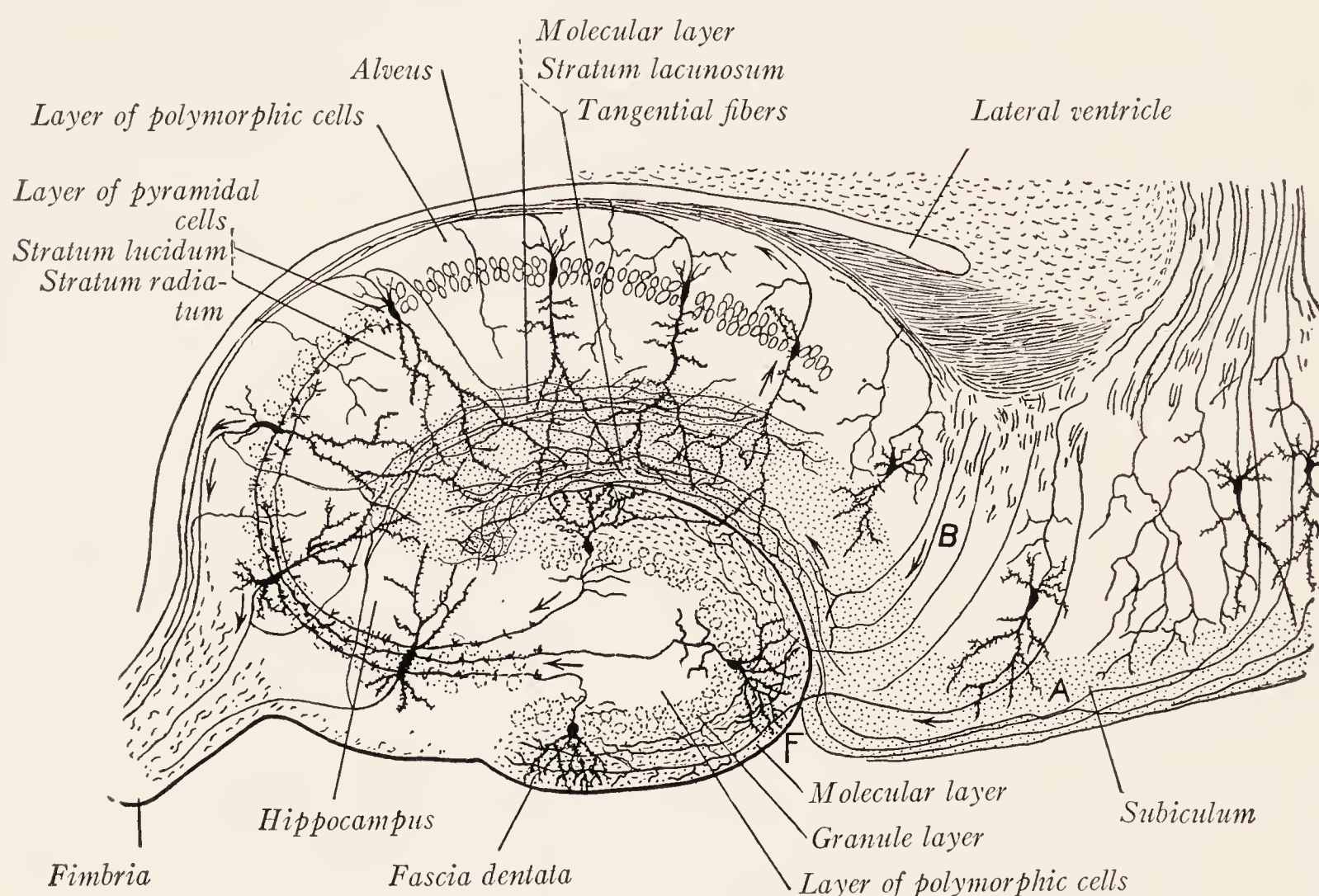

Fig. 210.—Diagram of the structure and connections of the hippocampus. The arrows show the direction of conduction: *A*, molecular layer, and *B*, pyramidal cell layer of the subiculum; *F*, hippocampal fissure. (Cajal.)

inally this layer of pyramidal cells was continuous with the granule layer of the fascia dentata, but in all the higher mammals a break in this cellular stratum has occurred at the point of transition between the two divisions of the archipallium.

THE OLFACTORY PATHWAYS

Impulses reach the glomeruli of the olfactory bulb along the fibers of the olfactory nerve and are here transferred to the dendrites of the mitral cells. Axons arising from these cells and running in the lateral olfactory stria transmit the impulses to the pyriform area (Fig. 207), whence they are conveyed to the hippocampus and fascia dentata by fibers entering the molecular layer in both of these parts of the hippocampal formation (Fig. 210).

According to Cajal, the fibers of the lateral olfactory stria terminate in the principal olfactory region of the hippocampal gyrus, and there are present within the cortex of the pyriform area sagittal association fibers which unite the principal olfactory region with the caudal olfactory region of the hippocampal gyrus. From this latter region fibers reach the hippocampus and fascia dentata. These are relatively thick fibers which are found at first in the angle of the subiculum and can be traced through all the layers of that center into

the molecular layer of the hippocampus and fascia dentata (Fig. 210, *B*). Within the molecular layer the impulses are transferred from these fibers to the dendrites of the pyramidal and granule cells. It was formerly supposed that fibers from the trigonum olfactorium, substantia perforata anterior, and septum pellucidum reached the hippocampus through the striæ longitudinales and the fornix, and served as the chief conductors of afferent impulses toward the hippocampus. But according to Cajal, "The hippocampus does not receive olfactory impulses from the frontal region of the brain, nor through the intermediation of the septum pellucidum."

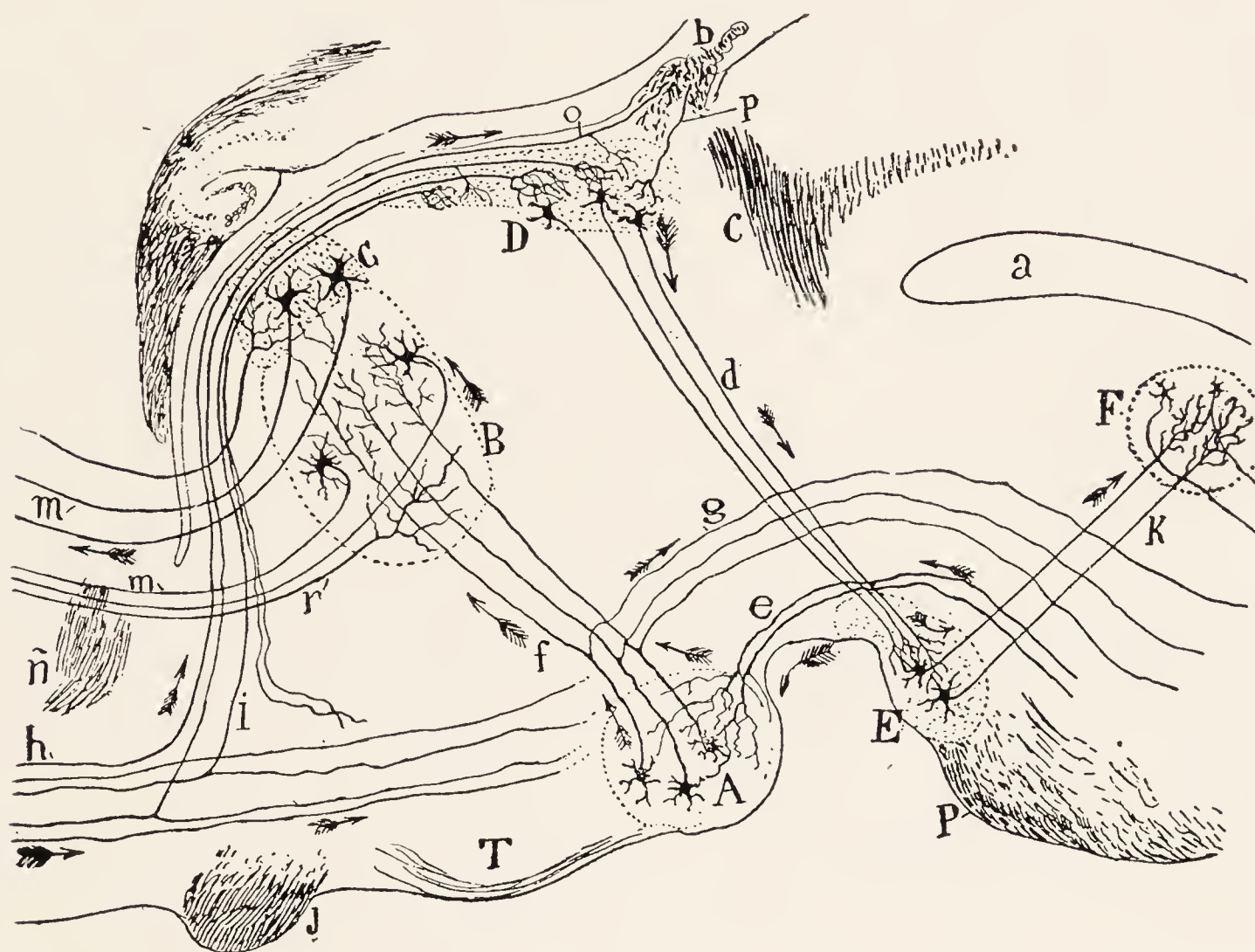

Fig. 211.—Diagram of the afferent and efferent paths of the mammillary body, habenular ganglion, and interpeduncular ganglion: *A*, Medial nucleus of the mammillary body; *B*, *C*, anterior nucleus of the thalamus; *D*, habenular ganglion; *E*, interpeduncular ganglion; *F*, dorsal tegmental nucleus; *J*, optic chiasma; *T*, tuber cinereum; *P*, pons; *a*, cerebral aqueduct; *b*, habenular commissure; *c*, posterior commissure; *d*, fasciculus retroflexus of Meynert; *e*, peduncle of the mammillary body; *f*, fasciculus mamillothalamicus; *g*, tegmental tract of Gudden; *h*, medial fore-brain bundle; *i*, stria medullaris thalami. The arrows indicate the direction of conduction. (Cajal.)

The efferent fibers from the hippocampus represent the axons of the pyramidal cells. These penetrate the stratum oriens and enter the alveus (Fig. 210). Thence they are continued into the fimbria and fornix. They include both commissural and projection fibers. The *commissural fibers* serve to unite the two hippocampi and run through the hippocampal commissure as the transverse fibers of the psalterium. The *projection fibers* are continued rostrally; and in their course through the body of the fornix they form on either side of the median plane a longitudinal bundle, which is continued into the columna fornicis (Fig. 203). The latter bends caudally into the hypothalamic region,

giving off fibers to the *mammillary body* where most of them end. The remaining fibers undergo a decussation just behind the mammillary body and are continued in the reticular formation of the brain stem. It will be obvious that the fornix is the efferent projection tract of the archipallium and serves to convey impulses from the hippocampus to the hypothalamus and reticular formation of the brain stem. Through the mammillary bodies olfactory impulses are relayed along the mammillothalamic tract to the anterior nucleus of the thalamus, and along the mammillotegmental bundle to the tegmentum of the pons and medulla oblongata (Fig. 211, *f, g*).

The *medial forebrain bundle* (Fig. 211, *h*) connects the ventromedial olfactory centers with the hypothalamus and with the preoptic area rostral and dorsal to the optic chiasma. It runs caudalward through the lateral part of the hypothalamus into the mesencephalic tegmentum. Physiological evidence indicates that the medial forebrain bundle is joined by descending fibers arising in the hypothalamus.

The *stria terminalis* is a delicate fascicle of nerve-fibers which lies in the sulcus between the thalamus and caudate nucleus (Figs. 156, 178), and accompanies the tail of the latter in the roof of the inferior horn of the lateral ventricle. It contains commissural fibers joining the amygdaloid nuclei of the two sides and projection fibers, the majority of which take origin from the amygdaloid nucleus. After following the curved course of the caudate nucleus, it bends ventrad toward the anterior commissure to which it contributes fibers. The majority of the fibers, however, enter the preoptic region and hypothalamus.

The **anterior perforated substance**, or at least its more rostral part, which corresponds to the tuberculum olfactorium of macrosmatic mammals, receives besides fibers from the olfactory tract other afferent fibers which, according to Edinger (1911), come from the pons, perhaps from the sensory nucleus of the trigeminal nerve. It is probably "especially concerned with the feeding reflexes of the snout or muzzle, including smell, touch, taste, and muscular sensibility, a physiologic complex which Edinger has called collectively the 'oral sense'" (Herrick, 1918).

CHAPTER XVIII

THE CORTEX AND MEDULLARY CENTER OF THE CEREBRAL HEMISPHERE

THE cerebral cortex forms a convoluted gray lamina, covering the cerebral hemisphere, and varies in thickness from 4 mm. in the anterior central gyrus to 1.25 mm. near the occipital pole. When sections through a fresh brain are examined macroscopically, the cortex is seen to be composed of alternating lighter and darker bands, the light stripes being produced by aggregations of myelinated nerve-fibers (Fig. 212).

Nerve-fibers.—In addition to a very thin superficial white layer of *tangential fibers* there are in most parts of the cerebral cortex two well-defined white bands, the *inner and outer lines of Baillarger* (Figs. 212, 215). These two bands contain large numbers of myelinated nerve-fibers running in planes parallel to the surface of the cortex. In the region of the calcarine fissure only the outer line is visible; but this is very conspicuous and is here known as the *line of Gennari*. Myelinated fibers enter the cortex from the white center in bundles that in general have a direction perpendicular to the surface of the cortex. These bundles radiate into each convolution from its central white core and separate the nerve-cells into columnar groups, thus giving the cortex a radial striation (Fig. 215).

Many of the fibers in these radial bundles are *corticifugal*, representing the axons of the pyramidal and fusiform cells of the cortex. Within the medullary center they run (1) as association fibers to other parts of the cortex of the same hemisphere, (2) as commissural fibers through the corpus callosum to the opposite hemisphere, or (3) as projection fibers to the thalamus and lower lying centers. The others are *corticipetal* and are derived in part from the thalamic radiation; but an even greater number of them are the terminal portions of association and commissural fibers from other parts of the cortex. Many of these fibers end in the most superficial stratum of the cortex, the molecular layer, where the terminal branches of the apical dendrites of the pyramidal cells are widely

Fig. 212.—Schematic sections of cerebral gyri showing the alternate lighter and darker bands which compose the cerebral cortex: 1 shows the layers as seen in most parts of the cerebral cortex; 2, the layers as seen in the region of the calcarine fissure. (Baillarger, Quain's Anatomy.)

expanded (Fig. 214). Others terminate as indicated in Fig. 213, where they are seen forming a close network of unmyelinated fibers. Enmeshed in the dense fiber plexus indicated at *B*, Fig. 213, are the pyramidal cells illustrated in Layer III of Fig. 215.

The **nerve-cells** of the cortex are disposed in fairly definite layers as indicated in Fig. 215. We may enumerate five well-recognized varieties: (1) pyramidal,

Fig. 213.—From the anterior central gyrus of the human cerebral cortex, showing the terminations of corticopetal fibers: *a*, *b*, Afferent fibers; *B*, dense network produced by the terminal branches of such fibers. Golgi method. (Cajal.)



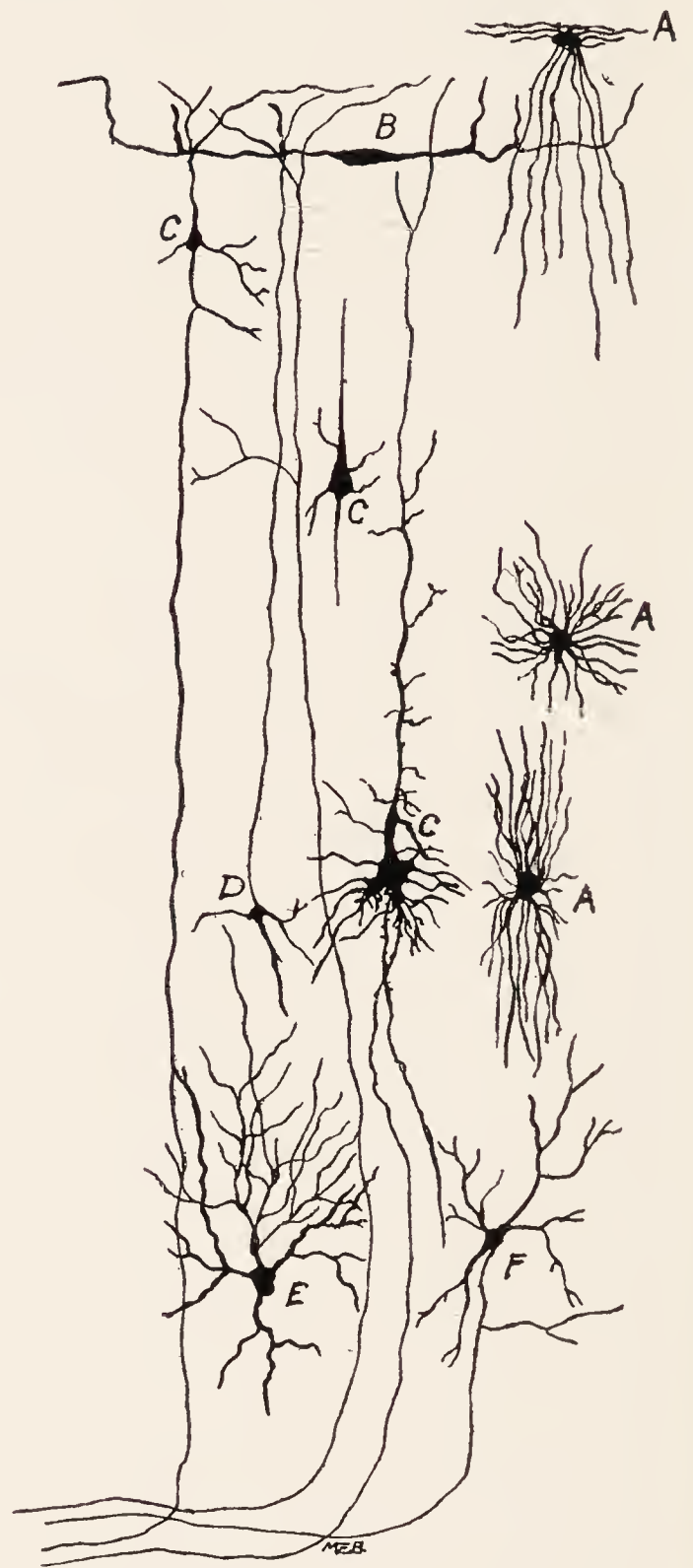

Fig. 214.—Nerve-cells and neuroglia from the cerebral cortex: *A*, Neuroglia; *B*, horizontal cells of Cajal; *C*, pyramidal cells; *D*, cell of Martinotti; *E*, stellate cell.

(2) granule, (3) fusiform cells, (4) the horizontal cells of Cajal, and (5) the cells of Martinotti.

The **pyramidal cells** are the most numerous and are classified as small, medium, large, and giant pyramidal cells (Fig. 215). From the base of a pyramidal cell body an axon extends toward the subjacent white matter, giving

off collaterals which ramify in the adjacent cortex (Fig. 24). The dendrites are of two kinds: a large apical dendrite and numerous smaller ones attached to the base and sides of the pyramid. The apical dendrite appears as an extension of the cell body and is directed toward the surface of the cortex, near which it ends in spreading branches. Its length varies with the depth of the cell body from the surface. To an even greater extent than other dendrites it is provided with short thorny processes called "spines" or "gemmules."

The **granule cells**, also known as stellate cells, are for the most part, of small size, and their short axons branch repeatedly and terminate in the neighborhood of the cell of origin. That is to say, they are cells of Golgi's Type II. Although they occur in most layers of the cortex, they are especially numerous in the second and fourth strata which are accordingly designated as external and internal granular layers (Figs. 214, *E*; 215).

The **cells of Martinotti**, which are also found in most of the cortical strata, have this as their distinguishing characteristic, that their axons are directed toward the surface of the cortex and ramify in the superficial layer (Fig. 214, *D*).

The **horizontal cells of Cajal**, which are present only in the superficial layer, are fusiform, with long branching dendrites directed horizontally. Their axons form tangential fibers in the superficial layer (Fig. 214, *B*).

Fusiform or polymorphous cells are found in the deepest stratum of the cortex (Figs. 214, 215). Their axons enter the subjacent white matter.

CELL AND FIBER LAMINATION

The size and type of cells found in the cortex vary at different depths from the surface, that is to say, the cells are disposed in fairly definite layers. As already indicated, many of the myelinated fibers are arranged in bands parallel to the surface. By means of this cell and fiber lamination Brodmann (1909) recognizes six layers in the cerebral cortex (Fig. 215). Other authors, notably Campbell (1905) and Cajal (1906), number these layers somewhat differently. Moreover, the arrangement varies in different parts of the cortex. In certain regions one or more of the strata may be reduced, enlarged or subdivided. The six layers are as follows:

1. The **molecular layer** (plexiform layer) is the most superficial. It contains the superficial band of tangential myelinated fibers and many neuroglia cells. The nerve-cells, which are not numerous, are of two kinds: horizontal cells of Cajal, and granule cells. Within this layer ramify the terminal branches of the apical dendrites from the pyramidal cells of the deeper layers.

2. The **external granular layer**, also known as the layer of small pyramidal cells, contains a large number of small nerve-cells. Some of these are small pyramids with axons running to the white center of the hemisphere. Others belong to the short-axoned group (Golgi's Type II or granule cells).

3. The **layer of pyramidal cells** may be subdivided into two substrata, the more superficial stratum containing chiefly medium-sized pyramids and the deeper one chiefly large pyramids. There are also present granule cells and cells of Martinotti. According to Cajal (1900–1906) and Campbell (1905), it is within this layer that the outer stripe of Baillarger is located, but Brodmann places this line in the next layer.

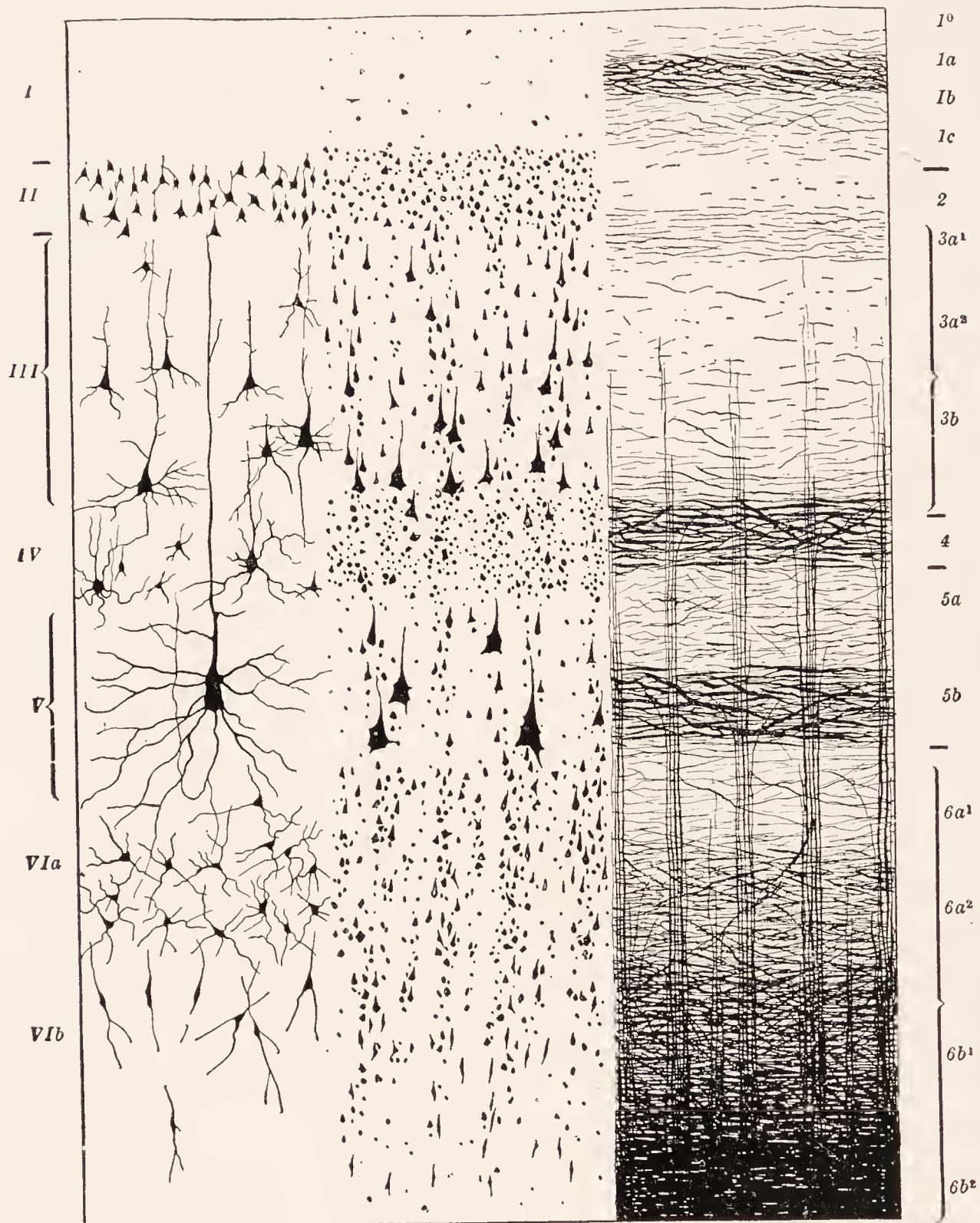

Fig. 215.—Diagram of the structure of the cerebral cortex: *I*, Molecular layer; *II*, external granular layer; *III*, layer of pyramidal cells; *IV*, internal granular layer; *V*, ganglionic layer; *VI*, layer of fusiform or polymorphic cells; $3a^1$, band of Bechterew; *4*, outer band of Baillarger; *5b*, inner band of Baillarger. (Brodmann.)

4. The **internal granular layer** or layer of small stellate cells is characterized by the presence of a large number of small multipolar cells with short axons (granule cells of Golgi's Type II). Scattered among these are small pyramids. Brodmann places the outer line of Baillarger in this stratum.

5. The **ganglionic layer** or deep layer of large pyramidal cells contains pyram-

idal cells, which in most parts of the hemisphere are smaller than those in the deeper strata of the third layer. In the motor region it contains the giant pyramidal cells of Betz, which give origin to the fibers of the corticospinal tract. The apical dendrites of these cells are very long and, like those of the more superficial pyramidal cells, reach and ramify within the molecular layer. The horizontal fibers of Baillarger's internal line are found in this layer in most of the cortical areas.

6. The layer of fusiform or polymorphic cells contains irregular fusiform and angular cells, the axons of which enter the subjacent white matter.

The internal granular layer (4) and the two supragranular layers (2 and 3) are probably receptive and associative in function and most of the afferent fibers of the cortex terminate in them (Fig. 213). The infragranular layers (5 and 6) are mainly corticifugal and commissural (Kappers, 1909).

Cortical Areas.—The cerebral cortex does not have a uniform structure throughout all parts of the hemisphere. Due to the work of Campbell (1905), Brodmann (1909) and von Economo (1929), we have learned to recognize many different cortical areas each of which has its individual characteristics. These areas differ from one another in the thickness and composition of the cellular layers, in the thickness of the cortex as a whole, in the number of afferent and efferent fibers and in the number, distinctness and position of the white striæ. The existence and general boundaries of these regions are now well established; and as a result of experimental and pathological research it is known that specific differences in function are correlated with these differences in structure. The differences in thickness of the cortex and in the arrangement of the white striæ can in some instances be detected with the unaided eye. The maps of the cortical areas furnished by Brodmann are reproduced in Fig. 218.

While about one hundred structurally different areas have been distinguished some of these resemble others very closely and all can be classified in one or the other of five fundamental types (Fig. 216, 1 to 5). Cortex of Type 1 lacks, more or less completely, the two layers of small granule cells and for this reason may be designated as agranular. It is also characterized by its great thickness and the large number of typical pyramidal cells. The regions in which it is found are shown in maps made by von Economo (Fig. 217). Types 2 and 3 occupy extensive areas in the frontal, parietal and temporal lobes and they both have well developed granular layers but the pyramidal cells are somewhat larger in Type 2. Cortex of Type 4 is relatively thin, and has well developed granular layers and large numbers of medium sized pyramidal cells. Since it is found near the frontal and occipital poles it has been designated as polar cortex. Type 5 consists chiefly of closely packed small granule cells. Even the pyramidal cells and fusiform cells are small and do not form well defined layers. Cortex of this type is found in the areas which receive the sensory projection fibers. While the structural plans illustrated in Fig. 216, 1, 2, 3, 4 and 5, are in a general way characteristic of the corresponding areas shown in Fig. 217, each of these areas is composed of subdivisions with their own peculiarities. But all the subdivisions belonging to a given type show a family resemblance. As illustrations of such variations within types, the auditory cortex of the transverse temporal gyrus (Fig. 216, 5) may be compared with the visual cortex of the area striata (Fig. 216, 5*a*, right half). It will be seen that the family

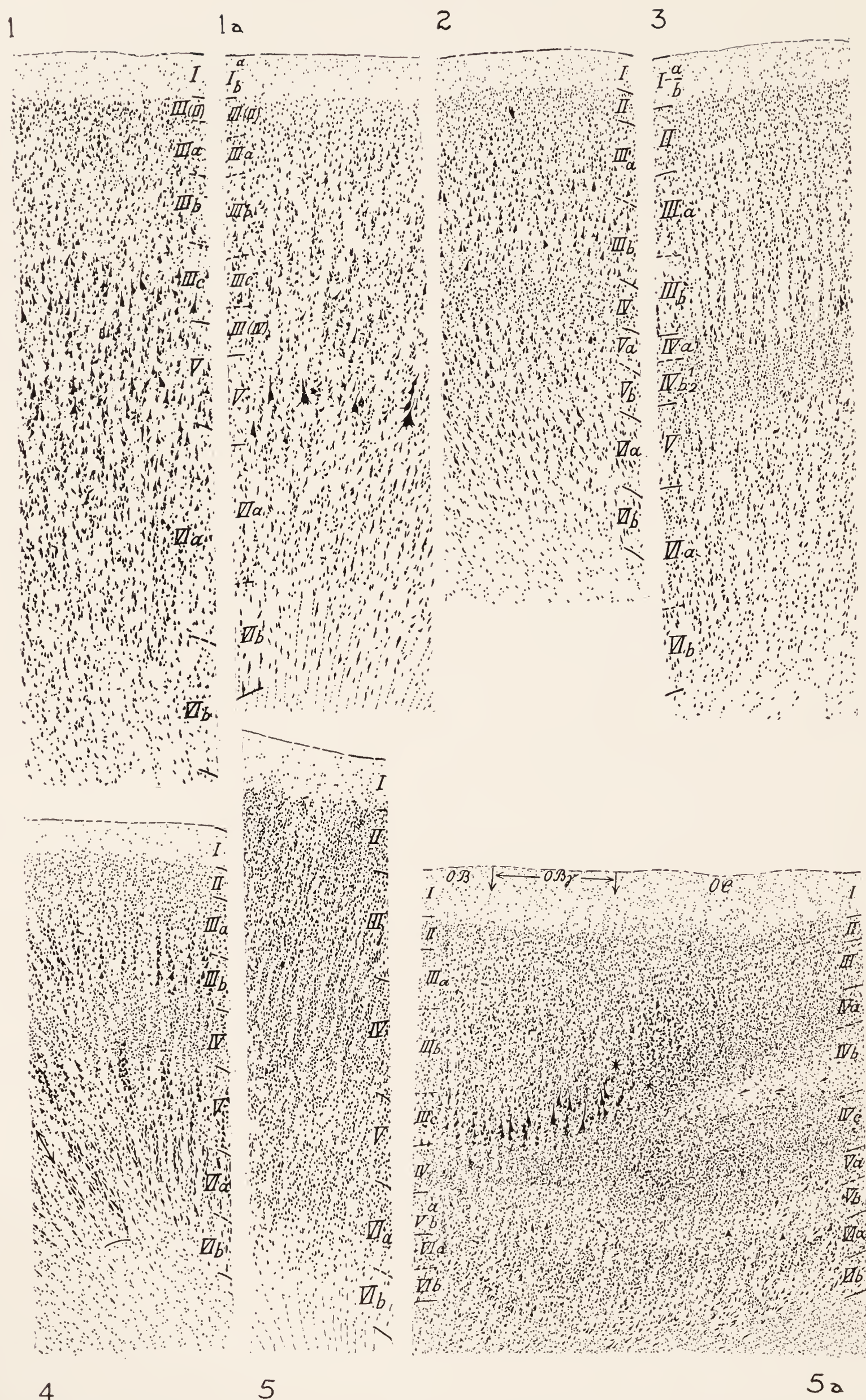

Fig. 216.—Sections of the cerebral cortex of man showing the arrangement of nerve cells in each of five cortical types the distribution of which on the surface of the hemisphere is shown

resemblance consists in the absence of large neurons and the great number of closely packed granule cells. The visual cortex is the thinner of the two and has a zone relatively free from cells (IVb) corresponding to the position of the line of Gennari. Another illustration of the individual differences within a given type is furnished by a comparison of the two

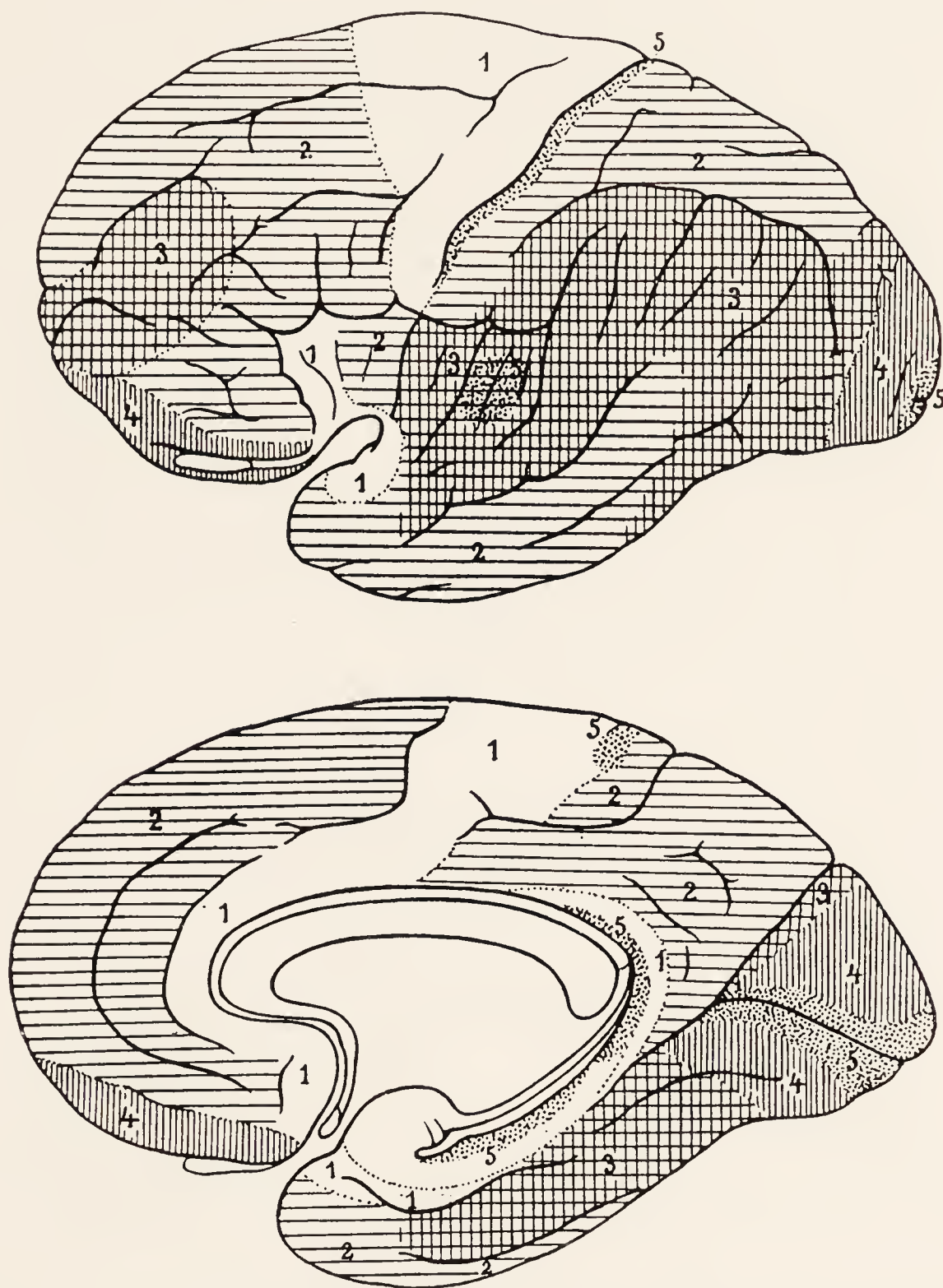

Fig. 217.—Maps showing the distribution of the five types of cortex illustrated in Fig. 216. (von Economo.)

sections represented by 1 and 1a. The former was taken from the posterior part of the superior frontal gyrus, the latter from the motor cortex of the anterior central gyrus. In both the cortex is thick and lacks the two granular layers, but the motor cortex is distinguished by the presence within the fifth layer of the giant pyramidal cells of Betz.

in Fig. 217. Each section is enlarged to the same extent so that the thickness of the different types of cortex can be directly compared. 1, From the posterior part of the superior frontal gyrus (Type 1); 1a, from the anterior central gyrus, motor cortex (a variety of Type 1); 2, from the middle part of the middle frontal gyrus (Type 2); 3, from the supramarginal gyrus (Type 3); 4, from the lateral surface of the occipital lobe (Type 4); 5, from the anterior temporal gyrus, auditory cortex (Type 5); 5a, *oc*, the striate area, visual cortex (a variety of Type 5). Note the sharp transition from striate to peristriate cortex. (von Economo.)

At the borders separating certain of the cortical areas there occurs a very abrupt change in structure. This is well illustrated in Fig. 216, 5*a*, where there is seen a remarkable alteration in cellular layers at the border of the striate cortex.

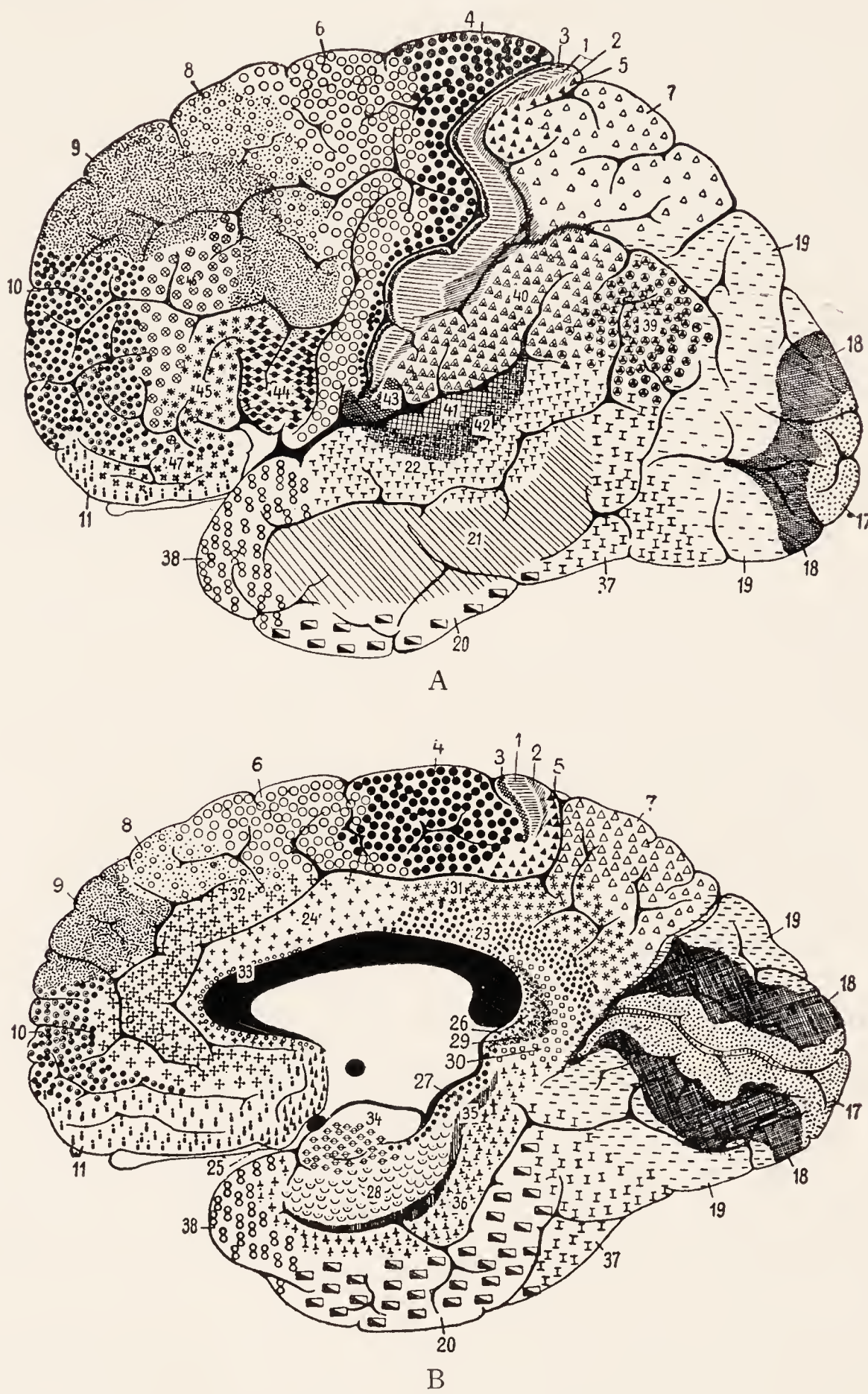

Fig. 218.—Areas of the human cerebral cortex each of which possesses a distinctive structure: A, lateral view; B, medial view. (Brodmann.)

CORTICAL OR CEREBRAL LOCALIZATION

In 1870 Fritsch and Hitzig discovered that electric excitation of the cortex in the region of the central sulcus elicits movements from muscles of the opposite side of the body. This observation initiated a long series of investigations, extending to the present day, which has shown that certain cortical areas possess specialized functions. Physiologic and pathologic researches have made it possible to outline a number of these areas with considerable pre-

cision and to identify them with regions of characteristic cell and fiber lamination. In this way evidence derived from histologic studies reinforces that drawn from physiology and pathology.

The motor functions of certain cortical areas are evidenced by movement in response to stimulation and by impairment of movement as a result of damage to these areas. Both Area 4 and Area 6 $\alpha\alpha$ (Fig. 219) respond to electrical stimulation by isolated movements of individual parts of the opposite side of the body, but to obtain these effects from Area 6 $\alpha\alpha$ considerably stronger stimulation is needed. Area 4 contains the giant pyramidal cells of Betz and gives rise to the pyramidal tracts. The isolated movements obtained from 6 $\alpha\alpha$ are called forth by impulses transmitted to Area 4 and thence conveyed downward in the pyramidal tract. Stimulation of Area 6 b produces coordinated rhythmic movements of the lips, tongue, jaw and larynx as in mastication and swallowing. When Area 4 is excised or the pyramidal tract interrupted Area 6 $\alpha\alpha$ no longer gives rise to isolated move-

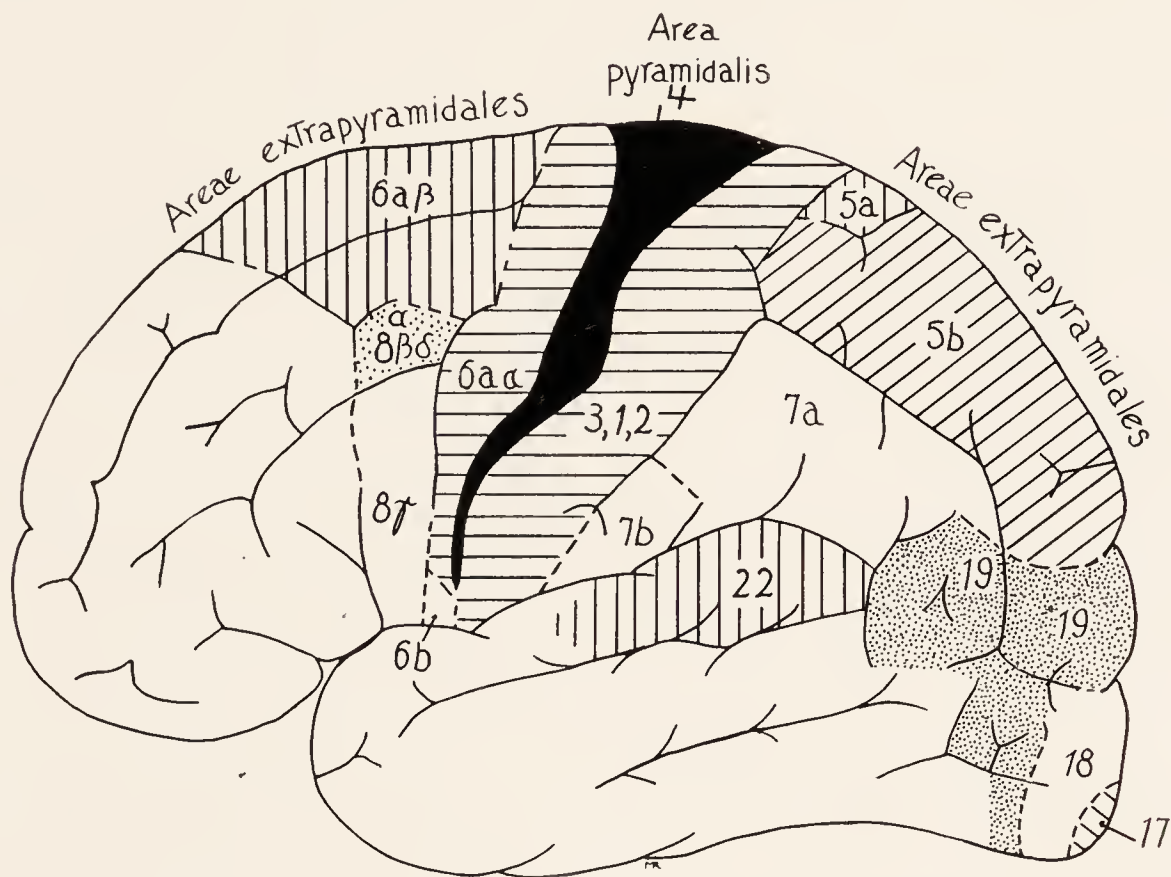

Fig. 219.—Lateral view of the human cerebral hemisphere showing the areas of electrically excitable cortex. (Redrawn after Foerster.) The motor cortex proper (Area 4) is represented in black; the other regions from which movements of the limbs and trunk can be elicited are lined; and the eye fields (8 $\alpha\beta\delta$ and 19) are stippled.

ments but responds to strong faradic stimuli by mass movements of the whole contralateral half of the body similar to those described in the next paragraph.

Area 6 $\alpha\beta$, when stimulated by strong faradic currents, gives rise to a complex movement of all parts of the contralateral half of the body. Head, eyes and trunk turn to the contralateral side and the contralateral arm and leg are usually flexed. This response persists after removal of Area 4 and after interrupting the pyramidal tract. Areas 5 and 22 respond to strong faradic stimulation in much the same manner as Area 6 $\alpha\beta$. The mass movements, elicited by stimulation of these three areas and by stimulation of Area 6 $\alpha\alpha$, after Area 4 has been excised or the pyramidal tract destroyed, are mediated by extrapyramidal paths. Centers for conjugate deviation of the eyes to the opposite side are located in Area 8 $\alpha\beta\delta$ and in Area 19.

The account of motor functions contained in the preceding paragraphs is based on Foerster's (1936) extensive experience with stimulation and excision of cortical areas in the human brain.

Considerable confusion exists as to the use of the term "motor cortex." It is used by some (Fulton, 1935) to designate the region of lowest threshold, that is, the area from which the pyramidal tract arises (Area 4) and by others (Walshe, 1935) to designate all that part of the precentral convolution from which movements of isolated parts of the body can be elicited. Since the latter more comprehensive definition fails to include such motor fields as 6a β , 5 and 22, since isolated movements of individual parts of the body can be obtained from the postcentral convolution as well as from Area 4 and 6a and since these isolated movements from the postcentral convolution and from 6a are mediated through and dependent on the integrity of Area 4 Walshe's definition is a less useful one than Fulton's. This definition of the motor cortex which makes it equivalent to Area 4 has been in common use since the time of Campbell (1905) and will be adopted here.

The **motor cortex** is located in *the anterior wall of the central sulcus*, in the adjacent part of the *anterior central gyrus*, and in that part of the *paracentral lobule* which lies rostral to the continuation of the central sulcus on the medial

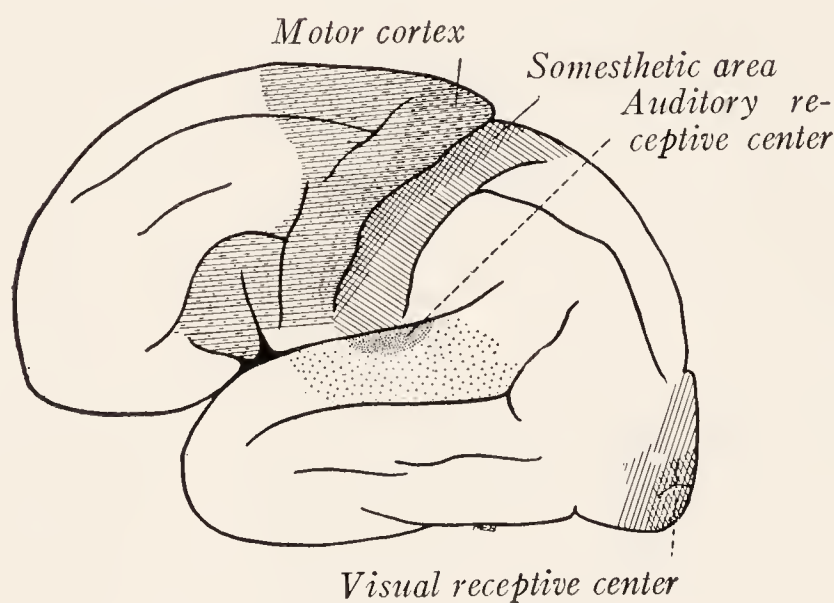

Fig. 220.—Diagram of the cortical projection centers on the lateral aspect of the cerebral hemisphere.

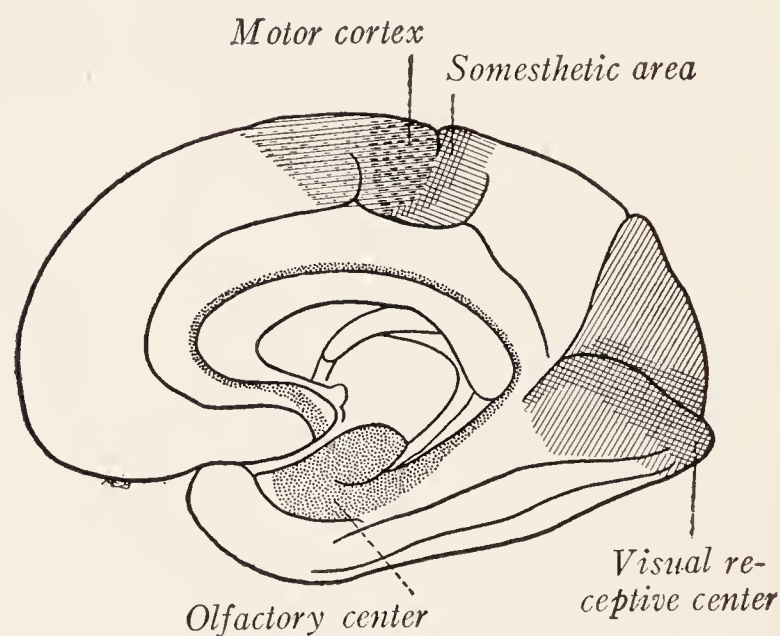

Fig. 221.—Diagram of the cortical projection centers on the medial aspect of the cerebral hemisphere.

surface of the hemisphere (Figs. 220, 221). It coincides with Area 4 of Brodmann's charts (Fig. 218). This is the center from which the impulses initiating voluntary movements on the opposite side of the body descend to the motor nuclei of the cerebrospinal nerves. It is subdivided into areas, each of which controls the muscles moving a given part of the opposite half of the body; and these are arranged in inverted order, beginning with the center for movement of the toes near the dorsal border of the hemisphere, and ending with that for the face at the lower end of the anterior central gyrus (Fig. 236).

The structure of the motor cortex is characteristic. Here the gray matter is very thick, the lines of Baillarger are broad and diffused. The granular layers are lacking and the fifth layer contains the giant pyramidal cells of Betz, from which arise the fibers of the corticospinal and corticobulbar tracts (Fig. 116). These cells undergo chromatolysis when these motor tracts are cut; and when the motor cortex is destroyed the tracts degenerate (Holmes and May, 1909).

Paralysis follows destruction of the motor cortex. For example, removal of the leg area in the precentral convolution causes at first a total loss of voluntary motility in the contralateral leg. At first the paralysis is flaccid, later it becomes spastic. How far this spasticity results from damage to Area 4 alone and how far it depends on associated damage to Area 6a α is at present a matter of dispute (Fig. 219). After the lapse of considerable time there is some return of voluntary control. This is due to the compensatory activity of the extrapyramidal motor areas such as 6a β , 5 and 22 and of the ipsilateral Area 4. All muscles are represented to some extent in the ipsilateral motor area. Those which act bilaterally, *i. e.*, those of the trunk, eyelids and jaw, have the most pronounced bilateral representation. The muscles of the limbs have less ipsilateral representation and those moving the fingers and toes least of all.

Area 6a has been called by Fulton (1935) the premotor area. Lesions restricted to this territory cause a loss of acquired skills but these complex sequences of movements can be relearned. Forced grasping is frequently seen after such lesions (Hines, 1937). It is said that removal of the premotor and motor cortex together causes greater spasticity than removal of the motor cortex alone.

The **sensory projection centers** are the areas within which terminate the sensory projection fibers. In each of these centers the cortex consists chiefly of closely packed small granule cells and belongs to v. Economo's Type 5. We have learned to locate such centers for vision, hearing, smell, and the general sensations from the surface of the body and the deeper tissues. The latter region, known as the common sensory or *somesthetic area*, is located in the *posterior central gyrus* (Areas 1, 2, and 3 of Brodmann). It receives fibers belonging to the thalamic radiation from the posterior part of the ventral portion of the lateral nucleus of the thalamus, *i. e.*, from the posteromedial and posterolateral ventral nuclei. Fibers from the latter nucleus relay impulses from the medial lemniscus and spinothalamic tracts; fibers from the former constitute part of the ascending path from the trigeminal nerve (Fig. 224). The parts of the body are represented in the same order in the posterior as in the anterior central gyrus; the area for the leg is above, the face below and the arm between. Each of these cortical areas is connected with its own part of the thalamus by specific portions of the thalamic radiation (Fig. 158).

Stimulation of the posterior central gyrus produces paresthesias such as tingling and itching, rarely pain. Ablations of parts of this gyrus produce severe impairment of sensation affecting areas of skin arranged like a glove or stocking or in a band-like manner. All modalities of sensation may be lost at first in the affected areas. But there is considerable recovery, pain being the first to return. Recovery is least in the case of light touch.

Although the posterior central gyrus contains the chief somatic sensory area it seems probable that some other parts of the cortex may participate in this function. Foerster

(1936) believes that the superior parietal lobule is concerned with general bodily sensibility without localization. It is probable that the complex sensory functions involved in stereognosis are located in the supramarginal and angular gyri. Some authors attribute indefinite sensory functions also to the anterior central gyrus. Dusser de Barenne (1924) has presented evidence to show that the somesthetic zone overlaps the motor area, lies on both sides of the central sulcus, and includes the posterior central and precentral gyri and the inferior parietal lobule. This zone is divided into leg, arm, and face areas. Between the leg and arm centers there may be located a small area for the trunk.

The **visual receptive center** is located in the cortex forming the walls of the *calcarine fissure* and in the adjacent portions of the *cuneus* and the *lingual gyrus* (Figs. 218, 221). Rostral to the point where the calcarine is joined by the parieto-occipital fissure the visual cortex is located only along the ventral side of the former. Sometimes the center may extend around the occipital pole on to the lateral surface of the brain. The structural peculiarities of the visual cortex are very evident (Figs. 216, 222). It is much thinner than the motor cortex, and the outer line of Baillarger is greatly increased in thickness and known as

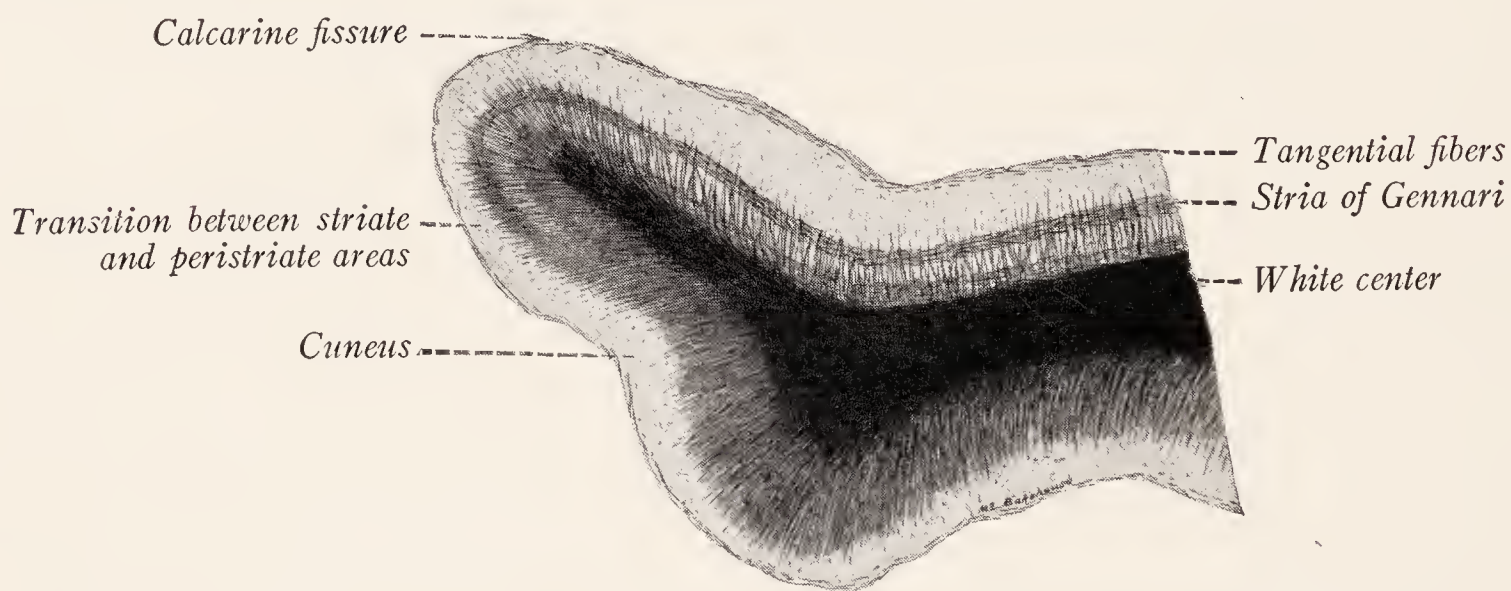

Fig. 222.—Section through the most rostral part of the cuneus. Pal-Weigert method.

the line of Gennari. Because of the prominence of this line the region is known as the area striata. It is surrounded by cortex of quite different structure; and nowhere can the differences in adjacent cortical areas be better illustrated than at its border, where the prominent line of Gennari is seen to terminate abruptly. The fibers of the geniculocalcarine tract from the lateral geniculate body terminate in the visual projection center. These fibers carry impulses from the temporal side of the corresponding retina and the nasal side of the opposite one. The visual cortex of one hemisphere, therefore, receives impressions from the objects on the opposite side of the line of vision (Figs. 161, 163).

Evidence, collected during the World War from the study of the visual fields of soldiers suffering from lesions of the occipital lobes, indicates that:

1. The center for macular or central vision lies in the posterior extremities of the visual areas, probably on the margins and the lateral surfaces of the occipital poles.
2. The center for vision subserved by the periphery of the retina is probably situated in the anterior end of the visual area, and the serial concentric zones of the retina from the macula to the periphery are probably represented in this order from behind forward in the visual area.

3. The upper half of the retina is represented in the upper part of the visual areas, and the lower half of the retina in the lower part of the visual areas. For example, the right upper quadrant of each retina is represented in the upper part of the visual area of the right hemisphere and the left lower quadrant of each retina is represented in the lower part of the visual area of the left hemisphere (Holmes and Lister, 1916).

The **auditory receptive center** is located in the *anterior transverse temporal gyrus*, which lies buried in the floor of the lateral fissure. The area comes to the surface near the middle of the dorsal border of the superior temporal gyrus (Fig. 220). It receives the auditory radiation from the medial geniculate body.

The **olfactory receptive center** is located in the uncus and adjacent portions of the hippocampal gyrus (principal olfactory area of Cajal). Within it terminate the fibers of the lateral olfactory stria. They form a rather thick layer of tangential fibers on its surface, which increases the thickness of the plexiform layer.

Association Centers.—It will be seen that the sensory and motor projection centers occupy only a small part of the entire area of the cortex. The remaining parts are connected with these centers by association fibers and are known as association centers. Each area of sensory projection is surrounded by a zone closely linked up with it by such fibers and, therefore, probably under the dominating influence of the particular sensory impulses reaching that projection center. Their positions are indicated by lighter shading in Figs. 220 and 221. Campbell (1905) has applied to them the designations “audito-psychic” and “visuo-psychic fields” (Fig. 223).

The granular cortex in the anterior part of the frontal lobe receives fibers from the dorsomedial nucleus of the thalamus; and the parts of the parietal lobe behind the posterior central gyrus receive fibers from the dorsal lateral and posterior lateral nuclei and the pulvinar. Since these thalamic nuclei receive no impulses from incoming sensory paths but serve as correlation centers for impulses coming from other thalamic nuclei, it will be obvious that these frontal and parietal association areas receive from the thalamus highly integrated impressions representing total situations rather than isolated sensations. It is generally believed, for instance, that stereognosis is a function of the supra-marginal and angular gyri. The fact, that the increased size of the human cerebral hemisphere over that of the higher apes is due in large part to the greater development of the association centers in man, suggests that these are of special importance for the higher intellectual functions.

In the present state of knowledge concerning cortical activity and its relation to consciousness it is the part of wisdom to be very conservative in locating any mental faculty or fraction of our conscious experience in any particular part of the cerebral cortex. All parts of the cortex are so intimately united by association fibers that no part can act as an isolated unit.

Thalamocortical Connections.—The principal nuclei of the thalamus and the areas of the cortex to which they send fibers have been shown diagrammatically in Fig. 224, which is based on Walker's (1938) studies of the chimpanzee. The somesthetic radiation joins the posteromedial and posterolateral ventral nuclei with the cortex of the posterior central gyrus. The geniculocalcarine tract joins the lateral geniculate body with the area striata, and the auditory radiation joins the medial geniculate body with the auditory cortex in the temporal lobe. The lateral ventral nucleus within which the fibers of the brachium conjunctivum end, sends its fibers to the motor and premotor cortex (Brodmann's areas 4 and 6 of the human brain, Fig. 218). To the parietal lobe behind the posterior central gyrus, go fibers from the dorsal and posterior lateral nuclei and pulvinar, the fibers from the latter being distributed behind those from the two former. The posterior part of the temporal lobe also receives fibers from the pulvinar. On the basis of the studies of the chimpanzee brain it is probable that in the human brain the fibers from the posterior lateral nucleus go to Brodmann's areas 5, 7 and 40 and those from the pulvinar to Brodmann's

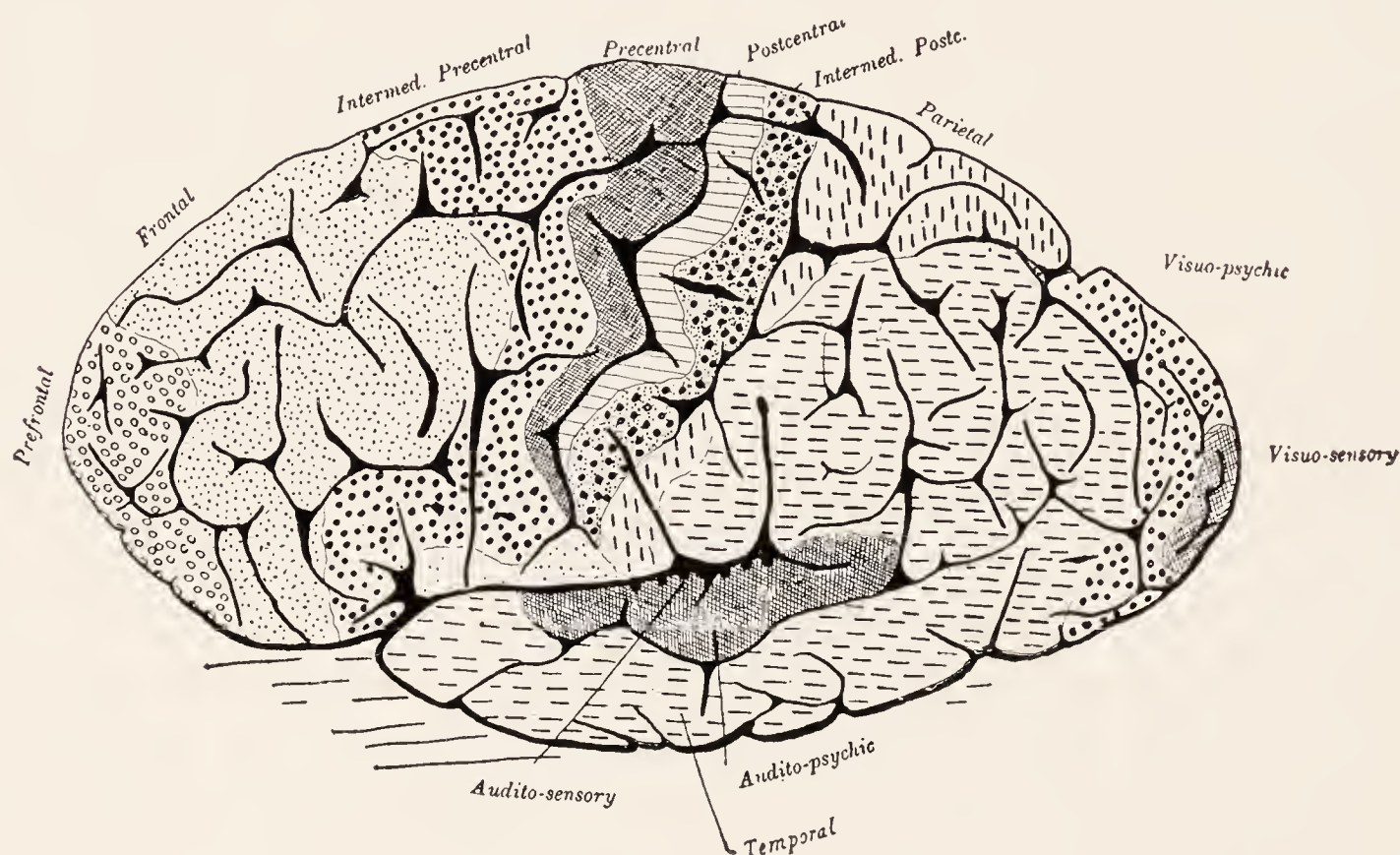

Fig. 223.—Areas of the human cerebral cortex each of which possesses a distinctive structure. (Campbell.)

areas 37, 39, anterior part of 19 and posterior part of 7. The small celled part of the dorso-medial nucleus sends its fibers to the granular cortex of the frontal lobe (areas 9, 10, 11, 45, 46 and 47 of Brodmann's map, Fig. 218).

The gyrus cinguli, not illustrated in Fig. 224, receives fibers from the anterior nucleus of the thalamus which in turn receives the mammillothalamic tract.

Aphasia.—Some idea of the significance of the so-called association centers may be obtained from a study of the group of speech defects included under the term "aphasia." In right-handed individuals these result from lesions in the left hemisphere. Farther than this it is difficult to go in the matter of localization. Weisenburg (1934) has stated that it may never be possible to localize from an anatomic standpoint the causes which lead to aphasic disturbances since the complex processes involved in the comprehension and utterance of language depend on the function of the entire brain. Nevertheless, the following

conventional account has historical interest and contains a kernel of truth. Destruction of the triangular and opercular portions of the inferior frontal gyrus is said to cause a loss of ability to carry out the coördinated movements required in speaking, but does not impair the ability to move the tongue or lips (Fig. 225). This defect is known as *motor aphasia* and this cortical area is Broca's center. In the same way, after a lesion in the posterior part of the left superior temporal gyrus, the patient may hear the spoken word, but no

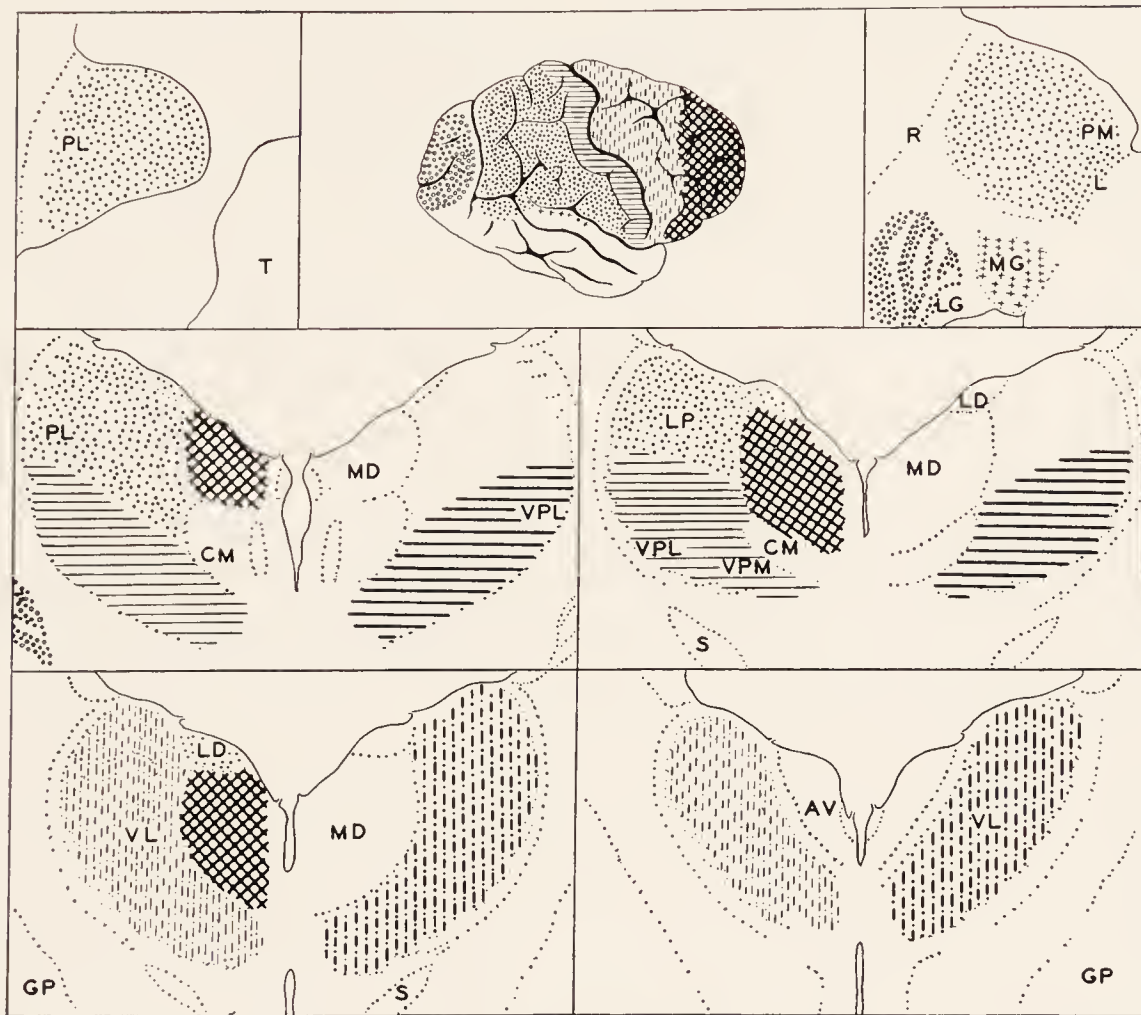

Fig. 224.—Diagrammatic drawings of thalamic nuclei and cerebral cortex of the chimpanzee. The thalamic nuclei on the left side carry the same markings as do the cortical areas to which they send fibers. On the right side of the thalamus the heavy horizontal lines mark the nuclei (ventralis posterolateralis and ventralis posteromedialis) within which terminate the medial lemniscus, spinothalamic tract and secondary trigeminal tracts. The vertically arranged heavy dashes and dots in the right nucleus ventralis lateralis indicate the termination of the brachium conjunctivum (Walker). *AV*, Nucleus anteroventralis; *CM*, centrum medianum; *GP*, globus pallidus; *L*, nucleus limitans; *LD*, nucleus lateralis dorsalis; *LG*, corpus geniculatum laterale; *LP*, nucleus lateralis posterior; *MD*, nucleus medialis dorsalis; *MG*, corpus geniculatum mediale; *PL*, nucleus pulvinaris lateralis; *PM*, nucleus pulvinaris medialis; *R*, nucleus reticularis; *S*, nucleus subthalamicus; *T*, tegmentum mesencephali; *VL*, nucleus ventralis lateralis; *VPL*, nucleus ventralis posterolateralis; *VPM*, nucleus ventralis posteromedialis.

longer comprehend its meaning. This is sensory aphasia or *word deafness*. *Word blindness*, the inability to understand the printed or written language, although there is no impairment of vision, may result from lesions in the angular gyrus. These three areas are often spoken of as speech centers and are closely united together by association fibers. In fact, it is not altogether clear to what extent such defects as those mentioned above are dependent upon the destruction of the association tracts which lie subjacent to the speech areas (Bing, 1925).

Marie (1922) does not believe in the existence of a motor speech center, but thinks that aphasia is due to the involvement of association fibers and is a disorder of association, a psychic disturbance. Head (1922, 1926) is of the opinion that although speech may be affected by the destruction of brain substance, the faculty of speech is not located in any cortical area. No lesion, even if very sharply localized, can affect speech alone or produce a

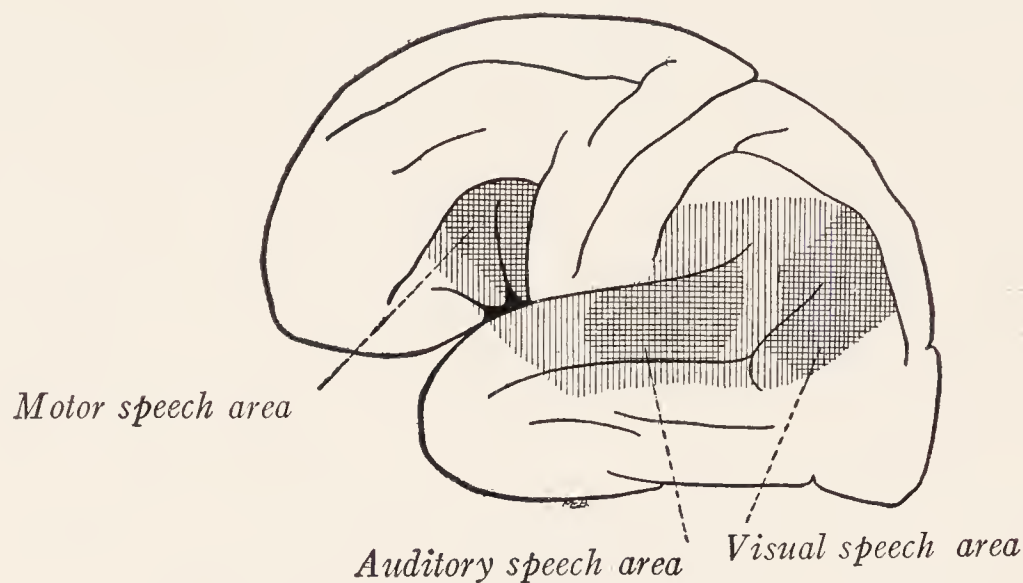

Fig. 225.—The cortical areas especially concerned with language.

real motor or sensory aphasia. In every case there is an involvement of all the elements of speech. Aphasia is due to a disturbance of symbolic thinking, and the more complex the symbolic thinking is, the less likely will the patient be able to use the symbols, whether words, figures, or pictures, correctly.

THE MEDULLARY CENTER OF THE CEREBRAL HEMISPHERE

The medullary center of the cerebral hemisphere underlies the cortex and separates it from the lateral ventricle and corpus striatum. It varies greatly in thickness, from that of the thin lamina separating the insula and the claustrum (Fig. 191) to that of the massive centrum semiovale (Fig. 174). The myelinated nerve-fibers of which it is composed are of three kinds: namely, association fibers, projection fibers, and commissural fibers.

Commissural Fibers.—As was stated in Chapter XV, there are three commissures joining together the cerebral hemispheres. Of these, the *corpus callosum* is by far the largest and its radiation contributes largely to the bulk of the centrum semiovale (Fig. 174). The fibers which compose it arise in the various parts of the neopallium of each hemisphere; they are assembled into a broad compact plate as they cross the median plane, and then spread out again to terminate in the neopallium of the opposite side. As they spread through the centrum semiovale they form the radiation of the corpus callosum. Some cortical areas are better supplied with these fibers than others, few, if any, being associated with the visual cortex about the calcarine fissure (Van Valkenburg, 1913). The *anterior* and *hippocampal commissures* connect portions of the rhinencephalon in one hemisphere, with similar parts on the opposite side. The anterior commissure connects together by its rostral part the two olfactory bulbs and by its caudal part the two pyriform areas (Figs. 187, 206, 207). The hippo-

campal commissure is composed of fibers which join together the two hippocampi by way of the fimbriæ and the psalterium.

Projection Fibers.—Many of the fibers of the medullary white center connect the cerebral cortex with the thalamus and lower lying portions of the nervous system. These are known as projection fibers, and may be divided into two groups according as they convey impulses to or from the cerebral cortex. The corticopetal or *afferent projection fibers* include the following: (1) the *geniculo-calcarine tract* which arises in the lateral geniculate body and ends in the visual cortex about the calcarine fissure; (2) the *auditory radiation*, which arises in the medial geniculate body and terminates in the auditory cortex of the anterior transverse temporal gyrus; (3) the *thalamic radiation* which unites the lateral nucleus of the thalamus with various parts of the cerebral cortex, and which forms the ventral, frontal, and parietal stalks of the thalamus. The fibers of the parietal stalk include the sensory fibers to the somesthetic cortex in the posterior central gyrus. The lateral olfactory stria, which conveys impulses from the olfactory bulb to the pyriform area, is not a projection system in the strict sense of the word, since it begins and ends within the telencephalon.

Efferent projection fibers convey impulses from the cerebral cortex to the thalamus, brain stem, and spinal cord. They represent the axons of pyramidal cells. The most important groups are those of the *corticospinal* and *corticobulbar tracts*, which together form the great motor or pyramidal system. These fibers begin in the motor cortex of the anterior central gyrus as axons of the giant cells of Betz. Entering the white medullary center of the hemisphere, they are assembled in the corona radiata and enter the internal capsule (Fig. 88). Their course beyond this point has been traced in the preceding chapters. They convey impulses to the primary motor neurons of the opposite side of the brain stem and spinal cord. Another important group of corticifugal fibers is contained in the *corticopontile tracts*. Of these there are two main strands. The *frontopontile tract* consists of fibers which begin as axons of cells in the cortex of the frontal lobe, traverse the centrum semiovale, corona radiata, frontal part of the internal capsule and medial one-fifth of the basis pedunculi, and finally terminate in the nuclei pontis. The *temporopontile tract* has a similar origin from the cortical cells of the temporal lobe and possibly of the occipital lobe also, passes through the sublenticular part of the internal capsule and lateral one-fifth of the basis pedunculi, and finally terminates in the nuclei pontis (Figs. 88, 106). The ascending thalamic radiation is paralleled by descending *cortico-thalamic fibers*, which should be included among the efferent projection systems, although their physiologic significance is not fully understood. A *corticorubral tract* descends from the frontal lobe through the posterior limb of the internal capsule to end in the red nucleus of the mesencephalon. There do not appear to be any strictly *corticostriate fibers*, but, according to Cajal (1911), collaterals from the corticospinal fibers are given off to the corpus striatum. The efferent projection tracts which we have considered all have their origin in the neopallium.

There are several *projection tracts from the rhinencephalon*, and of these the most important is the fornix. The fibers of this fascicle take origin in the hippocampus, follow an arched course already described, and, entering the diencephalon, terminate in part in the mammillary body and in part in the tegmentum of the brain stem (Fig. 205).

The *medial forebrain bundle* arises in the basal olfactory centers and runs caudally through the lateral part of the hypothalamus. Some of the fibers reach the mesencephalic tegmentum.

Association Fibers.—The various parts of the cortex within each hemisphere are bound together by association fibers of varying length. The *short association fibers* are of two kinds: (1) those which run in the deeper part of the cortex and are designated as *intracortical*, and (2) those just beneath the cortex, which are known as the *subcortical fibers*. The greater number of these subcortical

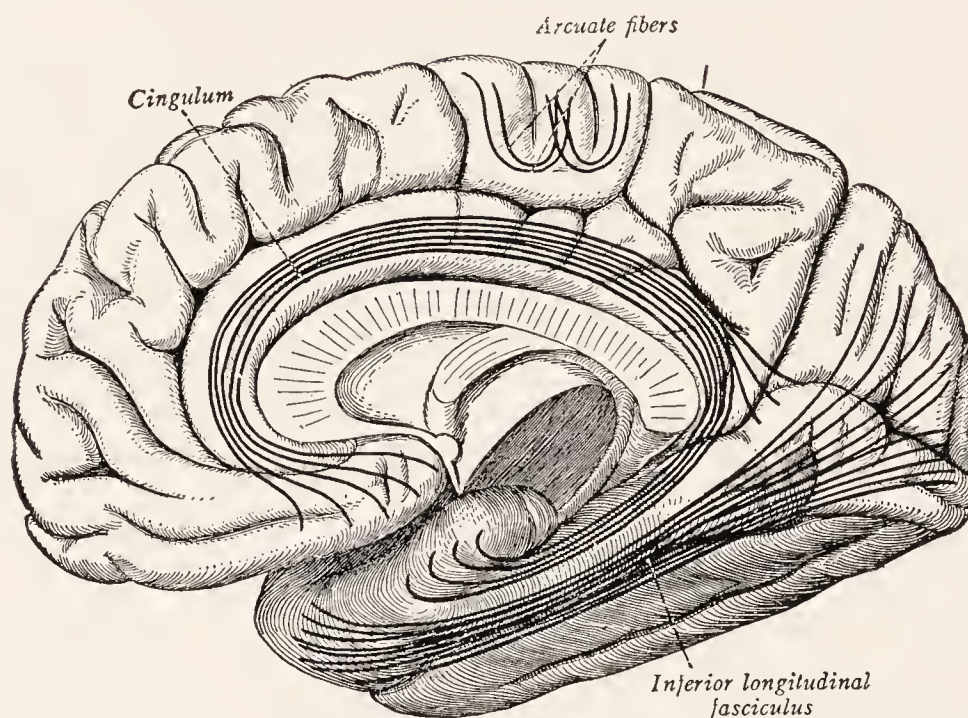

Fig. 226.—Some association bundles projected upon the medial aspect of the cerebral hemisphere. (Sobotta-McMurrich.)

association fibers unite adjacent gyri, curving in U-shaped loops beneath the intervening sulci, and are accordingly often designated as arcuate fibers (Fig. 226). Others unite somewhat more widely separated gyri. The *long association fibers* form bundles of considerable size, deeply situated in the medullary center of the hemisphere, and unite widely separated cortical areas. There are four of these which may be readily displayed by dissection of the human cerebral hemisphere, namely, the uncinate, inferior occipitofrontal and superior longitudinal fasciculi, and the cingulum. Another, known as the fasciculus occipitofrontalis superior, is less easily displayed.

The *cingulum* is an arched bundle which partly encircles the corpus callosum not far from the median plane (Figs. 174, 226). It begins ventral to the rostrum of the corpus callosum, curves around the genu and over the dorsal surface of that commissure to the splenium, and then bends ventrally to terminate near the temporal pole. It is closely related to the gyrus cinguli and the hippocampal

gyrus and is composed for the most part of short fibers, which connect the various parts of these convolutions.

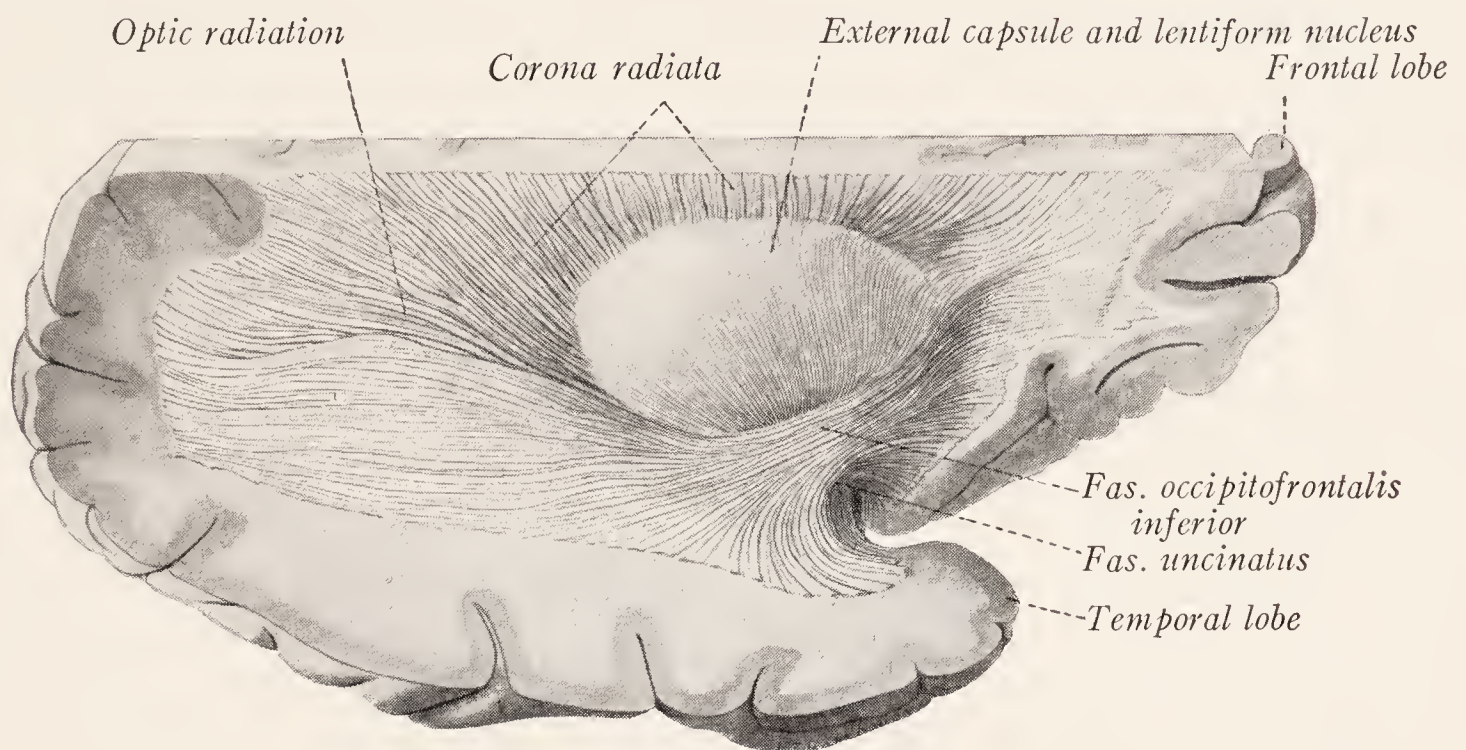

Fig. 227.—Lateral view of a dissection of a human cerebral hemisphere. The dorsal part of the hemisphere has been cut away. On the lateral side the insula, opercula, and adjacent parts have been removed.

The *uncinate fasciculus* connects the orbital gyri of the frontal lobe with the rostral part of the temporal lobe. It is sharply bent on itself as it passes over the stem of the lateral fissure of the cerebrum (Figs. 227, 228).

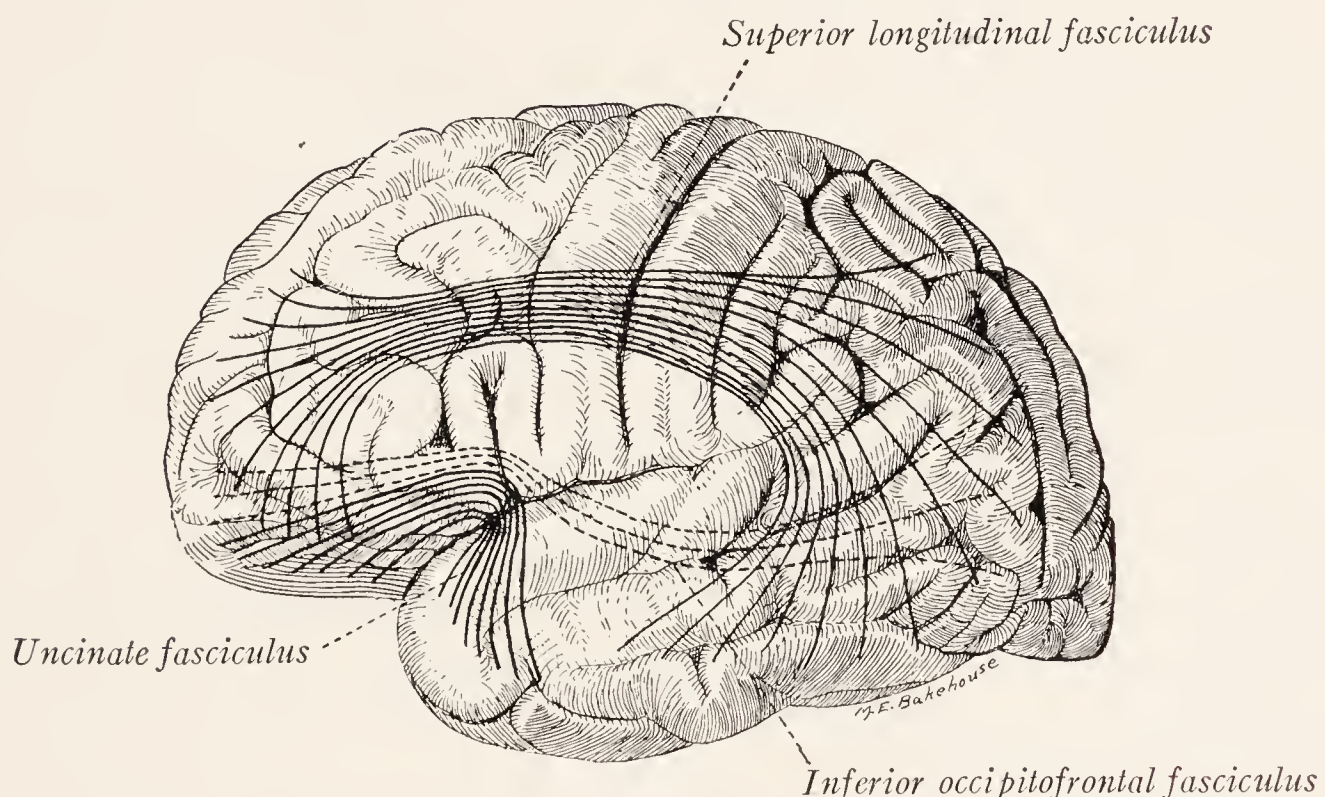

Fig. 228.—Some of the long association bundles projected upon the lateral aspect of the cerebral hemisphere.

The *superior occipitofrontal fasciculus* runs in an arched course close to the dorsal border of the caudate nucleus and just beneath the corpus callosum. It is separated from the superior longitudinal fasciculus by the corona radiata (Fig. 229).

The *inferior occipitofrontal fasciculus* runs from the occipital to the frontal lobes along the ventrolateral border of the lentiform nucleus (Figs. 227, 228). It can be displayed by dissection, but this method cannot be regarded as giving a satisfactory demonstration that it is composed of long fibers joining the frontal and occipital lobes. It is included in the external sagittal stratum (Figs. 359, 362).

The *superior longitudinal fasciculus* (fasciculus arcuatus) is a bundle of association fibers which serves to connect many parts of the cortex on the lateral surface of the hemisphere (Fig. 228). It sweeps over the insula, occupying the base of the frontal and parietal opercula, and then bends downward into the

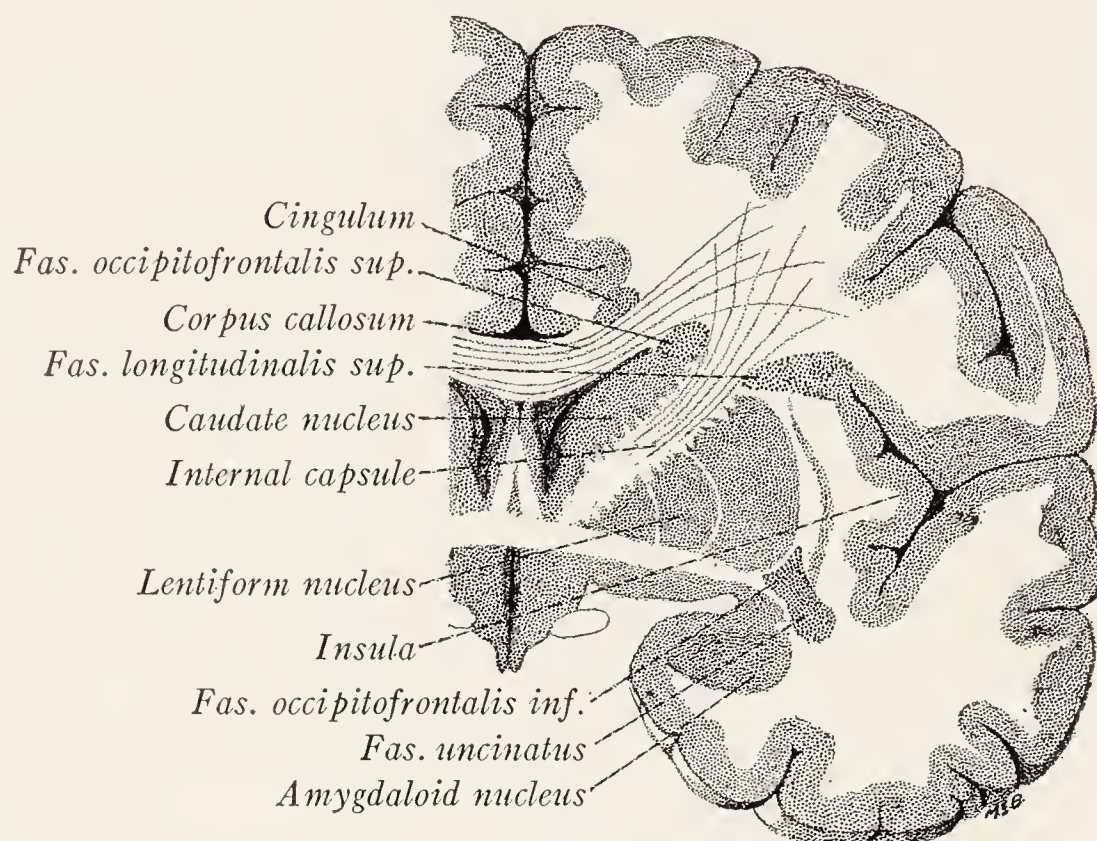

Fig. 229.—Frontal section of the cerebral hemisphere through the anterior commissure showing the location of the long association bundles.

temporal lobe (Fig. 174). It is composed for the most part of bundles of rather short fibers which radiate from it to the frontal, parietal, occipital, and temporal cortex.

An *inferior longitudinal fasciculus* has been described as a large bundle which runs through the entire length of the temporal and occipital lobes (Fig. 226). It forms part of the external sagittal stratum (Figs. 360, 362) and it consists chiefly of geniculocalcarine projection fibers.

The **weight of the brain** varies with the sex, age, and size of the individual. The average weight of the brain in young adult men of medium stature is 1360 grams. It is less in women and in persons of small size or advanced age. It is doubtful if there is any close correlation between the brain weight and intelligence or between the latter and the size and arrangement of the cerebral convolutions (Donaldson, 1898).

CHAPTER XIX

THE GREAT AFFERENT SYSTEMS

EXTEROCEPTIVE PATHWAYS TO THE CEREBRAL CORTEX

As has been intimated elsewhere, it is chiefly those nervous impulses, which are aroused by stimuli acting upon the body from without, that rise above the subconscious level and produce clear-cut sensations. The importance of these sensations in our conscious experience is no doubt correlated with the fact that it is through the reactions, called forth by such external stimuli, that the organism is enabled to respond appropriately to the various situations in its constantly changing environment. To meet these complex and variable situations correctly requires the nicest correlation of sensory impulses from the various sources as well as their integration with vestiges of past experience, and it is in connection with these higher correlations and adjustments that consciousness appears. The responses initiated by interoceptive and proprioceptive afferent impulses are more stereotyped and invariable in character; and these reactions are for the most part carried out without the individual being aware either of the stimulus or the response.

It is known that the cerebral cortex is the organ within which occur at least the majority of those complex and highly variable correlations and integrations which have consciousness as their counterpart. A single object may appeal to many sense organs, and our perception of that object involves a synthesis of a corresponding number of sensations and their comparison with past experience. For example, when I meet a friend and grasp his hand in greeting, my perception of him includes not only the image of his face but also the sound of his voice and the warm contact of his hand. Thus thermal, tactile, auditory, and visual sensations may be fused in the perception of a single object, and this involves an integration of the corresponding afferent impulses within the cerebral cortex. Accordingly, it becomes of special interest to trace the course of these afferent impulses from the various exteroceptive sense organs to their cortical receptive centers.

As we shall see, the outer world has for the most part a crossed representation in the cerebral cortex. Cutaneous stimuli, received from objects touching the right side of the body, and optic stimuli produced by light waves coming from the right half of the field of vision are propagated to the cortex of the left hemisphere. The crossed representation in the case of hearing is less complete, partly because every sound wave reaches both ears, but also because the crossing of the central auditory pathway seems to be incomplete.

The **grouping of the afferent fibers** in the peripheral nerves differs from that in the spinal cord. In each of the *spinal nerves* several varieties of sensory fibers are freely mingled. In the cutaneous branches are found conductors of thermal, tactile, and painful sensibility; while the deeper nerves contain fibers for pain and sensations of pressure-touch as well as for muscle, joint, and tendon sensibility. Because of the intermingling of the various kinds of fibers a lesion of a spinal nerve results in a loss of all modalities of sensation in the area supplied exclusively by that nerve.

But in the *spinal cord* a regrouping of the afferent impulse occurs, such that all of a given modality travel in a path by themselves. All those of touch and pressure, whether originally conveyed by the superficial or deep nerves, find their way into a common path in the cord. In the same way all painful impulses, whether arising in the skin or deeper parts, follow a special course through the cord. Another intramedullary path conveys impulses from the muscles, joints, and tendons. These various lines of conduction within the cord are so distinct from each other that a localized spinal lesion may interrupt one without affecting the others. A striking illustration of this is the loss of sensibility to pain and temperature over part of the body surface without any impairment of tactile sensibility as a result of a disease of the spinal cord, known as syringomyelia.

While we shall here confine our attention to the afferent channels leading directly toward the cerebral cortex, it should not be forgotten that these are in communication with the reflex apparatus of all levels of the spinal cord and brain stem.

The Spinal Path for Sensations of Touch and Pressure.—Tactile impulses which reach the central nervous system by way of the spinal nerves are relayed to the cerebral cortex by a series of at least three units.

Neuron I.—The first neuron of this conduction system has its cell body, which typically is unipolar, located in the spinal ganglion; and its axon divides in the manner of a T or Y into a central and a peripheral branch. The peripheral branch runs through the corresponding spinal nerve to the skin, or in the case of those fibers subserving the tactile functions of deep sensibility, to the underlying tissues. The central branch from the stem process of the spinal ganglion cell enters the spinal cord by way of the dorsal roots. The touch fibers are myelinated and enter the posterior funiculus through the medial division of the dorsal root; and, like all other dorsal root fibers, they divide into ascending and descending branches. The ascending branches run for varying distances in the posterior funiculus, giving off collaterals before they terminate in the gray matter of the spinal cord, some few at least even reaching the nucleus gracilis and cuneatus in the medulla oblongata. At varying levels they enter the gray substance of the columna posterior and form synapses with the neurons of the second order (Fig. 230).

Neuron II with its cell body located in the posterior gray column, sends its axon across the median plane into the ventral spinothalamic tract in the opposite

anterior funiculus. In this the fiber ascends through the spinal cord and brain stem to the thalamus. This tract gives off fibers, either collateral or terminal, to the reticular formation of the brain stem. Other neurons of the second order in the tactile path are located in the gracile and cuneate nuclei of the medulla oblongata, and their axons after crossing the median plane ascend in the medial

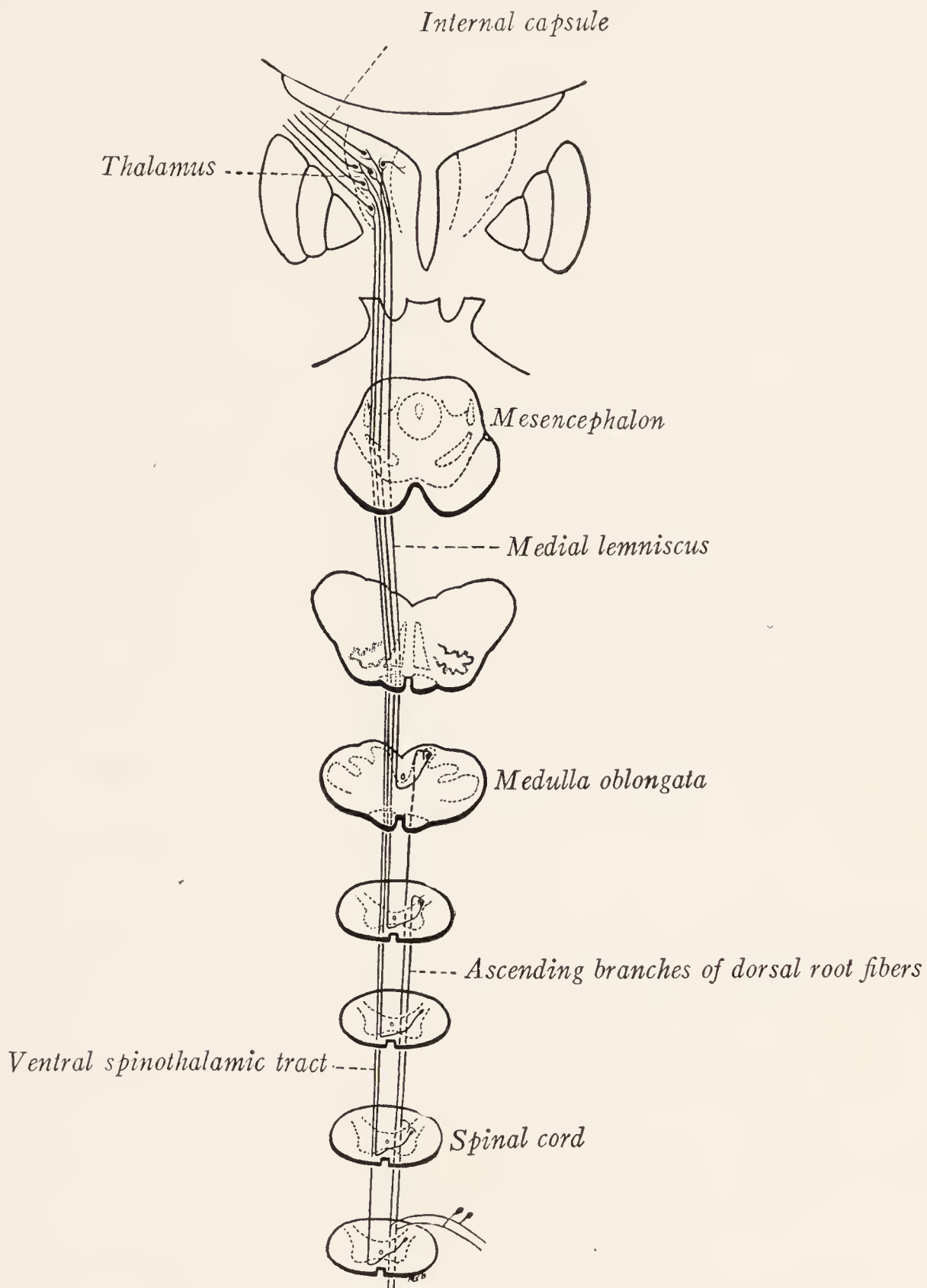

Fig. 230.—Diagram of the tactile path.

lemniscus of the opposite side to end in the thalamus. All of these secondary tactile fibers end within the posterior part of the ventral division of the lateral thalamic nucleus (posterolateral ventral nucleus).

The course of the ventral spinothalamic tract through the medulla oblongata and pons is not accurately known. It has generally been figured as joining the lateral spinothalamic tract dorsolateral to the olive. But, since lesions in the lateral area of the medulla oblongata may cause a loss of pain and temperature sensation over the opposite half of the body with-

out affecting tactile sensibility, it is not improbable that Dejerine (1914) is correct in supposing that it follows a median course, its fibers accompanying those of the medial lemniscus (Figs. 230, 234; Economo, 1911; Spiller, 1915).

There is reason to believe that the ventral as well as the lateral spinothalamic tract consists in part of short relays with synaptic interruptions in the gray matter of the spinal cord and brain stem, and the two tracts are sometimes designated as the spino-reticulo-thalamic path.

In the spinal cord there appear to be two tracts which convey tactile impulses toward the brain, an uncrossed one in the posterior funiculus and another that crosses into the opposite anterior funiculus. Since these overlap each other for many segments, this arrangement would account for the fact that contact sensibility is usually unaffected by a purely unilateral lesion (Head and Thompson, 1906; Rothmann, 1906; Petrén, 1902). Among the fibers of contact sensibility, which ascend in the posterior funiculus to the cuneate and gracile nuclei of the same side, are those that subserve the function of tactile discrimination, or, in other words, the ability to recognize the duality of two closely juxtaposed points of contact, as when the two points of the compasses or dividers are applied simultaneously to the skin. Furthermore, those elements of tactile sensibility, which underlie the appreciation of the form of objects or stereognosis, ascend uncrossed in the posterior funiculus to the gracile and cuneate nuclei.

Neuron III.—The neurons located in the posterior part of the ventral division of the lateral nucleus of the thalamus, with which the tactile fibers of the second order enter into synaptic relations, send their axons by way of the thalamic radiation through the posterior limb of the internal capsule and the corona radiata to the somesthetic area of the cerebral cortex in the posterior central gyrus (Figs. 158, 220).

The Spinal Path for Pain and Temperature Sensations.—Pain and temperature sensations are mediated by closely associated though not identical paths, and it is convenient to consider them at the same time.

Neuron I.—The first neuron of this system has its cell of origin located in the spinal ganglion. Its axon divides into a peripheral branch, directed through the peripheral nerve to the skin, or in the case of the pain fibers also to the deeper tissues, and a central branch, which enters the spinal cord through the dorsal root and *almost at once* terminates in the gray matter of the posterior gray column (Fig. 231). As was shown in Chapter VII, there is reason to believe that the fine fibers mediating pain and temperature sensations enter the cord through the lateral division of the dorsal root to end in the substantia gelatinosa Rolandi.

Neuron II.—From these dorsal root fibers the impulses are transmitted (perhaps through the intermediation of one or more intercalated neurons) to the neurons of the second order. These have their cell bodies located in the posterior gray column, and their axons promptly cross the median plane and ascend in the lateral spinothalamic tract to end in the posterior part of the ventral division of the lateral thalamic nucleus (posterolateral ventral nucleus). In

addition to this long uninterrupted path there probably also exists a chain of short neurons with frequent interruptions in the gray matter of the spinal cord, which serves as an accessory path to the same end station. In the medulla oblongata the spinothalamic tract lies dorsolateral to the inferior olivary nucleus. In the pons it joins the medial lemniscus and runs in the lateral part of this fillet through the pons and mesencephalon to the thalamus (Figs. 231, 234).

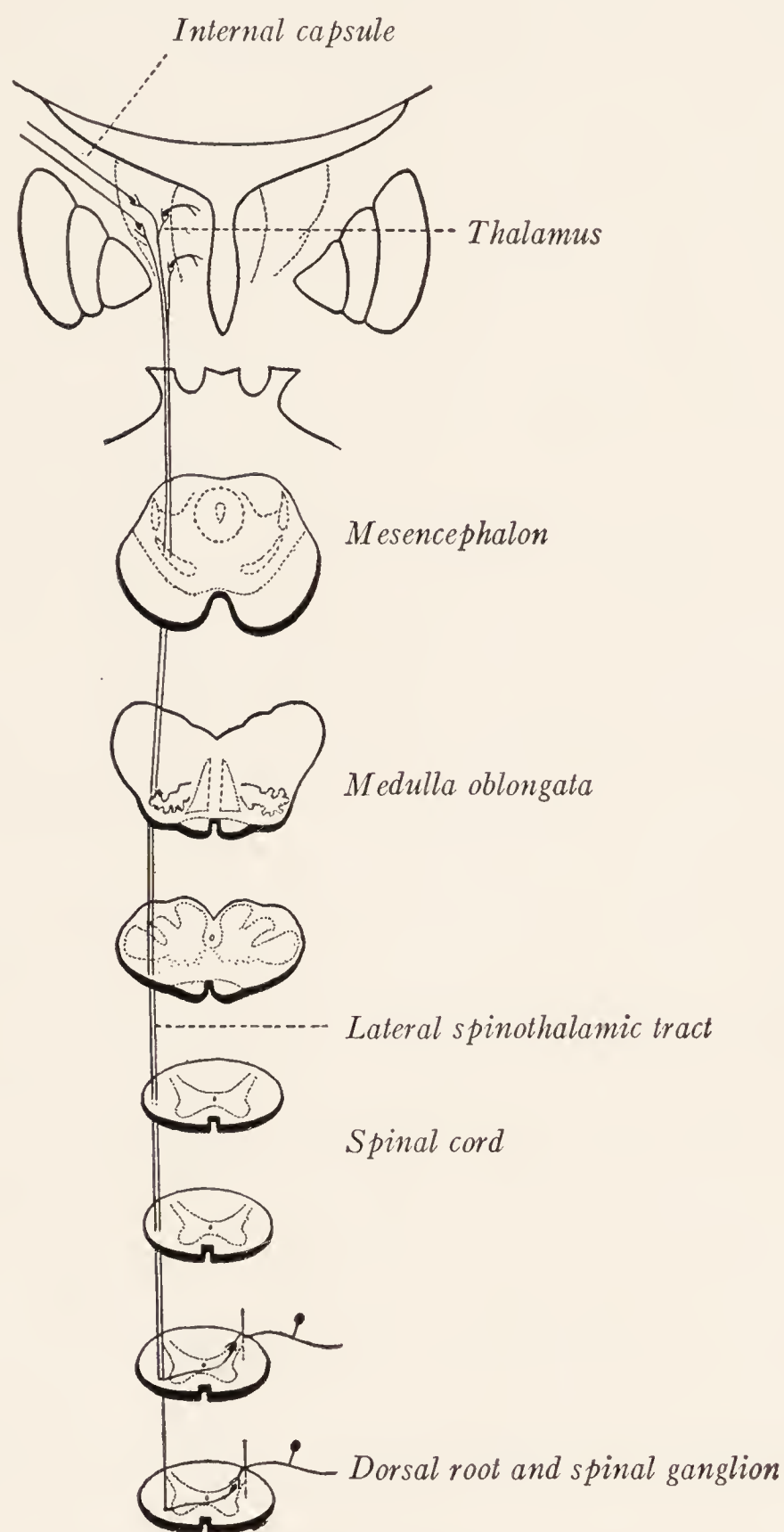

Fig. 231.—Diagram of the path for pain and temperature sensations.

Neuron III.—Fibers, arising from nerve-cells located in the posterior part of the ventral division of the lateral thalamic nucleus (posterolateral ventral nucleus) convey thermal and painful impulses to the somesthetic area of the cerebral cortex in the posterior central gyrus by way of the thalamic radiation and the posterior limb of the internal capsule.

The Exteroceptive Paths Associated with the Trigeminal Nerve.—The trigeminal nerve mediates tactile, thermal, and painful sensations from a large part of the cutaneous and mucous surfaces of the head. While there is reason to believe that the tactile impulses mediated by this nerve follow a central course distinct from that of thermal and painful sensibility (Gerard, 1923), we shall for the sake of simplicity consider the exteroceptive connections of this nerve as a unit.

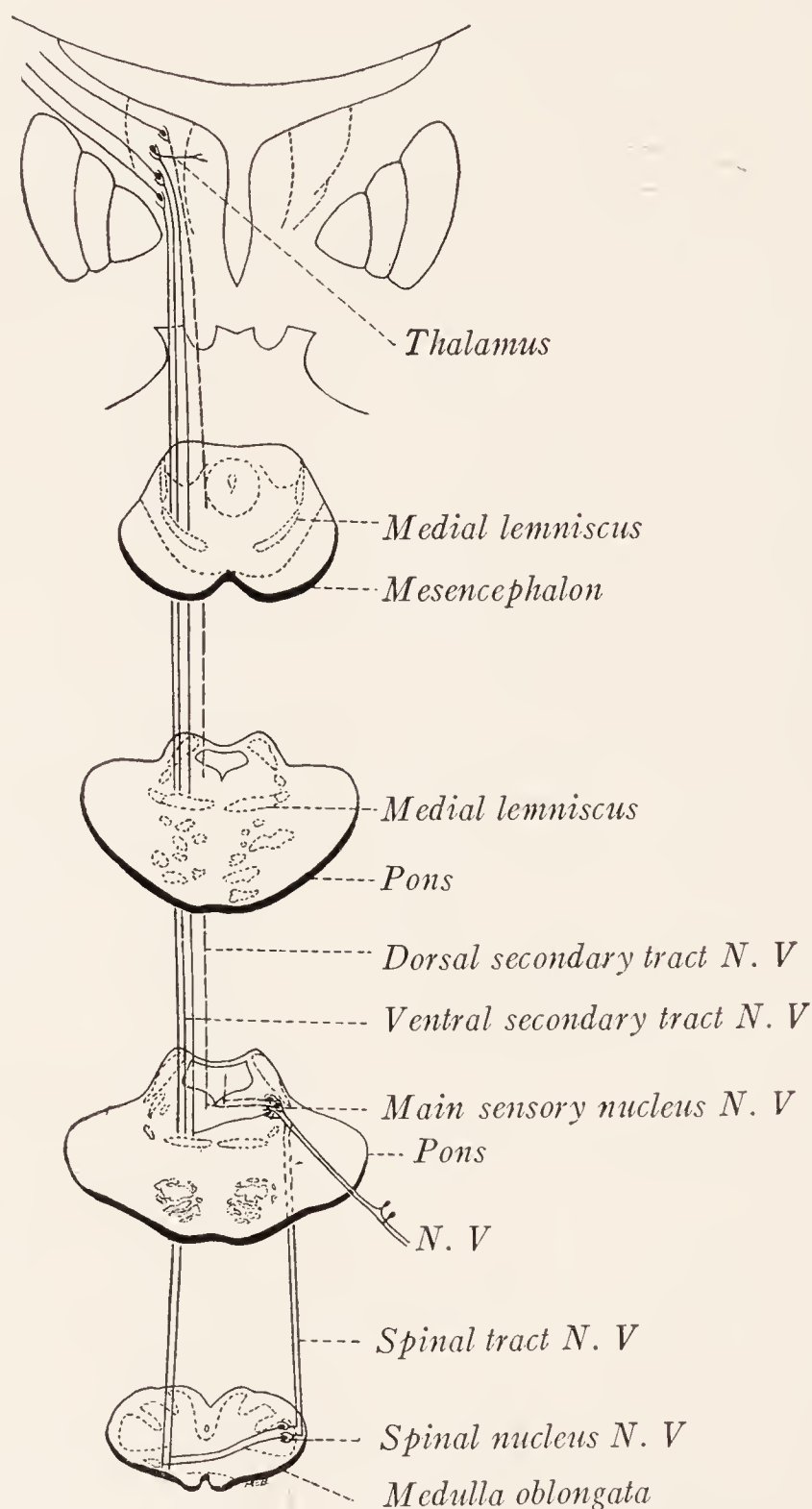

Fig. 232.—Diagram of the exteroceptive pathways associated with the trigeminal nerve.

Neuron I.—The axon of a unipolar cell in the semilunar ganglion divides into a peripheral branch, distributed to the skin or mucous membrane of the head, and a central branch, which runs through the sensory root (pars major) of the trigeminal nerve into the pons. Here it divides into a short ascending and a long descending branch. The former terminates in the main sensory nucleus, and the latter in the spinal nucleus of that nerve (Fig. 232).

Neuron II.—The fibers of the second order in the sensory paths of the tri-

geminal nerve arise from cells located in the main sensory and the spinal nucleus of that nerve; and after crossing the raphé they run in two tracts to the posteromedial ventral nucleus of the thalamus. The *ventral* secondary afferent path is located in the ventral part of the reticular formation, close to the lateral spinothalamic tract in the medulla oblongata and dorsal to the medial lemniscus in the pons and mesencephalon (Figs. 132, 234). The *dorsal* tract lies not far from the floor of the fourth ventricle and the central gray matter of the cerebral aqueduct. It consists in considerable part of uncrossed fibers and of fibers having a short course (Wallenberg, 1905; Economo, 1911; Dejerine, 1914).

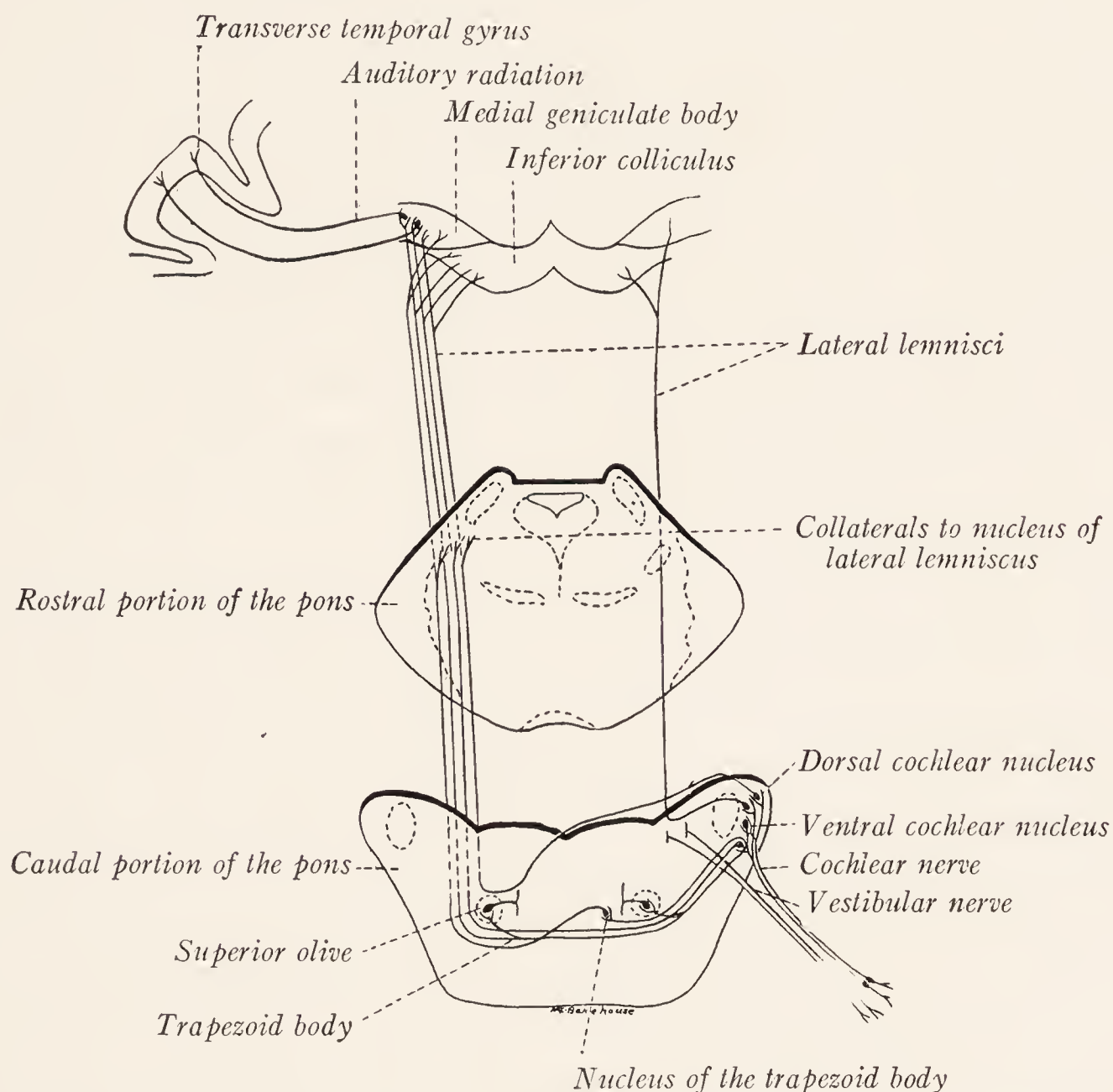

Fig. 233.—Diagram of the auditory pathway. (Based on the researches of Cajal and Kreidl.)

Neuron III.—The afferent impulses are relayed from the thalamus to the cortex of the posterior central gyrus by fibers of the third order, which run through the posterior limb of the internal capsule. Their cells of origin are located in the posteromedial ventral nucleus of the thalamus.

The Neural Mechanism for Hearing.—The spiral organ of Corti within the cochlea is connected with the auditory center in the cerebral cortex by a chain of three or more units.

Neuron I.—The bipolar cells of the spiral ganglion within the cochlea each send a peripheral process to end in the spiral organ of Corti. Each sends a

central branch to ramify in the cochlear nuclei, where it forms synaptic connections with the auditory neurons of the second order (Figs. 133, 233).

Neuron II.—The cells, located in the ventral and dorsal cochlear nuclei, give rise to fibers which after crossing the median plane form the lateral lemniscus of the opposite side. Those from the ventral cochlear nucleus cross the pons in the trapezoid body, giving off collaterals to the superior olivary nuclei and the nuclei of the corpus trapezoideum, and may be joined by fibers taking origin in these nuclei. Lateral to the contralateral superior olivary nucleus they turn abruptly rostrad in the lateral lemniscus. The fibers from the dorsal cochlear nucleus run beneath the floor of the fourth ventricle, and then, dipping into the reticular formation of the pons, cross the median raphé to join the trapezoid body and enter the lateral lemniscus. While this tract is for the most part a crossed one, some fibers probably enter the lateral lemniscus from the cochlear nuclei of the same side. This accounts for the fact that it is very rare to have total deafness in either ear resulting from damage to the auditory pathway within the brain. The fibers of this fillet give off collaterals to the nucleus of the lateral lemniscus, from which some additional fibers may be contributed to the tract, which finally terminates in the medial geniculate body and the inferior colliculus of the corpora quadrigemina. The latter, however, serves only as a reflex center, while the medial geniculate body is the way station on the auditory path to the cerebral cortex.

Neuron III.—Through synapses in the medial geniculate body the auditory impulses are transferred to neurons of the third order, whose cell bodies are located in this nucleus and whose fibers run through the auditory radiation and the sublenticular part of the internal capsule to the auditory receptive center in the cerebral cortex. It will be remembered that this center is situated in the anterior transverse temporal gyrus, located upon the dorsal surface of the temporal lobe within the lateral cerebral fissure, and in the small portion of the superior temporal convolution with which that gyrus is directly continuous.

The Neural Mechanism for Sight.—The nervous impulses responsible for vision travel over a conduction system composed of at least four units. Since this mechanism has already been considered as a whole on pages 218–222 it is only necessary for us to enumerate here the separate units of which it is composed (Figs. 160, 161).

Neuron I.—Visual cells of the retina including the rods and cones, which are differentiated as receptors for photic stimuli.

Neuron II.—Bipolar cells of the retina, forming synapses with the visual cells, on the one hand, and the ganglion cells on the other.

Neuron III.—Ganglion cells of the retina, whose axons enter the optic nerve, undergo a partial decussation in the optic chiasma, and end in the lateral geniculate body, superior colliculus of the corpora quadrigemina, and the pretectal region.

Neuron IV.—From cells in the lateral geniculate body axons run by way of

the geniculocalcarine tract through the sublenticular part of the internal capsule to the visual receptive center in the cerebral hemisphere. This is located in the cortex on both sides of the calcarine fissure and occupies portions of the cuneus and the lingual gyrus.

PROPRIOCEPTIVE PATHWAYS

We have traced the course of the afferent impulses from the skin and from the eye and ear to the cerebral cortex, and have learned that they play an especially important part in conscious experience. The stimulation of these exteroceptive sense organs initiates both conscious and reflex adjustments of the body to its environment. But the resulting movements serve to excite the sensory nerve endings in the muscles, joints, and tendons; and any quick movement or change in position of the head will also excite the nerve terminals in the semicircular canals of the ear. From these sources afferent impulses pour back into the nervous system along special paths to centers which to a great extent are separate from those devoted to the exteroceptive functions and serve to regulate the movements already initiated. The necessity for such regulation is well illustrated by the ataxic gait of a tabetic in whom the afferent impulses from the muscles, joints, and tendons are more or less completely lost. In a sense the proprioceptive functions of the nervous system are secondary to the exteroceptive, since the purpose of both is the proper adjustment of the organism to its environment by means of reactions, called forth by external stimuli, but regulated and controlled through afferent impulses arising within the body.

Since in the regulation of movement, the proprioceptive subdivision of the nervous system has to deal with constant factors, inherent in the arrangement of the muscles, the resultant responses are more stereotyped and invariable in character and are, for the most part, subconsciously executed. These reactions belong more to the province of the cerebellum than to that of the cerebrum.

Of the long ascending channels mediating afferent impulses from the muscles, joints, and tendons, only one extends to the cerebral cortex by way of the thalamus; all the others end in the cerebellum. In fact, the cerebellum is the great correlation center for afferent impulses of the proprioceptive group, whether they are conveyed by the vestibular nerve or the muscular branches of the spinal nerves.

It will be understood that on the motor side these two subdivisions of the nervous system are not as distinct as on the afferent side. On the contrary, both tend to discharge into common efferent systems. This is particularly true of the primary somatic motor neuron, which serves as "the final common path" for both.

The Spinal Proprioceptive Path to the Cerebral Cortex.—The conduction system, along which those afferent impulses travel which underlie the rather vague sensations of position and posture and of active and passive movements, consists of a chain of at least three units.

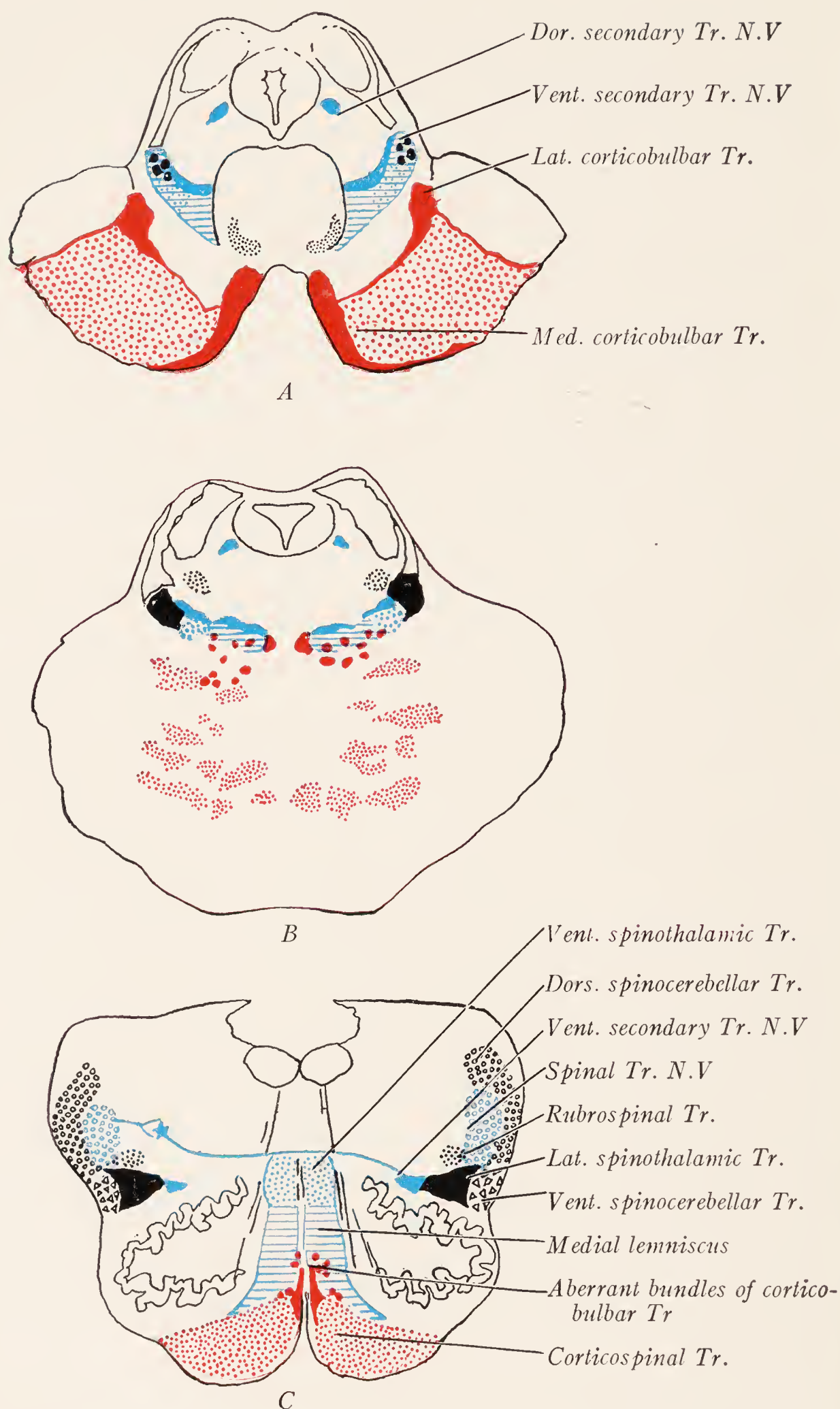

Fig. 234.—Diagrams showing the location of the most important tracts of the brain stem based on figures by Dejerine. Solid red, aberrant bundles of the corticobulbar tract; red stipple, corticospinal tract; solid blue, secondary afferent paths of the trigeminal nerve; horizontal blue lines, the medial lemniscus (proprioceptive); blue stipple, ventral spinothalamic tract (or tactile path); blue circles, spinal root of the trigeminal nerve; solid black, lateral spinothalamic tract (pain and temperature); black triangles, ventral spinocerebellar tract; black circles, dorsal spinocerebellar tract; black stipple, rubrospinal tract. *A*, Through the mesencephalon at the level of the inferior colliculus; *B*, through the rostral part of the pons; *C*, through the medulla at the level of the olive.

Neuron I.—The cell bodies of the neurons of the first order belonging to this system are located in the spinal ganglia. Their axons are myelinated and divide into peripheral branches, running to specialized end organs within the muscles, joints and tendons, and central branches directed through the medial division of the dorsal root into the posterior funiculus of the spinal cord. Here they divide; and their ascending branches run through the posterior funiculus to terminate in the gracile and cuneate nuclei of the medulla oblongata, where they enter into synaptic relations with neurons of the second order (Fig. 235).

Neuron II.—From cells located in the gracile and cuneate nuclei the axons run as internal arcuate fibers across the median raphé in the medulla oblongata and ascend by way of the medial lemniscus to end in the posterolateral ventral nucleus of the thalamus, where they form synapses with neurons of the third order.

Neuron III.—From cells in the posterolateral ventral nucleus of the thalamus fibers pass by way of the thalamic radiation through the posterior limb of the internal capsule to the posterior central gyrus or somesthetic area of the cerebral cortex.

Spinal Proprioceptive Paths to the Cerebellum.—Impulses from the muscles, joints, and tendons may reach the cerebellum by three routes:

A. By Way of the Dorsal External Arcuate Fibers:

Neuron I of this chain is the same as in the path to the cerebral cortex just described, the fibers from the dorsal root reaching the cuneate nuclei.

Neuron II.—From cells located in these nuclei axons run as posterior external arcuate fibers to the restiform body of the same side, and thence through the white center of the cerebellum, to end in the cerebellar cortex (Fig. 235, red).

B. By Way of the Ventral Spinocerebellar Tract:

Neuron I.—The first neuron in this chain is similar to the primary neuron in the two preceding paths. The impulses, however, travel over collateral and terminal branches of the dorsal root fibers to reach the posterior gray column and intermediate gray matter of the spinal cord.

Neuron II.—From cells located in the posterior gray column and intermediate gray matter fibers run in the ventral spinocerebellar tracts of the same or opposite side through the spinal cord, medulla oblongata and pons, bend around the brachium conjunctivum, and then course back along the anterior medullary velum to the cortex of the rostral part of the vermis (Fig. 235, blue).

C. By Way of the Dorsal Spinocerebellar Tract:

Neuron I.—The first neuron of this chain is similar to the primary neuron in the three preceding paths. The impulses, however, travel over those collateral and terminal branches of the dorsal root fibers which ramify about the cells of the nucleus dorsalis.

Neuron II.—From cells in the nucleus dorsalis fibers run to the dorsal spinocerebellar tract and through the restiform body to the cortex of both the rostral and the caudal portions of the vermis (Fig. 235, red).

Cerebellar Connections of the Vestibular Nerve.—The vestibular nerve conducts impulses from specialized sense organs in the semicircular canals, sacule and utricle, which are stimulated by movements and changes in posture of the head.

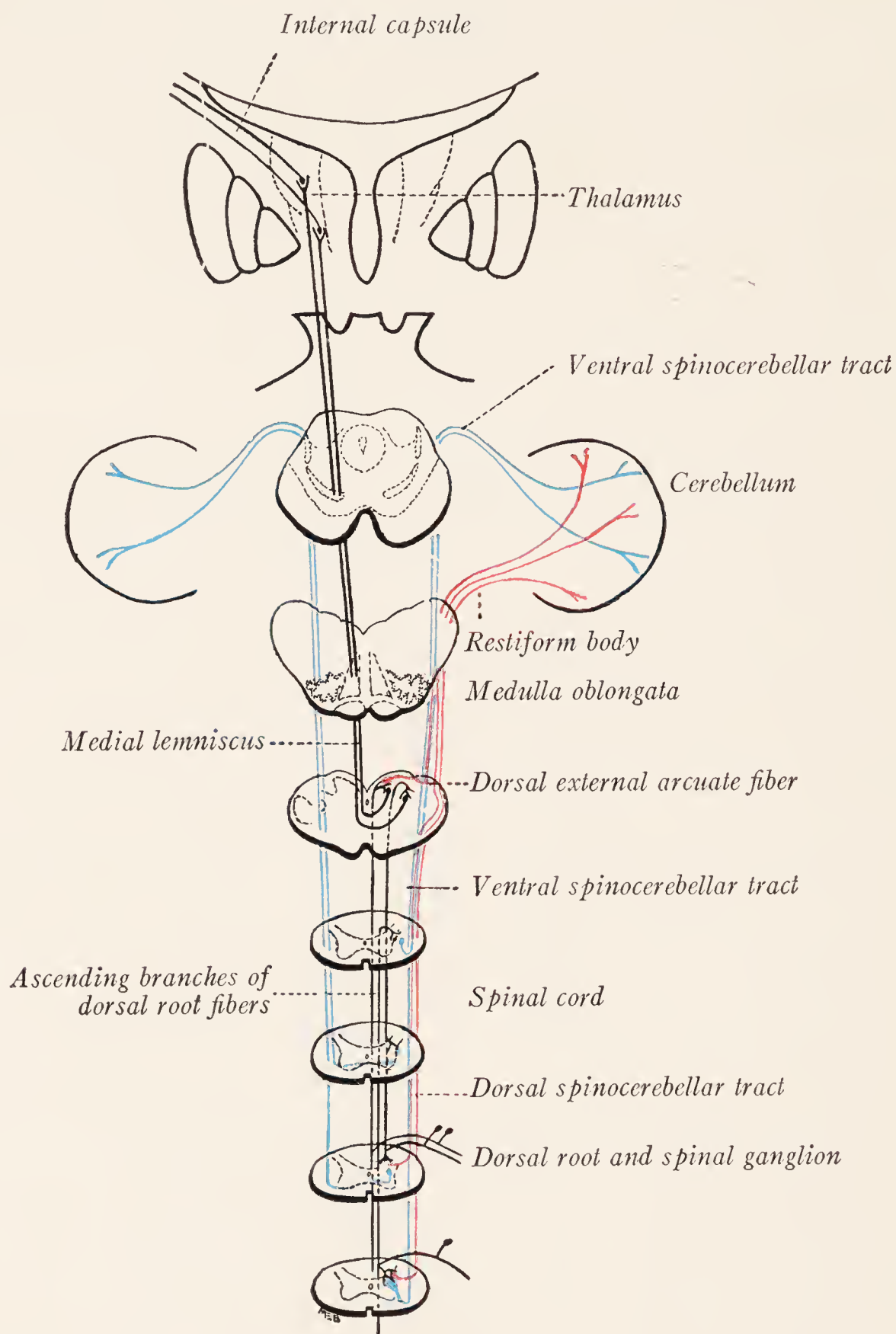

Fig. 235.—The proprioceptive paths.

Neuron I.—From the bipolar cells of the vestibular ganglion (of Scarpa), located within the internal auditory meatus, peripheral processes run to the maculae of the utricle and saccule and to the cristae of the semicircular canals. The central processes are directed through the vestibular nerve toward the floor of the fourth ventricle and divide into ascending and descending branches. While the descending and many of the ascending branches terminate in the

vestibular nuclei, many other ascending branches pass without interruption to end in the cortex of the flocculonodular lobe and the lingula of the cerebellum (Figs. 135, 136).

Neuron II.—Some of the cells situated in the vestibular nuclei send their axons, along with the ascending branches mentioned above in the vestibulo-cerebellar tract, to the cortex of the vermis, and to a less extent to the cortex of the cerebellar hemispheres also.

CHAPTER XX

EFFERENT PATHS AND REFLEX ARCS

THE **motor apparatus** is a complex mechanism into which the pyramidal system enters as a single factor. The primary motor neurons of the brain stem and spinal cord are also under the influence of other motor centers than those found in the cerebral cortex. They receive impulses from the corpora quadrigemina through the tectospinal tract, from the lateral vestibular nucleus by way of the vestibulospinal tract, from the large motor cells of the reticular formation through the reticulospinal path, from the cerebellum, and probably also from the corpus striatum by way of the red nucleus and the rubrospinal fasciculus.

We must not think of the individual parts of this complex mechanism as functioning separately, since each of these motor centers contributes its share to the control of the primary motor neuron, upon which as the "final common path" all these efferent pathways converge. Only by keeping this fact constantly in mind can the motor functions be properly understood. The same idea has been well stated by Walshe (1919): "In stimulation experiments on the motor cortex we see a complex motor mechanism at work under the influence of an abnormally induced, crude form of hyperactivity of the predominant partner in this mechanism. Conversely, after destructive lesions, we observe it at work liberated from the control of this predominant partner and deprived of its actual coöperation."

On the other hand, the grave motor disturbances resulting from lesions in the basal ganglia and especially the corpus striatum with little or no involvement of the corticospinal tracts (paralysis agitans, Auer and McCough, 1916; bilateral athetosis, Cecile Vogt, 1911; and progressive lenticular degeneration, Wilson, 1912, 1914) have called attention to the clinical importance of the corpus striatum and the extrapyramidal motor path (see p. 313). In these diseases voluntary movements are impeded by tremor, rigidity, and athetosis; and in all probability these disturbances arise because the pyramidal system is deprived of the co-operation of one of the subordinate "partners" in the motor combine.

Even after cerebral control has been entirely eliminated in the cat by removal of the cerebral hemispheres, corpus striatum and thalamus, leaving only the hypothalamus and subthalamus in connection with the brain stem, this animal is able to stand and walk. Subordinate motor centers situated in the subthalamus and rostral portion of the mesencephalon play a very important part in the reflexes involved in standing and walking (Hinsey, Ranson, and McNattin, 1930). If all of the brain is removed, many spinal reflexes can still be elicited (Sherring-

ton, 1906); and we know that somewhat similar independent reflex activity may occur in the spinal cord of man after total transverse lesions (Riddoch, 1917).

THE GREAT MOTOR PATH

The great motor path from the cerebral cortex to the skeletal musculature, through which the bodily activities are placed directly under voluntary control, is in man and mammals the dominant factor in the motor mechanism. We have seen that afferent channels from the various exteroceptors reach the cerebral cortex; and that through the correlation of the olfactory, auditory, visual, tactile, thermal, and painful afferent impulses which pour into it, there is built up within the cortex a representation of the outer world and its constantly changing conditions. The responses appropriate to meet the entire situation in which the individual finds himself from moment to moment are in large part at least

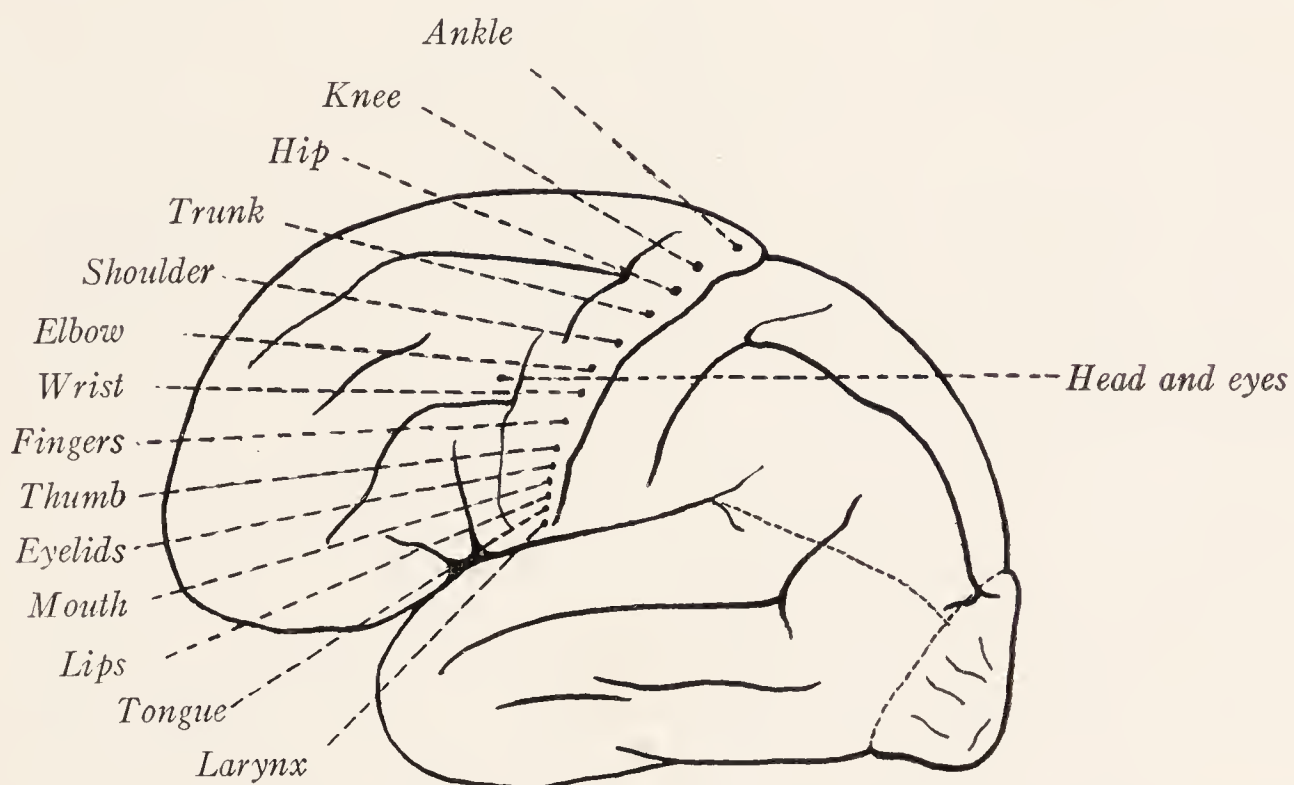

Fig. 236.—Cortical localization upon the lateral aspect of the human cerebral hemisphere.

initiated in the cerebral cortex and are executed through the motor mechanism. In these responses the great motor path is the dominant factor, although other parts of the mechanism are secondarily called into action, especially the proprioceptive reflex arcs, including the coördinating and tonic mechanism of the cerebellum.

This great motor path consists of two-unit chains. The so-called *upper motor neurons* conduct impulses from the motor cortex to the motor nuclei of the cerebral nerves or to the anterior gray columns of the spinal cord; whence the *lower motor neurons*, also known as *primary motor neurons*, relay the impulses to the muscles. It is possible that another and much shorter element is intercalated between the two chief units of this conduction system.

The motor cortex occupies the rostral lip of the central sulcus and the adjacent portion of the anterior central gyrus, extending over the dorsal border of

the hemisphere into the paracentral lobule. Within this area the skeletal musculature is represented in inverted order, that moving the feet near the dorsal border of the hemisphere. The area from which the corticobulbar tract arises is only a small part of the whole, and is situated near the lateral cerebral fissure (the region marked Eyelids, Mouth, Lips, Tongue, Larynx in Fig. 236). From all the rest of the motor cortex arise the fibers of the corticospinal tract.

The motor path for the spinal nerves includes the corticospinal tract and the spinal primary motor neurons.

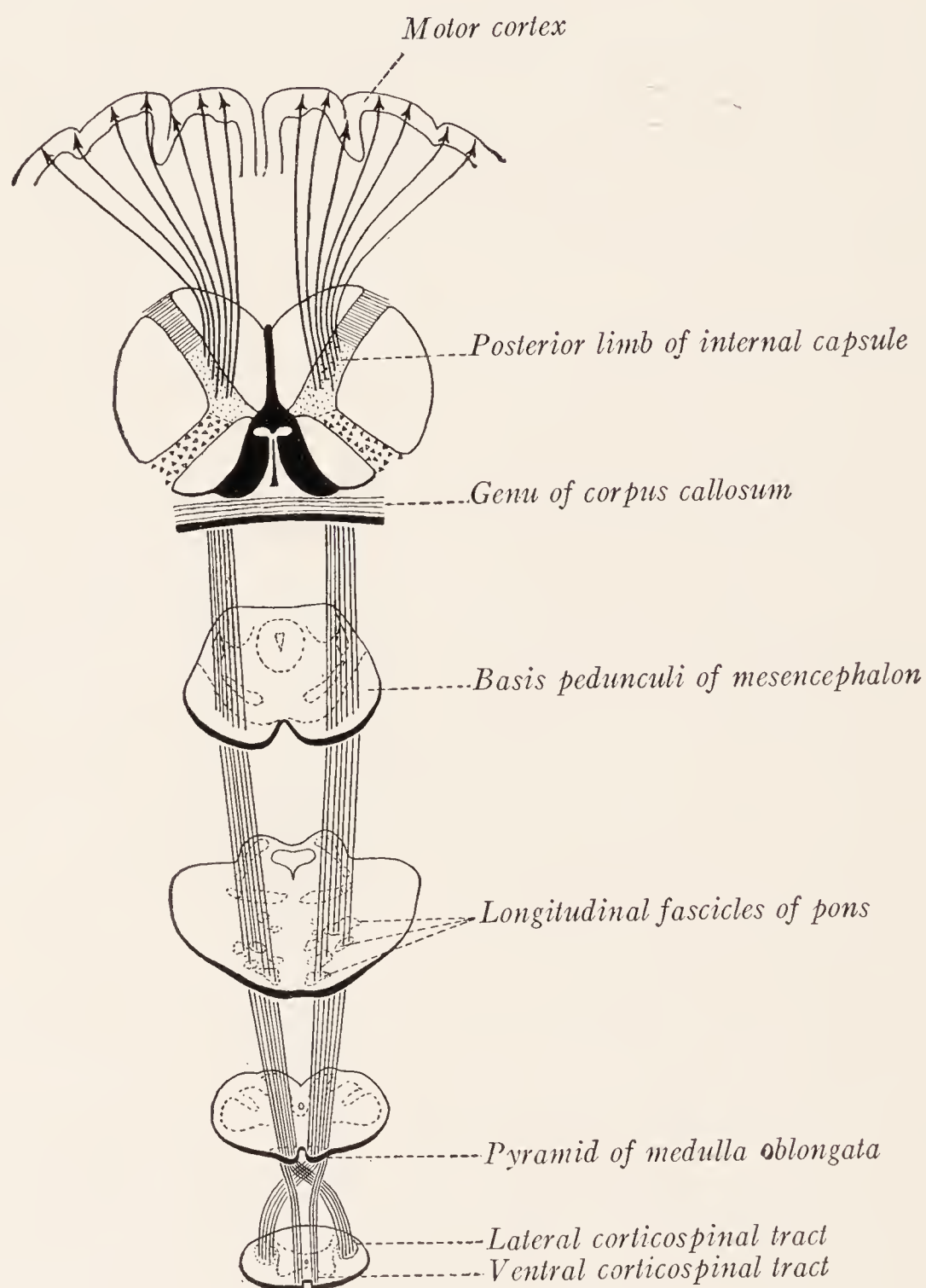

Fig. 237.—The corticospinal path.

Neuron I, or upper motor neuron. The giant pyramidal cells of the motor cortex give rise to the fibers of the corticospinal tract, which is also known as the cerebrospinal fasciculus or pyramidal tract. These fibers traverse the rostral half of the posterior limb of the internal capsule, the intermediate three-fifths of the basis pedunculi, the basilar portion of the pons, and the pyramid of the medulla oblongata, and after undergoing a partial decussation are continued into the spinal cord (Figs. 237, 238). At the pyramidal decussation in the caudal

part of the medulla oblongata the greater part of the tract crosses to the opposite side of the spinal cord and is continued as the lateral corticospinal tract in the lateral funiculus. The smaller part is continued directly into the ventral funiculus of the same side, as the ventral corticospinal tract. The fibers of the ventral tract cross the median plane a few at a time and terminate, as do those of

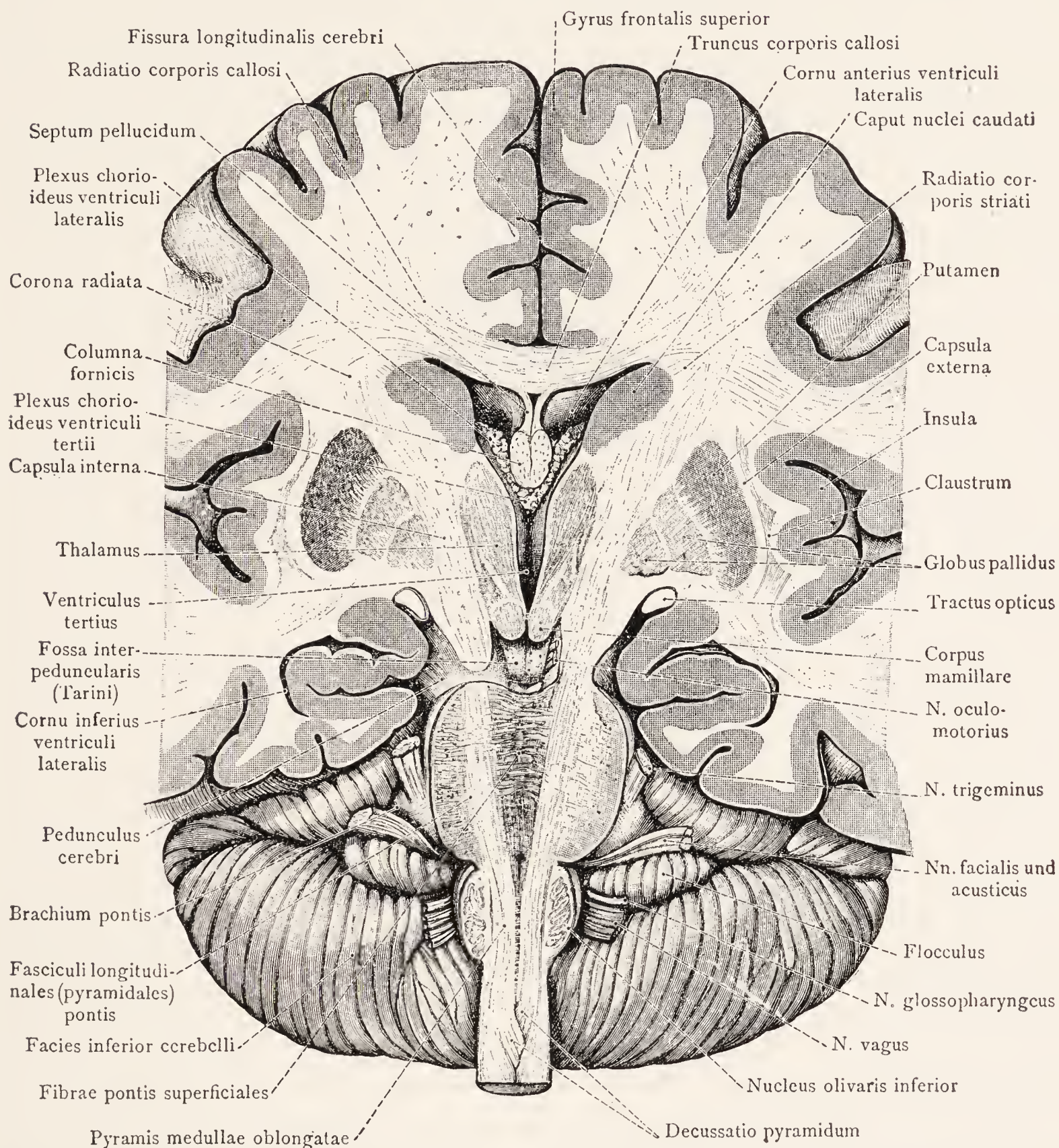

Fig 238.—Section through the brain in the axis of the brain stem, showing the entire extent of the corticospinal tract. (Toldt.)

the lateral tract, directly or indirectly in synaptic relations with the primary motor neurons within the anterior gray column (Fig. 239). The ventral tract is not evident as a well-marked bundle below the level of the midthoracic region.

It has long been known that in the higher mammals the lateral pyramidal tract, although consisting predominatingly of crossed fibers, contains a few homolateral fibers also (Simpson,

1902), and according to the observations of Dejerine (1914) and other investigators this holds true for man. Dejerine speaks of these uncrossed fibers in the lateral corticospinal tract as a third bundle arising out of the motor decussation, and calls it the "homolateral" corticospinal fasciculus.

Neuron II.—The large multipolar cells of the anterior gray column of the spinal cord are the lower or primary motor neurons. They give rise to the motor fibers that leave the spinal cord through the ventral roots to be distributed through the spinal nerves to the skeletal musculature.

The **motor path for the cranial nerves** includes the corticobulbar tract and those fibers of the cranial nerves which innervate striated musculature.

Neuron I, or upper motor neuron. The corticobulbar fibers arise from the giant pyramidal cells of the part of the motor cortex near the lateral fissure.

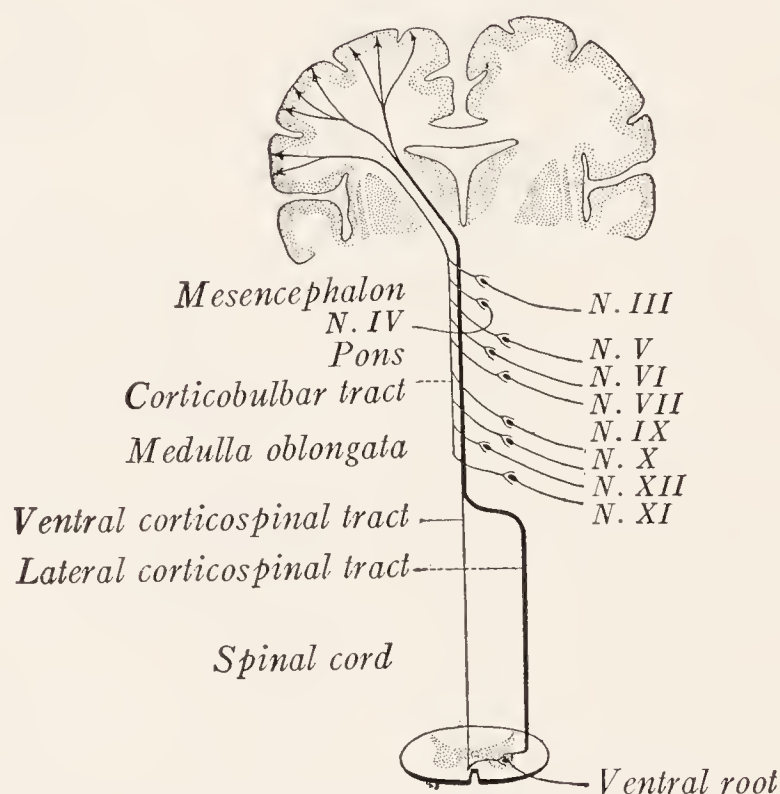

Fig. 239.—The corticobulbar and corticospinal tracts.

These fibers run through the genu of the internal capsule and the basis pedunculi to end, directly or indirectly, in synaptic relation to the primary motor neurons of the somatic motor and special visceral motor nuclei of the brain stem. Before terminating, the majority cross the median plane, but some end in the motor nuclei of the same side (Fig. 239).

Neuron II, lower or primary motor neuron. From the large multipolar cells of the somatic motor and special visceral motor nuclei arise fibers, which run through the cranial nerves to end in striated musculature.

The Corticobulbar Tract.—According to Dejerine (1914), who, because of the careful study which he and his associates have made of this efferent system, is most entitled to speak authoritatively on the subject, the corticobulbar fibers occupy chiefly the medial part of the basis pedunculi and its deeper layer. The fibers separate into two major groups. One part follows the course of the corticospinal tract and descends in the basilar portion of the pons and the pyramids of the medulla oblongata. Another part, which he designates as

the system of *aberrant pyramidal fibers*, detaches itself from the preceding in small bundles at successive levels of the brain stem. These enter the reticular formation and descend within the region occupied by the medial lemniscus, giving off fibers to the motor nuclei of the cranial nerves (Fig. 240). The fibers undergo an incomplete decussation in the raphé and go chiefly to the nuclei of the opposite side. The decussating fibers are grouped in very small bundles, those for a given nucleus crossing at the level of that nucleus. There is great variation in the course of the bundles of aberrant pyramidal fibers in different brains.

The *chief aberrant bundles* which can be traced dorsalward into the reticular formation (indicated in solid red in Fig. 234) are as follows:

1. The aberrant fibers of the peduncle (Fig. 240, *F. A. Pd.*) form two bundles, which have been called by some authors the median and lateral corticobulbar tracts. These

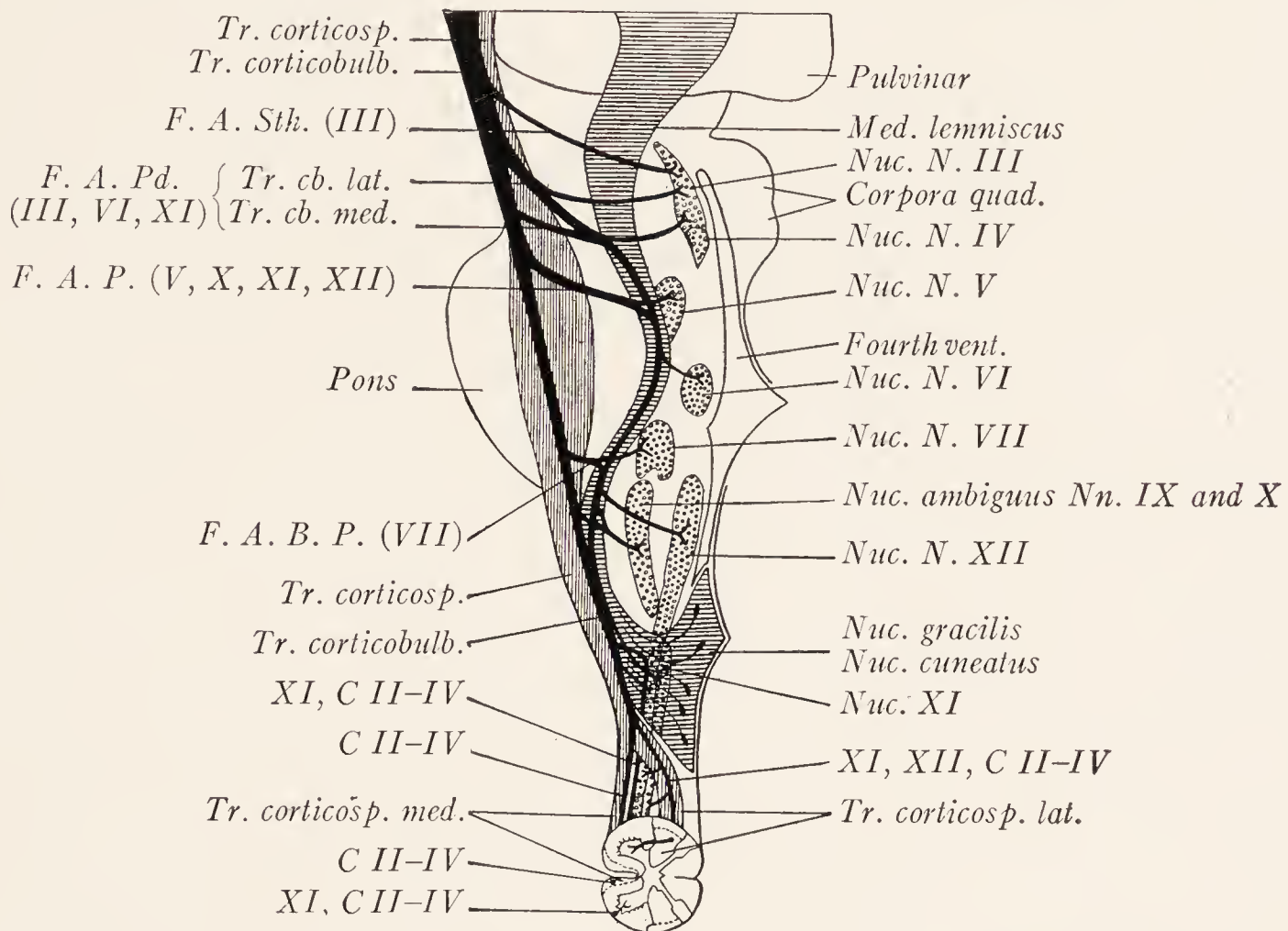

Fig. 240.—The course of the fibers of the corticobulbar tract. Redrawn from Dejerine. Corticobulbar tract, solid black; corticospinal tract, vertical lines; the medial lemniscus, horizontal lines. *F. A. B. P.*, Bulbopontile aberrant fibers; *F. A. P.*, aberrant fibers of the pons; *F. A. Pd.*, aberrant fibers of the peduncle; *F. A. Stk.*, subthalamic aberrant fibers; *Tr. cb. lat.*, tractus corticobulbaris lateralis; *Tr. cb. med.*, tractus corticobulbaris medialis. The Roman numerals indicate the nuclei of the cranial and cervical nerves which are supplied by the various bundles.

descend in the territory of the medial lemniscus (Figs. 234, 240) and give off fibers to the nuclei of the third, sixth, and eleventh cranial nerves. With these two bundles run some fibers destined for the upper cervical segments of the spinal cord. This group of aberrant fibers, therefore, controls the movements of the eyes and the associated movements of the head.

2. The aberrant fibers of the pons (Fig. 240, *F. A. P.*) which join the preceding in the medial lemniscus run to the motor nuclei of the trigeminal and hypoglossal nerves and to the nucleus ambiguus.

3. The bulbopontile aberrant fibers (Fig. 240, *F. A. B. P.*) leave the main trunk of the pyramidal system near the level of the sulcus between the pons and medulla. They reinforce the preceding groups, supply the motor nucleus of the facial nerve, and send fibers to the nucleus ambiguus and to that of the hypoglossal nerve.

These facts are of the greatest importance for the clinical neurologist. Lesions restricted to the basilar portion of the pons are likely to destroy at the same time the corticospinal fibers and those of the corticobulbar tract which end in the facial nucleus. A lesion confined to the reticular formation and involving the medial lemniscus may, according to its level, sever the corticobulbar fibers for the motor nuclei of the eye-muscle nerves or those for the motor nuclei of the trigeminal, accessory, and hypoglossal nerves without involvement of the corticospinal tracts. Conjugate deviation of the head and eyes, not often seen as a result of damage to the basilar portion of the pons, may result from tegmental lesions involving the aberrant fibers of the peduncle.

The *physiologic* and *clinical significance* of the course of the corticospinal and corticobulbar tracts is obvious. It is because of the decussation of these fibers that the muscular contractions produced by cortical stimulation occur chiefly on the opposite side of the body, and that the paralyses resulting from lesions in the pyramidal system above the decussation are contralateral. If the lower motor neuron is injured, the associated muscle atrophies and a flaccid paralysis results. Injury to the upper motor neuron, on the other hand, leads to a loss of function without atrophy, but rather with an increased tonicity of the affected muscle, *i. e.*, to a spastic paralysis. By means of such differential characteristics as these it is possible to tell which of the two links in the motor chain has been broken.

In order to understand the combination of symptoms, which result from damage to the motor path at different levels, it is necessary to have in mind the topography of its constituent parts. Some of these relations are indicated in Fig. 241. Since the motor cortex is spread out over a rather extensive area, it is usually not entirely destroyed by injury or disease. A restricted cortical lesion may cause a *monoplegia*, *i. e.*, paralysis of a single part, such as the arm or leg (Fig. 241, *A*). But in the internal capsule the motor fibers are grouped within a small area and are frequently all destroyed together. This causes paralysis of the opposite half of the body or *hemiplegia* (Fig. 241, *B*). Damage to the pyramidal system in the cerebral-peduncle, pons, or upper part of the medulla oblongata may also cause hemiplegia; but in such cases those corticobulbar fibers, which leave the main strand of pyramidal fibers above the level of the lesion, may escape injury and the corresponding cranial nerves need not be involved (Fig. 241, *C*). Furthermore, in lesions of the brain stem the motor nucleus or emergent fibers of one of the cranial nerves may be destroyed along with the pyramidal fibers, in which case there would result a paralysis of the muscles supplied by that nerve as well as a paralysis of the opposite half of the body below that level—a *crossed paralysis* (Fig. 241, *C*). While damage to the spinal cord may affect only one lateral half and cause a homolateral paralysis below the lesion (Fig. 241, *D*), it is common for both lateral halves to be involved and for the resulting paralysis to be bilateral (Fig. 241, *E*).

The Extrapyramidal Motor Paths.—In recent years it has become increasingly evident that the pyramidal system is not the only channel through which volitional impulses are able to reach the primary motor neurons of the brain stem and spinal cord. Rothmann (1907) found that, after section of the lateral corticospinal and the rubrospinal tracts in

monkeys at the level of the third cervical nerve, voluntary movements were lost for a time, but soon reappeared; and he concluded that there must be an extrapyramidal volitional path in the ventral funiculus. Three years later Schäfer (1910) showed that in monkeys the paralysis, which results from section of the pyramids of the medulla oblongata, is not complete and persistent; and he agreed with Rothmann that there must be some other path for volitional impulses. He believes that this alternative path is formed by descending fibers in the ventral funiculus and in the ventral part of the lateral funiculus, since section of these fibers produces as complete and persistent paralysis in monkeys as does section of the pyramids themselves.

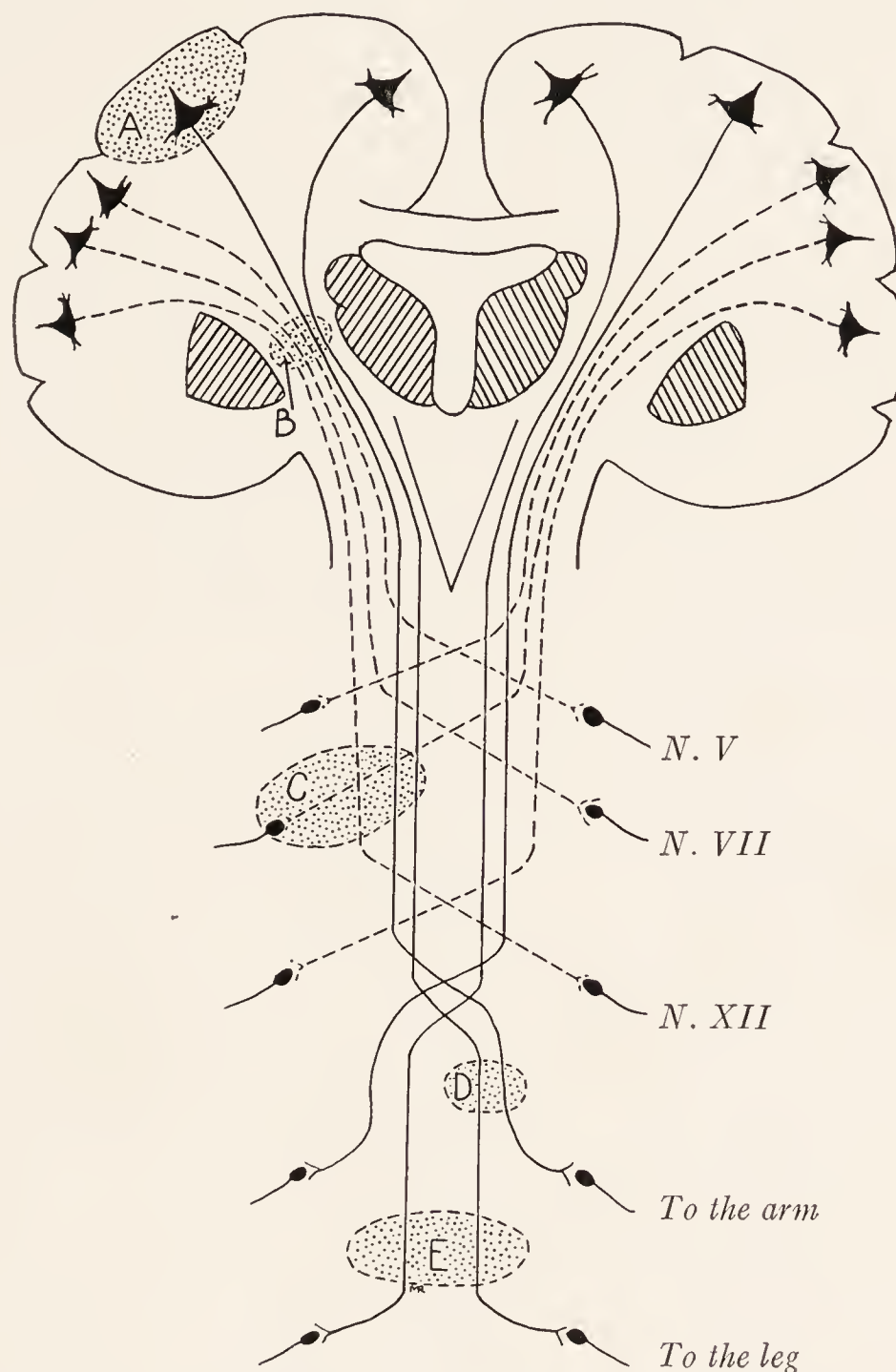

Fig. 241.—Diagram to illustrate the effects of lesions in various parts of the motor path.

The mass movements of the contralateral side of the body, produced by stimulation of cortical areas $6a\beta$, 5 and 22 and of area $6a\alpha$ after removal of area 4 (Fig. 219), are believed to be mediated by extrapyramidal fibers (Foerster, 1936).

A great deal of attention has recently been given by clinical neurologists to the disturbance of voluntary movement by tremor, rigidity, and athetosis, which results from lesions of the corpus striatum. This body seems to contain an important motor center, and according to Wilson (1912 and 1914) it exerts a steadying influence upon voluntary movements. The globus pallidus seems to be connected with the spinal primary motor neurons by way of the striorubral and rubrospinal tracts. It is also possible, especially in view of the important motor functions attributed to the ventrolateral descending tracts of the

spinal cord by Rothmann and Schäfer, that efferent impulses reach the spinal cord from the globus pallidus by way of the substantia nigra over the strionigral, the somewhat hypothetic nigroreticular, and the reticulospinal tracts. It is known that the axons arising in the substantia nigra run into the reticular formation of the mesencephalon, beyond which they cannot be traced (Cajal, 1911). According to Collier and Buzzard (1901) the rubrospinal, vestibulospinal, tectospinal, and reticulospinal tracts probably represent the original paths for impulses from higher to lower parts of the nervous system; and the path from the cerebrum to the spinal cord, at first indirect, has been short-circuited in the mammal through the evolution of the pyramidal system.

When it is remembered that the pyramidal system is a late development, present only in mammals, it does not seem unreasonable to think that some other and older path for volitional impulses may also exist. The globus pallidus, a representative of the primitive corpus striatum of the lower vertebrates, has been called the *paleostriatum* (Elliot Smith, 1919). From this basal nucleus there arises in all vertebrates an important efferent bundle, "the basal forebrain bundle" of Edinger (1887), which is represented in mammals by the *striofugal* fibers of the *ansa lenticularis*. It is clear that this fascicle, which persists throughout the vertebrate series, must subserve important functions; and it is probable that it forms a part of the extrapyramidal motor path.

THE CORTICO-PONTO-CEREBELLAR PATH

The cortico-ponto-cerebellar path is an important descending conduction system which places the cerebellum under the influence of the cerebral cortex.

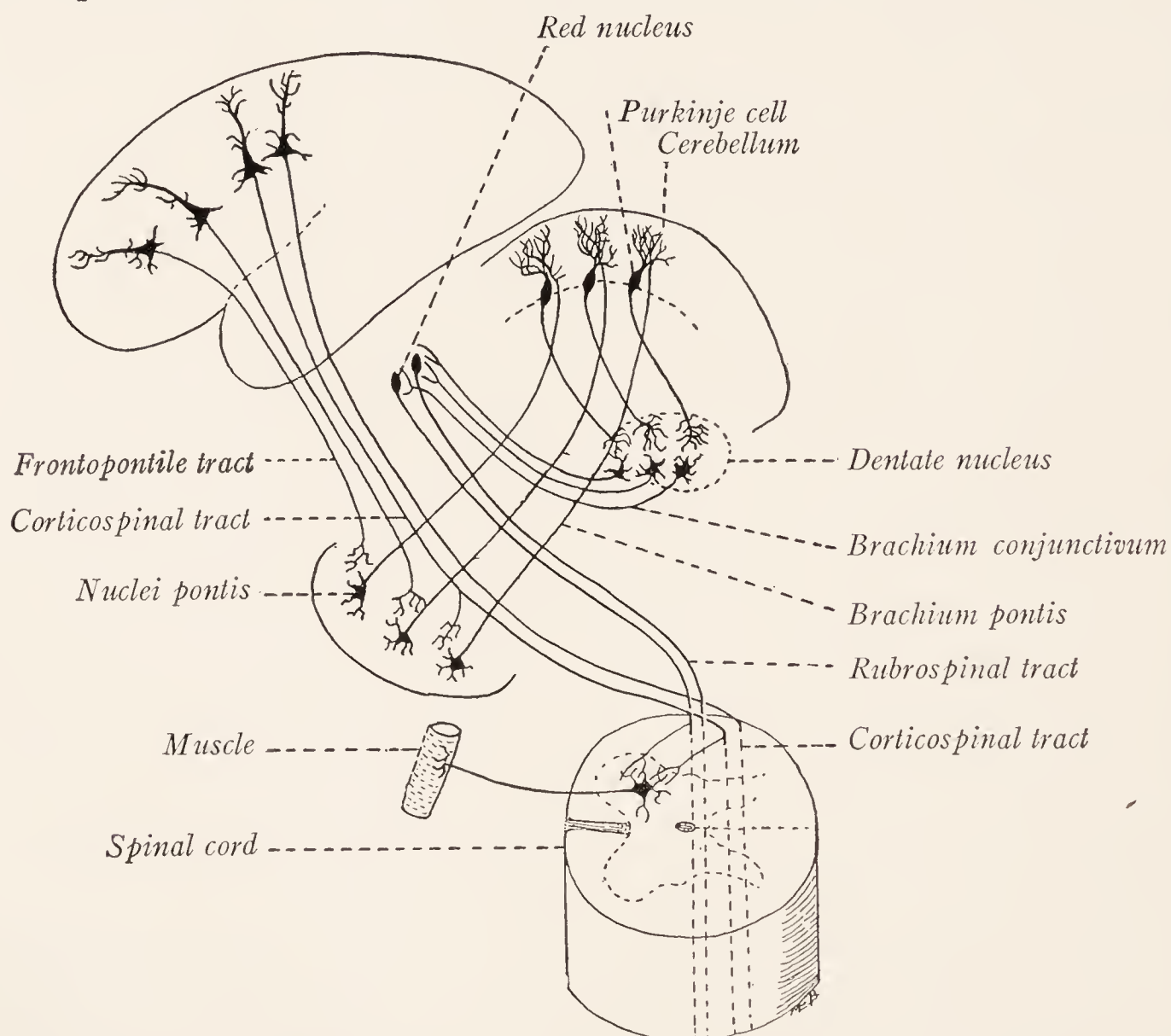

Fig. 242.—The cortico-ponto-cerebellar and cerebello-rubro-spinal paths. (Modified from Cajal.)

Since a part of the corticopontile fibers are collaterals given off to the nuclei of the pons by the corticospinal fibers, and since in many mammals practically all of the corticopontile fibers are represented by such collaterals (Cajal, 1909),

one can scarcely avoid the conclusion that through this system the coördinating and tonic mechanism of the cerebellum is brought into play for the regulation of movements initiated from the cerebral cortex. In this sense the idea of Cajal (1911) that there exists an indirect motor path to the spinal cord through the cerebellum is probably correct (Fig. 242).

Neuron I.—From pyramidal cells in the frontal lobe of the cerebral cortex fibers pass through the anterior limb of the internal capsule and the medial one-fifth of the basis pedunculi; and similar fibers from the temporal lobe descend through the sublenticular part of the internal capsule and the lateral one-fifth of the basis pedunculi. These fibers, together with the corticospinal tract, form the longitudinal fasciculi of the pons; and, along with collaterals from that tract, they end within the nuclei pontis in synaptic relations with the neurons of the second order (Figs. 106, 242).

Neuron II.—Arising from cells in the nuclei pontis, the transverse fibers of the pons cross the median plane and run by way of the brachium pontis and white substance of the cerebellum to the cerebellar cortex of the opposite side.

THE CEREBELLO-RUBRO-SPINAL PATH

The cerebello-rubro-spinal path is the conduction system through which the cerebellum contributes its important share to the control of the primary motor

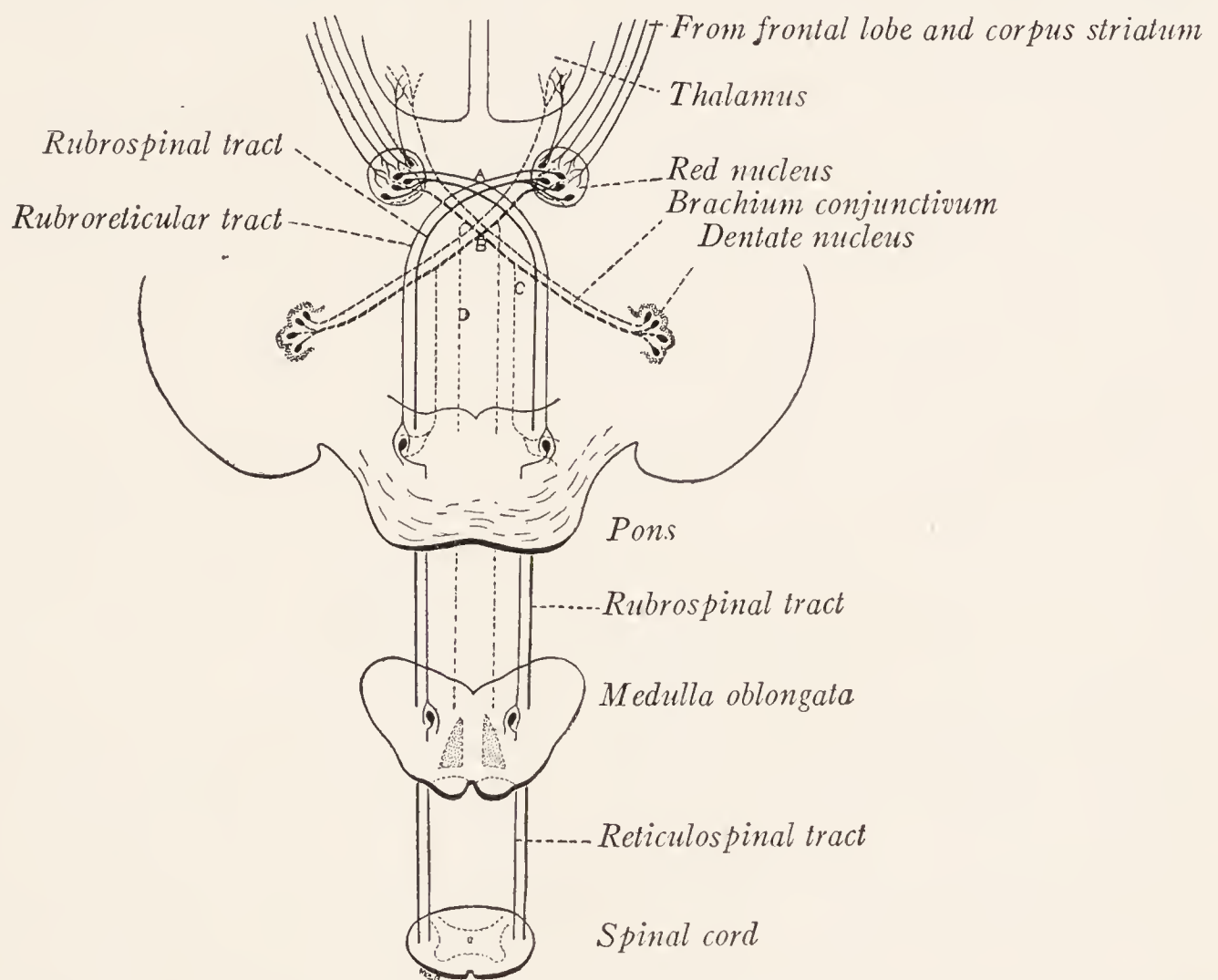

Fig. 243.—Diagram showing the connections of the red nucleus: *A*, Ventral tegmental decussation; *B*, decussation of the brachium conjunctivum; *C* and *D*, descending fibers from brachium conjunctivum, before and after its decussation respectively.

neurons of the spinal cord for the regulation of muscular tone and the production of motor synergy. Other efferent connections of the cerebellum have been discussed on page 199.

Neuron I.—From the Purkinje cells of the cerebellar cortex fibers run to terminate in the central nuclei of the cerebellum, especially the dentate nucleus (Fig. 242).

Neuron II.—Arising chiefly, if not entirely, from the cells of the dentate nucleus, fibers run through the brachium conjunctivum, undergo decussation in the tegmentum of the midbrain ventral to the inferior colliculi, and end in the red nucleus and thalamus (Figs. 242, 243).

Neuron III.—From cells in the red nucleus arise the fibers of the rubrospinal tract, which cross the median plane in the ventral tegmental decussation, and descend through the reticular formation of the brain stem and the lateral funiculus of the spinal cord. Here this tract occupies a position just ventral to the lateral corticospinal tract, and its fibers end in the anterior gray column in relation to the primary motor neurons.

IMPORTANT REFLEX ARCS

We have considered the afferent paths leading to the cerebral cortex and to the cerebellum as well as the efferent channels which conduct impulses from these centers to the skeletal musculature. But there are many paths by which impulses may travel more directly from receptor to effector, and these are known as reflex arcs. It will be worth while to review briefly a few of the more important of these rather direct receptor to effector circuits.

Reflex Arcs of the Spinal Cord.—Neuron I.—Primary sensory neurons, with cell bodies in the spinal ganglia, convey impulses from the sensory endings to the spinal cord, then along the ascending and descending branches resulting from the bifurcation of the dorsal root fibers within the cord, and along the collaterals of these branches to the primary motor neurons, either directly or through an intercalated central unit (Figs. 32, 67, 68).

Neuron II.—The central neurons have their cell bodies in the posterior gray column and may belong to Golgi's Type II, having short axons restricted to the gray matter; or their axons may be long, running through the fasciculi proprii to the ventral horn cells at other levels of the cord. Some of these central axons cross the median plane in the anterior commissure.

Neuron III.—Primary motor neurons, with cell bodies in the anterior gray column, send their axons through the ventral roots and spinal nerves to the skeletal musculature. Or in the case of visceral reflexes, the motor neuron has its cell body located in the intermediolateral cell column, and its axon runs as a preganglionic fiber to a sympathetic ganglion, whence the impulses are relayed by a fourth or postganglionic neuron to involuntary muscle or glandular tissue.

The reflex paths of the cranial nerves are similarly constituted, except that rarely if ever do the sensory fibers form synapses directly with the motor cells. The central neuron, which has its cell located in the sensory nucleus of a given nerve, sends its axon through the reticular formation to the motor nucleus of

the same or of some other nerve (Figs. 92, 111). Two of the reflex circuits connected with the vestibular nerve require special attention.

Vestibular Reflex Arc through the Medial Longitudinal Bundle.—**Neuron I.**—The bipolar cells of the vestibular ganglion in the internal auditory meatus send peripheral processes to the cristæ of the semicircular canals and maculæ of the saccule and utricle. Their central processes run through the vestibular nerve to the vestibular nuclei (Figs. 135, 244).

Neuron II.—Cells in the medial, spinal, and superior vestibular nuclei send their axons into the medial longitudinal fasciculus of the same or the opposite

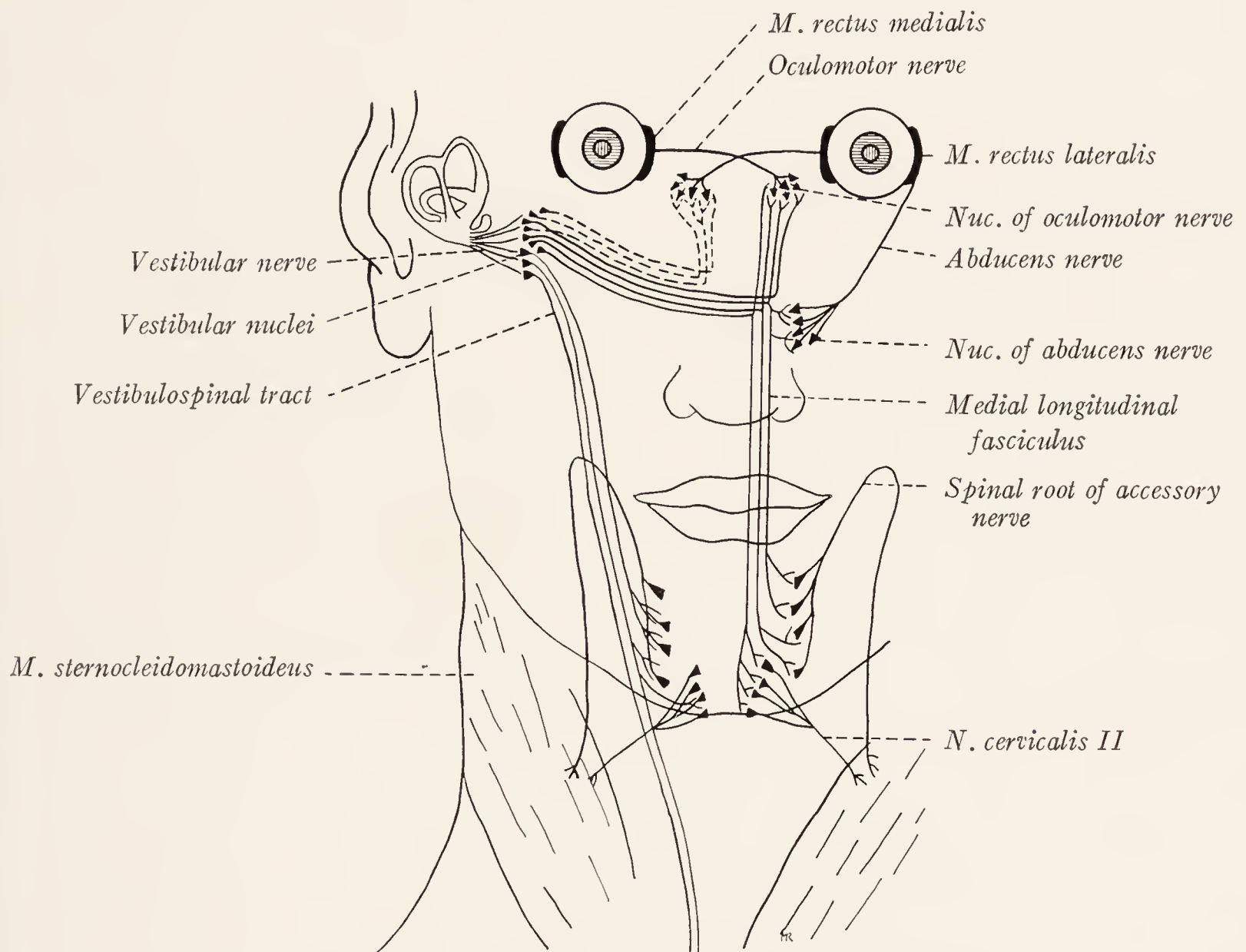

Fig. 244.—Vestibular reflex arcs. (Modified after Edinger.)

side, within which they run giving off branches to the nuclei of the oculomotor, trochlear, and abducens nerves and to the motor cells of the cervical portion of the spinal cord (Fig. 244).

Neuron III.—Primary motor neurons of the oculomotor, trochlear, abducens, accessory, and cervical spinal nerves send their axons to the muscles that move the head and eyes.

This arc is concerned with the reflex regulation of the combined movements of the head and eyes in response to the vestibular stimulation which results from every movement and change of posture of the head. Strong stimulation of the semicircular canals, vestibular nerve, or Deiters' nucleus causes an oscillatory

side-to-side movement of the eyes, known as nystagmus, a reflex response of an abnormal character mediated through this arc (Wilson and Pike, 1915).

A *vestibulospinal reflex arc* is established between the vestibular sense organs and the skeletal musculature and consists of the following parts: the vestibular nerve; the vestibulospinal tract, which has its origin in the lateral vestibular nucleus, and descends in the ventral funiculus of the same side of the spinal cord; and the primary motor neurons of the spinal cord (Fig. 244).

The afferent impulses reaching the medulla oblongata by way of the *vagus* give rise to a great variety of reflexes. While these are for the most part purely visceral, a few are executed by the somatic musculature and should receive attention at this point.

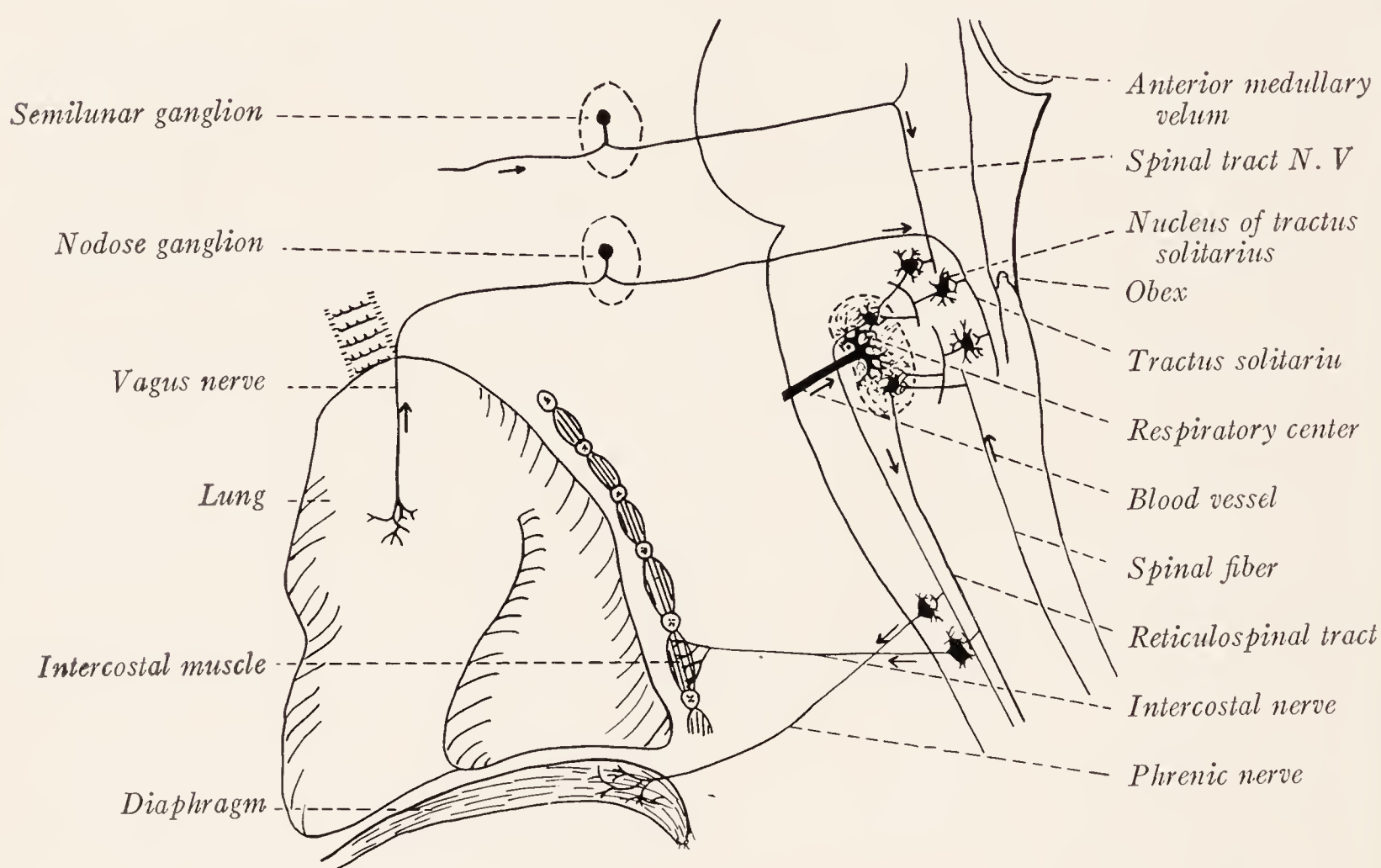

Fig. 245.—Reflex mechanism of respiration.

The Respiratory Reflex Mechanism.—The normal respiratory rhythm is controlled by afferent impulses coming from the lungs along the vagus and from the thoracic wall along spinal nerves. The respiratory center lies in the reticular formation of the middle one-third of the medulla; and the efferent path is formed by reticulo-spinal fibers and the primary motor neurons innervating the diaphragm and intercostal muscles (Fig. 245). The pathways for the ascending afferent impulses from the spinal nerves are complex but are represented in the diagram by a single ascending fiber. Impulses from the vagus travel along the tractus solitarius and, by way of secondary fibers arising in the nucleus of the tractus solitarius, into the reticular formation (Gesell, Bricker and Magee, 1936). The respiratory center is also under the influence of impulses

coming from many other sources especially from the fifth and ninth cranial nerves, from the hypothalamus and from the cerebral cortex. The degree of aëration of the blood also influences its activity.

The **reflex mechanism for vomiting and coughing** is illustrated in Fig. 246. As the result of an irritation of the stomach, gall-bladder or duodenum, a wave of excitation travels along the afferent fibers of the vagus nerve and the tractus solitarius. After passing through synapses in the nucleus of that tract and probably through other synapses in the reticular formation, the impulses travel down the spinal cord to the primary motor neurons which give rise to the fibers

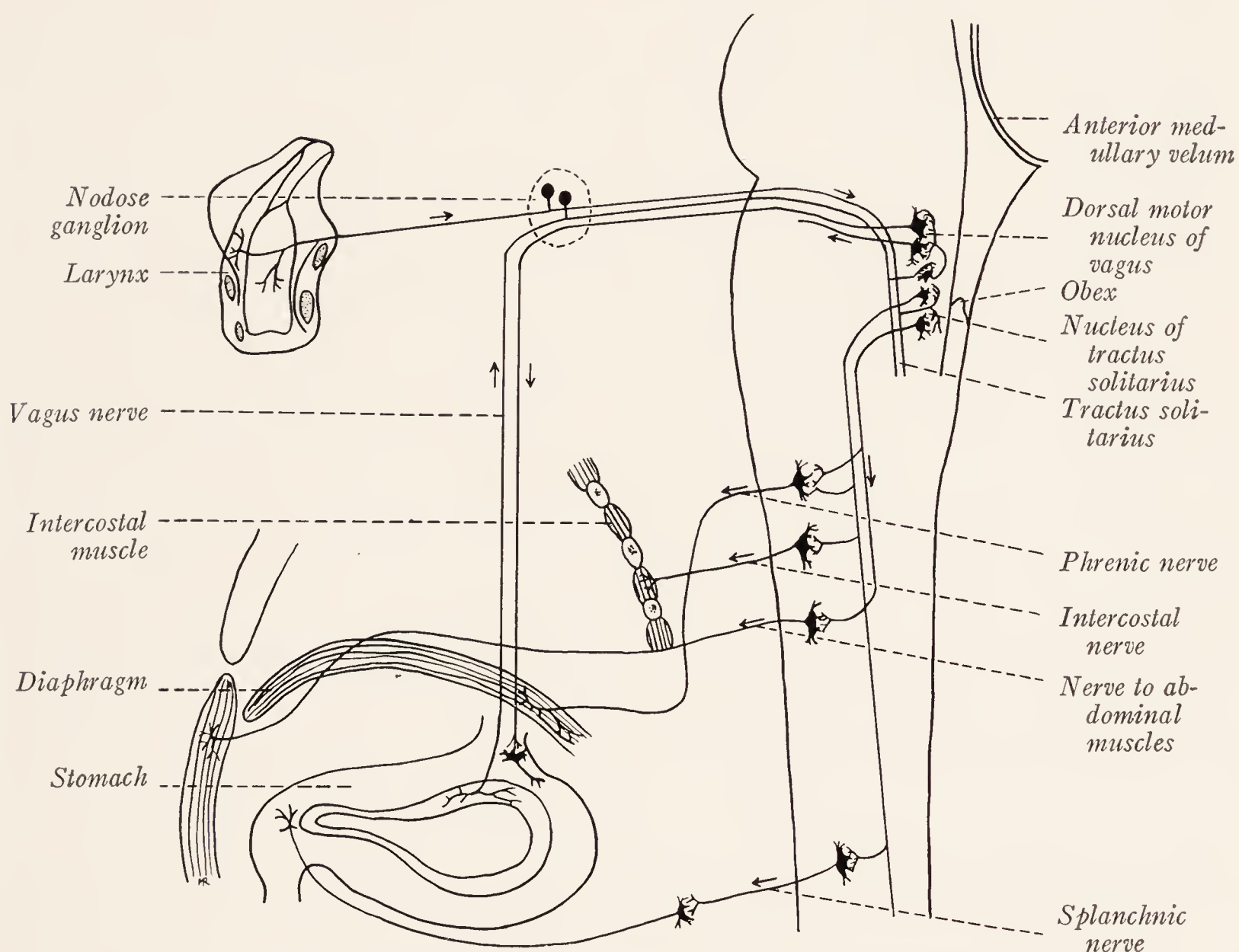

Fig. 246.—Reflex mechanism of coughing and vomiting.

innervating the diaphragm and abdominal muscles. At the same time the musculature, surrounding the cardiac orifice of the stomach, relaxes due to inhibitory impulses reaching the cardia from the dorsal motor nucleus of the vagus over the visceral efferent fibers of that nerve and an intercalated post-ganglionic neuron. Closure of the pylorus is caused by impulses leaving the spinal cord over the splanchnic nerves.

A similar neural circuit is probably responsible for reflex coughing. From the irritated respiratory mucous membrane, as, for example, of the larynx, the disturbance is propagated along the afferent fibers of the vagus, through the nucleus of the tractus solitarius and the descending fibers arising in it to the

spinal primary motor neurons, which innervate the diaphragm and the intercostal and abdominal muscles.

The **corpora quadrigemina** are important reflex centers. The path for *reflexes in response to sound* begins in the spiral organ of Corti and follows the cochlear nerve and its central connections, including the lateral lemniscus, to the inferior colliculus of the opposite side, and to a less extent of the same side also. Thence the path follows the tectospinal and tectobulbar tracts to the primary motor neurons of the cerebrospinal nerves. The *visual reflex arc* begins in the retina, follows the optic nerve and optic tract with partial decussation in the chiasma, to the superior colliculus of the corpora quadrigemina; thence it is continued by way of the tectospinal and tectobulbar paths to the primary motor neurons of the cerebrospinal nerves (Fig. 161).

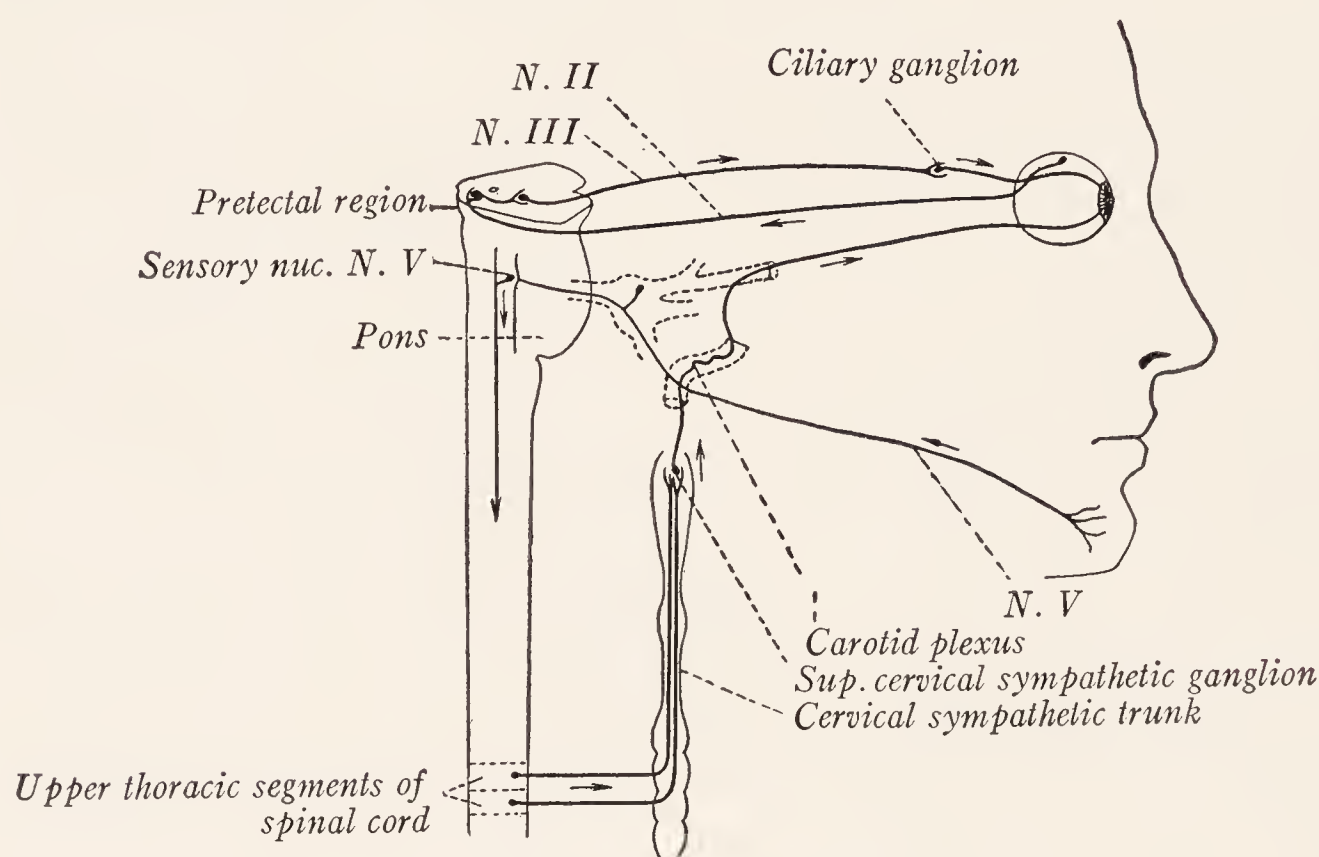

Fig. 247.—Pupillary reflex arcs.

Pupillary Reactions.—The iris is innervated by two sets of sympathetic nerve-fibers derived from the ciliary and the superior cervical sympathetic ganglia, respectively. Impulses reaching the iris through the latter ganglion induce dilatation of the pupil; those through the ciliary ganglion cause constriction. The latter reaction always accompanies accommodation. When vision is focused on a near object, contraction of the ciliary muscle results in accommodation; and at the same time contraction of the two internal rectus muscles brings about a convergence of the visual axes. These two movements are always associated with a third, the contraction of the sphincter pupillæ. In addition to this constriction of the pupil, which accompanies accommodation, two other pupillary reactions require attention (Fig. 247).

The Pupillary Reflex (Light Reflex).—When light impinges on the retina there results a contraction of the sphincter pupillæ and a corresponding constriction of the pupil. The reflex circuit, which is traversed by the impulses bringing

about this reaction, begins in the retina and includes the following elements: the fibers of the optic nerve and tract, with a partial decussation in the optic chiasma; synapses in the pretectal region, the zone of transition between the thalamus and superior colliculus; fibers arising in the pretectal region and, after a partial crossing in the posterior commissure, arching ventrally around the gray matter surrounding the rostral end of the cerebral aqueduct to end in the nucleus of Edinger-Westphal (visceral efferent portion of the oculomotor nucleus); the visceral efferent fibers of the oculomotor nerve, ending in the ciliary ganglion; and the postganglionic fibers extending from the ciliary ganglion to the iris.

In *tabes dorsalis* the reaction of the pupil to light is lost while the reaction to accommodation remains unimpaired. This condition is known as the Argyll Robertson pupil. Wilkinson (1927) has suggested that the contraction of the pupil during accommodation is really associated with the accompanying convergence and is a reflex initiated through the proprioceptive endings in the extrinsic muscles of the eye. An Argyll Robertson pupil is produced by a lesion interrupting the afferent limb of the arc for the pupillary reflex to light while the optic fibers ending in the lateral geniculate body remain intact (Fig. 247). Such a lesion does not affect the pathways involved in the reaction of accommodation.

The *pupillary-skin reflex* is a dilatation of the pupil following scratching of the skin of the cheek or chin. This is but one example of the fact that dilatation of the pupil can be induced by the stimulation of many sensory nerves and constantly occurs in severe pain. The path includes the following parts: the fibers of these sensory nerves and their central connections in the brain stem and spinal cord; preganglionic visceral efferent fibers, which arise from the cells of the intermediolateral column of the spinal cord and run through the upper white rami and the sympathetic trunk to the superior cervical sympathetic ganglion; and postganglionic fibers, which arise in that ganglion and run through the plexus on the internal carotid artery to end in the iris (Fig. 247).

We have in the case of the pupillary reactions an illustration of the double and antagonistic innervation, which, as we shall see in the next chapter, is a rather characteristic feature of the autonomic nervous system.

CHAPTER XXI

THE SYMPATHETIC NERVOUS SYSTEM

THE *sympathetic nervous system* is an aggregation of ganglia, nerves, and plexuses, through which the viscera, glands, heart, and blood vessels, as well as

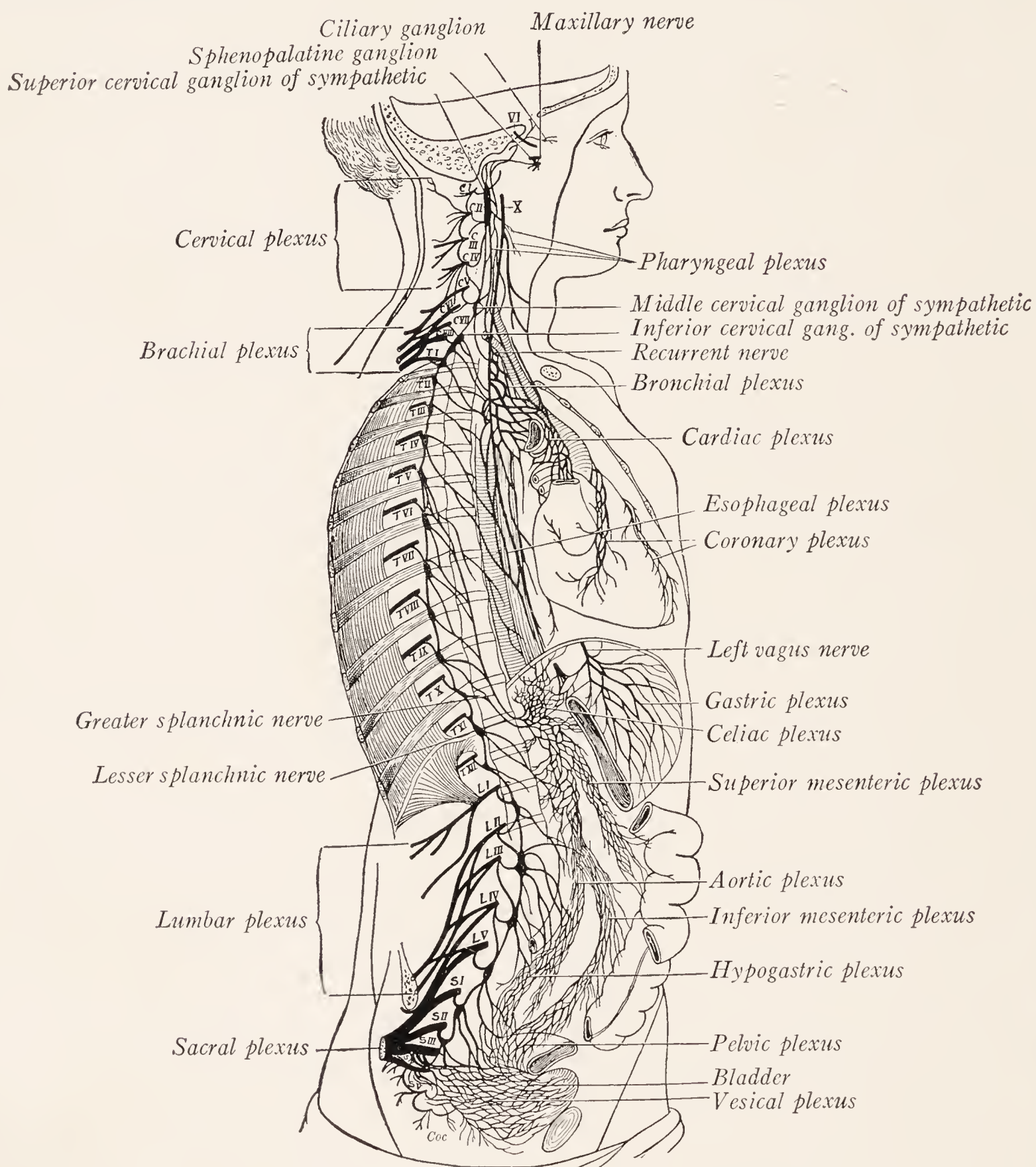

Fig. 248.—The sympathetic nervous system. (Schwalbe, Herrick.)

smooth muscle in other situations, receive their innervation. As illustrated in Fig. 248 it is widely distributed over the body, especially in the head and neck and in the thoracic and abdominal cavities. It must not be too sharply de-

limited from the cerebrospinal nervous system, since it contains great numbers of fibers which run to and from the brain and spinal cord. For example, the vagus nerve contains many fibers which are distributed through the thoracic and abdominal sympathetic plexuses for the innervation of the viscera. In the same way the spinal nerves are connected by communicating branches or *rami communicantes* with the sympathetic trunks.

The *sympathetic trunks* are two nerve cords which extend vertically through the neck, thorax, and abdomen, one on each side of the vertebral column (Fig. 248). Each trunk is composed of a series of ganglia arranged in linear order and bound together by short nerve strands. Every spinal nerve is connected with the sympathetic trunk of its own side by one or more *gray rami communicantes* through which it receives fibers from the sympathetic trunk. Fibers reach this trunk from the thoracic and upper lumbar nerves by way of the *white rami communicantes* (Fig. 257). The sympathetic trunk also gives off branches which enter into the formation of the nerve plexuses which are associated with the larger arteries. The largest of these plexuses is the celiac, which is associated with the upper portion of the abdominal aorta and its branches. In this plexus and located in close relation to the abdominal aorta are the celiac, mesenteric, and aorticorenal ganglia, all of which are in man grouped in a pair of large irregular masses designated as the *celiac ganglia* and placed one on either side of the celiac artery (Fig. 257). The *sympathetic ganglia* may be grouped into three series as follows: (1) the ganglia of the sympathetic trunk, arranged in linear order along each side of the vertebral column and joined together by short nerve strands to form the two sympathetic trunks; (2) collateral ganglia, arranged about the aorta and including the celiac and mesenteric ganglia; and (3) terminal ganglia, located close to or within the structures which they innervate. As examples of the latter group there may be mentioned the ciliary and cardiac ganglia and the small groups of nerve-cells in the myenteric and submucous plexuses (Fig. 257).

FUNDAMENTAL FACTS CONCERNING VISCERAL INNERVATION

General visceral afferent fibers are found in the ninth and tenth cranial nerves and in many of the spinal nerves, especially in those associated with the white rami (thoracic and upper lumbar nerves) and in the second, third, and fourth sacral nerves. These afferent fibers take origin from cells in the cerebrospinal ganglia (Fig. 249). From these ganglia the fibers run through the corresponding cerebrospinal nerves to the sympathetic nervous system, through which they pass without interruption in any of its ganglia to end in the viscera. These fibers are of all sizes, including large and small myelinated fibers and many which are unmyelinated (Chase and Ranson, 1914; Ranson and Billingsley, 1918).

The afferent impulses mediated by these fibers serve to initiate visceral reflexes, and for the most part remain at a subconscious level. Such general visceral sensations as we do experience are vague and poorly localized. Tactile

sensibility is entirely lacking in the viscera and thermal sensibility almost so, although sensations of heat and cold may be experienced when very warm or cold substances enter the stomach or colon (Carlson and Braafladt, 1915). Pain cannot be produced by pinching or cutting the thoracic or abdominal viscera. Acute visceral pain may, however, be caused by disease, as in the passage of a stone along the ureter.

Visceral Efferent Neurons.—The general visceral efferent fibers of the cerebrospinal nerves take origin from cells located within the cerebrospinal axis. They do not run without interruption to the structures which they innervate; instead, they always terminate in sympathetic ganglia, whence the impulses, which they carry, are relayed to their destination by neurons of a second order

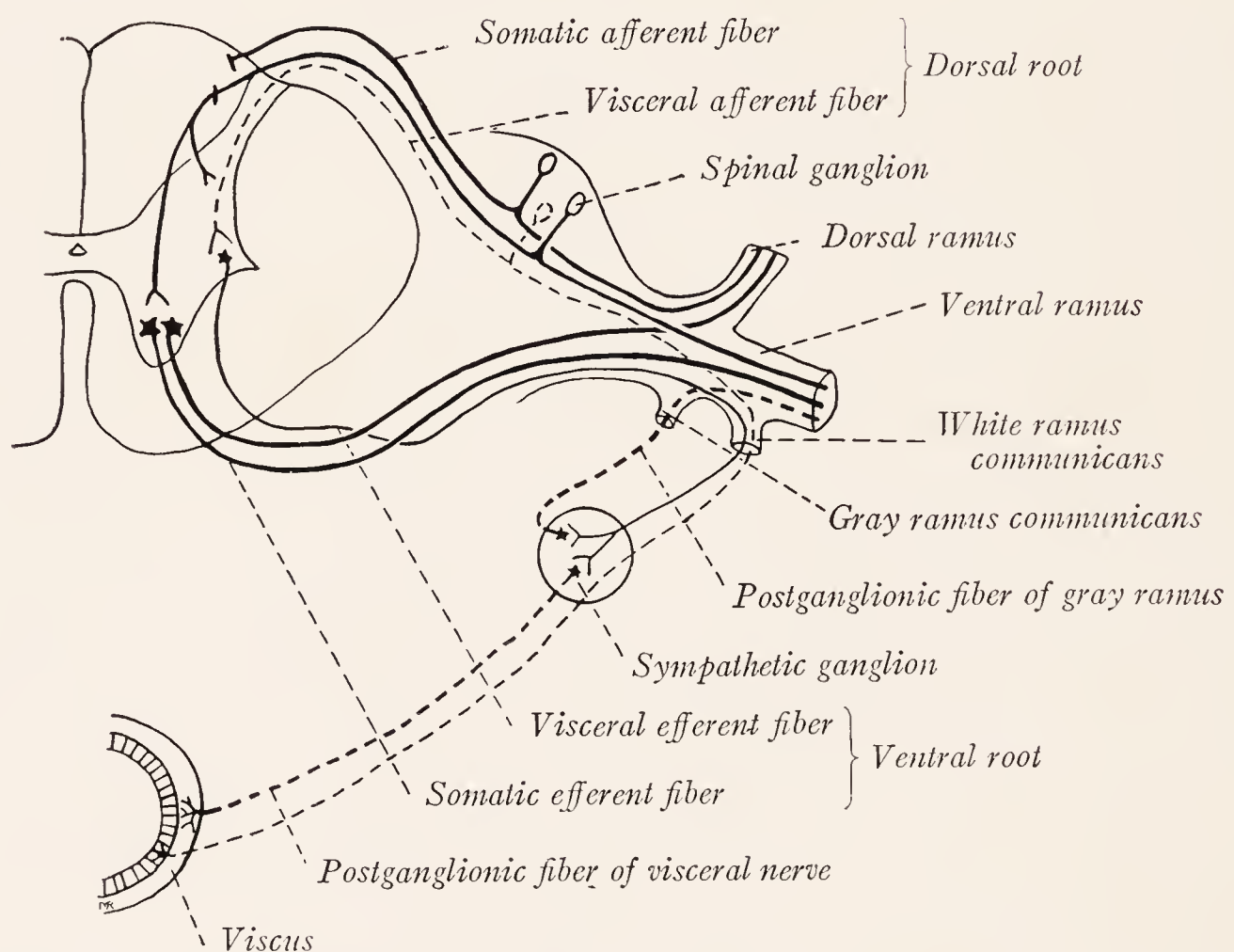

Fig. 249.—Diagrammatic section through a spinal nerve and the spinal cord in the thoracic region to illustrate the chief functional types of peripheral nerve-fibers.

(Fig. 249). This important information we owe to Langley (1900 and 1903), who showed that the injection of proper doses of nicotine into rabbits prevents the passage of impulses through the sympathetic ganglia, although an undiminished reaction may be obtained by stimulation of the more peripheral sympathetic nerves. By a long series of experiments Langley has shown that there are always two and probably never more than two neurons concerned in the conduction of an impulse from the central nervous system to smooth muscle or glandular tissue. The neurons of the first order in this series are designated as *preganglionic*, those of the second order as *postganglionic*, with reference to the relation which they bear to the ganglion containing their synapse.

Preganglionic neurons have their cell bodies located in the visceral efferent

column of the cerebrospinal axis. The cells of this series are smaller than those of the somatic motor column and contain less massive Nissl granules. From these cells arise the fine myelinated visceral efferent fibers which run through the cerebrospinal nerves to the sympathetic nervous system and terminate in the sympathetic ganglia (Fig. 249).

Postganglionic neurons have their cell bodies located in the sympathetic ganglia. In fact, these cells with their dendritic ramifications and the terminal branches of the preganglionic fibers synaptically related to them are the essential elements in the sympathetic ganglia. Their axons for the most part remain unmyelinated and run as Remak's fibers through the sympathetic nerves and plexuses, to end in relation with involuntary muscle or glandular tissue. A very few postganglionic fibers acquire delicate myelin sheaths.

Three streams of preganglionic fibers leave the cerebrospinal axis (Fig. 250). The *cranial stream* includes the general visceral efferent fibers of the oculomotor, facial, glossopharyngeal, vagus, and accessory nerves. These fibers end in the terminal ganglia, already mentioned, which are located close to or within the organ which they innervate. In the cervical nerves there are no visceral efferent fibers, the cranial stream being separated from the next by a rather wide gap. The *thoracolumbar stream* includes the fibers which arise from the cells of the intermediolateral column of the spinal cord and make their exit through the thoracic and first four lumbar nerves (Langley, 1892; Müller, 1909). After leaving the spinal nerves by way of the white rami they enter the sympathetic nervous system and terminate in the ganglia of the sympathetic trunk or in the celiac and associated collateral ganglia (Fig. 250). The *sacral stream* includes the visceral efferent fibers of the second, third, and fourth sacral nerves. These arise from cells in the lateral column of gray matter in the sacral portion of the spinal cord and run through the visceral branch of the third sacral and a similar branch from either the second or fourth sacral nerves. These fibers end in the ganglia of the pelvic sympathetic plexuses.

The Autonomic Nervous System.—For many reasons it is convenient to have a name which will designate the sum total of all general visceral efferent neurons, both preganglionic and postganglionic, whether associated with the cerebral or spinal nerves. For this purpose the term “autonomic nervous system” is in general use. It designates that *functional* division of the nervous system which supplies the glands, heart, and smooth musculature with their *efferent* innervation (Fig. 250). It is important to bear in mind that this is a functional and not an anatomic division of the nervous system, that it includes only efferent elements, and that the preganglionic neurons lie in part within the cerebrospinal nervous system. The terminal portions of the preganglionic fibers and the postganglionic neurons are located in the sympathetic system. According to the origin of the preganglionic fibers, we may recognize the following three subdivisions of the autonomic system: (1) the *cranial autonomic system*, whose preganglionic fibers make their exit by way of the third, seventh, ninth, tenth,

and eleventh cranial nerves; (2) the *thoracicolumbar autonomic system*, whose pre-ganglionic fibers make their exit by way of the thoracic and upper lumbar spinal

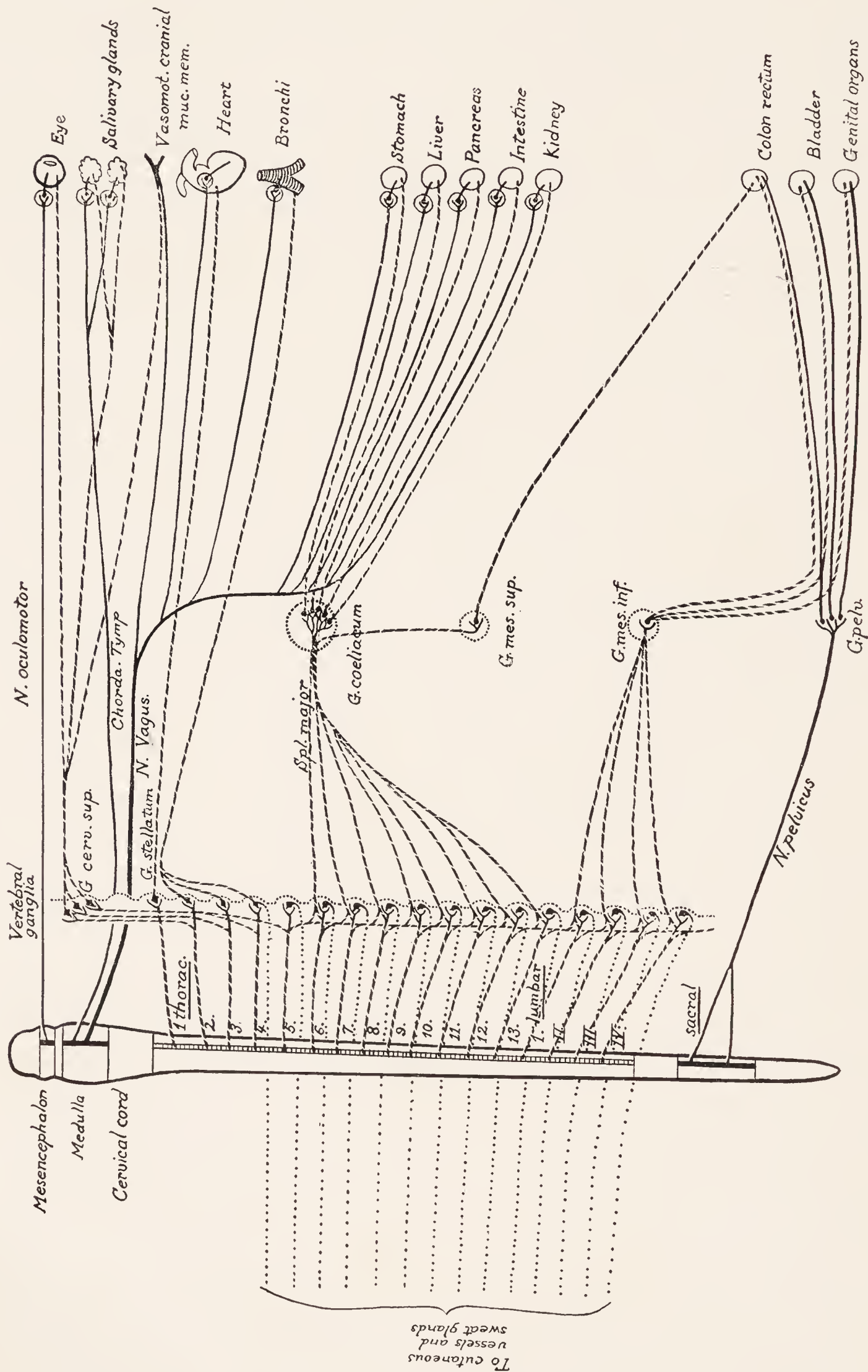

Fig. 250.—Diagram of the autonomic nervous system: Solid black, the craniosacral subdivision of the autonomic system; dash and stipple, the thoracolumbar subdivision. (Modified from Meyer and Gottlieb.)

nerves; and (3) the *sacral autonomic system*, whose preganglionic fibers run in the visceral rami of the second, third, and fourth sacral nerves (Fig. 250).

The fibers of the thoracolumbar stream run by way of the white rami to the sympathetic trunk, while the fibers of the cranial and sacral streams make no connection with that trunk, but run directly to the sympathetic plexuses. And while most of the thoracolumbar preganglionic fibers terminate in the ganglia of the trunk, those of cranial and sacral origin end in the terminal ganglia. In these two respects the cranial and sacral streams agree with each other and differ from the thoracolumbar outflow. Also in their response to certain drugs, like atropin and adrenalin, the two former agree with each other and differ from the latter. It is, therefore, desirable to group the cranial and sacral systems together as the *craniosacral autonomic system*. This has been called by many physiologists the parasympathetic system. It stands in contrast to the *thoracolumbar autonomic system* to which many physiologists have unfortunately applied the name "sympathetic system." The importance of recognizing these two principal subdivisions is further emphasized by the fact that most of the structures innervated by the autonomic system receive a double nerve supply and are supplied with fibers from both subdivisions. The thoracolumbar fibers are accompanied in most peripheral plexuses by craniosacral fibers of opposite function so that the analysis of these plexuses is greatly facilitated by subdividing the autonomic system in this way.

Visceral Reflexes.—The purely local reactions, which occur in the gut wall after section of all of the nerves leading to the gastrointestinal tract, are known as *myenteric reflexes* and depend upon a mechanism entirely contained within the enteric wall. With this exception the evidence strongly indicates that all visceral reflex arcs pass through the cerebrospinal axis (Fig. 249). In such an arc there are at least three neurons: (1) visceral afferent, (2) preganglionic visceral efferent and (3) postganglionic visceral efferent neurons (Bolton, Williams and Carmichael, 1937).

STRUCTURE OF THE SYMPATHETIC GANGLIA

The **nerve-cells of the sympathetic ganglia** are almost all multipolar, but there are also a few that are unipolar or bipolar. Each cell is surrounded by a nucleated membranous capsule. Some of the dendrites ramify beneath this capsule and are designated as intracapsular. Others pierce the capsule, run long distances through the ganglia, and are known as extracapsular dendrites.

Intracapsular dendrites are numerous in the sympathetic ganglia of man, but rare in those of mammals (Marinesco, 1906; Cajal, 1911; Michailow, 1911; Ranson and Billingsley, 1918). Beneath the capsule these dendrites may form an open network more or less uniformly distributed around the cell (Fig. 251, C), or they may be grouped on one side of the cell, causing a localized bulging in the capsule (Fig. 251, A, a). Such a localized mass of subcapsular dendrites with interlacing branches is known as a *glomerulus*. Following Cajal's classification we may distinguish four types of glomeruli according to the number of neurons whose dendrites enter into their formation: namely, unicellular (Fig.

251, *A, a*), bicellular, tricellular (Fig. 251, *B*), and multicellular glomeruli. Short intracapsular dendrites with swollen ends are sometimes present in the sympathetic ganglia of mammals (Fig. 252, *A*).

Extracapsular dendrites pierce the capsule, run for longer or shorter distances among the cells, and help to form an intercellular plexus of dendritic and axonic ramifications (Fig. 251, *A*).

These dendrites may end in a variety of ways. Some of these types of endings may be enumerated as follows: (1) brush-like endings (Fig. 252, *A*); (2) plate-like or bulbous

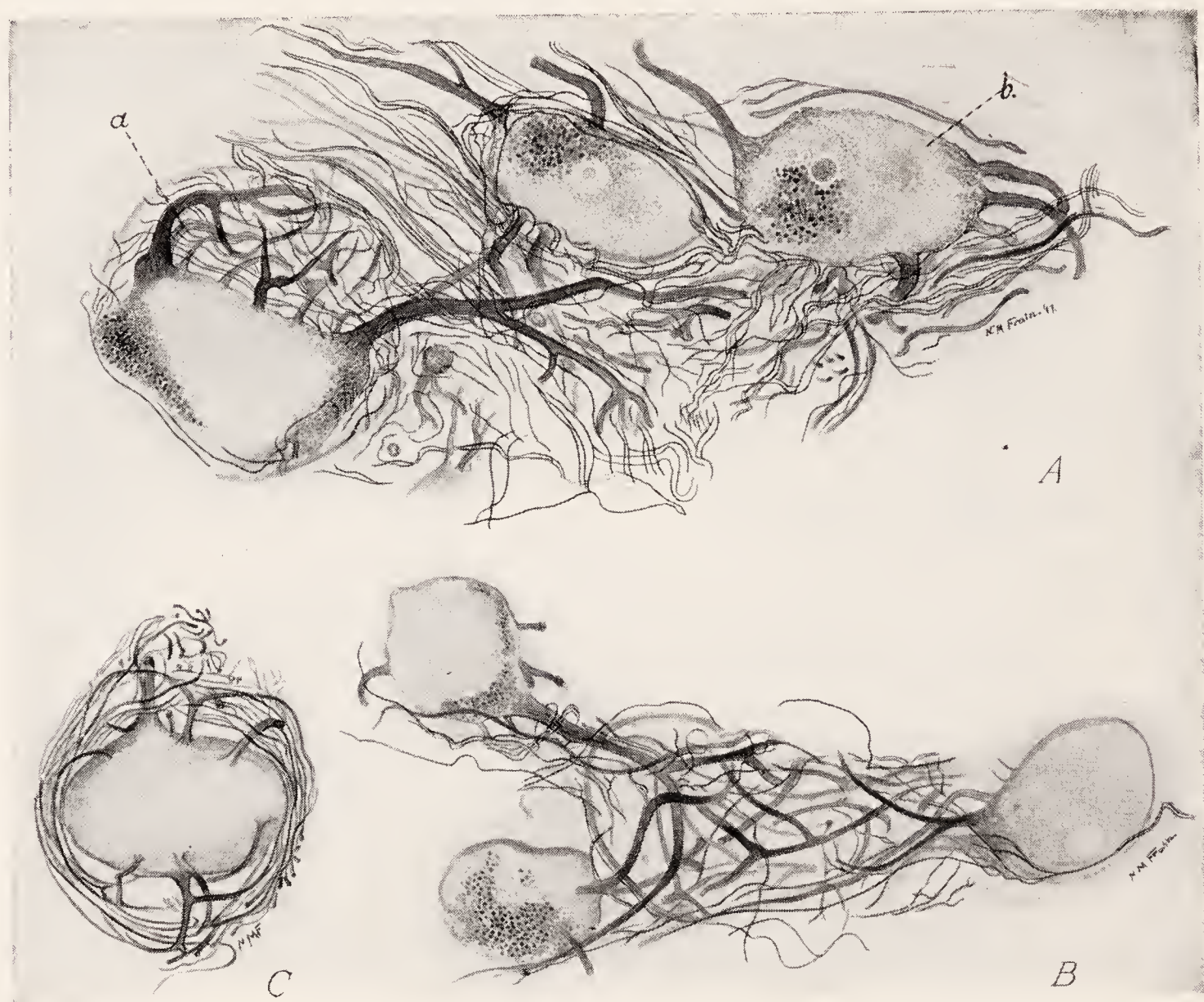

Fig. 251.—Neurons from the human superior cervical sympathetic ganglion (pyridine-silver method): *A*, Three nerve cells and the intercellular plexus: *a*, unicellular glomerulus; *b*, neuron with extracapsular dendrites. *B*, Tricellular glomerulus. *C*, Neuron surrounded by subcapsular dendrites.

terminals applied against the outer surface of the capsule of another cell (Fig. 252, *B, C*); (3) interlacing branches, which form a plexus upon the outer surface of the capsule of an adjacent cell (Fig. 252, *D*).

Dogiel (1896) thought that the cells possessing the longest dendrites were sensory, but Cajal (1911) could find no evidence for this, and was unable to trace any of them from the ganglia and associated nerves to the viscera. Carpenter and Conel (1914), using the size and arrangement of the Nissl granules as a criterion, were able to find only one cell type in the sympathetic ganglia, and concluded that these ganglia do not contain sensory nerve-cells.

The **axons of sympathetic ganglion cells** are usually unmyelinated, but a few of them acquire thin myelin sheaths. They are the postganglionic fibers which

relay the visceral efferent impulses to the innervated tissue. According to Cajal (1911), whose anatomic studies are in accord with the physiologic experiments of Langley, the axons of the cells in the ganglia of the sympathetic trunk dispose themselves in one of the three following ways: (1) Usually they run transversely to the long axis of the ganglion to enter a gray ramus. (2) The

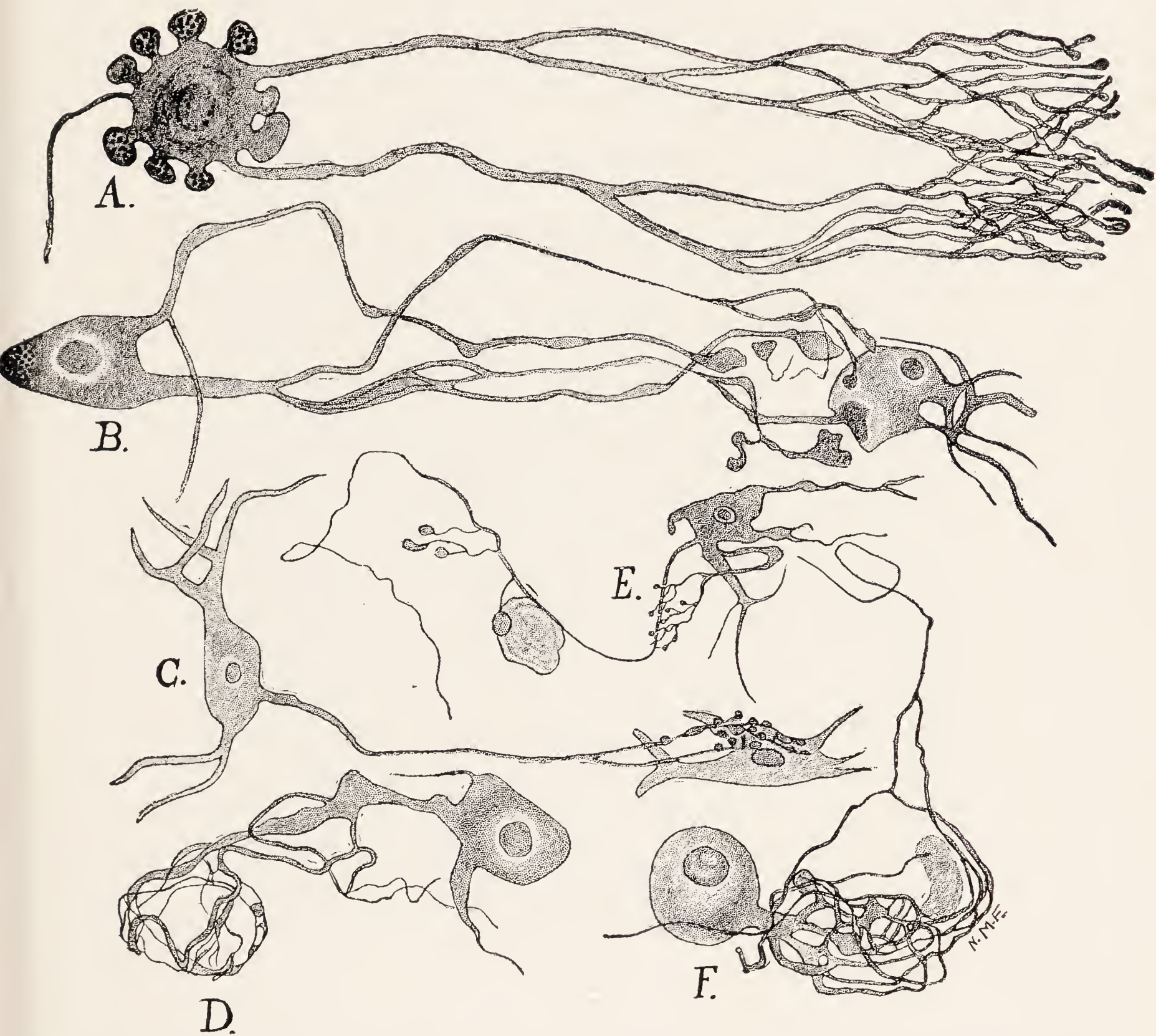

Fig. 252.—Sympathetic ganglion cells showing various types of dendrites. Redrawn from Michailow. Methylene-blue stain. *A*, From superior mesenteric ganglion, horse; *B*, from celiac ganglion, horse; *C*, from stellate ganglion, horse; *D*, from superior cervical ganglion, dog; *E*, celiac ganglion, horse; *F*, superior cervical ganglion, dog.

axons may run through a connecting nerve trunk into another ganglion. He was not able to say whether these axons only run through the second ganglion or whether they make connections with its cells. In the chick embryo he at one time described collaterals coming from those longitudinal fibers of the ganglia, which take origin in neighboring ganglia. Later, however, he was

inclined to doubt this observation, and thought it likely that these collaterals all come from fibers that have entered the sympathetic trunk through white rami at other levels. (3) In some cases the axons, arising from cells in the ganglia of the sympathetic trunk, run toward the neighboring arteries in the visceral nerves.

There is no anatomic evidence worth mentioning in favor of the existence of association neurons, uniting one sympathetic ganglion with another or one group of cells with another within such a ganglion. But there is strong physiologic evidence against the existence of



Fig. 253.—Neurons and intercellular plexus from the superior cervical sympathetic ganglion of a dog (pyridine-silver method).

such association neurons (Langley, 1900 and 1904); and Johnson (1918) has shown that none are present in the sympathetic trunk of the frog.

Termination of the Preganglionic Fibers.—The spaces among the cells of a sympathetic ganglion are occupied by a rich *intercellular plexus* of dendritic branches and fine axons (Figs. 251, A; 253). The fine axons represent the ramifications of preganglionic fibers and they degenerate when the connection between the ganglion and the central nervous system is severed (Ranson and Billingsley, 1918). Similar fibers pierce the capsules surrounding the cells

and intertwine with the intracapsular dendrites. No doubt synaptic relations are established between the axonic and dendritic ramifications in these plexuses.

Another and very characteristic type of synapse is established in the *pericellular plexuses*, formed by the terminal ramifications of preganglionic fibers upon the surface of the cell bodies of postganglionic neurons. Huber (1899) showed that fibers from the white rami branch repeatedly in the sympathetic ganglia and that the branches terminate in subcapsular pericellular plexuses (Figs. 254, 255).

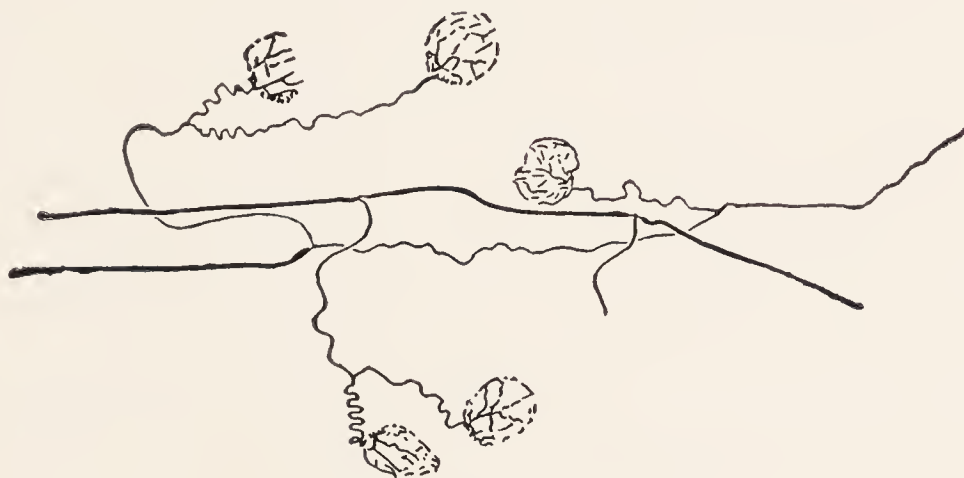

Fig. 254.



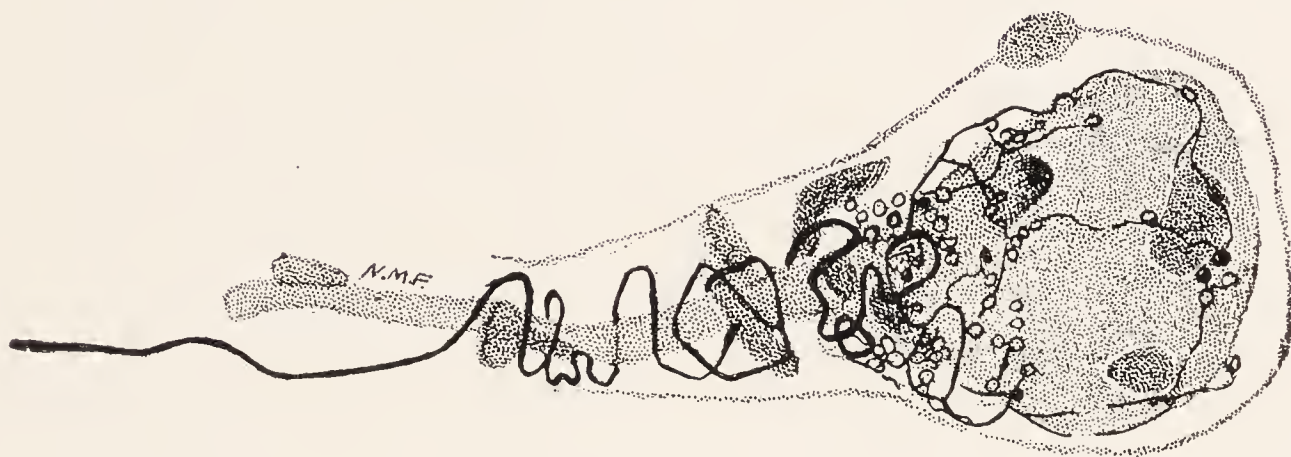

Fig. 255.

Figs. 254 and 255.—Preganglionic fibers and pericellular plexuses of the frog. Fig. 254, Preganglionic fibers, the branches of which form pericellular plexuses; Fig. 255, a unipolar sympathetic ganglion cell in connection with which a preganglionic fiber is terminating. Methylene blue. (Huber.)

In the sympathetic ganglia of the frog the pericellular plexus seems to be the only type of synapse and there is no intercellular plexus. In the mammalian sympathetic ganglion these pericellular plexuses are harder to demonstrate and are probably less numerous, while the intercellular plexus is much in evidence. It is well established that one preganglionic fiber may be synaptically related to several postganglionic neurons, probably in some instances to as many as thirty or more (Ranson and Billingsley, 1918).

COMPOSITION OF SYMPATHETIC NERVES AND PLEXUSES

Some of the sympathetic nerves are as well myelinated as the cerebrospinal nerves and present a white glistening appearance. This is true, for example, of the cervical portion of the sympathetic trunk, the white rami, and the splan-

nic nerves. Such white sympathetic nerves are composed at least in large part of fibers running to and from the central nervous system. Other nerves like the gray rami and branches to the blood vessels are gray, because they are composed chiefly of unmyelinated postganglionic fibers. In preceding paragraphs we have shown that there are probably no association or sensory neurons in the sympathetic ganglia; and, if this be true, there are no axons, arising from such cells, in the sympathetic nerve-trunks and plexuses. These nerves and plexuses are composed of the following three kinds of fibers (Fig. 256): (1) Preganglionic visceral efferent fibers, which are of small size and myelinated, have their cells of origin in the cerebrospinal axis, and terminate in the sympathetic ganglia.

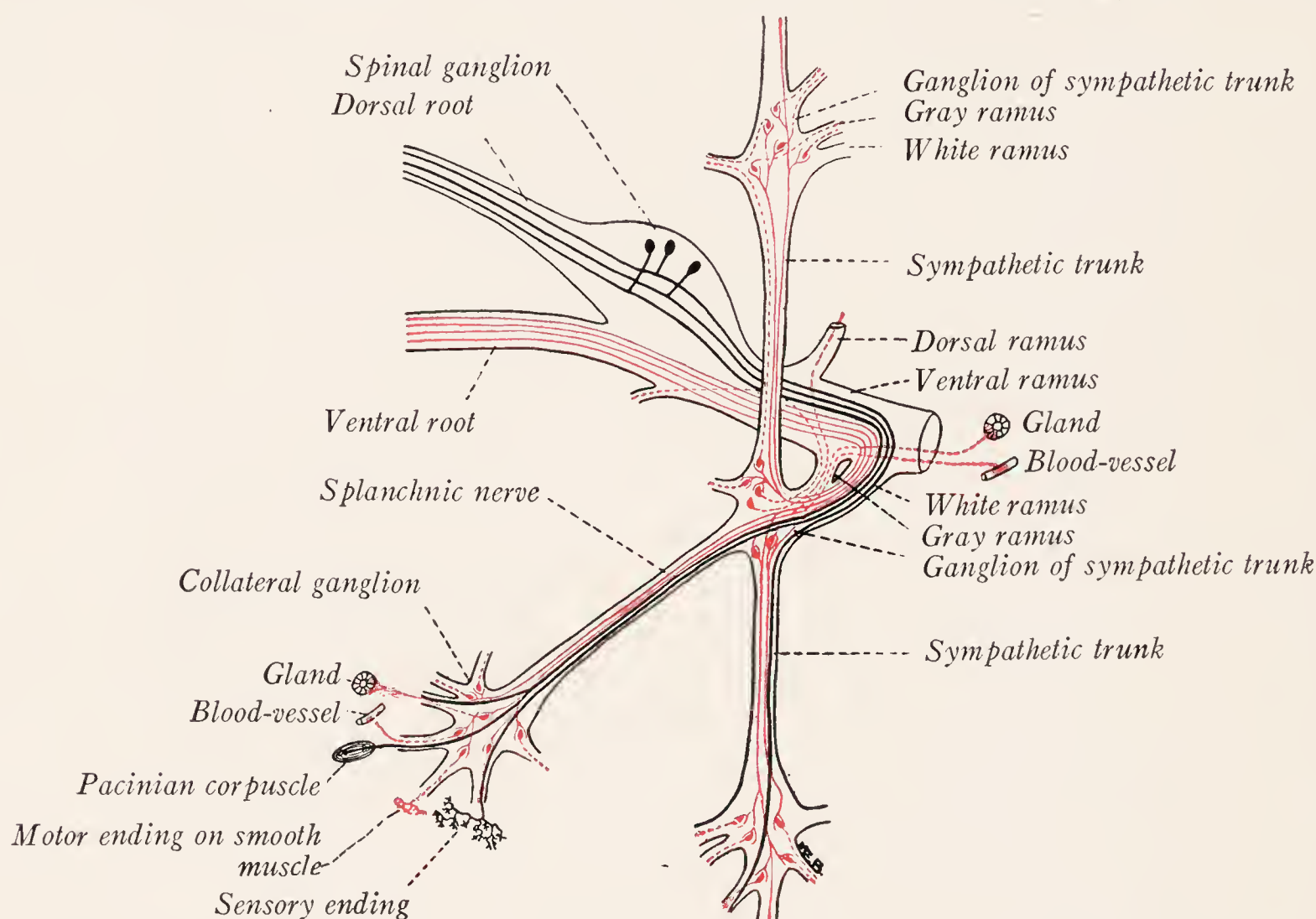

Fig. 256.—Diagram showing the composition of sympathetic nerves. Black lines, visceral afferent fibers; unbroken red lines, preganglionic visceral efferent fibers; dotted red lines, postganglionic visceral efferent fibers.

(2) Postganglionic fibers, which are for the most part unmyelinated, have their cells of origin in the sympathetic ganglia and terminate in involuntary muscle or glandular tissue. (3) Visceral afferent fibers, which include myelinated fibers of all sizes as well as many that are unmyelinated, have their cells of origin in the cerebrospinal ganglia and terminate in the viscera.

ARCHITECTURE OF THE SYMPATHETIC NERVOUS SYSTEM

The **sympathetic trunks** are two ganglionated cords, each of which consists of a series of more or less segmentally arranged ganglia, bound together by ascending and descending nerve fibers and extending from the level of the second

cervical vertebra to the coccyx (Figs. 248, 257). The two trunks are symmetrically placed along the anterolateral aspects of the bodies of the vertebræ. There are 21 or 22 ganglia in each chain; and of these, 3 are associated with the cervical spinal nerves, 10 or 11 with the thoracic, 4 with the lumbar, and 4 with the sacral spinal nerves. The sympathetic trunks are connected with each of the spinal nerves by one or more delicate nerve strands, called *rami communicantes* (Figs. 248, 257). To each spinal nerve there runs a *gray ramus* from the sympathetic trunk. The *white rami*, on the other hand, are more limited in distribution and unite the thoracic and upper four lumbar nerves with the corresponding portion of the sympathetic trunk.

The **white rami** consist of visceral afferent and preganglionic visceral efferent fibers directed from the central into the sympathetic nervous system. They contribute the great majority of the ascending and descending fibers of the sympathetic trunk (Fig. 256). While some of the fibers may terminate in the ganglion with which the white ramus is associated, and others run directly through the trunk into the splanchnic nerves, the majority of the fibers turn either upward or downward in the trunk and run for considerable distances within it (Fig. 250). The fibers from the upper white rami run upward, those from the lower white rami downward, while those from the intermediate rami may run either upward or downward. The cervical portion of the sympathetic trunk consists almost or quite exclusively of ascending fibers, the lumbar and sacral portions of the trunk largely of descending fibers from the white rami. The *afferent fibers* of the white rami merely pass through the trunk and its branches to the viscera. The *preganglionic fibers*, with the exception of those which run out through the splanchnic nerves, end in the ganglia of the trunk. Here they enter into synaptic relations with the postganglionic neurons. The majority of the postganglionic neurons, located in the ganglia of the sympathetic trunk, send their axons into the *gray rami* (Figs. 250, 256).

The **gray rami** are composed of postganglionic fibers directed from the sympathetic trunk into the spinal nerves. These unmyelinated fibers, after joining the spinal nerves, are distributed with them as vasomotor, secretory, and pilomotor fibers to the blood vessels, the sweat glands, and the smooth muscle of the hair follicles. None go to skeletal muscle (Hinsey, 1927; Wilkinson, 1929).

Especially in the cervical region there are other important branches from the sympathetic trunk, which resemble the gray rami in structure and which convey postganglionic fibers to certain of the cranial nerves and to the heart, pharynx, the internal and external carotid and thyroid arteries, and through the plexuses on these arteries to the thyroid gland, salivary glands, eye, and other structures (Figs. 248, 250, 257).

The **cervical portion of the sympathetic trunk** consists of three ganglia bound together by ascending preganglionic fibers from the white rami. In the cat it has been shown to contain few if any sensory or postganglionic fibers. The *superior cervical ganglion* is the largest of the three ganglia and from it there are given off

numerous gray nerve strands. These are all composed of postganglionic fibers which arise in this ganglion. They run to the neighboring cranial and spinal nerves, to which they carry vasomotor, pilomotor, and secretory fibers, and to the heart, pharynx, and the internal and external carotid arteries (Figs. 248, 250, 257). The most important of these branches of the superior cervical ganglion are the three following: (1) The superior cervical cardiac nerve, which runs from the superior cervical ganglion to the cardiac plexus, carries fibers to the heart. (2) The internal carotid nerve runs vertically from the ganglion to the internal carotid artery, about which its fibers form a plexus, known as the internal carotid plexus (Fig. 257). It is by way of this nerve and plexus that the pupillary dilator fibers reach the eye (Fig. 247). (3) The branch of the superior cervical ganglion to the external carotid artery breaks up into a plexus on that artery. A continuation of this plexus extends along the external maxillary artery, and carries secretory fibers to the submaxillary salivary gland.

The middle and inferior cervical sympathetic ganglia are smaller. Among the branches from these ganglia we may mention the gray rami to the adjacent spinal nerves and the middle and inferior cardiac nerves to the cardiac plexus (Figs. 248, 257).

The **thoracic portion of the sympathetic trunk** is connected with the thoracic nerves by the gray and white rami. In addition to the rami communicantes and some small branches to the aortic and pulmonary plexuses, there are three important branches of the thoracic portion of the sympathetic trunk known as the splanchnic nerves. These run through the diaphragm for the innervation of abdominal viscera (Figs. 248, 257). The *greater splanchnic nerve* is usually formed by branches from the fifth to the ninth thoracic sympathetic ganglia and after piercing the diaphragm joins the celiac ganglion. The *smaller splanchnic nerve* is usually formed by branches from the ninth and tenth thoracic sympathetic ganglia and terminates in the celiac plexus. The *lowermost splanchnic nerve* arises from the last thoracic sympathetic ganglion and terminates in the renal plexus. These splanchnic nerves, although they appear to be branches of the thoracic sympathetic trunk, are at least in major part composed of fibers from the white rami, which merely pass through the trunk on their way to the ganglia of the celiac plexus (Figs. 250, 256; Langley, 1900; Ranson and Billingsley, 1918).

THE SYMPATHETIC PLEXUSES

The Sympathetic Plexuses of the Thorax.—In close association with the vagus nerve in the thorax are three important sympathetic plexuses. The *cardiac plexus* lies in close relation to the arch of the aorta, and from it subordinate plexuses are continued along the coronary arteries. It receives the three cardiac sympathetic nerves from the cervical portion of each sympathetic trunk, as well as branches from both vagus nerves (Figs. 248, 257). The preganglionic fibers of the vagus terminate in synaptic relation with the cells of the cardiac ganglia. They convey inhibitory impulses which are relayed through

these ganglia to the cardiac musculature (Fig. 250). The cardiac sympathetic nerves contain postganglionic fibers which take origin in the cervical sympathetic ganglia; and they relay accelerator impulses, coming from the spinal cord by way of the upper white rami and sympathetic trunk to the heart (Fig. 250). The *pulmonary* and *esophageal plexuses* of the vagus are also to be regarded as parts of the sympathetic system (Fig. 257).

The **celiac plexus** (solar plexus) is located in the abdomen in close relation to the celiac artery (Figs. 248, 257). It is continuous with the plexus which surrounds the aorta. Subordinate portions of the celiac plexus accompany the branches of the celiac artery and the branches from the upper part of the abdominal aorta. These are designated as the phrenic, suprarenal, renal, spermatic or ovarian, abdominal aortic, superior gastric, inferior gastric, hepatic, splenic, superior mesenteric, and inferior mesenteric plexuses. The celiac plexus contains a number of ganglia which in man are grouped into two large flat masses, placed one on either side of the celiac artery and known as the celiac ganglia. These ganglia are bound together by strands which cross the median plane above and below this artery. Somewhat detached portions of the celiac ganglion, which lie near the origin of the renal and superior mesenteric arteries, are known respectively as the aorticorenal and superior mesenteric ganglia. In addition, there is a small mass of nerve-cells in the inferior mesenteric plexus close to the beginning of the inferior mesenteric artery. This is known as the *inferior mesenteric ganglion*.

Preganglionic fibers reach the celiac plexus from two sources: namely, from the *white rami* by way of the sympathetic trunk and *splanchnic nerves* and from the *vagus nerve* (Fig. 257). Most if not all of the preganglionic fibers contained in the splanchnic nerves terminate in the ganglia of the celiac plexus. At the lower end of the esophageal plexus the fibers from the right vagus nerve become assembled into a trunk which passes to the posterior surface of the stomach and the celiac plexus. The fibers of the left vagus pass to the anterior surface of the stomach and to the hepatic plexus (Fig. 257). It is probable that the preganglionic fibers of the vagus do not terminate in the ganglia of the celiac plexus, but merely pass through that plexus to end in the terminal ganglia, such as the small groups of nerve cells in the myenteric and submucous plexuses of the intestine (Fig. 250).

The *myenteric plexus* (of Auerbach) and the *submucous plexus* (of Meissner), located within the walls of the stomach and intestines, receive filaments from the gastric and mesenteric divisions of the celiac plexus. They also receive fibers from the vagus either directly, as in the case of the stomach, or indirectly through the celiac plexus (Fig. 257). Unfortunately, very little is known concerning the synaptic relations established in the ganglia of these plexuses. According to Langley, the postganglionic fibers from the celiac ganglia run through these plexuses without interruption and end in the muscular coats and glands of the gastro-intestinal tract. The preganglionic fibers from the vagus probably

enteric plexuses must also contain a mechanism for purely local reactions, since peristalsis can be set up by distention in an excised portion of the gut. But as yet we are entirely ignorant as to what that mechanism may be.

The **hypogastric plexus** is formed by strands which run into the pelvis from the lower end of the aortic plexus and are joined by the visceral branches of the second, third, and fourth sacral nerves and by branches from the sympathetic trunk (Figs. 248, 257). As the hypogastric plexus enters the pelvis it splits into two parts, which lie on either side of the rectum and are sometimes called the pelvic plexuses. From these plexuses branches are supplied to the pelvic viscera and the external genitalia.

The Cephalic Ganglionated Plexus.—In close topographic relation to the branches of the fifth cranial nerve are four sympathetic ganglia, known as the ciliary, sphenopalatine, otic, and submaxillary ganglia. Each of these is connected with the superior cervical sympathetic ganglion by filaments derived from the plexuses on the internal and external carotid arteries and their branches (Fig. 257). These filaments are designated in descriptive anatomy as the sympathetic roots of the ganglia. Each ganglion receives preganglionic fibers from one of the cranial nerves by way of what is usually designated as its motor root (Fig. 257). Thus the ciliary ganglion receives fibers from the oculomotor nerve; the sphenopalatine ganglion receives fibers from the facial nerve by way of the great superficial petrosal nerve and the nerve of the pterygoid canal; the otic ganglion receives fibers from the glossopharyngeal nerve (Müller and Dahl, 1910); and the submaxillary ganglion receives fibers from the facial nerve by way of the nervus intermedius and the lingual nerve. Postganglionic fibers arising in these ganglia are distributed to the structures of the head. From the ciliary ganglion fibers go to the intrinsic musculature of the eye. Some of the fibers arising in the sphenopalatine ganglion go to the blood vessels in the mucous membrane of the nose. Fibers from the otic ganglion reach the parotid gland. And those arising in the submaxillary ganglion end in the submaxillary and sublingual salivary glands (Fig. 250).

IMPORTANT CONDUCTION PATHS BELONGING TO THE AUTONOMIC NERVOUS SYSTEM

Thanks to the work of Langley, we know that the conduction pathways in the sympathetic nervous system are at least as sharply defined as those in the brain and spinal cord. A great deal has already been done in the way of tracing these pathways; and some of the more important of these are given in the outline which follows:

1. Paths for the efferent innervation of the eye (Figs. 247, 250):

(a) Ocular craniosacral pathway.

Preganglionic neurons: Cells in the Edinger-Westphal nucleus, fibers by way of the third cranial nerve to end in the ciliary ganglion.

Postganglionic neurons: Cells in the ciliary ganglion, fibers by way of the short ciliary nerves to the ciliary muscle and the circular fibers of the iris.

Function: Contraction of the pupil and accommodation.

(b) Ocular thoracolumbar pathway.

Preganglionic neurons: Cells in the intermediolateral column of the spinal cord, fibers by way of the upper white rami and sympathetic trunk to end in the superior cervical ganglion.

Postganglionic neurons: Cells in the superior cervical ganglion, fibers by way of the internal carotid plexus to the ophthalmic division of the fifth nerve, the nasociliary and long ciliary nerves of the eyeball; other fibers pass from the internal carotid plexus through the ciliary ganglion, without interruption, into the short ciliary nerves and to the eyeball.

Function: Dilatation of the pupil by the radial muscle fibers of the iris.

2. Paths for the efferent innervation of the submaxillary gland (Fig. 250):

(a) Submaxillary craniosacral pathway.

Preganglionic neurons: Cells in the nucleus salivatorius superior, fibers by way of the seventh cranial nerve, chorda tympani, and lingual nerve to end in the portion of the submaxillary ganglion located on the submaxillary duct.

Postganglionic neurons: Cells in a number of groups along the chorda tympani fibers as they follow the submaxillary duct, fibers distributed in branches to the submaxillary gland.

Function: Increases secretion.

(b) Submaxillary thoracolumbar pathway.

Preganglionic neurons: Cells in the intermediolateral column of the spinal cord, fibers by way of the upper white rami, and the sympathetic trunk to end in the superior cervical ganglion.

Postganglionic neurons: Cells in the superior cervical ganglion, fibers by way of the plexuses on the external carotid and external maxillary arteries to the submaxillary gland.

Function: Increases secretion.

3. Paths for the efferent innervation of the heart:

(a) Cardiac craniosacral pathway.

Preganglionic neurons: Cells in the dorsal motor nucleus of the vagus, fibers through the vagus nerve to the intrinsic ganglia of the heart, in which they end.

Postganglionic neurons: Cells in the intrinsic cardiac ganglia, fibers to the cardiac muscle.

Function: Cardiac inhibition.

(b) Cardiac thoracolumbar pathway.

Preganglionic neurons: Cells in the intermediolateral column of the spinal cord, fibers by way of the upper white rami and the sympathetic trunk to cervical and upper thoracic sympathetic ganglia.¹

Postganglionic neurons: Cells in cervical and upper thoracic ganglia of the sympathetic trunk, fibers by way of the corresponding cardiac nerves to the musculature of the heart.

Function: Cardiac acceleration.

4. Paths for the efferent innervation of the musculature of the stomach exclusive of the sphincters (Fig. 250):

(a) Gastric craniosacral pathway.

Preganglionic neurons: Cells in the dorsal motor nucleus of the vagus, fibers by way of the vagus nerve, to end in the intrinsic ganglia of the stomach.

Postganglionic neurons: Cells in the intrinsic gastric ganglia, fibers to end in the gastric musculature.

Function: Excites peristalsis.

(b) Gastric thoracolumbar pathway.

Preganglionic neurons: Cells in the intermediolateral column of the spinal cord, fibers by way of the white rami from the fifth or sixth to the twelfth thoracic nerves, through the sympathetic trunk without interruption, and along the splanchnic nerves to the celiac ganglion, where they end.

Postganglionic neurons: Cells in the celiac ganglion, fibers by way of the celiac plexus and its offshoots to the stomach, to end in the musculature of the stomach.

Function: Inhibits peristalsis.

5. Paths for the efferent innervation of the musculature of the urinary bladder.

(a) Vesical craniosacral pathway.

Preganglionic neurons: Cells in the lateral part of the anterior gray column in the sacral portion of the spinal cord, fibers by way of the second and third sacral nerves and their visceral rami through the pelvic plexus to the plexus upon the wall of the bladder.

Postganglionic neurons: Cells in the small ganglia of the vesical plexus, fibers to the vesical musculature.

Function: Excites contraction of the vesical musculature exclusive of the internal sphincter (trigonal area), the contraction of which it inhibits and thus produces urination.

¹ Recent investigations have shown that minute branches of the upper five or six thoracic sympathetic ganglia reach the cardiac plexus and carry both cardio-accelerator and sensory fibers. (Cannon, Lewis, and Britton, 1926; Kuntz and Morehouse, 1930.)

(b) Vesical thoracolumbar pathway.

Preganglionic neurons: Cells in the caudal part of the intermediolateral cell column, fibers by way of the lumbar white rami through the aortic and hypogastric plexuses to the vesical plexus. The majority of the fibers end in small ganglia in the hypogastric and vesical plexuses.

Postganglionic neurons: Cells in these small ganglia, fibers through the hypogastric plexus to the musculature of the bladder.

Function: Excites contraction of the internal sphincter (trigonal area of the vesical musculature), causing retention of urine.

It will be noted that the viscera receive a double autonomic innervation, and that the impulses transmitted along the craniosacral pathways are usually antagonistic to those transmitted along the thoracolumbar paths.

SECTIONS OF BRAIN

SECTIONS OF THE BRAIN

This division is composed of illustrations accompanied by a brief descriptive text and contains the following five subdivisions:

1. Transverse sections of the brain stem at twenty levels.
2. Oblique sections through the region of transition between midbrain and thalamus at five levels.
3. Horizontal sections through the internal capsule at three levels.
4. The nuclei of the brain stem as seen in transverse sections at twenty-five levels.
5. Frontal sections through the cerebrum representing twelve planes.

Transverse Sections of the Brain Stem.—The illustrations which follow have been drawn from selected transverse sections of the brain stem of a child prepared by the Pal-Weigert method. They are sufficiently numerous to show the gradual rearrangement of fiber tracts which is seen when a series of sections is followed rostrally from the spinal cord through the brain stem. It is hoped that the descriptions which accompany the drawings will aid the student in his first study of such sections, but no effort should be made to remember the content of these paragraphs. After the first survey of the sections has been made, the student should turn at once to the text in Chapters IX, X, and XI.

While this series of sections is arranged so that the various tracts are followed rostrally, it is well to keep in mind which of the tracts are being followed toward their terminations in nuclei of the higher centers, proceeding in the direction an impulse would take, and which ones are being traced toward their origins and in a direction opposite to that which an impulse would travel.

For purposes of orientation a key figure showing the location of the plane of section accompanies each drawing. Further assistance in visualizing the plane of these sections can be obtained by comparing these key figures with a drawing of the brain *in situ* (Fig. 81). The structures which are seen in transverse sections all extend for longer or shorter distances parallel to the long axis of the brain stem. If careful attention is paid to these planes of section the student should have little difficulty in determining approximately the longitudinal extent of each structure and should be able to build up a tri-dimensional conception of the brain stem. Figures 258 and 259 have been inserted as aids to the interpretation of the key figures.

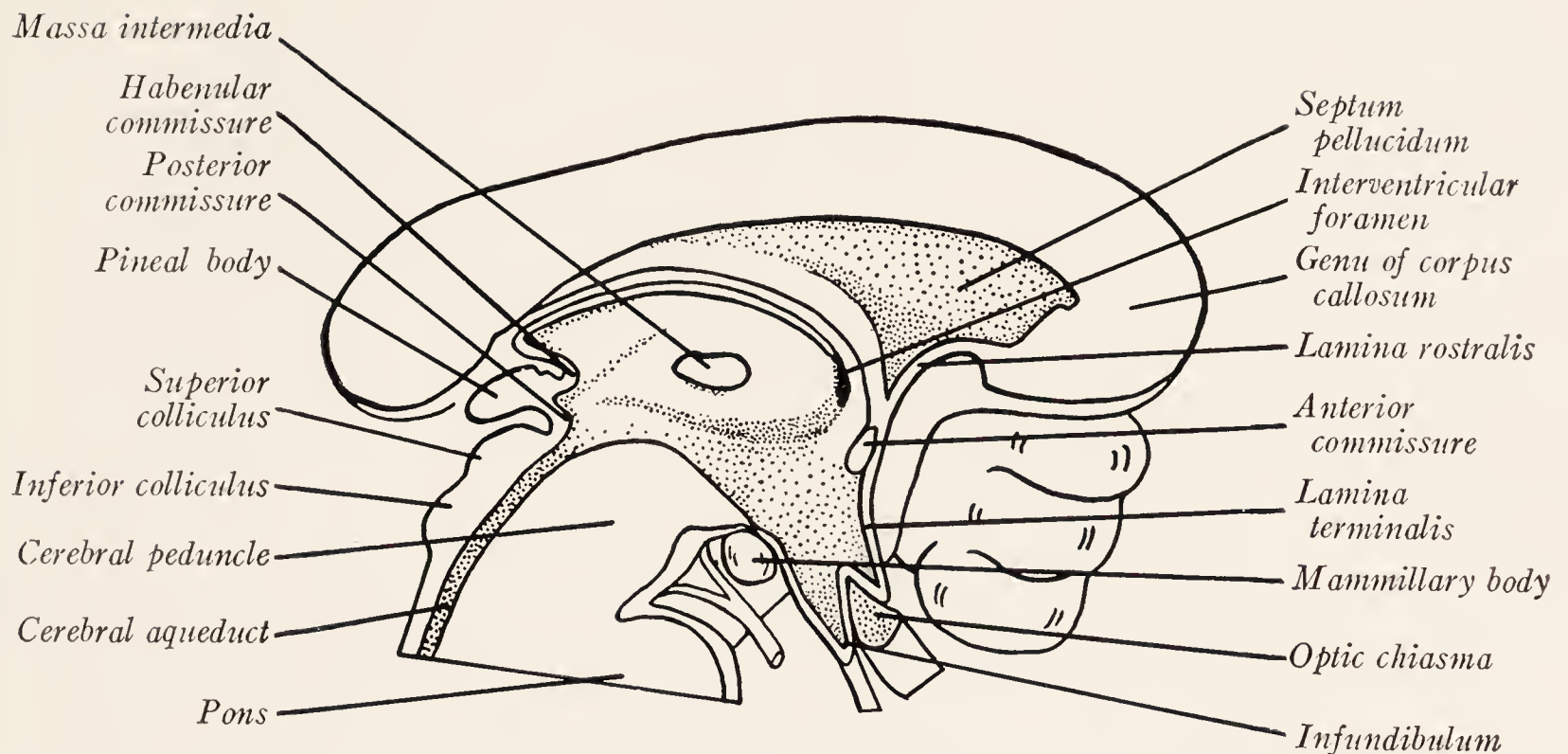

Fig. 258.—From a median sagittal section of the human cerebrum.

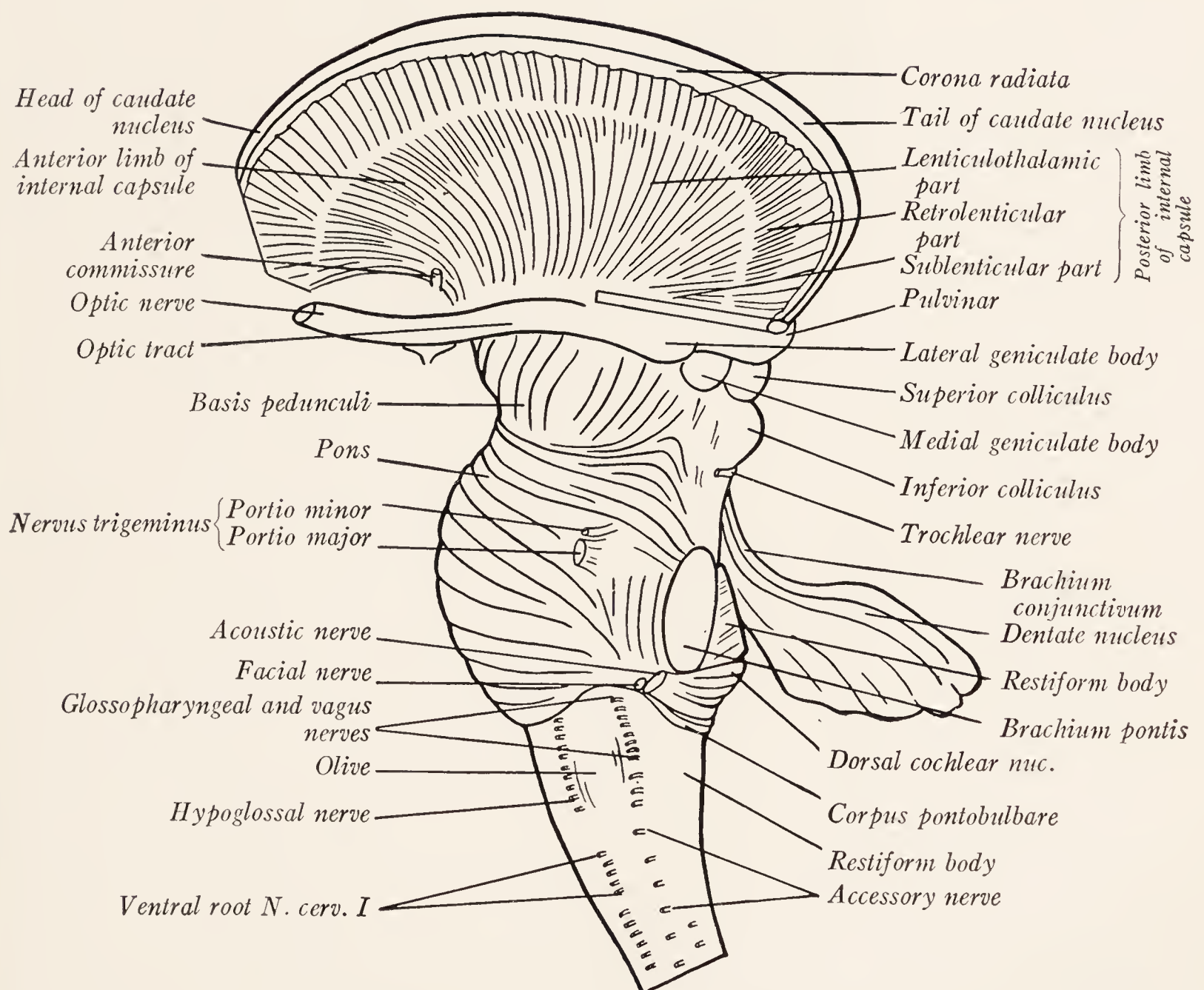

Fig. 259.—Lateral view of human brain stem.

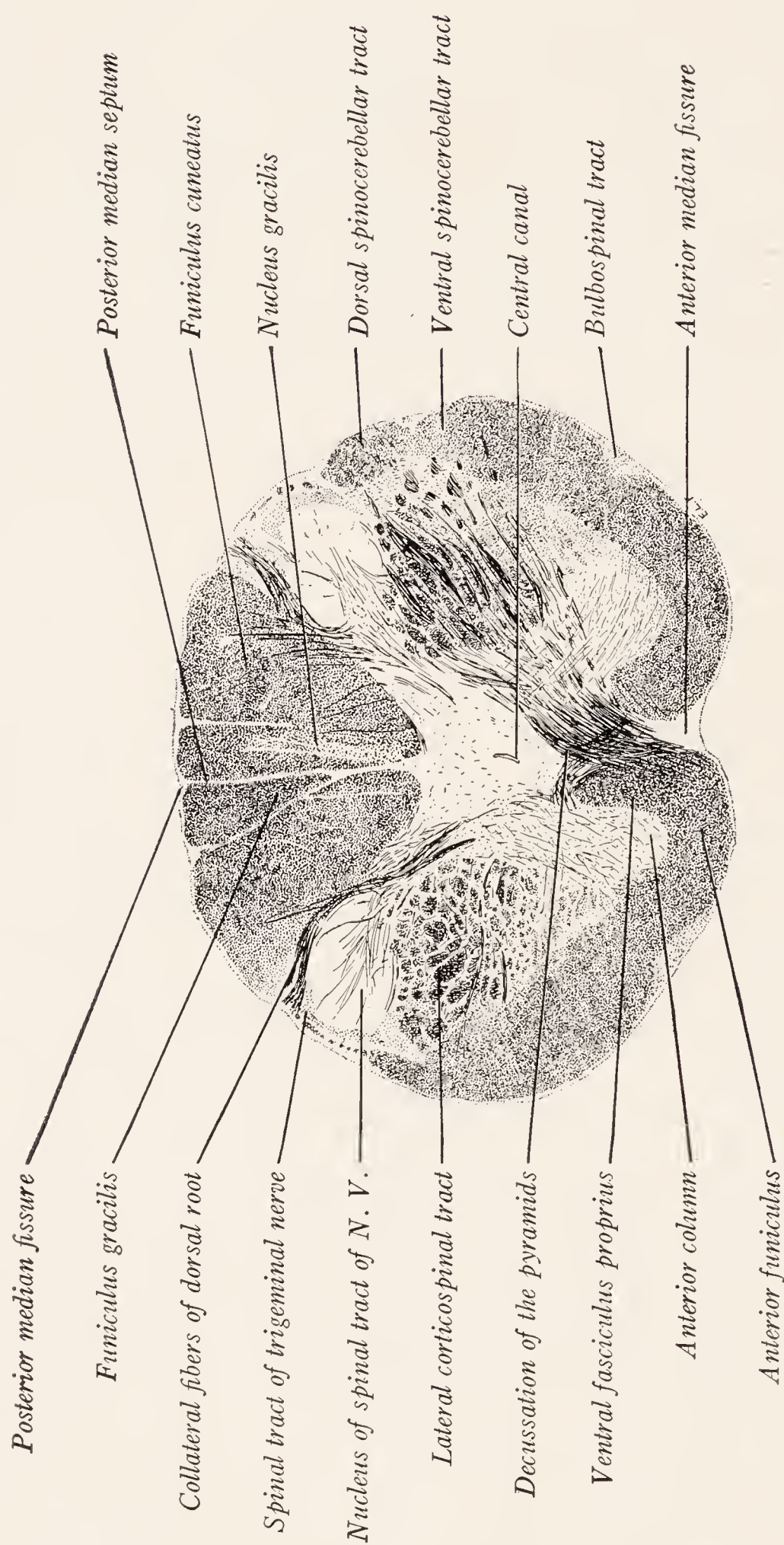

Fig. 260.—Section through the region of transition between the spinal cord and medulla oblongata in the plane indicated in Fig. 261.
Magnification 8½.

Figure 260 represents a section passing through the line of transition between the spinal cord and medulla oblongata just rostral to the first cervical nerve. The posterior funiculi have the same appearance as in the upper cervical segments of the spinal cord. Each is divided by the posterior intermediate septum into two parts: a larger lateral funiculus cuneatus, and a smaller medial funiculus gracilis, continuous with the corresponding fasciculi of the spinal cord. The shallow posterior median fissure and the posterior median septum separate the right funiculus gracilis from the left. Even at this low level the nucleus gracilis can be seen in the right funiculus gracilis, but is not evident as yet in the left. Collaterals from the funiculus cuneatus run into the posterior gray column. Near the periphery of the lateral funiculus there can be distinguished three tracts, the dorsal spinocerebellar, the ventral spinocerebellar and the bulbospinal tracts. They occupy approximately the same relative positions as in the cervical spinal cord. The lateral corticospinal tract has separated from the rest of the lateral funiculus and is broken up into many bundles which are for the most part cut transversely. They are separated by thin layers of gray matter and give this area a mottled appearance. On the right side some of these bundles of fibers can be seen streaming forward and medialward toward the anterior median fissure forming the most caudal portion of the decussation of the pyramids. After crossing the midline these fibers turn rostrally in the pyramid of the opposite side. Between the two anterior funiculi is a wide shallow groove, the anterior median fissure, at the bottom of which is seen the beginning of the pyramidal decussation.

The gray matter resembles that in the first cervical segment of the spinal cord. The anterior column is well defined on the left side, but on the right it has been partly cut off from the rest of the gray figure and broken up by bundles of pyramidal fibers. The gray matter surrounding the central canal is more abundant than in the spinal cord. The posterior gray columns are curved lateralward around the lateral corticospinal tracts. Each is capped by the substantia gelatinosa Rolandi which at this level becomes, without changing its appearance, the nucleus of the spinal tract of the trigeminal nerve. Between it and the surface of the cord is a lightly staining band of fibers designated as the spinal tract of the trigeminal nerve. At this level it is a mixed bundle composed of descending sensory fibers from the trigeminal nerve and ascending fibers from the tract of Lissauer. On the dorsomedial aspect of the posterior gray column is a prominent bundle of collaterals from the dorsal root of the first cervical nerve.

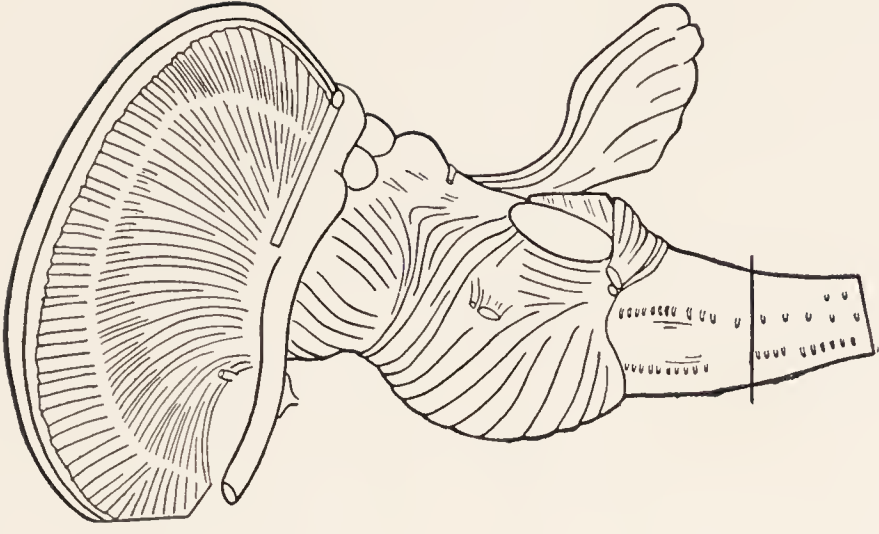

Fig. 261.



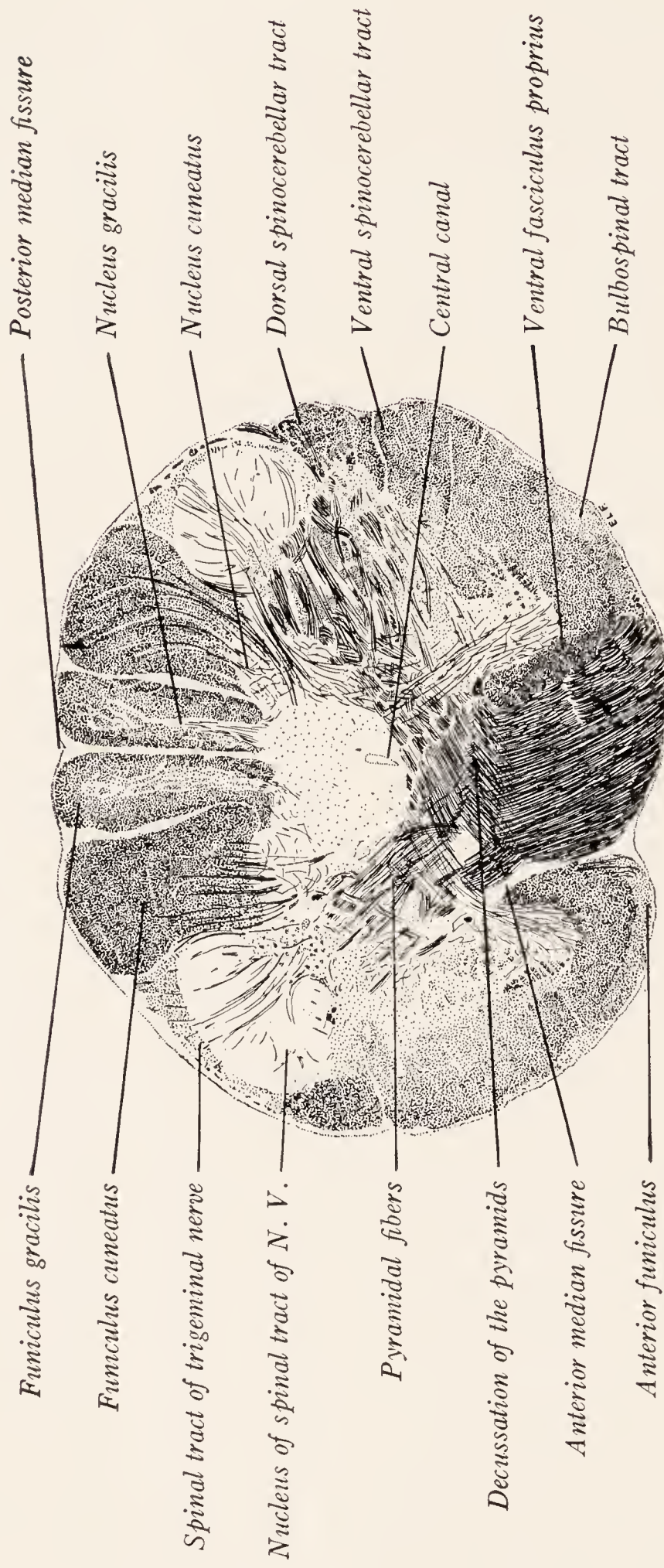

Fig. 262.—Section through the caudal end of the medulla oblongata in the plane indicated in Fig. 263. Magnification 8½.

Figure 262 represents a section passing through the caudal end of the medulla oblongata. Here the gracile and cuneate funiculi are more definitely separated from each other by a wider posterior intermediate septum. The nucleus gracilis is present bilaterally in this section and has become larger than in the preceding one. The cuneate nucleus is beginning to appear on the right side as a wedge-like invasion of the funiculus from the posterior gray matter, but there is only a suggestion of one on the left. Numerous fibers can still be seen coursing into the gray matter from the posterior funiculi. The lateral funiculi are little changed from the preceding level, except that the lateral corticospinal tracts have largely disappeared. The dorsal and ventral spinocerebellar tracts and the bulbospinal tract have retained the relative positions occupied in the preceding level and are still clearly delineated. At this level nearly all of the bundles of longitudinally coursing fibers making up the lateral corticospinal tract at the lower levels have changed their direction ventrorostrally to take part in the motor decussation. This motor or pyramidal decussation is very prominent, occupying the whole median ventral field. The fibers coursing ventralward across the midline from the left side are more prominent in this section, but some from the right side may be seen crossing over toward the left. The accumulation of these fibers on the ventral side of the medulla causes a displacement of the central canal dorsolateral. The ventral fasciculus proprius stands out very distinctly ventral to the anterior gray columns on both sides. The gray matter ventral to the central canal has been almost completely displaced by pyramidal fibers, but dorsal to the central canal there is an increase in the amount of gray substance. With the exception of this central gray substance and the tips of the four horns the gray matter has been broken up by bundles of nerve fibers. The posterior gray columns are becoming indistinct except in the region of the nucleus of the spinal tract of the trigeminal nerve. This tract occupies the same relative position dorsolateral to its nucleus that it had at the lower level.

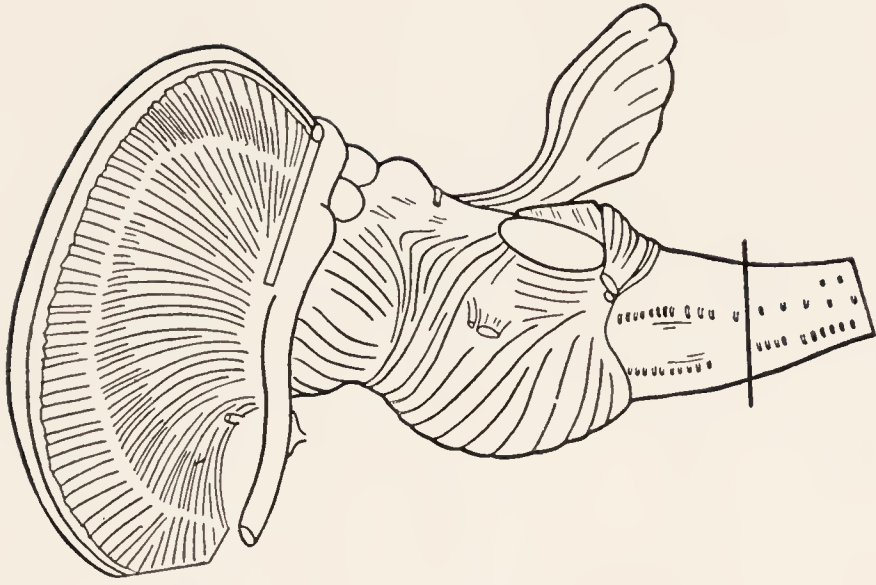

Fig. 263.

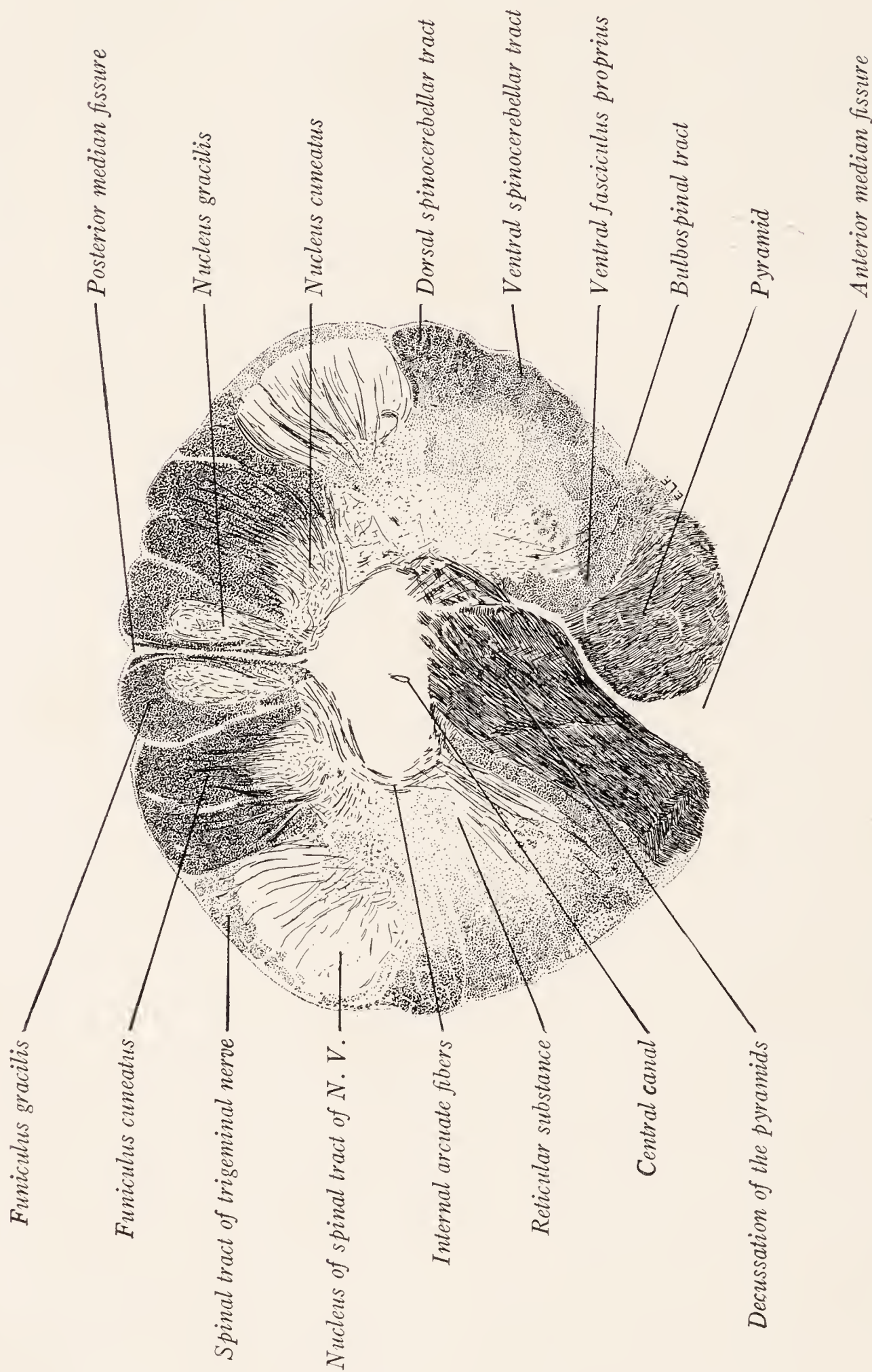

Fig. 264.—Section through the medulla oblongata near its caudal end in the plane indicated in Fig. 265. Magnification 8½.

Figure 264 represents a section passing through the medulla oblongata at the level of the middle of the pyramidal decussation. The gracile and cuneate nuclei are becoming more prominent at this level and cause enlargements of the corresponding funiculi which appear as elevations, the clava and tuberculum cuneatum, on the surface of the brain stem. As succeeding sections in a rostral direction will show, the fibers of the funiculus gracilis and cuneatus decrease in number with the increase in size of the corresponding nuclei, for these funiculi are made up of the long ascending branches of the sensory fibers of the dorsal roots which end in the nuclei. The cells of the cuneate and gracile nuclei then give rise to secondary fibers, here known as internal arcuate fibers, a few of which can be seen sweeping ventrally around the central gray matter toward the midline. The peripheral portion of the lateral area remains much the same. The dorsal and ventral spinocerebellar tracts and the bulbospinal tract can be readily distinguished. The lateral corticospinal tract has disappeared from this area and its place is taken by gray matter through which course many interlacing fibers. This is known as the reticular substance. The anterior areas have been greatly enlarged by the crossing over into them of the lateral corticospinal tracts. The pyramid has a rounded outline on the right and a large bundle of crossing pyramidal fibers appears on the left. The ventral fasciculus proprius still forms a prominent feature. It lies close to the pyramid and on the left side forms a flat band one edge of which almost reaches the central gray matter. It contains fibers of the medial longitudinal fasciculus and tectospinal tracts. The H shape of the gray matter characteristic of the cord is now entirely lost and both the anterior and posterior horns have disappeared, except that the apex of the posterior horn or substantia gelatinosa Rolandi is still recognizable in the form of the nucleus of the spinal tract of the trigeminal nerve. The remainder of the posterior horn and the anterior horn are represented by the reticular substance. The central gray matter has increased in extent and dorsal to it are the large gracile and cuneate nuclei. The spinal tract of the trigeminal nerve occupies a position at the periphery between the cuneate funiculus and the dorsal spinocerebellar tract.

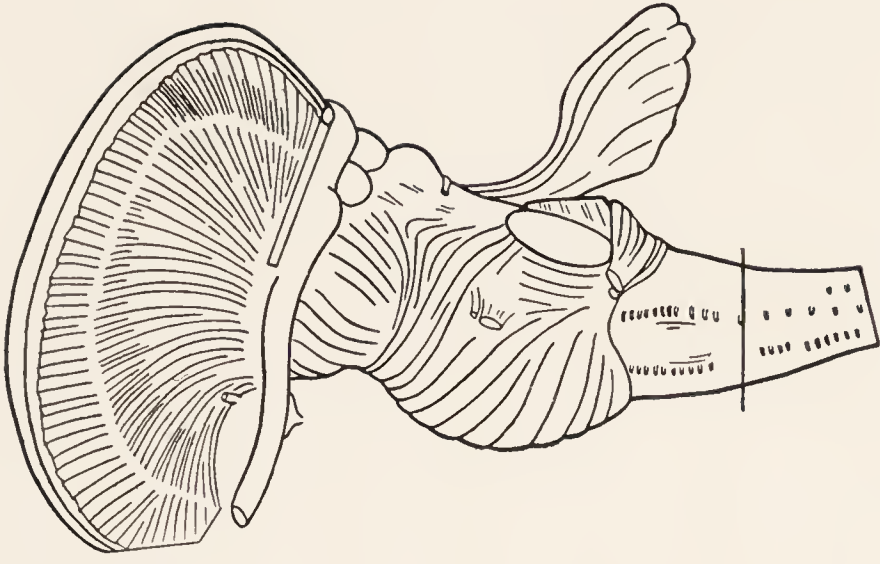

Fig. 265.

Figure 266 represents a section passing through the medulla oblongata at the caudal end of the decussation of the medial lemniscus and the rostral end of the decussation of the pyramids. In the posterior funiculi the gracile and cuneate nuclei occupy more space and the fibers less than in the preceding section. The number of fibers in the posterior funiculi decreases as the size of the nuclei increases. Arising from cells in the gracile and cuneate nuclei are the internal arcuate fibers which can be seen sweeping around the central gray matter and crossing in the midline to form the decussation of the medial lemniscus immediately ventral to the central gray matter. After these fibers cross they turn rostrally and form the medial lemniscus. At this level the remaining pyramidal fibers, making their way across the midline ventrally and toward the right pyramid, can be seen just beneath the decussation of the medial lemniscus. The bundle of pyramidal fibers that is crossing at this level runs into the right instead of the left pyramid as in the preceding section. This will be understood when it is remembered that the pyramidal fibers cross the midline in large bundles and that these bundles interdigitate in the floor of the anterior median fissure (Fig. 238). The ventral fasciculus proprius continues to apply itself closely to the crossing pyramidal fibers on the right side and has been displaced somewhat dorsally by the fully formed pyramid on the left. The dorsal part of the fasciculus proprius near the decussation of the medial lemniscus contains the tectospinal tract and the medial longitudinal fasciculus. Just lateral to the fasciculus proprius the lowest fibers of the hypoglossal nerve are seen coursing ventrolaterally to make their exit from the medulla along the lateral side of the pyramid. The peripheral portion of the lateral area is beginning to show a decrease in density because the reticular substance is encroaching upon it. The dorsal and ventral spinocerebellar tracts are still prominent just ventral to the spinal tract and nucleus of the trigeminal nerve, which appear much the same as in preceding sections. On the right side one of the bulbar rootlets of the accessory nerve is seen leaving the medulla between the dorsal spinocerebellar tract and spinal tract of the trigeminal nerve.

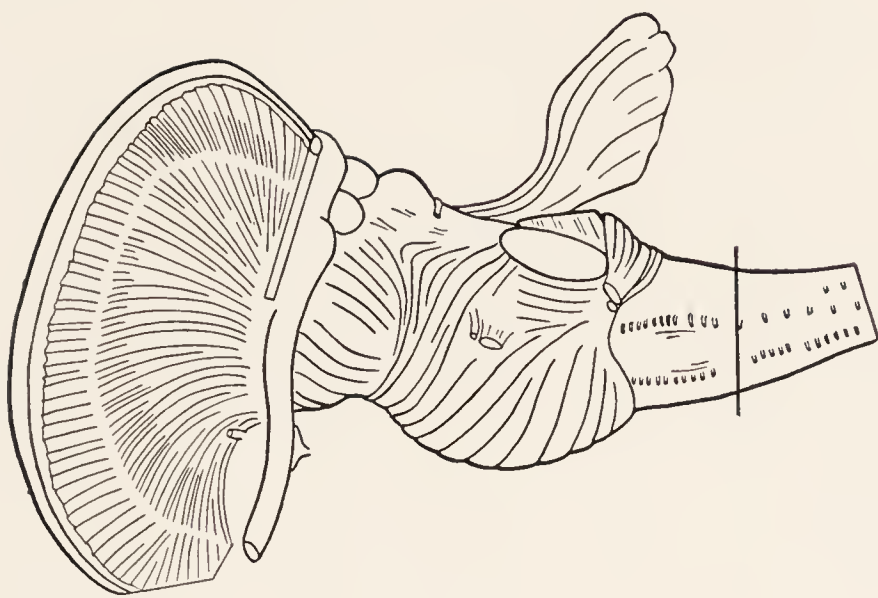

Fig. 267.

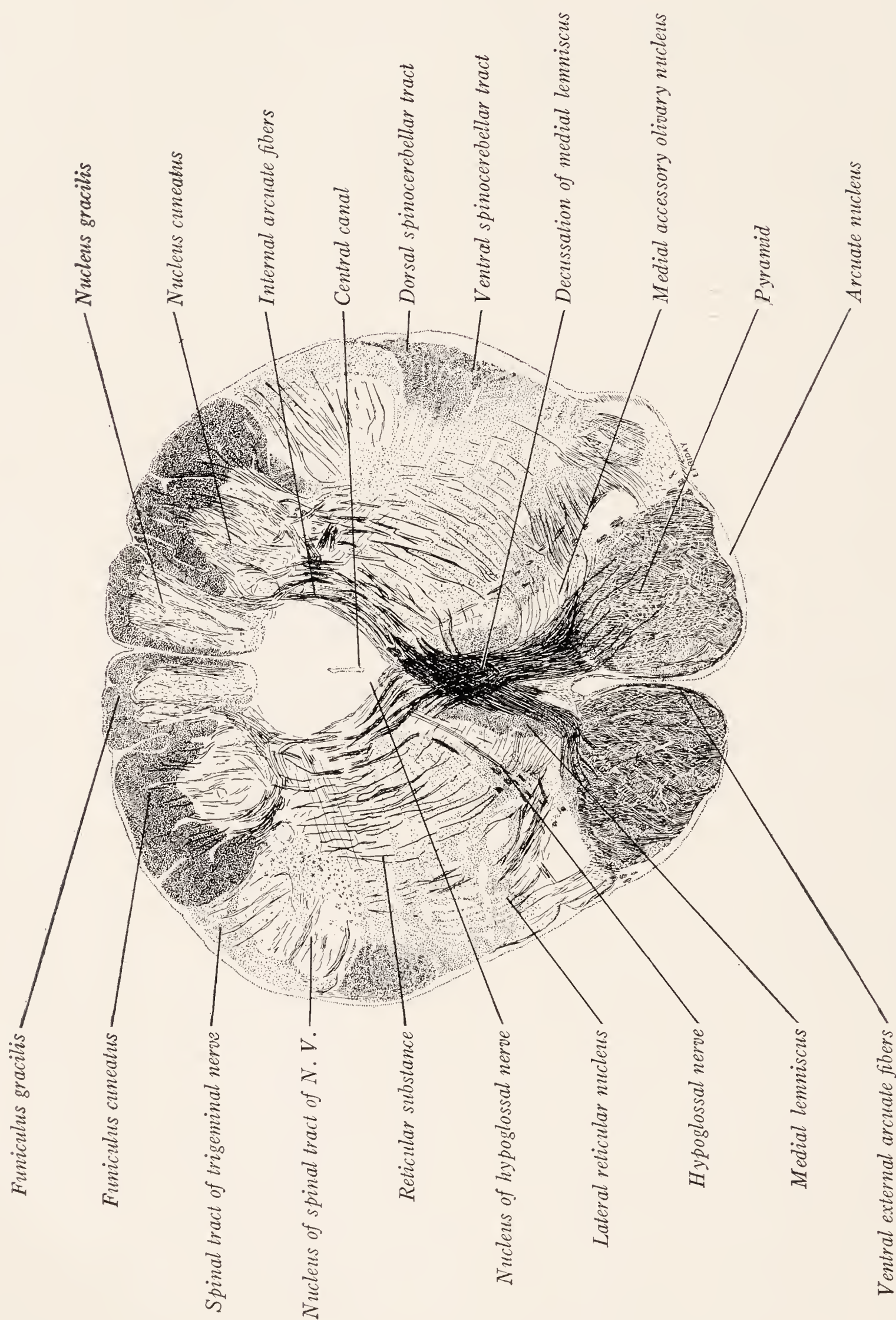

Fig. 268.—Section through the medulla oblongata at the caudal border of the olive in the plane indicated in Fig. 269. Magnification 8½.

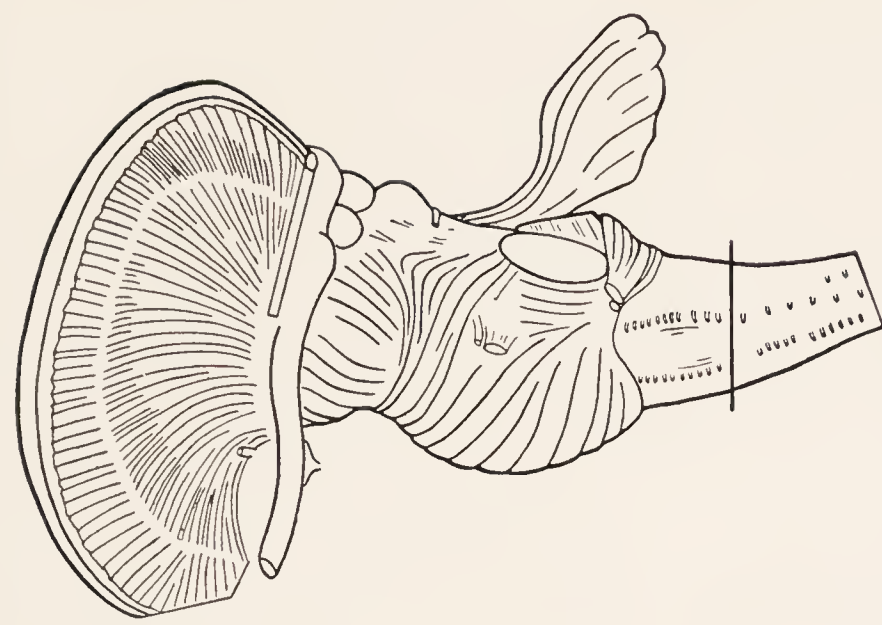

Fig. 269.

Figure 268 represents a section passing through the medulla oblongata at the level of the decussation of the medial lemniscus. The cuneate and gracile nuclei are more prominent and the fibers of their respective funiculi have decreased in number. Numerous internal arcuate fibers emerge from the cuneate and gracile nuclei and cross the midline in the sensory decussation. Those that crossed at lower levels have turned rostrally and can be seen in cross section forming a band of fibers situated on each side of the midline and dorsal to the pyramids. This is labeled the medial lemniscus. In the dorsal part of this same band are fibers belonging to the medial longitudinal fasciculus and the tectospinal tract. These are continued from the ventral fasciculus proprius of the preceding section. The pyramids, now fully formed, are situated on either side of the anterior median fissure. Ventral external arcuate fibers are seen coursing along the medial surfaces of the pyramids to reach the ventral surface of the medulla. Other fibers can be seen emerging from the area occupied by the decussation of the medial lemniscus and penetrating into the pyramids. These traverse the pyramids to reach the ventral surface of the medulla and form a part of the system of ventral external arcuate fibers. With these arcuate fibers are associated the arcuate nuclei situated upon the ventral aspects of the pyramids. Immediately adjacent and lateral to the medial lemniscus on each side are two elongated light areas. These are the lowest portions of the medial accessory olivary nuclei. Fibers of the hypoglossal nerve are seen coursing ventrally on the lateral side of the medial lemnisci and pyramids. In the central gray matter below the central canal and on each side of the midline is located a flattened nuclear mass applied closely to the curve formed by the internal arcuate fibers. This is the lowermost tip of the hypoglossal nucleus. The central gray matter is about the same in amount as in the preceding level, but it is displaced further backward by the decussation of the medial lemniscus in front of it. The reticular substance has increased and extended further toward the periphery. It contains nerve cells scattered through it, and in its lateral part is an aggregation of cells known as the lateral reticular nucleus. The dorsal and ventral spinocerebellar tracts are still quite distinct in the same position as previously, just ventral to the spinal tract of the trigeminal nerve. The nucleus of the spinal tract of the trigeminal nerve appears about the same as in the more caudal sections, but the tract is larger because at the more rostral level fewer of the descending fibers of which it is composed have terminated in the nucleus.

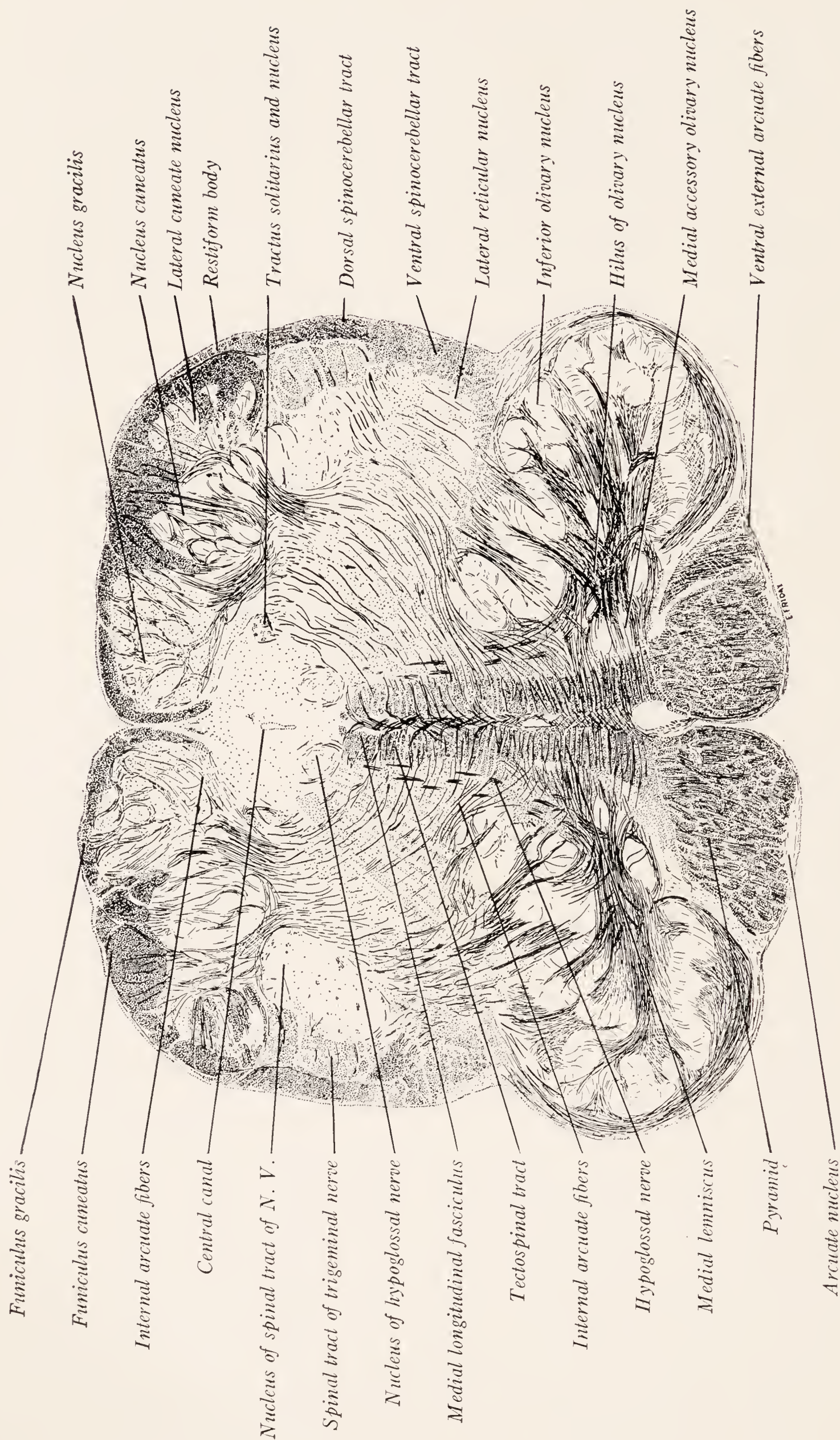

Fig. 270.—Section through the medulla oblongata near the caudal end of the olive in the plane indicated in Fig. 271. Magnification 8½.

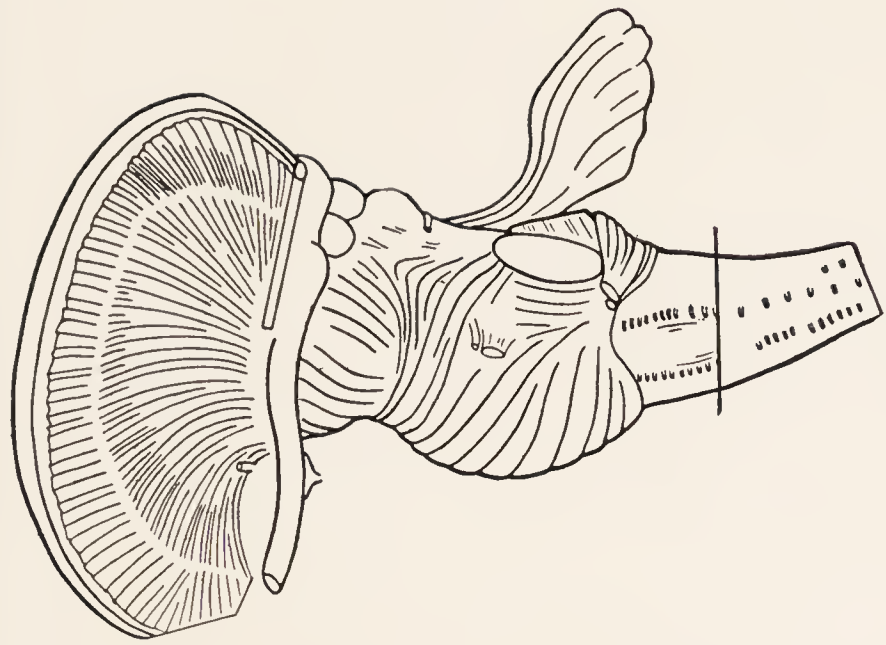

Fig. 271.

Figure 270 represents a section passing through the medulla oblongata below the level of the middle of the olive. At this level the nucleus gracilis and nucleus cuneatus have attained their maximum extent and only a small number of the fibers from their respective funiculi are still coursing longitudinally, most of them having terminated in the nuclei. A few internal arcuate fibers can be seen leaving the gracile and cuneate nuclei and making their way in broad curves toward the median raphé to cross and turn rostrally in the medial lemniscus. The restiform body is just beginning to make its appearance at this level. It lies peripheral to the spinal tract of the trigeminal nerve and to the lateral part of the cuneate funiculus, within which is seen the lateral cuneate nucleus (Figs. 328-331). In this section the restiform body is formed chiefly by fibers from the dorsal spinocerebellar tract. This tract has moved dorsally so that it occupies a position superficial to the spinal tract of the trigeminal nerve. The ventral spinocerebellar tract still occupies a superficial position ventral to the dorsal spinocerebellar tract. The spinal tract and nucleus of the trigeminal nerve lie ventral to the lateral part of the cuneate funiculus and are separated from the surface by the dorsal spinocerebellar tract which has displaced them medialward. The lateral reticular nucleus is an aggregation of cells in the reticular formation medial to the ventral spinocerebellar tract and dorsal to the olive. Dorsolateral to the pyramid and lateral to the medial lemniscus on each side is a very prominent nuclear mass, the inferior olivary nucleus. It appears as a broad irregularly folded band of gray matter having the general shape of a U, with the open part directed medially. This opening is called the "hilus," and through it stream the olivocerebellar fibers which arise from cells of the olivary nucleus. The pyramids in the ventral part of the section are slightly flattened dorsoventrally. The arcuate nuclei are represented by a clear crescentic area ventral to each pyramid. A few fine fibers, the ventral external arcuate fibers from the raphé and arcuate nuclei, can be seen passing around the periphery of the pyramids and olives toward the restiform body. The medial lemniscus is now well developed and can be seen as a flattened band of fibers on each side of the median raphé extending dorsally from the pyramids to the central gray matter. The dorsal third of this band contains the fibers of the tectospinal tract and the medial longitudinal fasciculus, the latter being the more dorsally located. The gray matter surrounding the central canal contains two prominent structures, the caudal part of the tractus solitarius and the nucleus of the hypoglossal nerve. The tractus solitarius, which is made up of the sensory components of the facial, glossopharyngeal, and vagus nerves, is located in the lateral part of the central gray matter ventral to the nucleus gracilis. More medially situated and ventral to the central canal on each side is a rounded mass which is the nucleus of the hypoglossal nerve. Fibers of the hypoglossal nerve leave this nucleus and pass ventrally between the medial lemniscus and the olivary nucleus toward the lateral border of the pyramid.



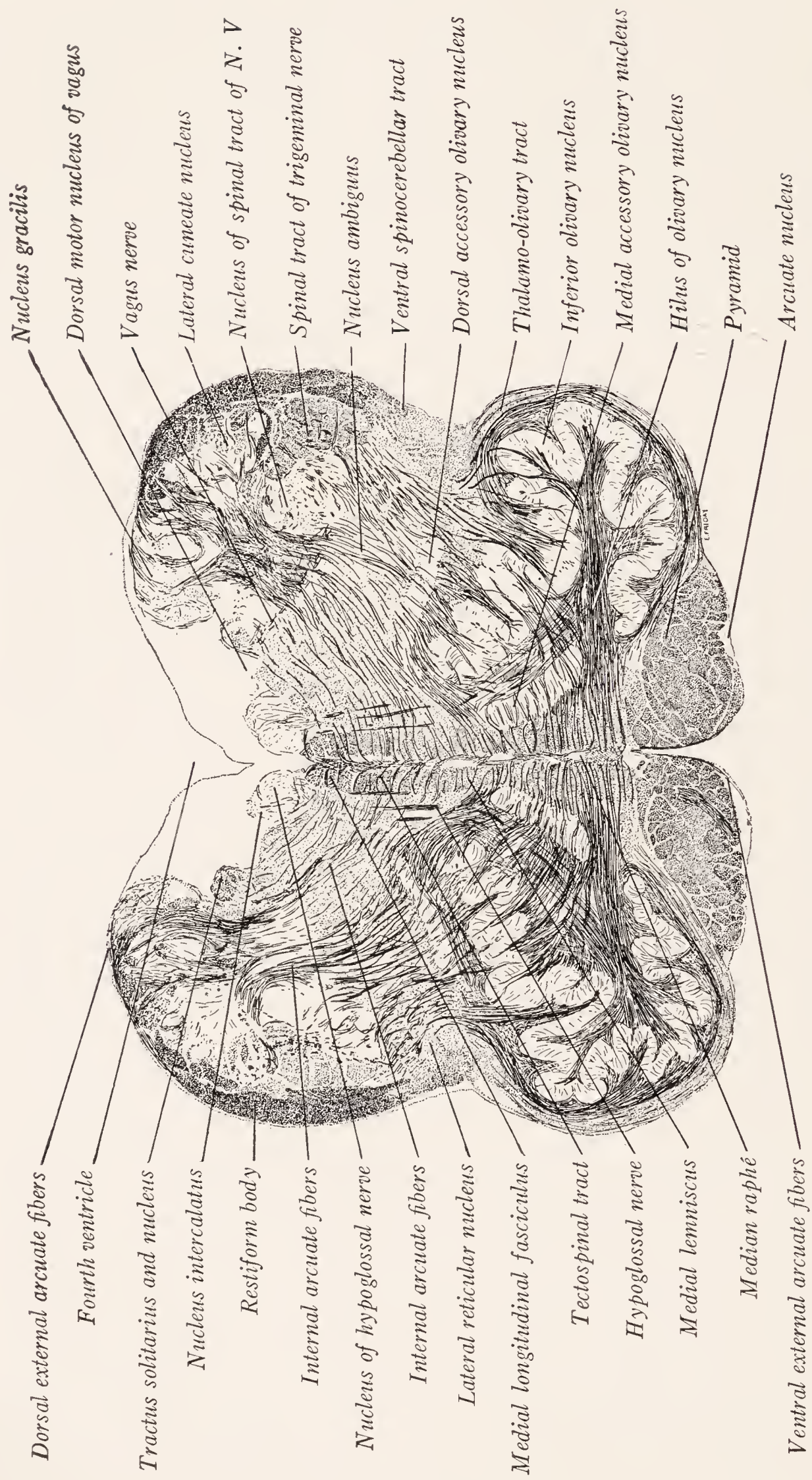

Fig. 272.—Section through the medulla oblongata at the level of the middle of the olive in the plane indicated in Fig. 273. Magnification 6½.

Figure 272 represents a section passing through the caudal part of the fourth ventricle and the middle of the inferior olivary nuclei. At this level the central canal has opened out into the fourth ventricle. The funiculus gracilis is no longer present and the outlines of the gracile nucleus are indefinite. The lateral cuneate nucleus, with which a few fibers of the funiculus cuneatus are associated, is situated under cover of the restiform body. Dorsal external arcuate fibers can be traced dorsolaterally into the restiform body. The restiform body has increased in size and appears as a heavily stippled region peripheral to the lateral cuneate nucleus and spinal tract of the trigeminal nerve. The dorsal spinocerebellar tract is contained within the restiform body and no longer appears as a distinct tract. The nucleus and spinal tract of the trigeminal nerve occupy the same position as in the preceding section, but are slightly broken up by olivocerebellar fibers on their way to the restiform body. The ventral spinocerebellar tract is superficially placed and lies dorsal to the olivary nucleus and ventral to the restiform body. Medial to the ventral spinocerebellar tract in the reticular substance is the lateral reticular nucleus. Medial to it and more dorsally situated is another group of cells, the nucleus ambiguus, which gives rise to motor fibers that run through the glossopharyngeal, vagus, and spinal accessory nerves (Figs. 324-335). The thalamo-olivary fibers can be seen in the lightly stippled region dorsolateral to the olive. Dorsal to the medial part of the inferior olivary nucleus is an elongated field of gray matter, the dorsal accessory olivary nucleus. The medial accessory olivary nucleus appears as another elongated mass of gray matter between the hilus of the inferior olivary nucleus and the medial lemniscus. The pyramids are somewhat flattened ventrodorsally. The arcuate nuclei occupy small crescentic areas in the ventral part of the pyramids. The medial lemniscus, tectospinal tract, and medial longitudinal fasciculus occupy the same relative positions as in the preceding section. The hypoglossal nucleus is very prominent near the midline and is capped on its lateral aspect by the nucleus intercalatus. Fibers of the hypoglossal nerve run ventrally lateral to the medial lemniscus. The dorsal motor nucleus of the vagus occupies the region, in which no detail appears in this illustration, between the tractus solitarius laterally and the intercalate and hypoglossal nuclei medially (Figs. 326-335). On the right side a few fibers of the vagus nerve run ventrolaterally from the nucleus, passing just beneath the tractus solitarius. The tractus solitarius is easily recognized in the coarsely stippled rounded area close to the gray matter forming the floor of the fourth ventricle. This tract is surrounded by its nucleus.

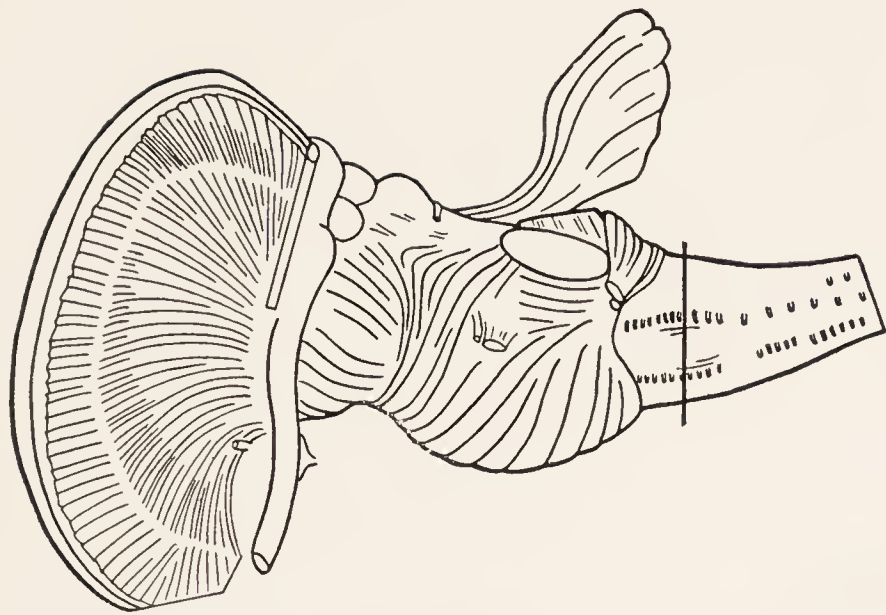

Fig. 273.

Figure 273 represents a section passing through the caudal part of the fourth ventricle and the middle of the inferior olivary nuclei. At this level the central canal has opened out into the fourth ventricle. The funiculus gracilis is no longer present and the outlines of the gracile nucleus are indefinite. The lateral cuneate nucleus, with which a few fibers of the funiculus cuneatus are associated, is situated under cover of the restiform body. Dorsal external arcuate fibers can be traced dorsolaterally into the restiform body. The restiform body has increased in size and appears as a heavily stippled region peripheral to the lateral cuneate nucleus and spinal tract of the trigeminal nerve. The dorsal spinocerebellar tract is contained within the restiform body and no longer appears as a distinct tract. The nucleus and spinal tract of the trigeminal nerve occupy the same position as in the preceding section, but are slightly broken up by olivocerebellar fibers on their way to the restiform body. The ventral spinocerebellar tract is superficially placed and lies dorsal to the olivary nucleus and ventral to the restiform body. Medial to the ventral spinocerebellar tract in the reticular substance is the lateral reticular nucleus. Medial to it and more dorsally situated is another group of cells, the nucleus ambiguus, which gives rise to motor fibers that run through the glossopharyngeal, vagus, and spinal accessory nerves (Figs. 324-335). The thalamo-olivary fibers can be seen in the lightly stippled region dorsolateral to the olive. Dorsal to the medial part of the inferior olivary nucleus is an elongated field of gray matter, the dorsal accessory olivary nucleus. The medial accessory olivary nucleus appears as another elongated mass of gray matter between the hilus of the inferior olivary nucleus and the medial lemniscus. The pyramids are somewhat flattened ventrodorsally. The arcuate nuclei occupy small crescentic areas in the ventral part of the pyramids. The medial lemniscus, tectospinal tract, and medial longitudinal fasciculus occupy the same relative positions as in the preceding section. The hypoglossal nucleus is very prominent near the midline and is capped on its lateral aspect by the nucleus intercalatus. Fibers of the hypoglossal nerve run ventrally lateral to the medial lemniscus. The dorsal motor nucleus of the vagus occupies the region, in which no detail appears in this illustration, between the tractus solitarius laterally and the intercalate and hypoglossal nuclei medially (Figs. 326-335). On the right side a few fibers of the vagus nerve run ventrolaterally from the nucleus, passing just beneath the tractus solitarius. The tractus solitarius is easily recognized in the coarsely stippled rounded area close to the gray matter forming the floor of the fourth ventricle. This tract is surrounded by its nucleus.



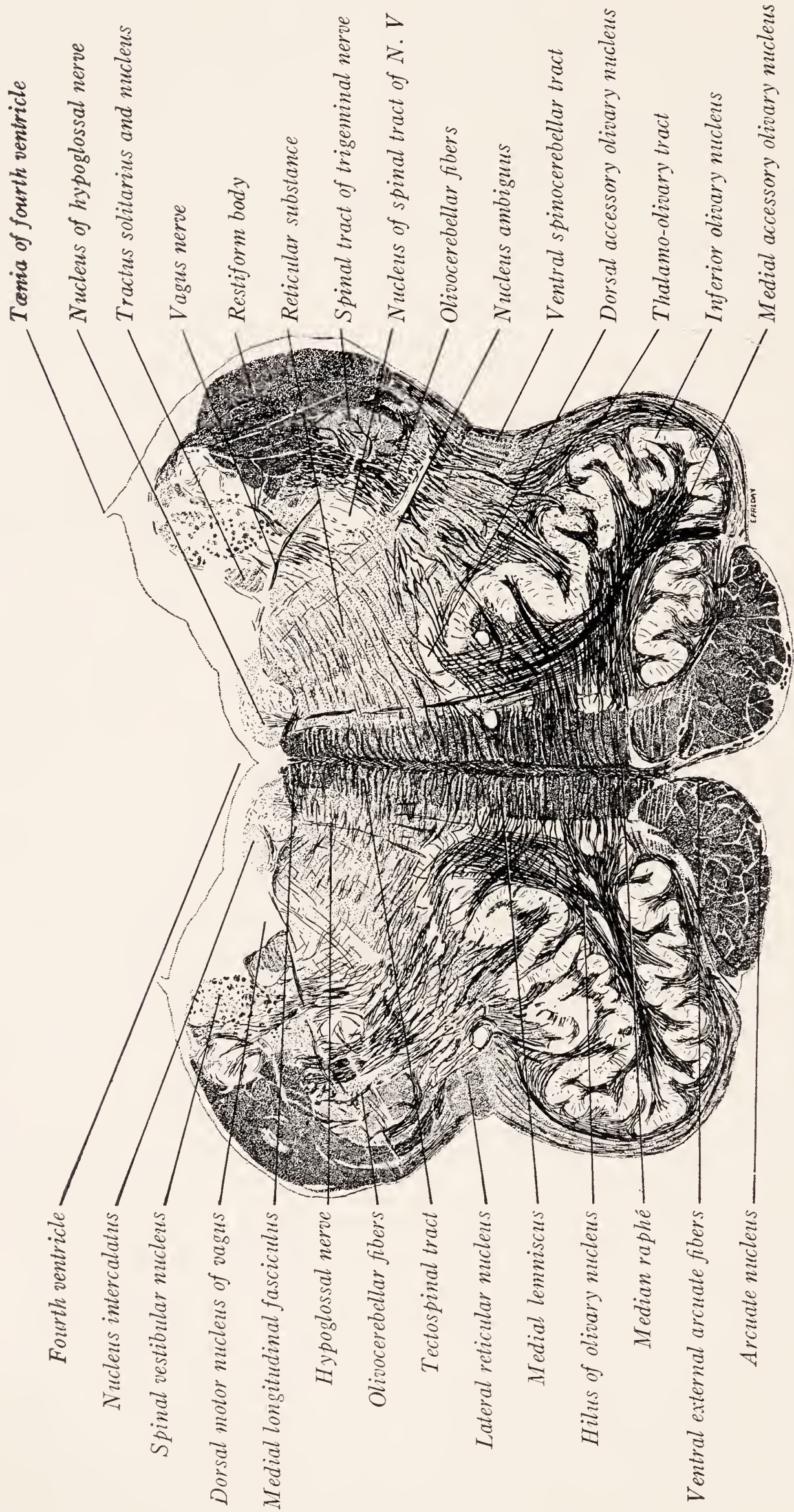

Fig. 274.—Section through the medulla oblongata near the rostral end of the olive in the plane indicated in Fig. 275. Magnification 6½.

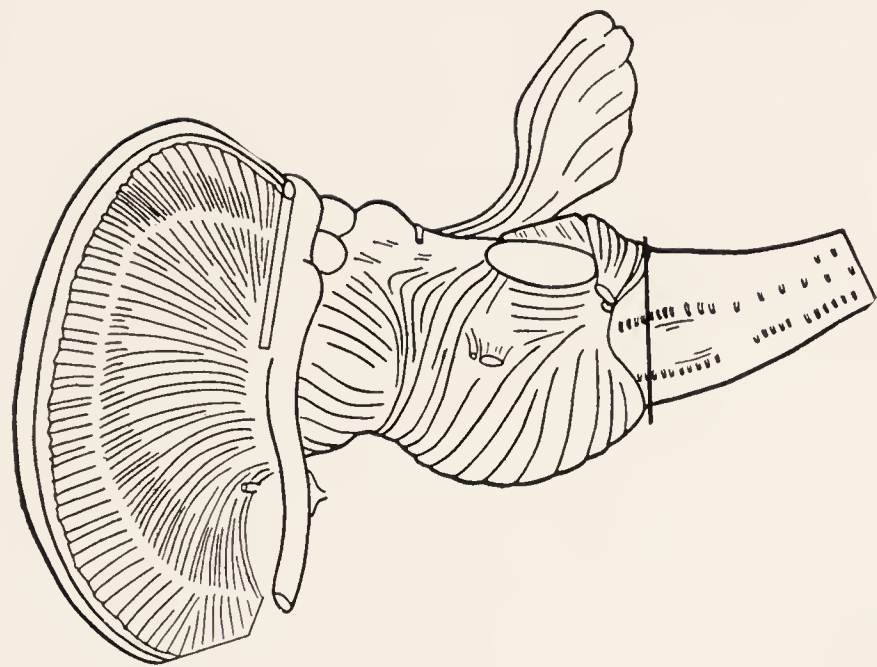

Fig. 275.

Figure 274 represents a section passing through the medulla oblongata above the middle of the olive. The floor of the fourth ventricle is widened somewhat and its limits are shown by two small projections, the tænia, which are the torn edges of the thin roof of the fourth ventricle. The spinal vestibular nucleus appears as a rounded light area with conspicuous bundles of fibers cut transversely and represented in coarse stipple. The restiform body has increased in extent and the dorsal spinocerebellar tract is completely incorporated within it. The spinal tract of the trigeminal nerve has been separated from its nucleus and partly broken up by heavy strands of olivocerebellar fibers passing to the restiform body. The nucleus appears as a clear area just medial to the densest bundle of olivocerebellar fibers. The nucleus ambiguus is not clearly delineated, but occupies the region ventromedial to the nucleus of the spinal tract of the trigeminal nerve. Likewise the lateral reticular nucleus is obscured by the network of fibers, but lies in the lateral part of the reticular substance. The ventral spinocerebellar tract remains at the periphery between the restiform body and the olive. The inferior olivary nucleus, together with the medial and dorsal accessory olivary nuclei, forms the most conspicuous object in the section. The thalamo-olivary tract is situated dorsolateral to the inferior olivary nucleus. Ventral external arcuate fibers can be seen running from the raphe around the medial borders of the pyramids. These continue around the periphery of the olive toward the restiform body. In close relation to these fibers are the arcuate nuclei which are located upon the ventral surface of the pyramids. The medial lemniscus, tectospinal tract, and medial longitudinal fasciculus form a broad band of transversely cut fibers on each side of the raphe. The medial longitudinal fasciculus is very prominent as a closely stippled region in the dorsal part of this band. The hypoglossal nucleus has attained its maximum extent at this level and together with the nucleus intercalatus, represented as a finely stippled ovoid area lateral to the hypoglossal nucleus, forms the elevation in the floor of the fourth ventricle on each side of the midline known as the trigonum hypoglossi. The dorsal motor nucleus of the vagus occupies the region in the gray matter of the floor of the fourth ventricle just lateral to the nucleus intercalatus. A few fibers of the vagus nerve are seen running ventrolaterally from the tractus solitarius. The tractus solitarius and its nucleus at this level do not project into the gray matter so far as in the preceding section, but lie lateral to the dorsal motor nucleus of the vagus.

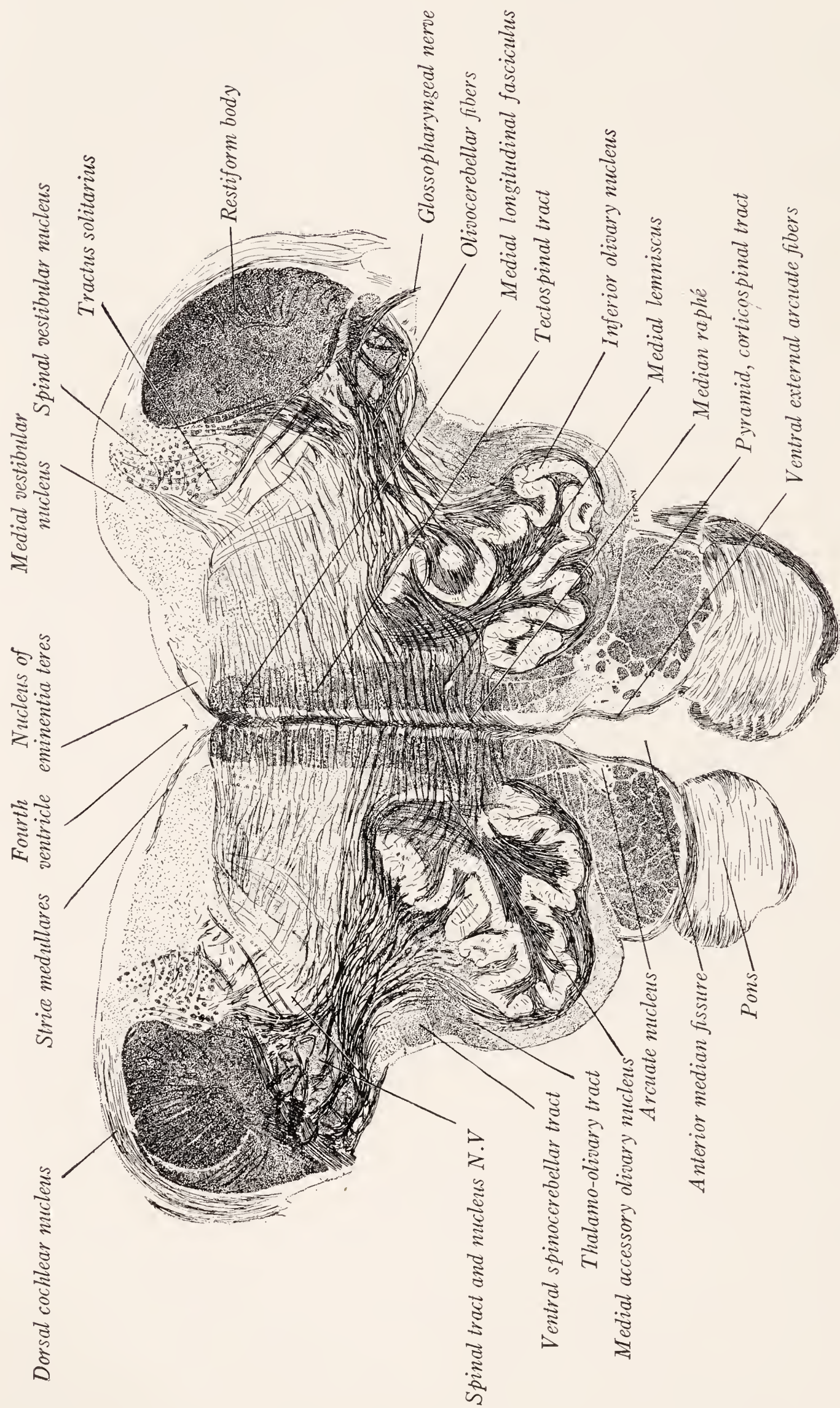

Fig. 276.—Section through the rostral end of the medulla oblongata and the caudal border of the pons in the plane indicated in Fig. 277. Magnification 6½.

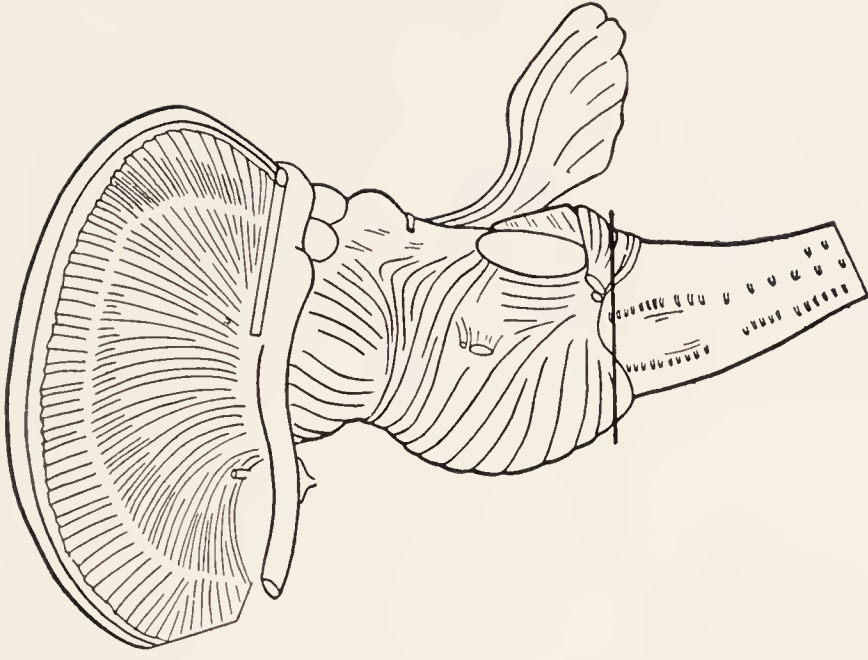

Fig. 277.

Figure 276 represents a section through the upper end of the medulla oblongata and the caudal border of the pons. At this level the floor of the fourth ventricle extends far lateralward. The floor of this lateral recess of the ventricle is formed by the restiform body and dorsal cochlear nucleus. Bundles of fibers, the striæ medullares run across the floor of the ventricle to the midline and cross in the raphé. The hypoglossal nucleus and nucleus intercalatus have been replaced at this level by a small group of cells, represented by a clear oval area on each side of the midline, called the nucleus of the eminentia teres. The dorsal motor nucleus of the vagus is no longer present. A large lightly stippled area lateral to the nucleus of the eminentia teres represents the medial vestibular nucleus. Lateral to this is the spinal vestibular nucleus containing many small bundles of fibers cut transversely. These are the descending branches of the fibers of the vestibular nerve. The restiform body in the dorso-lateral part of the section is large and definitely delineated. Upon its surface is seen the dorsal cochlear nucleus which has been cut near its caudal border. The spinal tract and nucleus of the trigeminal nerve, which lie ventral to the restiform body and nearer the surface than in the preceding section, have been broken up by olivocerebellar fibers. The glossopharyngeal nerve can be seen entering the brain stem ventral to the restiform body and some of its fibers can be traced to the upper end of the tractus solitarius. The ventral spinocerebellar tract is located at the periphery dorsal to the inferior olive. The thalamo-olivary tract lies between the ventral spinocerebellar tract and the inferior olivary nucleus. It is composed of descending fibers which terminate in this nucleus. From the inferior olivary nuclei coarse bundles of olivocerebellar fibers run into the restiform body breaking up the spinal tract of the trigeminal nerve and separating it from its nucleus. A remnant of the medial accessory nucleus is seen near the hilus of the inferior olive. The medial lemniscus, tectospinal tract and medial longitudinal fasciculus are still represented by a long plate of fibers on each side of the raphé. The arcuate nuclei occupy a more medial position at the border of the pyramids and ventral external arcuate fibers are seen emerging from the raphé and coursing around these nuclei and the pyramids. The caudal margin of the pons is seen in the most ventral part of the illustration. The anterior median fissure is very wide at this point and the depression which it forms when covered by the caudal border of the pons is called the foramen cecum.

Figure 277 represents a section through the lower end of the medulla oblongata and the caudal border of the pons. At this level the floor of the fourth ventricle extends far lateralward. The floor of this lateral recess of the ventricle is formed by the restiform body and dorsal cochlear nucleus. Bundles of fibers, the striæ medullares run across the floor of the ventricle to the midline and cross in the raphé. The hypoglossal nucleus and nucleus intercalatus have been replaced at this level by a small group of cells, represented by a clear oval area on each side of the midline, called the nucleus of the eminentia teres. The dorsal motor nucleus of the vagus is no longer present. A large lightly stippled area lateral to the nucleus of the eminentia teres represents the medial vestibular nucleus. Lateral to this is the spinal vestibular nucleus containing many small bundles of fibers cut transversely. These are the descending branches of the fibers of the vestibular nerve. The restiform body in the dorso-lateral part of the section is large and definitely delineated. Upon its surface is seen the dorsal cochlear nucleus which has been cut near its caudal border. The spinal tract and nucleus of the trigeminal nerve, which lie ventral to the restiform body and nearer the surface than in the preceding section, have been broken up by olivocerebellar fibers. The glossopharyngeal nerve can be seen entering the brain stem ventral to the restiform body and some of its fibers can be traced to the upper end of the tractus solitarius. The ventral spinocerebellar tract is located at the periphery dorsal to the inferior olive. The thalamo-olivary tract lies between the ventral spinocerebellar tract and the inferior olivary nucleus. It is composed of descending fibers which terminate in this nucleus. From the inferior olivary nuclei coarse bundles of olivocerebellar fibers run into the restiform body breaking up the spinal tract of the trigeminal nerve and separating it from its nucleus. A remnant of the medial accessory nucleus is seen near the hilus of the inferior olive. The medial lemniscus, tectospinal tract and medial longitudinal fasciculus are still represented by a long plate of fibers on each side of the raphé. The arcuate nuclei occupy a more medial position at the border of the pyramids and ventral external arcuate fibers are seen emerging from the raphé and coursing around these nuclei and the pyramids. The caudal margin of the pons is seen in the most ventral part of the illustration. The anterior median fissure is very wide at this point and the depression which it forms when covered by the caudal border of the pons is called the foramen cecum.

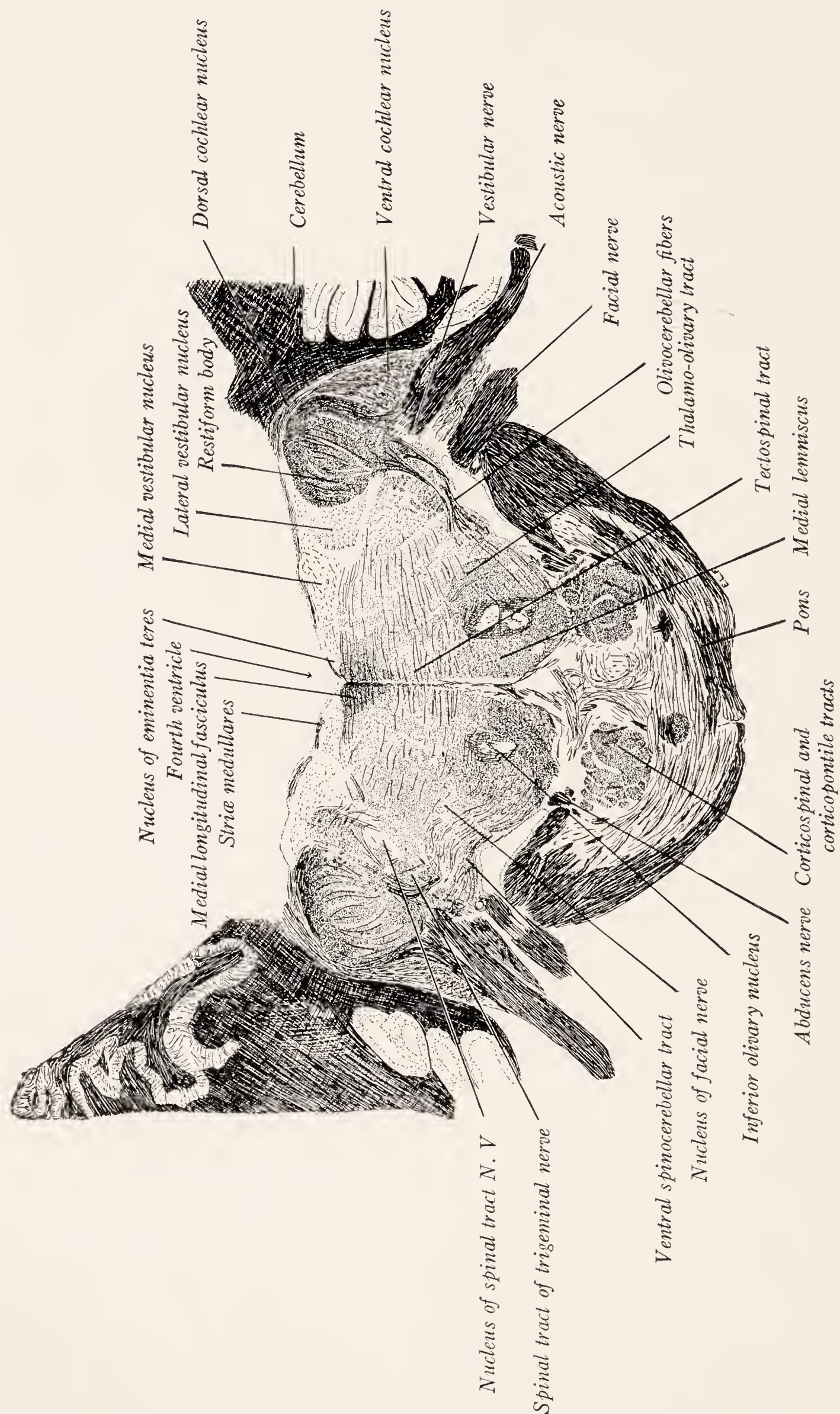

Fig. 278.—Section through the region of transition between the medulla and pons in the plane indicated in Fig. 279. Magnification 3¼.

Figure 278 represents a section passing through the region of transition between the medulla and pons at the level of the cochlear nerve and nuclei. A portion of the cerebellum has been left on each side. A few fibers of the striae medullares are seen in the floor of the fourth ventricle. On each side of the midline is the small nucleus of the eminentia teres. Lateral to it the medial vestibular nucleus occupies about two-thirds of the gray matter beneath the floor of the fourth ventricle. Still farther lateralward and in close apposition to the restiform body is the lateral vestibular nucleus. The restiform body has assumed a rounded outline and is separated from the cerebellum by the fibers and nuclei of the cochlear nerve. The dorsal cochlear nucleus is situated dorsolateral to and molded around the restiform body. It contains many fibers with a curvature parallel to the surface of the restiform body. The ventral cochlear nucleus rests upon the ventrolateral aspect of the restiform body, and has a characteristic lacy texture. The acoustic nerve consists of two parts. One part, the cochlear nerve, terminates in the cochlear nuclei. The other part, known as the vestibular nerve, enters the brain stem ventral to the restiform body. It inclines rostrally as well as dorsally and its further course can be seen in the next section. It terminates in the vestibular nuclei. The facial nerve is a heavy strand of fibers ventromedial to the acoustic nerve. It emerges from the brain stem beneath the caudal border of the pons. The abducens nerve, which also has its superficial origin in the groove between the pons and the medulla, can be seen on the left side of the illustration. The spinal tract and nucleus of the trigeminal nerve and a few olivocerebellar fibers pass through the tract. The ventral spinocerebellar tract maintains the same relative position ventral to the spinal tract of the trigeminal nerve. The thalamo-olivary tract can be readily distinguished in the ventral part of the reticular substance dorsolateral to the rostral tip of the inferior olivary nucleus. The pyramids at this level have become embedded in the pons. In the longitudinal fiber bundles of the pons the corticospinal fibers, which we have traced rostrally in the pyramids, become intermingled with corticopontile fibers. The transverse fibers of the pons form a conspicuous band curved across the ventral part of the section. The medial lemniscus is undergoing a change in shape, flattening dorsoventrally and spreading out laterally on the ventral side of the rostral tip of the inferior olivary nucleus. The tectospinal tract and the medial longitudinal fasciculus retain their positions near the midline in the dorsal part of the reticular formation. The medial longitudinal fasciculus stands out prominently as a compact group of fibers, while the tectospinal fibers are not so compactly arranged.

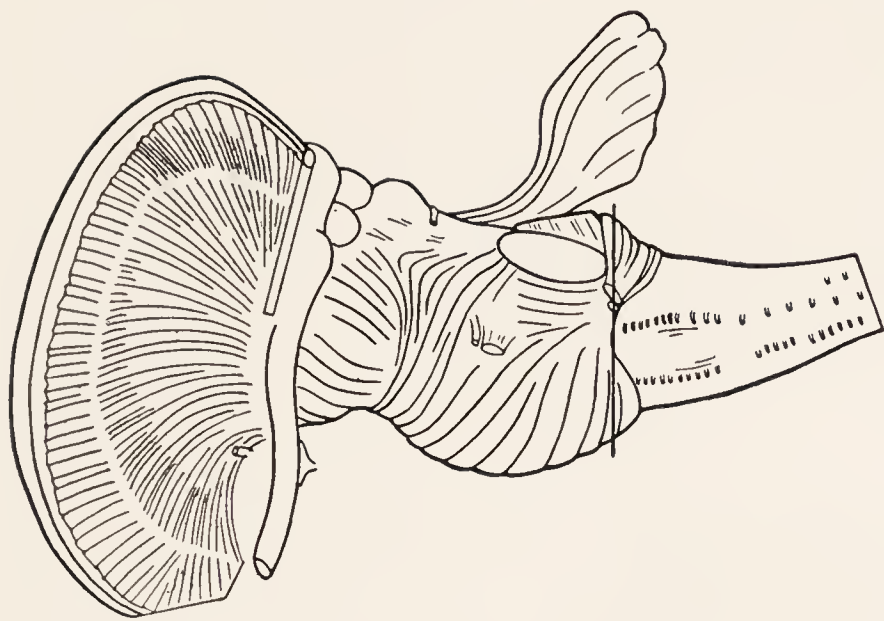

Fig. 279.

Figure 280 represents a section passing through the pons at the level of the nucleus of the facial nerve. The pons can be divided into two parts. The ventral or basilar part of the pons consists of transverse and longitudinal fibers separated by irregular masses of gray matter, the nuclei pontis. The transverse fibers are divisible into two groups, the superficial and deep strata, and are continuous laterally with the fibers of the brachium pontis. The longitudinal fibers belong to the corticospinal, corticobulbar, and corticopontile tracts. They form compact bundles of various sizes. The dorsal or tegmental portion of the pons contains all of the tracts which are continued upward from the medulla oblongata with the exception of the corticospinal and corticobulbar tracts. It includes the trapezoid body and everything between this and the fourth ventricle. The gray matter in the floor of the fourth ventricle contains the medial and lateral vestibular nuclei, the latter being situated close to the restiform body. The vestibular nuclei receive fibers from the vestibular nerve. This can be seen along the ventromedial aspect of the restiform body. Some of the fibers of the restiform body can be seen making their way dorsally into the cerebellum on the medial side of the brachium pontis. The spinal tract and nucleus of the trigeminal nerve are not so conspicuous as they were at lower levels, but can be distinguished ventromedial to the restiform body. The nucleus of the facial nerve is a small, rounded area of gray matter situated in the ventrolateral part of the tegmental portion of the pons. Fibers which take origin in this nucleus can be seen passing dorsalward toward the floor of the fourth ventricle where at a higher level they form the genu of the facial nerve (see Fig. 124) and again pass ventralward. In this second part of their course they form a large and well-defined bundle of fibers which can be seen in this section occupying a position ventromedial to the spinal tract of the trigeminal nerve. The rounded mass of gray matter ventral to the facial nucleus is the caudal end of the superior olivary nucleus. The thalamo-olivary tract is prominent just medial to the facial and olivary nuclei. The medial lemniscus is now represented as a flattened band of fibers with its greatest dimension in a transverse instead of an anteroposterior direction. The medial longitudinal fasciculus has assumed a triangular shape and lies near the floor of the fourth ventricle close to the midline. The tectospinal tract lies ventral to it.

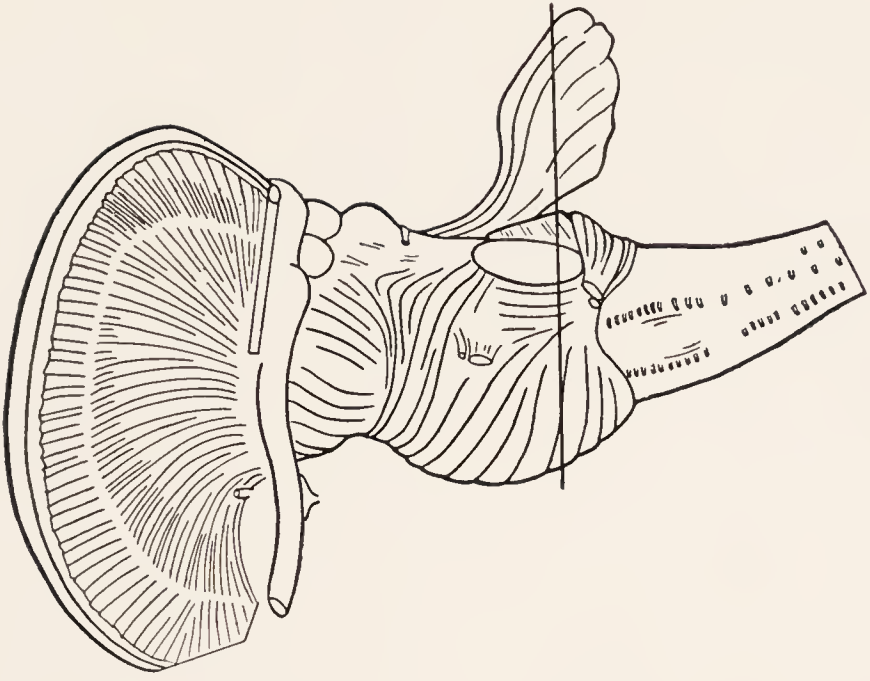

Fig. 281.

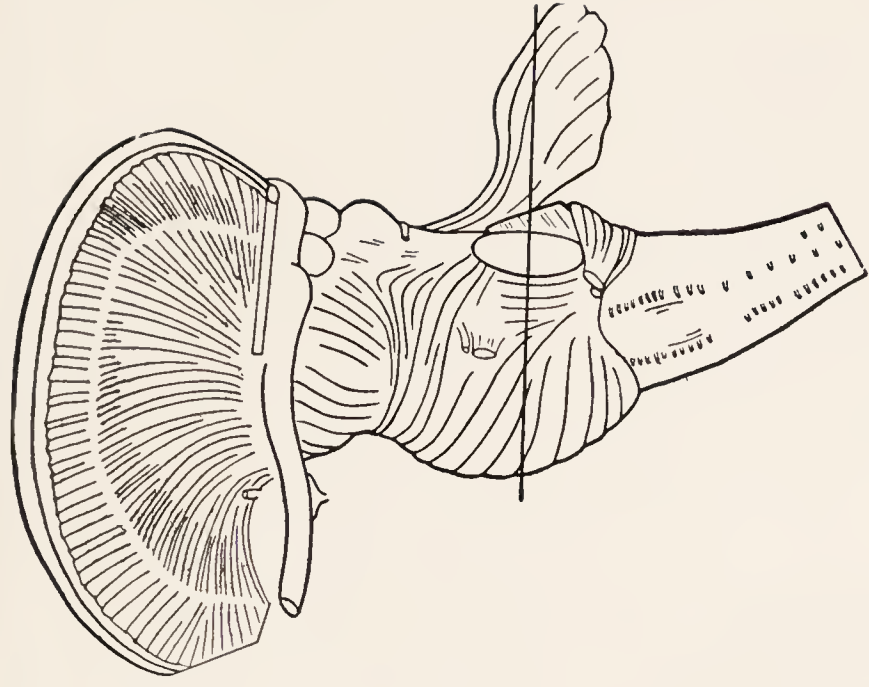

Fig. 283.

Figure 282 represents a section passing through the pons at the level of the facial colliculus. The fourth ventricle is somewhat narrower at this level, and in its floor there is on each side of the midline a rounded eminence, the facial colliculus, formed by the genu of the facial nerve. The depression lateral to the facial colliculus is the fovea superior. Beneath the lateral part of the floor of the fourth ventricle and in close relation to the restiform body and cerebellum is the superior vestibular nucleus. The vestibulocerebellar fasciculus runs to the cerebellum along the medial side of the restiform body. On the right side of the section the restiform body can be seen upon the medial side of the brachium pontis. Its fibers stream dorsolateral into the cerebellum. Ventral to the restiform body the spinal tract and nucleus of the trigeminal nerve are represented by patches of light and dark stipple. Medial to these are two light rounded areas. The most dorsally placed is the nucleus of the facial nerve, the ventral one, the superior olivary nucleus. Medial to these two nuclei is the thalamo-olivary tract represented in fine compact stipple. Ventral to it and spread out along the border of the dorsal part of the deep stratum of the pons is the medial lemniscus, now a flat band of longitudinally coursing fibers. It is represented in the drawing by stipple and is traversed by the transversely coursing fibers of the trapezoid body which cross in the median raphe. Fibers of the trapezoid body arise in the ventral nucleus of the cochlear nerve. They form connections with the superior olive of the same or opposite side and turn rostrally at the lateral border of the contralateral olive to form the lateral lemniscus. The medial longitudinal fasciculus is represented as a darkly stippled triangular region beneath the floor of the fourth ventricle on each side of the midline. Just dorsolateral to it is a small elliptical stippled area which represents the fibers forming the genu of the facial nerve. Here they are cut transversely in their course rostral along the medial border of the nucleus of the abducens nerve. This nucleus lies close to the floor of the fourth ventricle between two strands of nerve fibers passing ventrally. The most lateral of these is the second portion of the facial nerve passing ventrally, laterally, and caudally to make its exit from the brain stem. The more medial strand of fibers comes from the abducens nucleus and forms the abducens nerve. The ventral part of the pons and the brachium pontis make up the larger part of the section. Ventral to the medial lemniscus and trapezoid body is the deep stratum of transverse pontile fibers. The corticospinal, corticobulbar, and corticopontile tracts in the middle of the pons are broken up into bundles which are separated by transverse fibers and pontile nuclei. In these nuclei the corticopontile fibers end and the transverse fibers take their origin. It is evident from the section that these transverse fibers are continued into and form the brachium pontis.

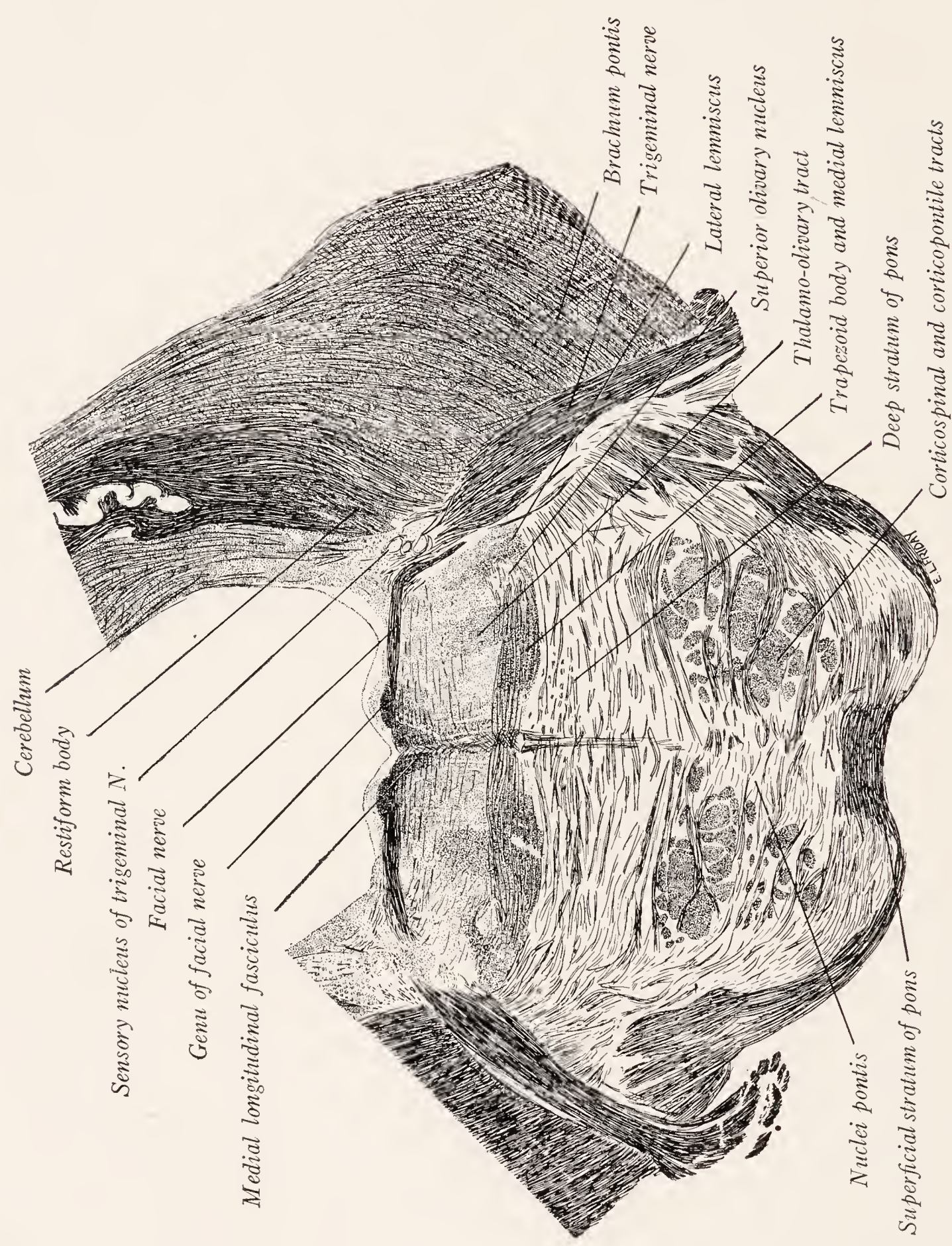

Fig. 284.—Section through the pons at the level of the trigeminal nerve in the plane indicated in Fig. 285. Magnification $3\frac{3}{4}$.

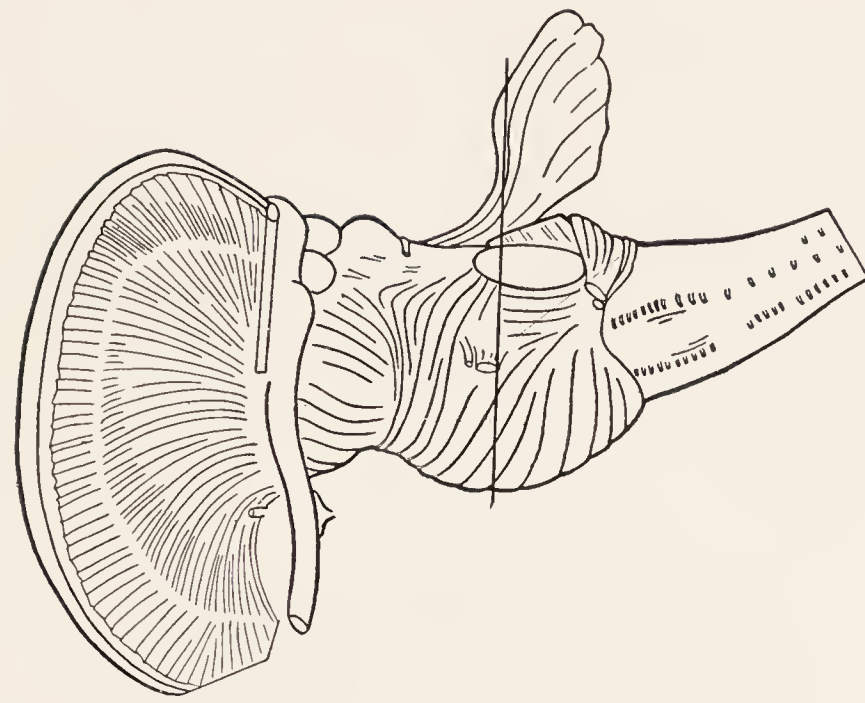

Fig. 285.

Figure 284 represents a section passing through the pons at the level of the trigeminal nerve. The cerebellum forms the lateral wall and roof of the fourth ventricle and it receives fibers from the restiform body and brachium pontis. The facial colliculi are evident as elevations in the floor of the fourth ventricle. Ventral to the restiform body is a lightly stippled area, the sensory nucleus of the trigeminal nerve. It is a continuation of the column of gray matter which in the spinal cord was designated as the substantia gelatinosa Rolandi, and in the medulla was the nucleus of the spinal tract of the trigeminal nerve. Here it is cut at the point of transition between the spinal and main sensory nuclei. The trigeminal nerve can be seen cutting diagonally across the pons where it joins the brachium pontis. Descending fibers from this nerve form the spinal tract of the fifth nerve which could be seen in all of the preceding sections, but is not present at this level. Medial to the nerve in the most ventral part of the reticular substance is the lateral lemniscus. It represents the continuation of the trapezoid body whose fibers turn rostrad along the lateral border of the superior olive. The superior olive, medial lemniscus and trapezoid body appear very much as they did in the preceding section. The medial lemniscus which consists of longitudinal fibers is represented by stipple and the fibers of the trapezoid body run horizontally through it. Near the center of the tegmental portion of the pons is the thalamo-olivary tract. The medial longitudinal fasciculus appears as it did in the preceding section. Beneath the facial colliculus is seen the rostral part of the genu of the facial nerve at the point where the fibers are beginning to turn laterally. The ascending part of the genu run laterally beneath the floor of the fourth ventricle and then turn ventrally not far from the trigeminal nerve (see Fig. 124). The abducens nucleus is not present at this level. In the ventral part of the pons the bundles of corticospinal and corticospinal fibers are more widely separated than at preceding levels.

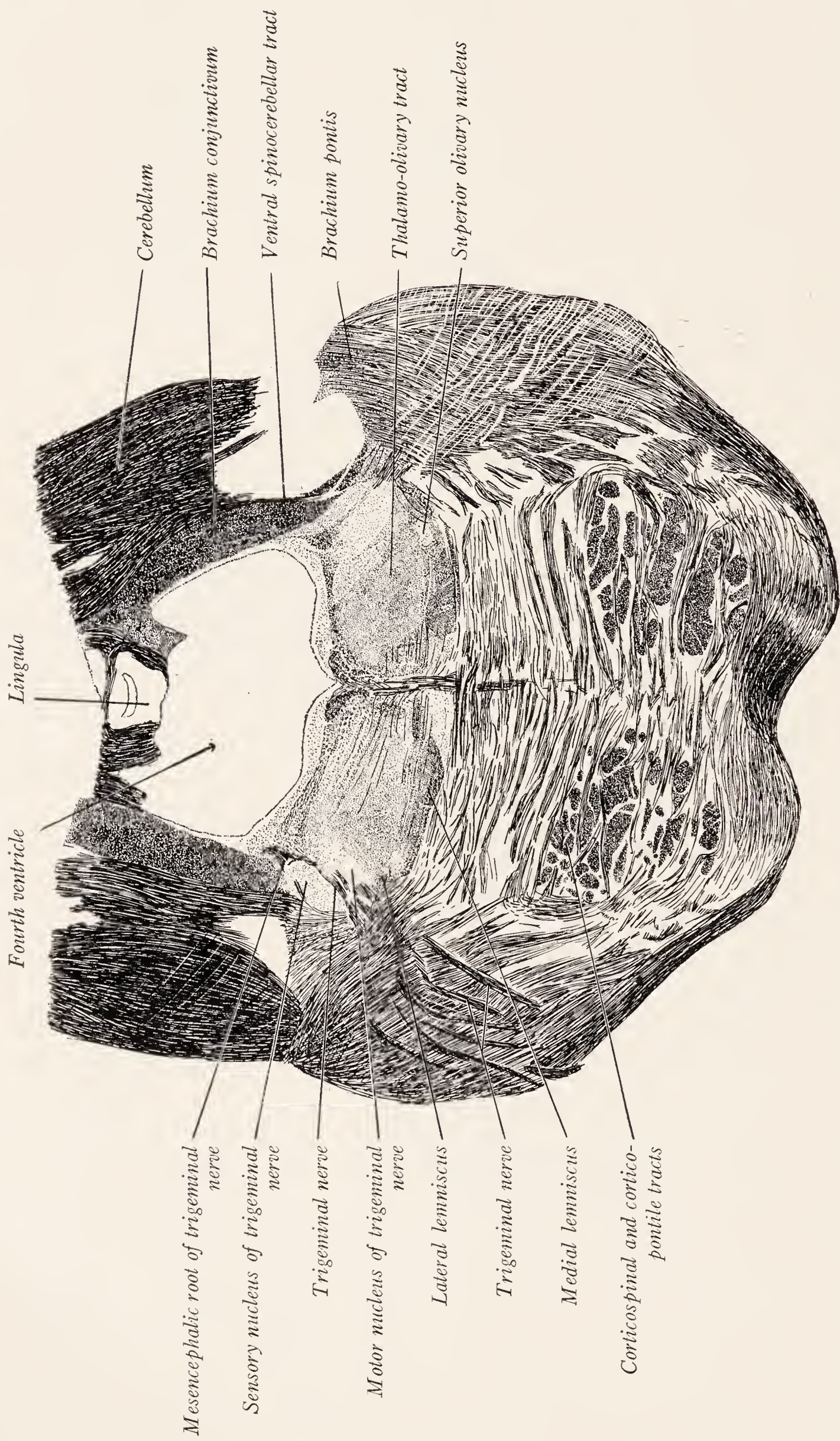

Fig. 286.—Section through the pons at the level of the motor and main sensory nuclei of the trigeminal nerve in the plane indicated in Fig. 287. Magnification $3\frac{3}{4}$.

Figure 286 represents a section through the pons at the level of the motor and main sensory nuclei of the trigeminal nerve. The fourth ventricle has decreased considerably in size and is bounded laterally by the superior cerebellar peduncles or brachia conjunctiva. The anterior medullary velum which forms the roof of the ventricle at this point has been torn and the lingula of the cerebellum has been protruded into the ventricle. The brachium conjunctivum appears as a vertical flattened plate of fibers. It is the main efferent pathway from the cerebellum and consists of fibers which take origin in the dentate nucleus. Coursing dorsolward over the lateral surface of the brachium conjunctivum are the fibers of the ventral spinocerebellar tract which have been continued upward from the medulla oblongata in the lateral part of the reticular substance of the pons. They wind about the brachium conjunctivum and enter the anterior medullary velum in which they pass into the vermis. Ventral to the brachium conjunctivum is a triangular bundle of fibers belonging to the mesencephalic root of the trigeminal nerve. This is continuous with the strand of fibers of the trigeminal nerve which divides the lightly stippled area seen in the lateral part of the tegmental portion of the pons into two oval masses. The one situated dorsolateral to the nerve-strand is the main sensory nucleus and the one medial to it is the motor nucleus. From these nuclei scattered bundles of fibers of the trigeminal nerve run ventrolaterally through the brachium pontis to make their exit at the lateral border of the pons. The medial lemniscus and superior olivary nucleus have the same appearance as in the preceding section, but only a few scattered fibers of the trapezoid body can be seen. The lateral lemniscus can be distinguished on the lateral side of the superior olivary nucleus. Dorsal to the superior olive and the lateral part of the medial lemniscus, and medial to the motor nucleus of the trigeminal nerve is the thalamo-olivary tract. The character of the basilar portion of the pons does not differ from that of lower levels except that there are more corticopontile fibers which have not yet reached their termination in the nuclei pontis. These fibers together with those of the corticobulbar and corticospinal tracts form numerous bundles rather widely separated by transverse fibers and nuclei pontis.

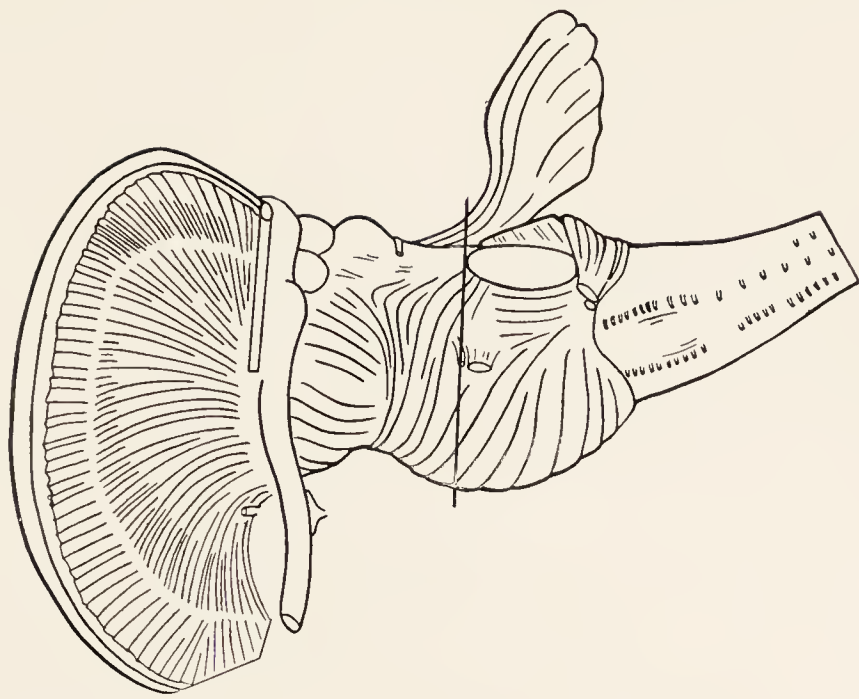

Fig. 287.

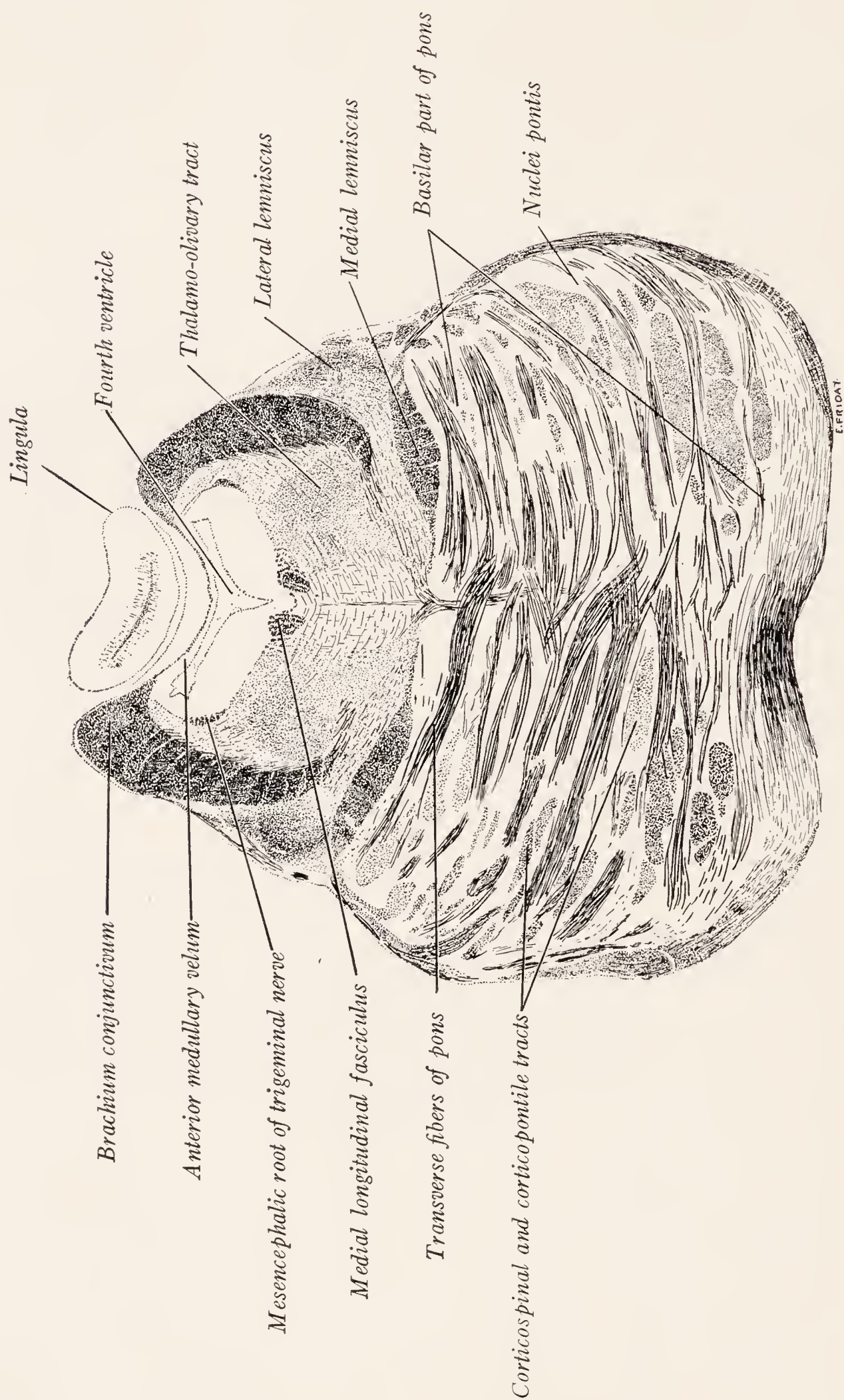

Fig. 288.—Section through the rostral part of the pons in the plane indicated in Fig. 289. Magnification 4½.

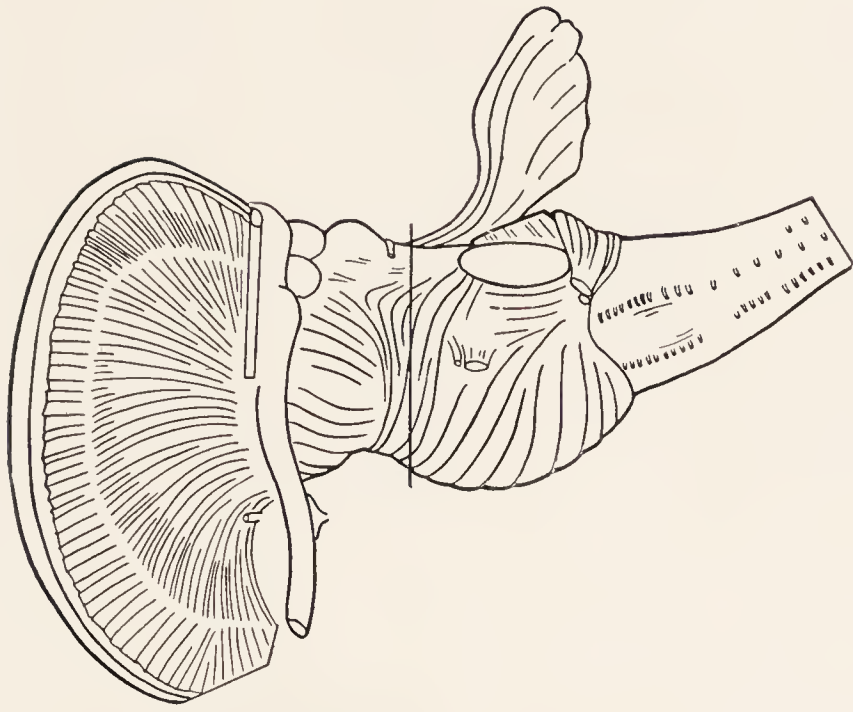

Fig. 289.

Figure 288 represents a section passing through the rostral part of the pons. The fourth ventricle is seen near its rostral extremity where it becomes narrow before it connects with the cerebral aqueduct. The lingula of the cerebellar vermis rests upon the dorsal surface of the anterior medullary velum, which joins the dorsal borders of the two brachia conjunctiva. The brachium conjunctivum has sunken more deeply into the dorsal part of the pons and has assumed a crescentic shape. At its ventral border some fibers can be seen streaming medially toward the decussation illustrated in the next figure. At the lateral border of the central gray matter the mesencephalic root of the trigeminal nerve is represented as a small bundle of fibers cut transversely. On each side of the midline close to the floor of the fourth ventricle is seen the medial longitudinal fasciculus. The thalamo-olivary tract is located near the center of each lateral half of the tegmental part of the pons. The medial lemniscus is flattened anteroposteriorly as in the preceding sections and lies along the ventral border of the tegmental portion of the pons. It has assumed a more lateral position than in the preceding sections. The lateral lemniscus has been displaced lateralward and dorsalward so that it lies lateral to the ventral part of the brachium conjunctivum. The corticospinal and corticopontile tracts are widely scattered through the basilar portion of the pons so that there is no compact deep stratum of transverse fibers. The superficial stratum is, however, better defined.

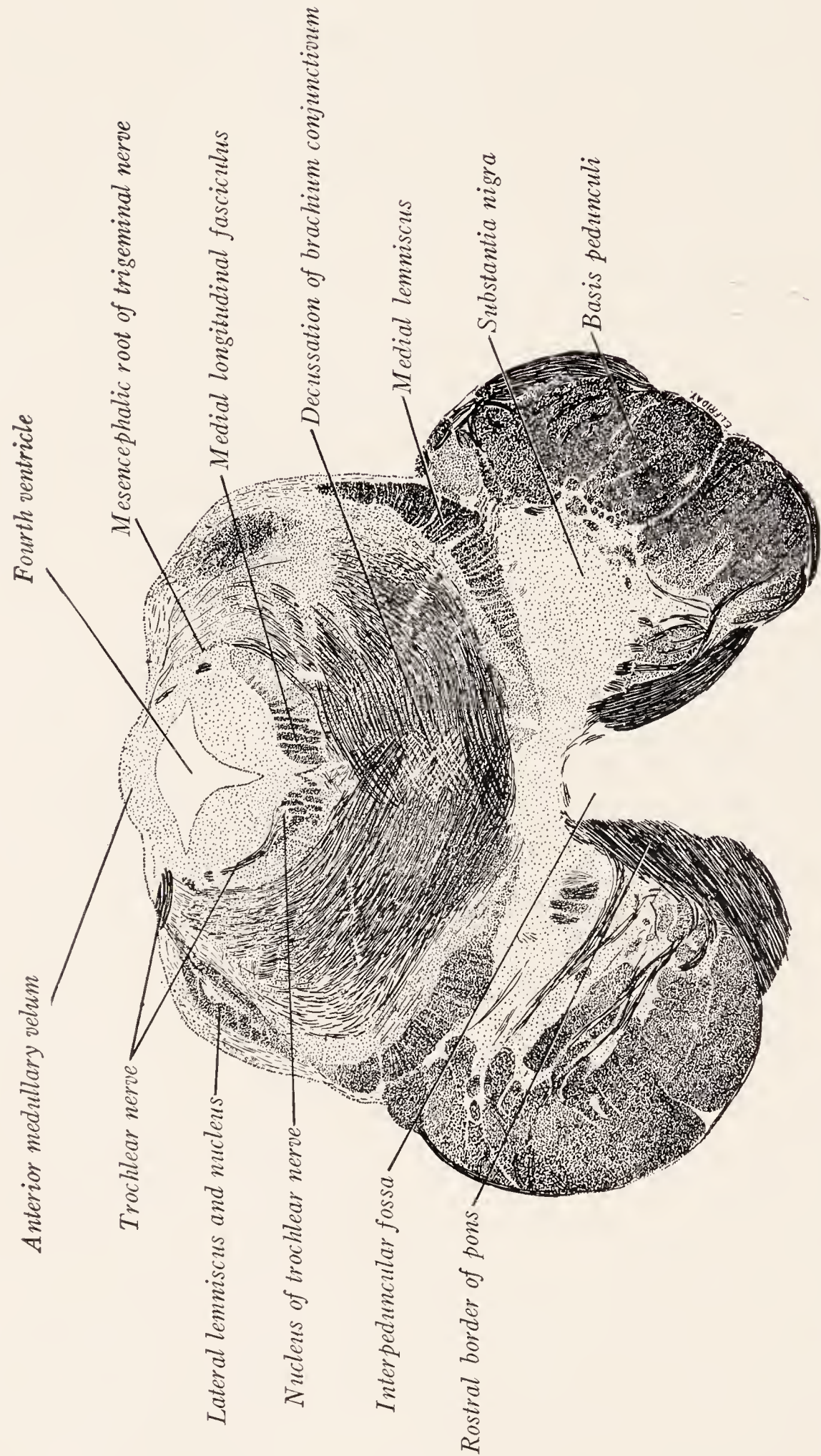

Fig. 290.—Section through the mesencephalon at the border of the pons in the plane indicated in Fig. 291. Magnification 4½.

Figure 290 represents a section passing through the midbrain at the level of the decussation of the brachia conjunctiva and through the region of transition between the fourth ventricle and cerebral aqueduct. Several short strands of heavy fibers are seen near the lateral border of the central gray matter. These belong to the trochlear nerve which courses dorsally around the aqueduct and decussates in the anterior medullary velum and makes its exit from it. In the ventral part of the central gray matter on the left side the most caudal tip of the nucleus of the trochlear nerve can be seen with some of the fibers leaving it. Just ventral to it the medial longitudinal fasciculus is represented by heavy stipple and spreads out laterally along the border of the central gray matter. The mesencephalic root of the trigeminal nerve is smaller than in the preceding section, but can be distinguished near the lateral border of the central gray substance. The lateral lemniscus has migrated dorsally until it now lies in the most dorsolateral part of the section. The nucleus of the lateral lemniscus appears on the left side as a light area in the center of the heavily stippled tract. Fibers of the brachia conjunctiva can be seen coursing medialward in a broad band and decussating at the midline. The crossing fibers are more closely packed in the ventral and dorsal portions of the decussation than in the intermediate portion. The medial lemniscus has migrated dorsolateralward and assumed a crescentic shape. It lies along the ventrolateral margin of the tegmentum. The lightly stippled region ventral to the medial lemniscus represents the substantia nigra, which is composed of gray matter containing pigmented cells, from which the region receives its name. The corticospinal, corticobulbar, and corticopontile tracts have emerged from the rostral border of the pons and form a thick plate of white matter on the ventrolateral aspect of the cerebral peduncle. This is known as the basis pedunculi. The mass of fibers in the basis pedunculi which contains these tracts is much greater than that in the pyramid of the medulla oblongata (see Fig. 274). This difference is due chiefly to the termination of the corticopontile fibers in the pontile nuclei. The cerebral peduncles project forward on each side and the space between them is a part of the interpeduncular fossa. The section was cut close to the rostral border of the pons and a few pontile fibers can be seen upon the surface of the cerebral peduncles.

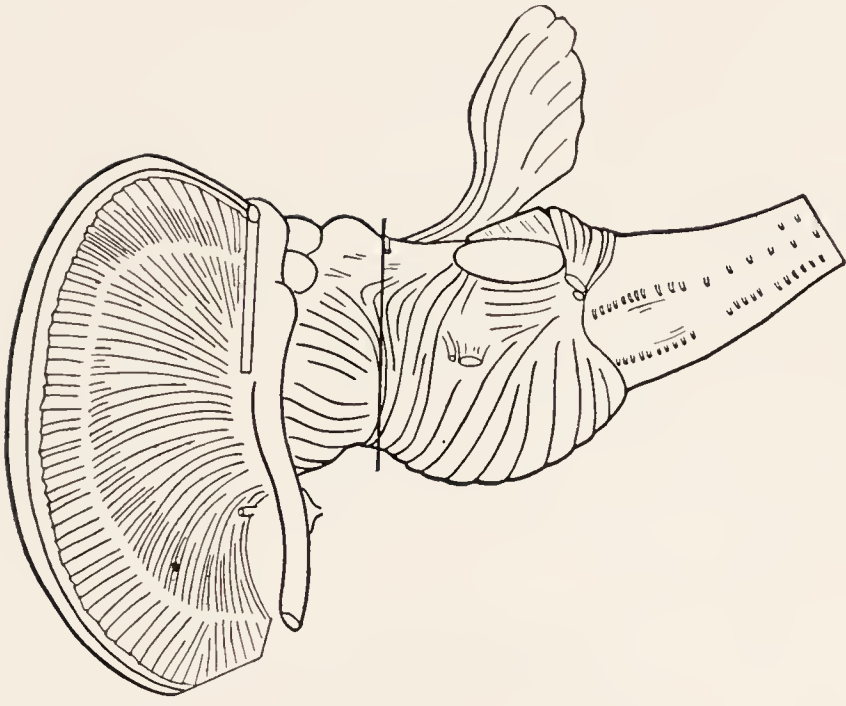

Fig. 291.

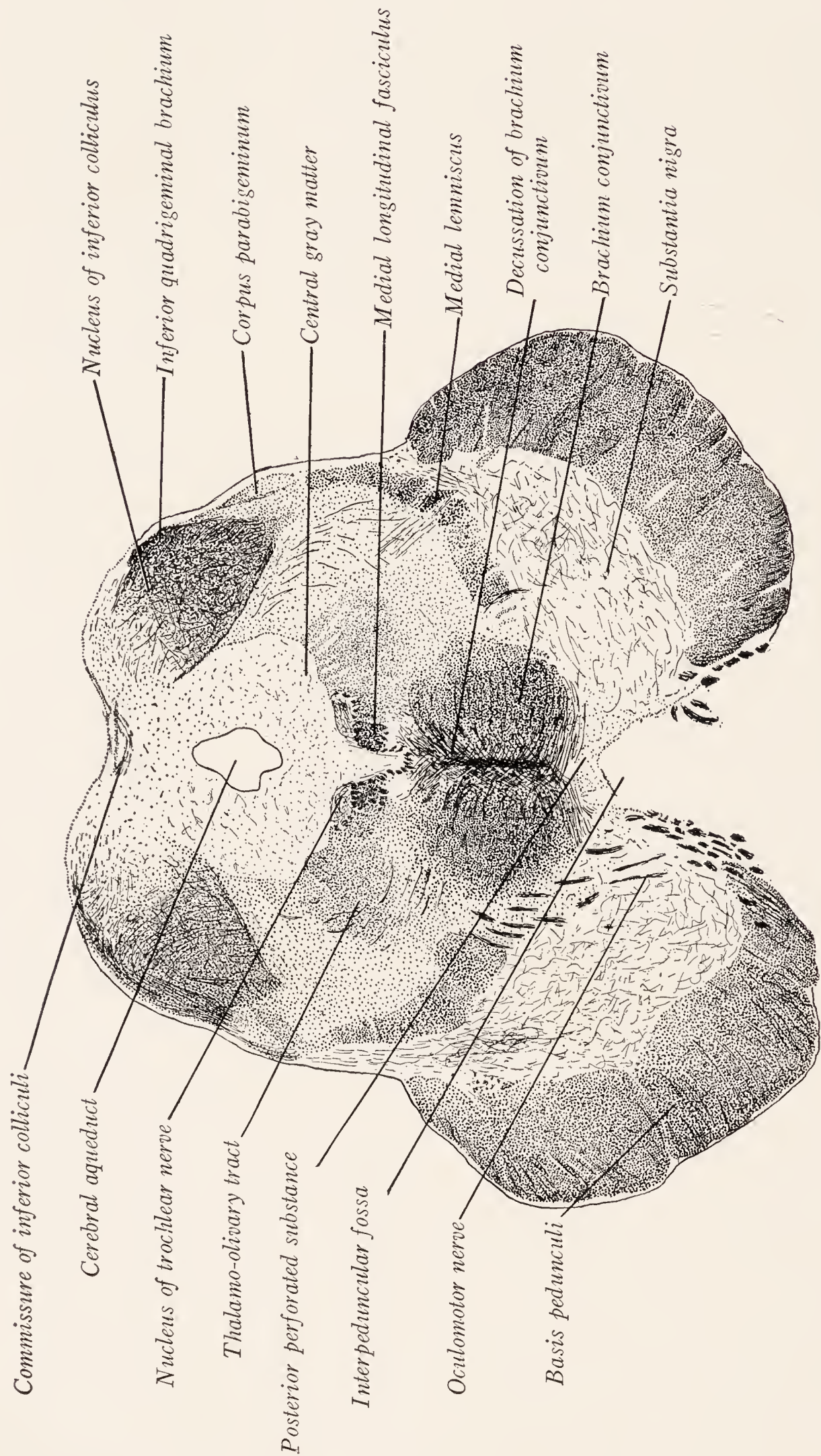

Fig. 292.—Section through the mesencephalon at the level of the inferior colliculus in the plane indicated in Fig. 293. Magnification 4½.

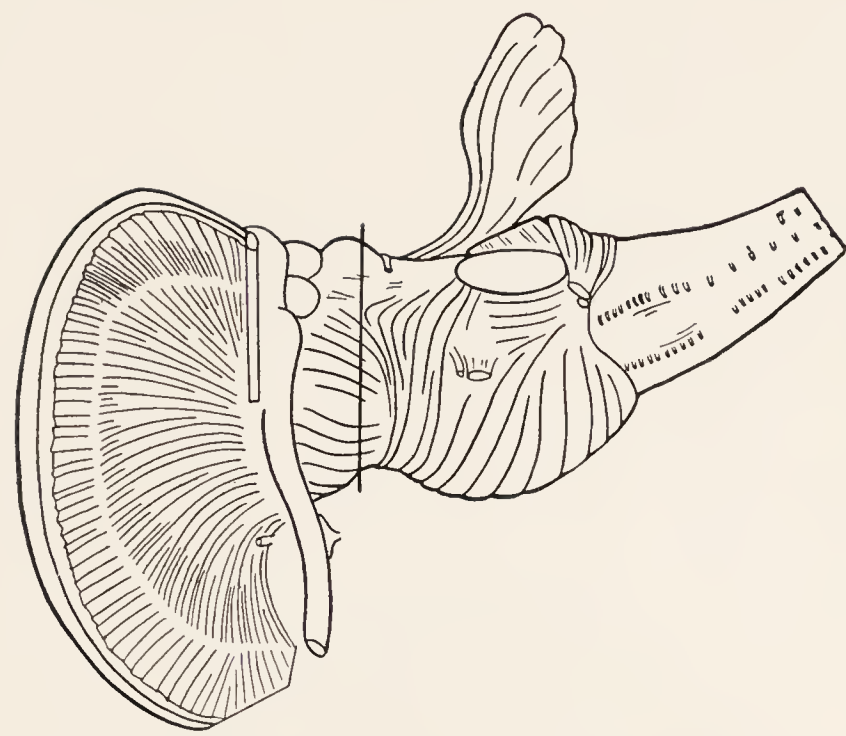

Fig. 293.

Figure 292 represents a section passing through the midbrain at the level of the inferior colliculus. The tectum of the mesencephalon lies dorsal to the central canal. It consists of the lamina quadrigemina in which are seen the elevations known as colliculi. The section passes through the caudal pair of elevations or the inferior colliculi. The cerebral aqueduct is surrounded by a thick lamina of central gray matter. The ventral part of the section is formed by the cerebral peduncles in which there may be distinguished the tegmentum and basis pedunculi and between these parts the substantia nigra. The tegmentum is continuous across the midline, while the two bases pedunculi are separated by the interpeduncular fossa. The nucleus of the inferior colliculus is surrounded by a capsule of fibers derived from the lateral lemniscus. The section passes through the caudal border of the nucleus and the capsule which covers it. Lateral to this nucleus is the inferior quadrigeminal brachium which also consists of fibers derived from the lateral lemniscus. The corpus parabrachiale is a mass of gray matter situated ventrolateral to the nucleus of the inferior colliculus and in close relation to the dorsal extremity of the medial lemniscus. This lemniscus is curved with concavity directed dorsomedially and lies at the ventrolateral border of the tegmentum close to the substantia nigra. The trochlear nucleus is a well-defined ovoid mass just dorsal to the medial longitudinal fasciculus. Lateral to it is the thalamo-olivary tract. The rostral end of the decussation of the brachia conjunctiva appears in the midline and the densely packed rounded masses on each side are formed by the fibers of the brachia which have crossed at a lower level and turned rostrally. Passing between the medial lemniscus and the brachium conjunctivum are a number of short strands of fibers belonging to the oculomotor nerve. They make their exit through the oculomotor sulcus. The substantia nigra has increased in extent and fills the space between the medial lemniscus and brachium conjunctivum dorsally and the basis pedunculi ventrally and laterally. The gray matter forming the floor of the interpeduncular fossa at this level is known as the posterior perforated substance because it is perforated by numerous blood vessels. The basis pedunculi forms a broad crescentic plate of densely packed fibers. The corticopontile tracts occupy its medial and lateral fifths and the corticospinal tract the intermediate three-fifths. The basis pedunculi contains in addition the fibers of the corticobulbar tracts (Fig. 117).

Figure 293 represents a section passing through the midbrain at the level of the superior colliculus. The tectum of the mesencephalon lies dorsal to the central canal. It consists of the lamina quadrigemina in which are seen the elevations known as colliculi. The section passes through the rostral pair of elevations or the superior colliculi. The cerebral aqueduct is surrounded by a thick lamina of central gray matter. The ventral part of the section is formed by the cerebral peduncles in which there may be distinguished the tegmentum and basis pedunculi and between these parts the substantia nigra. The tegmentum is continuous across the midline, while the two bases pedunculi are separated by the interpeduncular fossa. The nucleus of the superior colliculus is surrounded by a capsule of fibers derived from the lateral lemniscus. The section passes through the rostral border of the nucleus and the capsule which covers it. Lateral to this nucleus is the superior quadrigeminal brachium which also consists of fibers derived from the lateral lemniscus. The corpus parabrachiale is a mass of gray matter situated ventrolateral to the nucleus of the superior colliculus and in close relation to the dorsal extremity of the medial lemniscus. This lemniscus is curved with concavity directed dorsomedially and lies at the ventrolateral border of the tegmentum close to the substantia nigra. The trochlear nucleus is a well-defined ovoid mass just dorsal to the medial longitudinal fasciculus. Lateral to it is the thalamo-olivary tract. The rostral end of the decussation of the brachia conjunctiva appears in the midline and the densely packed rounded masses on each side are formed by the fibers of the brachia which have crossed at a lower level and turned rostrally. Passing between the medial lemniscus and the brachium conjunctivum are a number of short strands of fibers belonging to the oculomotor nerve. They make their exit through the oculomotor sulcus. The substantia nigra has increased in extent and fills the space between the medial lemniscus and brachium conjunctivum dorsally and the basis pedunculi ventrally and laterally. The gray matter forming the floor of the interpeduncular fossa at this level is known as the posterior perforated substance because it is perforated by numerous blood vessels. The basis pedunculi forms a broad crescentic plate of densely packed fibers. The corticopontile tracts occupy its medial and lateral fifths and the corticospinal tract the intermediate three-fifths. The basis pedunculi contains in addition the fibers of the corticobulbar tracts (Fig. 117).

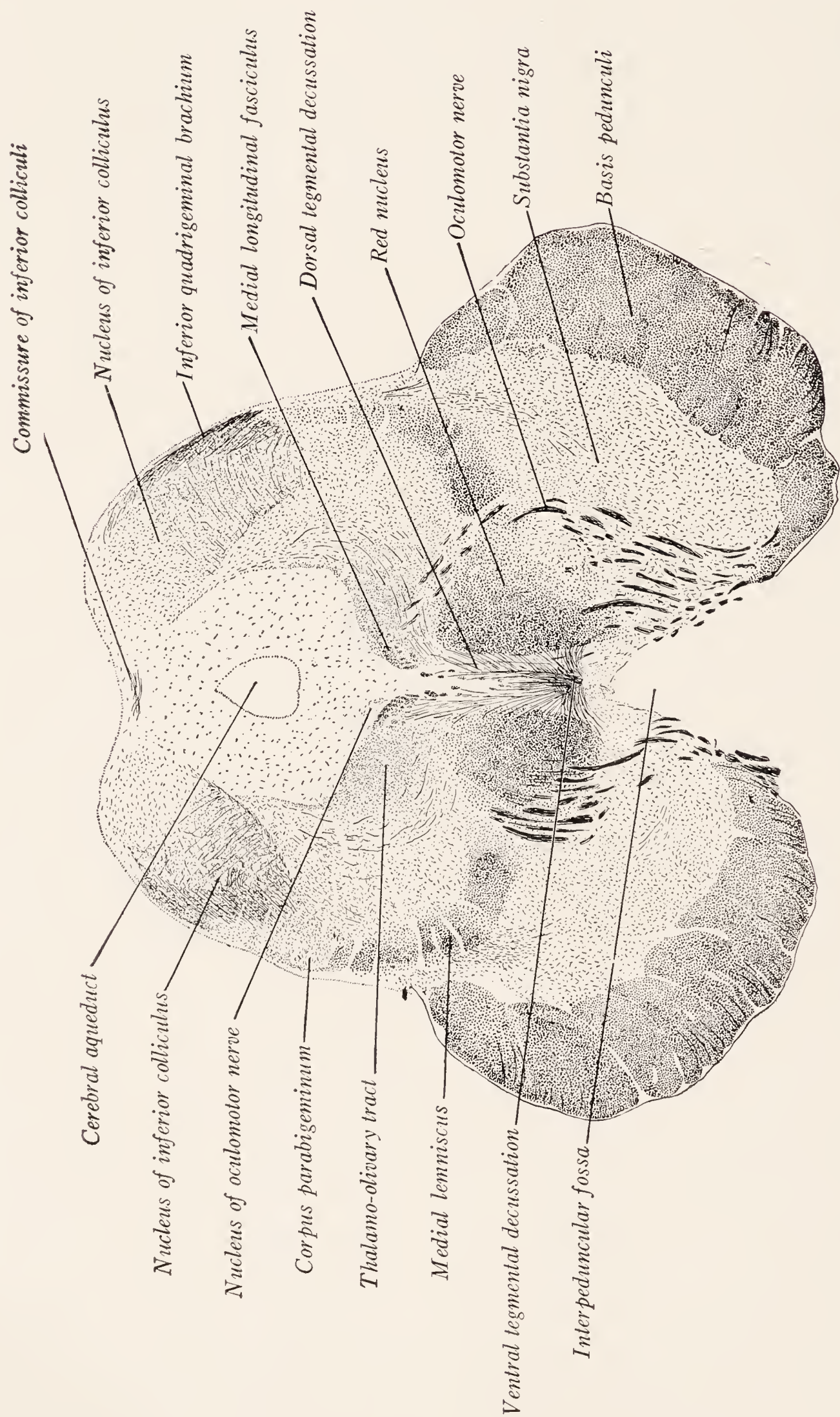

Fig. 294.—Section through the mesencephalon at the level of the inferior colliculus in the plane indicated in Fig. 295. Magnification 4½.

Figure 294 represents a section passing through the mesencephalon at the level of the inferior colliculus and the fountain decussation. The nucleus of the inferior colliculus shows more prominently in this section than in the preceding one. At this level most of the fibers of the lateral lemniscus have terminated in the colliculus, but many fibers can be seen along its lateral surface. Some of these belong to the inferior quadrigeminal brachium through which they run to the medial geniculate body. The medial lemniscus has migrated still further dorsalward. It is a plate of longitudinally coursing fibers which is most compact near the red nucleus, but thins out as it curves dorsolaterally toward the inferior colliculus. The central gray stratum appears the same as in the preceding section. The thalamo-olivary tract retains its position lateral to the medial longitudinal fasciculus. Between the red nuclei there are many decussating fibers. The fibers in the dorsal three-fourths of the field are arranged so that they resemble the spray of a fountain. Their decussation has, therefore, been called the fountain decussation of Meynert or the dorsal tegmental decussation. These fibers come from the tectum and swing around the central gray stratum to the midline. After their decussation they form the tectospinal and tectobulbar tracts. In the ventral fourth of the field between the red nuclei are fibers which arise from these nuclei and cross in the midline. Their decussation is the ventral tegmental decussation or decussation of Forel. In the next section the dorsal and ventral decussations are more widely separated from each other. At this level the fibers of the brachia conjunctiva entering the caudal end of the red nuclei cause them to appear more like large bundles of fibers than cellular masses. Fibers of the oculomotor nerve curve around the lateral part of the red nucleus, pass through the medial part of the substantia nigra and emerge through the oculomotor sulcus into the interpeduncular fossa. The substantia nigra, with the broad band of fibers of the basis pedunculi forming its ventrolateral boundary, appears much the same as it did in the previous section.

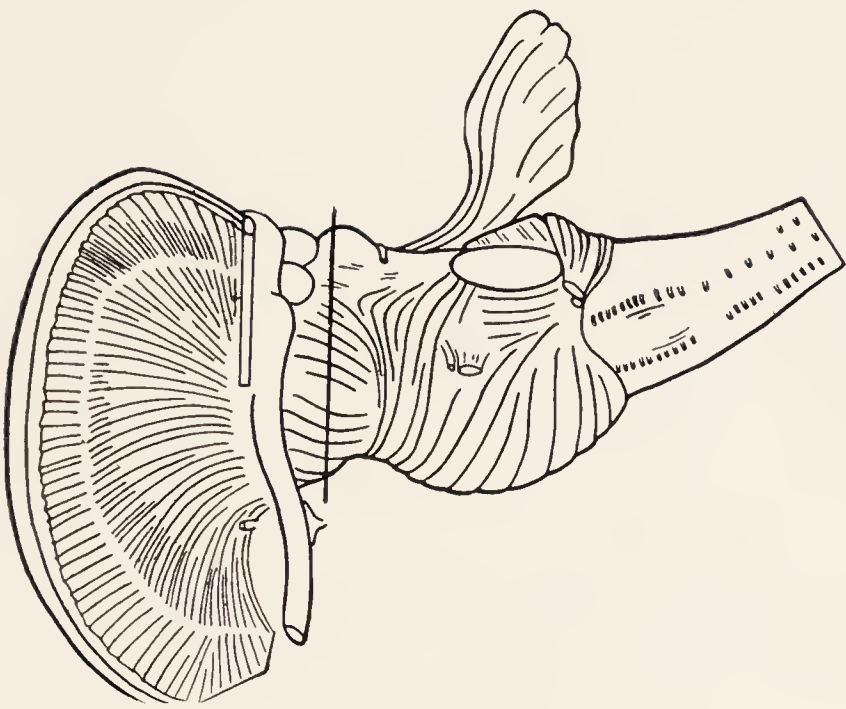

Fig. 295.



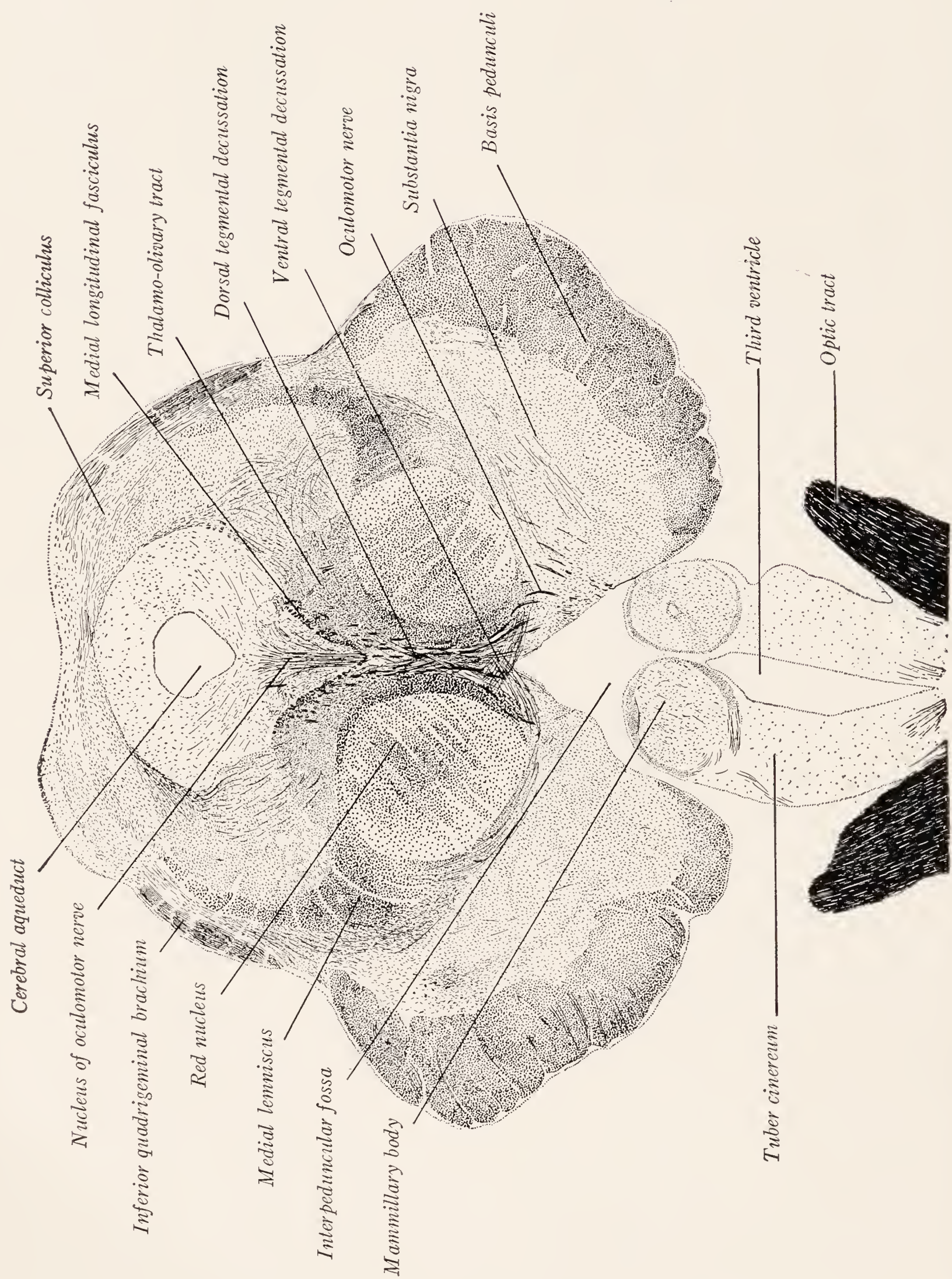

Fig. 296.—Section through the mesencephalon at the caudal borders of the superior colliculi and mammillary bodies in the plane indicated in Fig. 297. Magnification 4½.

Figure 296 represents a section passing through the mesencephalon at the level of the caudal borders of the superior colliculi and of the mammillary bodies. The central gray stratum has widened a little. The inferior quadrigeminal brachium is well defined and is situated at the surface of the section between the superior colliculus and the basis pedunculi. Just medial to this and curving ventrally and medially to the lateral border of the red nucleus is the medial lemniscus. The nucleus of the oculomotor nerve now appears in three parts, paired lateral portions and an unpaired medial one. The medial longitudinal fasciculi have spread out in the form of a V along the lateral edges of the oculomotor nuclei. The thalamo-olivary tract is seen lateral to the medial longitudinal fasciculus and dorsal to the red nucleus. The red nucleus in this section shows more gray matter and fewer fibers than in the preceding one. It is surrounded by a capsule of nerve fibers which is most dense on the medial side of the nucleus. Between the red nuclei two decussations of fibers are seen. The dorsal tegmental decussation is composed of fibers from the tectum which, after crossing, descend as the tectospinal and tectobulbar tracts. The ventral tegmental decussation is made up of fibers from the red nucleus. These cross and turn caudward as the rubrospinal tract. The heavy strands of fibers coursing ventrally between the red nuclei belong to the oculomotor nerves. The substantia nigra and basis pedunculi have been displaced slightly lateralward by the widening of the interpeduncular fossa to receive the mammillary bodies which appear as two round masses lying between the peduncles. The very dark bundles of fibers in the most ventral part of the illustration are parts of the optic tracts. Ventral to the mammillary bodies a part of the third ventricle surrounded by the tuber cinereum may be seen.

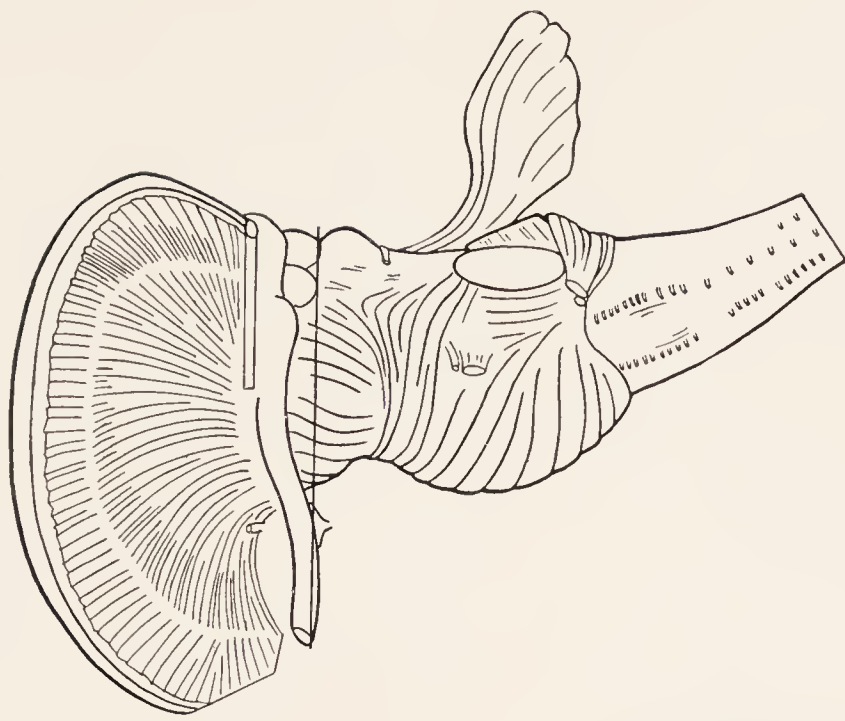

Fig. 297.

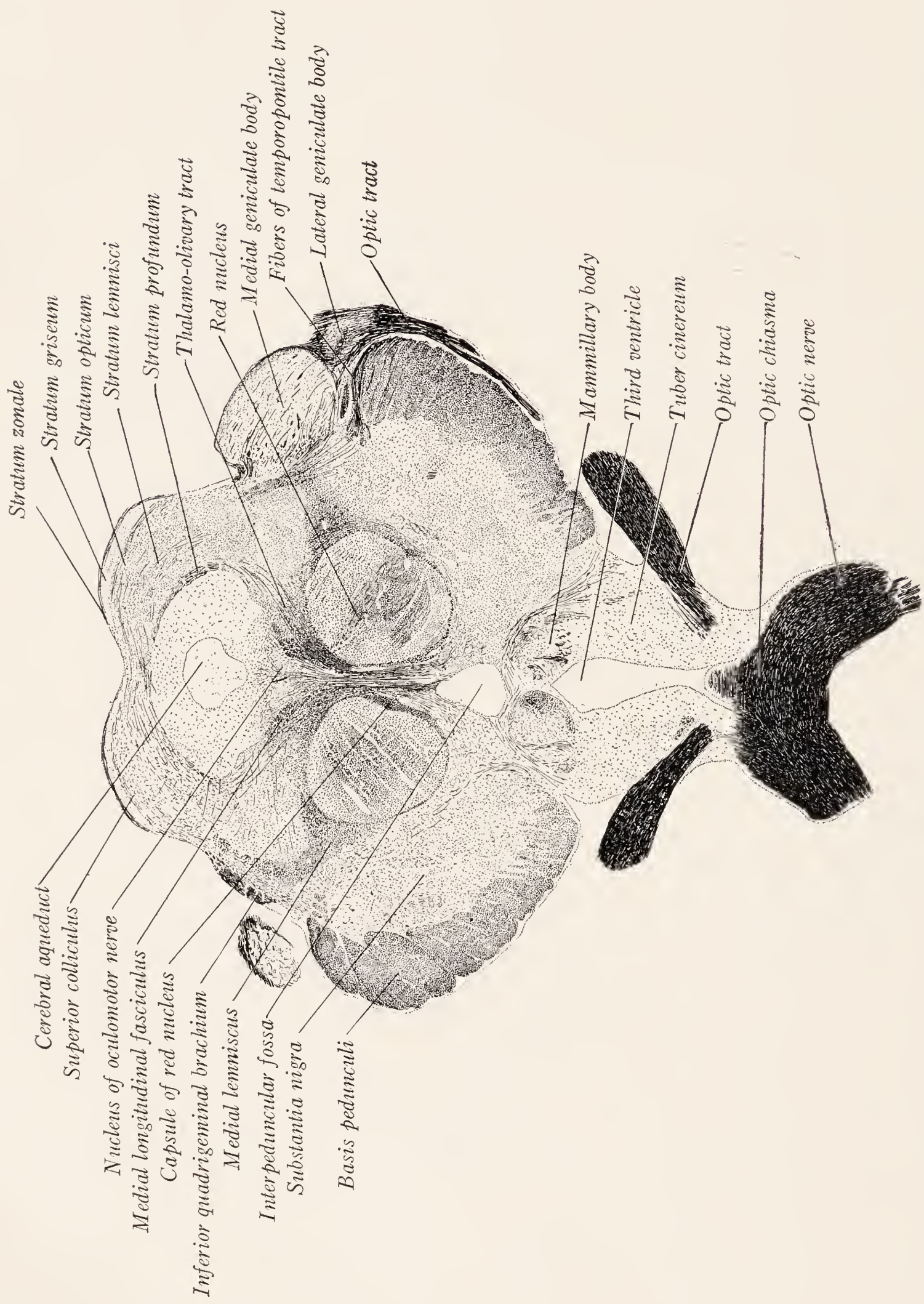

Fig. 298.—Section through the mesencephalon at the level of the superior colliculus and the optic chiasma in the plane indicated in Fig. 299.
Magnification $2\frac{3}{4}$.

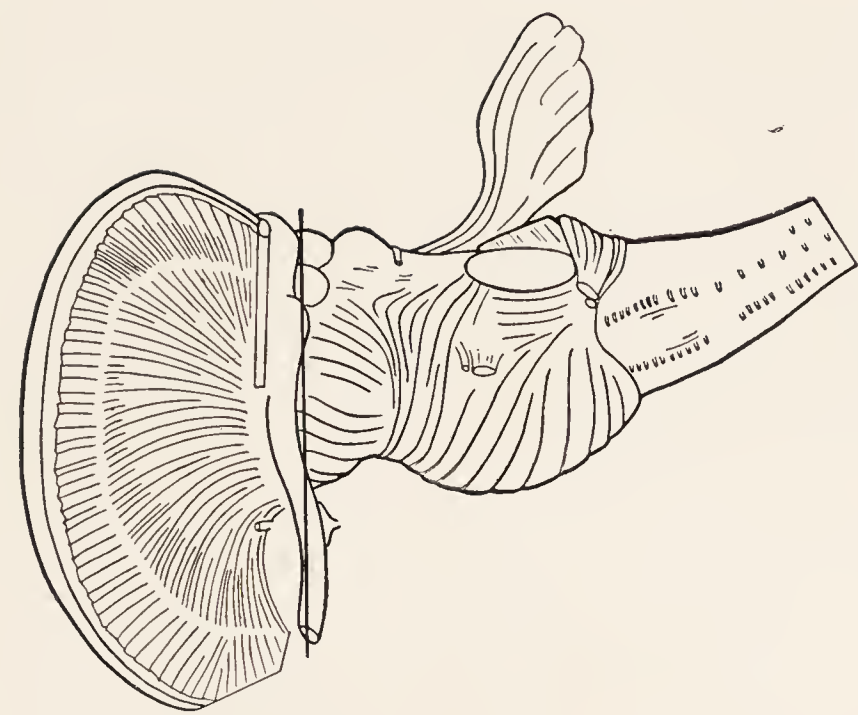

Fig. 299.

Figure 298 represents a section passing through the mesencephalon at the level of the superior colliculus and the optic chiasma. The superior colliculi form the two rostral eminences in the lamina quadrigemina or tectum mesencephali. They are composed of several strata. There is a superficial thin layer of nerve fibers, the stratum zonale. Beneath this is a thicker layer, the stratum griseum, which contains few myelinated fibers and appears to be composed chiefly of gray matter. The next deeper layer, the stratum opticum, contains many fibers. Afferent fibers from the optic tract enter this layer by way of the superior quadrigeminal brachium. The stratum lemnisci lies just beneath the stratum opticum and is also rich in fibers. The thin layer of fibers next to the central gray matter is known as the stratum profundum. It is composed of tectospinal fibers which arise in the superior colliculus and cross the midline in the dorsal tegmental decussation. The inferior quadrigeminal brachium can be seen on the left side of the section. It terminates in the medial geniculate body. This is illustrated on the right side of the figure as a rounded body projecting laterward from the tegmentum just dorsal to the dorsolateral border of the substantia nigra. The connection of the inferior quadrigeminal brachium with the medial geniculate body is illustrated in Fig. 116. The medial lemniscus is sharply curved with concavity directed dorso-medially. Its thickest portion lies near the lateral side of the red nucleus, but it extends laterally and then dorsally in the tegmentum upon the medial side of the medial geniculate body and inferior quadrigeminal brachium. The thalamo-olivary tract lies dorsal to the red nucleus and lateral to the medial longitudinal fasciculus which extends as a flattened plate of dark fibers on each side of the oculomotor nuclei. The thalamo-olivary tract fills the V-shaped interval between the two medial longitudinal fasciculi. The substantia nigra is a broad expanse of gray matter between the tegmentum and the basis pedunculi and between the mammillary and medial geniculate bodies. The basis pedunculi appears very much as it did in more caudal sections. At its dorsolateral border can be seen temporopontile fibers which have come from the sublenticular portion of the internal capsule which lies a short distance farther rostrad (Fig. 300). The interpeduncular fossa has been cut through its short rostral projection dorsal to the mammillary bodies. The mammillary bodies now appear as two rounded masses of gray matter with numerous fibers running through them. Extending ventrally from them is the tuber cinereum surrounding a small portion of the third ventricle. The optic nerves meet and partly cross in the optic chiasma from which the optic tracts are continued backward toward the lateral geniculate bodies.

Oblique sections through the region of transition between midbrain and thalamus are represented by the following five illustrations. The oblique plane of section, although somewhat confusing unless careful attention is paid to the accompanying key figures, makes possible a clear display of the quadrigeminal brachia, fields of Forel, and the ansa lenticularis.

Figure 300 represents a section through the rostral part of the mesencephalon cut at a slightly different angle than the preceding section. It passes through the optic tract, sublenticular part of the internal capsule and the pulvinar of the thalamus

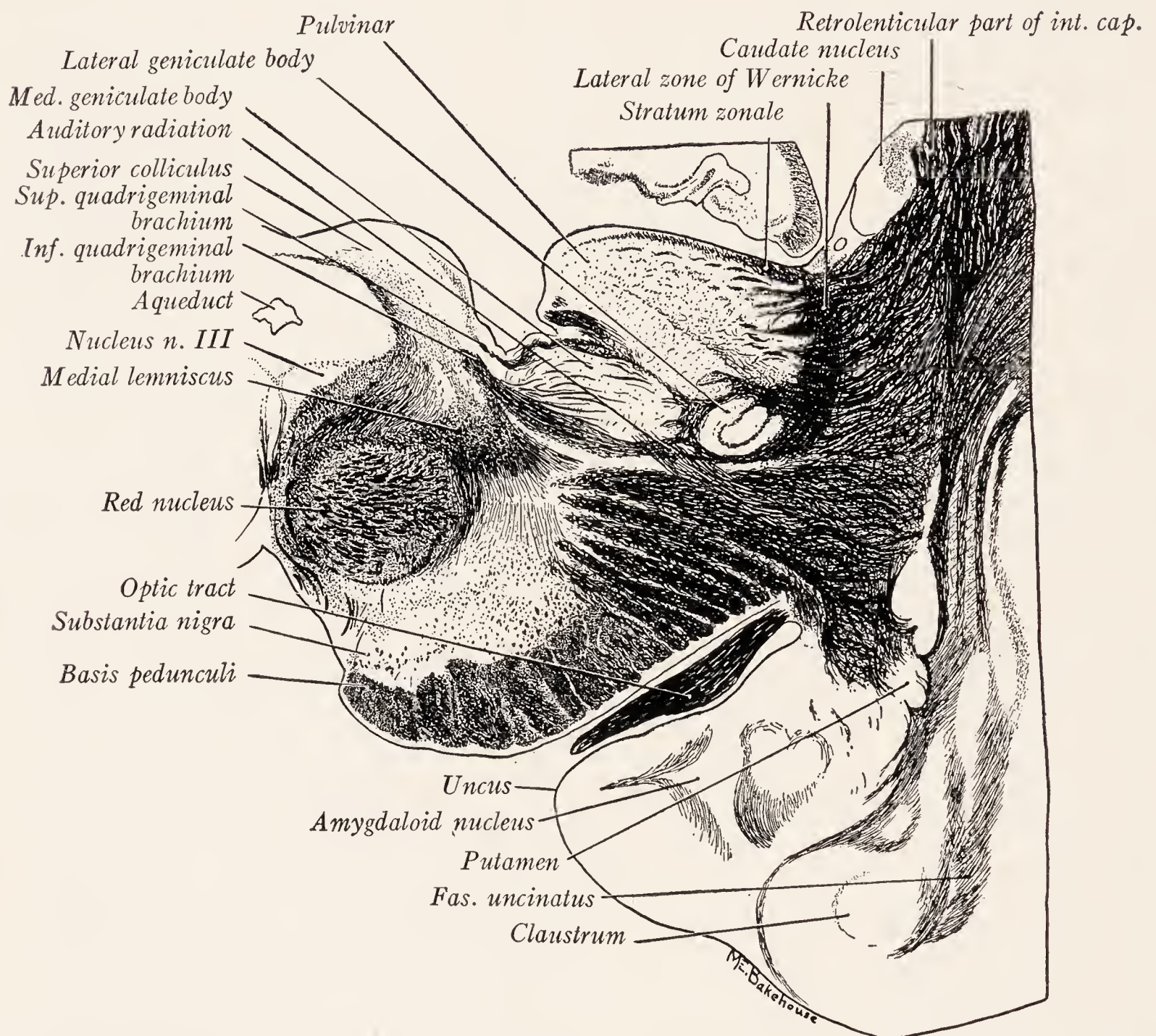

Fig. 300.—Section through the mesencephalon and internal capsule in the plane indicated by Figs. 301 and 302. (Redrawn from Dejerine.)

(Fig. 301), and through the upper end of the mesencephalon (Fig. 302). Under cover of the pulvinar and resting upon the lateral surface of the mesencephalon are the rostral ends of the medial and lateral geniculate bodies. The lateral zone of Wernicke, shown better in Fig. 360, contains fibers from the optic tract and from the geniculocalcarine fasciculus. It is continuous with the stratum zonale on the dorsal surface, and the external medullary lamina on the lateral surface of the thalamus (Fig. 321). Fibers from the medial geniculate body, belonging to the auditory radiation, run lateralward into the sublenticular portion of the internal capsule where they become lost

among the temporo-pontile fibers. The temporo-pontile fibers may be traced from the sublenticular portion of the internal capsule into the lateral part of the basis pedunculi.



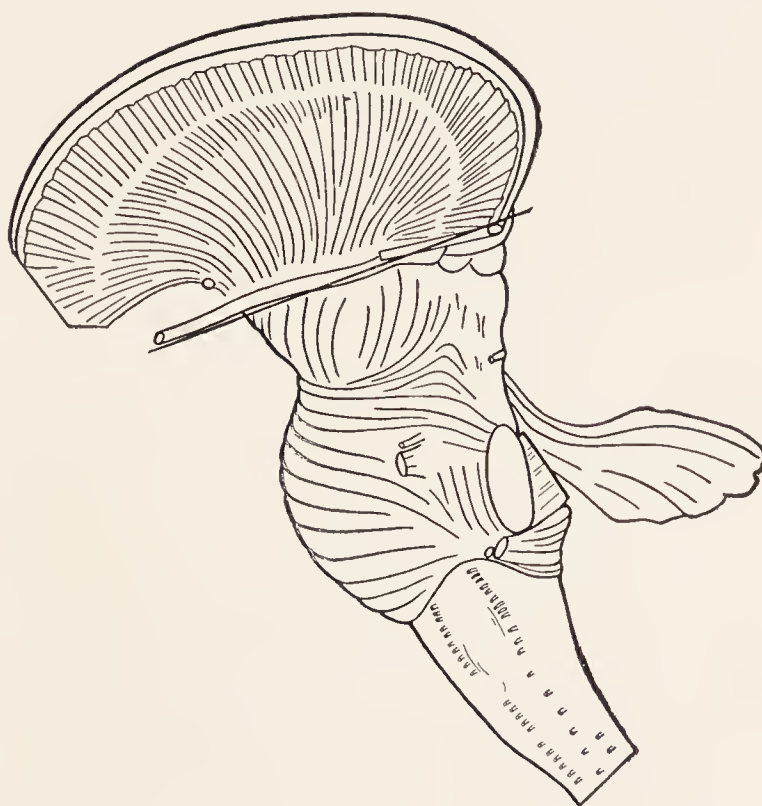

Fig. 301.

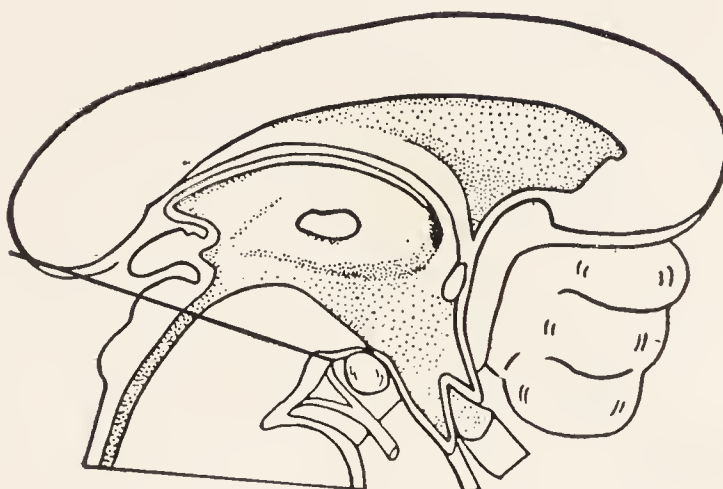

Fig. 302.

The inferior quadrigeminal brachium is placed ventral to the medial geniculate body and the superior quadrigeminal brachium dorsal to it.

Figure 303 represents a section through the hypothalamus a short distance rostral to the upper end of the mesencephalon. It passes through the optic chiasma, tuber cinereum, mammillary body and superior colliculus of the corpora quadrigemina (Fig. 305), and through the optic tract, retrolenticular part of the internal capsule and the pulvinar of the thalamus (Fig. 304). Dorsal to the optic tract is seen the highest part of the basis pedunculi. This is continuous lateralward with the subthalamic portion of the internal capsule which is situated between the lentiform nucleus and the subthalamus. The latter represents an upward continuation of the tegmentum

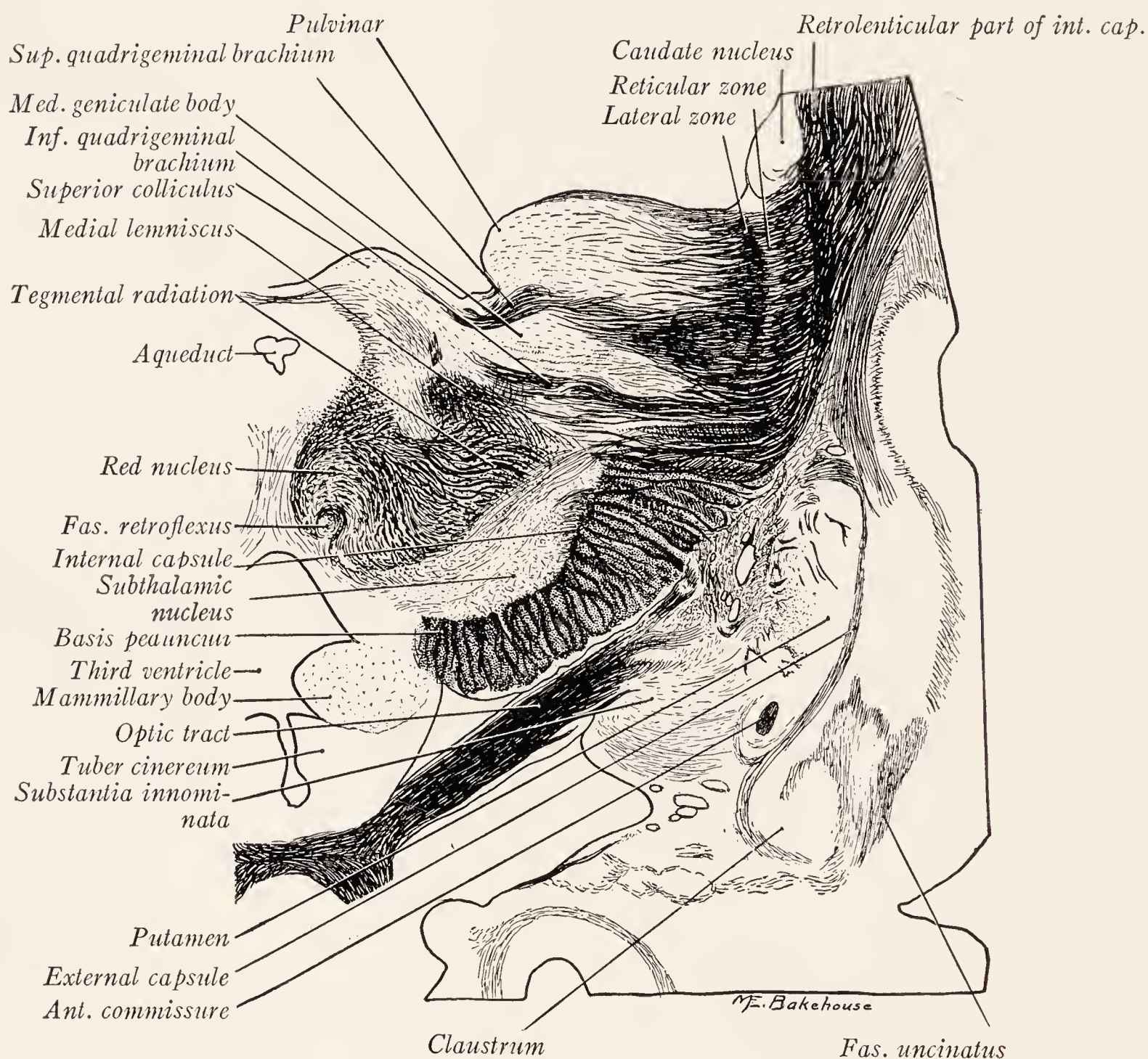

Fig. 303.—Section through the hypothalamus and internal capsule in the plane indicated by Figs. 304 and 305. (Redrawn from Dejerine.)

of the mesencephalon which it resembles somewhat in structure. The substantia nigra, which is well developed in the preceding section, is replaced by the subthalamic nucleus of Luys. The fasciculus retroflexus of Meynert is seen passing through the red nucleus. Directed lateralward from this nucleus are coarse bundles of fibers belonging to the tegmental radiation through which the corticorubral tract makes its way from the internal capsule to the red nucleus. Dorsal to the tegmental radiation is the medial lemniscus, and dorsal to this, the inferior quadrigeminal brachium. This

brachium is represented by a heavy bundle of fibers extending from the internal capsule along the ventral side of the medial geniculate body toward the inferior colliculus. It contains, in addition to the auditory fibers from the lateral lemniscus (Fig. 116), also cortical projection fibers from the sublenticular segment of the internal capsule. The medial geniculate body separates the two quadrigeminal brachia. The superior

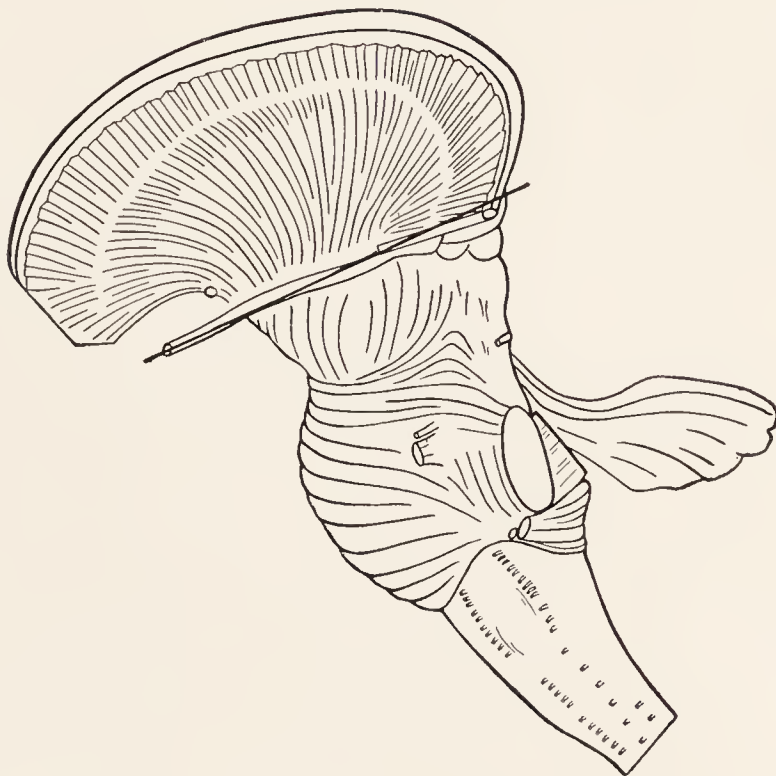

Fig. 304.

quadrigeminal brachium extends lateralward between the medial geniculate body and the pulvinar. In addition to fibers from the optic tract it contains projection fibers from the cerebral cortex. These projection fibers come by way of the retrolenticular segment of the internal capsule and traverse the lateral zone of Wernicke and the

Fig. 305.

superior quadrigeminal brachium to reach the superior colliculus. The lateral zone is well developed and is situated on the lateral side of the pulvinar which it separates from the reticular zone and the internal capsule. Lateral to the optic tract are seen the substantia innominata, the anterior commissure, and the most ventral part of the lentiform nucleus. Lateral to these structures are the external capsule and claustrum.

Figure 306 represents a section through the hypothalamus and basal ganglia at a slightly higher level than the preceding one. It passes through the upper border of the optic tract and the retrolenticular part of the internal capsule and the pulvinar (Fig. 307), and through the lamina terminalis, tuber cinereum, mammillary body, and posterior commissure (Fig. 308). The basis pedunculi is represented at this level by the subthalamic portion of the internal capsule with which it is directly continuous

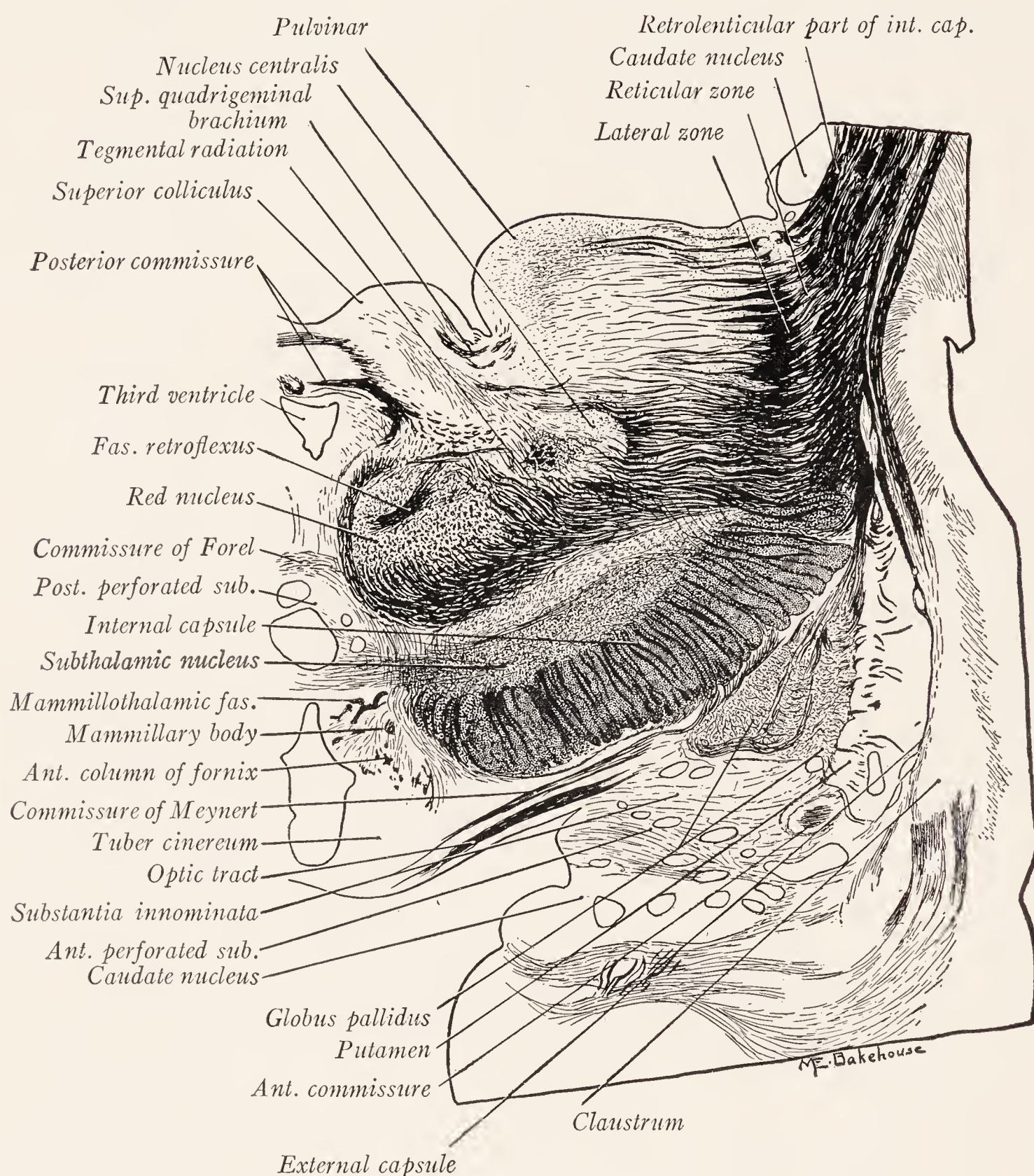

Fig. 306.—Section through the basal ganglia and internal capsule in the plane indicated by Figs. 307 and 308. (Redrawn from Dejerine.)

and by which the subthalamus is separated from the lentiform nucleus. The section passes above the level of the sublenticular part of the capsule and below the level of its anterior limb. Posteriorly the internal capsule is continuous through its retrolenticular portion with the internal sagittal stratum. Lateral to the optic tract is the substantia innominata, the anterior perforated substance, and the lowest part of the head of the caudate nucleus. Lateral to the internal capsule are the lentiform nucleus, external

capsule and claustrum. In the midline are seen the posterior perforated substance and the portion of the third ventricle that connects with the cavity of the infundibulum. Surrounding this portion of the ventricle are the tuber cinereum and mammillary body. The red nucleus is surrounded by a capsule formed chiefly by fibers of the brachium



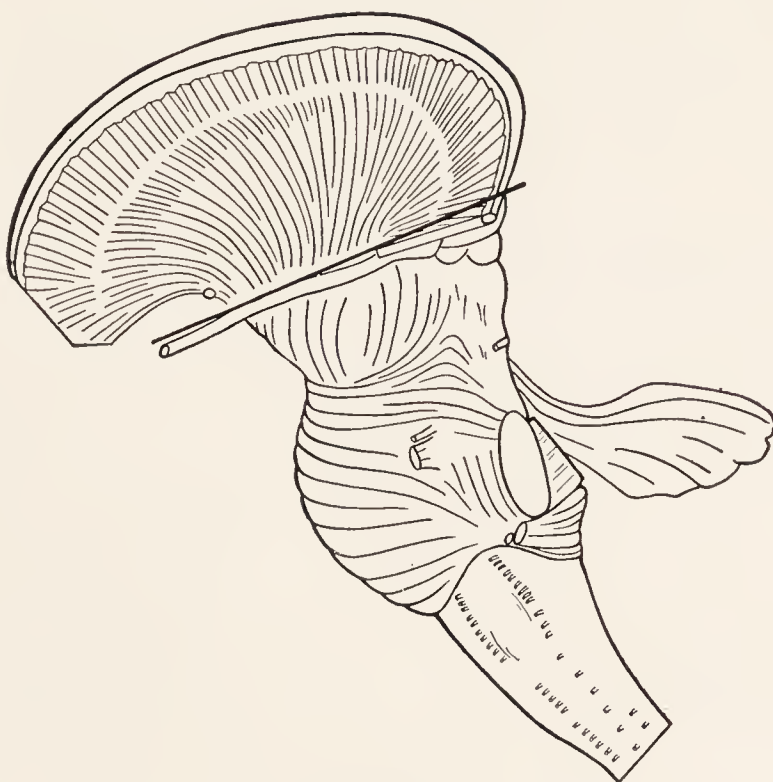

Fig. 307.

conjunctivum, and is pierced by the fasciculus retroflexus of Meynert. From the red nucleus the tegmental radiation streams lateralward. Posterolateral to the red nucleus, in the position occupied in the preceding section by the medial lemniscus, is the nucleus centralis of the thalamus. Dorsal to this nucleus is the pulvinar of the

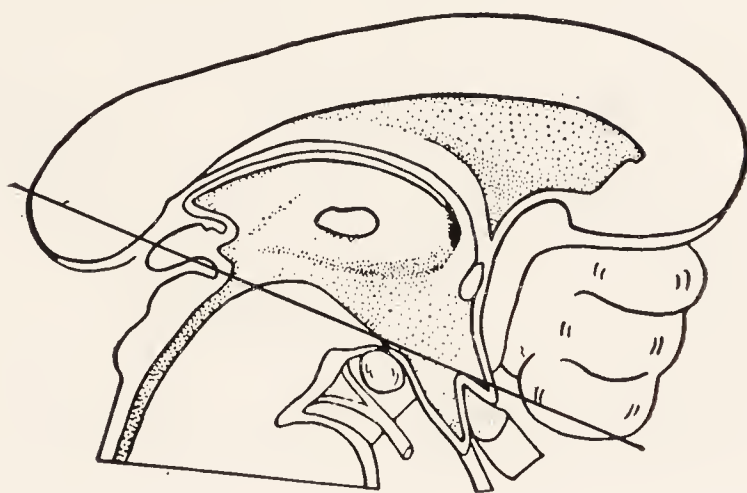

Fig. 308.

thalamus with the lateral zone of Wernicke upon its lateral surface. This is separated by the reticular zone from the retrolenticular part of the internal capsule. The hypothalamic nucleus is situated dorsal and medial to the internal capsule. The mam-millothalamic fasciculus and the anterior column of the fornix are cut across in the rostral part of the mammillary body.

Figure 309 was drawn from a section through the hypothalamus, thalamus, and lentiform nucleus. It passes through the internal capsule some distance below the anterior limb, cutting through the subthalamic and retrolenticular portions of the posterior limb (Fig. 310), and through the lamina terminalis and posterior commissure (Fig. 311). The internal capsule forms a broad band of white matter separating the lentiform nucleus which lies upon its lateral aspect from the subthalamus and thalamus which lie medial to it. The lentiform nucleus is fused medially with the head of the caudate nucleus. Adjacent to the gray matter surrounding the third

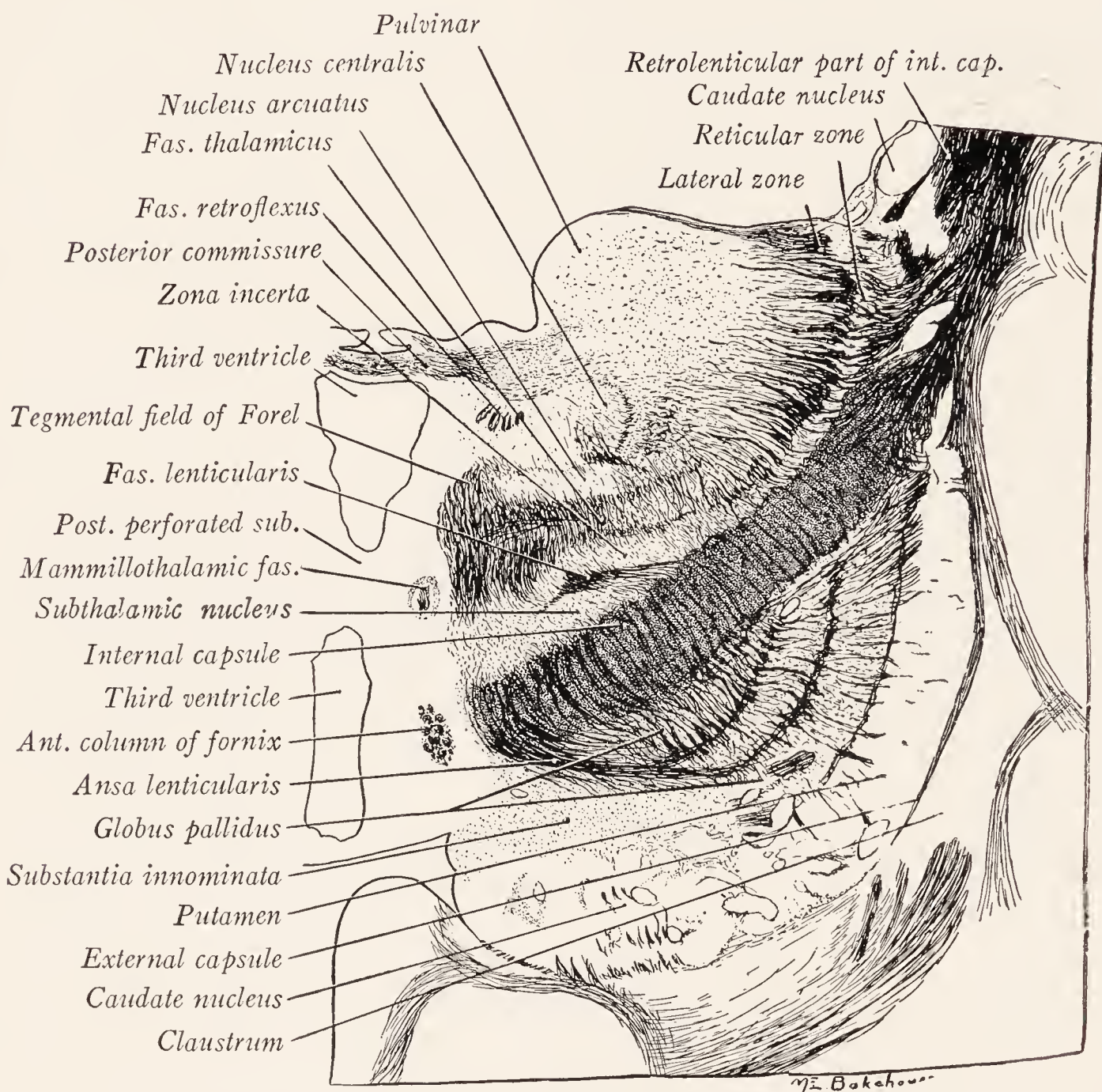

Fig 309.—Section through the basal ganglia and internal capsule in the plane indicated by Figs. 310 and 311. (Redrawn from Dejerine.)

ventricle are seen the anterior column of the fornix, the mammillothalamic fasciculus, and the fasciculus retroflexus of Meynert. The ansa lenticularis streams medially from the globus pallidus around the medial border of the internal capsule. Dorsal to the subthalamic nucleus is a somewhat triangular field of myelinated fibers, which represents the highest part of the capsule of the red nucleus. It is the tegmental field (H) of Forel, and contains, among others, fibers running from the brachium conjunctivum and red nucleus to the thalamus. It is prolonged lateralward as the thalamic fasciculus (field H₁) of Forel. From the entire medial surface of the globus pallidus

fibers pass backward through the internal capsule. Some of them end in the subthalamic nucleus. Others, belonging to the lenticular fasciculus (field H₂) of Forel,



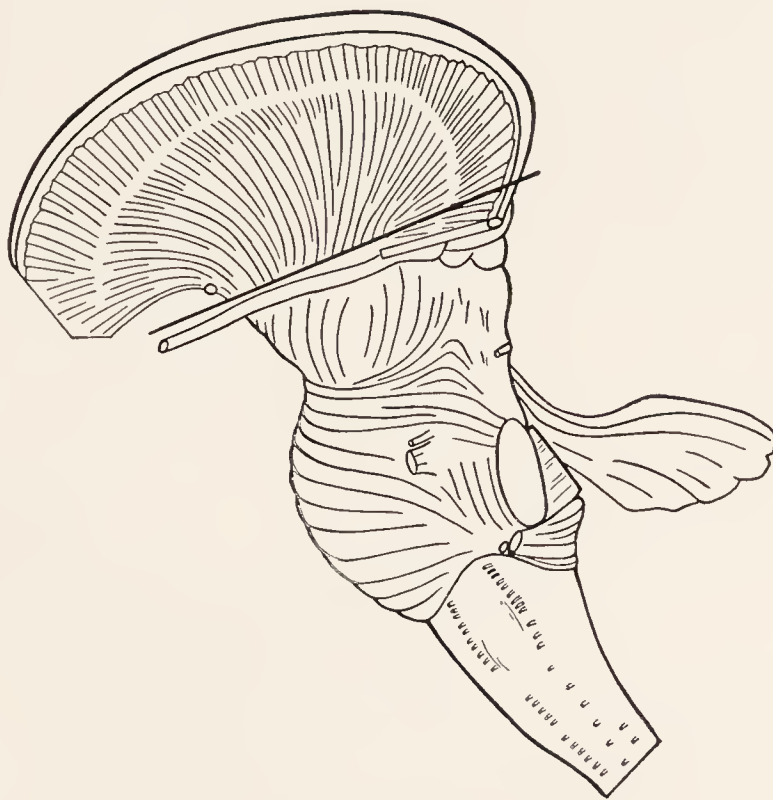

Fig. 310.

are continued medially into the tegmental field (H) of Forel. (See also Fig. 159A.) Between the thalamic and lenticular fasciculi is a plate of gray matter, known as the zona incerta, which is continuous laterally with the reticular zone of the thalamus.

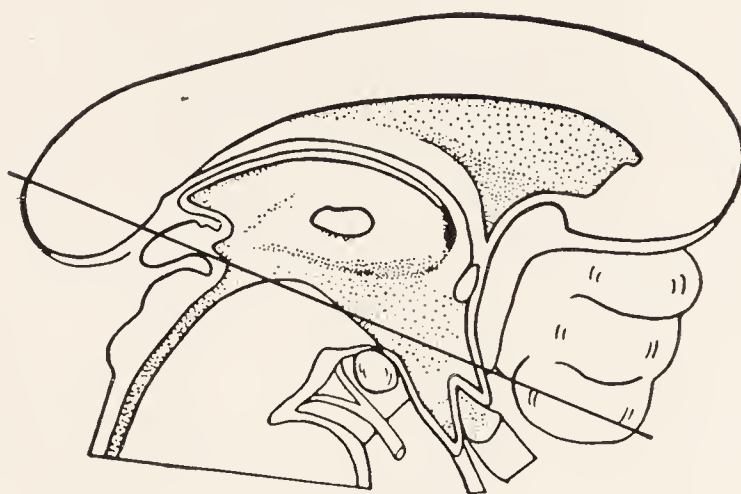

Fig. 311.

The reticular zone is a thin plate of gray matter separating the external medullary lamina of the thalamus from the internal capsule. It is well illustrated but not labeled in Fig. 159.

Figure 312 represents a section through the hypothalamus, thalamus, and lentiform nucleus slightly higher than the preceding one. It passes through the internal capsule immediately below its anterior limb and through the subthalamic, lenticulothalamic, and retrolenticular portions of the posterior limb (Fig. 313), and through the lamina terminalis and habenular commissure (Fig. 314). The retrolenticular part of the internal capsule separates the lentiform nucleus from the tail of the caudate nucleus. The lentiform nucleus lies on the ventrolateral side of the internal capsule and is composed of two parts, the globus pallidus and putamen. It is continuous medially with the caudate nucleus. The section was made below the level of the point where

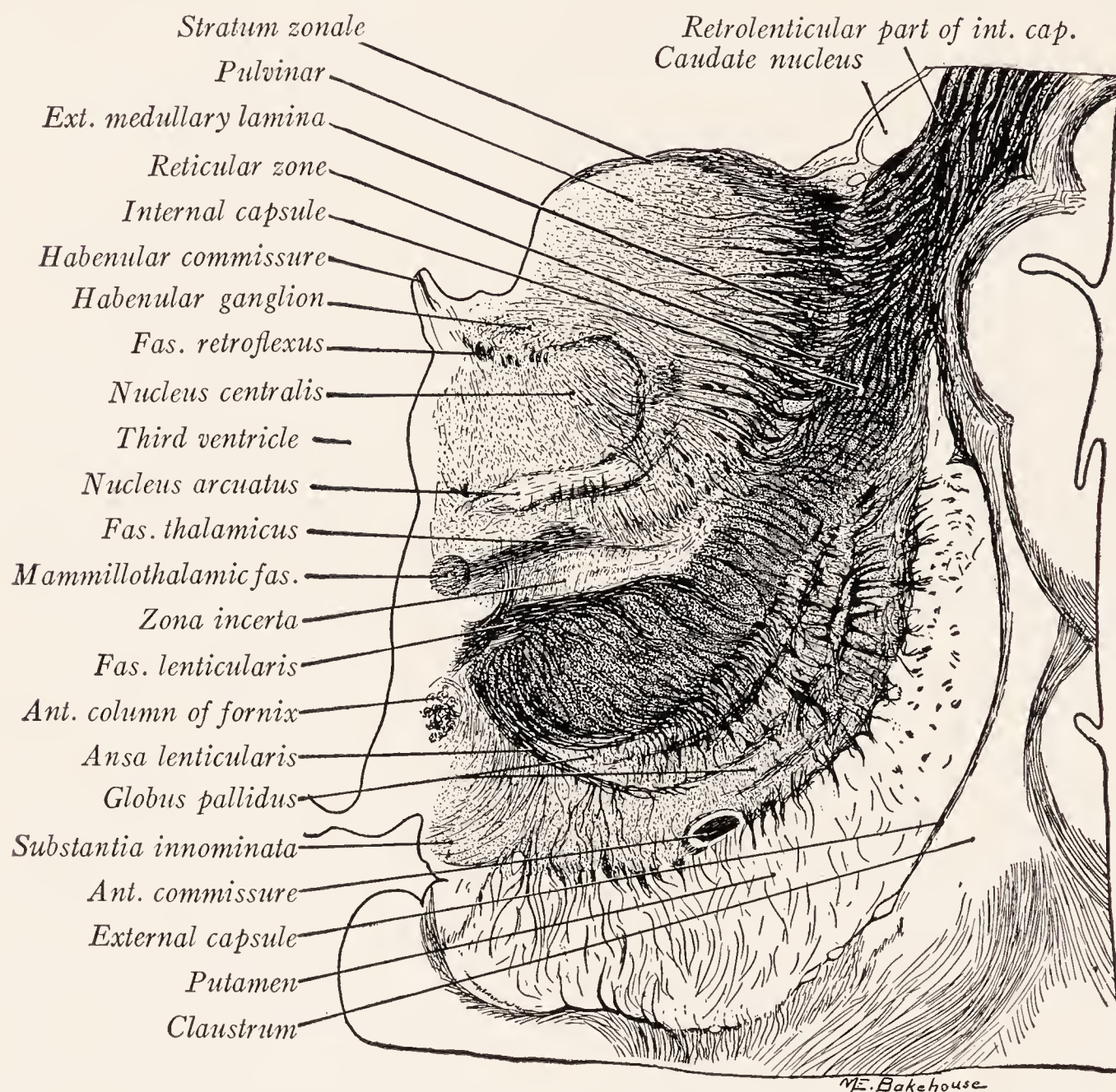

Fig. 312.—Section through the basal ganglia and internal capsule in the plane indicated by Figs. 313 and 314. (Redrawn from Dejerine.)

the anterior commissure crosses the midline, but cuts across the commissure as this curves under the lentiform nucleus. Medial to the internal capsule are seen the subthalamus and thalamus. Adjacent to the gray matter enclosing the third ventricle can be distinguished the anterior column of the fornix, the mammillothalamic fasciculus, and the fasciculus retroflexus. The latter is cut at the point where it enters the habenular ganglion. In the subthalamic region the fasciculus lenticularis rests upon the dorso-medial aspect of the internal capsule. It consists of fibers from the lentiform nucleus which have made their way through the internal capsule. Dorsal to it is the zona incerta and dorsal to that, the fasciculus thalamicus. The ansa lenticularis is seen coming

from the medial border of the globus pallidus where it is continuous with the internal medullary laminæ. The origin of the ansa can be seen better in the preceding section. It winds around the medial border of the internal capsule and joins the fasciculus lenticu-

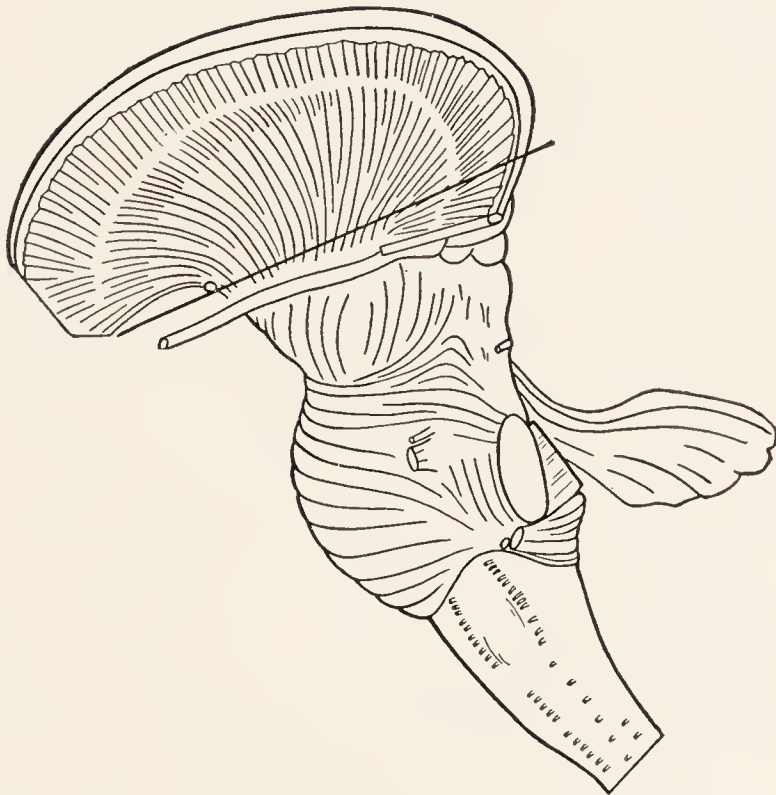

Fig. 313.

laris in the subthalamus. These two bundles contain striofugal fibers for the red nucleus, subthalamic nucleus and substantia nigra (Fig. 196). Within the thalamus one

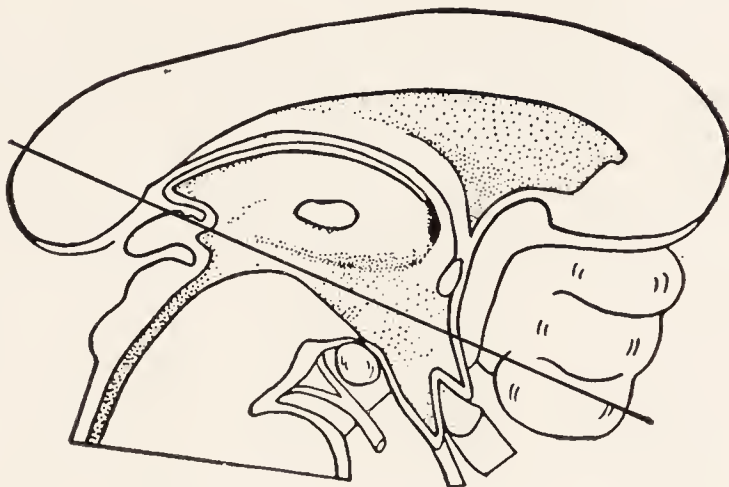

Fig. 314.

can distinguish the nucleus arcuatus, nucleus centralis, and pulvinar. Next to the internal capsule are the external medullary lamina and the reticular zone. The surface of the pulvinar is covered by the stratum zonale.

Horizontal sections through the internal capsule at three successive levels are represented in the following illustrations. They show the subdivisions of the internal capsule and its relation to the subthalamus, thalamus, and corpus striatum.

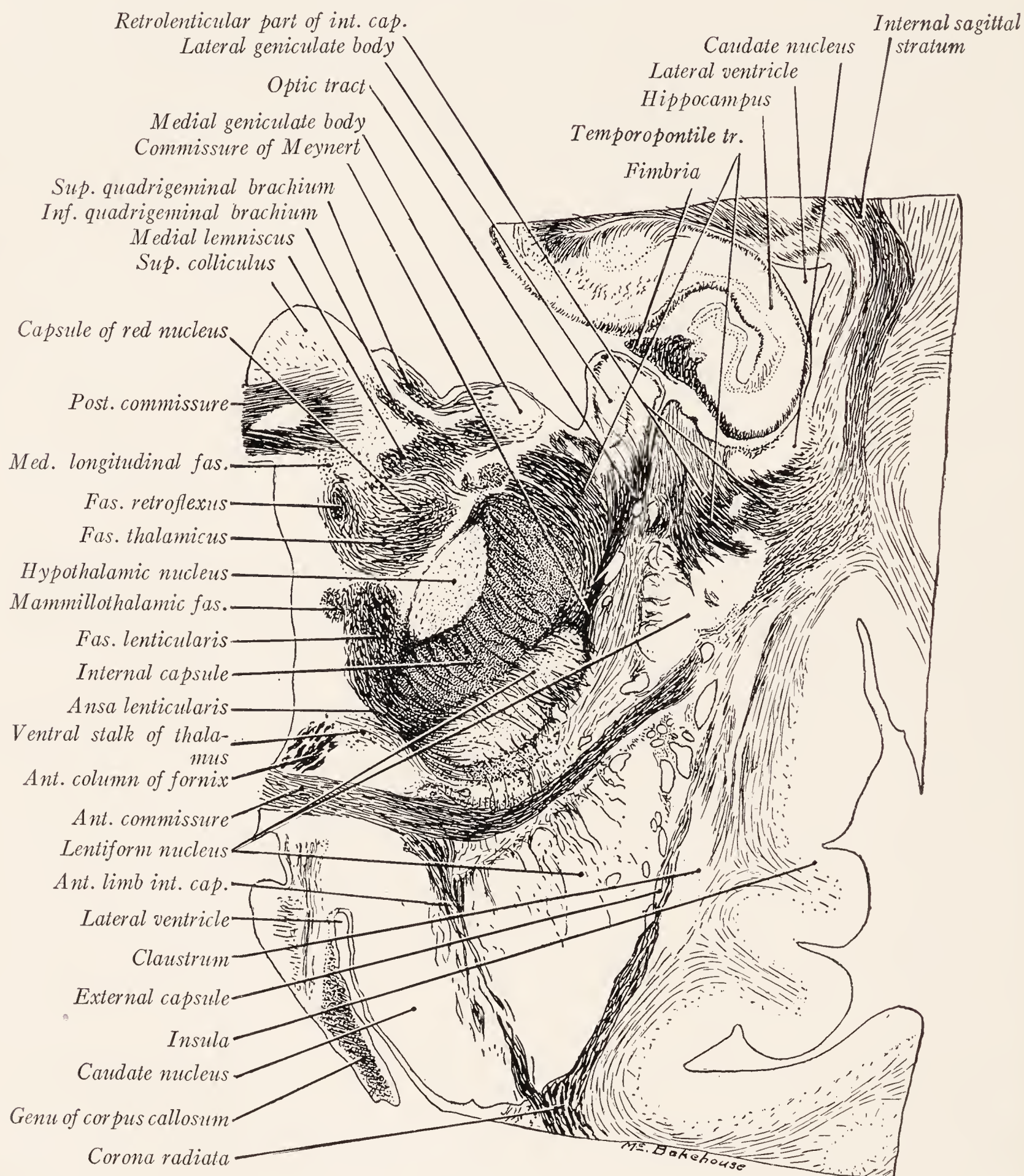

Fig. 315.—Section through the basal ganglia and internal capsule in the plane indicated by Figs. 316 and 317. (Redrawn from Dejerine.)

Figure 315 represents a section through the internal capsule immediately above the sublenticular portion (Fig. 316), and through the anterior and posterior commissures (Fig. 317). The plane of this section makes an acute angle with those of the preceding sections. The inclination of the plane of section is such that it cuts through

the lowermost fibers of the anterior limb and the junction of the sublenticular with the retrolenticular portions of the internal capsule. Some temporo-pontile fibers belonging to the sublenticular portion are shown in the drawing and the continuity of the retro-

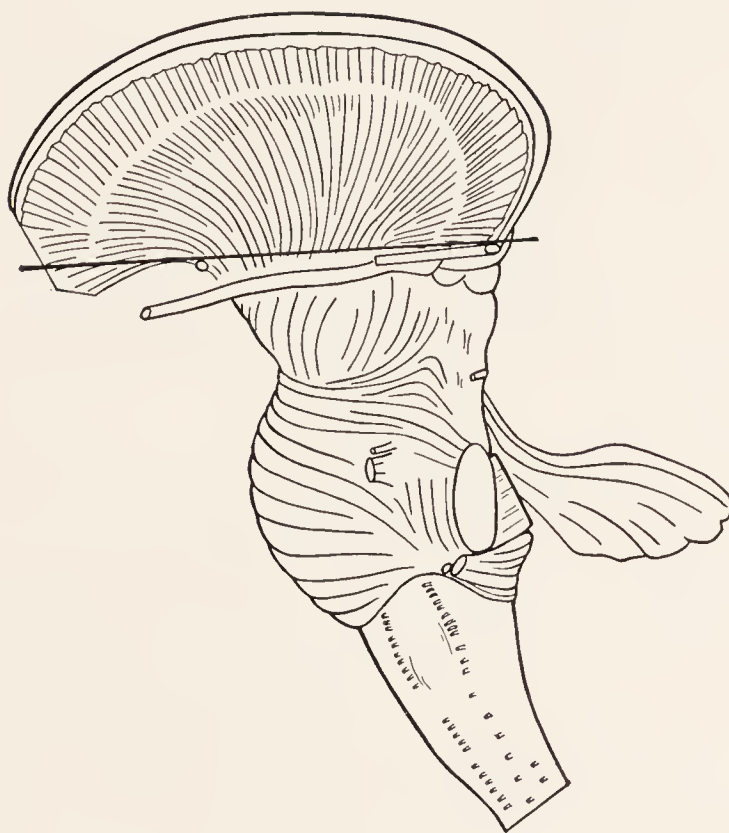

Fig. 316.

lenticular portion with the internal sagittal stratum is illustrated. The anterior limb separates the head of the caudate from the lentiform nucleus. The anterior commissure can be traced lateralward and then somewhat backward under the lentiform nucleus. The external capsule separates the latter from the claustrum. In the subthalamus one sees the subthalamic nucleus upon the medial surface of the posterior limb of the

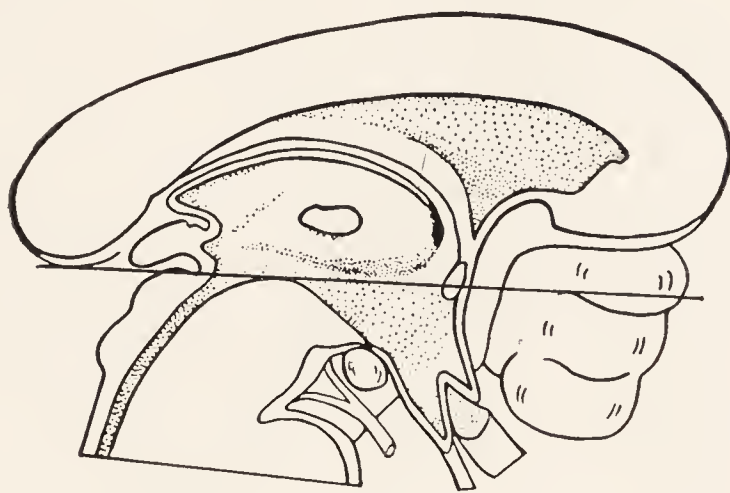

Fig. 317.

internal capsule. In or near the gray matter bounding the third ventricle may be seen the anterior column of the fornix, the mammillothalamic fasciculus and the fasciculus retroflexus.

Figure 318 represents a typical horizontal section through the internal capsule. It was cut in a plane parallel to that of the preceding section and passes through the lower border of the interventricular foramen and through the habenular ganglion as

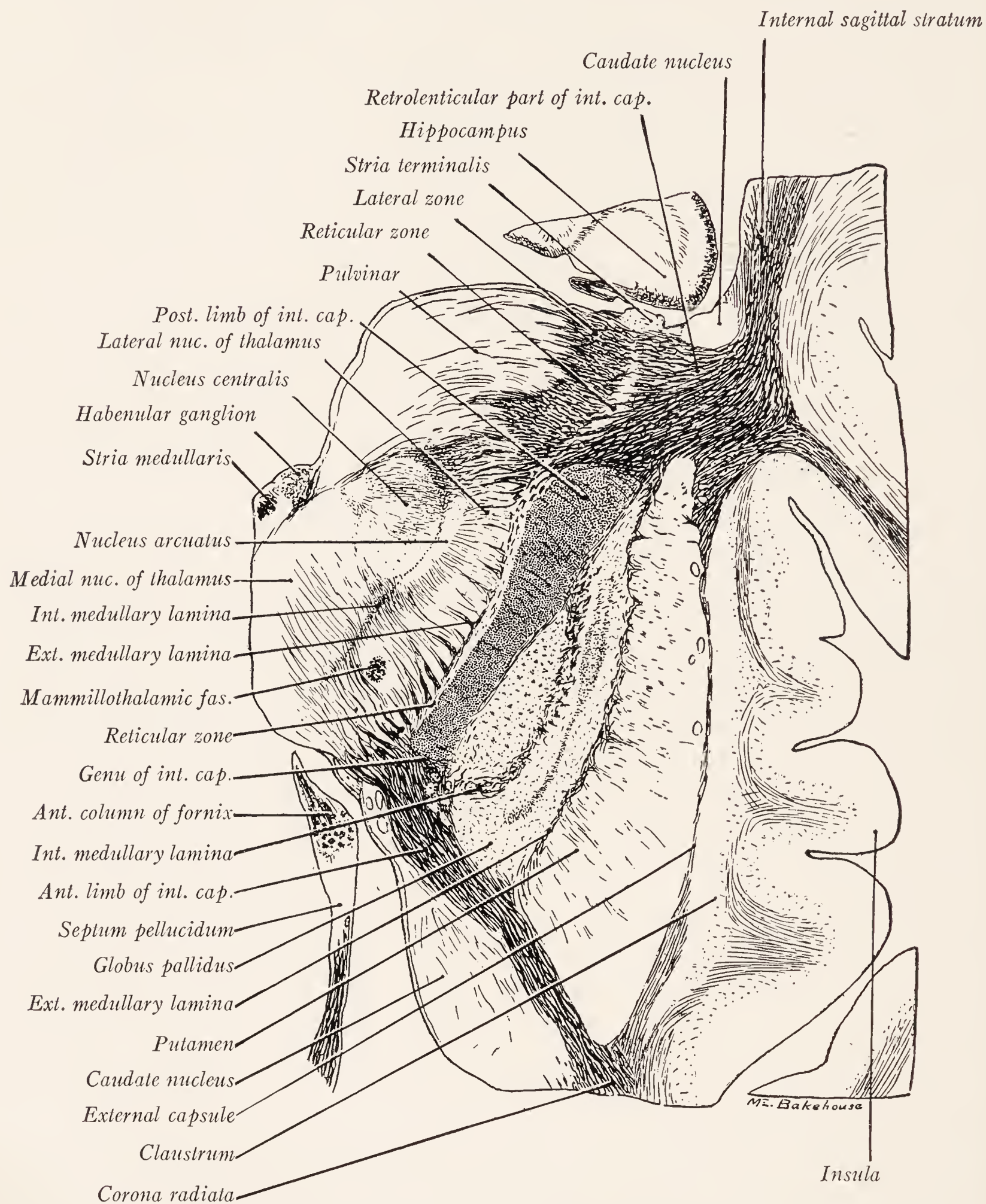

Fig. 318.—Section through the basal ganglia and internal capsule in the plane indicated by Figs. 319 and 320. (Redrawn from Dejerine.)

indicated in Fig. 320, and through the anterior and posterior limbs, genu, and retrolenticular portion of the internal capsule as indicated in Fig. 319. The anterior limb consists of nearly horizontal fibers which run in the plane of the section. It separates

the head of the caudate nucleus from the lentiform nucleus. The lenticulothalamic portion of the posterior limb separates the lentiform nucleus from the thalamus. Its fibers course vertically and are cut across in the section. The fibers of the retrolenticular portion are directed lateralward between the lentiform nucleus and the tail of the caudate nucleus, on the lateral side of which the fibers turn backward to join the

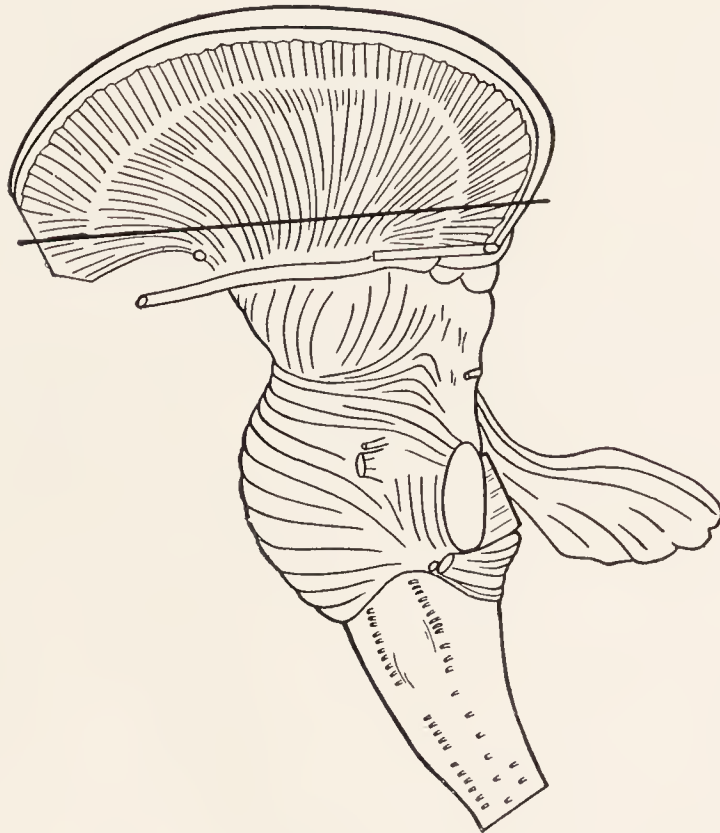

Fig. 319.

internal sagittal stratum. The lentiform nucleus is divided by medullary laminae into three segments, the outer of which is known as the putamen and the two inner form the globus pallidus. The putamen is separated from the claustrum by the external capsule and the claustrum lies in contact with the white substance underlying the insula. Several parts of the thalamus may be distinguished: namely, the pulvinar, and medial and

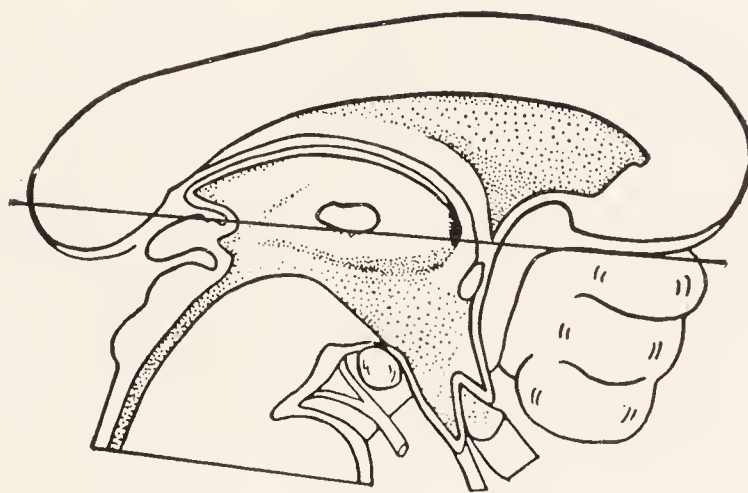

Fig. 320.

lateral nuclei, and belonging to the ventral division of the latter, the central and arcuate nuclei. The medial and lateral nuclei are separated by the internal medullary lamina, and on the lateral side of the lateral nucleus is the external medullary lamina. External to the pulvinar is the lateral zone of Wernicke. The external medullary lamina and the zone of Wernicke are separated from the internal capsule by the reticular zone.

Figure 321 was drawn from a horizontal section passing through the highest part of the interventricular foramen (Fig. 323), and through the internal capsule (Fig. 322) a short distance higher than the preceding section. In this as in the preceding section

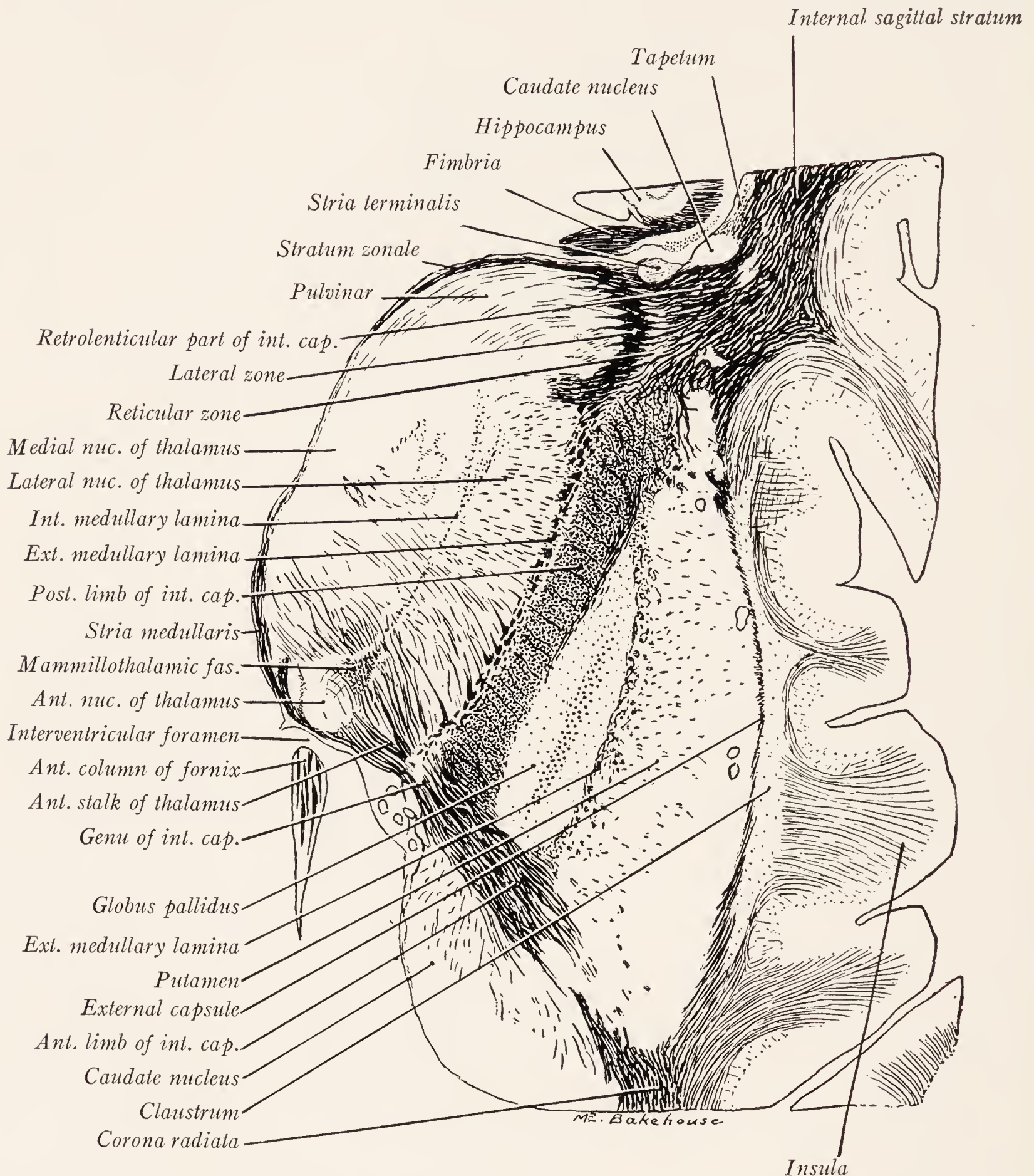

Fig. 321.—Section through the basal ganglia and internal capsule in the plane indicated by Figs. 322 and 323. (Redrawn from Dejerine.)

the lentiform nucleus is co-extensive with the insula, from which it is separated by the external capsule and the claustrum. The internal capsule has the same appearance as in the preceding section. In the thalamus one sees, in addition to the pulvinar, the medial, lateral, and anterior nuclei. The latter is a small nucleus at the anterior end

of the thalamus near its dorsal (superior) surface wedged in between the medial and lateral nuclei. The lateral zone of Wernicke is continuous with the stratum zonale,

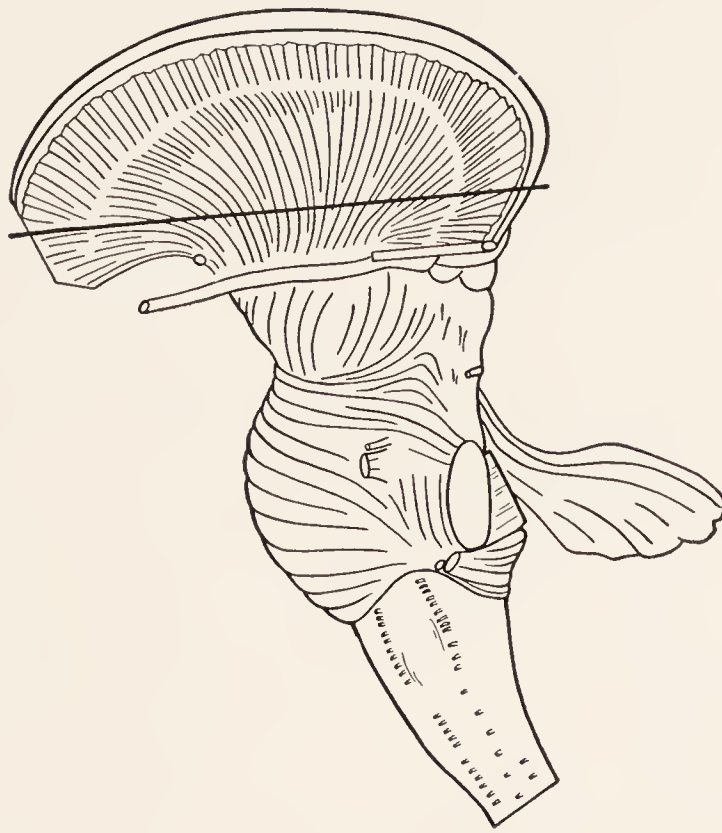

Fig. 322.

which covers the lateral surface of the pulvinar and with the external medullary lamina. The reticular zone forms a thin plate of gray matter upon the medial surface of the

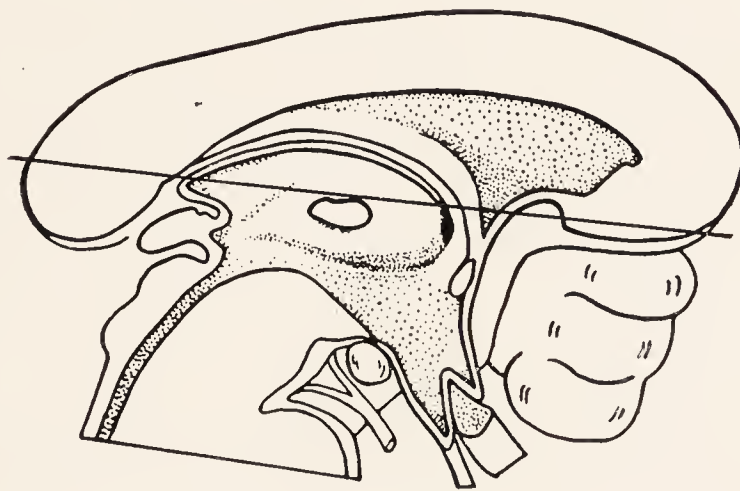

Fig. 323.

internal capsule from near the genu to the posterior extremity of its retrolenticular portion.

Nuclei of the Brain Stem.—The nuclei of the brain stem as seen in transverse sections are illustrated in a series of figures reproduced from Jacobsohn's (1909) monograph. The drawings are from preparations stained with toluidin-blue. While the figures have not been altered to any considerable extent the designation of the nuclei has been changed in many instances. The abbreviations listed below have been used throughout. Details as to the shape and structure of the cells in these nuclei can be found along with good illustrations in an article by Gagel and Bodechtel (1930), and Stern (1936).

abd	nucleus of abducens nerve
ac	nucleus of accessory nerve
ac fac	accessory facial nucleus
amb	nucleus ambiguus
a post	area postrema
arc	arcuate nucleus
cen sup	nucleus centralis superior
c g	central gray matter
com	commissural nucleus
cun	nucleus cuneatus
d ac ol	dorsal accessory olivary nucleus
d c	dorsal cochlear nucleus
den	dentate nucleus
d mo vg	dorsal motor nucleus of vagus
d r	dorsal nucleus of the raphé
d tg	dorsal tegmental nucleus
E W	Edinger-Westphal nucleus
fac	nucleus of facial nerve
fast	fastigial nucleus
fr	formatio reticularis
fr a	nuclei of formatio reticularis alba
grac	nucleus gracilis
h	nucleus of hypoglossal nerve
if h	nucleus interfascicularis hypoglossi
if h'	rostral continuation of the nucleus interfascicularis hypoglossi
in	nucleus intercalatus
inf col	nucleus of inferior colliculus
inf ol	inferior olivary nucleus
infratri	infratrigeminal portion of lateral reticular nucleus
i pe	interpeduncular nucleus
l cun	lateral cuneate nucleus
l lem	nucleus of lateral lemniscus
l ret	lateral reticular nucleus
l tg pr	lateral tegmental process of pontile nuclei
l ve	lateral vestibular nucleus
m ac ol	medial accessory olivary nucleus
mag fr	magnocellular nucleus of reticular formation
mes V	mesencephalic nucleus of trigeminal nerve
m gen	medial geniculate body
mo fr	motor cells of formatio reticularis
mo tec	motor cells of tectum

mo tg pe	motor tegmentopeduncular nucleus
mo V	motor nucleus of trigeminal nerve
m tg pr	medial tegmental process of pontile nuclei
m ve	medial vestibular nucleus
oc	oculomotor nucleus
p	nuclei pontis
pa r	nucleus pallidus of raphé
p b	pontobulbar nucleus
pe p tg	pedunculopontile tegmental nucleus
periped	peripeduncular nucleus
peri vg	perivagal portion of lateral reticular nucleus
p fr a	perpendicular nucleus of formatio reticularis alba
pi c	pigmented cells
pi med o	nucleus pigmentosus of medulla oblongata
pi p	nucleus pigmentosus pontis
pi tg cbl	nucleus pigmentosus tegmentocerebellaris
pi tg p	nucleus pigmentosus tegmentopontilis
pm d	nucleus paramedianus dorsalis
prae	nucleus præpositus
r	nucleus of the raphé
R	nucleus of Roller
red	red nucleus
retrofac	retrofacial nucleus
retrotri	retrotrigeminal motor nucleus
ret tg	reticular tegmental nucleus
sen V	main sensory nucleus of trigeminal nerve
sol	nucleus of tractus solitarius
sp V	nucleus of the spinal tract of the trigeminal nerve
sp ve	spinal vestibular nucleus
st gr	stratum griseum
st lem	stratum lemnisci
st op	stratum opticum
sub n	substantia nigra
sup ol	superior olive
suprasp	supraspinal nucleus
sup ve	superior vestibular nucleus
tr b	nucleus of trapezoid body
tro	nucleus of trochlear nerve
v c	ventral cochlear nucleus
v tg	ventral tegmental nucleus

The nerve-cells of the brain stem may be grouped into four classes according to size. Very large cells with an average diameter of 40μ or more are found in the lateral vestibular nucleus, the magnocellular portion of the red nucleus and in the reticular formation dorsal to the dorsal accessory olive. Large cells with average measurements of 27 to 40μ are found in the lateral cuneate nucleus, ventral cochlear nucleus, mesencephalic nucleus of the trigeminal and in the motor nuclei supplying skeletal muscle (Fig. 127 hypoglossal nucleus). Medium sized cells averaging 16 to 22μ in diameter are found in the olivary, arcuate and pontile nuclei, the parvocellular portion of the red nucleus, the nucleus gracilis and cuneatus, the lateral reticular nucleus and

in the visceromotor nuclei such as the dorsal motor nucleus of the vagus (Fig. 127). Small cells with diameters less than 15μ are characteristic of the main sensory and spinal nuclei of the trigeminal nerve, the interpeduncular nucleus and the nucleus of the tractus solitarius (Fig. 127).

The column of large motor cells found in the anterior horn of the spinal cord is continued into the medulla oblongata forming the supraspinal, accessory and hypoglossal nuclei. In the lower levels of the medulla, where the decussation of the pyramids occurs, these large cells of the anterior horn are numerous and may be divided into two groups. The more lateral of the two is the *nucleus of the accessory nerve* (ac, Fig. 324) which can be followed caudally into the lateral part of the anterior horn of the cervical spinal cord. The medial group is the *nucleus supraspinalis* (suprasp, Figs. 324–327) which sends fibers into the ventral root of the first cervical nerve. It decreases in size as it is followed rostrally and ends where the hypoglossal nucleus begins. The cells within this column are of the large multipolar type with conspicuous dendrites. As seen in the cresyl violet preparations, their abundant cytoplasm is lightly stained and contains large discrete tigroid masses. Such cells are typical of nuclei supplying skeletal muscle (Fig. 126).

The substantia gelatinosa Rolandi of the spinal cord is continuous without change of structure with the *nucleus of the spinal tract of the fifth nerve* (sp V, Figs. 324–339). In sections caudal to the olive it is composed of closely packed small cells with little cytoplasm. On its outer surface and infiltrating the spinal tract of the trigeminal nerve are medium sized cells (nucleus marginalis). On its medial surface in the position occupied by the head of the posterior horn in the spinal cord is another scattered group of medium sized cells. At the level of the olive the nucleus becomes less well defined and irregularly triangular or oval in cross section and is broken up into islands by longitudinal and transverse fiber bundles. Its histological appearance also changes. The small cells are less numerous and the medium sized cells are scattered indiscriminately or in small groups throughout its cross section.

A few scattered cells of the *nucleus of the funiculus gracilis* (grac, Figs. 324–329) are found in that funiculus at the level of the lower end of the pyramidal decussation. These very gradually increase in number as the serial sections are followed rostrally. At the level of the middle of the decussation the *cuneate nucleus* makes its appearance in the form of a wedge projecting into the cuneate fasciculus from the ventral side (cun, Figs. 324–329).

In sharp contrast with the two preceding, the *lateral or accessory cuneate nucleus* (l cun, Figs. 326–333) is composed of large rounded or polygonal cells with deeply stained cytoplasm and small not very sharply defined Nissl bodies. These cells resemble those found in the nucleus dorsalis of the spinal cord. They send their fibers by way of the restiform body to the cerebellum. This nucleus, which occupies a position superficial to the cuneate nucleus, begins at the level of the caudal end of the olive and increases in size rostrally. Enlarging rapidly as the cuneate nucleus decreases in size, it underlies the developing restiform body. In Fig. 330 it forms a large triangular field dorsal to the nucleus of the spinal tract of the fifth nerve and at certain points as in Figs. 330 and 331 it projects as a column of cells through the restiform body and comes into relation with the pontobulbar nucleus.

The cells of the *lateral reticular nucleus* (l ret, Figs. 326–330) are scattered among the longitudinal fibers of the lateral funiculus between the nucleus of the spinal tract of the

fifth nerve and the olive. It is largest near its beginning at the lower border of the olive where it has in cross section a triangular outline with apex directed medialward.

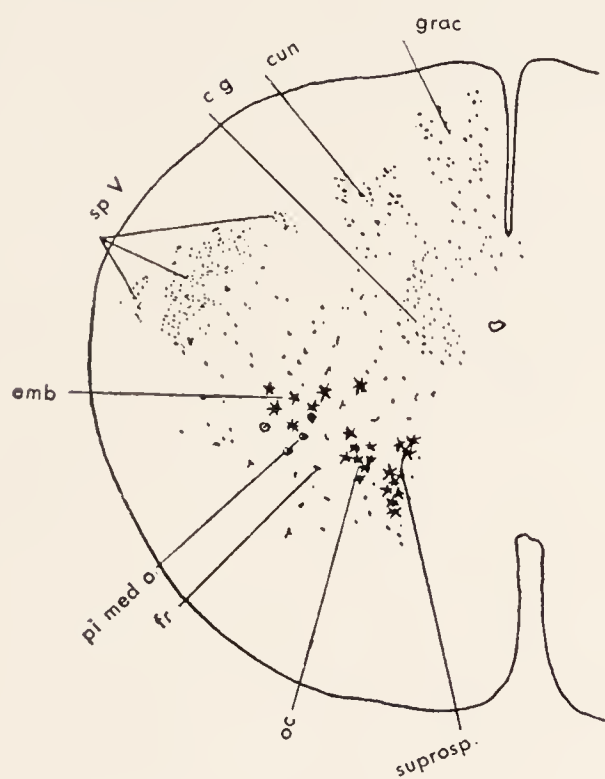

Fig. 324.

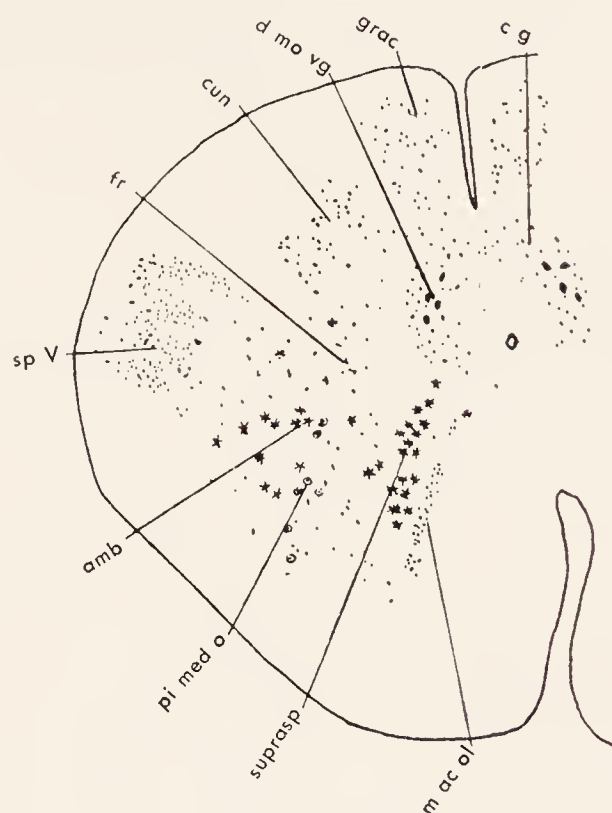

Fig. 325.

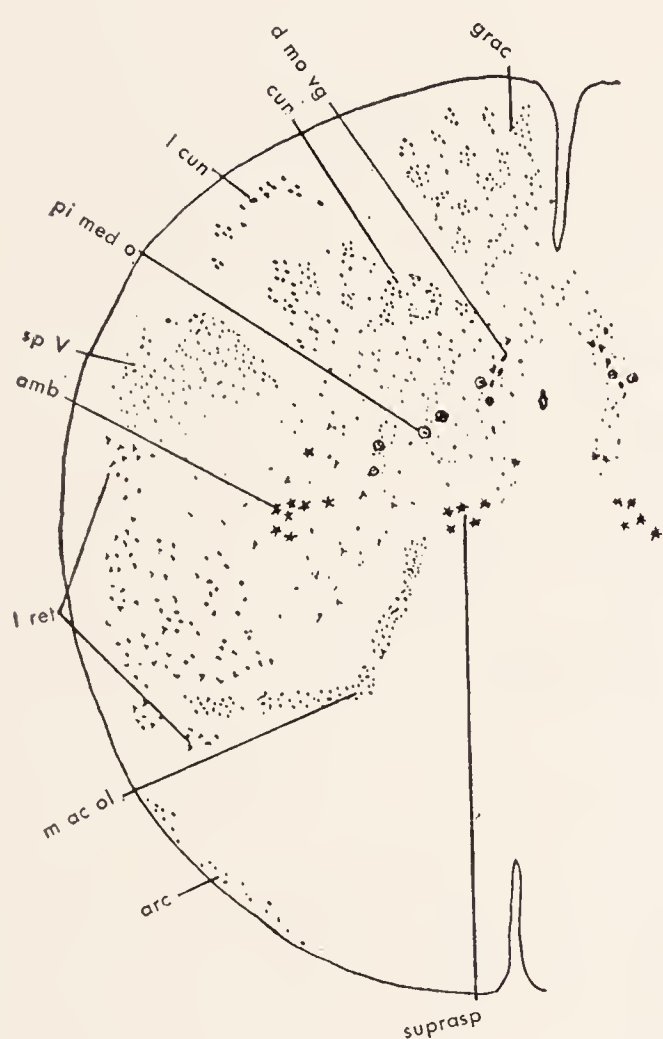

Fig. 326.

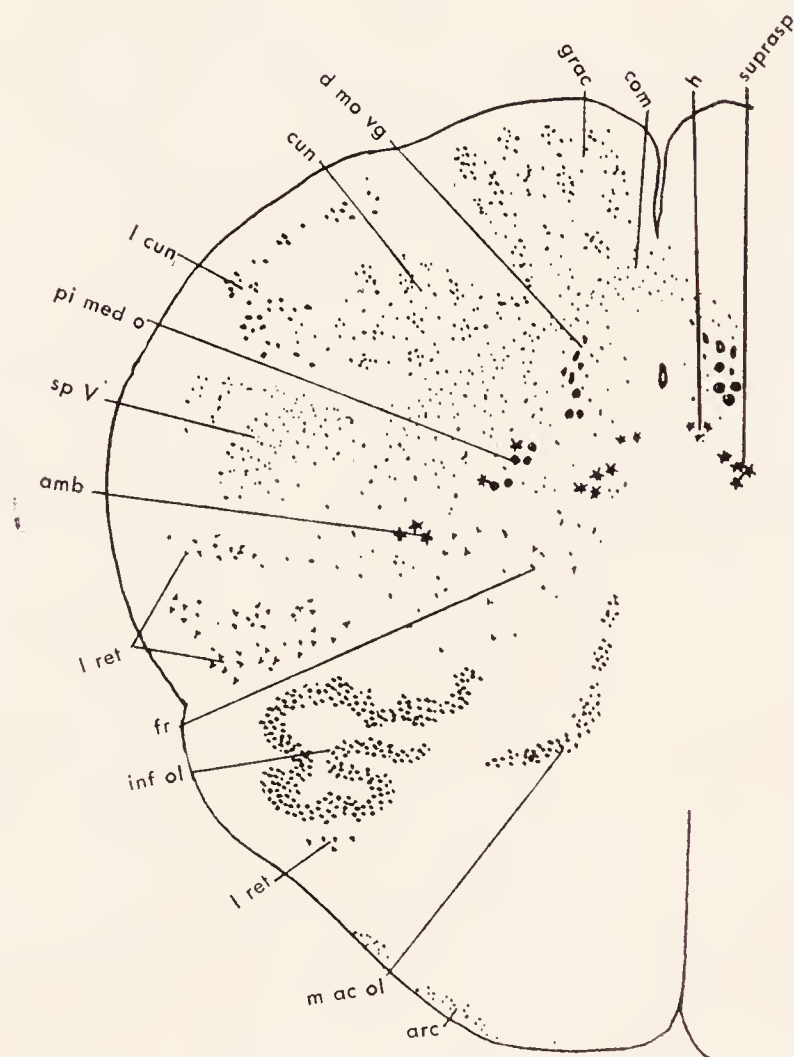

Fig. 327.

Figs. 324–327.—Sections through the medulla oblongata, showing the distribution of cell groups (Jacobsohn).

A few detached cells may lie in front of the inferior olivary nucleus (Fig. 327). More rostrally it decreases in size and lies deeper in the medulla on the dorsal side of the

olive. In its upper part the nucleus is broken up into smaller parts and changes form repeatedly due to the shifting relations of the fiber bundles of the reticular formation. Jacobsohn distinguishes as separate nuclei belonging to this group the nucleus infratrigeminalis (infratri, Fig. 331) and nucleus perivagalis (peri vg, Fig. 330) the cells of which are said to differ from those of the main group. In its lower part where the

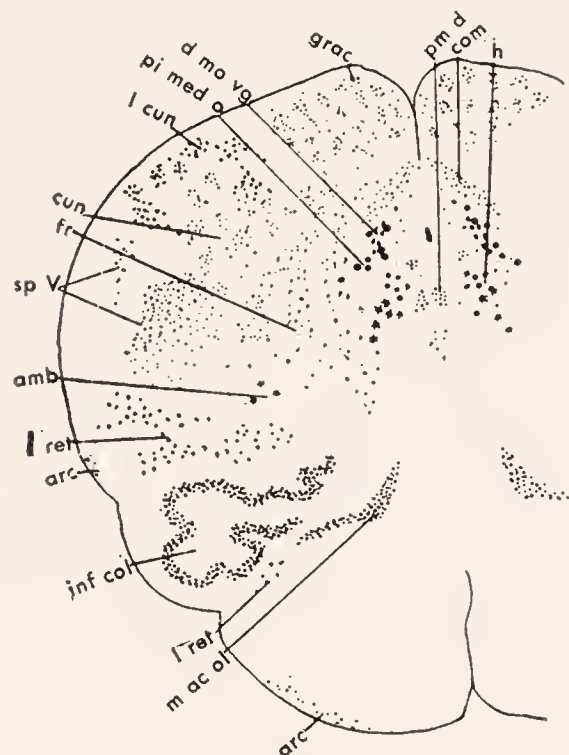

Fig. 328.

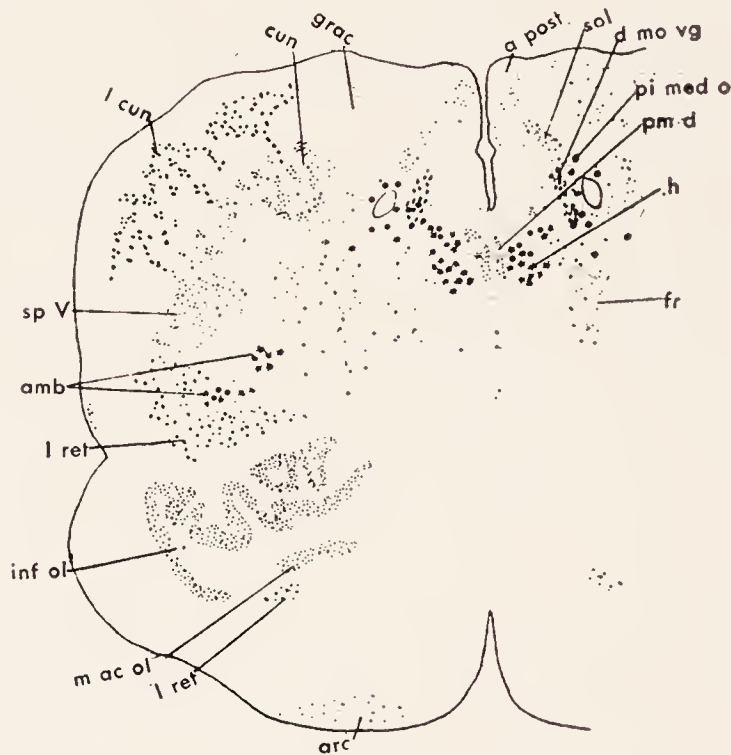

Fig. 329.

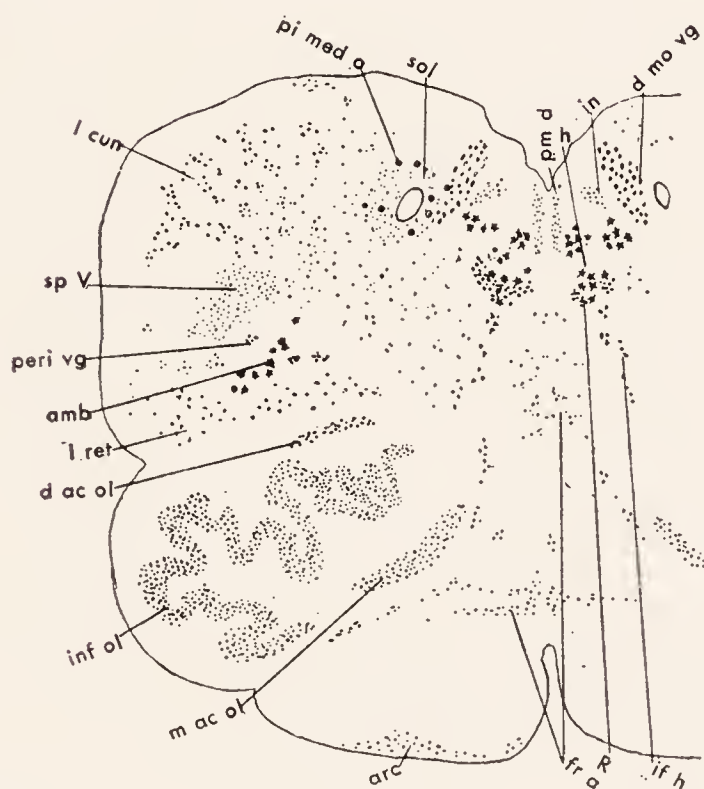

Fig. 330.

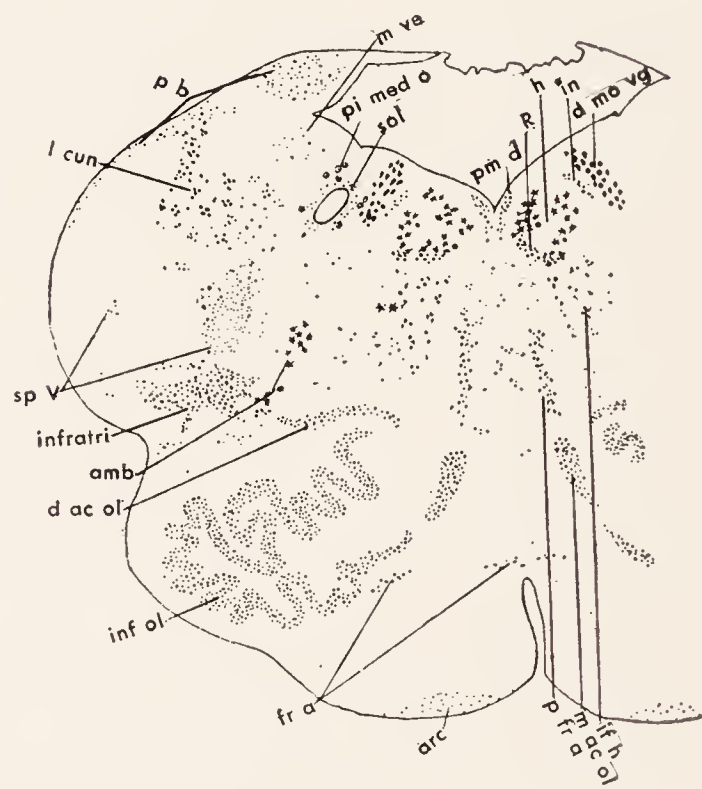

Fig. 331.

Figs. 328–331.—Sections through the medulla oblongata, showing the distribution of cell groups (Jacobsohn).

nucleus is largest it is composed of medium sized cells of various forms—triangular, fusiform, polygonal or pear shaped.

The *nuclei of the olive* are conspicuous features in sections through the upper part of the medulla. They are composed of medium sized cells, deeply stained, and rounded or polygonal in shape. These cells are rather closely grouped and the nuclei are sharply outlined. The *inferior olivary nucleus* (inf ol, Figs. 327–336) is the largest gray mass

in the medulla. It consists of a very extensive lamina of gray matter bent and folded on itself in the form of a crumpled sac with the mouth or hilus directed medially. The *medial accessory olivary nucleus* extends the farthest caudally. It appears first as a ventrodorsally directed plate on the medial side of the supraspinal nucleus (m ac ol, Fig. 325). At a little higher level this plate becomes bent on itself at a right angle

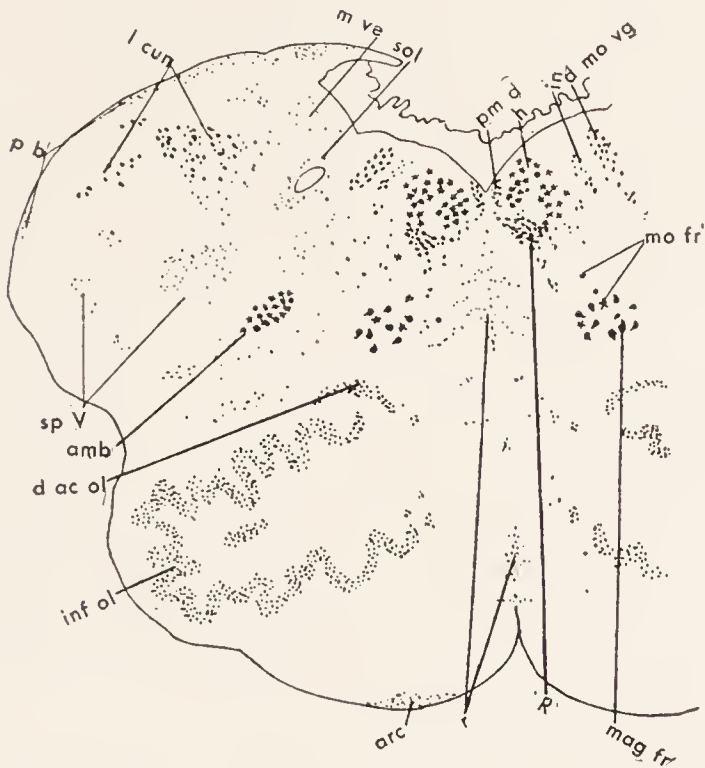

Fig. 332.

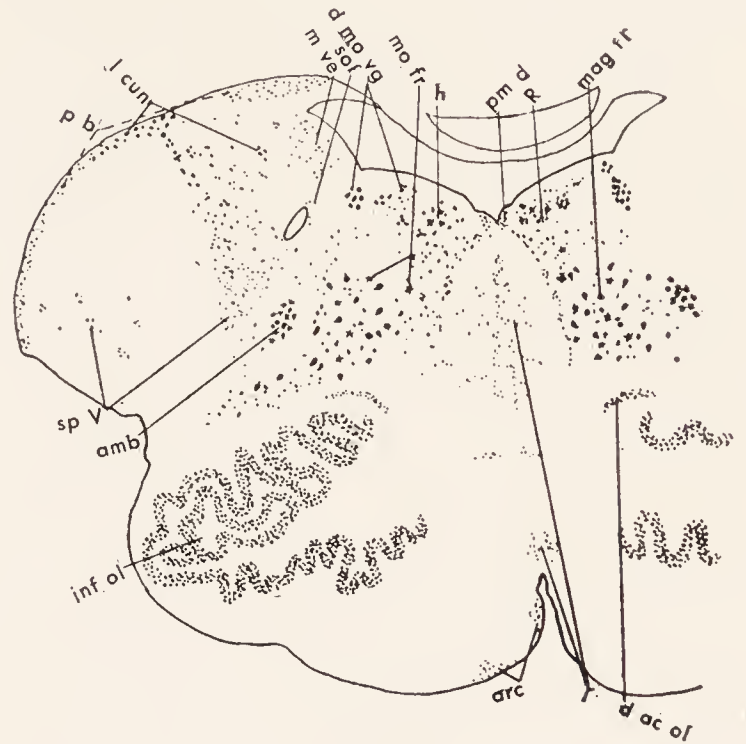

Fig. 333.

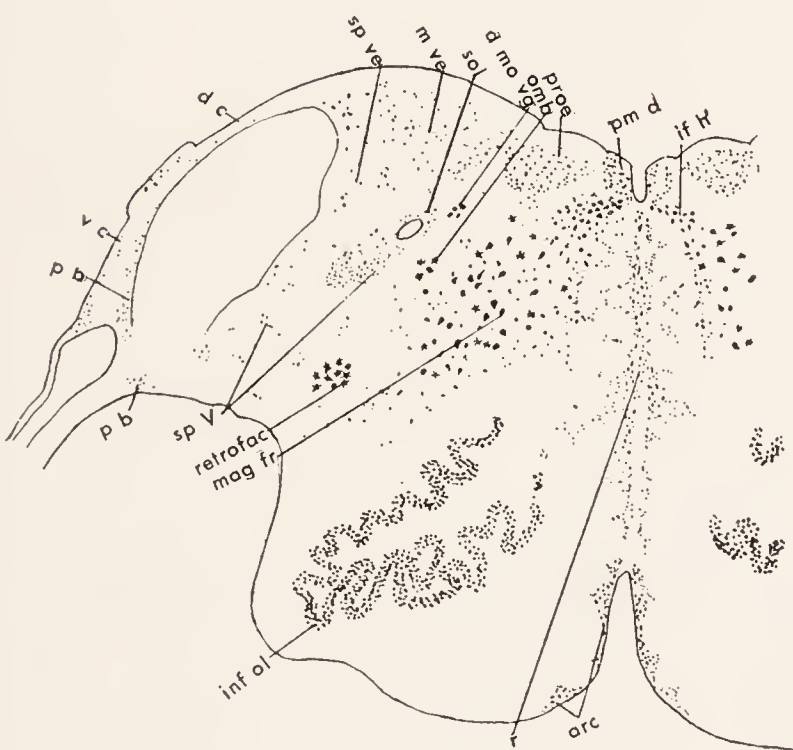

Fig. 334.

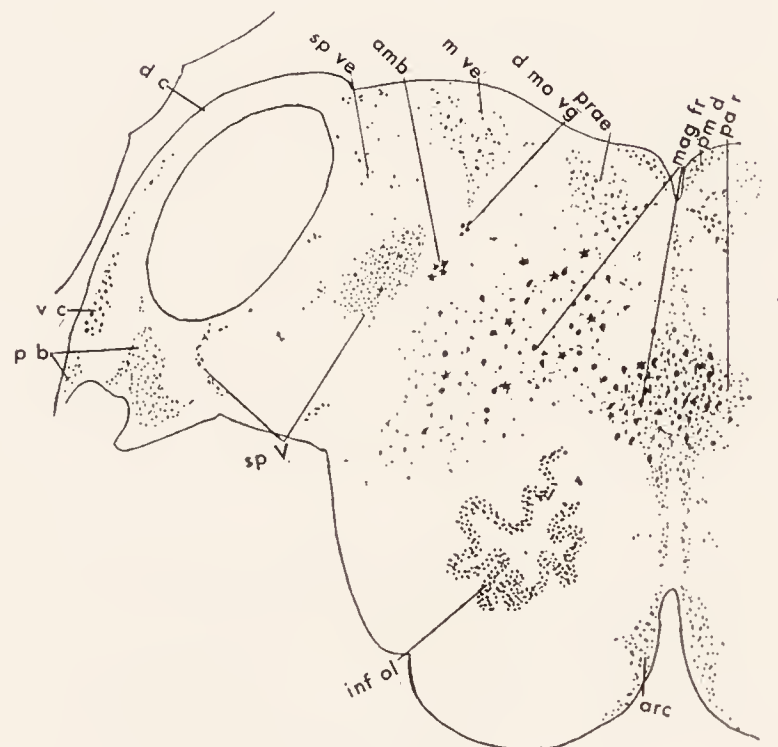

Fig. 335.

Figs. 332–335.—Sections through the medulla oblongata, showing the distribution of cell groups (Jacobsohn).

and extends laterally under the lateral reticular nucleus (Fig. 326). Still higher it lies medial to the hilus of the inferior olivary nucleus (Figs. 327–331). At this point it is sometimes split into two parallel plates lying close together. The *dorsal accessory olive*, smaller than the preceding, forms a curved plate lying dorsal to the rostral part of the inferior olivary nucleus (d ac ol, Figs. 330–333).

The *arcuate nuclei* are irregular masses of gray matter lying on the surface of the pyramids from the caudal border of the olive to the pons (arc, Figs. 326–336). They

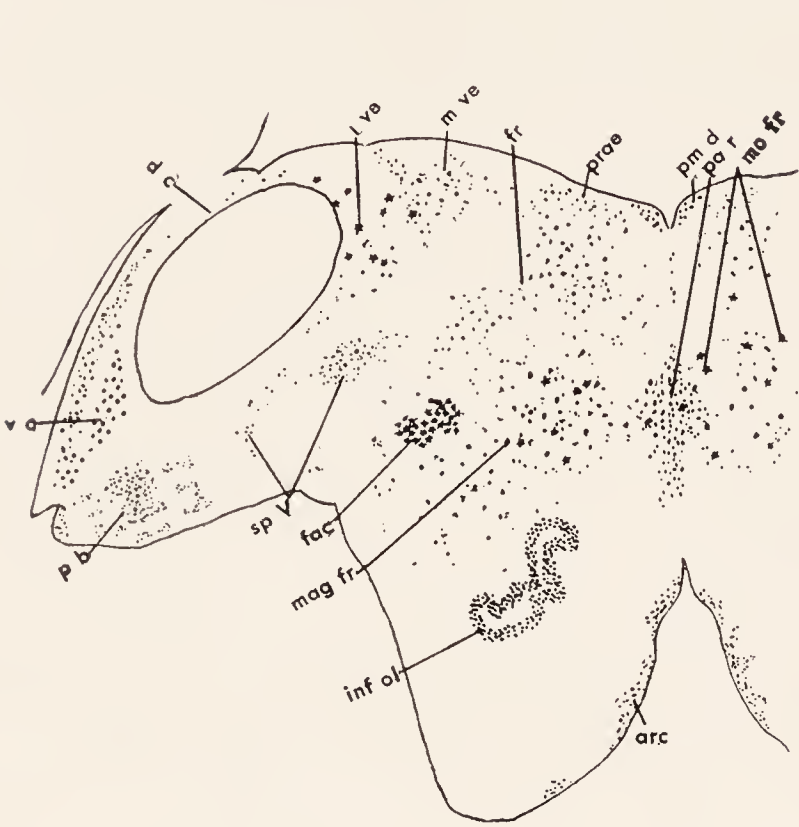

Fig. 336.



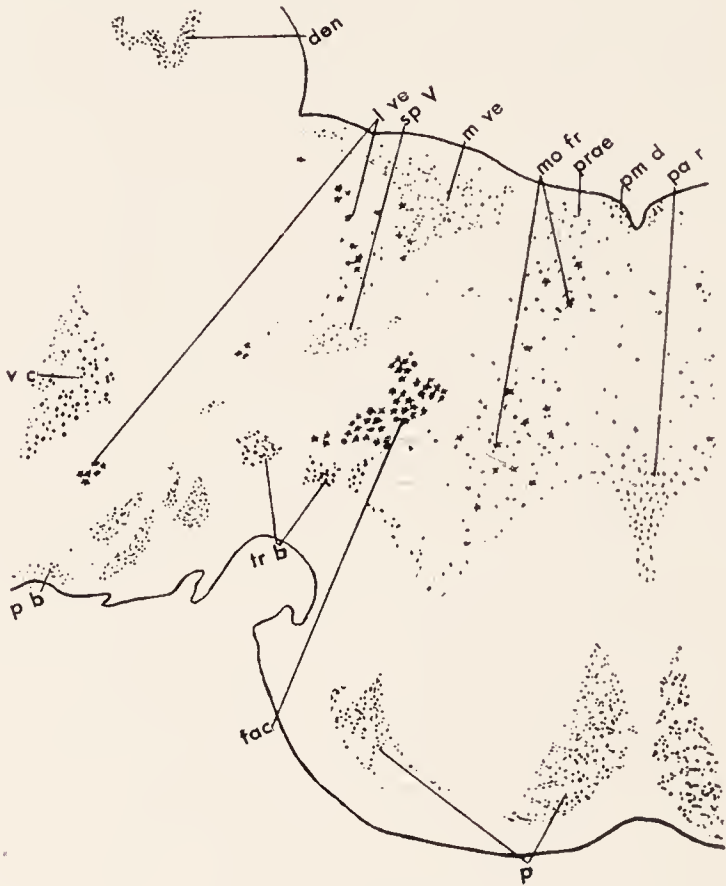

Fig. 337.



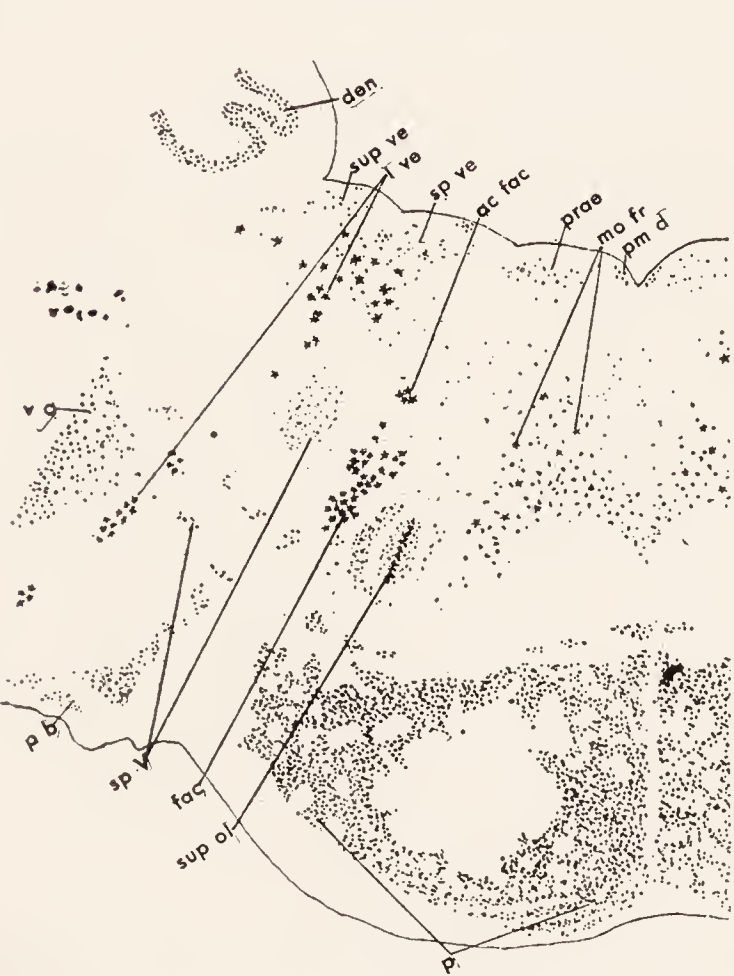

Fig. 338.

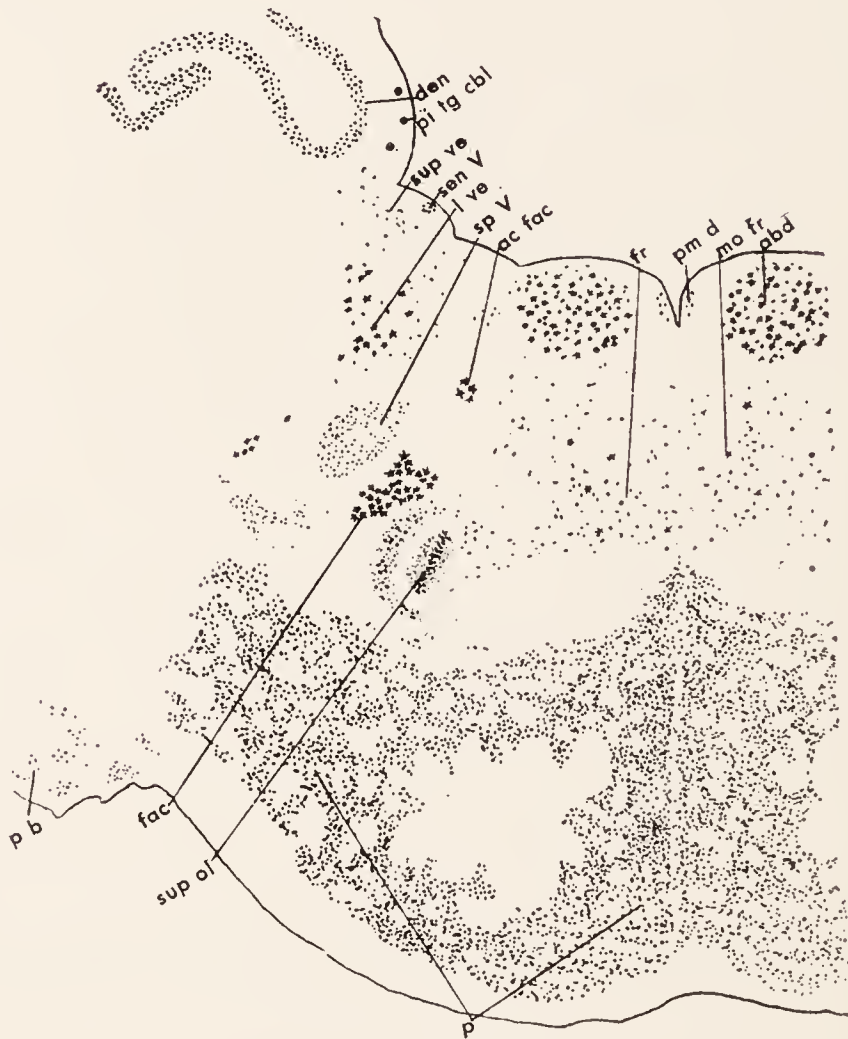

Fig. 339.

Figs. 336–339.—Sections through the rostral end of the medulla oblongata and the pons, showing the distribution of cell groups (Jacobsohn).

do not form a continuous sheet but rather a series of plaques. They are largest at the rostral end of the medulla, where, at least in some specimens, they are continuous

along the medial surface of the pyramids with the pontile nuclei which are composed of the same type of cells. The cells are of medium size, rounded or polygonal in outline, and closely packed together.

The *nucleus ambiguus* (amb, Figs. 324–335), which sends fibers into the ninth, tenth and eleventh nerves, is a slender column of cells extending the entire length of the medulla oblongata. It begins at the lower end of the medulla as scattered cells in the lateral part of the reticular formation ventromedial to the nucleus of the spinal tract of the trigeminal nerve. In some of the more caudal sections only one or two of these cells can be seen. In other sections larger clumps are visible in close proximity to bundles of fibers belonging to the roots of the vagus or bulbar portion of the accessory nerve. Toward the rostral end of the medulla the nucleus increases in size, shifts dorsomedially and, becoming smaller again, comes to lie close to the ventromedial side of the tractus solitarius (Fig. 334). It ends at the level of the cochlear nuclei where it is situated close to the dorsal motor nucleus of the vagus (Fig. 335). The cells are similar to those of the other motor nuclei supplying skeletal musculature—large multipolar cells with conspicuous dendrites, abundant lightly staining cytoplasm and large discrete Nissl bodies.

The *dorsal motor nucleus of the vagus* (d mo vg, Figs. 325–335) contains the cells of origin of general visceral efferent fibers, many of which reach that nerve through the bulbar rootlets of the accessory and its internal ramus. Like other general visceral efferent nuclei it is composed of medium sized cells with rather lightly stained cytoplasm and small but fairly discrete Nissl bodies (Fig. 126). Many of the cells are fusiform in shape. This nucleus begins at the level of the lower part of the sensory decussation as a few cells in the lateral part of the central gray matter. At the level of the caudal part of the hypoglossal nucleus these vagal cells become more numerous and the nucleus shifts dorsally with the central canal and finally comes to lie beneath the ala cinerea in the floor of the fourth ventricle. Here it has in cross section the shape of an elongated oval with long axis directed ventrolaterally from the ventricular floor. Its dorsal border lies close to the floor of the fourth ventricle and its ventral border intervenes between the nucleus of the tractus solitarius and the hypoglossal nucleus. In sections through the rostral end of the medulla it leaves the floor of the fourth ventricle and, greatly reduced in size, comes to lie close to the nucleus ambiguus and the nucleus of the tractus solitarius (Figs. 334, 335).

The *nucleus of the tractus solitarius* begins dorsal to the central canal at the level of the lower border of the olive. Here the nuclei of the two sides meet forming Cajal's commissural nucleus (com, Fig. 327). More rostrally the two nuclei form an inverted V with the apex at the posterior median fissure (Fig. 328) and then move ventrolaterally and become associated on each side with the tractus solitarius forming the nucleus of this tract (sol, Figs. 329–334). A few cells infiltrate this tract. At their upper end where the cochlear nucleus begins to appear, the tract and nucleus lie very close to the spinal nucleus of the fifth nerve (Fig. 334). Fibers from the tractus solitarius are distributed to all parts of its nucleus including the commissural portion. The taste fibers of the facial and glossopharyngeal nerves end in the rostral portion; only vagal fibers reach the caudal portion of the nucleus. The cells of the nucleus of the tractus solitarius are small, their cytoplasm is scanty and lightly stained, and the Nissl bodies are small and poorly defined. These cells resemble those seen in the nucleus of the spinal fifth tract. In association with this and other vagal nuclei

are found a few pigmented cells (nucleus pigmentosus of the medulla oblongata, pi med o).

The *nuclei salivatorii* cannot be recognized in sections of the normal brain stem and there is good reason to question the work of Kohnstamm (1902, 1903) since according to him these nuclei contain large cells and since all nuclei which are known to give rise to general visceral efferent fibers contain medium sized cells of the type seen in the dorsal motor nucleus of the vagus.

The *hypoglossal nucleus* (h, Figs. 327–333) represents the rostral continuation of the somatic motor column to which the supraspinal and accessory nuclei also belong. It begins at the level of the lower border of the olive in the ventral part of the central gray substance (Fig. 327) and extends to a point just caudal to the beginning of the cochlear nuclei, lying in the floor of the fourth ventricle close to the midline (Fig. 333). It is smaller at its two ends than in the middle part of its course. Its cells are of the same type as those of other nuclei supplying skeletal muscle, large multipolar cells with abundant lightly staining cytoplasm and large discrete Nissl bodies. Somewhat smaller cells are also present and lie predominantly in the medial part of the nucleus.

The *nucleus intercalatus* lies in the floor of the fourth ventricle between the hypoglossal nucleus and the dorsal motor nucleus of the vagus (in, Figs. 330–332). Its constituent cells vary in size and appearance. Most of the cells are small, but medium sized cells are found in clumps near its deep surface and in smaller numbers throughout the nucleus. The rostral end of the nucleus intercalatus is not well defined. It passes without sharp line of demarcation into the *nucleus præpositus* which Jacobsohn calls the nucleus of the funiculus teres. This nucleus begins where the hypoglossal ends and extends to a point near the abducens nucleus (prae, Figs. 334–338). The field occupied by the nucleus præpositus is often considered a part of the medial vestibular nucleus and is not marked off from that nucleus in Figs. 107, 276 and 278. The cells vary considerably in size and shape. They are mostly of medium size and stain rather lightly.

The *nucleus paramedianus dorsalis* (pm d, Figs. 328–339) is situated on either side of the midline ventral to the central canal and in the floor of the fourth ventricle. At the level of the cochlear nuclei and in the caudal part of the pons it is relatively large (Figs. 334–336) and is commonly known as the nucleus of the eminentia teres (Figs. 107 and 276). More rostrally it decreases in size and disappears at about the level of the facial nucleus. This column is interrupted at places and sometimes it is absent for a short distance on one side and present on the other. The cells are closely packed and of small size. They are rounded or fusiform in shape and are rather deeply stained with small poorly defined Nissl bodies.

Nuclei of the Formatio Reticularis Grisea.—Nerve-cells are scattered throughout the reticular formation but in certain regions they are much more numerous than in others. Several such accumulations of reticular cells are recognized. Some of these are located along the course of the root fibers of the hypoglossal nerve (*nuclei interfasciculares hypoglossi*, if h, Figs. 330, 331). At the level of the caudal border of the cochlear nuclei cells are found forming an arch over the median longitudinal fasciculus (if h') and joining the cells along the hypoglossal root with the nucleus of the raphé (r, Fig. 334). Ventral to the hypoglossal nucleus there is an accumulation of closely packed small cells forming the *nucleus of Roller* (also known as the small celled hypoglossal nucleus and as the nucleus sublingualis, R, Figs. 330–332). These cells send

their axons into the reticular formation, not into the hypoglossal nerve. Isolated large cells of the motor type are scattered through the reticular formation (nucleus motorius dissipatus formationis reticularis or motor cells of the formatio reticularis, mo fr, Figs.



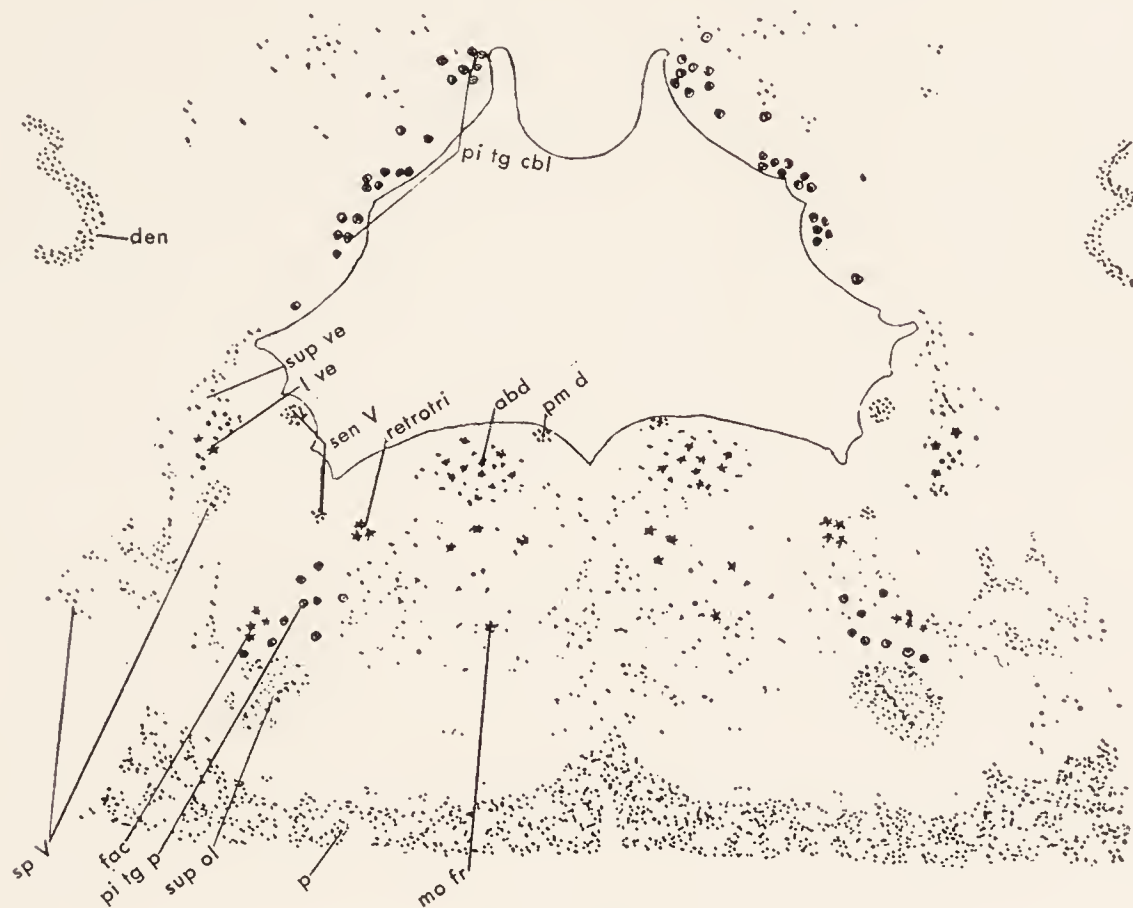

Fig. 340.

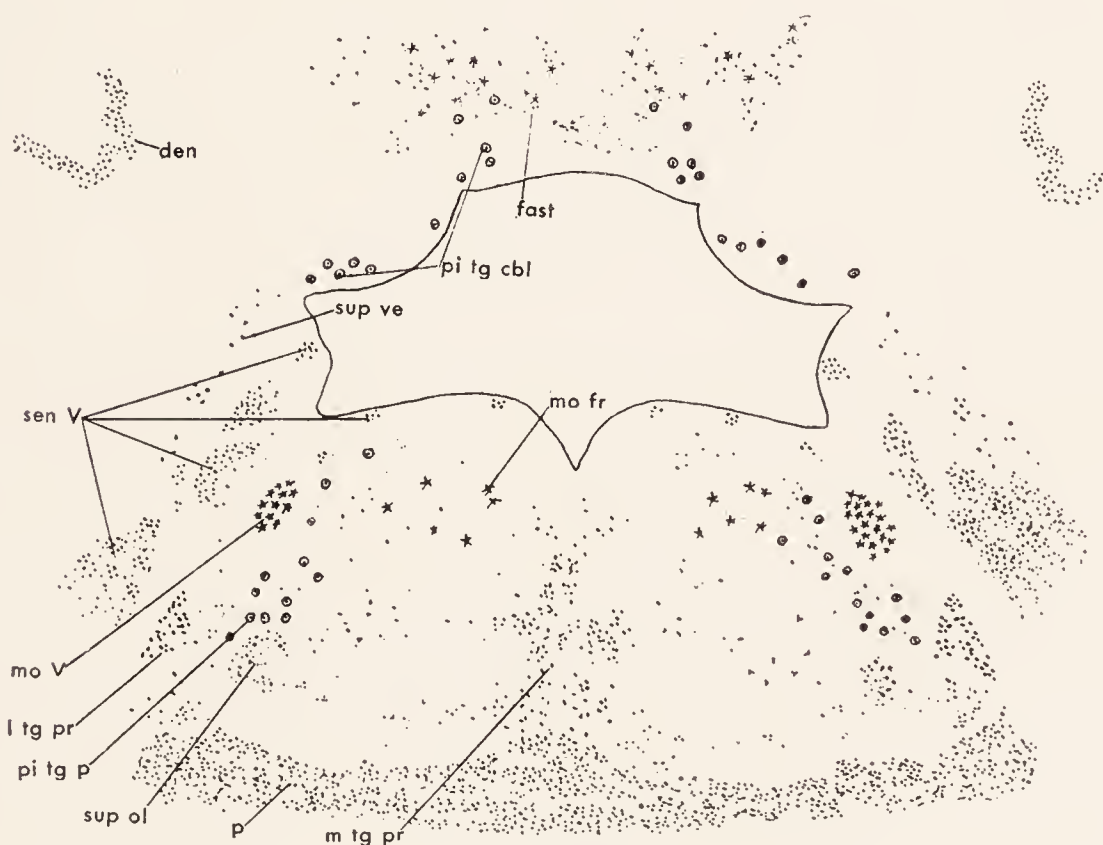

Fig. 341.

Figs. 340, 341.—Sections through the tegmental part of the pons and the walls of the fourth ventricle, showing the distribution of cell groups (Jacobsohn).

332, 333, 337–342). In the rostral part of the medulla there is an accumulation of very large cells situated dorsal to the olive, the magnocellular nucleus of the reticular formation (mag fr, Figs. 333–336). These giant cells are larger than the cells of the motor nuclei and have smaller, less discrete Nissl bodies.

Nucleus of the Raphé and Formatio Reticularis Alba.—Cells are found along the raphé and in lines extending lateralward into the formatio reticularis alba (fr a, Figs. 330, 331). A prominent group of these lies behind the pyramids and corresponds to Cajal's post-pyramidal nuclei. Another prominent group is seen dorsal to the medial accessory olive at about the middle of the medulla (perpendicular nucleus of formatio reticularis alba, p fr a, Fig. 331). At the upper end of the medulla cells accumulate in large numbers along the raphé (nucleus of the raphé, r, Figs. 333, 334). At the level of the cochlear nuclei an aggregation of pale cells along the raphé bulges laterally into the reticular formation (nucleus pallidus of the raphé, pa r, Figs. 335–337).

The *area postrema* (a post, Fig. 329) is an accumulation of glial cells along the lateral border of the caudal end of the fourth ventricle extending into and producing a thickening of the lateral margin of the roof of the ventricle. It has been torn away from the section represented in Fig. 330 but is partly responsible for the thickening in the ventricular roof shown in Fig. 331.

Nucleus Pontobulbaris.—Part of the thickening in the roof of the fourth ventricle shown in Fig. 331 is composed of medium sized nerve-cells. Similar cells form a band that can be followed laterally and then ventrally and rostrally along the surface of the restiform body (p b, Figs. 331–333). This band of cells lies under the caudal border of the ventral cochlear nucleus (Fig. 334) and joins a much larger accumulation of cells of the same type ventral to the restiform body (Figs. 335–338). The pontobulbar nucleus which, as indicated above, partly encircles the restiform body consists of closely packed medium sized cells similar to those of the pontile nuclei with which it appears to be continuous. The nucleus with its accompanying fibers forms the corpus pontobulbare (Figs. 88 and 103). The part which rests upon the dorsolateral surface of the restiform body has been called by Jacobsohn the nucleus marginalis corpus restiformis. In Cunningham's Anatomy, Elliot Smith gives a diagram which shows the pontobulbar nucleus receiving a bundle of circumolivary pyramidal fibers and giving rise to other fibers that join the transverse bundles of the pons, suggesting that the pontobulbar body may represent an outlying part of the pons.

The *cochlear nuclei* are the nuclei of reception of the cochlear nerve. The ventral cochlear nucleus (v c, Figs. 334–336) lies lateral to the ventral part of the restiform body in close relation to the pontobulbar nucleus and at a slightly more rostral level it is covered by the cerebellum forming a buried mass of gray matter which in cross section has a triangular shape (Figs. 337, 338 and right side of Fig. 278). It is composed of closely arranged large round cells with darkly staining cytoplasm and small Nissl granules. The unstained spaces occupied by these cells give the nucleus its characteristic lacy appearance in Weigert preparations (Fig. 107). The dorsal cochlear nucleus rests upon the dorsolateral aspect of the restiform body (d c, Figs. 334–336). Its cells are of an entirely different type than those in the ventral nucleus. They are much smaller and fusiform in shape. They lie among and with their long axes parallel to the bundles of auditory fibers of the second order which curve around the restiform body. Among these are some medium sized polygonal cells which stain less heavily than the cells of the ventral cochlear nucleus.

Vestibular nuclei, four in number, are arranged as shown in Fig. 136. At the point where the vestibular nerve reaches the gray matter beneath the floor of the fourth ventricle many large cells are seen. These constitute the *lateral vestibular nucleus* (l ve, Fig. 336). Along the course of the vestibular nerve as it penetrates the brain

stem small groups of similar cells are scattered (Figs. 337, 338). This nucleus extends rostrally to the level of the nucleus of the abducens nerve (Fig. 339). The cells are multipolar and very large. They differ from those found in the motor nuclei in that they are larger, their cytoplasm is more heavily stained, and the Nissl bodies are less sharply defined.



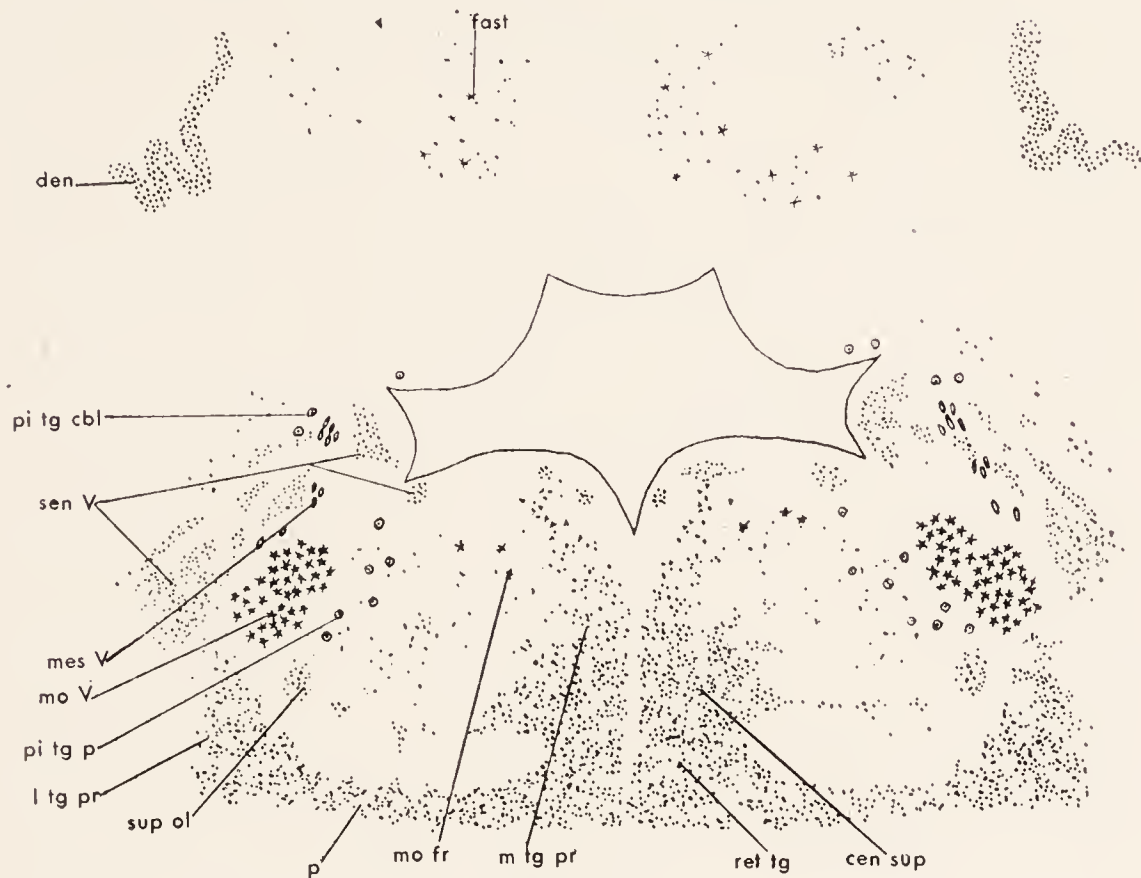

Fig. 342.

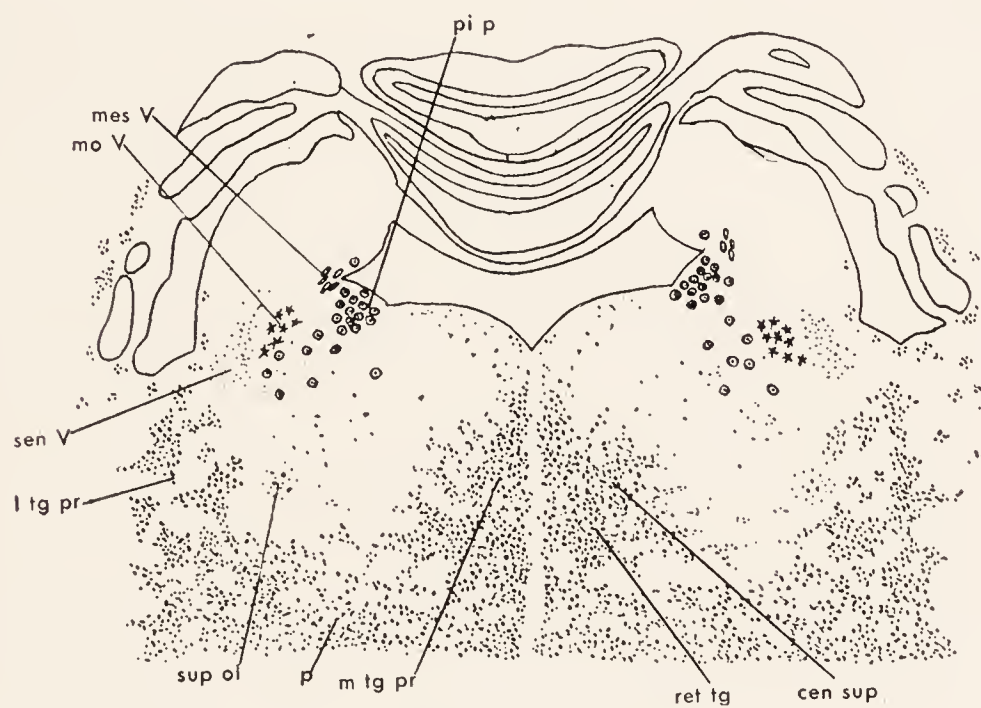

Fig. 343.

Figs. 342, 343.—Sections through the tegmental part of the pons and the walls of the fourth ventricle, showing the distribution of cell groups (Jacobsohn).

Throughout its extent the descending vestibular root contains a meshwork of gray matter in which are found small and medium sized cells in a loose arrangement. These cells vary greatly in shape and their cytoplasm stains rather deeply. They constitute the *spinal vestibular nucleus* (sp ve, Figs. 334, 335).

The *medial vestibular nucleus* (m ve, Figs. 331–337) lies in the floor of the fourth

ventricle, medial to the lateral and spinal vestibular nuclei and lateral to the nucleus præpositus. At lower levels it lies lateral to the nuclei of the vagus nerve. It is composed of small and medium sized cells of various shapes. At its rostral end it becomes reduced in size and is continuous with the superior nucleus.

The *superior vestibular or angular nucleus* lies in the angle between the pons and cerebellum (sup ve, Figs. 338–341). It is continued rostrally as far as the caudal border of the motor nucleus of the trigeminal nerve. It is composed of cells which resemble those found in the spinal nucleus—small and medium sized cells of various shapes.

Nuclei of the Trapezoid Body.—According to Jacobsohn there are two small trapezoid nuclei one directly ventral to the facial nucleus and the other somewhat more lateral (tr b, Fig. 337). The cells are small and polygonal and embedded in a dense glial feltwork.

The *superior olivary nucleus* (sup ol, Figs. 338–343) extends from the level of the facial nucleus to that of the motor nucleus of the trigeminal. It is largest at its caudal end where it lies ventromedial to the facial nucleus. Here it is composed of two groups of cells. Medially there is a very compact group forming a thin flat plate directed dorsoventrally, indicated by a dark line in the figures. This is surrounded by a dense feltwork of glia which gives this mass its oval form. More laterally there is a curved plate of more diffusely arranged cells which partly surrounds the preceding. The cells are of medium size and contain very large sharply defined tigroid masses. In the flat plate of the medial group the cells are fusiform in shape and densely packed together. This characteristic group of cells can be followed rostrally, decreasing in size, to the level of the motor nuclei of the trigeminal nerve.

The *facial nucleus* is situated ventromedial to the nucleus of the spinal tract of the fifth nerve and is found in the most rostral level of the medulla oblongata and in the caudal part of the pons (fac, Figs. 336–340). It is composed of large multipolar cells with lightly staining cytoplasm and large sharply defined Nissl bodies, similar to the cells found in the other nuclei supplying skeletal muscle. Small isolated groups of similar cells are found somewhat farther dorsally (ac fac, Figs. 338, 339; retrotri, Fig. 340) and these seem to represent a bridge between the facial and motor trigeminal nuclei. Caudal to the facial nucleus in the medulla is a small group of large cells which differ in size and appearance from those of the nucleus ambiguus which at this level is deeply situated near the tractus solitarius. This group has been called by Jacobsohn the nucleus retrofacialis (retrofac, Fig. 334).

The *abducens nucleus* (abd, Figs. 339, 340) helps to form the facial colliculus in the floor of the fourth ventricle. It is a large spherical mass of cells not far from the midline but separated from it by the genu of the facial nerve. It is composed of cells of the type usually found in nuclei supplying skeletal muscle.

The *nuclei of the trigeminal nerve* are shown diagrammatically in Fig. 111. The *nucleus of the spinal tract* of the fifth nerve has already been described. It can be followed rostrally to the point where the more caudal fibers of the fifth nerve join the spinal fifth tract. Here (Fig. 340) it becomes reduced in size and broken up into small islands which form the transition between the spinal and the main sensory nucleus. Along the dorsomedial border of this transitional zone and extending rostrally in a similar relation to the main sensory nucleus, there is a nuclear column characterized by a dense feltwork of fine myelinated fibers and a paucity of cells which forms, in Weigert

sections, a very characteristic feature of this zone of transition (Fig. 282, three light spots dorsomedial to the spinal fifth tract).

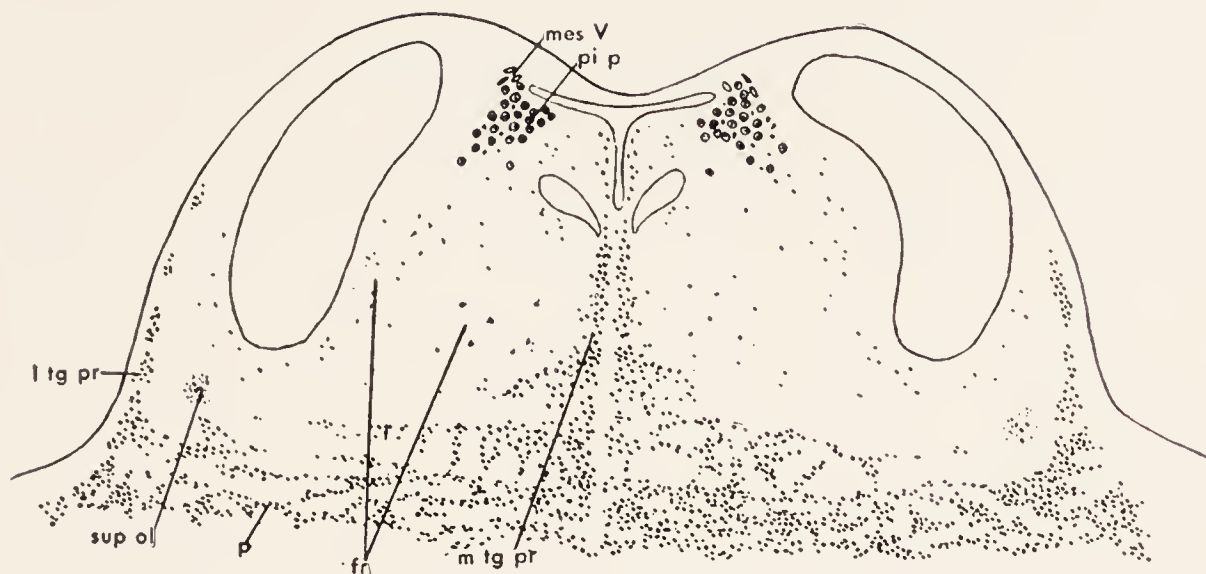

Fig. 344.

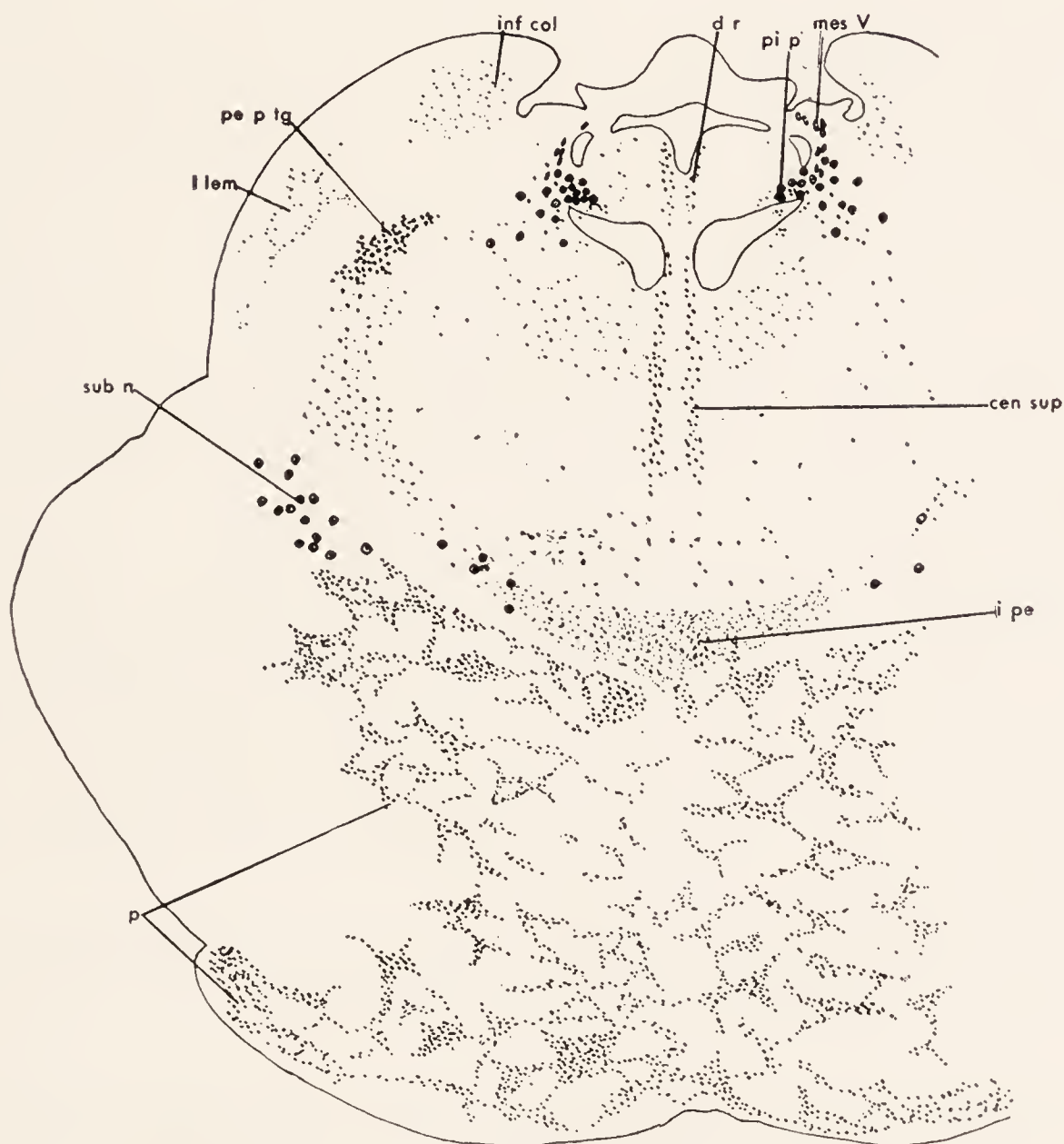

Fig. 345.

Figs. 344, 345.—Sections through the rostral end of the pons, showing the distribution of cell groups (Jacobsohn).

At the level where the motor fifth nucleus begins to appear the sensory column increases in size and becomes more compact and forms on the dorsolateral side of the motor fifth nucleus the *main sensory nucleus of the trigeminal nerve* (sen V, Figs. 341–

343). It may be questioned whether the cell groups shown by Jacobsohn close to the floor and lateral wall of the fourth ventricle (Fig. 341) actually belong to the trigeminal nerve. The main sensory nucleus consists of small rather closely packed cells.

The *motor nucleus of the trigeminal nerve* forms a well defined oval mass situated on the ventromedial side of the main sensory nucleus (mo V, Figs. 341–343). It is composed of large multipolar cells of the skeletal motor type.



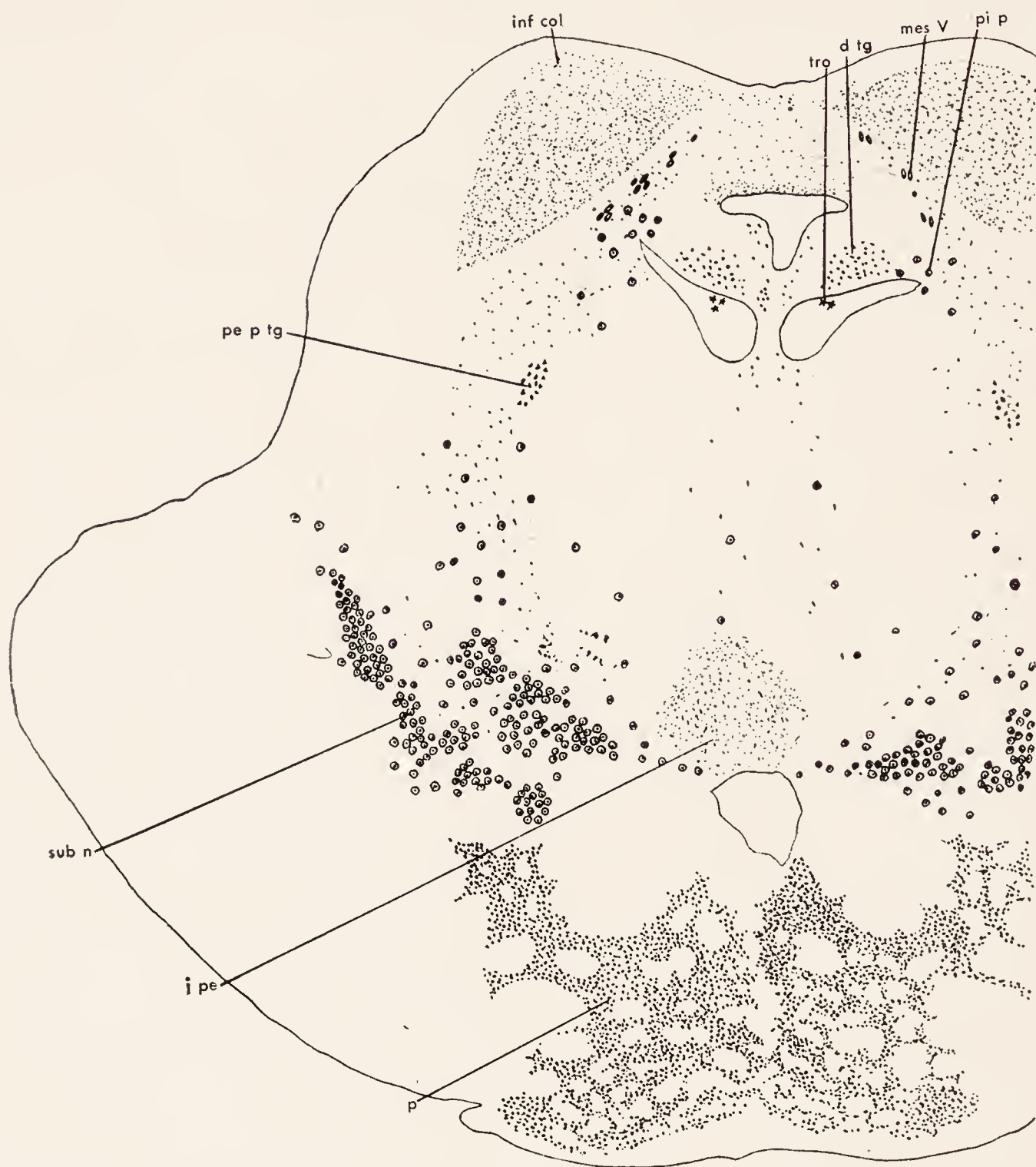

Fig. 346.—Section through the transition between pons and mesencephalon, showing the distribution of cell groups (Jacobsohn).

The *mesencephalic nucleus of the trigeminal nerve* is composed of large oval or round cells devoid of dendrites with deeply staining cytoplasm and fine, not very discrete Nissl bodies. It begins at the upper border of the motor and main sensory nuclei and is continued rostrally as a very slender, frequently interrupted column close to the lateral angle of the rostral part of the fourth ventricle (mes V, Figs. 342–344) and in the lateral part of the central gray surrounding the cerebral aqueduct (Figs. 345–348) to the level of the superior colliculus. It lies dorsal to the nucleus pigmentosus pontis of the locus cœruleus.

The *pontile nuclei* are large accumulations of medium sized rounded or polygonal, deeply staining, finely granular cells which are closely packed together. Near the caudal border of the pons these nuclei form a ring around the pyramid (Fig. 338). More rostrally they are separated into islands by the longitudinal and transverse fibers of the pons (Fig. 345). In Figs. 340–344 only those cells which lie close to the tegmentum are shown.

According to Jacobsohn, nuclear masses continuous with the pontile nuclei project into the tegmental portion of the upper part of the pons. He distinguishes two of



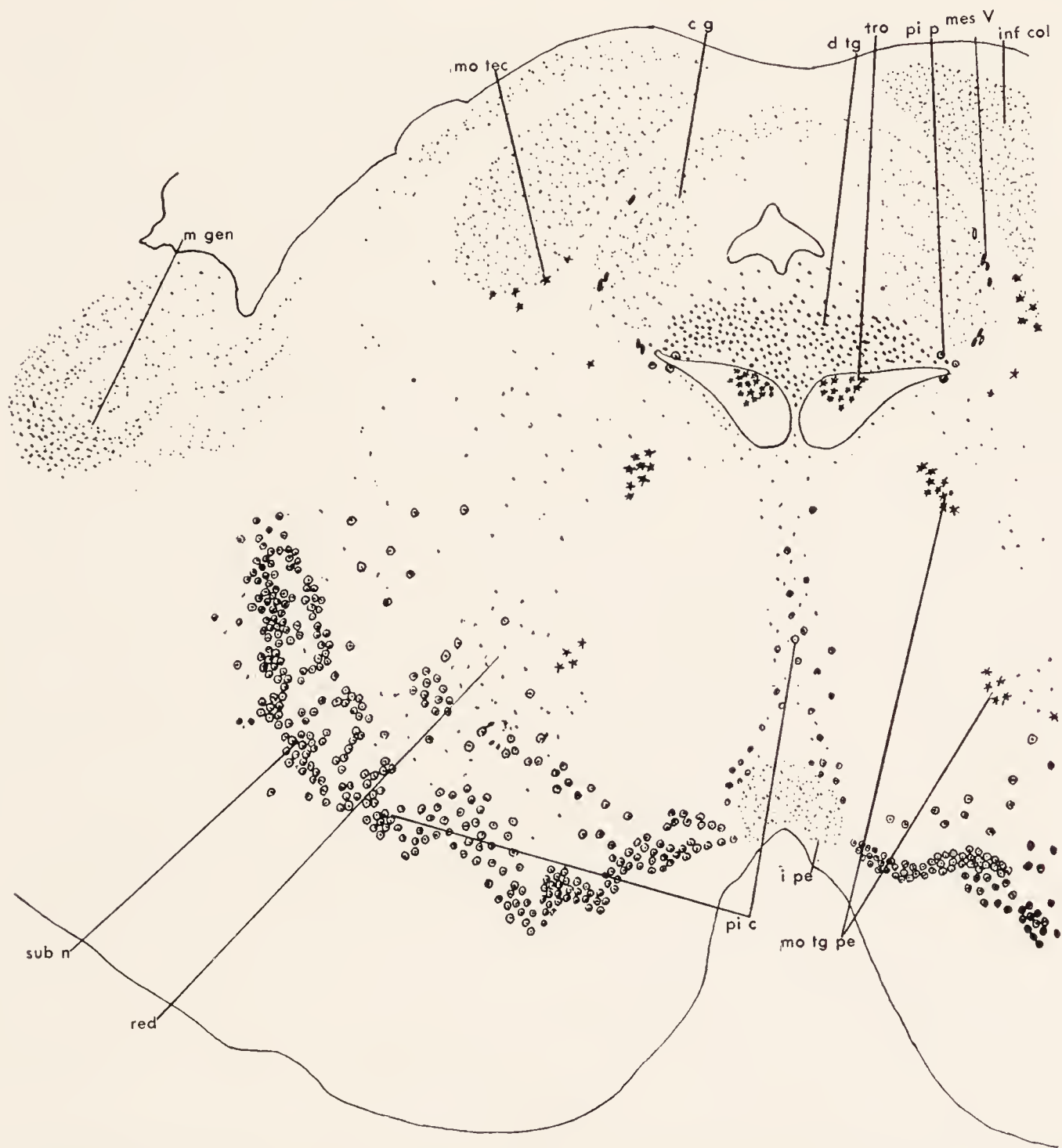

Fig. 347.—Section through the mesencephalon at the level of the trochlear nucleus, showing the distribution of cell groups (Jacobsohn).

these projections on each side, one near the midline and the other extending into the lateral part of the tegmentum. The medial tegmental process (m tg pr, Figs. 341–344) includes what are usually known as the reticular tegmental nucleus (ret tg), the superior central nucleus (cen sup) and possibly the ventral tegmental nucleus. Papez (1926) has shown that fibers from the reticular tegmental nucleus and perhaps also from the superior central nucleus run by way of the deep transverse fibers of the pons to the cerebellum. The lateral tegmental process (l tg pr, Figs. 341–344) projects dorsalward into the lateral part of the tegmentum.

Tegmental and Reticular Nuclei.—The *reticulotegmental nucleus* (ret tg, Figs. 342, 343) resembles the pontile nuclei. It lies near the midline medial and dorsal to the medial lemniscus. Dorsal to it and spreading laterally into the reticular formation is the superior central nucleus (cen sup, Figs. 342, 343). It is composed of medium sized cells. Ventral to the medial longitudinal fasciculus is a group of cells of medium size which is known as the *ventral tegmental nucleus*. In the caudal part of the mesencephalon there is found within the central gray matter a group of cells upon the dorsal surface of the medial longitudinal fasciculus. This is known as the *dorsal tegmental*



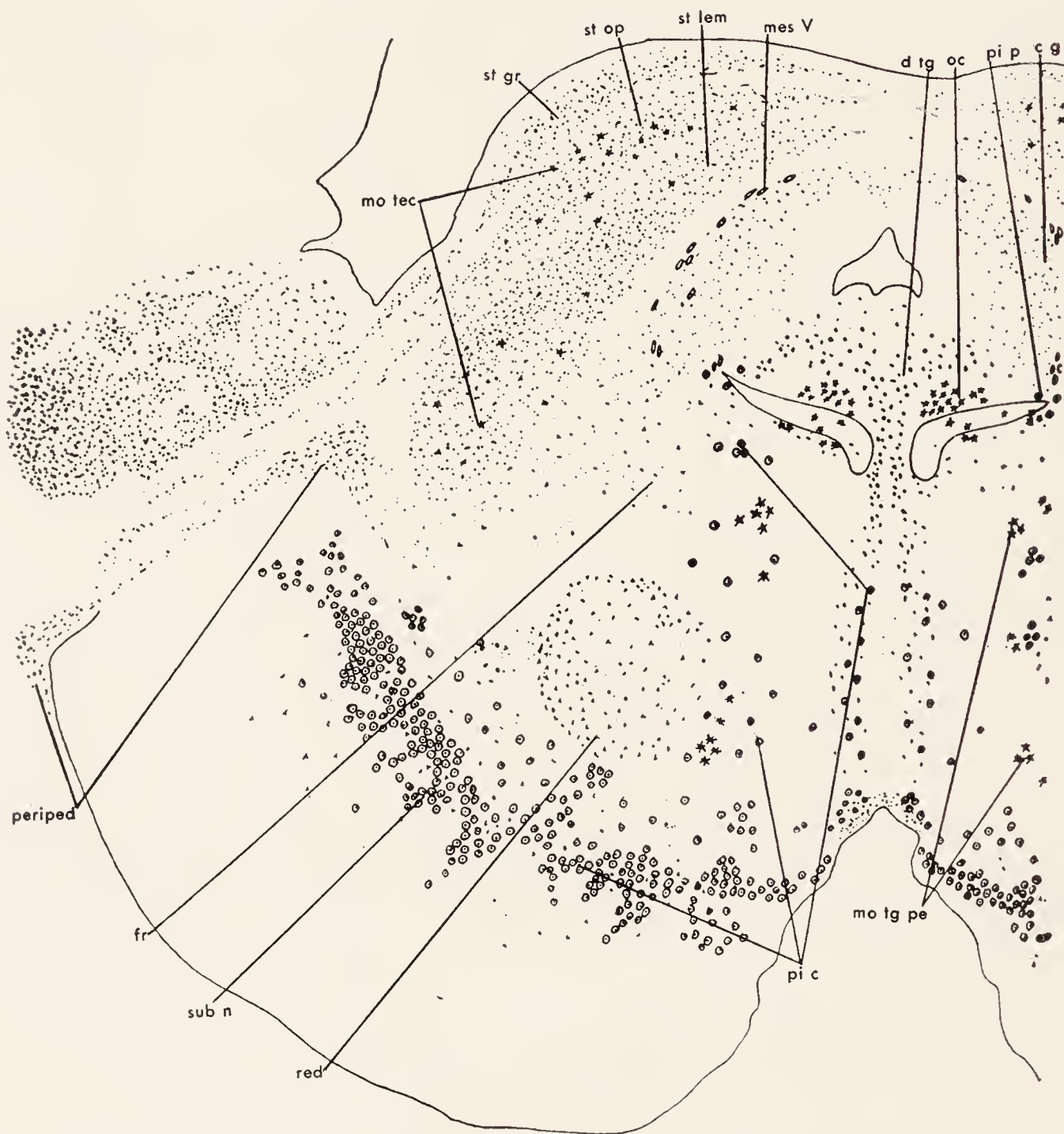

Fig. 348.—Section through the mesencephalon at the level of the oculomotor nucleus, showing the distribution of cell groups (Jacobsohn).

nucleus (d tg, Fig. 346). The area designated by this name in Figs. 346–348 was labeled supratrochlear nucleus by Jacobsohn. It includes in addition to the dorsal tegmental nucleus other cell groups such as that designated by Marburg as the lateral nucleus of the aqueduct. At the level of the dorsal tegmental nucleus and more caudally in the region of transition between the fourth ventricle and aqueduct a lamina of cells is found within the central gray matter on each side of the midline. This is the *dorsal nucleus of the raphé* (d r, Fig. 345).

At the junction of the pons and mesencephalon the cells of the reticular formation are displaced laterally by the decussation of the brachium conjunctivum producing

at this level a rather dense accumulation of medium sized cells, the *pedunculo pontile tegmental nucleus* (pe p tg, Figs. 345, 346). In the mesencephalon small groups of large multipolar cells are found in the tegmentum between the midline and the red nucleus, the *motor tegmentopeduncular nucleus* (mo tg pe, Figs. 347, 348).

Nucleus of the Lateral Lemniscus.—At about the level of the decussation of the trochlear nerve there is found in the course of the lateral lemniscus a meshwork of gray matter which is known as the *nucleus of the lateral lemniscus* (l lem, Fig. 345). Within the strands of this gray mesh are seen medium sized cells, many of which are fusiform in shape.

The *nucleus pigmentosus pontis* consists of polymorphous cells whose cytoplasm contains brown pigment. These cells are too large to be described as medium sized but not as large as those of the adjacent mesencephalic nucleus of the fifth nerve. The main mass of these cells forms the pigmented nucleus of the locus cœruleus (pi p, Figs. 343–347). It lies at the lateral angle of the rostral part of the fourth ventricle and in the mesencephalon along the lateral border of the medial longitudinal fasciculus. The nucleus decreases in size as it is followed rostrally. Scattered pigmented cells which appear to form extensions of this nucleus are found in the lateral part of the tegmentum of the pons (Figs. 340–342, pi tg p, nucleus pigmentosus tegmentopontilis) and in the cerebellum close to the lateral part of the roof of the fourth ventricle (Figs. 340–342, pi tg cbl, nucleus pigmentosus tegmentocerebellaris).

The *red nucleus* (red, Figs. 347, 348) consists of two parts. The *magnocellular portion*, not represented in these drawings, is small and rudimentary in man and represented by very large multipolar cells in the brachium conjunctivum at the level where this is penetrated by the most caudal fibers of the third nerve, *i. e.*, just caudal to the level where the red nucleus becomes clearly evident. What is ordinarily known as the red nucleus in the human brain is the *parvocellular portion*, a large cylindrical column of gray matter extending rostrally into the subthalamus. It is composed of medium sized cells. In lower forms, the cat for instance, the magnocellular part constitutes almost the entire red nucleus and the parvocellular portion is difficult to find.

The *substantia nigra* (sub n, Figs. 345–348) is a thick plate of gray matter resting upon the deep surface of the basis pedunculi and extending from the rostral border of the pons into the subthalamus. It contains an accumulation of large pigment cells which for the most part do not rest upon the deep surface of the basis pedunculi but form a compact but irregular and broken lamina that is separated from the basis by a thick layer of gray matter which contains few nerve cells. On the deep surface of this cellular lamina is another layer of gray in which cells of the same type are distributed rather diffusely (Fig. 348). At places, islands of cells can be seen invading the basis pedunculi and separated from the main cellular lamina by the above-mentioned gray zone containing few cells. None of these islands is shown in the illustration. Pigmented cells of this type are found not only in the substantia nigra but also scattered through the medial part of the tegmentum (pi c, Figs. 347, 348).

The *interpeduncular nucleus* lies in the floor of the interpeduncular fossa at the rostral border of the pons (i pe, Figs. 345–347). It is composed of small pale cells.

In the inferior colliculus of the corpora quadrigemina there is a large gray mass composed of small cells among which there are also a few of medium size. This is the *nucleus of the inferior colliculus* (inf col, Figs. 346, 347). Within the superior colliculus there are three not very well defined gray lamina composed for the most part of small

cells. Scattered through the middle layer and to a much less extent through the other two are some large cells of the motor type. These three layers correspond from within outward to the *stratum lemnisci*, *stratum opticum* and *stratum griseum*, respectively (Fig. 348). Superficial to these three layers and immediately beneath the tangential fibers of the stratum zonale there is a thin layer of small fusiform cells with long axes parallel to the surface of the colliculus.

The *trochlear nucleus* is embedded in the dorsal surface of the medial longitudinal fasciculus at the level of the inferior colliculus (tro, Fig. 347). It is composed of large

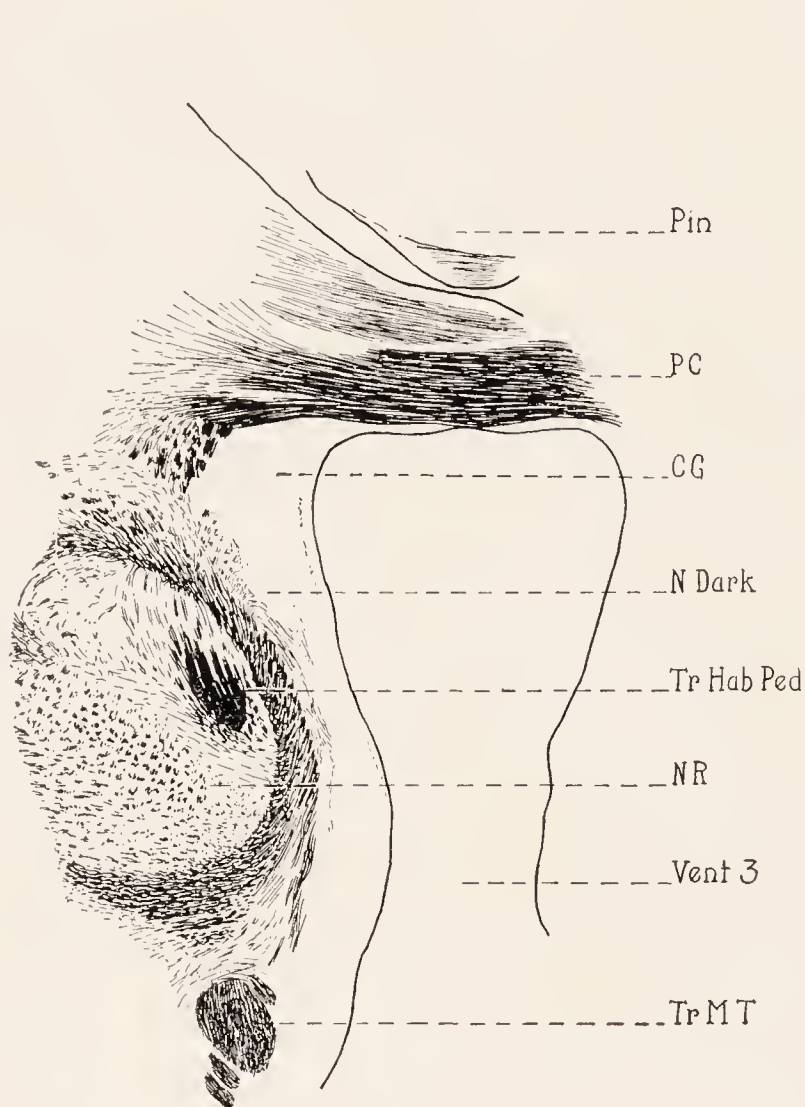

Fig. 349.

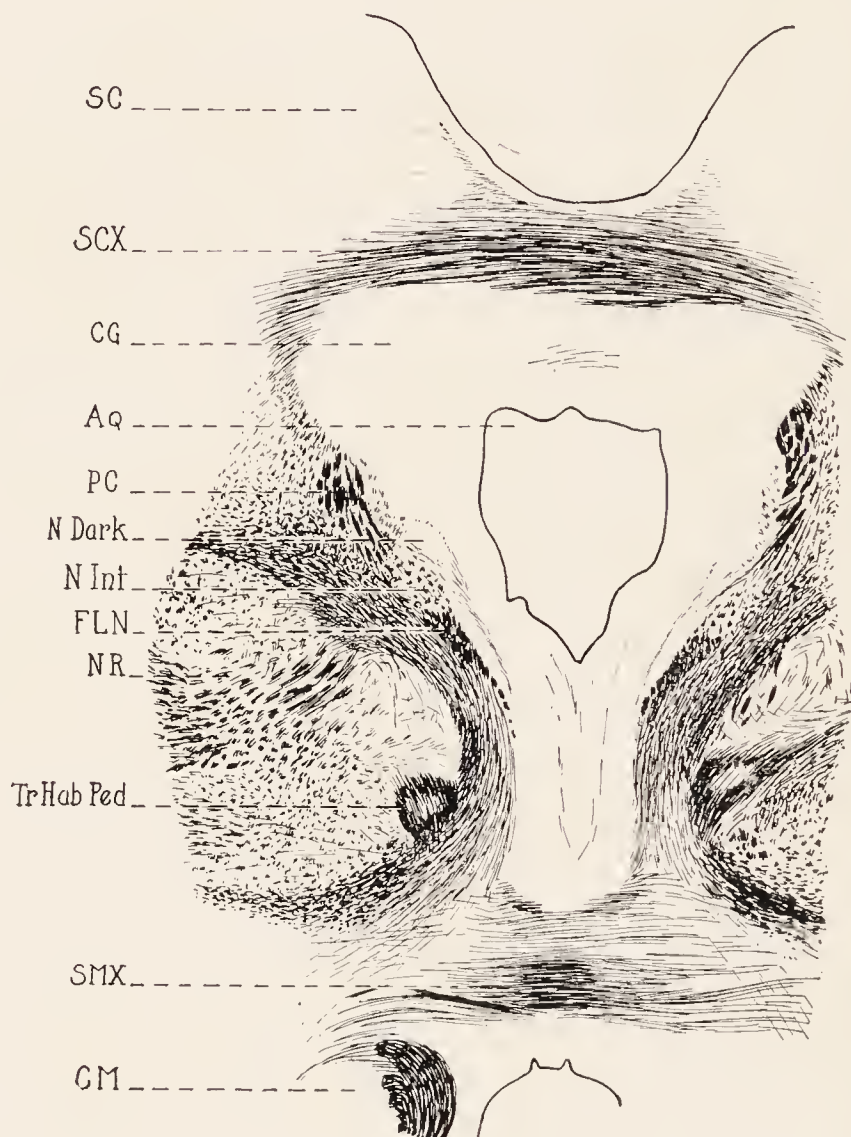

Fig. 350.

Figs. 349, 350.—Sections showing the nucleus of Darkschewitsch and the interstitial nucleus. *AQ*, Aqueduct; *CG*, central gray; *CM*, mammillary body; *FLN*, medial longitudinal fasciculus; *N Dark*, nucleus of Darkschewitsch; *N Int*, interstitial nucleus; *NR*, red nucleus; *PC*, posterior commissure; *Pin*, pineal body; *SC*, superior colliculus; *SCX*, commissure of superior colliculus; *SMX*, supramammillary decussation; *Tr Hab Ped*, tractus habenulopeduncularis; *Tr M T*, tractus mamillothalamicus; *Vent 3*, third ventricle. Drawings by Ingram.

multipolar cells of the type which supplies skeletal muscle. At its rostral extremity it becomes reduced to two or three cells and then after a few sections becomes continuous with the oculomotor nucleus. The figures in Jacobsohn's monograph do not adequately represent the oculomotor nuclei nor the nuclei associated with the rostral end of the medial longitudinal fasciculi.

The *oculomotor nuclei* lie in the trough formed by the medial longitudinal fasciculi. They are illustrated in Fig. 122.

The *nucleus of Darkschewitsch* lies at the edge of the central gray dorsomedial to the red nucleus at the point of transition between the third ventricle and aqueduct

(Figs. 349, 350). Between it and the red nucleus lies the interstitial nucleus among the scattered fascicles representing the rostral end of the medial longitudinal fasciculus. The latter nucleus begins at a slightly lower level and extends downward a little farther than the nucleus of Darkschewitsch (Ingram and Ranson, 1935).

Frontal sections through the cerebrum, stained by the Pal-Weigert method, have been reproduced from Jelgersma's atlas. These illustrations will be found useful

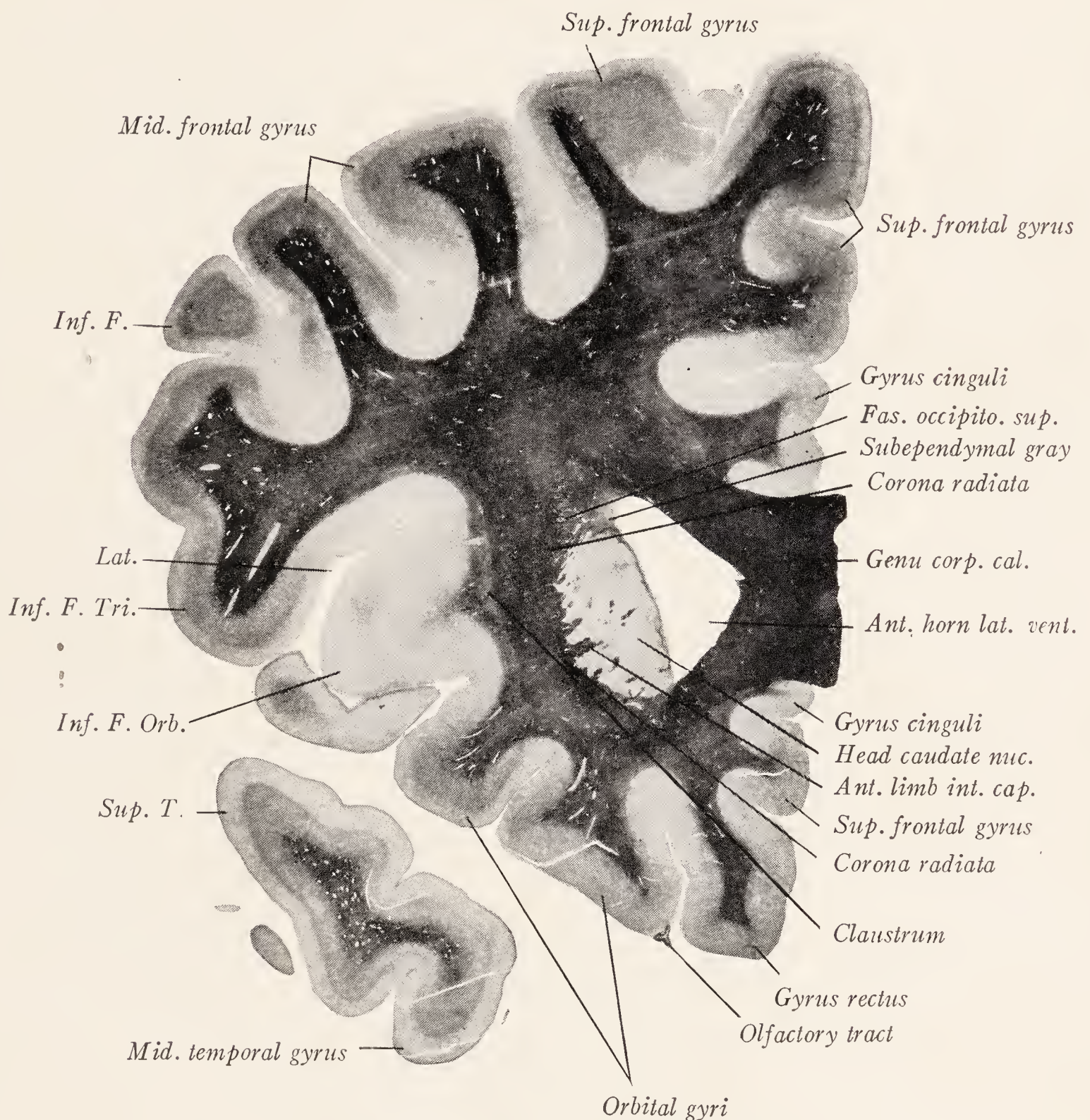

Fig. 351.—(From "Atlas Anatomicum Cerebri Humani," by Prof. Dr. G. Jelgersma, Published by Messrs. Scheltema & Holkema; N. V. Amsterdam, Holland.)

in the study of gross sections through the cerebral hemisphere as well as in the study of stained preparations. Before the sections were made the brain stem had been cut away through the rostral end of the mesencephalon.

Fig. 351 represents a frontal section of the cerebral hemisphere passing *through the genu of the corpus callosum*. The transversely directed fibers of the genu extend lateralward into the radiation of the corpus callosum, which here is split into two parts that diverge to form the roof and floor of the anterior horn of the lateral ventricle. A

little further rostrally these two limbs approach each other and meet where the callosal fibers enclose the end of the ventricle.

In the lateral wall of the ventricle is the head of the *caudate nucleus* which contains near its lateral margin some transversely cut bundles of fibers belonging to the *anterior limb of the internal capsule*. Laterally these bundles rest against the *corona radiata*. In the plane of this section and in others slightly more posterior, the hori-

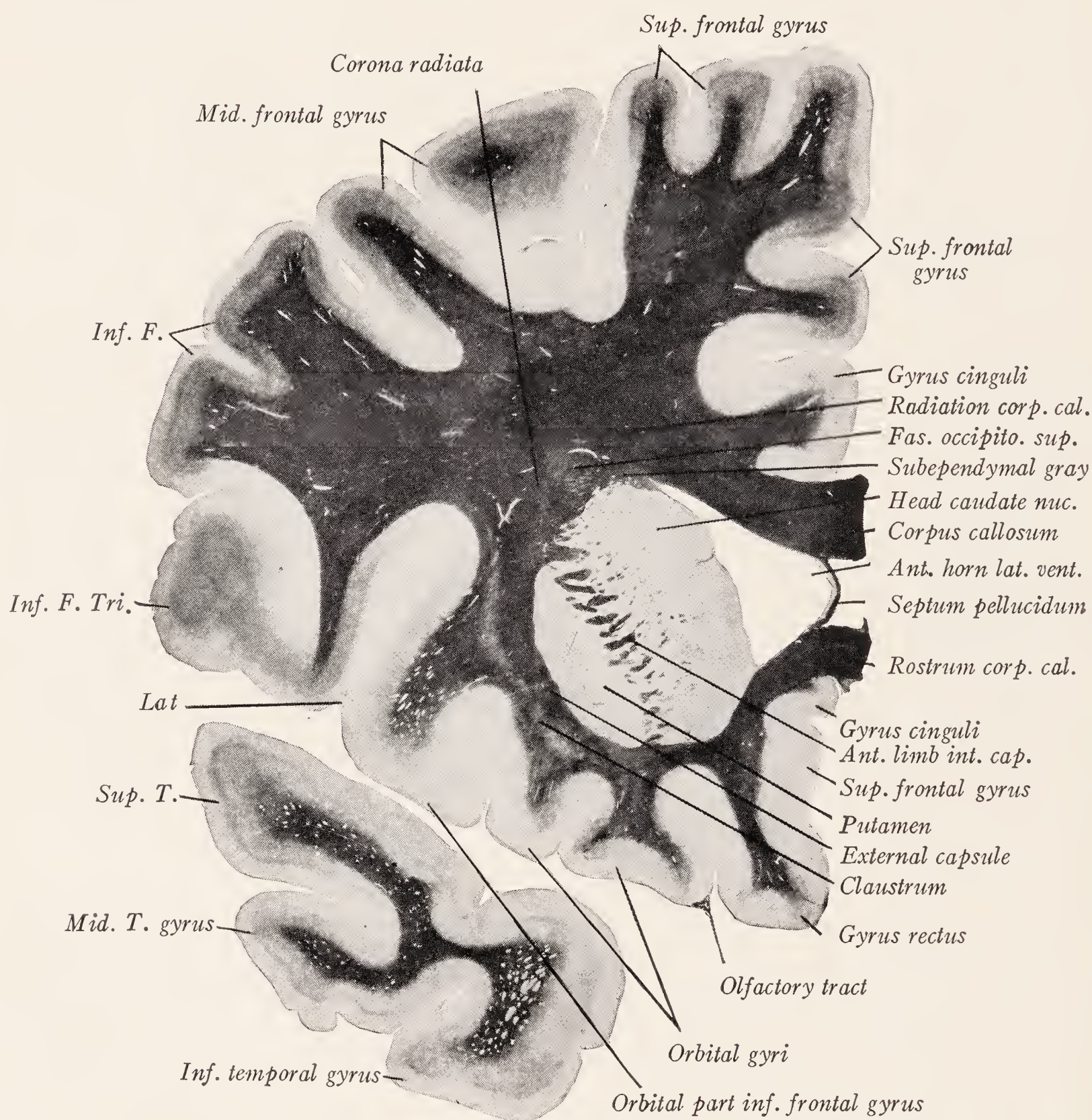

Fig. 352.—(From "Atlas Anatomicum Cerebri Humani," by Prof. Dr. G. Jaspersma, Published by Messrs. Scheltema & Holkema; N. V. Amsterdam, Holland.)

izontally coursing fiber bundles of the anterior limb of the internal capsule, which in Fig. 352 separate the caudate nucleus from the putamen, become incorporated in that portion of the corona radiata which is directed forward into the frontal lobe. The horizontal section represented in Fig. 318 illustrates how the anterior limb of the internal capsule, composed of horizontally coursing fibers, merges with the corona radiata rostral to the lentiform nucleus. A comparison of these two sections cut in

planes approximately at right angles to each other makes it evident that that represented in Fig. 351 passes through the head of the caudate nucleus and the corona radiata rostral to the lentiform nucleus.

The *subependymal gray matter*, which forms a fairly thick layer covering the anterior end of the lateral ventricle and separates the ependyma from the radiation of

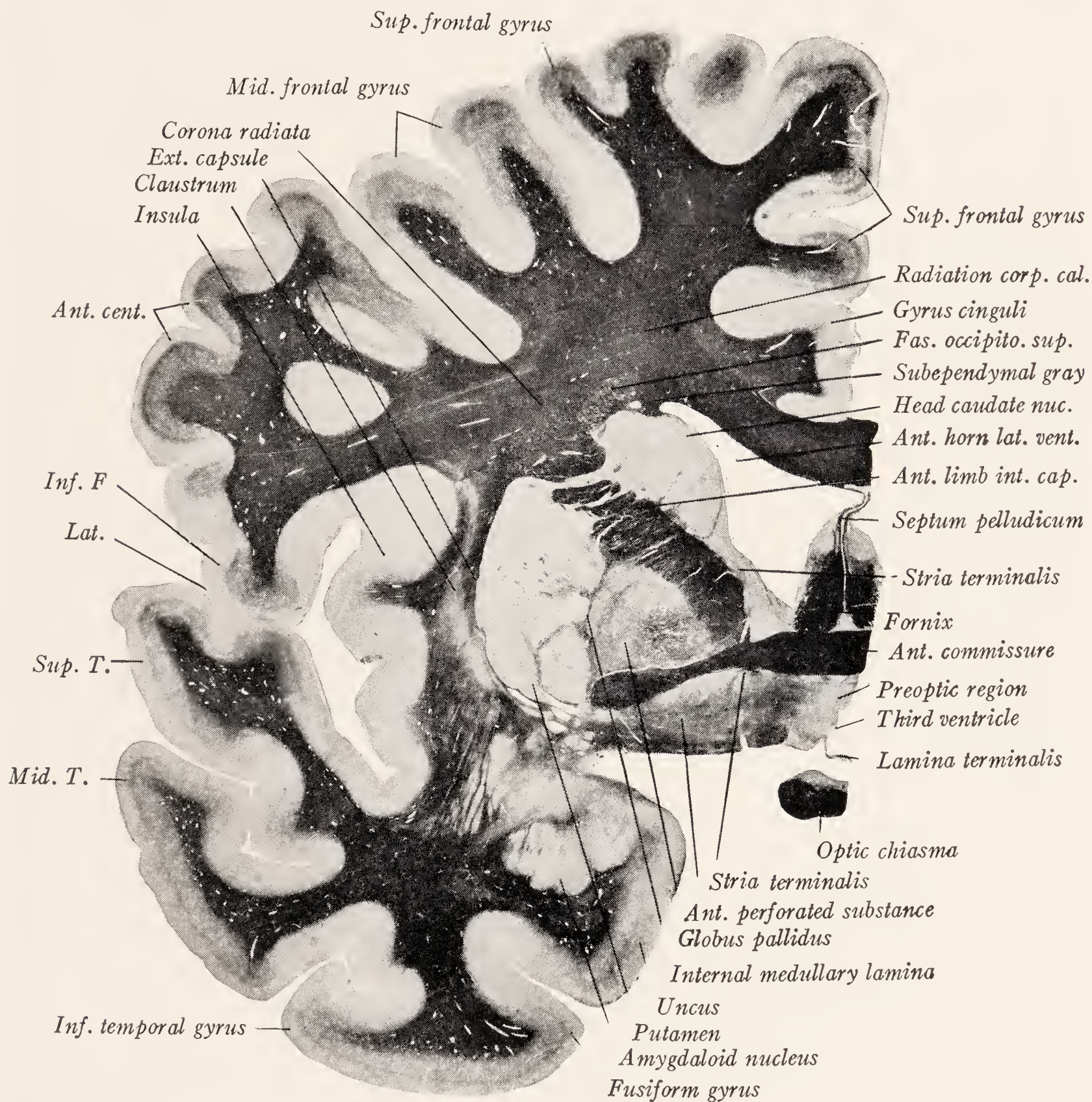

Fig. 353.—(From "Atlas Anatomicum Cerebri Humani," by Prof. Dr. G. Jelgersma, Published by Messrs. Scheltema & Holkema; N. V. Amsterdam, Holland.)

the corpus callosum, is reduced in amount at the level of this section. But it is continued toward the occiput in this and succeeding sections as a column of gray matter along the dorsal border of the caudate nucleus. It is deeply stained in Weigert preparations because it contains large numbers of myelinated fibers, many of which are derived from the fasciculus occipitofrontalis superior (Fas. occipito. sup.) which lies just lateral to it.

In the isolated tip of the temporal lobe is seen the superior temporal gyrus (Sup. T.). Above the level of the lateral fissure (Lat.), the inferior frontal gyrus (Inf. F.) is subdivided into the triangular (Inf. F. Tri.) and orbital portions (Inf. F. Orb.).

Fig. 352 represents a frontal section of the cerebral hemisphere cutting *through the rostrum of the corpus callosum*. The transversely directed fibers of the rostrum turn ventrally into the white matter overlying the orbital gyri. Between the rostrum and the body or trunk of the corpus callosum is stretched the septum pellucidum, one lamina of which has been largely torn away in this section. The radiation formed within the white center of the hemisphere by the transversely directed fibers of the corpus callosum intersects the corona radiata, the fibers of the two systems crossing and to some extent mingling. The corpus callosum can be followed back through the series of sections to the splenium in *Fig. 362*.

The head of the *caudate nucleus* is larger than in the preceding section and it is incompletely separated from the putamen by transversely cut bundles of fibers belonging to the anterior limb of the internal capsule. In this section the *putamen* rests upon the external capsule, which along with the claustrum separates it from the orbital gyri and the orbital portion of the inferior frontal gyrus. Between the plane of this section and the next the putamen and caudate nucleus fuse together beneath the anterior limb of the internal capsule and the combined nuclei come into contact with the anterior perforated substance (*Figs. 88 and 186*).

As the *anterior limb of the internal capsule* is followed backward through the sections it becomes thicker (*Figs. 353–355*). It intervenes between the caudate and lentiform nuclei and consists of fibers which are directed forward and upward (*Fig. 88*). The lowest bundles are cut transversely in *Fig. 352* and enter the corona radiata in *Fig. 351*. The remaining bundles are directed obliquely upward into the corona. The lenticulothalamic part of the *posterior limb* (*Figs. 356–359*) intervenes between the thalamus and lentiform nucleus and appears as a direct continuation of the basis pedunculi (*Fig. 358*). It is composed of fibers which course nearly vertically upward (*Fig. 88*). The retrolenticular part is molded upon the posterior part of the thalamus and its fibers are directed toward the occiput and somewhat laterad into the occipital portion of the corona radiata (*Figs. 88, 360, 361*). The sublenticular part of the posterior limb of the internal capsule is directed lateralward into the temporal lobe ventral to the posterior end of the lentiform nucleus (*Figs. 194 and 359*). It helps to form the roof of the inferior horn of the lateral ventricle.

The section represented in *Fig. 353* passes *through the anterior commissure*, where this crosses the midline and extends laterad beneath to the anterior limb of the internal capsule (*Figs. 88, 195*) and between the lentiform nucleus and the substantia perforata anterior. As it passes under the internal capsule it is bent somewhat downward. It then curves slightly toward the occiput as it passes under the lentiform nucleus and is directed into the white matter of the temporal lobe (*Figs. 315, 354–356*). In man the portion of the anterior commissure which unites the two olfactory bulbs is very inconspicuous and is not shown in this series of photographs.

The columns of the *fornix* are imbedded in the ventral margins of the septal laminae (*Fig. 353*). From this position the fornix can be followed at first dorsally and then toward the occiput maintaining the same relation to the septum pellucidum (*Figs. 354–359*). It is separated from the thalamus by the interventricular foramen (*Fig. 355*) and the chorioidal fissure (*Figs. 205, 356–359*). The sections show clearly

that the body of the fornix is composed of two lateral halves, which are continuous rostrally with the columns and toward the occiput with the crura which in turn are continuous with the fimbria of the fornix. Each lateral half has at first a somewhat rounded outline but becomes progressively more triangular as it is followed toward its junction with the crus. The crura and hippocampal commissure are not shown in

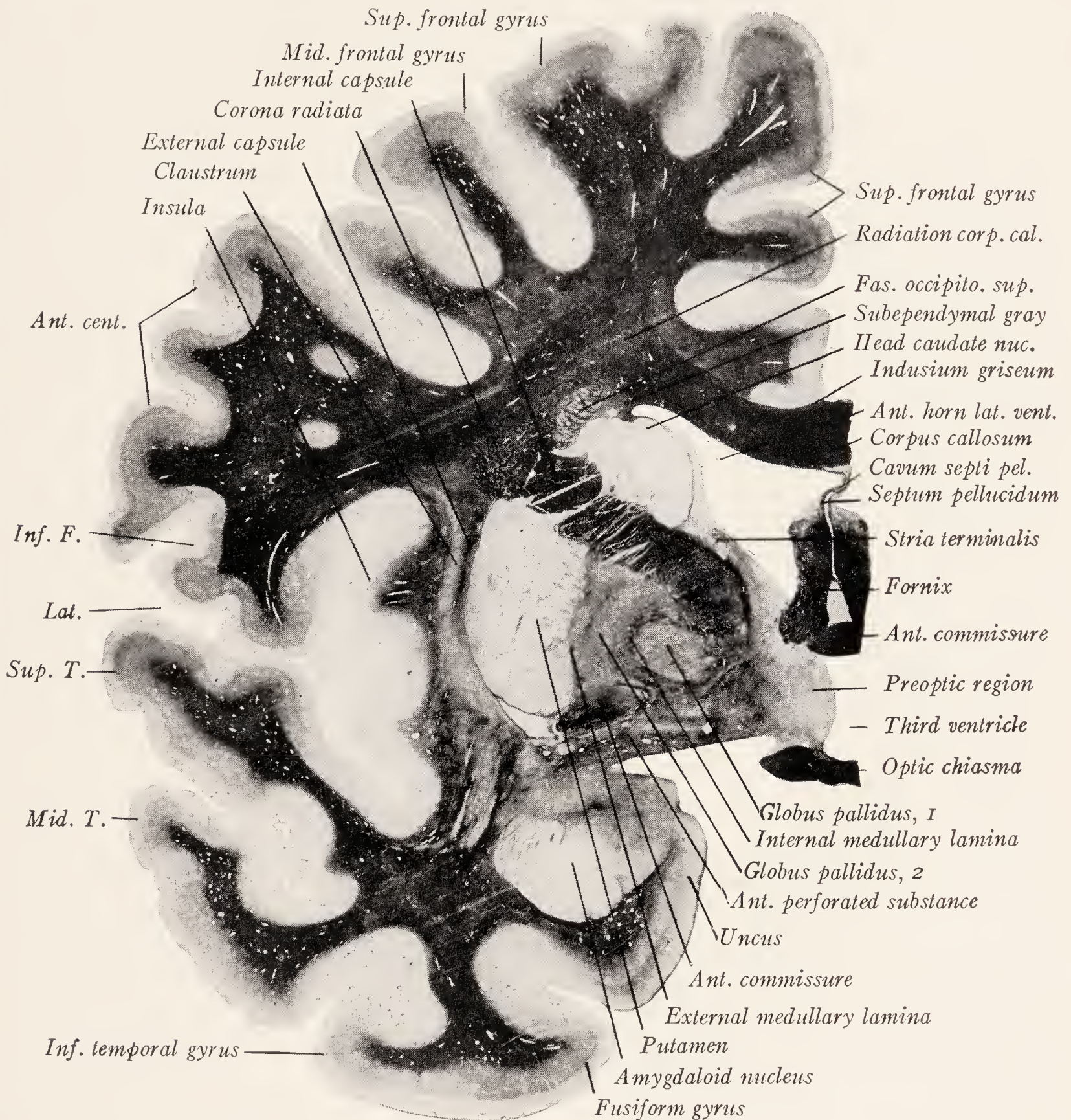

Fig. 354.—(From "Atlas Anatomicum Cerebri Humani," by Prof. Dr. G. Jaspersma, Published by Messrs. Scheltema & Holkema; N. V. Amsterdam, Holland.)

this series of plates since they are present in the sections between those represented by Figs. 361 and 362. In Fig. 205 the crus can be traced into the fimbria which lies along the dorsomedial side of the hippocampus (Figs. 359–361). The fimbria is continuous laterally with the alveus of the hippocampus and is bent sharply on itself so that its free margin, to which the chorioidal plexus is attached, is also directed laterally

(Fig. 360). The chorioid fissure is closed by the chorioid plexus which is attached on the one hand to the fimbria of the hippocampus and on the other to the stria terminalis in the roof of the inferior horn of the lateral ventricle.

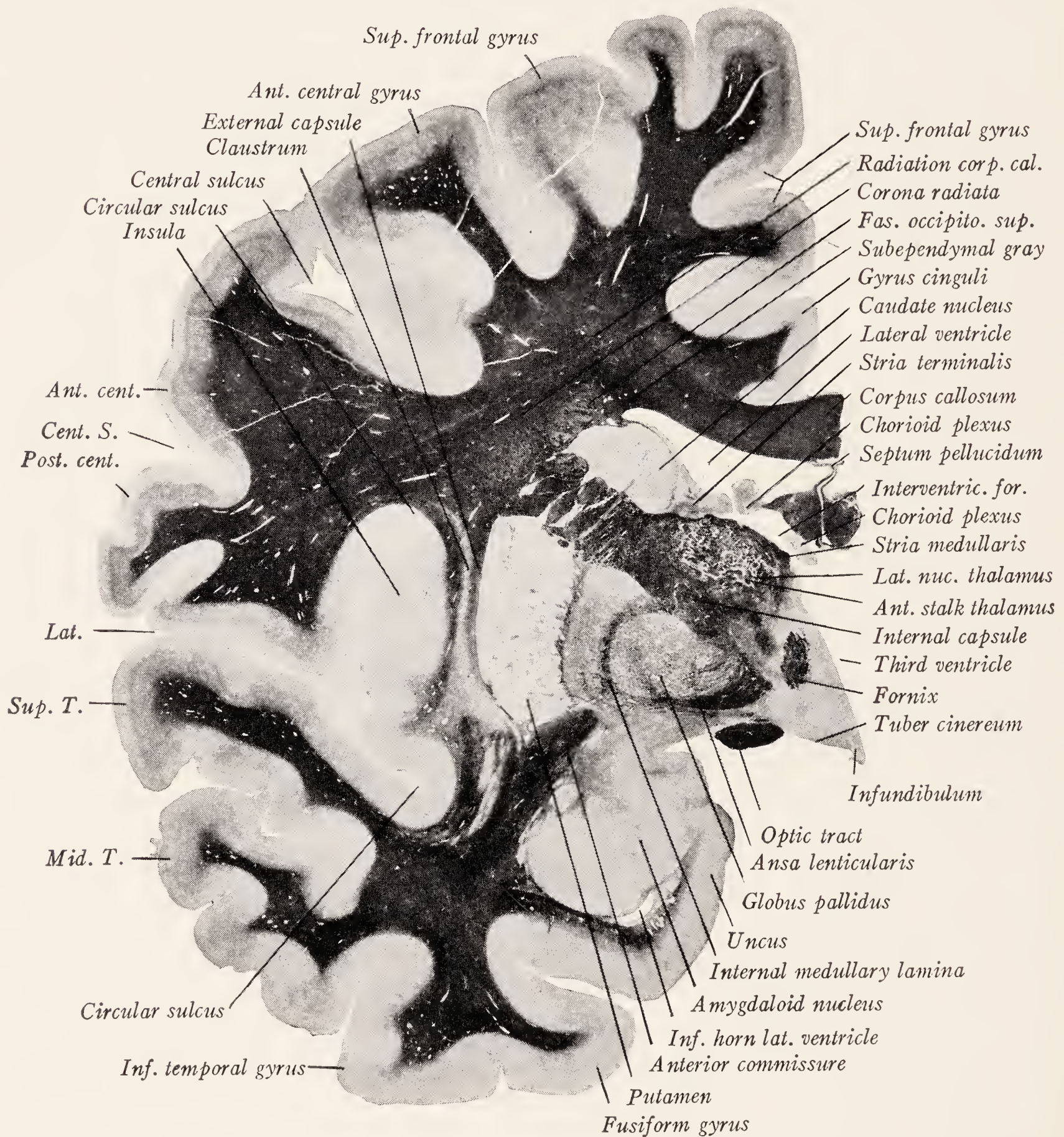

Fig. 355.—(From "Atlas Anatomicum Cerebri Humani," by Prof. Dr. G. Jelgersma, Published by Messrs. Scheltema & Holkema; N. V. Amsterdam, Holland.)

The rostral margin of the *optic chiasma* is included in the section represented in Fig. 353 as is also the lamina terminalis. The part of the third ventricle included in this and the next figure lies between the optic chiasma and the anterior commissure and represents the unevaginated part of the original telencephalic cavity. From the lateral margin of the chiasma the *optic tract* can be traced laterally and toward the

occiput in the sulcus forming the lateral boundary of the hypothalamus (Fig. 355) and then along the side of the upper end of the basis pedunculi to the lateral geniculate body (Figs. 356–360).

Fig. 354 represents a section which passes *through the optic chiasma* and the posterior border of the anterior commissure.

The *caudate nucleus* lies on the medial side of the internal capsule in the angle formed by the intersection of the corona radiata and the radiation of the corpus callosum, from which intersection it is separated by the fasciculus occipitofrontalis superior and the subependymal gray matter. The head of the nucleus enters into the formation of the lateral wall and floor of the anterior horn of the lateral ventricle (Figs. 178, 351–355). It decreases rapidly in size as it is followed toward the occiput and becomes drawn out into a long slender curved tail, which forms the lateral part of the sloping floor of the central part of the lateral ventricle (Figs. 356–361) and curves downward into the roof of the inferior horn (Figs. 360, 361). Here it becomes so small that it can not be distinguished in some of the photographs (Fig. 358, 359), but, nevertheless, it is continued forward in the roof of the ventricle to become continuous with the amygdaloid nucleus (Figs. 353–355).

The *amygdaloid nucleus* is a much larger mass than Fig. 185 would indicate. It lies upon the dorsal surface of the uncus (Figs. 353–355), forms the roof of the anterior extremity of the inferior horn of the lateral ventricle (Fig. 355) and extends some little distance in the roof toward the occiput gradually decreasing in size (Fig. 356).

In frontal sections the *lentiform nucleus* has a triangular outline and is differentiated into an outer portion, the putamen, and an inner part, the globus pallidus. The globus pallidus is divided into two segments by an internal medullary lamina and is separated from the putamen by the external medullary lamina (Figs. 354–357). The dorsomedial boundary of the lentiform nucleus is formed by the internal capsule and its ventral surface rests on the anterior commissure (Figs. 353–355), the ansa lenticularis (Fig. 355) and the roof of the inferior horn of the lateral ventricle (Figs. 356–358). The putamen is much larger than the globus pallidus. It extends as a massive structure farther forward (Fig. 352) and as a thin and broken plate it spreads out toward the occiput (Fig. 359). The putamen is separated from the claustrum by the external capsule.

The *claustrum* is a thin plate of gray matter intervening between the external capsule and the white matter subjacent to the insular gyri. Its extent from before backward and from above downward corresponds quite accurately with that of the putamen.

Fig. 355 reproduces a frontal section through the cerebral hemisphere in a plane passing *through the anterior end of the thalamus*. The *insula* lies at the bottom of the lateral fissure and is closely related to the putamen from which it is separated by the claustrum and external capsule. The frontal, temporal and parietal lobes project farther lateralward, forming the boundaries of the lateral fissure and overhanging the insula. The overhanging portions of these lobes form the opercula which have been cut away in Fig. 169. The temporal operculum (Figs. 353–357) is separated by the deep lateral fissure from the frontal operculum (Figs. 353, 354) and from the parietal operculum (Figs. 355–359). At its bottom this fissure spreads out like a saucer, separating the opercula from the insula, and becomes continuous around the margins of the insula with the circular sulcus.

The *upper surface of the temporal lobe* also lies buried in the lateral fissure but can be exposed along with the insula by dissecting away the frontal and parietal lobes (Fig. 174). Upon this surface there can then be seen the anterior transverse temporal

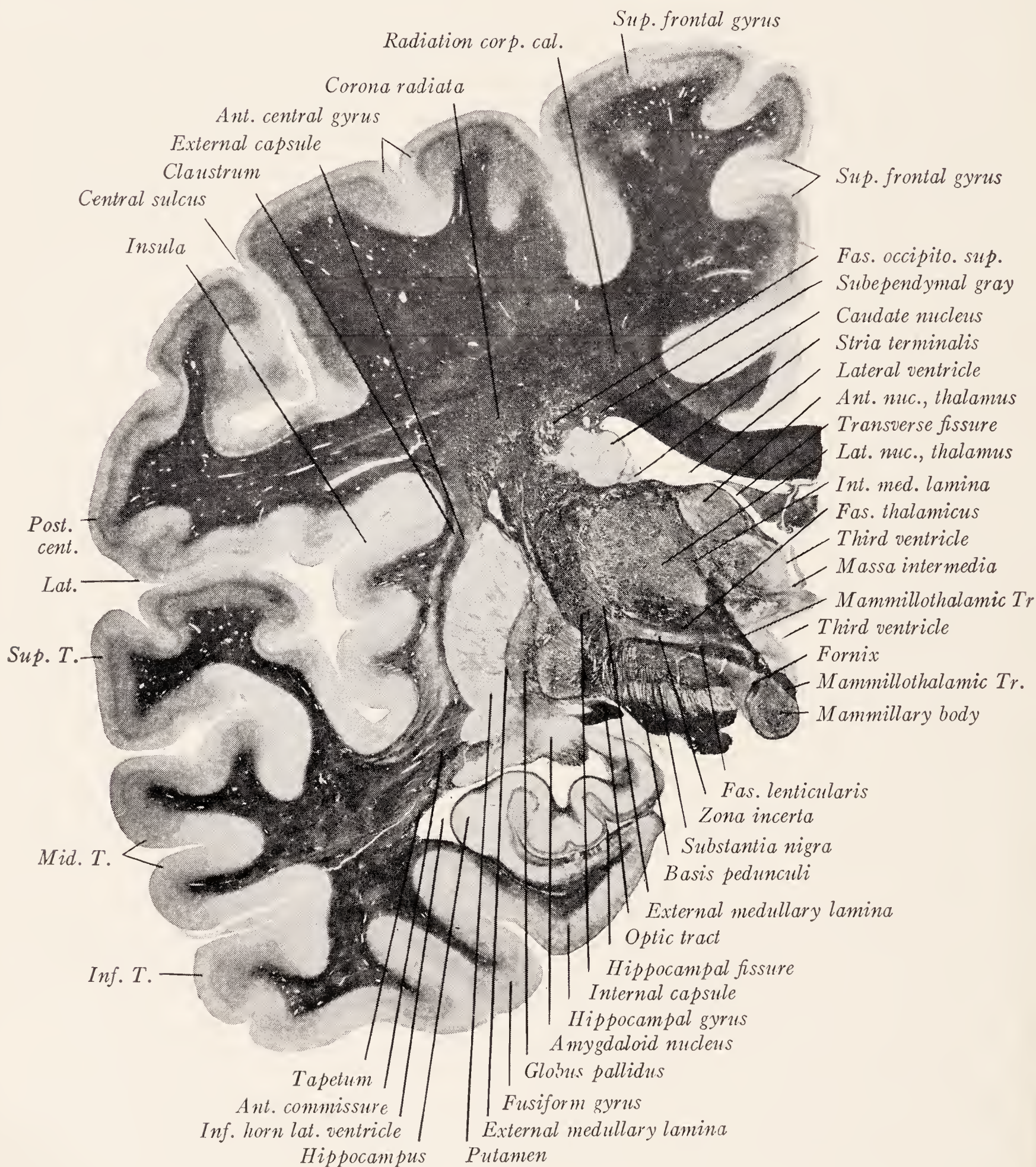

Fig. 356.—(From "Atlas Anatomicum Cerebri Humani," by Prof. Dr. G. Jelgersma, Published by Messrs. Scheltema & Holkema; N. V. Amsterdam, Holland.)

gyrus. It is continuous with the auditory receptive cortex at the junction of the superior and lateral surfaces of the temporal lobe (Figs. 220, 355) and from this point it extends obliquely backward and medialward in the depth of the lateral fissure (Figs.

174, 356–359). The cortex which covers it forms a part of the auditory receptive center.

Fig. 356 represents a frontal section of the cerebral hemisphere cut in a plane passing *through the mammillary body*. The *dorsal thalamus* is divided into three parts: anterior, medial, and lateral. These subdivisions are incompletely separated by an internal medullary lamina. The massa intermedia joins the right and left sides together across the third ventricle. The anterior, medial and lateral subdivisions can be distinguished in Figs. 356–360. The lateral division shows in *Fig. 359* a further subdivision, revealing the centrum medianum and the nucleus semilunaris. The posterior end of the lateral nucleus is known as the pulvinar (*Fig. 361*).

In the *external medullary lamina* and between this and the internal capsule is the lateral reticular nucleus, which forms a curved plate continuous below with the zona incerta (*Fig. 309, 356*). The external medullary lamina can be followed through the series toward the occiput. In *Fig. 360* its inferior margin is continuous with the lateral zone of Wernicke. At the anterior end of the thalamus fibers destined for the *anterior thalamic radiation* or anterior stalk of the thalamus run forward in heavy bundles through the anterior end of the lateral nucleus to enter the internal capsule (*Fig. 355*).

The *hypothalamus*, exclusive of the so-called *pars optica hypothalami*, lies in the interpeduncular fossa behind the optic chiasma (*Fig. 82*). The section represented in *Fig. 355* cuts through the tuber cinereum and the infundibulum and that shown in *Fig. 356* through the mammillary bodies. The column of the fornix having descended behind the anterior commissure (*Fig. 354*) runs downward and backward through the hypothalamus (*Fig. 355*) to reach the lateral side of the mammillary body (*Fig. 356*). From the mammillary body the mammillothalamic tract runs upward to the anterior division of the thalamus (*Figs. 205, 356*).

The *subthalamus* is interposed between the dorsal thalamus and basis pedunculi. Within it are included the rostral extremities of the red nucleus and substantia nigra (*Figs. 358, 359*) and also the subthalamic nucleus of Luys (*Fig. 357*) and the zona incerta (*Fig. 356*). Between the two latter the fasciculus lenticularis runs medialward to enter the field H of Forel (*Figs. 309, 356*). The fibers of this fasciculus come from the globus pallidus, passing more or less transversely through the internal capsule.

The *red nucleus* projects upward into the subthalamus where it is surrounded by a thick capsule from the side of which there extends lateralward the tegmental radiation (*Figs. 306, 358, 359*). The rostral end of this capsule is known as the field H of Forel (*Fig. 357*). It contains fibers running from the brachium conjunctivum and red nucleus to the thalamus and others from the globus pallidus to the red nucleus and substantia nigra. From it there extend lateralward the fasciculus thalamicus or field H₁ of Forel and the fasciculus lenticularis or field H₂ of Forel (*Figs. 309, 356, 357*).

Fig. 357 represents a frontal section of the cerebral hemisphere passing *through the cerebral peduncle behind the mammillary body*. Descriptions of the structures illustrated are given in connection with the other plates of this series.

Fig. 358 represents a section passing *through the rostral end of the red nucleus*. The *third ventricle*, only one lateral half of which is represented, is here bounded laterally by the thalamus and ventrally by the subthalamus. Its membranous roof, which has been torn away, was attached along the tænia thalami to the stria medullaris thalami. Farther forward in a section passing through the mammillary body (*Fig. 356*) the massa

intermedia forms a bridge of gray matter across the ventricle and joins the two lateral halves of the thalamus together. Below it the cavity is bounded literally by the subthalamus and hypothalamus. In the plane of the interventricular foramen (Fig.

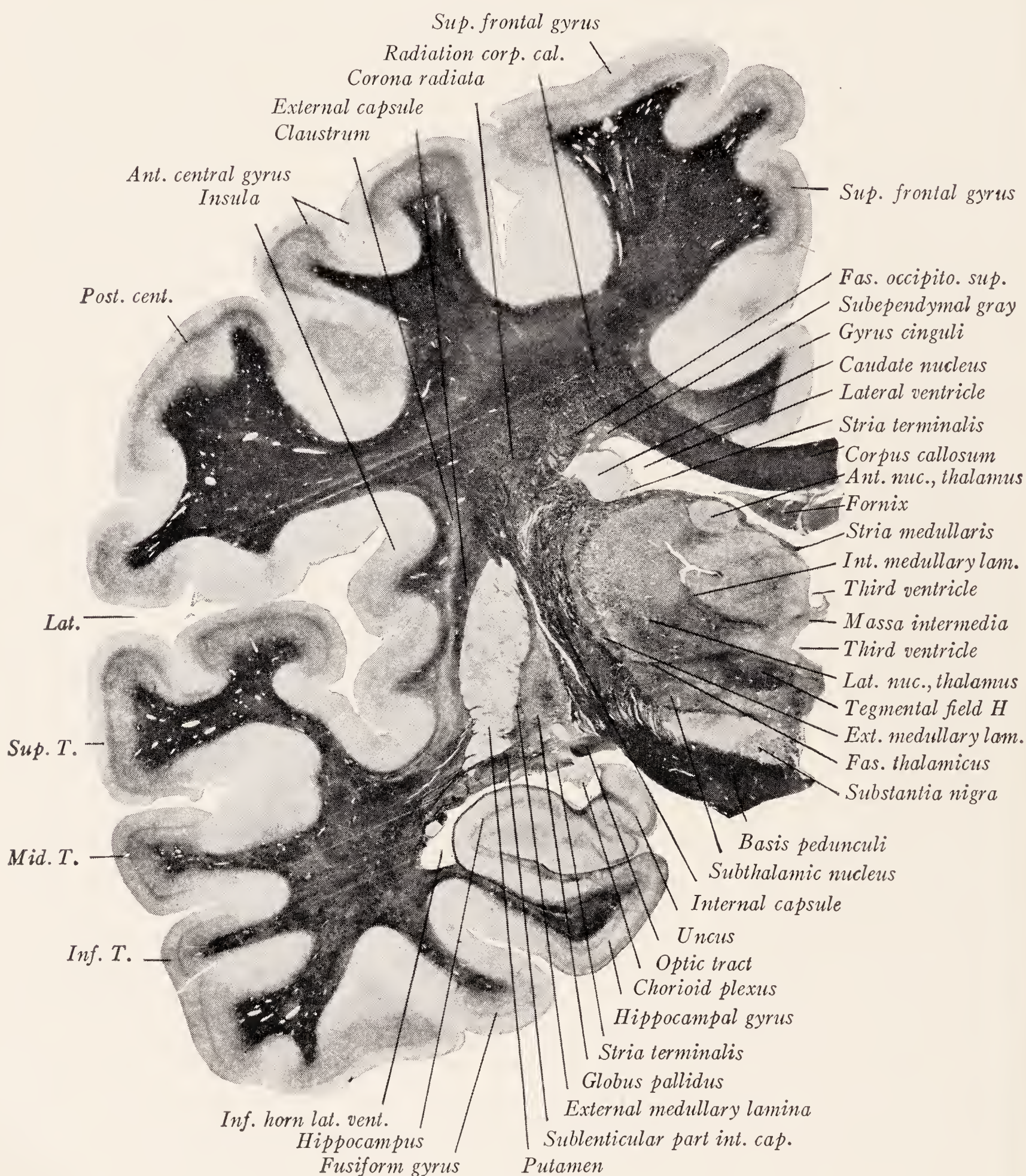

Fig. 357.—(From "Atlas Anatomicum Cerebri Humani," by Prof. Dr. G. Jelgersma, Published by Messrs. Scheltema & Holkema; N. V. Amsterdam, Holland.)

355) the ventricle is a deep and rather narrow cleft with lateral boundaries formed chiefly by the hypothalamus. In a section passing through the optic chiasma and the posterior border of the anterior commissure the ventricle is bounded above and below

by these structures and is reduced in height (Fig. 354). The gray matter forming its lateral wall at this point belongs to the telencephalon and differs functionally from the hypothalamus. It has been called the preoptic region. The cavity of the

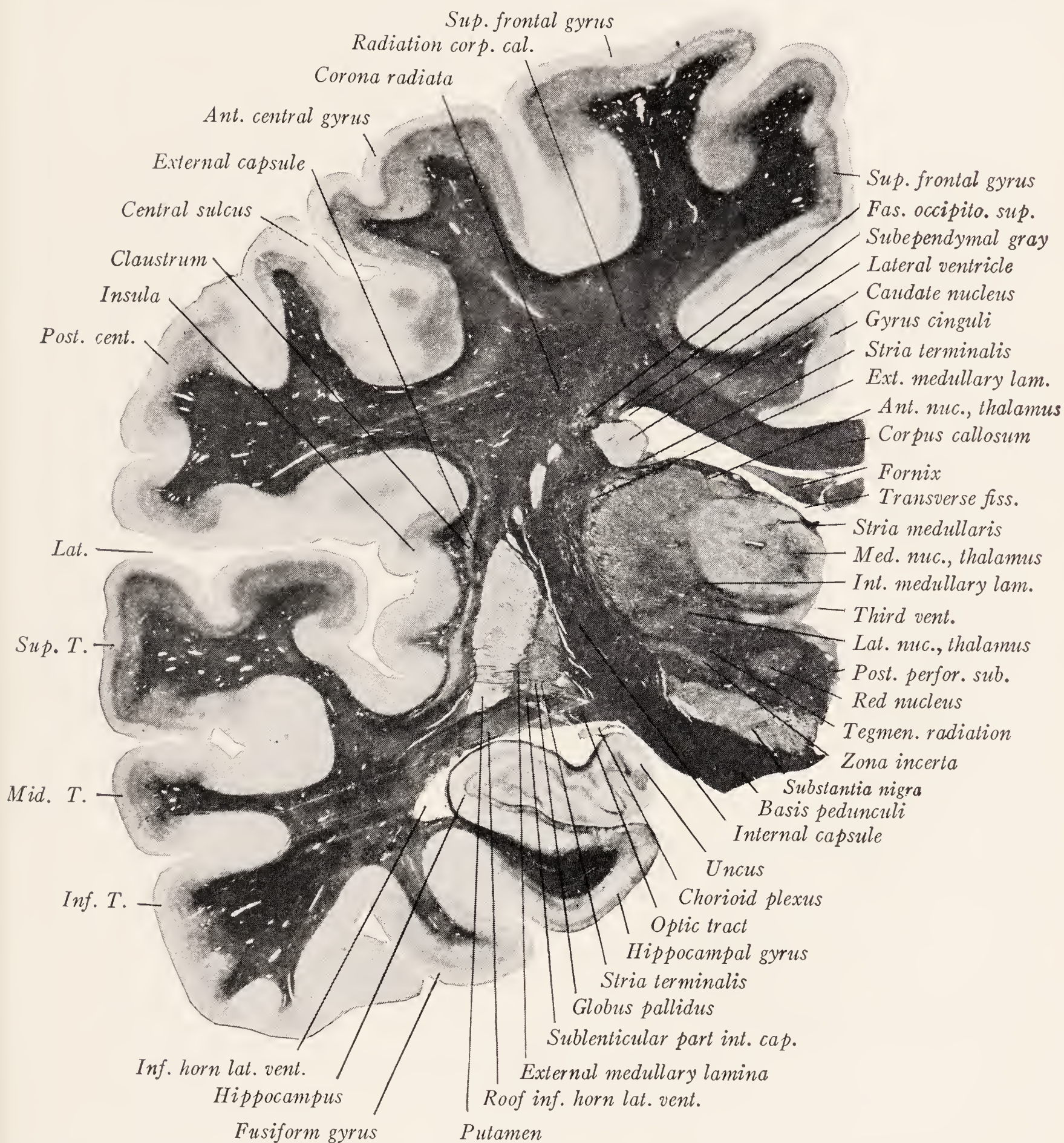

Fig. 358.—(From "Atlas Anatomicum Cerebri Humani," by Prof. Dr. G. Jelgersma, Published by Messrs. Scheltema & Holkema; N. V. Amsterdam, Holland.)

ventricle extends forward under the anterior commissure (Fig. 353) and forms the optic recess.

When, on the other hand, the third ventricle is followed toward the occiput, it becomes less deep as the striæ medullares approach closer to the floor. In the plane represented by Fig. 360 the stria medullaris is approached by the fasciculus retroflexus

and both enter the habenular ganglion between the frontal planes represented by this and the next succeeding figure. The caudal border of this ganglion can be seen in Fig. 361 as can also the caudal border of the posterior commissure, which is separated by a fissure from the commissure of the superior colliculus.

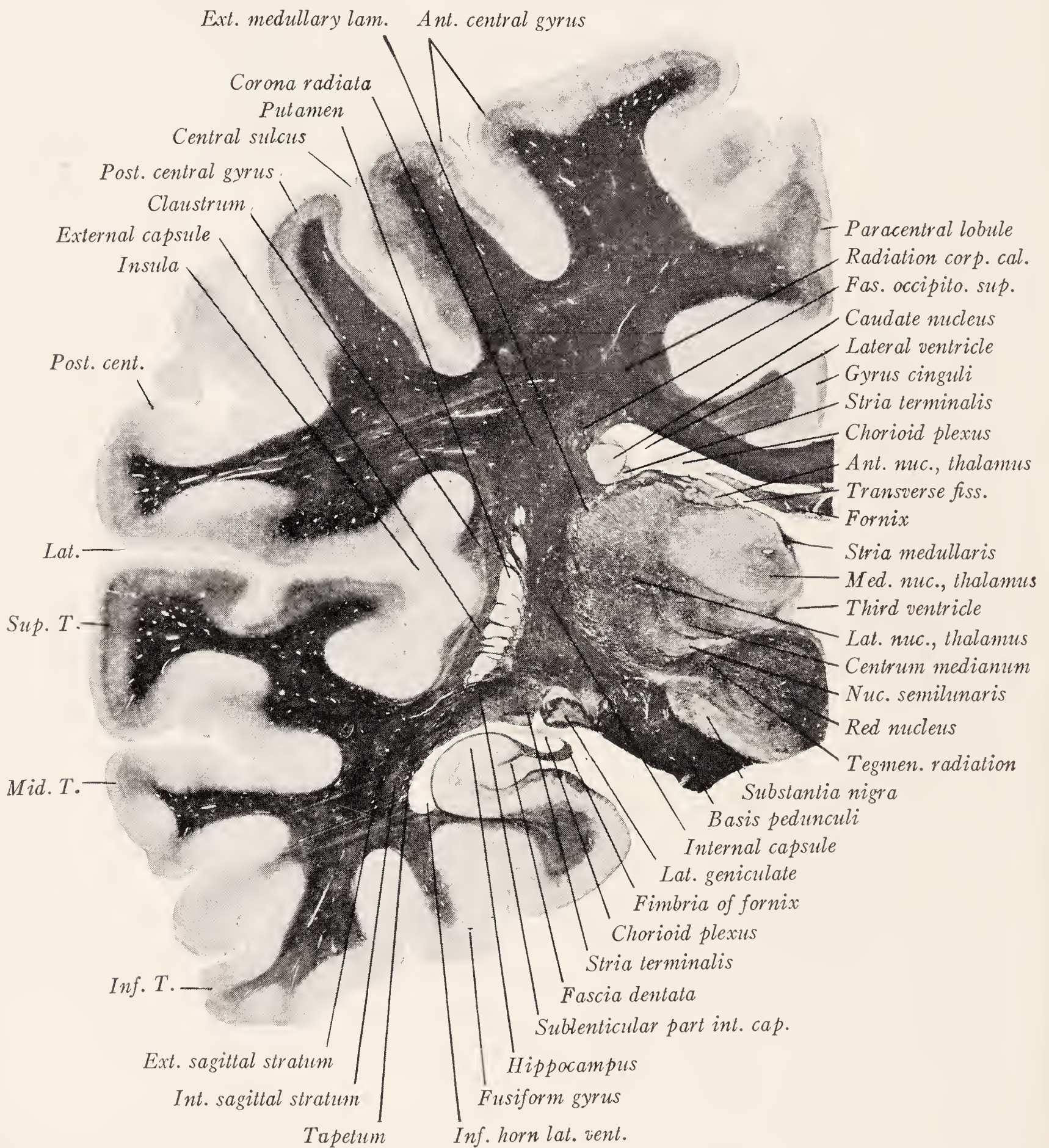

Fig. 359.—(From "Atlas Anatomicum Cerebri Humani," by Prof. Dr. G. Jelgersma, Published by Messrs. Scheltema & Holkema; N. V. Amsterdam, Holland.)

The frontal section represented in Fig. 359 was cut in approximately the same plane as Fig. 159B, from one lateral half of the cerebrum after the hindbrain and much of the midbrain had been removed by a section through the mesencephalon.

The posterior end of the putamen has become a flat plate; and, as it is followed

farther toward the occiput, it becomes broken up into a series of small gray islands (Figs. 360, 361). The lateral surface of the lentiform nucleus is covered by the external capsule, the dorsal border of which fuses with the internal capsule along the line where this merges with the corona radiata. *The external and internal capsules taken together*

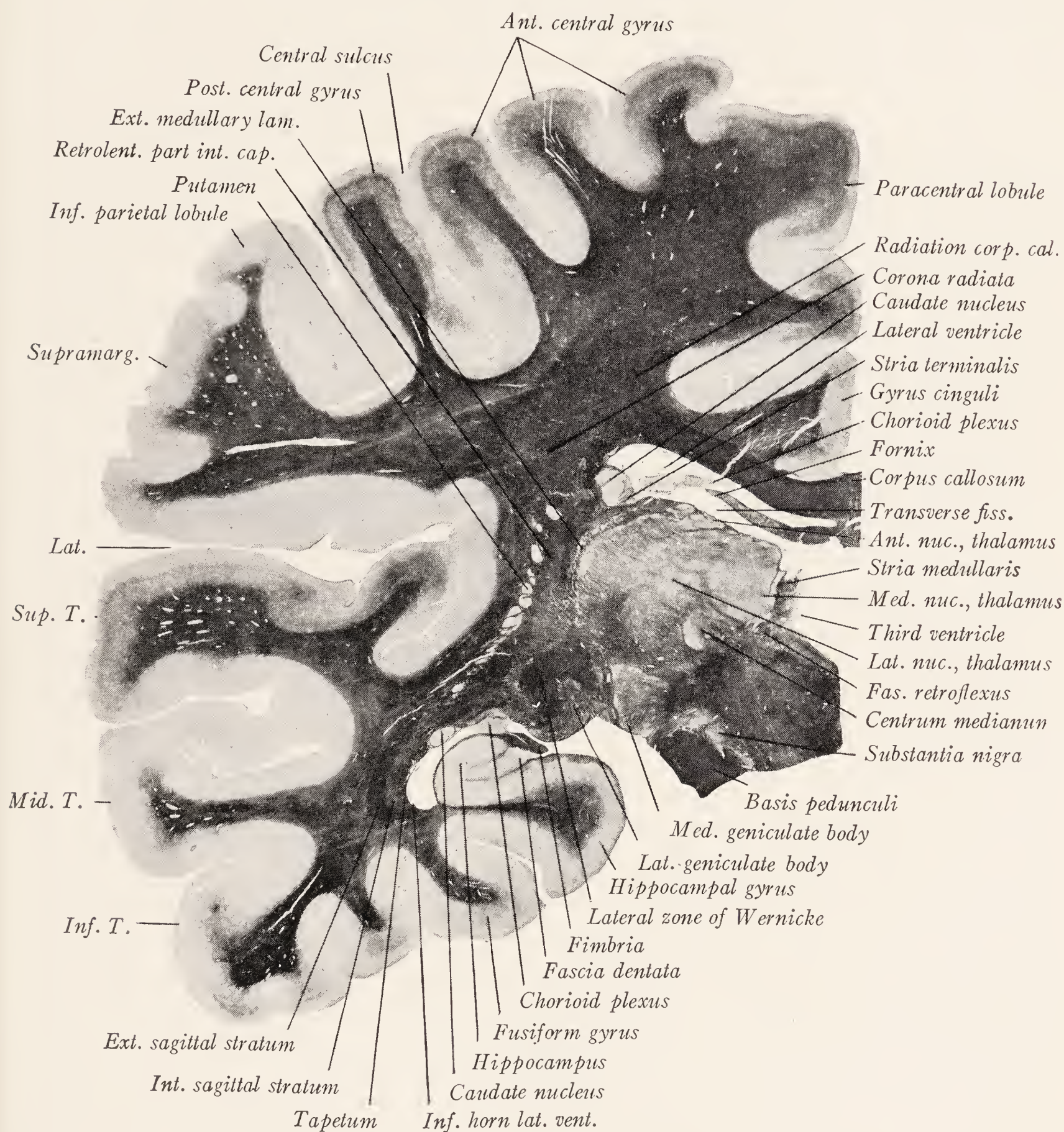

Fig. 360.—(From "Atlas Anatomicum Cerebri Humani," by Prof. Dr. G. Jelgersma, Published by Messrs. Scheltema & Holkema; N. V. Amsterdam, Holland.)

form a white investment for the lentiform nucleus, which is incomplete on the ventral side between the planes represented by Figs. 353 and 358. Here this nucleus is separated from the inferior horn of the lateral ventricle by such structures as the sublenticular part of the internal capsule and stria terminalis and from the anterior perforated substance by the anterior commissure.

The central sulcus and the anterior and posterior central gyri are cut obliquely in these frontal sections. The gyri of the temporal lobe, cut transversely, present a typical appearance and in order from above downward and medialward are the superior, middle, and inferior temporal, fusiform and hippocampal gyri (Fig. 360). Somewhat farther anteriorly the uncus is also seen. It is separated from the hippocampal gyrus by the rostral end of the hippocampal fissure (Fig. 357). Still farther anteriorly the uncus replaces the hippocampal gyrus and is closely related to the amygdaloid nucleus (Fig. 355).

Fig. 360 represents a section passing *through the geniculate bodies*. These lie ventral to the thalamus and lateral to the zone of transition between the midbrain and thalamus. The *medial geniculate body* is surrounded on three sides by the mesencephalon, thalamus and the lateral geniculate body. Its ventral surface projects as a slight eminence upon the basal surface of the brain. The *lateral geniculate body* consists of a series of superimposed curved lamellæ. It lies ventral to the retrolenticular part of the internal capsule. On its dorsal surface is a thick curved band of deeply stained fibers, the lateral zone of Wernicke, which is continuous dorsally and toward the occiput with the external medullary lamina of the thalamus (Figs. 300, 318). It is composed of fibers from the optic nerve and of others arising in the lateral geniculate body and belonging to the geniculocalcarine fasciculus.

The fibers of the *geniculocalcarine* fasciculus arise in the lateral geniculate body, curve forward and lateralward in the roof of the inferior horn of the lateral ventricle and after completing their U-shaped bend, lie lateral to the inferior horn of the lateral ventricle in the external sagittal stratum of the temporal lobe (Figs. 162, 359–362). The *internal and external sagittal strata* are massive bundles of parallel anteroposteriorly directed fibers. The more internal of the two has been incorrectly called the optic radiation and the more external, which includes the geniculocalcarine tract, is often designated as the inferior longitudinal fasciculus. These massive plates of horizontally coursing fibers lie in the lateral wall of the inferior and posterior horns of the lateral ventricle.

The section illustrated in *Fig. 361* passes *through the central part of the lateral ventricle*. Here the ventricle has a broad roof formed by the corpus callosum and a floor formed by the fornix, chorioid plexus, thalamus, stria terminalis and tail of the caudate nucleus. The roof and floor meet at an acute angle but farther forward a medial wall formed by the septum pellucidum is interposed (Figs. 356–358). The chorioid plexus is attached above to the sharp edge of the fornix and below to the ependymal covering of the thalamus (*lamina affixa*). The central part of the lateral ventricle becomes continuous with the anterior horn just in front of the interventricular foramen. This foramen lies between the fornix and the anterior end of the thalamus (Fig. 355) and behind the anterior pillars of the fornix. The *anterior horn of the lateral ventricle* (Figs. 351–354) is bounded medially by the septum pellucidum and anterior column of the fornix and by the fibers from the genu and rostrum of the corpus callosum which curve around the end of the ventricle. The roof is formed by the body or trunk of the corpus callosum and the lateral wall by the head of the caudate nucleus.

Traced toward the occiput the central part of the lateral ventricle becomes continuous with the posterior and inferior horns at the *collateral trigone*, an enlarged portion of the ventricle at the point where these two horns diverge (Figs. 181, 362). On its medial side lies the splenium from which the occipital radiation of the corpus callosum

curves backward into the occipital lobe forming a prominent elevation in the medial wall of the ventricle known as the bulb of the posterior horn. The crus of the fornix is shown curving down into the inferior horn and becoming continuous with the fimbria and alveus of the hippocampus. At one point the alveus has been cut through exposing a small part of the dorsal aspect of the hippocampus. The roof of the ventricle here

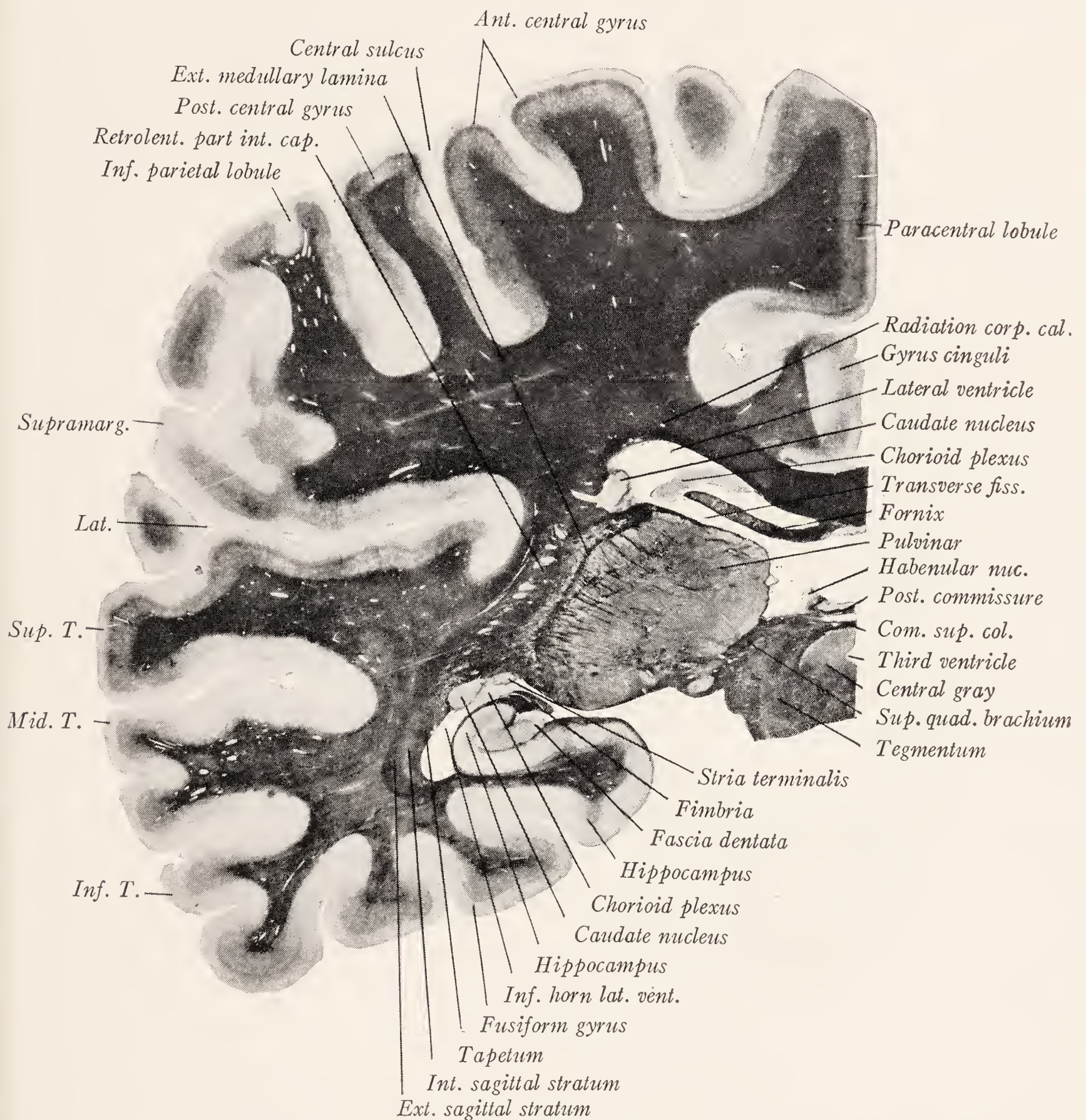

Fig. 361.—(From "Atlas Anatomicum Cerebri Humani," by Prof. Dr. G. Jelgersma, Published by Messrs. Scheltema & Holkema; N. V. Amsterdam, Holland.)

meets the lateral wall in a broad curve and the two walls are formed by fibers from the splenium which arch lateralward and then downward forming the tapetum. The calcar avis lies farther toward the occiput (Fig. 190).

From the trigone the *inferior horn* is continued downward and forward in the temporal lobe (Figs. 355–361). The hippocampus, covered by the alveus to which the

fimbria of the fornix is attached, forms the medial wall and floor of this part of the ventricle. The fascia dentata intervenes between the hippocampal fissure and the line of attachment of the fimbria. In the lateral wall of the posterior part of the inferior horn the internal and external sagittal strata are seen lateral to the tapetum (Fig. 361). Farther anteriorly the roof of the inferior horn is formed by the sublenticular

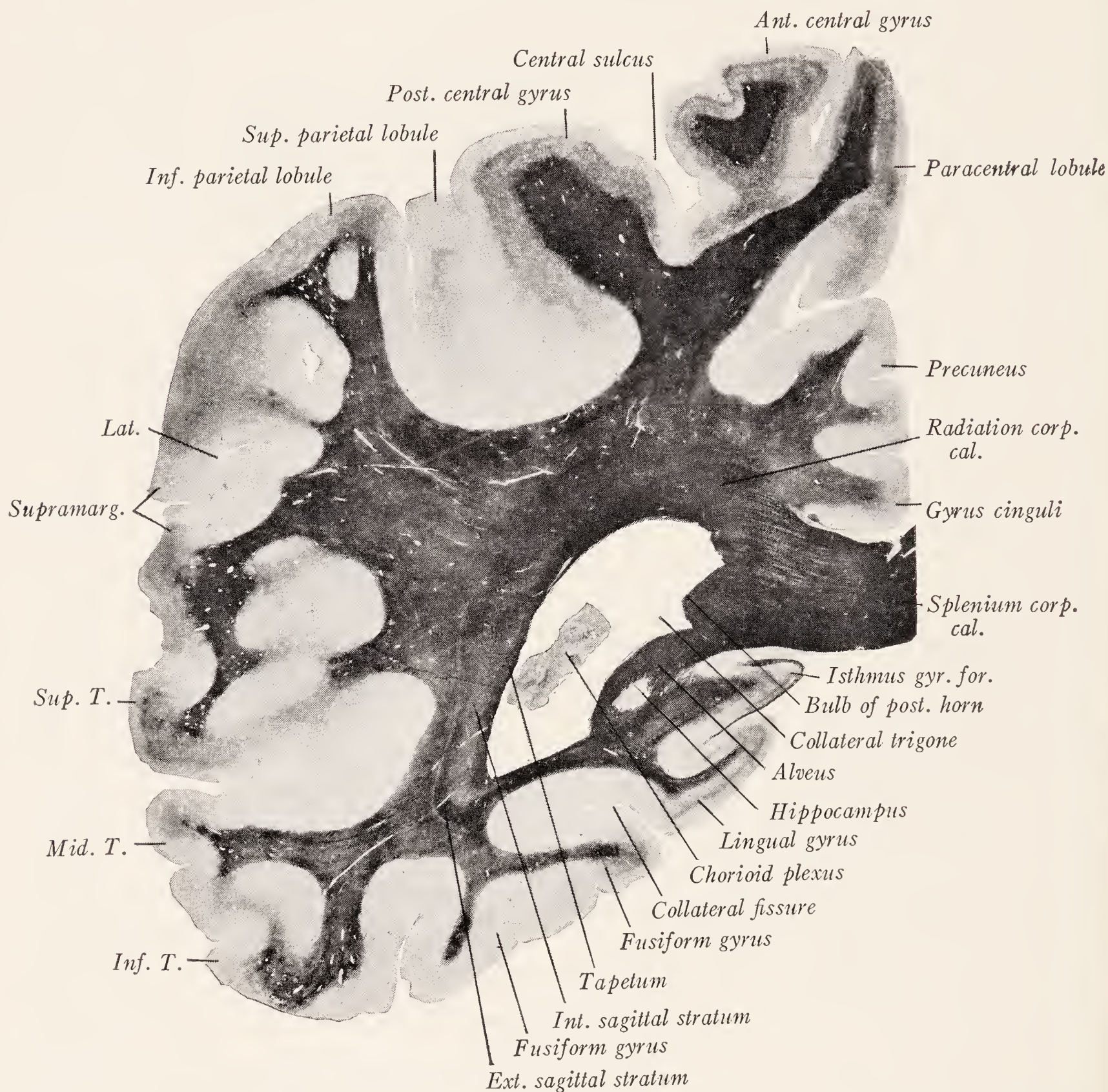

Fig. 362.—(From "Atlas Anatomicum Cerebri Humani," by Prof. Dr. G. Jelgersma, Published by Messrs. Scheltema & Holkema; N. V. Amsterdam, Holland.)

part of the internal capsule (Fig. 359). The tail of the caudate nucleus accompanied by the stria terminalis runs forward in the roof of the inferior horn (Fig. 361). It becomes continuous with the amygdaloid nucleus which lies in the roof of the rostral end of this part of the ventricle (Figs. 355, 356).

Fig. 362 represents a section through the splenium of the corpus callosum. The lingual gyrus makes its appearance medial to the fusiform gyrus and on its dorsal side

is the calcarine fissure. The fasciola cinerea lies just beneath the splenium, and between this and the lingual gyrus is the isthmus of the gyrus fornicatus. The gyrus cinguli lies just above the splenium of the corpus callosum in which position it can be followed forward through the series of sections to the genu around which it bends until it comes to lie ventral to the genu and rostrum.

A LABORATORY OUTLINE OF NEURO-ANATOMY

THE following directions for the study of the gross and microscopic anatomy of the nervous system are intended to aid the student in making the best use of his time and laboratory material. Free use is made of the sheep's brain because it is simpler and more easily understood than the human brain in which the excessive growth of the cerebral hemispheres has obscured other parts of the brain. Certain structures such as the olfactory tracts and centers are better developed in the sheep and the significant subdivisions of the cerebellum are clearly defined-

The outline has been written in such a way that it can be readily adapted by the instructor to meet his own needs. It is assumed that each instructor will furnish his students with a schedule for the laboratory work, showing the number of laboratory periods available and the topics to be covered each period. This will help the student properly to apportion his time and enable the instructor to arrange the order of the laboratory work to his own liking. The paragraphs have been numbered serially in order that in such a schedule they may be referred to by number. It is not necessary that the topics be taken up in their numeric order. And in a course of one hundred hours some of the topics should be omitted altogether. How much should be omitted will depend largely on the amount of drawing required. It is assumed that the instructor will indicate on the laboratory schedule the drawings which he wishes to have made. For this reason we have, for the most part, omitted specific directions for drawings.

METHODS OF BRAIN DISSECTION

Much information concerning the gray masses and fiber tracts of the brain can be obtained by dissection. This should be carried out, for the most part, with blunt instruments. It is rarely necessary to make a cut with a knife. An orangewood manicure stick makes an excellent instrument. It should be rounded to a point at one end for teasing, while the larger end should be adapted for scraping away nuclear masses. A pair of blunt tissue forceps of medium size with smooth even edges and fine transverse interlocking ridges is also an essential instrument. This is useful in grasping and stripping away small bundles of fibers. In dissecting out a fiber tract it is necessary to have in mind a clear idea of the position and course of the tract, and the dissecting instruments should be carried in the direction of the fibers. Where it is necessary to remove nuclear material in order to display fiber bundles, it will be found very helpful to let a stream of water run over the specimen while the dissection is in progress.

DISSECTION OF THE HEAD OF THE DOGFISH

1. The dogfish is the smallest of the sharks. Either the spiny dogfish (*Squalus acanthias*) or the smooth dogfish (*Mustelus canis*) may be used for dissection.

2. The *special sense organs* include the olfactory organs, the eyes, the ears, and certain sense organs in the skin, known as the lateral line canals, and the ampullæ of Lorenzini.

3. Locate the position of the *lateral line canal* which produces a light colored ridge in the skin extending from head to tail along either side of the body. The line may be recognized by the presence of numerous small pores which open into the canal. It extends on to the head and there forms the supraorbital, infraorbital, and hyomandibular canals. The *ampullæ of Lorenzini* are bulb-shaped bodies connected by long canals with pores in the skin. They are irregularly arranged and are most numerous on the snout.

4. Locate the *olfactory organ* or nasal capsules which have their openings on the ventral surface of the snout in front of the mouth.

5. Note the *gills* and the *spiracles* (Fig. 13). Find two minute apertures near the midline between the spiracles. These are the openings in the *endolymphatic ducts*.

6. The *internal ear*, a membranous labyrinth inclosed in a cartilaginous capsule, should be exposed on the left side. Shave off the cartilage in thin slices in the region between the spiracle and the median plane. The membranous labyrinth can be seen through the translucent cartilage, and care should be exercised to avoid injuring it while the cartilage is being removed. It consists of a spheric sac, the *utricleosaccular chamber*, to which there are attached three *semicircular canals* (Fig. 13). The *endolymphatic duct* is a small canal, which extends from this chamber through the roof of the skull to the small opening in the skin, which has previously been identified. Note the enlargement at one end of each semicircular canal, known as the *ampulla*, and observe that each of these canals lies in a plane at right angles to the planes of the other two.

7. *The Brain and Cranial Nerves*.—Remove the remainder of the roof of the skull and expose the brain, eyes, and cranial nerves.

8. Examine the brain as seen from the dorsal surface. Note the continuity of the *medulla oblongata* with the spinal cord. Identify the *cerebellum*, the *thalamus*, *epiphysis*, *habenula*, *cerebral hemispheres*, and *olfactory bulbs* (Fig. 9 and pp. 27–30).

9. By dissection, display on the left side the *eye-muscles* and the nerves which innervate them, as well as the optic nerve (Fig. 13).

10. Find the *nervus terminalis* (Fig. 9). Now locate each of the *cranial nerves* from the second to the tenth inclusive, and trace them from the brain as far as possible toward their peripheral terminations (Figs. 13, 363).

11. Attention should now be paid to the functional types of nerve-fibers which compose each of the cranial nerves (see pp. 163–165 and Figs. 119, 120). The accompanying table shows in which of the cranial nerves of the dogfish each of the four principal functional groups of fibers are to be found (Herrick and Crosby, 1918).

12. There are six pairs of *cranial nerves associated with the medulla oblongata*. The tenth cranial or *vagus nerve* is one of the largest and arises by two series of roots. One group of rootlets springs from the dorsolateral aspect of the medulla oblongata near its lower end, and contains fibers which are distributed through the branchial and gastro-

intestinal rami of the vagus, while a large root, carrying fibers for the lateral line sense organs, runs farther cephalad and enters the acousticolateral area. The ninth or *glossopharyngeal* nerve, the nerve of the first branchial arch, arises from the medulla ob-

CRANIAL NERVE COMPONENTS OF THE DOGFISH

Somatic sensory.	Somatic motor.	Visceral sensory.	Visceral motor.
II. Optic III. Muscle sense IV. Muscle sense V. General cutaneous VI. Muscle sense VII. Lateral line fibers VIII. To the ear IX. Lateral line fibers X. Lateral line and general cutaneous fibers	III. To eye-muscles IV. To eye-muscles VI. To eye-muscles	I. Olfactory VII. General visceral and gustatory IX, X. General visceral and gustatory	III. For intrinsic muscles of the eye V. To the jaw muscles VII. To hyoid muscula- ture IX, X. To branchial and general visceral mus- culature

longata just ventral to this root of the vagus. Since the gills, as well as the gastrointestinal tract, are visceral organs, both the ninth and tenth nerves carry many visceral fibers. The eighth or *acoustic nerve* arises from the side of the medulla opposite the caudal part of the cerebellum in company with the fifth and seventh nerves, and ends in the membranous labyrinth of the ear. Like the vagus, the *facial* or seventh cranial nerve has, in addition to its main root, another, which runs further dorsally into the acousticolateral area. This root carries sensory fibers for the lateral line organs of the head. The sixth or *abducens* nerve arises more ventrally at the same level as the eighth. The fifth, or *trigeminal* nerve, which sends many branches to the skin of the head, is represented by a large root emerging from the medulla oblongata in company with the seventh. Some idea of the peripheral distribution of these nerves can be gained from a study of Figs. 13 and 363.

13. The *floor of the fourth ventricle* should now be exposed by carefully tearing away the membranous roof of that cavity. The floor presents for examination a series of longitudinal ridges and furrows which are of importance because they mark the position of *longitudinal columns* (Figs. 10, 12), to each of which a special function can be assigned. A ridge on either side of the midline represents the position of the median longitudinal bundle, beneath which lie the nuclei of the third, fourth, and sixth cranial nerves. Since these nerves supply somatic musculature, the longitudinal elevation marks the position of the *somatic motor column*. Separated from this ridge by a broad furrow is a more prominent ridge with tooth-like secondary elevations. Within this second ridge terminate the fibers of visceral sensation and taste from the seventh, ninth, and

tenth nerves. It is known as the *visceral lobe* or *visceral sensory column*. Beneath the groove which separates these two ridges are located the motor nuclei of the fifth, seventh, ninth, and tenth cranial nerves. These nuclei supply visceral musculature

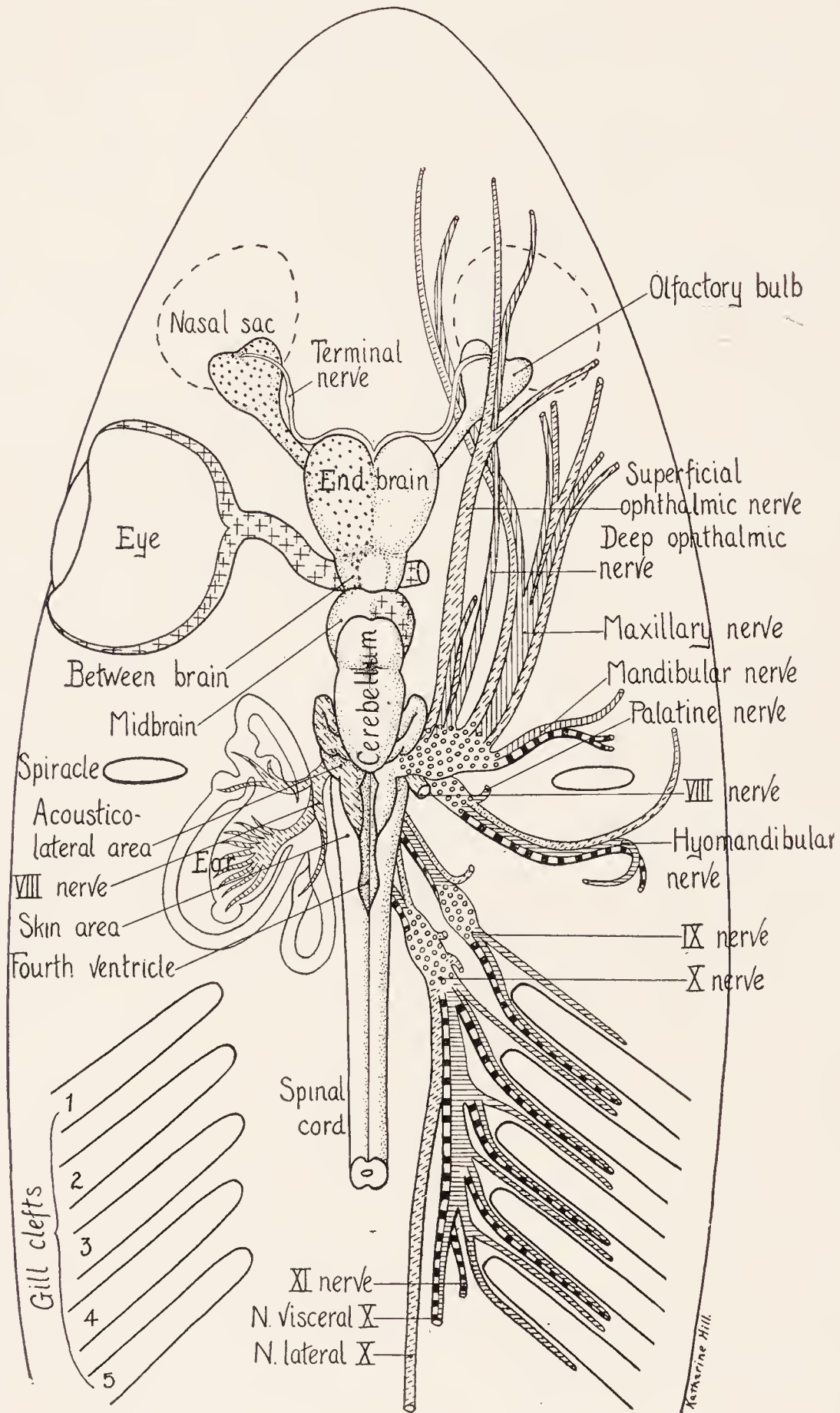

Fig. 363.—Brain and cranial nerves of the dogfish, *Squalus acanthias*. The functional significance of the various parts are indicated as follows: Olfactory, stipple; visual, crosses; acousticolateral, broken oblique lines; visceral sensory, horizontal lines; general cutaneous, vertical lines; visceral motor, black and white rectangles. (From Herrick and Crosby, "A Laboratory Outline of Neurology.")

and constitute the *visceral motor column*. The dorsal part of the lateral wall of the fossa forms another prominent ridge, which just caudal to the cerebellum is redundant and folded on itself to form an ear-shaped projection. This auricular fold, sometimes

called the lobus lineæ lateralis, and the prominent margin just caudal to it belong to the acousticolateral area and contain the centers for the reception of impulses coming from the ear (N. VIII) and from the sense organs of the lateral line (Nn. VII and X). Adjacent to the acousticolateral area is a portion of the medulla oblongata which is concerned with the reception of sensory impulses from the skin which reach the medulla oblongata along the fifth and tenth nerves. The nuclei of the acousticolateral and general cutaneous areas together constitute the *somatic afferent column*.

14. Locate these *functional columns* on your specimen. Note the close relation of the olfactory bulb to the nasal sac. By comparison with Fig. 363 locate on your specimen the olfactory portions of the brain. What part of the brain is especially associated with the eyes?

15. Cut the nerve roots at some distance from the brain. Remove the brain, being careful not to injure the olfactory bulbs. Now study the *lateral* and *ventral surfaces of the brain* in order to locate more accurately the points of origin of the various cranial nerves (Fig. 11).

16. Now study the parts of the brain which belong to the *rhombencephalon*. Which parts are they, and what is their relationship to each other? (Figs. 9, 11 and p. 27.)

17. Study the parts of the brain which belong to the *mesencephalon*. Which are they, and what relationship do they bear to each other? (Figs. 9, 11 and p. 28.)

18. In the same way study the parts belonging to the *diencephalon* (Figs. 9, 11 and pp. 28, 29). Make a list of these parts. Tear away the membranous roof of the third ventricle and examine that cavity.

19. Note the external form of the *telencephalon* and the parts which compose it (Figs. 9, 11). Students working at adjacent tables should coöperate in the work which follows in order that two sharks' brains may be available. With a sharp razor blade divide one in the medial sagittal plane; and with a sharp scalpel open up the ventricles in the other as indicated in Fig. 10. Study the ventricles of the brain as they are displayed in these preparations and in Figs. 10 and 12.

20. Find the *velum transversum* and the ridge produced by the *optic chiasma*. All that part of the brain which lies rostral to these structures belongs to the telencephalon. Study the telencephalon in detail (Figs. 9-12 and p. 30). Of what parts is it composed, and what are their relations to each other? Pay special attention to the several parts of the telencephalic cavity.

THE BRAIN OF THE FETAL PIG

21. Using a pig embryo of about 35 mm., slice off the skin and a small amount of the underlying tissue on either side of the head with a sharp razor. Then at one careful stroke split the specimen lengthwise in the median plane. This provides two preparations for dissection, which should be used by two students.

22. First study the *medial section of the brain*, noting the five divisions of the brain, the ventricles, and the relation of the cerebral hemispheres to other parts of the brain (Fig. 364, A. See also Figs. 15, 16 and pp. 30-35). Of what three parts is the *cerebral hemisphere* composed? Locate each of the subdivisions of the *diencephalon*. To which part does the pineal body belong? The hypophysis? Locate the *quadrigeminal lamina*, *cerebral peduncle*, *cerebellum*, and *medulla oblongata*.

23. Now turn the specimen over and carefully dissect away what remains of the skin and mesodermal tissues so as to expose the brain and cranial nerves from the lateral side. Identify all the parts labeled in Fig. 364, B.

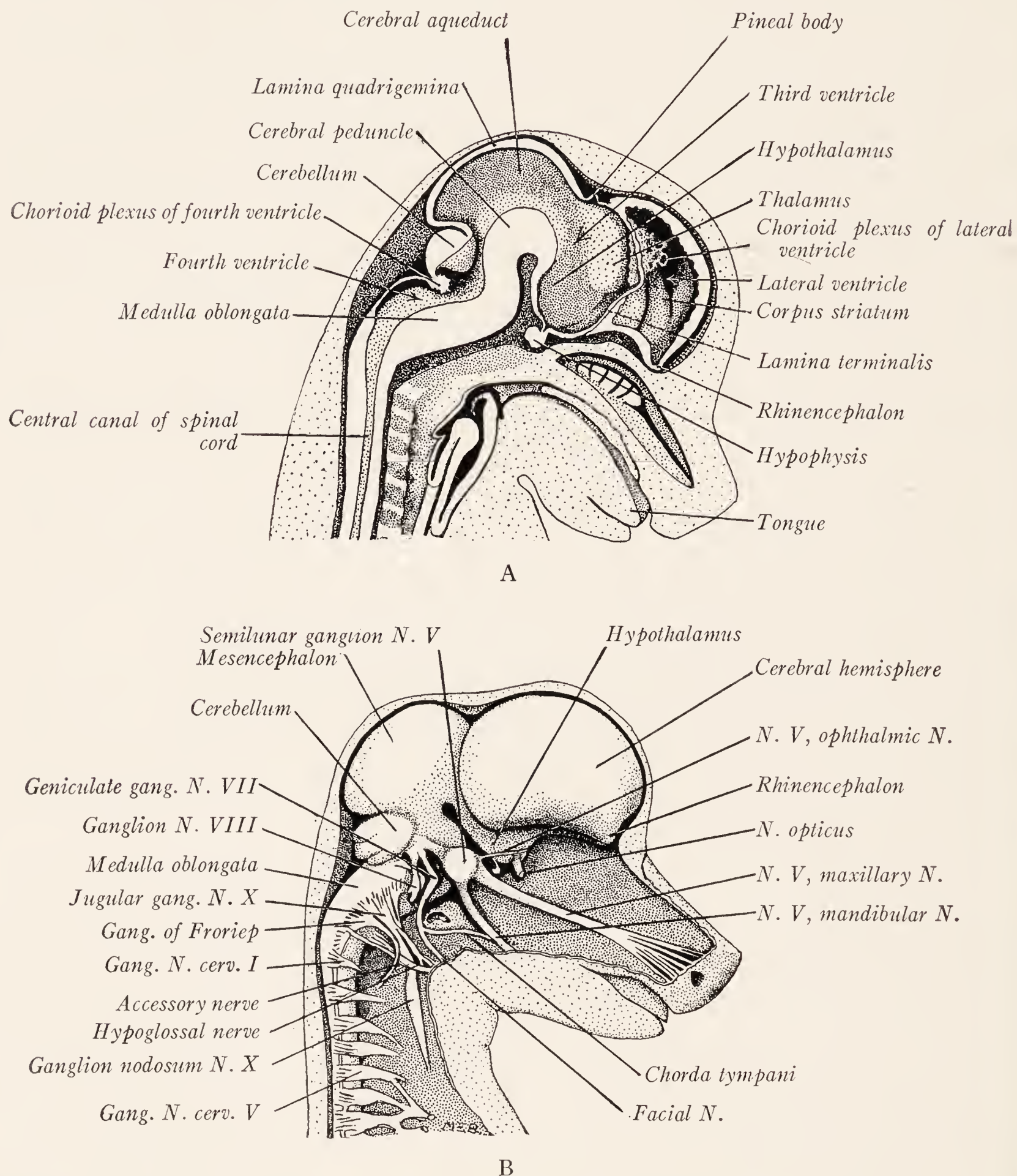

Fig. 364.—Brain of a 35-mm. pig embryo as shown by a medial sagittal section of the head (A) and by a lateral dissection of the head (B). (Redrawn from Prentiss-Arey.)

GENERAL TOPOGRAPHY OF THE BRAIN

24. The *adult mammalian brain* should now be compared with that of the shark and with that of the fetal pig. If two sheep's brains are available, one should be divided into lateral halves by a cut made exactly 1 mm. to the left of the median sagittal plane.

Use a long, thin brain knife and make the cut with a single sweep. Put away the right half for future study. On the left half and on the intact brain identify all of the chief divisions of the brain, determine their embryologic derivation, and compare them with similar parts in the brains of the shark and fetal pig. (See the table on p. 33, pp. 113–117, and Figs. 83, 84.)

25. By a study of the medial aspect of the left half of the brain ascertain what relations the various subdivisions bear to each other. (See Fig. 84 and pp. 116–117.) Note the difference in color between the *cortex* and the *white center of the cerebellum*. By tearing away the cerebellum a little at a time make a dissection of the *cerebellar peduncles* on this half of the brain (Figs. 87, 91). Scrape away the superficial gray matter from the rostral end of the left hemisphere and uncover the white substance beneath. The superficial gray matter is known as the *cerebral cortex* and this covers the *white center of the cerebral hemisphere*.

NEUROLOGIC STAINS

Some knowledge of how various stains act on the nervous tissues is essential for an understanding of the special preparations which are to be studied. The technic involved in preparing such material is described in books devoted to technical methods.

26. *Osmic Acid*.—Small nerves may be fixed in osmic acid. This stains the myelin sheaths black. Why? Axons remain unstained.

27. *The Weigert or Pal-Weigert Method*.—When a portion of the brain or spinal cord has been treated for several weeks with a solution containing potassium bichromate (Müller's fluid) the myelin sheaths acquire a special affinity for hematoxylin, by virtue of which they become deep blue in color when stained by this method. Axons, nerve-cells, and all other tissue elements remain colorless unless the preparation has been counterstained. The method is adapted for the study of the development and extent of myelination and for tracing myelinated fiber tracts. This method may also be used for a study of degenerated fiber tracts, which remain colorless in preparations in which the normal fiber tracts are well stained. Weil's method also stains myelin sheaths blue. The preparations are very similar to those made by the Weigert method.

28. The *Marchi method* is a differential stain for degenerating fibers. These contain droplets of chemically altered myelin. The tissue is fixed in a solution containing potassium bichromate (Müller's fluid). This treatment prevents the normal myelinated fibers from staining with osmic acid, but does not prevent the droplets of chemically altered myelin in the degenerated fiber from being stained black by this reagent. In a section prepared by this method the normal myelinated fibers are light yellow, while the degenerated fibers are represented by rows of black dots.

29. The *silver stains*, including the *Bodian*, *Cajal* and *Davenport methods* and the *pyridine-silver technic*, depend upon the special affinity for silver possessed by nerve cells and their processes. After treatment with silver the tissue is transferred to a solution of pyrogalllic acid or hydroquinon which reduces the silver in the neurons to a metallic state. Nerve cells and their processes are stained yellow, brown or black by these methods. Myelin sheaths remain unstained. The neurofibrils are stained somewhat more darkly than other parts of the cytoplasm.

30. The *Golgi method* furnishes preparations which demonstrate the external form of the neurons, and make it possible to trace individual axons and dendrites for considerable distances. The method also stains neuroglia. It is selective and rather uncertain in its results, since only a small proportion of the nerve cells are impregnated in any preparation. The stain is due to the impregnation of the nerve cells and their processes with silver.

31. The best stains for demonstrating the tigroid masses or Nissl bodies are *toluidine blue*, *cresyl violet*, and *Nissl's methylene blue*. These are basic dyes; and in properly fixed nervous tissue they color the tigroid masses as well as the nuclear chromatin of nerve cells blue.

THE PERIPHERAL NERVOUS SYSTEM

32. *The Spinal Ganglia*.—Study a longitudinal section through a spinal nerve and its roots, including the spinal ganglion, stained by the pyridine-silver method. Myelinated axons are stained yellow and unmyelinated axons are black. What kinds of cells do you find? Study their axons. (See Fig. 43 and pp. 66–68.) Look for the bifurcation of the myelinated and unmyelinated fibers. Note the differences in composition of the ventral and dorsal roots. What becomes of the various kinds of fibers when traced peripherally? When traced toward the spinal cord? What is the origin of the unmyelinated fibers?

33. Study the *vagus nerve* of the dog in osmic acid and pyridine-silver preparations. How are the various kinds of nerve fibers stained in each? How does the structure of the vagus differ from that of a spinal nerve?

34. Study the *cervical portion of the sympathetic trunk*, which in the dog lies in a common sheath with the vagus. Of what kind of fibers is it composed? What is the origin and termination of these fibers? (See pp. 331–334.)

35. Study a pyridine-silver preparation from the *superior cervical sympathetic ganglion*. What is the source of the fine black fibers, and where do they end? Study the ganglion cells. What becomes of their axons? (See Figs. 251, 253 and pp. 327–331.)

THE SPINAL CORD

36. Review the development and *gross anatomy of the spinal cord* (p. 42 and pp. 76–81). Examine the demonstration preparations of the vertebral column, showing the spinal cord exposed from the dorsal side. In these preparations study the meninges and ligamentum denticulatum, as well as the shape and size of the spinal cord. Note the level of the termination of the spinal cord, the level of the origin of the various nerve roots and of their exit from the vertebral canal, and the level of the various segments of the cord with reference to the vertebræ. Note the filum terminale and the cauda equina. From your text-books of anatomy study the meninges and blood-supply of the cord.

37. *The Spinal Cord in Section*.—Examine the Pal-Weigert sections of the cervical, thoracic, lumbar, and sacral regions, and from them reconstruct a mental picture of the topography of the entire cord. How does it vary in shape and size at the different levels? Identify all the fissures, sulci, septa, funiculi, gray columns, commissures and nerve roots, the reticular formation, the substantia gelatinosa and the caput, cervix, and apex of the posterior gray column. (See pp. 81–87.)

38. *The Microscopic Anatomy of the Spinal Cord*.—Study all of the histologic preparations of the spinal cord which have been furnished you. (See pp. 88–91.) Study the neuroglia in Golgi preparations. Study the pia mater, septa, blood vessels, and ependyma in hematoxylin and eosin preparations. Study the nerve cells in Nissl, Golgi, and silver preparations. Study the myelinated fibers in Weigert preparations and both the myelinated and unmyelinated fibers in the silver preparations. Note the arrangement of each of these histologic elements and be sure that you understand the relations which they bear to each other.

39. *Draw* in outline, ventral side down, each of four Pal-Weigert sections taken, respectively, through the cervical, thoracic, lumbar, and sacral regions of the human spinal cord. Make the outlines very accurate in shape and size, with an enlargement of 8 times. Put in the outline of the gray columns, the central canal, and the substantia gelatinosa Rolandi. Put each outline on a separate sheet and do not ink the drawings at present.

40. Identify the various *cell columns* in the gray matter and note how they vary in the different levels of the cord (Nissl or counterstained Weigert preparations). (See pp. 90, 91 and Fig. 66.) Indicate these cell groups in their proper places in the four outline sketches of the spinal cord. What becomes of the axons arising from each group of cells? Why are the anterolateral and posterolateral cell groups seen only in the regions associated with the brachial and lumbosacral plexuses? The intermediolateral column only in the thoracic and highest lumbar segments? Why is the gray matter most abundant in the region of the intumescentiæ and the white matter most abundant at the upper end of the spinal cord?

41. What elements are concerned in spinal reflexes? (See pp. 91–95.)

42. What connections do the fibers of the *spinal nerves* establish in the spinal cord? What is the origin and the peripheral termination of the somatic efferent fibers, of the visceral efferent fibers, of the somatic afferent fibers, and of the visceral afferent fibers of the spinal nerves? (See pp. 64, 65 and Fig. 41.) What are the proprioceptive and exteroceptive fibers, and in what peripheral structures do they end? (See pp. 68–75.)

43. In a pyridine-silver preparation of the cervical spinal cord of a cat, note that as the *dorsal root* enters the cord the unmyelinated fibers run through the lateral division of the root into the dorsolateral fasciculus (Fig. 72). The medial division of the root is formed of myelinated fibers which enter the posterior funiculus. Read about the intramedullary course of these fibers (pp. 96–99).

44. The *fiber tracts*, of which the white substance is composed, cannot be distinguished in the normal adult cord. They can be recognized from differences in the degree of their myelination in fetal cords and in preparations showing degeneration resulting from disease or injury in various parts of the nervous system (p. 106; Figs. 75, 76). From such preparations as are available for this purpose and from your reading (pp. 96–111) form a clear conception of the origin, course, and termination of each of the fiber tracts.

45. Indicate the location of each of these tracts in the outline drawing of the cervical portion of the spinal cord, entering the ascending tracts and the ventral cortico-spinal tract on the right side, and all of the descending tracts except the ventral cortico-spinal tract on the left side. Why should the ventral and lateral corticospinal tracts be indicated on opposite sides of the cord? Wax crayons should be used to give the several tracts a differential coloring. Use the following color scheme:

Somatic afferent tracts:

Proprioceptive—yellow.

Exteroceptive—blue.

Somatic motor tracts:

Corticospinal tracts—red.

Rubrospinal tract—brown.

All other tracts—black.

46. The fasciculus cuneatus and fasciculus gracilis should be colored yellow and then dotted over with blue to indicate that while the proprioceptive fibers predominate, there are also some exteroceptive fibers in these tracts.

47. Study the first five clinical illustrations (pp. 462–467) and write an explanation of the symptoms in terms of the locations of the lesions and the functions of the parts destroyed.

THE BRAIN STEM

48. Now take the human brain and identify all of its principal divisions. Dissect out the *arterial circle of Willis*, and identify the branches of the internal carotid, vertebral, and basilar arteries.

The brain receives its blood supply through the vertebral and internal carotid arteries. The two *vertebral arteries* enter the cranial cavity through the foramen magnum, run rostrally and toward the median plane along the ventral surface of the medulla oblongata, and unite at the lower border of the pons to form the basilar artery (Fig. 365). The chief branch of the vertebral artery within the cranium is the *posterior inferior cerebellar artery* which winds around the medulla oblongata to the inferior surface of the cerebellum. This branch is of clinical importance because it supplies the lateral portion of the medulla oblongata. Thrombosis of this artery gives rise to a well-defined symptom complex (see Case VIII, p. 470).

The *basilar artery* is formed by the junction of the two vertebral arteries at the lower border of the pons and ends at the upper border of the pons by dividing into the two *posterior cerebral arteries*. In addition to those just named, it gives off the following branches: two *anterior inferior cerebellar arteries*, two *internal auditory arteries*, several *pontile branches*, and two *superior cerebellar arteries*.

The *posterior cerebral arteries* are formed by the bifurcation of the basilar artery and run backward around the cerebral peduncles close to the upper border of the pons and parallel to the superior cerebellar arteries (Fig. 365). Each posterior cerebral artery is continued backward along the medial surface of the corresponding cerebral hemisphere beneath the splenium of the corpus callosum toward the occipital pole (Fig. 367). It supplies the medial surface of the occipital and the inferior surface of the temporal lobes of the cerebral hemisphere. The terminal branches wind around the borders of the hemisphere and can be seen on the lateral surface. A comparison of Figs. 366 and 367 with Figs. 220 and 221 will show that the posterior cerebral artery supplies practically all of the visual receptive center.

The *internal carotid artery* passes through the carotid canal in the base of the skull and enters the cranial cavity through the foramen lacerum. After a tortuous course along the lateral wall of the cavernous sinus, it reaches the brain near the medial side of the temporal lobe and divides close to the anterior perforated substance into its two terminal branches, the *middle* and *anterior cerebral arteries*. In addition to the

terminal rami, two other branches arise from this part of the internal carotid artery. The *posterior communicating artery* joins the internal carotid with the posterior cerebral artery. The *chorioid artery* runs backward and laterally to the chorioid fissure through which it reaches the chorioid plexus of the lateral ventricle.

The *middle cerebral artery* has been exposed on the left side of Fig. 365 by the removal of part of the temporal lobe. It runs lateralward between the temporal and

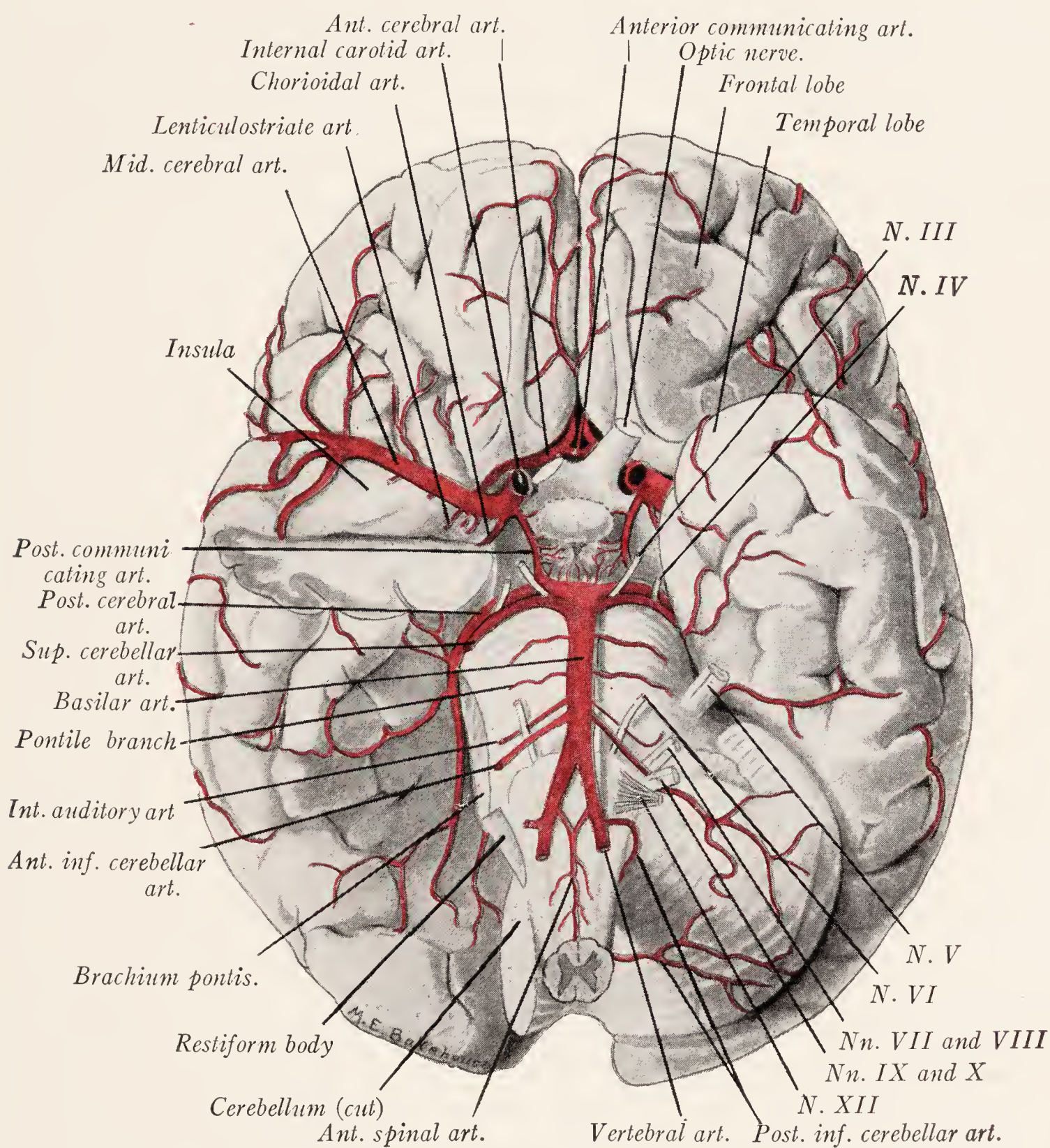

Fig. 365.—Arteries at the base of the brain.

frontal lobes in the stem of the lateral cerebral fissure which separates them. Near its origin it gives off several small *central* or *basal branches* which enter the brain through the anterior perforated substance and supply the corpus striatum and internal capsule. The largest and most lateral of these is known as the lenticulostriate artery. On account of the frequency with which it is found ruptured in cases of apoplexy it has been called the artery of cerebral hemorrhage. The majority of the branches from the middle cerebral artery ramify in the pia mater on the surface of the cerebral

hemisphere and are known as *cortical branches*. These are distributed to the lateral part of the ventral surface of the frontal lobe, to the insula (Fig. 365), to the upper surface of the temporal lobe, and to the greater part of the convex dorsolateral surface of the hemisphere (Fig. 366). A comparison of Fig. 366 with Figs. 220 and 225 will show that the middle cerebral artery supplies the three cortical areas especially concerned with language, the auditory receptive center, and the greater portions of the motor projection center and the somesthetic area.

The *anterior cerebral artery*, the smaller of the two terminal branches of the internal carotid, runs forward and medially to the longitudinal fissure of the cerebrum (Fig. 365). Within this fissure it lies upon the medial surface of the cerebral hemisphere close to the genu and body of the corpus callosum. Its cortical branches supply the medial surface of the frontal and parietal lobes (Fig. 367). It is joined to its fellow of the opposite side by the short *anterior communicating artery*.

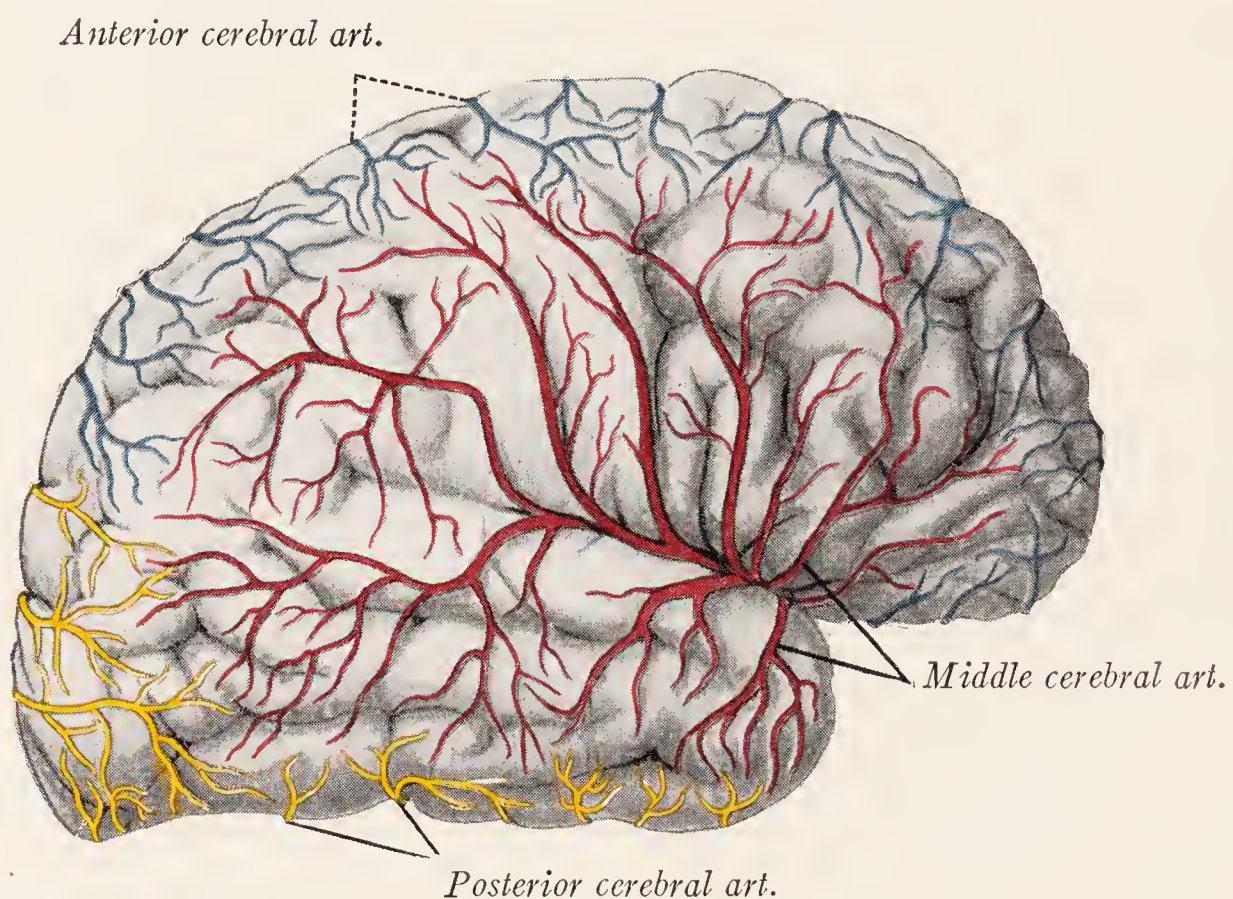

Fig. 366.—Arteries on the lateral surface of the cerebral hemisphere.

The *arterial circle of Willis* is a ring-shaped anastomosis formed at the base of the brain by the branches of the basilar and internal carotid arteries. The two anterior cerebral arteries are joined together by the anterior communicating artery. Each internal carotid anastomoses with the corresponding posterior cerebral by way of the posterior communicating. In this way there is formed an arterial ring into which there enters on each side the posterior cerebral, posterior communicating, internal carotid, anterior cerebral, and anterior communicating arteries. The circle surrounds the infundibulum and optic chiasma. This free anastomosis of the cerebral arteries provides for a collateral circulation in case one of the tributary vessels is occluded.

The *cortical branches* of the cerebral arteries also anastomose, to a slight extent, upon the surface of the brain. But the *central* or *basal branches*, which are given off from each of the three cerebral arteries near their origins and which pierce the base of the brain to reach the basal ganglia, do not anastomose either with each other or with the cortical branches. For this reason the occlusion of one of these central branches always leads

to the degeneration of the region supplied by it; while the occlusion of a cortical branch is not necessarily so serious.

49. Read about the *meninges* in your textbook of anatomy. The encephalic *dura mater* consists of two layers. The outer or periosteal layer becomes continuous at the foramen magnum with the periosteum covering the outer surface of the skull, the inner is continued as the spinal dura and is surrounded by an extradural layer of fat in which is embedded a plexus of veins (Figs. 368, 49).

Between the two layers of the encephalic dura are found certain large venous channels or sinuses into which open the veins that drain blood from the brain. Two of the more important channels, the *superior sagittal sinus* and *straight sinus* are shown in Fig. 368. They open through the *confluens sinuum* into the right and left *transverse sinuses* and through these drain into the *internal jugular veins*.

The *arachnoid membrane* is thin and avascular. It is separated from the dura by the very narrow *subdural space* and from the pia by the wide *subarachnoid space* which

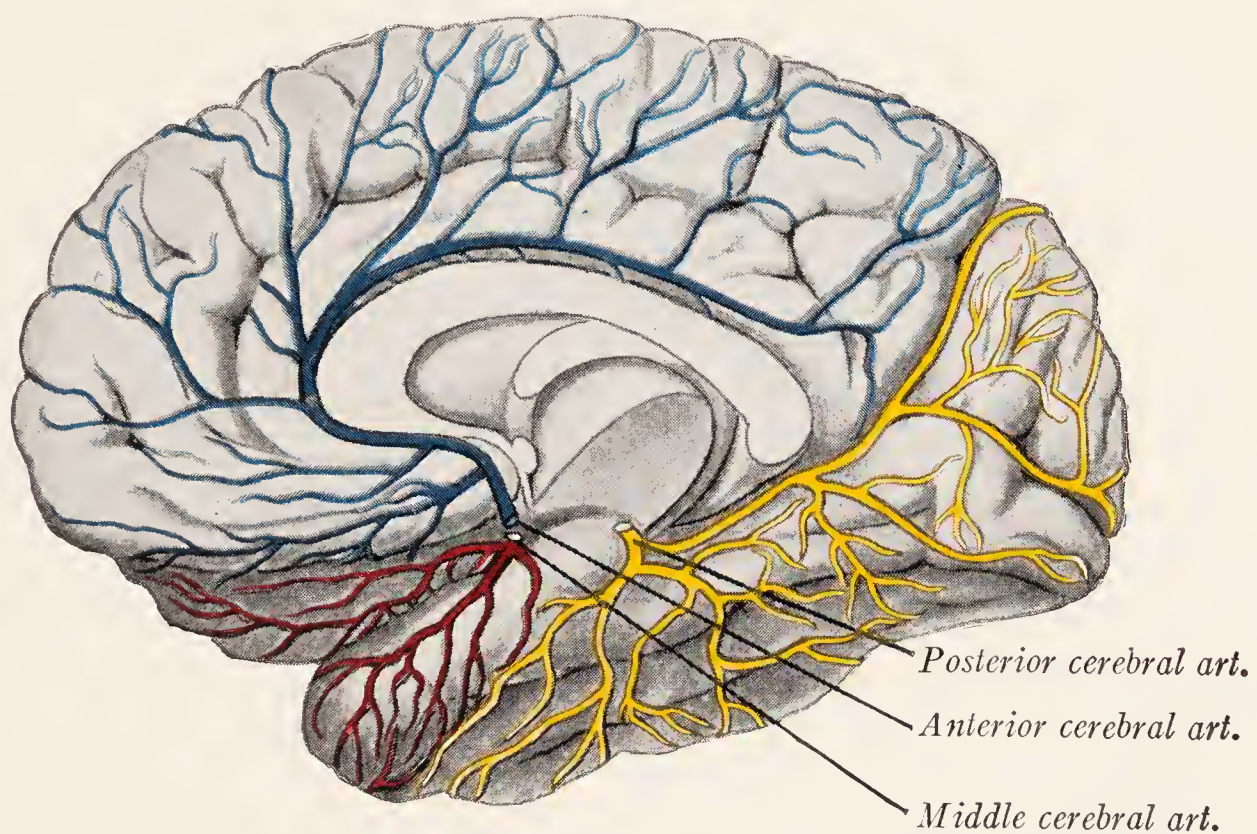

Fig. 367.—Arteries on the medial surface of the cerebral hemisphere.

is bridged by numerous delicate strands, the subarachnoid trabeculae. The *pia* is a highly vascular membrane which immediately surrounds the brain and dips into the fissures. The subarachnoid space and its limiting membranes are continued through the foramen magnum to surround the spinal cord. At certain points the subarachnoid space is enlarged to form the subarachnoid cisterns: (1) the *cerebellomedullary cistern* (cisterna magna), between the cerebellum and medulla oblongata; the *pontine cistern* (cisterna pontis), at the caudal border of the pons; the *interpeduncular cistern* (cisterna interpeduncularis, also known as the cisterna basalis), rostral to the pons and between the cerebral peduncles; the *chiasmatic cistern* (cisterna chiasmatis), in front of the chiasma; and the *superior cistern* (cisterna superior), between the corpora quadrigemina and the cerebellum (Fig. 368).

The *cerebrospinal fluid* is formed chiefly by the chorioid plexuses of the lateral, third and fourth ventricles. It flows from the lateral ventricles through the inter-

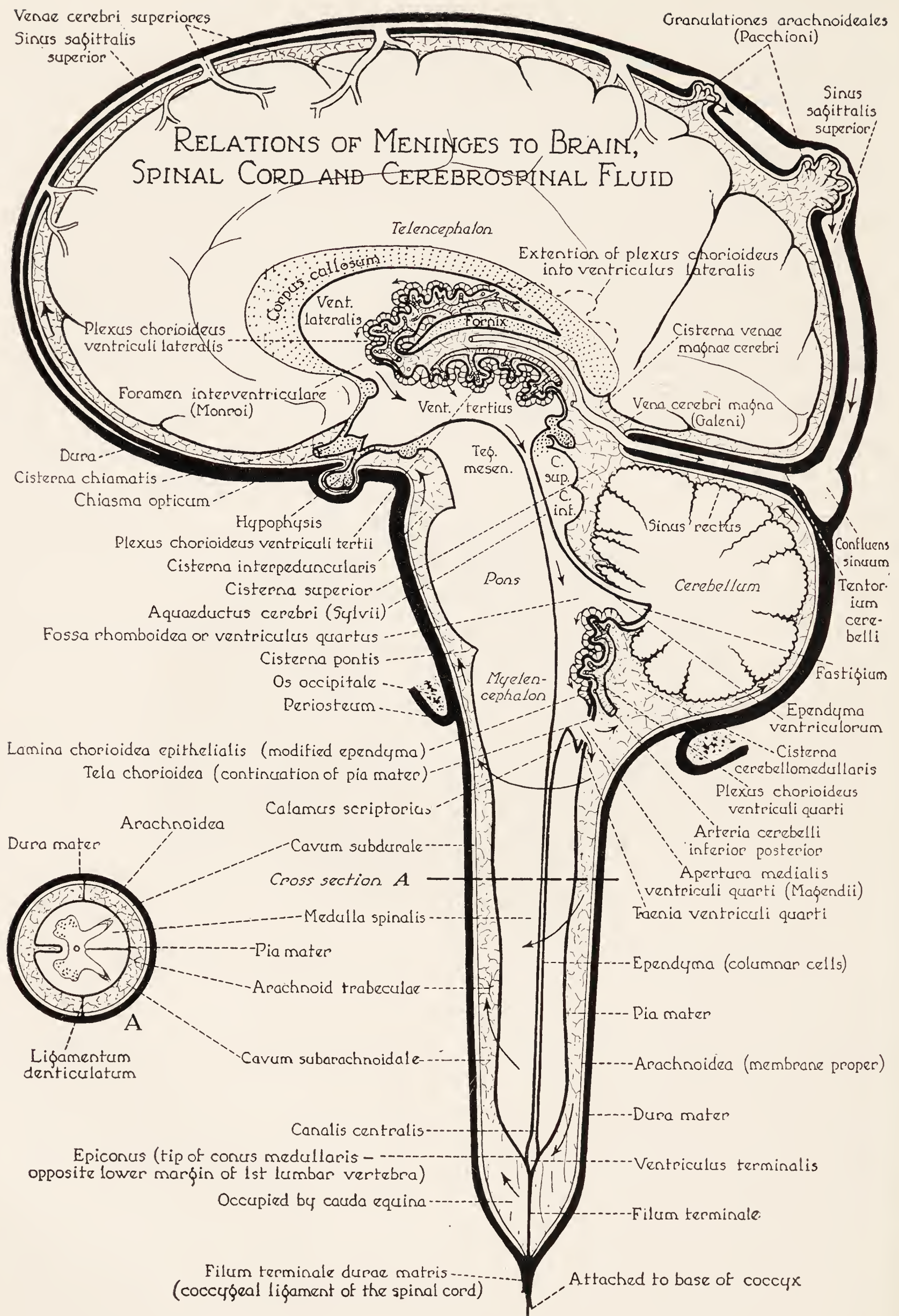

Fig. 368. Diagram of the meninges, brain ventricles and subarachnoid spaces. The arrows indicate the direction of the flow of the cerebrospinal fluid. (From Rasmussen, *The Principal Nervous Pathways*. By permission of the Macmillan Co., Publishers.)

ventricular foramina into the third ventricle and thence by way of the cerebral aqueduct into the fourth ventricle from which it escapes into the subarachnoid space through the medial and lateral apertures (foramina of Magendie and Luschka). Most of the fluid drains into the venous sinuses through *arachnoid villi*, numerous small projections of arachnoid which penetrate through the dura into the sinuses. The largest of these villi are known as *arachnoid granulations* or Pacchionian bodies.

50. Identify all of the cranial nerves (Figs. 82 and 86).

51. Examine again the *cerebellar peduncles* in the three specimens of the sheep's brain (Figs. 87, 91). Now remove the cerebellum from the previously intact sheep's brain. Cut through the peduncles on both sides of the brain as far as possible from the pons and medulla, sacrificing the cerebellum to some extent in order to leave as much of the peduncles as possible attached to the brain stem. Be careful not to damage the anterior medullary velum and the tela chorioidea which lie under cover of the cerebellum (Fig. 84). In the same way remove the cerebellum from the human brain.

52. Study the *roof of the fourth ventricle* in both the human and the sheep's brain (p. 126 and Figs. 84, 90, 155). Examine the chorioid plexus of the fourth ventricle. Note the line of attachment of the tela chorioidea. Tear this membrane away. The torn edge which remains attached to the medulla is the *tænia* of the fourth ventricle (Figs. 89, 90). Study the attachments of the anterior medullary velum. The decussation of the trochlear nerve within the velum can easily be seen in the sheep. Remove this membrane. The floor of the fourth ventricle is now fully exposed.

53. Remove the pia mater from the brain stem, carefully cutting around the roots of the cranial nerves with a sharp-pointed knife to prevent these nerves being torn away from the brain when this membrane is removed.

54. Carefully examine the *medulla, pons, floor of the fourth ventricle, and the mesencephalon*, observing all the details mentioned on pp. 117–129 and illustrated in Figs. 82, 86, 88, 89, 90.

55. Take the transverse *sections through the human brain stem* which have been provided and, by comparison with the gross specimen, determine the level of each section.

56. Draw in outline each of these transverse sections through the brain stem. Put each drawing on a separate page, ventral side down, with the transverse diameter corresponding to the longer dimension of the paper. Study each preparation in detail and identify all of the parts, indicating them lightly in pencil. Do not label the drawings at this time. Make sure that all proportions are correct. The sections through the medulla should be enlarged eight diameters, those through the pons and mesencephalon four diameters.

57. If the instructor feels that too much time would be occupied in making these drawings, the students may be allowed to study the preparations without drawing them at this time. In that case when the functional analysis of the brain stem is taken up, the colored record of that analysis can be made on sheets of tracing paper, covering Figs. 98, 99, 101, 103, 107, 108, 110, 114, and 116. Where this plan has been used it has saved a great deal of time and has resulted in a more satisfactory record of the functional analysis. Each sheet of tracing paper is pasted along its inner edge to the page carrying the figure to be analyzed. The outside outline of the figure is traced in black ink. After the nine figures have been covered and outlined in this

way the various fiber tracts and nuclei can be entered in their proper colors and correct positions in these outlines as the various functional systems are studied in detail.

58. *Section Through the Decussation of the Pyramids.*—Keep in mind the tracts which extend into the brain from the spinal cord and note the changes in their form and position. Identify the decussation of the pyramids, the nucleus gracilis and nucleus cuneatus, the spinal root of the trigeminal nerve and its nucleus, the reticular formation. Note the change in the form of the gray substance (Figs. 94, 95, 98, 260, 262, 264, 266).

59. *Section Through the Decussation of the Lemniscus.*—Note the rapid change in the form of the gray matter. Identify the internal and external arcuate fibers, the decussation of the lemniscus and the beginning of the medial lemniscus, as well as the structures continued up from the preceding level (Figs. 96, 99, 266, 268).

60. *Section Through the Olive and the Hypoglossal Nucleus.*—At this level the central canal opens out into the fourth ventricle. The posterior funiculi and their nuclei are disappearing or have disappeared. The dorsal spinocerebellar tract lies lateral to the spinal tract of the trigeminal nerve and is directed obliquely backward toward the restiform body. Identify, in addition to those structures which are continued from the preceding level, the inferior olivary nucleus with the olivocerebellar fibers, the dorsal and medial accessory olivary nuclei, the external arcuate fibers, the nucleus and fibers of the hypoglossal nerve, the dorsal motor nucleus of the vagus, the tractus solitarius and its nucleus, the nucleus ambiguus and the lateral reticular nucleus (Figs. 97, 101, 270, 272).

61. *Section Through the Restiform Body.*—The restiform body and the spinal tract of the fifth nerve are conspicuous in the dorsolateral part of the section. In the floor of the fourth ventricle locate the nucleus of the hypoglossal nerve, the dorsal motor nucleus of the vagus, the medial and the spinal vestibular nuclei. The spinal tract of the fifth nerve and its nucleus are deeply situated ventral to the restiform body and broken up by the olivocerebellar fibers (Figs. 103, 274).

62. *Section Through the Lower Margin of the Pons.*—Identify such portions of the pons, brachium pontis, and cerebellum as are contained in the section. Dorsolateral to the restiform body is the dorsal cochlear nucleus, and ventrolateral to it the ventral cochlear nucleus. Identify the striæ medulares and the medial and lateral vestibular nuclei (Figs. 107, 276, 278).

63. *Section Through the Facial Colliculus.*—Differentiate between the ventral and the dorsal portions of the pons, and in the ventral portion identify the longitudinal fasciculi, transverse fibers, and the nuclei pontis. In the dorsal part identify the nuclei and root fibers of the sixth and seventh nerves including the genu of the seventh nerve. Locate the spinal tract of the fifth nerve and its nucleus, the trapezoid body, and superior olivary nucleus (Figs. 108, 280, 282, 284).

64. *Section Through the Middle of the Pons Showing the Motor and Main Sensory Nuclei of the Fifth Nerve.*—In addition to these nuclei note the beginning of the mesencephalic root of the fifth nerve. The brachium conjunctivum makes its appearance in the dorsal part of the section (Figs. 110, 284, 286).

65. *Section Through the Inferior Colliculus.*—Identify the basis pedunculi, substantia nigra, medial and lateral lemnisci, cerebral aqueduct, central gray matter, mesencephalic root of the fifth nerve, fasciculus longitudinalis medialis, nucleus of the trochlear nerve, and the decussation of the brachium conjunctivum (Figs. 113, 114, 292, 294).

66. *Section Through the Superior Colliculus*.—Identify, in addition to the structures continued upward from lower levels, the red nucleus, the nucleus of the third nerve, and the root fibers of that nerve, the ventral and dorsal tegmental decussations, the inferior quadrigeminal brachium, and the medial geniculate body (Figs. 116, 296, 298).

THE CEREBELLUM

67. Compare the human cerebellum with that of the shark and the sheep. How is its size related to the size of the pons and to the extent of the cerebral cortex?

68. On both the human and sheep's cerebellum identify the vermis, hemispheres, and divided peduncles (Figs. 138–140, 143–145). In the medial sagittal section of the sheep's brain identify the white medullary body of the cerebellum, the arbor vitæ, cerebellar cortex, folia, and sulci (Fig. 84).

69. Study the morphology of the cerebellum in the sheep (Figs. 142–145). Locate these same fundamental subdivisions in the human cerebellum (Figs. 139, 141).

70. Divide the human cerebellum in the median plane. Cut the right half into horizontal sections and the left into sagittal sections and study the medullary center and nuclei of the cerebellum (Figs. 146–148).

71. Study the histologic sections of the cerebellar cortex and master the details of its structure (Figs. 151, 152; pp. 200–203).

FUNCTIONAL ANALYSIS OF THE BRAIN STEM

72. Review the sections of the brain stem as directed in the following paragraphs, paying special attention to the functional significance of the various nuclei and fiber tracts as far as they can be followed in the series of sections. In general, the afferent tracts and nuclei should be entered in color on the right side of the drawings already made, and the efferent tracts and nuclei on the left side. But this order must be reversed in certain cases to allow for the decussation of the tracts. Label the various tracts and nuclei. Use the following color scheme:

Somatic afferent:

Exteroceptive—blue.

Proprioceptive—yellow.

Visceral afferent—orange.

Visceral efferent—purple.

Somatic efferent—red.

All cerebellar connections not strictly proprioceptive—brown.

Other tracts—black.

PROPRIOCEPTIVE PATHS AND CENTERS (pp. 301–305)

73. The *cerebellum* is the chief proprioceptive correlation center, and the *restiform body* consists for the most part of proprioceptive afferent paths (Fig. 235). Note its shape, position, and connections in all the gross specimens. In the left lateral half of the sheep's brain follow it caudally by dissection, separating it from the other peduncles. Cut and reflect the dorsal cochlear nucleus of the eighth nerve. Trace the restiform body backward and note the accession of external arcuate fibers. At the level of the inferior olive it receives the dorsal spinocerebellar tract. Trace this by dissection from

the restiform body obliquely across the upper end of the tuberculum cinereum and then caudally along the ventral border of this elevation to the spinal cord. (See Figs. 87, 88, 89.)

74. Now take the sections of the medulla, locate the *dorsal spinocerebellar tract* in each, and indicate its position in yellow on the right side of your outlines. Locate the *external arcuate fibers*. From where do they come and where do they go? Draw in yellow those belonging to the right peduncle. Locate in your sections the *olivo-cerebellar tract*, and with brown indicate in your outline the fibers running into the right peduncle (Fig. 103).

75. From your texts ascertain the course of the *ventral spinocerebellar tract* and indicate its position in yellow on the right side of the outlines (Fig. 149; p. 153).

76. *Proprioceptive Path to the Cerebral Cortex*.—Indicate in yellow the terminal portion of the right *dorsal funiculi*, and with yellow stipple the right *nucleus gracilis* and *nucleus cuneatus* (Figs. 98, 99). Study the internal arcuate fibers and the medial lemniscus, drawing the internal arcuate fibers from right to left and the medial lemniscus on the left side (yellow). Where do the fibers of the medial lemniscus terminate? What is the source and what the destination of the impulses which they carry? Insert the medial lemniscus in its proper place in each of the outlines. (See Figs. 101, 103, 107, 108, 110, 114, 116, 235; pp. 135, 301.)

77. Locate the *vestibular nuclei* and indicate them with yellow stipple on the right side of the outlines (Figs. 101, 103, 107, 108). Locate the vestibulocerebellar tract (Figs. 108, 136).

EXTEROCEPTIVE PATHS AND CENTERS (pp. 293–300)

78. *The Cochlear Nerve and Its Connections*.—On the sheep's brain note the two divisions of the acoustic nerve as well as the ventral and dorsal cochlear nuclei and the trapezoid body (Fig. 87). Examine the cochlear nuclei in the human brain (Figs. 88, 89). Locate the lateral lemniscus where it forms a flat band of fibers directed rostrally and dorsally upon the lateral surface of the mesencephalon. It occupies a triangular space dorsal to the basis pedunculi and rostral to the pons and is superficial to the brachium conjunctivum (Fig. 88).

79. Now take the section through the lower border of the pons and study the *cochlear nuclei* (Fig. 107). In the section through the facial colliculus study the trapezoid body and the superior olivary nuclei (Fig. 108). In the section through the middle of the pons identify the *lateral lemniscus* (Fig. 110). Trace this tract to the inferior colliculus (Fig. 114) and through the inferior quadrigeminal brachium to the medial geniculate body (Figs. 114, 116). Color these central connections of the cochlear nerve blue, indicating the cochlear nuclei on the right side and the lateral lemniscus on the left (Figs. 134, 335–337; pp. 180–182).

80. Locate the *sensory nuclei of the fifth nerve* in your sections and indicate them with colored stipple on the right side of your drawing (pp. 150, 177; Fig. 131); the *mesencephalic nucleus*, yellow (Fig. 114); the *main sensory nucleus*, blue (Fig. 110); the *nucleus of the spinal tract*, blue (Figs. 98, 99, 101, 103, 107, 108). At the same time color the spinal tract of the right side blue. What becomes of the fibers which arise from the cells of the main sensory and the spinal nuclei of the trigeminal nerve? (See pp. 177, 298; Figs. 232, 324–346.)

81. From the text ascertain the course of the *spinothalamic tracts* and trace them up through the brain stem (Figs. 230, 231, 234). Where do these fibers come from, and where do they end? What kind of sensations do they mediate? Enter them in blue on the right side of your drawings. (See pp. 102, 103, 294-297.)

VISCERAL AFFERENT PATHS AND CENTERS

82. Identify the *tractus solitarius* and its *nucleus* (Figs. 101, 103, 120, 330-334). What is the origin, termination, and function of the fibers constituting this tract? (See pp. 175, 176.) Indicate the tract with orange and the nucleus with orange stipple on the right side of your drawing.

VISCERAL MOTOR CENTERS

83. In the sections of the brain stem identify the *dorsal motor nucleus of the vagus* (Figs. 101, 103) and the following special visceral motor nuclei: the *nucleus ambiguus* (Figs. 101, 103), the *motor nucleus of the fifth* (Fig. 110), and the *motor nucleus of the seventh nerve* (Fig. 108). Stipple these nuclei purple on the left side. How are visceral afferent and efferent elements connected to form visceral reflex arcs? (See pp. 169, 172; Figs. 324-342.)

SOMATIC MOTOR TRACTS AND CENTERS

84. *The Corticospinal Tracts*.—From the cerebral cortex the fibers of the pyramidal tract run through the internal capsule and brain stem to the somatic motor and special visceral motor nuclei of the cranial nerves and to the anterior gray column of the spinal cord. Take the left lateral half of the sheep's brain and, being careful not to injure the optic tract and optic radiation, follow the fibers of the basis pedunculi by dissection through the internal capsule to the cerebral cortex (Fig. 369).

85. Examine again the series of sections through the brain stem and color the corticospinal tract red on the right side of your drawings. Draw the fibers from the right tract backward and to the left in the decussation (Fig. 237; pp. 134, 307).

86. With red stipple indicate the *somatic motor nuclei* on the left side of your drawings. Which nuclei are they? (See pp. 165-169.)

CEREBELLAR CONNECTIONS

87. Review the *cortico-ponto-cerebellar path* in your sections (Figs. 106, 117). Color the corticopontile tracts of the left side brown. Indicate the nuclei pontis of the left side by brown stipple. Draw the transverse fibers of the pons from the left nuclei pontis to the right brachium pontis (Fig. 106; pp. 144-146).

88. In the left lateral half of the sheep's brain follow the *brachium conjunctivum* by dissection into the tegmentum of the mesencephalon and note its decussation beneath the inferior colliculus. In your sections trace it rostrally, noting its decussation and termination (Figs. 110, 112, 114-116). Indicate it in brown on your drawings, beginning on the left side (Fig. 110) and tracing it through the decussation to the right red nucleus. Stipple the right red nucleus with brown. (See pp. 154, 315.)

89. *The Rubrospinal Tract*.—Trace the rubrospinal tract from the red nucleus through the ventral tegmental decussation (Fig. 116) and the reticular formation of the brain stem. In the reticular formation it occupies a position ventromedial to the

nucleus of the spinal root of the trigeminal nerve (Figs. 115, 234; pp. 157, 315). Color it brown on the left side of your drawings.

THE RETICULAR FORMATION

90. Study the *reticular formation* in the various sections. Of what is it composed? How many kinds of internal arcuate fibers can you find? What is the source of the longitudinal fibers of the reticular formation? Locate the tectospinal tract and indicate it in black on the left side of your drawings. (See pp. 141, 142.)

91. *The Fasciculus Longitudinalis Medialis*.—Examine all nine sections, and enter this bundle in black on both sides of your drawings. What is the source of its fibers and what is its function? (See Fig. 109; pp. 148, 157.)

PROSENCEPHALON

92. With a sharp brain knife divide the human brain exactly in the median sagittal plane, and then cut the left cerebral hemisphere into a series of frontal sections. The planes of the sections should pass through (1) the rostrum of the corpus callosum, (2) the anterior commissure, (3) the mammillary body, (4) the habenular nucleus, (5) the pineal body and the splenium of the corpus callosum (Figs. 186–190).

93. Take the right half of the sheep's brain and make such dissections as may be necessary to secure a good preparation of the structures indicated in Fig. 84. Begin at the rostral angle of the fourth ventricle and follow the cerebral aqueduct, tearing away with tissue forceps any parts of the left lateral wall which have not been cut away. Follow the aqueduct into the third ventricle, removing from the latter the remains of its left lateral wall. Care is required in removing the rostral part of this wall in order that the lamina terminalis may be left intact. Now remove such portions of the left cerebral cortex as are still attached to the preparation. By this dissection a much more instructive preparation is obtained than when the original section is made exactly in the median plane.

94. Take the left lateral half of the sheep's brain and tear away what remains of the septum pellucidum and body of the fornix and locate the caudate nucleus. For the identification of these structures see Figs. 84 and 91. Cut through the internal capsule, which has previously been exposed from the lateral side in this specimen, along a line extending horizontally toward the occipital pole from the highest part of the dorsal border of the caudate nucleus. Remove the portion of the cerebral hemisphere that lies dorsal to the plane of this section and thus expose the dorsal surface of the thalamus (Fig. 91).

95. *Diencephalon*.—Study the *thalamus* as it appears in all of these preparations (pp. 208–210). Examine the dorsal surface of the thalamus on the left half of the sheep's brain (Figs. 91, 180). The lateral surface of the thalamus rests against the internal capsule, as can be readily understood from a study of this dissection. The medial surface forms a part of the wall of the third ventricle (Fig. 154).

96. Study the *epithalamus* in both the human and the sheep's brain. Of what parts is it composed? (See Figs. 84, 91, 154; p. 216.)

97. Locate all the parts which belong to the *hypothalamus* in both the human and the sheep's brain (Figs. 84–86, 154; p. 217).

98. Study the shape and boundaries of the *third ventricle* (Figs. 84, 154; p. 207).

99. *The Metathalamus.*—On the left half of the sheep's brain identify the *medial geniculate body* (Fig. 87). Immediately rostral to this body is a slight elevation in the optic tract produced by the subjacent *lateral geniculate body*. Identify both of these bodies on the human brain (Figs. 88, 89, 155; p. 215).

100. In the frontal sections of the left human cerebral hemisphere identify the various parts of the diencephalon (Figs. 188, 189). From these sections something can be learned concerning the *internal structure of the thalamus*, but more information can be obtained on this subject from sections stained by the Weigert method (Figs. 159, 300–321, 355–361; p. 210). In these sections trace the basis pedunculi into the internal capsule and the medial lemniscus into the thalamus.

101. *Dissection of the Optic Tract.*—Take the left lateral half of the sheep's brain and, grasping the optic chiasma with the tissue forceps, pull the optic tract lateralward, separating it from the surface of the peduncle. It separates easily until the position

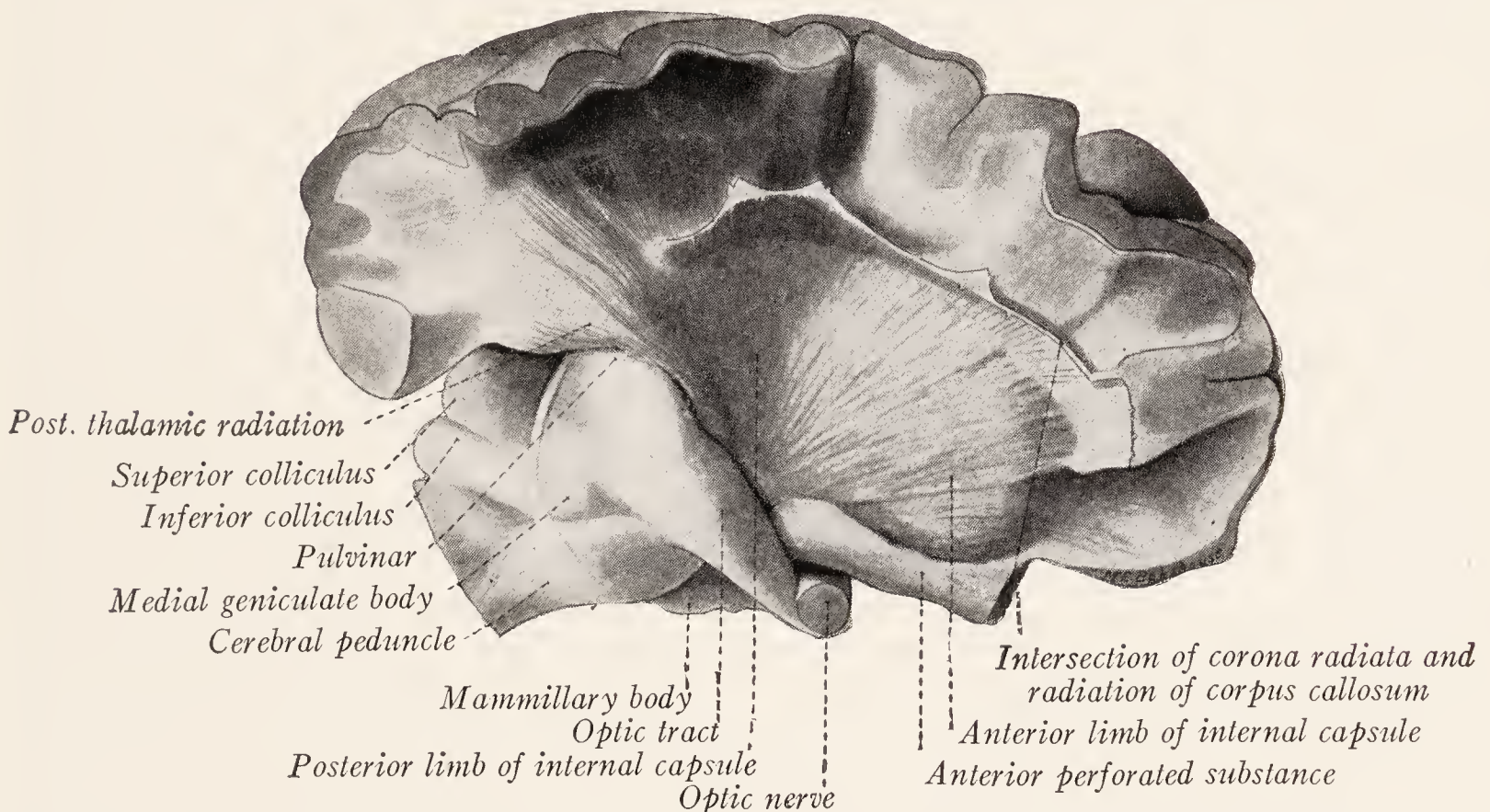

Fig. 369.—Dissection of the cerebrum of a sheep showing the internal capsule and corona radiata. The lentiform nucleus has been removed.

of the lateral geniculate body is reached just rostral to the medial geniculate body. Stronger traction will cause it to tear away from the lateral geniculate body, which is now exposed as a prominent curved ridge of gray matter. This nucleus extends rostrally and dorsally from the medial geniculate body (Fig. 369). Continue the dissection, raising the fibers of the optic tract as far as the groove rostral to the superior colliculus. Now cut the transverse peduncular tract, which lies in this groove, by making a superficial incision across the groove along the lateral border of the optic fibers. Scrape away the superficial gray matter (about 1 mm.) of the superior colliculus and expose the stratum opticum (Fig. 116). Now continue the traction on the optic tract and a striking demonstration will be obtained of the fact that the stratum opticum is composed of fibers from this tract (p. 219).

102. *Surface Form of the Cerebral Hemispheres.*—Compare the basal surface of the human brain with that of the sheep. Note in each the parts belonging to the rhinencephalon and locate the rhinal fissure, which separates the neopallium and the archi-

pallium. Nearly all of the surface of the human cerebral hemisphere is formed by the neopallium (Figs. 82, 83, 86; pp. 114, 115).

103. Examine the right cerebral hemisphere of the human brain and identify the poles, fissures, sulci, lobes, and gyri (Figs. 166–172; pp. 226–235). Draw the margins of the lateral fissure apart and locate the insula (Fig. 169). Study the insula in the frontal sections through the left cerebral hemisphere (Figs. 186–189; p. 230).

104. *Internal Configuration of the Cerebral Hemisphere*.—Take the sheep's brain from which the cerebellum has been removed and slice away successive thin layers from the dorsal aspect of both hemispheres. These thin sections should be cut in planes parallel to the dorsal surface of the corpus callosum and the last cut should be $\frac{1}{4}$ inch dorsal to that commissure. The direction and relative depth of the dorsal surface of the corpus callosum can be determined by examination of the medial aspect of the right half of the sheep's brain. As the sections are removed note the relation of the gray and white matter. Gently press apart the two hemispheres and note the corpus callosum at the bottom of the longitudinal fissure. Now with a blunt instrument dissect away the gray and white matter from the dorsal surface of the corpus callosum. Be careful not to injure a thin layer of gray matter, the indusium griseum, which covers this surface. Study the *corpus callosum* in this specimen and in the median sagittal sections of the sheep and human brains (Figs. 84, 154; p. 236). Examine the *septum pellucidum* in the median sagittal sections.

105. *The Lateral Ventricles* (pp. 238–244).—Cut through the corpus callosum of the sheep's brain as indicated in Fig. 179, leaving a median strip in position. Make a careful examination of all the parts thus exposed, including the septum pellucidum. On the right side of the specimen expose the entire extent of the inferior horn of the lateral ventricle by freely cutting away the lateral portion of the hemisphere as indicated in Fig. 182. Remove the caudate nucleus to demonstrate the entire extent of the anterior horn, and finally demonstrate the continuity of the lateral ventricle with the cavity of the olfactory bulb (Fig. 182). Now study the lateral ventricle and the structures which form its walls as these are illustrated on the two sides of this specimen. Note the chorioid plexus (Fig. 183) and chorioid fissure.

106. Study the lateral ventricle as seen in the frontal sections of the left hemisphere of the human brain (Figs. 186–190, 351–362). It has an additional part, the posterior horn, not seen in the sheep. Endeavor to reconstruct a mental picture of its shape (Figs. 175, 176, 177).

107. *The Corpus Striatum* (pp. 245–249).—Examine again the caudate nucleus as it bulges into the lateral ventricle (Figs. 178, 179). Take the right lateral half of the sheep's brain and make a horizontal section through the cerebral hemisphere, passing through the lower border of the genu of the corpus callosum and the lower border of the habenular trigone. Locate the lentiform and caudate nuclei, the claustrum, and the internal and external capsules (Fig. 192).

108. *Dissection of the Lentiform Nucleus and the Internal Capsule*.—On the left side of the sheep's brain, in which the lateral ventricles have been exposed, remove the cortex and white matter superficial to the lentiform nucleus. Begin by grasping with tissue forceps the olfactory bulb close to its peduncle and tear it away, pulling in a lateral and caudal direction. There should come away with it the superficial part of the anterior perforated substance and part of the lateral olfactory gyrus (Fig. 83). This will expose the ventral part of the lentiform nucleus, and the structures lateral

to that nucleus can now be removed. With a blunt dissecting instrument scrape away everything superficial to the lentiform nucleus and continue the dissection until the nucleus and the corona radiata are fully exposed (Fig. 87). Now scrape away the lentiform nucleus and expose the internal capsule (Fig. 369). While removing the nucleus you can obtain a clear idea of its shape and size.

109. *Dissection of the Internal Capsule.*—In the same specimen remove the optic tract and trace the basis pedunculi into the internal capsule and follow the fibers from the internal capsule into the corona radiata.

110. *Dissection of the Caudate Nucleus.*—On the left side of the same sheep's brain note that the tail of the caudate nucleus extends ventrally into the roof of the inferior horn of the lateral ventricle. With a blunt instrument scrape away the head and first part of the tail of the nucleus, exposing the medial surface of the internal capsule (Fig. 91). Note the shape and size of this nucleus as you are removing it.

111. Now take the frontal sections of the left hemisphere of the human brain and identify the various parts of the corpus striatum and internal capsule (Figs. 186–190, 351–361).

112. Study a horizontal section stained by the Weigert method through the internal capsule and basal ganglia. From this section and from the dissections endeavor to form a clear mental picture of the internal capsule and its relations (Figs. 191, 193, 318, 321; pp. 250–254).

113. If time permits it will be profitable to study a series of sections through the internal capsule and basal ganglia. Figures 300–312 represent a series of sections cut approximately at right angles to the long axis of the brain stem. All these sections are below the level of the anterior limb of the internal capsule and all except the first pass through the subthalamus and the subthalamic portion of the internal capsule. In each the retrolenticular portion of the internal capsule is clearly defined, but the sublenticular portion is seen only in the lowest section of the series. As the series is followed from below upward the basis pedunculi becomes the subthalamic portion of the internal capsule, which does not possess an anterior limb, but consists of a broad plate of fibers slightly concave on the side toward the diencephalon. Figures 315, 318, and 321 represent three horizontal sections through the basal ganglia and internal capsule.

114. *Rhinencephalon.*—Study the olfactory portions of the brain to be seen on the surface of the cerebral hemisphere in the human and sheep's brain (Figs. 82, 83, 173, 197, 199; pp. 257–259). Study the hippocampus, alveus, and fimbria as they lie exposed in the inferior horn of the lateral ventricle of the sheep's brain (Figs. 179, 182). Open up the inferior horn of the lateral ventricle on the left side of this specimen so as to expose the hippocampus and fimbria. Raise the hippocampus and fimbria on both sides at the same time, leaving them still attached to the fornix. This should be done without damaging the underlying tela chorioidea of the third ventricle, which occupies the great transverse fissure. Examine the under surface of the hippocampus, fimbria, and fornix. Note that the two fimbriæ unite to form the triangular body of the fornix. The transverse fibers in this triangle constitute the hippocampal commissure (lyra). Note the fascia dentata and hippocampal fissure. Figure 204 will help you to interpret the parts seen in this dissection.

115. The *chorioid plexuses* of the prosencephalon are now fully exposed, and their relations to each other and the brain ventricles can be readily studied (Figs. 154, 156, 178, 183, 184; pp. 208, 244).

116. Remove the tela chorioidea of the third ventricle and again identify the parts of the *thalamus* and *epithalamus* which may be seen from above (Fig. 91).

117. Replace the *fornix* and hippocampus in position and divide the fornix and what remains of the cerebral hemispheres by a sagittal section $\frac{1}{2}$ mm. to the right of the median plane. Take the left half of the preparation and, tearing away any portions of the right columna fornicis that may still be attached to the preparation, follow the left column of the fornix to the mammillary body. This can be accomplished by scraping away some of the medial surface of the thalamus (Fig. 204). At the same time expose the mammillothalamic tract. Remove the posterior part of the thalamus and the remainder of the brain stem by a cut made just caudal to the mammillothalamic tract, as indicated in Fig. 204. This gives a connected view of the entire fornix system. Find the cut surface of the hippocampal commissure and separate it for a few millimeters from the rest of the fornix. Identify again the fimbria, fascia dentata, hippocampal fissure and hippocampal gyrus, and study the fornix as a whole (Figs. 200, 203; p. 262).

118. Study the *septum pellucidum* in the right half of the human brain (Fig. 154; p. 263). Also locate the anterior commissure.

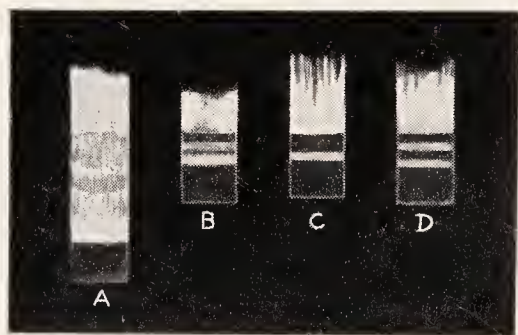

Fig. 370.—Diagram showing the differences in thickness and in the arrangement of the lighter and darker bands in the human cerebral cortex in different regions as seen with the naked eye: A, Motor cortex from anterior central gyrus; B, sensory cortex from the posterior central gyrus; C, visual cortex from the region of the calcarine fissure; D, auditory cortex from the anterior transverse temporal gyrus. (Redrawn after Elliot Smith.)

119. Dissect the *anterior commissure* in the right lateral half of the sheep's brain. Locate the commissure on the median surface and by blunt dissection follow it to the olfactory bulb (Fig. 199; p. 264).

120. In the frontal sections of the left cerebral hemisphere of the human brain study the relations of the septum pellucidum, fornix, fimbria, hippocampus, and anterior commissure (Figs. 186–190, 352–362).

121. *The Cerebral Cortex*.—On the right hemisphere of the human brain identify the motor, somesthetic, auditory, and visual centers (Figs. 220, 221; pp. 282–285). With a scalpel remove a cube of cortex and subjacent white matter from each of these areas. Each block should measure about 1 cm. in each dimension. With a sharp razor make a section through each of these blocks at right angles to the surface of the cortex and perpendicular to the long axis of the gyrus from which the block was cut. Note the differences in thickness of the cortex in the various regions. Observe the white striations in the cortex, and note how these differ in the several specimens (Fig. 370). Study the stained and mounted sections of the cerebral cortex which are furnished you. What details of cell and fiber lamination do these preparations show, and how does this lamination differ in the several regions of the cortex? (See Figs. 215, 216; pp. 275–280.)

122. *Association Fibers* (Figs. 226–229; p. 290).—If the human brain is reasonably well preserved the larger bundles of association fibers may be easily exposed by dissection. This can be done on the right hemisphere. But if the material is very soft this half of the brain can more profitably be laid into a series of horizontal sections and these used for a review of the form and relations of the component parts of the cerebral hemisphere. If the material is fairly well preserved, make the following review dissection and at the same time expose and study the various bundles of association fibers.

123. *Review Dissection of the Human Brain*.—Take the right half of the human brain and scrape away the cerebral cortex from a portion of the dorsal surface of the frontal lobe. This will expose the short association or arcuate fibers (Fig. 226).

124. Now make a horizontal section through the hemisphere parallel to the dorsal surface of the corpus callosum and $\frac{3}{8}$ inch dorsal to it. Note the *centrum semiovale*. Scrape away the cortex of the gyrus cinguli and the white matter immediately subjacent to it. In making this dissection carry the orangewood stick in an anteroposterior direction, removing the white matter a little at a time until a longitudinal bundle of fibers, the *cingulum*, is exposed (Fig. 174). The indusium griseum and striæ longitudinales should now be uncovered.

125. Remove the cingulum, scrape away the indusium griseum, and expose the radiation of the corpus callosum as indicated on the right side of Fig. 174, but do not cut the sagittal strata or expose the tapetum at this time.

126. Using tissue forceps and starting at the cut surface, pull away small pieces of the parietal operculum by upward traction. Note the bundles of transverse fibers which enter this operculum from the corpus callosum and internal capsule. These intersect at right angles with the fibers of the *superior longitudinal fasciculus* which should come into view as the dissection progresses (Fig. 174). The transverse bundles should be made to break off at the point where they pass through the superior longitudinal fasciculus. Complete the dissection of this fasciculus, carrying the dissecting instrument in the direction of its fibers. Now demonstrate the intersection of the corona radiata with the radiation of the corpus callosum (Fig. 174). By this dissection the insula and the dorsal surface of the temporal lobe have been exposed. Note in particular the transverse temporal gyri.

127. Now dissect away the dorsal part of the temporal lobe and remove the insula. This will expose the *uncinate and inferior occipitofrontal fasciculi* as well as the *external capsule* (Fig. 227). These fiber bundles can best be displayed by carrying the dissecting instrument in the direction of the fibers. Complete the dissection of the corona radiata.

128. Now turn the specimen over and make a dissection of the *column of the fornix and the mammillothalamic tract* as in Fig. 205, but do not cut away the brain stem as indicated in that figure.

129. *Dissection of the Internal Capsule from the Medial Side* (Fig. 195).—Tear away the fornix and septum pellucidum, opening up the lateral ventricle. With the brain knife cut away a slice from the medial surface of the hemisphere, varying in thickness from $\frac{1}{4}$ inch at the frontal end to $\frac{1}{2}$ inch at the occipital end, cutting through the corpus callosum and into the ventricle, but not into the basal ganglia. With a scalpel and tissue forceps remove what remains of the medial wall of the lateral ventricle,

except in the inferior horn. Grasp with tissue forceps the stria terminalis in the rostral end of the sulcus terminalis and tear it away, carrying the forceps toward the occipital pole. By blunt dissection remove the thalamus and subthalamus as well as the tegmentum and corpora quadrigemina of the mesencephalon. In scraping away these parts carry the dissecting instrument from the sulcus terminalis in a ventral direction. This will uncover the basis pedunculi and its continuation into the internal capsule. The fibers of the thalamic radiation will be broken off at the point where they enter the internal capsule (Fig. 195). Remove the ependymal lining of the posterior horn of the ventricle and uncover the tapetum. Scrape away the caudate nucleus, carrying the dissecting instrument in the direction of the fibers of the internal capsule (Fig. 195). Trace the anterior commissure to the point where it disappears under the anterior limb of the internal capsule. Study the internal capsule as seen from the medial surface, and note particularly the direction of the fibers, the anterior limb, the posterior limb, the posterior thalamic radiation, and the curved ridge which represents the genu.

130. Now turn again to the lateral side of the specimen (Fig. 227), and grasping with tissue forceps individual strands of the uncinate fasciculus in the temporal lobe strip them forward into the frontal lobe. Remove the entire fasciculus in this manner. In the same way strip away the fibers of the inferior occipitofrontal fasciculus, beginning in the frontal lobe and tracing them toward the occiput. Strip off the fibers of the external capsule and expose the lentiform nucleus and the corona radiata (Fig. 194). Pay special attention to the fibers of the corona radiata which come from the sublenticular part of the internal capsule and enter the temporal lobe. Follow the anterior commissure to the point where it disappears under the lentiform nucleus.

131. Remove what remains of the temporal lobe and examine the hippocampus, fimbria, and inferior horn of the lateral ventricle from the dorsal surface (Fig. 201).

132. Next scrape away the lentiform nucleus and trace the basis pedunculi into the internal capsule (Fig. 88). Study the corona radiata, internal capsule, and basis pedunculi from both sides of this preparation. The thalamus and the caudate and lentiform nuclei produce well-marked impressions on the internal capsule (Figs. 88, 195).

CLINICAL ILLUSTRATIONS

“The charm of neurology, above all other branches of practical medicine, lies in the way it forces us into daily contact with principles. A knowledge of the structure and functions of the nervous system is necessary to explain the simplest phenomena of disease, and this can be only attained by thinking scientifically” (Henry Head). An excellent review of anatomic neurology can be obtained by a study of a series of neurologic patients and an attempt to interpret their symptoms in terms of damaged cell masses and fiber tracts. The following brief case histories may serve in lieu of actual patients. Each will be found to illustrate some important facts concerning the organization of the nervous system.

CASE I

133. A boy, five years old, complained of pain in the back and legs and had a fever of 102° F. The following morning he was unable to get out of bed and he could not move his right leg. Examination showed no disturbance in the movements of the head and neck, arms, or left leg, but there was complete paralysis of the right

thigh, leg, and foot. Muscular tone was greatly reduced and the tendon reflexes (knee-jerk and Achilles' tendon reflex) were abolished in the right lower extremity. After three weeks he was able to flex and adduct the right thigh and extend the knee, but no other movements returned in that extremity, and at the end of a month the muscles of the foot and leg and of the back of the thigh were relaxed and showed the reaction of degeneration and marked atrophy. Aside from the pain suffered at the time of the onset there were no sensory disturbances.

The initial pain indicates that the dorsal nerve roots or their connections within the spinal cord were irritated to some extent by the inflammatory reaction, but the

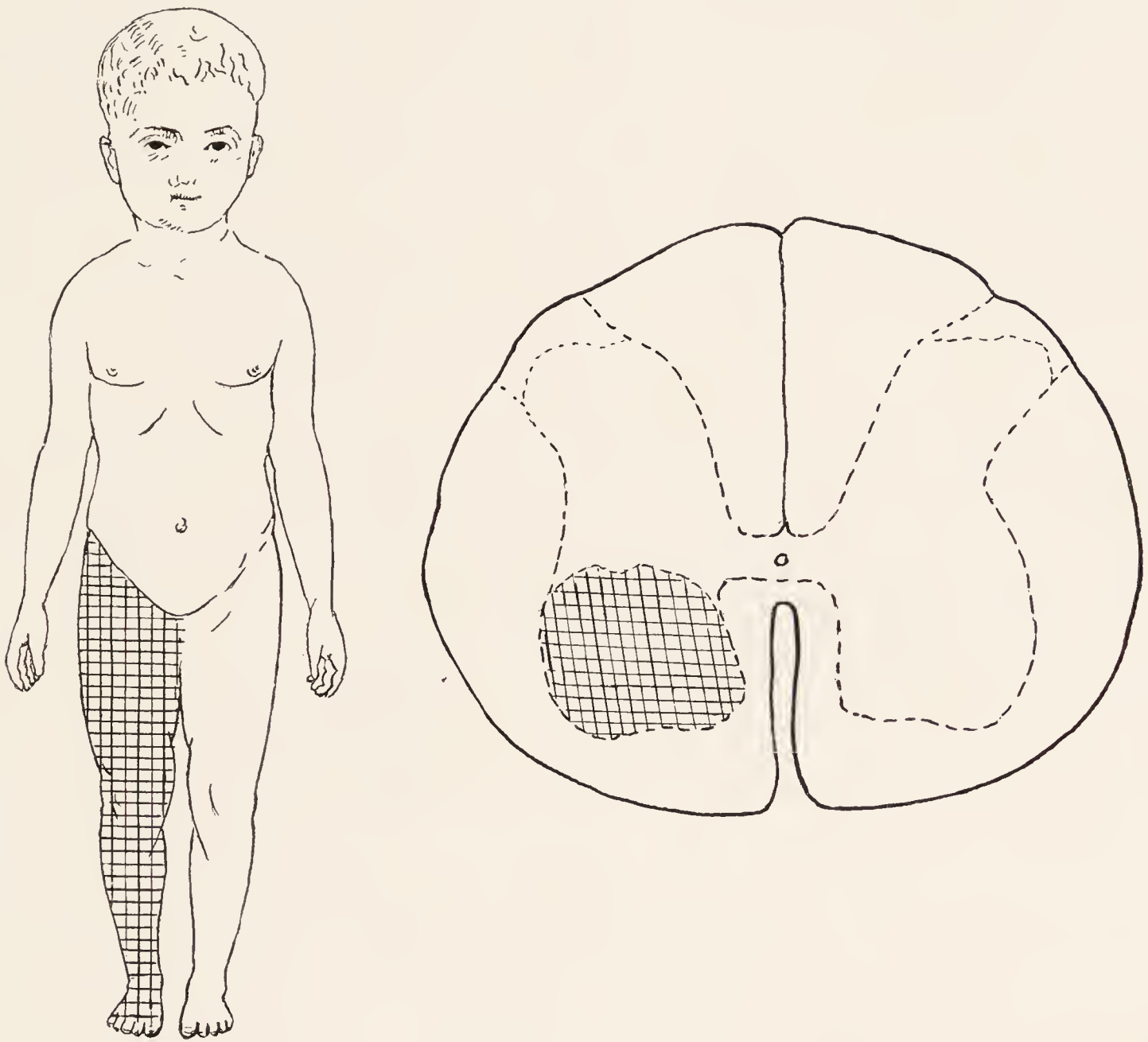

Fig. 371.--Case I.

absence of any permanent sensory disturbances shows that these parts suffered no serious damage.

The lesion obviously involved the somatic motor apparatus for the right lower extremity. The path for impulses initiating voluntary movements consists of two sets of neurons: (1) upper motor neurons with cells in the motor center of the cerebral cortex and axons in the pyramidal tracts; and (2) lower motor neurons (primary motor neurons) with their axons running through the peripheral nerves to the muscles. When the upper set is destroyed the resulting paralysis is of the spastic type. There is increased muscle tone, increased resistance to passive movement, and the tendon reflexes, such as the knee-jerk and Achilles' tendon reflex, are exaggerated. There is

no atrophy of the muscles and their electric reactions are normal. When the lower motor neurons are destroyed the resulting paralysis is of the flaccid type. The muscles are relaxed, shrink in size, and become atrophic. The tendon reflexes are abolished.

The muscles can no longer be stimulated by the faradic current, but respond to galvanic stimulation with a slow contraction; and the anodal contraction on closure is greater than the kathodal ($ACC > KCC$). This sort of response is characteristic of muscles which have been deprived of their motor innervation and is called the reaction of degeneration.

In the case under consideration was it the upper or lower motor neuron which was affected, and why? If the lesion had been in the peripheral nerves where sensory and motor fibers are mingled together there would have been more or less loss of sensation in the affected limb. Where, then, must the lesion have been located? What nerve-fibers would be found degenerated? Which segments of the cord were involved at the onset, and in which of these did the inflammation subside without causing a complete destruction of the motor elements? (See Fig. 54.)

Diagnosis.—Acute anterior poliomyelitis, an infectious disease of children with inflammation affecting chiefly the anterior gray columns of the spinal cord.

CASE II

134. A man of forty-two years noticed an increasing stiffness in the legs. The feet could not be lifted from the ground, but were dragged along, the entire leg moving

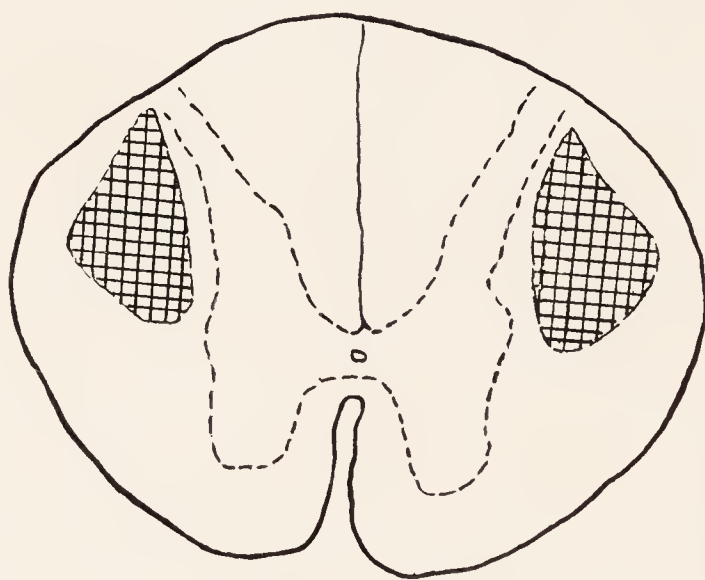

Fig. 372.—Case II.

as one piece from the hip. No sensory disturbances were noted. Examination showed loss of voluntary control of the muscles of the legs, which were rigid and offered marked resistance to passive movements. The knee-jerk and Achilles' tendon reflex were markedly exaggerated. There was no atrophy of the affected muscles. Sensation was normal throughout.

Obviously the somatic motor apparatus was at fault in this case. Did the lesion involve the upper or lower neurons, and why? Why would you look for the defect in the spinal cord rather than in the brain? (See p. 312.) What tracts were involved?

Diagnosis.—Lateral sclerosis, a disease characterized by a selective degeneration of the lateral pyramidal tracts beginning in the lower levels of the cord and progressing slowly upward.

CASE III

135. A blacksmith, aged forty-eight, presented himself for treatment of a burn on his right hand caused by his having picked up a hot iron. He did not feel either heat or pain at the time, nor has the burn since caused him any pain. Examination showed a loss of pain and temperature sensibility over the thorax and both upper extremities. There was no disturbance of tactile sensibility, no ataxia nor loss of the sense of posture or of passive movement. The knee-jerk was normal and there was no disturbance of motor functions except that there was weakness and atrophy of the small muscles of both hands.

Does this paralysis with atrophy of the intrinsic muscles of the hand indicate an upper or a lower motor neuron lesion? Why would you locate this lesion in the eighth

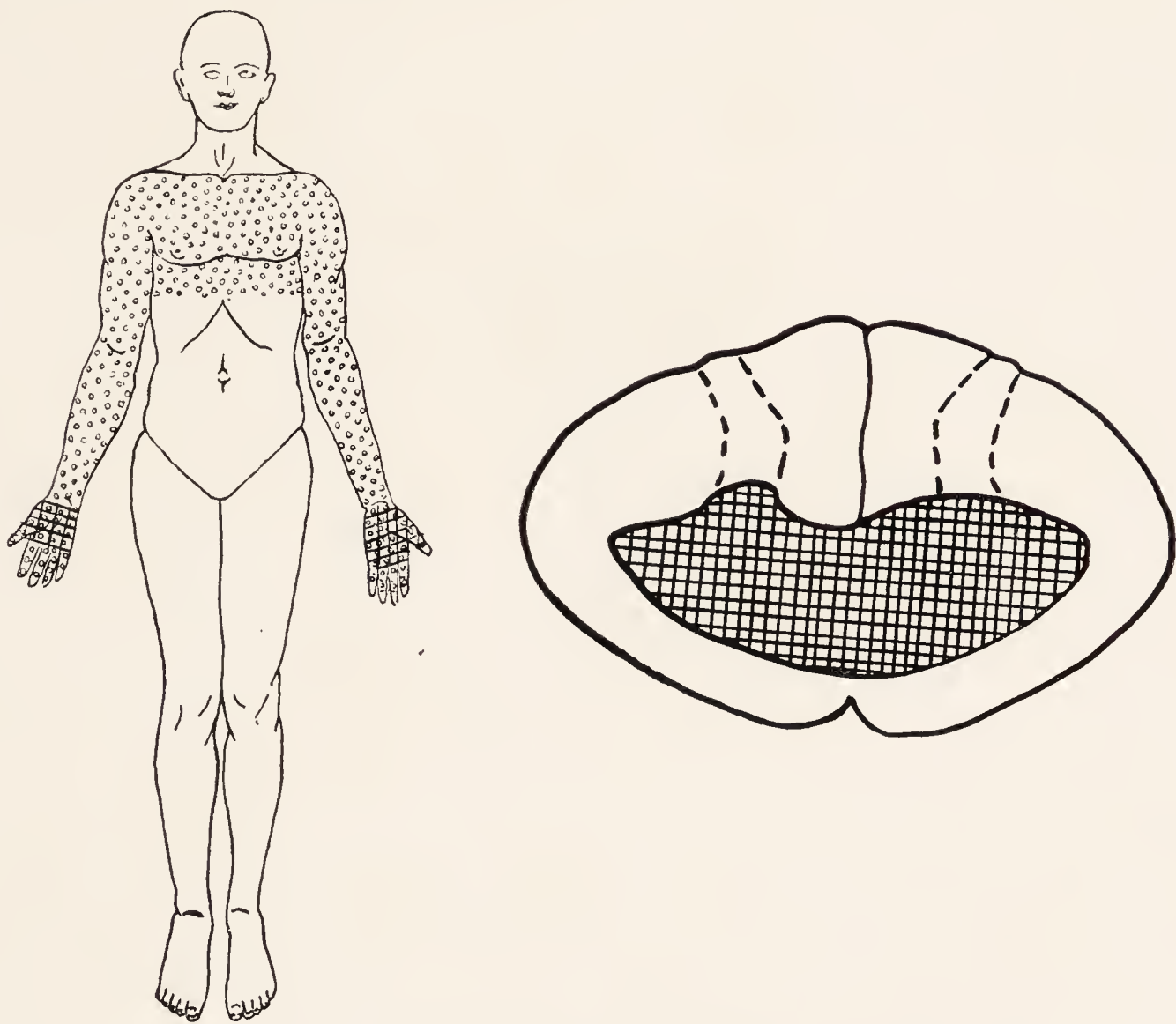

Fig. 373.—Case III.

cervical and first thoracic segments of the cord? What structures in these segments must have been destroyed?

The lesion also extended for some distance up and down the cord, but except in the two segments just mentioned it was confined to the gray matter around the central canal and to the commissures of the cord. Assuming that the centrally placed lesion extended from the fourth cervical to the sixth thoracic segment, how would you account for the loss of pain and temperature sensation in the thorax and upper extremities? Why were the proprioceptive impulses not interrupted? Why was not tactile sensibility disturbed? (See pp. 99–105, 294–297, 301–303.)

Diagnosis.—Syringomyelia, a disease of the spinal cord, characterized by cavity formation within the central gray matter. The cavity usually enlarges and involves

other parts of the gray matter and even the white substance of the spinal cord. In this case it invaded the anterior gray columns in the last cervical and first thoracic segments.

CASE IV

136. A man, aged thirty-four, noticed a tingling sensation in his feet and later suffered from shooting pains in his legs. After several months he experienced difficulty in walking in the dark, and when walking in the light it was necessary to watch the ground to keep from falling. Although his legs were as strong as ever he would stagger and sway from side to side as he walked. Examination disclosed no weakness nor atrophy of the muscles; but when relaxed they did not exhibit the normal tone. The knee-jerk was abolished. There was a complete loss of the sense of posture and passive movement and of the vibratory sense in the legs. When the skin of the leg was touched with the two points of a compass he could not recognize the duality of the contact nor accurately locate the area stimulated. Except for this loss of tactile localization and tactile discrimination there was not much disturbance of exteroceptive sensibility.

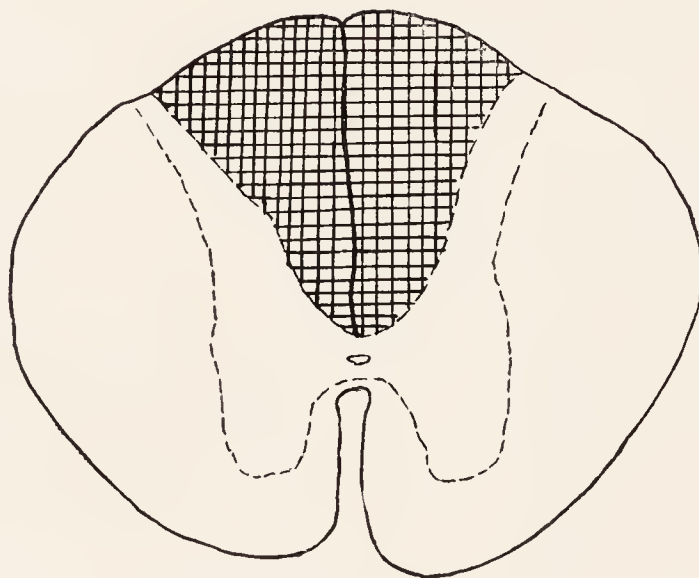

Fig. 374.—Case IV.

What evidence is there in this case of damage to the nerve-fibers in the posterior funiculus? How would you account for: (1) the incoördination of the movements of the legs in walking and (2) the loss of the sense of posture and passive movement? (See pp. 99–101.) The afferent impulses from the muscles, joints, and tendons act through spinal and cerebellar reflex arcs to maintain the normal muscular tone, and the cutting off of these impulses accounts for the atonic condition of the muscles. The knee-jerk was missing because the tendon reflexes cannot be elicited from atonic muscles and because the afferent limb of this reflex arc was damaged. The shooting pains early in the course of the disease were due to an irritation of the dorsal roots.

Diagnosis.—*Tabes dorsalis*, a disease of the dorsal roots resulting in a degeneration of the posterior funiculi of the spinal cord. The proprioceptive fibers suffer more serious damage than those of the exteroceptive group.

CASE V

137. A bartender, aged forty-six, received a stab wound in the back. Two years after the injury there still remained evidences of a lesion of the spinal cord. There was a wasting of the small muscles of the right hand. In the right leg there was spastic

paralysis with an increase of the knee-jerk together with a loss of the sense of posture and of passive movement. On the left side there was no paralysis nor muscular wasting, and the reflexes were normal. There was a loss of sensibility to pain, heat, and cold over the entire left half of the body as high as the level of the third rib, but no disturbance of proprioceptive sensibility. All cutaneous sensibility was abolished over a strip along the ulnar side of the right arm, but except for this area tactile sensibility was normal over the entire body.

What does the atrophy of the small muscles of the right hand indicate? What kind of paralysis? What neurons must have been involved? Compare with Case III. What side of the cord was the lesion on? What segments of the cord must have been

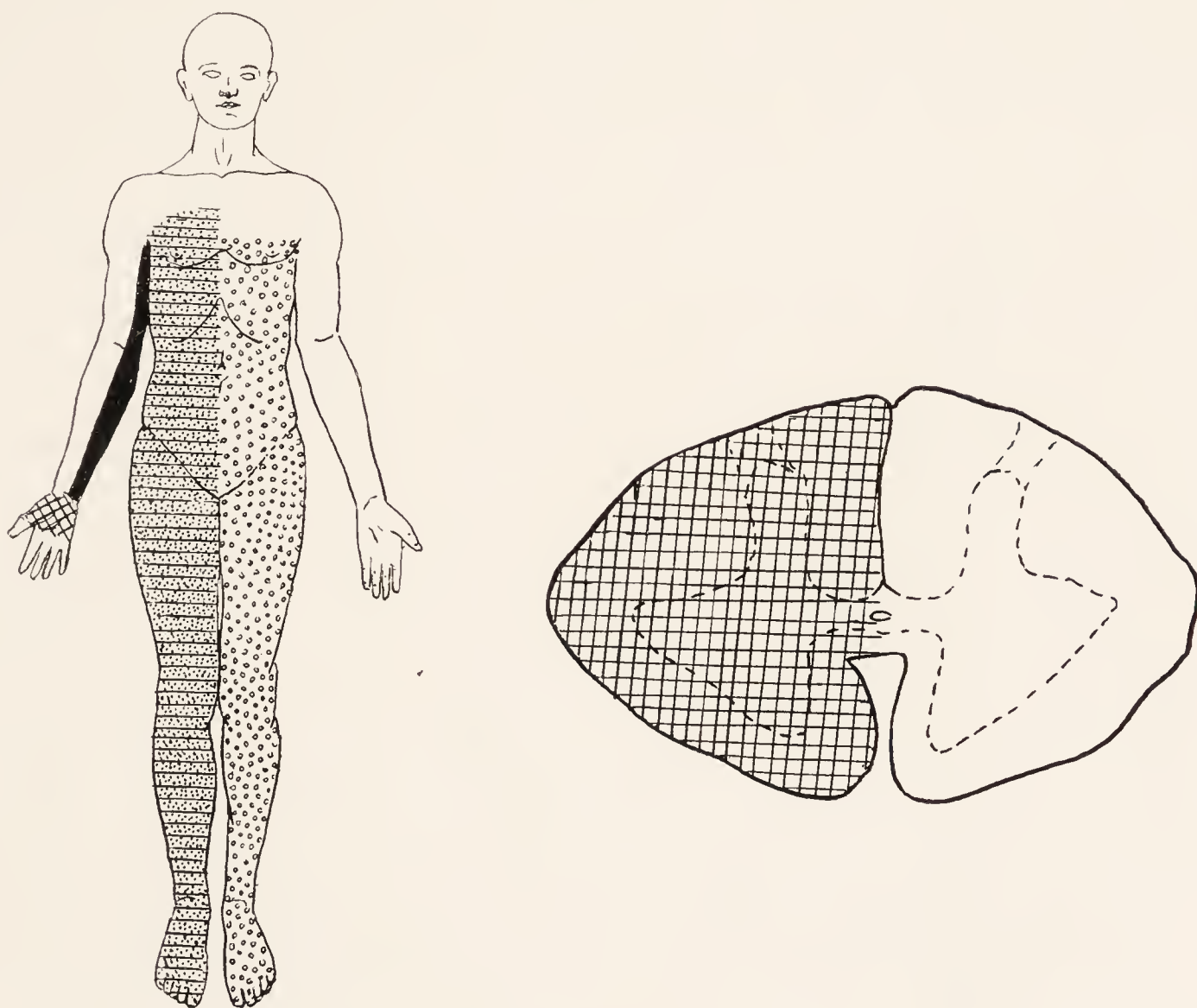

Fig. 375.—Case V.

involved? Could the spastic paralysis of the right leg have been produced by the same lesion, assuming that the lesion was large enough to involve the entire lateral half of the cord at that level? Give your reasons.

What does the loss of sensibility to pain, heat, and cold on the left and of proprioceptive sensibility on the right indicate as to the side of the cord on which the lesion was located? Taking into consideration the fact that in unilateral lesions of the cord the upper limit of analgesia is usually one or two segments below the lesion, at approximately what level was the lesion situated? How does this level correspond with that deduced from the atrophic paralysis in the hand? Can all the symptoms be explained on the basis of a unilateral lesion? If so, how do you account for the loss of proprioceptive sensibility on one side of the body and of pain and temperature sen-

sibility on the opposite side? What tracts must have been involved? Compare Fig. 375 with Fig. 40 and explain the loss of all cutaneous sensibility along the ulnar side of the right arm. Why was tactile sensibility normal over all the rest of the body? (See p. 296.)

Which tracts would you expect to find degenerated above this lesion and which would degenerate below?

Diagnosis.—A unilateral lesion involving the eighth cervical and first thoracic segments of the spinal cord on the right side.

CASE VI

138. A woman of sixty-three years while working about the house suddenly fell to the floor and was unable to rise. She had difficulty in speaking and her left arm and leg were paralyzed. An examination made two months after the onset of the symp-

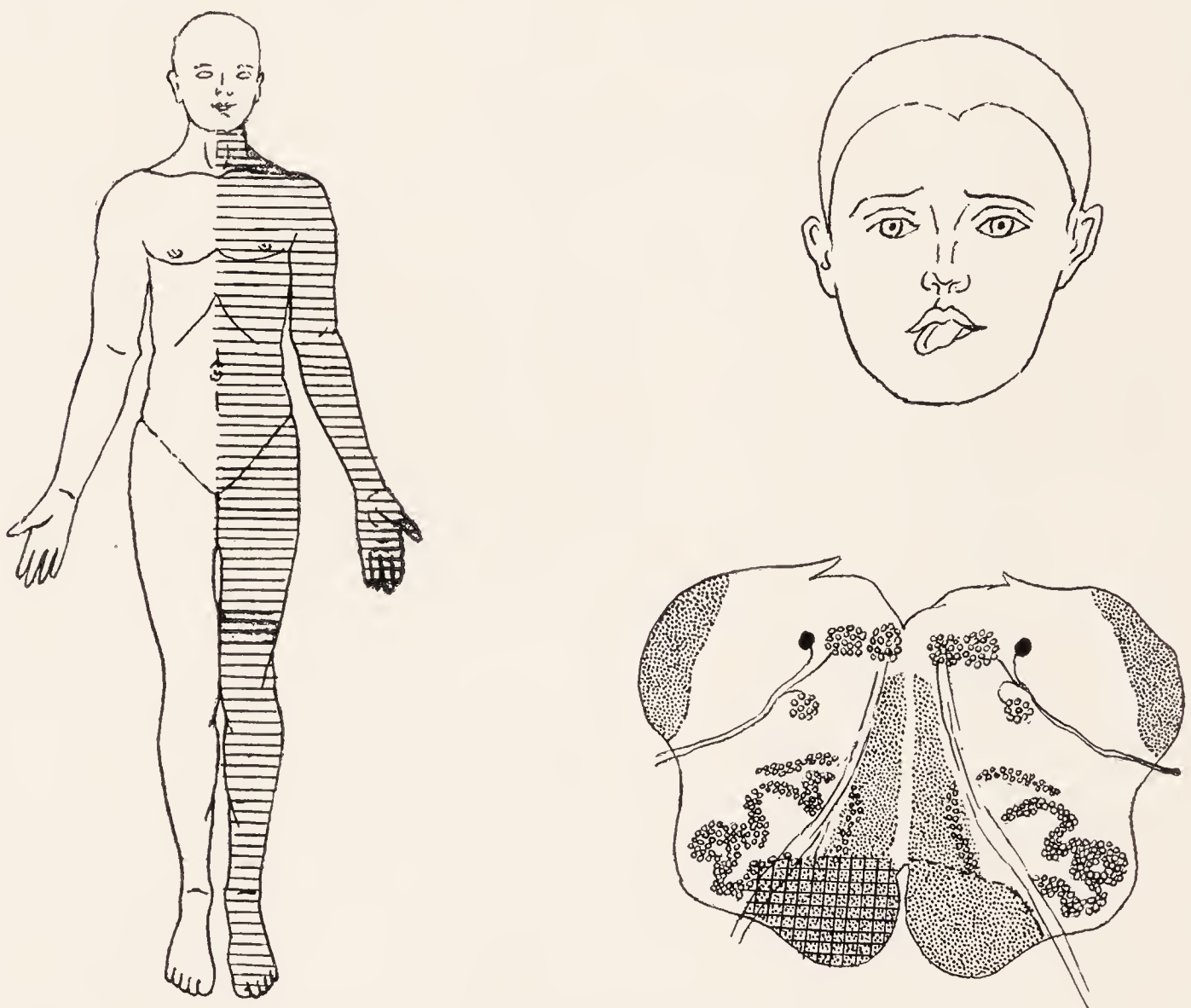

Fig. 376.—Case VI.

toms showed a spastic paralysis of the left arm and leg. The tone of the muscles in these limbs was much increased and there was an exaggeration of the tendon reflexes. When the tongue was protruded it turned to the right due to paralysis of its musculature on that side. The right half of the tongue was much atrophied.

The involvement of both the arm and the leg on one side speaks for a brain lesion. (See p. 312.) What type of paralysis was exhibited by the arm and leg, and what neurons must have been involved? On which side of the brain was the lesion located? What evidence is there as to the level of the lesion? What type of paralysis was ex-

hibited by the right half of the tongue, and what nerve was affected? How does this help to locate the lesion? How could you explain the symptoms from a lesion occupying the area outlined in Fig. 376? What nerve-fibers underwent degeneration, and in what direction?

Diagnosis.—Crossed hypoglossal paralysis due to a vascular lesion in the right side of the medulla oblongata involving the pyramid and the emerging fibers of the hypoglossal nerve.

CASE VII

139. A man, sixty-seven years old, suffered an apoplectic stroke and was unconscious for several hours. After recovering consciousness he could not speak and his right arm and leg were paralyzed. After a few days his speech returned, though he had

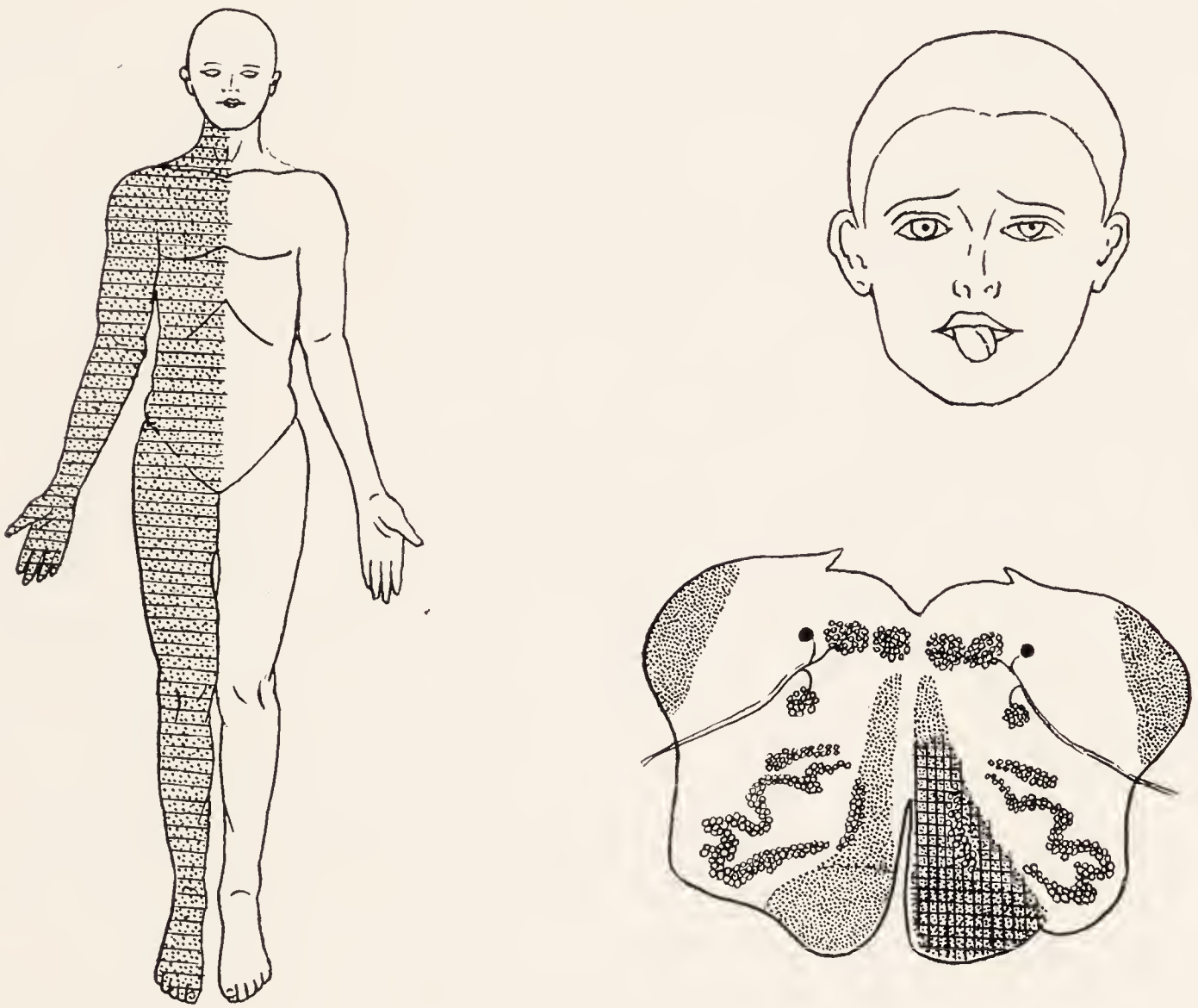

Fig. 377.—Case VII.

considerable difficulty in using his tongue. An examination made six weeks after the seizure showed a spastic paralysis of the right arm and leg with increased muscle tone and exaggerated tendon reflexes. When protruded the tongue turned to the left and the musculature of its left side showed atrophy. There was no paralysis of the soft palate, pharynx, or larynx. Pain and temperature sensibility were normal over the entire body, but there was a loss of the sense of posture and of passive movement (sensations from the muscles, joints, and tendons) and an impairment of tactile sensibility over all of the right side of the body except the head.

What can you deduce from the impairment of motor functions as to the location of the lesion? What tract in the medulla oblongata must have been included in the

lesion to give rise to the sensory symptoms? On which side was the lesion located? What parts of the medulla oblongata can you be sure were not involved judging from the absence of any disturbance of pain and temperature sensibility and from the absence of any paralysis in the soft palate, pharynx, and larynx?

What fibers underwent degeneration as a result of the lesion, and in what direction?

Diagnosis.—Crossed hypoglossal paralysis due to a vascular lesion in the left side of the medulla oblongata involving the pyramidal tract, medial lemniscus, and emerging fibers of the hypoglossal nerve.

CASE VIII

140. A man, aged fifty, suddenly became giddy and fell upon the floor, but did not lose consciousness. It was noted that he kept both eyes turned toward the left.

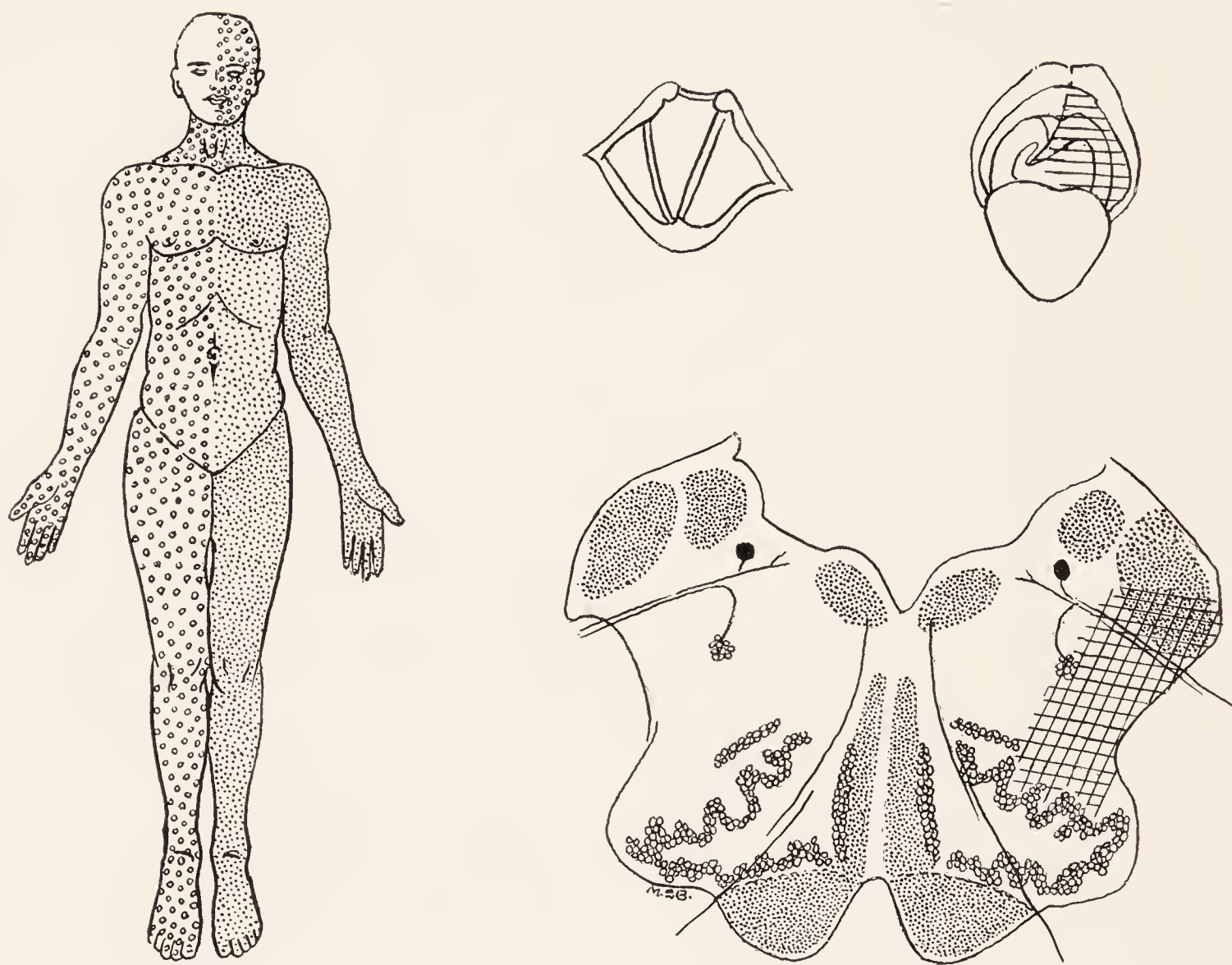

Fig. 378.—Case VIII.

On examination, eight weeks after the onset, the strength and tone of the muscles and the deep reflexes were normal and equal on the two sides, but there was a paralysis of the left vocal cord and of the left side of the soft palate. The finer movements of the left arm and leg were not perfectly coördinated. When walking or when standing with his eyes closed he would tend to fall to the left. There was a complete loss of pain and temperature sensibility over the left side of the face and the right side of the body below the head. Tactile sensibility was normal over the entire body.

The dizziness at the onset and the turning of both eyes (conjugate deviation) to the left indicate an irritation of the vestibular nuclei of the left side. The incoördination of the left arm and leg can be explained by a destruction of the dorsal and ventral spinocerebellar tracts on the left side. What does the paralysis of the left vocal cord

indicate as to the location of the lesion? (See Fig. 378; p. 171.) What nerve tract must have been destroyed to cause a loss of pain and temperature sensibility on the right side of the body, and in what part of the medulla must a lesion have been located to have involved this tract? Lesions in the lateral area of the medulla oblongata which destroy the spinal tract and nucleus of the trigeminal nerve cause loss of pain and temperature sensibility on the corresponding side of the face, but do not interfere with tactile sensibility. This indicates that pain and temperature sensations are probably mediated through the spinal nucleus and touch through the main sensory nucleus of the trigeminal nerve (Gerard, 1923).

Diagnosis.—Thrombosis of the posterior inferior cerebellar artery with a degeneration of the dorsolateral area of the medulla on the left side. The degenerated area included the ventral and dorsal spinocerebellar tracts, the spinal tract and nucleus of the fifth nerve, the lateral spinothalamic tract, the nucleus ambiguus, and the emerging fibers of the vagus nerve. The caudal part of the vestibular nucleus was near enough to this area to have been irritated at the time the thrombosis occurred.

CASE IX

141. A man, aged forty-three, with a history of syphilitic infection, suffered from headache and attacks of vertigo and gradually developed a spastic hemiplegia on the

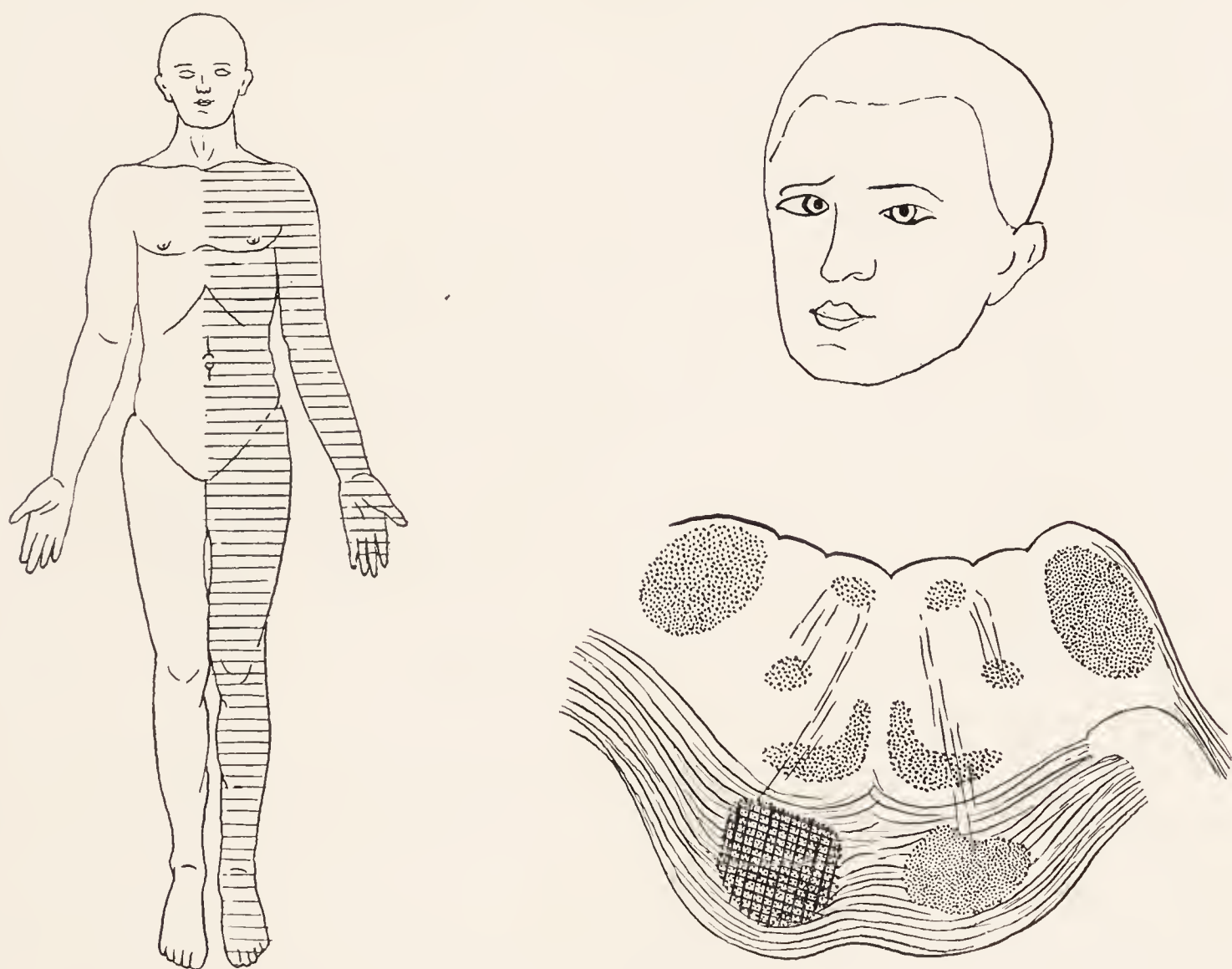

Fig. 379.—Case IX.

left side, with increased muscle tone and exaggerated tendon reflexes in the left arm and leg. After a while he began to see double and it was noted that his right eye was turned inward, indicating a paralysis of the right external rectus. He recovered under anti-syphilitic treatment.

Where would you locate a lesion causing these symptoms? What neurons would be involved?

Diagnosis.—Crossed paralysis involving the abducens nerve due to a syphilitic lesion in the ventral part of the pons on the right side.

CASE X

142. A woman, fifty-eight years old, suffered an apoplectic attack, following which she was paralyzed on the right side. An examination, made nine weeks after the attack, showed that she was unable to fully open the left eye because of a falling (ptosis) of the upper eyelid. The left eyeball was turned outward and slightly downward, indicating a paralysis of all the extrinsic ocular muscles except the external rectus and superior

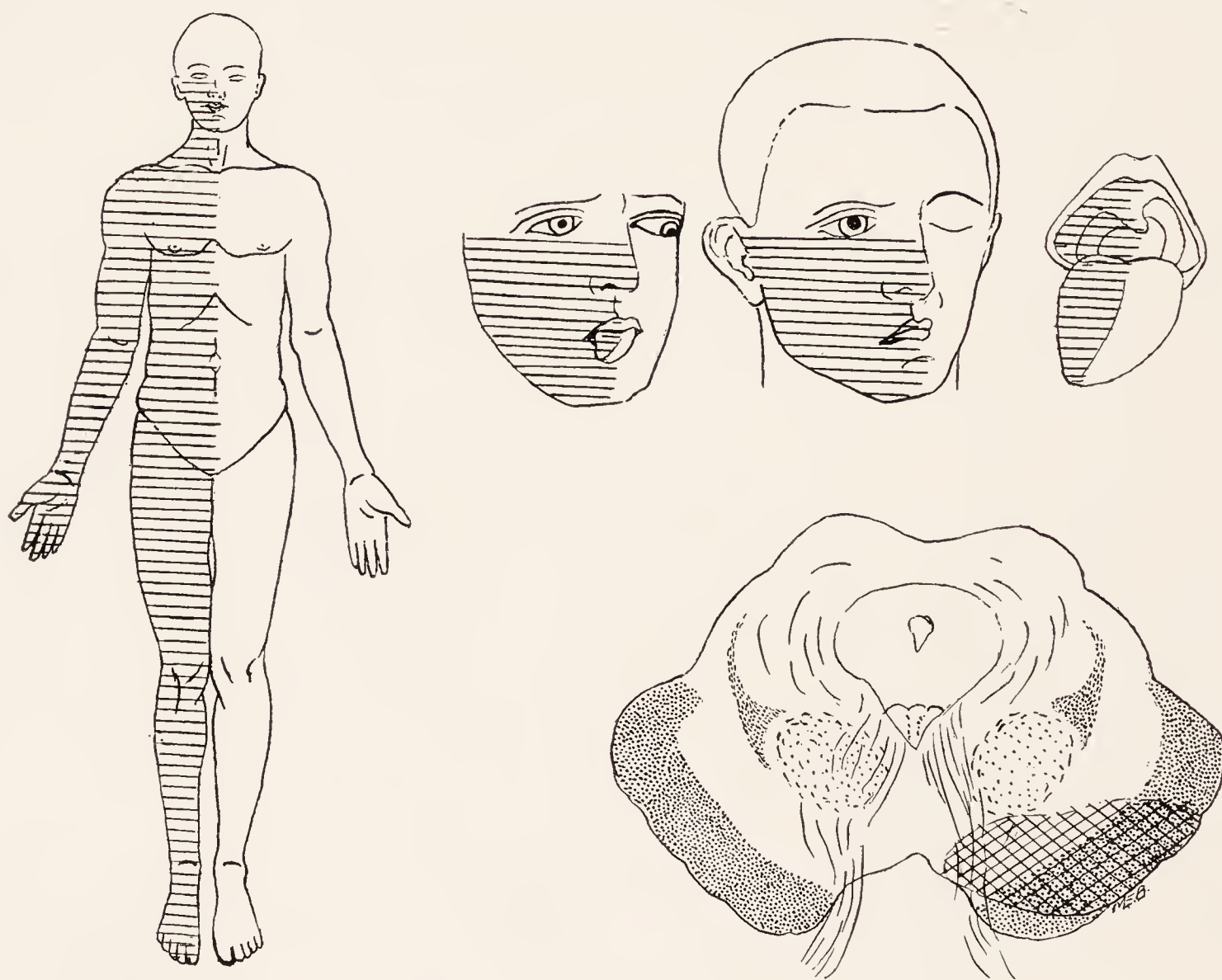

Fig. 380.—Case X.

oblique muscles. The left pupil was dilated. When protruded the tongue turned somewhat to the right, showing a weakness of the musculature of that side, but there was no atrophy.

On the right side there was a paralysis of the muscles of the lower part of the face, that is, of those below the eye. The fact that the upper group of facial muscles remained responsive to the will indicates that the paralysis was due to a lesion in the upper motor neuron. The portion of the facial nucleus which supplies the occipitofrontalis and the corrugator supercilii is activated by corticobulbar fibers from the motor cortex on both sides of the brain. Hence these muscles are not affected in facial paralysis unless either the seventh nerve or its nucleus is damaged.

The muscular tone and tendon reflexes were exaggerated in the right arm and leg.

What nerve supplies all of the extrinsic muscles of the eye except the external rectus and superior oblique? What nerve supplies the levator palpebræ superioris?

Impulses from this optic tract are interrupted in the internal capsule



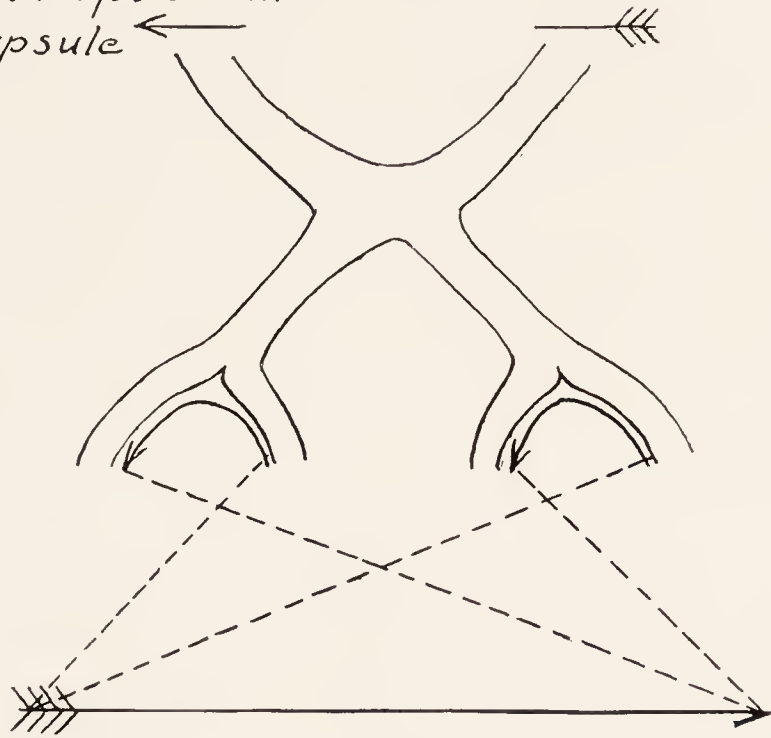

Blind to this half of the field

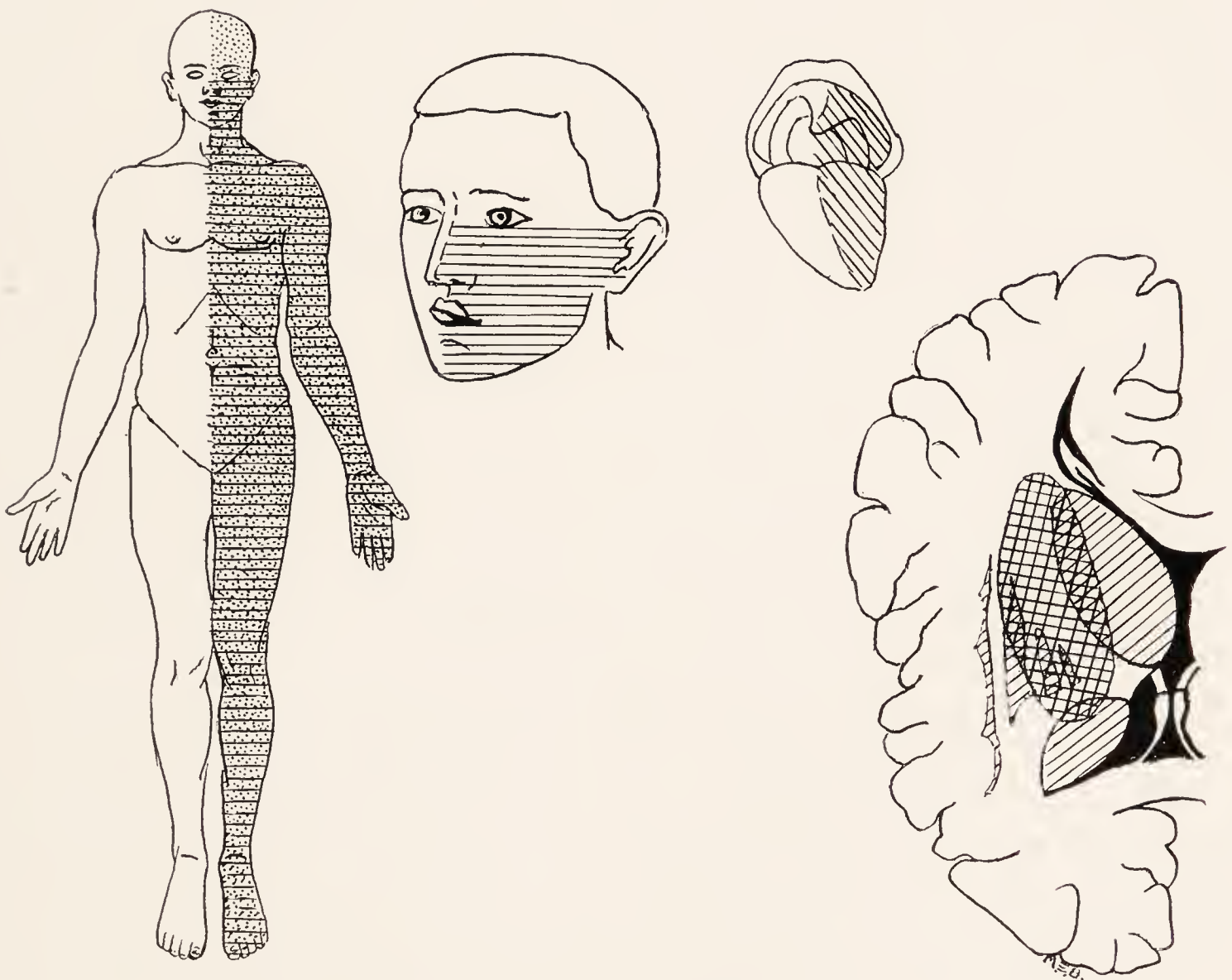

Fig. 381.—Case XI.

Where would you locate a rather restricted lesion causing a paralysis of the oculomotor nerve on the left and a spastic hemiplegia on the right side? How do you account for the lingual and facial paralysis? How do you explain the dilation of the pupil?

Diagnosis.—Crossed paralysis involving the oculomotor nerve (Weber's syndrome) due to a vascular lesion in the basis pedunculi involving the emerging fibers of the third nerve.

CASE XI

143. A woman, sixty-five years old, while engaged in a heated argument with a neighbor, suddenly fainted. She remained comatose for thirty-six hours. When consciousness returned she was unable to move the left arm or leg. An examination, made six weeks after the seizure, showed a spastic paralysis of the left arm and leg with increased muscle tone and exaggerated tendon reflexes. When protruded the tongue turned to the left, but there was no atrophy. There was a left-sided facial paralysis involving the muscles below the eye. Sensation was impaired over the entire left

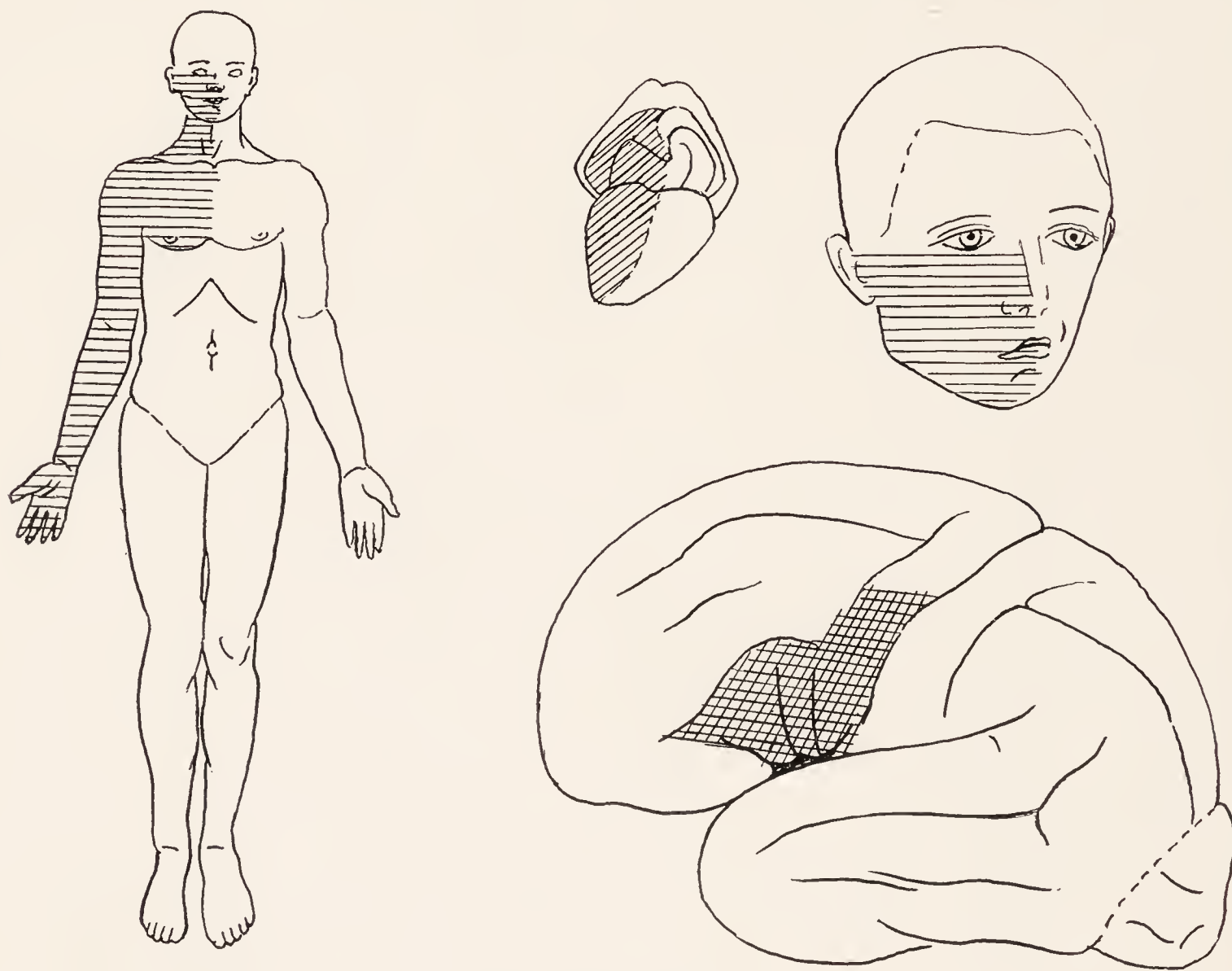

Fig. 382.—Case XII.

side of the body, including the face, but all forms of sensibility were not affected to the same degree. The sense of posture and passive movement was lost. Tactile sensibility was more defective than thermal, while pain was felt equally well on both sides. Tests showed that she was blind to all objects in the left half of the field of vision.

The motor symptoms indicate injury to two tracts. Which are they? Was the interruption to the visual path placed in front of or behind the optic chiasma, and why? (See p. 221.) Was the lesion located on the right or left side, and why? There is only one place where a lesion of moderate size could interrupt the two motor tracts, the paths for tactile, thermal and proprioceptive sensibility, and the visual pathway. At what place are these tracts all grouped very close together?

Diagnosis.—Hemorrhage into the internal capsule from the lenticulostriate artery.

CASE XII

144. A girl, eighteen years old, who had suffered from endocarditis, suddenly fainted and remained unconscious for several hours. Her mind remained clouded for nearly a week and she never recovered her speech. Examination, six months after the seizure, showed a spastic paralysis of the right arm and hand with increased muscle tone and exaggerated tendon reflexes. The tongue when protruded turned to the right, but there was no atrophy. There was paralysis of the lower facial muscles on the right side. Sensation was normal over the entire body.

Is the facial paralysis due to a lesion of the upper or lower motor neuron? Why? (See Case X.) What type of paralysis is seen in the tongue? The paralysis in the arm indicates an involvement of what group of neurons? These defects might have been produced by a lesion in the internal capsule or basis pedunculi. Why does the absence of any trouble in the leg speak against both of these places as possible locations? Where are the upper motor neurons spread out over a rather wide area and yet so arranged that those for the face and arm might be involved together while those for the leg escaped? On which side of the brain was the lesion located? What does the loss of ability to speak (aphasia) indicate? (See p. 286.) What would have been the difference in the symptoms if the lesion had been located in the corresponding area of the opposite side of the brain?

Diagnosis.—Embolism occluding branches of the middle cerebral artery supplying the lower half of the anterior central gyrus and Broca's area in the inferior frontal gyrus on the left side of the brain.

BIBLIOGRAPHY

- Adrian, E. D., 1931: The Messages in Sensory Nerve Fibers and Their Interpretation, *Proc. Roy. Soc. London, Series B*, vol. cix, p. 1.
- Adrian, E. D., and F. J. J. Buytendijk, 1931: Potential Changes in the Isolated Brain Stem of the Goldfish, *J. Physiol.*, vol. lxxi, pp. 121-135.
- Adrian, E. D., and B. H. C. Matthews, 1934: The Interpretation of Potential Waves in the Cortex, *J. Physiol.*, vol. lxxxix, pp. 440-471.
- Allen, W. F., 1919: Application of the Marchi Method to the Study of the Radix Mesencephalica Trigemini in the Guinea-pig, *Jour. Comp. Neurol.*, vol. xxx, p. 169.
- , 1923: Origin and Destination of the Secondary Visceral Fibers in the Guinea-pig, *Jour. Comp. Neurol.*, vol. xxxv, p. 275.
- , 1924: Distribution of the Fibers Originating from the Different Basal Cerebellar Nuclei, *Jour. Comp. Neurol.*, vol. xxxvi, p. 399.
- , 1927: Experimental-anatomical Studies on the Visceral Bulbospinal Pathway in the Cat and Guinea-pig, *Jour. Comp. Neurol.*, vol. xlii, p. 393.
- André-Thomas, M., 1936: Le faisceau rubro-spinal existe-t-il chez l'homme?, *Rev. Neur.*, vol. lxxv, p. 252.
- André-Thomas and Durupt, 1914: *Localisations cérébelleuses*, Paris.
- Arey, L. B., 1916: The Functions of the Efferent Fibers of the Optic Nerve of Fishes, *Jour. Comp. Neurol.*, vol. xxvi, p. 213.
- Bailey, P., and G. Hiller, 1924: The Interstitial Tissues of the Central Nervous System, *Jour. Nerv. Ment. Dis.*, vol. lix, p. 337.
- Bárány, R., 1912: Lokalisation in der Rinde der Kleinhirnhemisphären des Menschen, *Wiener klinische Wochenschrift*, Bd. xxv, p. 2033.
- Bard, P., 1928: A Diencephalic Mechanism for the Expression of Rage, with Special Reference to the Sympathetic Nervous System, *Am. J. Physiol.*, vol. lxxxiv, p. 490.
- Barnes, S., 1901: Degenerations in Hemiplegia with Special Reference to a Ventrolateral Pyramidal Tract, the Accessory Fillet, and Pick's Bundle, *Brain*, vol. xxiv, p. 463.
- Barris, R. W., 1934: The Frequency of Atypical Neurones in the Spinal Ganglia under Normal Conditions and after Lesions of the Roots, Nerves or Ganglia, *J. Comp. Neur.*, vol. lix, p. 325.
- Barris, R. W., W. R. Ingram, and S. W. Ranson, 1935: Optic Connections of the Diencephalon and Midbrain of the Cat, *J. Comp. Neur.*, vol. lxxii, p. 117.
- Bartelmez, G. W., and N. L. Hoerr, 1933: The Vestibular Club Endings in *Ameiurus*: Further Evidence on the Morphology of the Synapse, *Jour. Comp. Neurol.* lvii, p. 401.
- Batten, F. E., and G. Holmes, 1913: The Endogenous Fibers of the Human Spinal Cord (from the Examination of Acute Poliomyelitis), *Brain*, vol. xxxv, p. 259.
- Bayliss, W. B., 1918: *Principles of General Physiology*, New York.
- Bazett, H. C., B. McGlone, R. G. Williams, and H. M. Lufkin, 1932: Sensation, *Arch. Neurol. and Psychiat.*, vol. xxvii, p. 489.
- Beevor, C. E., and Victor Horsley, 1902: On the Pallio-tectal or Cortico-mesencephalic System of Fibers, *Brain*, vol. xxv, p. 436.
- Bell, C., 1811: *Idea of a New Anatomy of the Brain*, London.
- , 1844: *The Nervous System of the Human Body*, London.
- Bernheimer, S., 1904: Ueber Ursprung und Verlauf des Nervus oculomotorius im Mittelhirn, *Monatschrift f. Psych. u. Neurol.*, Bd. xv, p. 151.
- Bethe, A., 1903: *Allgemeine Anatomie und Physiologie des Nervensystems*, G. Thieme, Leipzig.
- Bielschowsky, M., 1919: Einige Bemerkungen zur normalen und pathologischen Histologie des Schweif und Linsenkerns, *Jour. f. Psychol. u. Neurol.*, xxv, 1.
- Bing, R., 1906: Experimentelles zur Physiologie der Tractus Spinocerebellares, *Arch. f. Anat. u. Physiol., Physiol. Abt.*, 1906, p. 251.
- , 1925: *Allgemeine Symptomatologie der Gehirnkrankheiten*, Mohr and Staehelin's Handbuch der inneren Medizin, Bd. 5, p. 111, Springer, Berlin, 1925.

- Bishop, G. H., P. Heinbecker, and J. L. O'Leary, 1933: The Function of the Non-myelinated Fibers of the Dorsal Roots, *Am. J. Physiol.*, vol. cvi, p. 647.
- Black, D., 1916: Cerebellar Localization in the Light of Recent Research, *Jour. Lab. and Clin. Med.*, vol. i, p. 467.
- , 1917: The Motor Nuclei of the Cerebral Nerves in Phylogeny, *Jour. Comp. Neurol.*, vol. xxvii, p. 467, and vol. xxviii, p. 379.
- Bodian, D., 1937: The Structure of the Vertebrate Synapse. A Study of the Axon Endings on Mauthner's Cell and Neighboring Centers in the Goldfish, *J. Comp. Neurol.*, vol. lxxviii, p. 117.
- Bolk, L., 1906: *Das Cerebellum der Säugetiere*, Gustav Fischer, Jena, 1906.
- Bolton, B., D. J. Williams, and E. Arnold Carmichael, 1937: Sympathetic Ganglionic Responses in Man, *Brain*, vol. lx, p. 39.
- Bolton, J. S., 1910: A Contribution to the Localization of Cerebral Function, Based on the Clinico-pathologic Study of Mental Disease, *Brain*, vol. xxxiii, pp. 26-147.
- , 1914: *The Brain in Health and Disease*, E. Arnold, London.
- Botterell, E. H., and J. F. Fulton, 1938: Functional Localization in the Cerebellum of Primates. III Lesions of Hemispheres (neocerebellum), *J. Comp. Neurol.*, vol. lxxix, p. 47.
- Brodmann, K., 1907: Die Kortexgliederung des Menschen, *Jour. f. Psychol. u. Neurol.*, Bd. x, p. 231.
- , 1909: *Vergleichende Lokalisationslehre der Grosshirnrinde*, Barth, Leipzig, 1909.
- , 1910: Feinere Anatomie des Grosshirns, *Lewandowsky's Handbuch der Neurologie*, Bd. v, pp. 206-307, Berlin, 1910.
- Brookover, Chas., 1914: The Nervus Terminalis in Adult Man, *Jour. Comp. Neurol.*, vol. xxiv, pp. 131-135.
- , 1917: The Peripheral Distribution of the Nervus Terminalis in an Infant, *Jour. Comp. Neurol.*, vol. xxviii, pp. 349-360.
- Brouwer, B., 1918: Klinisch-anatomische Untersuchung über den Oculomotoriuskern, *Ztschr. f. d. ges. Neurol. u. Psychiat.*, Bd. xl, p. 152.
- Brouwer, B., and W. P. C. Zeeman, 1926: The Projection of the Retina in the Primary Optic Neuron in Monkeys, *Brain*, vol. xlix, p. 1.
- Bruce, A. N., 1910: The Tract of Gowers, *Quart. Jour. Exper. Phys.*, vol. iii, p. 391.
- , 1914: Arcuate Nucleus in Man, the Anthropoid Apes, and the Microcephalic Idiot, *Rev. Neurol. and Psychiat.*, vol. xii, pp. 51-53.
- Bruce, A., and R. Muir, 1896: On a Descending Degeneration in the Posterior Columns in the Lumbo-sacral Region of the Spinal Cord, *Brain*, vol. xix, p. 333.
- Brun, R., 1925: *Das Kleinhirn: Anatomie, Physiologie und Entwicklungsgeschichte. II Die Bahnen und Verbindungen des Kleinhirns*, *Schweizer Arch. f. Neurol. u. Psychiat.*, Bd. xvii, p. 89.
- Buchanan, A. R., 1937: The Course of the Secondary Vestibular Fibers in the Cat, *J. Comp. Neurol.*, vol. lxxvii, pp. 183-204.
- Burns, B. I., 1935: The Distribution of Sympathetic Nerve Fibers to the Hind Limb of the Cat, *J. Comp. Neur.*, vol. lxi, p. 191.
- Cajal, S. R., 1890: Origen y terminación de las fibras nerviosas olfatorias, *Gac. sanitaria de Barcelona*, 1890.
- , 1900-06: *Studien über die Hirnrinde des Menschen*, Leipzig.
- , 1907: Die Struktur der sensiblen Ganglien des Menschen und der Tiere, *Ergebn. d. Anat. u. Entwcklmgsgesch.*, Wiesb., Bd. xvi, p. 177.
- , 1908: *Studien über Nervenregeneration*, Übersetzt von J. Bresler, Leipzig, 1908.
- , 1909: *Histologie du système nerveux de l'homme et des vertébrés*, vol. i, A. Maloine, Paris.
- , 1911: *Histologie du système nerveux de l'homme et des vertébrés*, vol. ii, A. Maloine, Paris.
- , 1928: *Degeneration and Regeneration of the Nervous System*, Oxford University Press, pp. 414-464.
- Campbell, A. W., 1905: *Histological Studies on the Localization of Cerebral Function*, Cambridge.
- Cannon, W. B., 1912: Peristalsis, Segmentation, and the Myenteric Reflex, *Amer. Jour. Physiol.*, vol. xxx, pp. 114-128.
- , 1929: *Bodily Changes in Pain, Hunger, Fear and Rage*, Appleton and Co., New York.

- Cannon, W. B., J. T. Lewis, and S. W. Britton, 1926: Studies on the Conditions of Activity in Endocrine Glands. XVII. A Lasting Preparation of the Denervated Heart for Detecting Internal Secretion, with Evidence for Accessory Accelerator Fibers from the Thoracic Sympathetic Chain, *Amer. Jour. Physiol.*, vol. lxxvii, p. 326.
- Carey, E. J., 1921: Studies on the Structure and Function of the Small Intestine, *Anat. Rec.* vol. xxi, p. 189.
- Carlson, A. J., and L. H. Braafladt, 1915: On the Sensibility of the Gastric Mucosa, *Amer. Jour. Physiol.*, vol. xxxvi, p. 153.
- Carpenter, F. W., and J. L. Conel, 1914: A Study of Ganglion Cells in the Sympathetic Nervous System with Special Reference to Intrinsic Sensory Neurones, *Jour. Comp. Neurol.*, vol. xxiv, pp. 269-281.
- de Castro, F., 1932: Sensory Ganglia of the Cranial and Spinal Nerves, *Penfield's Cytology and Cellular Pathology of the Nervous System*, vol. i, p. 93, Hoeber, New York.
- Chase, M. R., and S. W. Ranson, 1914: The Structure of the Roots, Trunk, and Branches of the Vagus Nerve, *Jour. Comp. Neurol.*, vol. xxiv, p. 31.
- Clark, S. L., 1926: Nissl Granules of Primary Afferent Neurones, *Jour. Comp. Neurol.*, vol. xli, p. 423.
- Clark, W. E. LeGros, 1932: An Experimental Study of Thalamic Connections in the Rat, *Phil. Trans. Roy. Soc. London, Series B*, vol. ccxxii, p. 1.
- , 1932: The Structure and Connections of the Thalamus, *Brain*, vol. lv, p. 406.
- Clarke, R. H., and Victor Horsley, 1905: On the Intrinsic Fibers of the Cerebellum, its Nuclei, and its Efferent Tracts, *Brain*, vol. xxviii, p. 13.
- Coghill, G. E., 1902: The Cranial Nerves of *Amblystoma Tigrinum*, *Jour. Comp. Neurol.*, vol. xii, pp. 205-289.
- , 1913: The Primary Ventral Roots and Somatic Motor Column of *Amblystoma*, *Jour. Comp. Neurol.*, vol. xxiii, pp. 121-143.
- , 1914: Correlated Anatomical and Physiological Studies of the Growth of the Nervous System of Amphibia, I, *Jour. Comp. Neurol.*, vol. xxiv, pp. 161-223.
- Collier, J., and F. Buzzard, 1901: Descending Mesencephalic Tracts in Cat, Monkey, and Man, *Brain*, vol. xxiv, p. 177.
- , 1903: The Degenerations Resulting from Lesions of Posterior Nerve Roots and from Transverse Lesions of the Spinal Cord in Man, *Brain*, vol. xxvi, p. 559.
- Cowdry, E. V., 1914: The Comparative Distribution of Mitochondria in Spinal Ganglion Cells of Vertebrates, *Amer. Jour. Anat.*, vol. xvii, p. 1.
- , 1932: The Neurone. *Penfield's Cytology and Cellular Pathology of the Nervous System*, vol. i, p. 3, Hoeber, New York.
- Crouch, R. L., 1934: The Nuclear Configuration of the Thalamus of *Macacus Rhesus*, *Jour. Comp. Neur.*, vol. lix, p. 451.
- Curran, E. J., 1909: A New Association Tract in the Cerebrum with Remarks on the Fiber Tract Dissection Method of Studying the Brain, *Jour. Comp. Neurol.*, vol. xix, p. 645.
- Cushing, H., 1903: The Taste Fibers and Their Independence of the N. Trigemini, *Johns Hopkins Hospital Bulletin*, vol. xiv, p. 71.
- , 1909: A Note Upon the Faradic Stimulation of the Postcentral Gyrus in Conscious Patients, *Brain*, vol. xxxii, pp. 44-54.
- , 1922: The Field Defects Produced by Temporal Lobe Lesions, *Brain*, vol. xlv, p. 341.
- Davis, L. E., 1921: An Anatomical Study of the Inferior Longitudinal Fasciculus, *Arch. Neur. and Psych.*, vol. v, p. 370.
- Davis, L., L. J. Pollock, and T. T. Stone, 1932: Visceral Pain, *Surg., Gynec., and Obst.*, vol. lv, p. 418.
- Davison, C., and I. Bieber, 1934: The Premotor Area: Its Relation to Spasticity and Flaccidity in Man, *Arch. Neurol. and Psychiat.*, vol. xxxii, p. 963.
- Dejerine, J., 1901: *Anatomie des Centres Nerveux*, Paris, 1901.
- , 1914: *Sémiologie des affections du système nerveux*, Paris, 1914.
- Detwiler, S. R., 1937: Application of Vital Dyes to the Study of Sheath Cell Origin, *Proc. Soc. Exper. Biol. and Med.*, vol. xxxvii, p. 380.
- Dogiel, A. S., 1896: Zwei Arten sympatischer Nervenzellen, *Anat. Anz.*, Bd. xi, pp. 679-687.
- , 1908: *Der Bau der Spinalganglien des Menschen und der Säugetiere*, Gustav Fischer, Jena.
- Donaldson, H. H., 1898: *The Growth of the Brain*, Chas. Scribner's Sons, New York.
- Donaldson, H. H., and D. J. Davis, 1903: A Description of Charts Showing the Areas of the Cross-sections of the Human Spinal Cord at the Level of Each Spinal Nerve, *Jour. Comp. Neurol.*, vol. xiii, p. 19.

- Dow, R. S., 1936: The Fiber Connections of the Posterior Parts of the Cerebellum in the Rat and Cat, *J. Comp. Neurol.*, vol. lxiii, p. 527.
- Dowd, L. W., 1929: The Development of the Dentate Nucleus in the Pig, *Jour. Comp. Neur.*, vol. xlviii, p. 471.
- Dusser de Barenne, J. G., 1924: Experimental Researches on Sensory Localization in the Cerebral Cortex of the Monkey, *Proc. Roy. Soc.*, vol. B, xcvi, p. 272.
- Eccles, J. C., 1936: Synaptic and Neuromuscular Transmission, *Ergebnisse der Physiol.*, Bd. xxxviii, p. 338.
- von Economo, C., 1911: Über dissoziierte Empfindungslähmung bei Ponsstumoren und über die zentralen Bahnen des sensiblen Trigeminus, *Jahrbücher f. Psychiatrie*, vol. xxxii, p. 107.
- , 1929: The Cytoarchitectonics of the Human Cerebral Cortex, Oxford University Press, London.
- , 1929: Der Zellaufbau der Grosshirnrinde und die progressive Cerebration, *Ergebnisse d. Physiol.*, Bd. xxix, p. 83.
- Edinger, L., 1887: On the Importance of the Corpus Striatum and the Basal Forebrain Bundle, *Jour. Nerv. and Ment. Diseases*, vol. xiv, p. 674.
- , 1911: Vorlesungen über den Bau der nervösen Zentralorgane des Menschen und der Tiere, F. C. W. Vogel, Leipzig.
- Edinger, L., and A. Wallenberg, 1903: Bericht über die Leistungen auf dem Gebiete der Anatomie des Centralnervensystems, 1901-02, p. 152.
- Essick, C. R., 1907: The Corpus Ponto-bulbare—A Hitherto Undescribed Nuclear Mass in the Human Hind Brain, *Amer. Jour. Anat.*, vol. vii, p. 119.
- Feiss, H. O., 1912: On the Fusion of Nerves, *Quart. Jour. Exp. Physiol.*, vol. v, p. 1.
- Ferraro, A., and S. E. Barrera, 1935: The Nuclei of the Posterior Funiculi in Macacus Rhesus Monkeys, *Arch. Neurol. and Psychiat.*, vol. xxxiii, p. 262.
- , 1936: Lamination of the Medial Lemniscus in Macacus rhesus, *J. Comp. Neurol.*, vol. lxiv, p. 313.
- Fisher, C., W. R. Ingram, and S. W. Ranson, 1935: The Relation of the Hypothalamico-Hypophyseal System to Diabetes Insipidus, *Arch. Neurol. and Psychiat.*, vol. xxxiv, pp. 124-163.
- , 1938: Diabetes Insipidus and the Neuro-hormonal Control of Water Balance, Edwards Brothers, Ann Arbor.
- Flechsig, P., 1896: Gehirn und Seele, Leipzig.
- , 1896: Die Lokalisation der geistigen Vorgänge, Leipzig.
- Foerster, O., 1927: Über die Vorderseitenstrangdurchschneidung, *Arch. f. Psych.*, vol. lxxxi, p. 707.
- , 1936: Symptomatologie der Erkrankung des Rückenmarks und seiner Wurzeln, *Handbuch der Neurol.*, Berlin, J. Springer, vol. v, p. 1.
- , 1936: The Motor Cortex in Man in the Light of Hughlings Jackson's Doctrines, *Brain*, vol. lix, p. 135.
- , 1936: Sensible corticale Felder, *Handbuch der Neurol.*, Berlin, J. Springer, vol. vi, p. 358.
- Foerster, O., and O. Gagel, 1932: Die Vorderseitenstrangdurchschneidung beim Menschen, *Ztschr. f. d. ges. Neurol. u. Psychiat.*, vol. cxxxviii, p. 1.
- Foix, C., and J. Nicolesco, 1925: Les Noyaux Gris Centraux et la Région Mésencéphalo-sous-optique, Masson, Paris.
- von Frey, M., 1925: Tastsinn, *Tabulæ Biologicae*, vol. II, p. 265, W. Junk, Berlin.
- Fritsch, G., and E. Hitzig, 1870: Über die elektrische Erregbarkeit des Grosshirns, *Arch. f. Anat., Physiol., u. Wissen. Med.*, 1870, p. 300.
- Fulton, J. F., 1935: A Note on the Definition of the "motor" and "premotor" Areas, *Brain*, vol. lviii, p. 311.
- , 1938: Physiology of the Nervous System, Oxford University Press, New York.
- Fulton, J. F., and R. S. Dow, 1937: The Cerebellum: A Summary of Functional Localization, *Yale J. Biol. and Med.*, vol. x, p. 89.
- Fulton, J. F., and M. A. Kennard, 1934: Study of Flaccid and Spastic Paralysis Produced by Lesions of the Cerebral Cortex in Primates, *Proc. Assn. for Research in Nerv. and Ment. Dis.*, vol. xiii, p. 158.
- Gagel, O., and G. Bodechtel, 1930: Die Topik und feinere Histologie der Ganglienzellgruppen in der Medulla oblongata und im Ponsgebiet mit einem kurzen Hinweis auf die Gliaverhältnisse und die Histopathologie, *Ztschr. f. d. ges. Anat.*, Abt. 1, vol. xci, p. 130.
- Gall, F. J., 1825: Sur les fonctions du cerveau, Paris.

- Gaskell, W. H., 1886: On the Structure, Distribution, and Function of the Nerves which Innervate the Visceral and Vascular Systems, *Jour. Physiol.*, vol. vii, p. 1.
- , 1908: *The Origin of Vertebrates*, Longmans, London.
- Gasser, H., 1935: Conduction in Nerves in Relation to Fiber Types, vol. on Sensation, *Proc. Assoc. Research in Nerv. and Ment. Dis.*, vol. xv, Williams and Wilkins, Baltimore.
- Gasser, H. S., and J. Erlanger, 1929: The Rôle of Fiber Size in the Establishment of a Nerve Block by Pressure or Cocaine, *Am. J. Physiol.*, vol. lxxxviii, p. 581.
- Gerard, M. W., 1923: The Intramedullary Course of the Painful, Thermal and Tactile Afferent Impulses of the Trigeminal Nerve, *Arch. Neur. and Psych.*, vol. ix, p. 306.
- Gerard, R. W., W. H. Marshall, and L. J. Saul, 1936: Electrical Activity of the Cat's Brain, *Arch. Neurol. and Psychiat.*, vol. xxxvi, p. 675.
- Gesell, R., J. Bricker, and C. Magee, 1936: Structural and Functional Organization of the Central Mechanism Controlling Breathing, *Am. J. Physiol.*, vol. cxvii, p. 423.
- Goldstein, K., 1910: Ueber die aufsteigende Degeneration und Querschnittsunterbrechung des Rückenmarks (Tractus spinocerebellaris posterior, Tractus spino-olivaris, Tractus spino-thalamicus), *Neurol. Centralblatt*, vol. xxix, p. 897.
- Gray, L. P., 1926: Some Experimental Evidence on the Connections of the Vestibular Mechanism in the Cat, *Jour. Comp. Neurol.*, vol. xli, p. 319.
- Grünbaum, A. S. F., and C. S. Sherrington, 1903: Observations on the Physiology of the Cerebral Cortex of the Anthropoid Apes, *Proc. Roy. Soc.*, vol. lxxii, p. 152.
- Hardesty, I., 1904: On the Development and Nature of the Neuroglia, *Amer. Jour. Anat.*, vol. iii, p. 229.
- Harrison, R. G., 1906: Further Experiments on the Development of Peripheral Nerves, *Amer. Jour. of Anat.*, vol. v, p. 121.
- , 1910: The Outgrowth of the Nerve-fiber as a Mode of Protoplasmic Movement, *Jour. Exp. Zool.*, vol. ix, p. 788.
- , 1910: The Development of Peripheral Nerve-fibers in Altered Surroundings, *Archiv f. Entw. d. Org.*, vol. xxx, zweiter Teil, p. 15.
- , 1935: On the Origin and Development of the Nervous System Studied by the Methods of Experimental Embryology, *Proc. Roy. Soc. London, Series B*, vol. cxviii, p. 155.
- Hatai, S., 1902: Number and Size of the Spinal Ganglion Cells and Dorsal Root Fibers of the White Rat at Different Ages, *Jour. Comp. Neurol.*, vol. xii, p. 107.
- Head, H., 1905: The Afferent Nervous System from a New Aspect, *Brain*, vol. xxviii, p. 99.
- , 1918: Sensation and the Cerebral Cortex, *Brain*, vol. xli, p. 57.
- Head, H., and G. Holmes, 1911: Sensory Disturbances from Cerebral Lesions, *Brain*, vol. xxxiv, p. 102.
- , 1911: A Case of Lesion of the Optic Thalamus with Autopsy, *Brain*, vol. xxxiv, p. 254.
- Head, H., and T. Thompson, 1906: The Grouping of Afferent Impulses Within the Spinal Cord, *Brain*, vol. xxix, p. 537.
- Held, H., 1909: *Die Entwicklung des Nervengewebes bei den Wirbeltieren*, Barth, Leipzig.
- Henschen, S. E., 1912: Spezielle Symptomatologie und Diagnostik der intrakraniellen Sehnahnaffektionen, *Lewandowsky's Handbuch der Neurologie*, Bd. III, p. 767, Springer, Berlin, 1912.
- Herrick, C. J., 1899: The Cranial and First Spinal Nerves of Menidia, *Jour. Comp. Neurol.*, vol. ix, pp. 153-455.
- , 1917: The Internal Structure of the Midbrain and Thalamus of Necturus, *Jour. Comp. Neurol.*, vol. xxviii, p. 215.
- , 1918: *An Introduction to Neurology*, W. B. Saunders Co., Philadelphia.
- , 1926: *The Brains of Rats and Men*, Univ. of Chicago Press.
- Herrick, C. J., and G. E. Coghill, 1915: The Development of Reflex Mechanisms in Amblystoma, *Jour. Comp. Neurol.*, vol. xxv, pp. 65-85.
- Herrick, C. J., and E. C. Crosby, 1918: *A Laboratory Outline of Neurology*, Philadelphia.
- Hines, M., 1923: The Development of the Telencephalon in *Sphenodon Punctatum*, *Jour. Comp. Neurol.*, vol. xxxv, p. 483.
- , 1937: The Motor Cortex, *Johns Hopkins Hospital Bulletin*, vol. lx, p. 313.
- Hinsey, J. C., 1927: Some Observations on the Innervation of Skeletal Muscle of the Cat, *Jour. Comp. Neurol.*, vol. xlv, p. 87.
- , 1930: Three Types of Fibers Going to Skeletal Muscle and its Blood-Vessels, *Proc. Assn. for Research Nerv. and Ment. Dis.*, vol. ix, p. 153.
- , 1937: The Central Auditory Pathways to the Temporal Lobes, *The Laryngoscope*, vol. xlvii, p. 378.

- Hinsey, J. C., S. W. Ranson, and R. F. McNattin, 1930: The Rôle of the Hypothalamus and Mesencephalon in Locomotion, *Arch. Neurol. and Psychiat.*, vol. xxiii, p. 1.
- Hoestermann, E., 1911: Zur Kenntnis der efferenten Kleinhirnbahnen, *Neurol. Zentralbl.*, 1911, p. 3.
- Hoff, E. C., 1932: The Distribution of the Spinal Terminals (Boutons) of the Pyramidal Tract, Determined by Experimental Degeneration, *Proc. Roy. Soc. London, Series B*, vol. cxi, p. 226.
- Holmes, Gordon, 1917: The Symptoms of Acute Cerebellar Injuries Due to Gunshot Injuries, *Brain*, vol. xl, p. 461.
- , 1922: Clinical Symptoms of Cerebellar Disease, *Lancet*, 1922, i, pp. 1177 and 1231, 1922, ii, pp. 59 and 111.
- Holmes, G., and W. P. May, 1909: On the Exact Origin of the Pyramidal Tracts in Man and Other Mammals, *Brain*, vol. xxxii, p. 1.
- Holmes, G., and W. T. Lister, 1916: Disturbances of Vision from Cerebral Lesions with Special Reference to the Cortical Representation of the Macula, *Brain*, vol. xxxix, p. 34.
- Horrax, G., 1915: A Study of the Afferent Fibers of the Body Wall and of the Hind Legs to the Cerebellum of the Dog by the Method of Degeneration, *Jour. Comp. Neurol.*, vol. ix, p. 307.
- Horsley, Victor, 1906: Note on the Tænia Pontis, *Brain*, vol. xxix, p. 28.
- , 1909: The Function of the So-called Motor Area of the Brain, *Brit. Med. Jour.*, 1909, ii, p. 125.
- Horsley, Victor, and R. H. Clarke, 1908: The Structure and Functions of the Cerebellum Examined by a New Method, *Brain*, vol. xxxi, pp. 45-124.
- Huber, G. C., 1899: A Contribution on the Minute Anatomy of the Sympathetic Ganglia of the Different Classes of Vertebrates, *Jour. Morph.*, vol. 16, pp. 27-90.
- , 1913: The Morphology of the Sympathetic Nervous System, XVIIth International Congress of Medicine, London, 1913, Sec. 1, p. 211.
- Huber, G. C., and E. C. Crosby, 1930: Somatic and Visceral Connections of the Diencephalon, *Proc. Assn. for Research in Nerv. and Ment. Dis.*, vol. ix, p. 199.
- Huber, G. C., and S. R. Guild, 1913: Observations on the Peripheral Distribution of the Nervus Terminalis in Mammalia, *Anat. Rec.*, vol. vii, p. 253.
- Ingalls, N. W., 1914: The Parietal Region in the Primate Brain, *Jour. Comp. Neurol.*, vol. xxiv, pp. 291-341.
- Ingram, W. R., F. I. Hannett, and S. W. Ranson, 1932: The Topography of the Nuclei of the Diencephalon of the Cat, *Jour. Comp. Neur.*, vol. lv, p. 333.
- Ingram, W. R., and S. W. Ranson, 1935: The Nucleus of Darkschewitsch and Nucleus Interstitialis in the Brain of Man, *Jour. Nerv. and Ment. Dis.*, vol. lxxxix, p. 125.
- Ingvar, Sven, 1918: Zur Phylo- und Ontogenese des Kleinhirns, *Folia Neuro-biologica*, Bd. xi, p. 205.
- Jacobsohn, L., 1909: Über die Kerne des menschlichen Hirnstamms, Anhang zu den Abh. Preuss. Akad. Wiss., Physik.-Math. Kl.
- Jelgersma, G., *Atlas anatomicum Cerebri humani*, Scheltema & Holkema, Amsterdam.
- Johnson, S. E., 1918: On the Question of Commissural Neurones in the Sympathetic Ganglia, *Jour. Comp. Neurol.*, vol. xxix, p. 385.
- , 1925: Experimental Degeneration of the Extrinsic Nerves of the Small Intestine in Relation to the Structure of the Myenteric Plexus, *Jour. Comp. Neurol.*, vol. xxxviii, p. 299.
- Johnson, S. E., and M. L. Mason, 1921: The First Thoracic White Ramus Communicans in Man, *Jour. Comp. Neurol.*, vol. xxxiii, p. 77.
- Johnston, J. B., 1901: The Brain of Acipenser, *Zoöl. Jahrb.*, Bd. xxv, pp. 1-204.
- , 1909: The Morphology of the Forebrain Vesicle in Vertebrates, *Jour. Comp. Neurol.*, vol. xix, p. 457.
- , 1909: The Radix Mesencephalica Trigemini, *Jour. Comp. Neurol.*, vol. xix, pp. 593-644.
- , 1912: The Telencephalon in Cyclostomes, *Jour. Comp. Neurol.*, vol. xxii, p. 341.
- , 1913: The Morphology of the Septum, Hippocampus, and Pallial Commissures in Reptiles and Mammals, *Jour. Comp. Neurol.*, vol. xxiii, p. 371.
- , 1914: The Nervus Terminalis in Man and Mammals, *Anat. Rec.*, vol. viii, p. 185.
- , 1923: Further Contributions to the Study of the Evolution of the Forebrain, *Jour. Comp. Neurol.*, vol. xxxv, p. 337.
- Jolly, W. A., 1911: On the Time Relations of the Knee-jerk and Simple Reflexes, *Quart. Jour. Exp. Physiol.*, vol. iv, p. 67.

- Kadanoff, D., 1929: Histologische Befunde zur Ermittlung der Schmerzempfangen, Schmerz-Narkose-Anaesthesie, Bd. II, p. 97.
- Kappers, C. U. Ariëns, 1909: The Phylogenesis of the Palæocortex and Archicortex Compared with the Evolution of the Visual Neocortex, Archives of Neur. and Psych., vol. iv, p. 161.
- , 1914: The Phenomena of Neurobiotaxis in the Central Nervous System, XVIIth International Cong. Med., Sec. I, Part II, p. 109.
- , 1917: Further Contributions on Neurobiotaxis, Jour. Comp. Neurol., vol. xxvii, pp. 261-298.
- Kappers, C. U. Ariëns, G. C. Huber, and E. C. Crosby, 1936: The Comparative Anatomy of the Nervous System of Vertebrates, Including Man, The Macmillan Co., New York.
- Karplus, J. P., and A. Kreidl, 1914: Ein Beitrag zur Kenntnis der Schmerzleitung im Rückenmark, Pflüger's Archiv, Bd. clviii, p. 275.
- Kennard, M. A., 1935: Corticospinal Fibers Arising in the Premotor Area of the Monkey as Demonstrated by the Marchi Method, Arch. Neurol. and Psychiat., vol. xxxiii, p. 698.
- Kennard, M. A., and J. F. Fulton, 1933: The Localizing Significance of Spasticity, Reflex Grasping and the Signs of Babinski and Rossolimo, Brain, vol. lvi, p. 213.
- Kingsbury, B. F., 1922: The Fundamental Plan of the Vertebrate Brain, Jour. Comp. Neurol., vol. xxxiv, p. 461.
- Kohnstamm, O., 1902: Der Nucleus salivatorius chordæ tympani (nervi intermedi), Anat. Anz., vol. xxi, pp. 362, 363.
- , 1903: Der Nucleus salivatorius inferior und cranio-visceral System, Neurol. Centralblatt, Bd. xxii, p. 699.
- Kohnstamm and Hindelang, 1910: Der Nucleus intermedius sensibilis als Ursprung einer gekreuzt aufsteigenden Bahn (Visceralbahn), Referat in Neurol. Centralbl., Bd. xxix, p. 663.
- Kölliker, H., 1891: Zur feineren Anatomie des central Nervensystems, Zeit. f. wiss. Zoöl., Bd. li, p. 1.
- Kreidl, A., 1914: Zur Frage der sekundären Hörbahnen, Monatsschrift f. Ohrenheilkunde und Laryngo-Rhinologie, 1914, H. 1.
- Kuntz, A., 1910: The Development of the Sympathetic Nervous System in Mammals, Jour. Comp. Neurol., vol. xx, p. 211.
- Kuntz, A., and A. Morehouse, 1930: Thoracic Sympathetic Cardiac Nerves in Man, Arch. of Surg., vol. xx, pp. 607-613.
- Landacre, F. L., 1910: The Origin of the Cranial Ganglia in Ameiurus, Jour. Comp. Neurol., vol. xx, pp. 309-411.
- , 1910: The Origin of the Sensory Components of the Cranial Ganglia, Anat. Rec., vol. iv, pp. 71-79.
- Landau, E., 1919: Nucleus Amygdalæ, Claustrum and Insular Cortex, Jour. of Anat., vol. liii, p. 351.
- Langley, J. N., 1892: The Origin from the Spinal Cord of the Cervical and Upper Thoracic Sympathetic Fibers, with Some Observations on White and Gray Rami Communicantes, Phil. Trans. Roy. Soc., London, vol. clxxxiii, p. 114.
- , 1900: The Sympathetic and Other Related Systems of Nerves, Schäfer's Text-book of Physiology, vol. ii.
- , 1900: Remarks on the Results of Degeneration of the Upper Thoracic White Rami Communicantes, Chiefly in Relation to Commissural Fibers in the Sympathetic System, Jour. of Phys., vol. xxv, p. 468.
- Langley, J. N., 1903: The Autonomic Nervous System, Brain, vol. xxvi, p. 1.
- , 1904: On the Question of Commissural Fibers Between Nerve-cells Having the Same Function, Jour. of Physiol., vol. xxxi, p. 244.
- Langley and Magnus, 1905: Some Observations on the Movements of the Intestines Before and After Degenerative Section of the Mesenteric Nerves, Jour. of Physiol., vol. xxxiii, p. 34.
- Langworthy, O. R., 1924: A Study of the Innervation of the Tongue Musculature with Particular Reference to the Proprioceptive Mechanism, Jour. Comp. Neurol., vol. xxxvi, p. 273.
- , 1933: Development of Behavior Patterns and Myelination of the Nervous System in the Human Fetus and Infant, Contrib. to Embryol. no. 139. Publication no. 443 of the Carnegie Institution of Washington.
- Larsell, O., 1918: Studies on the Nervus Terminalis: Mammals, Jour. Comp. Neurol., vol. xxx, p. 1.

- Larsell, O., 1919: Studies on the Nervus Terminalis: Turtle, *Jour. Comp. Neurol.*, vol. xxx, pp. 423-443.
- , 1934: Morphogenesis and Evolution of the Cerebellum, *Arch. Neurol. and Psychiat.*, vol. xxxi, p. 373.
- , 1935: The Development of the Mammalian Cerebellum, *Anat. Rec.*, vol. lxi, p. 31.
- , 1937: The Cerebellum: A Review and Interpretation, *Arch. Neurol. and Psychiat.*, vol. xxxviii, p. 380.
- Lashley, K. S., 1929: *Brain Mechanisms and Intelligence*, University of Chicago Press, 1929.
- Lewandowsky, M., 1907: *Die Funktionen des zentralen Nervensystems*, Jena.
- Lewis, W. H., 1910: The Development of the Muscular System, Keibel and Mall's *Manual of Human Embryology*, vol. i, p. 454.
- Linowiecki, A. J., 1914: The Comparative Anatomy of the Pyramidal Tract, *Jour. Comp. Neurol.*, vol. xxiv, p. 509.
- Lorente de N6, R., 1933: Vestibulo-Ocular Reflex Arc, *Arch. Neurol. and Psychiat.*, vol. xxx, p. 245.
- , 1933: Studies on the Structure of the Cerebral Cortex, *J. f. Psychiat. u. Neurol.*, Bd. xlv, p. 381.
- MacNalty, A. S., and Victor Horsley, 1909: On the Cervical Spino-bulbar and Spino-cerebellar Tracts and on the Question of Topographical Representation in the Cerebellum, *Brain*, vol. xxxii, p. 237.
- McCotter, R. E., 1913: The Nervus Terminalis in the Adult Dog and Cat, *Jour. Comp. Neurol.*, vol. xxiii, p. 145-152.
- McKibben, P. S., 1911: The Nervus Terminalis in Urodele Amphibia, *Jour. Comp. Neurol.*, vol. xxi, p. 261.
- Magoun, H. W., D. Atlas, W. K. Hare, and S. W. Ranson, 1936: The Afferent Path of the Pupillary Light Reflex in the Monkey, *Brain*, vol. lix, p. 234.
- Magoun, H. W., and S. W. Ranson, 1935: The Central Path of the Light Reflex: A Study of the Effect of Lesions, *Arch. Ophthal.*, vol. xiii, p. 791.
- Magoun, H. W., S. W. Ranson, and A. Hetherington, 1938: Descending Connections from the Hypothalamus, *Arch. Neurol. and Psychiat.*, vol. xxxix, p. 1127.
- Malone, E. F., 1910: Über die Kerne des menschlichen Diencephalon, *Neur. Centralbl.*, 1910.
- , 1913: Recognition of Members of the Somatic Motor Chain of Nerve-cells by Means of a Fundamental Type of Cell Structure, *Anat. Rec.*, vol. vii, p. 67.
- , 1913: The Nucleus Cardiacus Nervi Vagi and the Three Distinct Types of Nerve-cells which Innervate the Three Different Types of Muscle, *Amer. Jour. Anat.*, vol. xv, p. 121.
- Marburg, O., 1904: Die Physiologische Funktion der Kleinhirnseitenstrangbahn, *Arch. f. Anat. u. Physiol., Physiol. Abt., Suppl.* 1904, p. 457.
- Marinesco, M. G., 1906: Quelques recherches sur la morphologie normale et pathologique des cellules des ganglions spinaux et sympathiques de l'homme, *Le Névrxax*, t. viii, p. 9.
- Mauri, K., 1918: On the Finer Structure of the Synapse of the Mauthner Cell, *Jour. Comp. Neurol.*, vol. xxx, p. 127.
- May, W. P., 1906: The Afferent Path, *Brain*, vol. xxix, p. 742.
- Michailow, S., 1911: Der Bau der zentralen sympathischen Ganglien, *Internat. Monatschrift f. Anat. u. Physiol.*, vol. xxviii, pp. 26-115.
- Monakow, C. v., 1895: Experimentelle und pathologisch-anatomische Untersuchungen über die Haubenregion, den sehhügel und die Regio subthalamica nebst Beiträgen zur Kenntnis früh erworbene Gross und Kleinhirndefecte, *Archiv f. Psych.*, vol. xxvii.
- , 1913: Zur Kenntnis der Grosshirnanteile (Vago-glossopharyngeusschleife), *Neurol. Centr.*, 1913, p. 331.
- Müller, E., and S. Ingvar, 1923: Ueber den Ursprung des Sympathicus beim Hühnchen, *Arch. f. mikr. Anat.*, Bd. xcix, p. 650.
- Müller, L. R., 1909: Studien über die Anatomie und Histologie des sympathischen Grenzstranges, XXVI Kongr. innere Med., Wiesbaden, p. 658.
- Müller, L. R., and W. Dahl, 1910: Die Beteiligung des sympathischen Nervensystems an der Kopfinnervation, *Deutsches Arch. f. klin. Med.*, Bd. xcix, pp. 48-107.
- Muskens, L. J. J., 1914: An Anatomico-physiological Study of the Posterior Longitudinal Bundle in its Relation to Forced Movements, *Brain*, vol. xxxvi, pp. 352-426.
- Norris, H. W., 1908: The Cranial Nerves of Amphiuma Means, *Jour. Comp. Neurol.*, vol. xviii, pp. 527-568.
- Ogawa, T., 1937: Über den Tractus tectocerebellaris bei den Säugetieren, *Arbeiten aus dem Anat. Inst. der Univ. zu Sendai*, vol. xx, p. 53.

- Papez, J. W., 1926: Reticulospinal Tracts in the Cat, *Jour. Comp. Neurol.*, vol. xli, p. 365.
- , 1929: *Comparative Neurology*, Crowell, New York.
- Papez, J. W., and L. R. Aronson, 1934: Thalamic Nuclei of *Pithecius* (Macacus) Rhesus, *Arch. Neurol. and Psychiat.*, vol. xxxii, pp. 1 and 27.
- Parker, G. H., 1919: *The Elementary Nervous System*, Lippincott, Philadelphia.
- , 1929: The Neurofibril Hypothesis, *Quart. Rev. of Biol.*, vol. iv, pp. 155–178.
- Pass, I. J., 1933: Anatomic and Functional Relationships of the Nucleus Dorsalis (Clark's Column), *Arch. Neurol. and Psychiat.*, vol. xxx, p. 1025.
- Pavlov, I. P., 1927: *Conditioned Reflexes*, Oxford Univ. Press, London, 1927.
- Penfield, W., 1924: Oligodendroglia and Its Relation to Classical Neuroglia, *Brain*, vol. xlvii, p. 430.
- , 1932: *Cytology and Cellular Pathology of the Nervous System*, Hoeber, New York.
- Petrén, K., 1902: Ein Beitrag zur Frage vom Verlaufe der Bahnen der Hautsinne im Rückenmarke, *Skandinav. Archiv f. Physiol.*, Bd. xiii, p. 9.
- Poliak, S., 1932: The Main Afferent Fiber Systems of the Cerebral Cortex in Primates, *University of California Publications in Anatomy*, Berkeley.
- Pollock, L. J., and L. Davis, 1930: The Reflex Activities of a Decerebrate Animal, *Jour. Comp. Neurol.*, vol. l, p. 377.
- Putnam, T. J., 1926: Studies on the Central Visual System, II and III, *Arch. Neurol. and Psych.*, vol. xvi, pp. 285–300 and pp. 566–596.
- , 1930: Personal communication.
- Putnam, T. J., and I. K. Putnam, 1926: Studies on the Central Visual System, I. *Arch. Neurol. and Psych.*, vol. xvi, pp. 1–20.
- Rademaker, G. G. J., 1931: *Das Stehen*, Springer, Berlin.
- Ranson, S. W., 1911: Non-medullated Nerve-fibers in the Spinal Nerves, *Amer. Jour. Anat.*, vol. xii, p. 67.
- , 1912: The Structure of the Spinal Ganglia and of the Spinal Nerves, *Jour. Comp. Neurol.*, vol. xxii, p. 159.
- , 1912: Degeneration and Regeneration of Nerve-fibers, *Jour. Comp. Neurol.*, vol. xxii, p. 487.
- , 1913: The Fasciculus Cerebrospinalis in the Albino Rat, *Amer. Jour. Anat.*, vol. xiv, p. 411.
- , 1913: The Course Within the Spinal Cord of the Non-medullated Fibers of the Dorsal Roots. A Study of Lissauer's Tract in the Cat, *Jour. Comp. Neurol.*, vol. xxiii, p. 259.
- , 1914: The Tract of Lissauer and the Substantia Gelatinosa Rolandi, *Amer. Jour. Anat.*, vol. xvi, p. 97.
- , 1915: Unmyelinated Nerve-fibers as Conductors of Protopathic Sensation, *Brain*, vol. xxxviii, p. 381.
- , 1931: Cutaneous Sensory Fibers and Sensory Conduction, *Arch. Neurol. and Psychiat.*, vol. xxvi, p. 1122.
- , 1935: The Hypothalamus: Its Significance for Visceral Innervation and Emotional Expression, *Proc. College of Physicians of Philadelphia*, vol. ii, p. 222.
- Ranson, S. W., and P. R. Billingsley, 1916: Afferent Spinal Paths and the Vasomotor Reflexes, *Amer. Jour. Physiol.*, vol. xlii, p. 16.
- , 1916: The Conduction of Painful Afferent Impulses in the Spinal Nerves, *Amer. Jour. Physiol.*, vol. xl, p. 571.
- , 1918: Studies on the Sympathetic Nervous System, *Jour. Comp. Neurol.*, vol. xxix, p. 305.
- Ranson, S. W., and H. K. Davenport, 1931: Sensory Unmyelinated Fibers in the Spinal Nerves, *Am. J. Anat.*, vol. xlviii, p. 331.
- Ranson, S. W., W. H. Droegemueller, H. K. Davenport, and C. Fisher, 1935: Number, Size, and Myelination of the Sensory Fibers in the Cerebrospinal Nerves, *Vol. on Sensation*, *Proc. Assn. Research in Nerv. and Ment. Dis.*, vol. xv, Williams and Wilkins, Baltimore.
- Ranson, S. W., and J. C. Hinsey, 1930: Reflexes in the Hind Limbs of Cats After Transection of the Spinal Cord at Various Levels, *Am. Jour. Physiol.*, vol. xciv, p. 471.
- Ranson, S. W., and W. R. Ingram, 1932: The Diencephalic Course and Termination of the Medial Lemniscus and the Brachium Conjunctivum, *Jour. Comp. Neur.*, vol. lvi, p. 257.

- Ranson, S. W., H. Kabat, and H. W. Magoun, 1934: Autonomic Responses Obtained by Electrical Stimulation of the Hypothalamus, Preoptic Region and Septum, *Arch. Neurol. and Psychiat.*, vol. xxxiii, p. 467.
- Ranson, S. W., and H. W. Magoun, 1933: The Central Path of the Pupilloconstrictor Reflex in Response to Light, *Arch. Neurol. and Psychiat.*, vol. xxx, p. 1193.
- , 1939: The Hypothalamus, *Ergebnisse der Physiologie*, vol. xli. In press.
- Rasmussen, A. T., 1919: The Mitochondria in Nerve-cells During Hibernation and Inanition in the Woodchuck, *Jour. Comp. Neurol.*, vol. xxxi, pp. 37-49.
- , 1931: The Principal Nervous Pathways, Macmillan, New York.
- , 1932: Secondary Vestibular Tracts in the Cat, *J. Comp. Neurol.*, vol. liv, p. 143.
- , 1936: Tractus Tecto-spinalis in the Cat, *J. Comp. Neurol.*, vol. lxxiii, p. 501.
- Raven, Chr. P., 1937: Experiments on the Origin of the Sheath Cells and Sympathetic Neuroblasts in Amphibia, *J. Comp. Neurol.*, vol. lxxvii, p. 221.
- Reid, R. W., 1889: The Relations Between the Superficial Origins of the Spinal Nerves from the Spinal Cord and the Spinous Processes of the Vertebrae, *Jour. of Anat. and Physiol.*, vol. xxiii, p. 343.
- de Rényi, G. S., 1929: The Structure of Cells in Tissues as Revealed by Microdissection, IV. *Jour. Comp. Neurol.*, vol. xlviii, pp. 441-457.
- Retzius, J., 1880: Untersuchungen über die Nervenzellen der cerebrospinalen Ganglien und der übrigen peripherischen Kopfganglien, *Arch. f. Anat. u. Physiol.*, Anat. Abteil., 1880.
- Rhinehart, D. A., 1918: The Nervus Facialis of the Albino Mouse, *Jour. Comp. Neurol.*, vol. xxx, pp. 81-125.
- Riddoch, George, 1917: The Reflex Functions of the Completely Divided Spinal Cord in Man, Compared with Those Associated with Less Severe Lesions, *Brain*, vol. xl, p. 264.
- Rioch, D. McK., 1929: Studies on the Diencephalon of Carnivora, *Jour. Comp. Neur.*, vol. xlix, pp. 1 and 121.
- Rogers, F. T., 1916: The Hunger Mechanism of the Pigeon and its Relation to the Central Nervous System, *Amer. Jour. Physiol.*, vol. xli, pp. 555-570.
- Rothmann, M., 1903: Zur Anatomie und Physiologie des Vorderstranges, *Neurol. Centralb.*, Bd. xxii, p. 744.
- , 1906: Über die Leitung der Sensibilität im Rückenmark, *Berlin, Klin. Wochenschr.*, Bd. xliii, pp. 47, 76.
- , 1907: Über die physiologische Wertung der corticospinalen (Pyramiden-) Bahn, *Arch. f. (Anat. u.) Physiol.*, p. 217.
- Sabin, Florence, 1901: An Atlas of the Medulla and Midbrain, Baltimore.
- Sachs, E., 1909: On the Structure and Functional Relations of the Optic Thalamus, *Brain*, vol. xxxii, p. 95.
- Schäffer, E. A., 1899: Some Results of Partial Transverse Section of the Spinal Cord, *Proc. Physiol. Soc., Jour. Physiol.*, vol. xxiv, p. xxii.
- , 1910: Experiments on the Paths Taken by Volitional Impulses Passing from the Cortex to the Cord; the Pyramids and the Ventrolateral Descending Tracts, *Quart. Jour. Exp. Physiol.*, vol. iii, p. 355.
- Schulte, H. von W., and F. Tilney, 1915: Development of the Neuraxis in the Domestic Cat to the Stage of Twenty-one Somites, *Annals of the New York Acad. of Sciences*, vol. xxiv, pp. 319-346.
- Sherrington, C. S., 1894: Experiments in Examination of the Peripheral Distribution of the Fibers of the Posterior Roots of Some Spinal Nerves, *Phil. Tr. London (B)*, vol. clxxxiv, pp. 641-763.
- , 1894: On the Anatomical Constitution of Nerves of Skeletal Muscles; with Remarks on Recurrent Fibers in the Ventral Spinal Nerve Root, *Jour. of Physiol.*, vol. xvii, p. 211.
- , 1906: The Integrative Action of the Nervous System, Yale University Press, New Haven.
- Sherrington, C. S., and Graham Brown, 1913: Note on the Functions of the Cortex Cerebri, *Jour. Physiol.*, vol. xlvii, p. 22.
- Simpson, S., 1902: Secondary Degeneration Following Unilateral Lesions of the Cerebral Motor Cortex, *Internat. Monatsschrift f. Anat. u. Physiol.*, Bd. xix.
- Sjöqvist, O., 1938: Studies on Pain Conduction in the Trigeminal Nerve, *Acta. Psychiat. e. Neurol. Supplementum xvii*, Tryckeri, Helsingfors.
- Smith, G. Elliot, 1895: Morphology of the True Limbic Lobe, Corpus Callosum, Septum Pellucidum and Fornix, *Jour. of Anat. and Physiol.*, vol. xxx, pp. 157-167 and 185-205.
- Smith, G. Elliot, 1903: Further Observations on the Natural Mode of Subdivision of the Mammalian Cerebellum, *Anat. Anz.*, Bd. xxiii, p. 368.

- Smith, G. Elliot, 1907: A New Topographical Survey of the Human Cerebral Cortex, *Jour. Anat. and Physiol.*, vol. xli, p. 237.
- , 1915: The Central Nervous System, *Cunningham's Anatomy*, William Wood & Co., New York.
- , 1919: The Significance of the Cerebral Cortex, *Brit. Med. Jour.*, 1919, ii, p. 11.
- , 1919: Morphology of the Corpus Striatum and Origin of the Neopallium, *Jour. of Anat.*, vol. liii, p. 271.
- Solomowicz, von J., 1908: Vom Centrum der Submaxillardrüse, *Neurol. Centralb.*, Bd. xxvii, No. 15.
- Spiller, W. G., 1915: Remarks on the Central Representation of Sensation, *Jour. Nerv. and Ment. Diseases*, vol. xlii, p. 399.
- Starling, E. H., 1912: *Principles of Human Physiology*, Lea & Febiger, New York and Philadelphia.
- Stern, K., 1936: Der Zellaufbau des menschlichen Mittelhirns, *Zeitsch. f. d. ges. Neurol. u. Psychiat.*, Bd. cliv, p. 521.
- , 1938: *Brain*, vol. lxi, p. 284.
- Stewart, P., 1901: Degenerations Following a Traumatic Lesion of the Spinal Cord, *Brain*, vol. xxiv, p. 222.
- Streeter, G. L., 1912: The Development of the Nervous System, Keibel and Mall, *Human Embryology*, vol. ii, Lippincott, Philadelphia.
- Strong, O. S., 1895: The Cranial Nerves of Amphibia, *Jour. Morph.*, vol. x, pp. 101-230.
- , 1915: A Case of Unilateral Cerebellar Agenesis, *Jour. Comp. Neurol.*, vol. xxv, p. 361.
- , 1936: Some Observations on the Course of the Fibers from Clarke's Column in the Normal Human Spinal Cord, *Bull. Neurol. Inst. New York*, vol. v, p. 378.
- Strughold, H., and M. Karbe, 1925: Vitale Färbung des Auges und experimentelle Untersuchung der gefärbten Nerven-elemente, *Ztschr. f. Biol.*, Bd. lxxxiii, p. 297.
- Thiele, F. H., and Victor Horsley, 1901: A Study of the Degenerations Observed in the Central Nervous System in a Case of Fracture-dislocation of the Spine, *Brain*, vol. xxiv, p. 519.
- Thompson, T., 1912: A Case of Subacute Combined Degeneration of the Spinal Cord Demonstrating the Nature of the Afferent Impulses in the Posterior Columns, *Brain*, vol. xxxiv, p. 510.
- Tilney, F., 1911: Contribution to the Study of the Hypophysis Cerebri with Especial Reference to its Comparative Histology, *Memoirs of the Wistar Institute of Anatomy and Biology*, No. 2.
- , 1913: An Analysis of the Juxtaneural Epithelial Portion of the Hypophysis Cerebri, *Internat. Monatsschrift f. Anat. u. Physiol.*, Bd. xxx, p. 258.
- Tilney, F., and H. A. Riley, 1923: *The Form and Function of the Central Nervous System*, Hoeber, New York.
- Tozer, F. M., and C. S. Sherrington, 1910: Receptors and Afferents of the Third, Fourth, and Sixth Cranial Nerves, *Proc. Roy. Soc., B*, vol. lxxxii, p. 450.
- Van Campenhout, E., 1930: Contribution to the Problem of the Development of the Sympathetic Nervous System, *J. Exp. Zool.*, vol. lvi, p. 295.
- , 1932: Further Experiments on the Origin of the Enteric Nervous System in the Chick, *Phys. Zool.*, vol. v, p. 333.
- Van Gehuchten, A., 1901: Recherches sur les voies sensibles centrales, *La voie centrale du trigémeau*, *Le Névraxe*, vol. iii, p. 235.
- , 1903: Recherches sur la voie acoustique centrale, *Le Névraxe*, vol. iv, pp. 253-300.
- , 1904: Le corps restiforme et les connexions bulbo-cérébelleuses, *Le Névraxe*, vol. vi, p. 125.
- Van Gehuchten, A., and M. Molhant, 1912: Contribution à l'étude anatomique du nerf pneumogastrique, *Le Névraxe*, vol. xiii, p. 55.
- Van Rijnberk, G., 1908: Die neuen Beiträge zur Anatomie und Physiologie des Kleinhirns der Säuger, *Folia Neuro-biologica*, vol. i, p. 535.
- , 1908, 1912: Das Lokalisationsproblem im Kleinhirn, *Ergebnisse der Physiol.*, Bd. vii, p. 653, and Bd. xii, p. 533.
- , 1931: Das Kleinhirn, *Ergebnisse der Physiol.*, vol. xxxi, p. 592.
- Van Valkenburg, C. T., 1913: Experimental and Pathologico-anatomical Researches on the Corpus Callosum, *Brain*, vol. xxxvi, p. 119.
- Vészi, J., 1918: Untersuchungen über die Erregungsleitung in Rückenmark, *Ztschr. f. allg. Physiol.*, vol. xviii, pp. 58-92.

- Walker, A. E., 1938: *The Primate Thalamus*, Univ. of Chicago Press, Chicago.
- , 1938: *The Thalamus of the Chimpanzee*, *J. Anat.* In press.
- Wallenberg, A., 1905: Sekundären Bahnen aus dem frontalen sensibeln Trigemiuskerne des Kaninchens, *Anat. Anz.*, Bd. xxvi, p. 145.
- Walshe, F. M. R., 1919: On the Genesis and Physiological Significance of Spasticity and Other Disorders of Motor Innervation, *Brain*, vol. xlii, p. 1.
- , 1935: On the "syndrome of the premotor cortex" (Fulton) and the Definition of the Terms "premotor" and "motor," *Brain*, vol. lviii, p. 49.
- Warrington, W. B., and F. Griffith, 1904: On the Cells of the Spinal Ganglia and on the Relationship of their Histological Structure to the Axonal Distribution, *Brain*, vol. xxvii, p. 297.
- Weed, L. H., 1914: A Reconstruction of the Nuclear Masses in the Lower Portion of the Human Brain-stem, Publications of the Carnegie Institution of Washington, 1914.
- , 1914: Observations Upon Decerebrate Rigidity, *Jour. Physiol.*, vol. xlviii, p. 205.
- Weisenburg, T. H., 1934: A Study of Aphasia, *Arch. Neurol. and Psychiat.*, vol. xxxi, p. 1.
- Weisenburg, T. H., and S. S. Stack, 1923: Central Pain from Lesions of the Pons, *Arch. of Neurol. and Psych.*, vol. x, pp. 500–511.
- Wilkinson, H. J., 1927: The Argyll-Robertson Pupil, *Med. Jour. of Australia*, 1927, vol. i, pp. 267–272.
- , 1929: The Innervation of Striated Muscle, *Med. Jour. of Australia*, 1929, vol. ii, pp. 768–793.
- Willard, W. A., 1915: The Cranial Nerves of *Anolis Carolinensis*, *Bull. Museum of Comp. Zoöl.*, Harvard, vol. lix, p. 17.
- Willems, E., 1911: Les noyaux masticateurs et mésencéphaliques du trigemeau, *Le Névrase*, vol. xii, p. 7.
- Wilson, J. G., 1905: The Structure and Function of the Taste-buds of the Larynx, *Brain*, vol. xxviii, p. 339.
- Wilson, J. G., and F. H. Pike, 1915: The Mechanism of Labyrinthine Nystagmus, *Arch. of Int. Med.*, vol. xv, p. 31.
- Wilson, S. A. K., 1912: Progressive Lenticular Degeneration, *Brain*, vol. xxxiv, p. 295.
- , 1914: An Experimental Research into the Anatomy and Physiology of the Corpus Striatum, *Brain*, vol. xxxvi, p. 427.
- Windle, W. F., 1926: Non-bifurcating Nerve Fibers of the Trigeminal Nerve, *Jour. Comp. Neur.*, vol. xl, p. 229.
- , 1934: Correlation Between the Development of Local Reflexes and Reflex Arcs in the Spinal Cord of Cat Embryos, *Jour. Comp. Neur.*, vol. lix, p. 487.
- Windle, W. F., J. E. O'Donnell, and E. E. Glasshagle, 1933: The Early Development of Spontaneous and Reflex Behavior in Cat Embryos and Fetuses, *Physiol. Zoöl.*, vol. vi, p. 521.
- Yagita, K. von, 1906: Ueber die Veränderung der Medulla oblongata nach einseitiger Zerstörung des Strickkörpers nebst einen Beitrag zur Anatomie des Seitenstrangkernes, *Okayama Igakwai-Zassi*, 1906, p. 201.

INDEX

NOTE: In cross-references the key words are *italicized*. The numbers in *italics* refer to the pages on which the structures are illustrated.

- ABDUCENS nerve, 122, 150, 168, 186, 362, 364, 366
 nucleus, 150, 168, 366, 406, 409, 412
 paralysis, case illustrating, 472
 Accessory cuneate nucleus, 402, 403-405
 nerve, 79, 114, 122, 171, 171, 188, 350
 Accommodation of vision, 320
 Acoustic area, 125, 126, 128
 nerve, 114, 122, 180, 181, 187, 362
 radiation, 250, 256, 289, 384
 Acousticolateral area, 441
 Adiadochokinesis, 204
 Affenspalte, 230
 Afferent systems, 293
 Ala cinerea, 125, 126, 128
 lobuli centralis, 191
 Alar plate, 34, 34, 163
 Alveus, 260, 262, 268, 269, 434
 Ameba, 17
 Ammon's horn. See *Hippocampus*.
 Amphioxus, 21
 Ampulla of Lorenzini, 438
 of semicircular canal, 438
 Amygdaloid nucleus, 242, 245, 249, 384, 421-426
 Angular gyrus, 229, 284
 nucleus, 406, 409, 412
 Annelid, nervous system of, 21
 Ansa lenticularis, 254, 255, 390-394, 424
 peduncularis, 255
 Ansiform lobule, 192, 194
 Ansoparamedian lobule, 192
 Aorticorenal ganglion, 335
 Aperture, lateral, of fourth ventricle, 124
 median, of fourth ventricle, 124, 127
 Apex columnæ posterioris, 81
 Aphasia, 286
 Aqueductus cerebri (aqueduct of Sylvius), 26,
 117, 154, 159, 239, 376, 386
 Arachnoid, 76, 77
 granulations, 451
 membrane, 449
 Arbor vitæ, 195
 Archipallium, 116, 235, 260, 268, 269
 Arcuate fasciculus, 292
 fibers of cerebrum, 290
 of medulla oblongata, 132, 136
 external, 136
 dorsal, 197, 303, 356
 ventral, 120, 122, 197, 352-360
 internal, 135, 136, 348-356
 nucleus, 136, 140, 352-360, 403-406, 406
 of thalamus, 120, 122, 197, 352-360
 Area, acousticolateral, 441
 acustica, 125, 126, 128, 147
 Brodmann's, 286
 cortical, 277, 280. See also *Center*, cortical.
 oval, of Flechsig, 108
 Area parolfactoria of Broca, 258
 postrema, 125, 126, 404, 410
 pyriform, 116, 259, 268
 striata, 284
 Argyll-Robertson pupil, 321
 Arterial circle of Willis, 448
 Arteries of brain, 446, 447-449
 radicular, 87
 spinal, 87
 vertebral, 87
 Association bundles of cerebrum, 290-292
 centers, 285
 fibers, 90, 93, 290, 330
 Astrocytes, fibrous, 56, 57, 57
 protoplasmic, 56, 57, 57
 Audito-psychic area, 285
 Auditory arteries, 446
 pathway, 181, 299
 radiation, 250, 256, 286, 289, 384
 receptive center, 285
 reflex arc, 320
 Auerbach's plexus, 335
 Autonomic nervous system, 325, 326
 conduction paths belonging to, 337
 Axon (axis-cylinder), 38, 43, 48
 hillock, 43, 49
 reaction. See *Chromatolysis*.
 BAILLARGER, lines of, 273
 Band, diagonal, of Broca, 258
 Basal ganglia, 245
 plate, 34, 34, 163
 Basilar artery, 446
 sulcus, 114, 123
 Basis cerebri, 114, 115, 120
 pedunculi, 128, 154, 160, 160, 253, 374-386,
 426-431
 Basket cells, 48, 48, 201, 202, 202, 203
 Bechterew, nucleus of, 148, 183
 Bell's law, 64
 Betz, cells of, 277, 282
 Biventral lobule, 194
 Bladder, innervation of, 339
 Blindness, word, 287
 Body, cell, 43
 of fornix, 262
 geniculate, 215
 lateral, 121, 129, 215, 221, 287, 382, 384,
 394, 430, 431
 medial, 123, 125, 129, 158, 161, 182, 215,
 287, 382-386, 394, 430, 431
 mammillary, 34, 114, 115, 217, 271, 272, 380,
 382, 386, 388, 426
 medullary, 190, 195
 Nissl, 46, 46, 402
 olivary. See *Olive*.

- Body, Pacchionian, 451
 parabigeminal, 376, 378
 paraterminal, 258, 260
 pineal, 128, 129, 216
 pontobulbar, 404, 410
 quadrigeminal, 117, 128, 129, 160, 320
 restiform, 114, 116, 121, 139, 146, 197, 354–368
 medial part, 198
 tigroid. See *Nissl* body.
 trapezoid, 115, 120, 146, 181, 364–368, 412
- Brachial plexus, 62
- Brachium conjunctivum, 117, 124, 151, 154, 198, 199, 370–376
 pontis, 117, 122, 145, 196, 364–370
 quadrigeminum inferius, 123, 125, 129, 158, 161, 376–386, 394
 superius, 129, 161, 384–388, 394, 433
- Brain, 60, 113. See also *Cerebral*.
 arteries, 446, 447–449
 cortex. See *Cerebral* cortex.
 development, 25, 26
 dissection of, dogfish, 438
 fetal pig, 441
 methods, 437
 sheep, 457
 divisions of, 25. See also *Prosencephalon*, *Mesencephalon*, *Rhombencephalon*, *Telencephalon*, *Diencephalon*, *Metencephalon*, and *Myelencephalon*.
 of dogfish, 27, 27–29, 444
 of fetal pig, 442
 hemispheres. See *Cerebral* hemispheres.
 interrelation of parts, 116
 sections of, 342–435
 frontal, through cerebrum, 419–435
 horizontal, through internal capsule, 394–399
 nuclei of brain stem, 400–418
 oblique, through region of transition between midbrain and thalamus, 384–393
 transverse, of brain stem, 342–383
 stem. See also *Medulla oblongata*, *Pons*, *Mesencephalon*, and *Ganglia*, basal.
 functional analysis, 453
 topography, 113
 ventricles, 26, 26, 31, 32, 117, 238, 239, 450
 in the dogfish, 27, 29, 30
 vesicles, 24, 26
 weight of, 292
- Branchial muscles, innervation of, 169
- Broca's area parolfactoria, 258
 center, 287
 convolution, 229
 diagonal band, 258
- Brodman's cortical areas, 277, 280, 286
- Brown-Séquard's syndrome, 112
- Bulb, olfactory, 114, 115, 257, 265, 266, 267
 in the dogfish, 27, 28, 29, 30
 of posterior horn, 242, 434
- Bulbothalamic tract, 158
- Bundle. See also *Fasciculus* and *Tract*.
 association, of cerebrum, 290–292
 basal forebrain, of Edinger, 314
 cornucommissural, 107
 ground. See *Fasciculus proprius*.
 of Gudden, tegmental. See *Tract*, mammillo-
 tegmental.
 marginal. See *Fasciculus dorsolateralis*.
 oval. See *Area*, oval.
- Bundle, posterior longitudinal. See *Fasciculus longitudinalis medialis*.
 of Türck. See *Tract*, corticospinal, ventral.
 ventral longitudinal. See *Tract*, tectospinal.
- Burdach, column of. See *Fasciculus cuneatus*.
 nucleus of. See *Nucleus cuneatus*.
- CAJAL, horizontal cells of, 275
 nucleus of. See *Nucleus*, commissural.
 staining method, 443
- Calamus scriptorius, 125
- Calcar avis, 231, 242
- Calcarine fissure, 231, 284
- Callosomarginal fissure, 232
- Canal, central, 85, 117, 132, 344–354
 lateral line, 438
 semicircular, 304, 438
 spinal, 76
- Capsule, external, 249, 388–398, 420–429
 internal, 210, 250–254, 384–398, 419–431
 nasal, 438
 of spinal ganglion cell, 67, 67
- Caput columnæ posterioris, 81
- Cardiac plexus, 334
 sympathetic nerves, 333, 334
- Carotid artery, internal, 446
 nerve, 334
 plexus, 334
- Cauda equina, 78, 80
- Caudate nucleus, 245, 246, 255, 384–398, 420–425
- Cavum septi pellucidi, 225, 236, 264, 423
- Celiac ganglia, 323, 335
 plexus, 323, 335
- Cell. See also *Neuron*.
 basket, 48, 48, 201, 202, 202, 203
 of Betz, 277, 282
 body, 43
 ependymal, 56, 57, 88
 ganglion, retinal, 218
 spinal, 66, 67, 68
 sympathetic, 327
 germinal, 36, 37
 gitter, 58
 Golgi, Type I, 43, 90
 Type II, 43, 45, 90, 201
 granule, of cerebellar cortex, 201, 201–203
 of cerebral cortex, 275
 of fascia dentata, 269, 270
 of olfactory bulb, 267, 268
 horizontal, of Cajal, 275
 indifferent, 38
 of Martinotti, 269, 275
 microglia, 57, 58, 58
 mitral, 266, 267
 mossy, 57, 200, 202, 203
 neuroglia, 56, 57, 57, 88
 oligodendroglia, 57, 57, 58, 88
 Purkinje, 200, 201–203
 pyramidal, 44, 44, 269, 274
 spider, 57
 stellate, 275
 tufted, 266, 267
 visual, 218
- Cell-chain hypothesis, 41
- Cell-column of Clark. See *Nucleus dorsalis*.
 intermediolateral, 91
 of spinal cord, 90, 91, 92

- Center, cortical, 280
 association, 285
 auditory, 285
 Broca's, 287
 motor, 307, 308
 olfactory, 285
 projection, 282
 somesthetic, 283
 speech, 287
 visual, 284
 medullary, of cerebral hemisphere, 236, 288
 projection, 282, 283
 respiratory, 318
- Central nervous system, 19, 20, 60, 61
- Centrum medianum thalami, 211, 287, 430, 431
 semiovale, 236
- Cephalic flexure, 30, 31
 ganglionated plexus, 337
- Cerebellar arteries, 446
 notch, anterior, 190
 posterior, 191
 peduncles. *See Peduncles.*
 tract, direct, of Flechsig. *See Tract*, spino-cerebellar, dorsal.
- Cerebellomedullary cistern, 449
- Cerebello-rubro-spinal path, 314, 315
- Cerebellotegmental tract, 145
- Cerebellum, 114, 189
 afferent tracts, 198
 anatomy of, 190
 cortex, 190, 195, 200–203
 development, 32, 35, 189
 in the dogfish, 27, 28, 28, 29
 efferent tracts, 199
 fiber tracts of, 196–199, 202, 203
 folia, 191, 195
 function of, 203
 functional localization in, 204
 hemispheres, 190, 191
 histogenesis, 190
 laminae, 190, 195
 levels of, 204
 lobes or lobules, 191–195
 microscopic structure, 200
 notches, 191
 nuclei of, 196, 197, 199
 section, through hemisphere, 195
 median, 195
 structure of, 195
 vermis of, 190, 191
 white matter, 195
- Cerebral aqueduct. *See Aqueductus cerebri.*
 arteries, 446, 447–449
 cortex, 114, 226, 273, 287
 areas, 277, 280
 acoustic, 285
 association, 285
 audito-psychic, 285
 audito-sensory, 285
 of Broca, 287
 motor, 282, 307, 308
 premotor, 283
 striata, 284
 visuo-psychic, 285
 visuo-sensory, 284
 centers of, 280. *See also Center*, cortical.
 development, 224
 electric excitability of, 280, 281
 frontal olfactory, 268
 hippocampal, 268, 269
- Cerebral cortex, histogenesis, 224
 layers of, 275–277
 localization of function in, 280
 nerve-fibers, 273, 274
 neuroglia cells, 274
 neurons, 274, 275
 structure, 273–280
 fissure, transverse, 206
 hemispheres, 25, 113, 223, 225
 arteries, 448, 449
 basal surface, 233
 borders, 225
 convolutions. *See Gyri.*
 corticifugal or efferent fibers, 273
 corticipetal or afferent fibers, 273
 development, 25, 26, 32, 223
 in the dogfish, 27, 27, 28, 29, 30
 dorsolateral surface, 226
 external conformation, 223
 fissures. *See Fissure.*
 gyri. *See Gyri.*
 internal configuration, 236
 lobes, 223, 227. *See also Lobe.*
 lobules. *See Lobule.*
 median surface, 231
 medullary center, 236, 288
 pallium, 25, 26, 31, 32, 224
 sulci. *See Sulcus.*
 surfaces, 225
 nerves, 60
 peduncles. *See Peduncles.*
 vesicles, 24, 26
- Cerebrospinal fasciculi. *See Tract*, cortico-spinal.
 fluid, 76, 124, 449
 ganglia, 22
 nerves, 60
 nervous system, 61
- Cerebrum, 117
- Cervical flexure, 30, 31
 sympathetic ganglia, 333
- Cervix columnae posterioris, 81
- Chiasma, optic, 33, 114, 115, 219, 239, 382, 421, 423
 in the dogfish, 30
- Chiasmatic cistern, 449
- Chorda tympani, 187, 338
- Chorioid fissure, 223, 244
 plexus of fourth ventricle, 127, 127
 lateral, 223, 243, 244, 424–434
 of third ventricle, 208
- Chorioidal artery, 447
- Chromatolysis, 46, 51
- Chromophilic bodies. *See Nissl bodies.*
- Ciliary ganglion, 338
 nerve, 338
- Cingulum, 290
- Circle, arterial, of Willis, 448
- Circular sulcus of insula, 230, 424
- Cisterna basalis, 449
 chiasmatis, 449
 interpeduncularis, 449
 magna, 449
 pontis, 449
 superior, 449
- Clarke's column. *See Nucleus dorsalis.*
- Clastrum, 249, 384–398, 419–430
- Clava, 121, 134
- Climbing fibers, 201, 202, 203, 203
- Clinical illustrations, 462–475

- Cochlea, 180
 Cochlear nerve, 146, 180, 187
 nucleus, 122, 146, 180, 360, 362, 405, 406, 410
 Cœlenterates, 19
 Cold, sensations of, 103, 296
 Collateral eminence, 243
 fibers, 43, 97, 98, 344
 fissure, 232, 434
 trigone, 242, 432, 434
 Colliculus facialis, 126, 150, 168, 170
 inferior, 117, 125, 128, 129, 158, 161, 162, 182
 superior, 117, 125, 128, 129, 160, 161, 220, 380-388, 394
 Column, anterior, 82, 344
 of Burdach. See *Fasciculus cuneatus*.
 of Clarke. See *Nucleus dorsalis*.
 dorsal (columna dorsalis grisea), 42, 81
 of fornix, 262
 of Gall. See *Fasciculus gracilis*.
 gray, dorsal, 42
 ventral, 42
 lateral, 83
 nuclear, of brain stem, 163, 166, 169
 posterior, 81
 somatic afferent, 165, 178, 180
 efferent, 165
 lateral, 169
 ventral, 42, 81
 visceral afferent, 165, 175
 efferent, 165, 169, 172
 Comma tract of Schultze. See *Fasciculus inter-fascicularis*.
 Commissural fibers, 90, 93, 288
 nucleus, 176, 403, 407
 Commissure, anterior cerebri, 207, 225, 264, 386-394, 421-426
 gray, 81, 84
 white, 84
 great transverse. See *Corpus callosum*.
 of Gudden, 219, 220
 habenular, 216, 392
 hippocampal, 225, 244, 263, 288
 of inferior colliculi, 155, 376, 378
 of Meynert, 388, 394
 middle. See *Massa intermedia*.
 optic. See *Chiasma*, optic.
 posterior, of cerebrum, 217, 388, 390, 394
 of spinal cord, 84
 superior. See *Commissure*, habenular.
 Communicating artery, posterior, 447
 Conduction of nerve impulses, 48
 paths through central nervous system, 54, 55
 Cone of origin, 43
 Cones of retina, 218, 218
 Confluens sinuum, 449
 Conus medullaris, 77, 78
 Convolution. See also *Gyrus*.
 Broca's, 229
 Heschl's, 229
 Coordination, muscular, 204
 Cornu ammonis. See *Hippocampus*.
 anterior of lateral ventricle, 238
 inferior of lateral ventricle, 242
 posterior of lateral ventricle, 240
 Cornucommissural bundle, 107
 Corona radiata, 253, 253, 394-398, 419-431
 Corpus (or corpora) bigeminum. See *Lobe*, optic.
 callosum, 117, 225, 236, 287, 288, 420-434
 fornicis, 262
 Corpus (or corpora) geniculatum laterale, 121, 129, 215, 221, 382, 384, 394, 430, 431
 mediale, 123, 125, 129, 158, 161, 182, 215, 287, 382-384, 394, 430, 431
 mammillaria, 34, 115, 217, 271, 272, 380, 382, 386, 388, 426
 medullare, 190, 195
 parabigeminum, 376, 378
 pineale, 128, 129, 216
 pontobulbare, 122
 quadrigenina, 117, 128, 129, 160, 320
 restiforme, 116, 119, 139, 146, 197, 198, 354-368
 striatum, 25, 26, 31, 32, 32, 223, 248, 313
 connections of, 254, 255
 subthalamicum (Luysi), 386-390, 394
 trapezoideum, 115, 120, 146, 181, 364-368, 412
 Corpuscle, granular, compound, 58
 Meissner's, 71
 Merkel's, 70, 70
 Pacinian, 71, 72, 74
 Cortex, cerebellar, 190, 195, 200-203
 cerebral. See *Cerebral cortex*.
 olfactory. See *Archipallium*.
 frontal. See *Gyrus*, olfactory, lateral.
 Corti, ganglion of. See *Ganglion*, spiral.
 organ of, 180
 Corticobulbar tract, 145, 160, 250, 289, 310, 310, 311
 Corticopontile tract, 144, 146, 289, 362-372. See also *Tracts*, frontopontile and temporopontile.
 Cortico-ponto-cerebellar path, 145, 146, 314, 314
 Corticorubral tract, 250, 289
 Corticospinal tract, 109, 109, 131, 132, 144, 145, 160, 250, 289, 308, 308, 309, 310, 362-372
 lateral, 109, 110, 111, 131, 134, 309, 344
 ventral, 110, 110, 111, 131, 134, 309
 Corticothalamic tract, 255, 289
 Cough, mechanism of, 319, 319
 Cranial autonomic system, 325
 nerves, 60, 163
 central connections, 130
 functional components, 163, 164
 motor path for, 310
 nuclei of, 163
 reflex paths of, 316
 summary of origin, composition, and connections, 185
 Craniosacral autonomic system, 327
 pathways, 337, 338, 339
 Crest, neural, 38
 Crus (or crura) cerebri. See *Peduncle*, cerebral.
 fornicis, 262
 Culmen monticuli, 193
 Cuneate fasciculus, 79, 86, 89, 96, 97, 98, 99
 funiculus, 121, 134, 135, 344-354
 nucleus, 121, 132, 134, 135, 346-356, 402, 403, 404
 lateral, 354-357
 tubercle, 121, 135
 Cuneus, 231, 284
 Cup, optic, 31, 206
 Cutaneous sensation, 69
 Cytoplasm of nerve-cells, 45, 46
 DARKSCHEWITSCH's nucleus, 148, 418, 418
 Davenport staining method, 443
 Deafness, word, 287
 Declive monticuli, 193

- Decomposition of movement, 204
 Decussation (decussatio) of brachium conjunctivum, 153, 154, 374, 376
 of fillet. See *Decussation* of lemniscus.
 of Forel. See *Decussation*, tegmental, ventral.
 fountain. See *Decussation*, tegmental, dorsal.
 of lemniscus (lemniscorum), 132, 135, 350, 352
 of Meynert. See *Decussation*, tegmental, dorsal.
 optic. See *Chiasma*, optic.
 of pyramids, 114, 119, 132, 134, 135, 344-350
 tegmental, dorsal, 157, 378, 380
 ventral, 157, 378, 380
 Degeneration of fiber tracts, 106, 107
 of nerve-fibers, 52
 Wallerian, 52, 106, 107
 Deiters, nucleus of, 147, 183
 Dendrites, 38, 43
 Dentate fascia, 260, 269, 430, 431
 nucleus, 196, 196, 197, 199
 Deviation, spontaneous, 204
 Diagonal band of Broca, 258
 Diencephalon, 25, 26, 30, 31, 32, 33, 117, 206, 207
 development, 206
 in the dogfish, 27, 28
 Digitationes hippocampi, 261
 Disks, tactile, of Merkel, 70, 70
 Dissection of brain, dogfish, 438
 fetal pig, 441
 methods, 437
 sheep, 457
 Dogfish, brain of, 27, 27-29, 440
 Dogiel's spinal ganglion cell types, 68
 Dura mater, 76, 77, 449
 Dynamic polarity, law of, 49
 Dysmetria, 204
- EARTHWORM, nervous system of, 19, 19, 20, 20
 Edinger, basal forebrain bundle of, 314
 Edinger-Westphal nucleus, 167, 173
 Effector, 18, 19, 53, 92
 Efferent pathways, 306
 Eighth nerve. See *Nerves*, acoustic, vestibular, and cochlear.
 Eleventh nerve. See *Nerve*, accessory.
 Emboliform nucleus, 196, 196, 197
 Embolism, cerebral, case illustrating, 475
 Embryology of nervous system, 30, 36, 189, 206, 223
 Eminentia cinerea. See *Ala cinerea*.
 collateralis, 243
 facialis. See *Colliculus facialis*.
 hypoglossi. See *Trigonum hypoglossi*.
 medialis, 125, 126, 128
 Encephalon. See *Brain*.
 End-brain. See *Telencephalon*.
 End-bulbs of Krause, 71, 72
 End-organs, neuromuscular, 74, 75
 neurotendinous, 75
 End-plates, motor, 65
 Ependyma, 56, 57, 88
 Ependymal cells, 56, 57, 88
 layer, 36, 37
 Epidural trabeculae, 77
 Epiphysis cerebri in the dogfish, 29, 29, 30
 Epithalamus, 26, 31, 33, 34, 117, 216
 in the dogfish, 29
 Equilibrium, cerebellum in maintenance of, 204
- Esophageal plexus, 335
 Expression, muscles of, innervation, 169
 Exteroceptive nerve-fibers, 68, 69, 101
 nuclei, 178, 180
 pathways to cerebral cortex, 293
 Extrapyramidal motor paths, 312
 Eye, development, 206
 innervation, 218
 muscles of, extrinsic innervation of, 179
 intrinsic innervation of, 173
 paths for efferent innervation of, 337
 retina, 206, 218
- FACIAL colliculus, 126, 150, 168, 170
 expression, muscles of, innervation, 169
 nerve, 114, 122, 150, 170, 186, 362-368
 nucleus, 150, 170, 174, 362-366, 406, 409, 412
 Falx cerebelli, 191
 Fascia dentata, 260, 269, 430, 431
 Fasciculus, 96. See also *Tract* and *Bundle*.
 anterolateralis superficialis. See *Tract*, spinocerebellar, ventral.
 arcuatus, 292
 cerebellospinalis. See *Tract*, spinocerebellar, dorsal.
 cerebrospinalis. See *Tract*, corticospinal.
 anterior. See *Tract*, corticospinal, ventral.
 lateralis. See *Tract*, corticospinal, lateral.
 cuneatus, 79, 86, 89, 96, 97, 98, 99
 dorsolateralis (Lissauer), 82, 83, 89, 89, 96, 99, 99, 105
 geniculocalcarine, 221, 432
 gracilis, 79, 86, 96, 97, 98, 99
 interfascicularis, 97, 108
 lateralis minor, 120
 proprius. See *Fasciculus proprius*.
 lenticularis, 216, 390-394, 426
 longitudinalis inferior, 292, 432
 medialis, 119, 141, 144, 148, 149, 157, 185, 271, 272, 317, 354-382, 394
 superior, 292
 Meynert's, 216
 occipitofrontalis inferior, 290, 292
 superior, 290, 291, 420-430
 proprius of spinal cord, 90, 93, 94, 107, 108, 344-350
 pyramidal. See *Tract*, corticospinal.
 retroflexus, 216, 386-394, 431
 septomarginal, 97, 107
 solitarius. See *Tract*, solitary.
 spinocerebellaris dorsalis. See *Tract*, spinocerebellar, dorsal.
 spino-olivary, 106, 139
 sulcomarginal, 108
 thalamicus, 216, 390-394, 426, 428
 thalamomammillaris. See *Tract*, mamillo-thalamic.
 thalamo-olivary, 139, 141, 356-382
 uncinatus, 290, 291, 384, 386
 vestibulocerebellar, 148, 184, 198, 199, 366
 Fastigial nucleus, 196, 196, 197, 199
 Fastigiobulbar tract, 199
 Fibers, fibræ. See also *Nerve-fibers*.
 arcuate, of cerebrum, 290
 of medulla oblongata, 136
 external, 136
 dorsal, 197, 303, 357
 ventral, 120, 122, 197, 352-360
 internal, 132, 135, 136, 348-356

- Fibers, association, 90, 93, 94, 290, 330
 cerebello-olivary. See *Fibers*, olivocerebellar.
 climbing, 201, 202, 203, 203
 collateral, 43, 97, 98, 344
 commissural, 90, 93, 94, 288
 longitudinal, of tegmentum, 154
 mossy, 57, 201, 202, 203
 olivocerebellar, 139, 358-362
 pontis, 144
 projection, 289
 propriæ. See *Fibers*, arcuate, of cerebrum.
 rectæ, 145
- Fifth nerve. See *Nerve*, trigeminal.
 ventricle, 264
- Fila lateralia pontis, 145
 radicularia, 79, 96
- Fillet. See *Lemniscus*.
- Filum duræ matris spinalis, 77
 terminale, 77, 78
- Fimbria hippocampi, 243, 260, 262, 430-433
- First nerve. See *Nerve*, olfactory.
- Fissure (or fissura), calcarine, 231, 284
 callosomarginal, 232
 chorioid, 223, 244
 collateral, 232, 434
 dentate. See *Fissure*, hippocampal.
 development, 224
 great longitudinal, 225
 transverse. See *Fissure*, transverse cerebral.
 hippocampal, 231, 260, 426
 lateral cerebral, 223, 226
 longitudinal cerebral, 113, 114, 115, 225
 mediana, anterior, of medulla oblongata, 118, 119, 344-360
 of spinal cord, 77, 78, 78, 85
 posterior, of medulla oblongata, 118, 119, 344-350
 parafloccular, 193
 parieto-occipital, 227, 231
 rhinal, 116, 226, 232
 of Rolando. See *Sulcus*, central.
 of Sylvius. See *Fissure*, lateral cerebral.
 transverse cerebral, 206, 426-433
 uvulonodular, 192
- Flechsig, direct cerebellar tract of. See *Tract*, spinocerebellar, dorsal.
 oval area of, 108
- Flexure, cephalic, 30, 31
 cervical, 30, 31
 pontile, 30, 31
- Flocculi, 114, 195
- Flocculonodular lobe, 191, 192, 195, 204
- Folia of cerebellar cortex, 191
 of cerebellum, 195
- Folium vermis, 194
- Foramen cæcum, 114, 119
 interventricular, 26, 117, 398, 424
 Luschka's, 124
 Magendie's, 124
 Monro's. See *Foramen*, interventricular.
- Forceps major, 238
 minor (frontal part of radiation of corpus callosum), 238
- Forebrain. See *Prosencephalon*.
- Forel, decussation of. See *Decussation*, tegmental, ventral.
 tegmental fields, 216, 390, 427, 428. See also *Fasciculus thalamicus* and *Fasciculus lenticularis*.
- Formatio reticularis, 83, 134, 141, 142, 146, 348-358, 408, 410
- Fornix, 217, 262, 262, 264, 290, 421-433
 body, 262
 columns, 262, 263, 388-398
 commissure, 263
 crura, 262
 fimbria, 262
- Fossa interpeduncularis, 114, 115, 374-382
 rhomboid, 28, 124-126
- Fourth nerve. See *Nerve*, trochlear.
 ventricle, 26, 117, 124, 356-374
- Fovea, inferior, 126
 superior, 126
- Frenulum veli, 125, 129
- Frog, sympathetic ganglia of, 331, 331
- Frontal gyri, 229, 233, 419-429
 lobe, 223, 227, 228
 sulci, 228, 229
- Frontopontile tract, 160, 250, 289, 394
- Funiculus, 96
 anterior, 78, 79, 85, 108, 344, 346
 cuneatus, 121, 134, 135, 344-354
 gracilis, 121, 134, 135, 344-354
 lateralis, 79, 85
 posterior, 79, 86, 107
 separans, 125, 126
 teres. See *Eminentia medialis*.
 ventral. See *Funiculus*, anterior.
- Furrow. See *Sulcus*.
- Fusiform gyrus, 233, 421-434
- GANGLIATED cord. See *Trunk*, sympathetic.
- Ganglion, aorticorenal, 335
 autonomic. See *Ganglion*, sympathetic.
 basal, 245
 celiac, 323, 335
 cells, retinal, 218
 spinal, 66, 67, 68
 sympathetic, 327
 cerebrospinal, 22
 cervical, inferior, 334
 middle, 334
 superior, 333
 ciliary, 338
 of Corti. See *Ganglion*, spiral.
 enteric (small ganglia of myenteric and submucous plexuses), 335
 of facial nerve. See *Ganglion*, geniculate.
 Gasserian. See *Ganglion*, semilunar.
 geniculate, 186
 habenulæ, 29, 216, 271, 392, 396
 interpeduncular, 159, 271
 jugular, 188
 mesenteric, 335
 nodosum, 188
 otic, 337
 petrosal, 187
 semilunar, 186
 sensory, 39
 sphenopalatine, 337
 spinal, 66
 development, 39, 40
 Dogiel's cell types, 68
 fiber bundles, 68
 structure of, 66, 67, 68
 spiral, 180
 submaxillary, 337
 sympathetic, collateral, 323

- Ganglion, sympathetic, development of, 42, 323
 prevertebral. See *Ganglion*, sympathetic, collateral.
 structure of, 327
 of sympathetic trunk, 323
 terminal, 323
 vertebral. See *Ganglion* of sympathetic trunk.
 of trigeminus. See *Ganglion*, semilunar.
 vestibular, 182
- Ganglionic layer of cerebral cortex, 276
- Gemmule, 275
- Geniculate body. See *Body*.
 ganglion, 186
- Geniculocalcarine fasciculus, 221, 432
 tract, 220, 221, 250, 256, 289
- Gennari, lines of, 273, 284
- Genu of corpus callosum, 236, 394, 419
 of facial nerve, 150
 of internal capsule, 250, 254, 396, 398
 internum of facial nerve, 170, 175, 366, 368
- Germinal cells, 36, 37
- Gitter cells, 58
- Gland, parotid, innervation of, 173
 salivary, innervation of, 173
 submaxillary, paths for efferent innervation of, 338
- Glial sheath, 88
- Globus pallidus, 248, 287, 313, 314, 388-398, 421-429
- Glomeruli, cerebellar, 201
 olfactory, 267
 of sensory axons, 66, 67
 of sympathetic ganglia, 327
- Glossopharyngeal nerve, 114, 122, 143, 187, 360
- Golgi cells, Type I, 43, 90
 Type II, 43, 45, 90, 201
 staining method, 444
- Goll, column or tract of. See *Fasciculus gracilis*.
- Gombault and Philippe, triangle of, 108
- Gowers' tract. See *Tract*, spinocerebellar, ventral.
- Granular corpuscle, compound, 58
 layer of cerebellum, 200
 of cerebral cortex, 275, 276, 285
- Granule cells of cerebellar cortex, 201, 201-203
 of cerebral cortex, 275
 of fascia dentata, 269, 270
 of olfactory bulb, 267, 268
- Granules, Nissl's, 46, 46, 402
 pigment, in cytoplasm, 47
- Gray column, dorsal, 42
 ventral, 42
 commissure, 81, 84
 matter (or substance), central, 132, 134, 211, 433
 of spinal cord, 81-85
 development, 42
 microscopic anatomy, 89
 subependymal, 419-429
 rami communicantes, 323, 333
 stratum, central, 159
- Groove. See *Sulcus* and *Fissure*.
- Ground bundle. See *Fasciculus proprius*.
- Gudden's commissure, 219, 220
- Gustatory apparatus, 176
- Gyrus (or gyri), angular, 229, 284
 annectent, 227
 callosal. See *Gyrus cinguli*.
- Gyrus (or gyri) centralis anterior, 229, 282, 284, 421-434
 posterior, 229, 283, 424-434
 cinguli, 232, 286, 419-434
 dentatus. See *Fascia dentata*.
 diagonal, of rhinencephalon, 258
 fornicatus, 233
 frontal, ascending. See *Gyrus*, anterior central.
 inferior, 229, 419-423
 middle, 229, 419-421
 superior, 229, 233, 419-429
 transverse, 229
 fusiform, 233, 421-434
 hippocampal, 116, 233, 259, 260, 268, 269, 426-431
 insulae, 230
 limbic. See *Lobe*, limbic.
 lingual, 231, 284, 434
 marginalis. See *Gyrus*, frontal, superior.
 olfactory, lateral, 116, 258, 259, 260, 268
 medial, 116, 257
 orbital, 235, 419, 420
 postcentral. See *Gyrus centralis posterior*.
 precentral. See *Gyrus centralis anterior*.
 rectus, 235, 419, 420
 subcallosal, 258
 supracallosal, 237, 261
 supramarginal, 229, 284, 431-434
 temporal, inferior, 229, 419-434
 middle, 229, 419-434
 superior, 229, 419-434
 transverse, 229, 285
 uncinatus. See *Gyrus*, hippocampal.
- HABENULAR commissure, 216, 392
 ganglion, 29, 216, 271, 392, 396
 nucleus, 29, 216, 433
 trigone, 216
- Habenulopeduncular tract, 216
- Hair-follicles, nerve-endings in, 72, 73
- Hearing, organs of, 180-182, 299
- Heart, paths for efferent innervation of, 338
- Heat, sensations of, 103, 296
- Hemianopsia, 221
- Hemiplegia, 312
- Hemisection of spinal cord, 112
- Hemispheres, cerebellar, 190, 191
 cerebral, 25, 113, 223, 225
- Hemorrhage, cerebral, case illustrating, 474
- Heschl's convolution, 229
- Hillock, axon, 43, 49
- Hilus nuclei olivaris, 354-358
- Hind-brain. See *Metencephalon* and *Rhombencephalon*.
- Hippocampal commissure, 225, 244, 263, 288
 digitations, 239, 261
 fissure, 231, 260, 426
 gyrus, 116, 233, 259, 260, 268, 269, 426-431
 rudiment, 237, 258, 261
- Hippocampus, 243, 260, 268, 269, 270, 426-434
- Histogenesis of cerebellar cortex, 190
 of cerebral cortex, 224
 of nervous system, 36
 of peripheral nervous system, 40, 41
 of spinal cord, 36, 39, 40
 ganglia, 39, 40
- Horizontal cells of Cajal, 275

- Horns of lateral ventricle, 223, 238, 419-423.
See also *Column*.
- Hypogastric plexus, 337
- Hypoglossal nerve, 114, 122, 126, 142, 169, 188, 350-358
nucleus, 126, 131, 142, 169, 174, 352-358, 403-405, 408
paralysis, crossed, cases illustrating, 469, 470
- Hypophysis, 26, 34, 217
in the dogfish, 30
- Hypothalamic nucleus, 215
sulcus, 32, 33, 208
- Hypothalamico-hypophyseal tract, 218
- Hypothalamus, 31, 32, 33, 117, 217, 427
function of, 217
in the dogfish, 30
- INCISURA. See *Notch*.
- Indusium griseum, 237, 261, 423
- Infundibulum, 115, 217, 424
- Insula, 223, 226, 230, 394-398, 421-430
- Intercellular plexus of sympathetic ganglion, 330
- Interoceptive nerve-fibers, 68, 101
- Internuncial nerve-fibers, 254
- Interparietal sulcus, 229
- Interpeduncular fossa (or space), 115, 374-382
ganglion, 159, 271
nucleus, 115, 413-415, 417
- Interstitial nucleus, 148, 418, 419
- Interventricular foramen, 26, 117, 239, 398, 424
- Intumescencia cervicalis, 76, 87
lumbalis, 76, 86
- Invertebrates, nervous system of, 18, 19, 20
- Iris, innervation of, 320
- Island of Reil. See *Insula*.
- Isthmus of gyrus fornicatus, 233
- Iter a tertio ad quartum ventriculum. See *Aqueductus cerebri*.
- JELLY-FISH, 19
- Joints, pathway of sensations from, 301
sensory nerve-endings in, 73
- Jugular ganglion, 188
- KRAUSE, end bulbs of, 71, 72
- LABORATORY outline, 437-461
- Lamina affixa, 209, 240
alar. See *Plate*, alar.
basal. See *Plate*, basal.
medullaris involuta. See *Stratum lacunosum*.
quadrigemina, 117, 125, 128, 129, 154
rostralis, 207, 236
septi pellucidi, 263
terminalis, 32, 207, 225, 421
- Laminae medullares of lentiform nucleus, 247, 396, 398, 421-424
thalami, 211, 392, 396, 398, 423-433
- Larynx, muscles of, innervation, 169
- Lateral line canal, 438
- Law, Bell's, 64
of dynamic polarity, 49
- Layers of cerebellar cortex, 200, 201, 275-277, 285
of cerebral cortex, 275-277
- Layers, ependymal, 36, 37
mantle, 36, 37, 42, 190
marginal, 36, 37, 42, 190
of retina, 218, 218
- Lemniscus, lateral, 129, 153, 158, 161, 181, 182, 368-374
medial, 132, 135, 137, 141, 149, 158, 352-386, 394
- Lenticular fasciculus, 216, 390-394, 426
nucleus. See *Lentiform nucleus*.
- Lentiform nucleus, 245, 246, 253, 255, 292, 394, 425
- Ligamentum denticulatum, 77
- Light reflex, 320
- Limbic lobe, 233
- Limen insulae, 114, 230, 259, 260
- Limiting membrane, external, 36, 37
internal, 36, 37
- Line (or lines), of Baillarger, 273
of Gennari, 273, 284
- Linea splendens, 77
- Lingual gyrus, 231, 284, 434
nerve, 187
- Lingula of cerebellum, 127, 193, 195
- Lip, rhombic, 189
- Lissauer's tract. See *Fasciculus dorsolateralis*.
- Lobe (lobus or lobes) centralis, 193
cerebellar, 191-195
cerebral, 223, 227
flocculonodular, 191, 192, 195, 204
frontal, 223, 227, 228
inferior, 28
insular. See *Insula*.
limbic, 233
lineae lateralis, 27, 441
occipital, 223, 227, 230, 231
olfactory, 223
optic, 160
in the dogfish, 27, 28, 28, 29
parietal, 227, 229
posterior, of hypophysis, 33
pyriform. See *Area*, pyriform.
temporal, 223, 228, 229
visceral, 27
- Lobule (or lobulus) ansiformis, 192, 194
ansoparamedianus, 192
biventral, 194
medius medianus, 192, 194
paracentral, 233, 282, 430-434
paramedianus, 192, 194
parietal, inferior, 229, 431-434
superior, 229, 284
quadrate. See *Precuneus*.
semilunar, inferior, 194
superior, 194
simplex, 192, 193
- Localization of function in cerebellum, 204
in cerebral cortex, 280
in thalamus, 215
- Locus caeruleus, 126
- Lorenzini, ampullae of, 438
- Lumbosacral plexus, 62
- Luschka's foramen, 124
- Luys, nucleus of. See *Nucleus*, subthalamic.
- Lyra. See *Commissure*, hippocampal.
- MACROSMATIC mammals, 257
- Macula lutea, 219
- Magendie's foramen, 124

- Magnocellular nucleus of reticular formation, 142
 Mammillary bodies, 34, 114, 115, 217, 271, 272, 380, 382, 386, 388, 426
 Mammillotegmental tract, 217, 272
 Mammillothalamic tract, 211, 217, 388-398, 426
 Mantle layer, 36, 37, 42, 190
 Marchi staining method, 443
 Marginal layer, 36, 37, 42, 190
 ramus, 232
 Martinotti, cells of, 269, 275
 Massa intermedia, 34, 210, 426, 428
 Mastication, muscles of, innervation, 169, 178
 Matter, gray, 42, 81, 89
 central, 132, 134, 159, 211, 376, 433
 white, 42, 85, 88
 Medulla oblongata, 114, 114, 117, 130
 anatomy of, 117
 closed portion, 118
 development, 32, 34
 in the dogfish, 27, 27
 dorsal area, 121
 fissures, 118, 119
 form, 117-122
 internal structure, 130
 lateral area, 119
 length, 117
 nerve roots, 122
 open portion, 118
 reflex arcs, 317, 318
 sulci, 118, 119
 ventral area, 119
 spinalis. See *Spinal cord*
 Medullary body, 190, 195
 center (substance), of cerebral hemisphere, 236, 288
 laminae of lentiform nucleus, 247, 396, 398, 421-424
 of thalamus, 211, 392, 396, 398, 423-433
 sheath. See *Myelin sheath*.
 velum, anterior, of fourth ventricle, 124, 125, 126, 153, 372, 374
 Medulloblasts, 38
 Meissner's plexus, 335
 tactile corpuscle, 71, 71
 Membrane, arachnoid, 449
 limiting, external, 36, 37
 internal, 36, 37
 pia-glial, 58, 88
 Meninges, 76, 450
 Merkel's corpuscles, 70, 70
 Mesencephalic nucleus. See *Nucleus of trigeminal nerve*.
 root of trigeminal nerve, 150, 370, 374
 Mesencephalon, 24, 26, 30, 31, 32, 33, 34, 36, 113, 113, 117, 127, 154
 in the dogfish, 27, 28
 form, 127
 internal structure, 154
 Mesenteric ganglion, 335
 Metamerism, 62. See also *Segmentation*.
 Metathalamus, 210, 215
 Metencephalon, 25, 26, 30, 31, 32, 33
 Methylene blue stain, 444
 Meynert's commissure, 388, 394
 fasciculus, 216
 Microglia, 57, 58, 58
 origin, 38
 Microsmatic mammals, 257
 Midbrain. See *Mesencephalon*.
 Mitochondria, 47
 Mitral cells, 266, 267
 Molecular layer of cerebellar cortex, 201
 of cerebral cortex, 275
 of hippocampus, 268
 of retina, 218, 218
 Monakow, tract of. See *Tract, rubrospinal*.
 Monoplegia, 312
 Monro, foramen of. See *Foramen, interven-tricular*.
 Monticulus. See *Culmen* and *Declive monticuli*.
 Mossy fibers of cerebellum, 57, 201, 202, 203
 Motor aphasia, 287
 apparatus, 306
 area of cerebral cortex, 282, 307, 308
 end-plates, 65
 nerve-fibers, 62, 64
 neuron, 21, 44, 49, 90
 primary, 95, 307, 310
 paths, 307
 for cranial nerves, 310
 extrapyramidal, 312
 for spinal nerves, 308
 physiological and clinical significance, 312
 synergy, 204
 Muscle, branchial, innervation of, 169
 cardiac, innervation of, 338
 of eye, innervation of, 173, 179
 of facial expression, innervation of, 169
 of larynx, innervation of, 169
 of mastication, innervation of, 169, 178
 nerve endings in, 65, 73
 of pharynx and larynx, innervation of, 169
 sense (proprioceptive), 69, 73, 100, 301
 skeletal. See *Muscle, branchial and somatic*.
 smooth or unstriated. See *Muscle, visceral*.
 somatic, innervation of, 65, 165
 spindles, 75
 of tongue, innervation of, 188
 tonus, regulation of, 203, 204
 visceral, innervation of, 64, 169, 172
 Muscular coordination, 204
 Myelencephalon, 25, 26, 30, 31, 32, 33, 36
 Myelin, 50
 sheath, 41, 44, 49, 50
 Myelinated nerve-fibers, 49, 50, 51, 68, 69, 88, 89
 Myenteric plexus of Auerbach, 335
 reflexes, 327

 NASAL capsule, 438
 Neocerebellum, 195, 204
 Neopallium, 116, 226, 235
 Nerve (nervus) abducens, 122, 150, 168, 186, 362, 364, 366
 accessory, 72, 122, 171, 171, 188, 350
 acoustic, 122, 180, 187, 362
 auditory. See *Nerve, acoustic*.
 cardiac sympathetic, 333, 334
 carotid, 334
 cerebral, 60
 cerebrospinal, 60
 chorda tympani, 187, 338
 ciliary, 338
 cochlear, 122, 146, 180, 187
 components of, 64. See also *Nerve-fibers*.
 cranial, 60, 163
 central connections, 130
 functional components, 163, 164
 motor path, 310

- Nerve (nervus), cranial, nuclei of, 163
 reflex paths, 316
 summary of origin, composition and connections, 185
 eighth. See *Nerves*, acoustic, vestibular, and cochlear.
 eleventh. See *Nerve*, accessory.
 facial, 114, 122, 150, 170, 186, 362-368
 fifth. See *Nerve*, trigeminal.
 first. See *Nerve*, olfactory.
 fourth. See *Nerve*, trochlear.
 glossopharyngeal, 114, 122, 143, 187, 360
 hypoglossal, 114, 122, 126, 142, 169, 188, 350-358
 intermedius, 114, 122, 186
 of Lancisi. See *Stria longitudinalis medialis*.
 lingual, 187
 ninth. See *Nerve*, glossopharyngeal.
 oculomotor, 130, 159, 165, 173, 186, 376-380
 in the dogfish, 27, 28, 28
 olfactory, 185, 257, 265
 in the dogfish, 27, 30
 optic, 382
 development, 206
 phrenic, 64
 pneumogastric. See *Nerve*, vagus.
 second. See *Nerve*, optic.
 seventh. See *Nerve*, facial.
 sixth. See *Nerve*, abducens.
 spinal, 60, 61
 development of, 40
 motor path for, 308
 splanchnic, 334, 335
 sympathetic, 331
 tenth. See *Nerve*, vagus.
 terminalis, 27, 30, 185
 third. See *Nerve*, oculomotor.
 thoracic, 62
 trigeminal, 114, 121, 123, 130, 133, 140, 150, 152, 159, 176, 177, 179, 186, 368-370
 exteroceptive paths, 298, 298
 trochlear, 114, 124, 159, 167, 186, 374
 in dogfish, 27, 28, 28
 twelfth. See *Nerve*, hypoglossal.
 vagus, 114, 122, 143, 171, 172, 187, 318, 335, 356, 358
 vestibular, 147, 180, 182, 184, 187, 362, 364
 cerebellar connections, 304
 of Wrisberg. See *Nervus intermedius*.
- Nerve-cells, 43. See also *Neurons* and *Cells*.
 autonomic. See *Neurons*, sympathetic.
 motor, for involuntary muscles, 173
 for voluntary muscles, 173
 processes, 43
 shape, 43
 of spinal cord, 90
 structure, 45
 types, 43, 44
- Nerve-endings, encapsulated, 71, 71
 free in epidermis, 69, 70
 in hair-follicles, 72, 73
 in Meissner's corpuscles, 71
 in Merkel's tactile disks, 70
 in muscle spindles, 74, 75
 peripheral, 69-75
 plexuses of sensory nerve-fibers, 69
 sensory, in muscles, joints and tendons, 73
 in skin, 69
 in synapse. See *Synapse*.
 in voluntary muscle, 65
- Nerve-fibers, 43, 50. See also *Fibers*.
 afferent, 62, 64. See also *Nerve-fibers*, somatic and visceral afferent.
 association, 90, 93, 94, 290, 330
 autonomic. See *Nerve-fibers*, postganglionic and preganglionic.
 of cerebellar cortex, 202
 of cerebral cortex, 273, 274
 classification, 64
 collateral, 43, 97, 98, 344
 commissural, 90, 93, 94, 288
 conduction of impulses by, 48
 degeneration, 52
 development, 40, 41
 of dorsal root, 96
 efferent, 62, 64. See also *Nerve-fibers*, somatic and visceral efferent.
 exteroceptive, 68, 69, 101
 gray. See *Nerve-fibers*, postganglionic.
 interoceptive, 68, 101
 internuncial, 254
 to involuntary muscles, 64
 medullated. See *Nerve-fibers*, myelinated.
 motor, 62, 64
 myelinated, 49, 50, 51, 68, 69, 88, 89
 nonmedullated. See *Nerve-fibers*, unmyelinated.
 postganglionic, 325, 328, 332
 preganglionic, 325, 330, 331, 332, 333
 proprioceptive, 69, 73, 99
 regeneration, 52
 of Remak. See *Nerve-fibers*, unmyelinated.
 sensory, 21, 22, 37, 62
 somatic afferent, 62, 68
 general, 163, 177, 186, 188
 special, 163, 180, 187
 efferent, 64, 65, 88, 89, 163, 165, 186, 188
 striofugal, 254
 sympathetic. See *Nerve-fibers*, postganglionic
 terminal, 98
 unmyelinated, 51, 66, 68, 70, 105
 visceral afferent, 64, 323, 333
 general, 163, 175, 186, 188
 special, 163, 175, 187, 188
 efferent, 64, 324
 general, 163, 172, 186, 187, 188
 special, 163, 169, 187, 188
 to voluntary muscle. See *Nerve-fibers*, somatic efferent and special visceral efferent.
 of white rami, 64, 333
- Nerve-root. See *Root*.
- Nervous system, autonomic, 325, 326
 conduction paths belonging to, 337
 cranial, 325
 craniosacral, 327
 sacral, 326
 thoracolumbar, 326, 327
 central, 19, 20, 60, 61
 cerebrospinal, 61
 development of, 24, 30, 36
 diffuse, 18, 19
 invertebrate, 18, 19, 20
 origin and function of, 17
 peripheral, 60
 sympathetic, 61, 61, 322, 322, 332, 336
 vertebrate, 21, 22
- Net, nervous, 19, 327. See also *Plexus*.
- Neural crest, 38
 groove, 24
 plate, 24

- Neural tube, 24, 24, 25, 30, 36
 Neurilemma, 44, 49, 50
 Neurobiotaxis, 173, 175
 Neuroblasts, 38, 39
 Neurofibrils, 46, 47
 Neuroglia, 37, 56, 56, 57, 88
 Neuromuscular end-organs, 75
 mechanism, 17
 stages in differentiation, 18
 Neuron (or neurons), 43. See also *Nerve-cells*.
 afferent, development, 38
 association. See *Fibers*, association.
 of Betz, 277, 282
 bipolar, 40, 40, 44, 67, 218, 218
 of cerebellar cortex, 200–203
 of cerebral cortex, 274, 275
 chains, 43, 47, 52
 commissural. See *Fibers*, commissural.
 concept, 41, 52
 development, 38
 form of, 43
 horizontal, of Cajal, 275
 interrelation of, 47
 lower motor, 307, 310
 of Martinotti, 269, 275
 motor, 21, 44, 49, 90, 173
 primary, 95, 307, 310
 multipolar, 44, 90
 of olfactory bulb, 265, 266
 polarization of, 49
 postganglionic, 324, 325, 332
 preganglionic, 324, 325, 328, 330, 333
 of Purkinje, 200, 201
 pyramidal, 44, 44, 269, 274, 275
 of retina, 218, 218
 sensory, 21, 22, 37, 62
 of spinal cord, 90
 stellate, 275
 structure of, 45
 sympathetic, 327
 theory. See *Neuron* concept.
 trophic unity of, 51
 Type I, 43, 90
 Type II, 43, 45, 90
 unipolar, 40, 40, 44, 66
 upper motor, 307, 308, 310
 Neuropil, 19, 20, 43, 89
 Neuropore, 24
 Neurotendinous end-organs, 75
 Ninth nerve. See *Nerve*, glossopharyngeal.
 Nissl's bodies or granules, 46, 46, 402
 methylene blue stain, 444
 Nodes of Ranvier, 49, 50, 51
 Nodule of vermis, 192, 195
 Notch, cerebellar, anterior, 190
 posterior, 191
 preoccipital, 227
 Nuclear columns, longitudinal, 163
 layers of retina, 218, 218
 Nucleated sheath. See *Neurilemma*.
 Nucleus (or nuclei), 415, 416, 417
 of abducens nerve, 150, 168, 366, 406, 409, 412
 accessory cuneate, 402, 403–405
 of accessory nerve, 402, 403
 of acoustic nerve. See *Nuclei*, cochlear and vestibular.
 ambiguus, 143, 171, 356, 358, 403–405, 407
 amygdaloid, 242, 245, 249, 384, 421–426
 angular, 406, 409, 412
 Nucleus (or nuclei), anterior medial, 167, 173
 thalamic, 211, 398, 426–431
 arcuate, 136, 140, 352–360, 403–406, 406
 thalami, 212, 390, 392, 394
 of Bechterew, 148, 183
 of brain stem in transverse sections, 400–418
 caudatus, 245, 246, 255, 384–398, 420–425
 centralis superior, 153, 154, 411, 413, 415, 416
 of thalamus, 211, 388–396
 of cerebellum, 196, 197, 199
 cochlear, 122, 146, 180, 360, 362, 405, 406, 410
 commissural, 176, 403, 407
 of cranial nerves, 163
 cuneatus, 121, 132, 134, 135, 346–356, 402, 403, 404
 lateralis, 354–357
 of Darkschewitsch, 148, 418, 418
 of Deiters, 147, 183
 dentate, 196, 196, 197, 199
 of dorsal funiculus. See *Nucleus gracilis* and *Nucleus cuneatus*.
 dorsal motor, of vagus, 143, 172, 174, 356, 358, 403–405, 407
 of raphé, 413, 416
 dorsalis, 91, 101
 Edinger-Westphal, 168, 173
 emboliformis, 196, 196, 197
 of eminentia teres, 360, 362, 404–406, 408
 exteroceptive, 178, 180
 of facial nerve, motor, 150, 170, 174, 362–366, 406, 409, 412
 of fasciculus cuneatus. See *Nucleus cuneatus*.
 gracilis. See *Nucleus gracilis*.
 solitarius. See *Nucleus* of tractus solitarius.
 fastigii, 196, 196, 197, 199
 of fifth nerve. See *Nuclei* of trigeminal nerve.
 of formatio reticularis grisea, 408
 of fourth nerve. See *Nucleus* of trochlear nerve.
 funiculi cuneati. See *Nucleus cuneatus*.
 gracilis. See *Nucleus gracilis*.
 of funiculus teres, 408
 globosus of cerebellum, 196, 196, 197
 of thalamus, 211
 of glossopharyngeal nerve. See *Nucleus ambiguus* and *Nucleus* of tractus solitarius.
 gracilis, 121, 132, 134, 135, 344–356, 402, 403, 404
 habenulæ, 29, 216, 433
 of hypoglossal nerve, 126, 131, 142, 169, 174, 352–358, 403–405, 408
 hypoglossal, small celled. See *Nucleus* of Roller.
 hypothalamicus. See *Nucleus*, subthalamic.
 of inferior colliculus, 155, 158, 161, 162, 376, 378, 414, 415, 417
 infratrigeminalis, 404, 404
 intercalatus, 126, 143, 356–358, 404, 405, 408
 interfascicularis hypoglossi, 404, 408
 interpeduncular, 115, 413, 415, 417
 interstitial, 148, 418, 419
 lateral, reticular, of medulla oblongata, 142, 352–358, 402, 403, 404
 of thalamus, 211, 396, 398, 424–431
 lemnisci lateralis, 153, 182, 374, 413, 417
 lentiform, 245, 246, 253, 255, 292, 394, 425
 of Luys. See *Nucleus*, subthalamic.
 magnocellular, of reticular formation, 405, 406, 409
 marginalis, 402

- Nucleus (or nuclei) marginalis corpus restiformis, 410
 medial, of thalamus, 211
 mesencephalic. See *Nucleus* of trigeminal nerve.
 motorius dissipatus formationis reticularis, 405, 406, 409, 409, 410
 of nerve-cell, 45
 of oculomotor nerve, 159, 165, 167, 378-384, 418
 olivary, 138
 accessory, 138
 dorsal, 138, 356-358
 medial, 138, 352-360
 inferior, 119, 138, 139, 354, 362
 superior, 147, 148, 181, 364-370, 406, 409, 411, 412
 of origin, 174
 pallidus of raphé, 405, 406, 410
 paramedianus dorsalis. See *Nucleus* of eminentia teres.
 pedunculopontile tegmental, 413, 414, 417
 perivagalis, 404, 404
 of Perlia, medial, 166, 167
 perpendicular, of formatio reticularis alba, 404, 410
 pigmentosus of locus cœruleus, 411-415, 417
 pontis, 417
 segmentocerebellaris, 406-411, 417
 segmentopontilis, 406-411, 417
 pontis, 145, 364-372, 406, 409, 411, 413, 415
 pontobulbaris, 404, 410
 postpyramidal, 410
 præpositus, 405, 406, 408
 proprioceptive, 178, 180
 of raphé, dorsal, 154
 and formatio reticularis alba, 404, 410
 red, 124, 155, 156, 156, 314, 315, 316, 378-388, 429, 430
 reticular, lateral, of medulla oblongata, 142, 352-358, 402, 403, 404
 reticulotegmental, 154, 411, 416
 retrofacialis, 405, 412
 of Roller, 174, 404, 405, 408
 roof, of cerebellum. See *Nucleus* fastigii.
 ruber. See *Nucleus*, red.
 salivatorius, 172, 408
 of Schwalbe. See *Nucleus*, vestibular, medial.
 semilunar, of thalamus, 212, 430
 somatic afferent, 165, 177, 180
 efferent, 165
 lateral, 169
 of spinal tract N. V., 121, 133, 140, 150, 177, 344-366, 402, 403-406, 409, 412
 sublingualis. See *Nucleus* of Roller.
 subthalamic (hypothalamic nucleus, corpus luysi), 215, 386-390, 394, 428
 supraoptic, 218
 supraspinalis, 402, 403
 supratrochlear. See *Nucleus*, tegmental, dorsal.
 tecti. See *Nucleus* fastigii.
 tegmental, dorsal, 153, 154
 medial, 415
 pedunculopontile, 413, 414, 416
 reticular, 411, 415
 ventral, 153, 154
 terminal, 174, 175
 thalamic, 210-215, 285, 286, 287, 396, 398, 426-431
- Nucleus (or nuclei) of tractus solitarius, 143, 174, 176, 318, 404, 405, 407
 spinalis N. trigemini, 133, 140, 150, 177, 344-366, 402, 403-406, 409, 412
 of trapezoid body, 181, 182, 406, 412
 of trigeminal nerve, 150, 152
 main sensory, 130, 131, 150, 152, 178, 179, 368, 370, 409, 411, 413
 mesencephalic, 151, 152, 178, 179, 411, 413, 414
 motor, 150, 152, 169, 179, 370, 409, 411, 414
 spinal, 133, 140, 150, 152, 177, 179, 344-366, 402, 403-406, 409, 412
 of trochlear nerve, 159, 167, 374, 376, 415, 418
 of vagus, motor. See *Nucleus*, dorsal motor, of vagus.
 ventral, of thalamus, 211, 212, 213
 vestibular, 147, 182, 360-366, 406, 409, 410-412
 visceral afferent, 165, 176
 efferent, 165, 169, 172
 Nystagmus, 318
- OBEX, 125, 127
 Occipital lobe, 223, 227, 230, 231
 sulcus, transverse, 229
 Occipitofrontal fasciculus, inferior, 290, 292
 superior, 290, 291, 420-430
 Oculomotor nerve, 128, 159, 165, 173, 186, 376-380
 in the dogfish, 27, 28, 28
 nuclei, 159, 165, 167, 378-384, 418
 paralysis, case illustrating, 472
 sulcus, 114
 Olfactory apparatus, 217, 265-272
 bulb, 115, 257-265, 266, 267
 in the dogfish, 27, 28, 29, 30
 cells of nasal mucous membrane, 265
 cortex. See *Archipallium*.
 glomerulus, 267
 gyri, 116, 257, 258, 268
 lobe, 223
 nerve, 185, 257, 265
 in the dogfish, 27, 30
 pathways, 270
 receptive center, 285
 striae, 114, 115, 258, 268
 sulcus, 114, 235
 tract, 257, 268, 419, 420
 trigone, 114, 257
 tubercle, 259
 Oligodendroglia, 57, 57, 58, 88
 Olivary nucleus, 138
 accessory, 138
 dorsal, 138, 356, 358, 404, 405
 medial, 138, 352-360, 403, 405
 inferior, 119, 138, 139, 147, 148, 355, 362, 403-406
 superior, 181, 364-370, 406, 409, 411, 412
 peduncle. See *Stalk* of superior olive.
 Olive (oliva, olivary body), 114, 119
 Olivocerebellar fibers, 139, 197, 358-362
 Olivospinal tract, 110, 111
 Opercula, 223, 230
 Optic apparatus, 206, 218
 center, 284
 chiasma, 33, 114, 115, 219, 239, 382, 421, 423
 in the dogfish, 30

- Optic cup, 31, 206
lobes, 160
in the dogfish, 27, 28, 28, 29
nerve, 185, 206, 382
radiation, 221, 255, 394-398
recess, 207, 239
reflex arc, 320, 321
stalk, 31, 206
tectum. See *Colliculus superior*.
tract, 114, 115, 218, 219, 221, 380-388, 394, 424-429
vesicle, 206
- Oral sense, 272
- Orbital gyrus, 235, 419, 420
sulci, 235
- Organ, lateral line, 438
spiral, of Corti, 180
- Osmic acid stain, 443
- Otic ganglion, 337
- Oval area of Flechsig, 108
- PACCHIONIAN bodies, 451
- Pacinian corpuscles, 71, 72, 74
- Pain, apparatus of, 69, 103, 104, 296
center of, 215
referred, 105
- Paleostriatum, 314
- Pallium, 25, 26, 31, 32, 32, 223
- Pal-Weigert staining method, 443
- Parabigeminal body, 376, 378
- Paracentral lobule, 233, 282, 430-434
sulcus, 232
- Parafloccular fissure, 193
- Paralysis, 312
cases illustrating, 468-475
- Paramedian lobule, 192, 194
- Paraphysis, 29, 30
- Parasympathetic system. See *Nervous system*, autonomic, craniosacral.
- Paraterminal body, 258, 260
- Parietal lobe, 227, 229
lobules, 229, 284, 431-434
- Parieto-occipital fissure, 227, 231
- Parolfactory area of Broca, 258
sulcus, anterior, 232
posterior, 232, 259
- Parotid gland, innervation of, 173
- Pars anterior lobuli quadrangularis, 193
basilaris pontis, 123, 144
dorsalis pontis, 123, 146
frontalis capsulae internae, 250
intermedia of Wrisberg. See *Nervus intermedius*.
mammillaris hypothalami, 217
occipitalis capsulae internae, 250
optica thalami, 217
posterior lobuli quadrangularis, 193
- Past-pointing, 204
- Path (or pathway), afferent, cerebellar, 198, 202, 303, 304
spinal, 99, 294
auditory, 181, 299
cerebello-rubro-spinal, 314, 315
cortico-ponto-cerebellar, 145, 146, 314, 314
craniosacral, 337, 338
efferent, 306
cerebellar, 199, 203
sympathetic, 337
for eye, 337
- Path (or pathway), efferent, sympathetic, for heart, 338
for stomach, 339
for submaxillary gland, 338
for urinary bladder, 339
- exteroceptive, 69, 101, 293
- final common, 95, 301
- motor, 307
for cranial nerves, 310
extrapyramidal, 312
physiological and clinical significance, 312
for spinal nerves, 308
- olfactory, 270
for pain, 296, 297
- proprioceptive, 73, 80, 301, 304
- secondary afferent, from tractus solitarius, 176
of trigeminal nerve, 159, 178, 180, 298
vestibular, 184
- spino-reticulo-thalamic, 296
for taste, 175
for thermal sensibility, 296, 297
thoracolumbar, 338, 339, 340
for touch, 294, 295
vestibular, 184
visual, 218, 219, 219, 221
- Peduncle (or peduncles), cerebellar, 196
inferior, 116, 122, 139, 197
middle, 117, 122, 145, 196
superior, 117, 124, 151, 154, 198
cerebral, 32, 34, 114, 115, 115, 117, 128, 154
of corpus callosum. See *Gyrus subcallosus*.
of flocculus, 195
of mammillary body, 217
olivary. See *Stalk* of superior olive.
of pineal body. See *Stalk* of pineal body.
thalamic, 255
- Pedunculopontile tegmental nucleus, 413, 414, 417
- Pelvic plexuses, 337
- Perforated space or substance. See *Substantia perforata*.
- Pericellular plexus of spinal ganglion, 68
of sympathetic ganglion, 331, 331
- Perikaryon, 43
- Peripheral nervous system, 60
laboratory exercises, 444
- Perlia, medial nucleus of, 166, 167
- Pes pedunculi. See *Basis pedunculi*.
- Petrosal ganglion, 187
- Pharynx, muscles of, innervation, 169
- Philippe and Gombault, triangle of, 108
- Phrenic nerve, 64
- Pia mater, 76, 77, 449
- Pia-glial membrane, 58, 88
- Pig, fetal, brain of, 442
- Pigment granules in cytoplasm, 47
- Pineal body, 128, 129, 216
in the dogfish, 29, 29
recess, 207
- Placodes, 39
- Plate, alar, 34, 34, 163
basal, 34, 34, 163
cerebellar, 190, 195
neural, 24
- Plexus of Auerbach, 335
brachial, 62
cardiac, 334
carotid, 334
celiac, 323, 335

- Plexus, cephalic ganglionated, 337
 chorioid, of fourth ventricle, 127, 127
 lateral, 223, 243, 244, 424-434
 of third ventricle, 208
 esophageal, 335
 gastric, 335
 hypogastric, 337
 intercellular, of sympathetic ganglion, 330
 lumbosacral, 62
 of Meissner, 335
 mesenteric, 335
 myenteric, 335
 pelvic, 337
 pericellular, of spinal ganglion, 68
 of sympathetic ganglion, 331, 331
 pulmonary, 335
 solar, 335
 submucous, 335
 sympathetic, 331, 334
 vesical, 340
 Polarity, dynamic, law of, 49
 Poles of cerebral hemispheres, 225
 Poliomyelitis, acute anterior, case illustrating, 462
 Pons (varolii), 114, 114, 122, 144
 anatomy of, 122
 basilar or ventral part, 116, 123, 144, 364, 372
 development, 32, 34
 dorsal or tegmental part, 123, 146, 364
 gray matter, 132, 134
 internal structure, 144, 360, 362
 longitudinal fasciculi, 144
 nuclei of, 145
 tænia of, 145
 transverse fibers of, 144, 372
 Ponticulus. See *Tænia* of fourth ventricle.
 Pontile arteries, 446
 brachium, 117, 122, 145, 196, 364-370
 flexure, 30, 31
 nucleus, 145, 364-372, 406, 409, 411, 413, 414
 Pontine cistern, 449
 Pontobulbar nucleus, 404, 410
 Postcentral sulci, 229
 Postclival sulcus, 190, 191
 Posterior lobe of hypophysis, 33
 Postganglionic nerve-fibers, 325, 328, 332
 Precentral sulcus, 228
 Precuneus, 233, 434
 Preganglionic nerve-fibers, 325, 330, 331, 332
 Preoccipital notch, 227
 Preoptic region, 421-423
 Prepyramidal sulcus, 194
 Pressure, sensation of, 294
 touch, 69
 Presubiculum, 268
 Pretectal region, 220
 Processus reticularis. See *Reticular* formation.
 Projection centers, 282, 283
 fibers, 289
 Proprioceptive functions, 100
 nerve-fibers, 69, 73, 99
 nuclei, 178, 180
 pathways, 100, 301, 304
 laboratory exercises, 453
 Prosencephalon, 24, 26, 30, 33, 34, 113, 113
 laboratory exercises, 456
 Protoplasm, 17
 Protoplasmic astrocytes, 56, 57, 57
 Psalterium. See *Commissure*, hippocampal.
 Pulmonary plexus, 335
 Pulvinar, 208, 214, 384-392, 396, 398, 433
 Pupil, Argyll Robertson, 321
 Pupillary reactions, 320
 reflex arc, 320, 320
 skin reflex, 321
 Purkinje cells, 200, 201-203
 Putamen, 248, 384-398, 420-431
 Pyramid (or pyramis), decussation of, 119
 of medulla oblongata, 114, 119, 120, 134, 348-360
 of vermis, 194
 Pyramidal cells, 44, 44, 269, 274, 276
 tract, 109, 308
 aberrant, 311
 anterior. See *Tract*, corticospinal ventral.
 crossed, 109
 direct, 110
 uncrossed, lateral, 309
 Pyridine-silver staining method, 443
 Pyriform area, 116, 259, 268
 QUADRIGEMINAL body, 128, 129, 160, 320
 brachium, inferior, 123, 125, 129, 158, 161, 376-386, 394
 superior, 129, 161, 384-388, 394, 433
 lamina, 117, 125, 128, 154
 RADIATION (or radiatio), auditory or acoustic, 250, 256, 286, 289, 384
 of corpus callosum, 236, 237, 237, 288, 420-434
 occipitothalamic, 255
 optic, 221, 255, 394-398
 sensory, 255
 somesthetic, 286
 tegmental, 386, 388, 429, 430
 thalamic, 210, 250, 255, 283, 286, 289, 424
 Radicular arteries, 87
 Radix. See *Root*.
 Ramus communicans, gray, 323, 333
 white, 323, 333
 dorsal, 62
 marginal, 232
 ventral, 62
 Ranvier's nodes, 49, 50, 51
 Rebound phenomenon, 204
 Receptor, 19, 53, 92
 Recess, lateral, of fourth ventricle, 124, 238, 239
 optic, 207, 239
 pineal, 207
 suprapineal, 208, 238, 239
 Red nucleus, 124, 155, 156, 156, 314, 315, 316, 378-388, 415, 416, 417, 429, 430
 Referred pain, 105
 Reflex arc, 20, 53, 53, 91-95, 316
 auditory, 320
 of brain stem, 316-321
 of corpora quadrigemina, 320
 for coughing and vomiting, 319, 319
 intersegmental, 93
 of medulla oblongata, 317, 318
 myenteric, 327
 optic, 320
 primitive, 94
 pupillary, 320, 320, 321
 pupillary-skin, 321
 respiratory, 318, 318
 scratch, 94, 95

- Reflex arc of spinal cord, 91–95, 316
 vestibular, 317, 317
 vestibulospinal, 318
 visceral, 324, 327
 Regeneration of nerve-fibers, 52
 Region, preoptic, 421–423
 pretectal, 220
 Reil, island of. See *Insula*.
 Remak's fibers. See *Nerve-fibers*, unmyelinated.
 Respiratory reflex mechanism, 318, 318
 Restiform body, 116, 122, 139, 146, 197, 198, 354–368
 Reticular formation (or substance), 83, 134, 141, 142, 146, 348–358, 408, 410
 nucleus, lateral, of medulla oblongata, 142, 352–358, 402, 403, 404
 Reticulospinal tract, 112, 156
 Reticulotegmental nucleus, 154, 411, 416
 Retina, 218, 218
 development, 206
 Rhinal fissure, 116, 226, 232
 Rhinencephalon, 32, 32, 115, 223, 257
 Rhinocœle, 257
 Rhombencephalon, 25, 26, 31, 31, 32, 33, 34, 113, 113
 Rhombic lip, 190
 Rhomboid fossa, 28, 124, 125
 Rod and cone cells, 218, 218
 Rolando, fissure of. See *Sulcus*, central.
 substantia gelatinosa of, 81, 82, 83, 103
 tubercle of. See *Tuberculum cinereum*.
 Roller's nucleus, 174, 404, 405, 408
 Root of abducens nerve, 122
 of accessory nerve, 79, 122, 171
 of acoustic nerve, 122
 anterior spinal. See *Root*, ventral.
 dorsal, 62, 78, 79, 96–99
 of facial nerve, 122, 170, 170
 fields, sensory, 62, 63
 of glossopharyngeal nerve, 122
 of hypoglossal nerve, 122
 mesencephalic, N. V., 151, 151, 370–374
 of oculomotor nerve, 128
 of optic nerve, 219, 220
 posterior spinal. See *Root*, dorsal.
 spinal, 81
 of trigeminal nerve, 123
 of vagus nerve, 122, 171
 ventral, 62, 78, 79
 Rostral lamina, 207, 236
 Rostrum of corpus callosum, 207, 236, 420
 Rubroreticular tract, 156, 156
 Rubrospinal tract (of Monakow), 110, 111, 141, 156, 156, 157
 Rudiment of hippocampus, 237, 258, 261
- SACCULE, 187
 Saccus vasculosus, 28, 29, 30
 Sacral autonomic system, 326
 Sagittal stratum, external, 221, 430–434
 internal, 256, 292, 394–398, 430–434
 Salivary glands, innervation of, 173
 Salivatory nucleus, 172, 408
 Schultze, tract of, 97, 108
 Schwalbe, nucleus of. See *Nucleus*, vestibular, median.
 Sclerosis, lateral, case illustrating, 464
 Scratch-reflex of dog, 94, 95
 Sea-anemone, 17, 19
- Second nerve. See *Nerve*, optic.
 Sections of brain, 342–435
 frontal, through cerebrum, 419–435
 horizontal, through internal capsule, 394–399
 nuclei of brain stem, 400–418
 oblique, through region of transition between midbrain and thalamus, 384–393
 transverse, of brain stem, 342–383
 Segmentation of spinal cord, 76, 80
 Semicircular canals, 304, 438
 Semilunar ganglion, 186
 lobule, inferior, 194
 superior, 194
 nucleus of thalamus, 212, 430
 Sensation of cold, 103, 296
 of hearing, 180–182, 299
 of heat, 103, 296
 muscle, 69, 73, 100, 301
 oral, 272
 of pain, 69, 103, 296
 of pressure, 294
 of sight, 300
 of temperature, 72, 73, 296
 of touch, 69, 102, 294
 visceral, 324
 Sensory dissociation, 101
 ganglia, 39
 nerve-endings in muscles, joints, and tendons, 73
 in skin, 69
 neuron, 21, 22, 37, 62
 pathways of spinal cord, 99–106
 projection centers, 283
 root fields, 62, 63
 Septomarginal bundle or fasciculus, 97, 107
 Septum pellucidum 225, 236, 263, 396, 420–424
 posterior intermediate, 86
 median, 79, 86, 88, 344
 posticum, 77
 Seventh nerve. See *Nerve*, facial.
 Shark. See *Dogfish*.
 Sheath, glial, 88
 medullary. See *Sheath*, myelin.
 myelin, 41, 44, 49, 50
 neurilemma, 44, 49, 50
 of Schwann. See *Neurilemma*.
 Sheep, brain of, 115–116, 121, 128, 457
 Sigalion, 21
 Sight, organs of, 218–222, 300
 Silver stains, use of, 443
 Sixth nerve. See *Nerve*, abducens.
 Skin, sensory nerve-endings in, 69, 72, 73
 Smell, organs of, 257–272
 Solar plexus, 335
 Somatic innervation, 64, 65, 68, 165
 Somesthetic area, 283
 radiation, 286
 Speech centers, 287
 Sphenopalatine ganglion, 337
 Spider cells, 57
 Spinal arteries, 87
 cord, 60, 76
 afferent paths, 99
 blood supply, 87
 cell-columns, 90, 91, 92
 central canal, 85
 cervical enlargement, 76, 78, 82, 87
 character of different regions, 84, 85, 86, 87
 columns of cells. See *Cell-columns*.

- Spinal cord, columns of gray matter, 81, 82, 83
 of white matter. See *Funiculus*.
 commissures, 84
 cornua. See *Columns*.
 coverings, 76
 degeneration from brain lesions, 106, 107
 from cord lesions, 106, 107, 108
 from section of dorsal roots, 106, 107
 development, 41, 42
 external form, 76
 fasciculi, 96
 in fetus and infant, 79
 fissure, anterior median, 77, 78
 funiculi, 79, 96
 gray matter (or substance), 81-85
 area in different regions, 84
 cell-columns, 90, 91, 92
 columns, 81, 82, 83
 development, 42
 horns. See *Columns*.
 microscopic structure, 89
 nuclei. See *Cell-columns*.
 relation to size of nerves, 86
 hemisection of, 112
 internal structure, 88
 laboratory exercises, 444
 lesion, case illustrating, 466
 lumbar enlargement, 76, 78, 83, 86
 microscopic structure, 88
 nerve-cells, 90
 reflex mechanism, 91-95, 316
 relation to vertebral columns, 76, 79, 80
 reticular formation, 83
 sacral region, 77, 83, 86
 segmentation, 77, 80
 sulci of, 77, 78, 79
 thoracic region, 78, 82, 86
 tracts, 96-111, 110
 white matter (or substance), 85
 area in different regions, 84
 development, 42
 funiculi, 85
 microscopic structure, 88
 ganglion. See *Ganglion*.
 nerves. See *Nerve*.
 Spindles, muscle, 75
 tendon, 75
 Spino-cerebellar tract, dorsal, 89, 89, 99, 100, 122, 140, 142, 197, 198, 303, 344-354
 ventral, 99, 101, 140, 142, 153, 198, 198, 303, 344-362, 400
 Spino-olivary fasciculus, 106, 139
 Spino-reticulo-thalamic path, 296
 Spinotectal tract, 106, 142
 Spinothalamic tract, 142, 158
 lateral, 99, 102, 103
 ventral, 99, 102, 102, 295
 Spiracle, 438
 Spiral ganglion, 180
 organ of Corti, 180
 Splanchnic nerves, 334, 335
 Splenium corporis callosi, 236, 434
 Sponges, 18
 Spongioblasts, 37, 38
 Squalus acanthias. See *Dogfish*.
 Stains, neurologic, 443, 444
 Stalk, optic, 31, 206
 of pineal body, 216
 of superior olive, 147, 170
 thalamic. See *Radiation*, thalamic.
 Stellate cells of cerebral cortex, 275
 Stomach, innervation of, 339
 Stratum griseum centrale, 154, 159
 of superior colliculus, 161, 382, 416, 418
 lacunosum, 268
 lemnisci, 161, 382, 416, 418
 lucidum, 269
 opticum, 161, 218, 382, 416, 418
 oriens, 269
 profundum, 161, 162, 382
 radiatum, 269
 sagittal, external, 221, 292, 430-434
 internal, 256, 394-398, 430-434
 zonale of superior colliculus, 161, 382
 of thalamus, 211, 384, 392, 398
 Stria (or striæ) acustica. See *Stria medullaris*.
 of Baillarger, 273
 of Gennari, 273, 284
 longitudinalis lateralis, 237, 262
 medialis, 237, 261
 medullaris, 125, 360, 362
 thalami, 209, 216, 396, 398, 424-431
 olfactoria lateralis, 114, 115, 258, 268
 medialis, 114, 115, 258
 semicircularis. See *Stria terminalis*.
 terminalis, 242, 272, 396, 398, 421-434
 Striofugal nerve-fibers, 254
 Strionigral tract, 160, 254
 Stripe. See *Line*.
 Subarachnoid space, 76, 77
 trabeculae, 76, 77, 449
 Subcallosal gyrus, 258
 Subdural space, 77, 449
 Subiculum, 268
 Submaxillary ganglion, 337
 gland, innervation of, 338
 Submucous plexus of Meissner, 335
 Subparietal sulcus, 232
 Substantia alba, 42, 85, 88
 gelatinosa centralis, 88
 Rolandi, 81, 82, 83, 103
 grisea, 42, 81, 89
 centralis, 132, 134, 211, 433
 subependymal, 418-429
 innominata, 386-392
 nigra, 128, 154, 154, 159, 374-384, 413-416, 417, 426-431
 perforata, anterior, 114, 115, 258, 272, 388, 421, 423
 posterior, 114, 115, 155, 159, 376, 388, 390, 429
 reticularis. See *Reticular* formation.
 Subthalamus, 215
 Subthalamus, 215, 427
 Sulcomarginal fasciculus, 108
 Sulcus (or sulci), basilar, 114, 123
 calcarine, 231, 284
 callosal. See *Sulcus* of corpus callosum.
 centralis insulae, 230
 of Rolando, 226, 424-434
 cerebral, 224, 226
 cinguli, 232
 circularis insulae, 230, 424
 of corpus callosum, 231
 frontal, inferior, 229
 middle, 229
 superior, 229
 horizontalis cerebelli, 191, 192
 hypothalamic, 32, 33, 208
 intermediate, posterior, 78, 79, 125, 128
 interparietal, 229

- Sulcus (or sulci), lateral, of mesencephalon, 128
 lateralis, anterior, of medulla oblongata, 118, 119
 of spinal cord, 78, 79
 posterior, of medulla oblongata, 118, 119
 of spinal cord, 78, 79
 limitans, 34, 34, 126, 163
 insulæ. See *Sulcus circularis insulæ*.
 lunatus, 230
 medianus posterior, of spinal cord, 78, 78
 of medulla oblongata, 119
 occipitalis transversus, 229
 of oculomotor nerve, 114, 128
 olfactory, 114, 235
 orbital, 235
 paracentral, 232
 parolfactory, anterior, 232
 posterior, 232, 259
 postcentral, inferior, 229
 superior, 229
 postclival, 190, 191
 precentral, 228
 inferior, 228
 superior, 228
 prepyramidal, 194
 primarius. See *Fissura prima*.
 rhinalis. See *Fissure rhinal*.
 of spinal cord, 77
 subparietal, 232
 temporal, inferior, 229
 middle, 229
 superior, 229
 Supracallosal gyrus, 237, 261
 Supramarginal gyrus, 229, 285, 431-434
 Supraoptic nucleus, 218
 Suprapineal recess, 208, 238, 239
 Supratrochlear nucleus. See *Nucleus, tegmental, dorsal*.
 Sylvius, aqueduct of. See *Aqueductus cerebri*.
 fissure of. See *Fissure, lateral, or cerebrum*.
 Sympathetic ganglia, 323, 327
 development, 42
 nerves, 331
 nervous system, 63, 63, 322, 322, 332, 336
 plexus, 331, 334
 trunks, 323, 332, 333, 334
 Synapse, 48, 48, 50, 55
 Synergy, motor, 204
 Syringomyelia, 294
 case illustrating, 465
 System. See *Nervous system*.
- TABES dorsalis, case illustrating, 466
 Tactile conduction in spinal cord, 102
 corpuscles of Meissner, 71, 71
 disks of Merkel, 70, 71
 organs, 69, 72
 pathway, 294, 295
 Tænia chorioidea of fourth ventricle, 127, 128, 358
 pontis. See *Fila lateralia pontis*.
 thalami, 208
 Tapetum, 238, 240, 398, 426
 Taste, apparatus of, 175, 176
 Tectobulbar tract, 157, 162
 Tectocerebellar tract, 198
 Tectospinal tract, 110, 111, 112, 141, 157, 162, 354-362
 Tectum mesencephali, 28, 160
- Tegmental decussation, dorsal, 157, 378, 380
 ventral, 157, 378, 380
 fields of Forel, 216, 390, 427, 428. See also *Fasciculus thalamicus* and *Fasciculus lenticularis*.
 nucleus, dorsal, 153, 154, 414-416, 416
 medial, 415
 pedunculo pontile, 413, 414, 417
 reticular, 411, 415
 ventral, 153, 154, 416
 radiation, 386, 338, 429, 430
 Tegmentum, 128, 154, 154, 433
 Tela chorioidea of fourth ventricle, 126, 127
 of third ventricle, 34, 208, 209, 223, 244
 Telencephalon, 25, 26
 development, 30, 31, 32, 32
 in the dogfish, 27, 30
 medium, 221
 Telodendria, 43
 Temperature, apparatus of, 72, 73, 296
 Temporal gyri, 229, 285, 419-434
 lobe, 223, 228, 229
 sulci, 229
 Temporopontile tract, 160, 250, 289, 382
 Tendon spindles, 75
 Tendons, pathway of sensations from, 301
 sensory nerve-endings in, 73
 Tenth nerve. See *Nerve, vagus*.
 Tentorium cerebelli, 113, 113
 Thalamencephalon. See *Diencephalon*.
 Thalamic fasciculus, 216, 390-394, 426, 428
 nucleus, anterior, 398, 426-431
 lateral, 211, 396, 398, 424-431
 medial, 211, 396, 398
 radiation, 210, 250, 255, 283, 286, 289, 424
 Thalamocortical tract, 255
 Thalamo-olivary fasciculus, 139, 141, 356-382
 Thalamus, 117, 208
 development, 31, 32, 33
 in the dogfish, 28, 29
 function of, 215
 laminæ, 209, 211
 nuclei, 210-215
 pulvinar, 208, 215
 radiation of, 210, 250, 255
 stalks, 255
 stratum zonale, 211
 structures of, 210
 tænia, 208
 thalamocortical fibers, 255
 tubercle, anterior, 208, 211
 ventral, 215
 Third nerve. See *Nerve, oculomotor*.
 ventricle, 26, 117, 207, 239, 421-433
 Thoracic nerves, 62
 Thoracolumbar autonomic system, 326, 327
 pathways, 338, 339, 340
 Thrombosis, cerebellar, case illustrating, 470
 Tigroid masses, 46, 46, 402
 Toluidine blue stain, 444
 Tongue, innervation of, 188
 Tonsil (tonsilla cerebelli), 194
 Tonus, muscle, regulation of, 203, 204
 vestibular, 204
 Touch, apparatus of, 69, 72, 102, 294
 Trabeculæ, epidural, 77
 subarachnoid, 76, 77, 449
 Tract (or tracts), 96. See also *Bundle* and *Fasciculus*.
 of brain stem, 302

- Tract (or tracts), bulbothalamic, 158
 of Burdach. See *Fasciculus cuneatus*.
 central sensory. See *Path*.
 cerebellobulbar. See *Tract*, fastigiobulbar.
 cerebellotegmental, 145
 comma, 97, 108
 corticobulbar, 145, 160, 250, 289, 310, 310, 311
 corticopontile, 144, 146, 289, 362-372. See
 also *Tracts*, frontopontile and temporopontile.
 corticorubral, 250, 289
 corticospinal, 109, 109, 131, 132, 144, 145,
 160, 250, 289, 308, 308, 309, 310, 362-374
 lateral, 109, 110, 111, 131, 134, 309, 344
 ventral, 110, 110, 111, 131, 134, 309
 corticothalamic, 255, 289
 direct cerebellar. See *Tract*, spinocerebellar,
 dorsal.
 efferent, from cerebellum, 199
 from cerebral hemisphere, 289
 from mesencephalon. See *Tracts*, tecto-
 spinal, tectobulbar, and rubrospinal.
 fastigiobulbar, 199
 fiber, of cerebellum, 196-199, 202, 203
 of spinal cord, 96-111, 110
 of Flechsig. See *Tract*, spinocerebellar, dor-
 sal.
 frontopontile, 160, 250, 289, 394
 geniculocalcarine, 220, 221, 250, 256, 289
 of Goll. See *Fasciculus gracilis*.
 of Gowers. See *Tract*, spinocerebellar, ventral.
 habenulopeduncularis, 216
 hypothalamico-hypophyseal, 218
 lateralis minor, 120
 of Lissauer. See *Fasciculus dorsolateralis*.
 mammillotegmental, 217, 272
 mammillothalamic, 211, 217, 388-398, 426
 mesencephalic, of N. V. See *Root*, mesen-
 cephalic, N. V.
 of Meynert. See *Fasciculus retroflexus*.
 of Monakow. See *Tract*, rubrospinal.
 olfactory, 257, 268, 419, 420
 olivocerebellar, 197. See *Fibers*, olivocere-
 bellar.
 olivospinal, 110, 111
 optic, 115, 218, 219, 221, 380-388, 394, 424-
 429
 pontocerebellar. See *Brachium pontis*.
 pontospinal. See *Tract*, reticulospinal.
 predorsal. See *Tract*, tectospinal.
 prepyramidal. See *Tract*, rubrospinal.
 projection, 289
 pyramidal, 308
 aberrant, 311
 crossed, 109
 direct, 110
 lateral. See *Tract*, corticospinal, lateral.
 uncrossed, lateral, 309
 reticulospinal, 112, 156
 rubroreticular, 156, 156
 rubrospinal, of Monakow, 110, 111, 141, 156,
 156, 157
 septomarginal, 97, 107
 solitary (solitarius), 130, 143, 176, 318, 354-
 360
 of spinal cord, 96-111, 110
 spinocerebellar, dorsal, 89, 89, 99, 100, 122,
 140, 142, 197, 198, 303, 344-354
 ventral, 99, 101, 140, 142, 153, 198, 198,
 303, 344-362, 370
- Tract (or tracts), spino-olivary, 106, 139
 spinotectal, 106, 142
 spinothalamic, 142, 158
 lateral, 99, 102, 103
 ventral, 99, 102, 102, 295
 strionigral, 160, 254
 sulcomarginal, 108
 tectobulbar, 157, 162
 tectocerebellar, 198
 tectospinal, 110, 111, 112, 141, 157, 162, 354-
 362
 temporopontile, 160, 250, 289, 382
 thalamocortical, 255
 thalamo-olivary, 139, 141, 356-382
 transverse peduncular, 457
 trigeminothalamic, 178, 180
 vestibulocerebellar, 148, 184, 198, 199, 366
 vestibulospinal, 110, 112, 185, 318
 of Vicq d'Azyr. See *Tract*, mammillotha-
 lamic.
- Trapezium. See *Trapezoid* body.
 Trapezoid body, 115, 120, 146, 181, 364-368,
 412
 Triangle of Gombault and Philippe, 108
 Trigeminal nerve, 114, 121, 123, 130, 133, 140,
 150, 152, 159, 176, 177, 179, 186, 298, 298,
 368-370
 Trigeminothalamic tract, 178, 180
 Trigone (or trigonum) acustica. See *Area*
 acustica.
 collateral, 242, 432, 434
 habenulæ, 216
 hypoglossi, 125, 126, 128
 interpeduncular. See *Fossa* interpedun-
 cularis.
 olfactory, 114, 257
 vagi. See *Ala* cinerea.
- Trochlear nerve, 114, 124, 159, 167, 186, 374
 in the dogfish, 27, 28, 28
 nucleus, 159, 167, 374, 376, 415, 418
- Trophic unity of neuron, 51
- Truncus corpus callosi, 236
- Trunks, sympathetic, 323, 332, 333, 334
- Tube, neural, 24, 24, 25, 30
- Tuber cinereum, 33, 114, 115, 217, 380-388, 424
 vermis, 194
- Tubercle (or tuberculum), acoustic. See *Nu-
 cleus*, cochlear.
 anterior, of thalamus, 211
 cinereum, 121, 178
 cuneate, 121, 135
 olfactorium, 259, 272
 of Rolando. See *Tuberculum* cinereum.
- Tufted cells, 266, 267
- Türck's bundle. See *Tract*, corticospinal, ven-
 tral.
- Twelfth nerve. See *Nerve*, hypoglossal.
- UNCINATE fasciculus, 290, 291, 384, 386
- Uncus, 233, 260, 268, 384, 421-429
- Urinary bladder, innervation of, 339
- Utricle, 187
- Uvula vermis, 194
- Uvulonodular fissure, 192
- VAGUS nerve, 114, 122, 143, 171, 172, 187, 318,
 335, 356, 358
- Vallecula, 190

- Velum anticum. See *Velum*, medullary, anterior.
 interpositum. See *Tela chorioidea* of third ventricle.
 medullary, anterior, 124, 125, 126, 153, 372, 374
 transversum in the dogfish, 29, 30
 Vena terminalis, 208
 Ventricle (or ventricles) of brain, 26, 26, 31, 32, 117, 238-239, 450
 development, 26, 31, 32
 in the dogfish, 27, 29, 30
 fifth, 264
 fourth, 26, 117, 124, 356-374
 lateral, 26, 33, 117, 207, 223, 238, 394, 419-434
 third, 26, 117, 421-433
 Ventriculus terminalis, 85
 Vermis, inferior, 190
 superior, 190
 Vertebral arteries, 87, 446
 column, relation of spinal cord to, 76, 79, 80
 Vertebrates, nervous system of, 21, 22
 Vesicles, brain, 24, 26
 optic, 206
 Vestibular ganglion, 182
 nerve, 147, 180, 182, 184, 187, 304, 362, 364
 nuclei, 147, 182, 360-366, 406, 409, 410-412
 paths, secondary, 184
 reflex arcs, 317, 317
 tonus, 204
 Vestibulocerebellar fasciculus, 148, 184, 198, 199, 366
 Vestibulospinal reflex arc, 318
 tract, 110, 112, 185, 318
 Vicq d'Azyr, bundle of. See *Tract*, mammillo-thalamic.
- Vieussens, valve of. See *Velum*, medullary, anterior.
 Villi, arachnoid, 451
 Visceral innervation, 64, 169, 172, 323, 333
 lobe, 27
 pain, referred, 105
 reflexes, 324, 327
 Visual apparatus, 206, 218, 300
 receptive center, 284
 reflex arc, 320, 320
 Visuo-psychic area, 285
 Vomiting, mechanism of, 319, 319
- WALLERIAN degeneration, 52, 106, 107
 Weber's syndrome, case illustrating, 472
 Weigert staining method, 443
 Weight of brain, 292
 Wernicke's zone, 384, 431
 Westphal-Edinger nucleus, 167, 173
 White commissure, 84
 matter (or substance), of spinal cord, development, 42
 microscopic anatomy, 88
 rami communicantes, 323, 333
 Willis, circle of, 448
 Word blindness, 287
 deafness, 287
 Worms, nervous system of, 19, 20, 21, 22
- ZONA incerta, 216, 390, 392, 426-429, 429
 Zone. See also *Layer*.
 cortical. See *Center*, cortical.
 ependymal, 36, 37
 mantle, 36, 37, 42, 190
 marginal, 36, 37, 42, 190
 of Wernicke (lateral), 384, 431



